# Evening Drawing

Week 8: Surface Anatomy

Helena Lukášová, Hana Pokojná



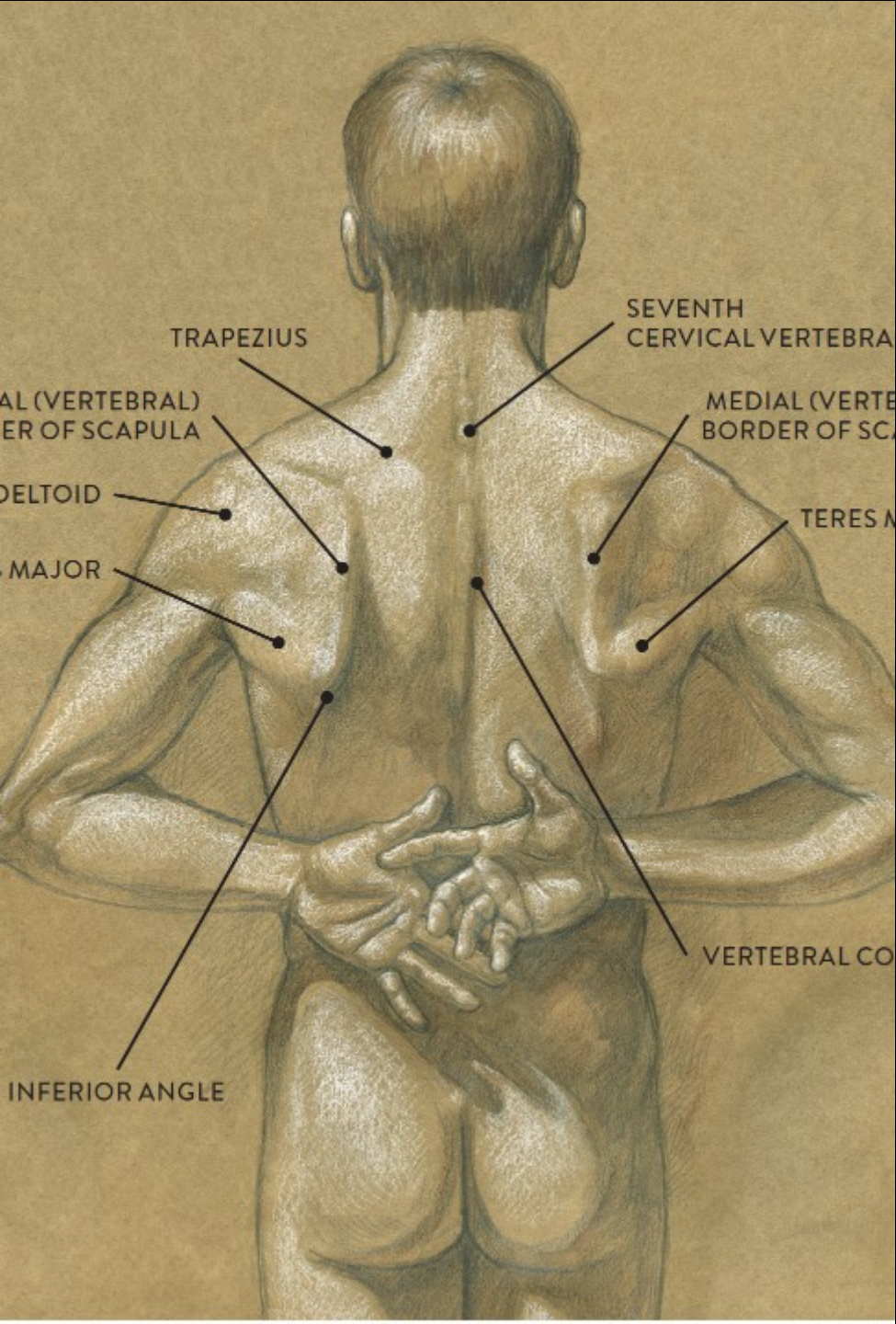

# Surface Anatomy

---

- The physiology of the body that we can see on the surface
- Muscles
- Bones
- Glands (sometimes)

# Muscles

---

- The anatomy you can see on the surface, protruding muscles and muscle groups
- More obvious on people with higher muscle density, for example, weight lifters
- [More obvious on men because of biology](#)

• <http://archive.zbrushcentral.com/printthread.php?t=84848&pp=40>



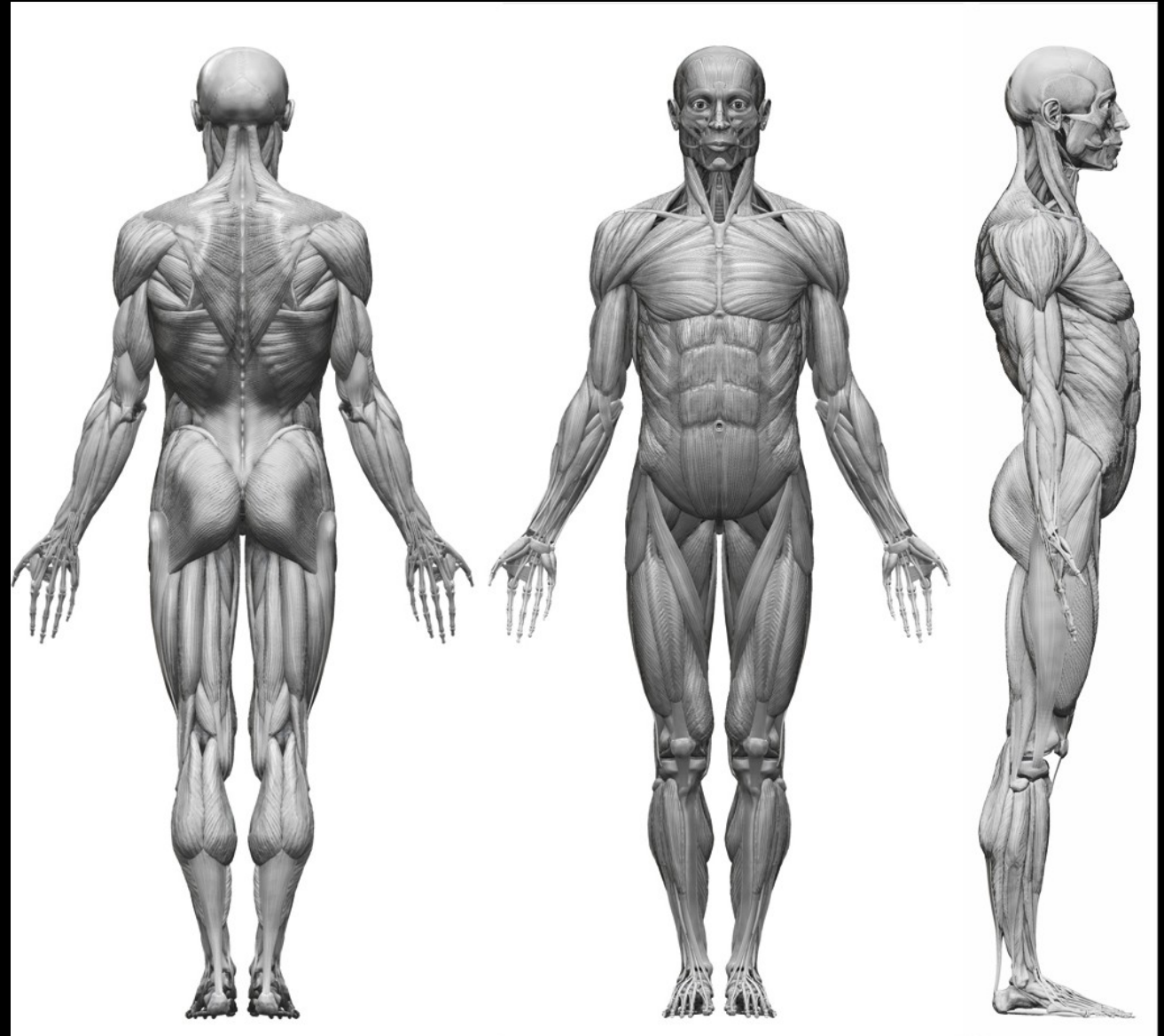

# Upper Body

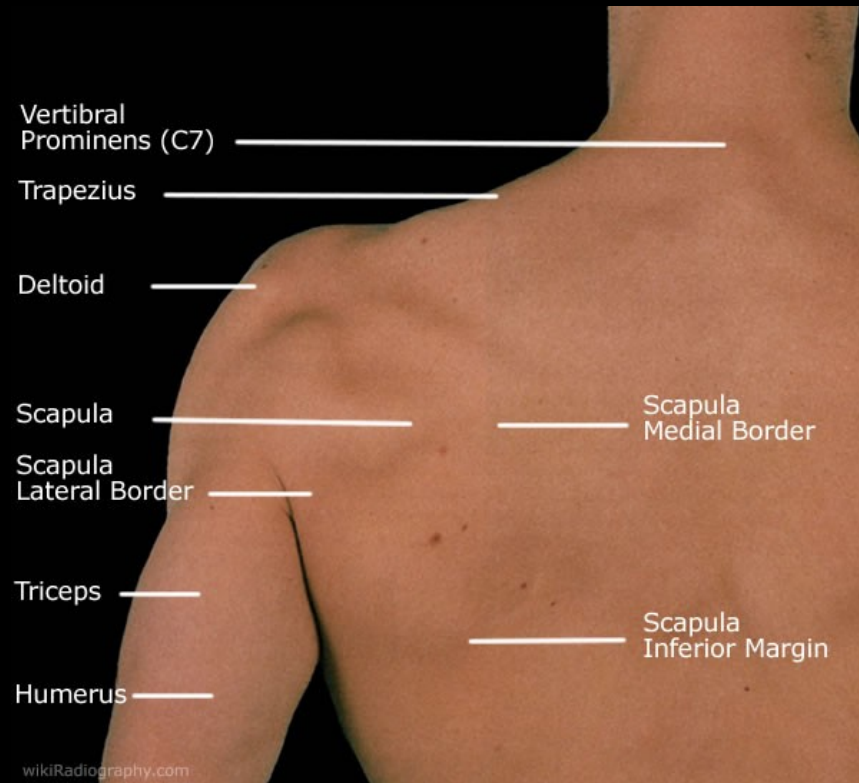

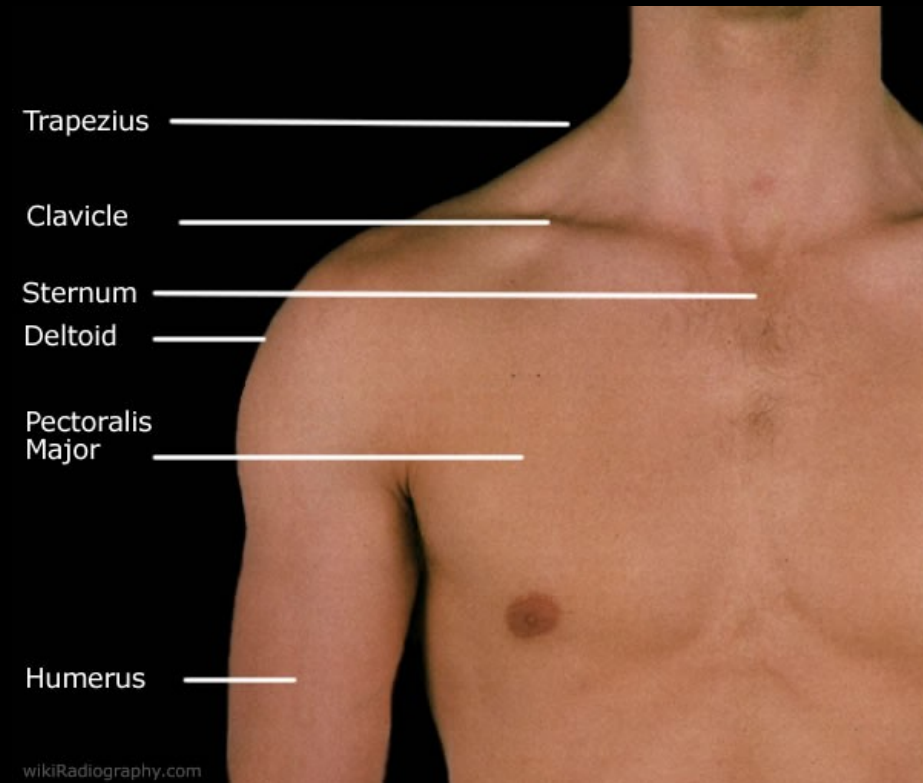

# Abdomen



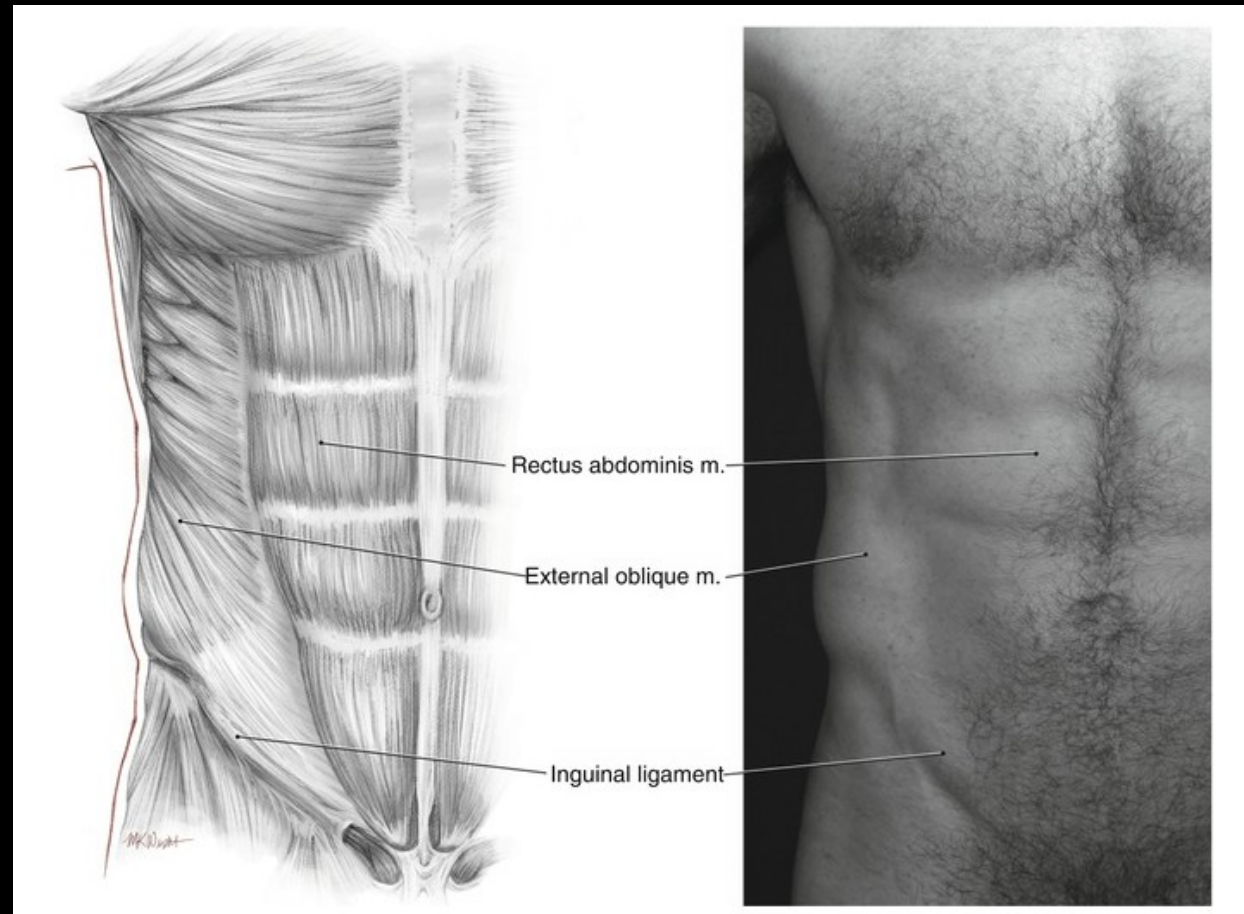

<https://plasticsurgerykey.com/muscular-and-surface-anatomy/>

# Torso



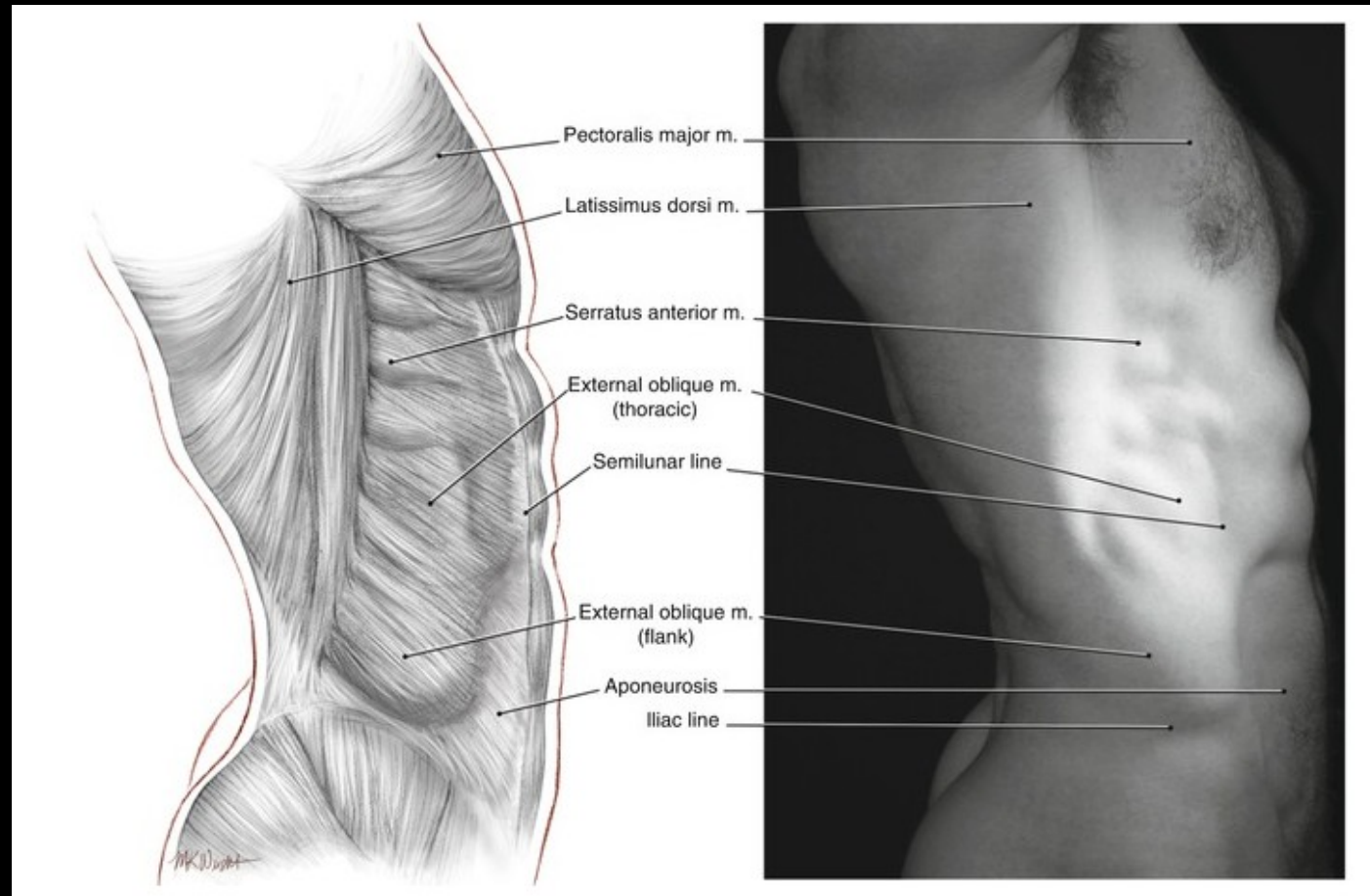

<https://plasticsurgerykey.com/muscular-and-surface-anatomy/>

# Arm



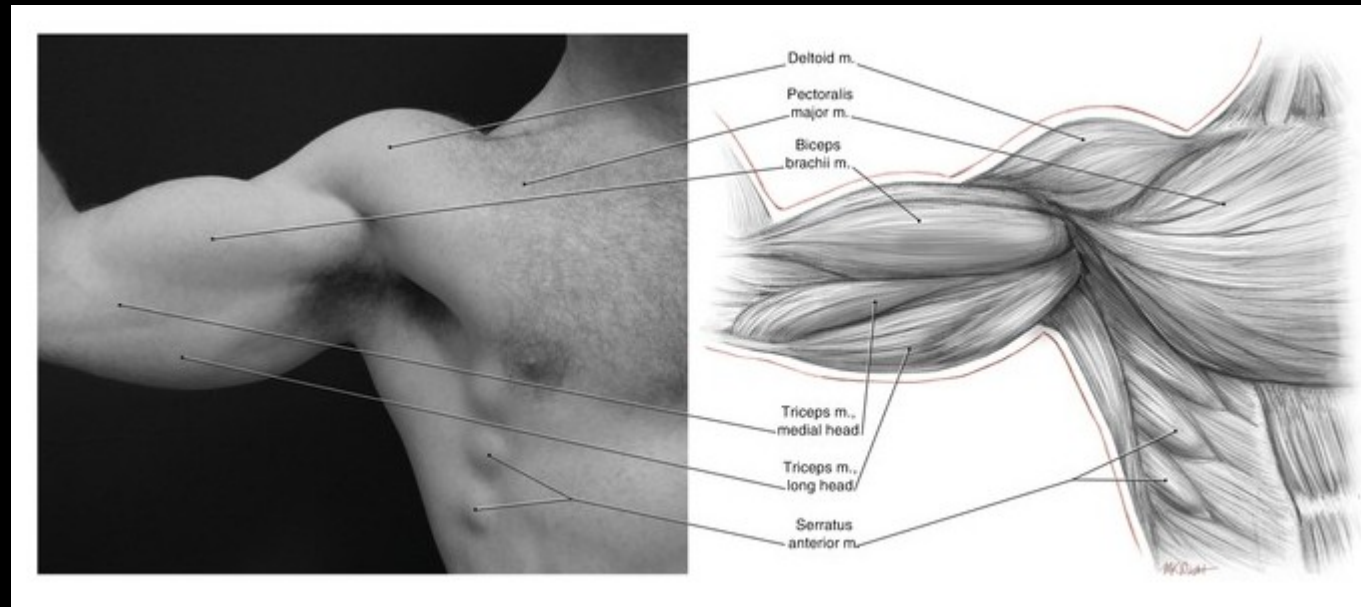

<https://plasticsurgerykey.com/muscular-and-surface-anatomy/>

# Leg



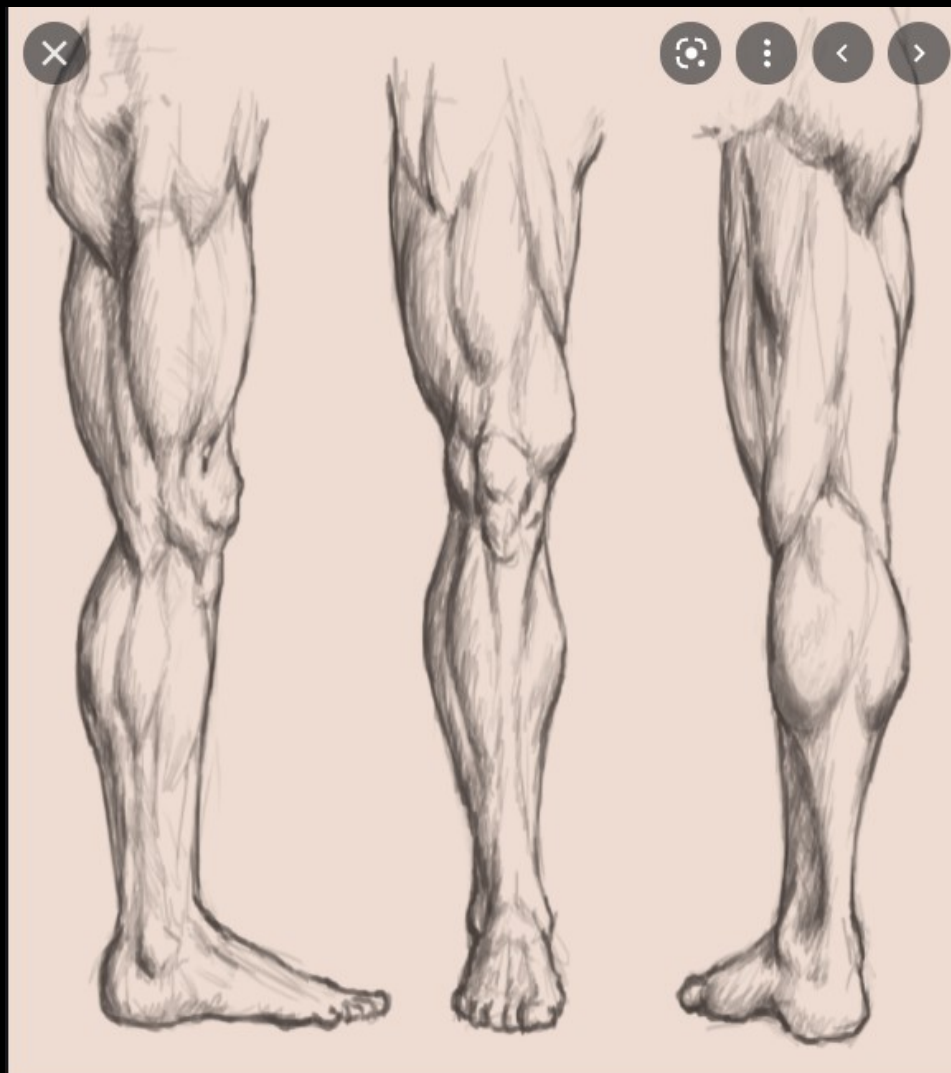

<https://funnyjunk.com/art/75362>



# Bones

---

- The anatomy you can see on the surface, protruding bones
- More obvious on people with lower fat percentage



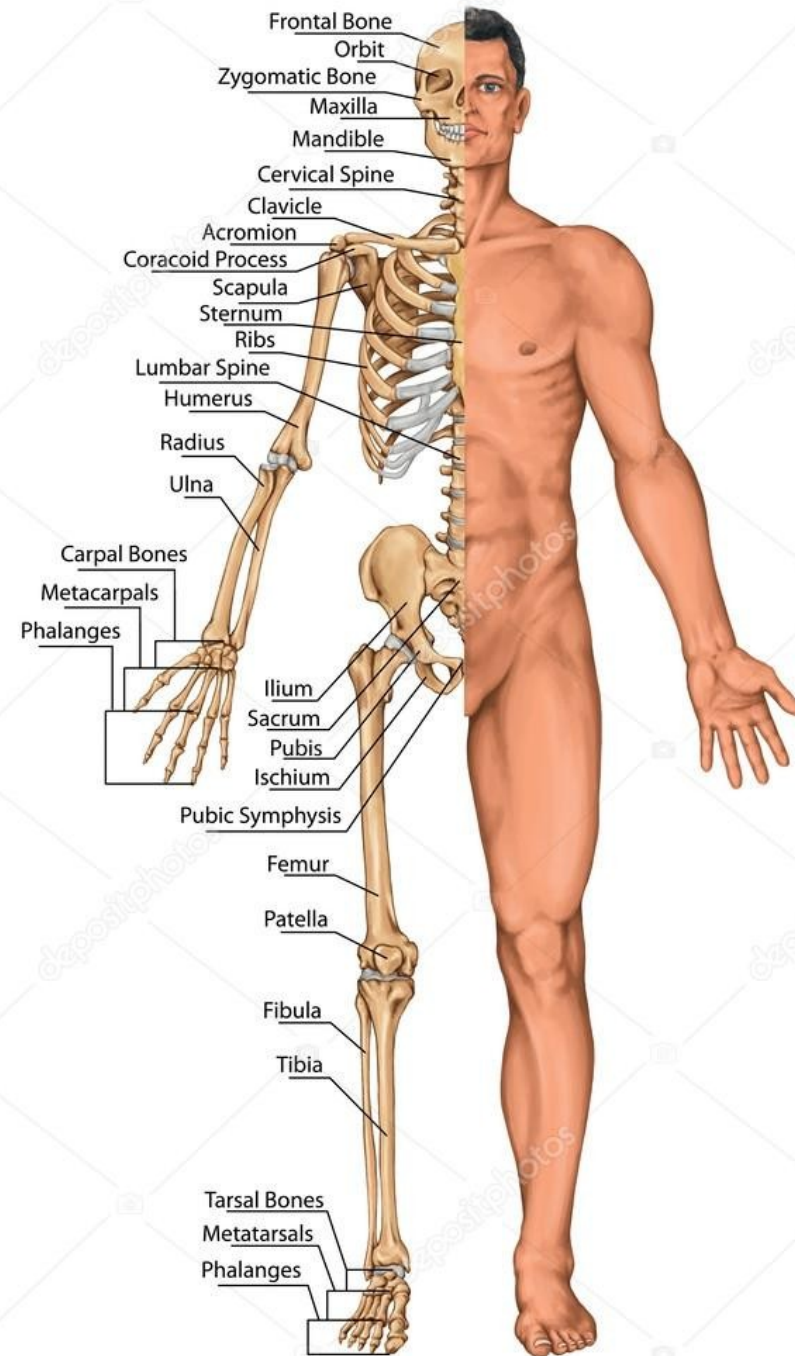

# Whole body front



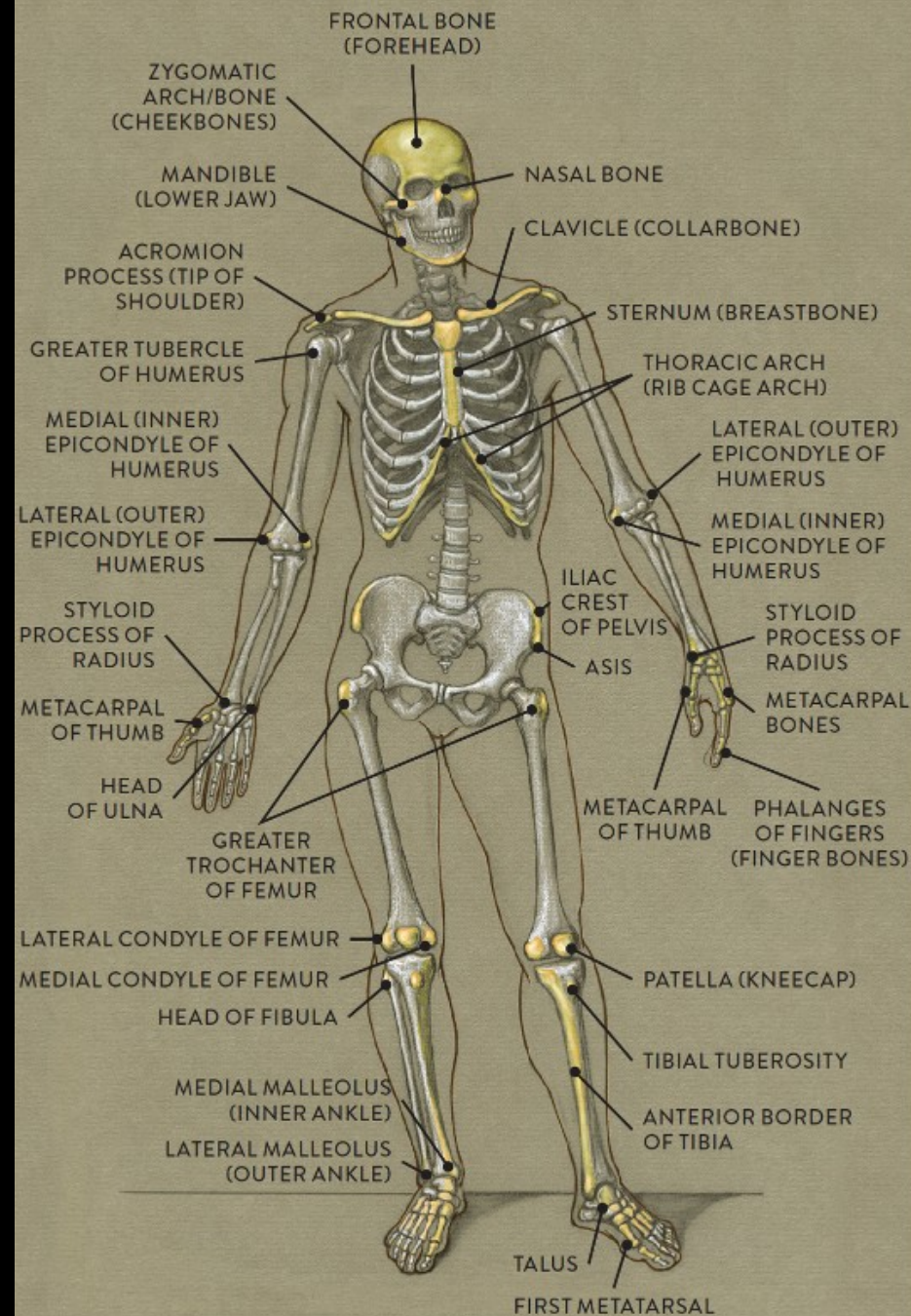

# Whole body back



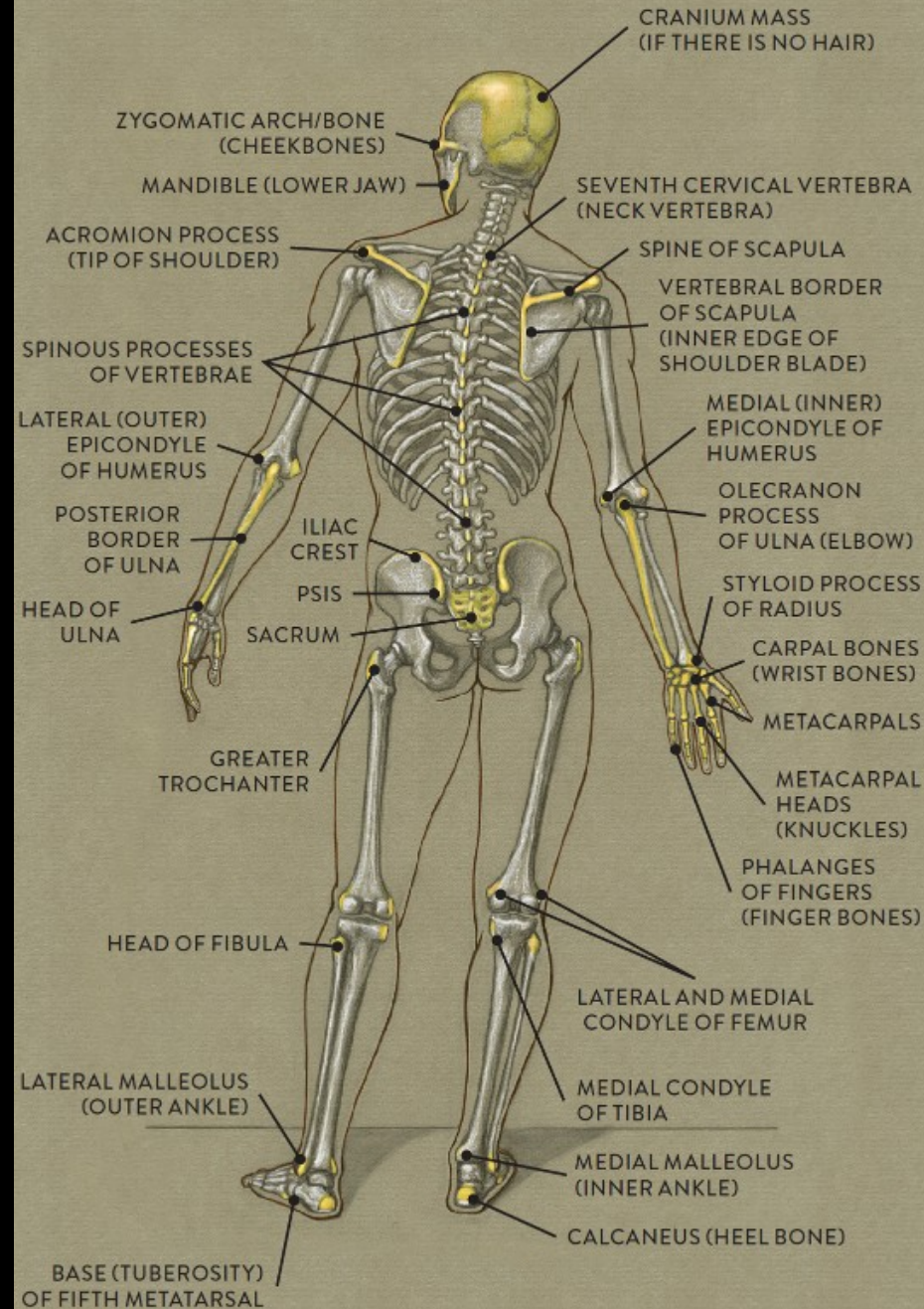

# Face



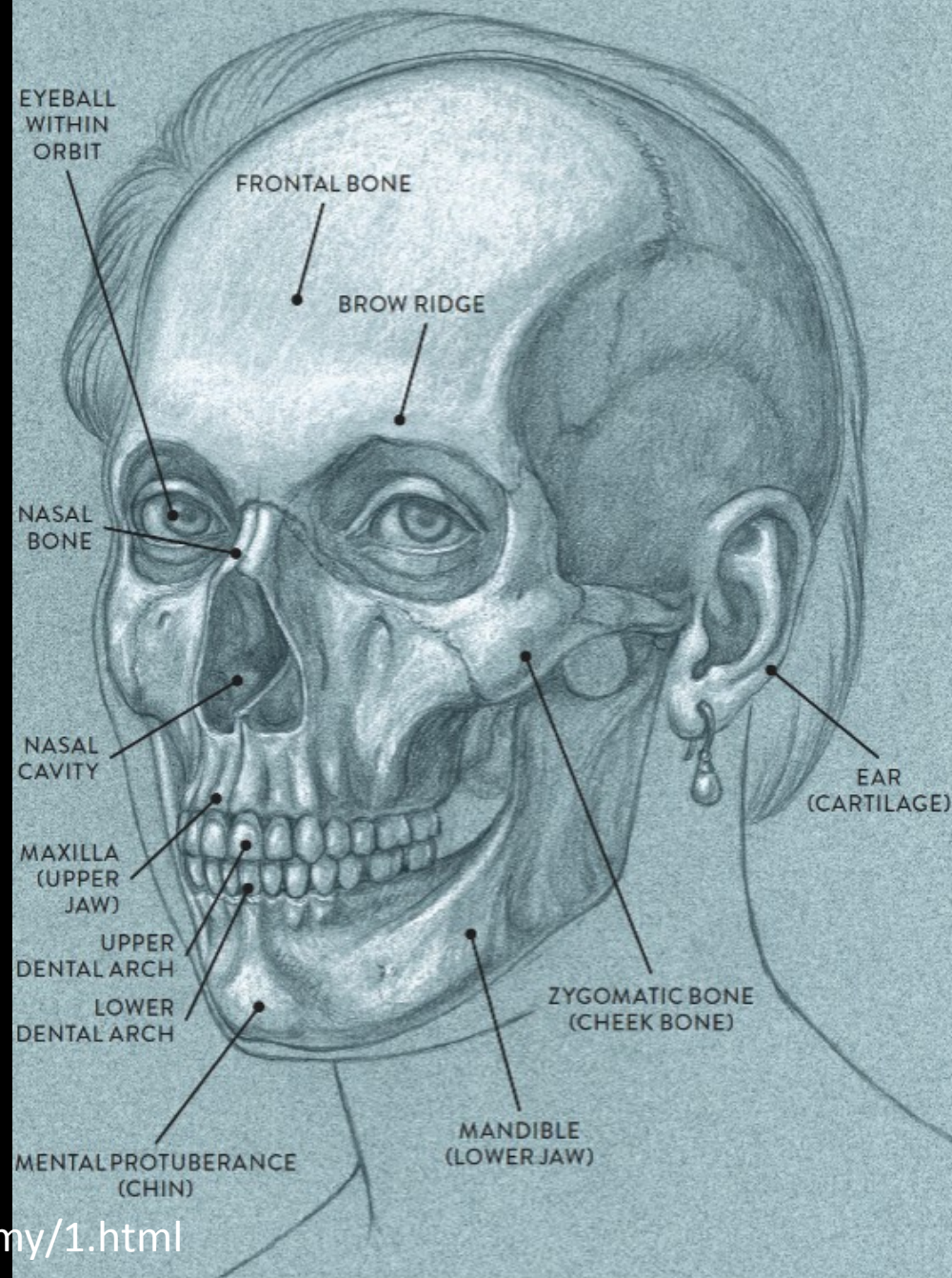

# Comparison



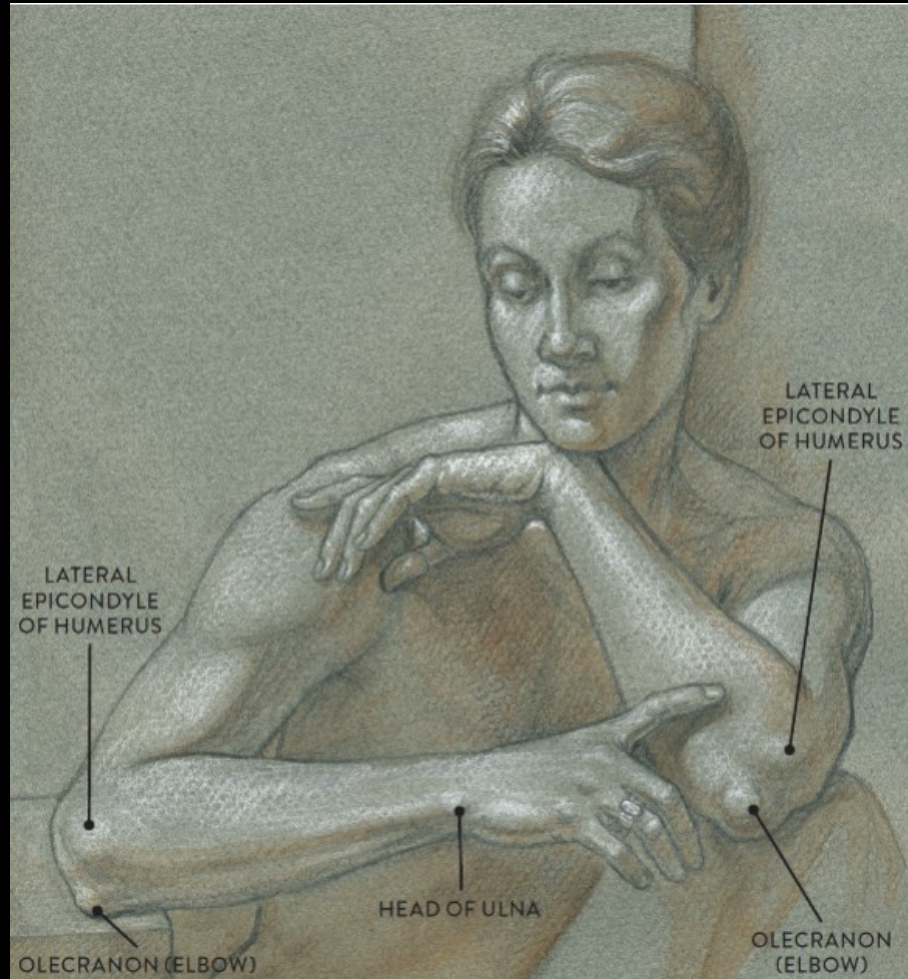

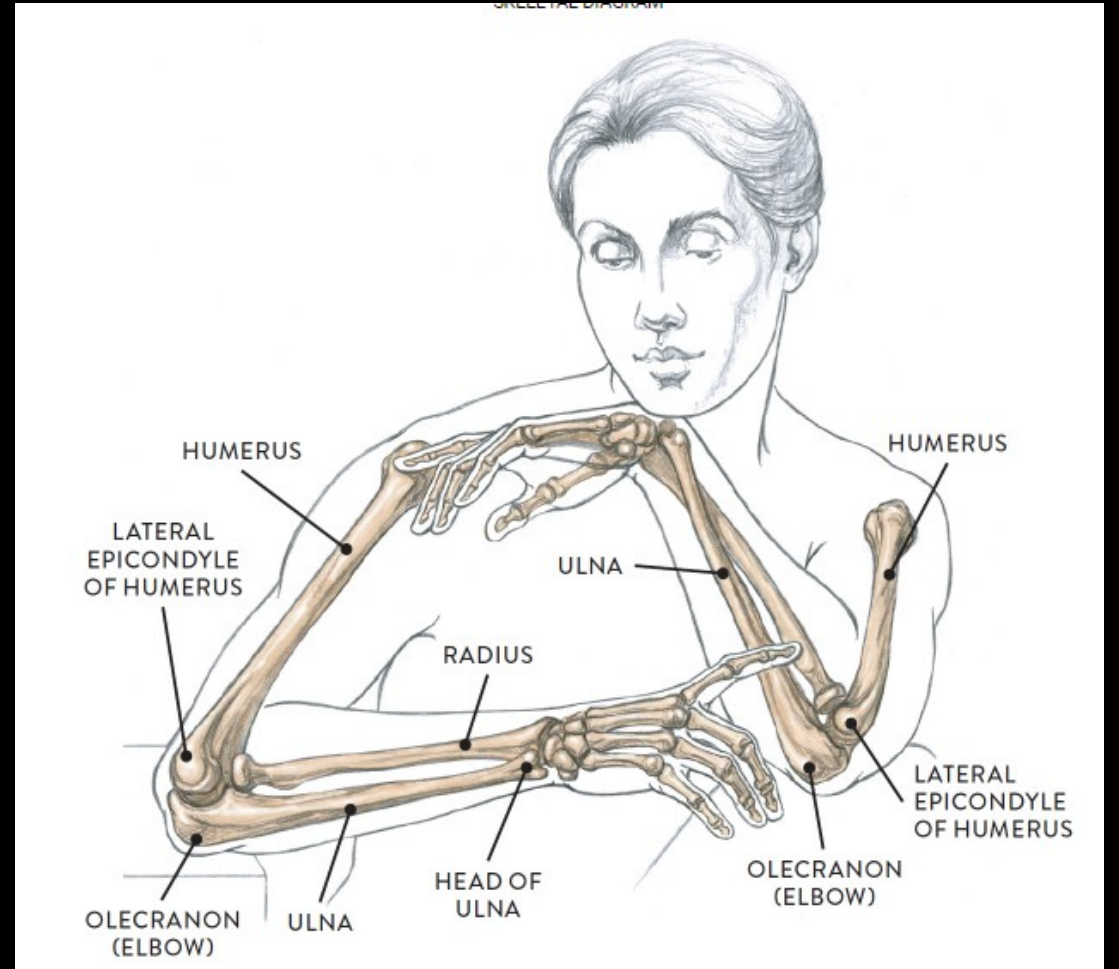

- An example showing soft general structures (black), bones (blue) and soft tissue muscles (red).

