a.

b.

c.

Figure C.6 Range of shoulder joint (glenohumeral) motion: (a) starting position; (b) abduction; (c) sideward-upward elevation of arm (combining abduction of arm and upward rotation of scapula).



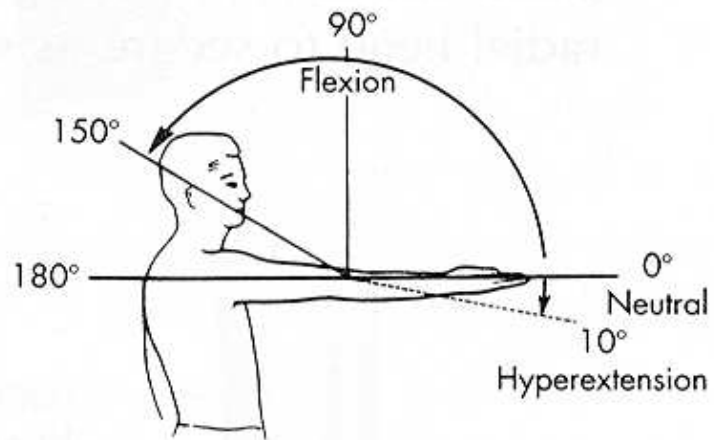

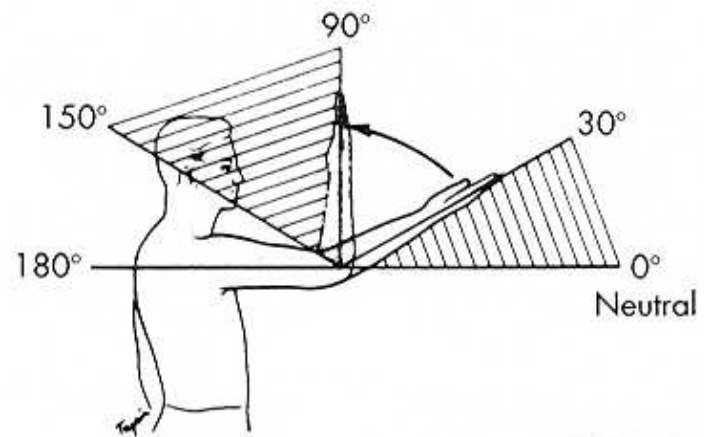

B



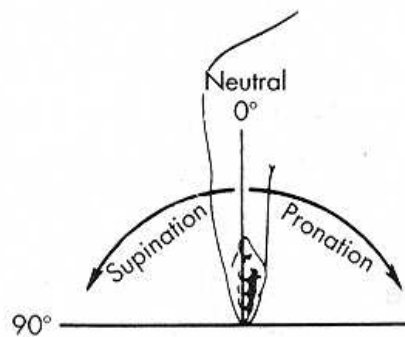

A



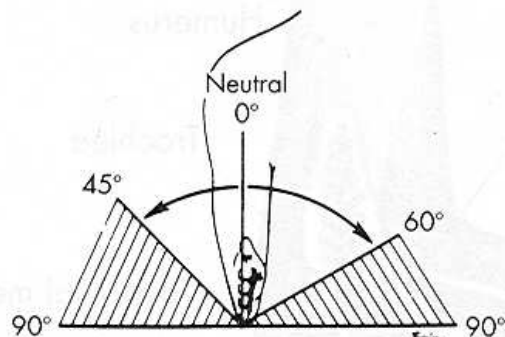

B

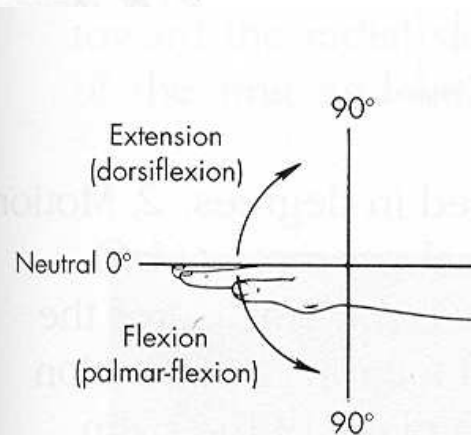

A



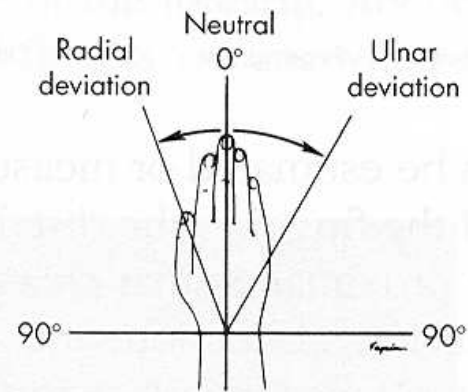

B





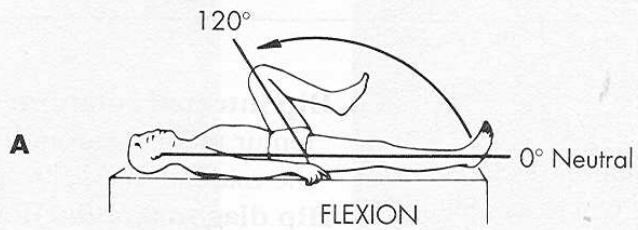

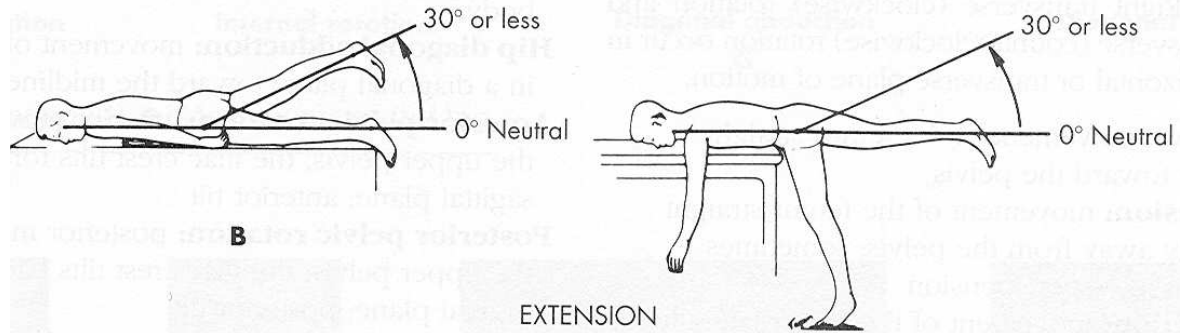

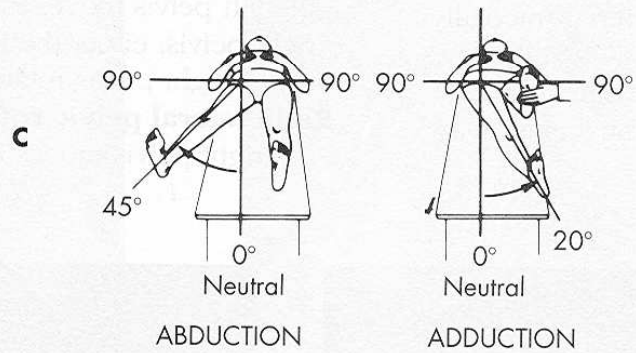

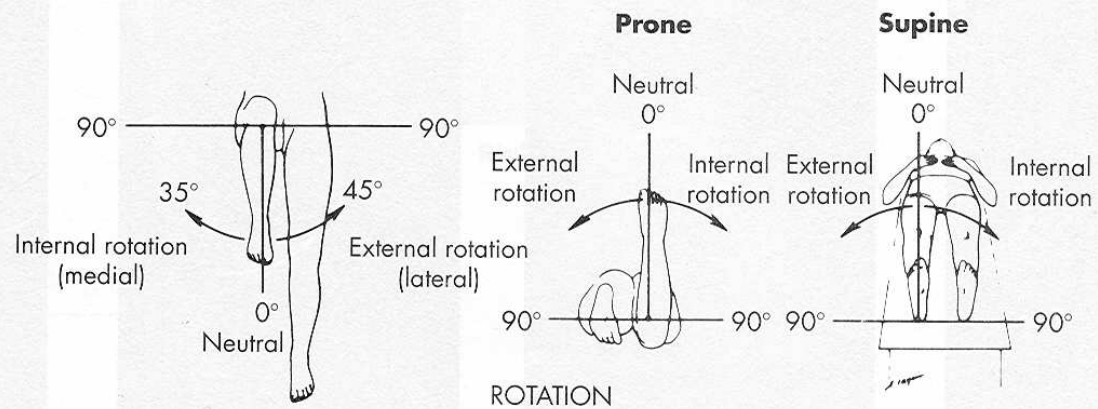

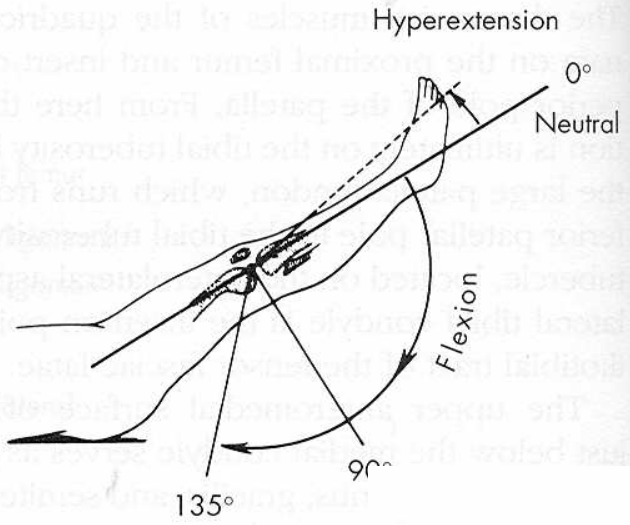

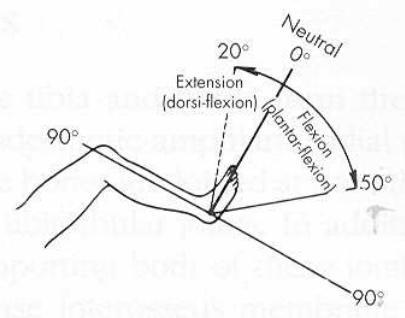

Ankle joint

A



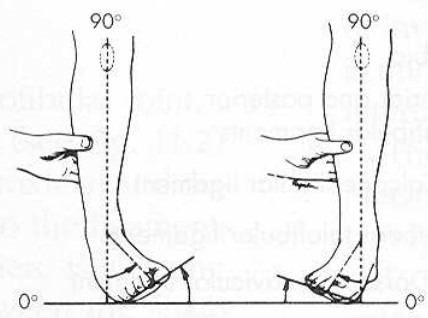

Inversion

Eversion

B



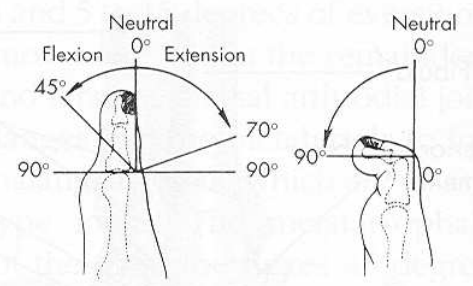

Metatarsophalangeal joint

Interphalangeal joint

C



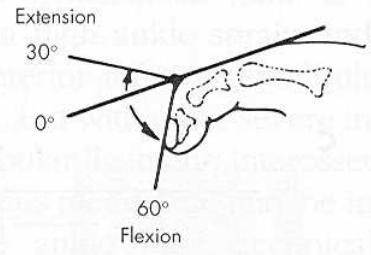

Distal interphalangeal joint



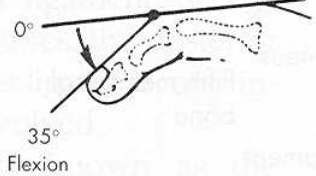

Proximal interphalangeal joint



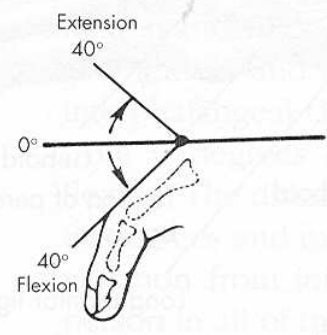

Metatarsophalangeal joint



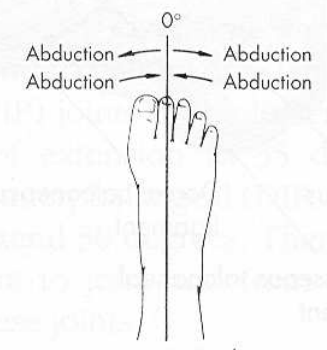

Toe spread

D

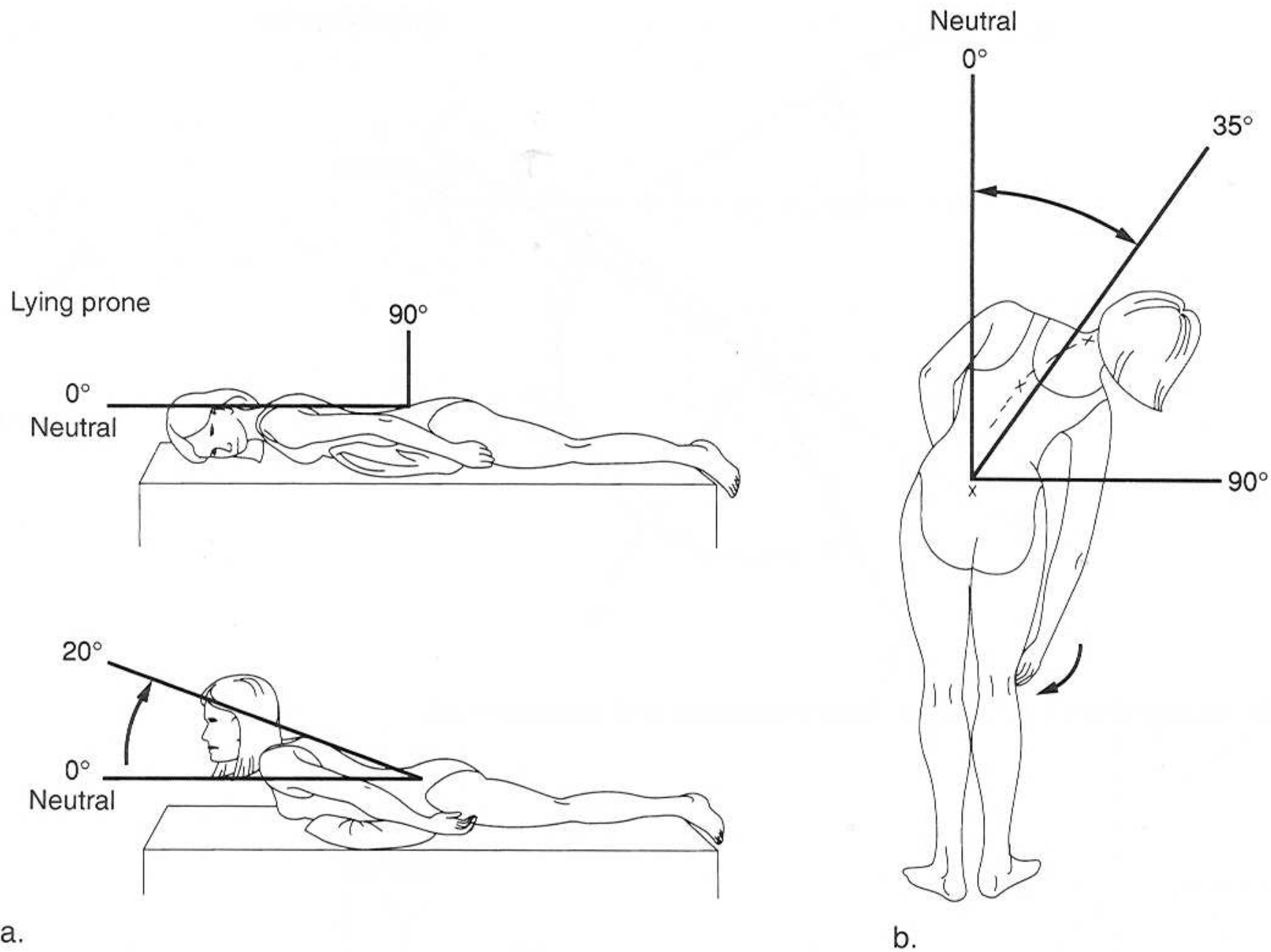

Figure C.11 Range of motion in the thoracic and lumbar spine: (a) hyperextension; (b) lateral flexion.