**Figure C.6** Range of shoulder joint (glenohumeral) motion: (a) starting position; (b) abduction; (c) sideward-upward elevation of arm (combining abduction of arm and upward rotation of scapula).



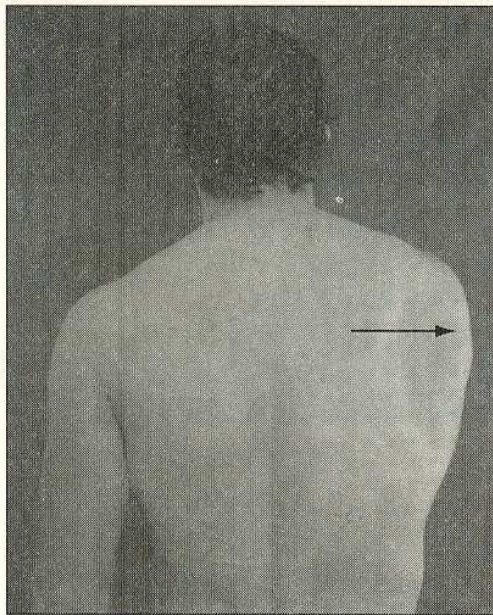

**Abduction**  
(protraction)

**A**



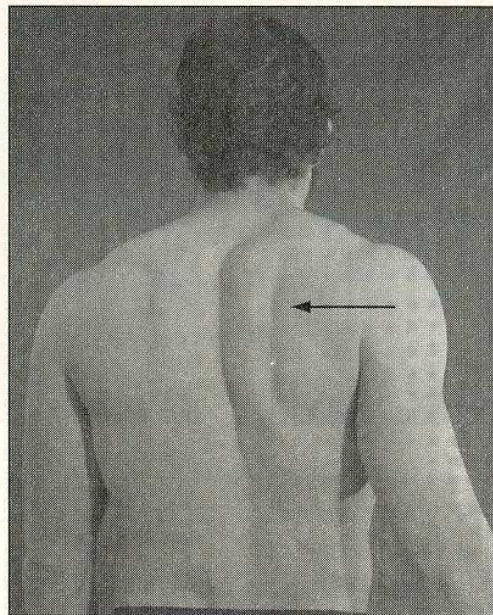

**Adduction**  
(retraction)

**B**

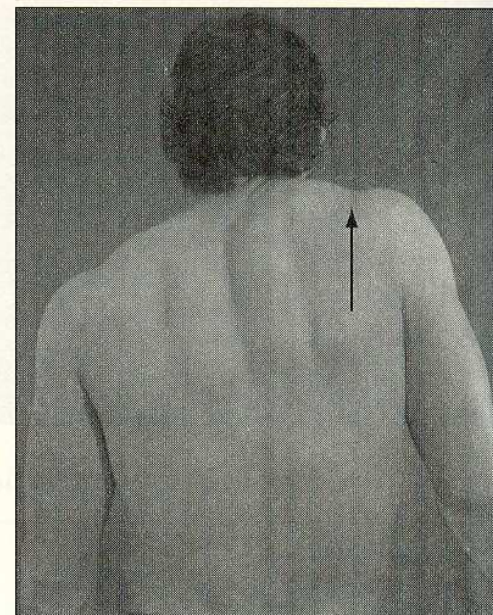

**Elevation**

**C**



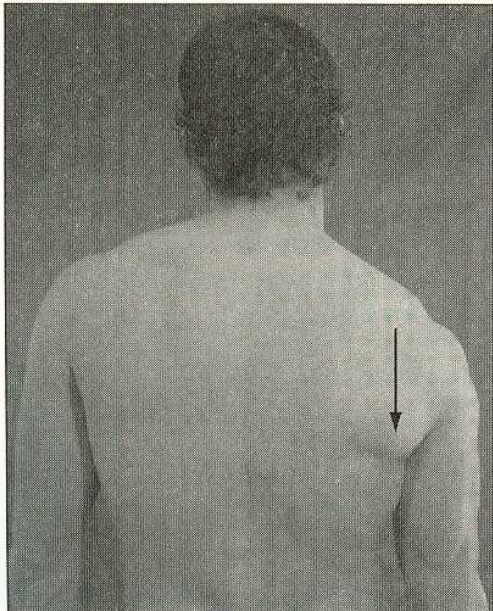

**Depression**

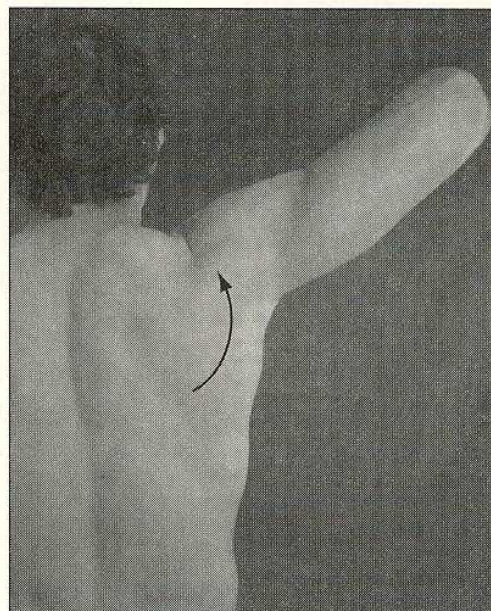

**Upward rotation**

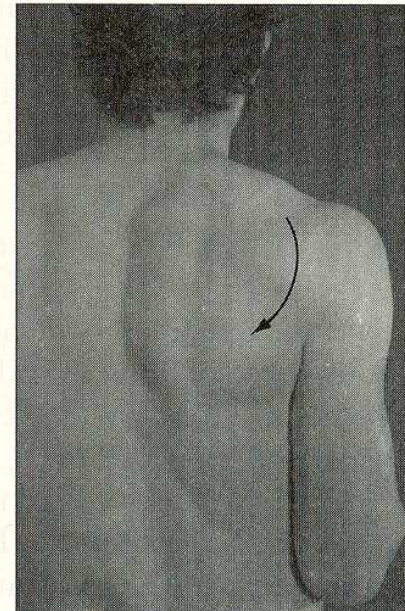

**Downward rotation**

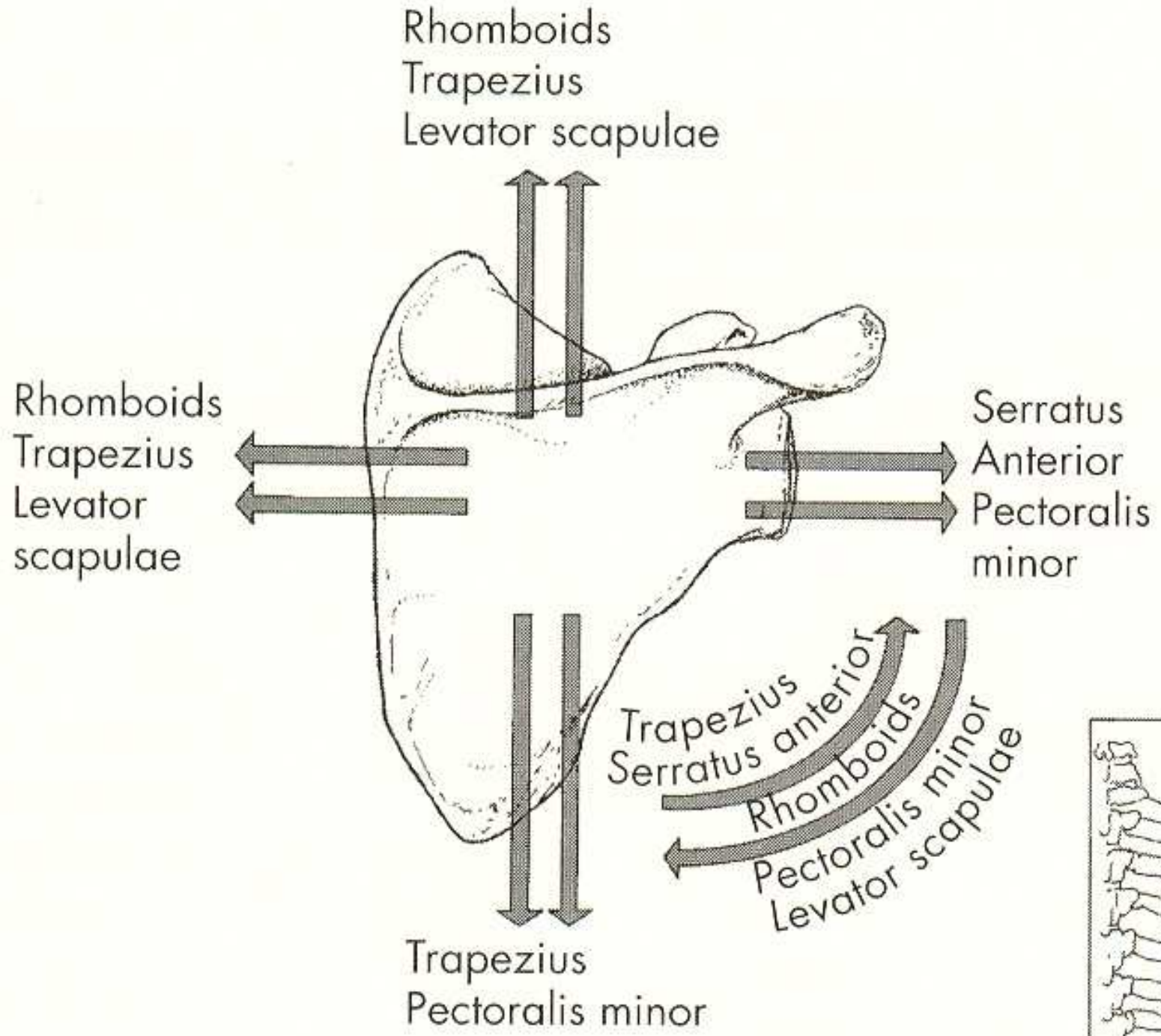

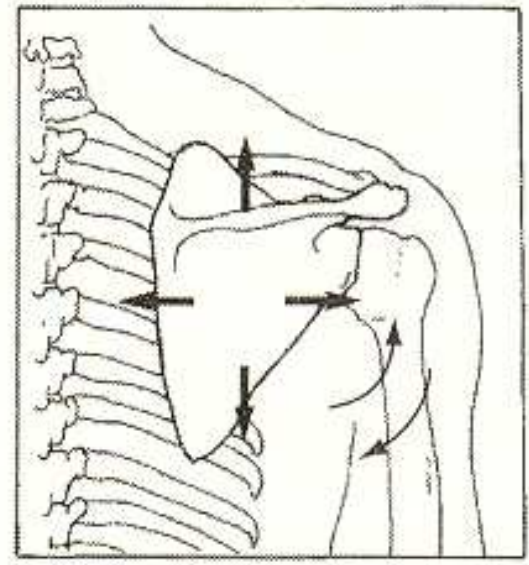

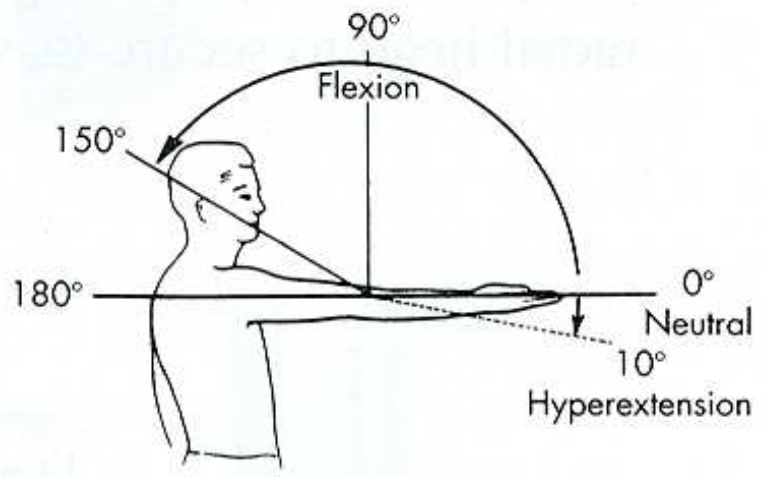

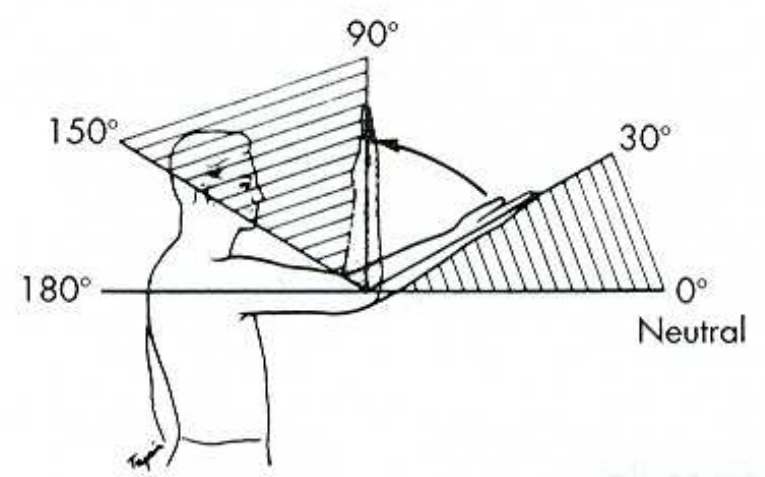

**B**



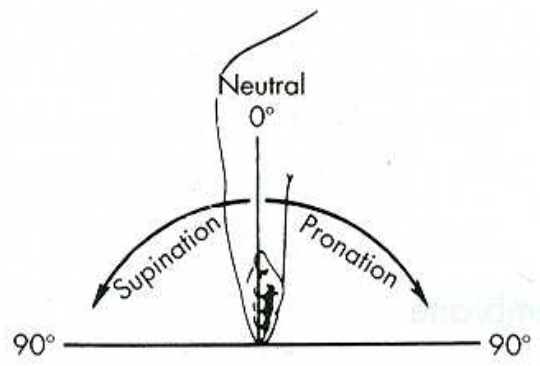

**A**



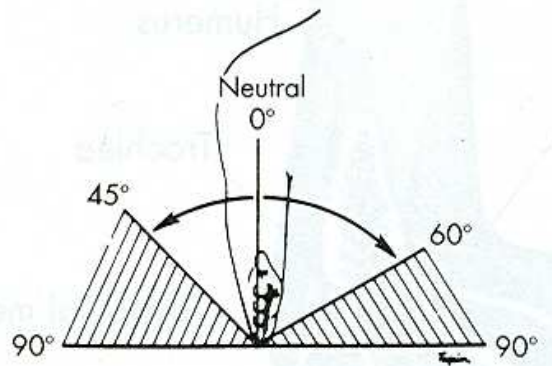

**B**

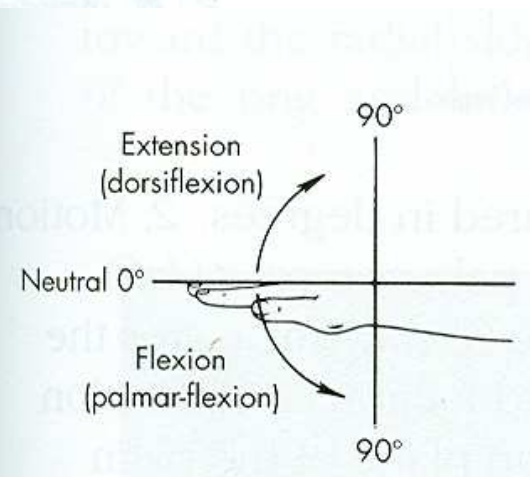

**A**



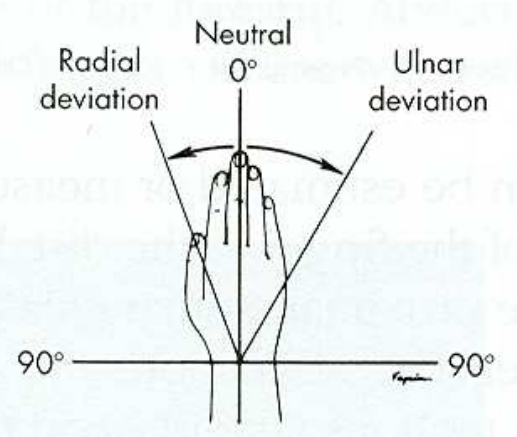

**B**





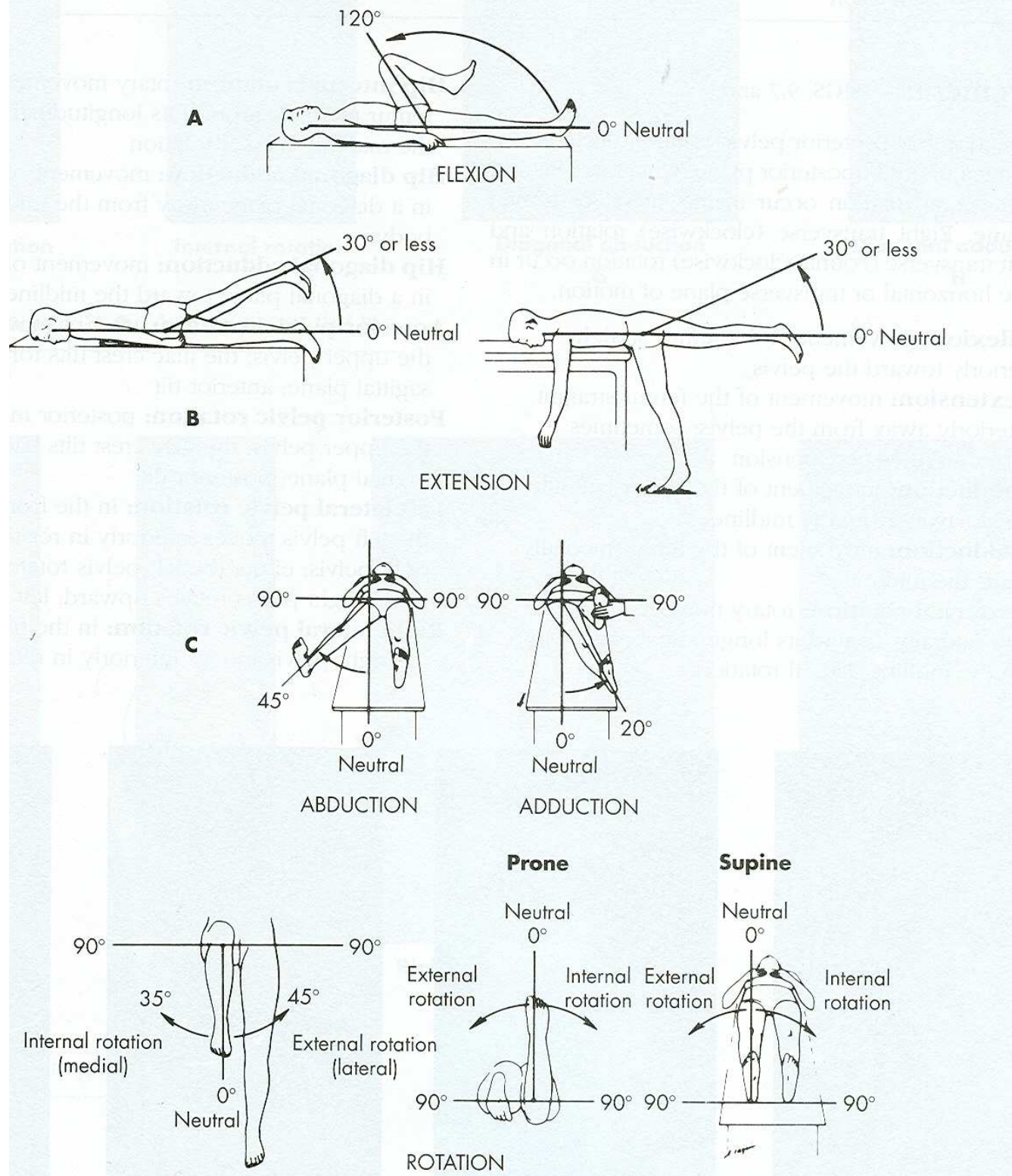

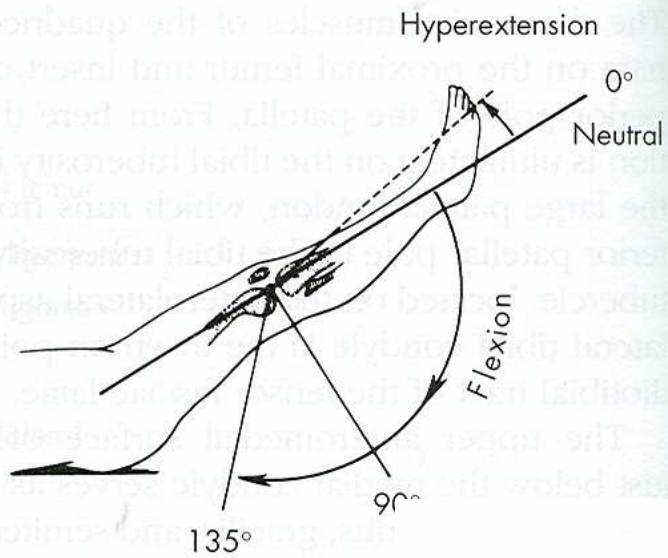

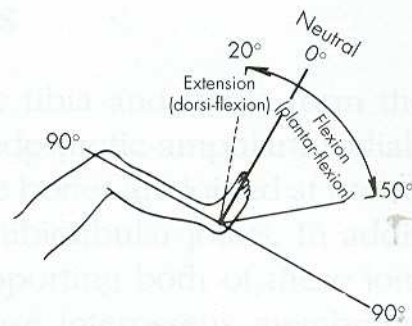

Ankle joint

**A**



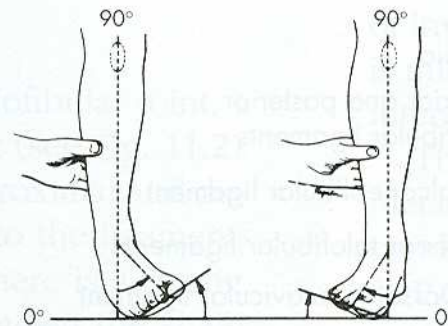

Inversion

Eversion

**B**



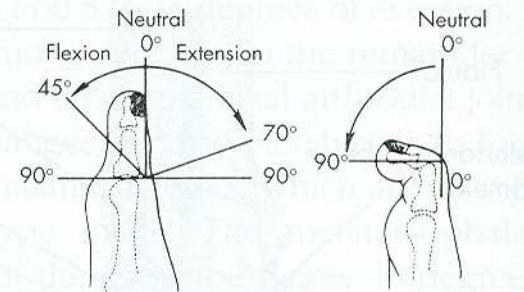

Metatarsophalangeal joint

Interphalangeal joint

**C**



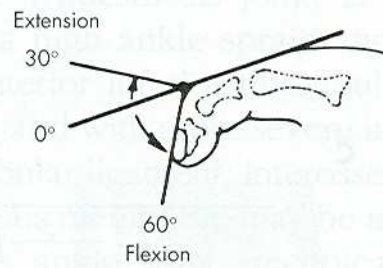

Distal interphalangeal joint



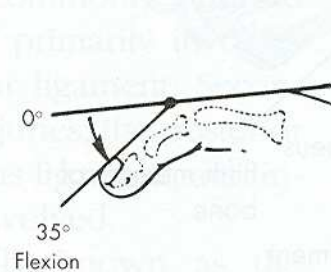

Proximal interphalangeal joint



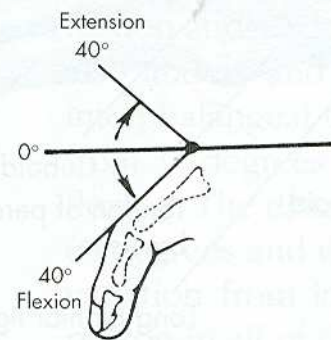

Metatarsophalangeal joint



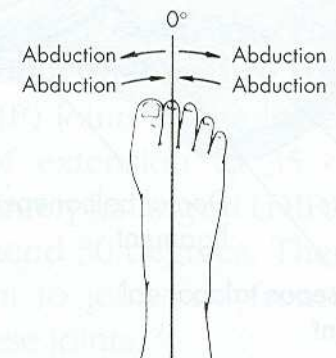

Toe spread

**D**

Dorsiflexion



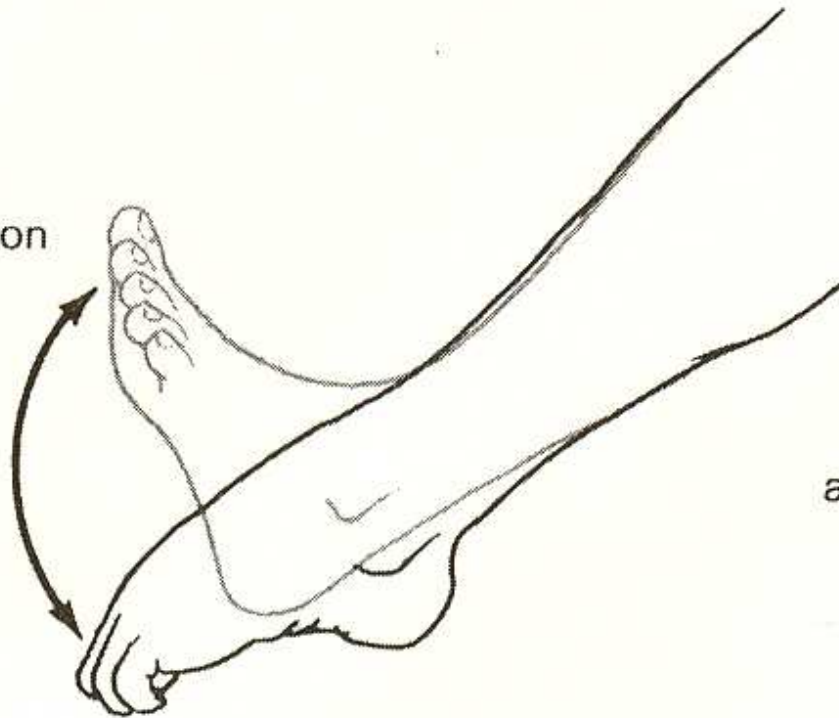

Plantar flexion

a.

Eversion  
and abduction  
(pronation)



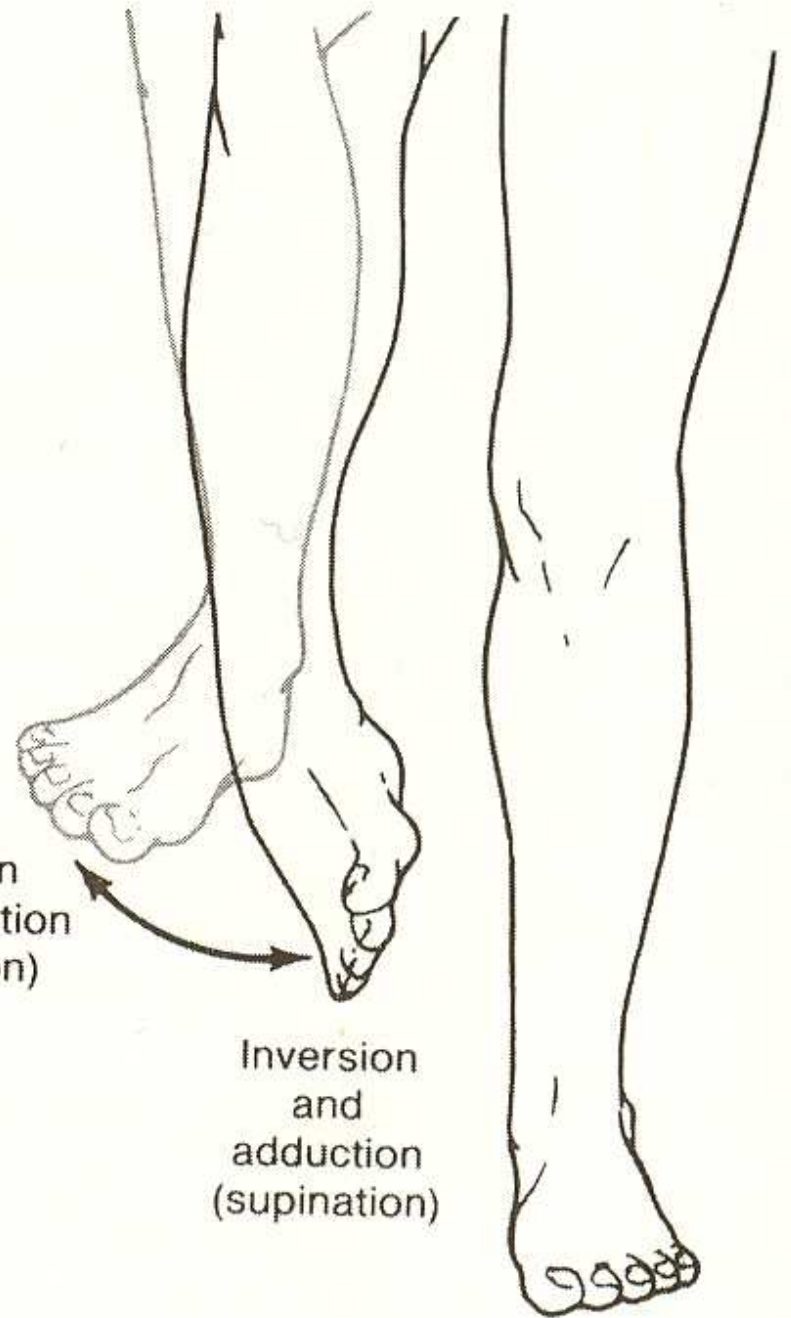

Inversion  
and  
adduction  
(supination)

b.





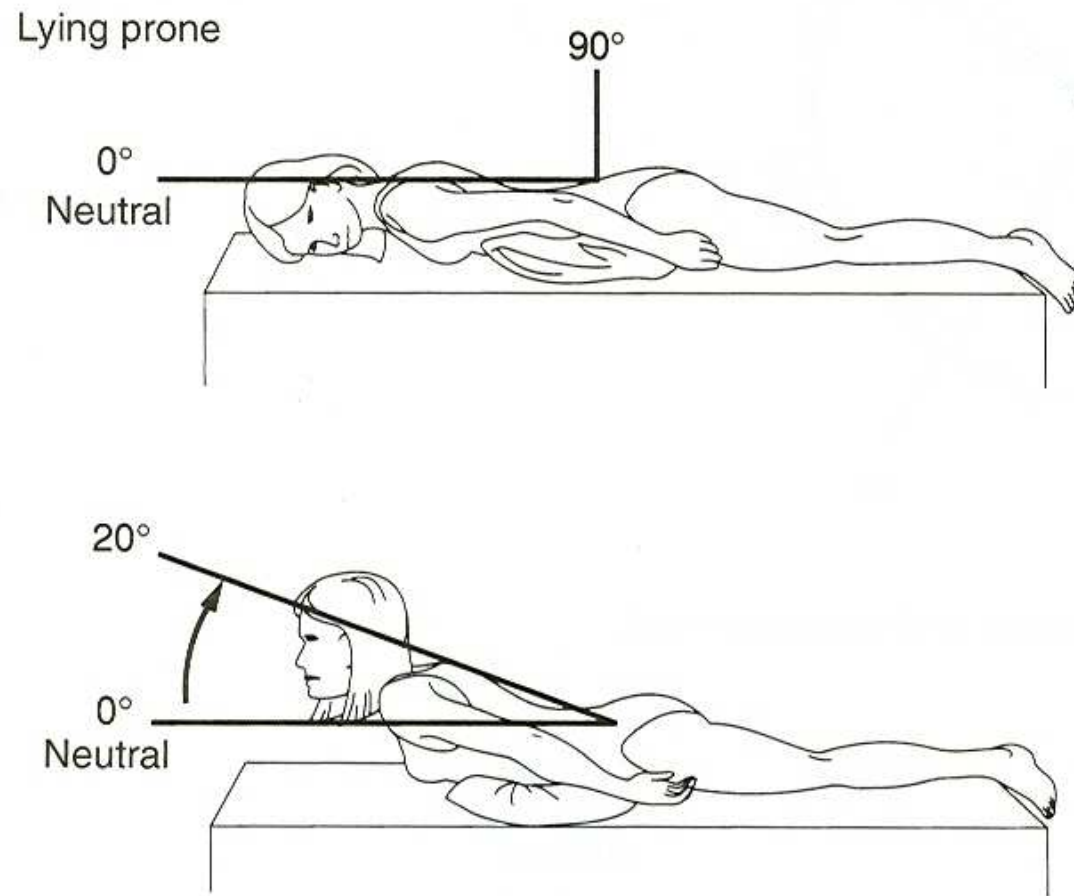

a.



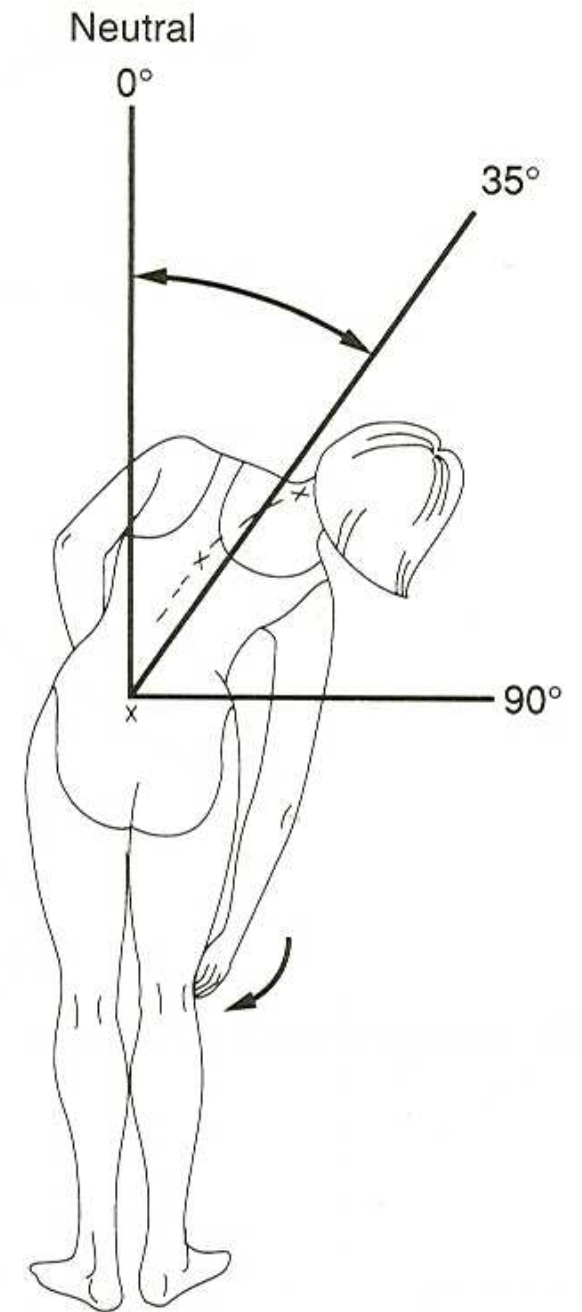

b.

**Figure C.11** Range of motion in the thoracic and lumbar spine: (a) hyperextension; (b) lateral flexion.