# Pohled na fossa pterygopalatina z boku

Fissura orbitalis inferior Foramen sphenopalatinum



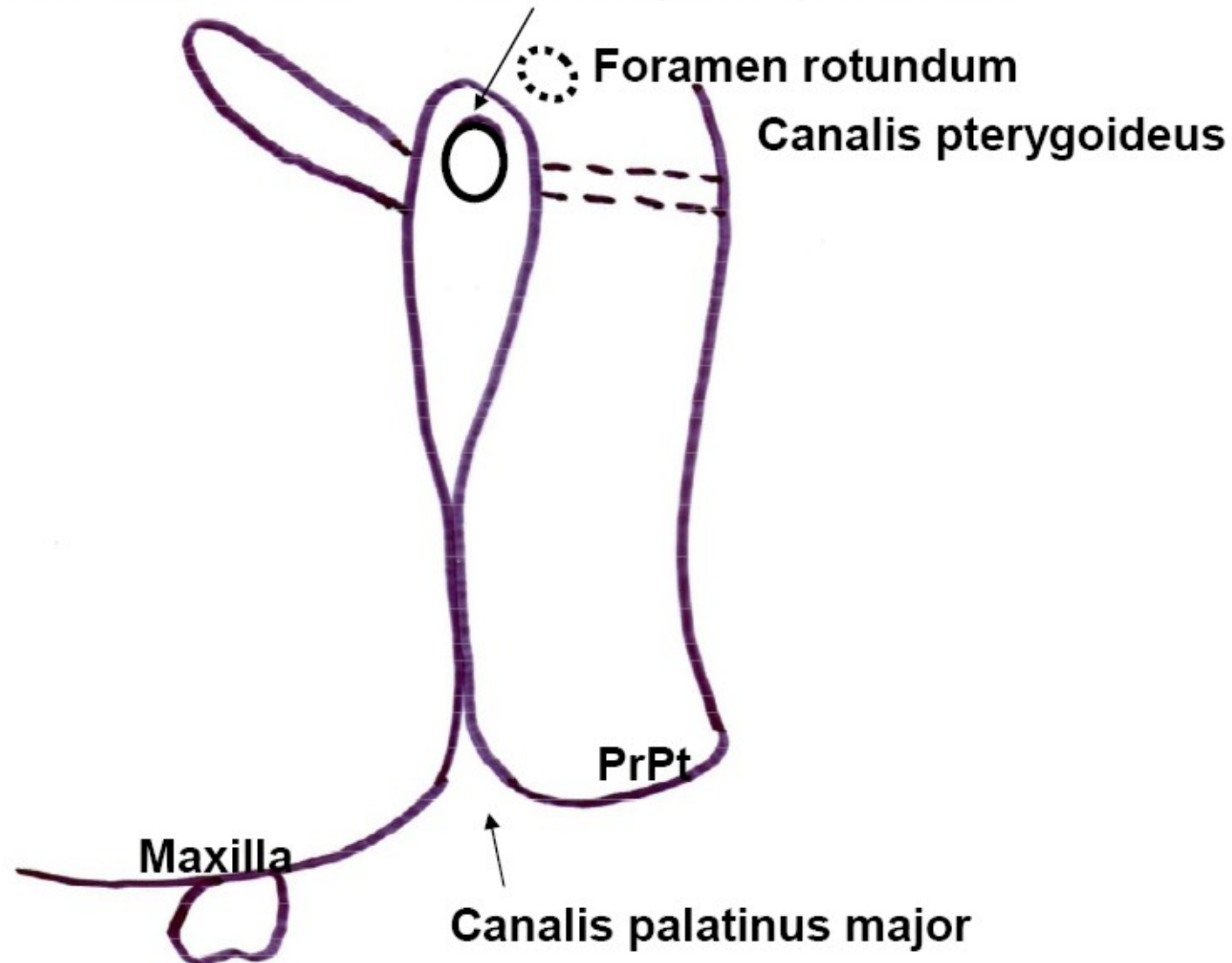

# Fossa pterygopalatina průchody větví a. maxillaris

