

FEMALE GENITAL ORGANS

Internal female genital organs:

Ovarium

Tuba uterina (Fallopian tube)

Uterus

Vagina

External female genital organs:

Mons pubis

Labia majora pudendi

Labia minora pudendi

Clitoris

Glandulae vestibulares majores

Glandulae vestibulares minores

Bulbi vestibuli

Ductus Mülleri, plica genitalis

Torus genitalis



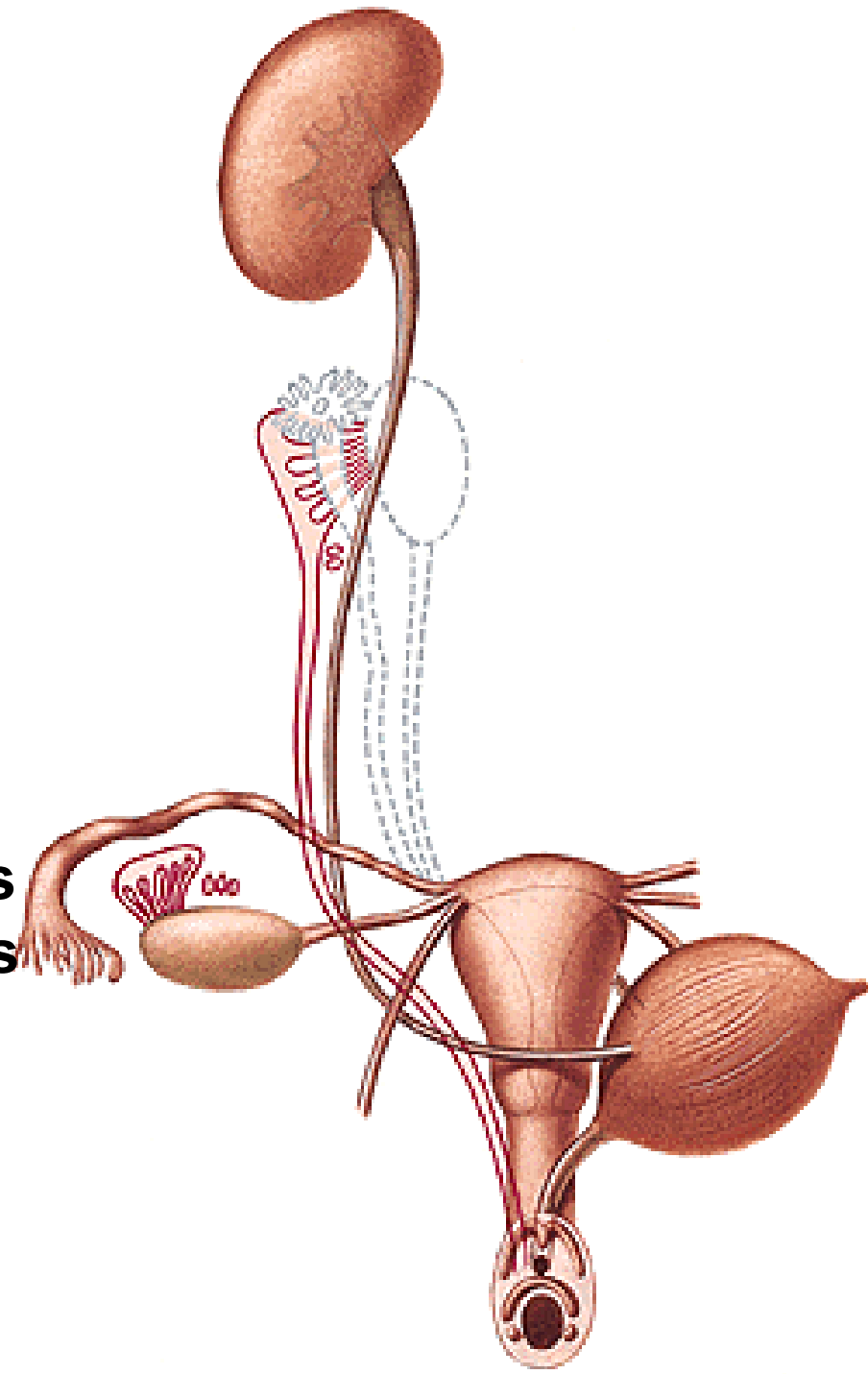

OVARIUM

Extremitas tubaria et uterina

Lig. suspensorium ovarii

Lig. ovarii proprium

Facies medialis et lateralis

Margo liber et mesovaricus

Hilum ovarii

Mesovarium – lig. latum uteri

Parametrium



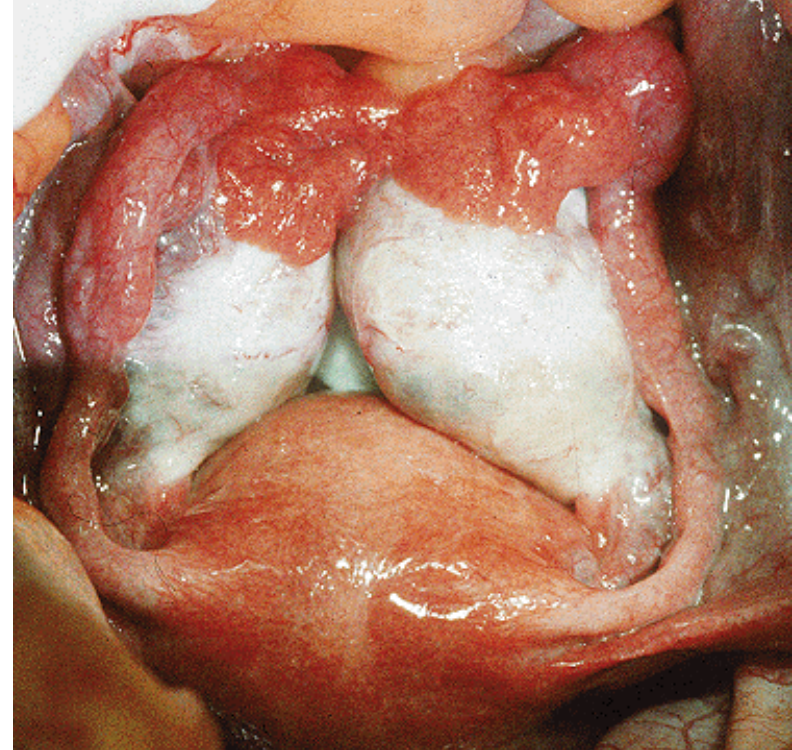

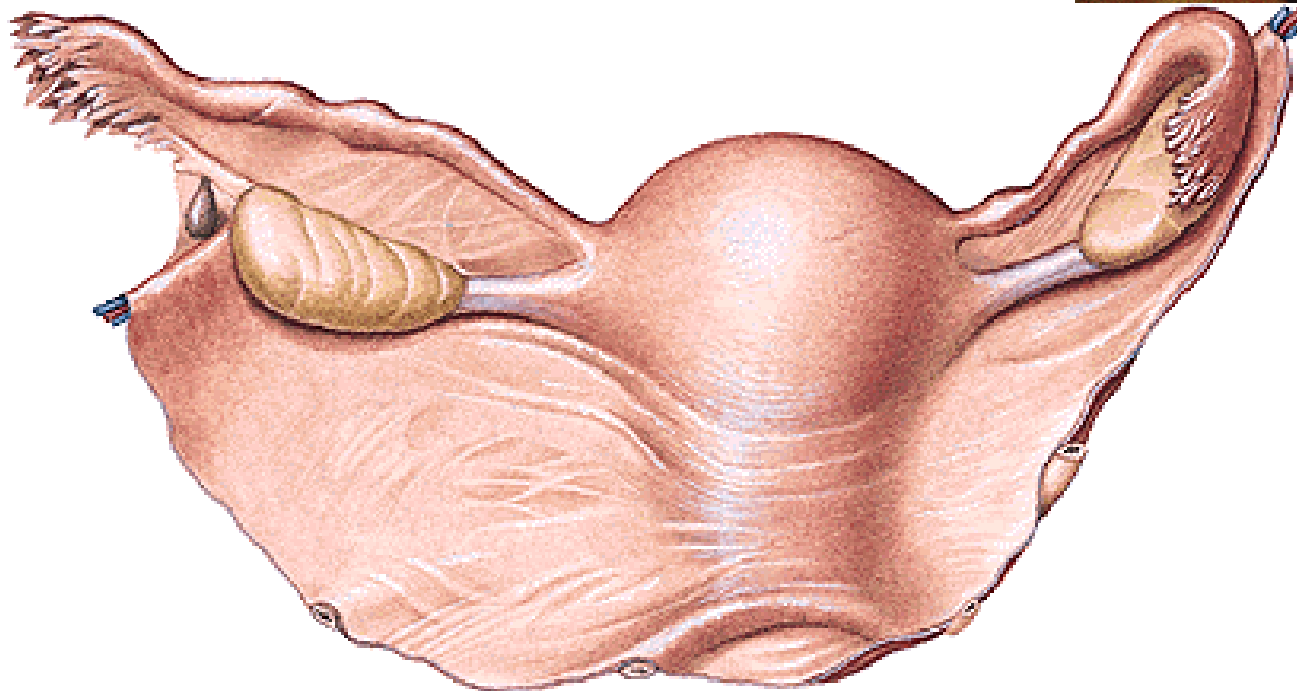

Tunica albuginea
Cortex ovarii
- folliculi ovarii
- corpora lutea
Medulla ovarii

Epoophoron
Apendix vesiculosa epoophori
Paroophoron
Gartner's canal



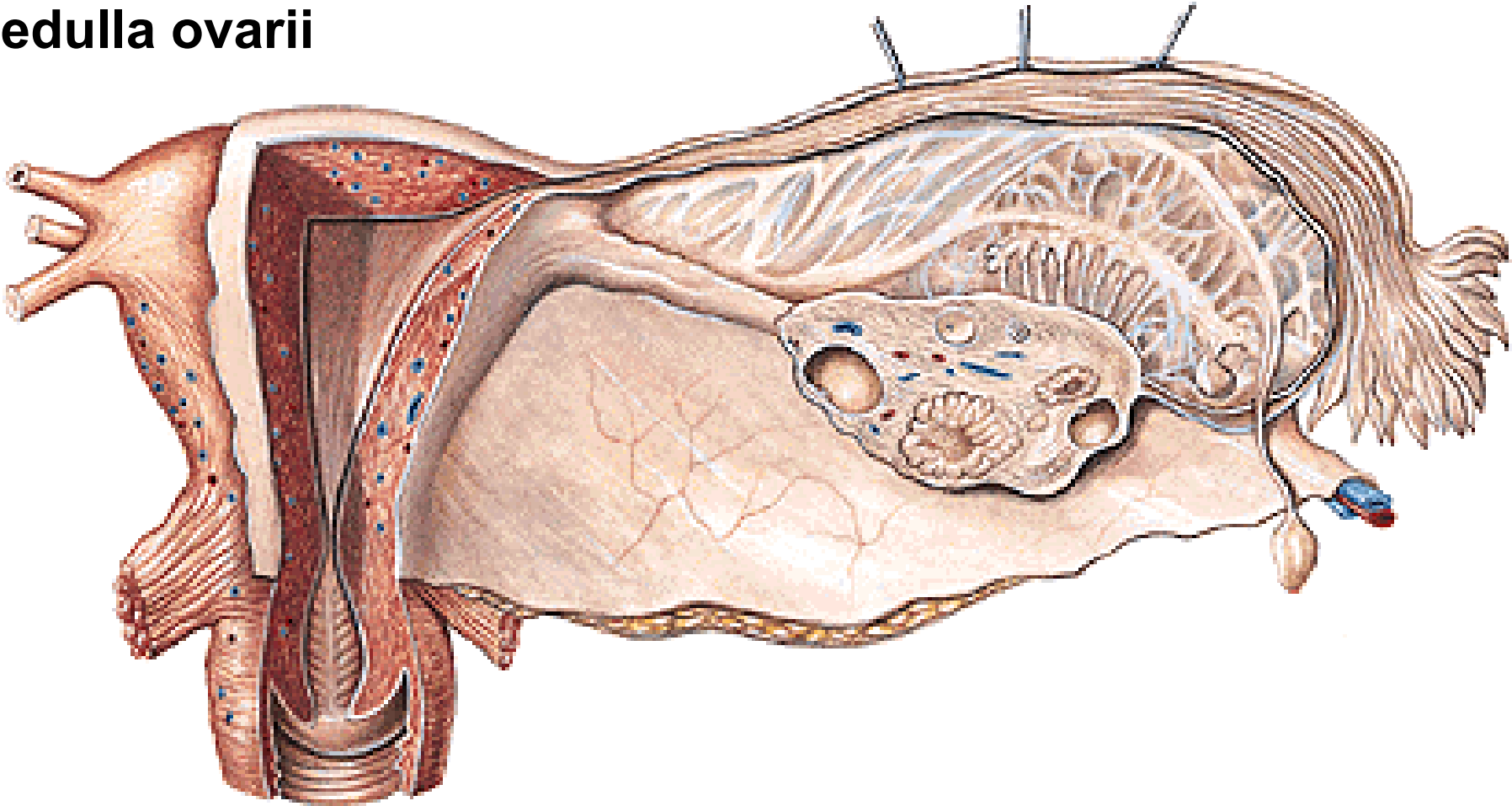

Folliculi ovarici primarii

Folliculus ovaricus vesiculosus (Graaf)

- Ovum
- Antrum folliculi
- Liquor folliculi
- Membrana granulosa
- Cumulus oophorus

Ovulation

Corpus luteum menstruationis

Corpus luteum graviditatis

Corpus albicans

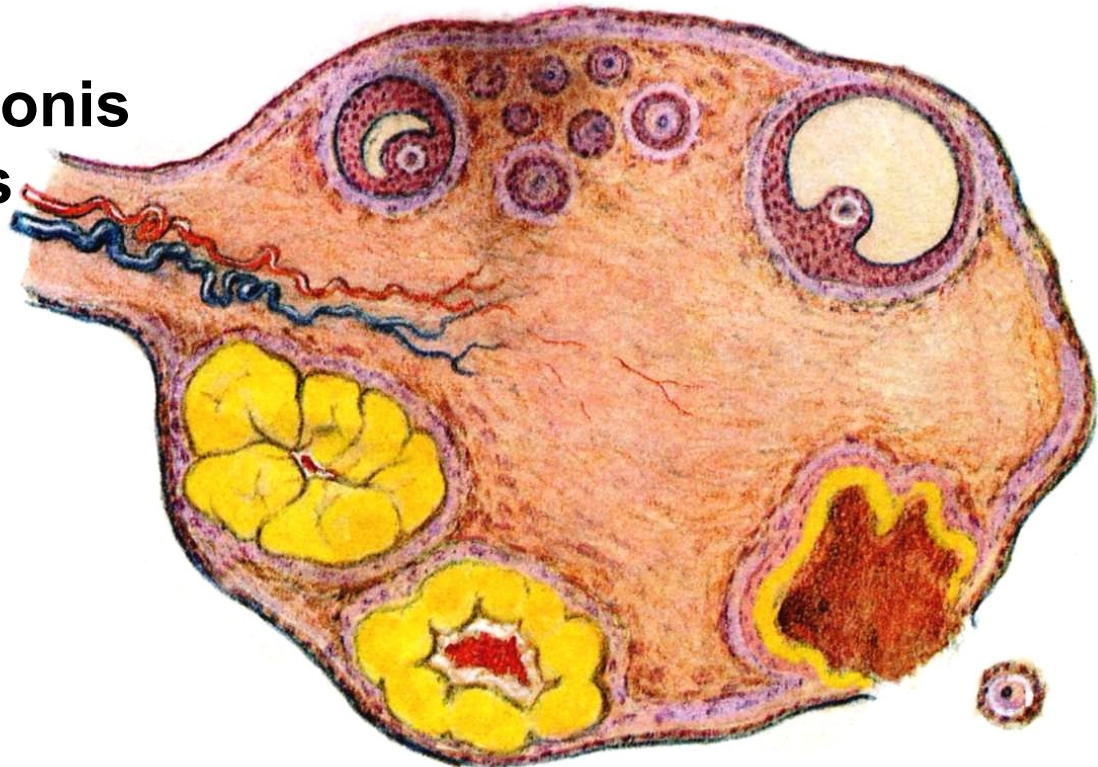

Plica genitalis – gubernaculum

Nullipara – fossa ovarica

Multipara – fossa of Claudius





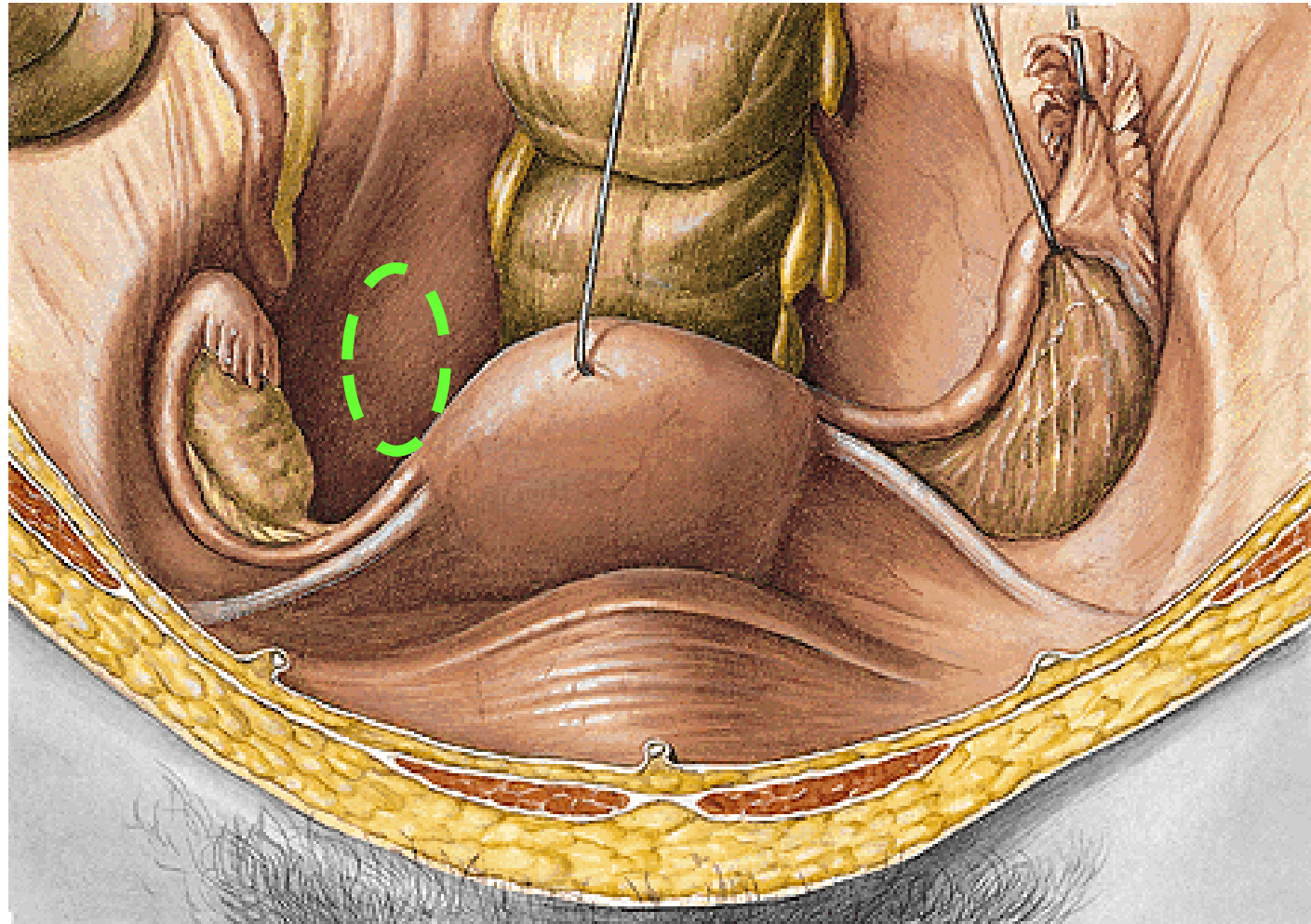

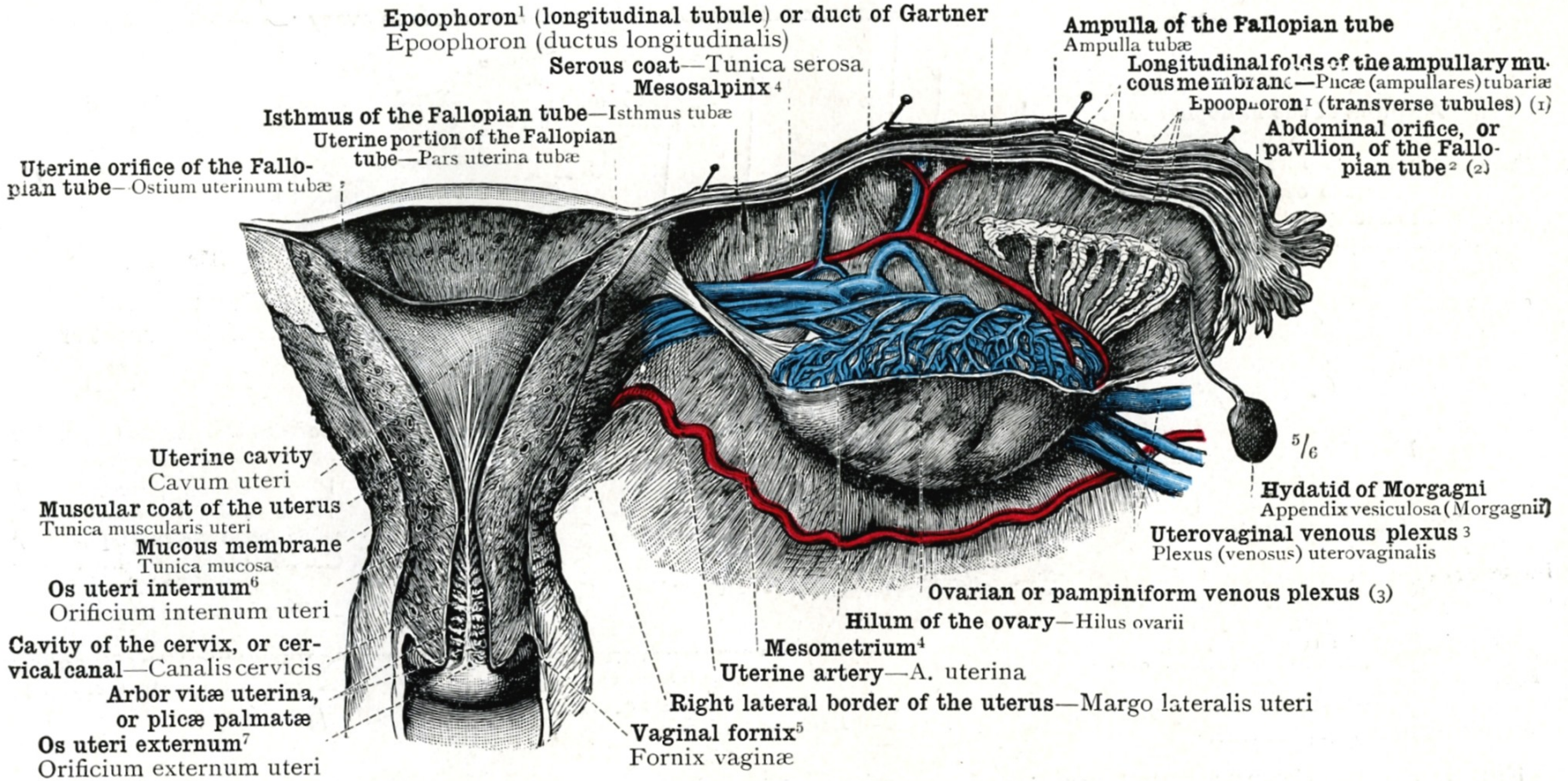

(1) Epoophoron (ductuli transversi) (2) Ostium abdominale tubæ (3) Plexus (venosus) ovaricus

TUBA UTERINA (FALLOPIAN TUBE)

Infundibulum

Ostium abdominale

Fimbriae

Fimbria ovarica



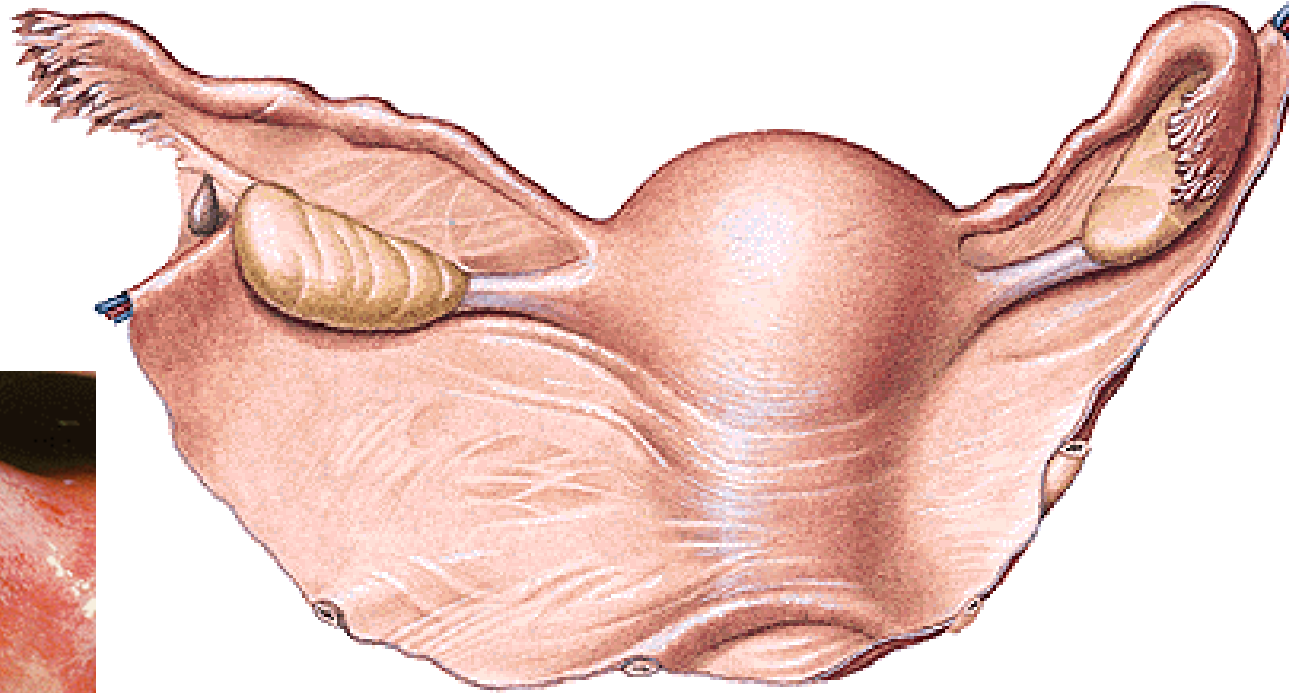

Ampulla

Isthmus

Pars uterina – ostium uterinum

Mesosalpinx

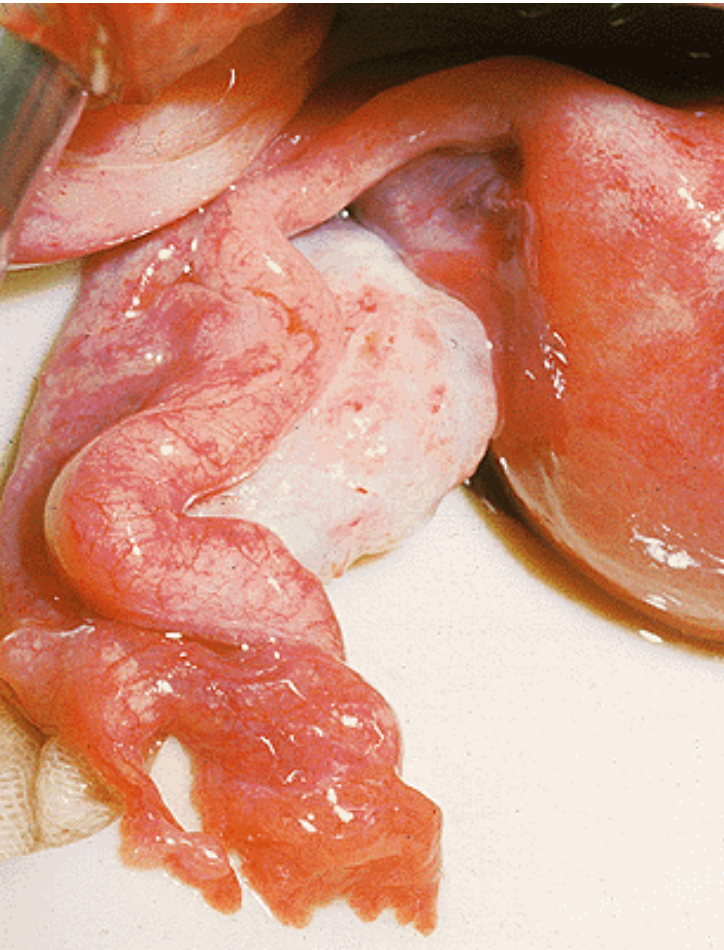

OSTIUM ABDOMINALE TUBAE UTERINAE

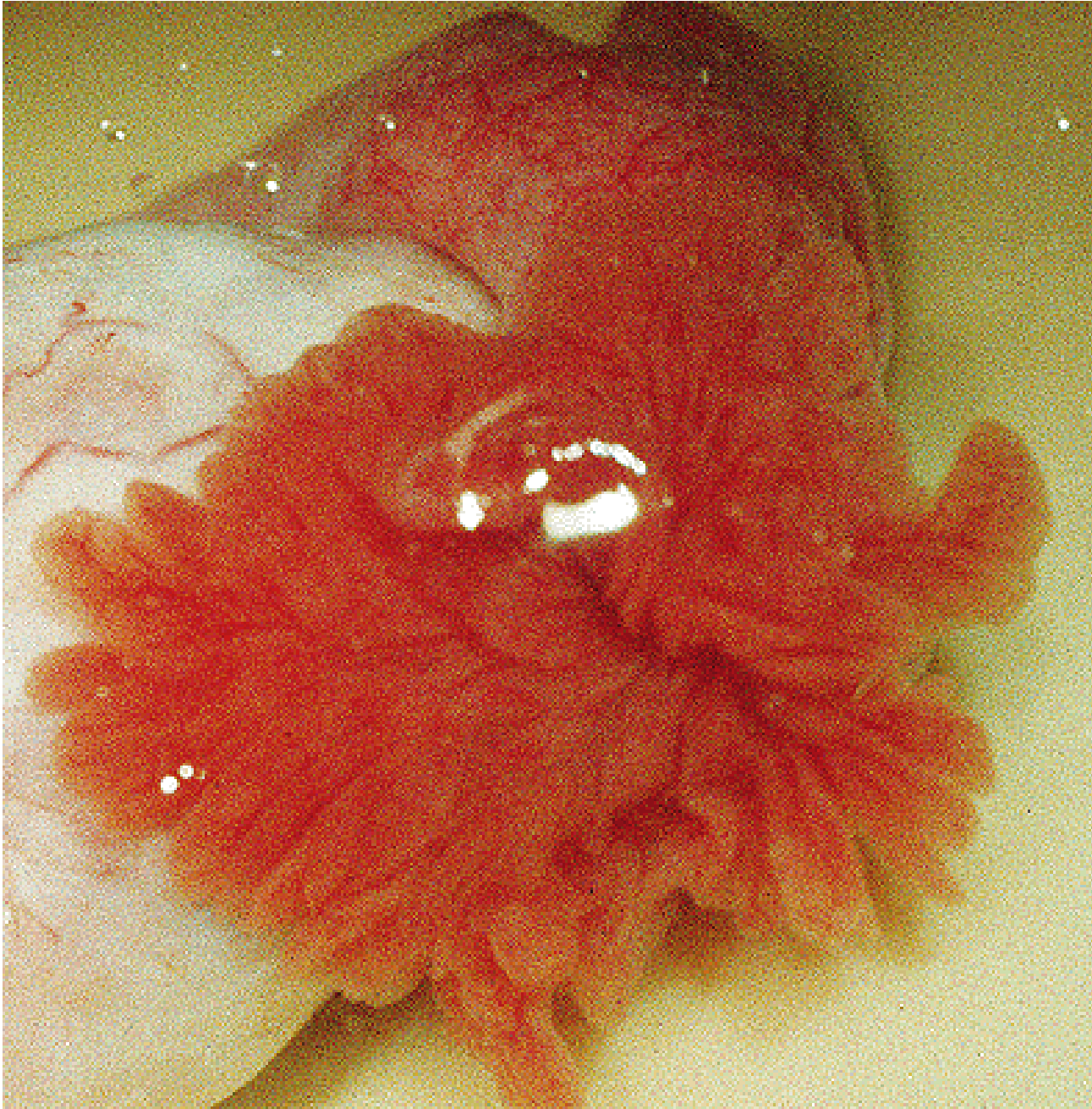

Plicae tubariae

Ectopic tubal pregnancy



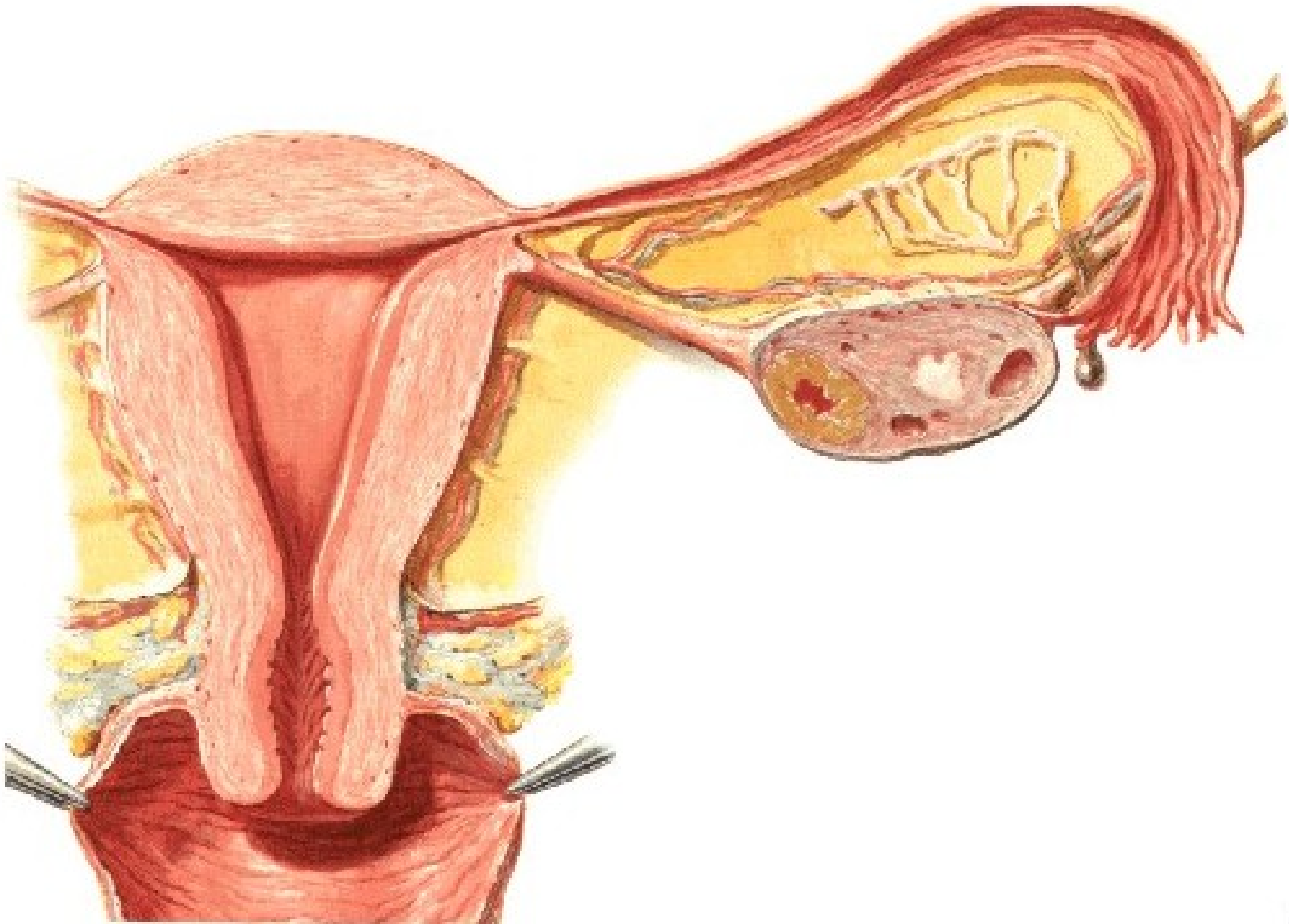

HYSTEOSALPINGOGRAPHY



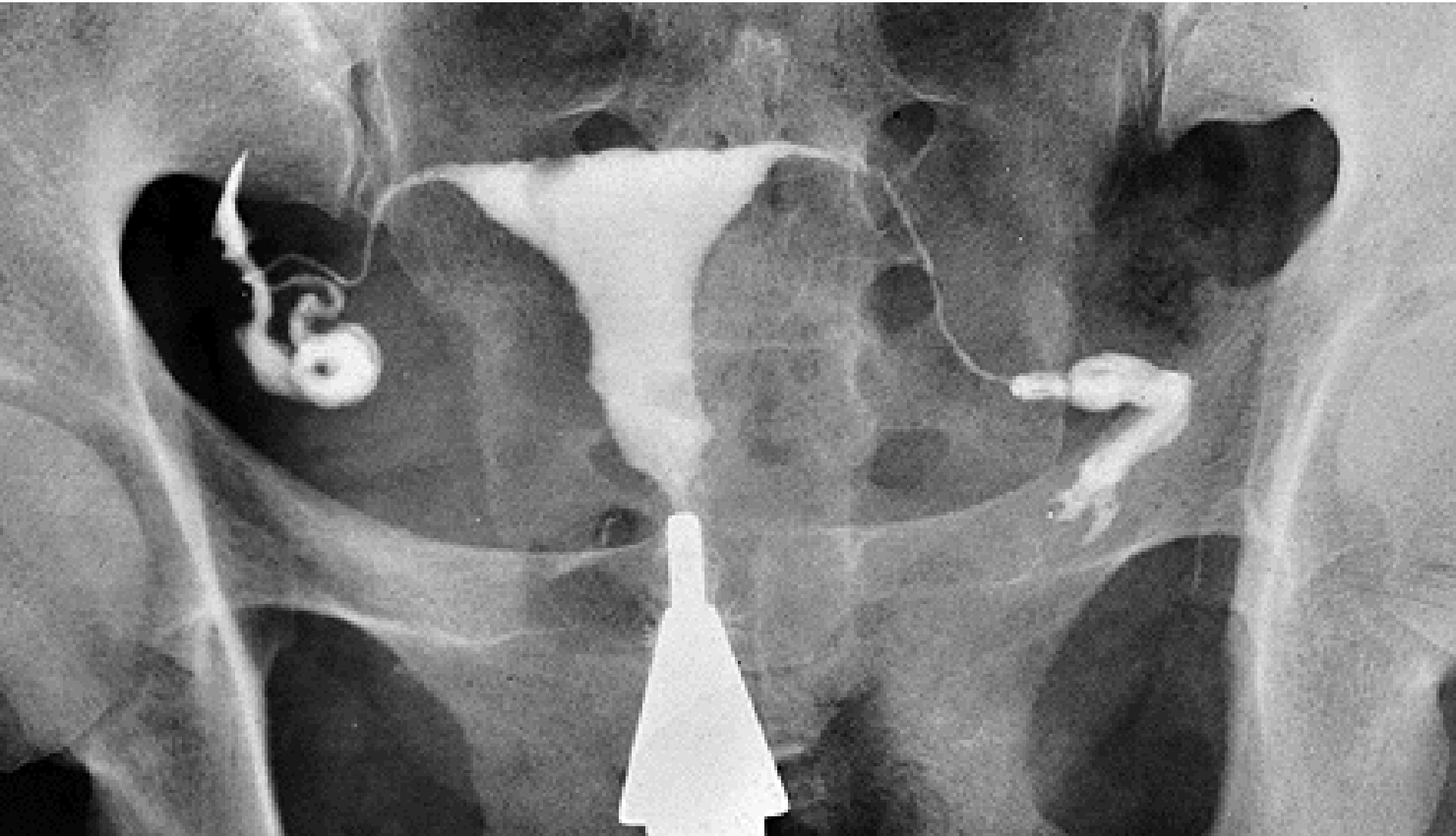

UTERUS (HYSTERA, METRA)

Corpus

Isthmus

Cervix - portio vaginalis
- portio supravaginalis

Fundus

Facies vesicalis

Facies intestinalis

Cornu dextrum et sinistrum

Margo dexter et sinister

Cavum uteri

Canalis isthmi

Canalis cervicis

Plicae palmatae

Ostium internum canalis
cervicis



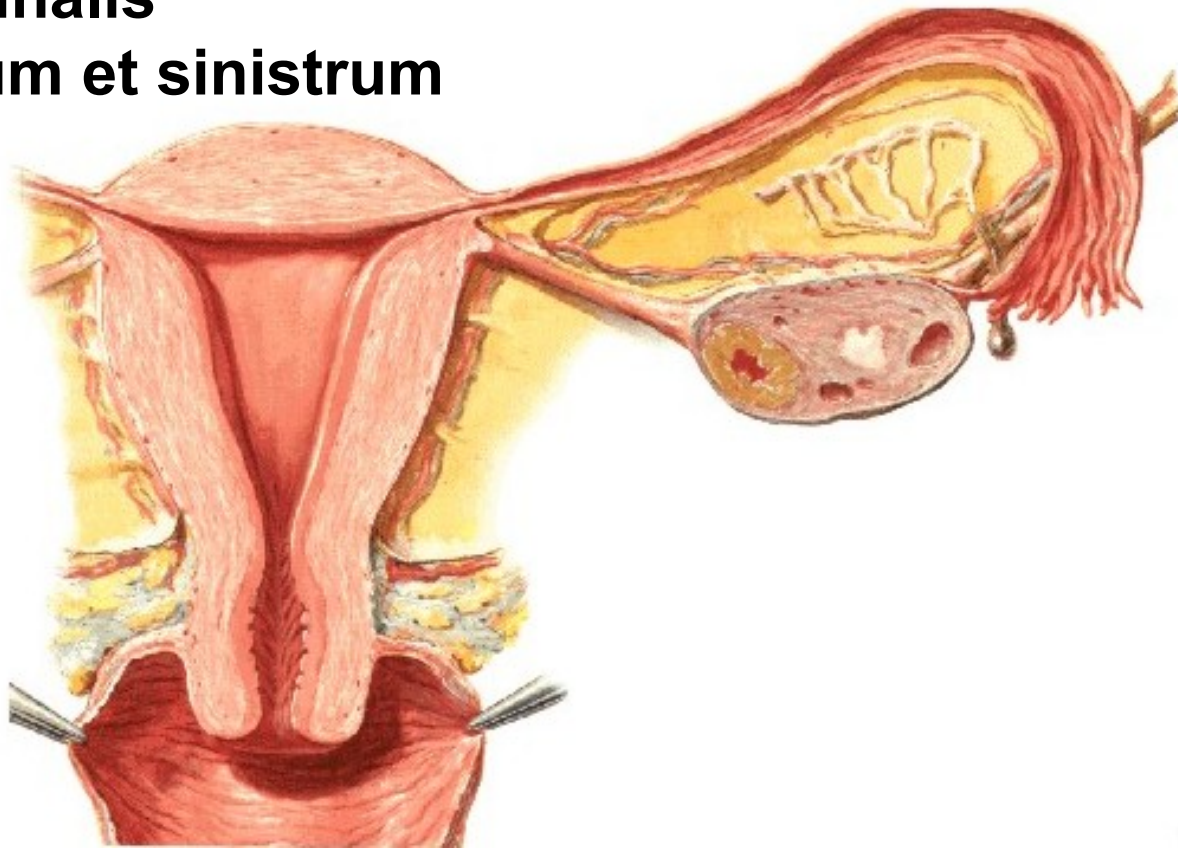

OSTIUM UTERI EXTERNUM

NULLIPARA



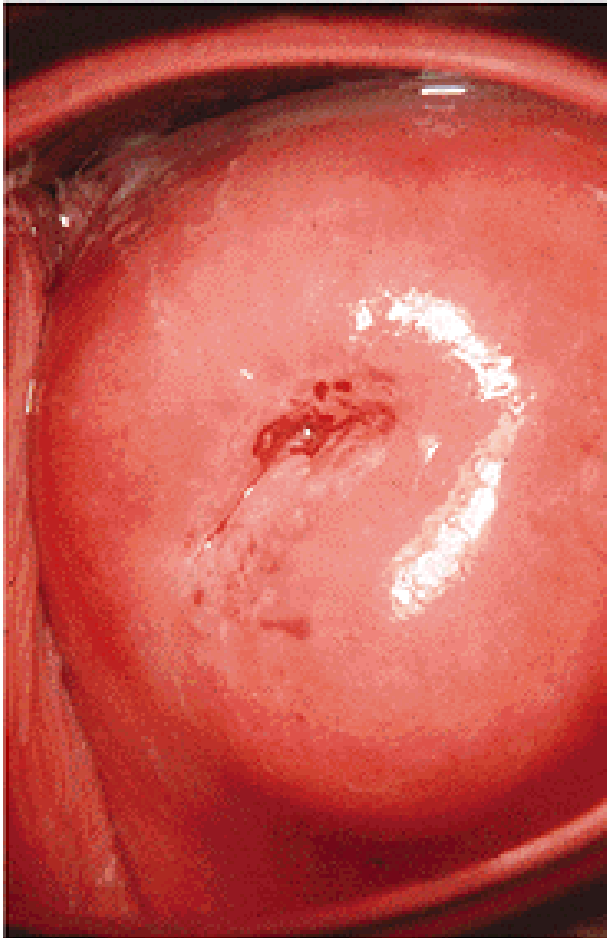

MULTIPARA



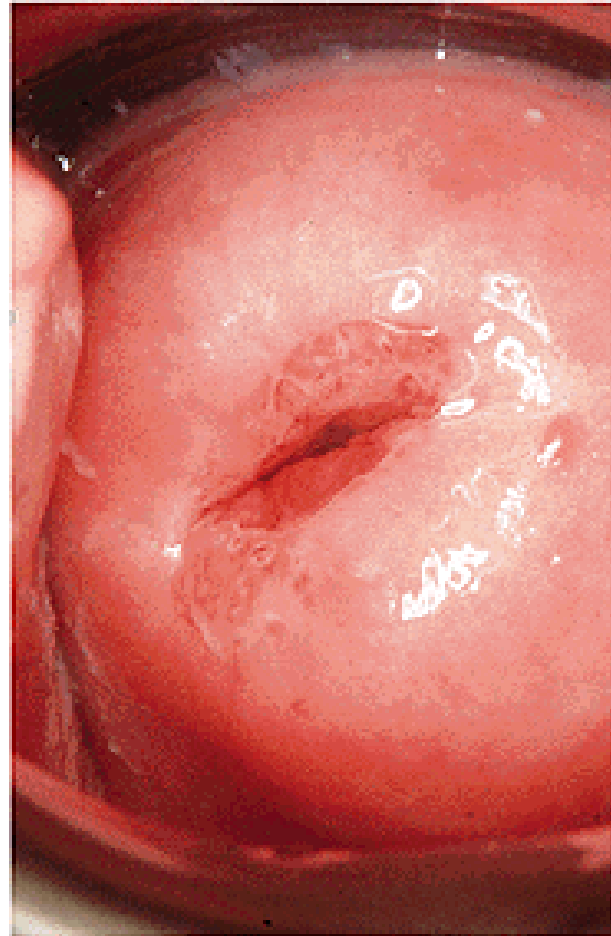

Endometrium - zona basalis
- zona functionalis

Glandulae uterinae

Glandulae cervicales

Myometrium

Perimetrium



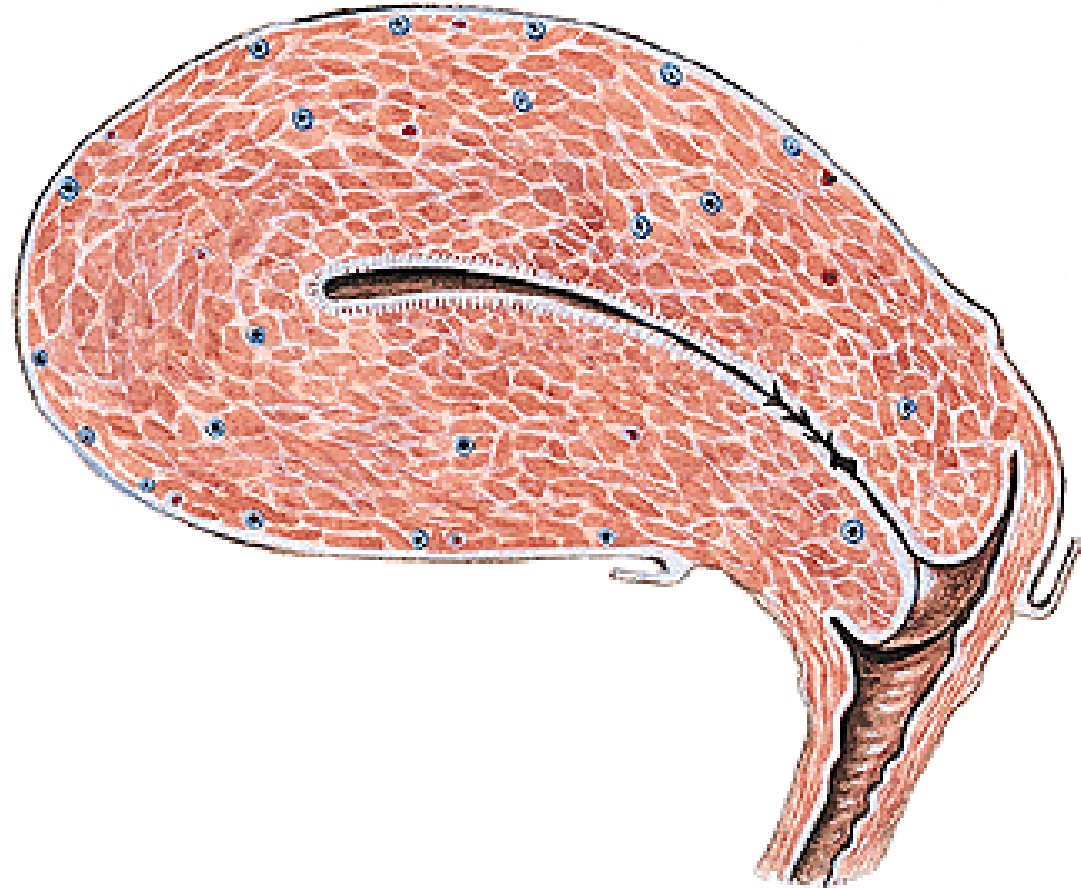

Excavatio vesicouterina
Excavatio rectouterina (Douglas)



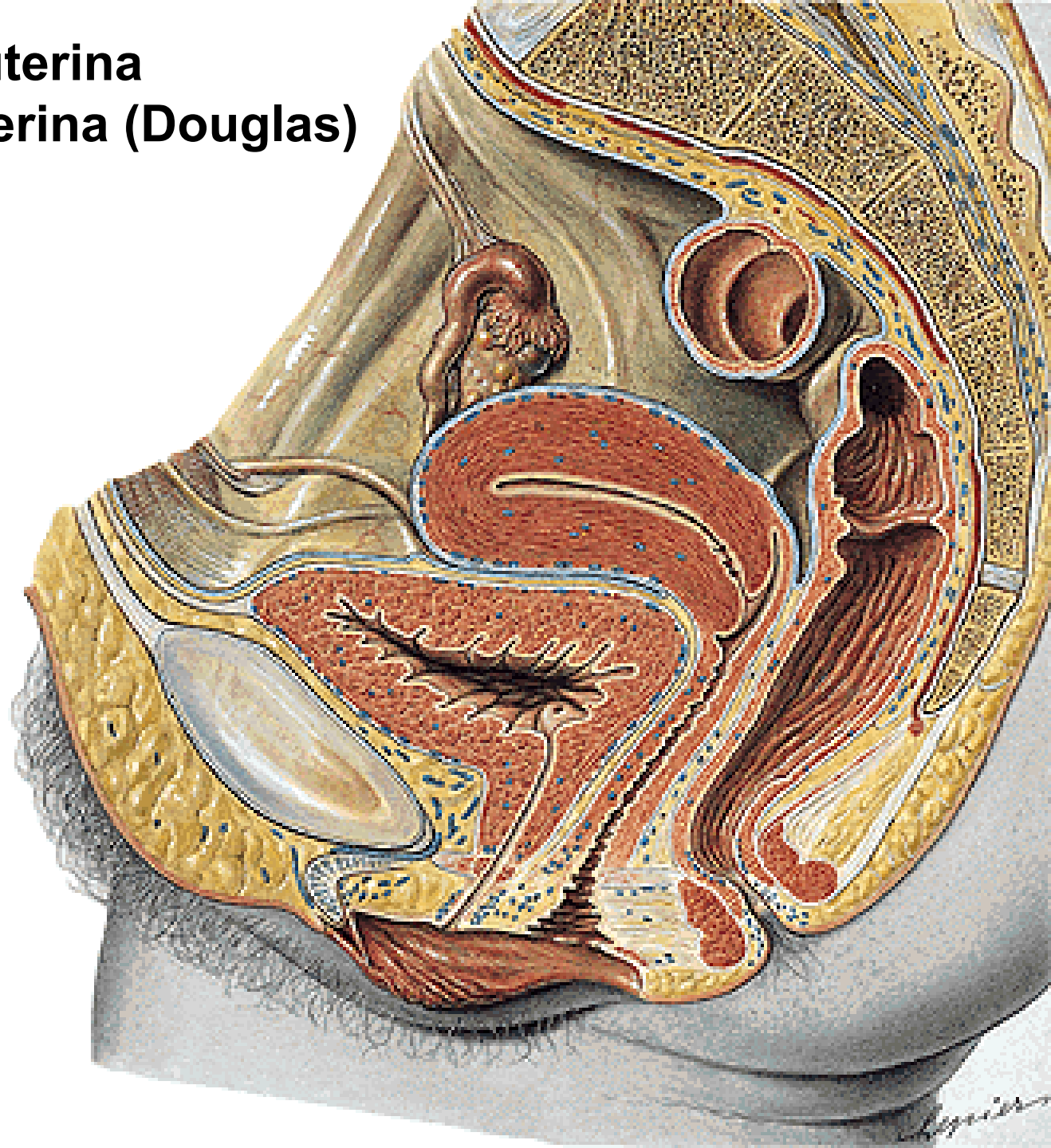

Excavatio rectovesicalis



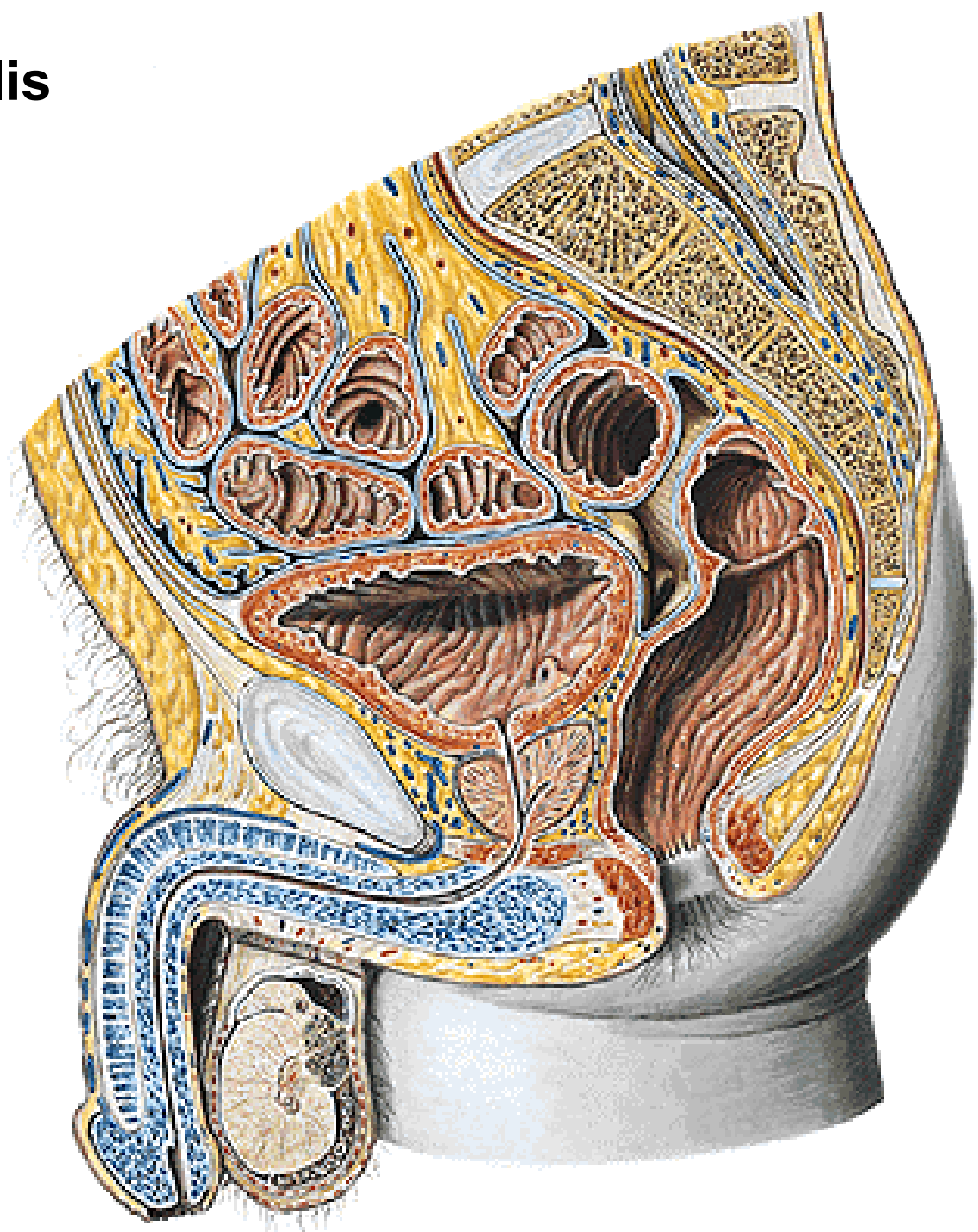

Menarche
Menopause (climacterium)

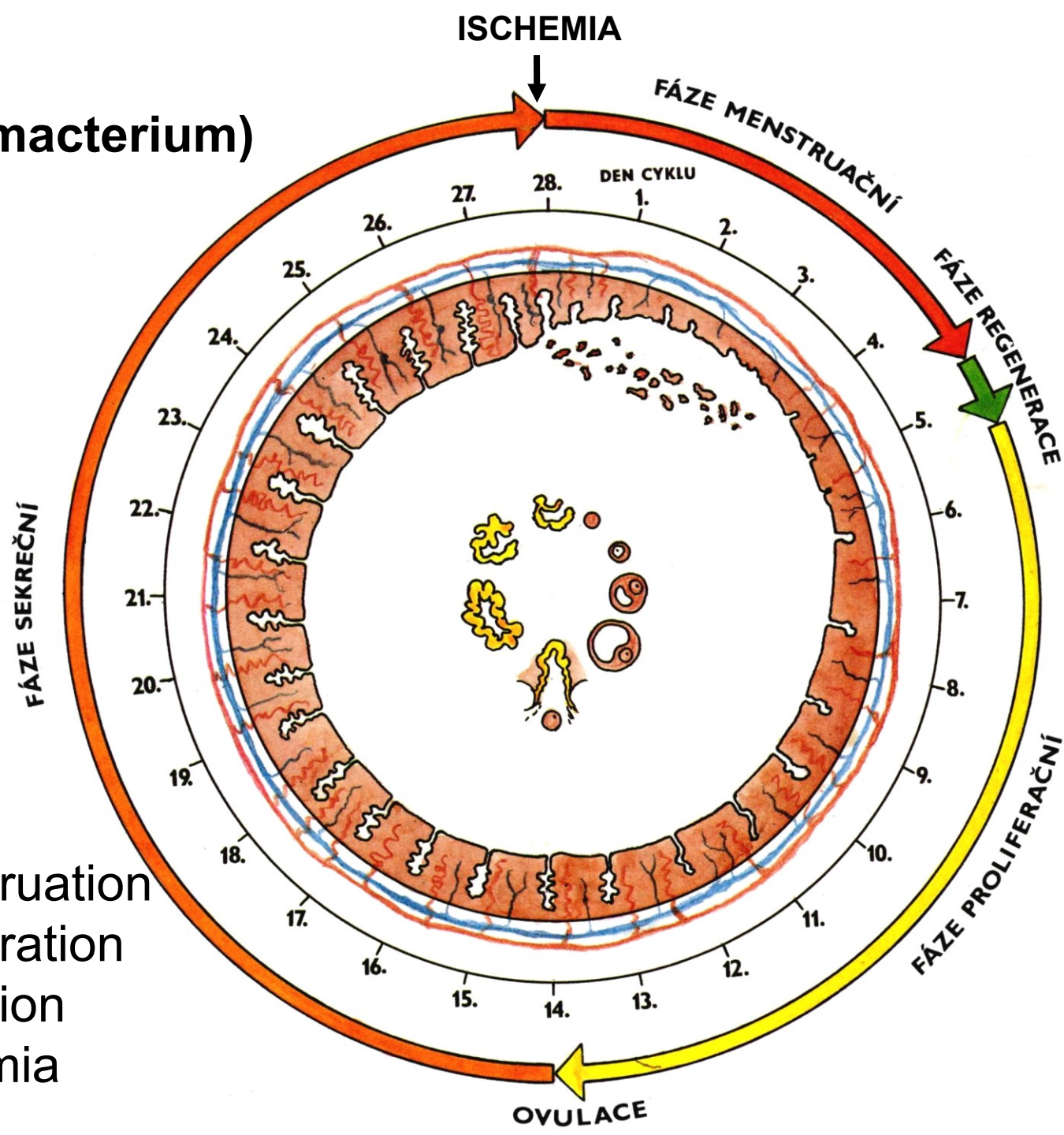

Menstrual cycle:

1. Phase of menstruation
2. Phase of proliferation
3. Phase of secretion
4. Phase of ischemia

GRAVIDITAS





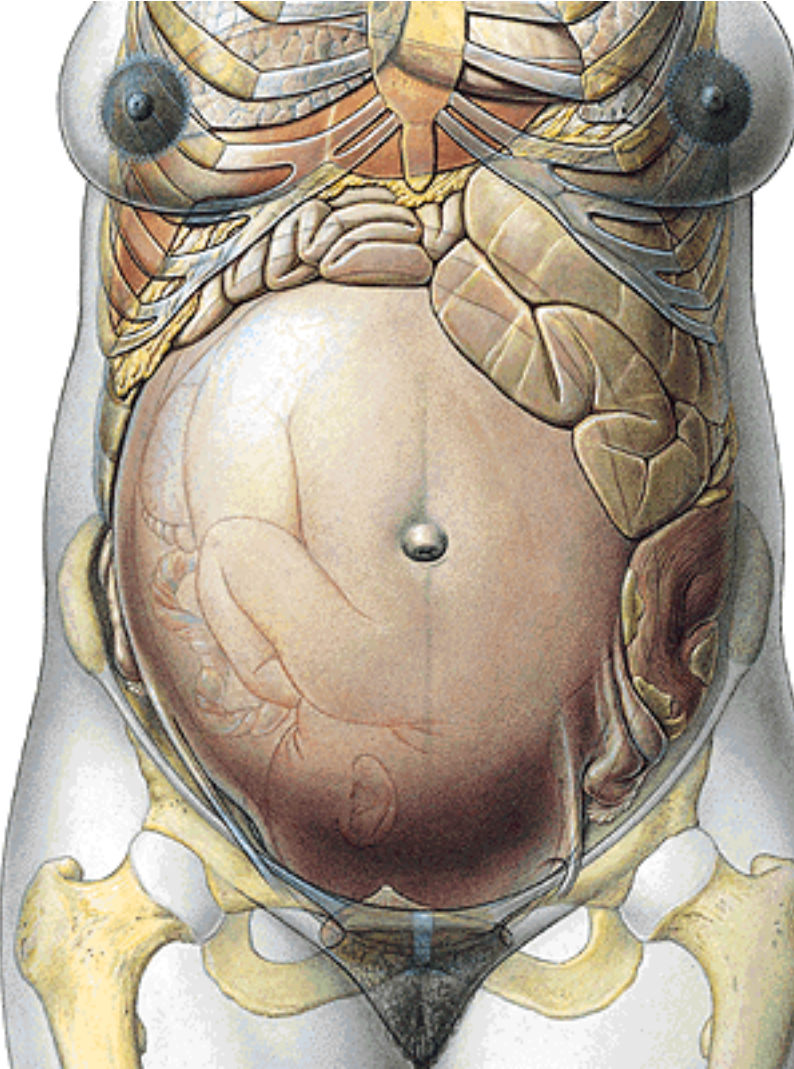

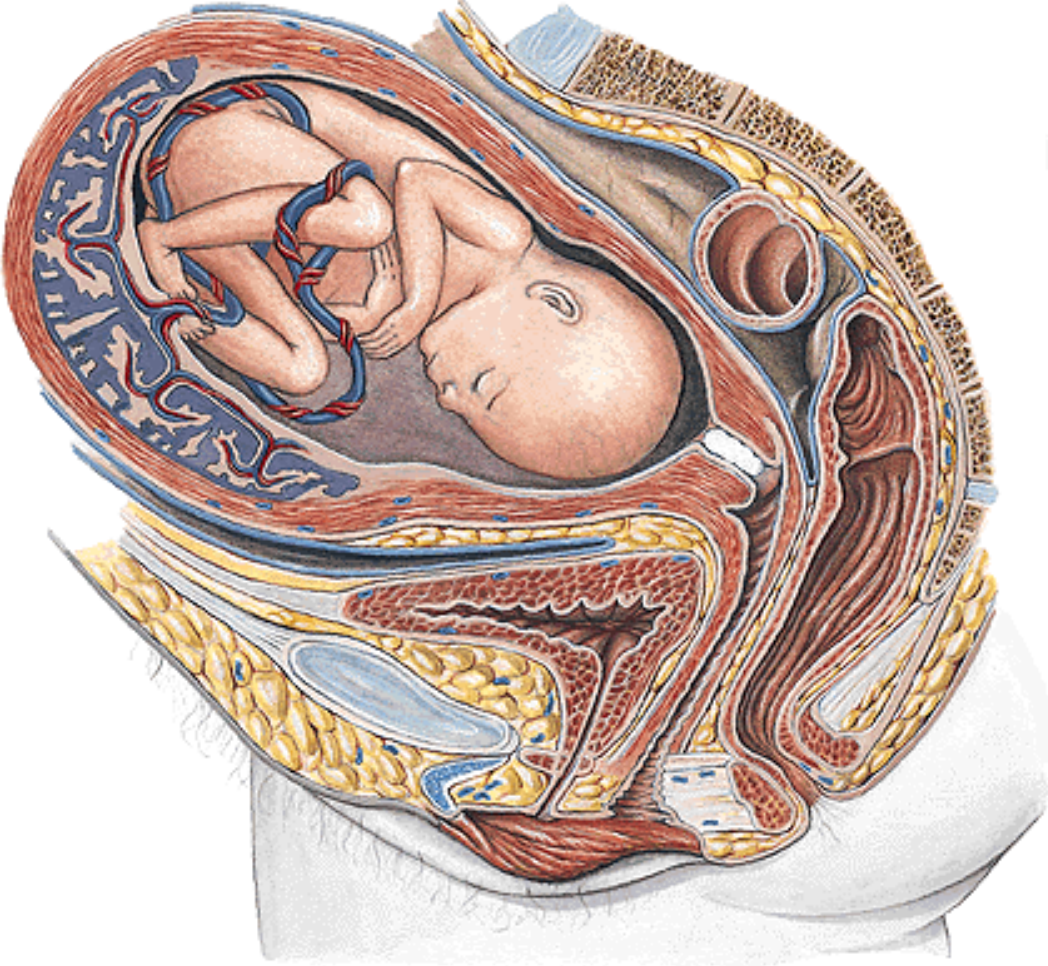

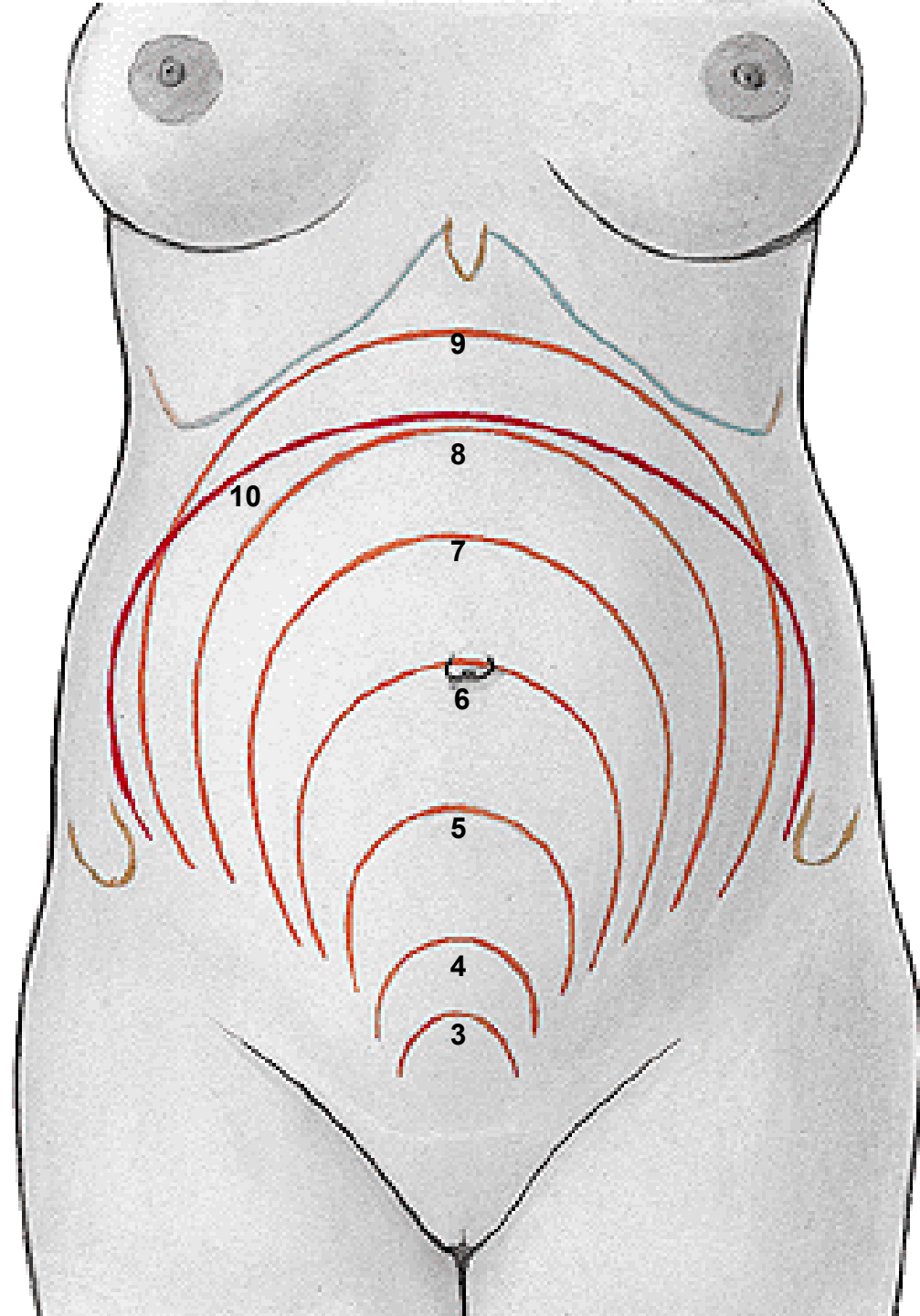

Anteversio Anteflexio



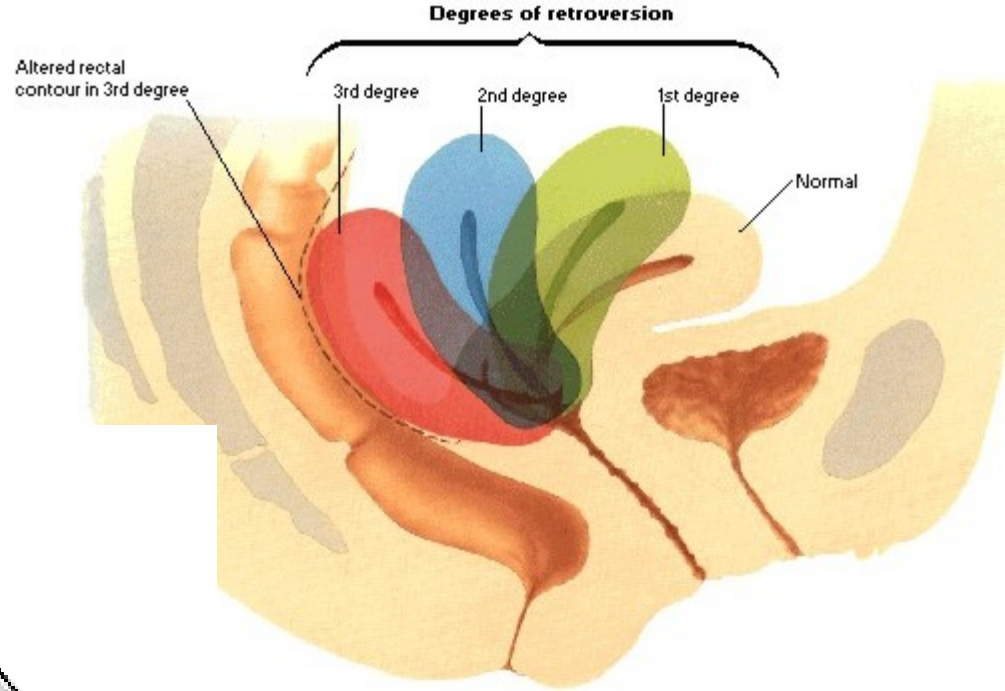

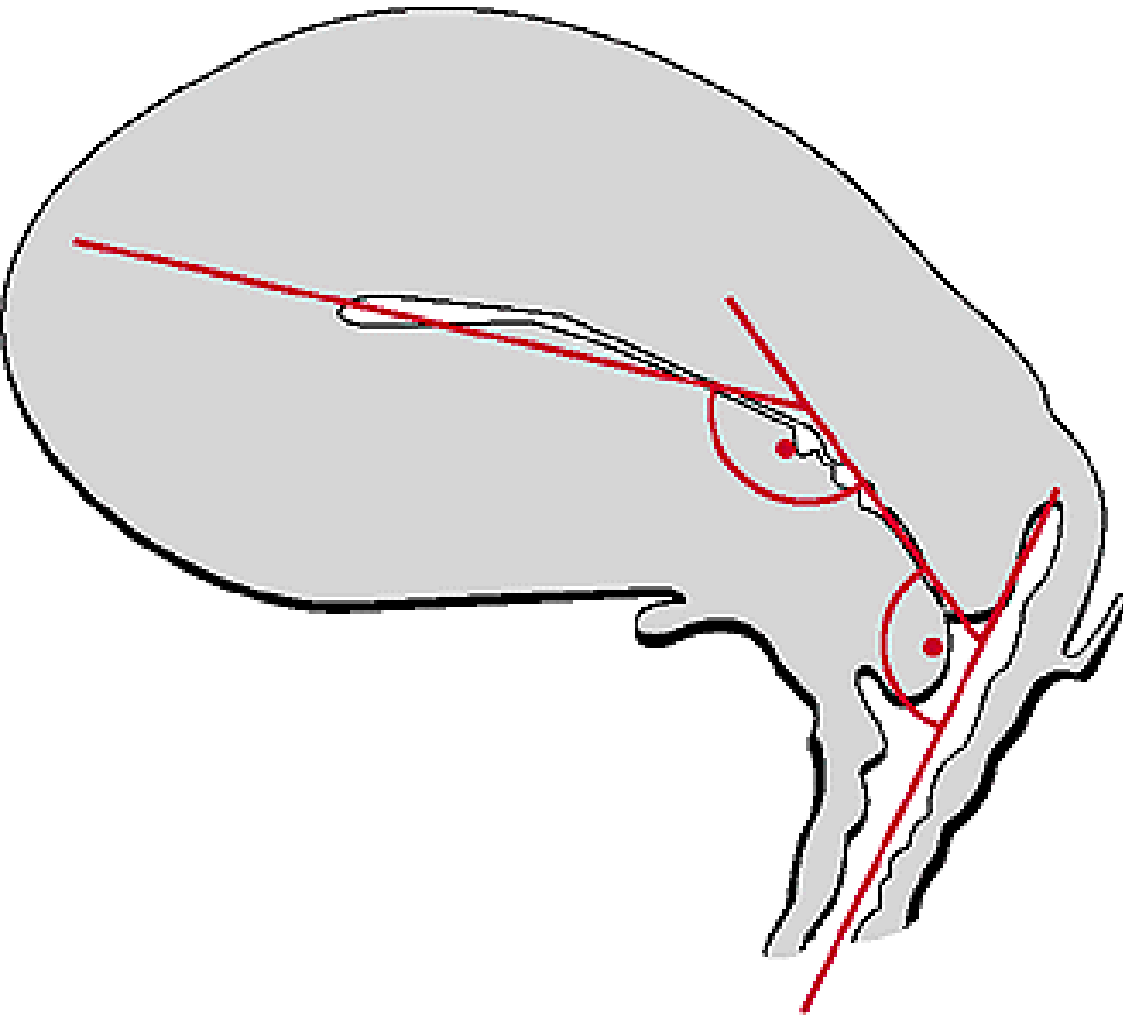

PARAMETRIUM

**Lig. sacrouterinum
(m. rectouterinus)**

Lig. cardinale uteri

Lig. vesicouterinum

Lig. pubovesicale



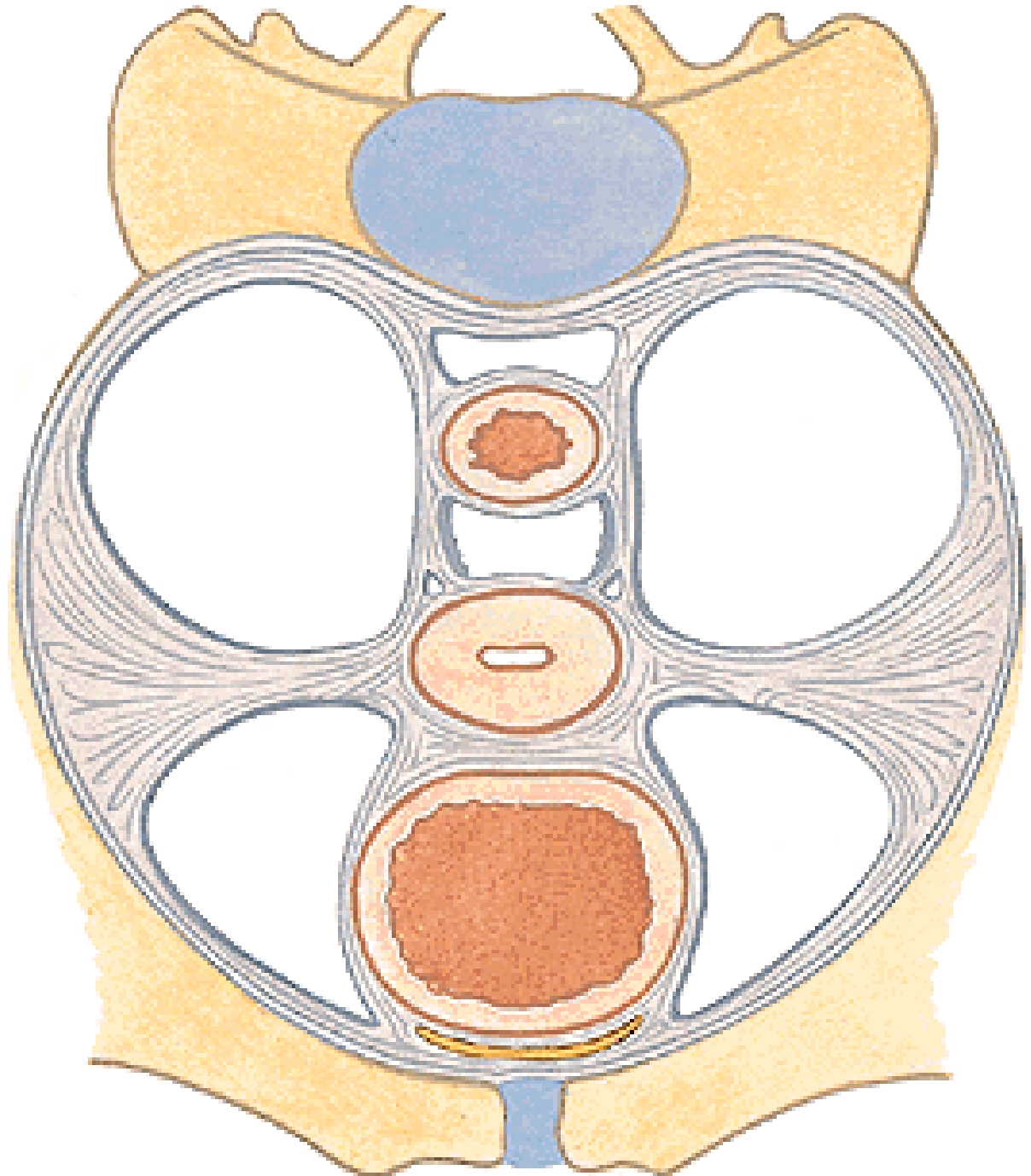

Plica sacrouterina
Lig. teres uteri



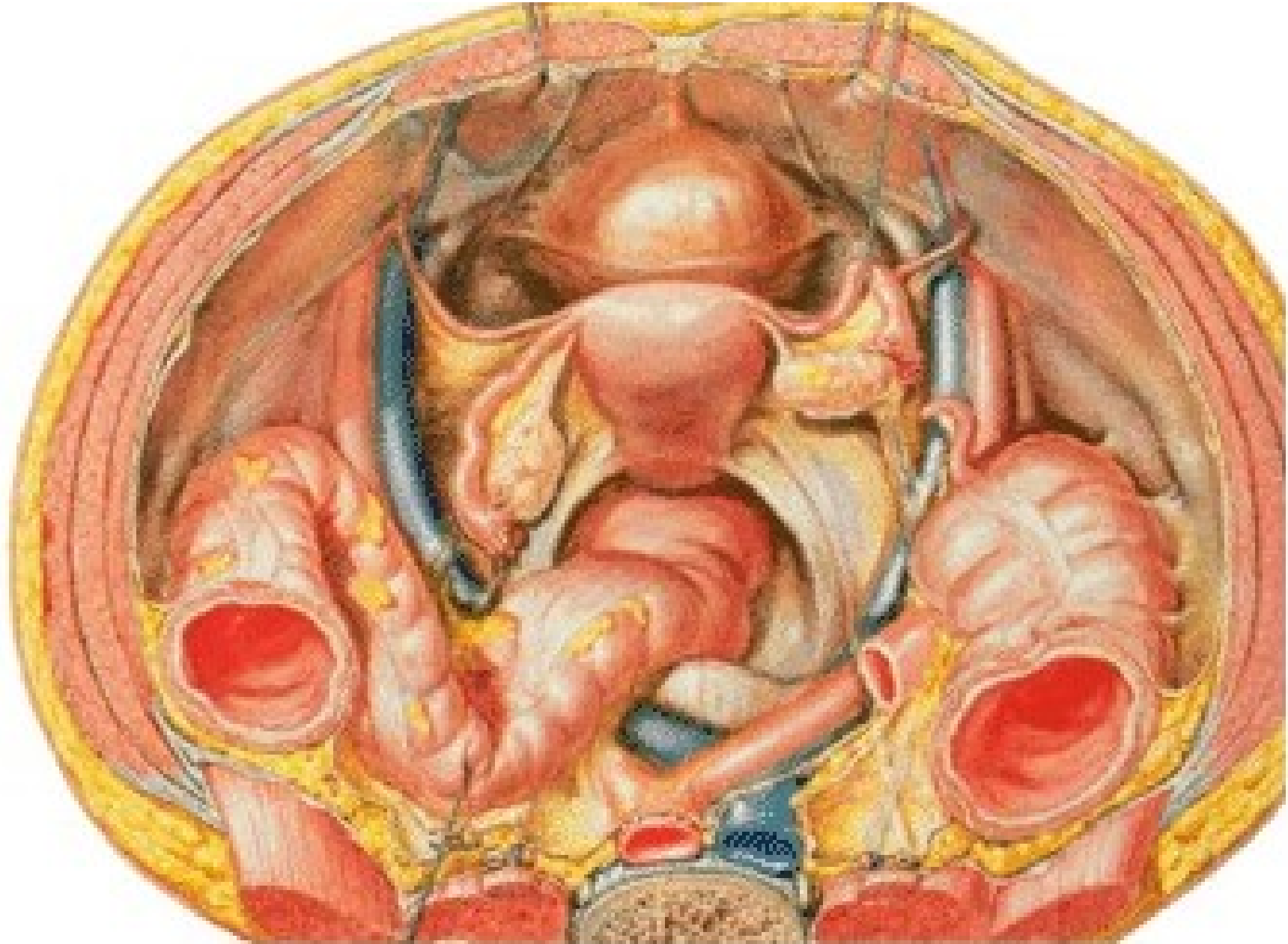

A. uterina x ureter

Plexus venosus uterovaginalis

Nll. lumbales, iliaci int., iliaci ext.

nodus lymph.uterinus (Bayer),

inguinales spf., sacrales

Plexus uterovaginalis



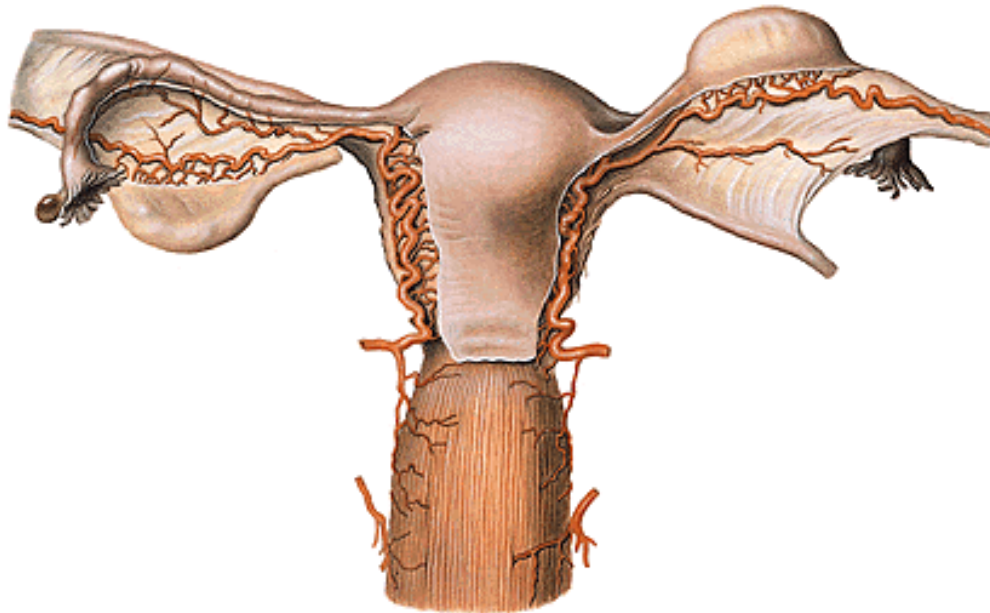

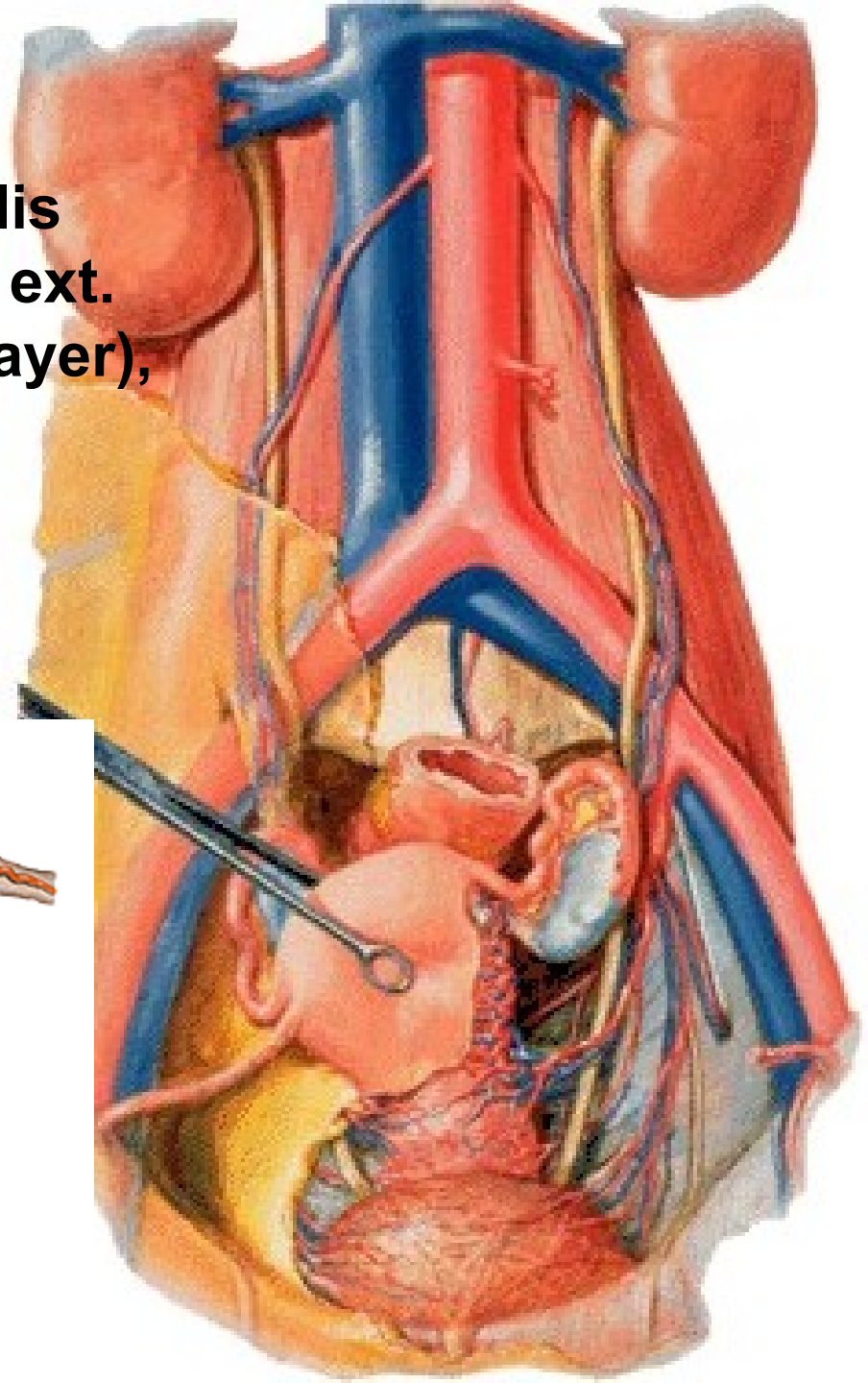

VAGINA (COLPOS)

Ostium vaginae

Vestibulum vaginae

Paries anterior

Paries posterior

Rugae vaginales

Columna rugarum ant.

et posterior

Fornix

Receptaculum seminis

Septum urethrovaginale

Crista urethralis





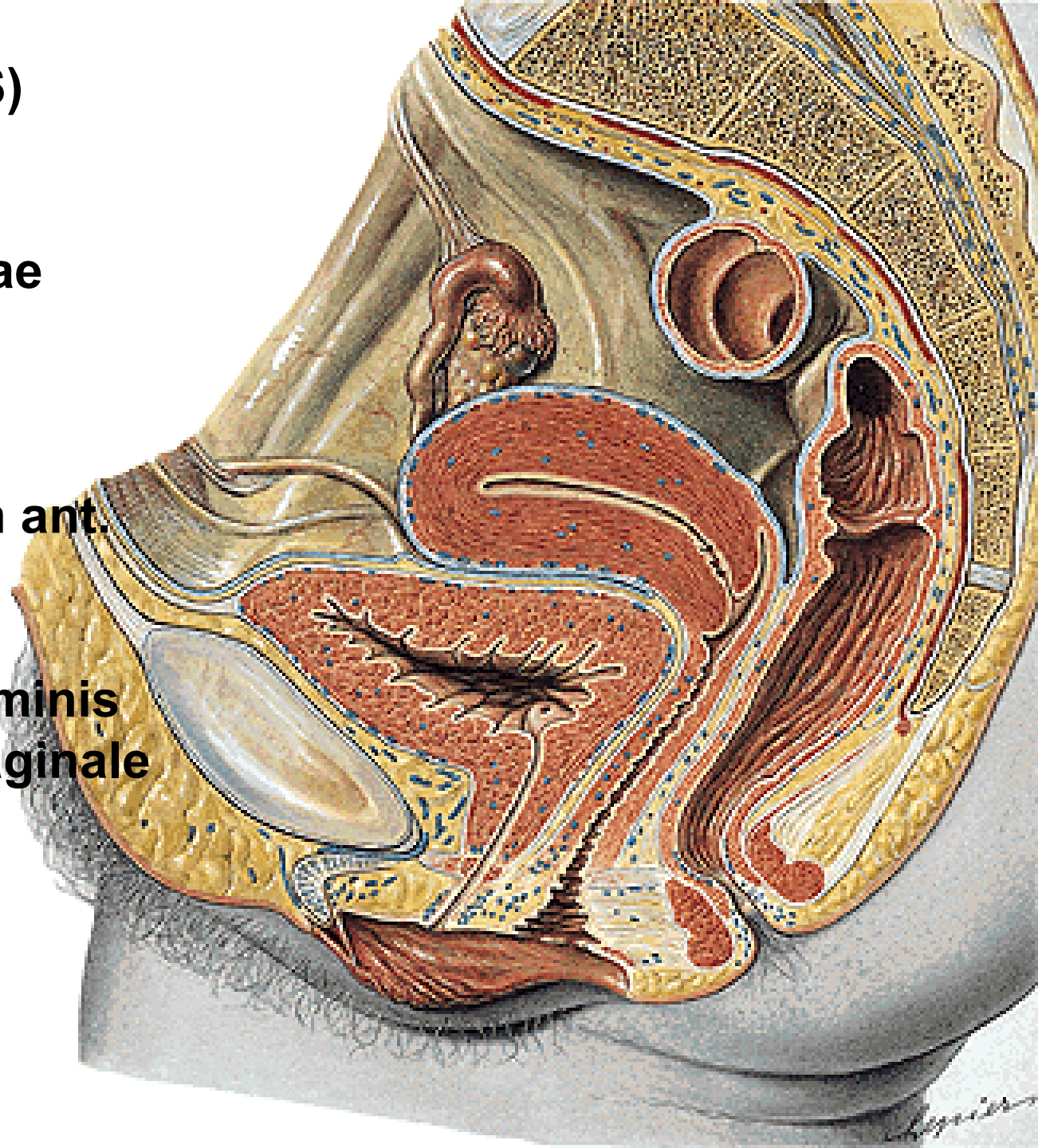

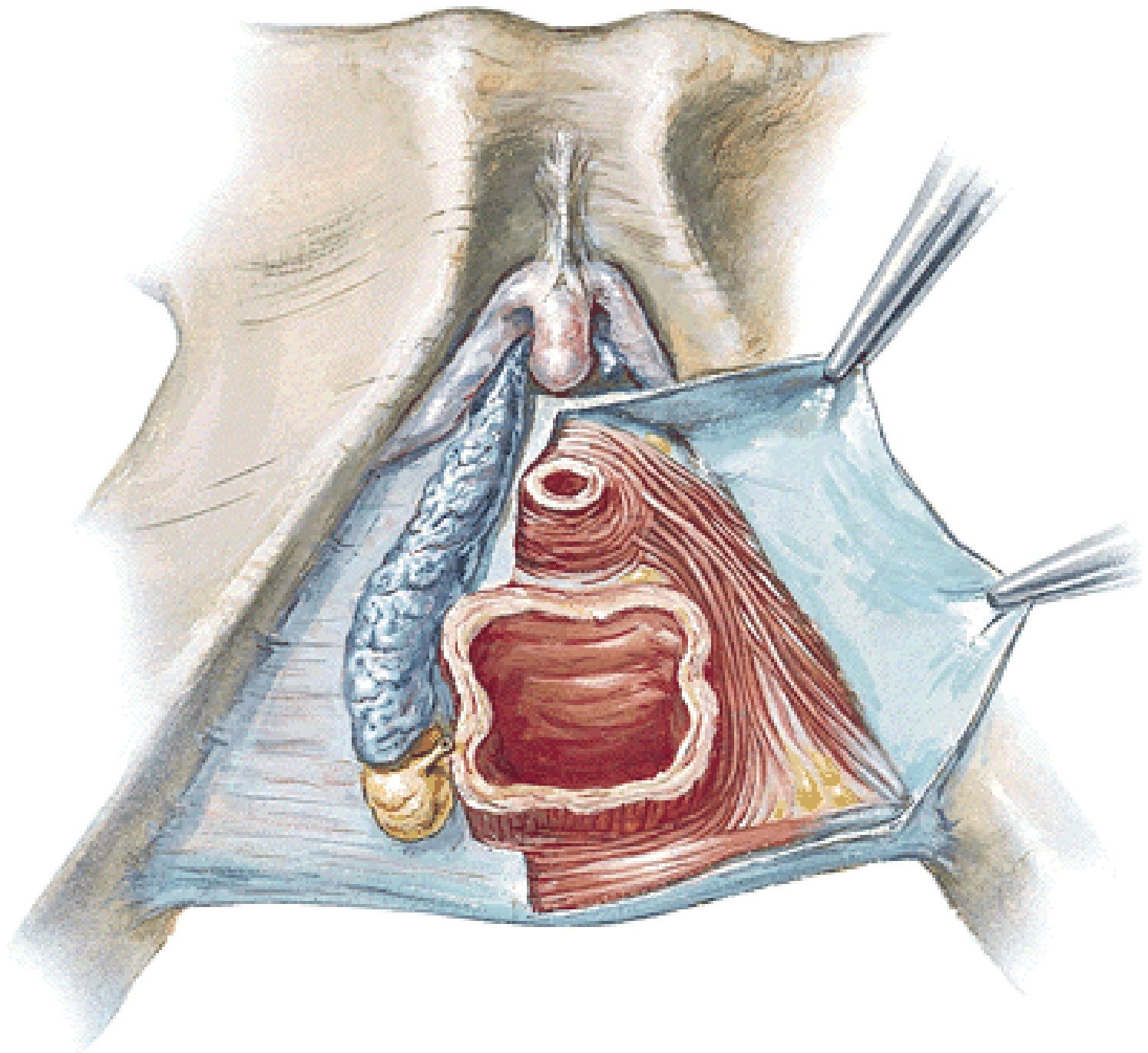

Ostium vaginae:
Hymen
Defloratio
Carunculae hymenales



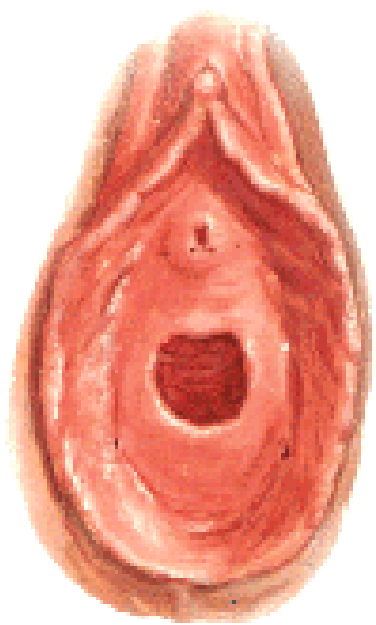

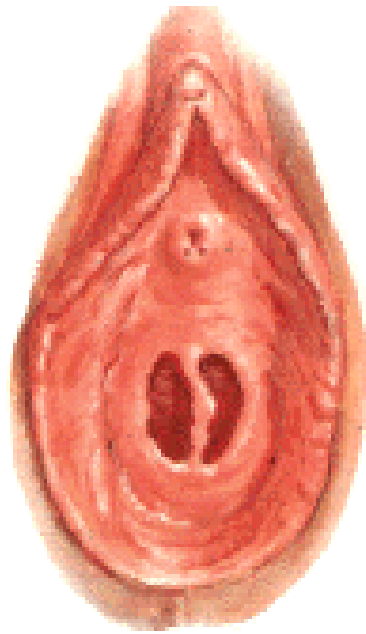

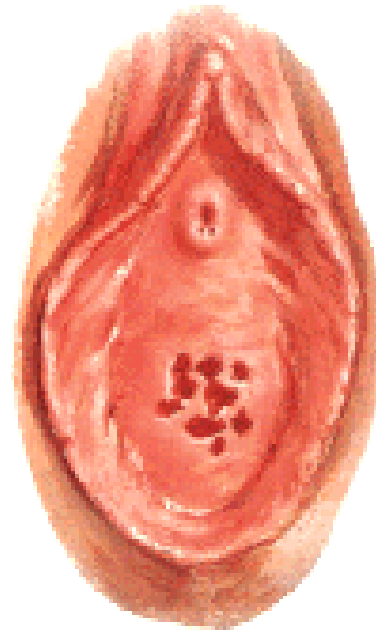

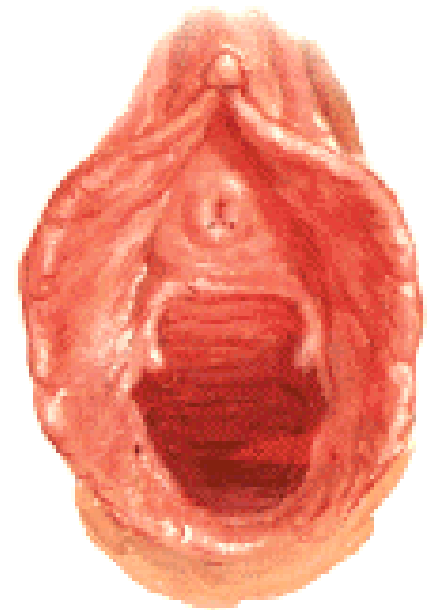

A. uterina

- a. vaginalis

A. rectalis media

A. pudenda int.

Plexus venosus uterovaginalis

Nll. iliaci int., ext, inguinales spf.

Plexus uterovaginalis, n. pudendus



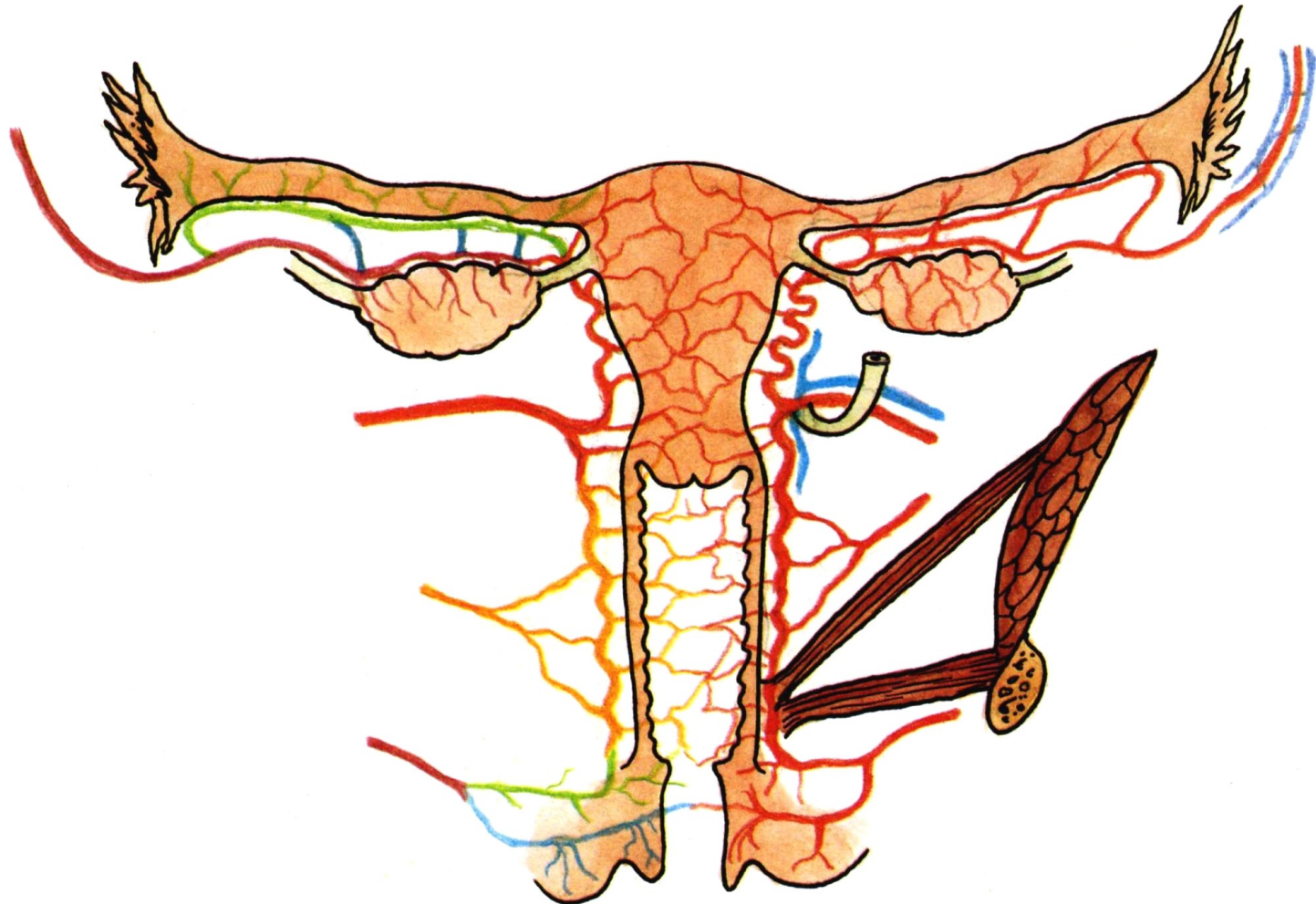

ORGANA GENITALIA EXTERNA

Mons pubis – pubes

Labia majora pudendi – commissura labiorum ant. et post.

Labia minora pudendi - praeputium et frenulum clitoridis
- frenulum labiorum

Smegma



Sulcus genitofemoralis

Sulcus interlabialis

Rima pudendi



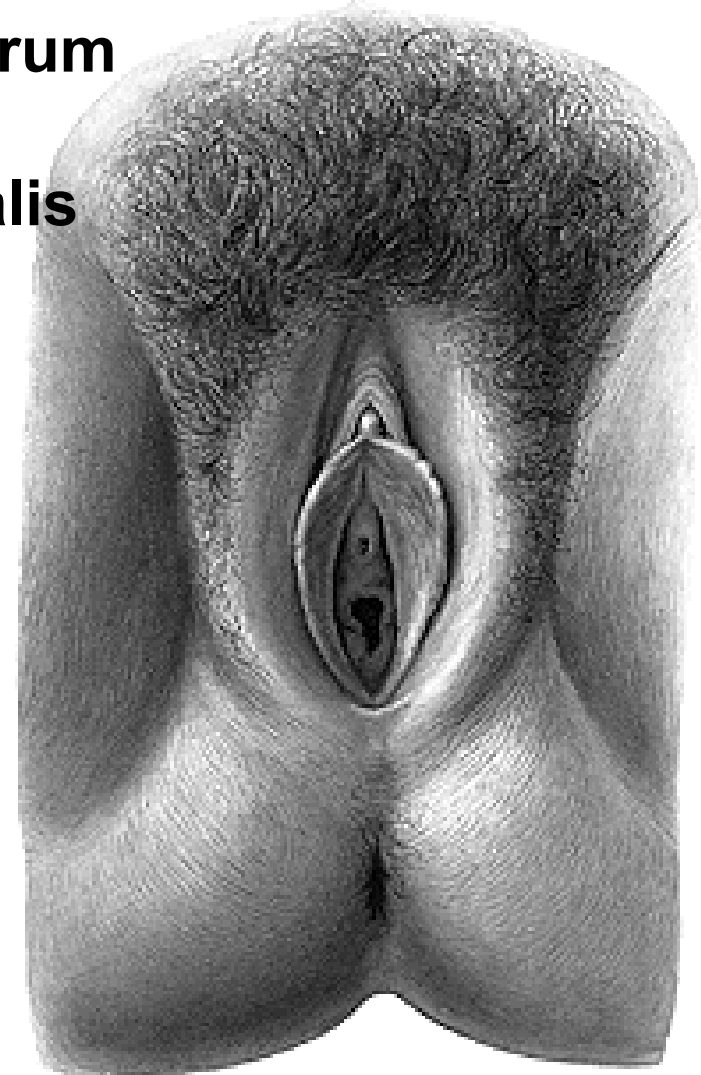

CLITORIS

Crura clitoridis – crista phallica

Corpus clitoridis

Glans clitoridis

Lig. fundiforme

Lig. suspensorium

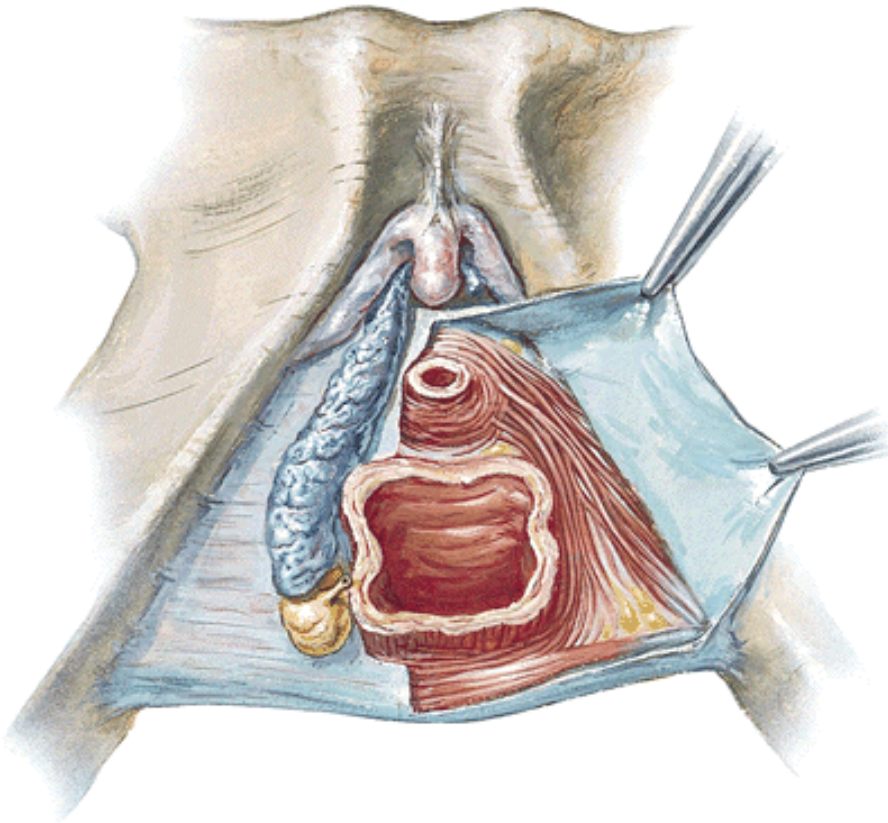

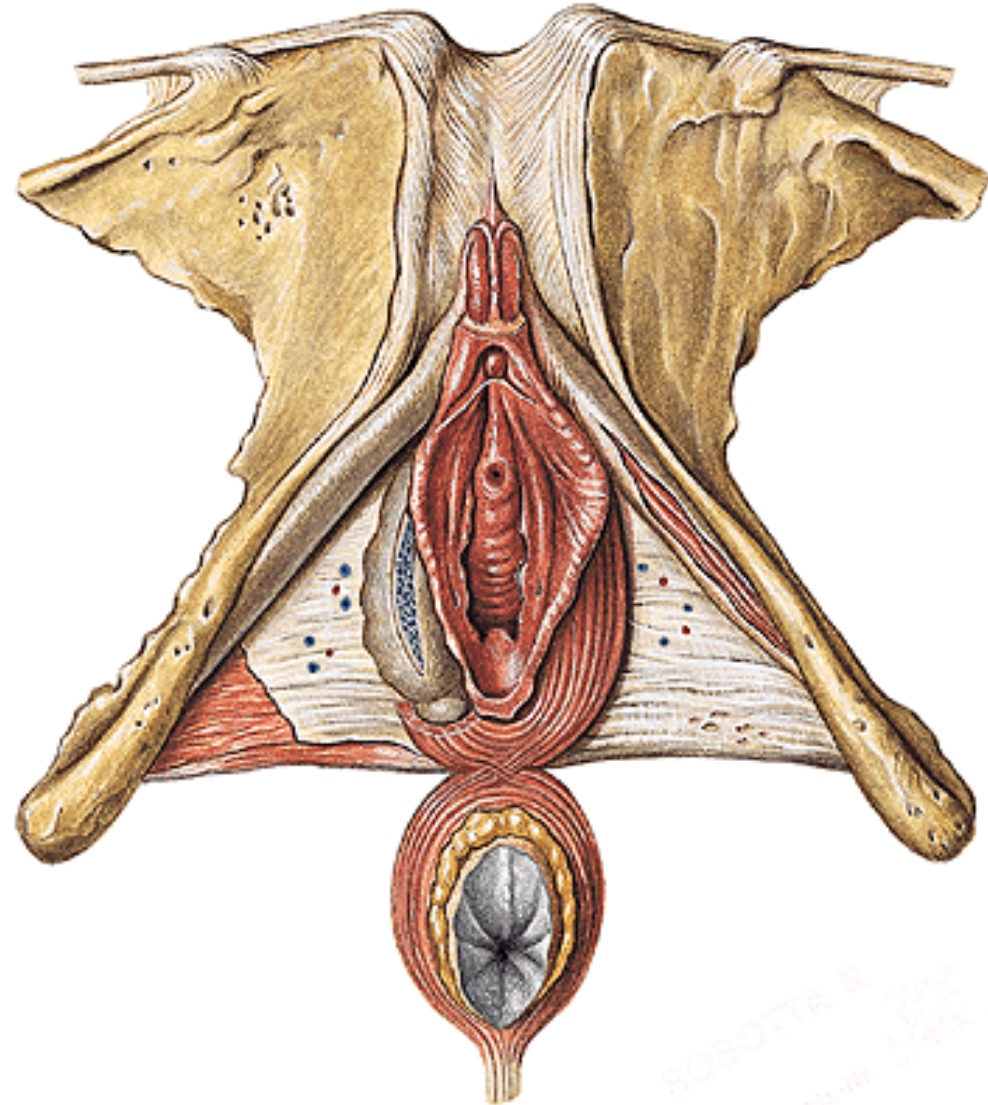

ROBERTA S. S. S.
www.robortas.com

BULBI VESTIBULI

GLANDULAE VESTIBULARES MAJORES (BARTHOLIN)

GLANDULAE VESTIBULARES MINORES



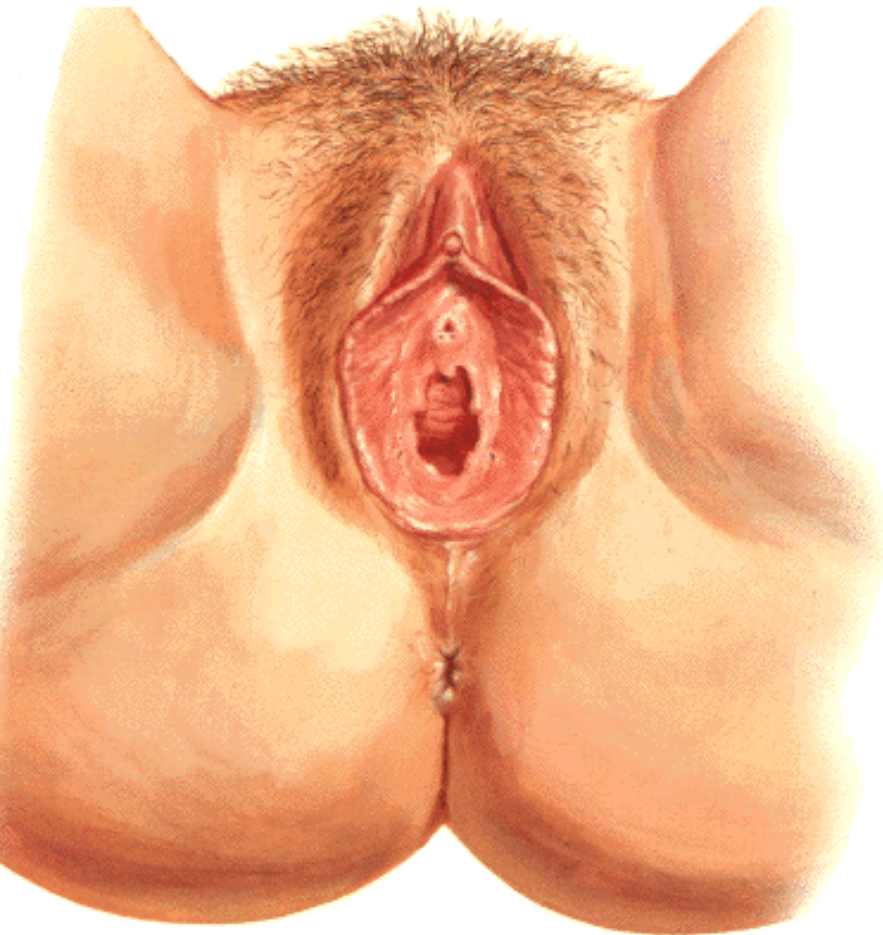

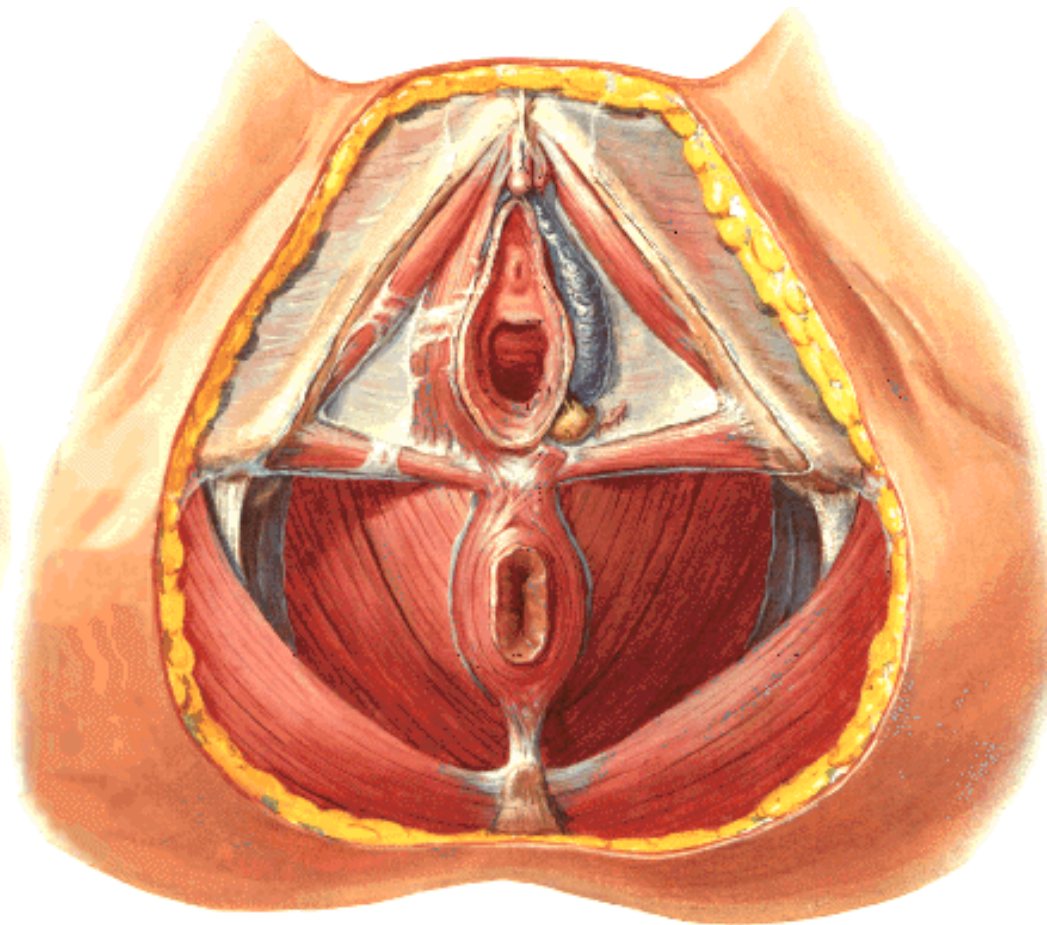

DIAPHRAGMA PELVIS

M. levator ani – pars iliaca (m. iliococcygeus)

- **pars pubica (m. pubococcygeus)**
- **m. puborectalis**

M. coccygeus

Hiatus urogenitalis





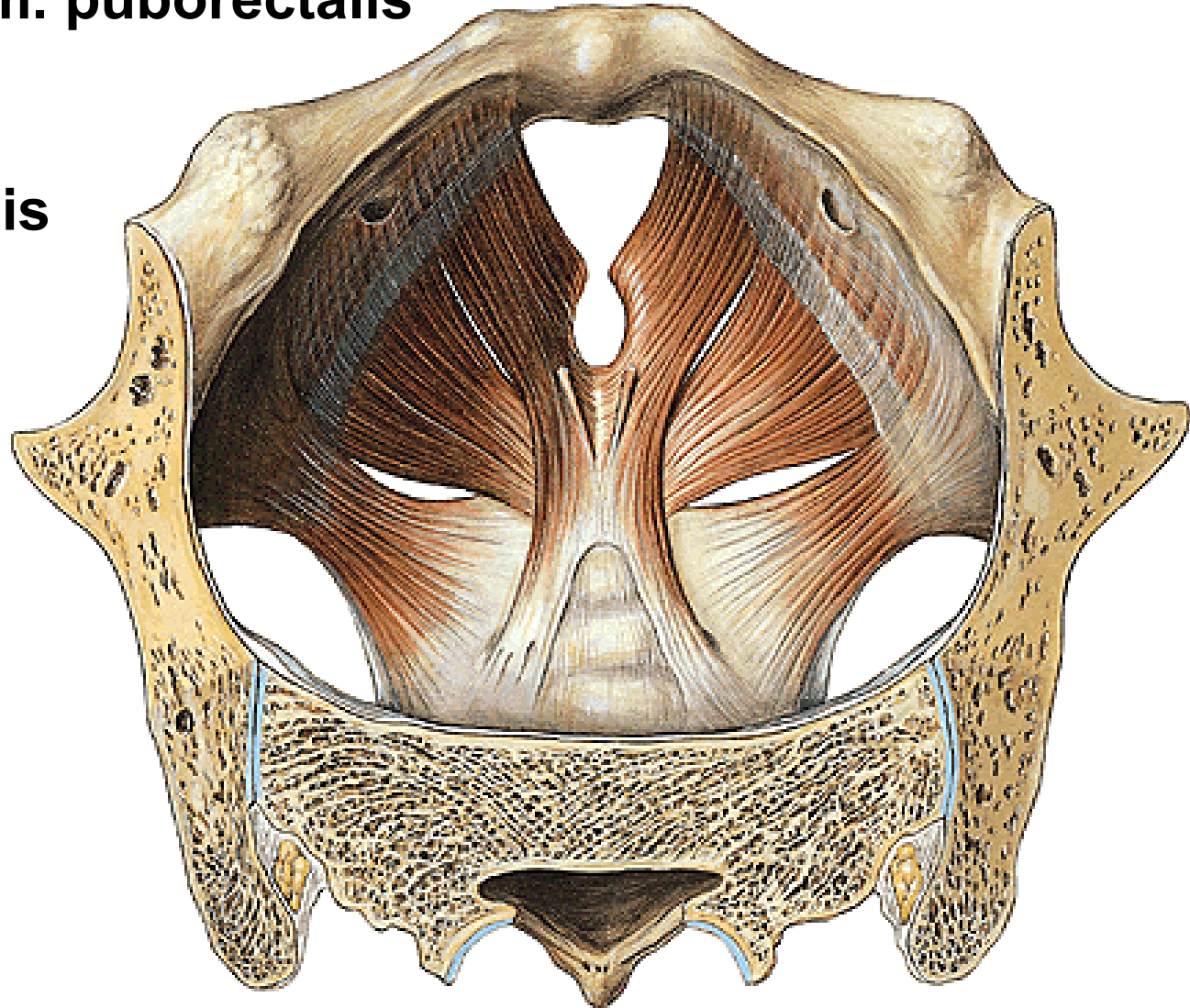

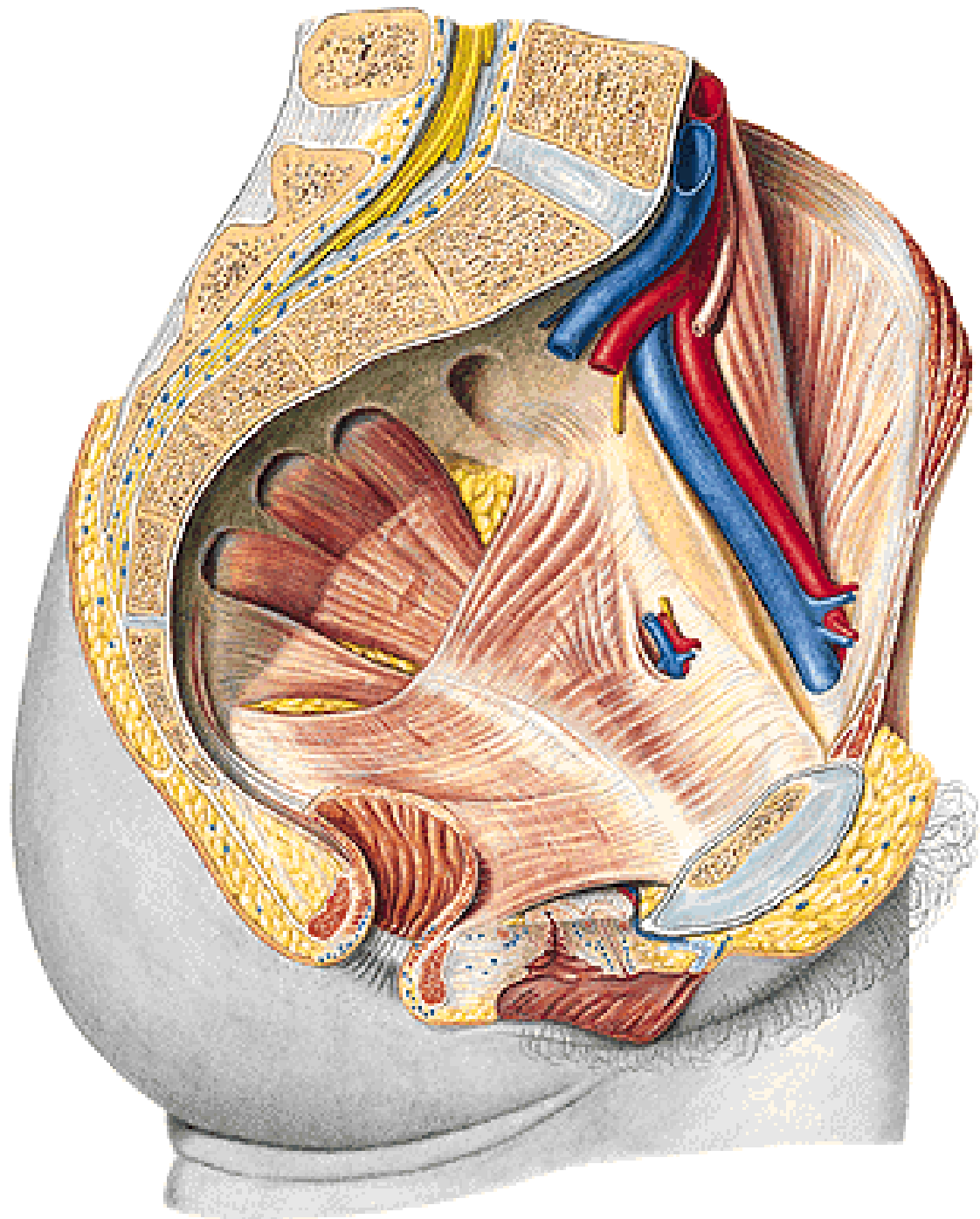

DIAPHRAGMA UROGENITALE

M. transversus perinei profundus – centrum perineale

M. sphincter urethrae

M. transversus perinei superficialis

Lig. transversum perinei



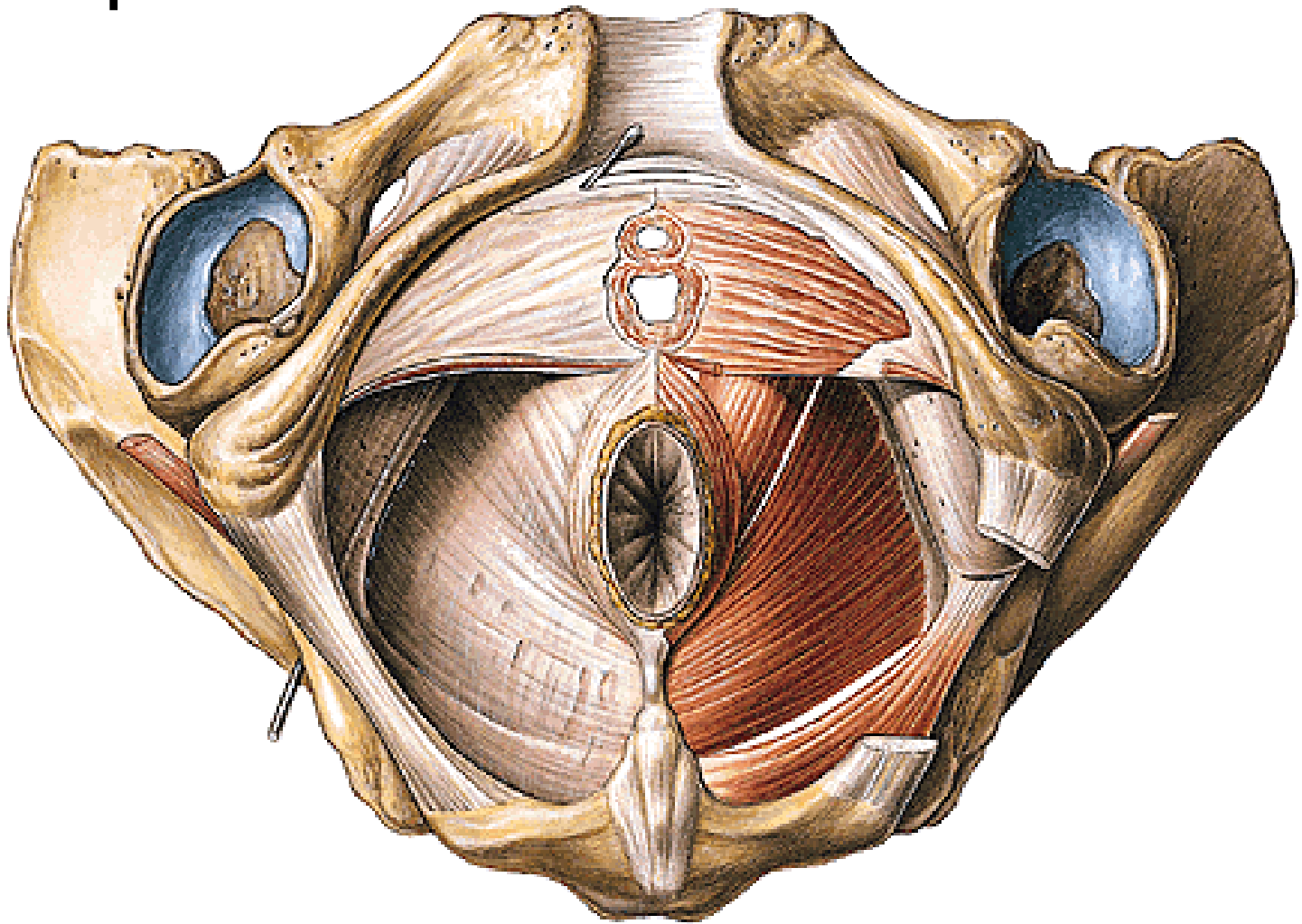

A. dorsalis penis (clitoridis)
N. dorsalis penis (clitoridis)
V. dorsalis penis (clitoridis) profunda
A.,v. et n. perinealis
Gl. bulbourethralis



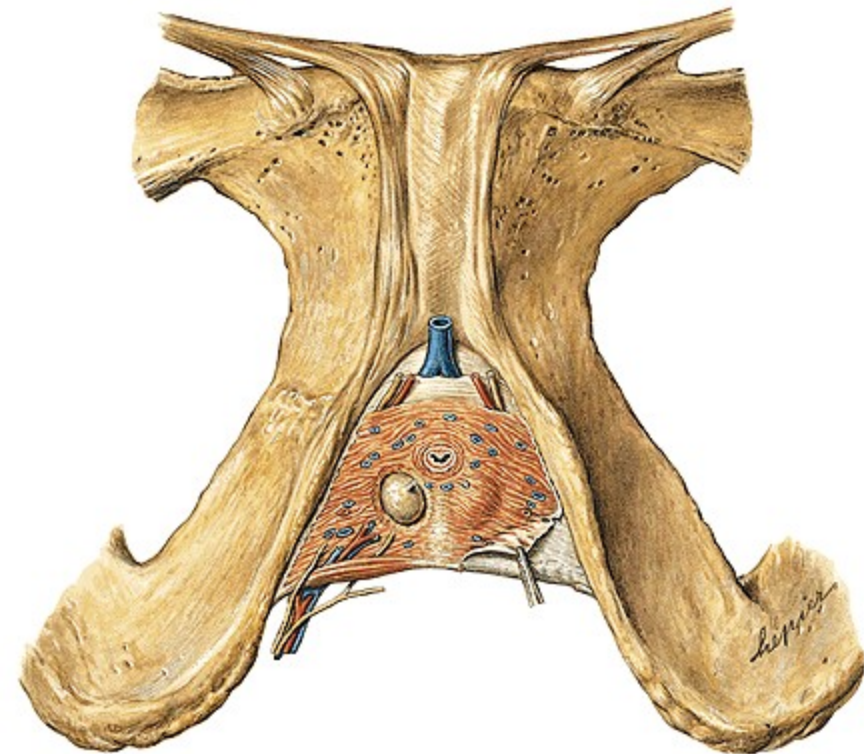

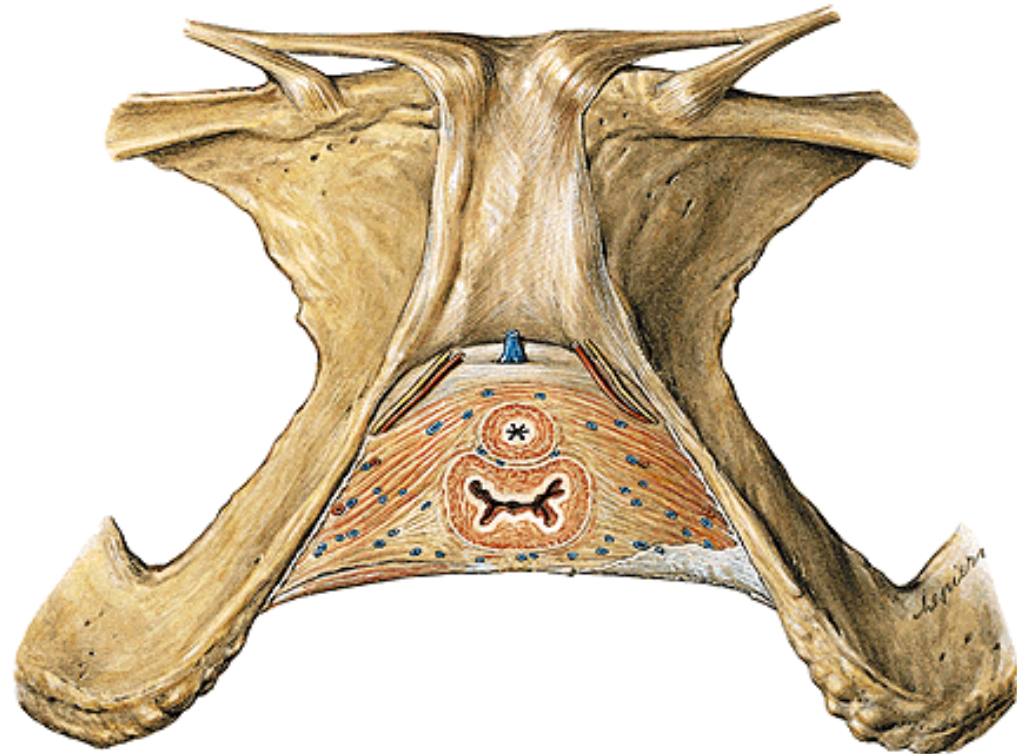

M. ischiocavernosus
M. bulbospongiosus (M. constrictor cunni)
M. sphincter ani externus
Lig. anococcygeum



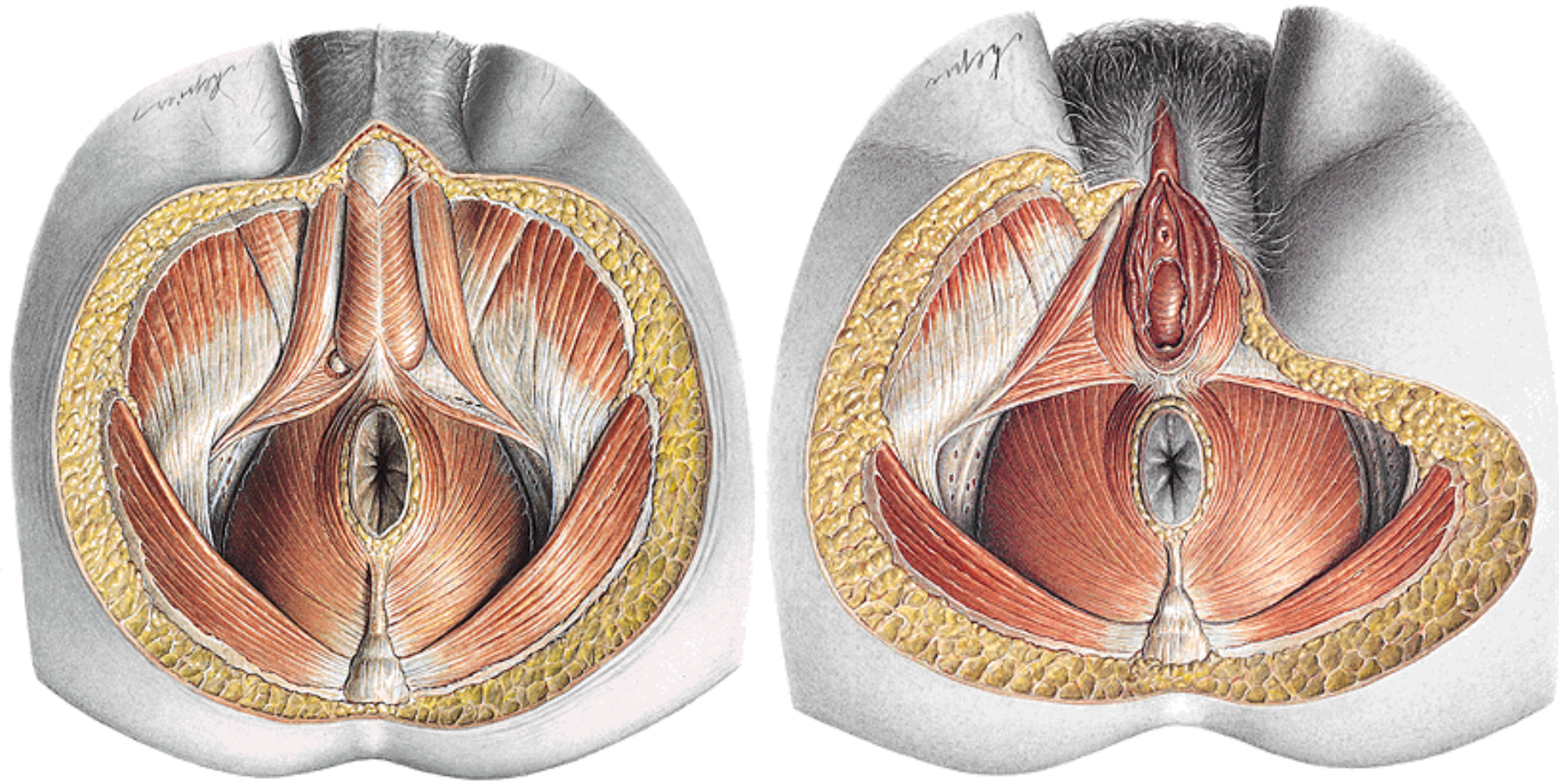

Fascia obturatoria
Canalis pudendalis
(Alcock)
Fascia diaphragmatis
pelvis sup.
Fascia diaphragmatis
pelvis inf.
Fossa ischiorectalis



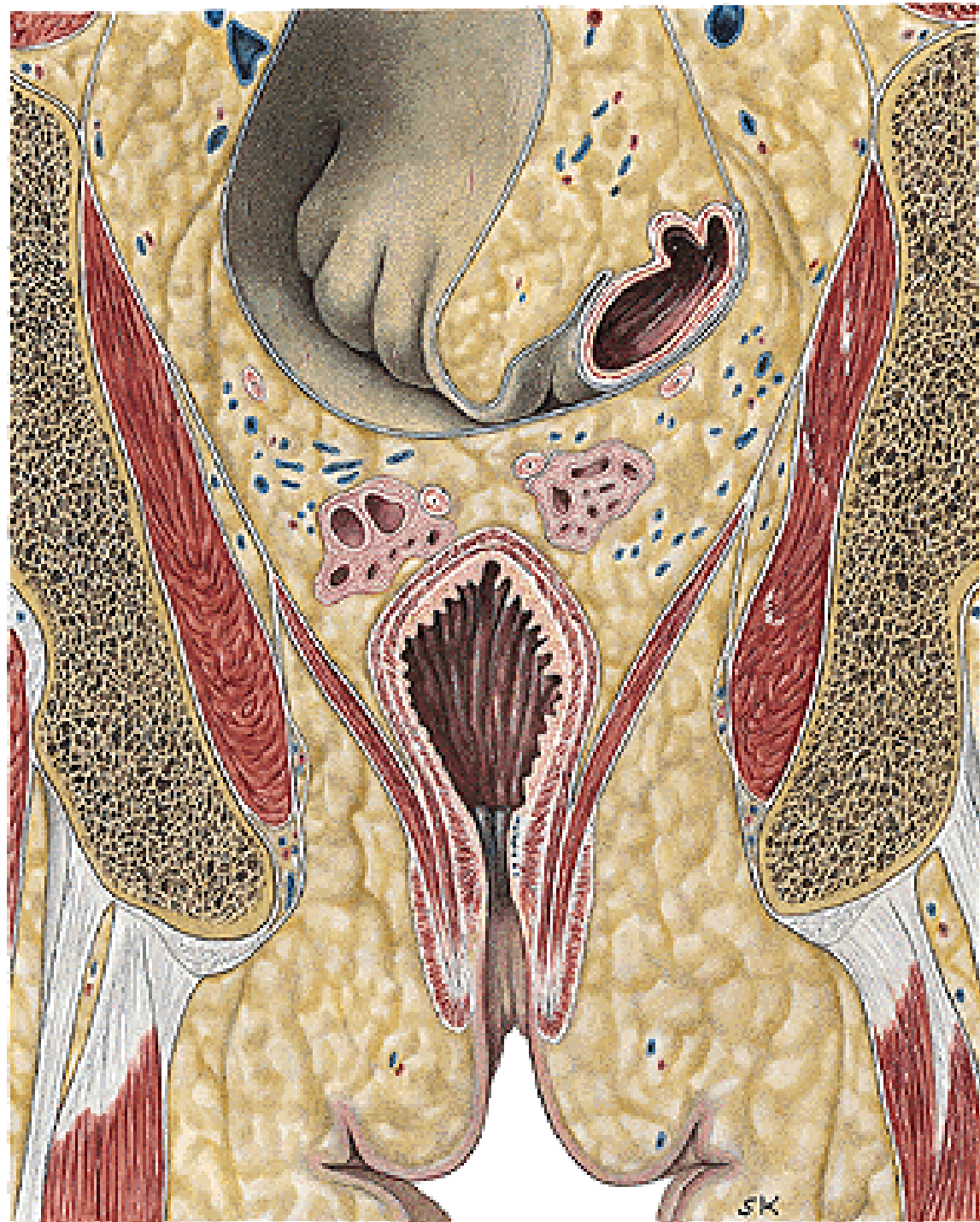

Fascia diaphragmatis urogenitalis sup. et inf.

Spatium perinei profundum

Fascia perinei spf.

Spatium perinei spf.

Recessus pubicus

**fossae ischio-
rectalis**

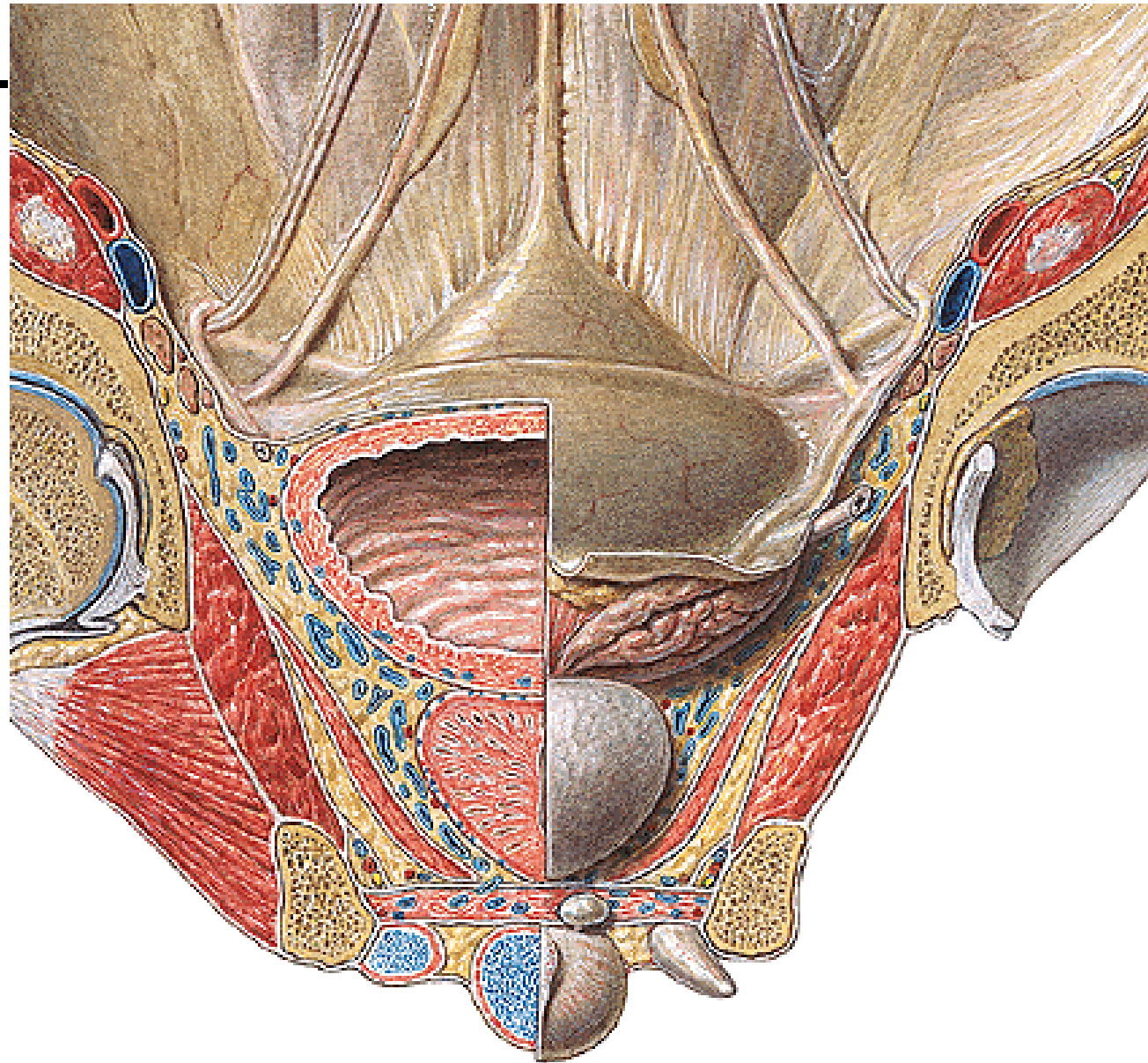

FOSSA ISCHIORECTALIS – recessus pubicus

- et v. pudenda interna, n. pudendus – canalis pudendalis
- Aa., vv. et nn. rectales inf.







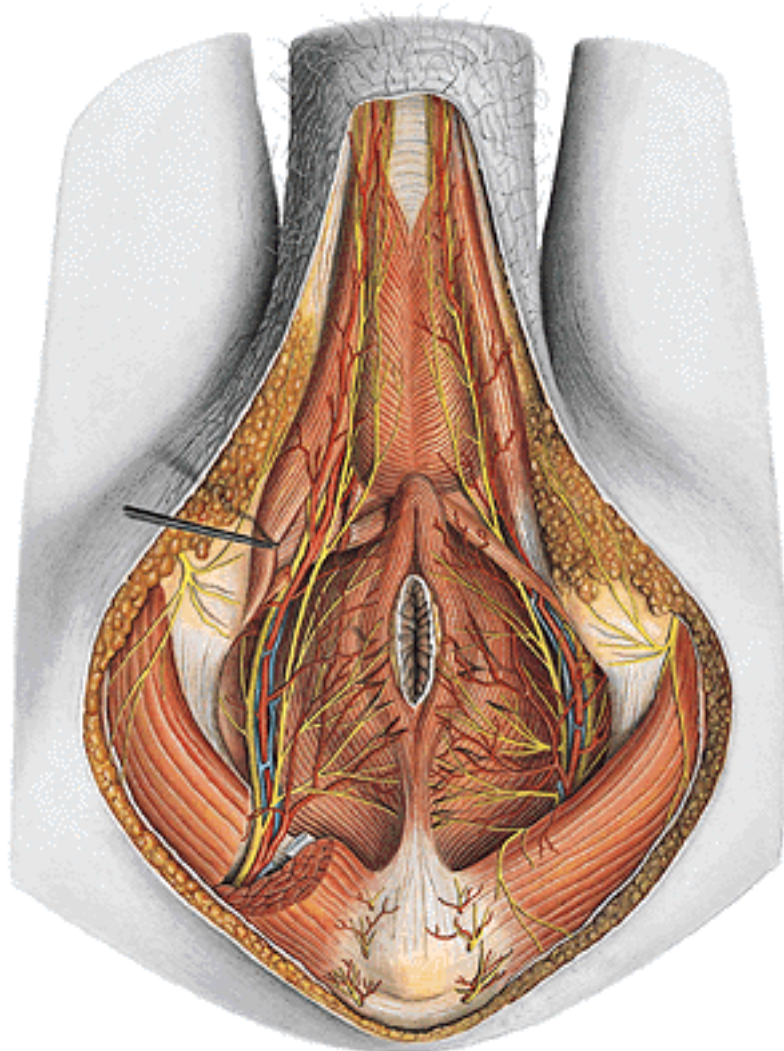

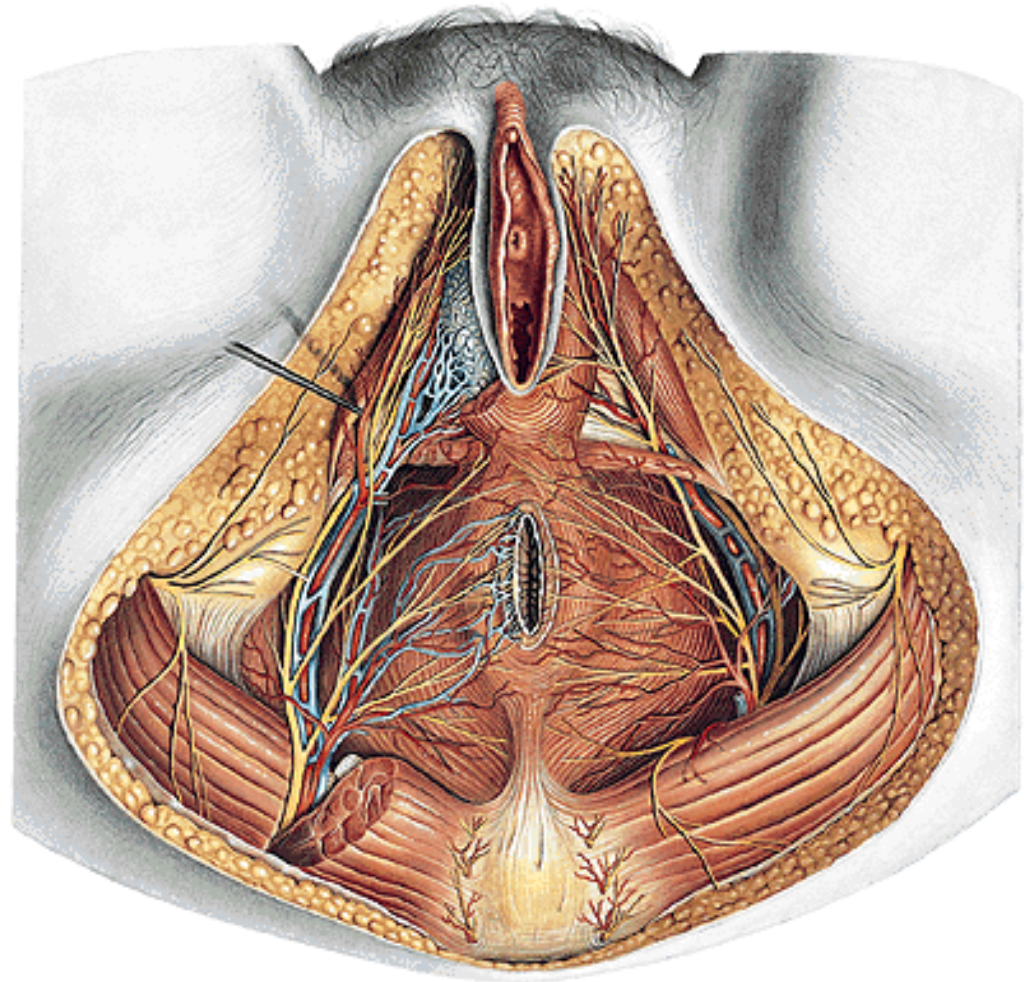

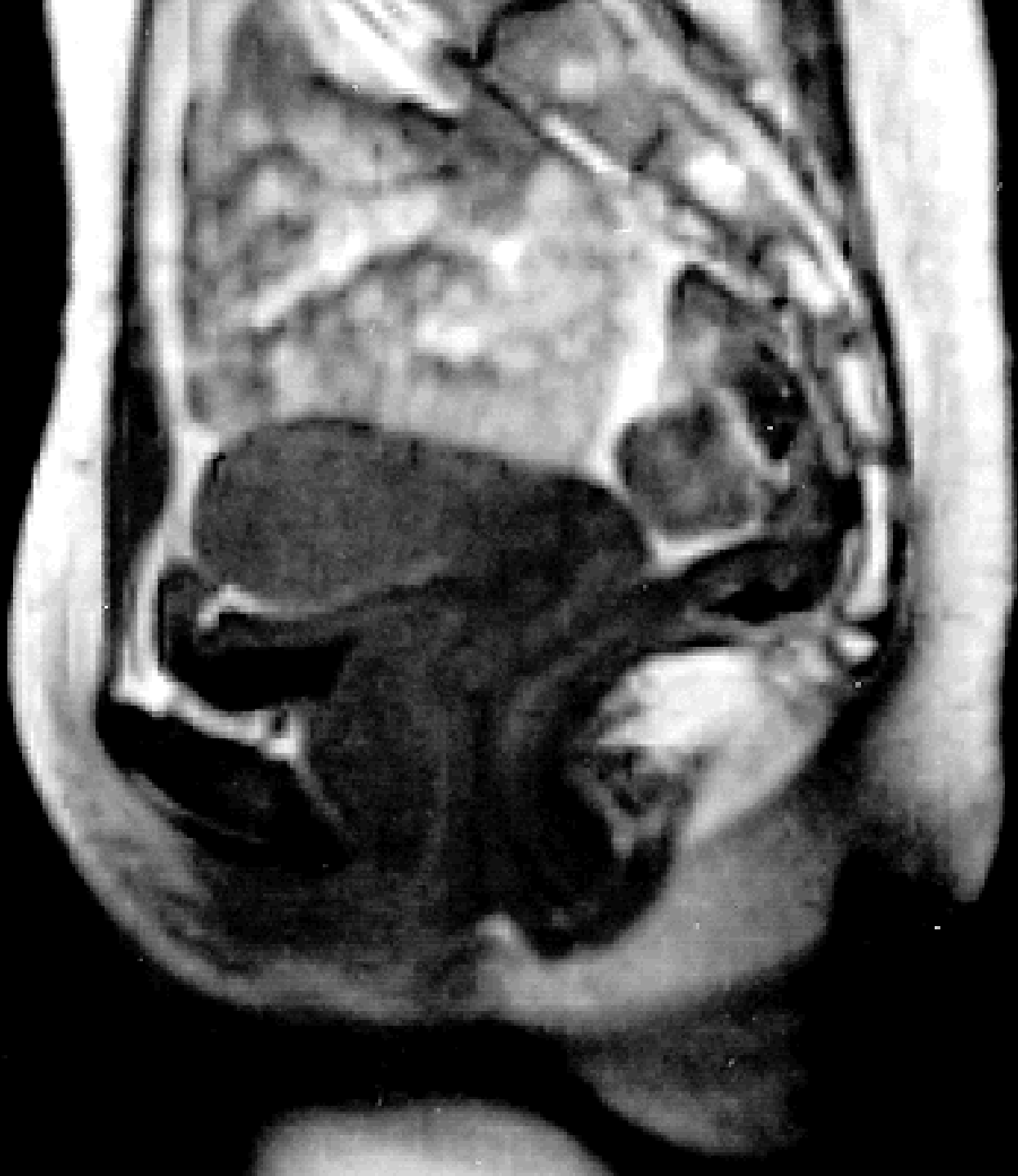

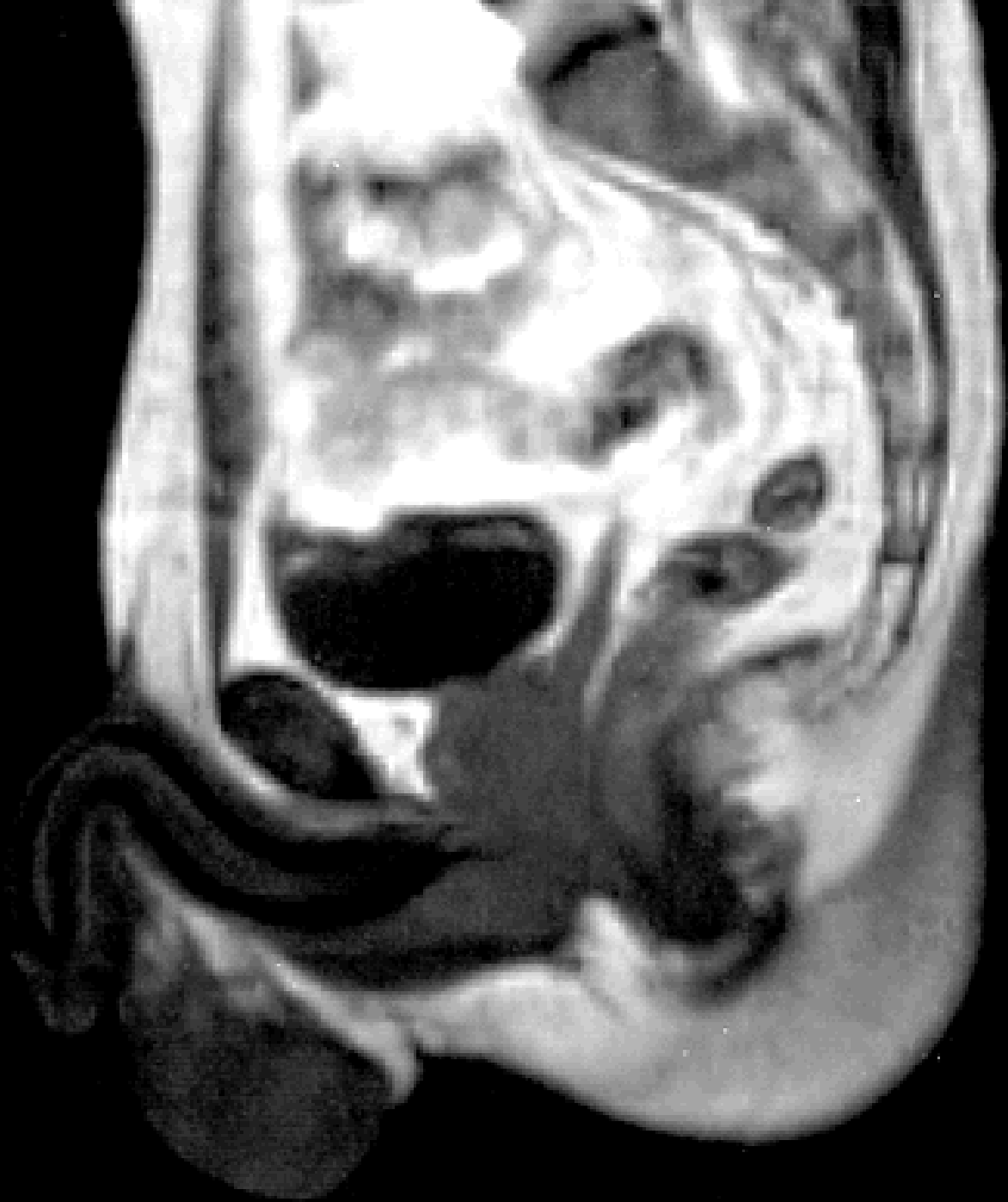

Illustrations and photographs were copied from:
Atlas der Anatomie des Menschen/Sobotta.
Putz,R., und Pabst,R. 20. Auflage. München:
Urban & Schwarzenberg, 1993
Netter: Interactive Atlas of Human Anatomy.
Windows Version 2.0
Čihák R: Anatomie 2 (Splanchnologia). Avicenum,
zdravotnické nakladatelství, Praha, 1988.