PA XR- Plain Film



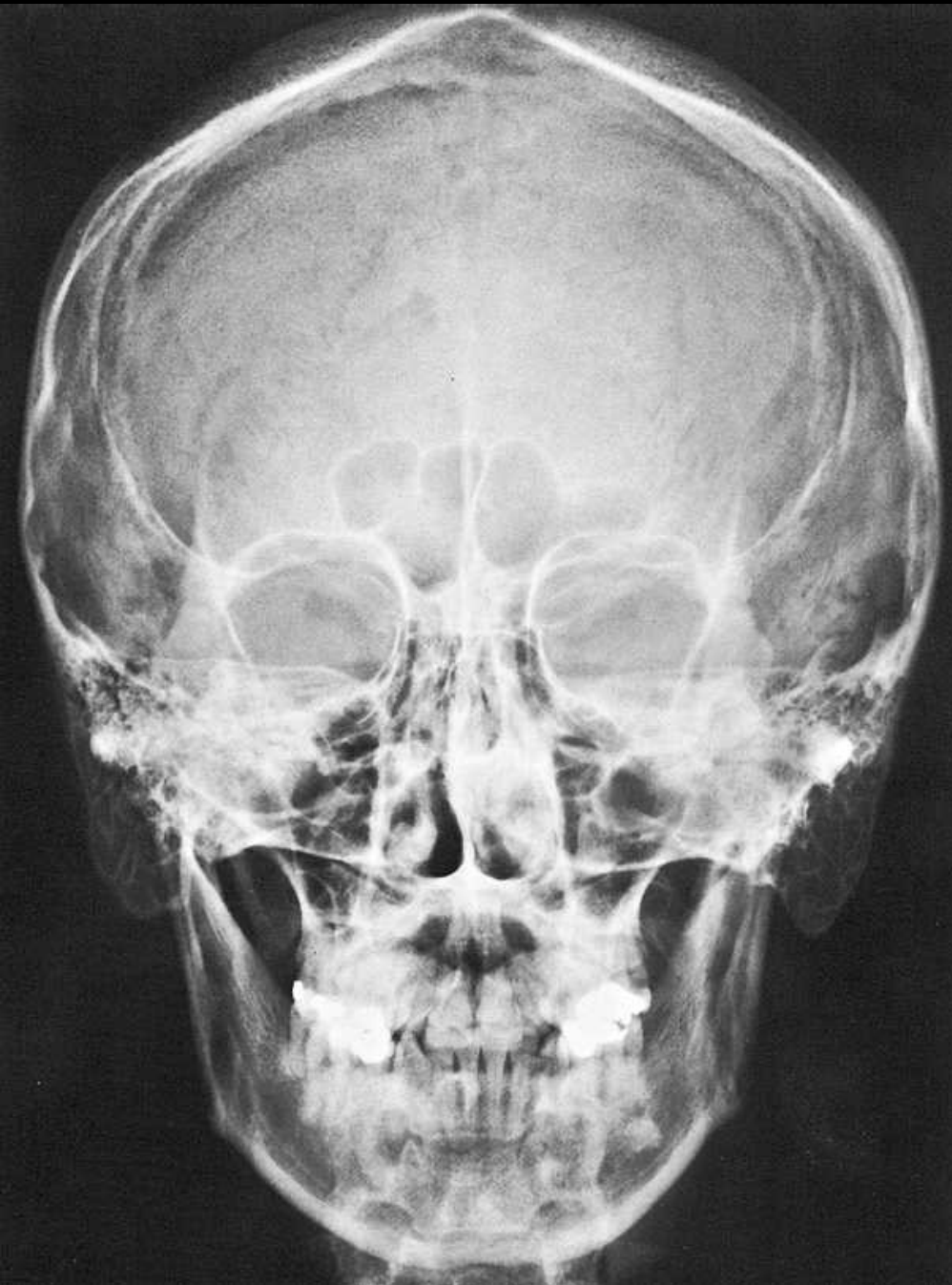

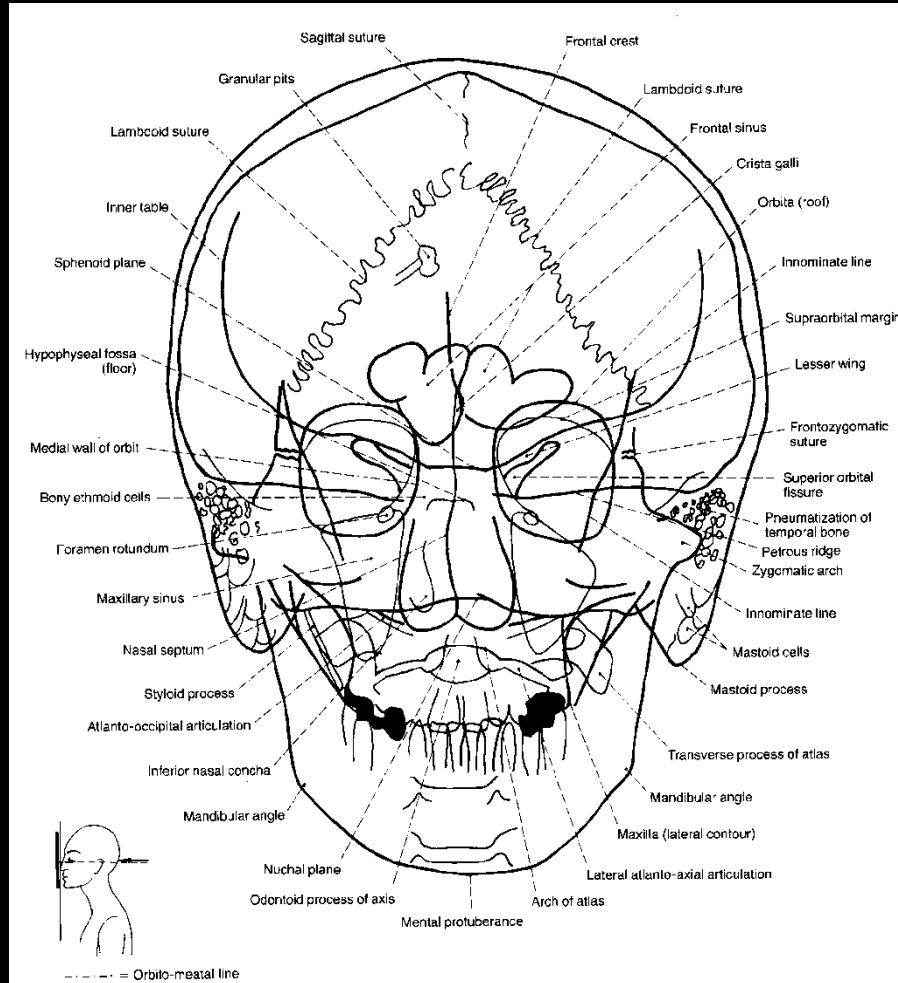

Lateral XR – Plain Film



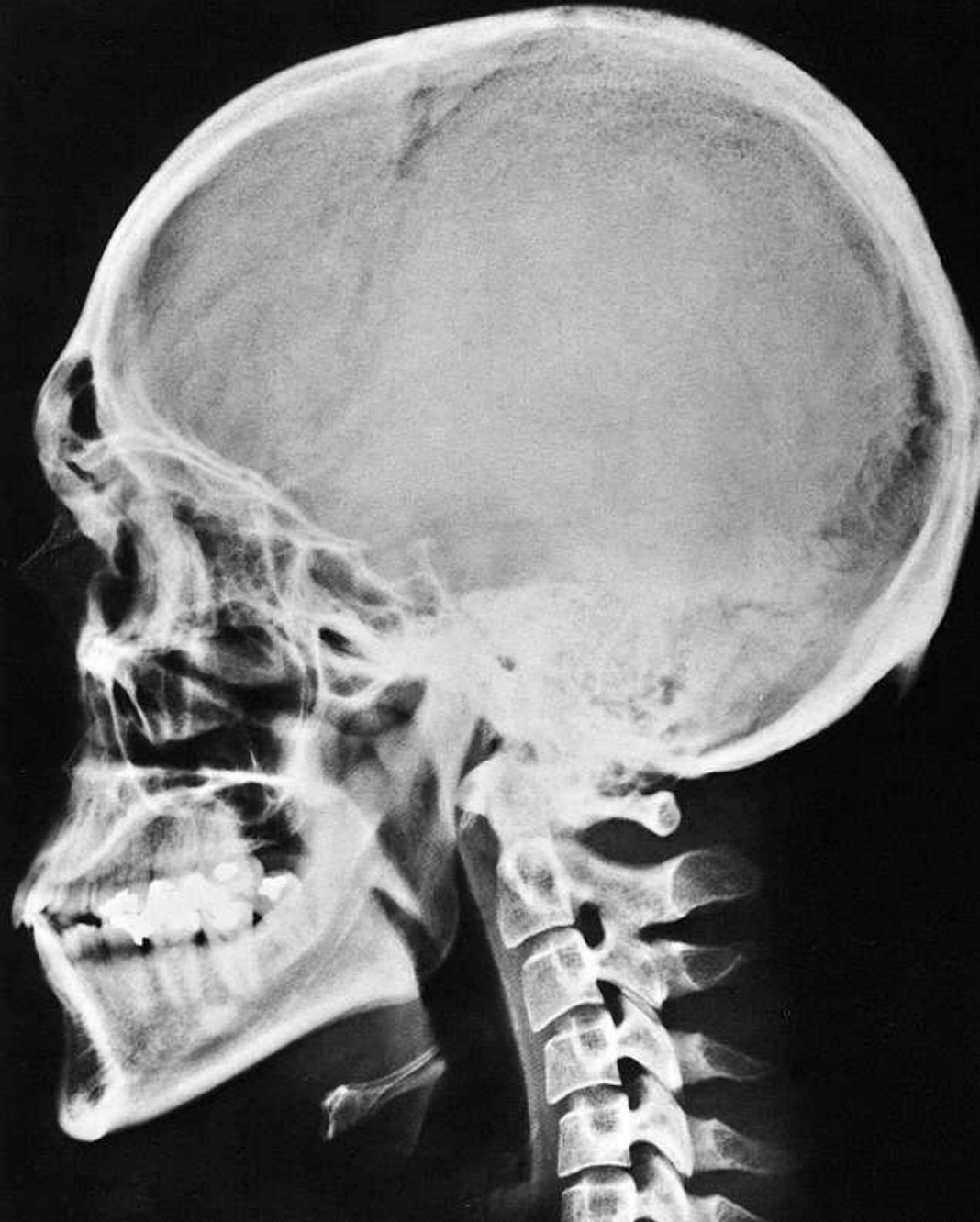

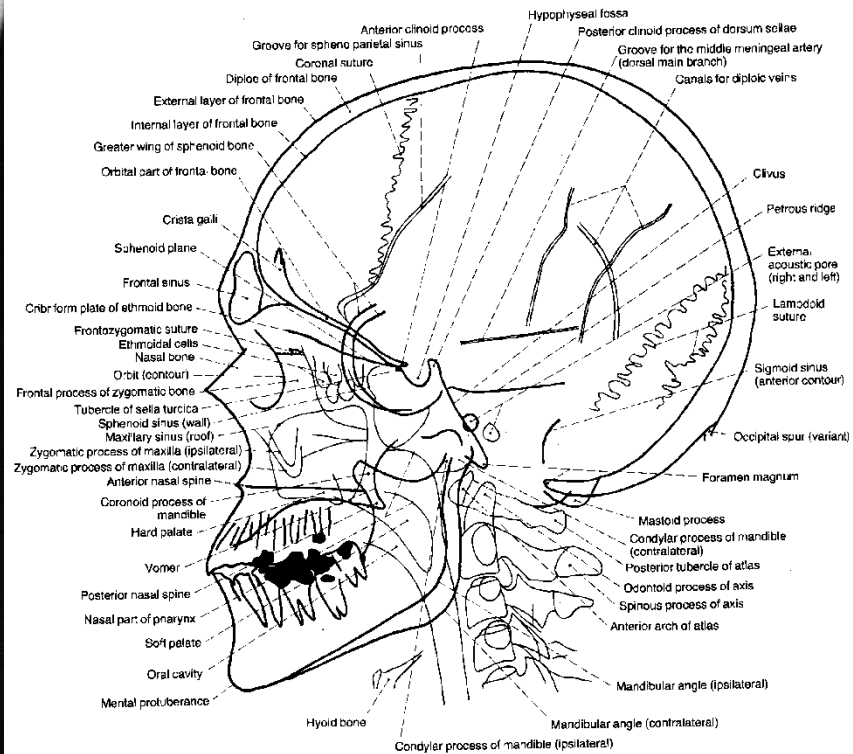

SEMIAXIAL XR – Plain Film



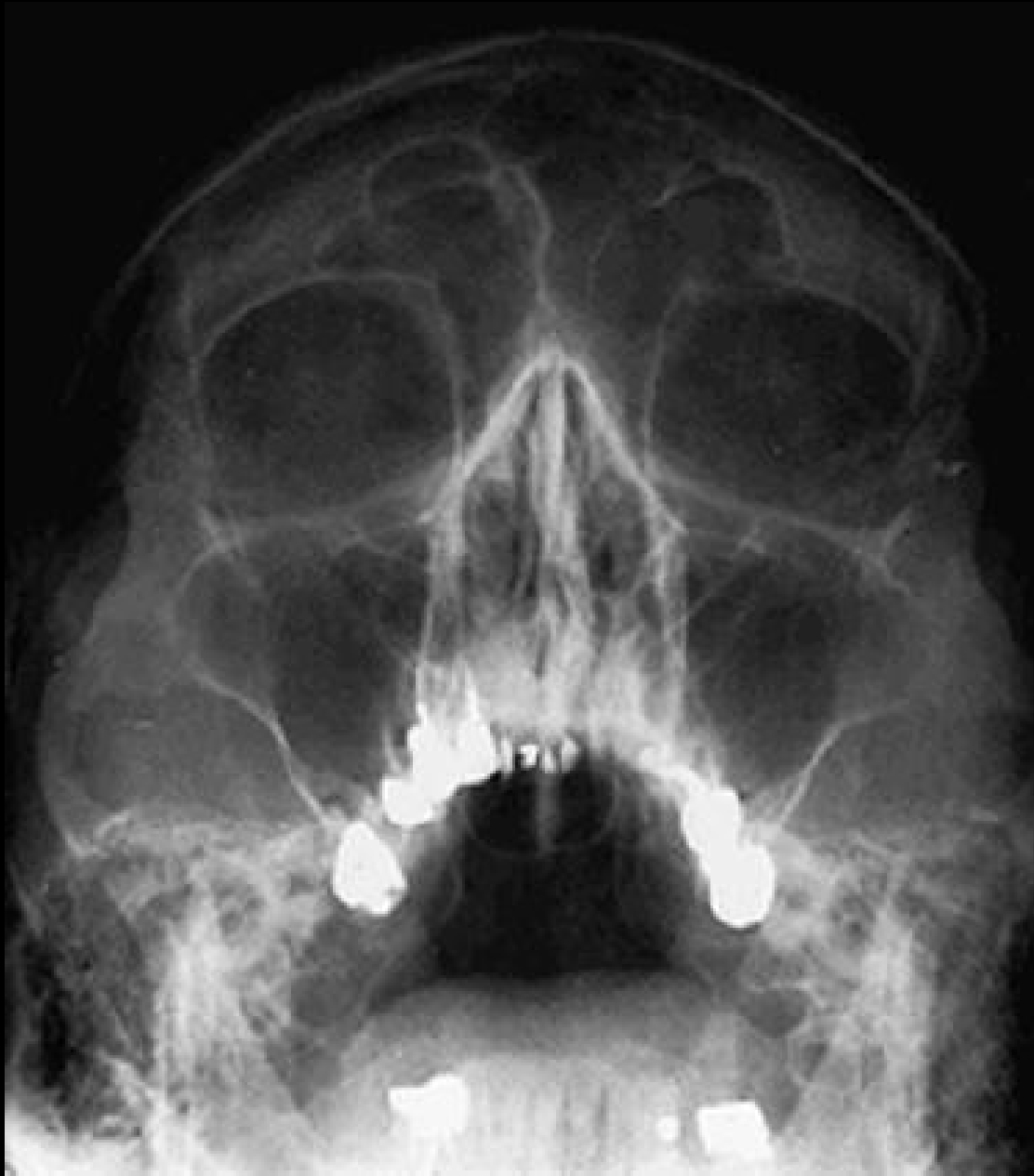

BASE OF SKULL – AXIAL CT



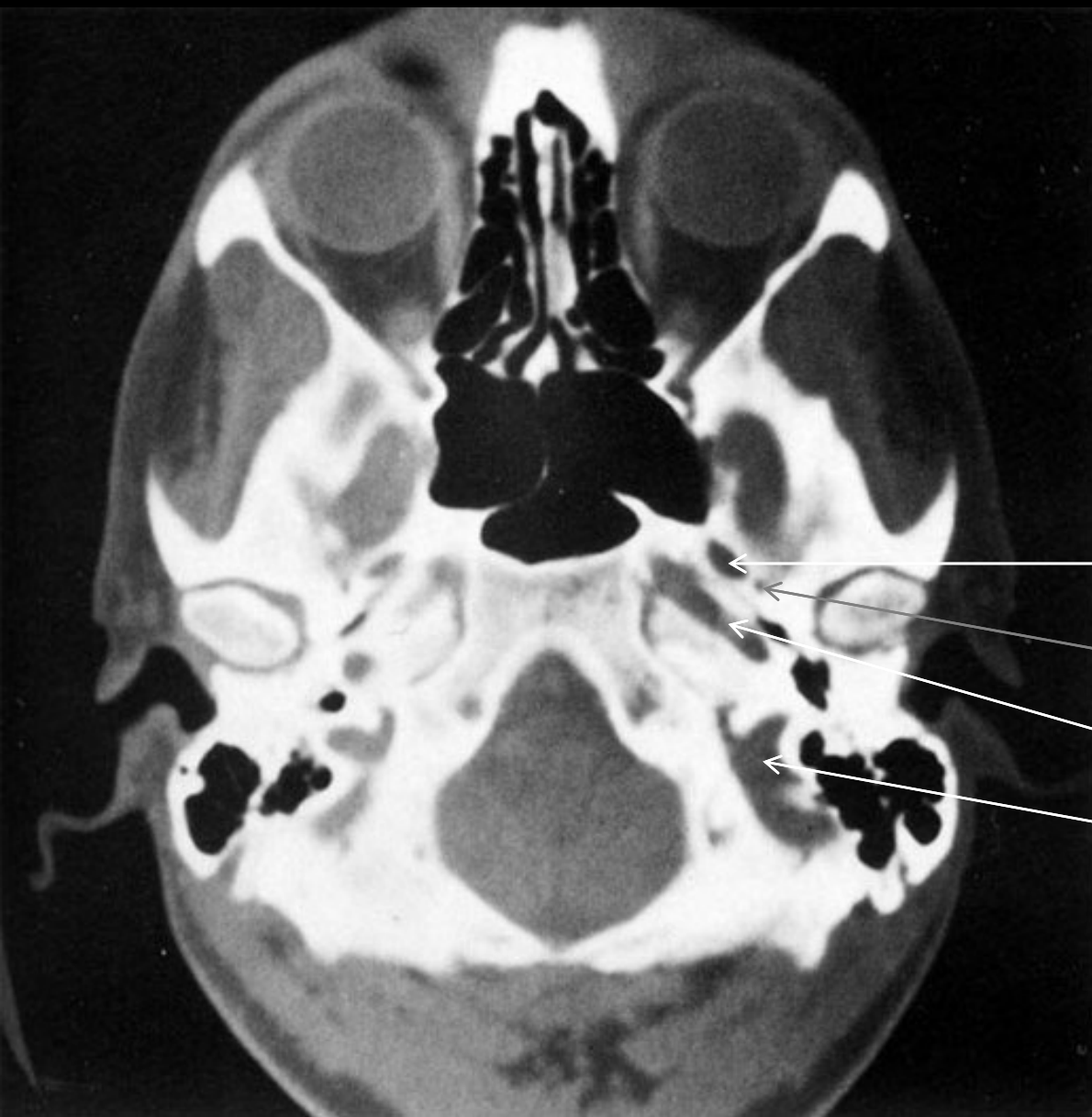

For. ovale

For. spinosum

Canalis caroticus

For. jugulare

C spine – AP XR - plain



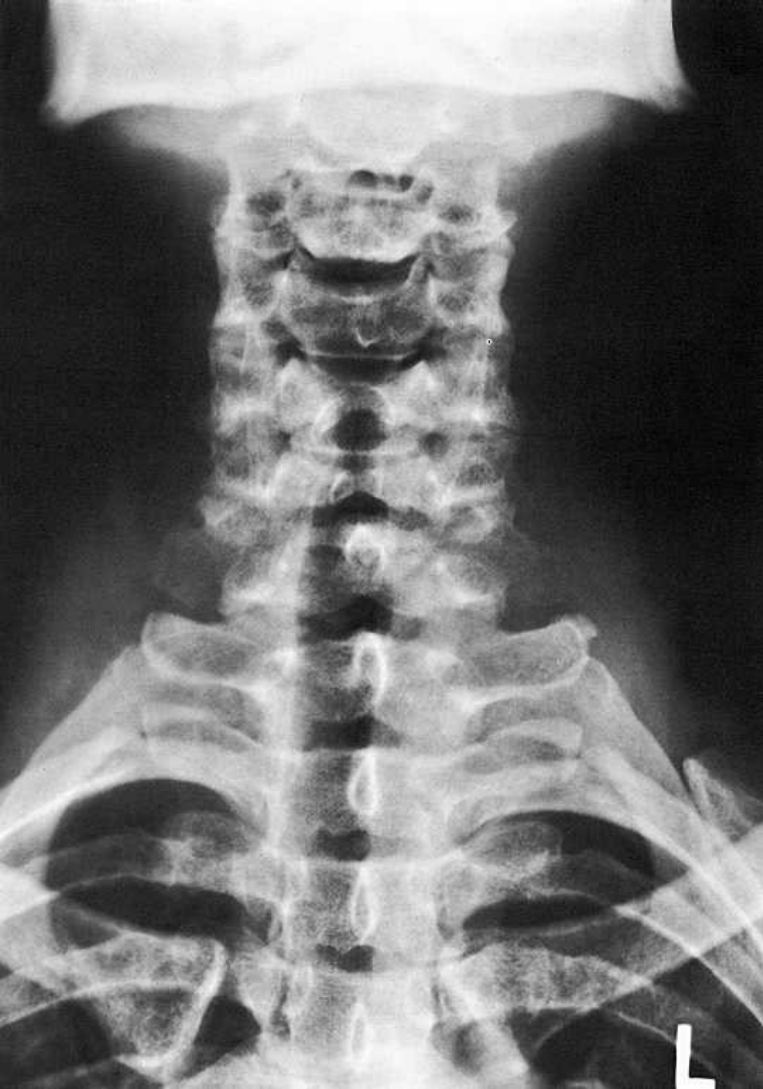

C spine – Lateral XR - plain



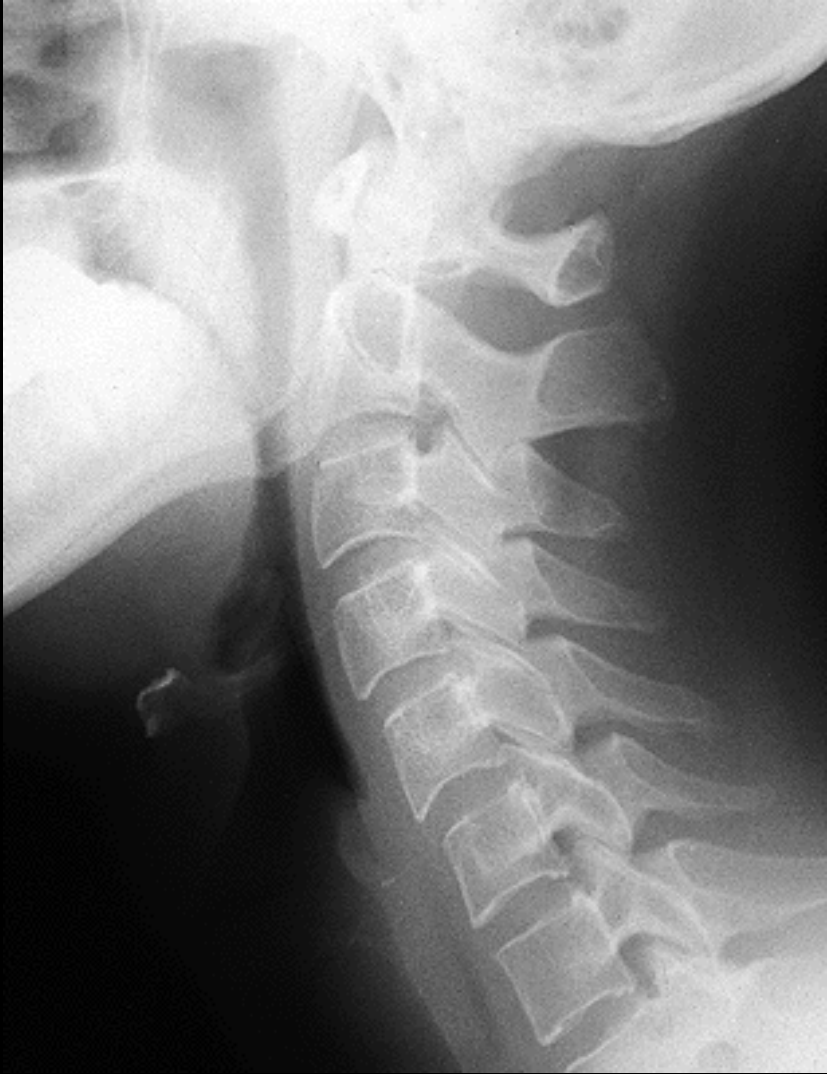

T spine – AP: XR - plain



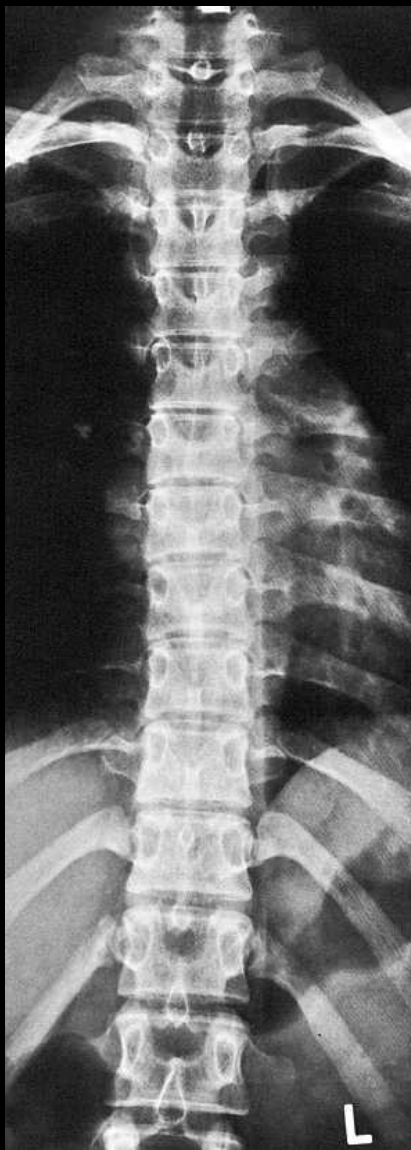

T spine – Lateral: XR - plain



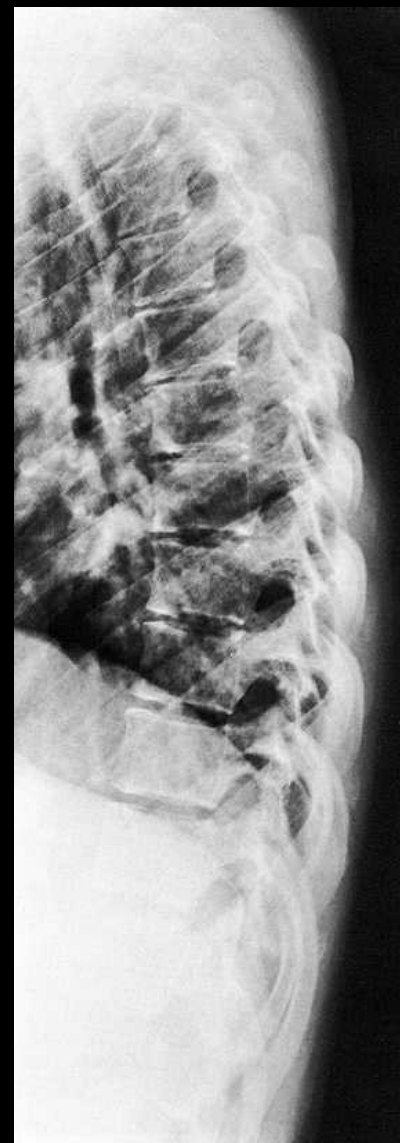

L spine – AP: XR - plain



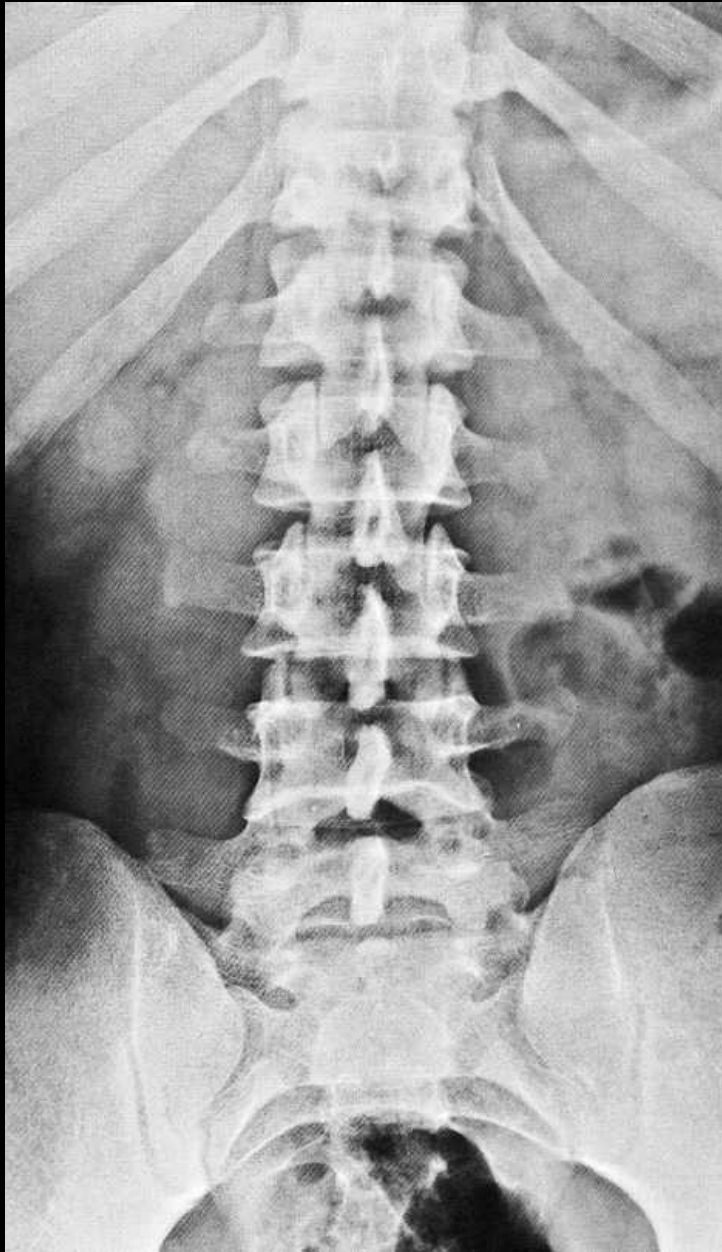

L spine – Lateral: XR - plain



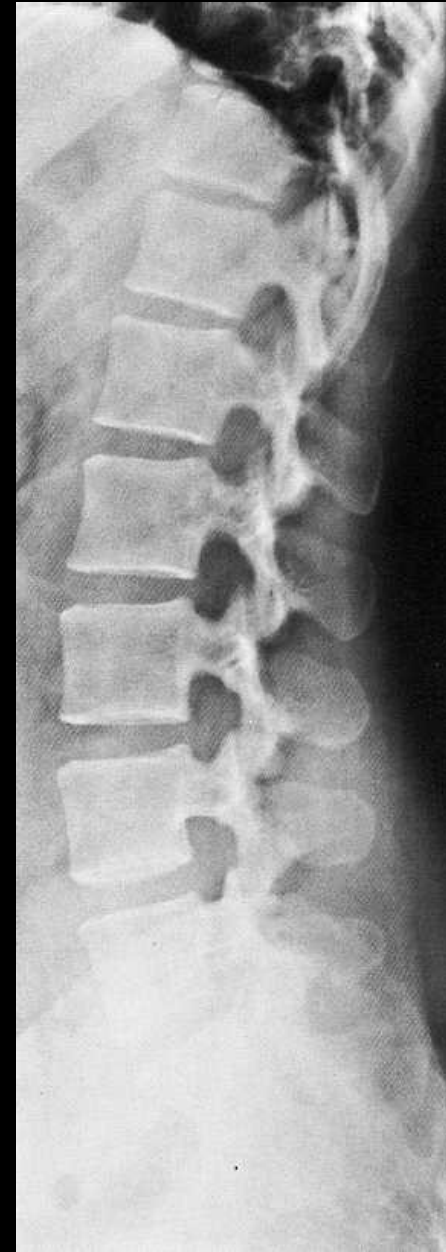

Glenohumeral Joint – PA XR – Plain Film



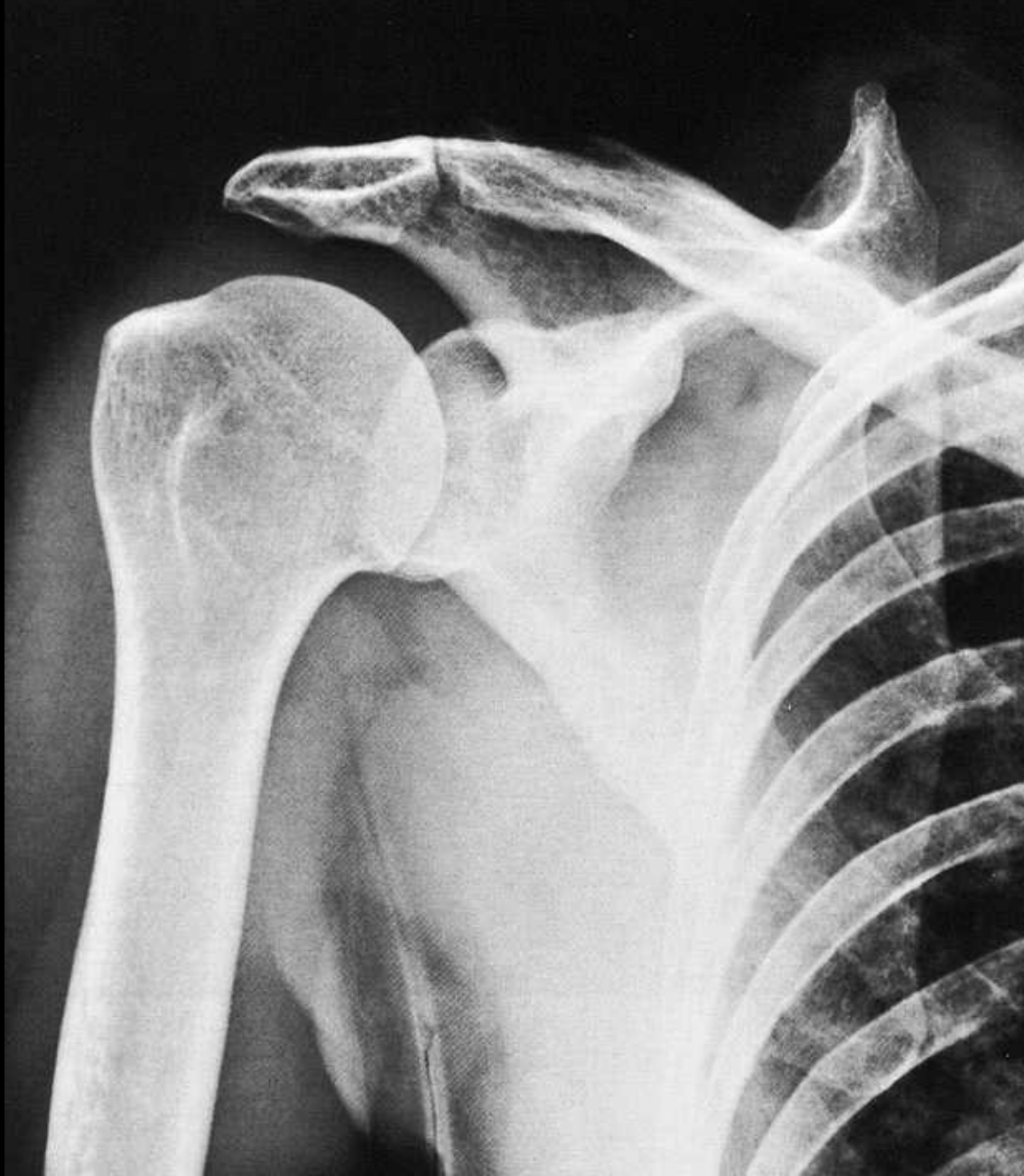

Right Elbow - AP XR - Plain



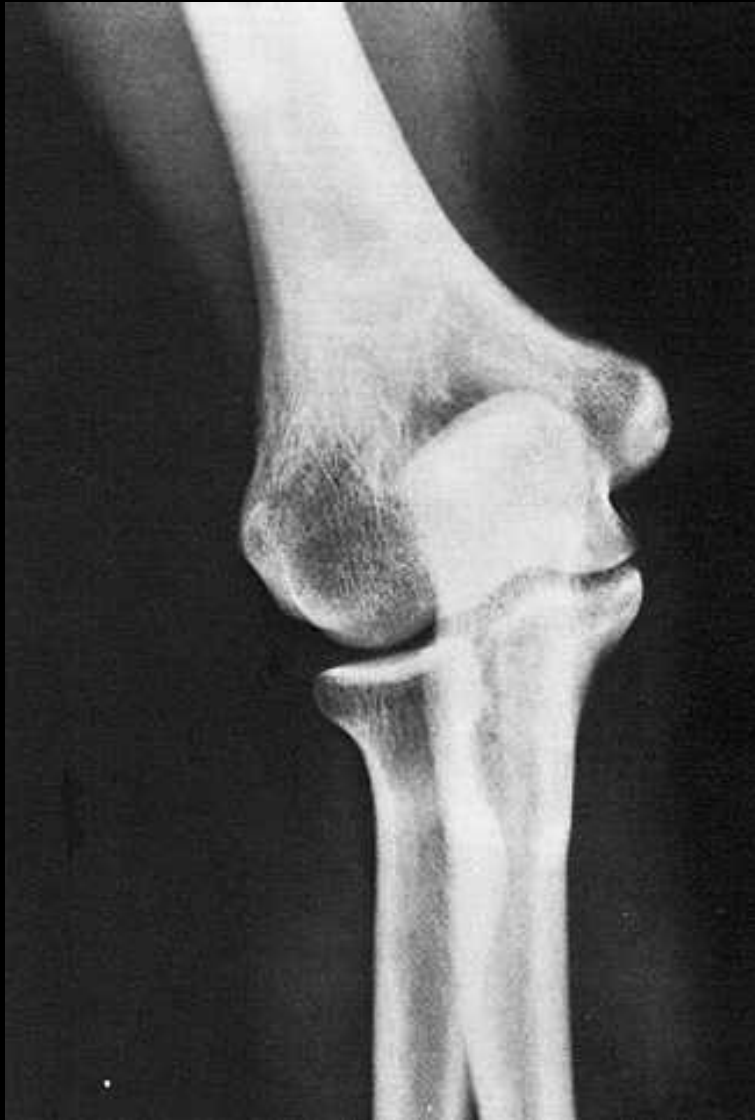

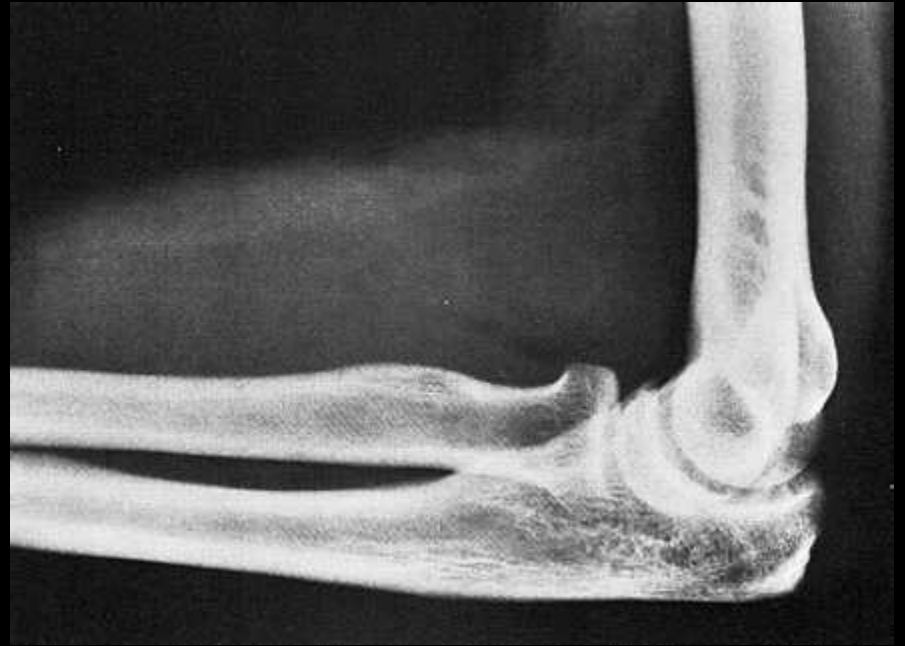

Right Hand- AP XR - Plain



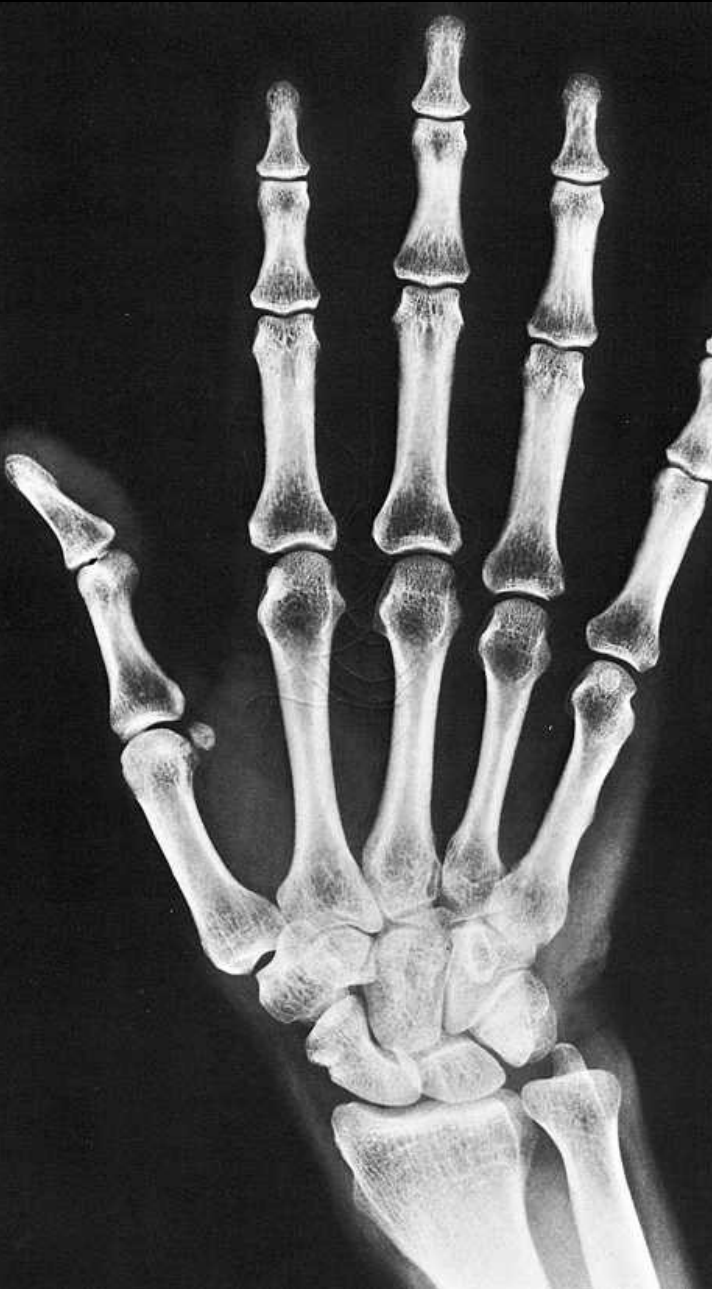

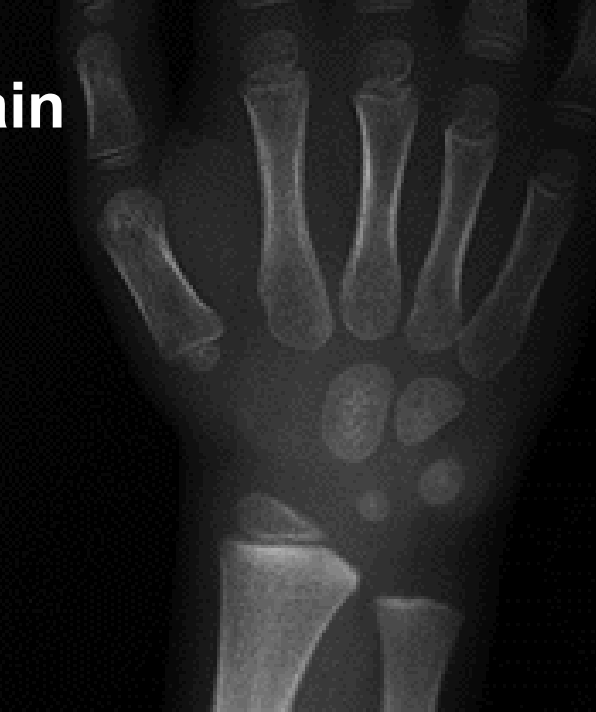

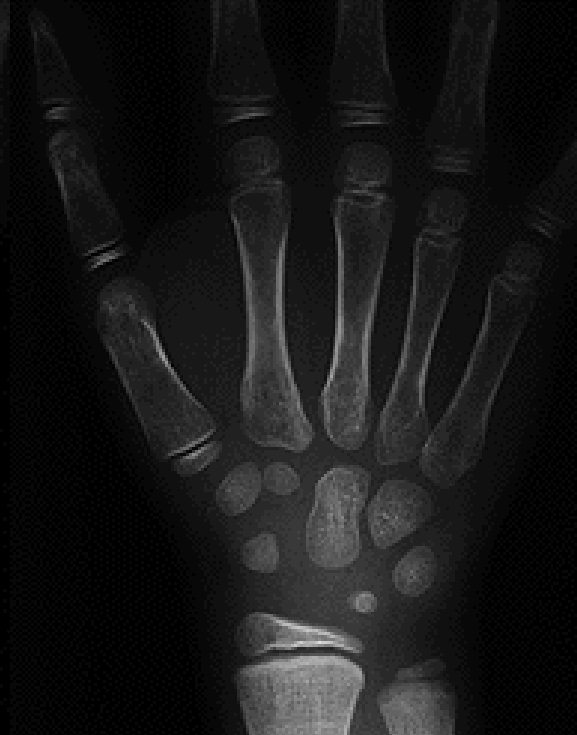

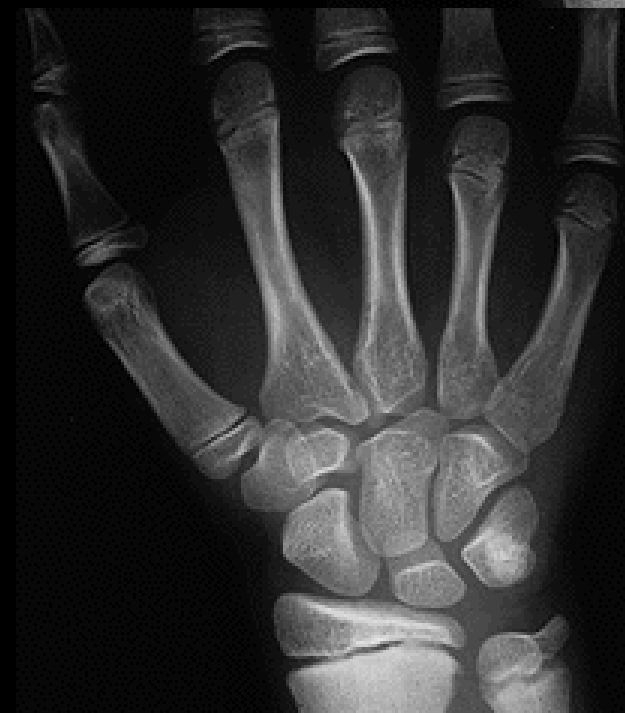

Pelvis – AP XR – Plain Film



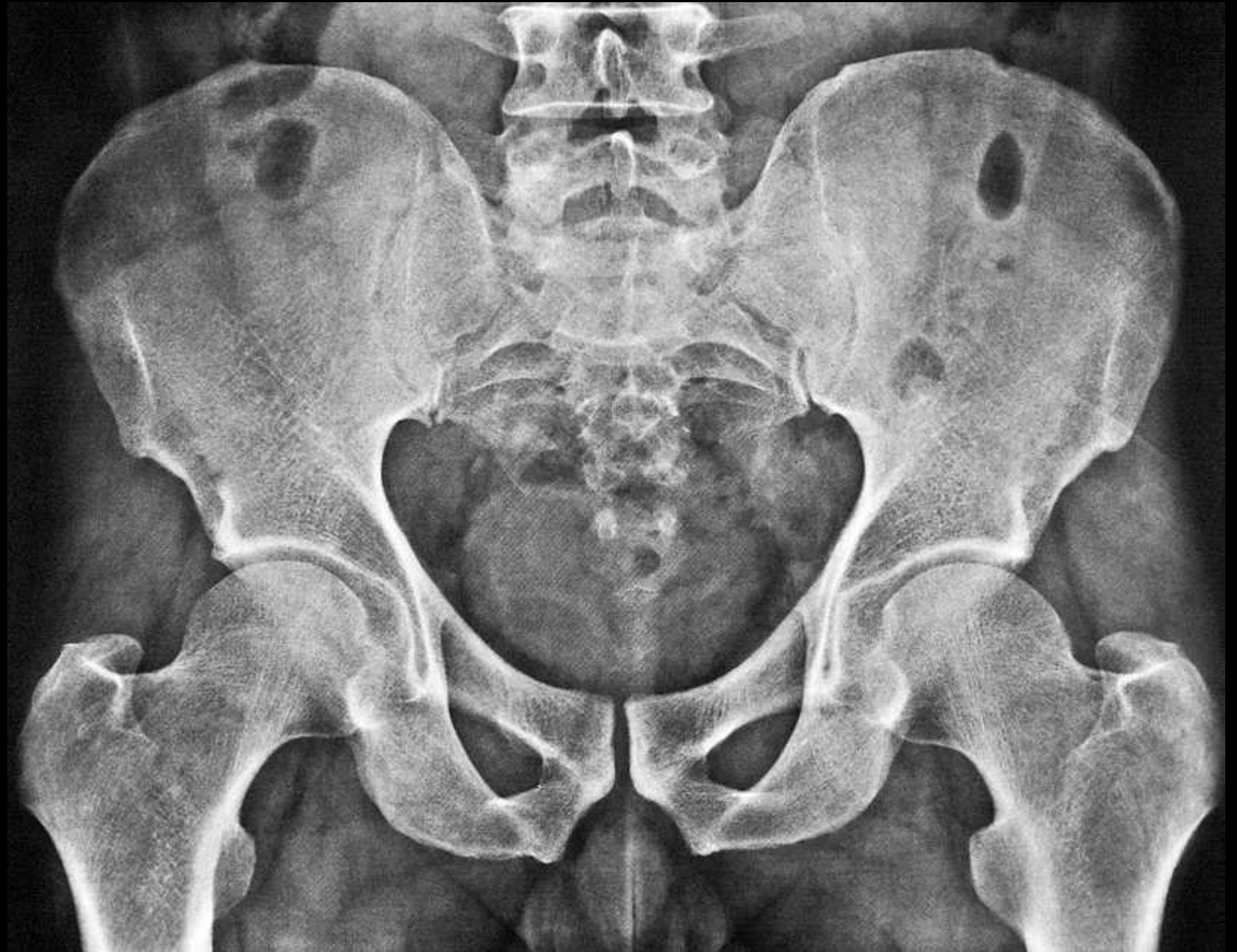

ART. GENUS – AP XR-Plain Film



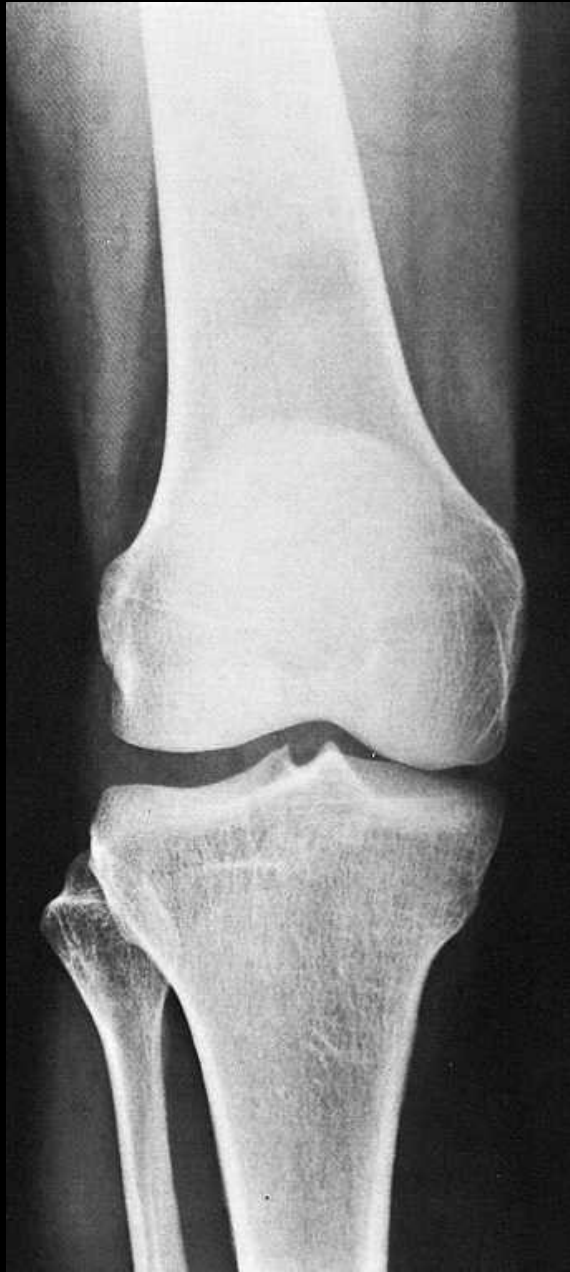

Lateral XR-Plain Film

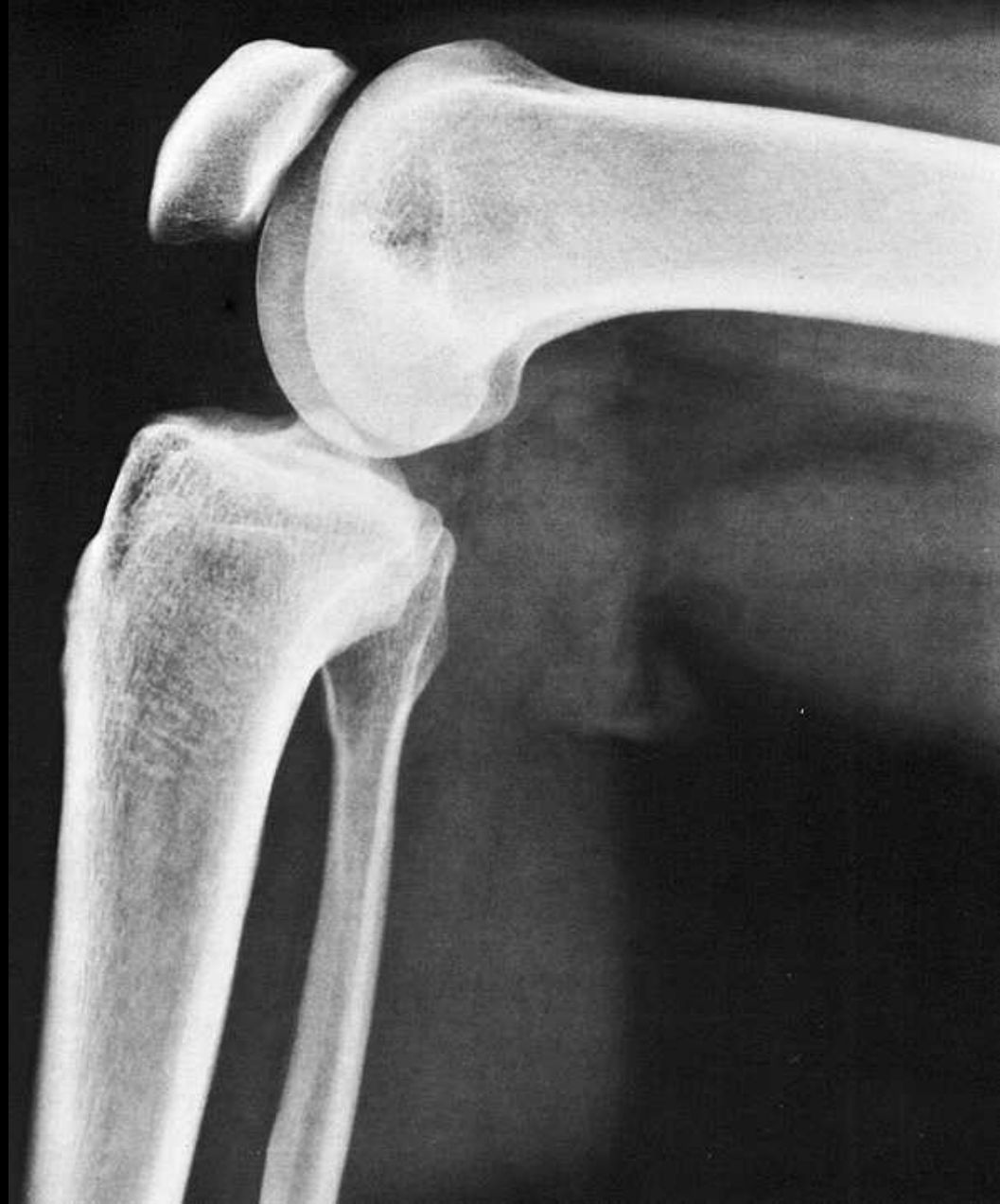

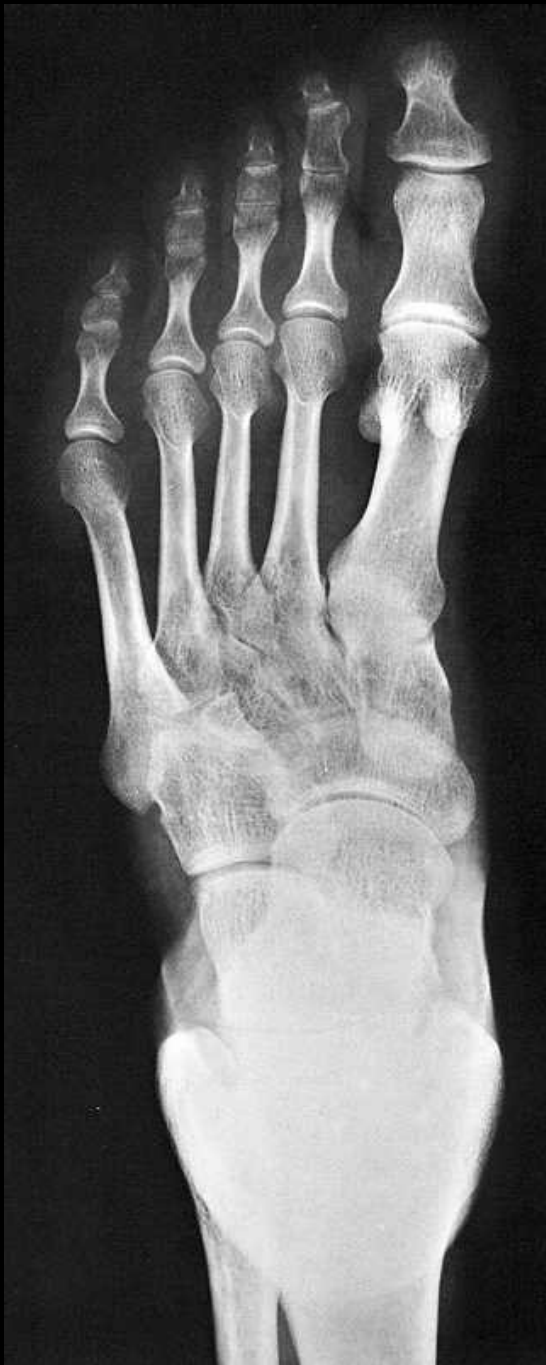

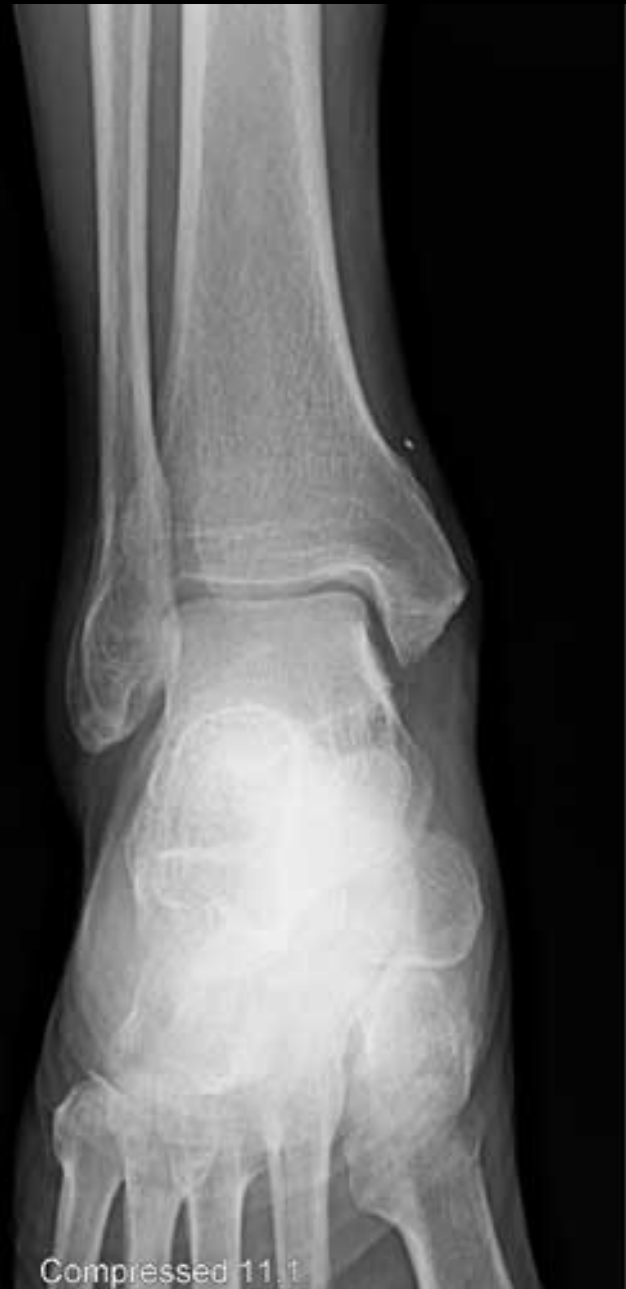

Lateral XR - Plain Film



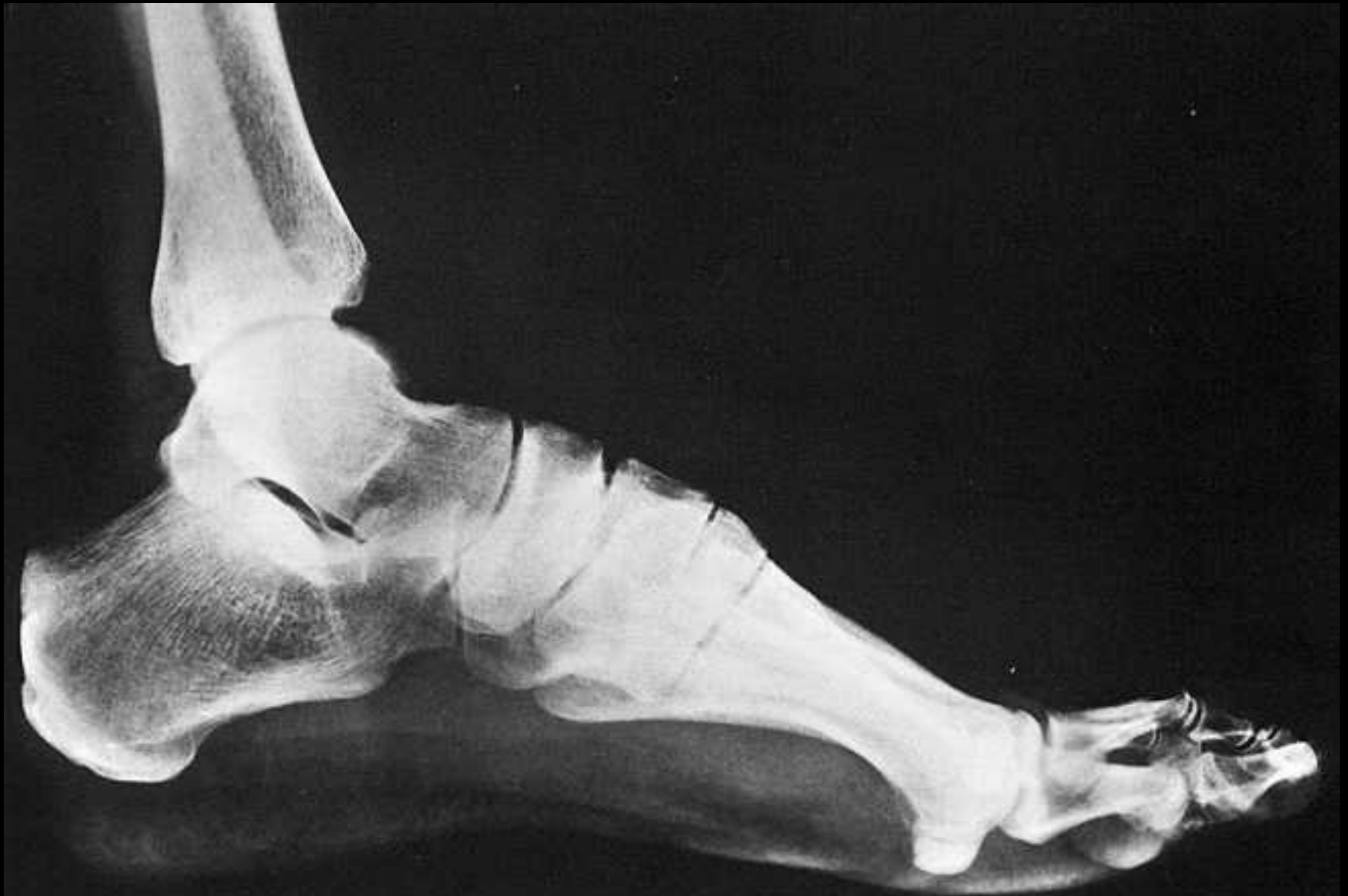

OESOPHAGOGGRAPHY



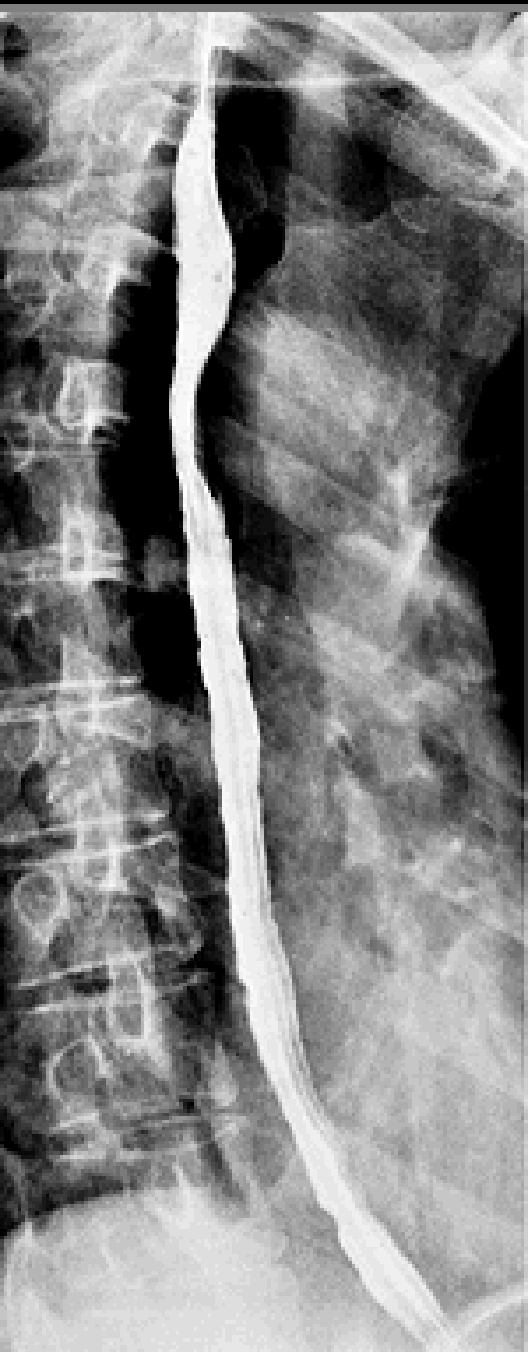

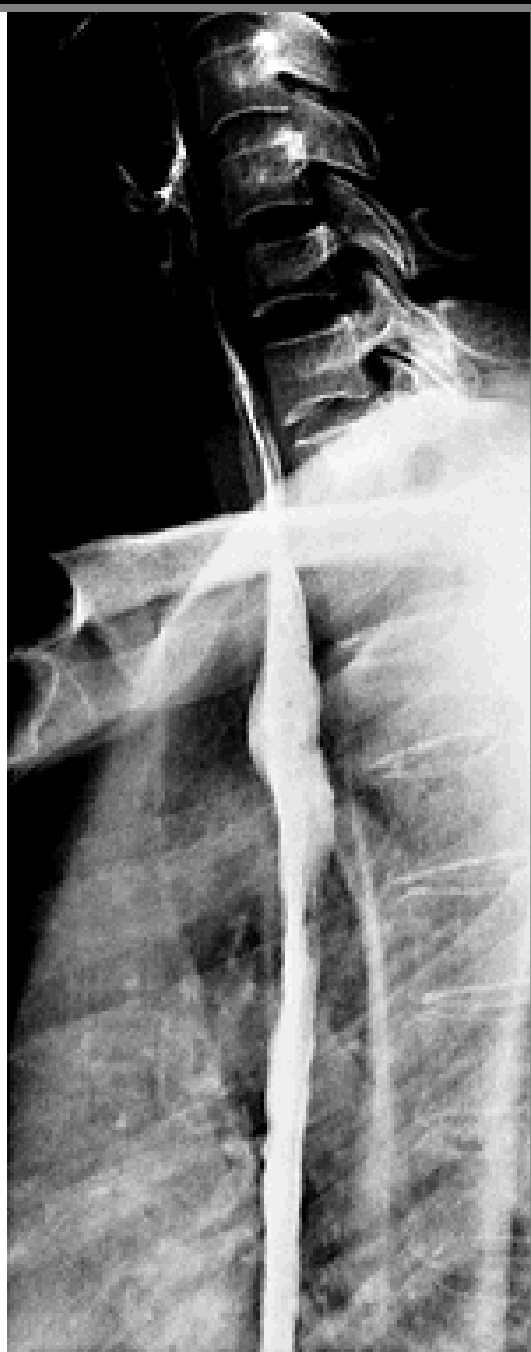

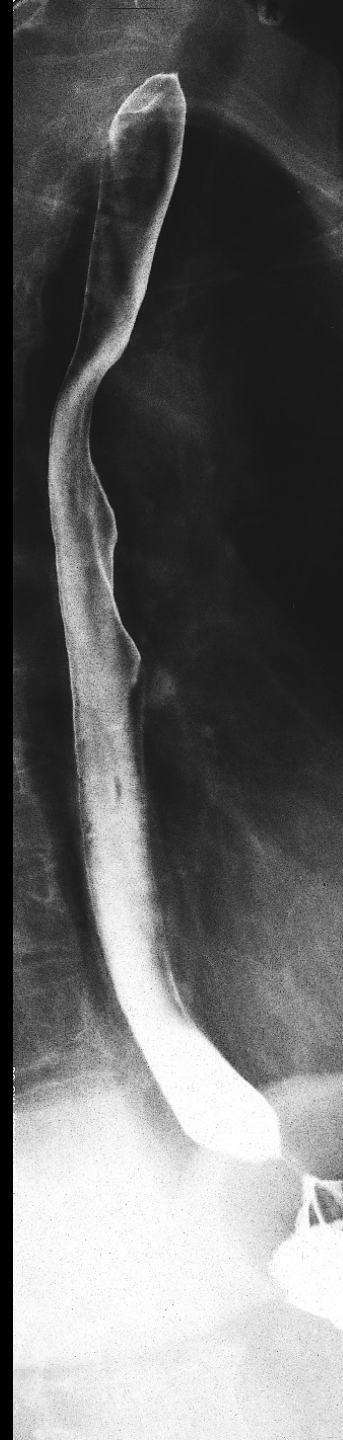

GASTROGRAPHY



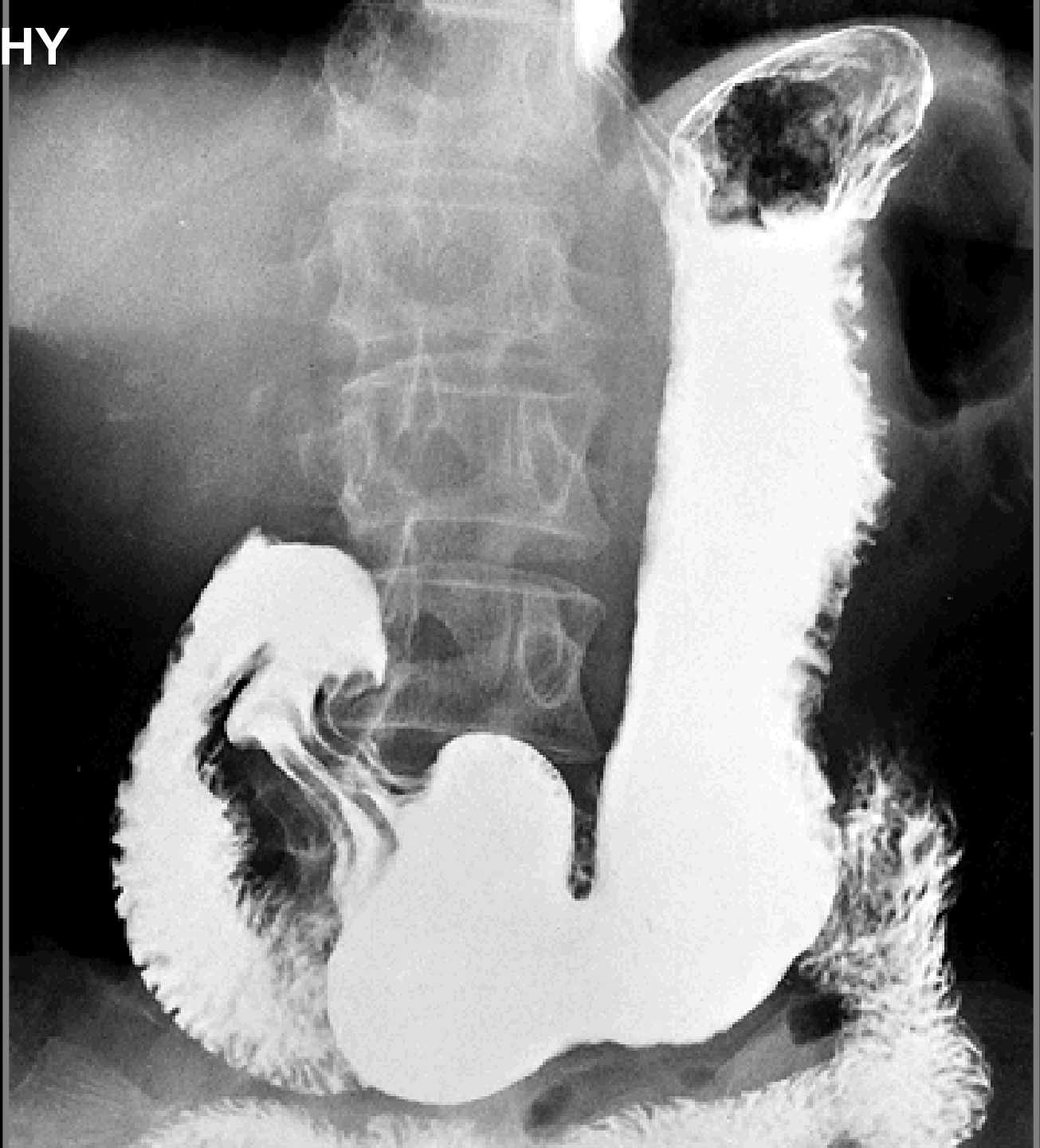

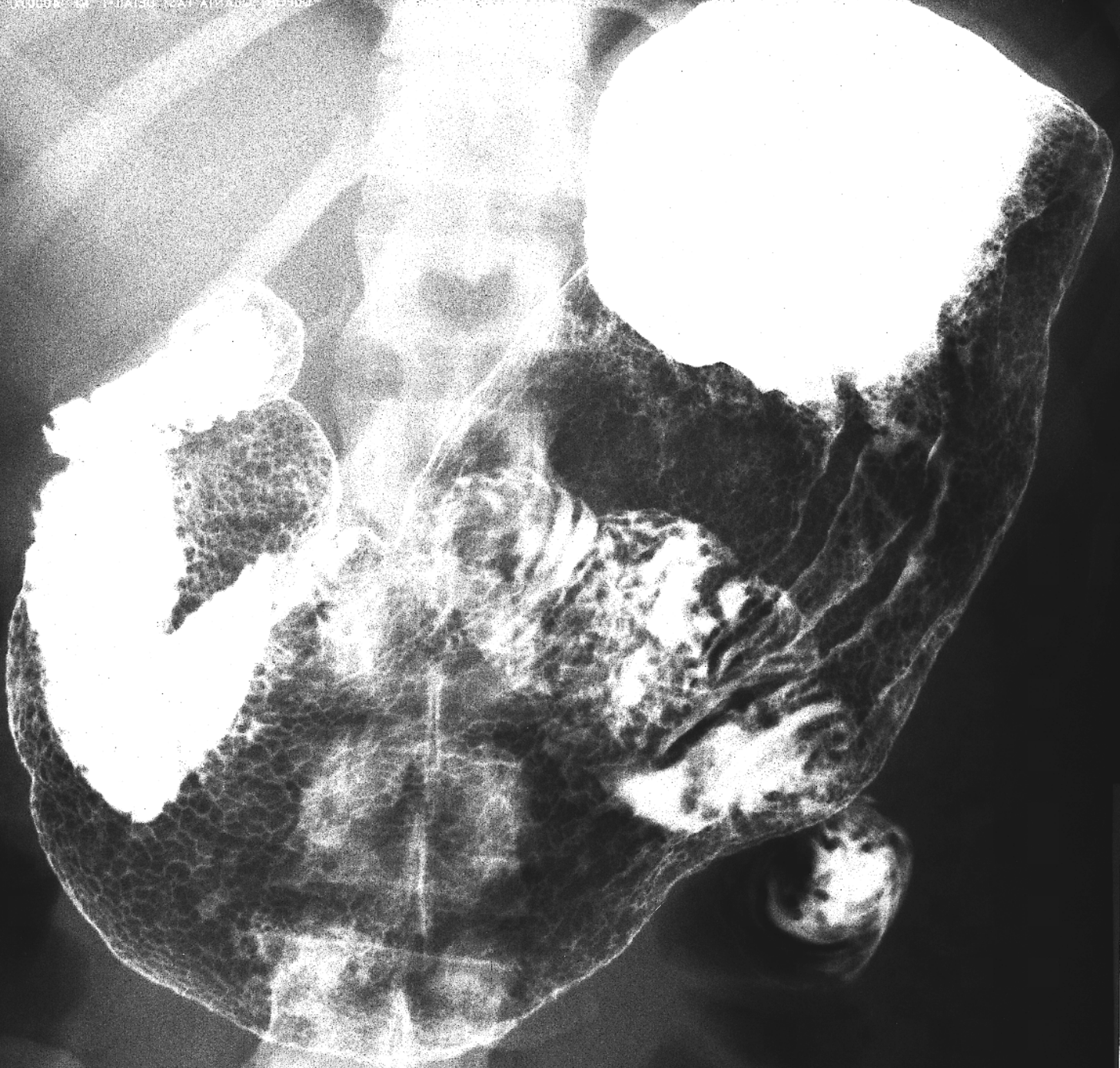

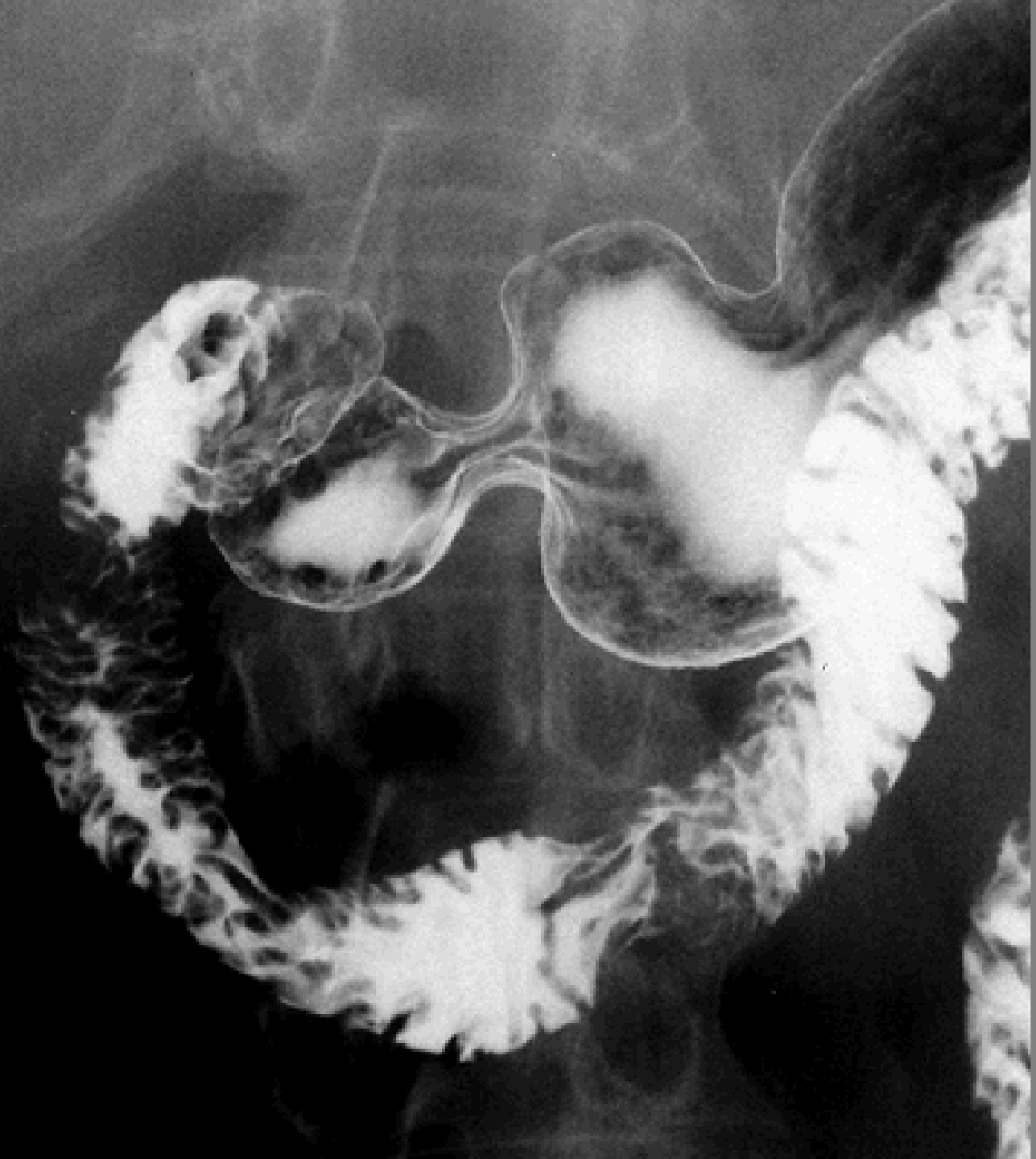

ENTEROCYCLYSIS



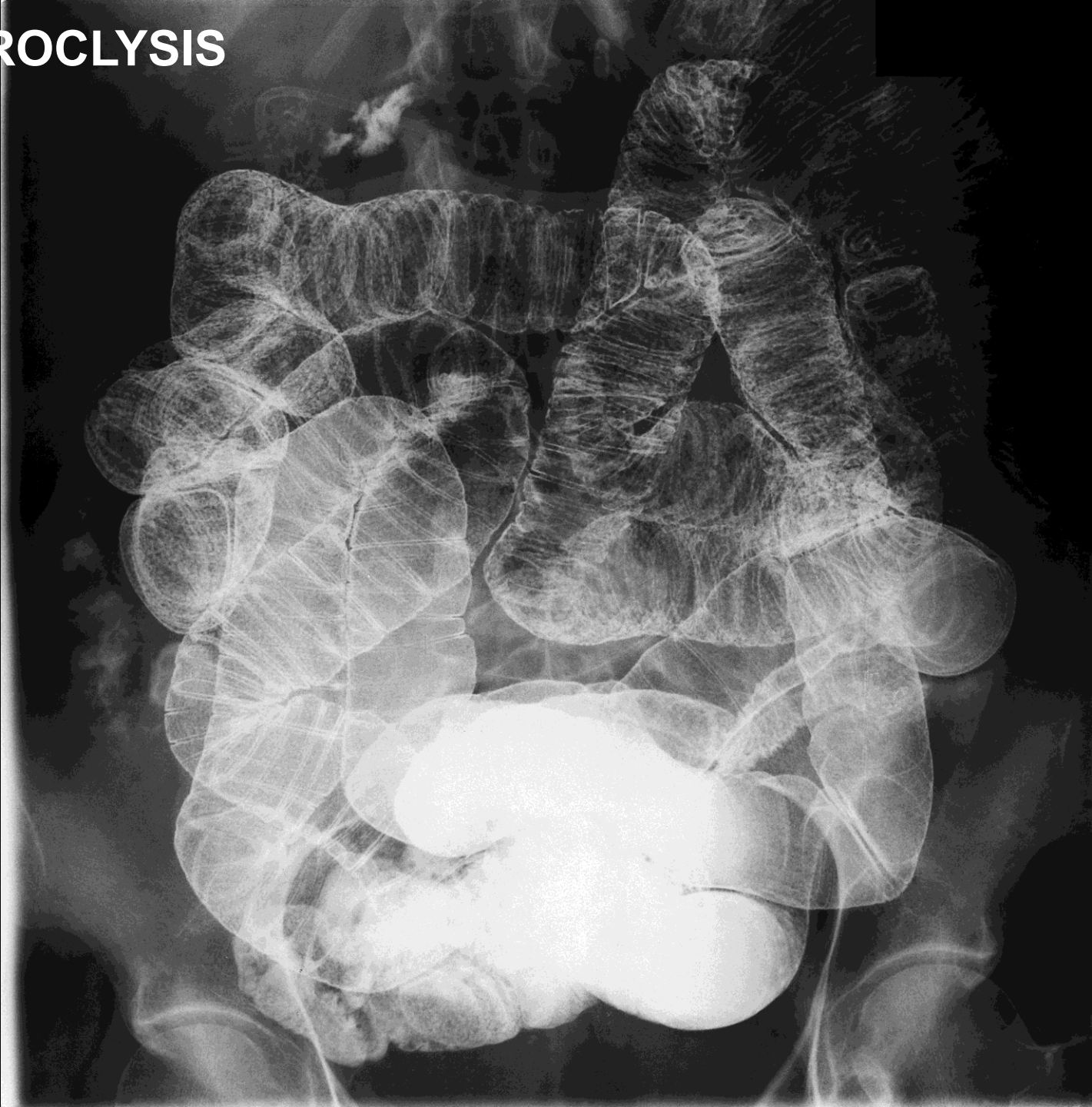

IRIGOGRAPHY (BARIUM ENEMA)

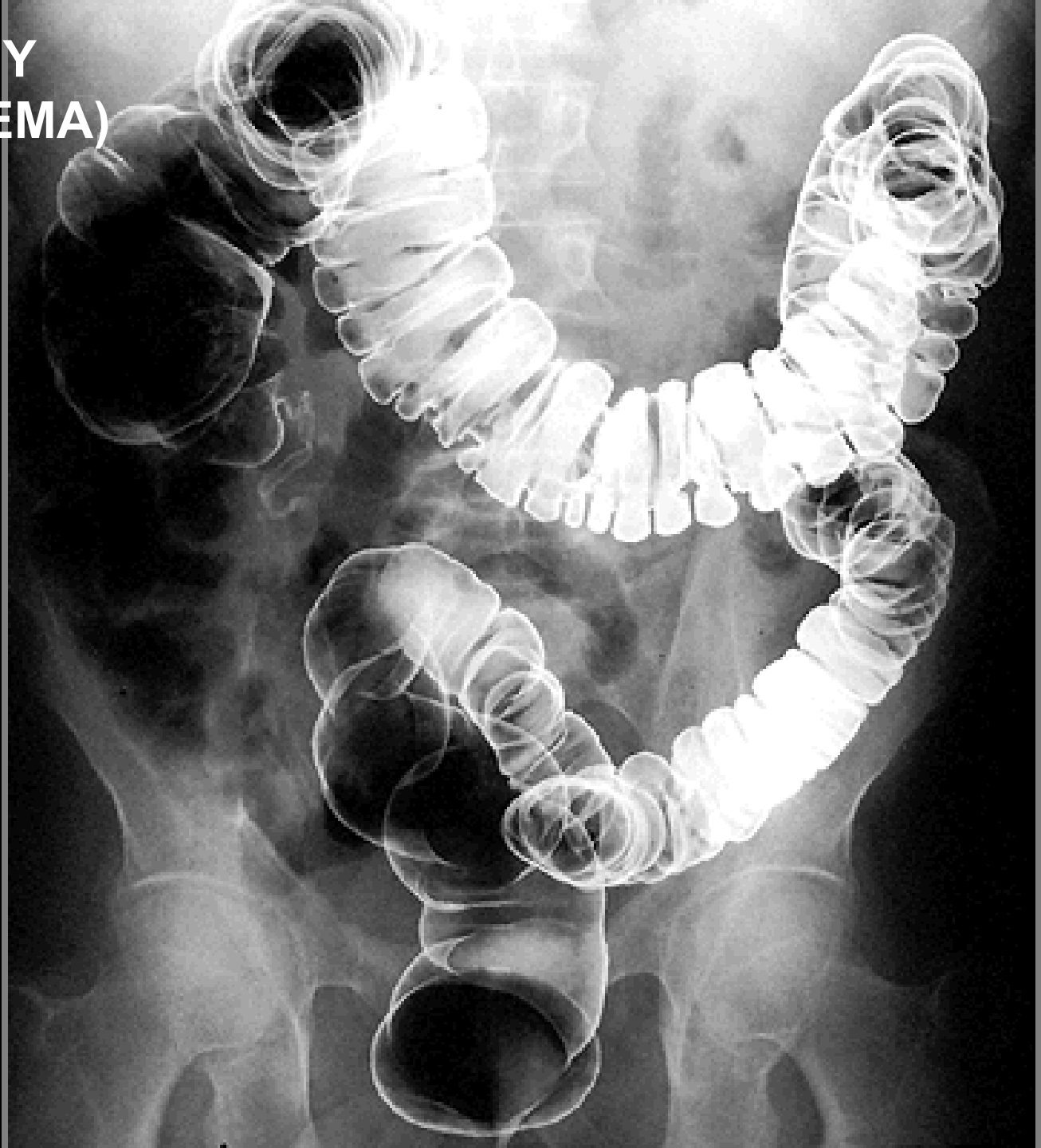

CHOLECYSTOGRAPHY

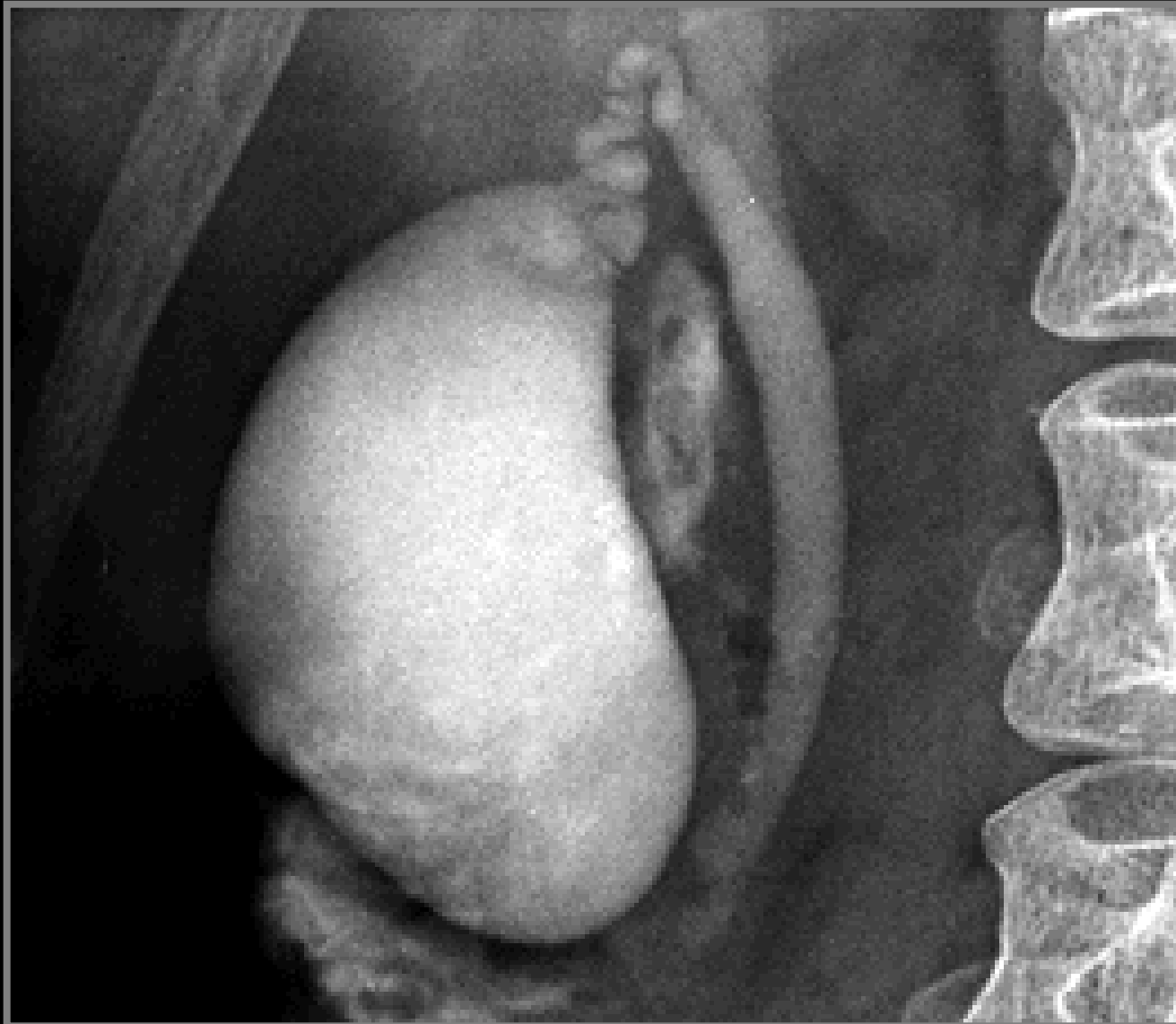

CHOLANGIOGRAPHY

DUPONT QUANTA FAST DETAIL-T 0B 400056



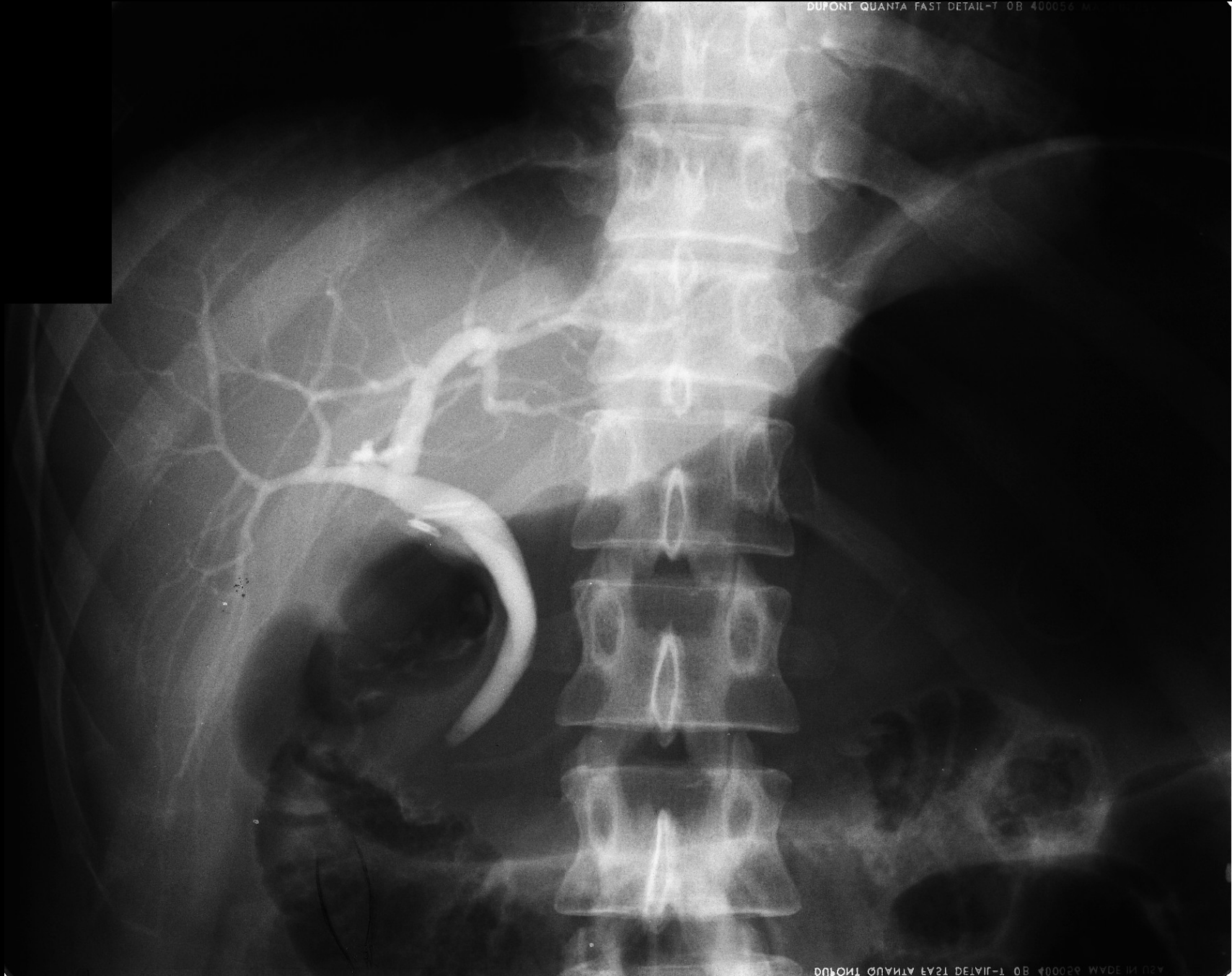

DUPONT QUANTA FAST DETAIL-T 0B 400056



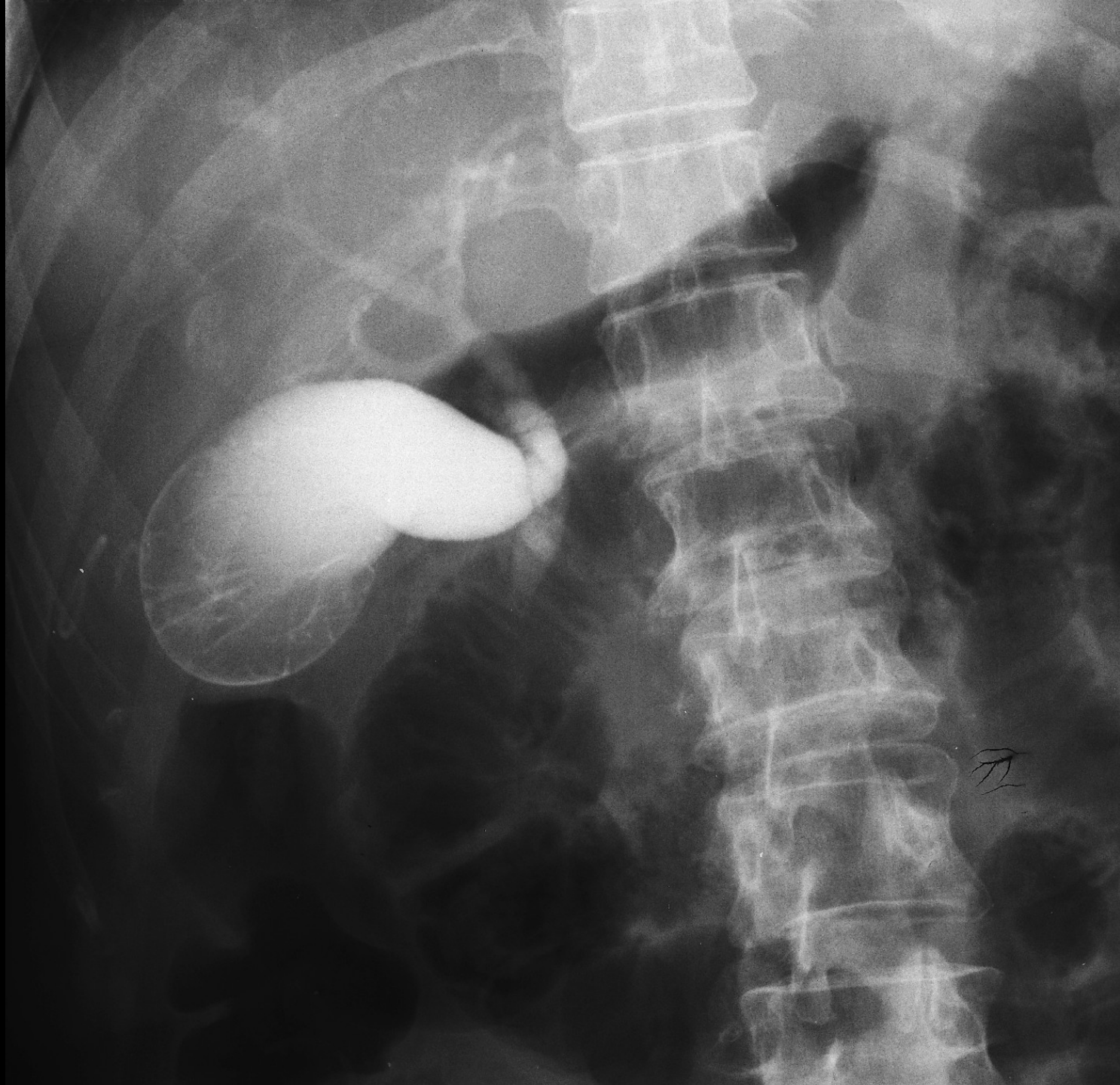

ENDOSCOPIC RETROGRADE CHOLEDOCHOGRAPHY



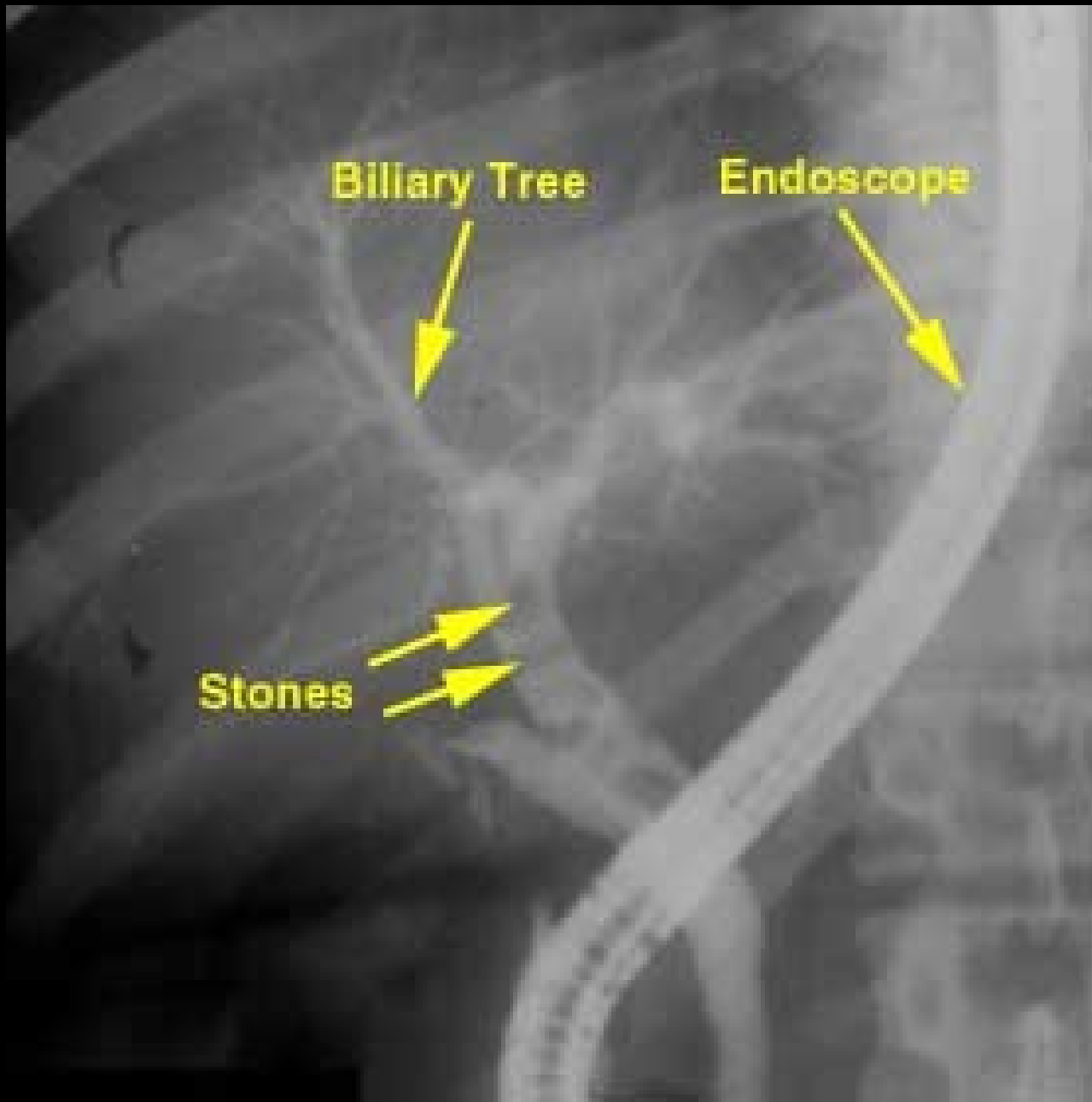

ERCP – endoscopic retrograde cholangiopancreatography



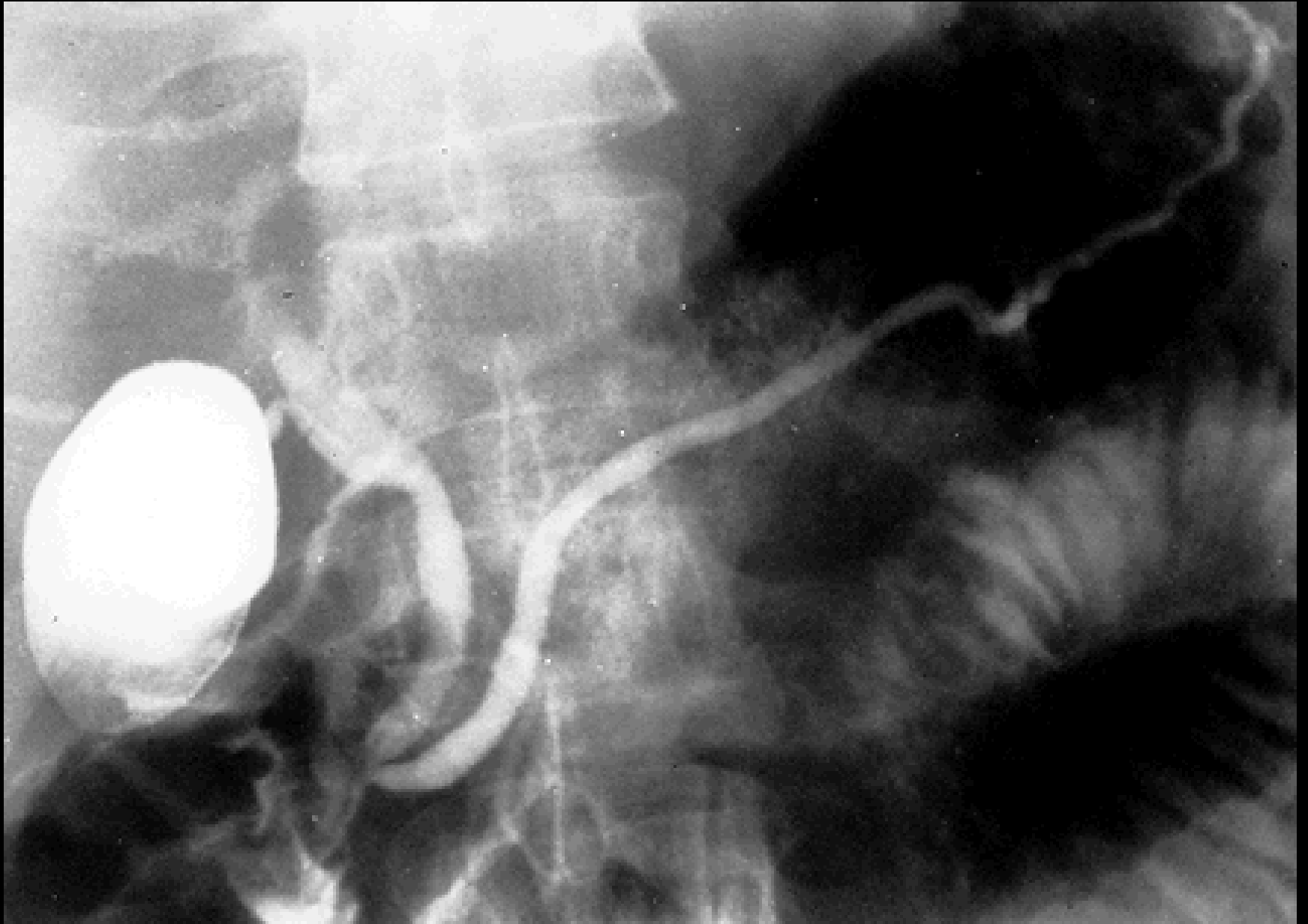

**INTRAVENOUS
UROGRAPHY
(PYELOGRAPHY)**



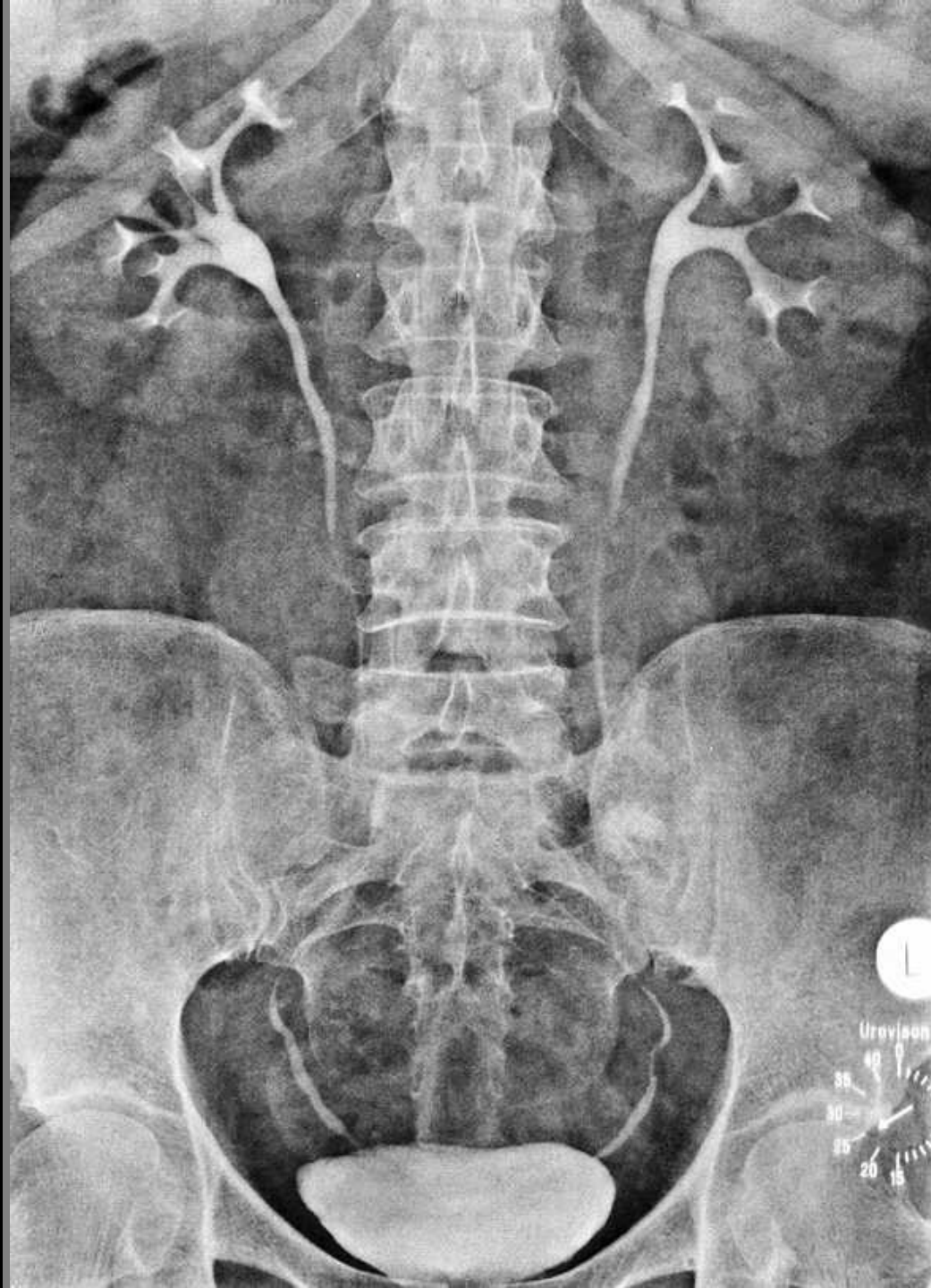

**ASCENDING
(RETROGRADE)
PYELOGRAPHY**



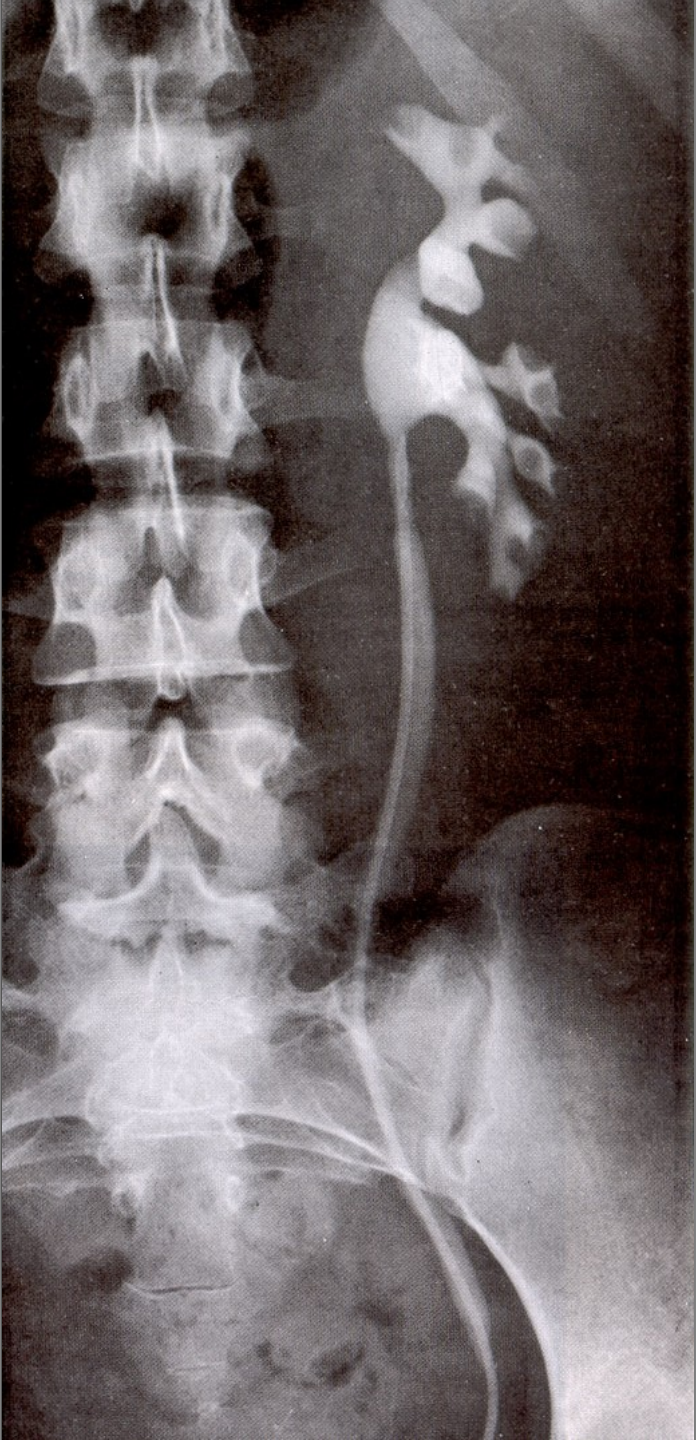

CYSTOGRAPHY

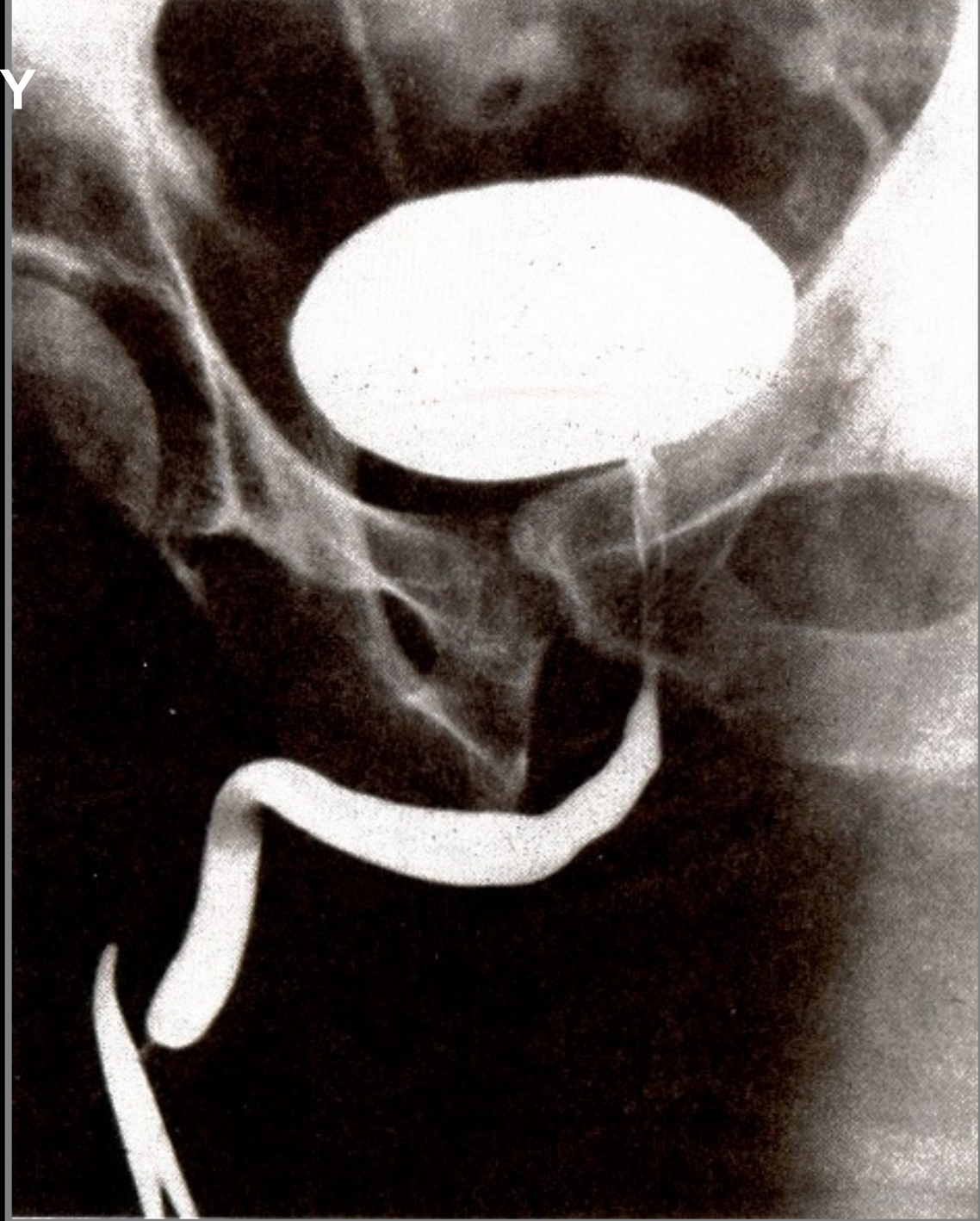

HYSTEOSALPINGOGRAPHY



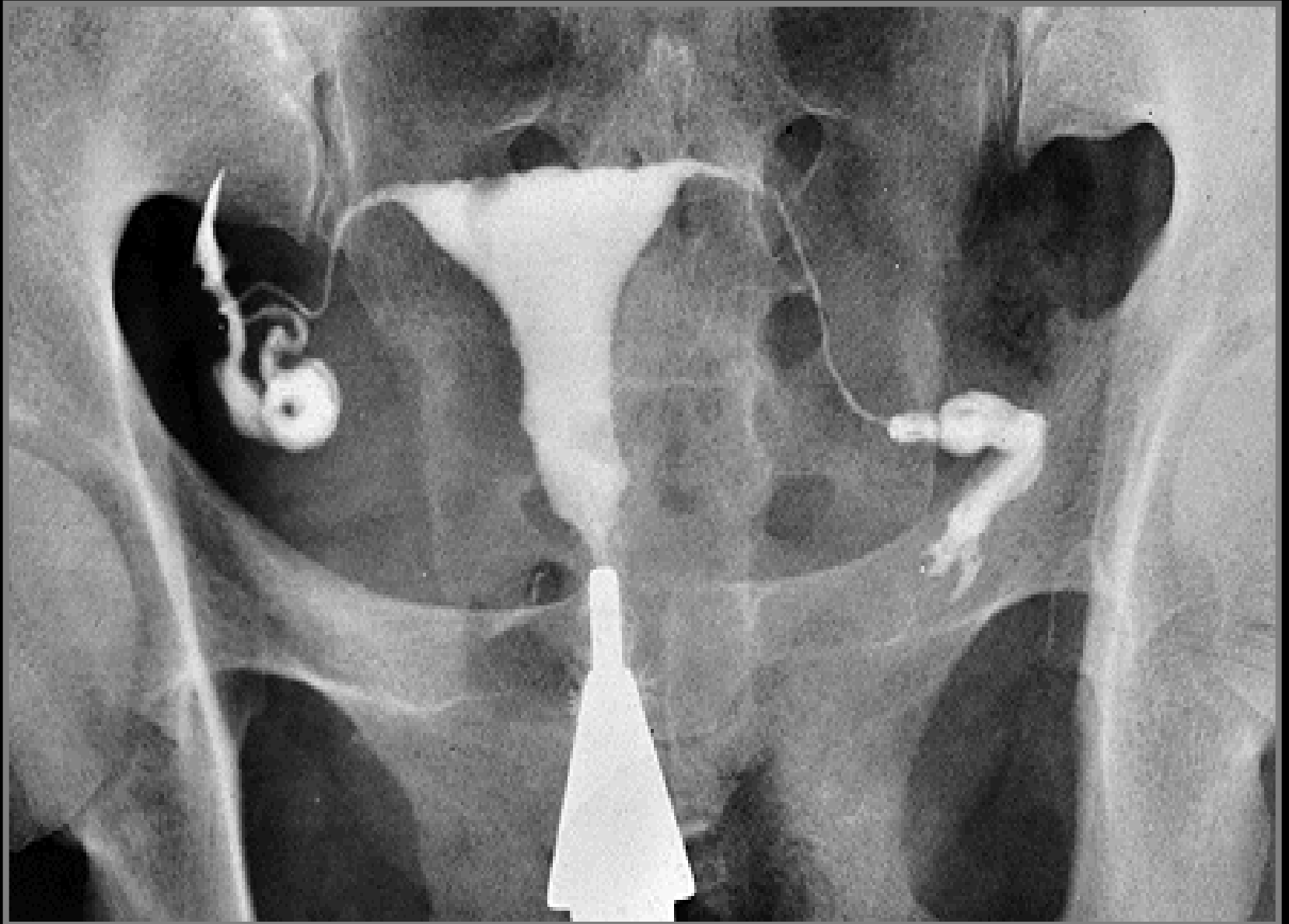

SEMINAL VESICULOGRAPHY







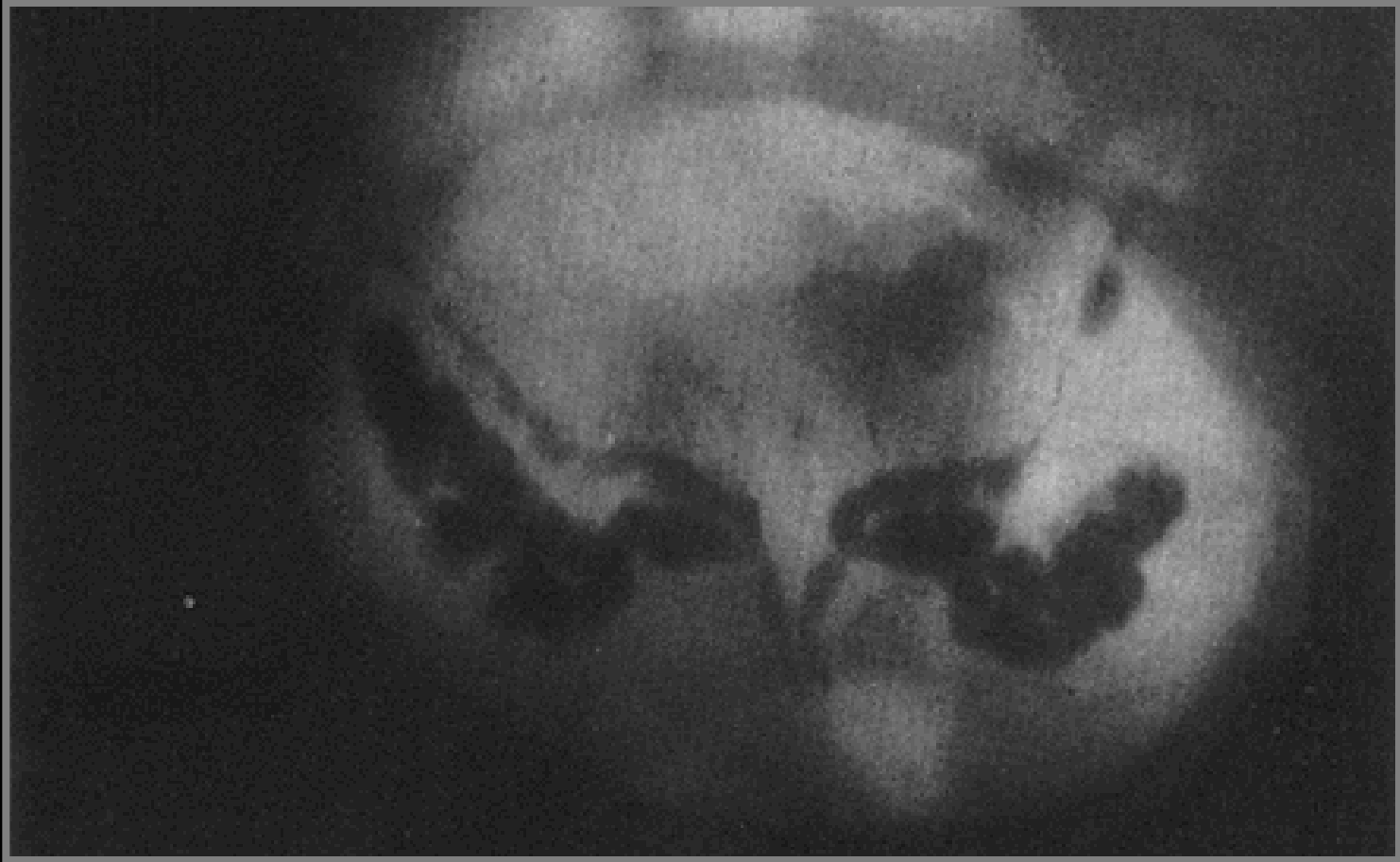

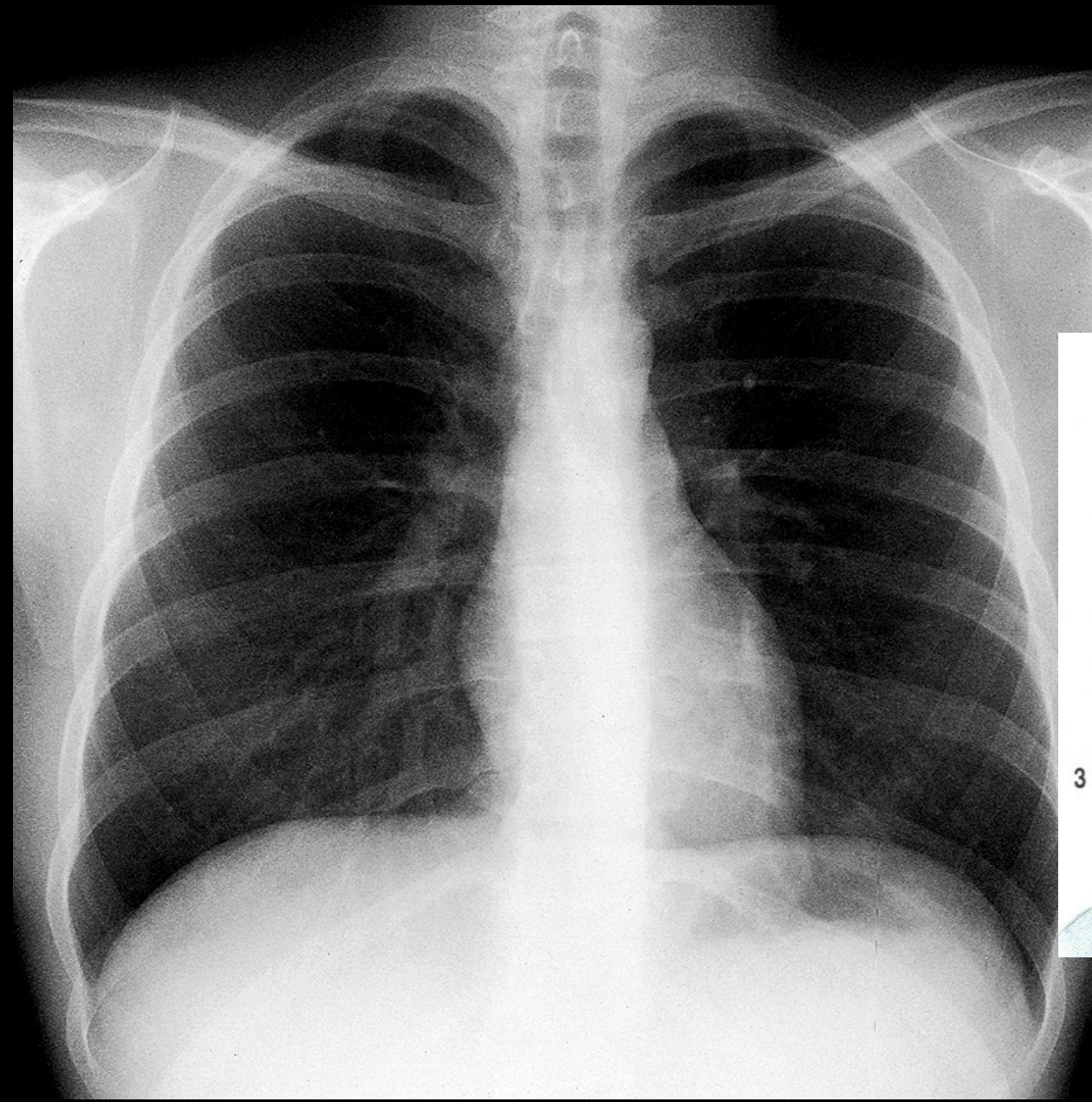

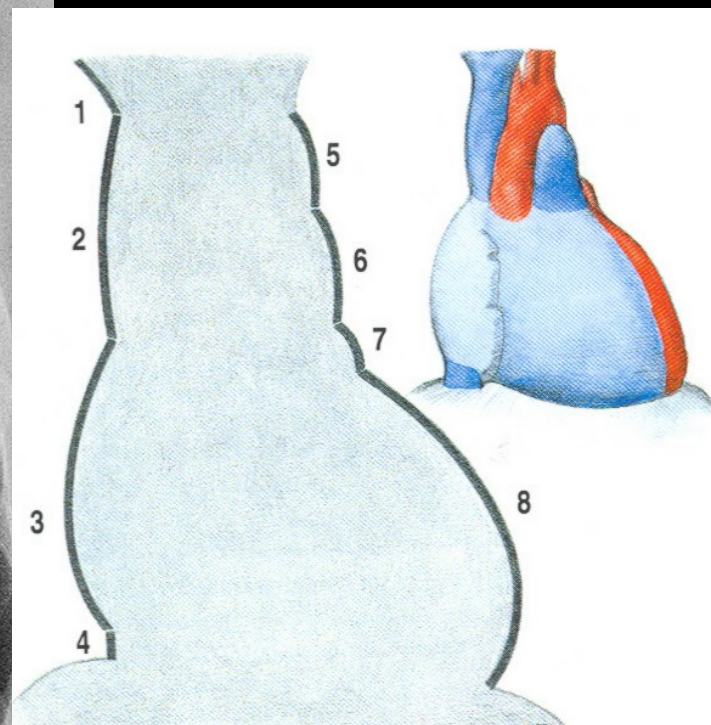

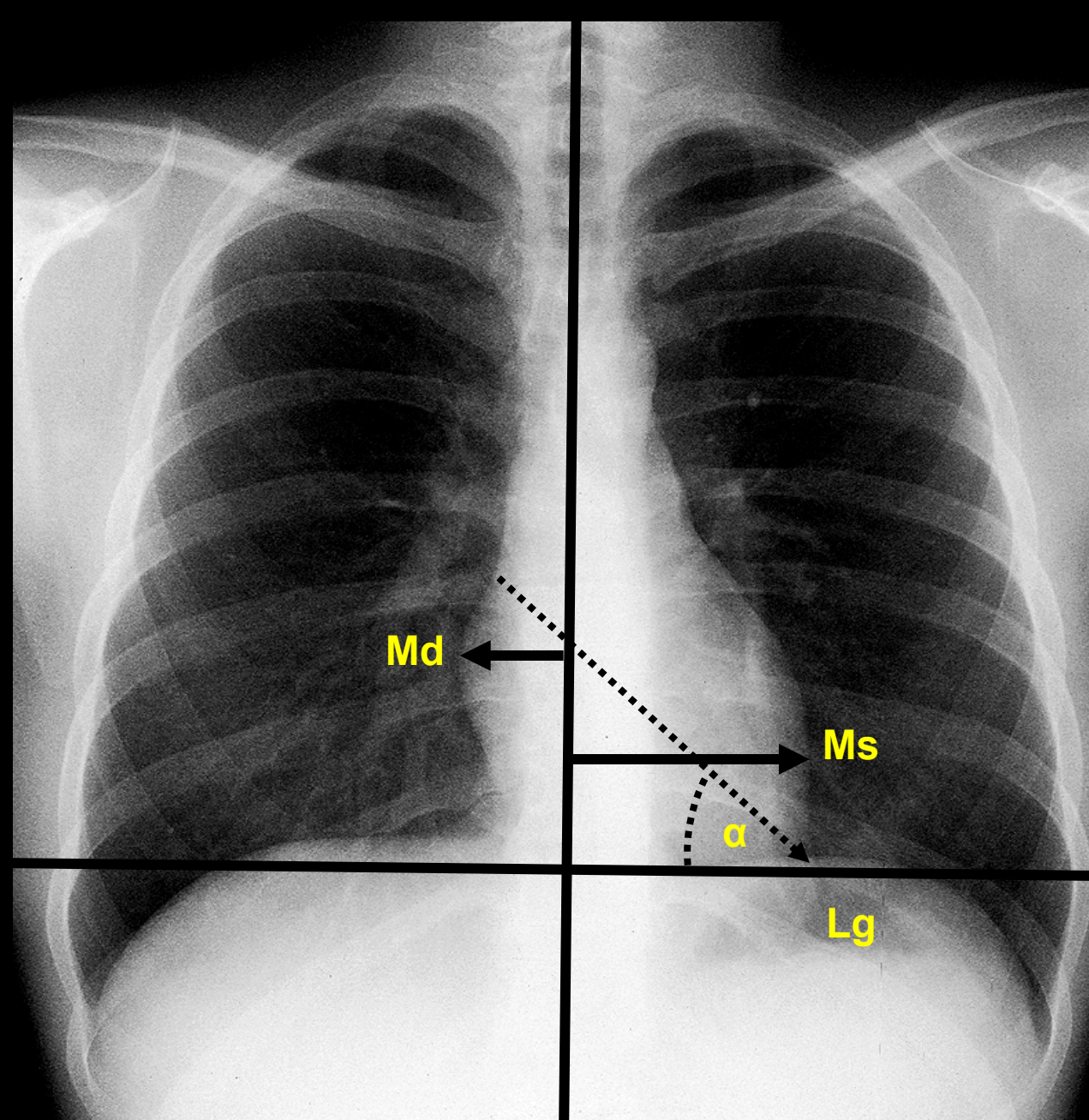

Md - distantia mediodextra
4 - 4,5 cm

Ms - distantia mediosinistra
8 - 9 cm

Transverse line of the heart
 $Md + Ms = 15 \text{ cm}$

Lg (longitudo) - length of the heart

α - inclination of the heart
 $= 45^\circ$

horizontal line

median plane

LEFT CORONARY ARTERY – RIGHT ANTERIOR OBLIQUE VIEW



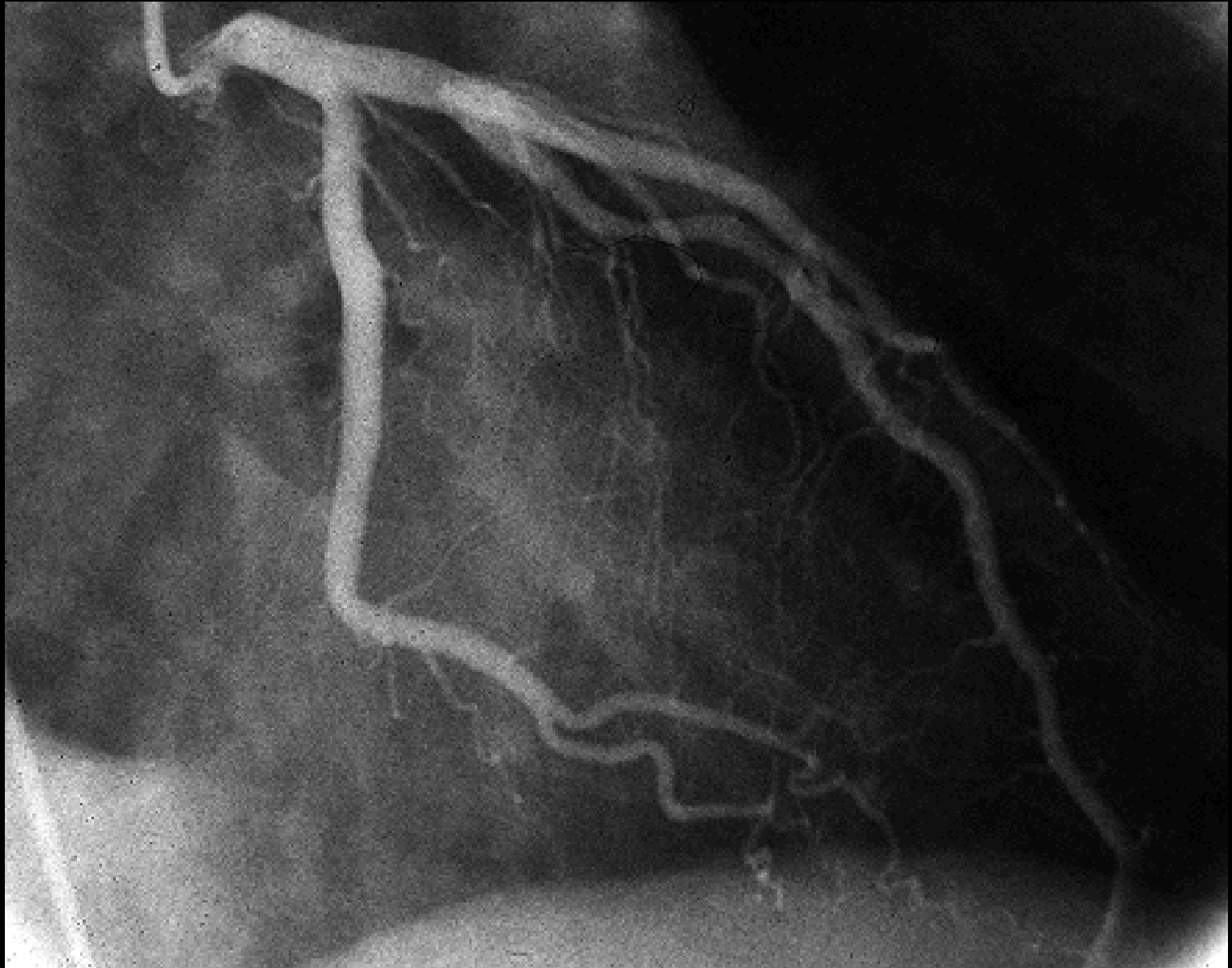

RIGHT CORONARY ARTERY – LEFT ANTERIOR OBLIQUE VIEW



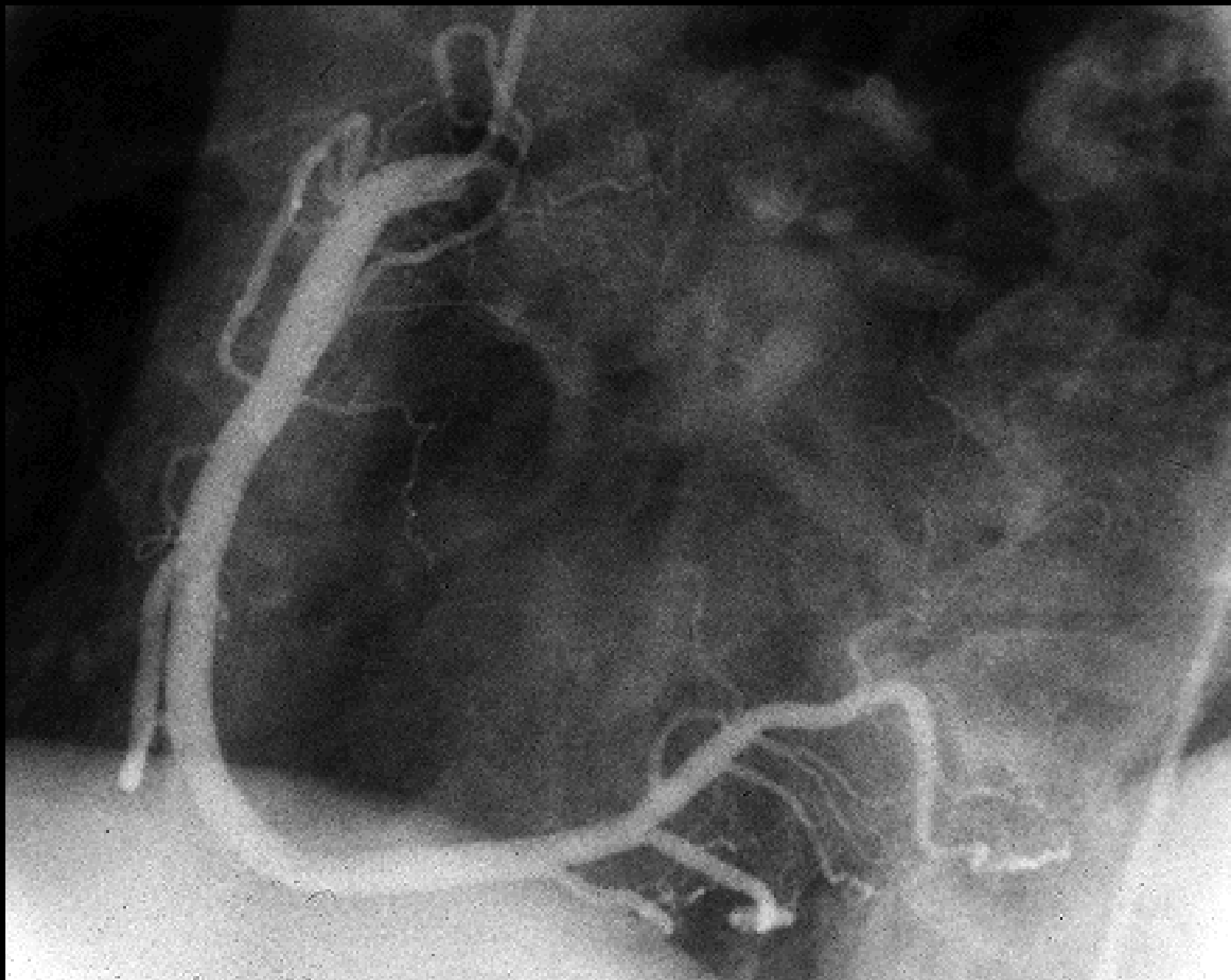

AORTOGRAPHY



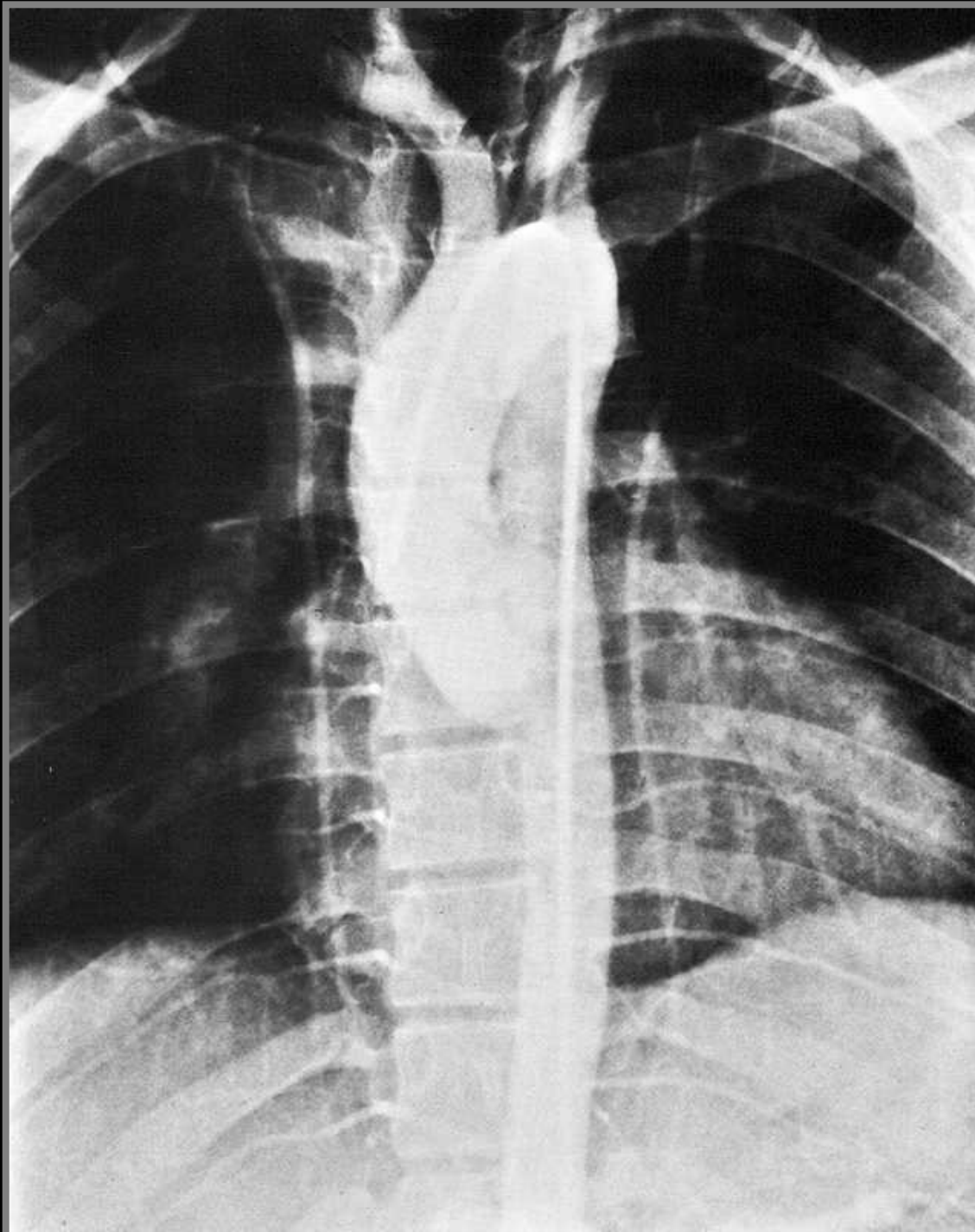

CAROTID ANGIOGRAPHY

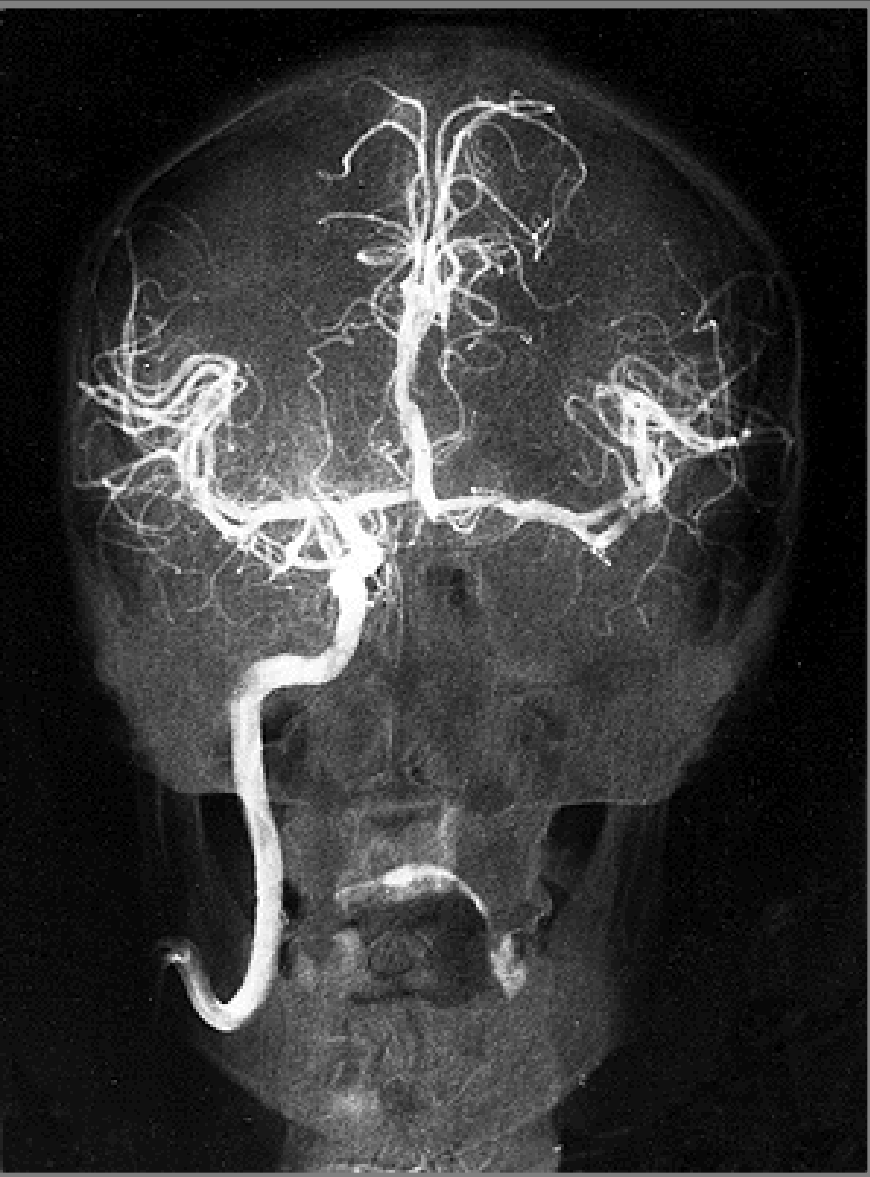

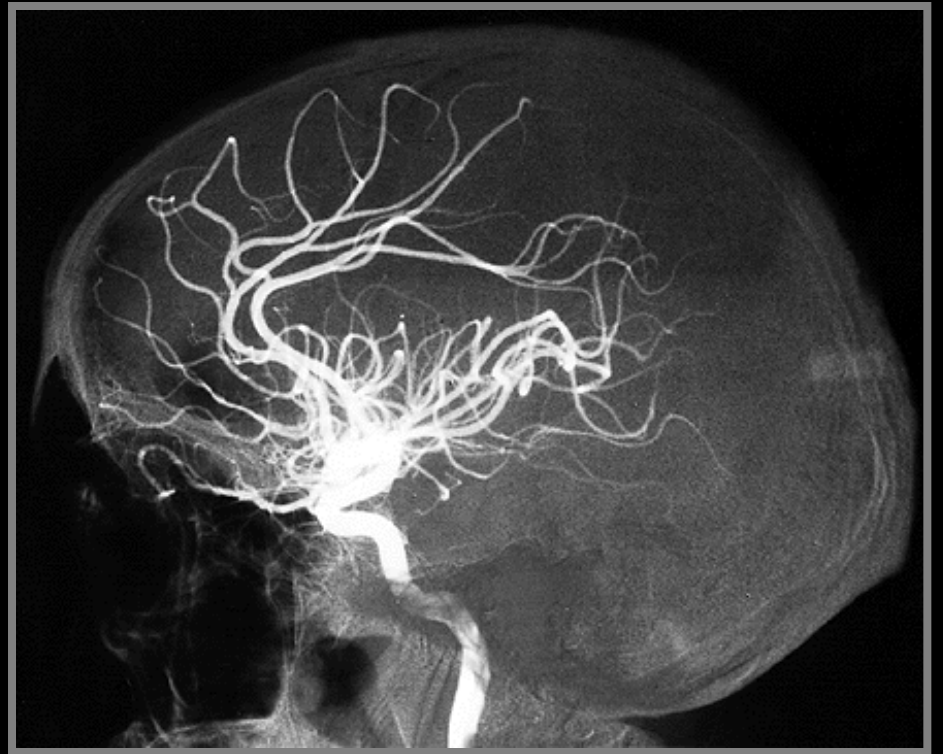

VERTEBRAL ANGIOGRAPHY



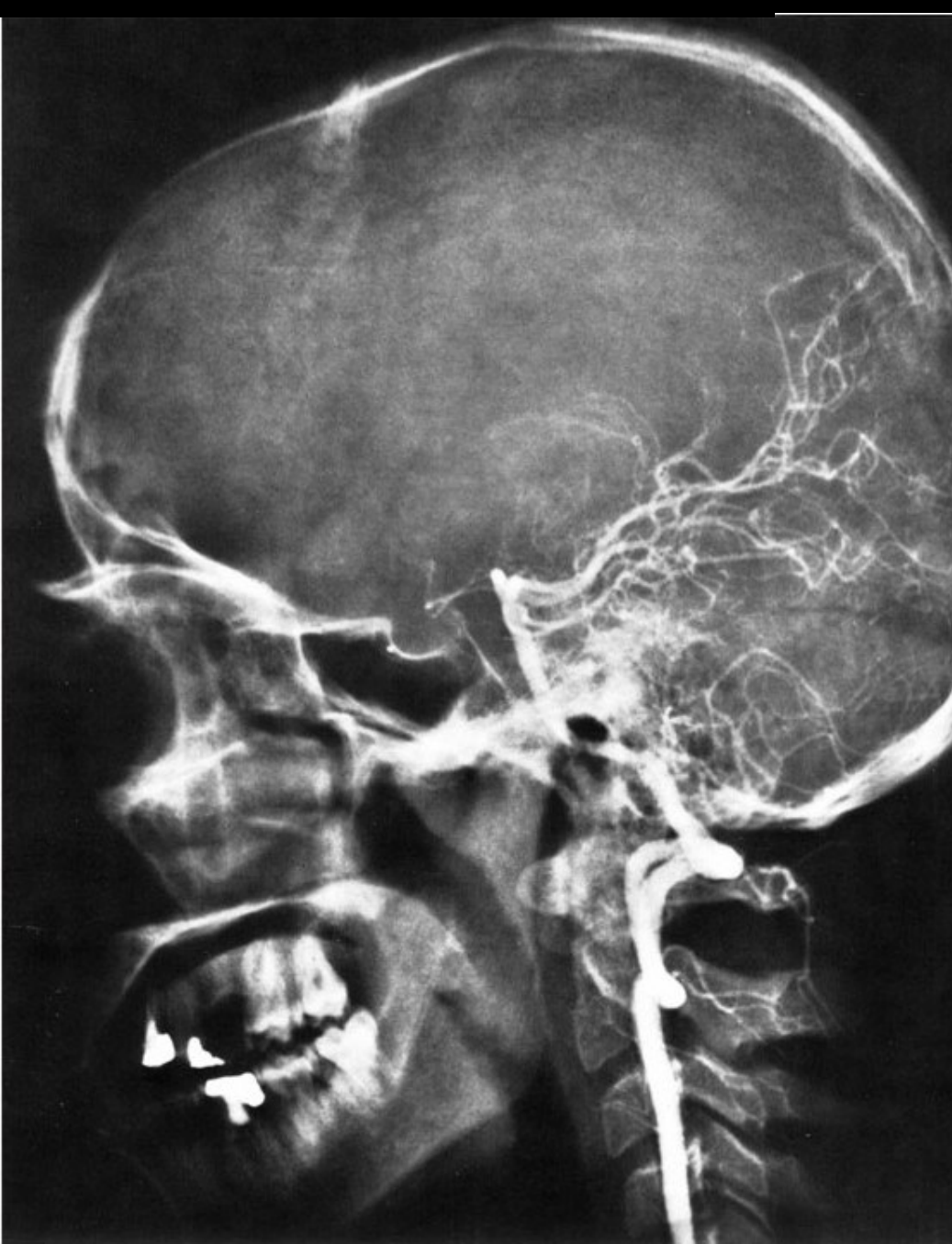

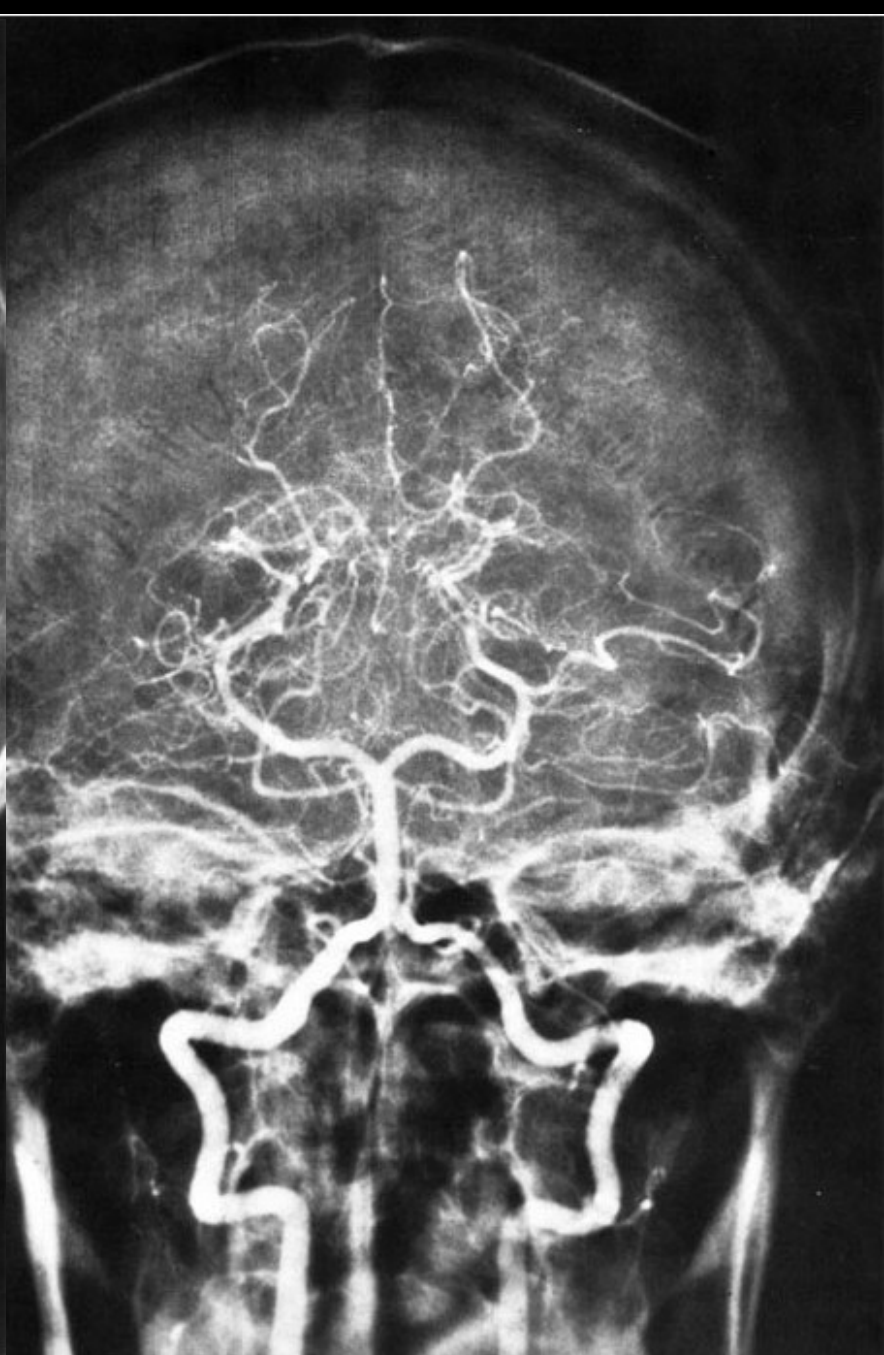

**VENOGRAPHY
(PHLEBOGRAPHY)**

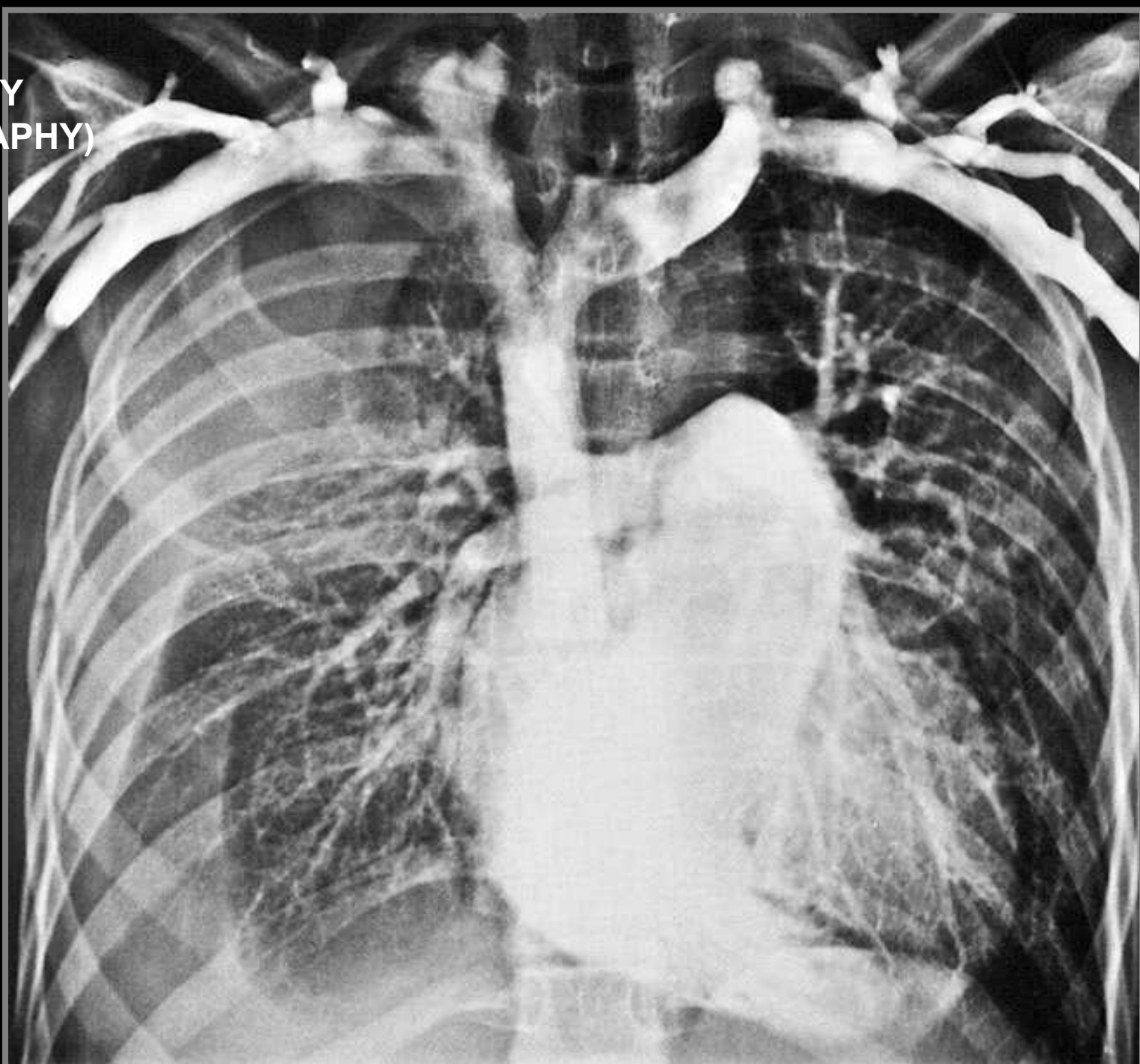

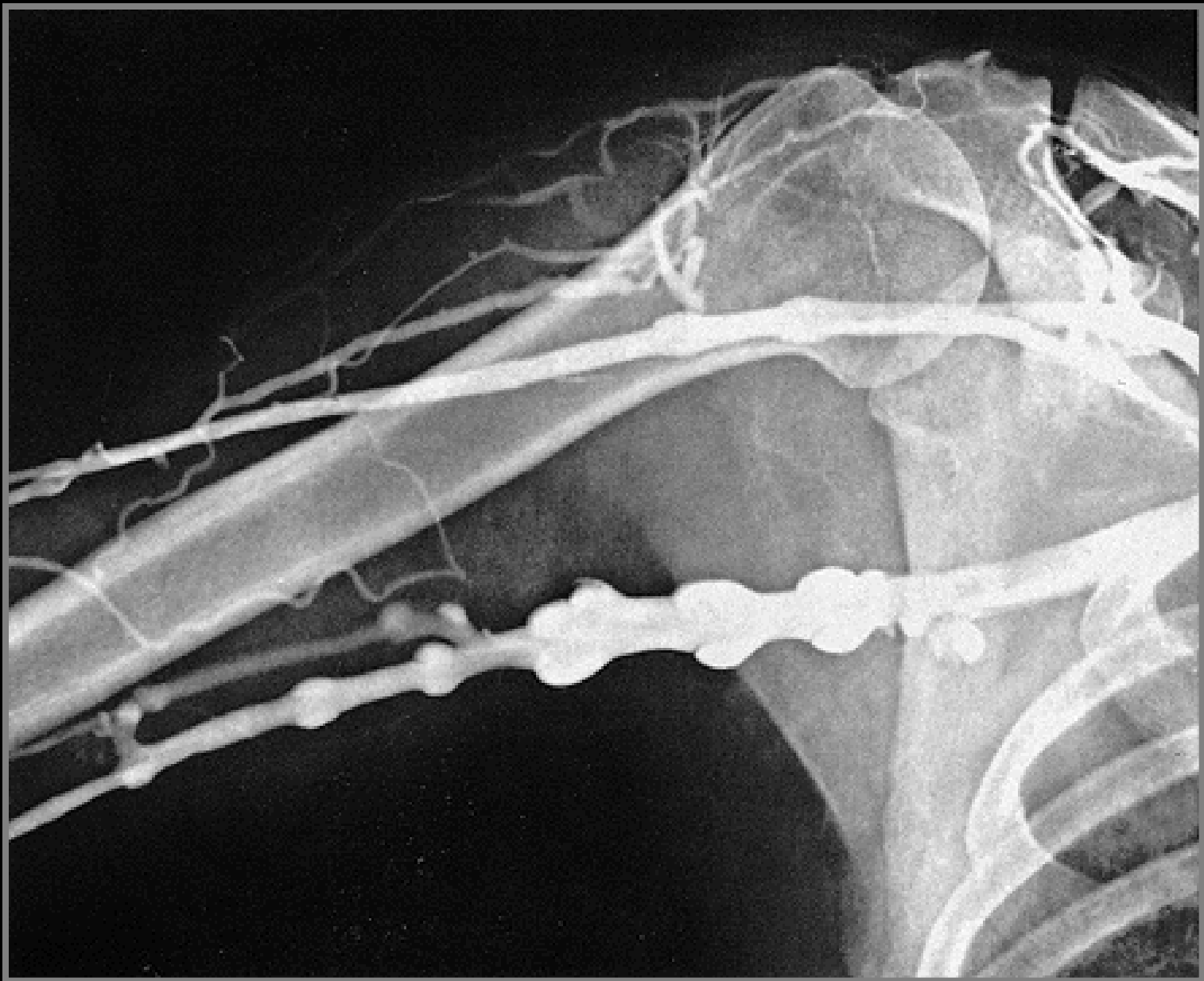

LYMPHOGRAPHY



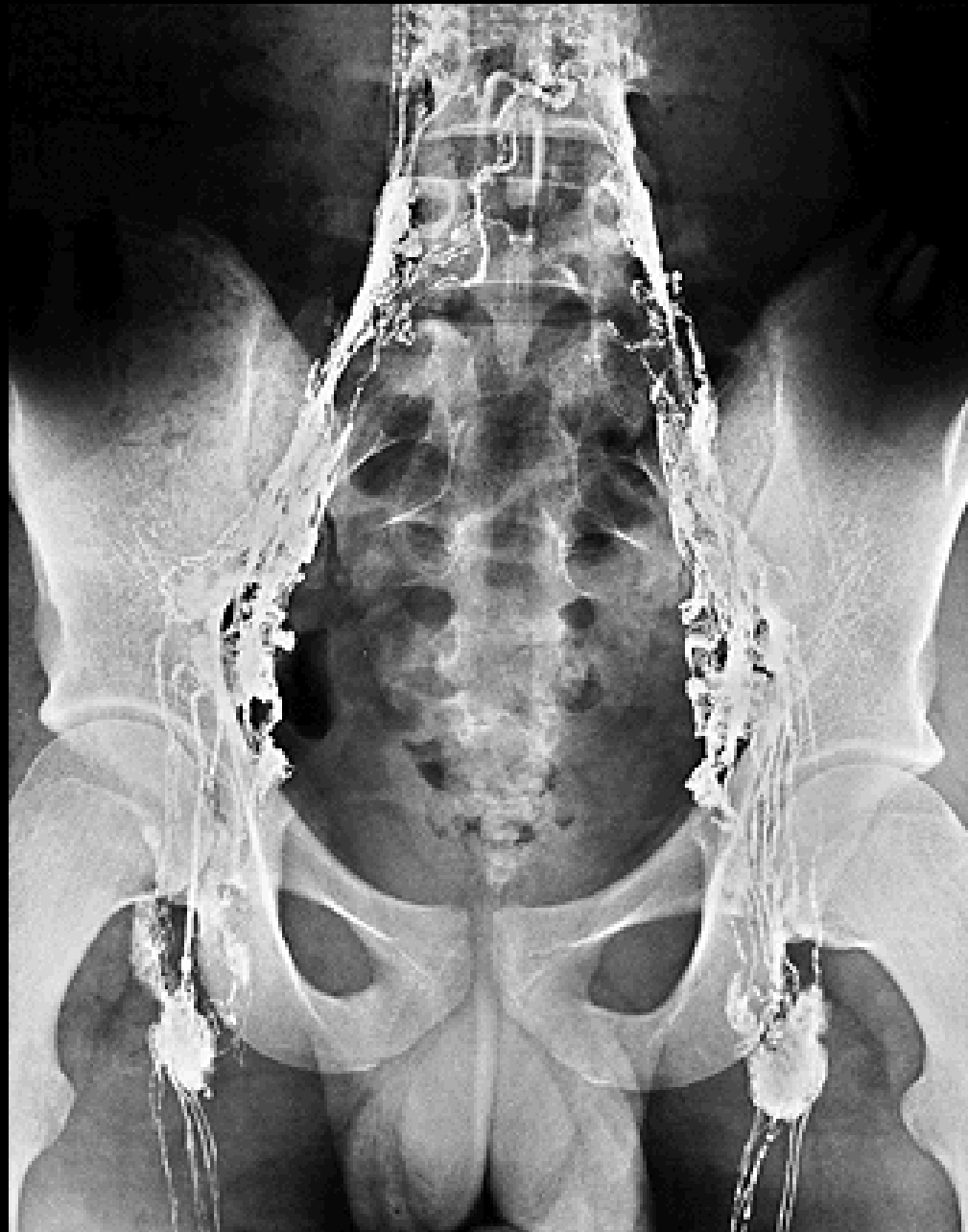

ANGIOGRAPHY



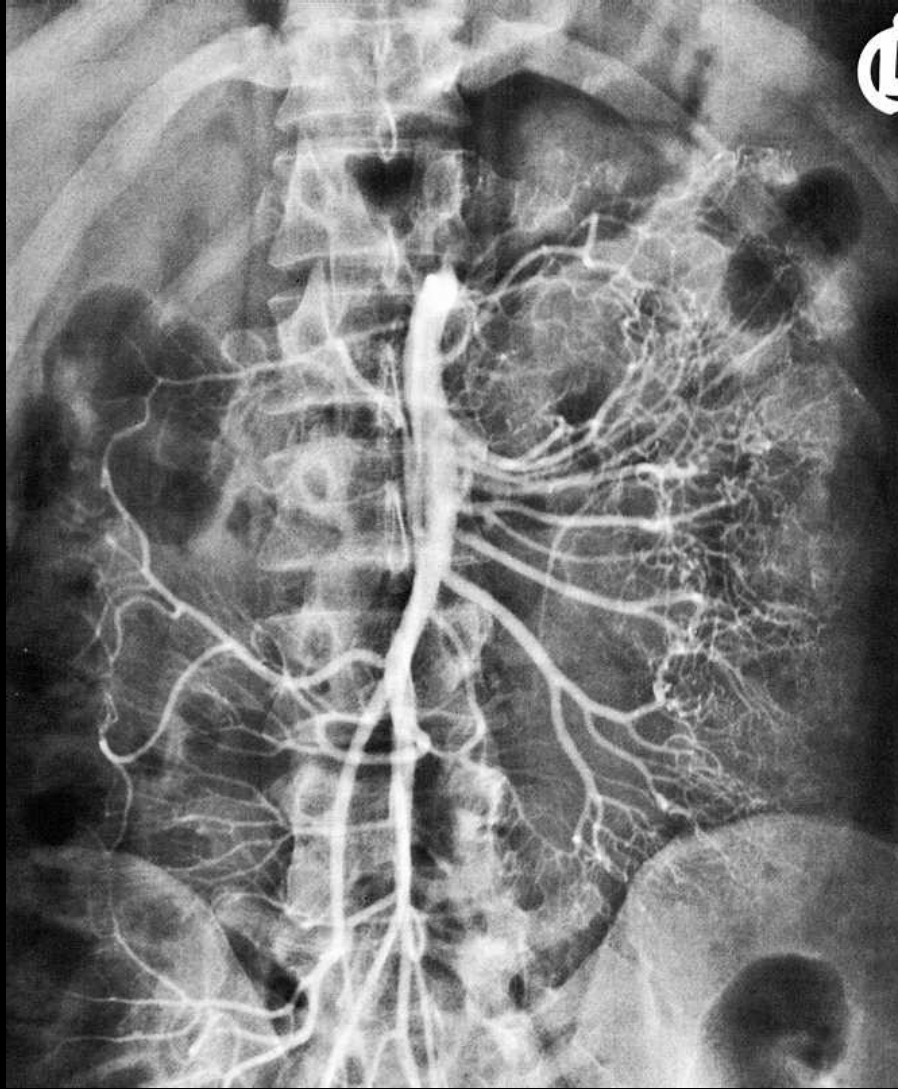

A. mesenterica superior

A. mesenterica inferior



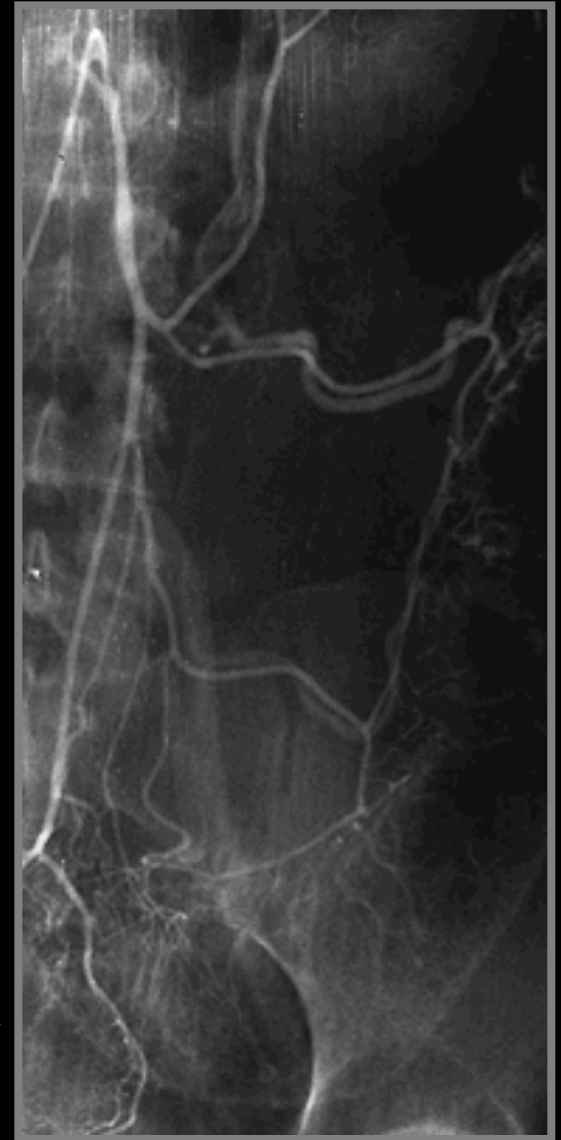

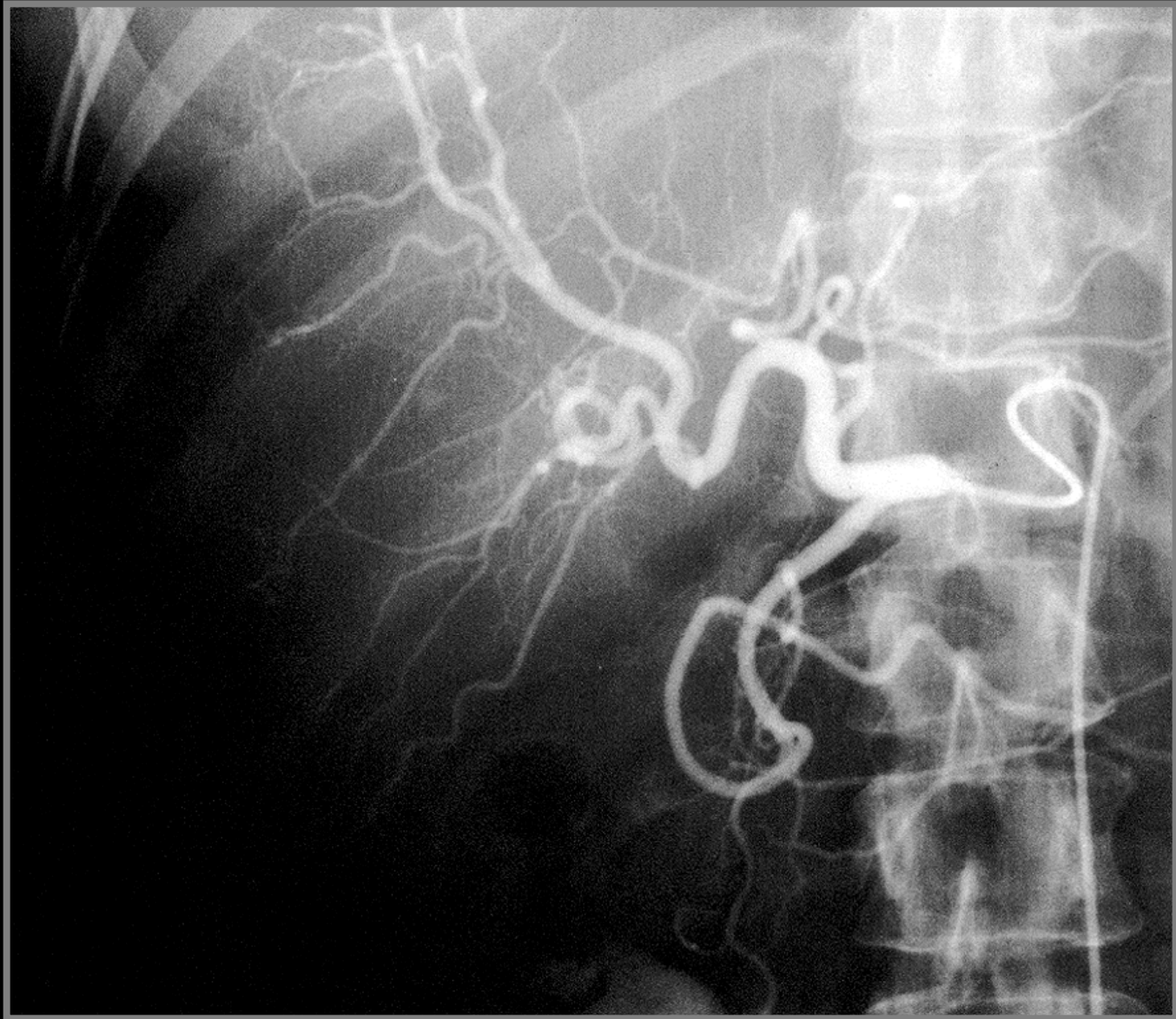

Common hepatic artery

TRUNCUS COELIACUS



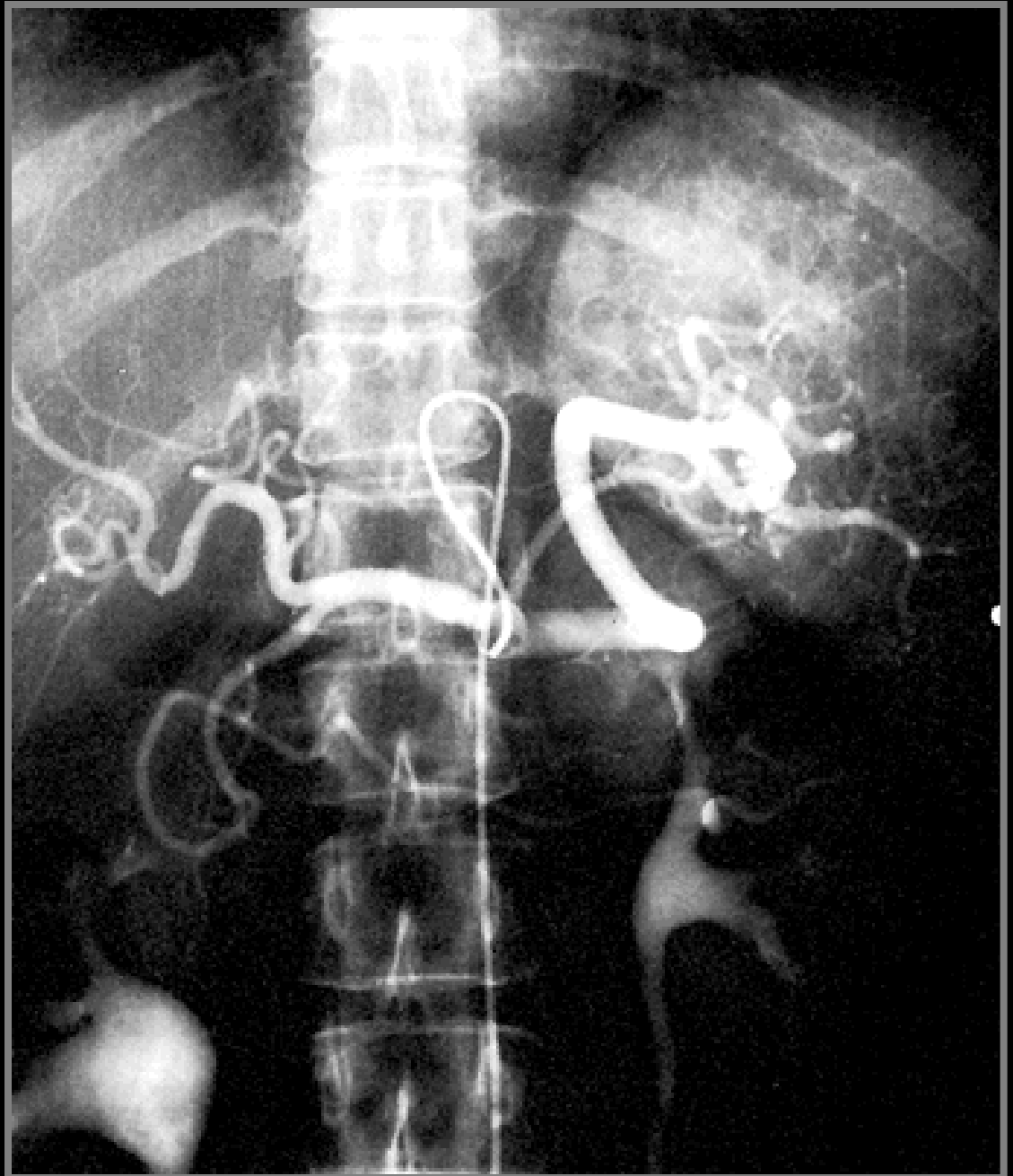

A. RENALIS



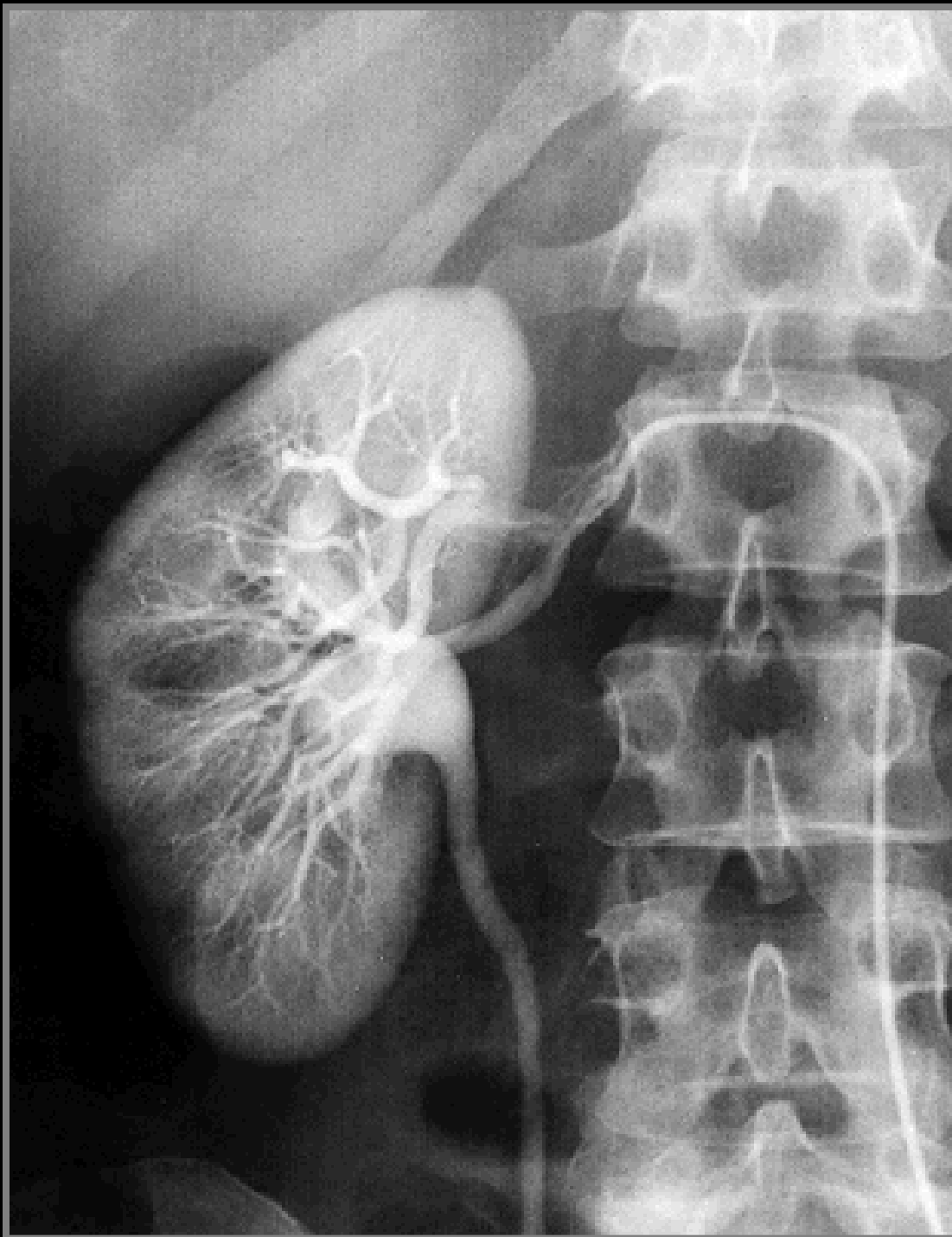

AA. ILIACAE

