Urinary system

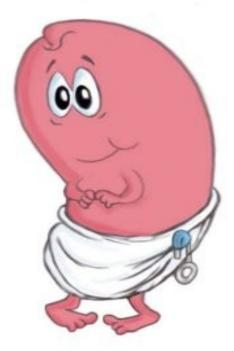

Development Teratology

Intermediary mesoderm:

• Pronephros 3rd week, C Ductus mesonephricus (Wolffi) Mesonephros 4th week, C6-L3 Metanephros 5th week, L4-S

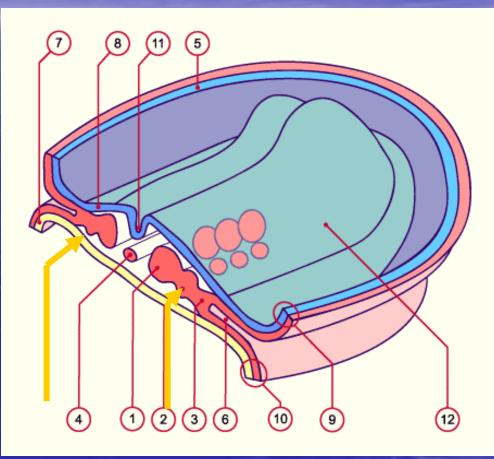

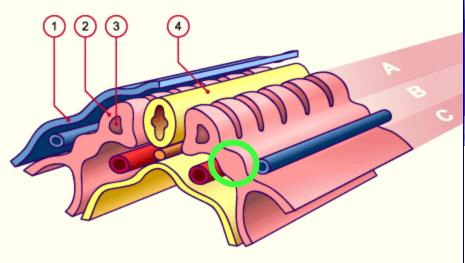

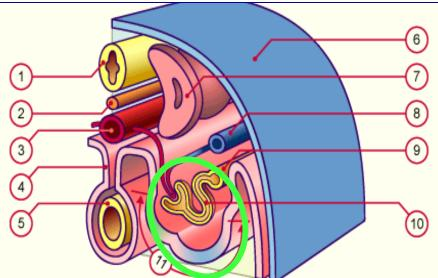

paraaxial
intermediary mesoderm
lateral

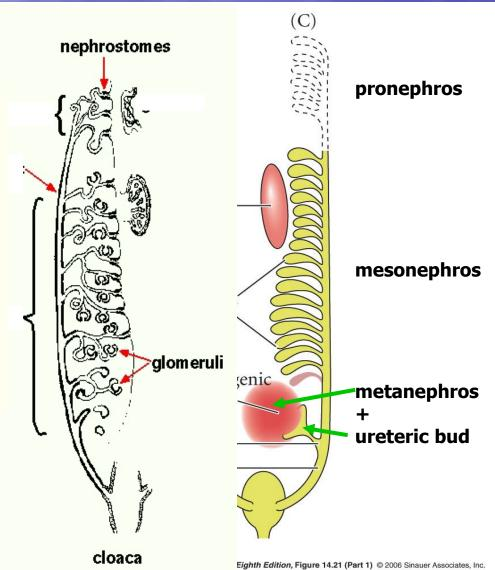

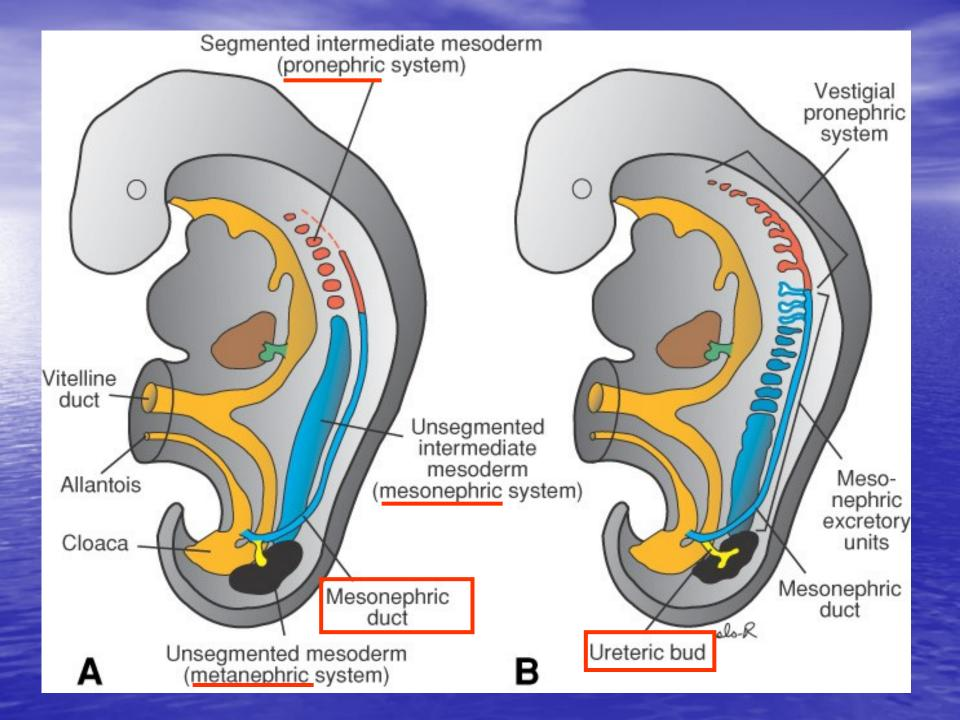

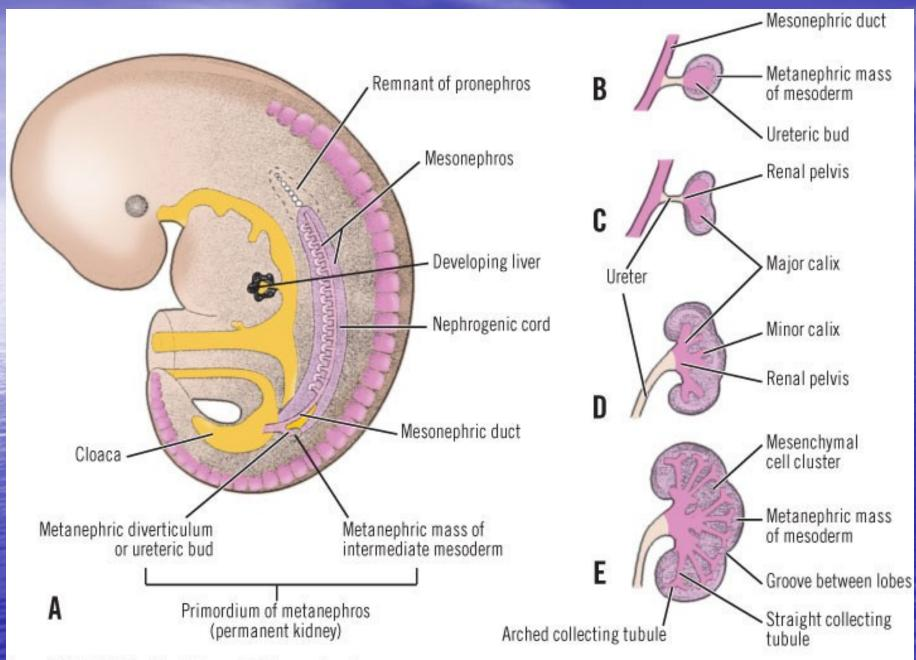

Copyright ©2006 by The McGraw-Hill Companies, Inc. All rights reserved.

Kidney development

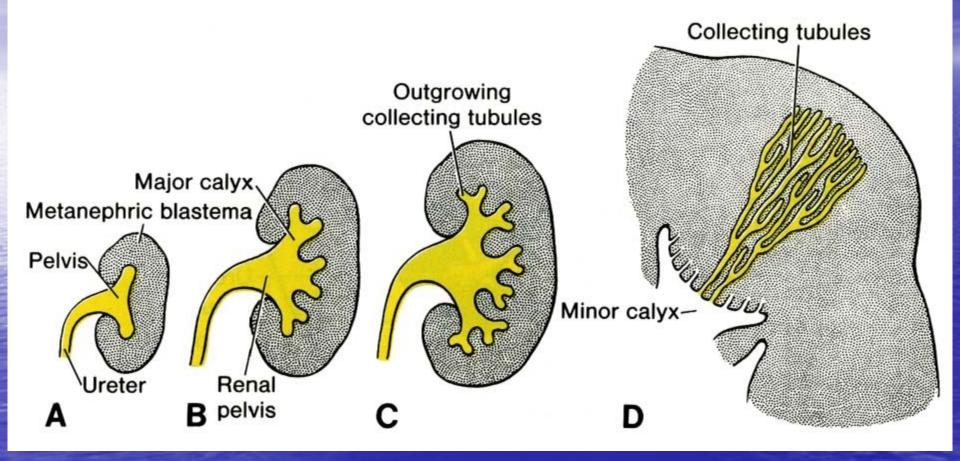

Nephron development

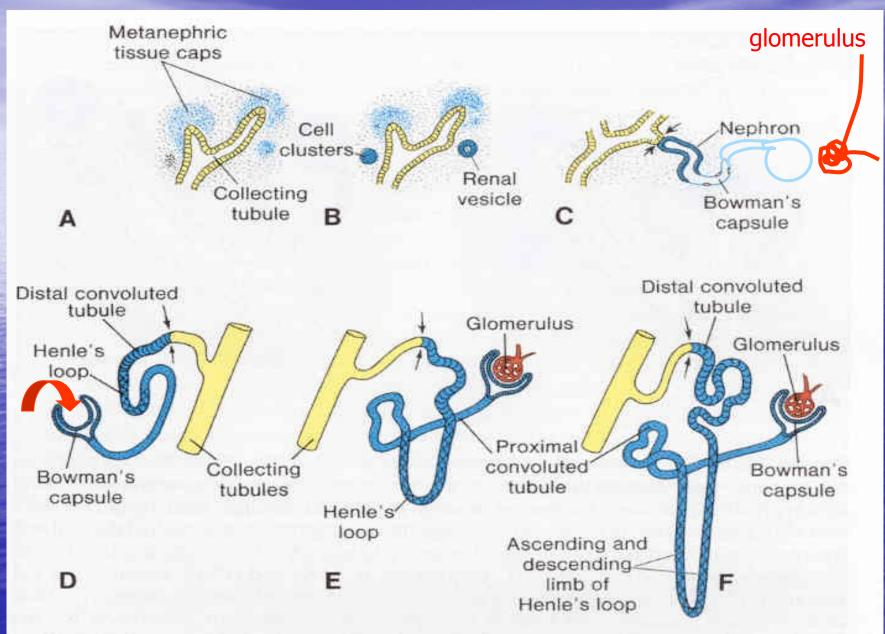

Ascensus renis

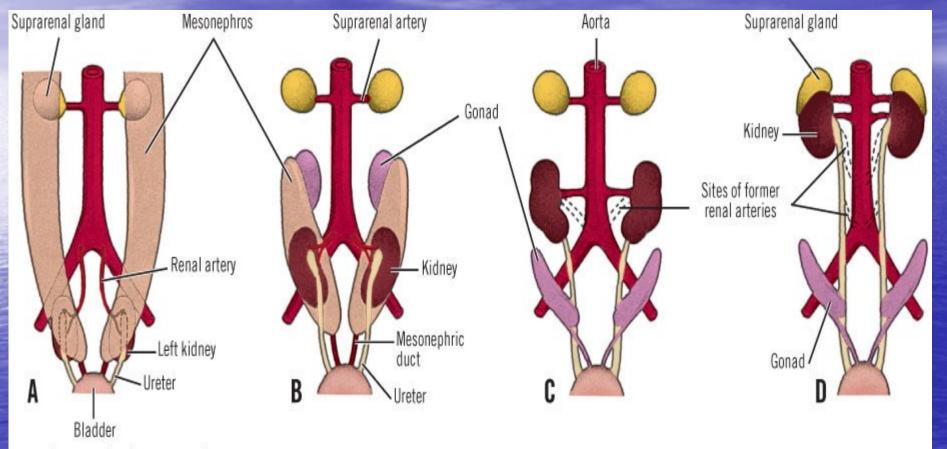

Copyright ©2006 by The McGraw-Hill Companies, Inc. All rights reserved.

Cloaca development

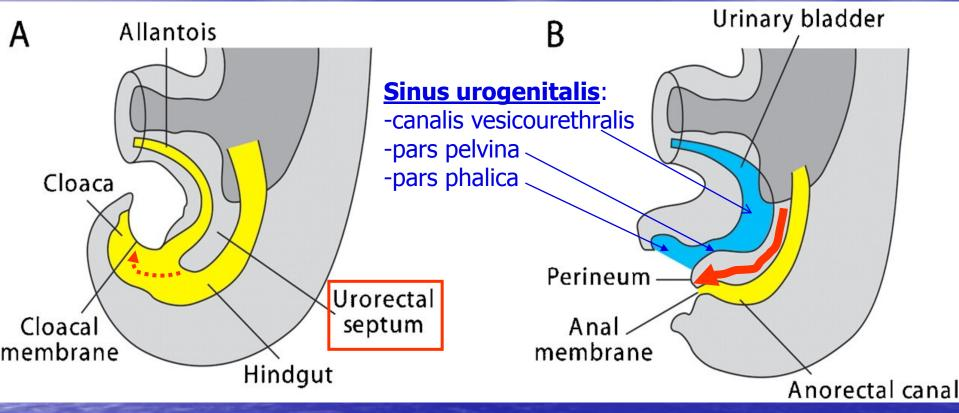

Sinus urogenitalis

- canalis vesicourethralis ⇒ urinary bladder,
- pars pelvina ⇒ f. urethra // m. pars prostatica + diaphragmatica uretrhrae
- pars phalica ⇒ f. vestibulum vaginae // m. pars phalica urethrae

f. – female // m. – male



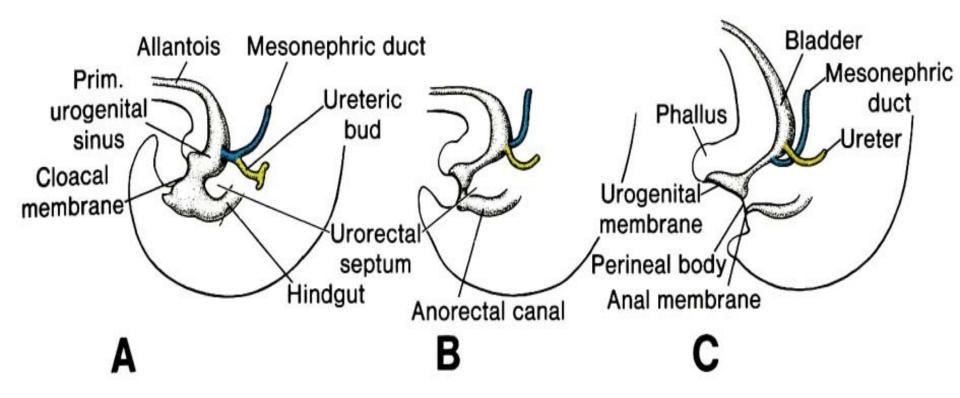

Growth of cloacal wall \Rightarrow mesonephric duct with ureteric bud (ureter) is drawn, duct and ureter and their outlets are separated

(see dorsal view of urinary bladder)

Wolffian duct (ductus mesonephricus) and ureteric bud

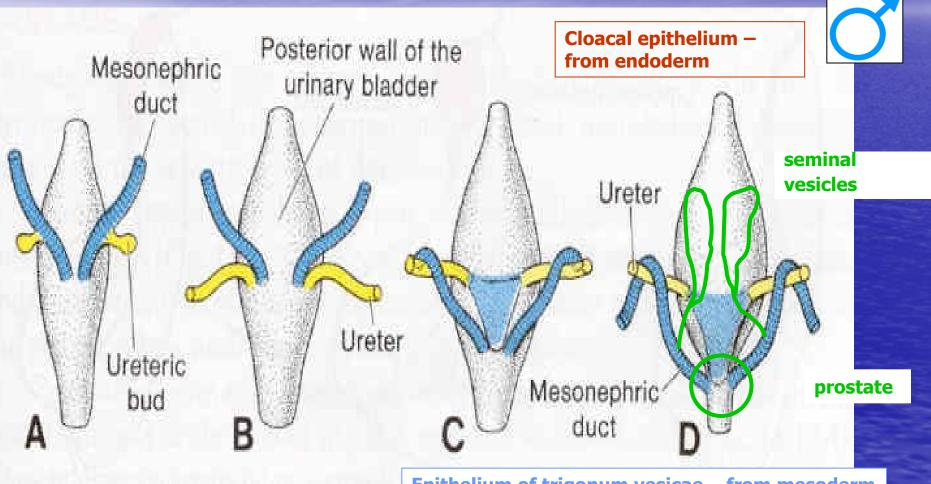

Epithelium of trigonum vesicae – from mesoderm

<u>Congenital malformations (CM)</u> <u>of urinary system</u>

Hypoplasia – small kidney <u>Reflux</u> – retrograde movement (urine returns into kidney) <u>Hydronephrosis</u> – urine stasis

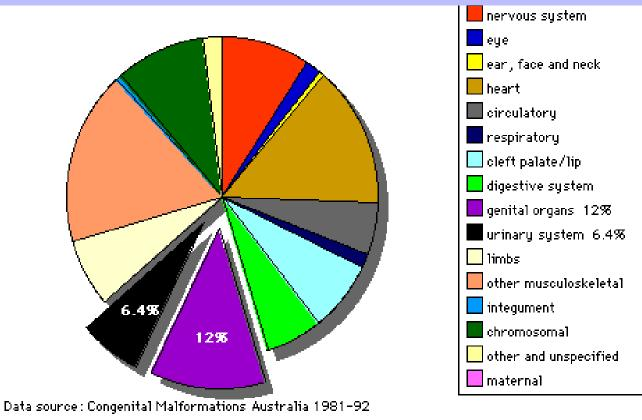

<u>Congenital malfromations (CM)</u>

1. CM of kidney
2. CM of pelvis and ureter
3. CM of urinary bladder
4. CM of urethra

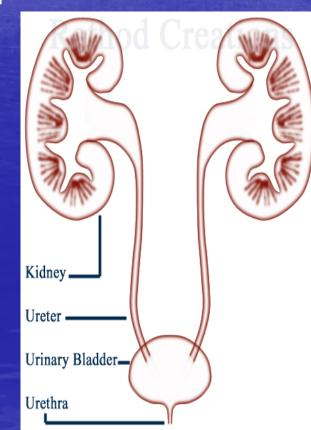

<u> 1. CM of kidney</u>

- anomalies of number
- anomalies of shape
- anomalies of postion (ectopia)
- anomalies of parenchyma (nephrodysplasia)
- anomalies of vessels

Kidney malformations arrise at the begining of development (*development of metanephros isn't induced by ureteric bud or both metanephros are closely together – before week 6*) or later (*during incomplete ascensus renis – after week 8*).

Agenesis renis

bilateral (1 : 3000; prenatal dg. – oligohydramnion, skeleton deformities and lung hypoplasia due to fetus oppresion) - (death by uremia and respiratory distress) • unilateral (1 : 1500) + agenesis of ipsilateral ureter and renal vessels;





absence of metanephros, ureteric bud did not develop or did not reach metanephros (regression) - metanephros development was not induced

– genetic disposition

1 – kidnye agenesis 2 – kidnye agenesis + cross ectopia of ureter

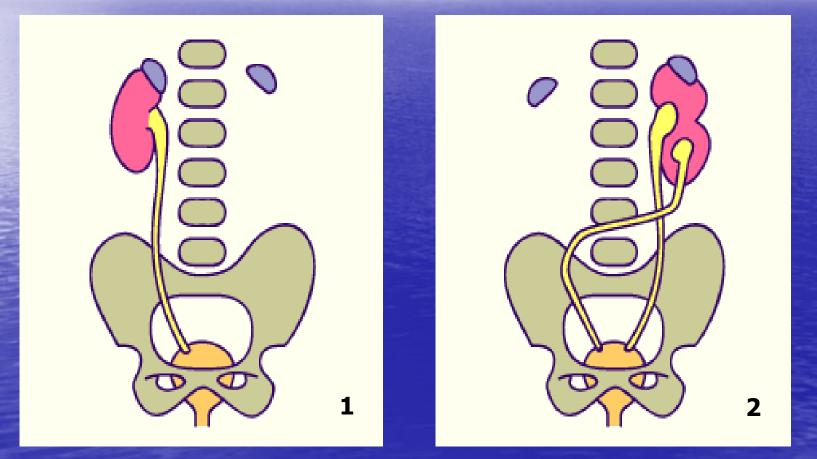

Supernumerary kidney (2-3 % newborns) Renduplex

unilateral or bilateral
 + pelvis duplex and partially or completely ureter fissus or ureter duplex
 etiology: 2 ureteric buds from one mesonephric duct or branched ureter

1 – ren duplex et ureter duplex, 2 – ureter fissus

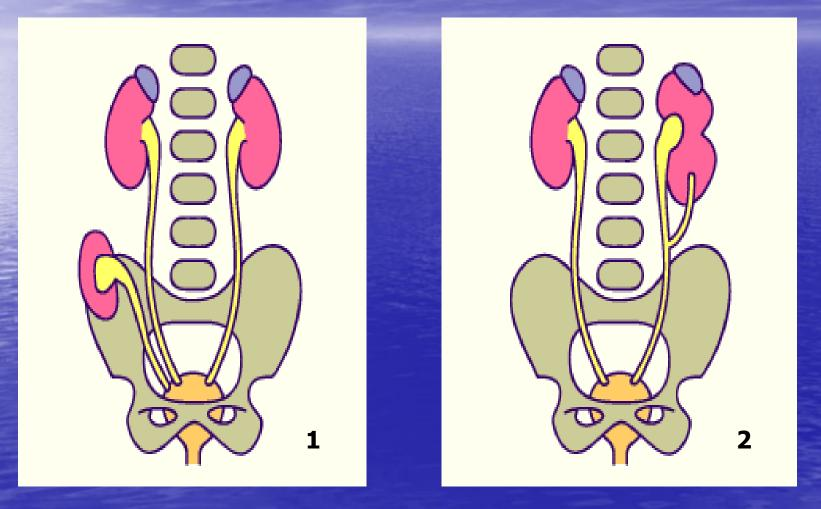

Shape malformations of kidney: Horse-shaped kidney (ren arcuatus) 1:500

 etiology: fusion of lower pole of both metanephros in front of large vessels (aorta + v.cava inf.)

 fused parenchyma = isthmus "brakes" ascensus renis bellow detachment of a. mesenterica inf. (+position anomaly - ektopia) and rotation (+ malrotation; hilus – ventrally), ureters run in front of isthmus – + renal vessels duplication

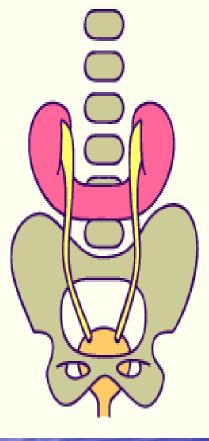

Α

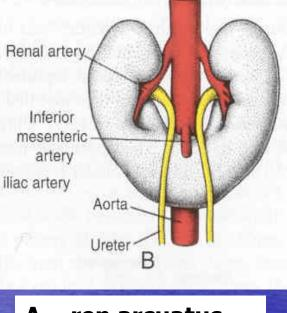

A – ren arcuatusB – ren fungiformisC – ren sigmoideus

Anomaly of the shape + ektopia:

+ urine stasis – hydronefrosis vesicaureteric reflux secondary infections



Position anomalies: Ectopia of kidney uni-, bilat.

- ren pelvicus (ren sacralis, ren lumbalis): retention of kidney during ascensus renis
- cross ectopia: both ureters grow into metanephros on one side or during ascensus renis one kidney transfers on the oposit side and fuse with the other kidney

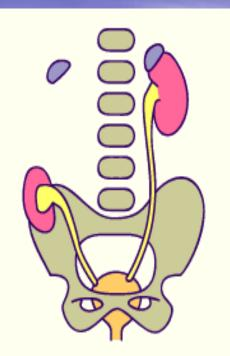

Ren pelvicus

+ ren + ureter duplex

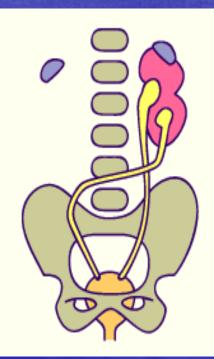

Cross ectopia

Malrotation (or hyperrotation) of kidney

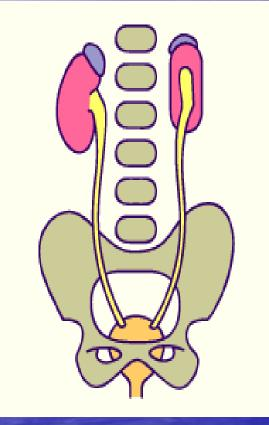

 is connected with ectopia or anomaly of kidney shape
 hilus – ventrally (embryonic position) Or dorsaly

 Notice:(normal adult position of hilus is medial) Defekts of parenchyma: Polycystic kidneys nephrodysplasia polycystica

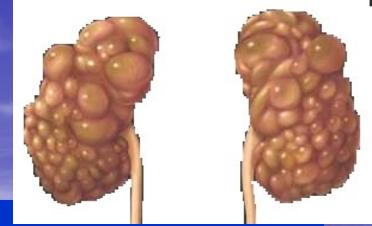

diffuse cystic malformation (<u>always bilat</u>.) – cystic degeneration of kidney
2 forms of polycystic disease:
autosomally dominant type adult" <u>macrocystic</u> form
autosomally recesive type infantil" <u>microcystic</u> form

autosomally dominant type APCD – Adult Polycystic Disease

- Disease manifests in adulthood (after 30th); 1:400 1000, probability of transmission to offspring is 50 %;
 <u>etiol.</u>: patol. genes on 4th and 16th chromosomes insufficient polycystin production (membrane protein necessary for differentiation of cells in renal tubules).
- Klinic manifestation: bilat. enlarged kidney, macroscopic cysts, abdominal and/or lumbal pain, hematuria, hypertension, infections, renal insufficiency and failure.
- Dg.: (FA), abdomen palpation, sono event. CT
- Th.: symptomatic, decelerate progression of disease, renal failure – renal functions have to be compensated (hemodialysis, peritoneal dialysis, transplantation)

Polycystic kidney – macroscopic cysts are seen also on the kidney surface

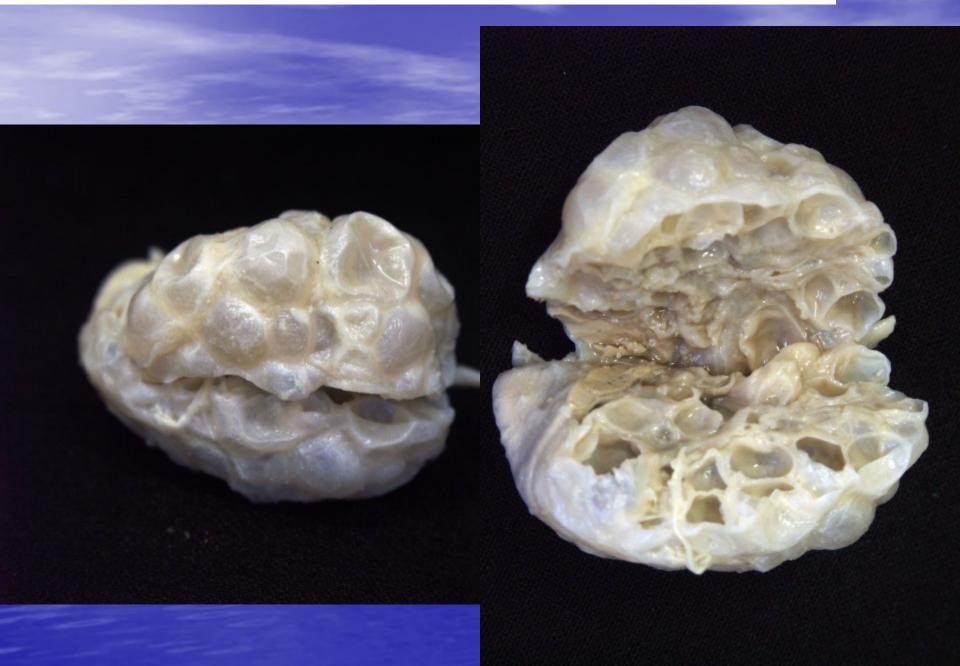

autosomally recesive type *PCD* - "infantil" form

- 1: 40.000, probability of transmission to offspring -25 % children of healthy parents ", disease carriers";
- + anomalies also in liver, spleen, lungs,
- etiol.: unclear defect of ureter development (nephrons are not connected with collecting ducts)
- Klinic manifestation: bilat. enlarged kidneey, hypertension, decreased glomerular filtration, renal failure. To a lesser extent of damage 50-80 % children can live about 15 years. Some children die shortly after birth by lung failure.
- Prenatal dg. in week 9 of i.u.dev. FA, DNA markers.

Th.: same as in PCHLAD

Polycystic kidney – cysts are not seen on the surface of kidney

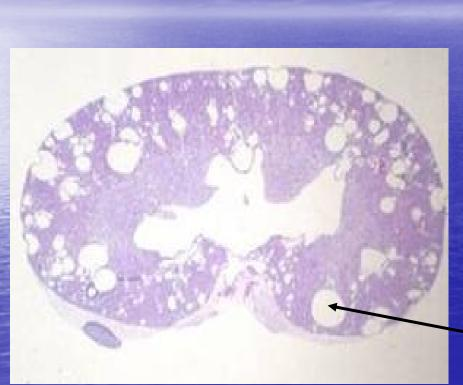



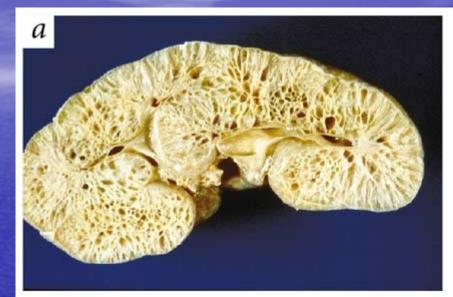

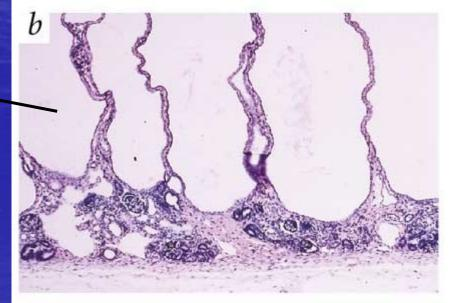

Hypoplasia renis

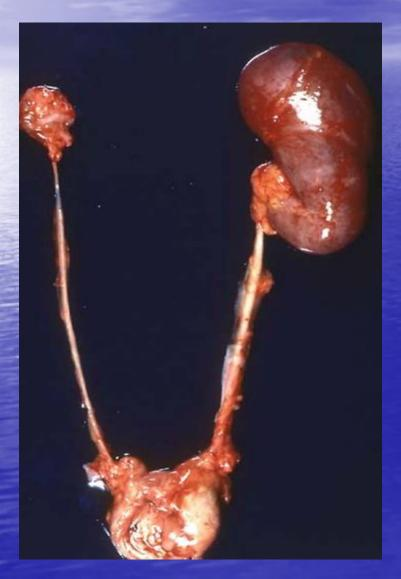

Insuficiently developed kidney – small amount of histologically normal and functional nephrons
usually unilateral
compenzational hypertrofy of the other kidney

Small kidnev

with

Wims' tumor (nephroblastom)

 The most frequent type of tumors in chidren under 5 years, rare in adulthood 90% treatment succes, also in case of greater distribution (metastasis) familial occurrence – tumor contais cells of mesonephros etiology: 2 - hereditary basis

Thesaurismosis (*"storage disease*")

A metabolic disorder in which a substance is stored in certain cells of some organs, usually in large amounts, due to defect production of enzymes splitting this substance. It causes functional failure of storing organs Etiol.: *defected gen in auto- or heterosomes, usually recessive inheritance*

- Anderson-Fabry disease (storage of cerebrosides = neutral sphingolipids),
- von Gierke disease (storage of glycogen),
- Gaucher disease (storage of glukocerebrosides),
- Fanconi sy. (storage of cystine; cystinóza, cystinurie)
- Primary hyperoxaluria cong. defect of glykooxalates production (storage of oxalates; urolithiasis).
- Cong. defects of metabolism of purines familiary gouty juvenile nephropathy + artritis already in the 2nd decade of life.

Anomalies of renal vascularization

- Arise during ascensus renis accesory arteries from a. iliaca and aorta (there are NOT collaterals between arteries! – obstruction causes infarction of renal parenchyma)
- supernumerary veins (with collaterals)

accesory arteries – 25 %, veins - 12,5 %

Renal renculi

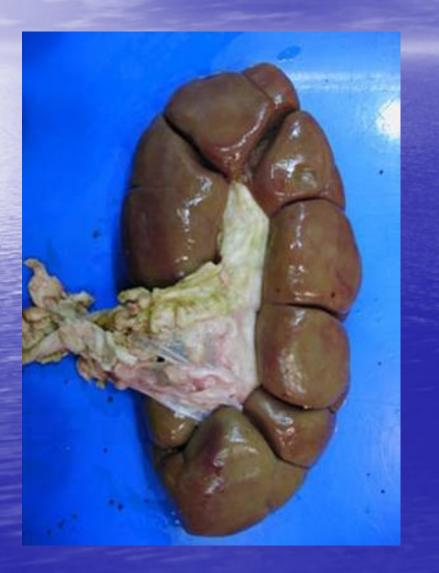



2. CM of pelvis and ureter

Ureter duplex, ureter fissus (+ pelvis duplex, ren duplex)

unilat. or bilat., partial or completel
<u>etiology</u>: branching or accesory ureteric bud, splitting

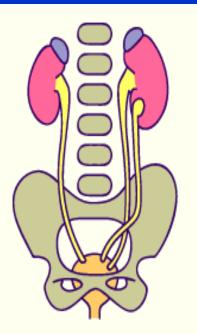

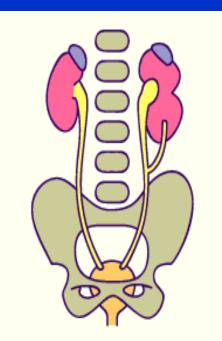

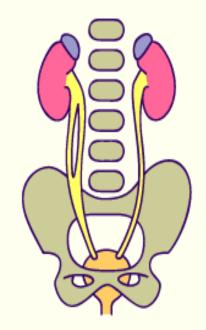

Ectopic defects of ureter

ectopia of orificium ureteris

 ureter opens into urethra,
 uterus or vagina (*rarely into ductus deferens*)

 cross ectopia of ureter, "retrocaval" ureter –

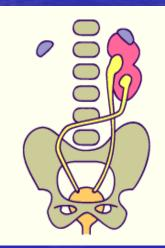

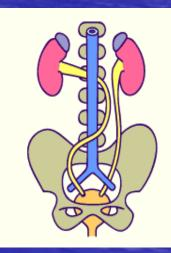

Congenital stenosis, obstructions, atresis

Physiol. ureter narrowings:
pelvi-uretral junction,
crossing with vasa iliaca,
pars intramuralis – ureter-vesical junction.

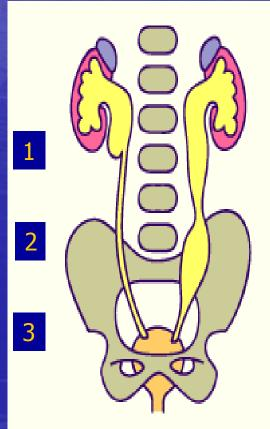

<u>3. CM of urinary bladder</u>

• Extrophia 1 : 40.000 **(2-3 ♂ : 1**♀**)** Ventral abdominal wall and ventral wall of urinary bladder are not formed; urinary bladder is opened and inner surface of its dorsal wall is visible (+ epispadia and cleft of symphysis (diastasis)

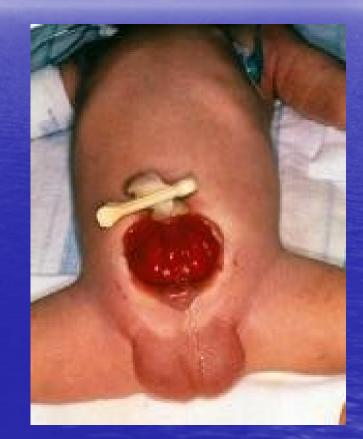

Extrophia

 <u>etiol.</u>: defect of mesenchyme migration between ectoderm of abdominal wall and cloaca in week 4

 Reconstruction of the wall (24 - 48 h after birth), epispadia (about 2nd year).

defect obliteration of allantois

- urachal cysts and fistulae (a)
- Urachal sinus (b)
- urachus persistens (c)

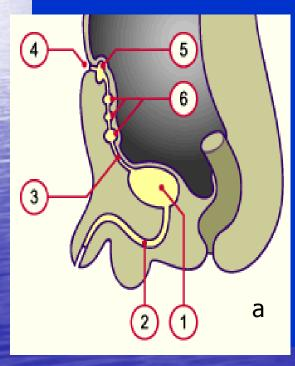

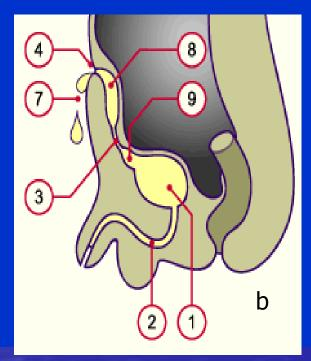

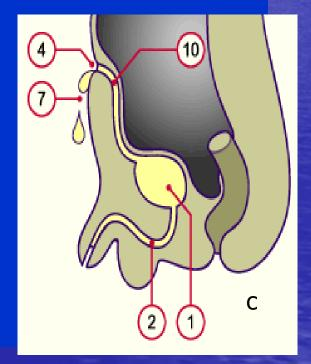

<u>4. CM or urethra</u>



 Clefts of urethra:
 Hypospadia insufficient fusion of plicae genitales
 Dispadia see extrophia

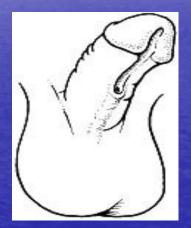

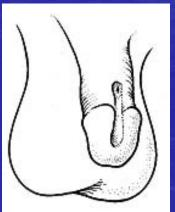

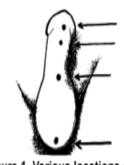

Figure 1. Various locations of the urethral opening or meatus

Sources of pictures:

- <u>http://www.embryology.ch/genericpages/moduleorgano</u> <u>en.html</u>
- embryology.med.unsw.edu.au/.../BGDlabXYXX 5.htm.
- www.embryology.ch/.../genitinterne06.html.
- www.emedicine.com/ped/topic704.htm.
 - embryology.med.unsw.edu.au/Defect/page4.htm.
- www.childrenskidneydisease.org/Stories.asp.



Vývoj zevního genitálu a uzavření uretry \circlearrowleft

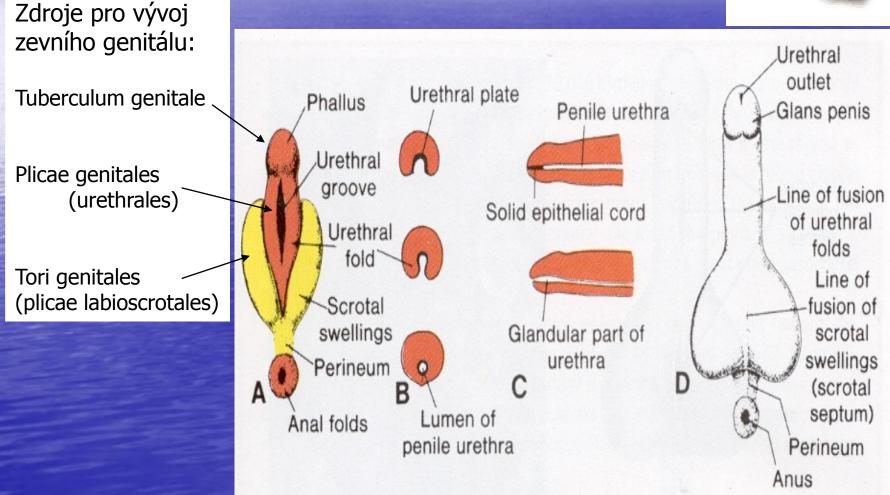

Vývoj nefronu

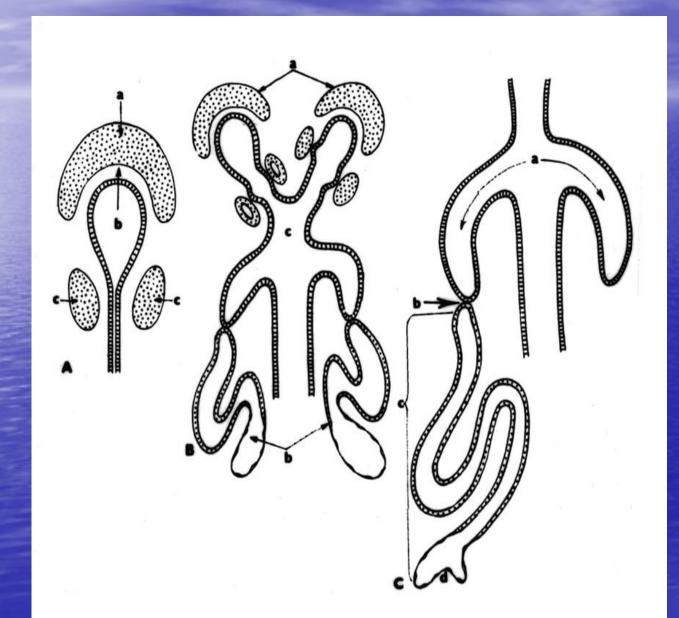

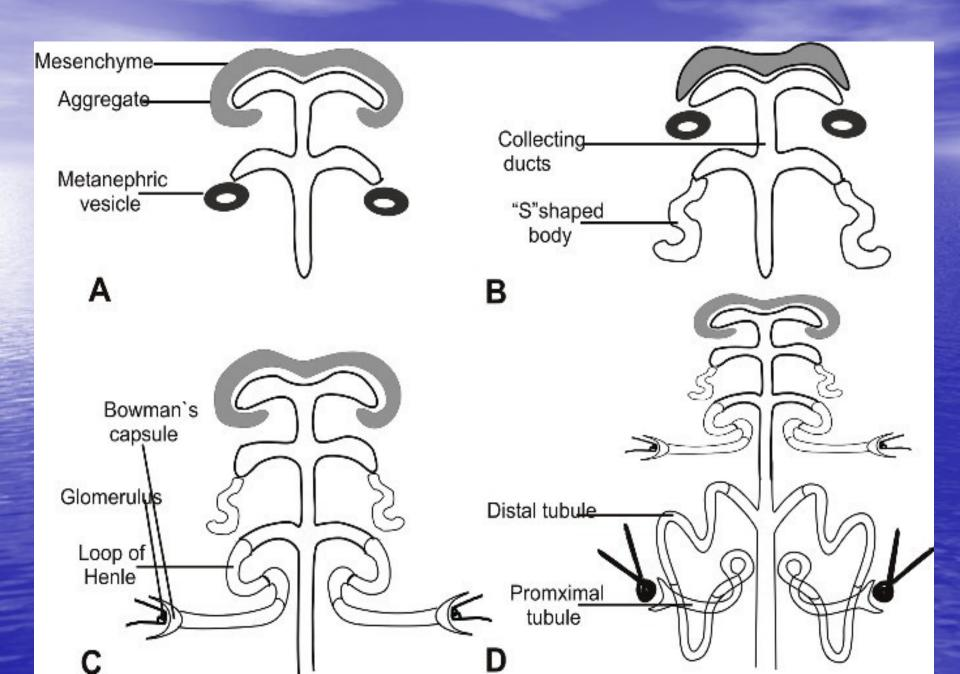

Močový měchýř, ureter

(A)

(B)

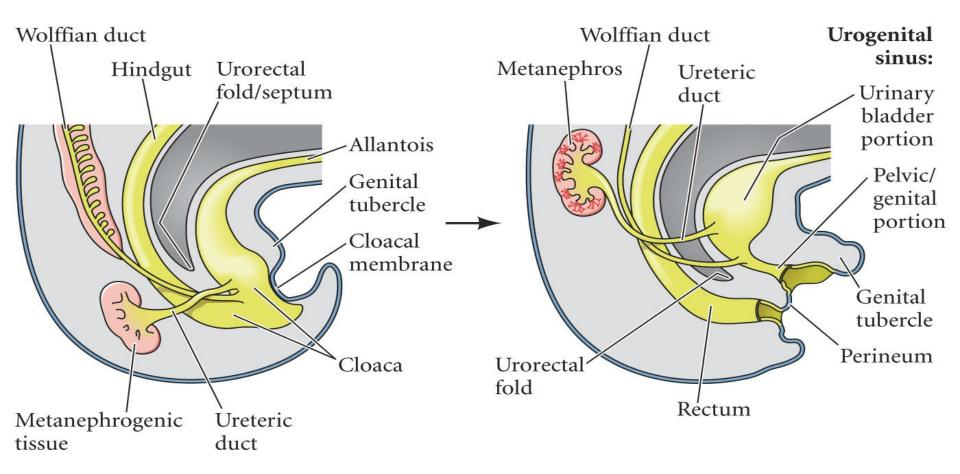

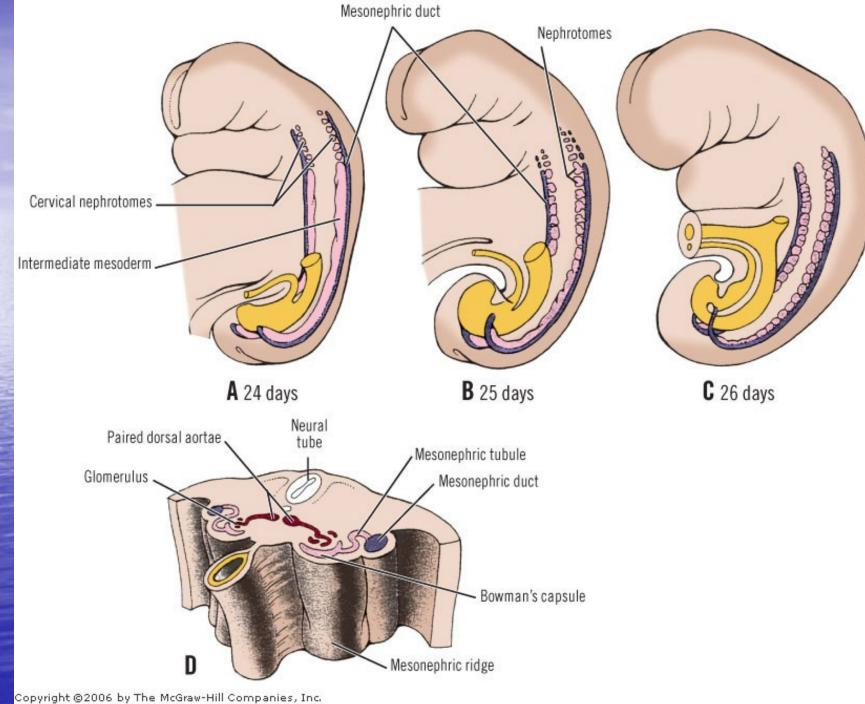

Copyright ©2006 by The McGraw-Hill Compa All rights reserved.

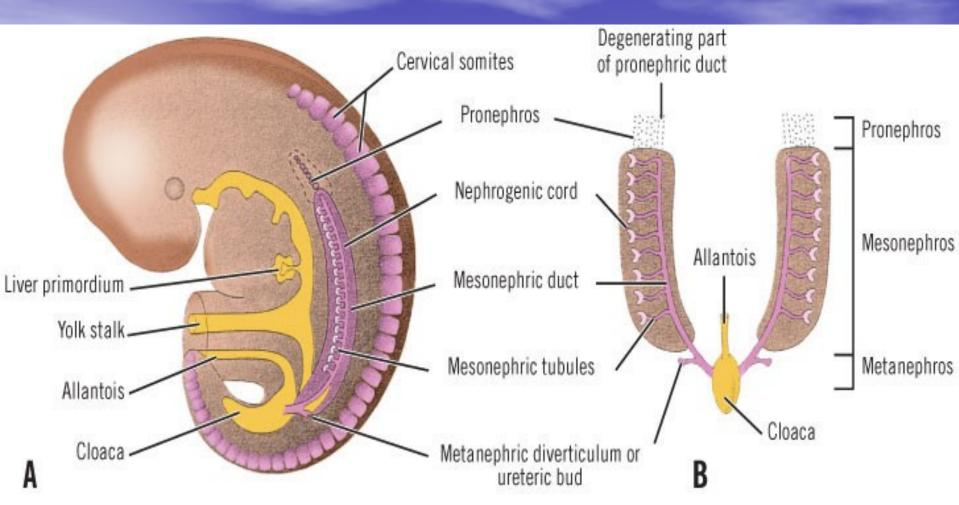

Copyright ©2006 by The McGraw-Hill Companies, Inc. All rights reserved.

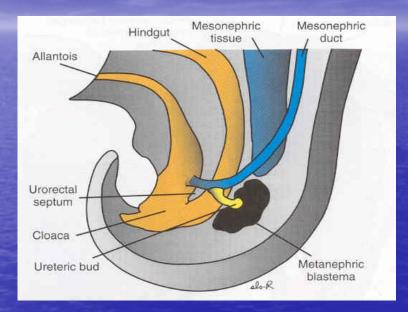

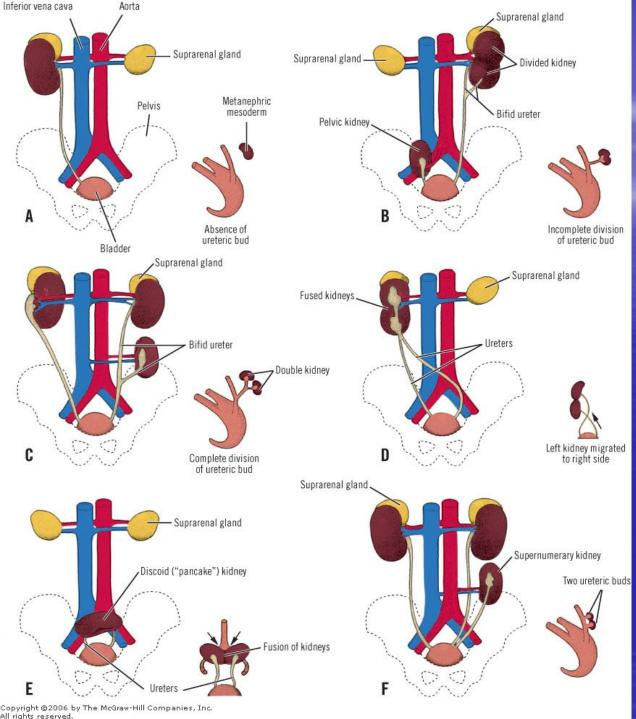

 A – unilateral renal agenesis
 B – pelvic ren + ureter bifidus

- C kidney malrotation + ren duplex
- D crossed ectopia

- E "pancake" kidney
- F supernumerary kidney



Sy. prune – belly

• 1:40 000

Trias of syndromes:

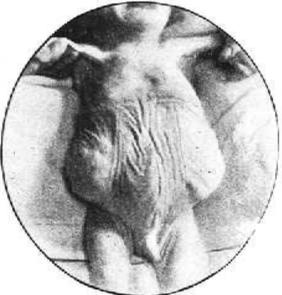

 agenesis of muscles in abdominal wall
 obstruction of urinary bladder in region of internal urethral ostium (dilatation of bladder, megaureters and hydronephrosis – above obstruction)
 bilateral kryptorchism

<u>Etiol.:</u> unclear hormonal treatment (estrogens) of mother during the 1st trimestr was frequently find in anamnesis
<u>Prognosis:</u> viability depends on number of functional nephrons at birth.