

ORGANUM VESTIBULOCOCHLEARE

Auris externa, media et interna

Auris externa

Auricula
Meatus acusticus externus
Membrana tympani

Auris media

Cavitas tympani
Ossicula auditus
Tuba auditiva

Auris interna

Labyrinthus osseus
Labyrinthus membranaceus

MEMBRANA TYMPANI

střední vazivová vrstva – stratum membranaceum

zevní vrstva - stratum cutaneum

vnitřní vrstva - stratum mucosum



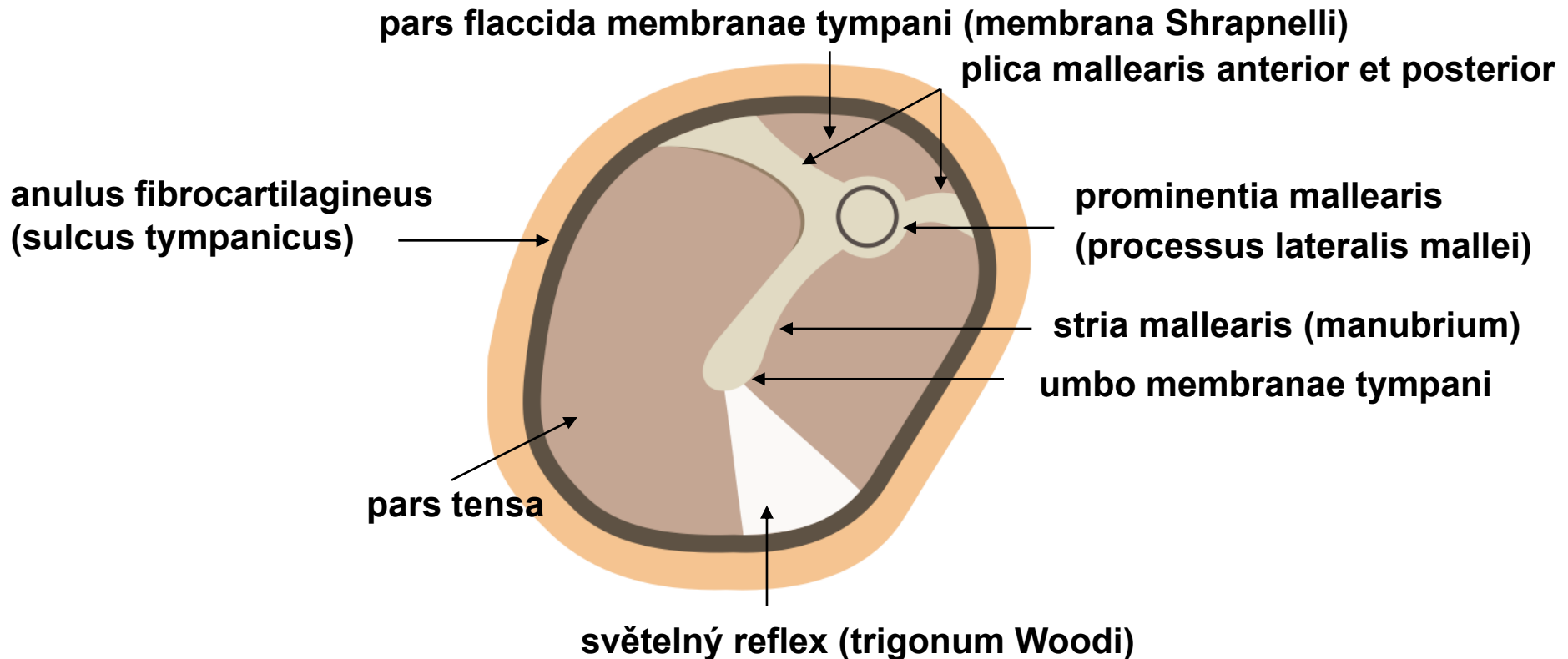

plica mallearis posterior



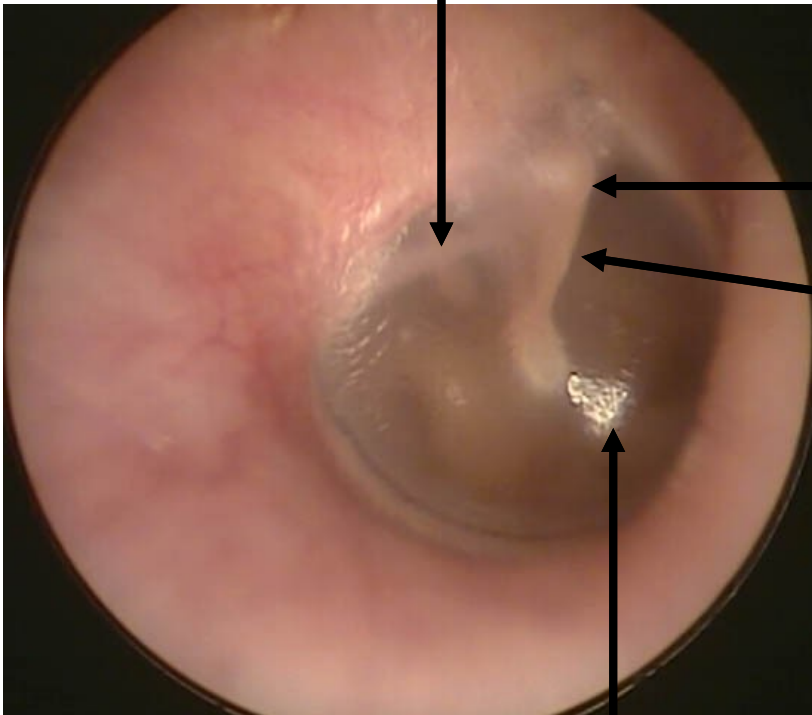

**prominentia mallearis
(processus lateralis mallei)**

stria mallearis (manubrium)

světelný reflex (trigonum Woodi)



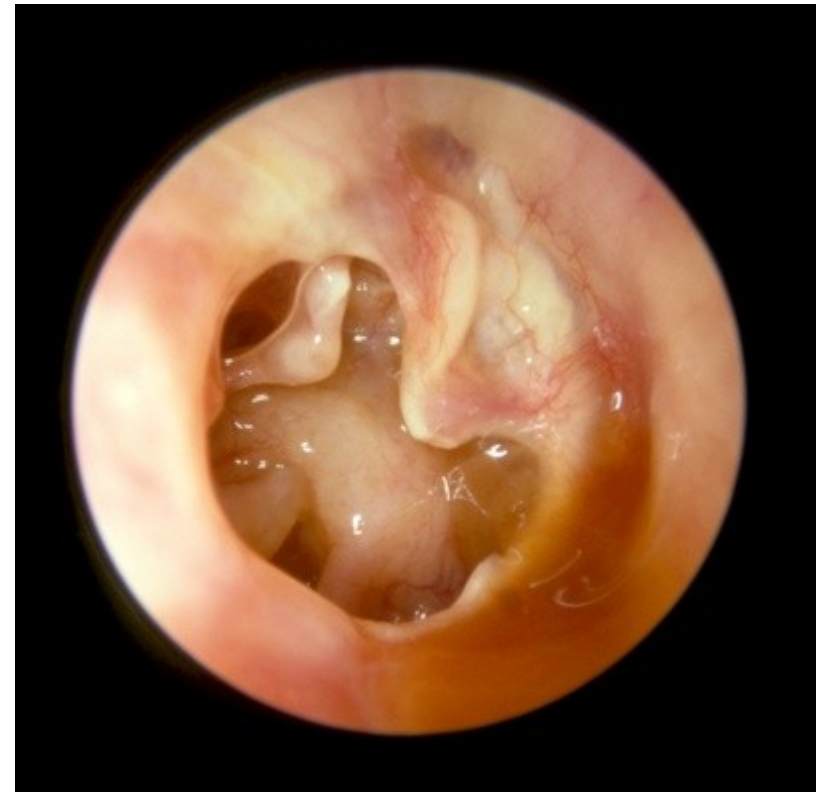

CAVITAS TYMPANI

paries membranaceus

- bubínek

paries labyrinthicus

- promontorium
- fenestra vestibuli
- fenestra cochleae

paries jugularis

- apertura externa canaliculi tympanici

paries tegmentalis

- hiatus canalis nervi petrosi minoris

paries caroticus

- canaliculi caroticotympanici
- canalis musculotubarius
 - semicanalis musculi tensori tympani*
 - semicanalis tubae auditivae*

paries mastoideus

- antrum mastoideum



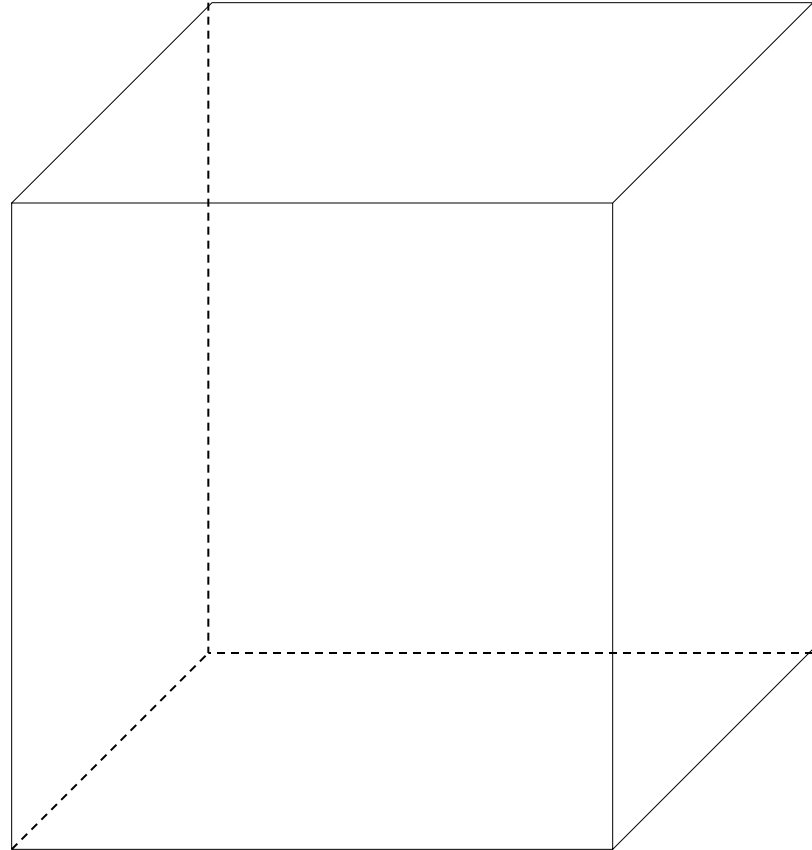

CAVITAS TYMPANI



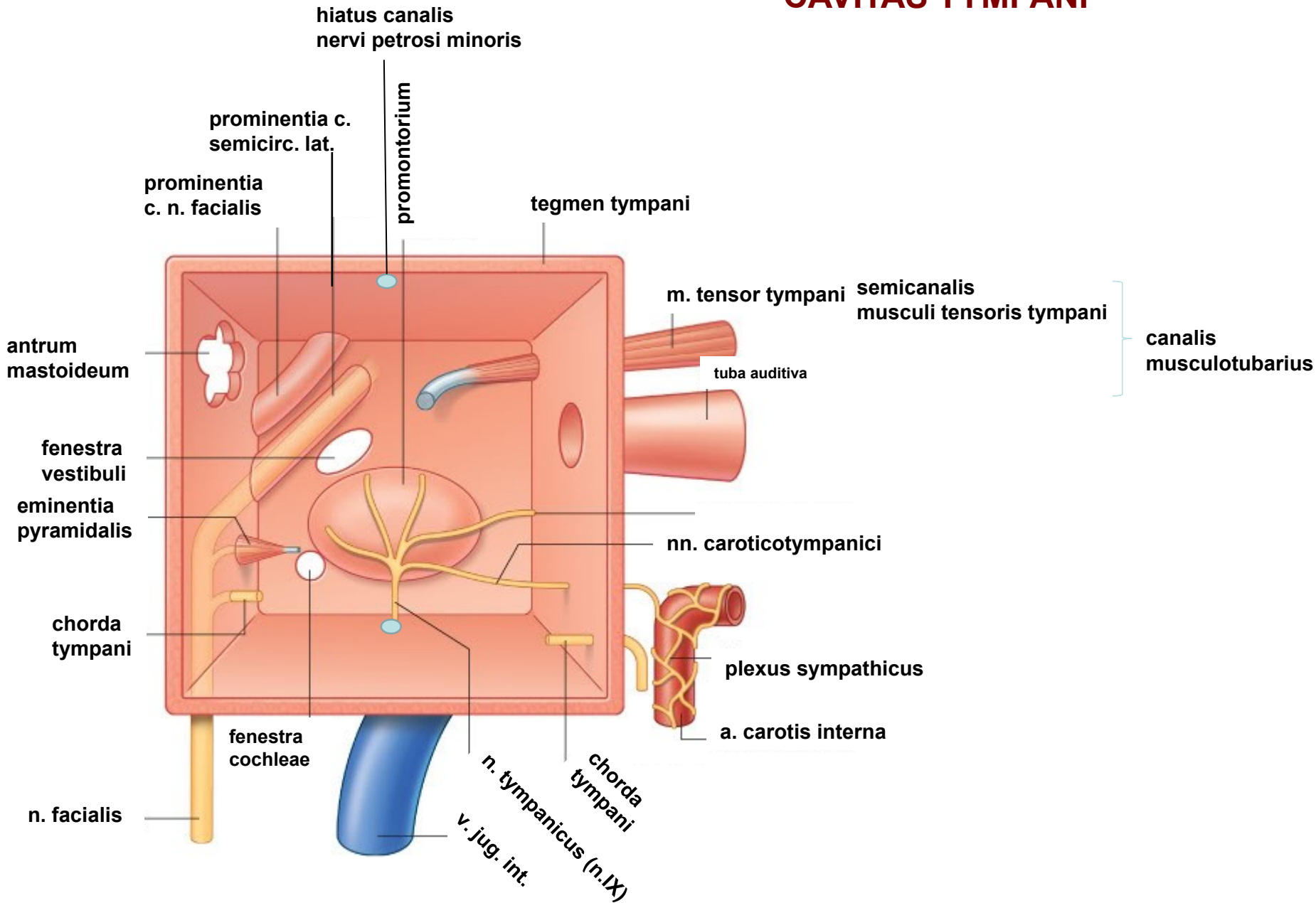

OSSICULA AUDITUS

Malleus

Caput mallei

Manubrium mallei

Processus lateralis

Processus anterior



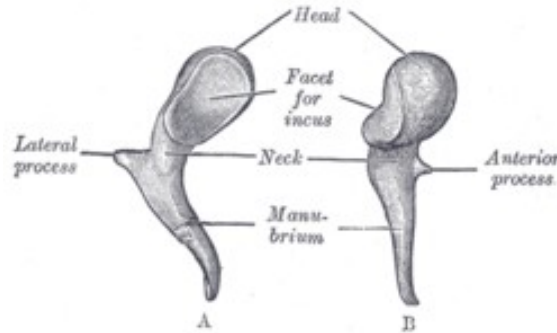

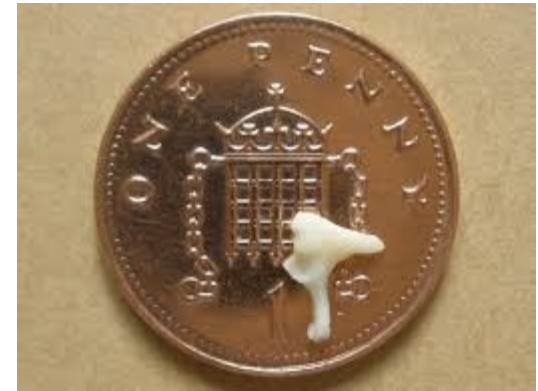

Art. incudomallearis

Incus

Corpus incudis

Crus longum

Crus breve



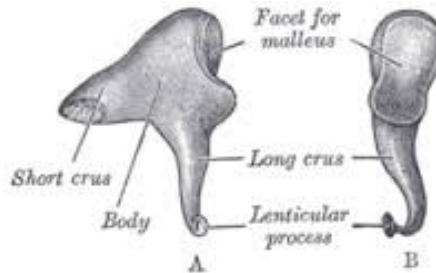

Art. incudostapedialis

Stapes

Caput stapedis

Crus anterius

Crus posterius

Basis stapedis

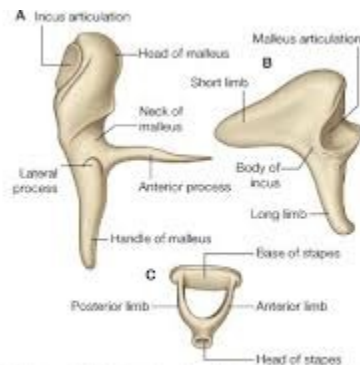

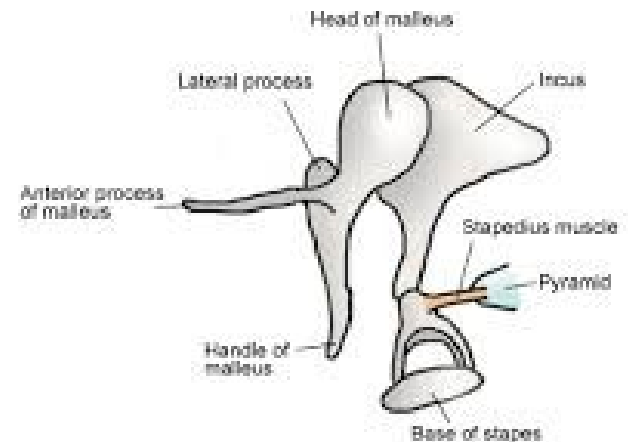

© 2008 St. George's, University of London

OSSICULA AUDITUS









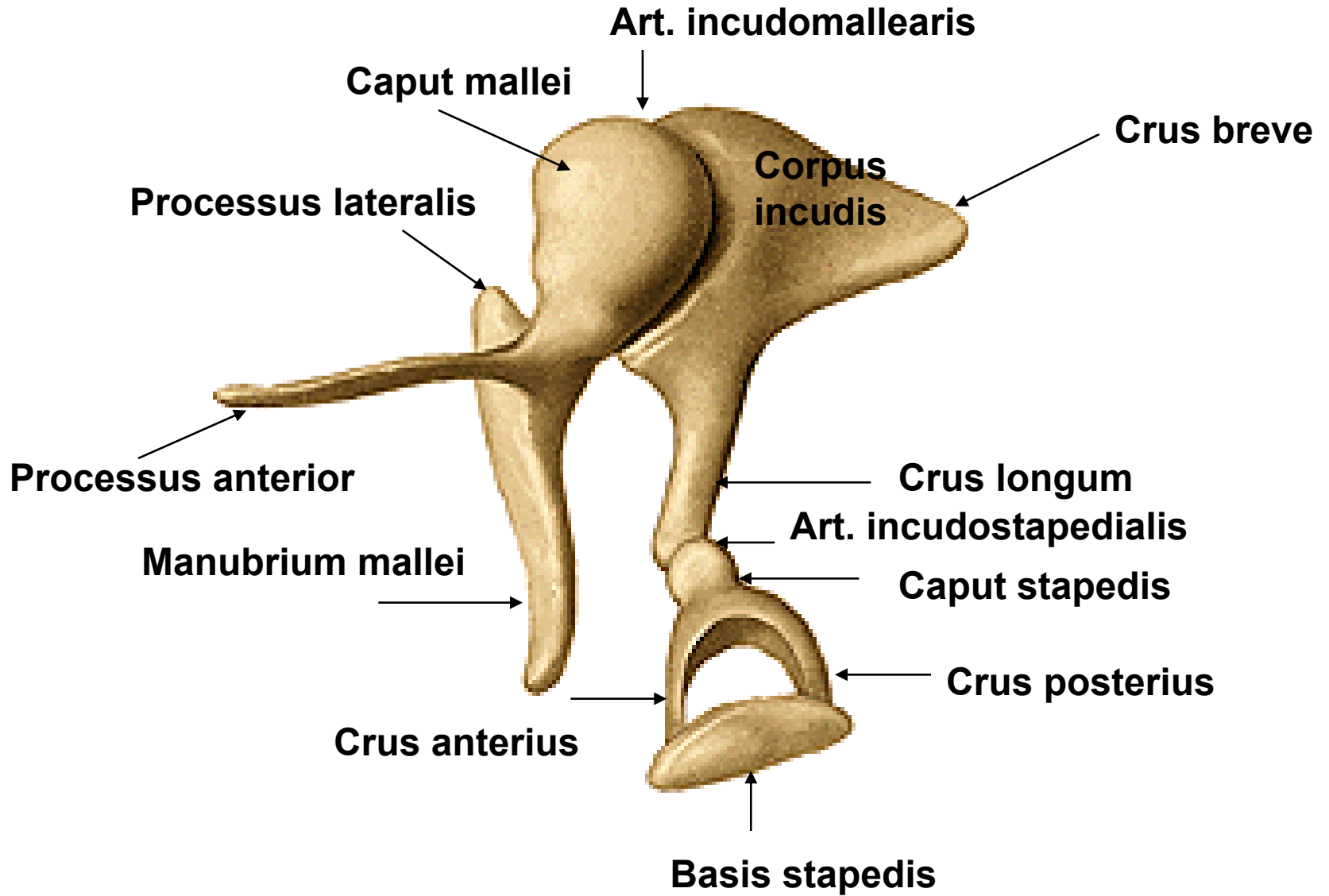

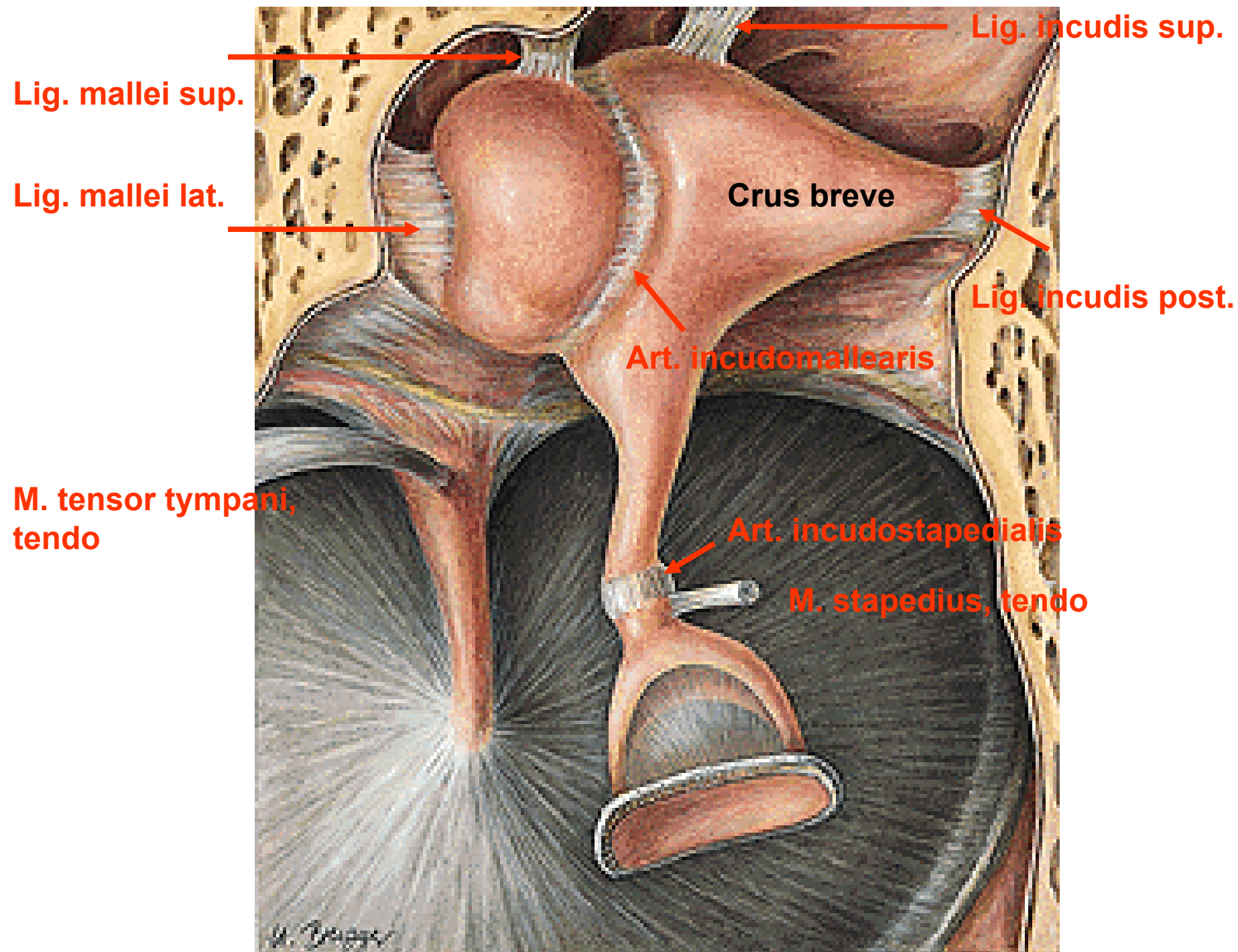

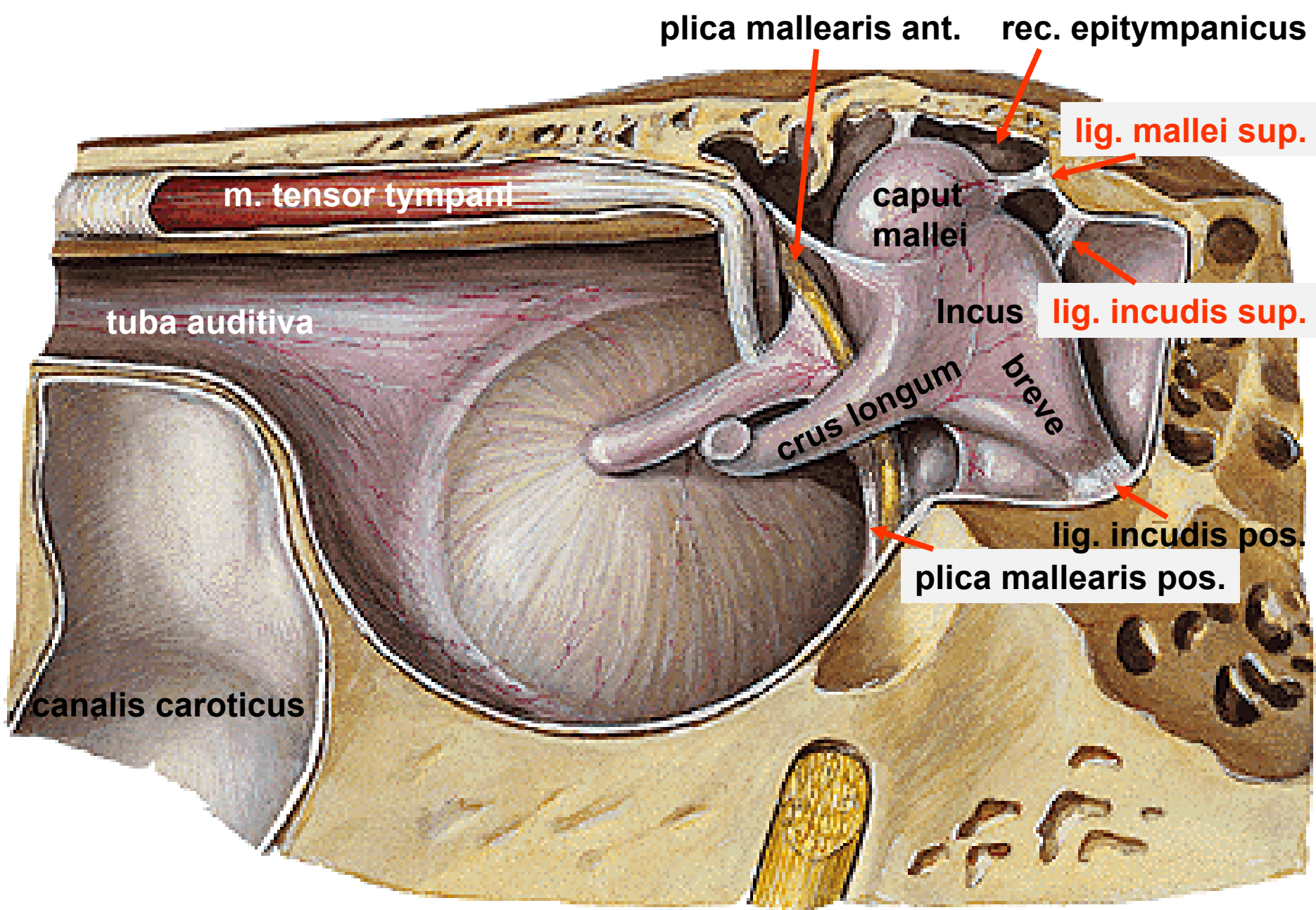

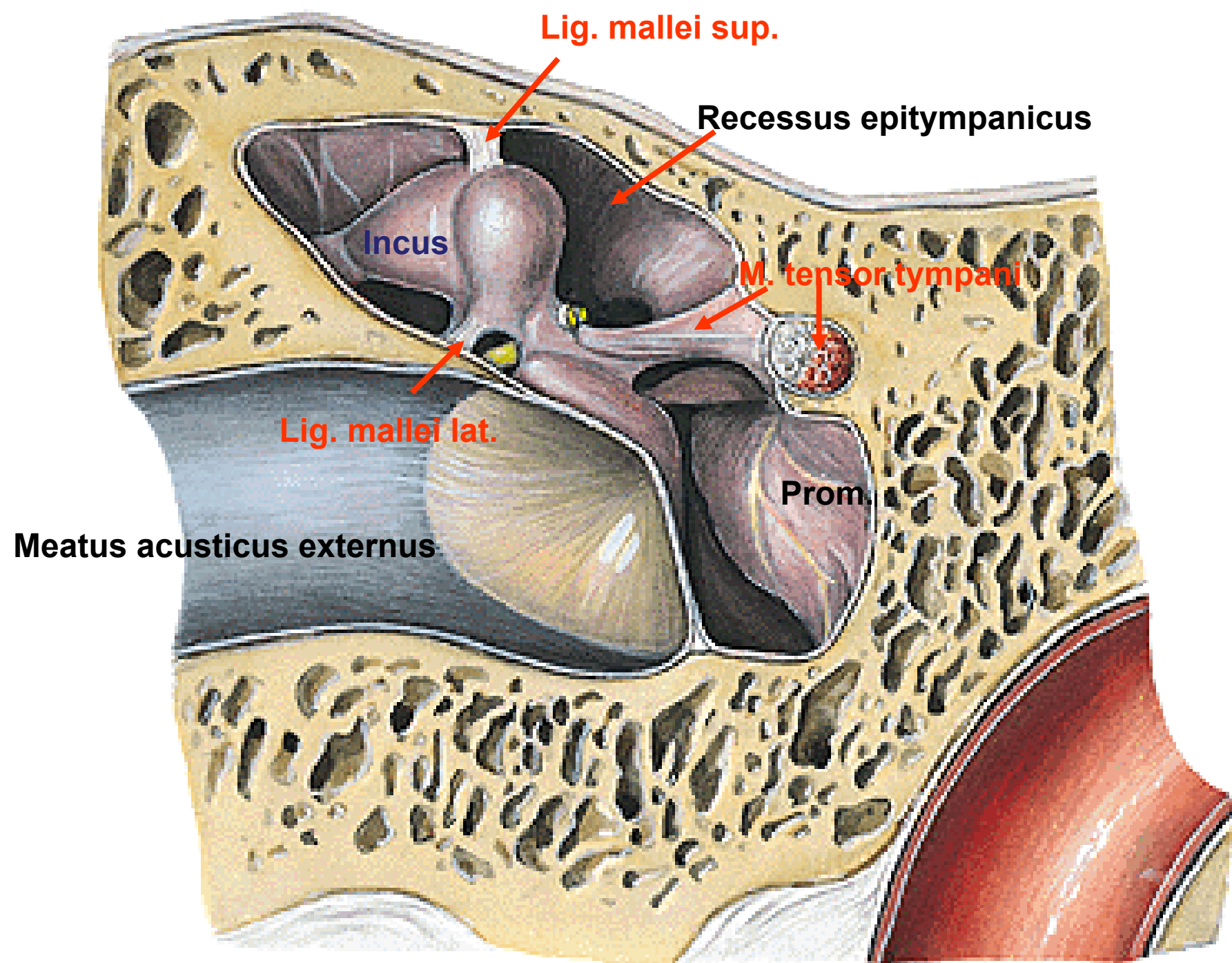

TUBA AUDITIVA, SLUCHOVÁ (EUSTACHOVA) TRUBICE

pars ossea tubae auditivae (10mm)

ostium tympanicum tubae auditivae

pars cartilaginea tubae auditivae (25 mm)

lamina medialis et lateralis

ostium pharyngeum tubae auditivae

torus tubarius

lymfatická tkáň (tonsilla tubaria)



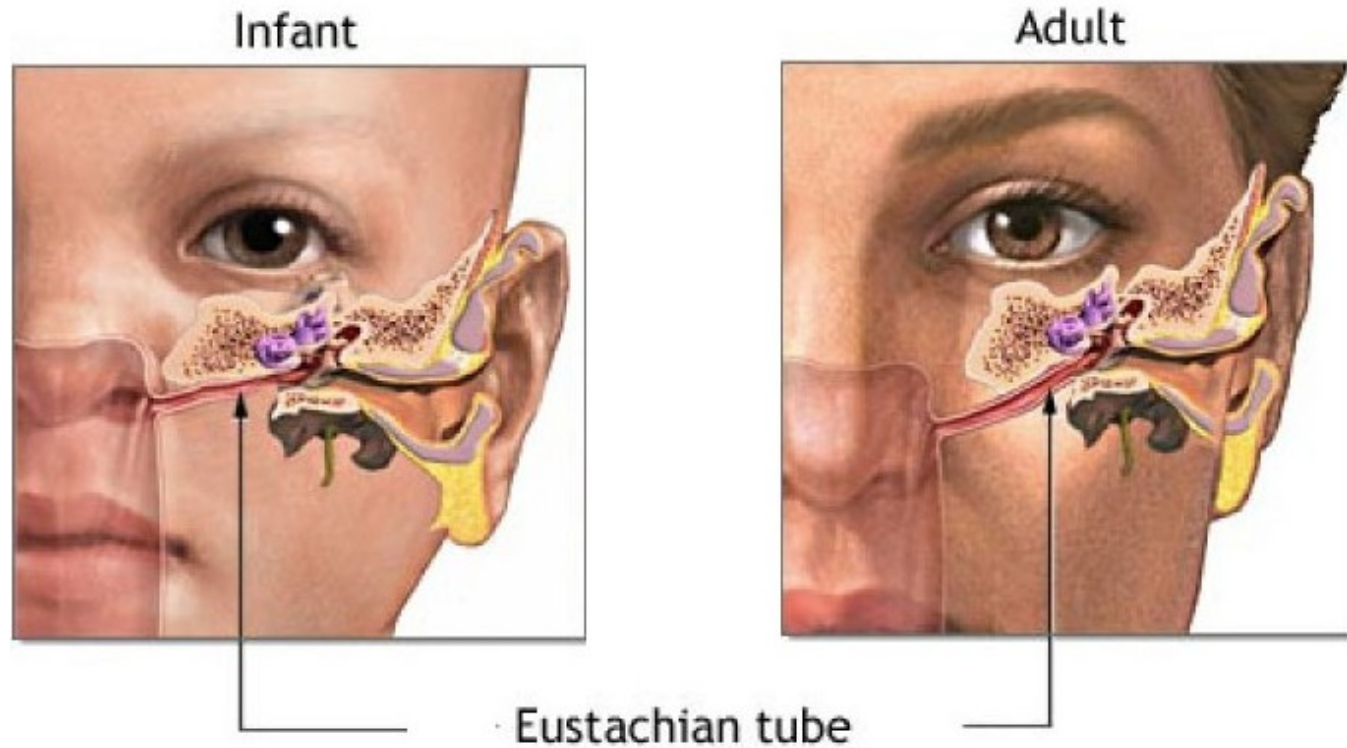

TUBA AUDITIVA, SLUCHOVÁ (EUSTACHOVA) TRUBICE



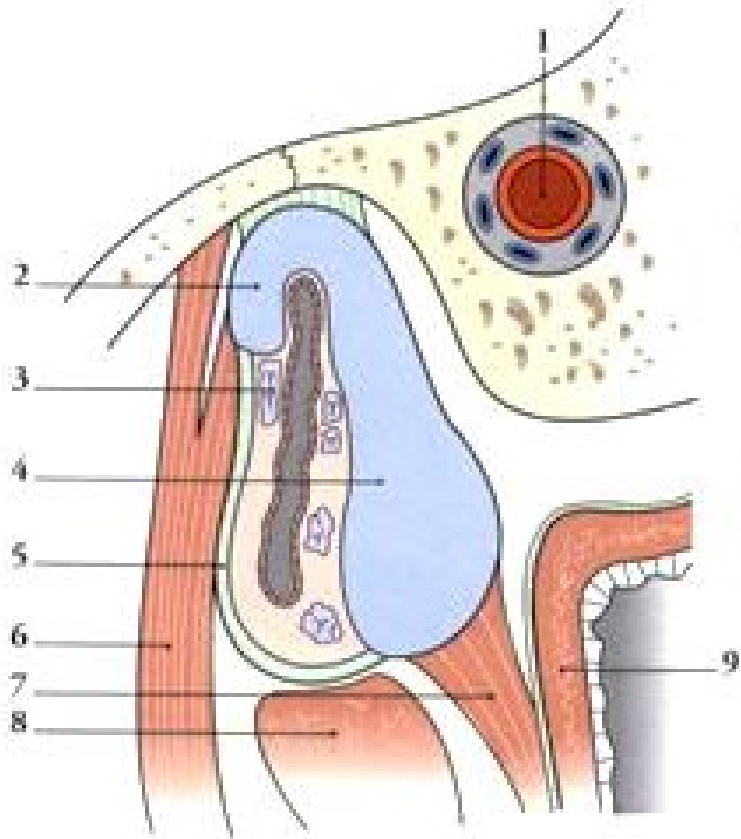

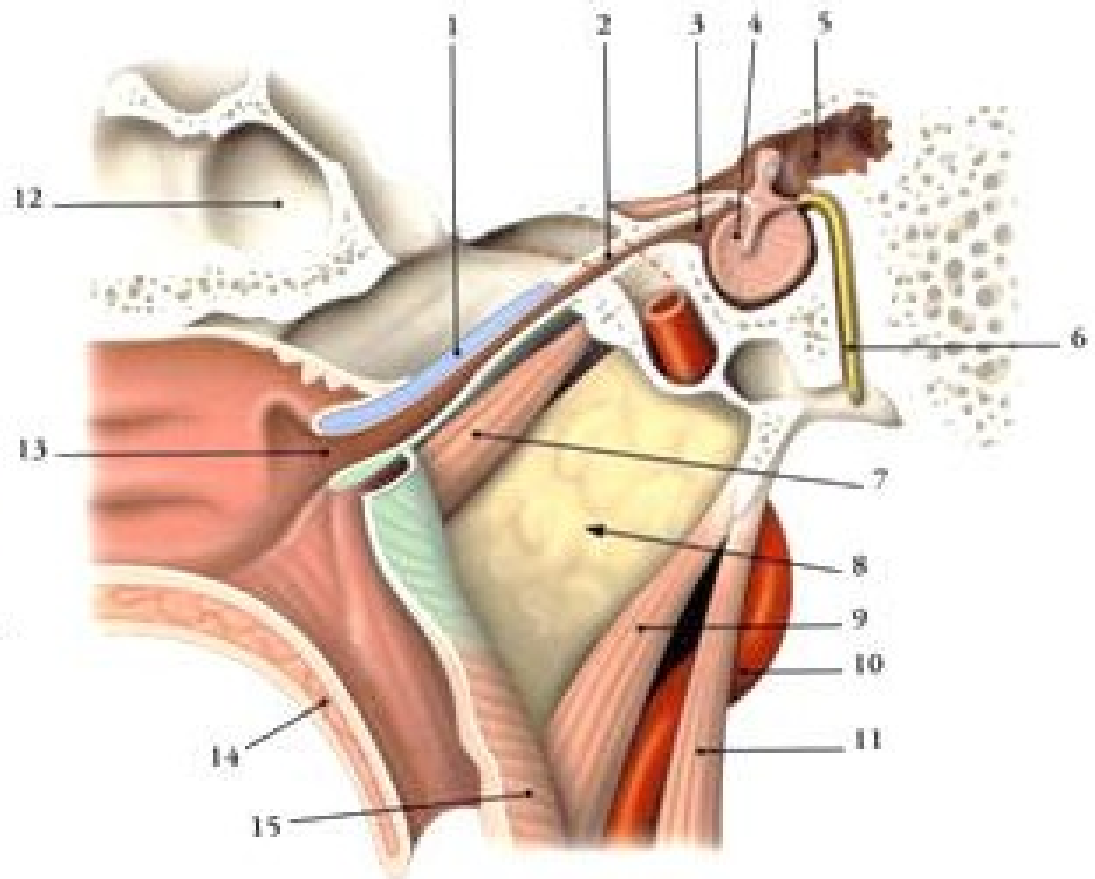

TORUS TUBARIUS, torus levatorius, plica salpingopharyngea



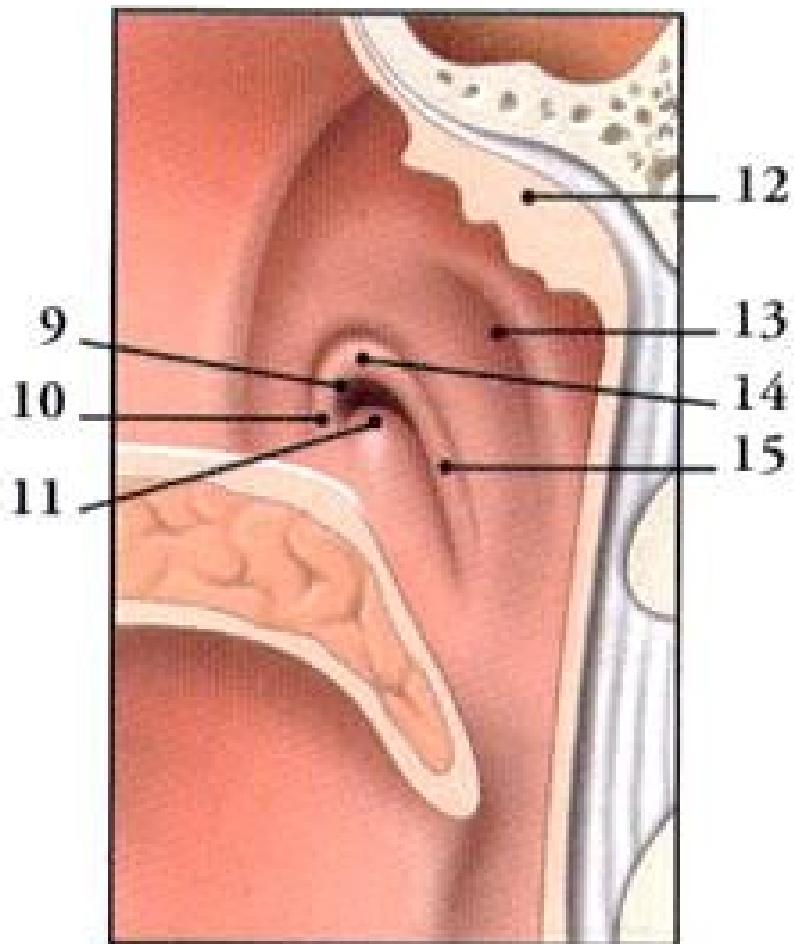

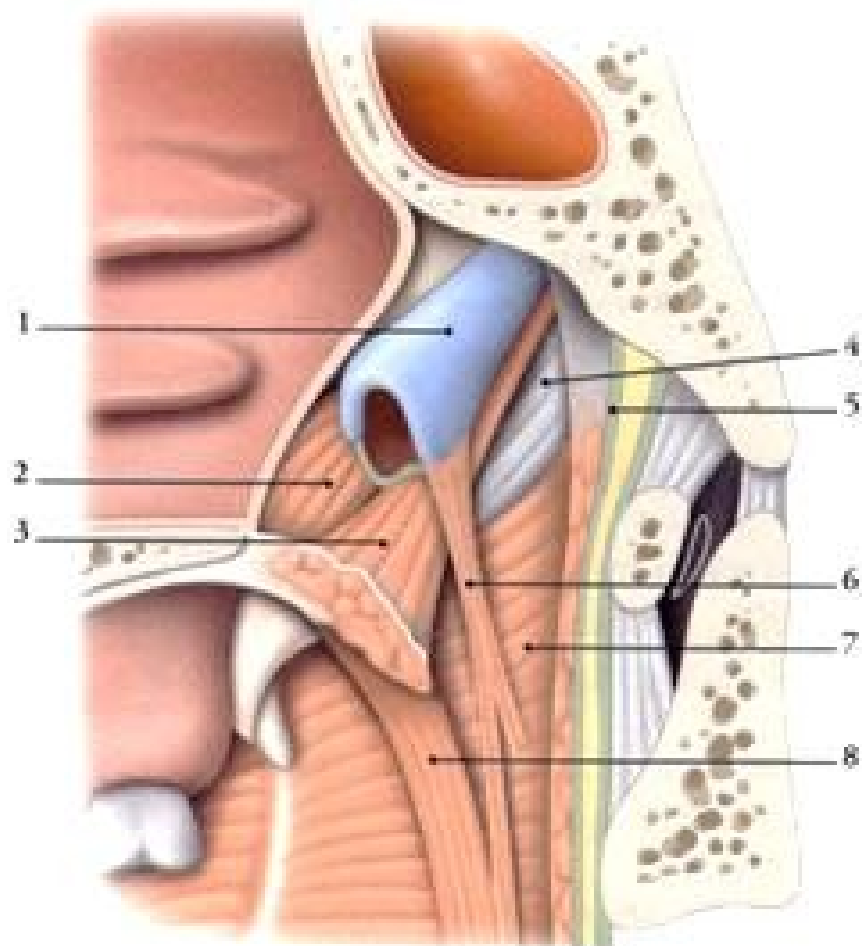

A

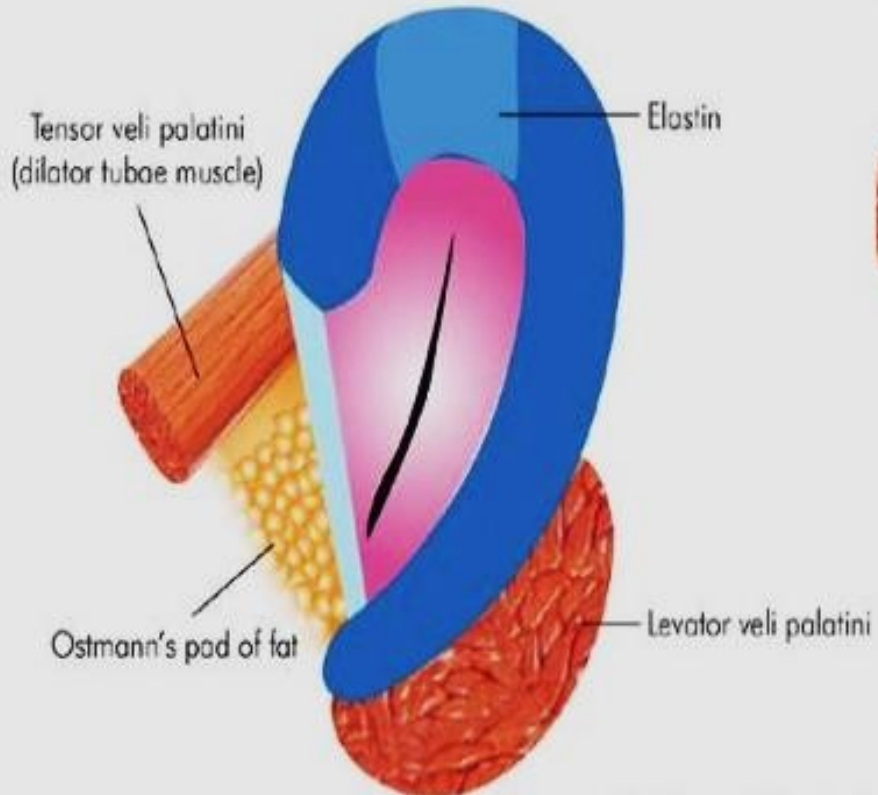

B



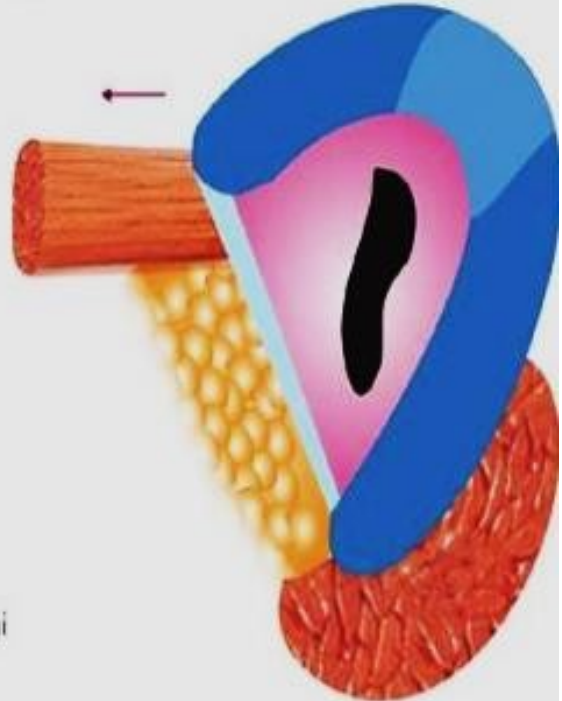

AURIS INTERNA - LABYRINTHUS OSSEUS

Right Osseous Labyrinth
Anterolateral View



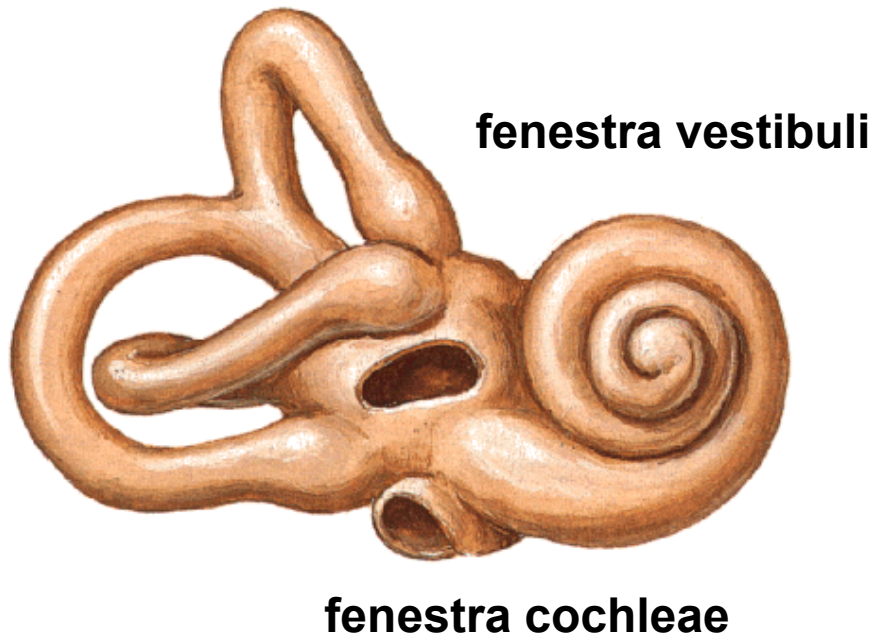

- vestibulum

-canales semicirculares ossei

anterior

posterior

crus communae
ampulla ossea

lateralis

crus simplex

- cochlea

COCHLEA (KOSTĚNÝ HLEMÝŽĎ)

modiolus

lamina spiralis ossea

canalis spiralis osseus

canales longitudinales

tractus spiralis foraminosus

AURIS INTERNA



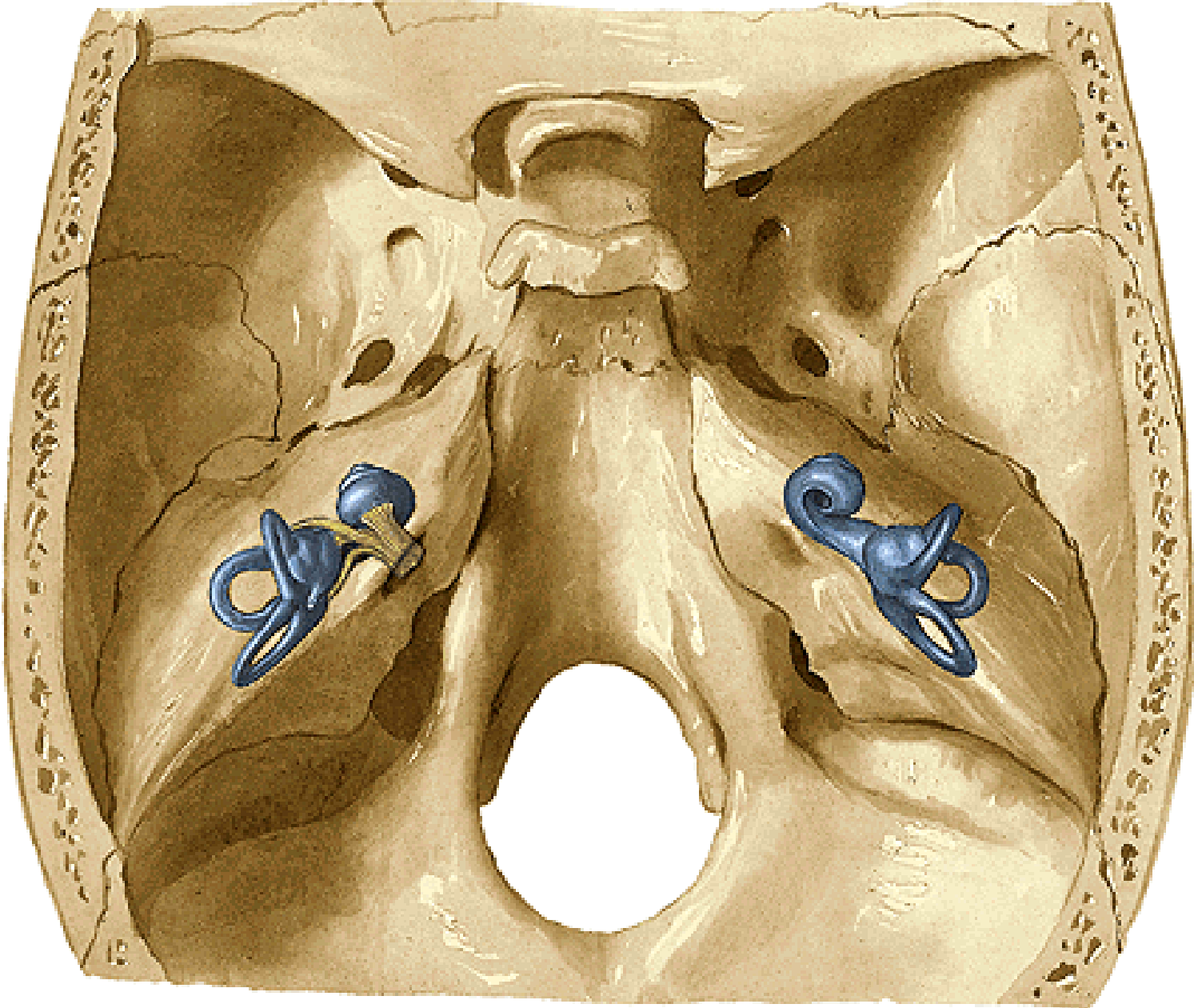

VESTIBULUM



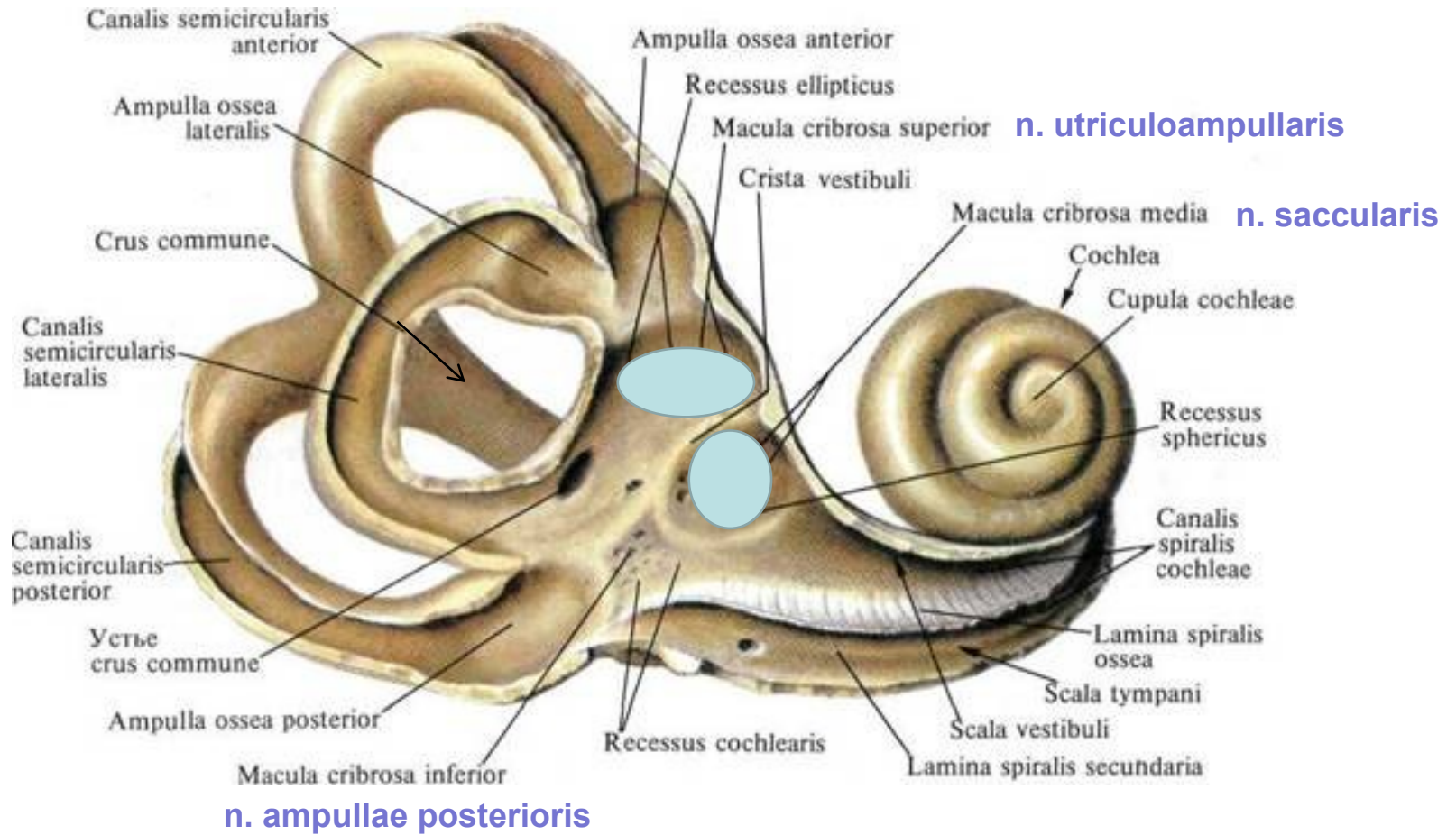

LABYRINTHUS MEMBRANACEUS

labyrinthus vestibularis

- utriculus et sacculus
- d. utriculosaccularis → d. endolymphaticus (aqueductus vestibuli) → saccus endolymph.
- ductus semicirculares

macula statica utriculi et sacculi
cristae ampullares

labyrinthus cochlearis

- ductus cochlearis *lamina basilaris*
 membrana vestibularis Reissneri
 stěna kostěného kanálku

organum spirale Corti *membrana tectoria*

LABYRINTHUS MEMBRANACEUS



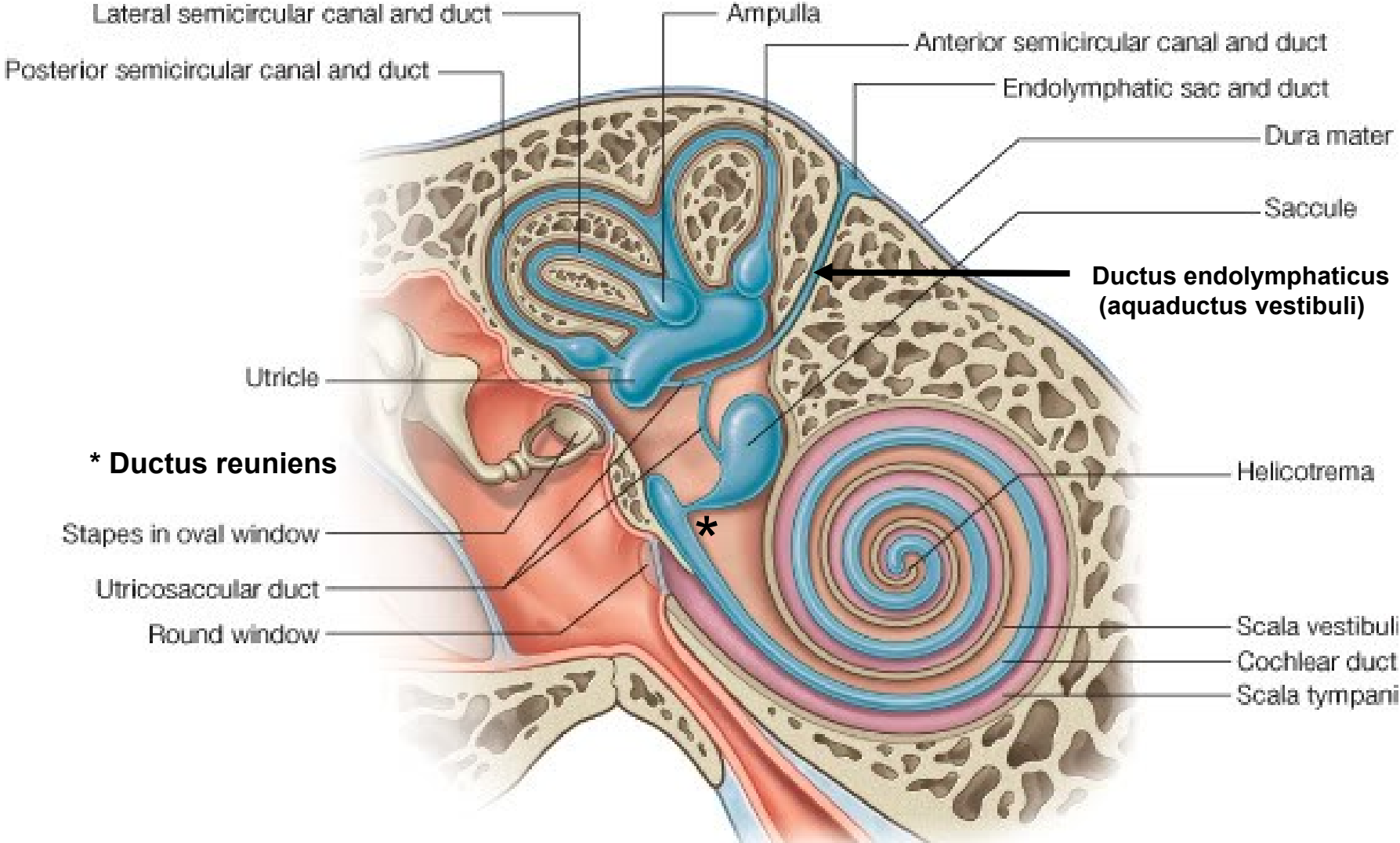

LABYRINTHUS MEMBRANACEUS



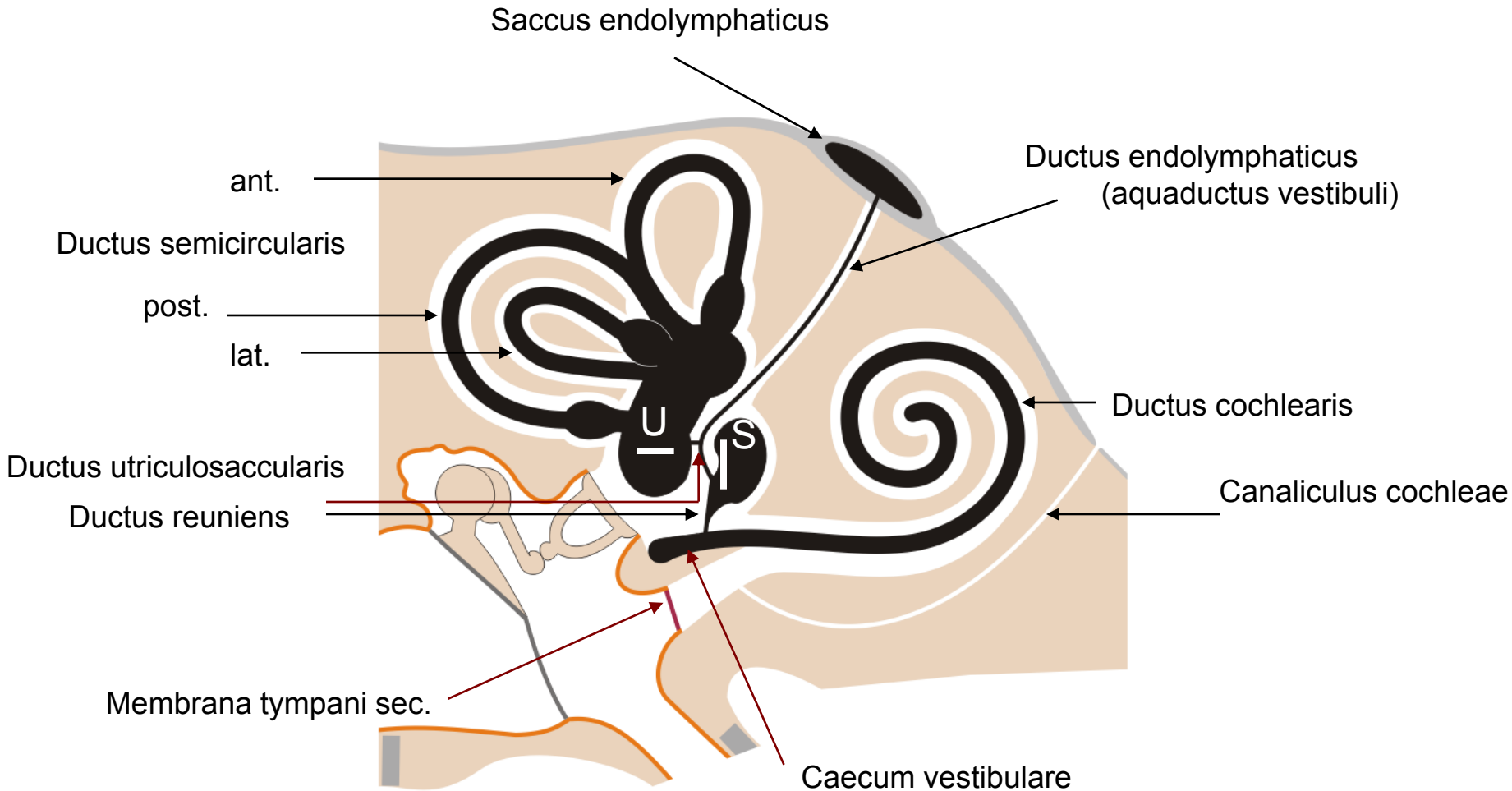

DUCTUS COCHLEARIS



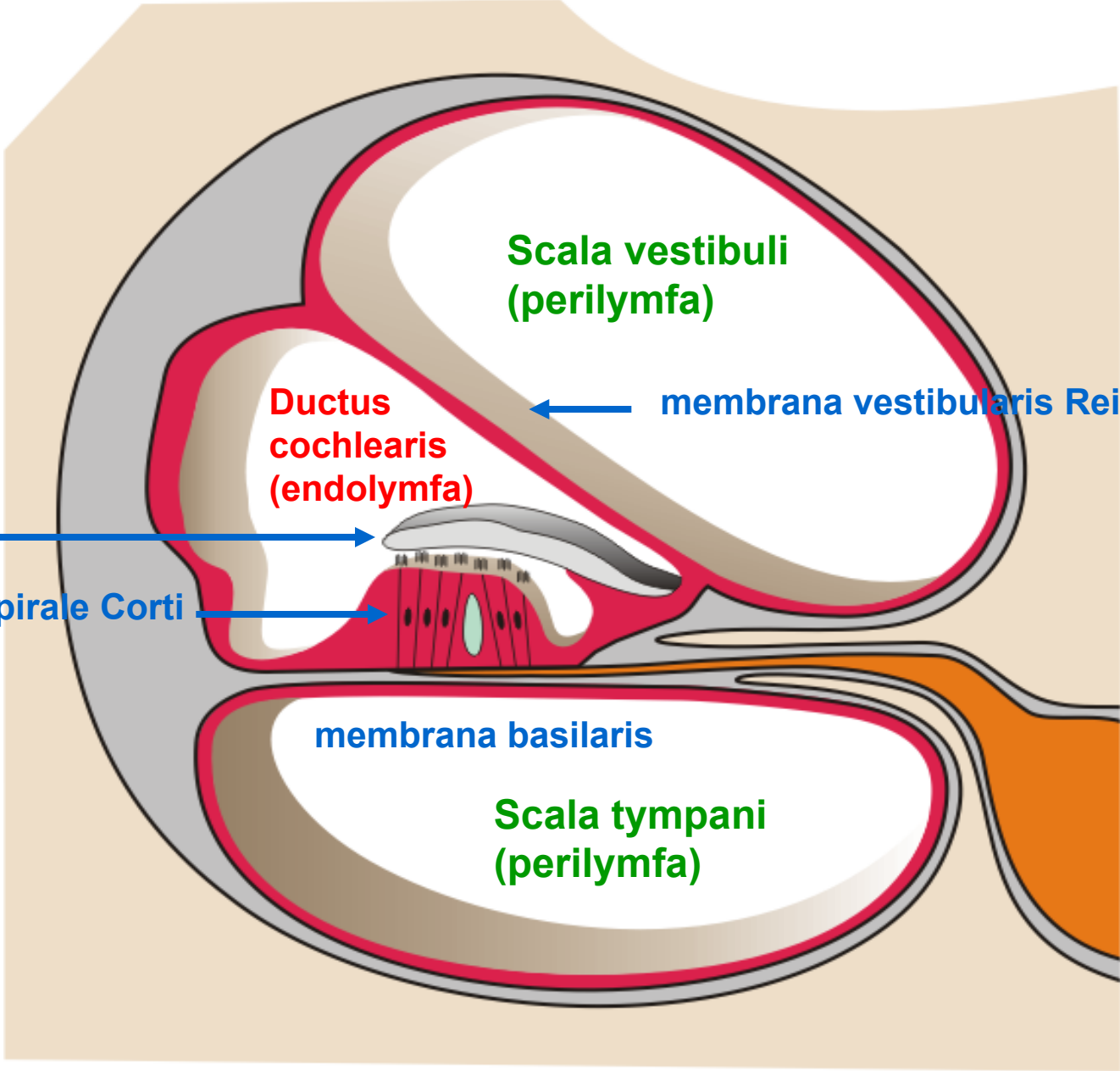

Scala vestibuli
(perilymfa)

Ductus
cochlearis
(endolymfa)

membrana vestibularis Reissneri

membrana
tectoria

organum spirale Corti

membrana basilaris

Scala tympani
(perilymfa)



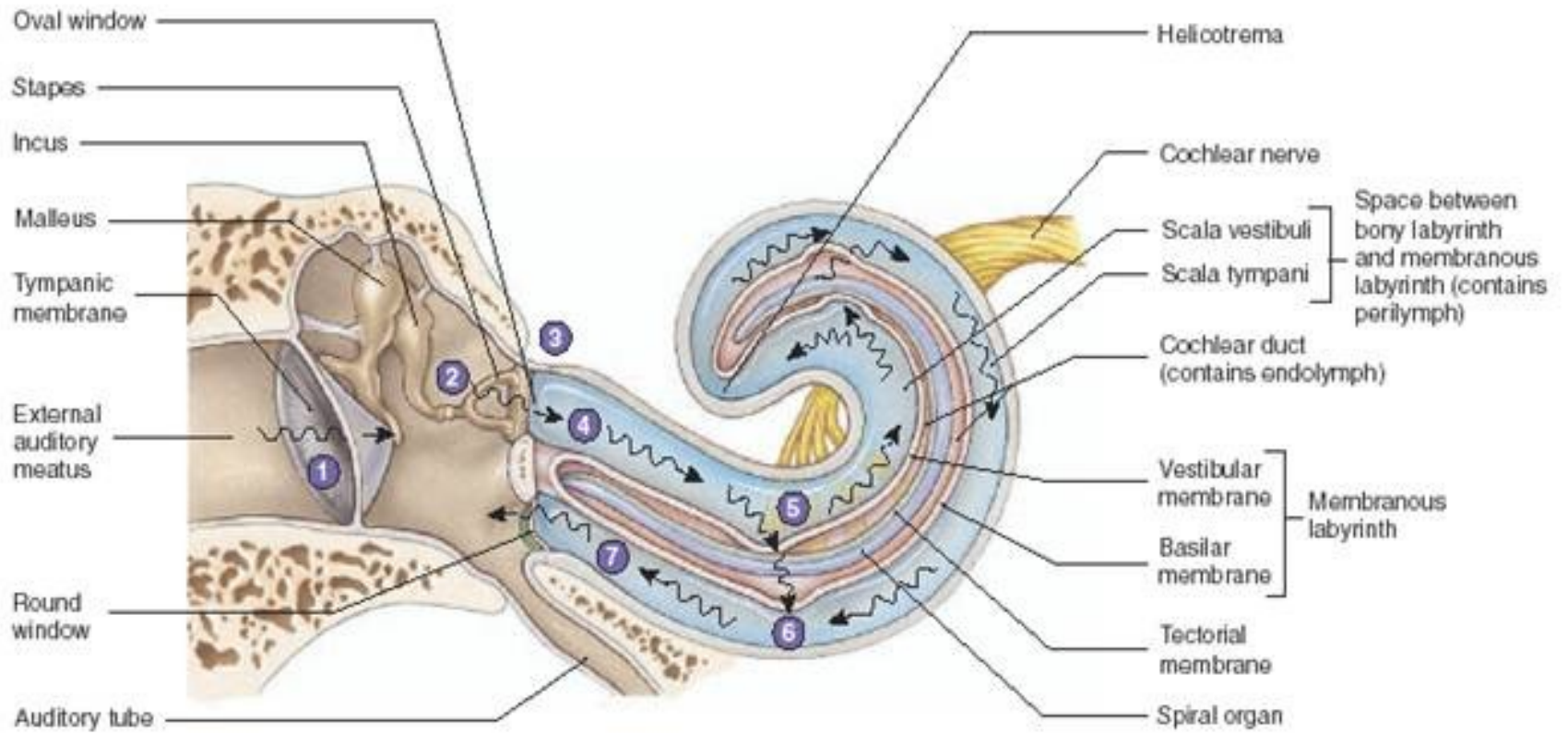

LEARIS

