

LYMPHATIC SYSTEM

Vasa lymphocapillaria – rete lymphocapillare

Lymphoedema, metastasis

Vasa lymphatica – vas afferens, vas efferens

Lymphangion

Trunci lymphatici

Lympha – chylus

Folliculi lymphatici, nodi lymphatici, tonsillae, lien, mucosa-associated lymphoid tissue, thymus





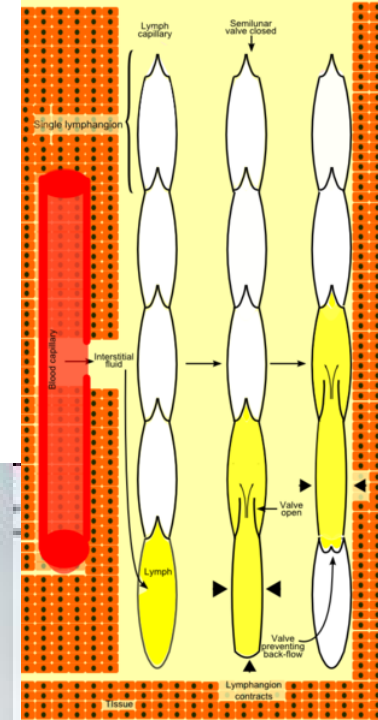

Nodus lymphaticus

- capsula
- trabeculae
- reticulum
- cortex
- medulla
- hilum
- sinus subcapsularis
- sinus corticalis (peritrabecularis)
- sinus terminalis (medullaris)



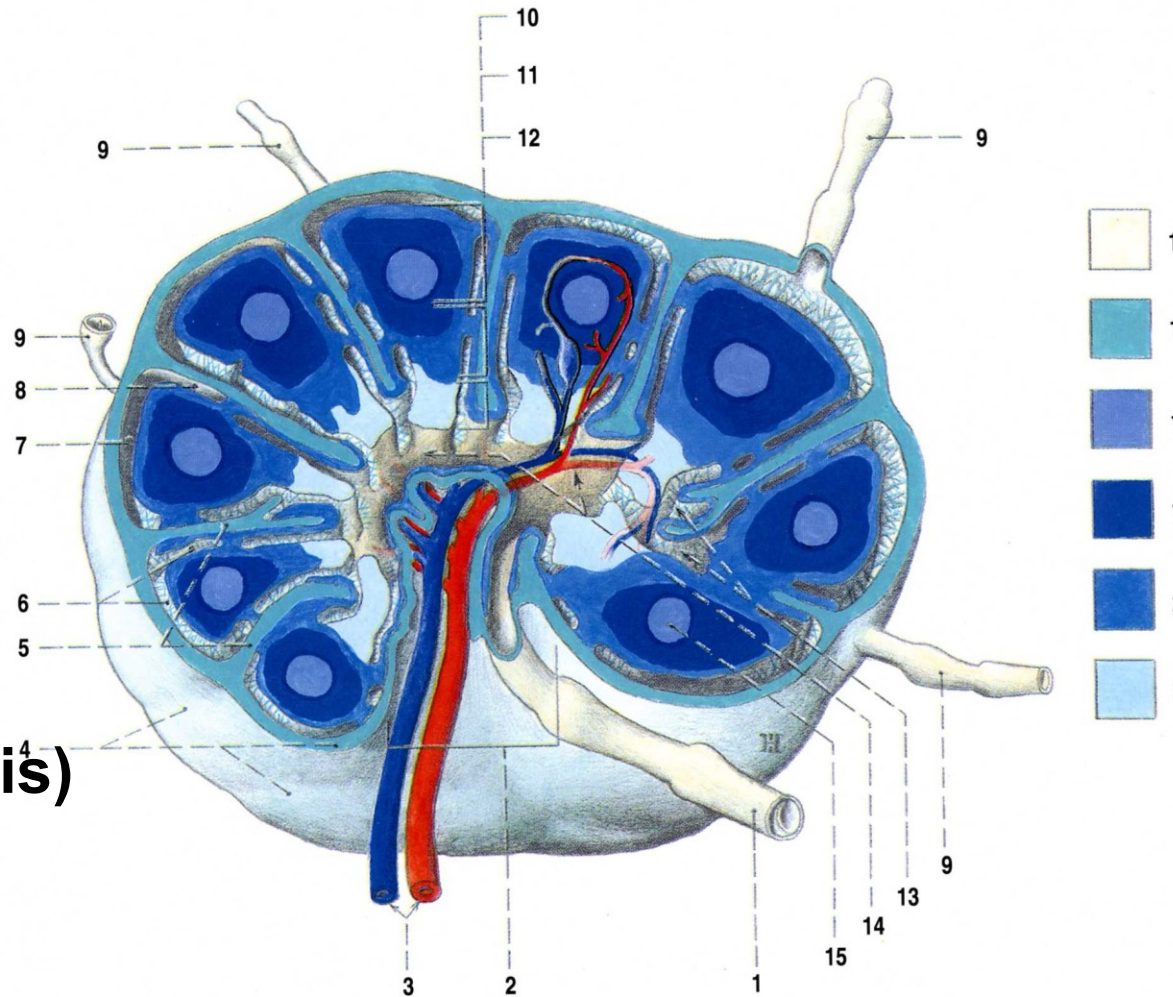

Tributary region Regional lymph nodes

Obr. 124. STAVBA MÍZNÍ UZLINY (schéma); krevní cévy znázorněny jen v jednom mízním uzlíku

- 1 vas efferens nodi lymphatici
- 2 hilum nodi lymphatici
- 3 krevní cévy uzliny
- 4 capsula nodi lymphatici
- 5 trabeculae
- 6 sinusy uzliny s retikulem
- 7 subkapsulární sinus
- 8 peritrabekulární sinus
- 9 vasa afferentia nodi lymphatici
- 10 cortex uzliny s mízními uzlíky

- 11 parakortikální zóna uzliny
- 12 medulla
- 13 medulární sinus
- 14 terminální sinus
- 15 zárodečné centrum mízního uzlíku
- 16 mízní cévy a sinusy v uzlině
- 17 capsula et trabeculae nodi lymphatici
- 18 zárodečné centrum mízního uzlíku
- 19 intermediární zóna uzlíku obklopující zárodečné centrum
- 20 zevní zóna uzlíku
- 21 medulla nodi lymphatici

Tonsilla palatina

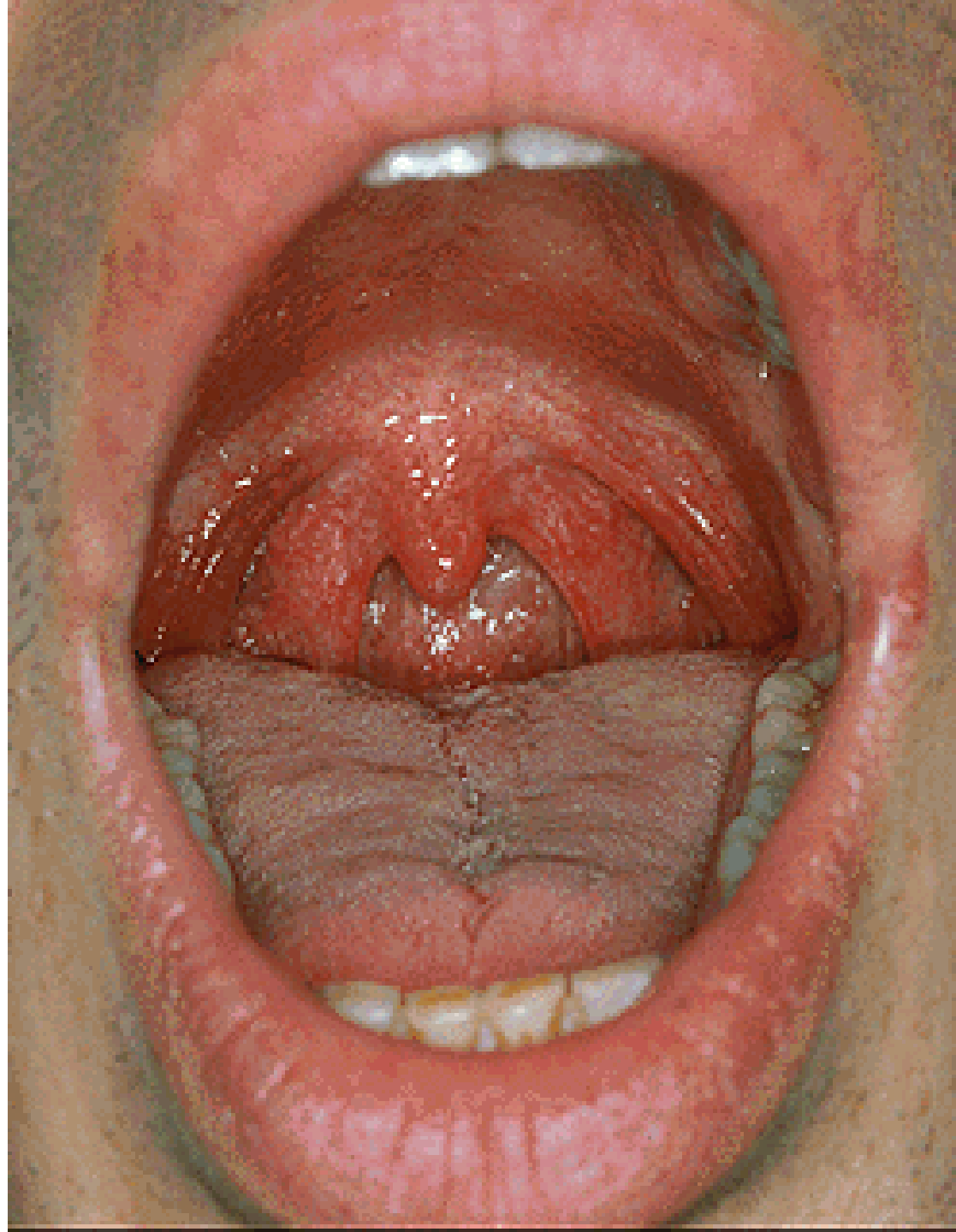

Tonsilla lingualis

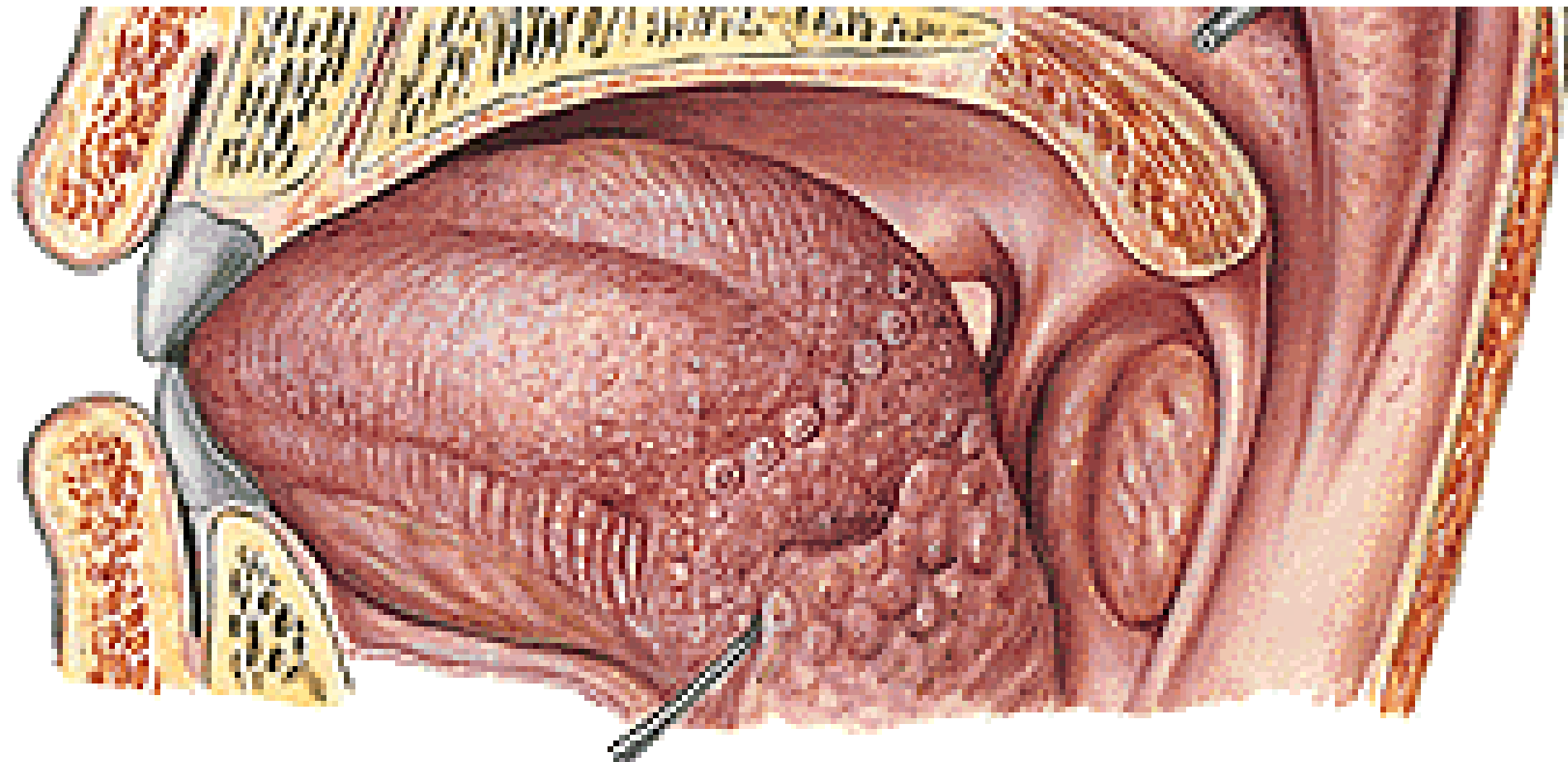

Tonsilla pharyngea
Tonsilla tubaria

Waldeyer's tonsillar ring

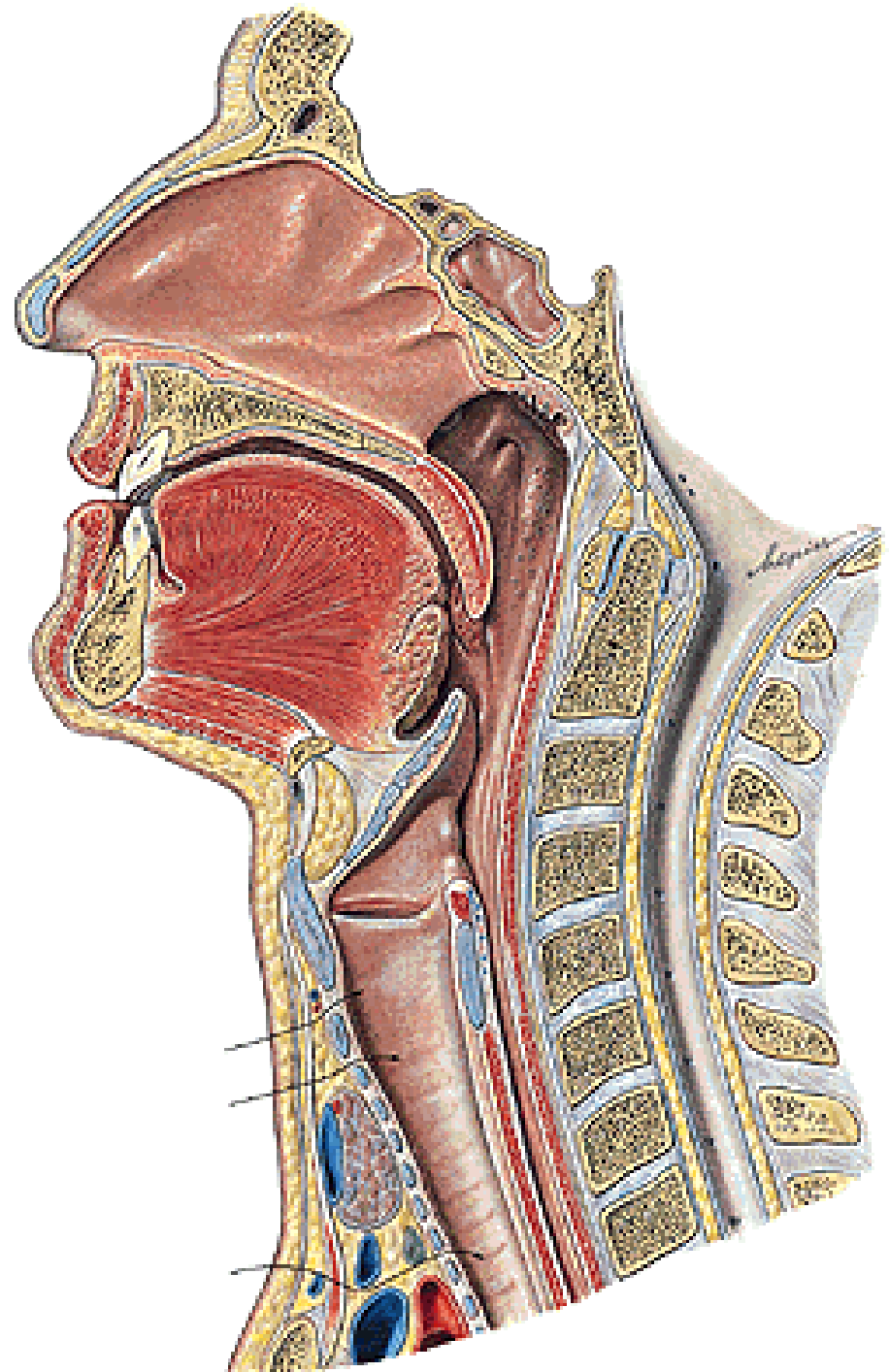

Tonsilla abdominalis – appendix vermiformis



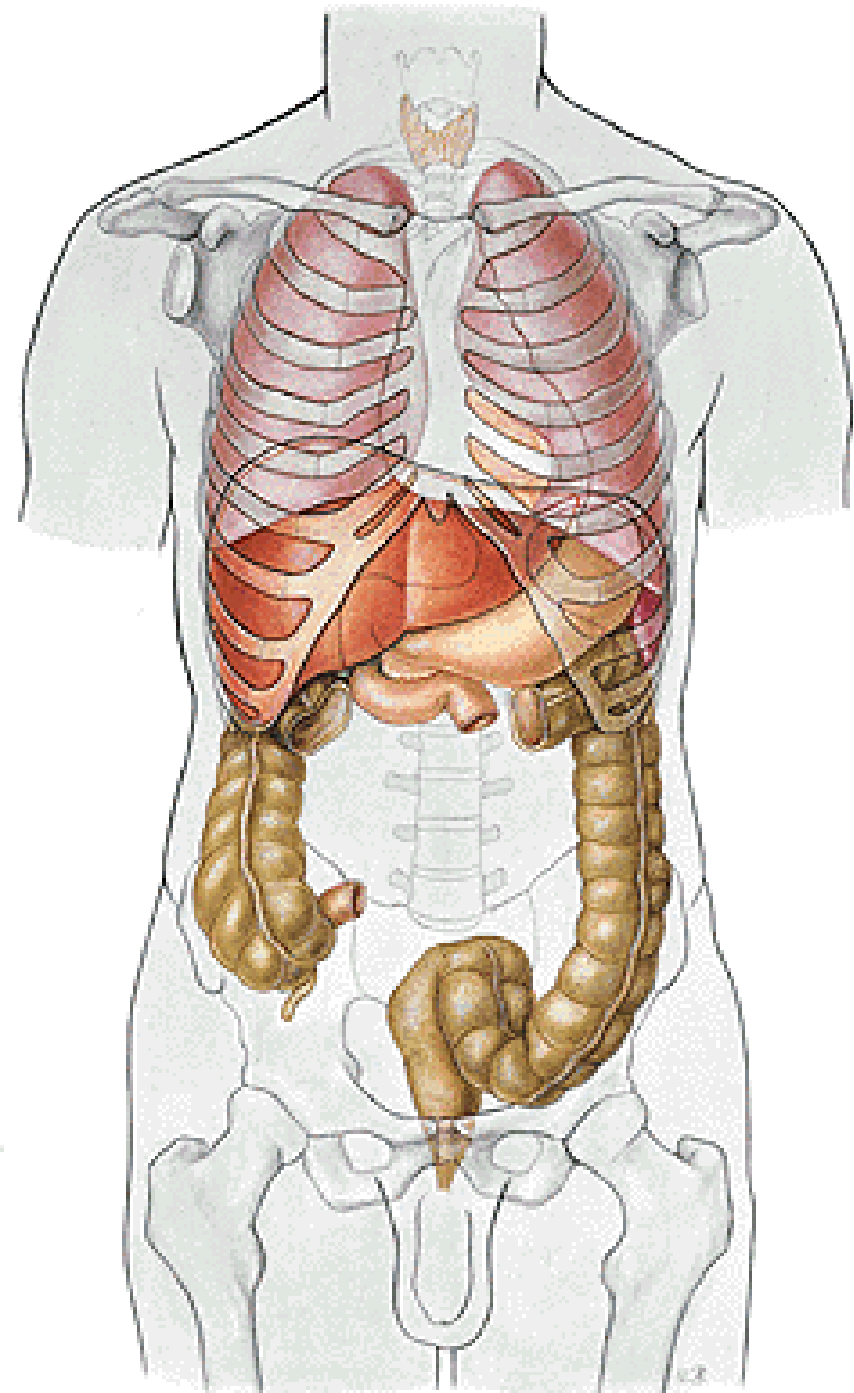

Lien, splen

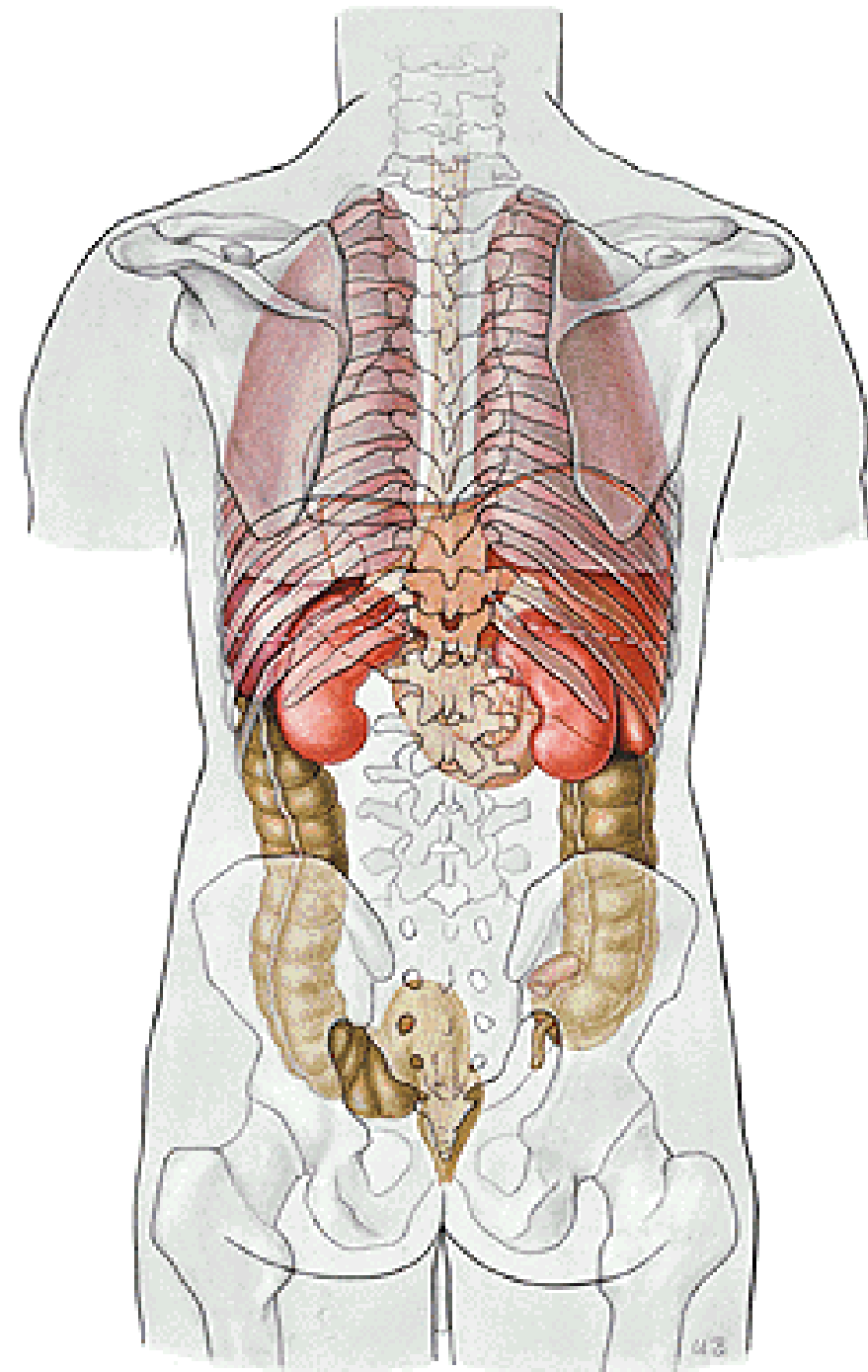

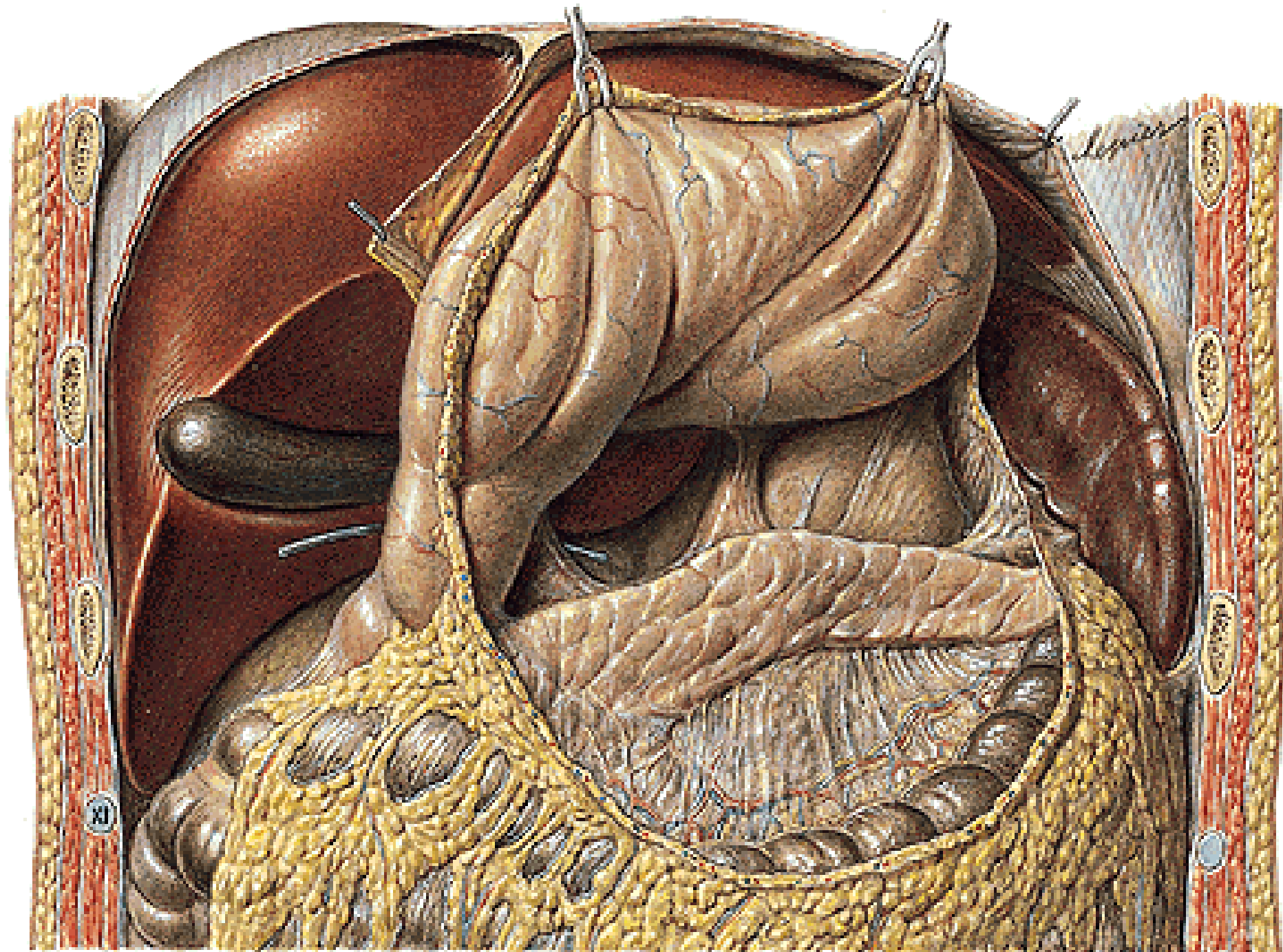

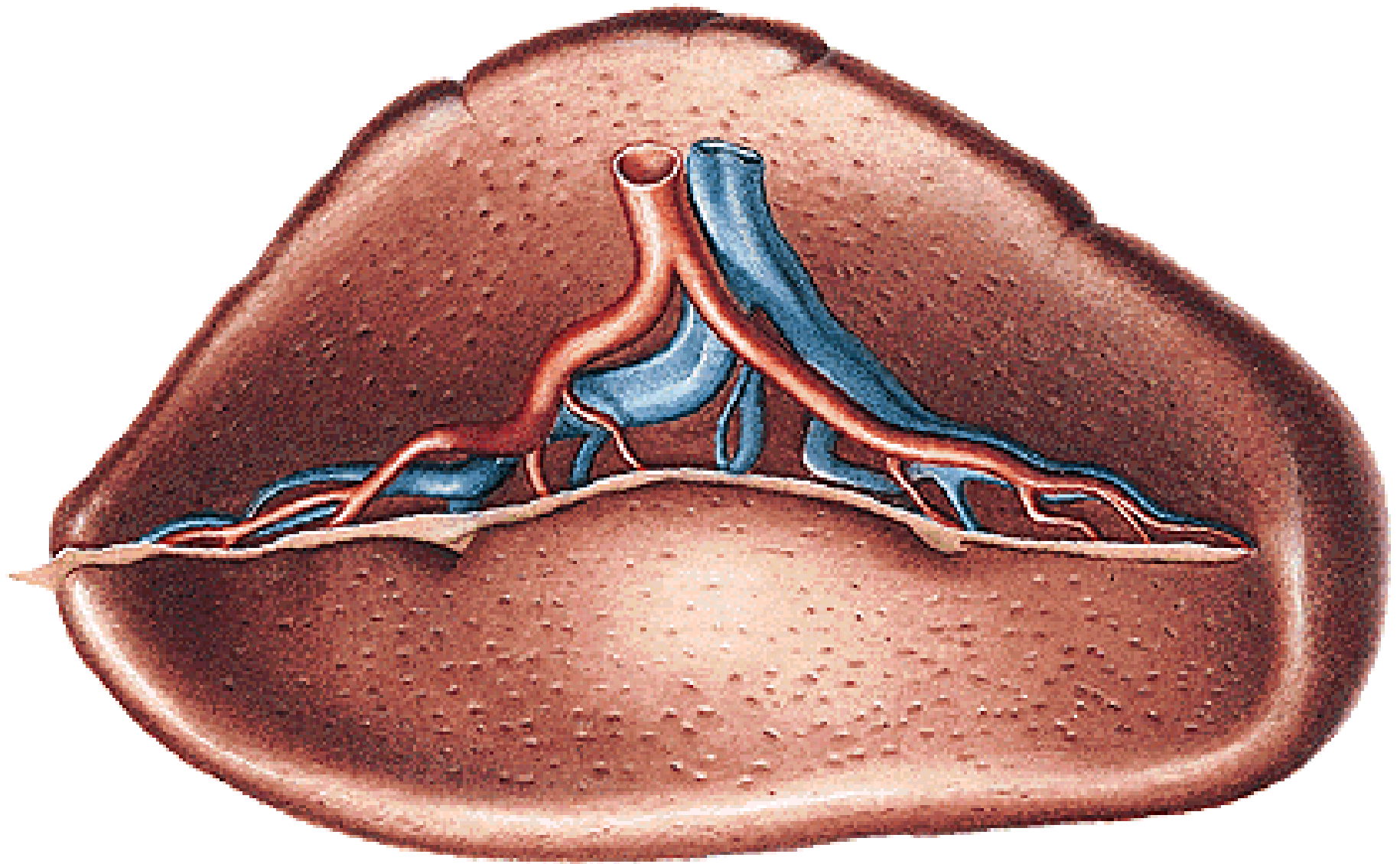

Reticulum Pulpa rubra Pulpa alba

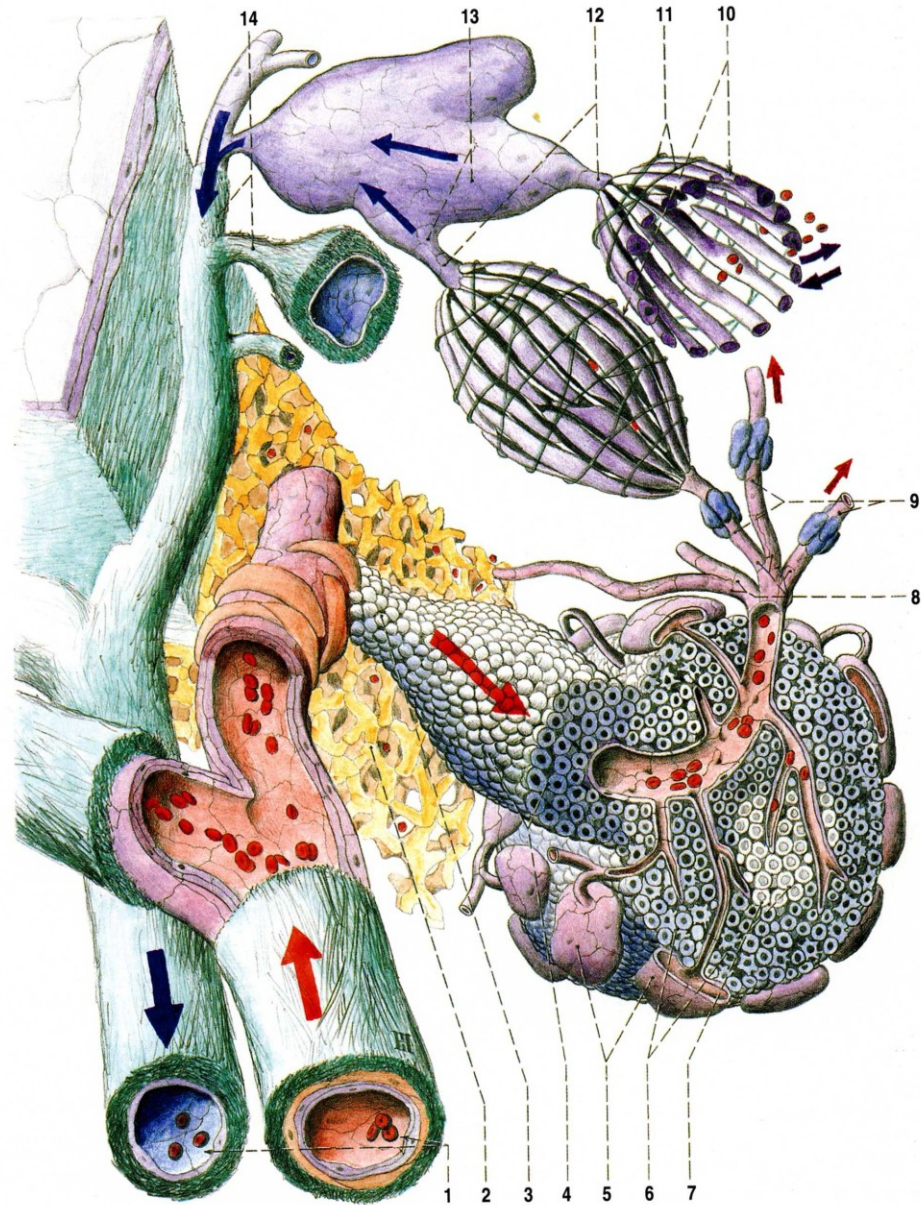

Obr. 123. STAVBA SLEZINY A PRÚTOK KRVE SLEZINOU
(schéma); šipky udávají směry toku krve
1 trabekulární cévy sleziny
2 červená pulpa sleziny
3 periarteriální lymfatická pochva
4 bílá pulpa sleziny – jeden z folliculi lymphatici lienales
5 sinusy marginální zóny mizního uzlíku
6 marginální zóna uzlíku s dendritickými buňkami

7 zárodečné centrum uzlíku
8 penicillus (aa. penicillatae)
9 opouzdřené arterky se Schweiggerovým-Seidelovým pouzdrém
10 slezinové sinusy (sinus lienis)
11 retikulární vlákna obtáčeující sinusy
12 postkapilární žíly
13 tenkostěnné rozšířené dřeňové žíly
14 trabekulární žíly

Thymus

- lobus dx. et sin.





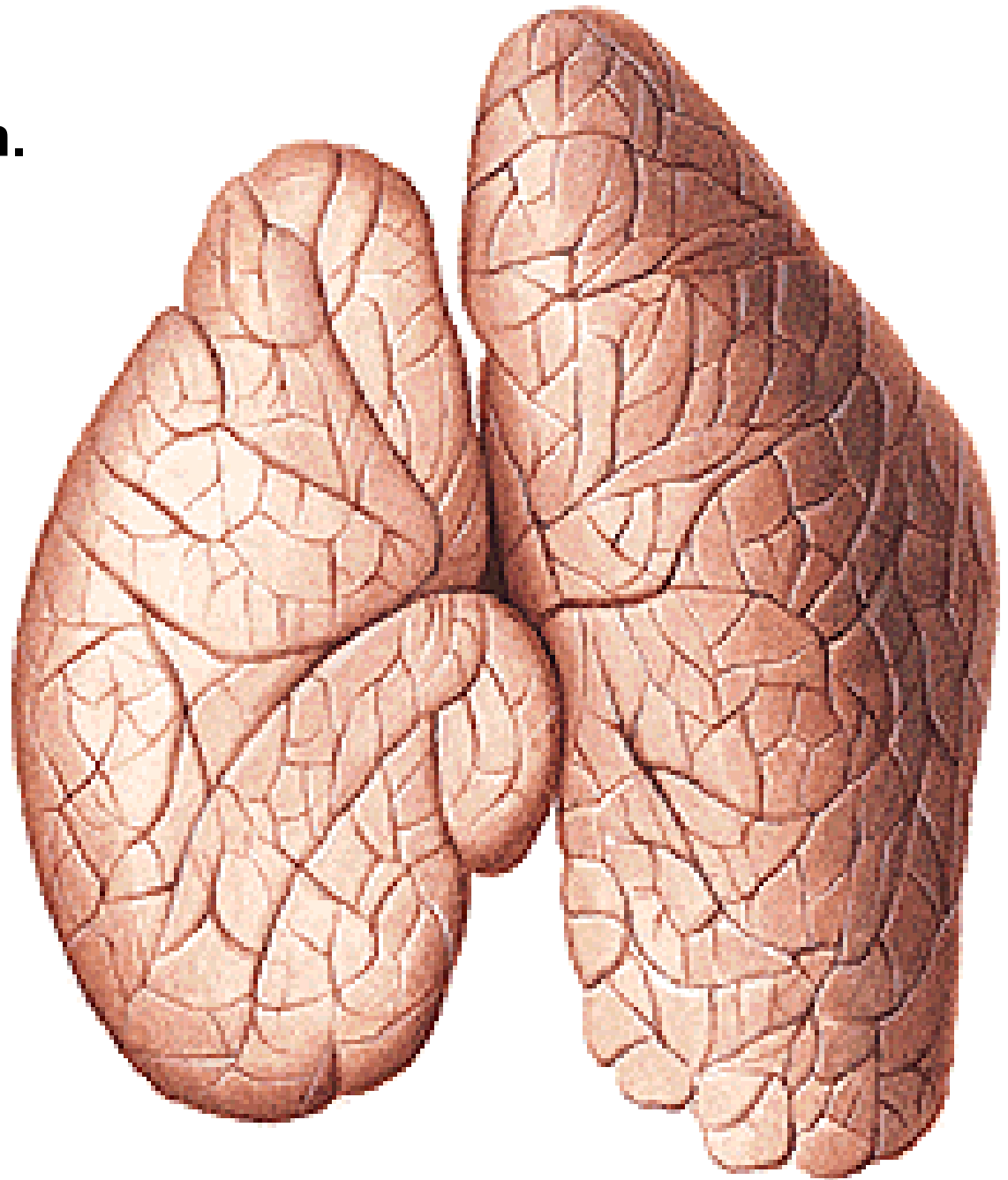

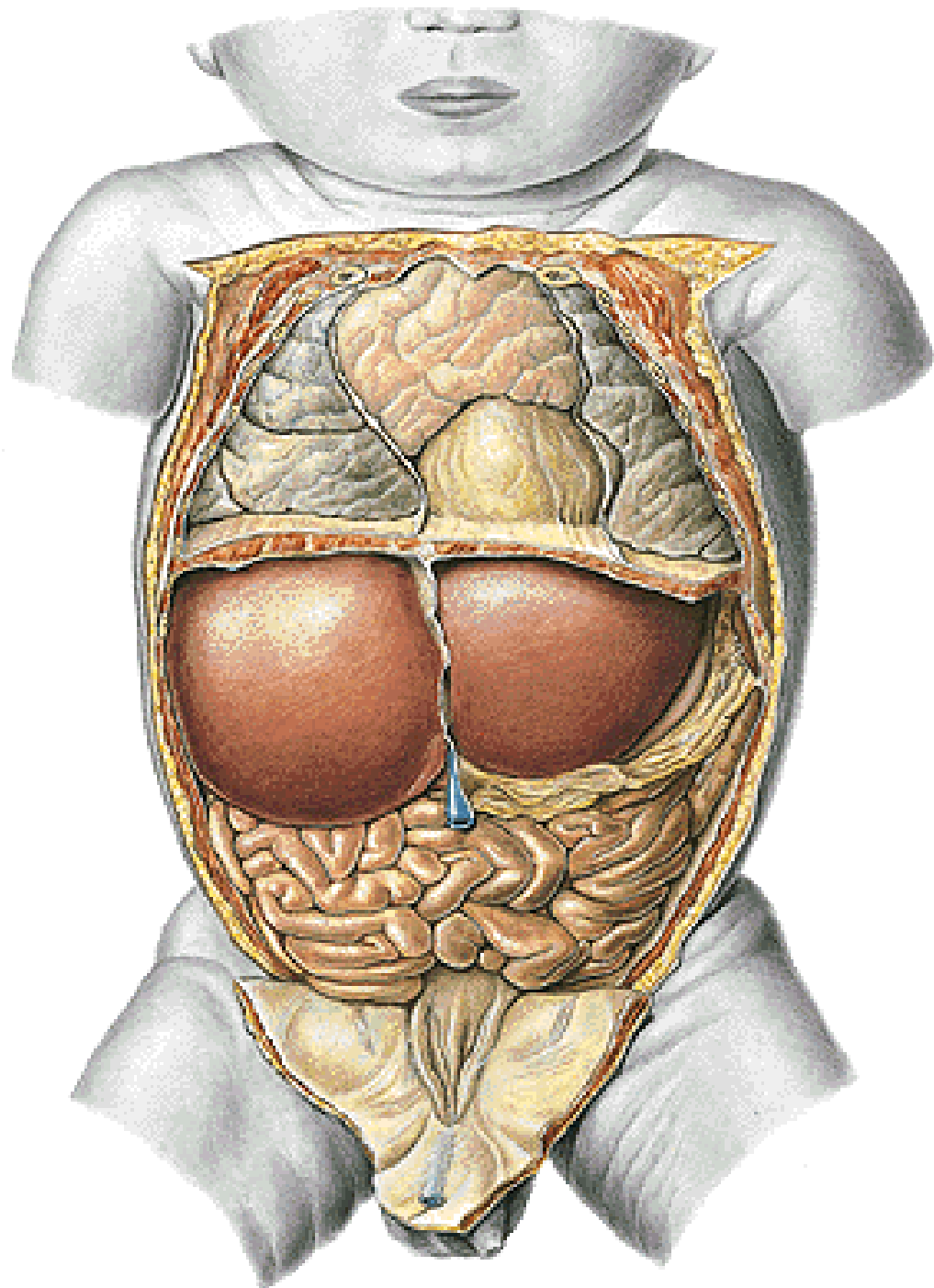

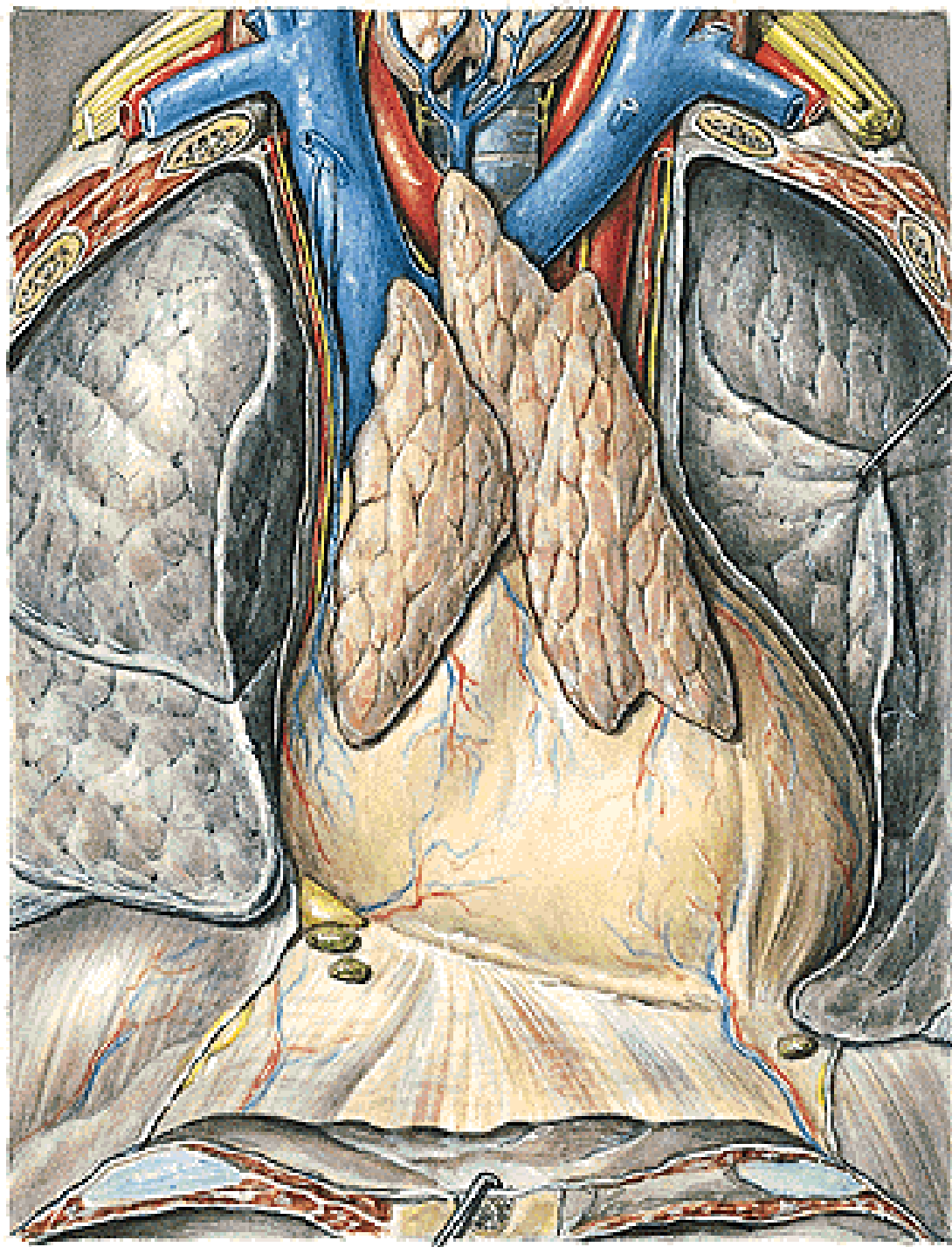

**Area interpleuralis sup.
(thymica)**



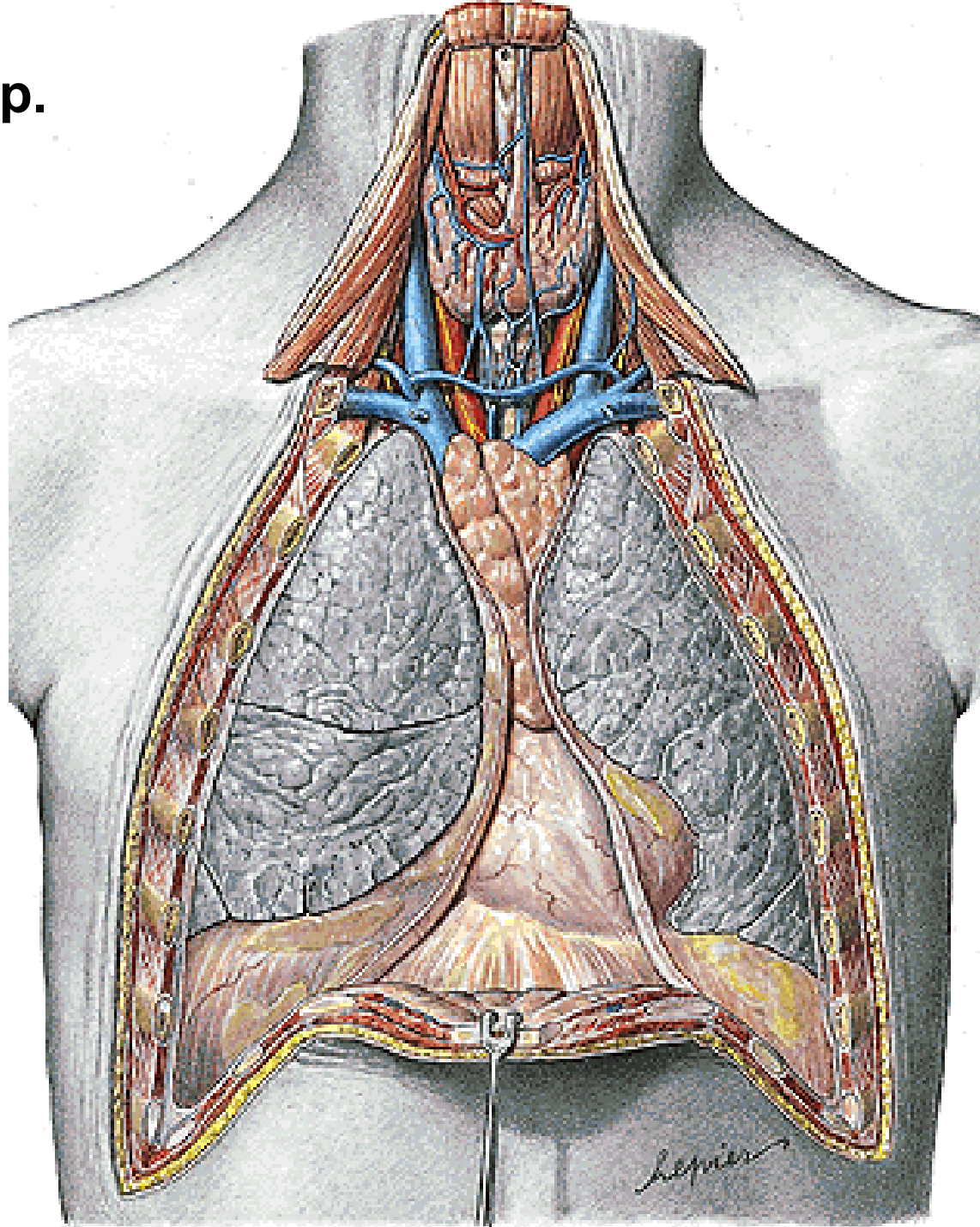

Thymus

- capsula
- reticulum
- lobuli
- cortex
- medulla

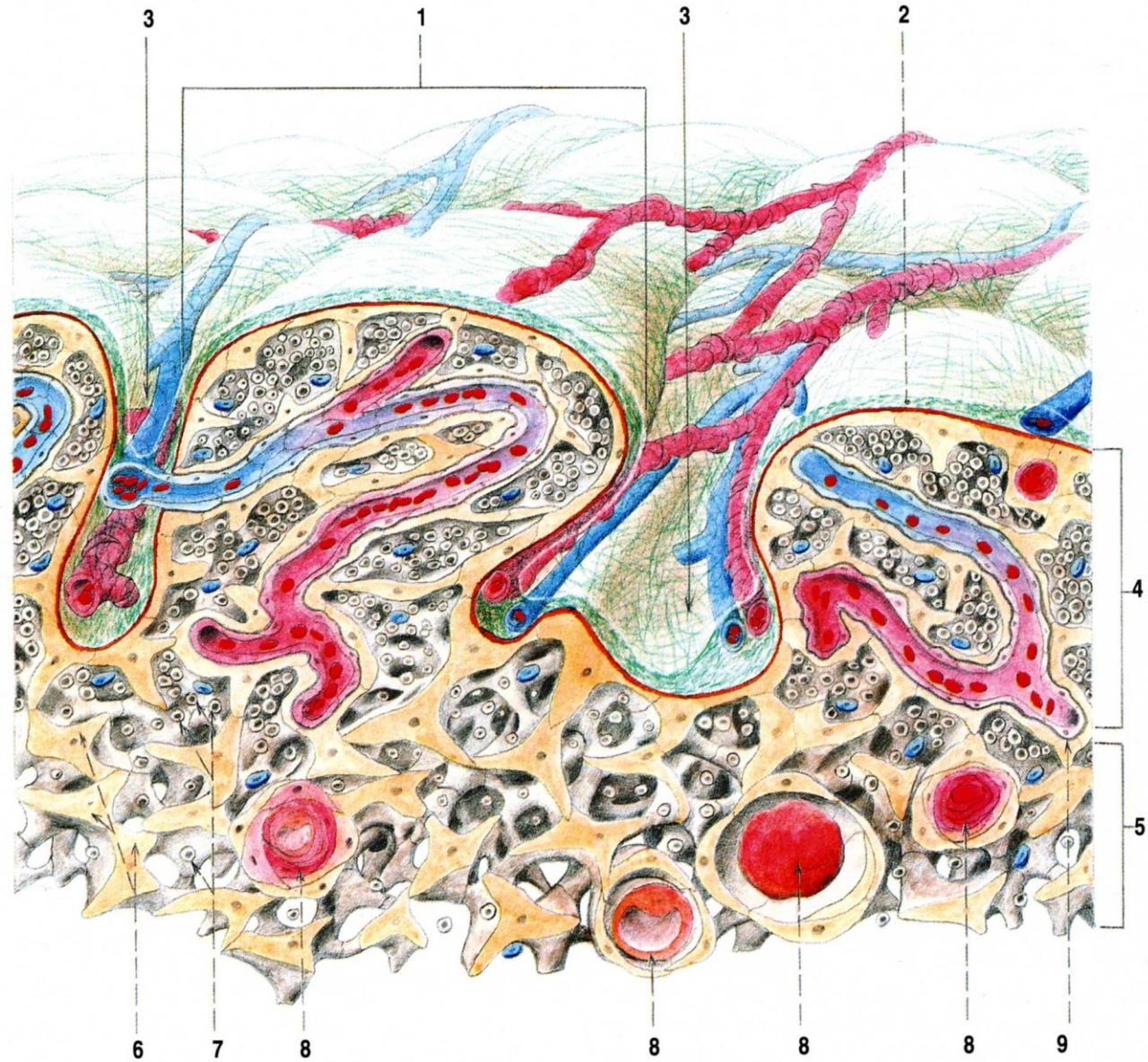

Obr. 128. STAVBA THYMU (schéma)

- 1 lobulus thymi
- 2 capsula thymi
- 3 vazivová septa s cévami
- 4 cortex thymi

- 5 medulla thymi
- 6 retikulum thymu
- 7 lymfocyty v okách retikula thymu
- 8 Hassalova tělíska v různých fázích svého vzniku
- 9 silná bazální membrána kapilár

Folliculi lymphatici solitarii
Folliculi lymphatici aggregati

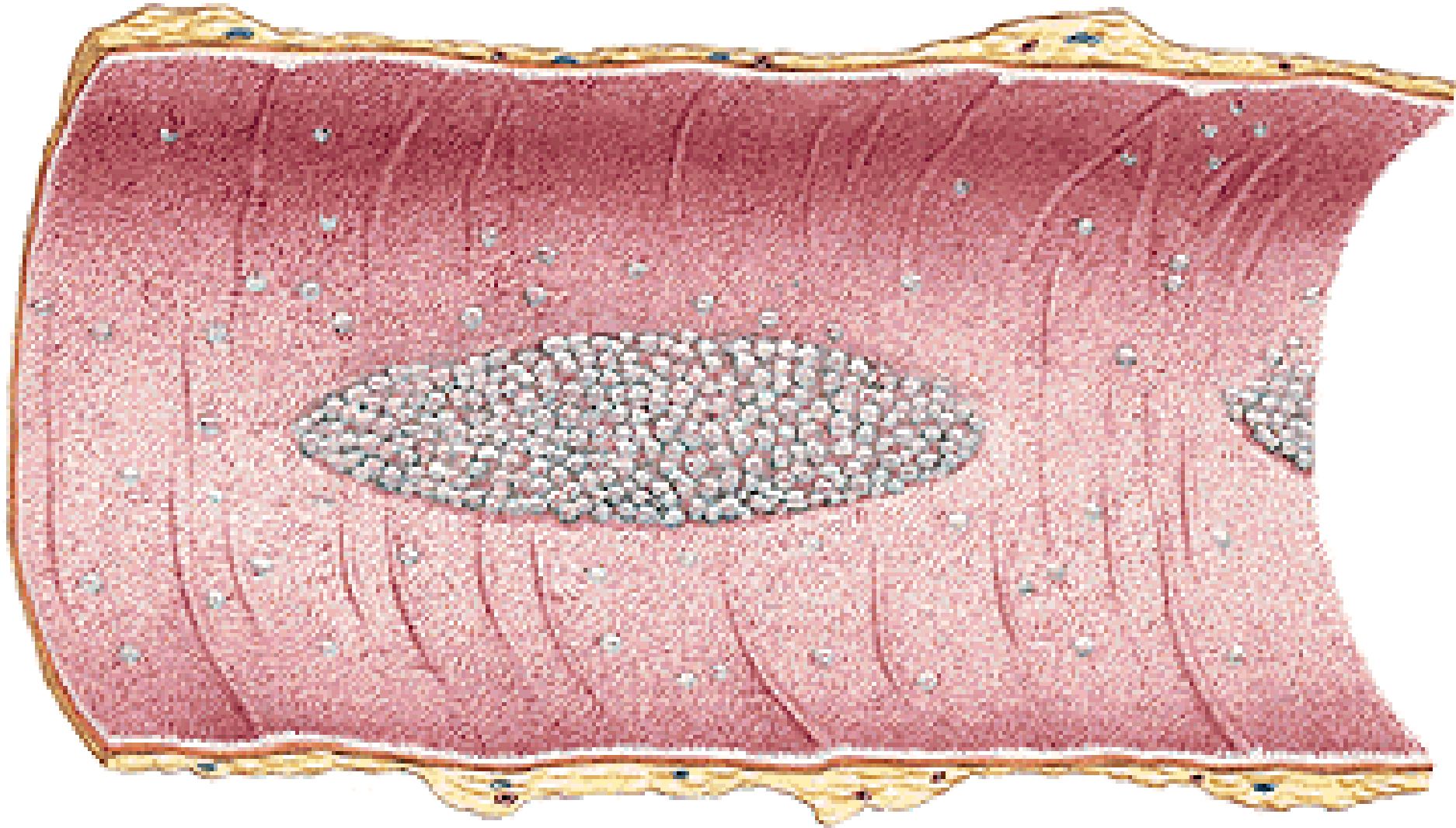

Truncus lymphaticus dexter

- tr. jugularis dexter
- tr. subclavius dx.
- tr. bronchomediastinalis dx.

Ductus thoracicus

- tr. lumbalis dx. et sin.
- tr. intestinalis
(cisterna chyli)
- tr. jugularis sin.
- tr. subclavius sin.
- tr. bronchomediastinalis sin.

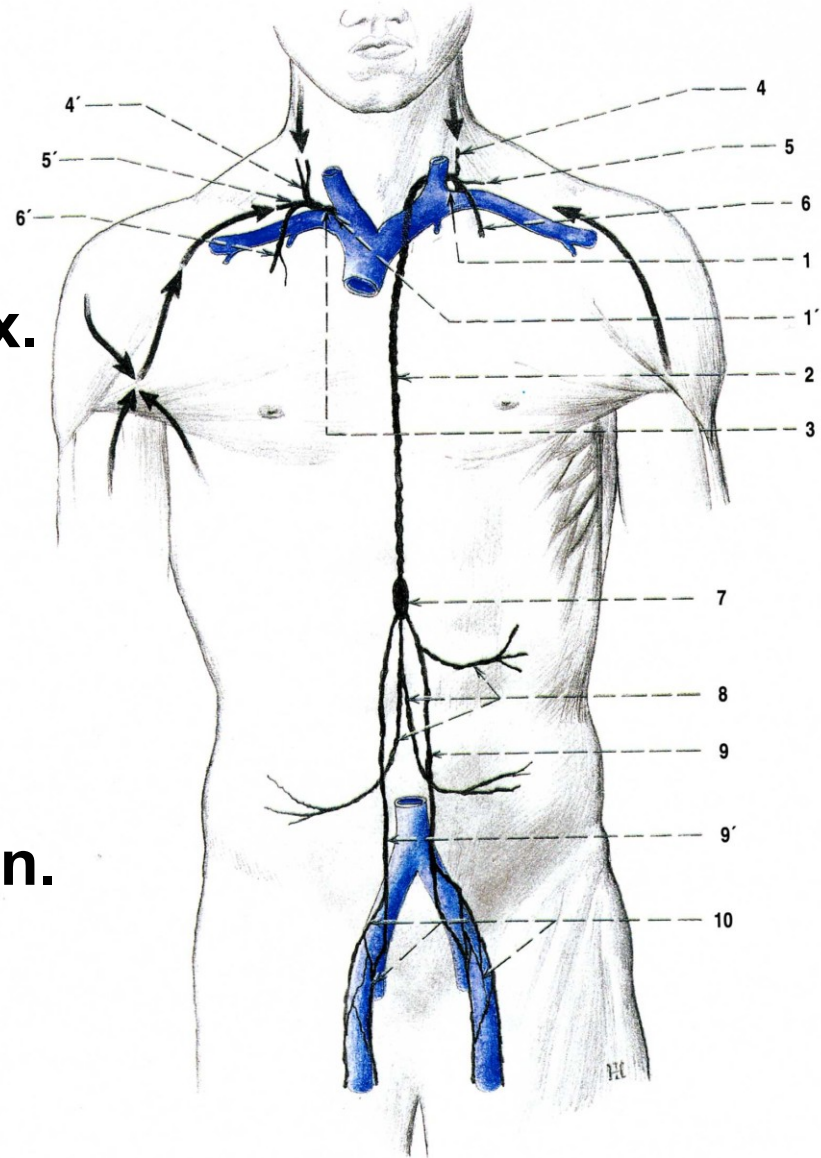

Obr. 129. HLAVNÍ MÍZNÍ KMENY (schéma)

- 1 angulus venosus sinister
- 1' angulus venosus dexter
- 2 ductus thoracicus
- 3 ductus lymphaticus dexter
- 4 truncus jugularis sinister
- 4' truncus jugularis dexter
- 5 truncus subclavius sinister

- 5' truncus subclavius dexter
- 6 truncus bronchomediastinalis sinister
- 6' truncus bronchomediastinalis dexter
- 7 cisterna chyli
- 8 trunci intestinales
- 9 truncus lumbalis sinister
- 9' truncus lumbalis dexter
- 10 mízní kolektory z nodi lymphatici iliaci

Ductus thoracicus



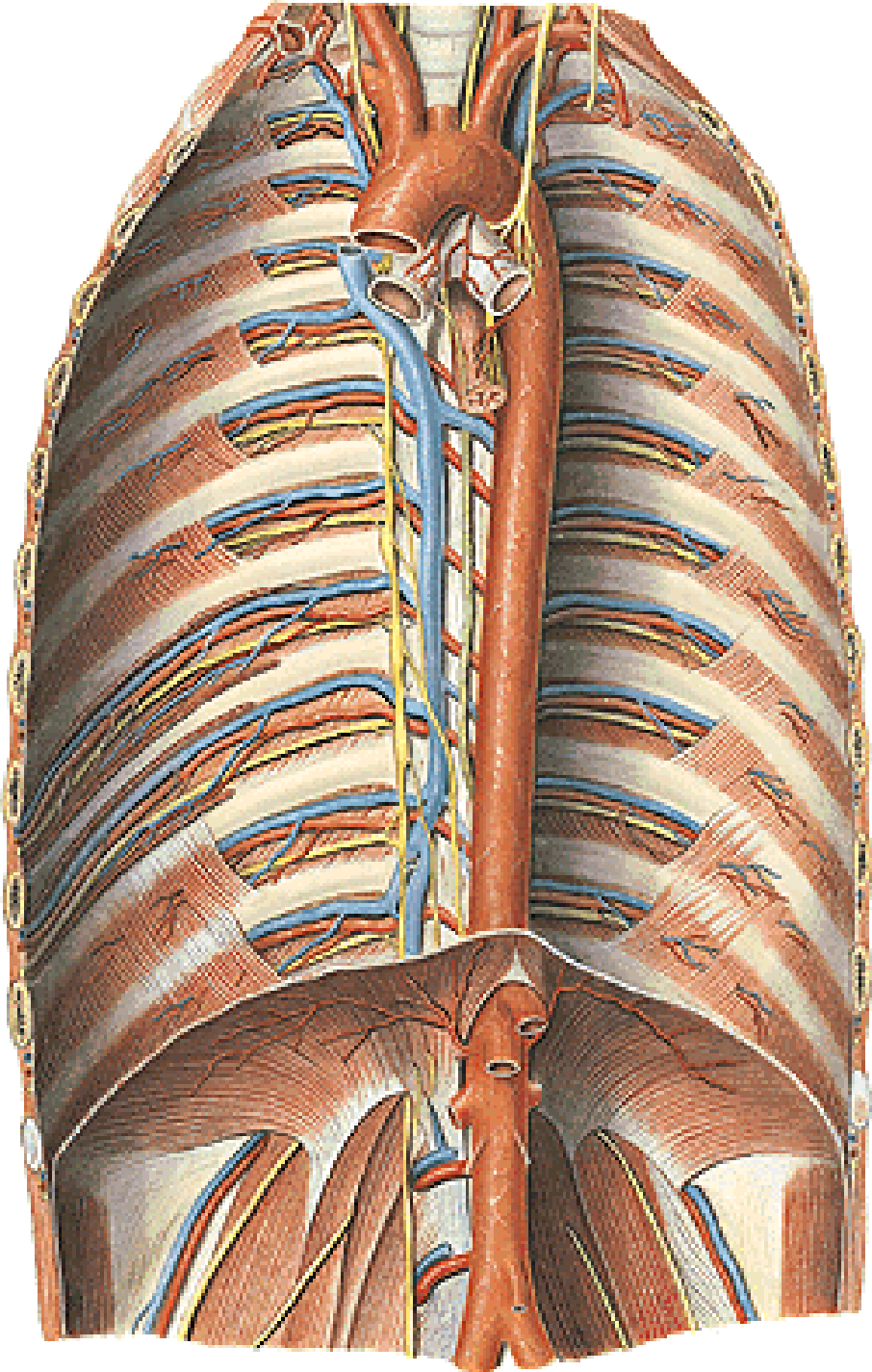

Ductus thoracicus



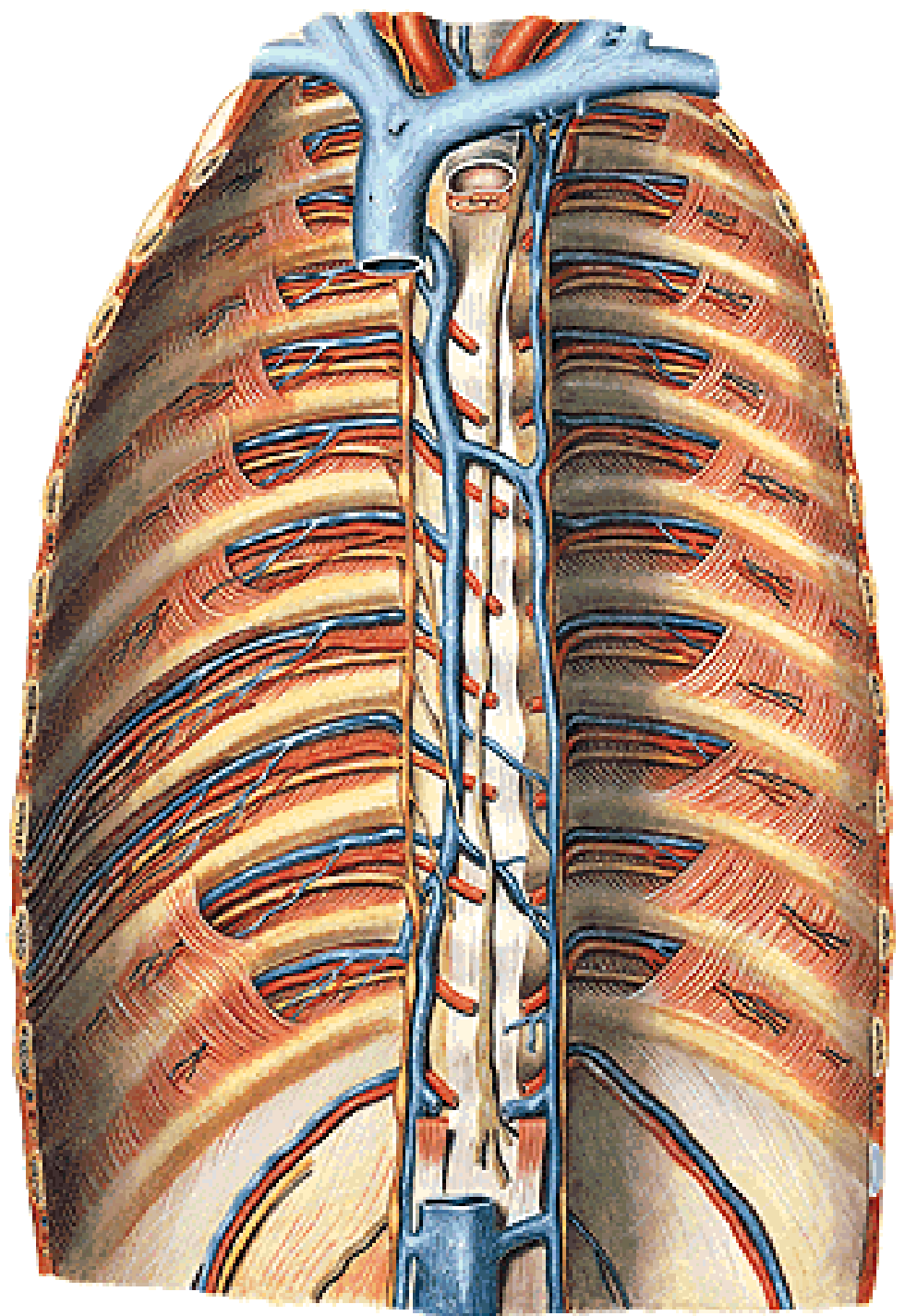

Lymphatic drainage of the head and neck:

Nodi lymph. occipitales

Nll. retroauriculares

Nll. parotidei

Nll. submandibulares

Nll. submentales

Nll. cervicales ant.spf. et prof.

Nll. cervicales lat. spf. et prof.

(nll. jugulares int.

nll. supraclaviculares)

→ tr. jugularis

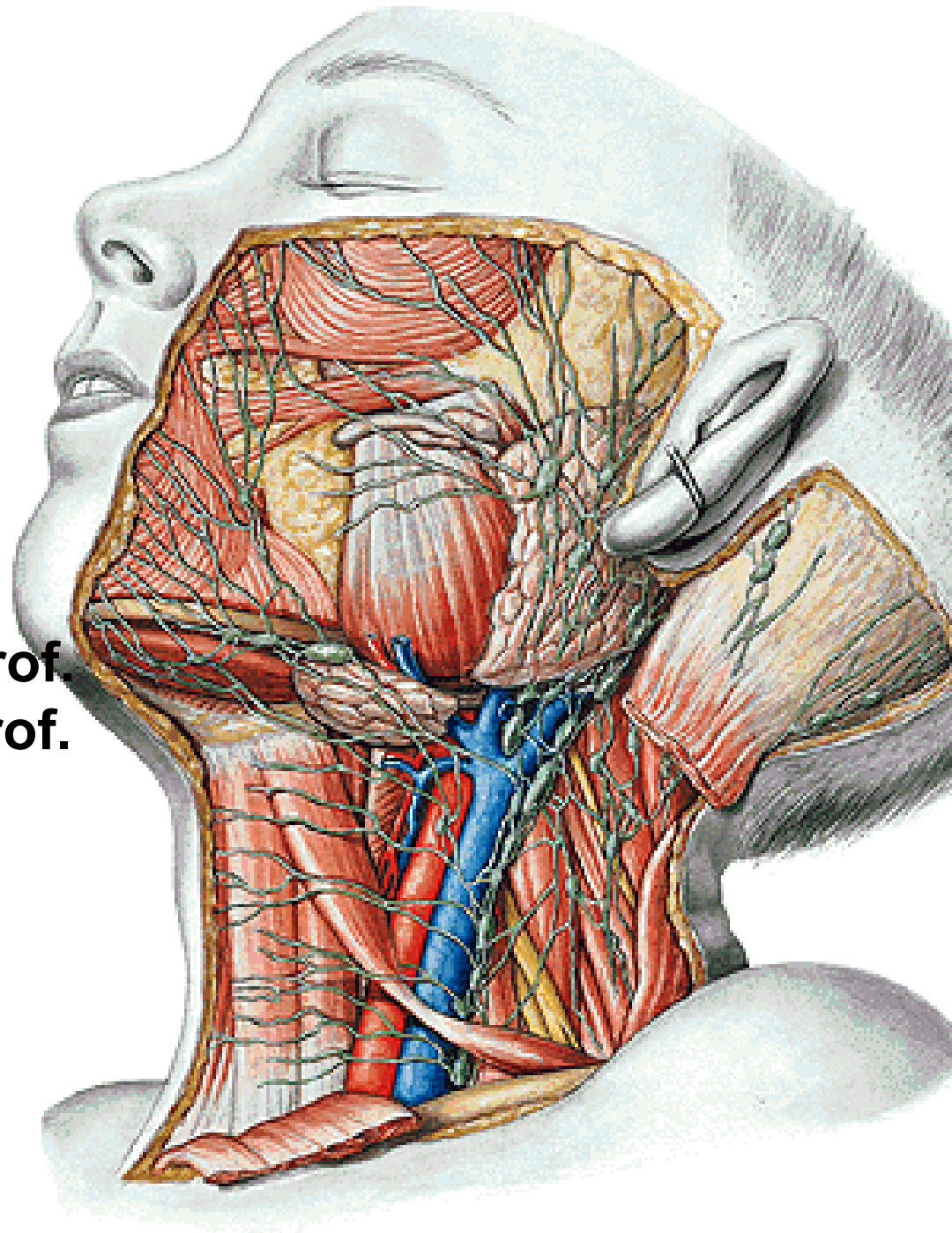

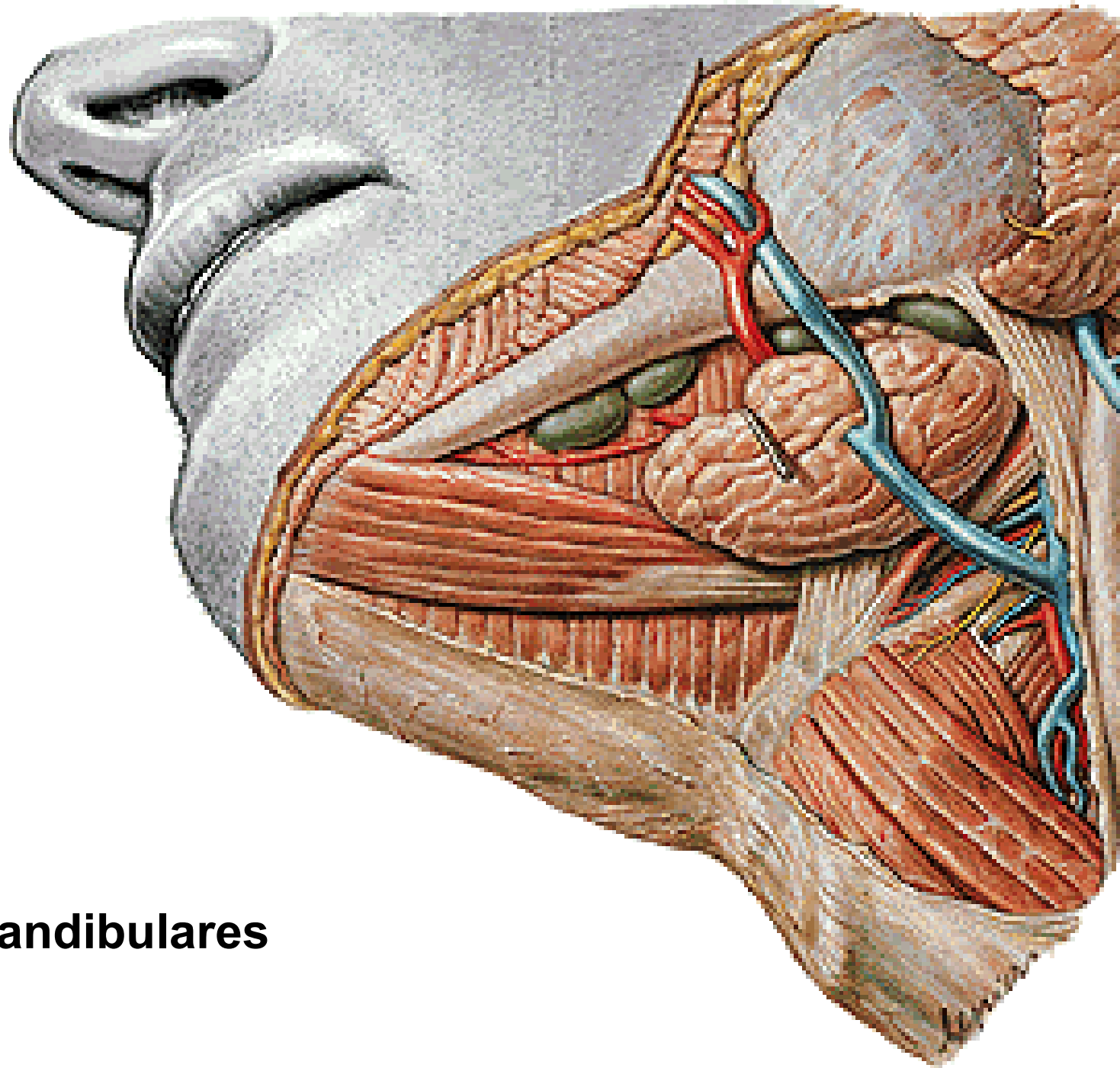

NII. submandibulares

Lymphatic drainage of the tongue

- Nl. tonsillaris (Wood)**
- Nl. jugulodigastricus (Küttner)**
- Nl. juguloomohyoideus**

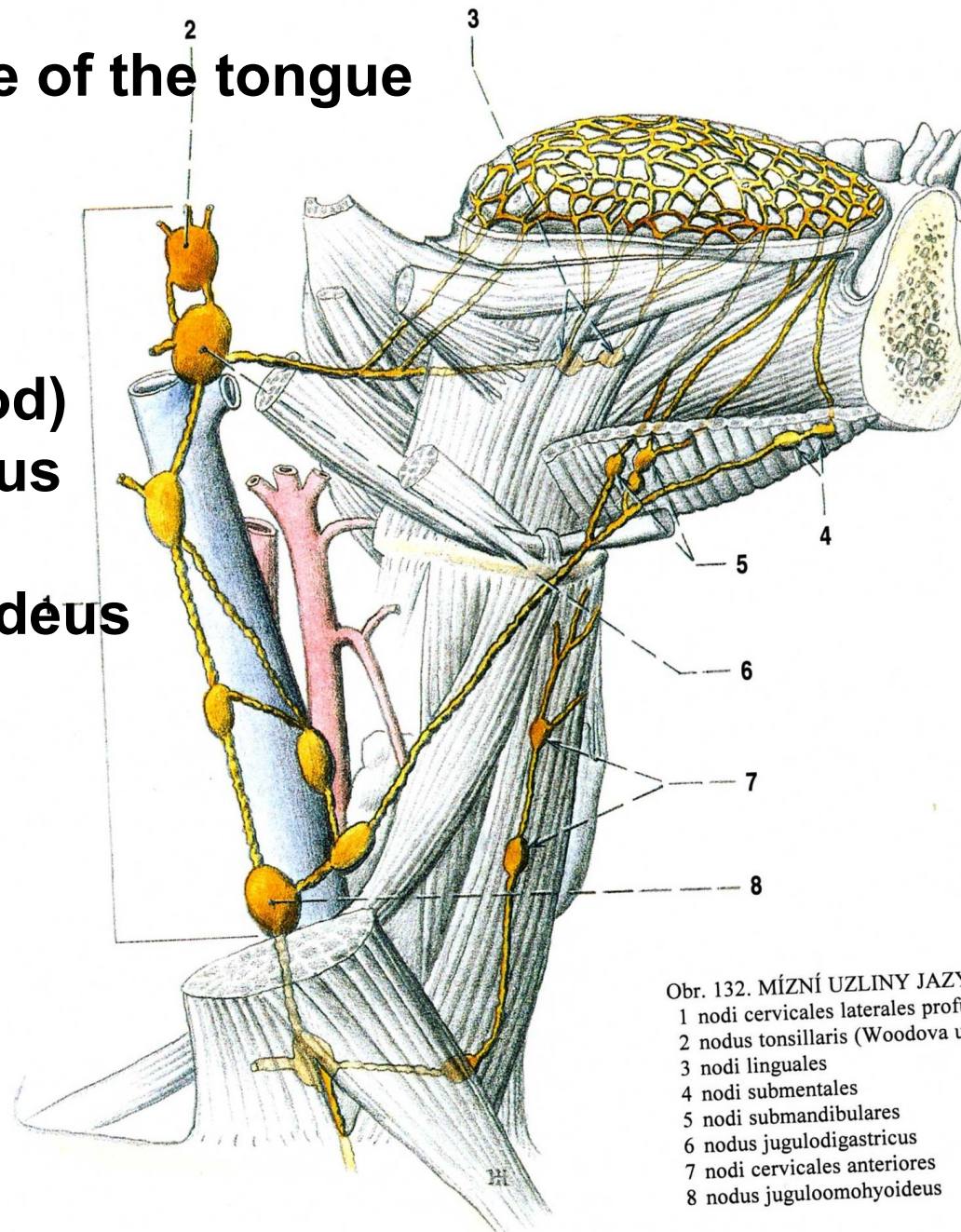

Obr. 132. MÍZNÍ UZLINY JAZYKA (schéma)
1 nodi cervicales laterales profundi superiores
2 nodus tonsillaris (Woodova uzlina)
3 nodi linguales
4 nodi submentales
5 nodi submandibulares
6 nodus jugulodigastricus
7 nodi cervicales anteriores
8 nodus juguloomohyoideus

Superficial lymph vessels:

- collectores laterales
- collectores mediales
- collectores anteriores (medii)

III. cubitales spf. et prof.



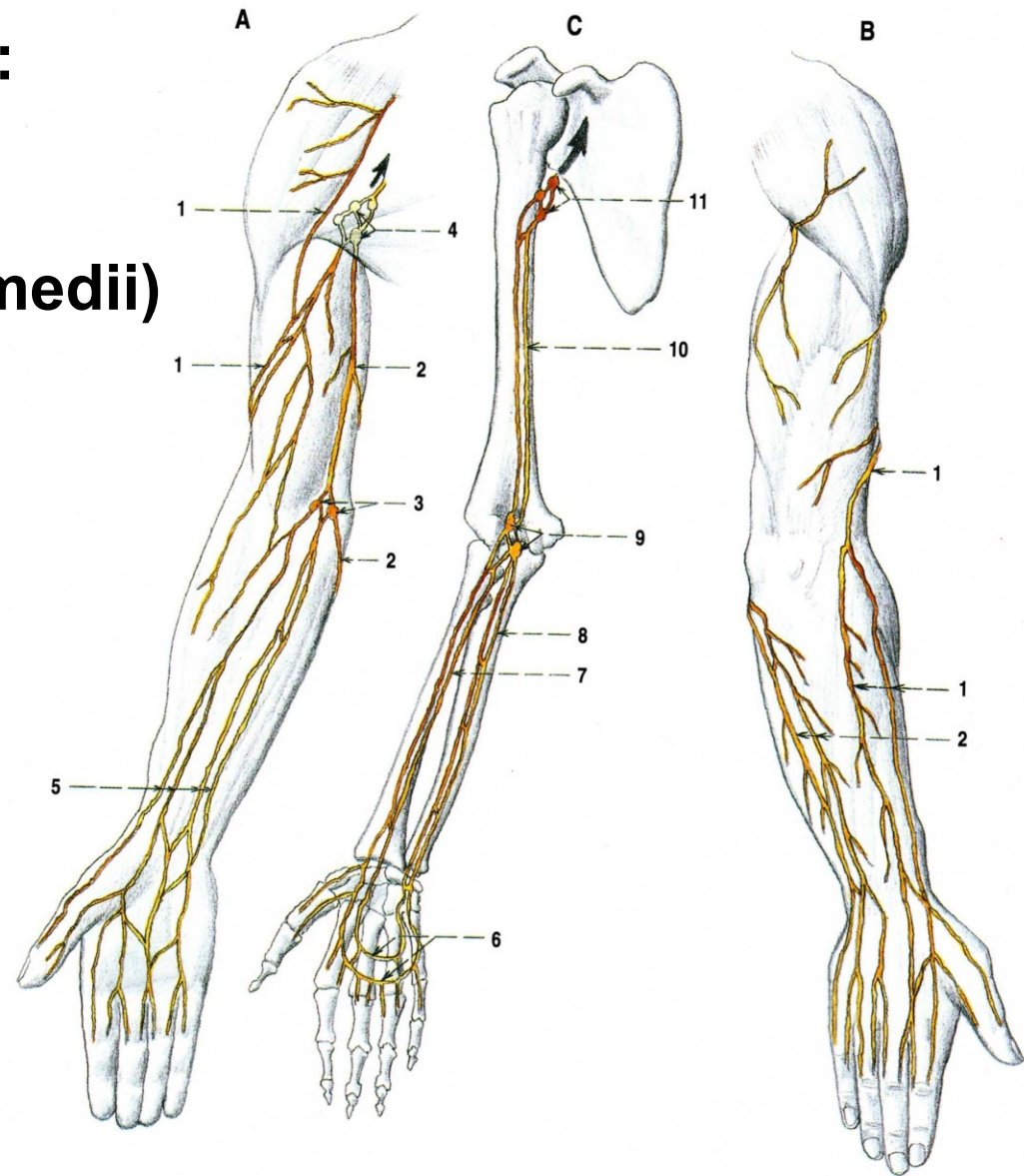

Obr. 133. POVRCHOVÉ A HLUBOKÉ MÍZNÍ CÉVY A UZLINY HORNÍ KONČETINY

A povrchové mízní cévy; palmární strana předloktí a přední strana paže

B povrchové mízní cévy; dorsální strana předloktí a zadní strana paže

C hluboké mízní cévy promítnuté na skelet; pohled zepředu

1 laterální kolektory
2 mediální kolektory

3 nodi cubitales superficiales

4 nodi axillares

5 přední kolektory

6 kolektory při hlubokých krevních cévách dlaně

7 kolektory podél vv. radiales

8 kolektory podél vv. ulnares

9 nodi cubitales profundi

10 kolektory podél vv. brachiales

11 nodi axillares

Nll. axillares



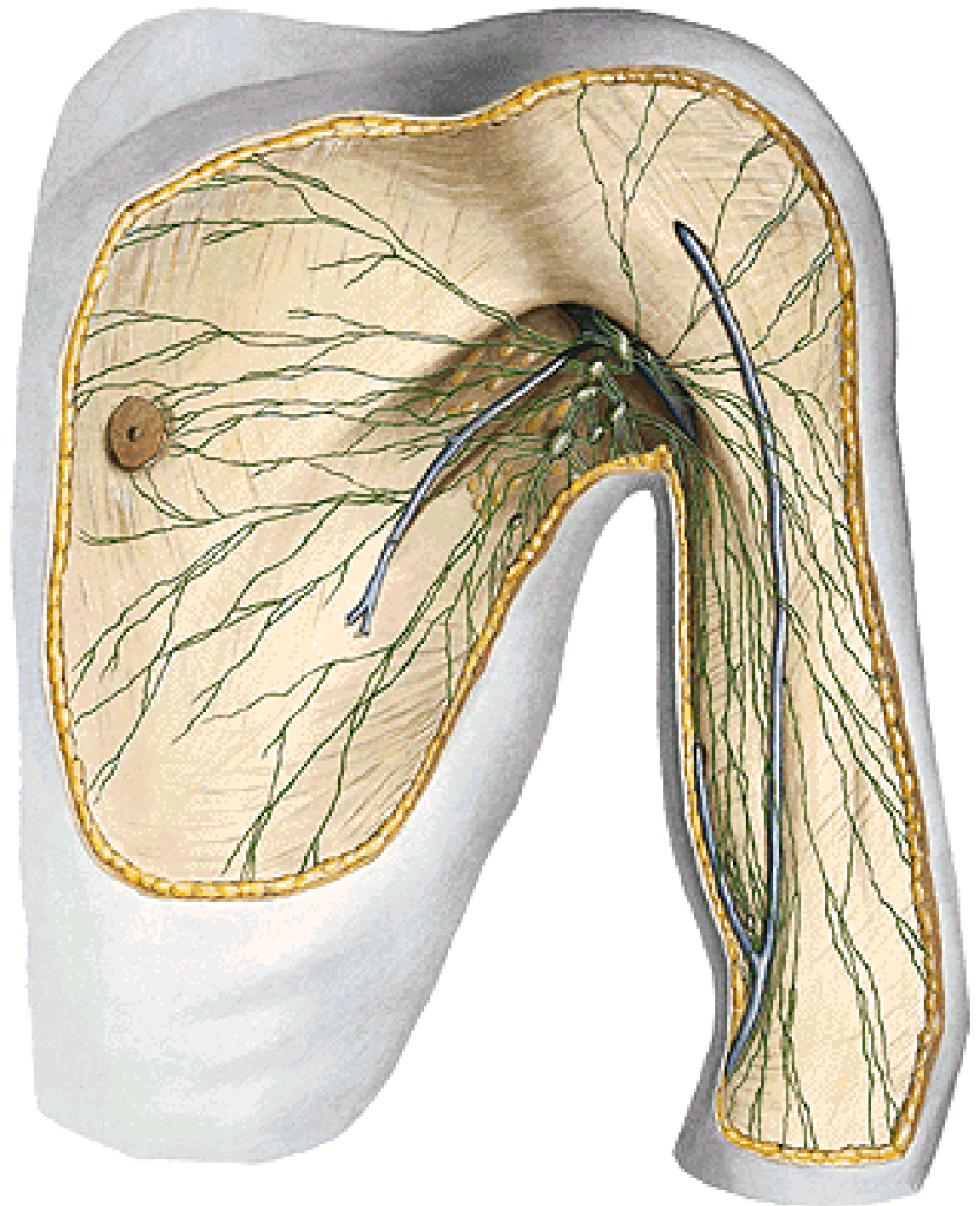

Nodi lymph. axillares:

- laterales
- pectorales
(Sorgius)
- subscapulares
- centrales
- apicales
(infraclaviculares)

→ tr. subclavius



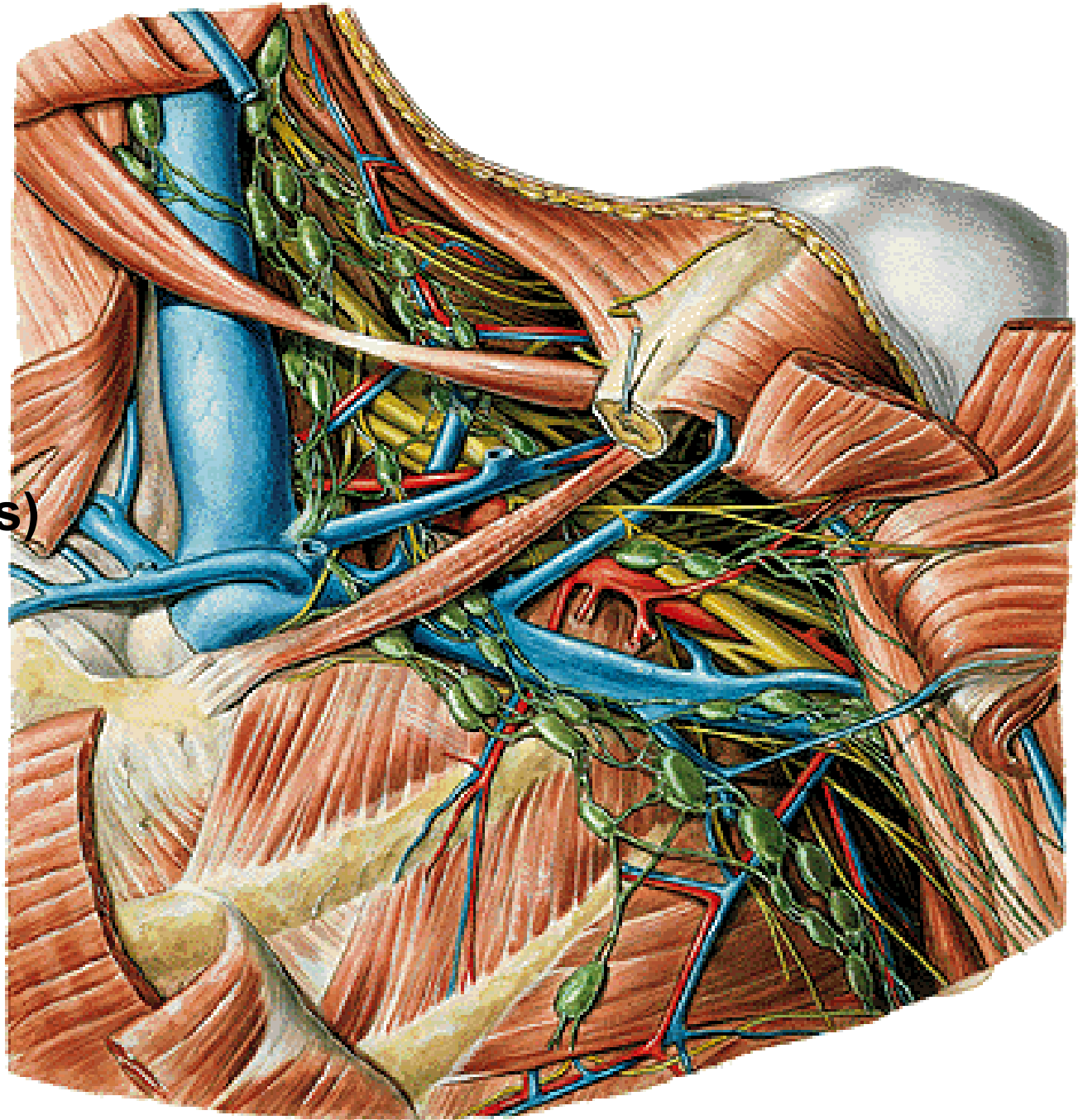

Lymphatic drainage of the breast



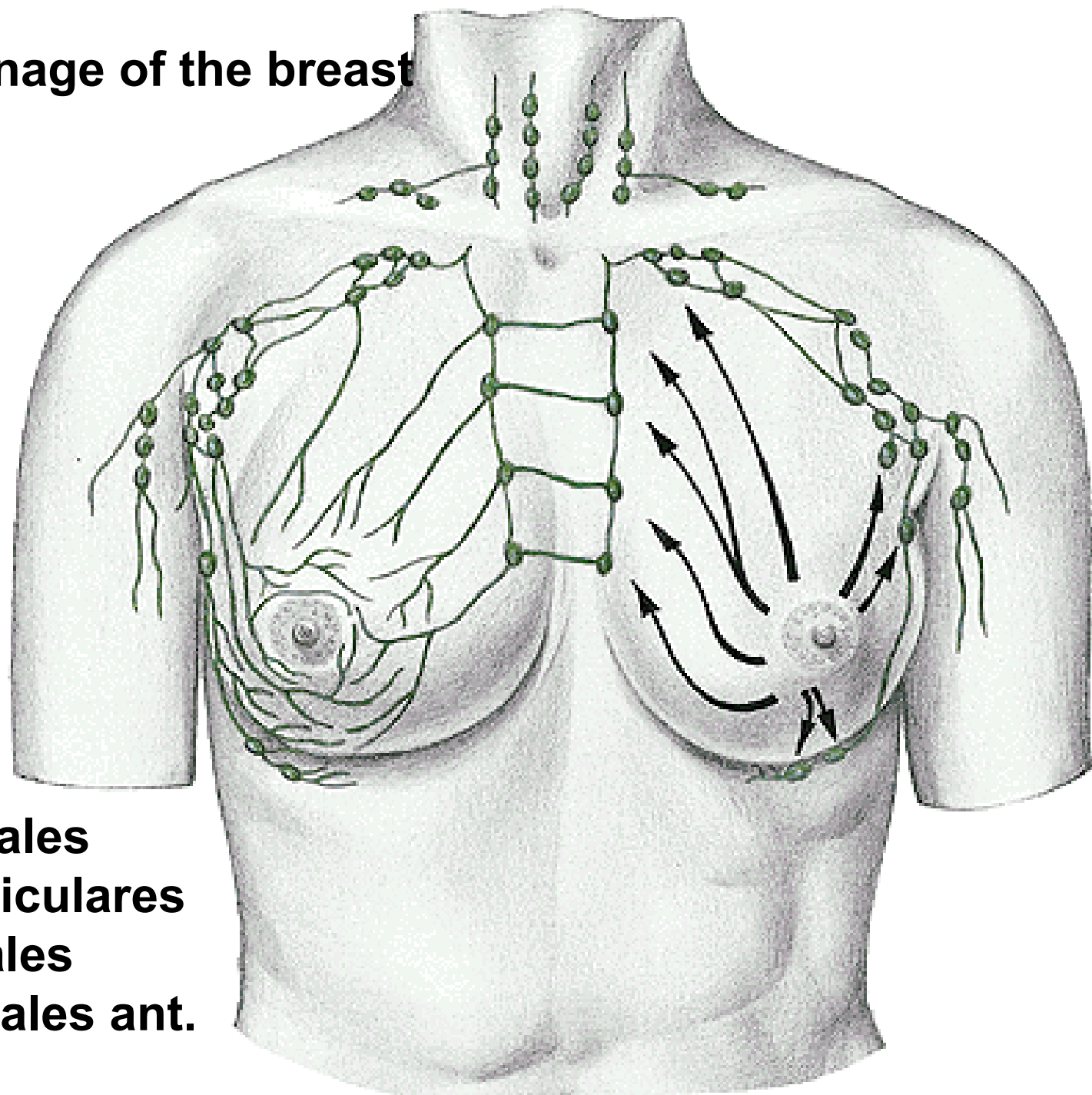

- nll. axillares
- nll. parasternales
- nll. supraclaviculares
- nll. intercostales
- nll. mediastinales ant.

NII. pulmonales
NII. bronchopulmonales
NII. tracheobronchiales
inf., sup. – dx. et sin.
NII. paratracheales

→ tr. bronchomediastinalis



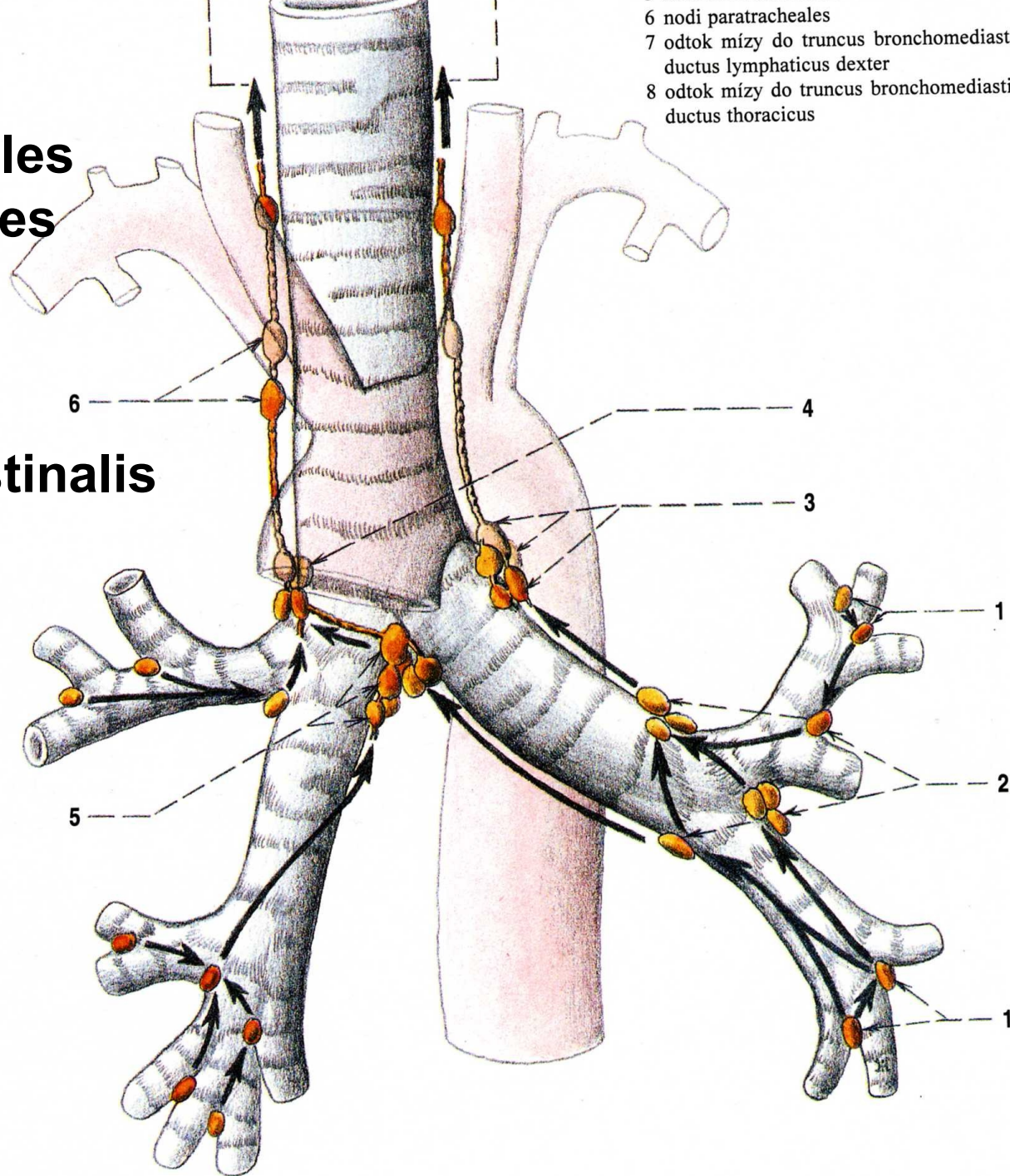

NII. parasternales
NII. intercostales
NII. praevertebrales
NII. phrenici sup.



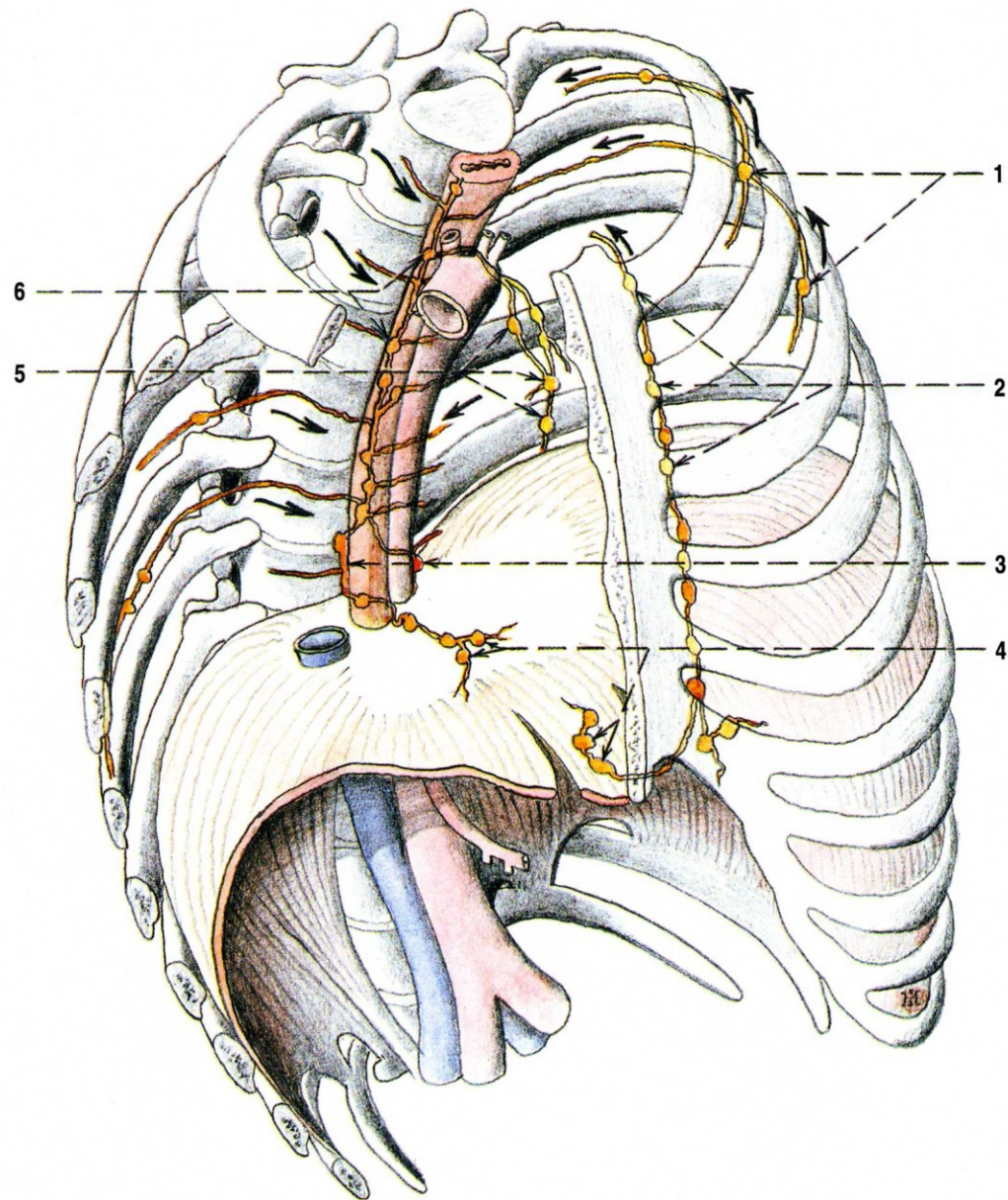

Obr. 135. MÍZNÍ UZLINY HRUDNÍKU; uzliny hrudních stěn a
 některé orgánové uzliny
 1 nodi intercostales
 2 nodi parasternales

3 nodi paravertebrales
 4 nodi phrenici superiores
 5 nodi mediastinales anteriores
 6 nodi mediastinales posteriores

NII. mediastinales ant.

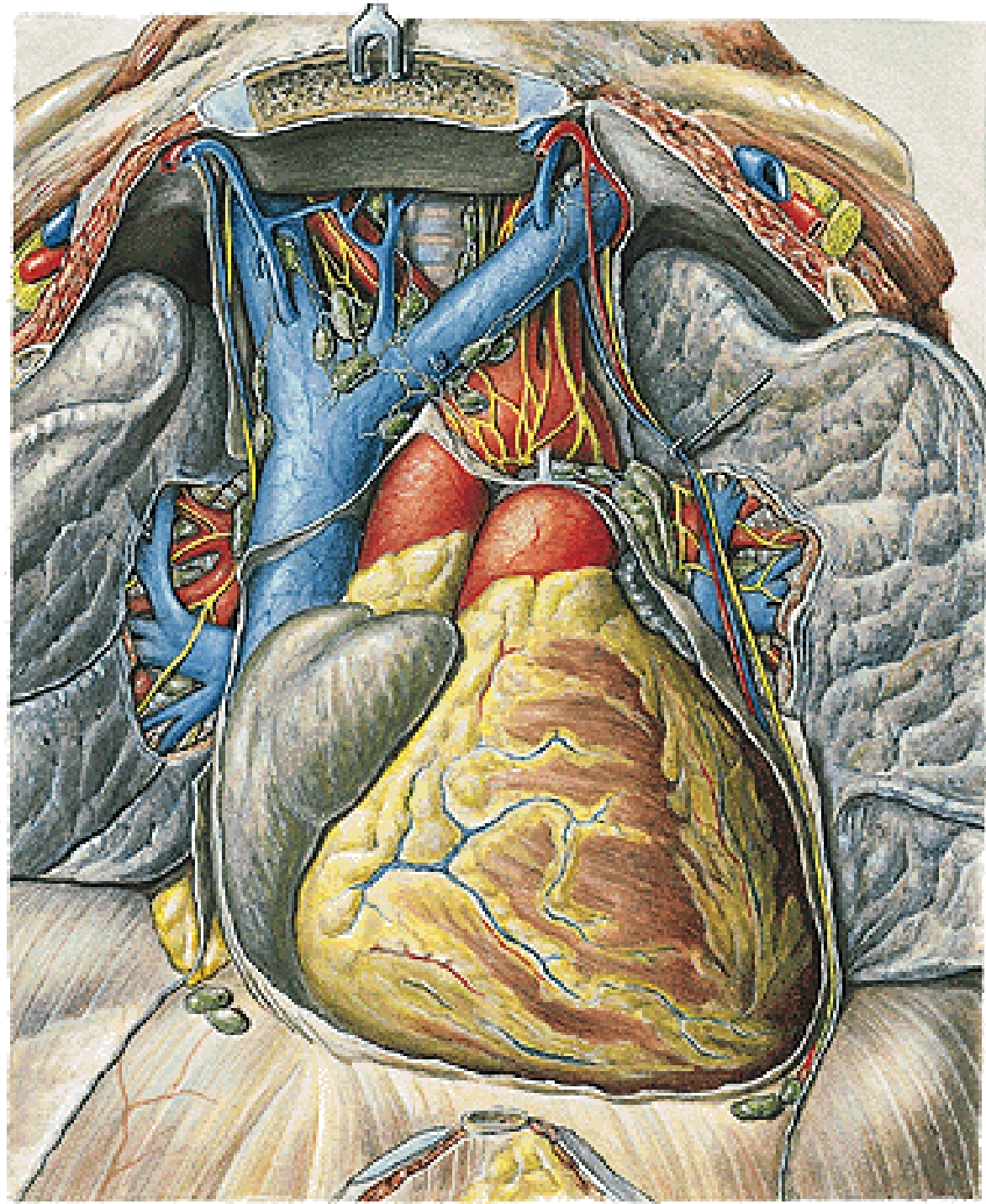

NII. mediastinales post.



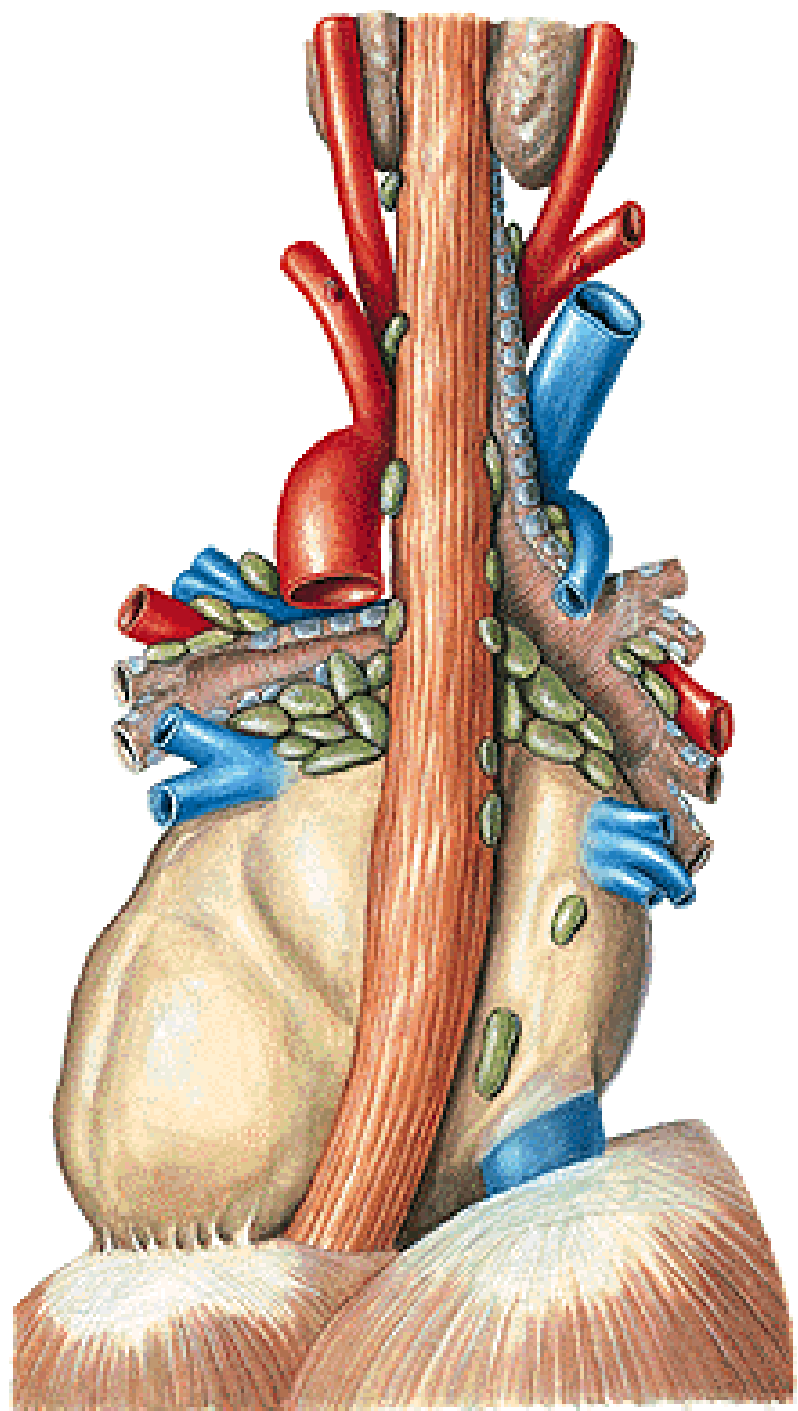

Nll. gastrici dx. et sin.
Nll. gastroepiploici dx.et sin.
**Nll. pancreaticoduodenales
sup. et inf.**
Nll. lienales
Nll. coeliaci
Nll. hepatici
**Nll. pancreatici
sup. et inf.**

→ tr. intestinalis



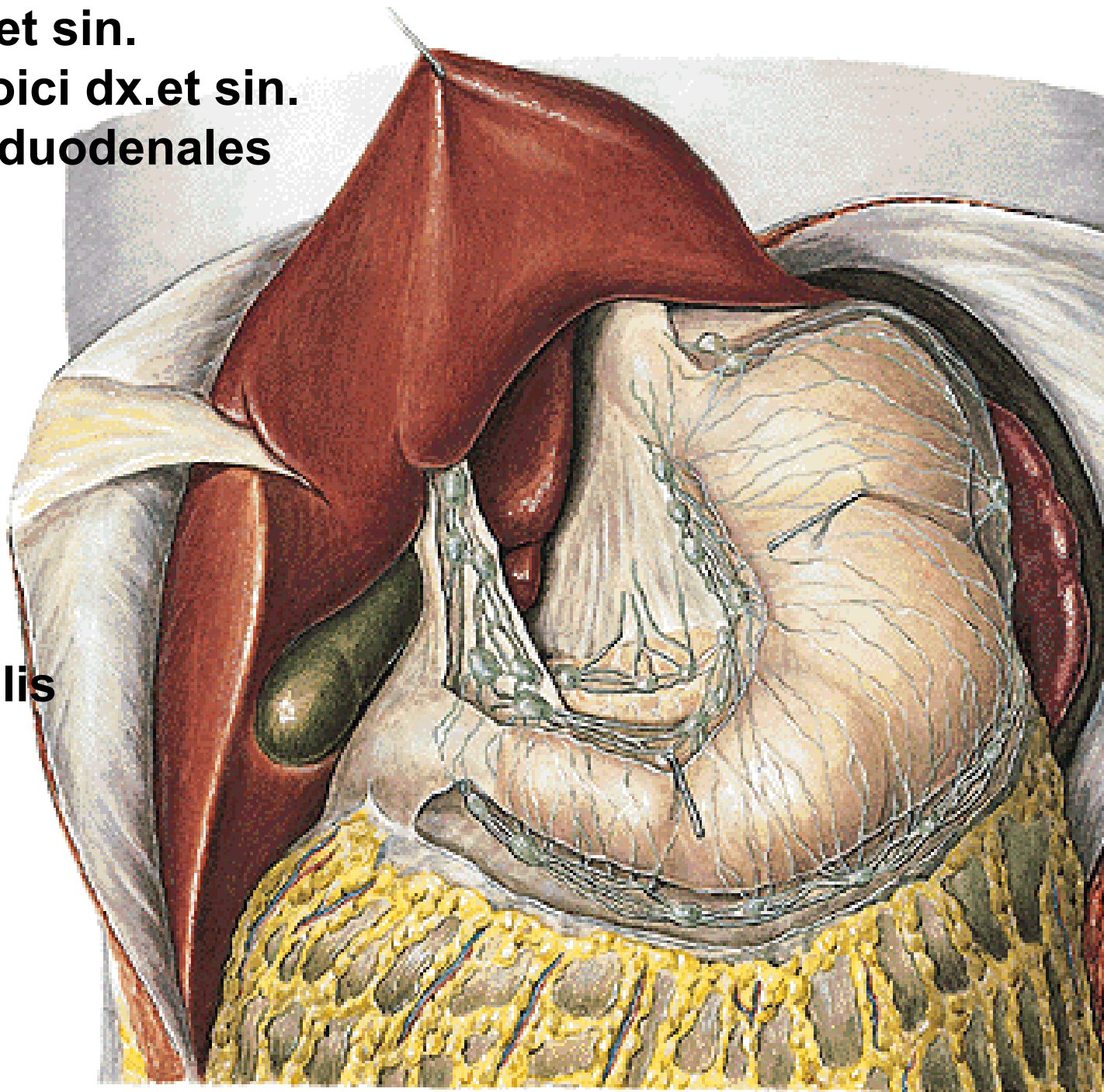

Nodi ileocolici
Nodi colici dx.
Nodi colici medii
Nodi colici sinistri
Nodi sigmoidei
Nodi rectales sup.
Nodi mesenterici sup.
Nodi mesenterici inf.

→ **tr. intestinalis**

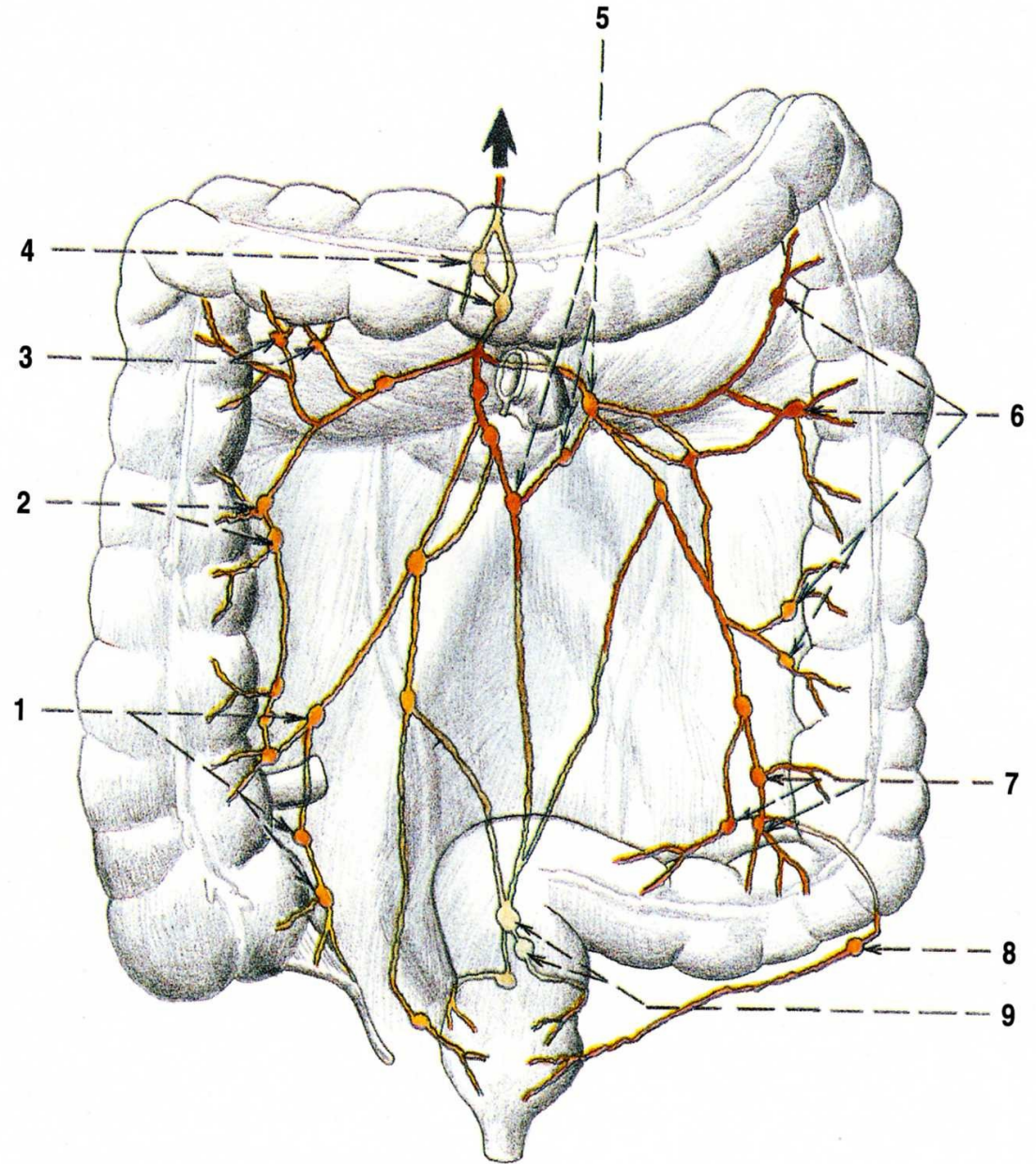

Nll. iliaci interni

- nll. paravesicales
- nll. paravaginales
- nll. parauterini
(Bayer)
- nll. pararectales
- nll. glutei sup. et inf.
- nll. sacrales

Nll. iliaci externi

Nll. iliaci communes

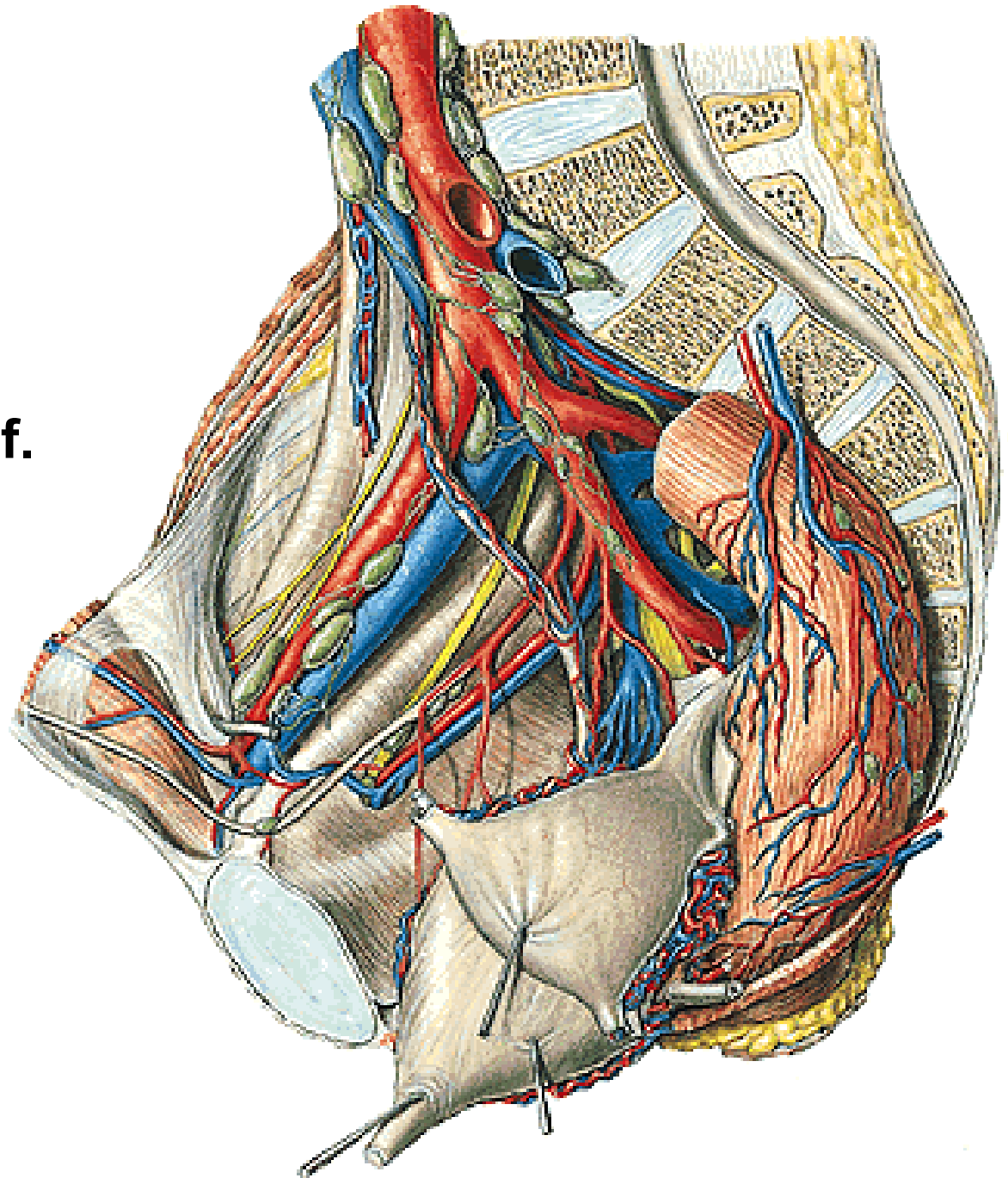

NII. lumbales (paraaortici)

→ tr. lumbalis dx. et sin.



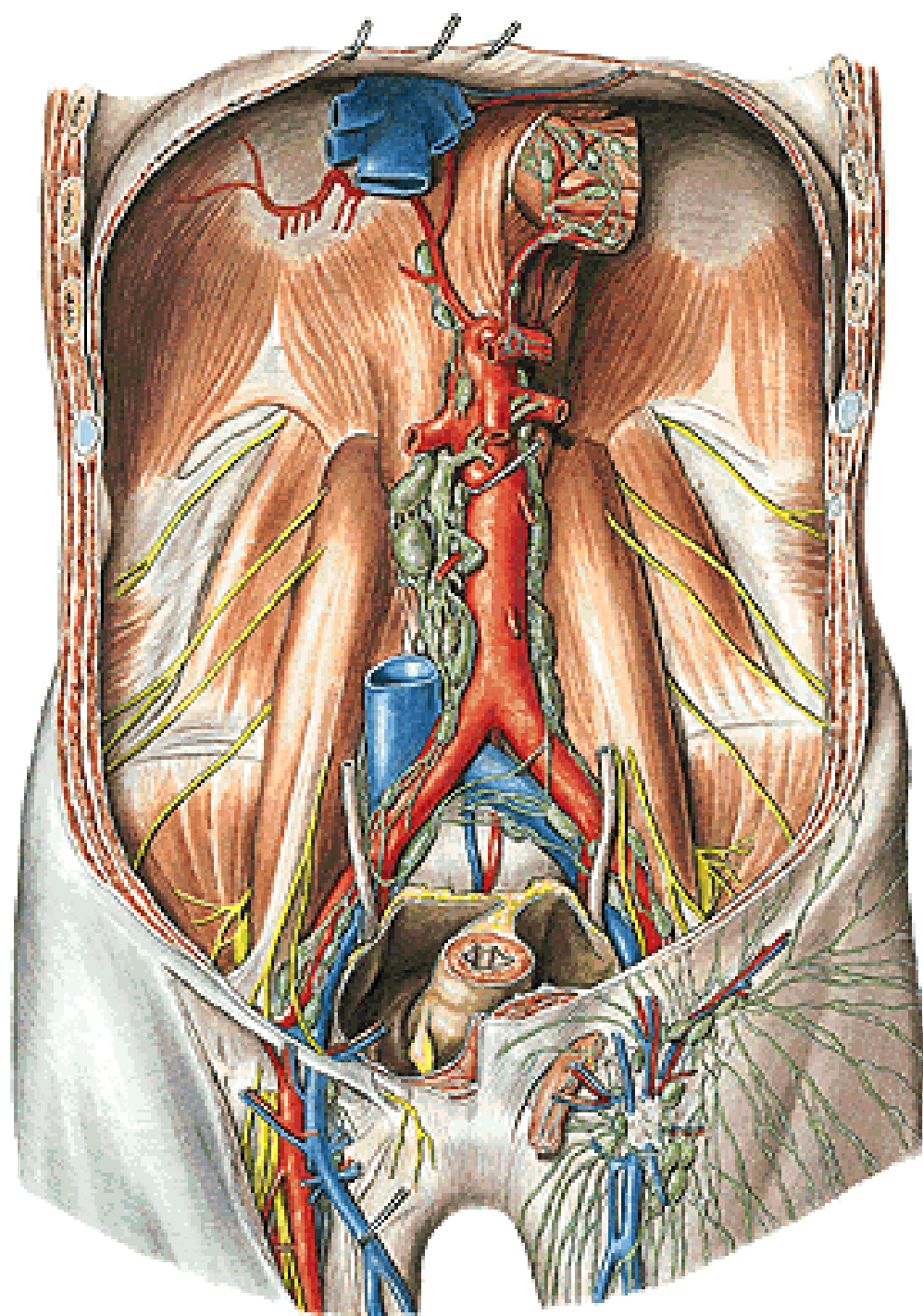

Drainage of the male pelvis

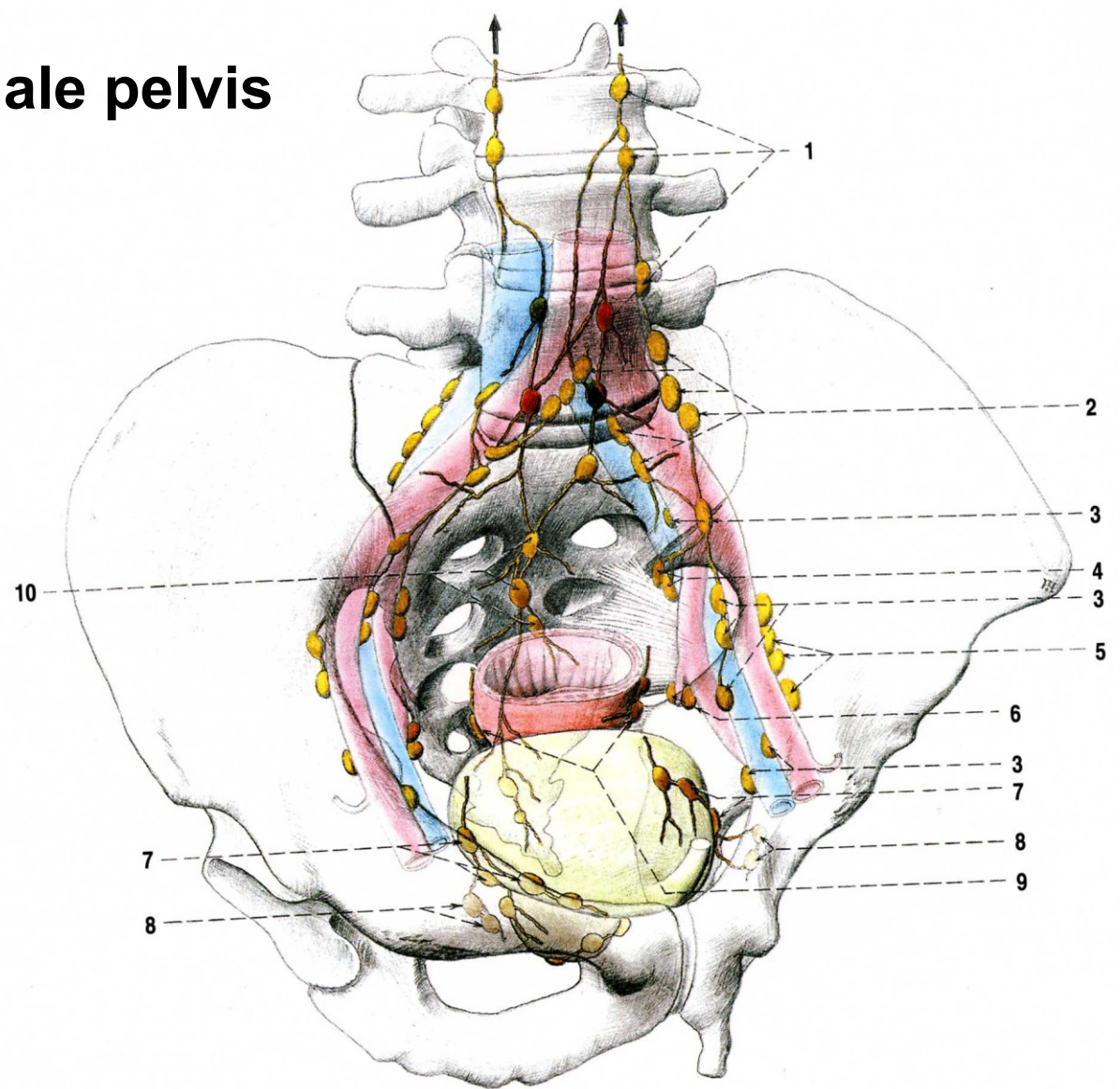

Obr. 139. NODI SACRALES A MÍZNÍ UZLINY PÁNEVNÍCH
ORGÁNŮ MUŽE

- 1 nodi lumbales
- 2 nodi iliaci communes
- 3 nodi iliaci interni
- 4 nodi glutaei superiores

- 5 nodi iliaci externi
- 6 nodi glutaei inferiores
- 7 nodi paravesicales
- 8 nodi obturatorii
- 9 nodi pararectales
- 10 nodi sacrales

Drainage of the female pelvis



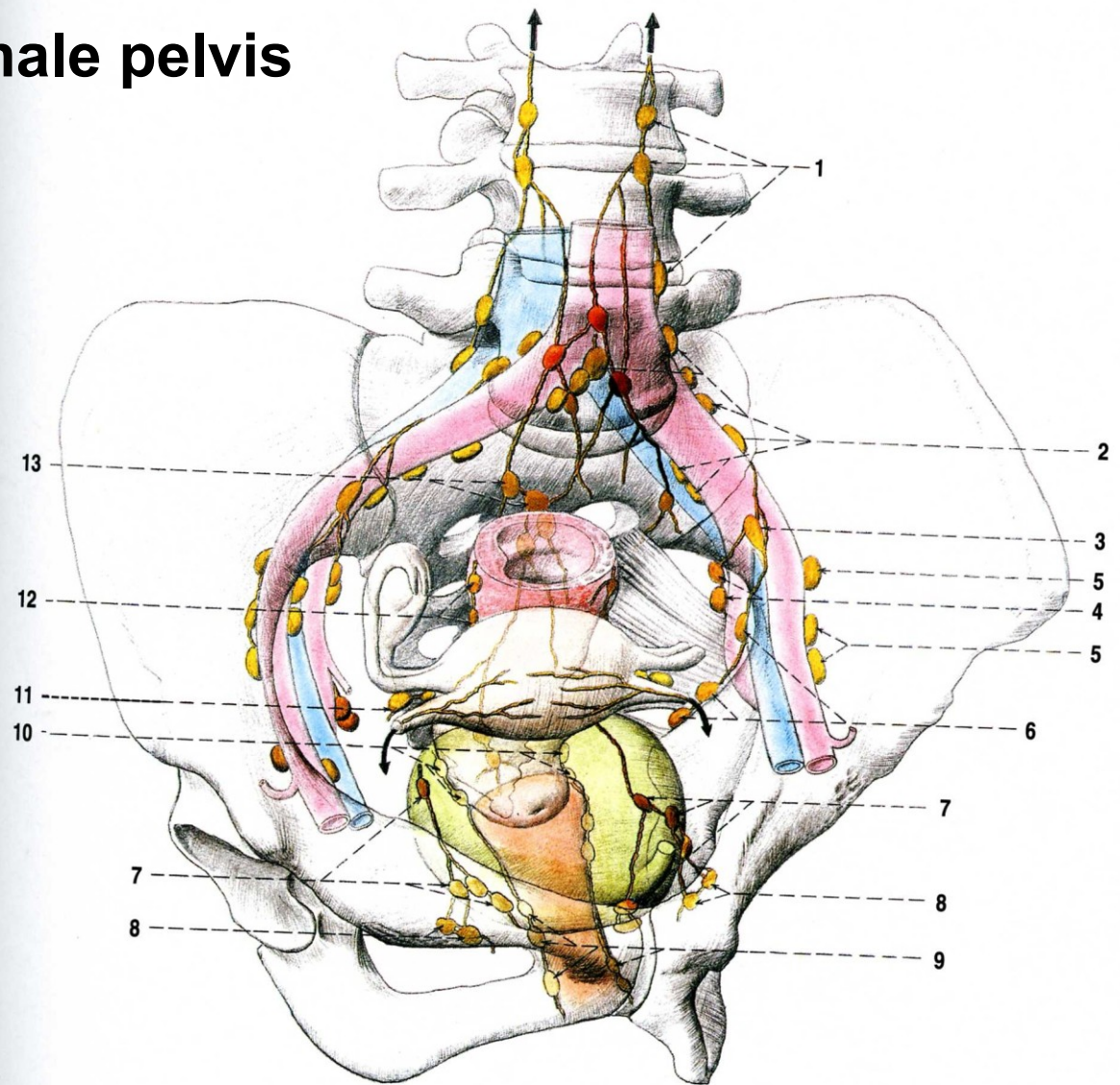

Obr. 140. NODI SACRALES A MÍZNÍ UZLINY PÁNEVNÍCH
ORGÁNŮ ŽENY

- 1 nodi lumbales
- 2 nodi iliaci communes
- 3 nodi iliaci interni
- 4 nodi glutaei superiores
- 5 nodi iliaci externi
- 6 nodi glutaei inferiores

- 7 nodi paravesicales
- 8 nodi obturatorii
- 9 nodi paravaginales
- 10 nodi parauterini
- 11 Bayerova uzlina
- 12 nodi pararectales
- 13 nodi sacrales

Lymphography



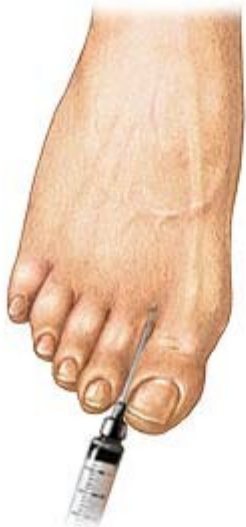

Blue dye is injected
between the toes
into the webbing



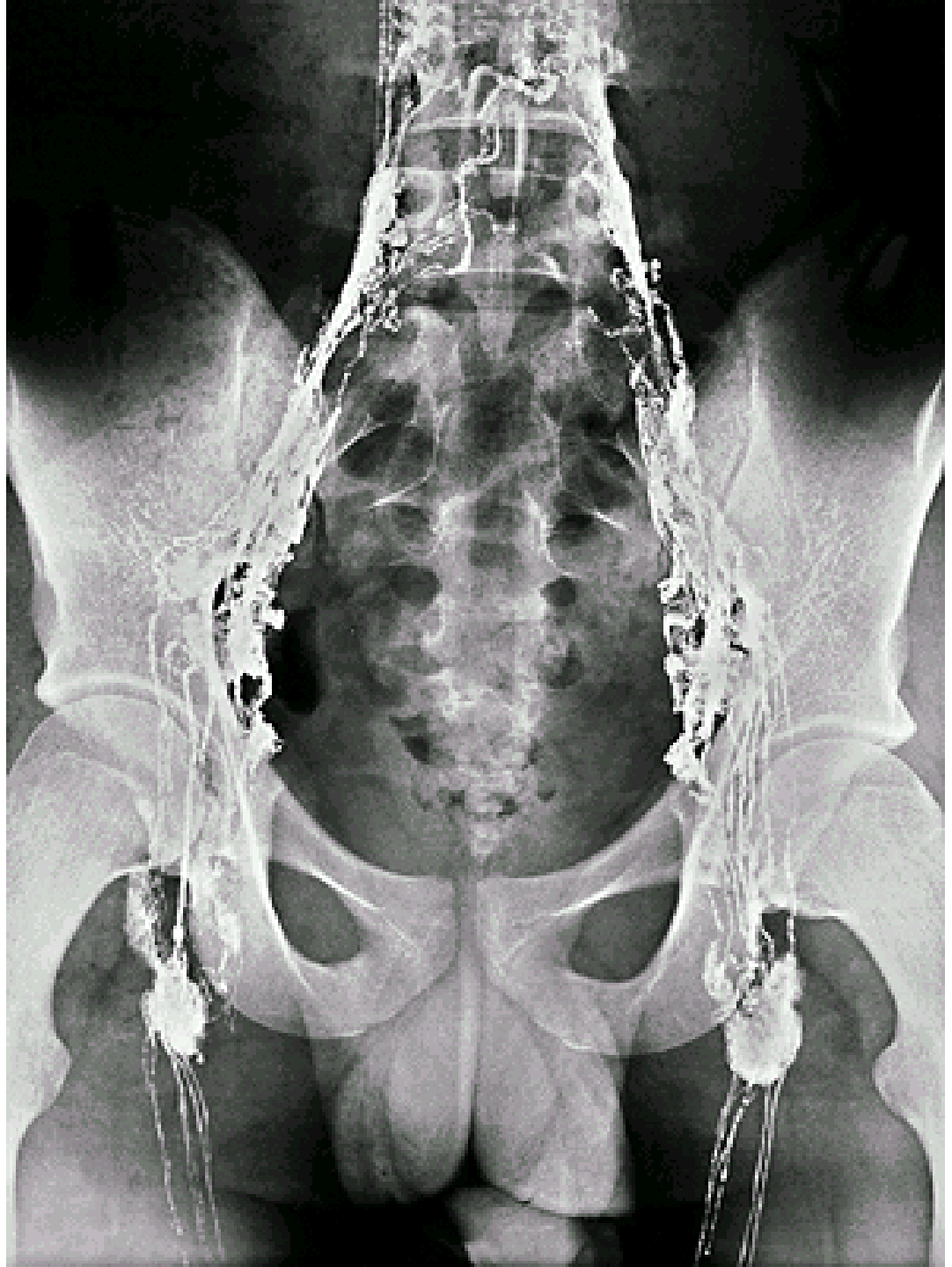

Superficial lymph vessels:

- collectores mediales
- collectores laterales
- collectores posteriores

Nll. poplitei spf. et prof.



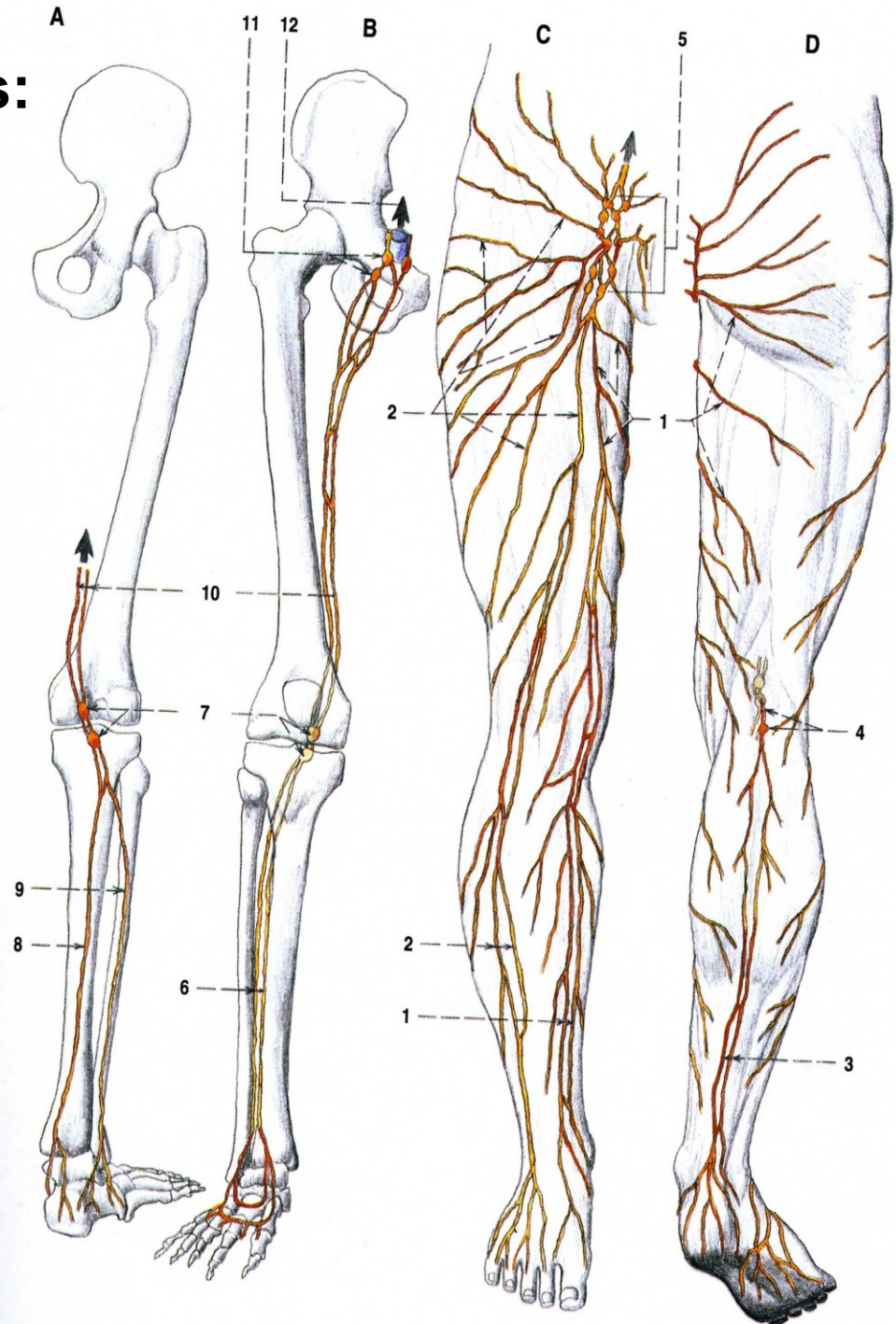

Nll. inguinales spf.
Nll. inguinales prof.
(Cloquet-Rosenmüller)



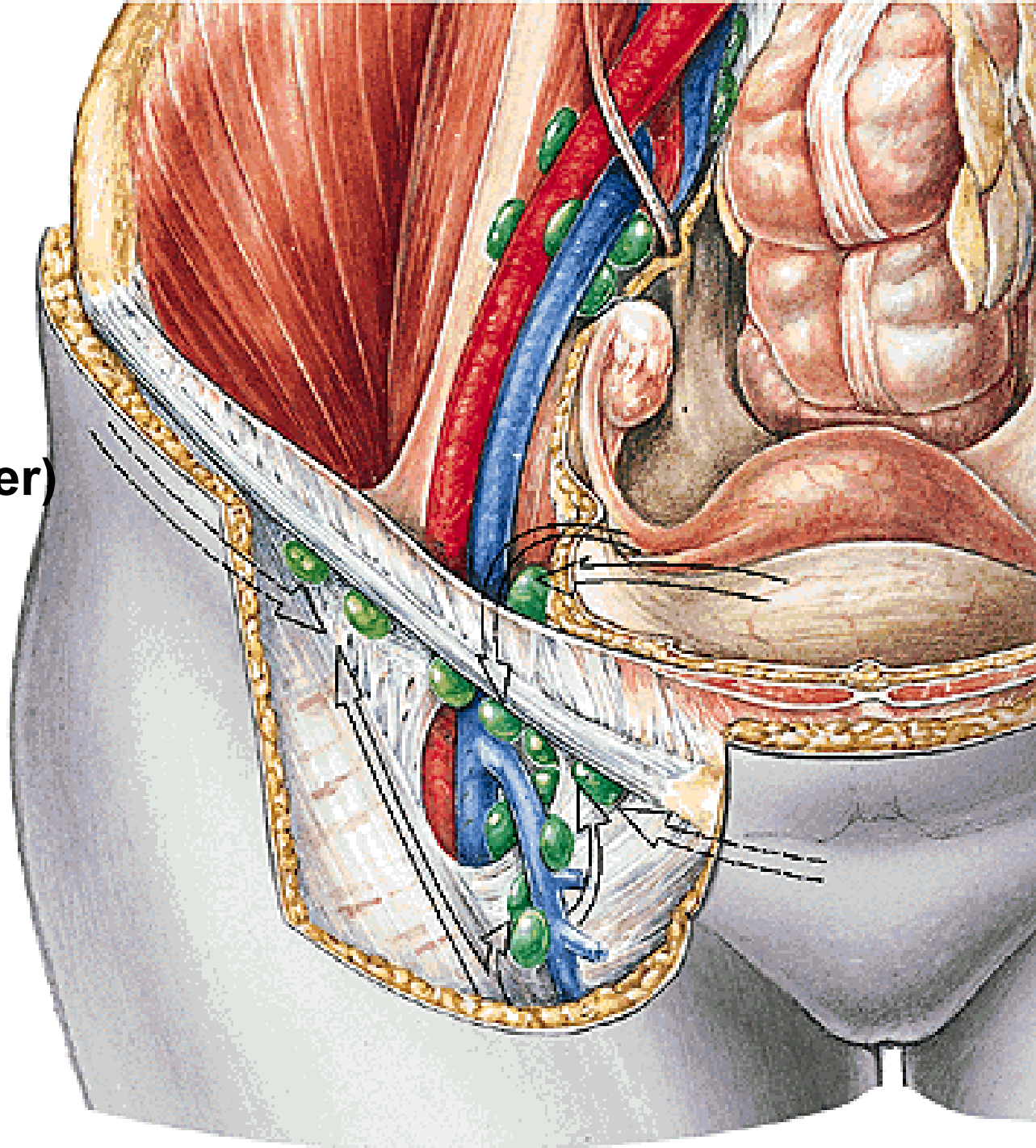

**Nll. inguinales spf.
(hiatus saphenus)**

