

MALE GENITAL ORGANS

Internal genital organs:

Testis

Epididymis

Ductus deferens

Urethra masculina

Vesicula seminalis

Prostata

External genital organs:

Penis

Scrotum



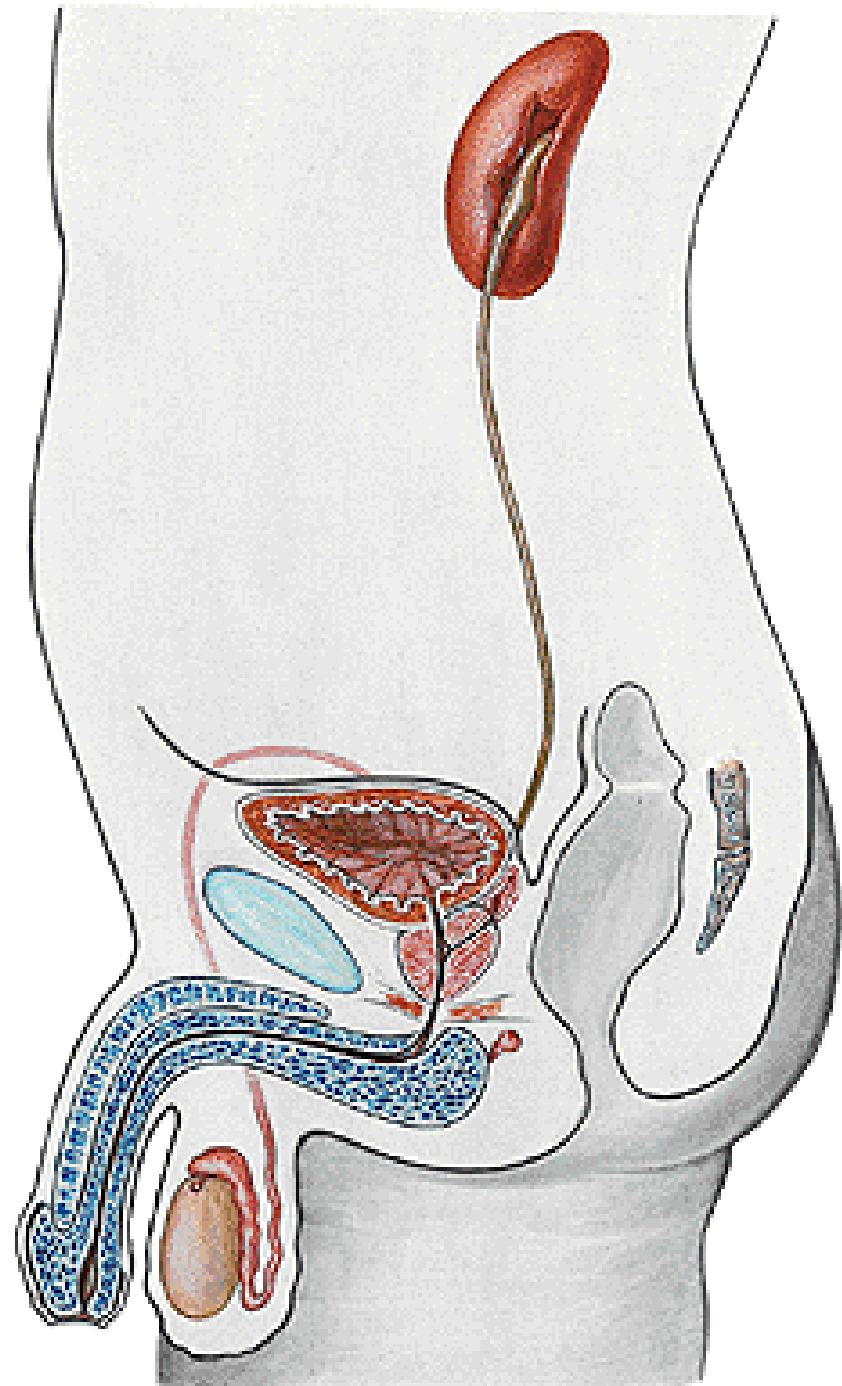

Development: Wolffian ducts Müllerian ducts

Undifferentiated Stage



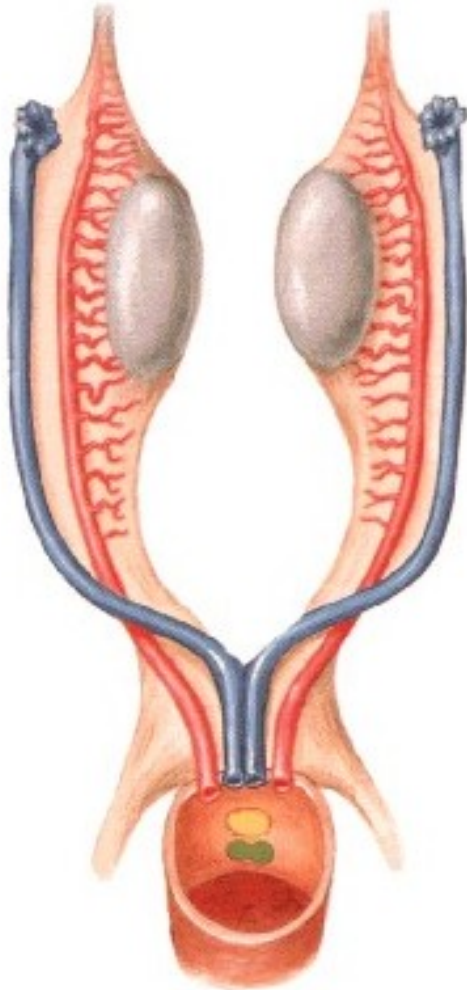

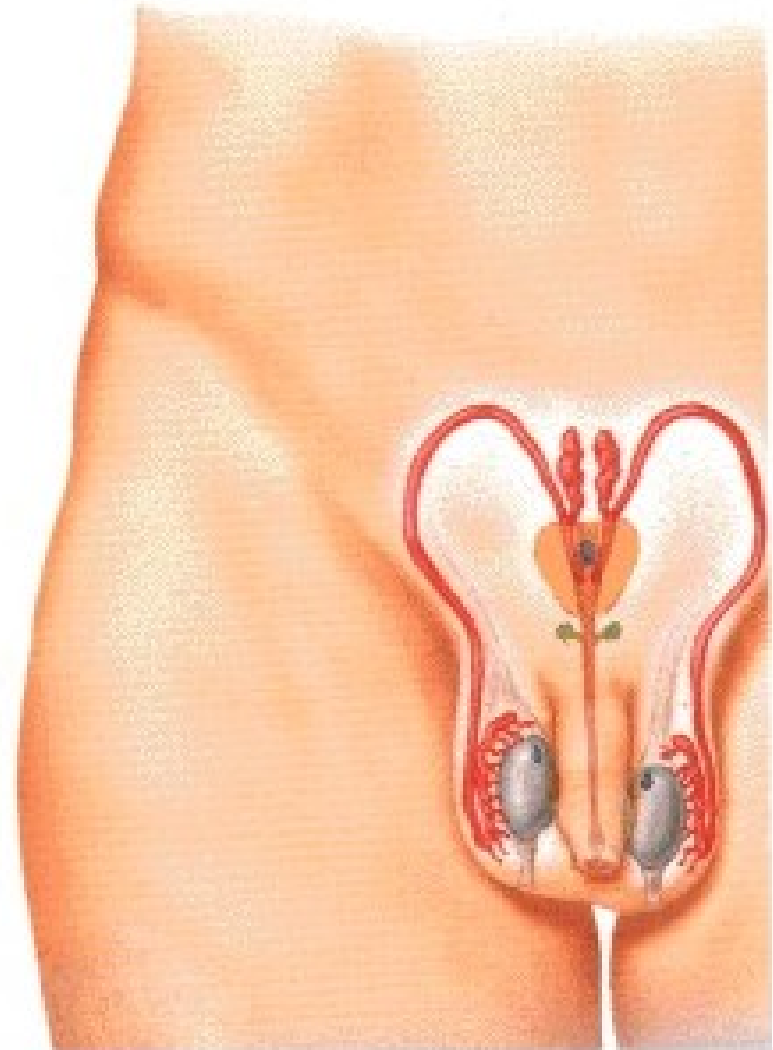

TESTIS

Facies medialis

Facies lateralis

Extremitas superior

Extremitas inferior

Margo anterior

Margo posterior

**Lamina visceralis tunicae vaginalis
(Epiorchium)**



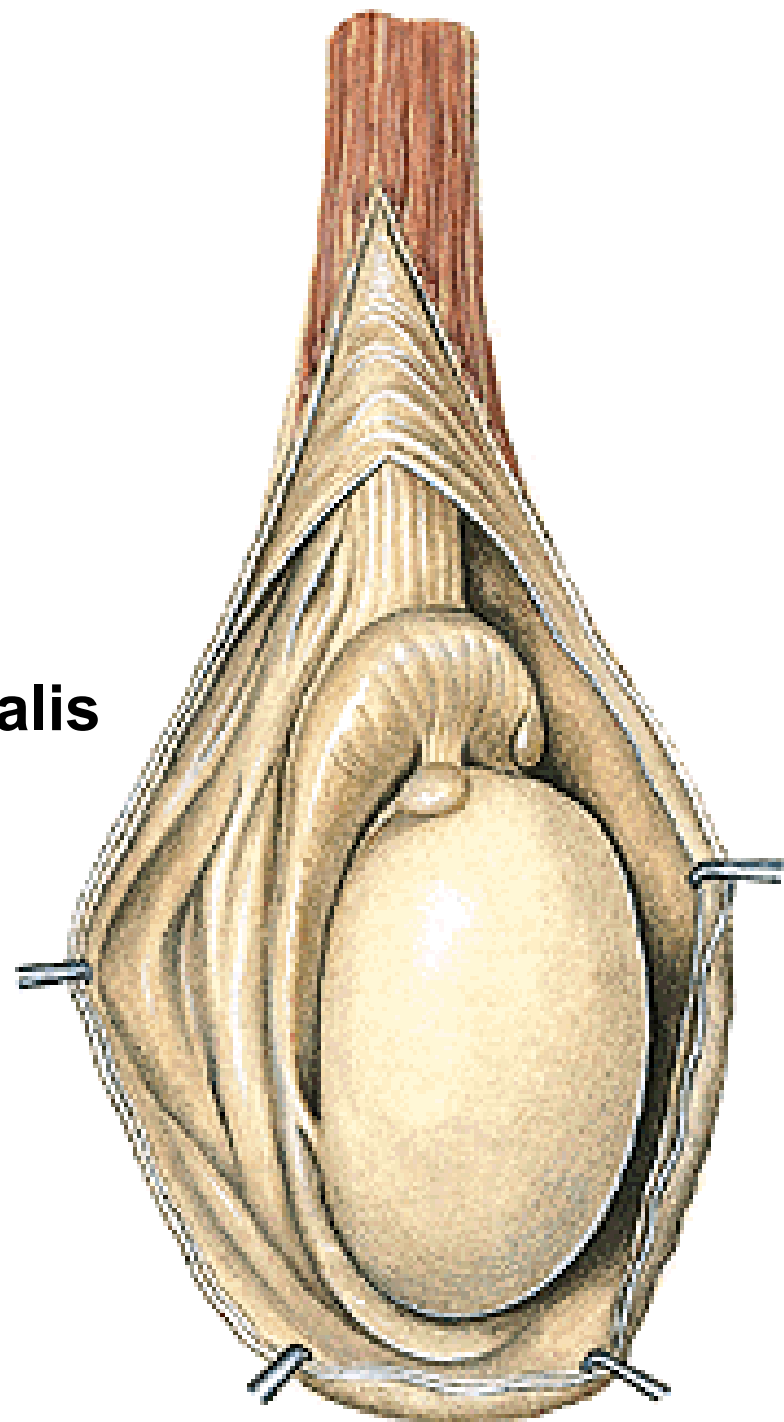

Tunica albuginea
Mediastinum testis
Septula testis
Lobuli testis
Hilum testis
Tubuli seminiferi contorti
Spermatozoa
Supporting cells of Sertoli
Interstitial cells of Leydig
Tubuli seminiferi recti
Rete testis
Ductuli efferentes testis



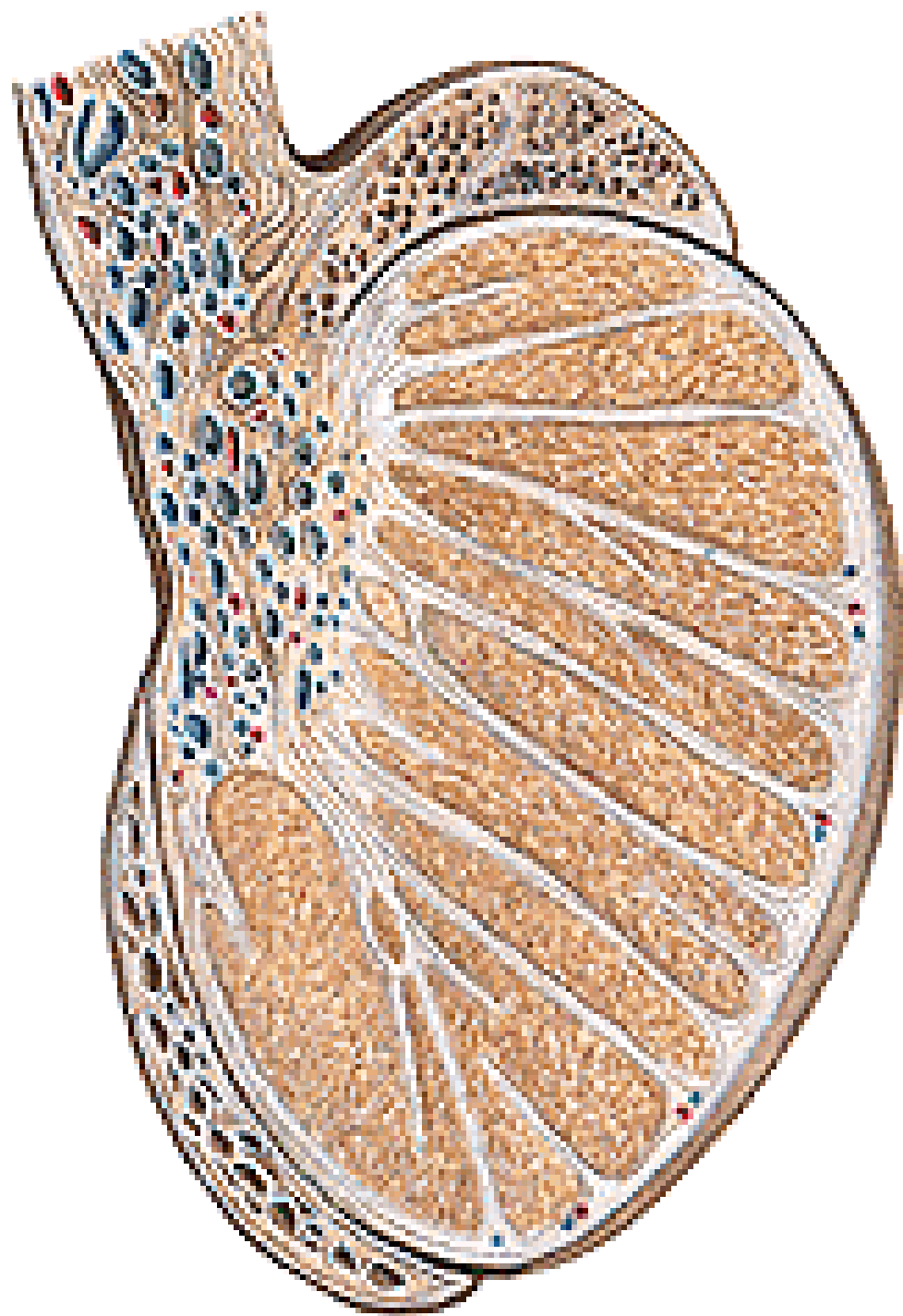

A. testicularis
Plexus pampiniformis
- vv. testiculares
NII. lumbales



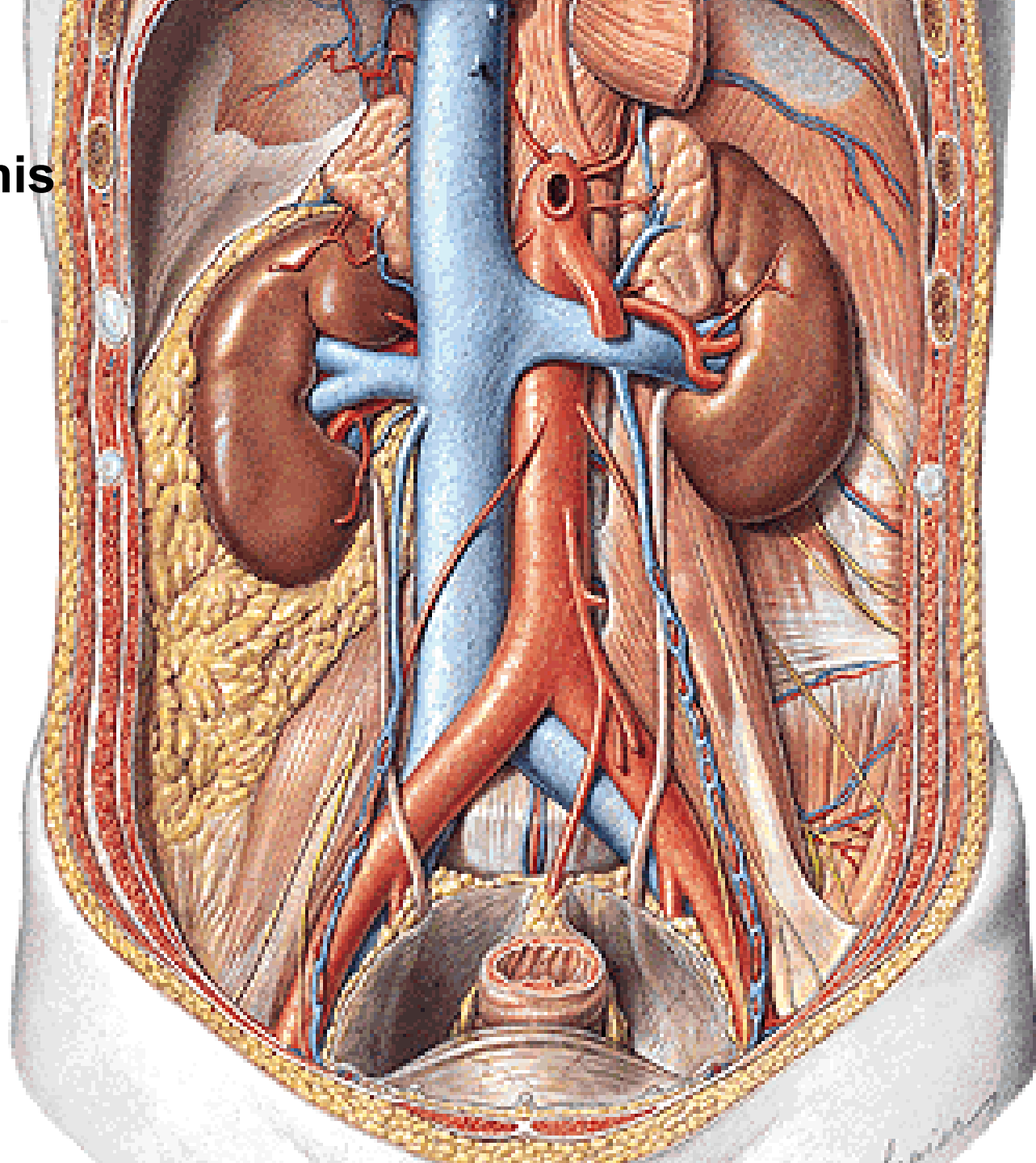

EPIDIDYMIS

Caput epididymidis

Corpus epididymidis

Cauda epididymidis

Sinus epididymidis

Lig. epididymidis sup. et inf.

Lig. scrotale

(Gubernaculum testis)

Lobuli epididymidis

Ductus epididymidis

A. testicularis

Plexus pampiniformis

Plexus testicularis

Appendix testis

Appendix epididymidis

Ductuli aberrantes



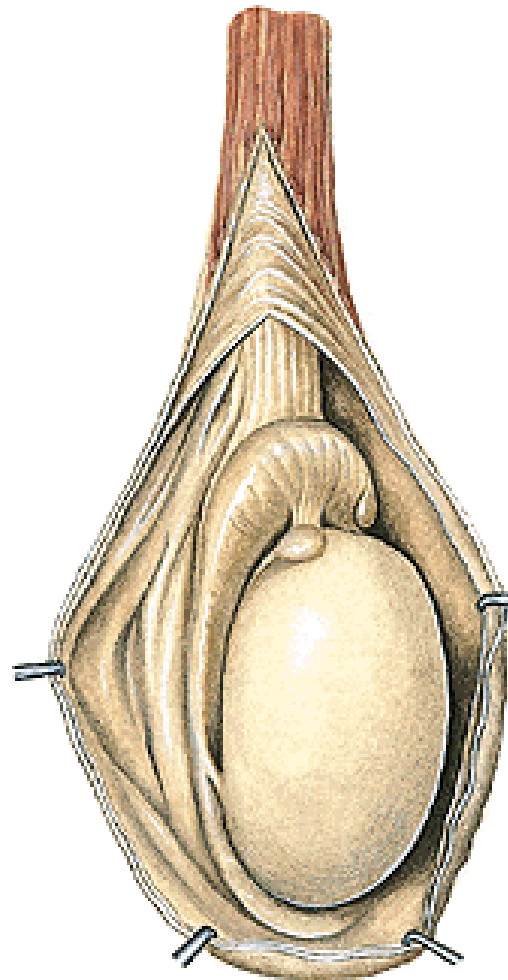

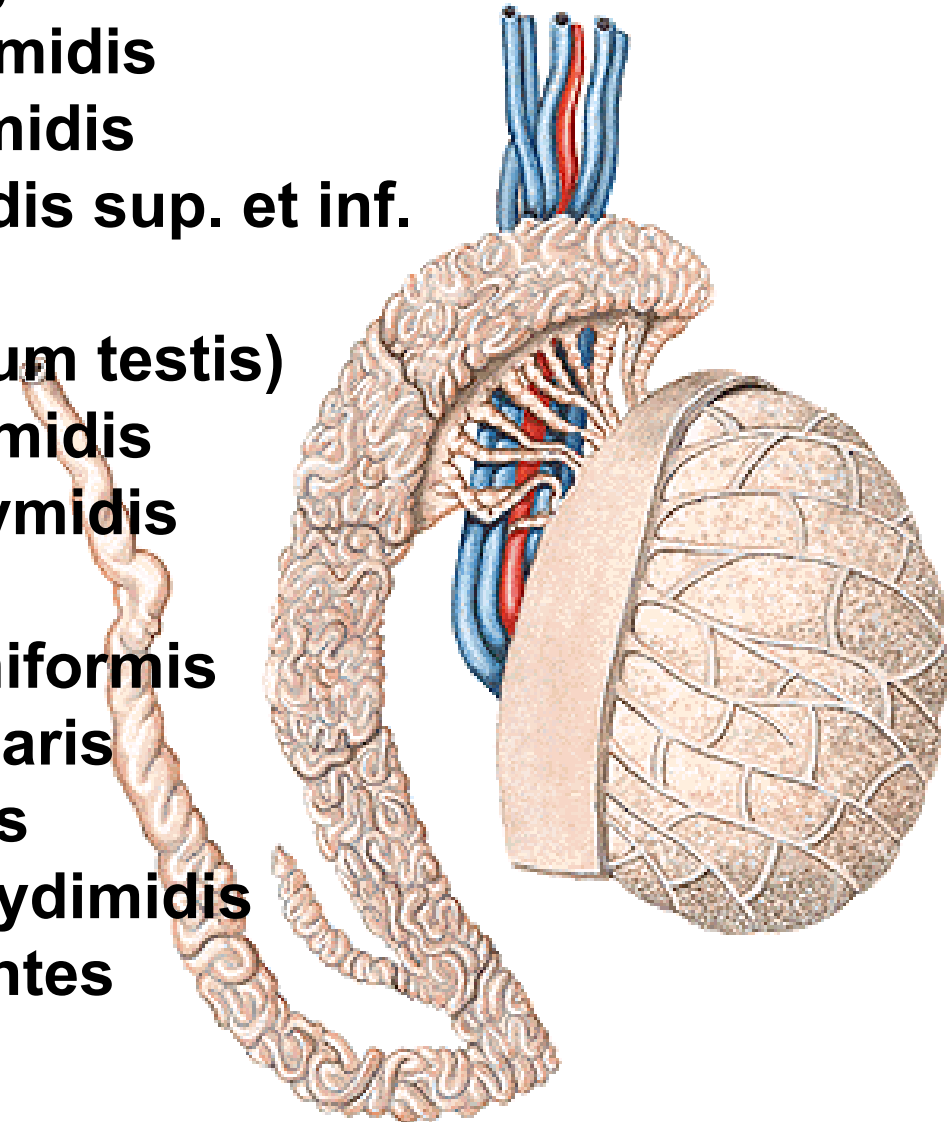

DESCENSUS TESTIUM



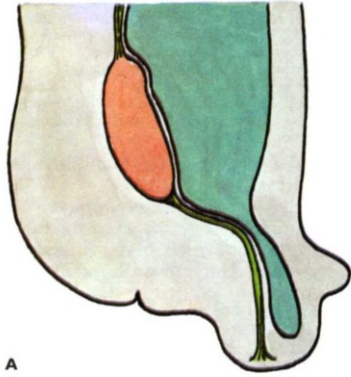

A



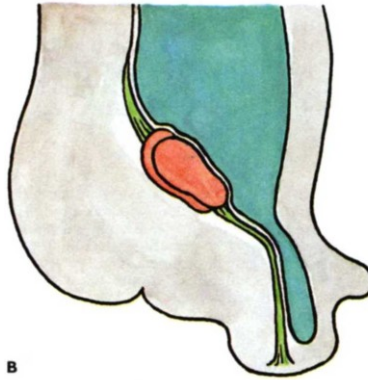

B



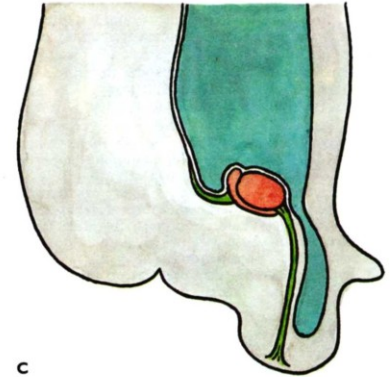

C



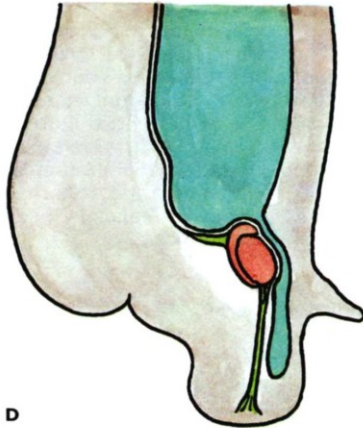

D



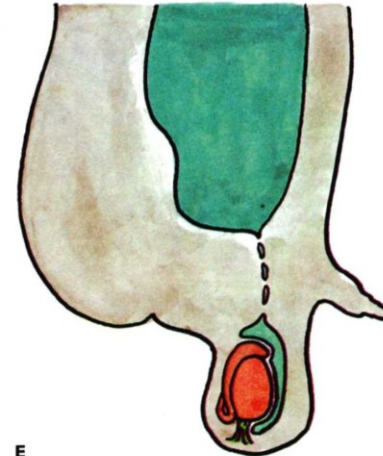

E

Retentio testis (cryptorchidism)

DUCTUS DEFERENS (VAS DEFERENS)

Pars epididymica

Pars funicularis

Pars inguinalis

Pars pelvina

Ampulla ductus deferentis - diverticula ampullae

Ductus ejaculatorius

A. ductus deferentis

Plexus pampiniformis et vesicalis

Nll. iliaci int. et ext.

Nn. splanchnici lumbales, plexus hypogastricus inf.



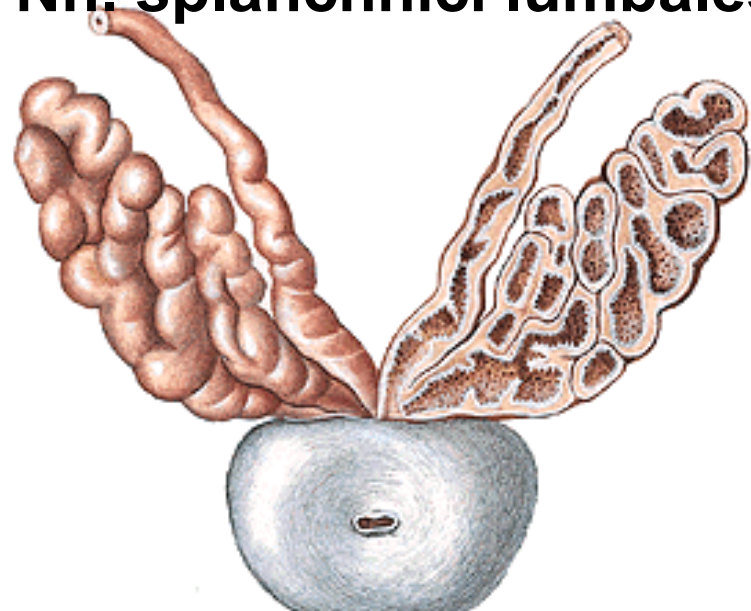

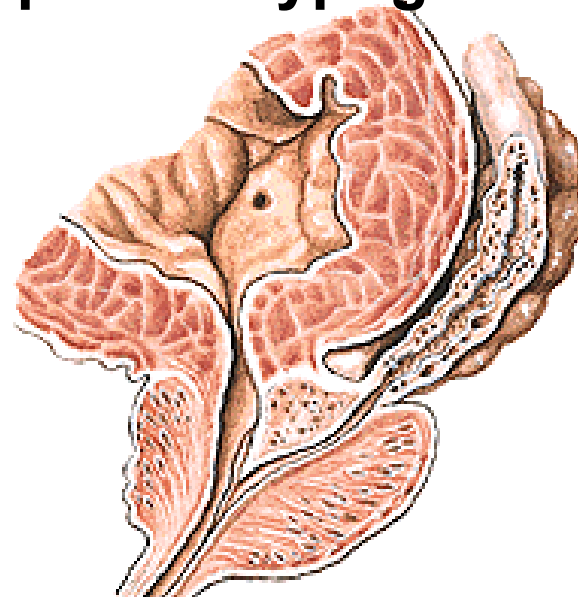

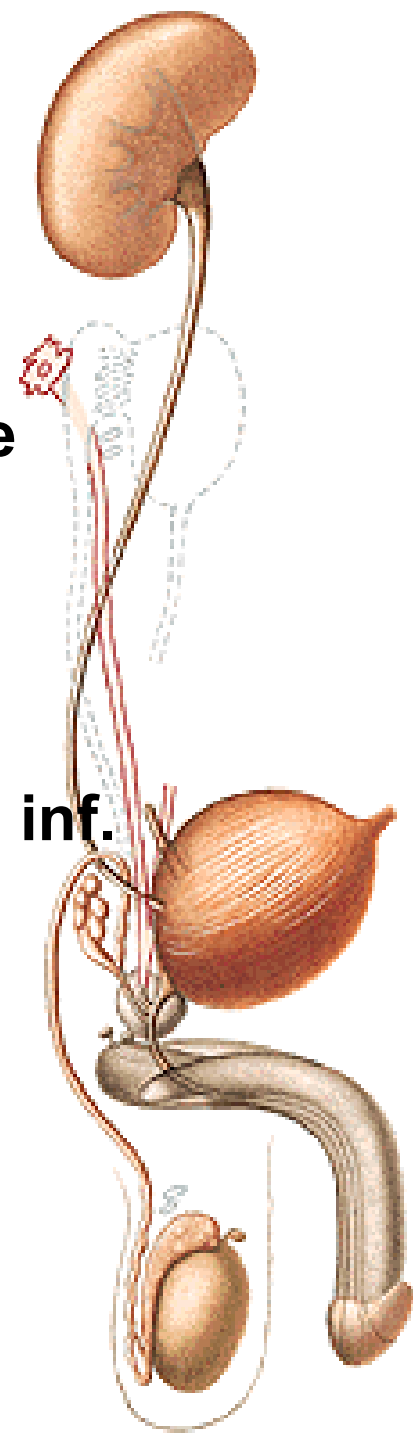

FUNICULUS SPERMATICUS: Ductus deferens

A. ductus deferentis

A. testicularis

Plexus pampiniformis

Plexus testicularis

Plexus deferentialis

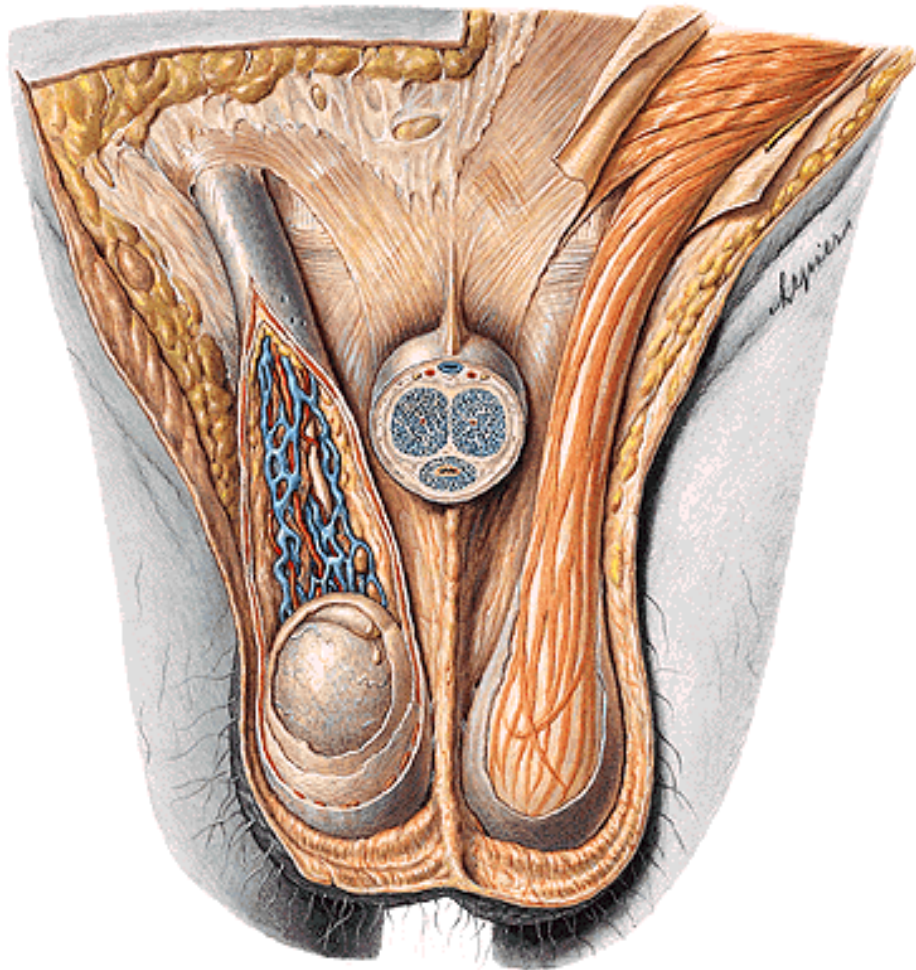

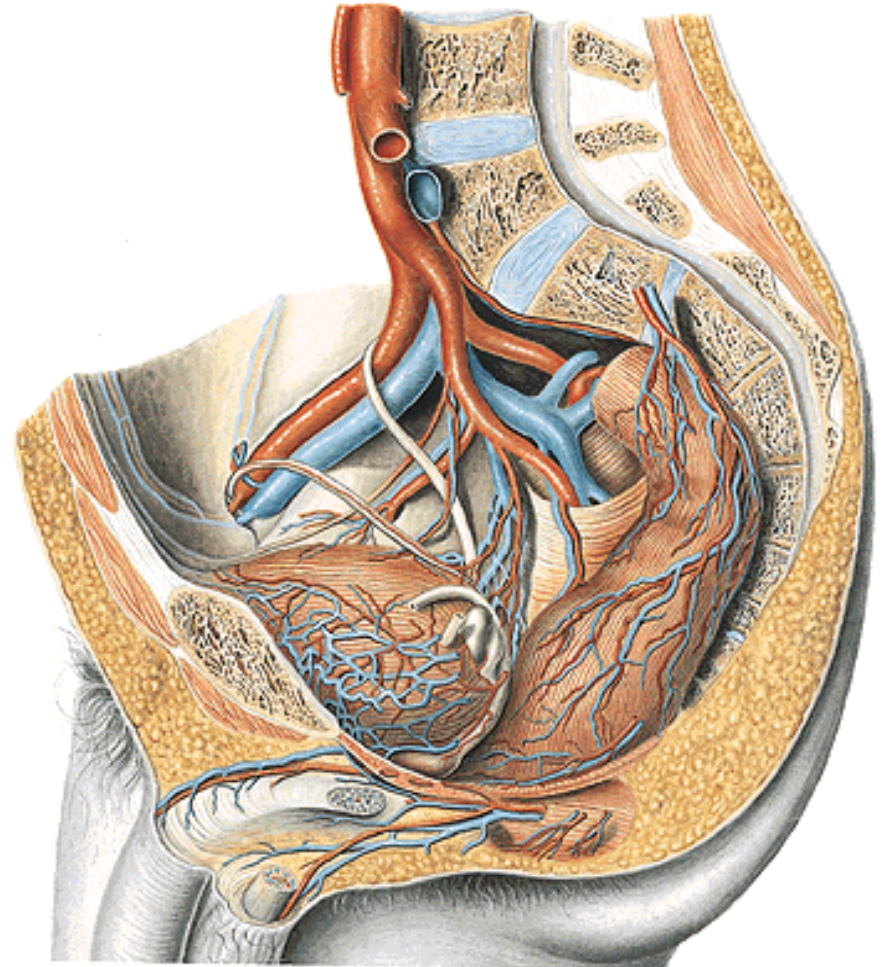

COVERINGS OF THE TESTIS, EPIDIDYMIS AND SPERMATIC CORD

Epiorchium (Lamina visceralis tunicae vaginalis)

Periorchium (Lamina parietalis tunicae vaginalis)

Cavum serosum scroti



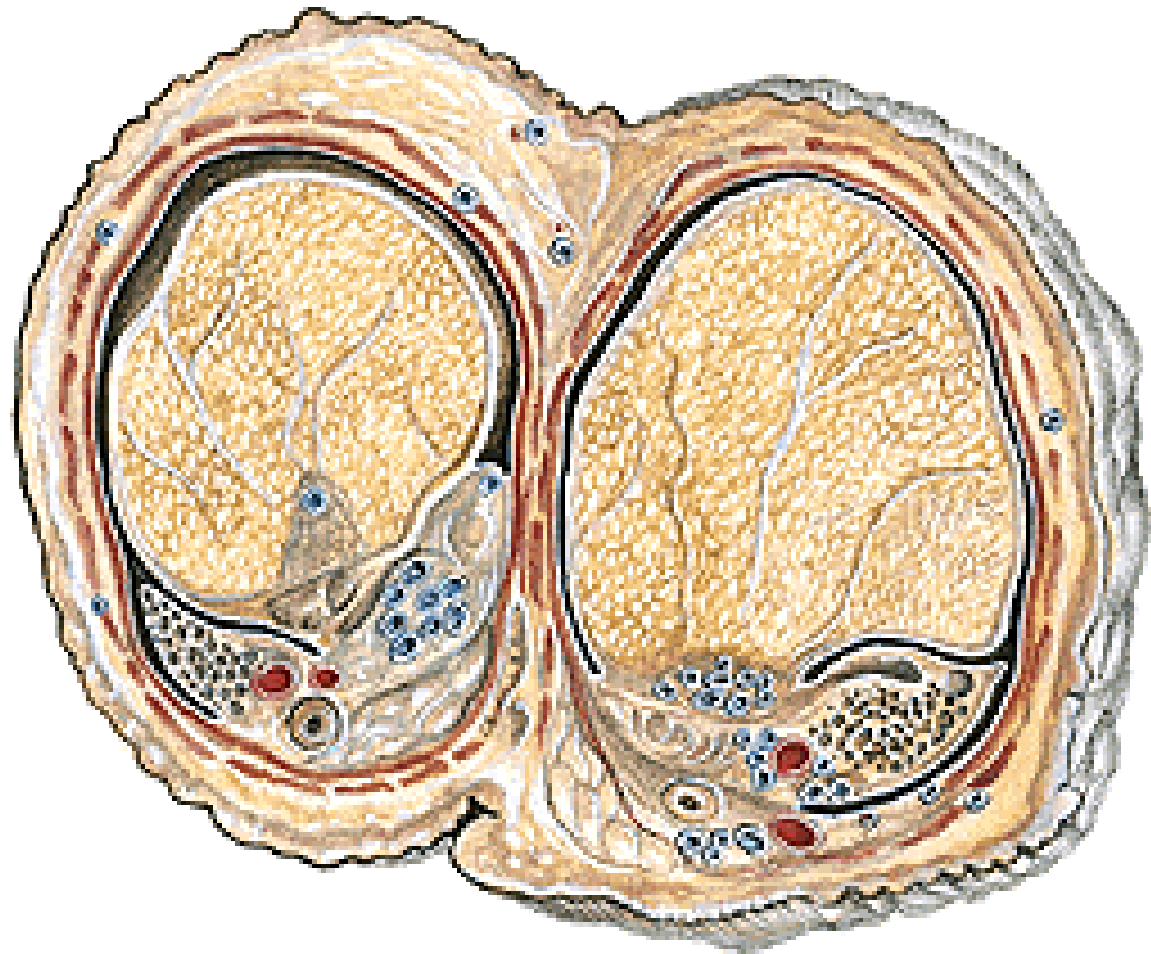

Fascia spermatica interna (Fascia transversalis)
Fascia cremasterica - M. cremaster
(M. obliquus abdominis internus, M. transversus abdominis)
Fascia spermatica externa (Fascia abdominis superficialis)



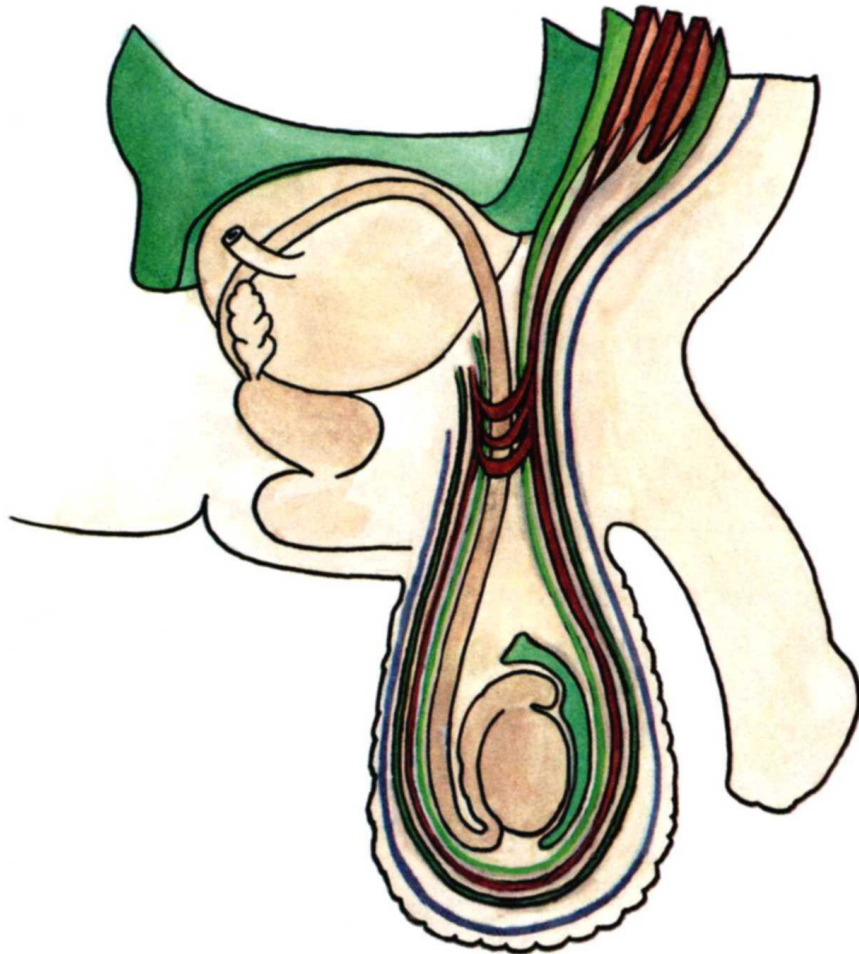

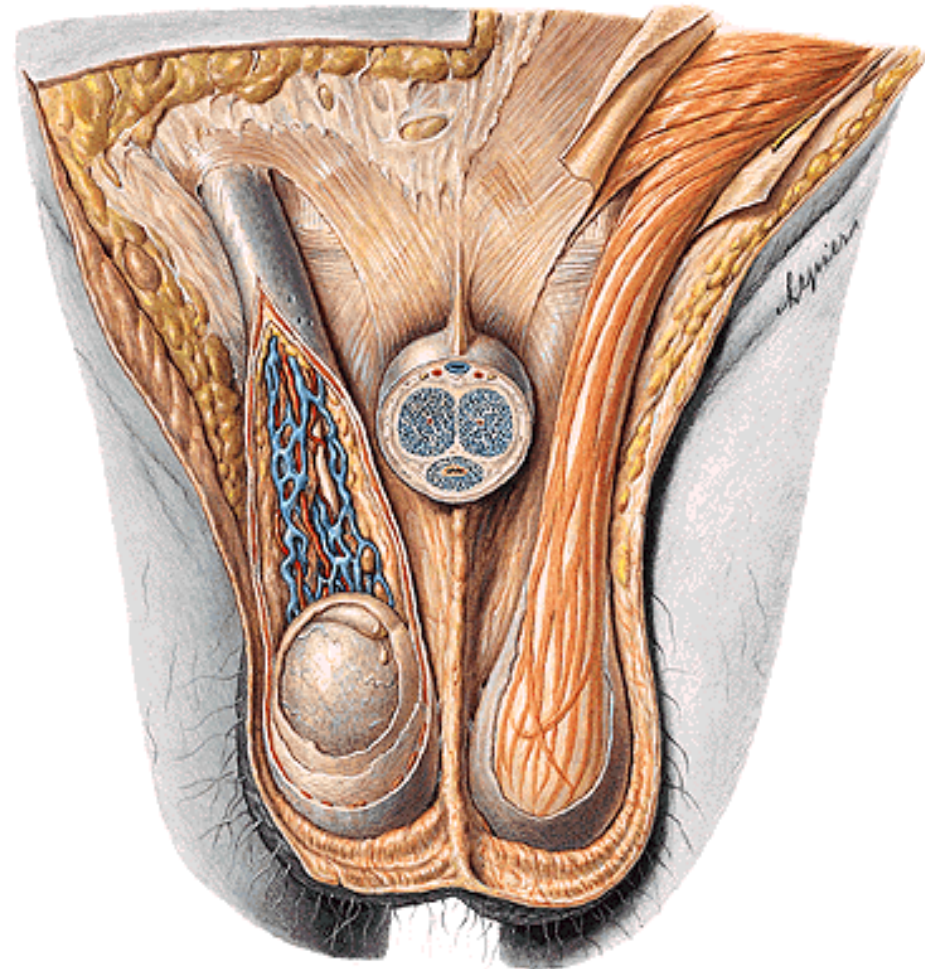

CANALIS INGUINALIS

Posterior wall:

Fascia transversalis:

Falx inguinalis

**Trigonum inguinale
(Hesselbachi)**

Lig. interfoveolare

Anulus inguinalis prof.

Tractus iliopubicus

Anulus femoralis



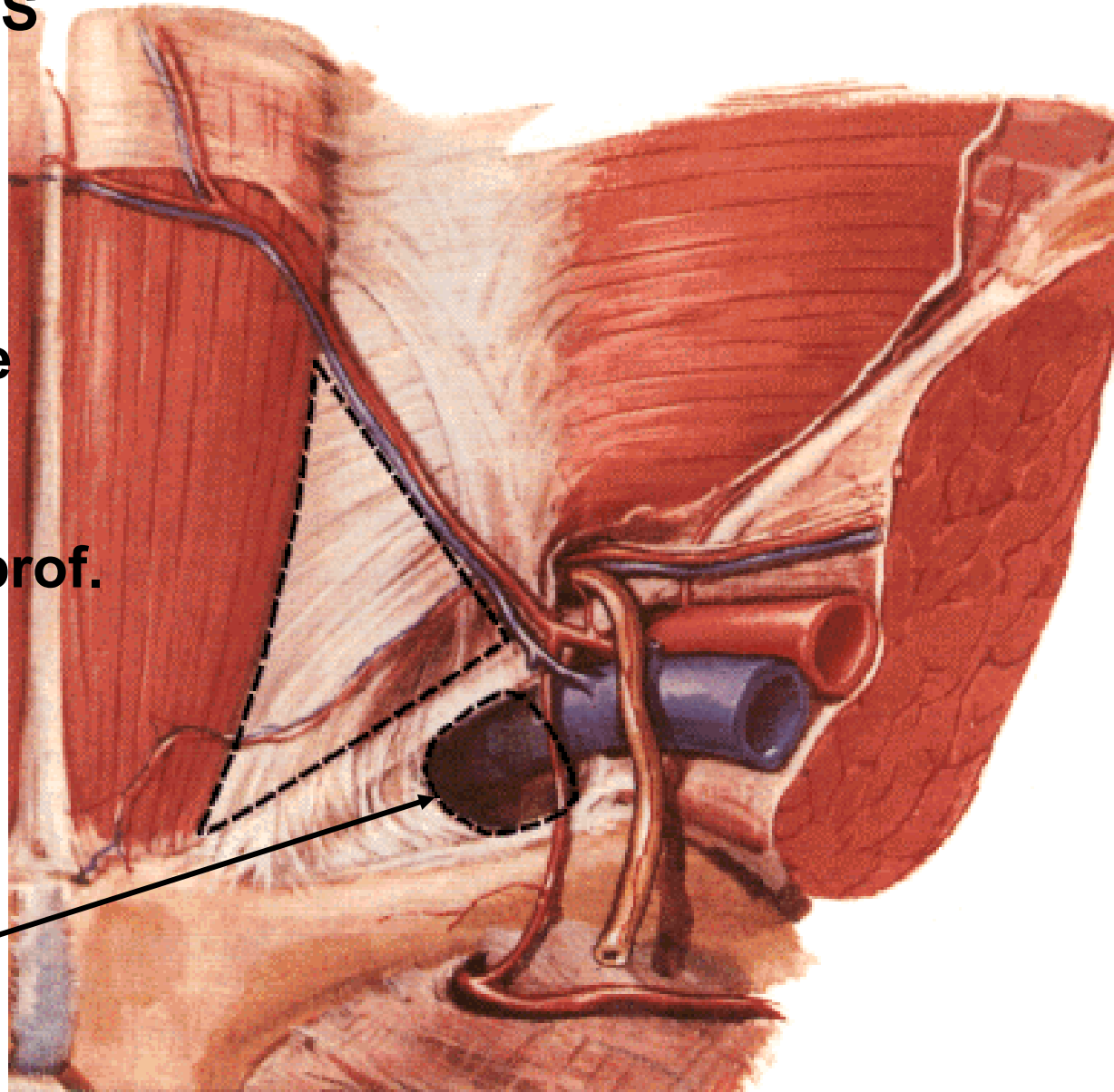

CANALIS INGUINALIS

Inferior wall:
Lig. inguinale



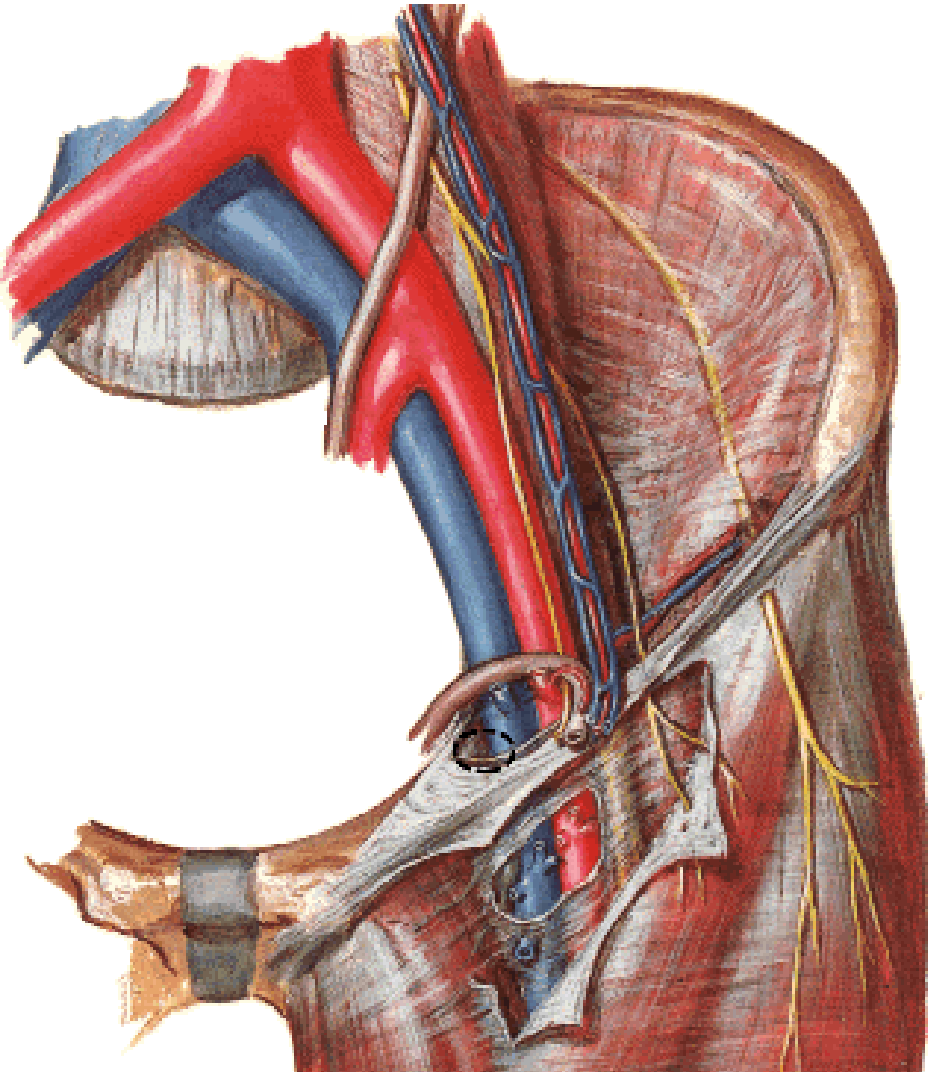

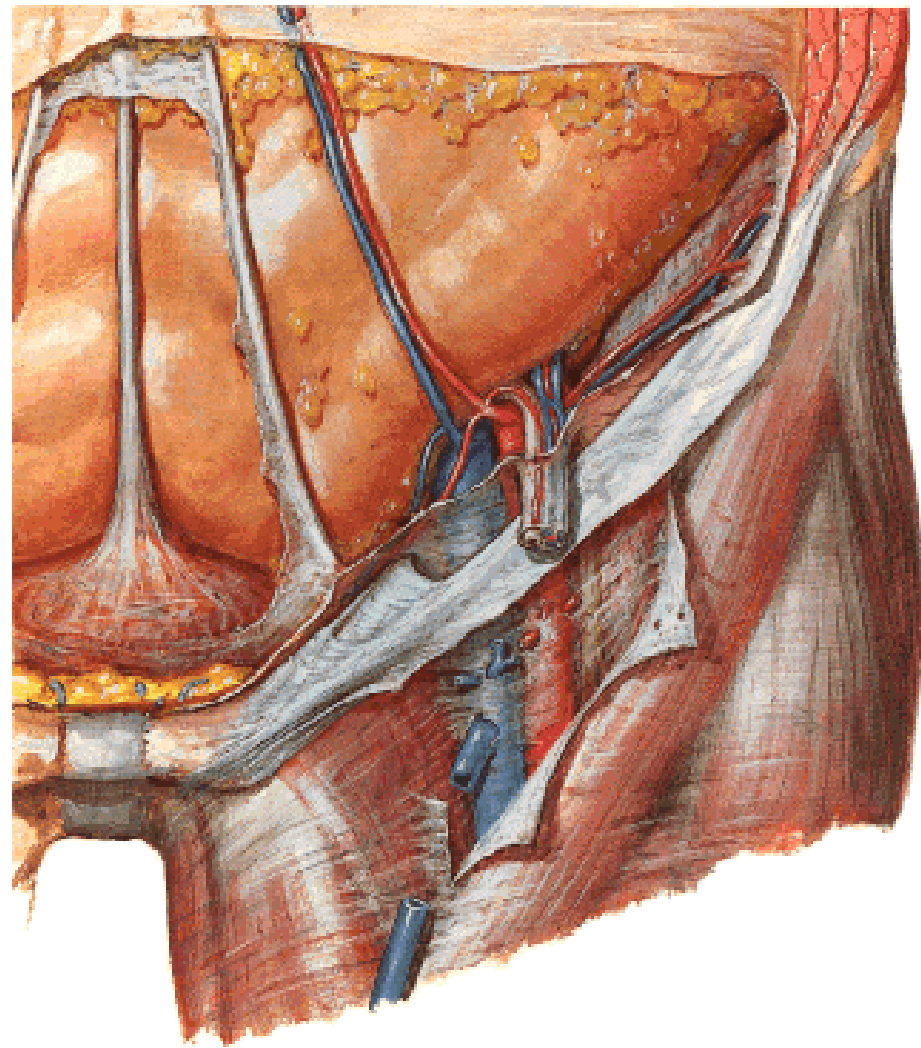

CANALIS INGUINALIS

Anterior wall:

**Aponeurosis m. obliqui
externi abdominis**

Anulus inguinalis spf.

- **crus mediale**
- **crus laterale**
- **fibrae intercrurales**
- **lig. inguinale reflexum**



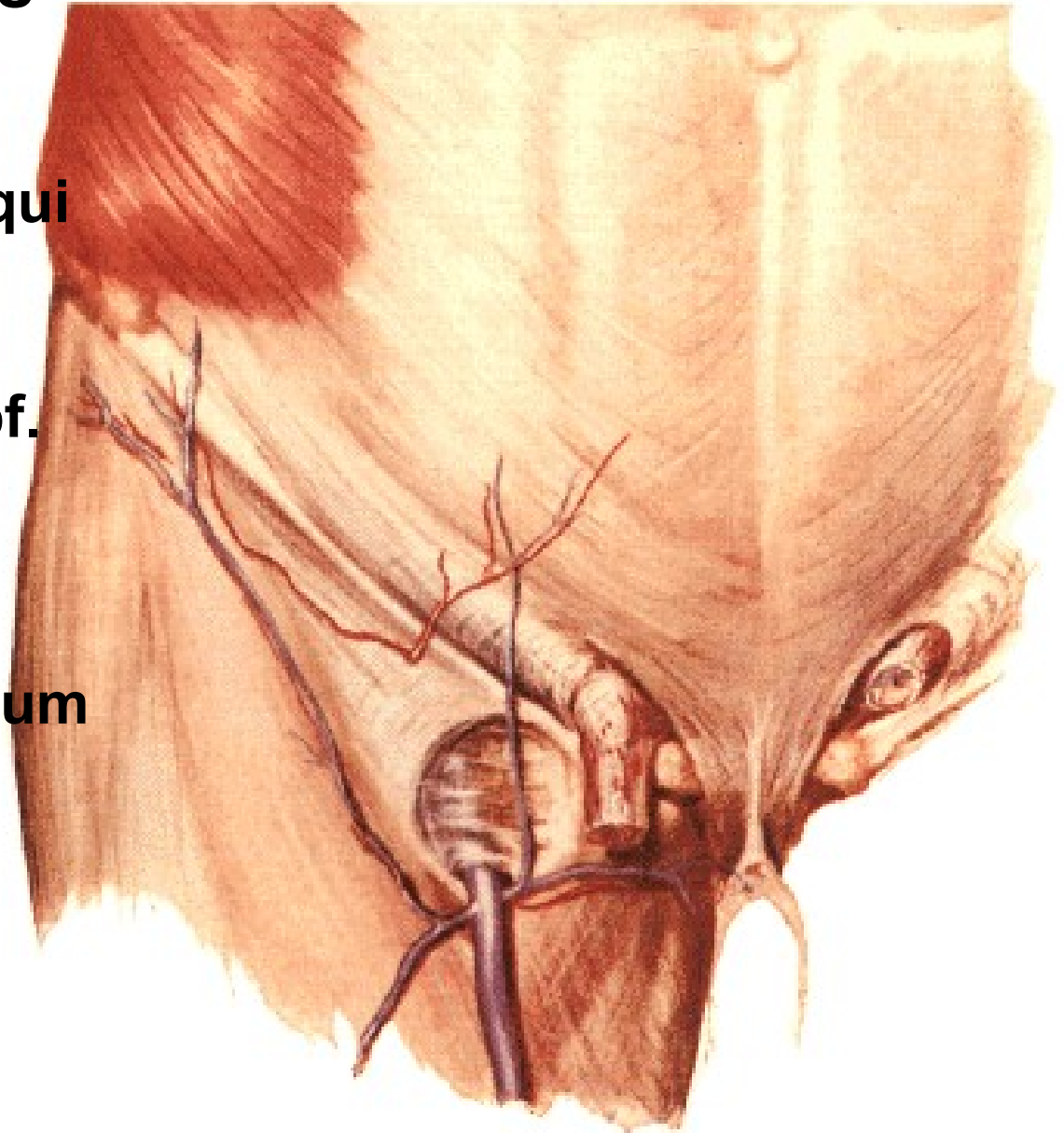

Plica umbilicalis mediana
- lig. umbilicale medianum

Plica umbilicalis medialis
- lig. umbilicale mediale (laterale)
(pars occlusa a. umbilicalis)

Plica umbilicalis lateralis
- vasa epigastrica inf.

Fossa supravesicalis

Fossa inguinalis medialis
- direct inguinal hernia

Fossa inguinalis lateralis
- indirect inguinal hernia



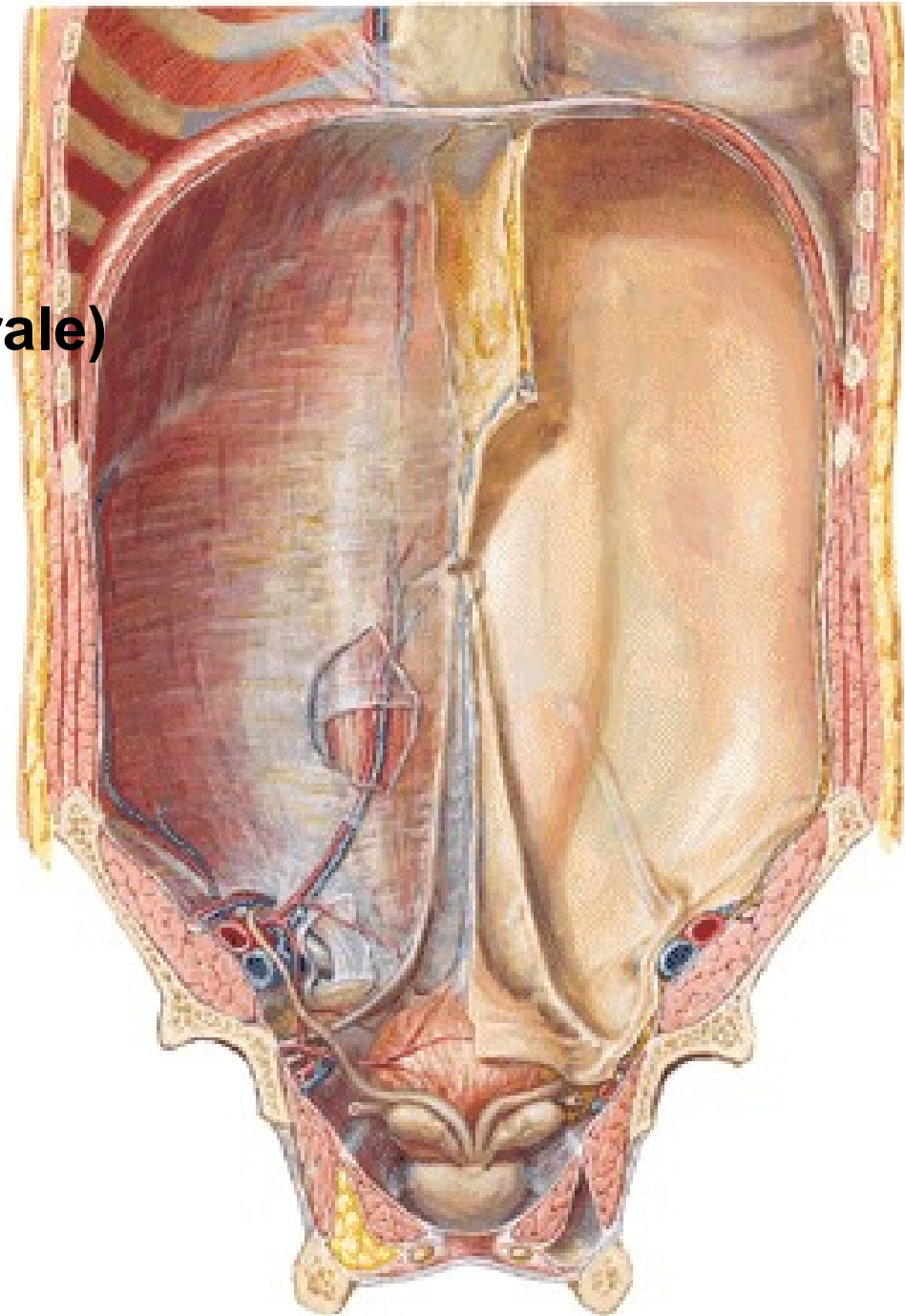

VESICULAE SEMINALES

Ductus excretorius

Ductus ejaculatorius

PROSTATA

Basis

Apex

Facies anterior

Facies posterior

Facies inferolaterales

Lobus medius

Lobus dexter et sinister

Isthmus

Zona periurethralis

Zona interna

Zona externa

Ductuli prostatici

Capsula propria, fascia periprostatica



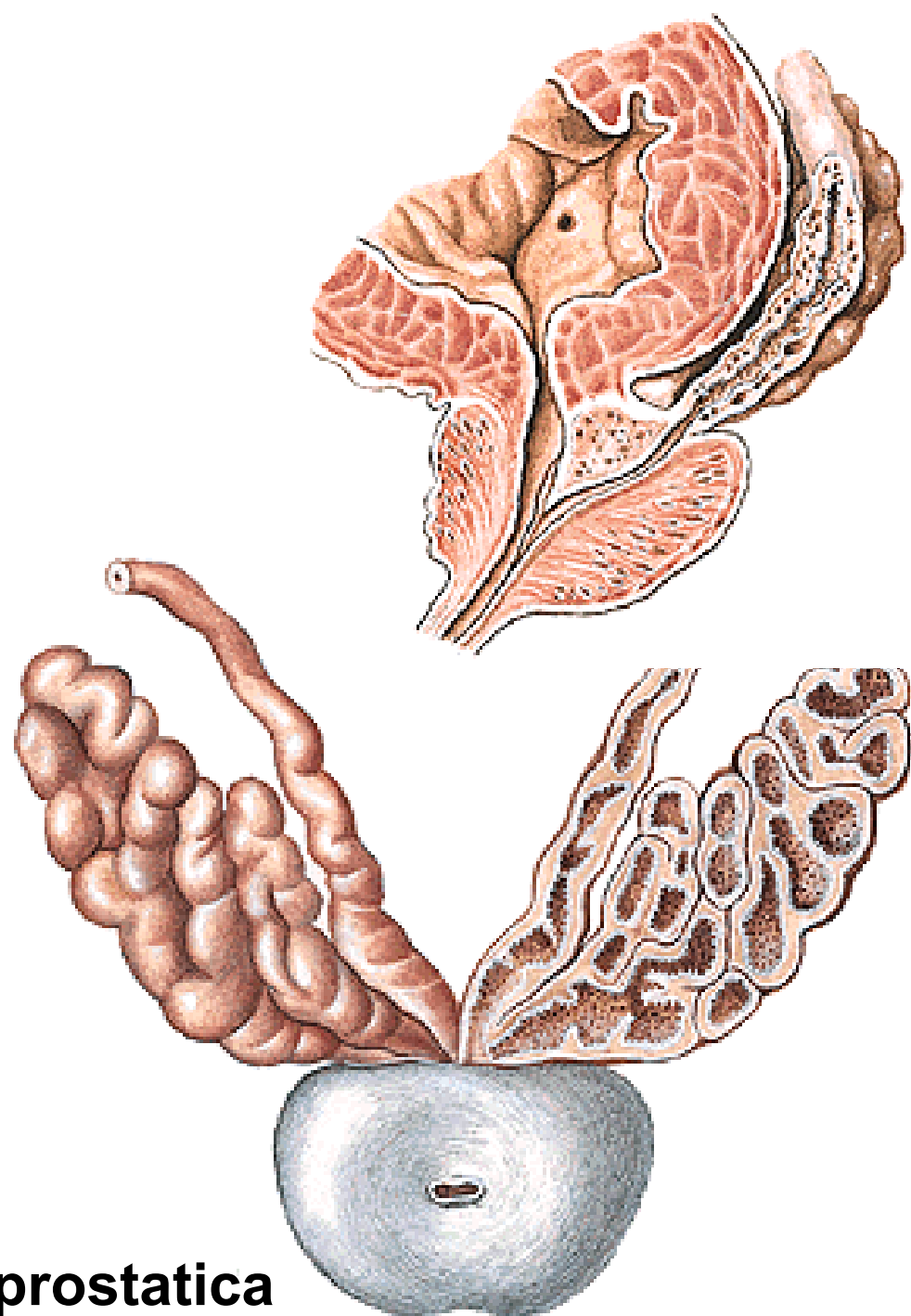

GLANDULAE BULBOURETHRALES

Ductus gl. bulbourethralis

URETHRA MASCULINA

Ostium urethrae internum

Ostium urethrae externum

Pars intramuralis – M. sphincter vesicae

Pars prostatica

Pars membranacea – M. sphincter urethrae

Pars spongiosa – Ampulla urethrae

Corpus spongiosum penis

Fossa navicularis

Valvula fossae navicularis

Glandulae urethrales

Lacunae urethrales



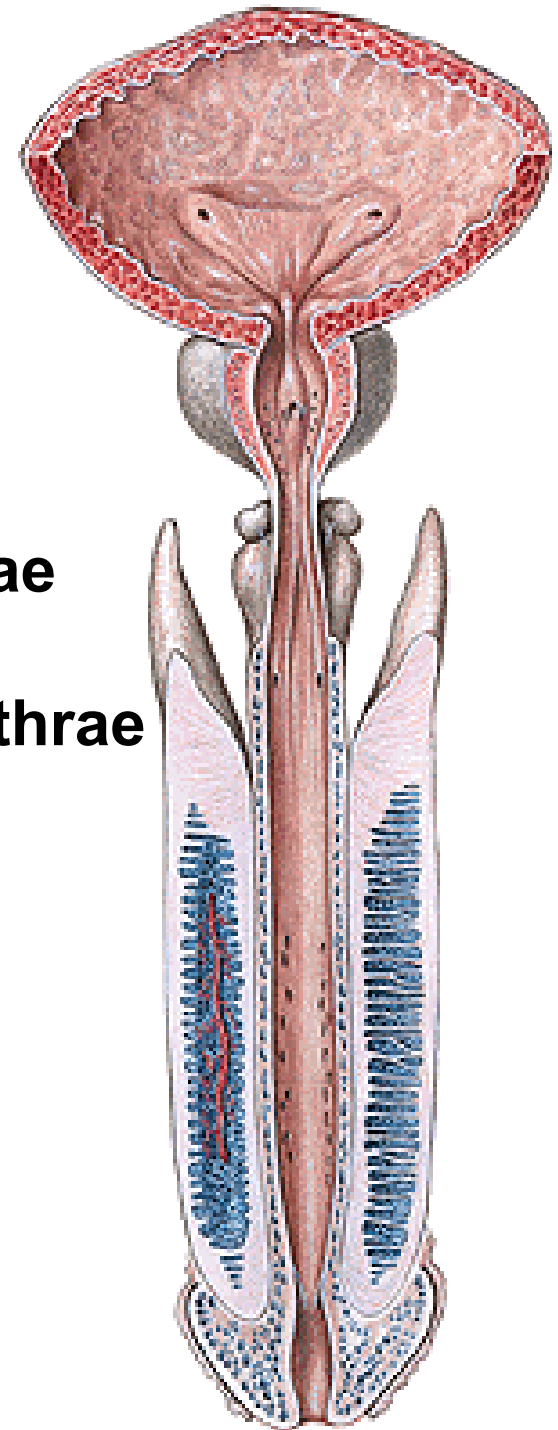

Pars prostatica:
Crista urethralis
Colliculus seminalis
Utriculus prostaticus
Ductus ejaculatorii
Sinus prostatici



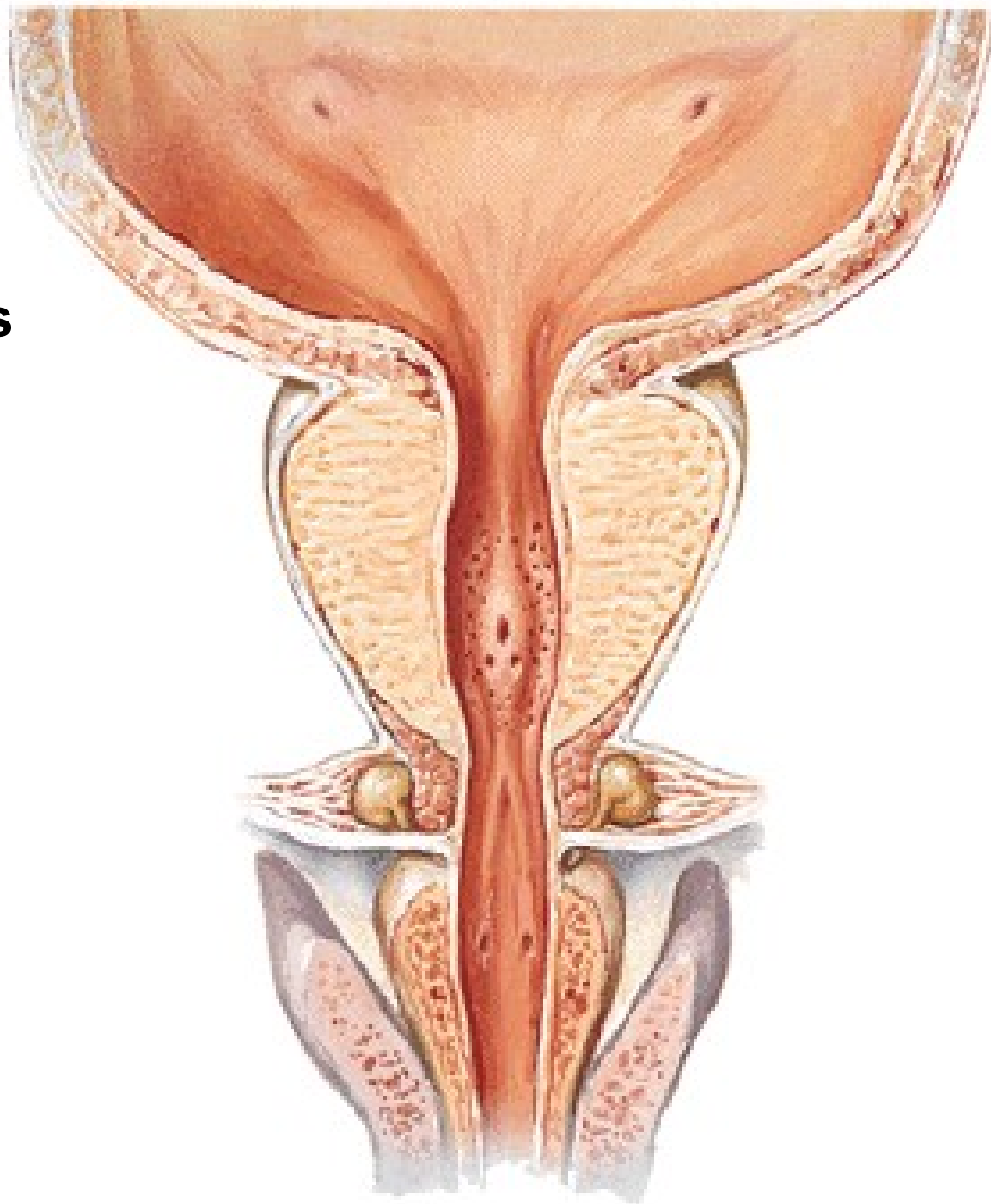

Curvatura subpubica
Curvatura praepubica
Urethra mobilis (anterior)
Urethra fixa (posterior)



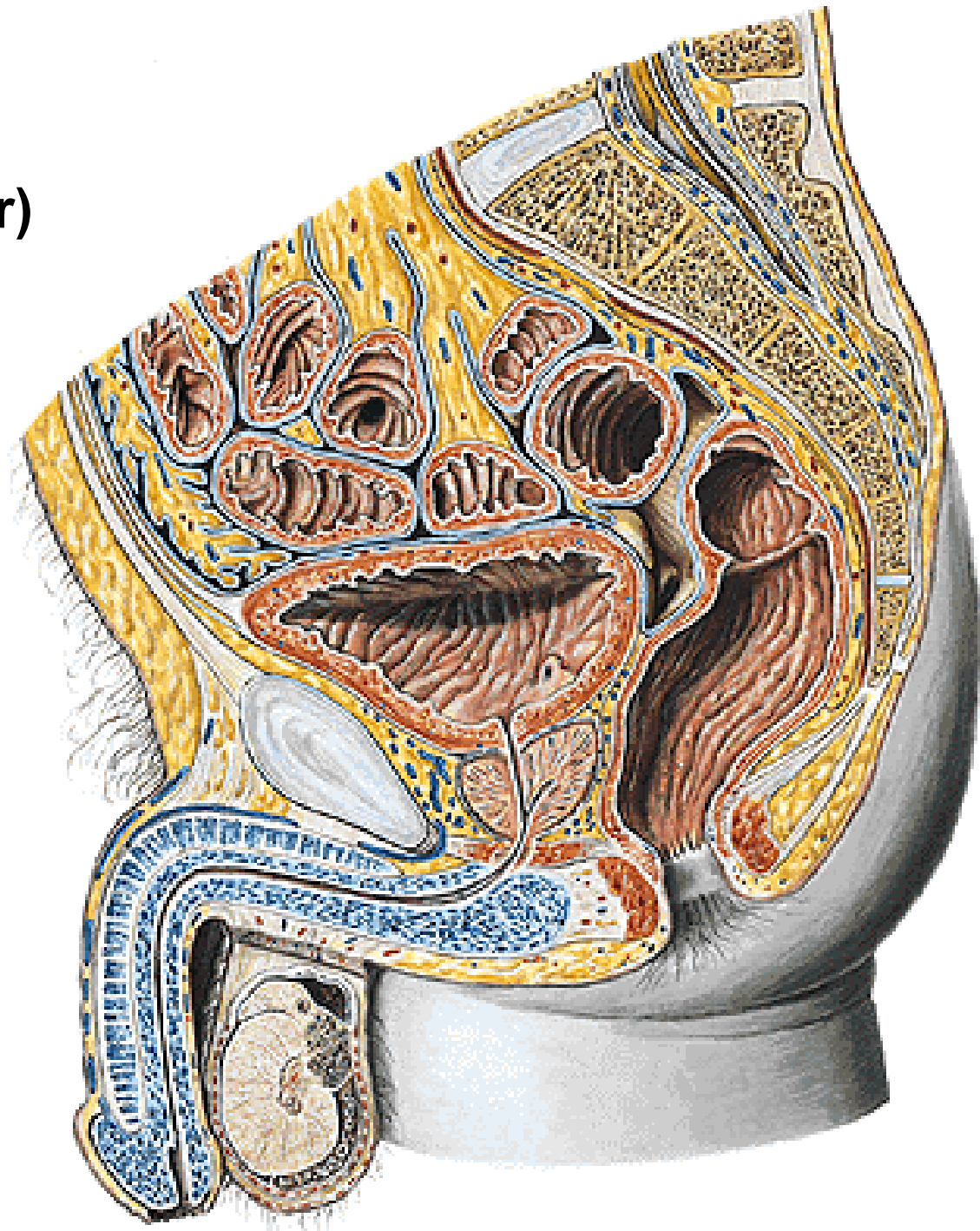

EXTERNAL GENITAL ORGANS

PENIS: Radix

Corpus

Glans

Praeputium

SCROTUM



PENIS

Glans penis

Collum glandis

Corona glandis

Dorsum penis

Facies urethralis

Raphe penis

Praeputium

Ostium praeputii

Glandulae praeputiales

Smegma praeputii

Frenulum praeputii

Corpus cavernosum

Corpus spongiosum

Tunica albuginea

Trabeculae

Cavernae



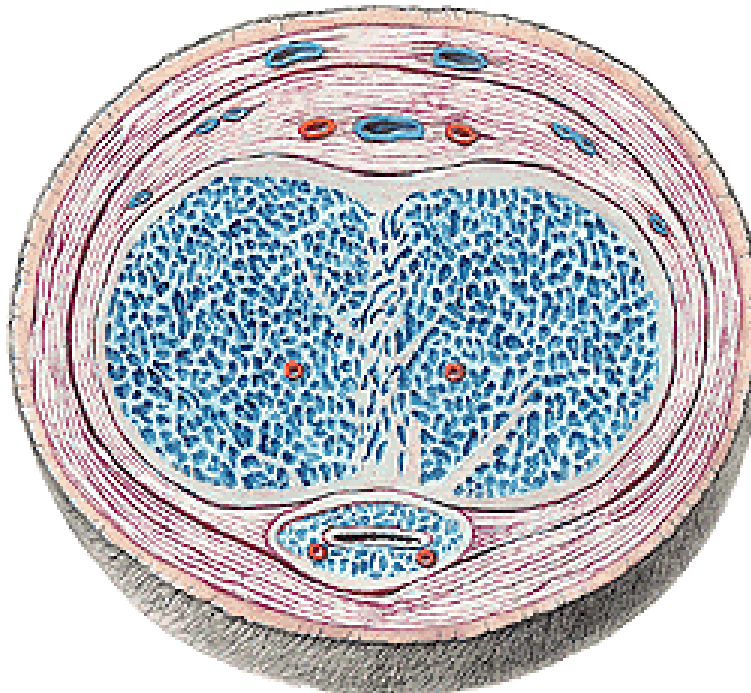

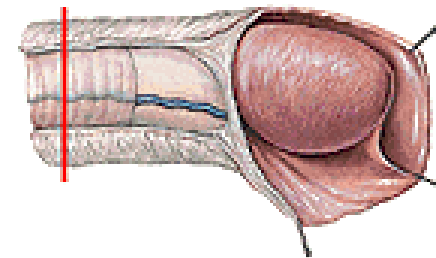

Corpus cavernosum
- crura penis - crista phallica

Corpus spongiosum
- bulbus penis

Glandulae bulbourethrales



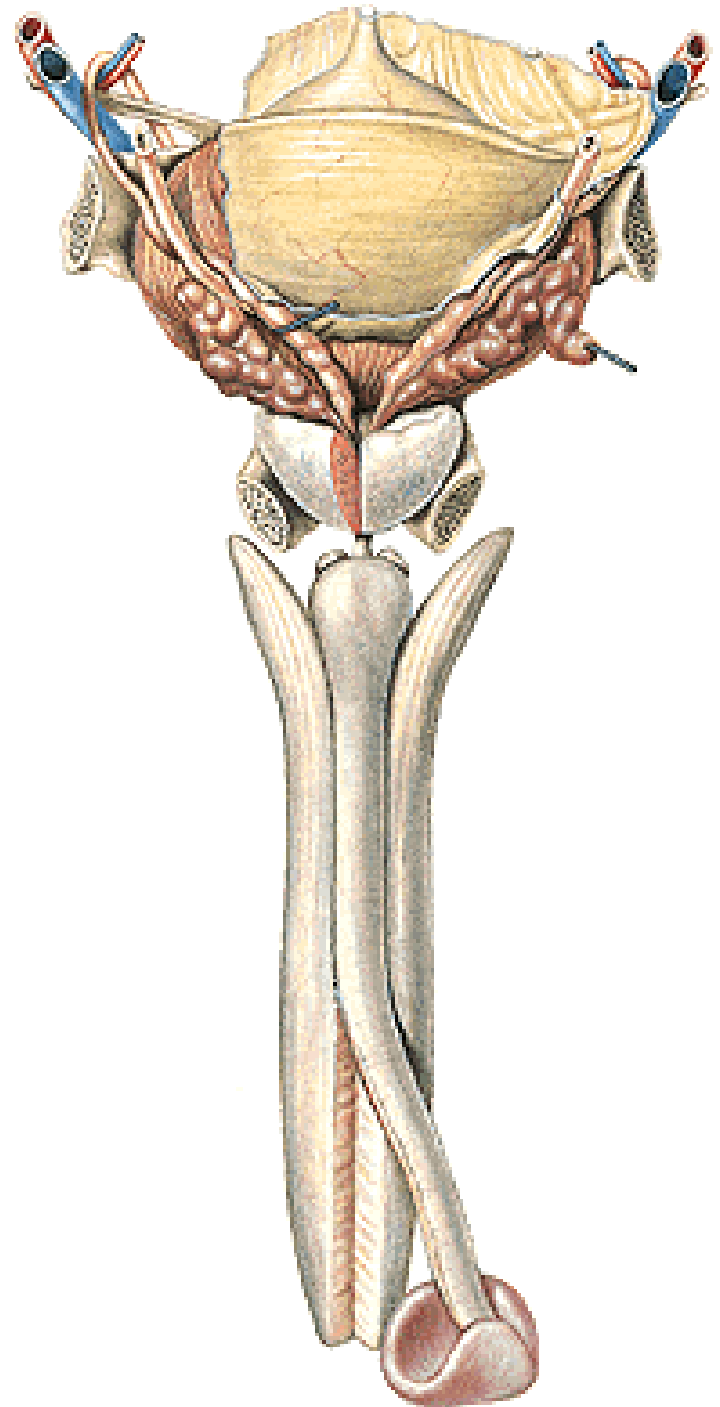

COVERINGS OF PENIS:

Fascia penis profunda

(Aa., Nn. dorsales penis, V. dorsalis penis profunda)

Fascia penis superficialis

(Vv. dorsales penis spf.)

Lig. fundiforme penis

Lig suspensorium penis



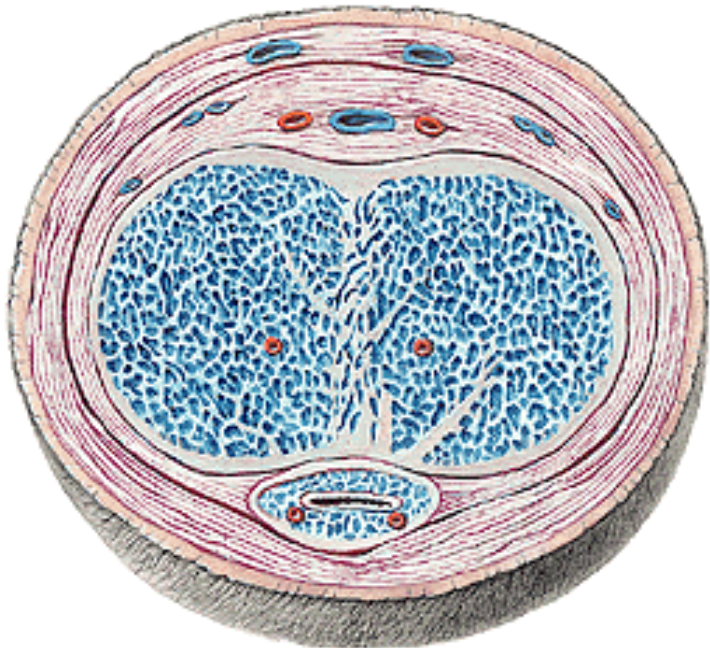

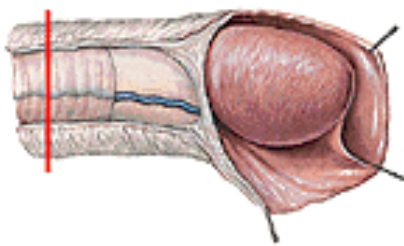

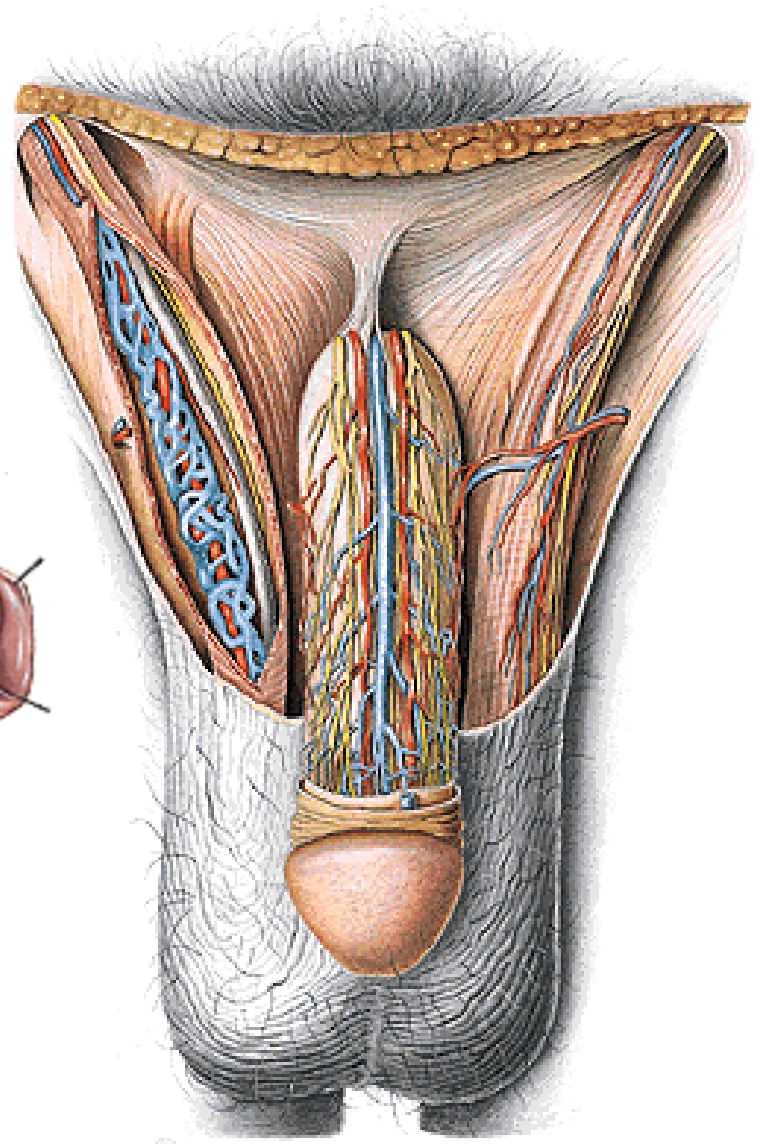

SCROTUM

Raphe scroti

Pubes

Tunica dartos scroti

Septum scroti

Cavum scroti

A. pudenda ext.

A. pudenda int.

V. femoralis

V. pudenda int.

Nll. inguinales spf.

N. genitofemoralis

N. ilioinguinalis

N. pudendus

N. cutaneus femoris post.

Plexus hypogastricus inf.

Hydrocele, varicocele





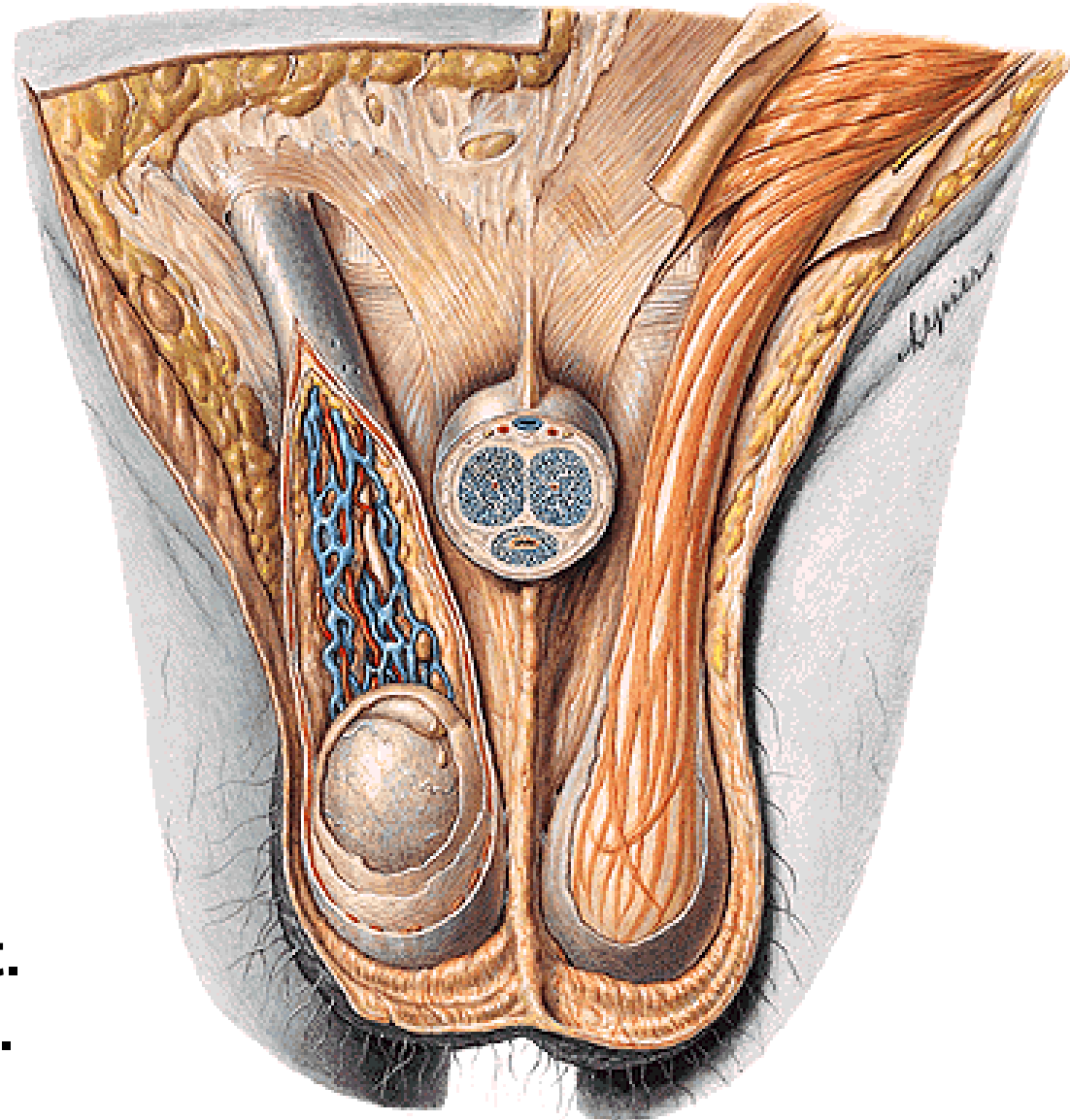

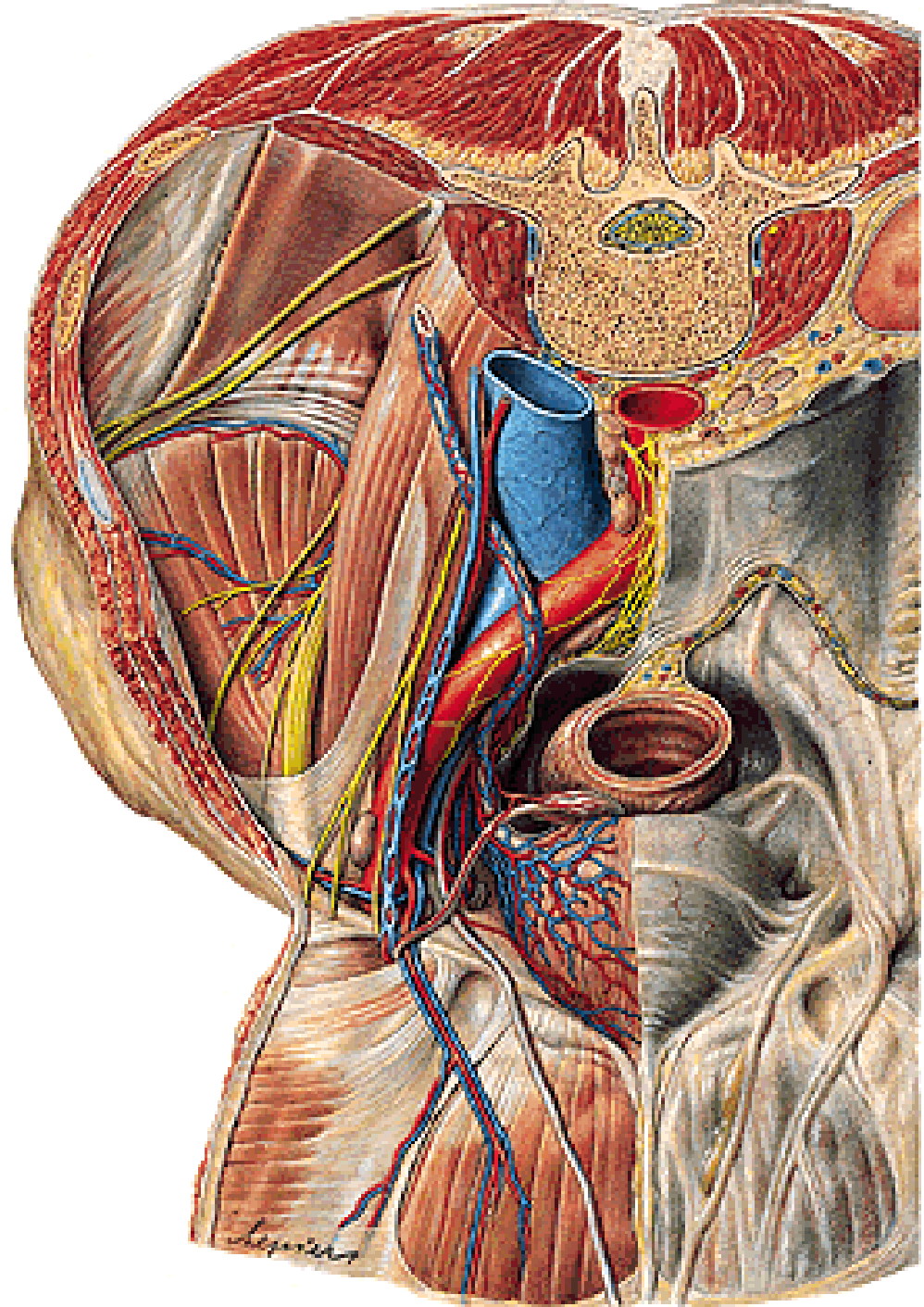

ANATOMICAL BASIS OF ERECTION

Parasympathetic stimulation

- relaxation of smooth muscle in cavernae and aa. helicinae, compression of venous plexuses by bulbospongiosus and ischiocavernosus muscles → erection**

Sympathetic stimulation

- contraction of smooth muscle of aa. helicinae, relaxation of bulbospongiosus and ischiocavernosus muscles, drainage of blood into v. dorsalis penis prof. → detumescence**

EJACULATION OF THE SEMEN

- 1. Emission of sperms and genital glands secretion
- sympathetic stimulation**
- 2. Expulsion of the semen from the spongy urethra (ejaculation) – parasympathetic stimulation**

DIAPHRAGMA PELVIS

M. levator ani – pars iliaca (M. iliococcygeus)

**- pars pubica (M. pubococcygeus)
(- M. puborectalis)**

M. coccygeus

Hiatus urogenitalis



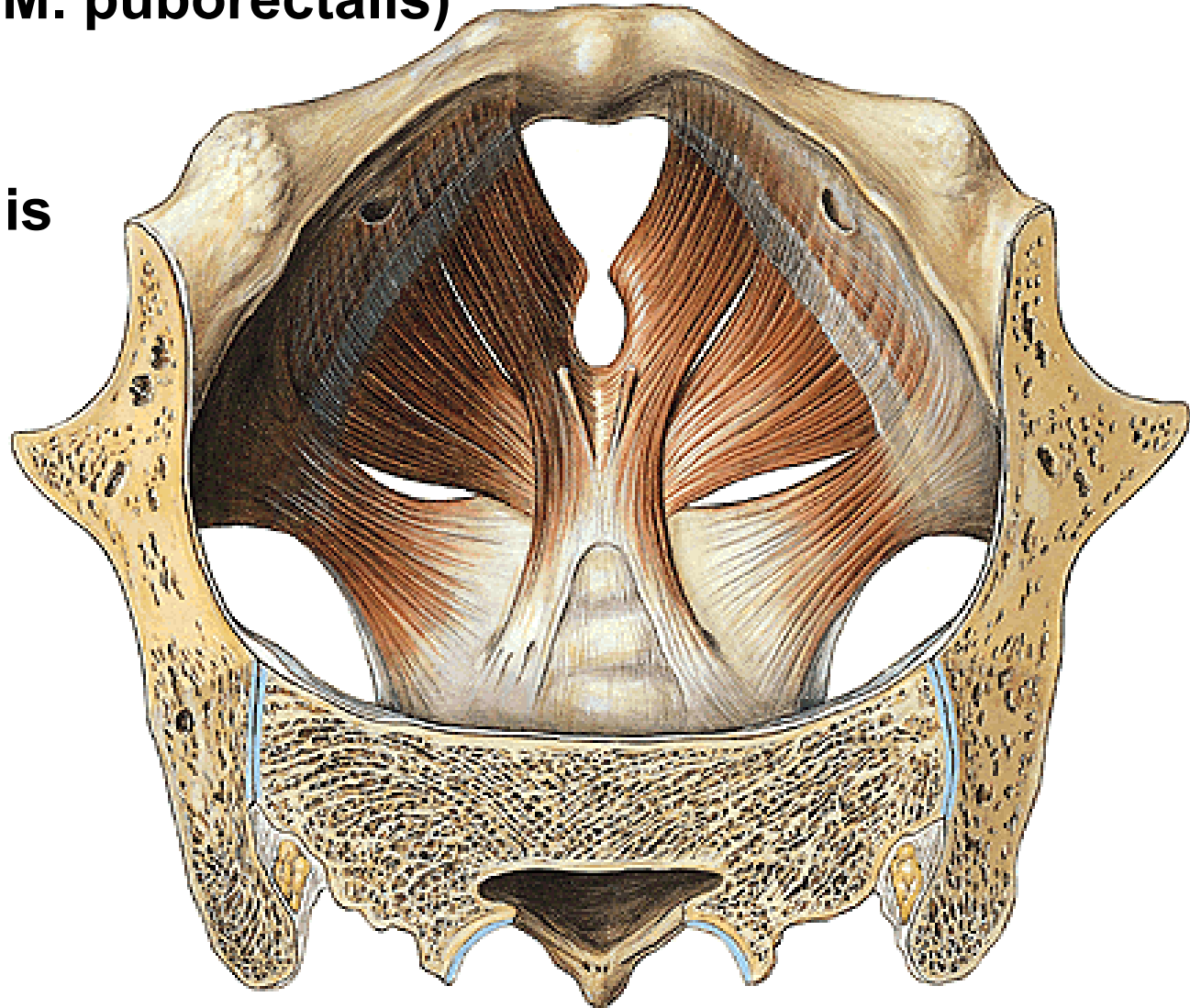

DIAPHRAGMA UROGENITALE

M. transversus perinei profundus – Centrum perineale

M. sphincter urethrae

Lig. transversum perinei

Glandulae bulbourethrales



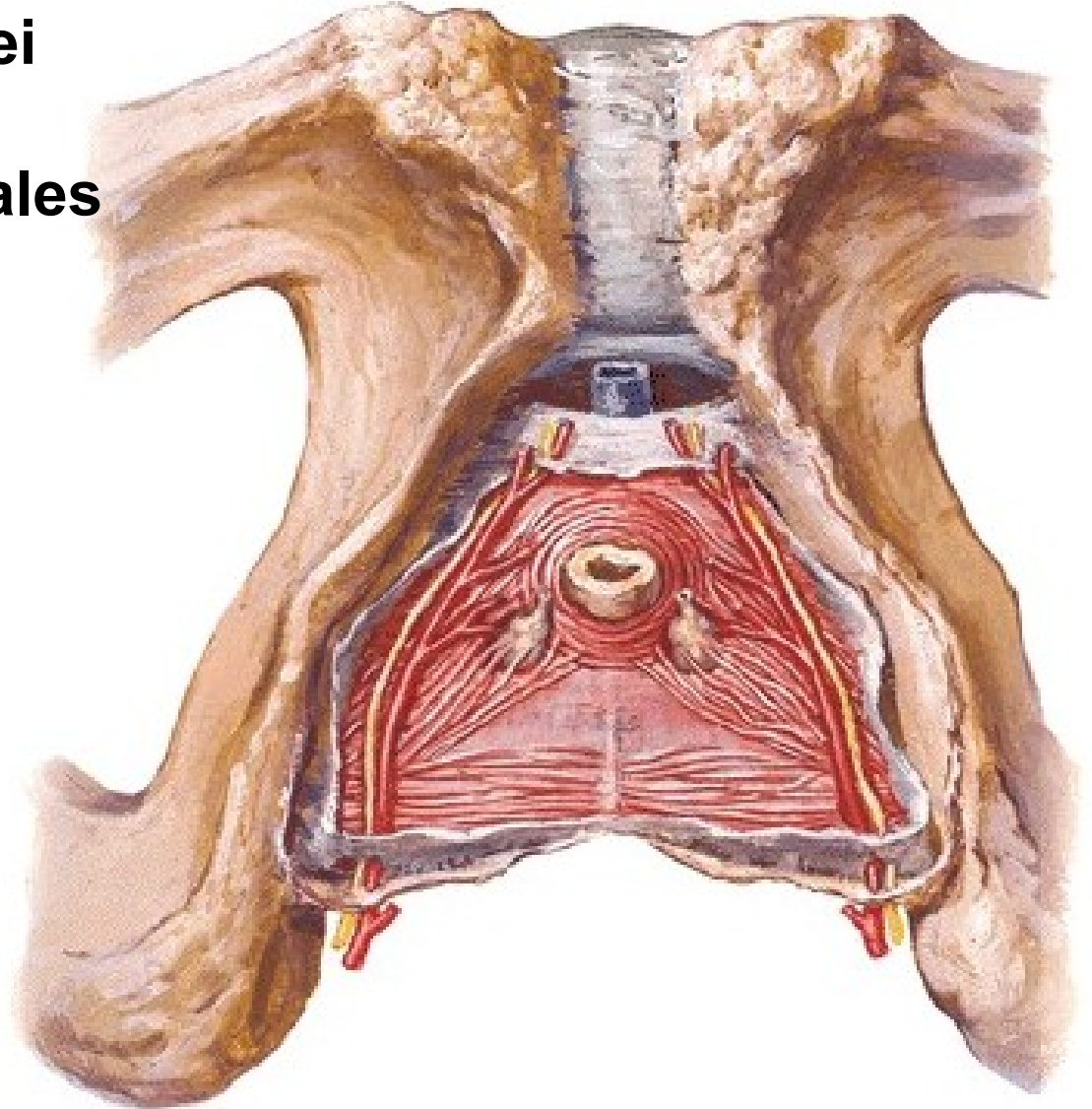

M. transversus perinei spf.

Fascia diaphragmatis urogenitalis inf.

V. dorsalis penis prof.



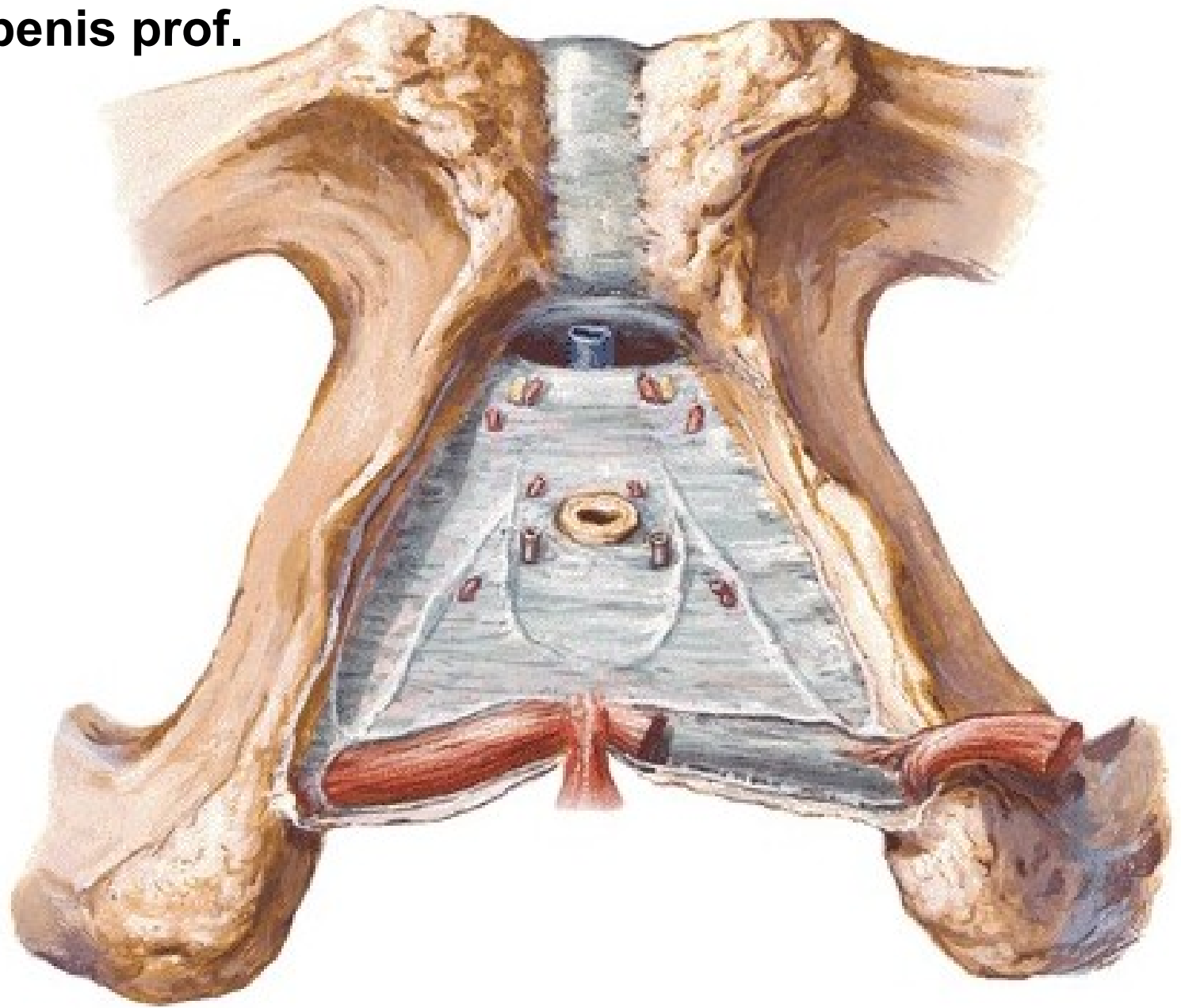

M. ischiocavernosus
M. bulbospongiosus
M. sphincter ani externus
Lig. anococcygeum



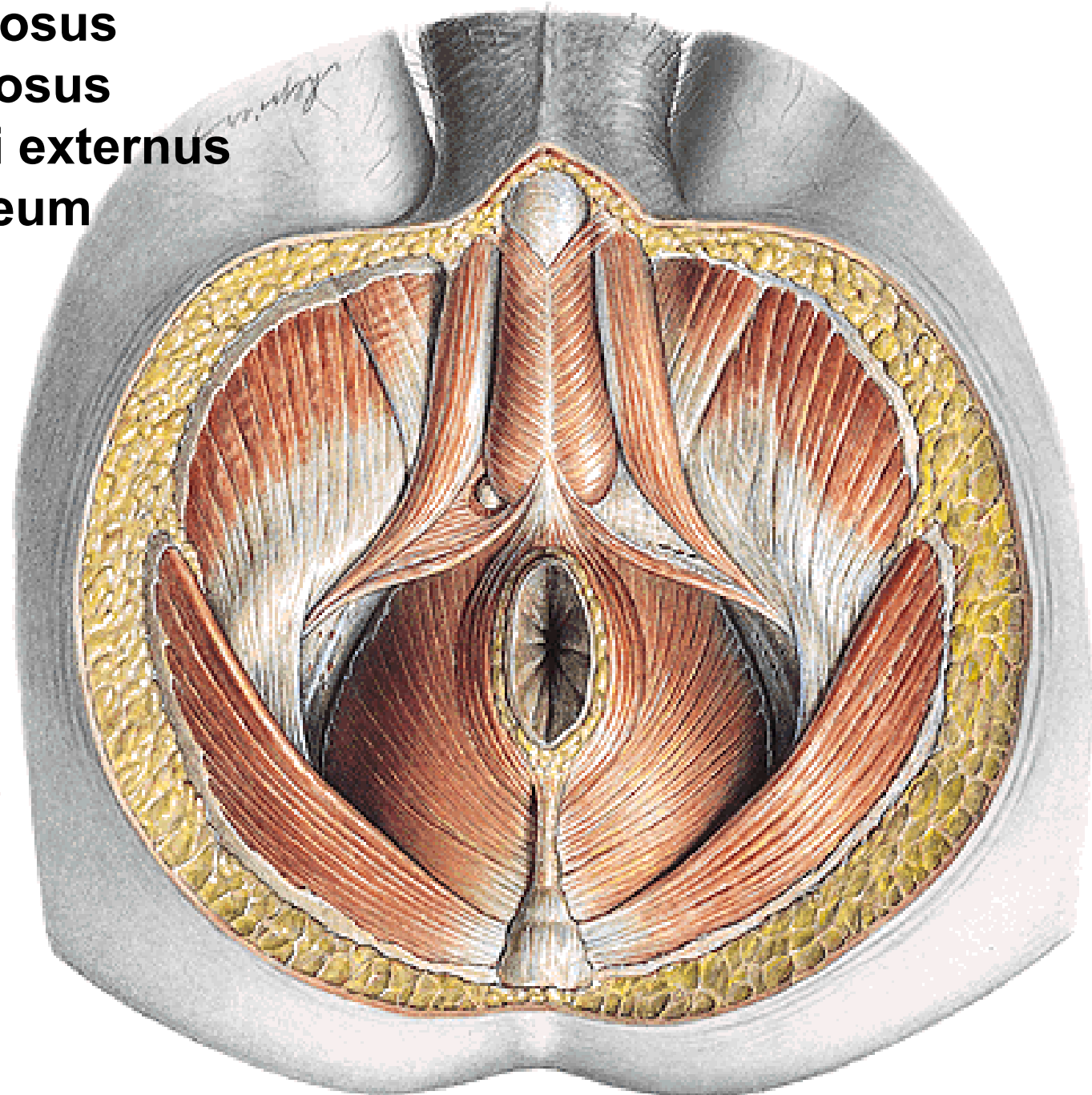

Fascia obturatoria
Canalis pudendalis
(Alcock)
Fascia diaphragmatis
pelvis sup.
Fascia diaphragmatis
pelvis inf.
Fossa ischiorectalis



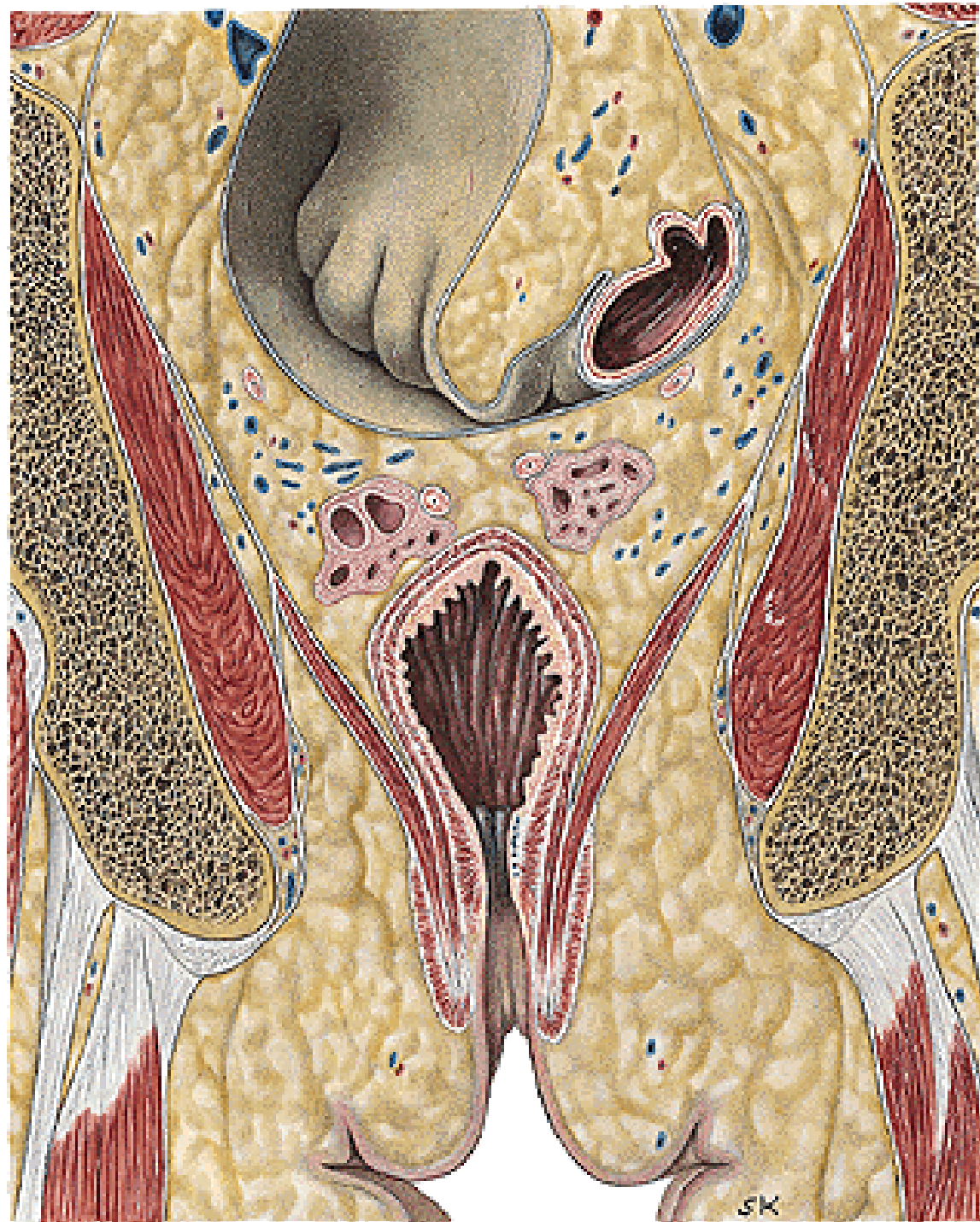

Fascia diaphragmatis urogenitalis sup. et inf.

Spatium perinei profundum

Fascia perinei spf.

Spatium perinei spf.

Recessus pubicus

**fossae ischio-
rectalis**

