

**RAMI VENTRALES
NERVORUM THORACICORUM
(T1 – T12)**

N. INTERCOSTALIS:

rr. musculares

r. collateralis

r. cutaneus lateralis

- r. anterior

- r. posterior

r. cutaneus anterior

- rr. mammarii mediales

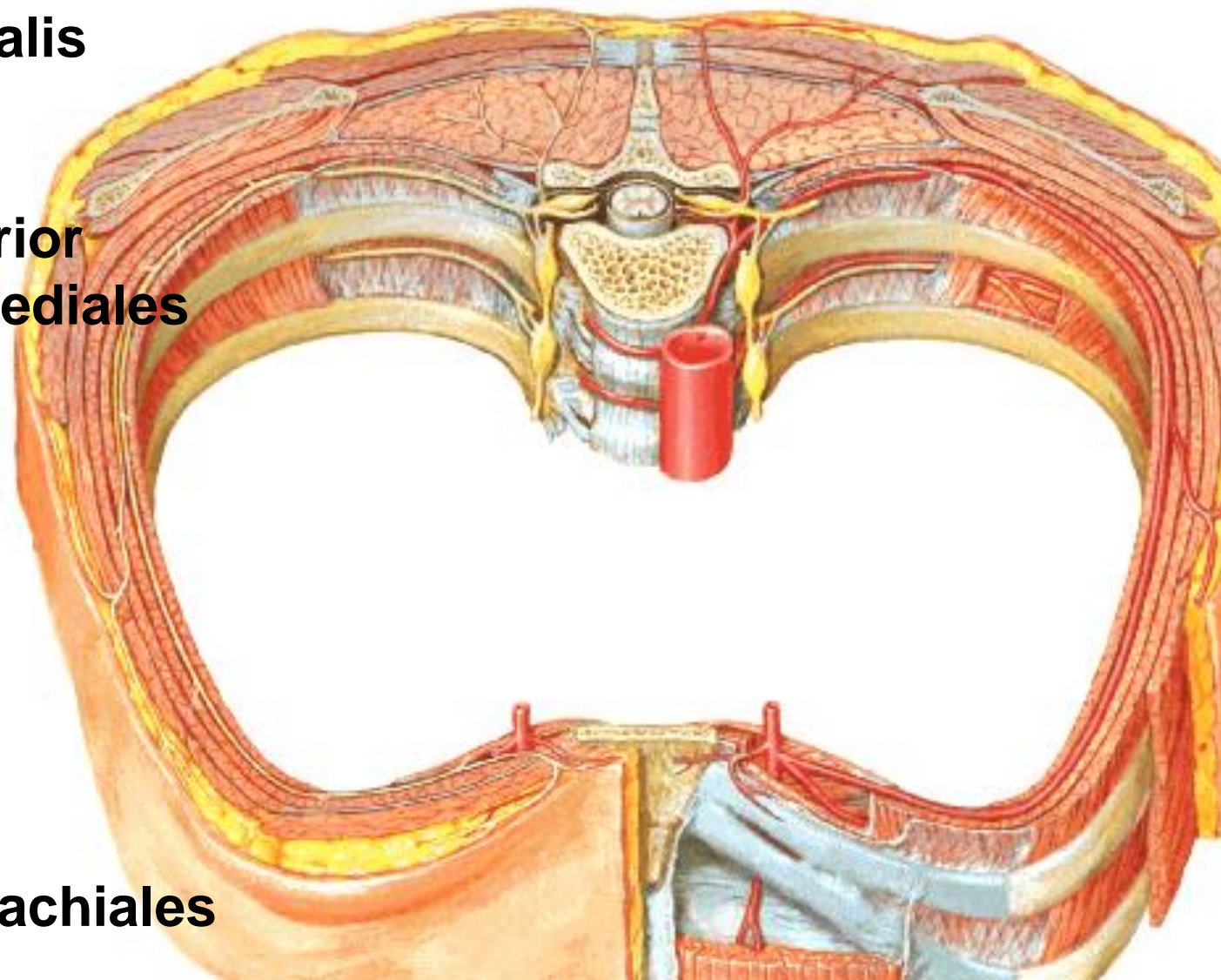

Nn. intercostobrachiales

Nn. intercostobrachiales
(n. cutaneus brachii med.)

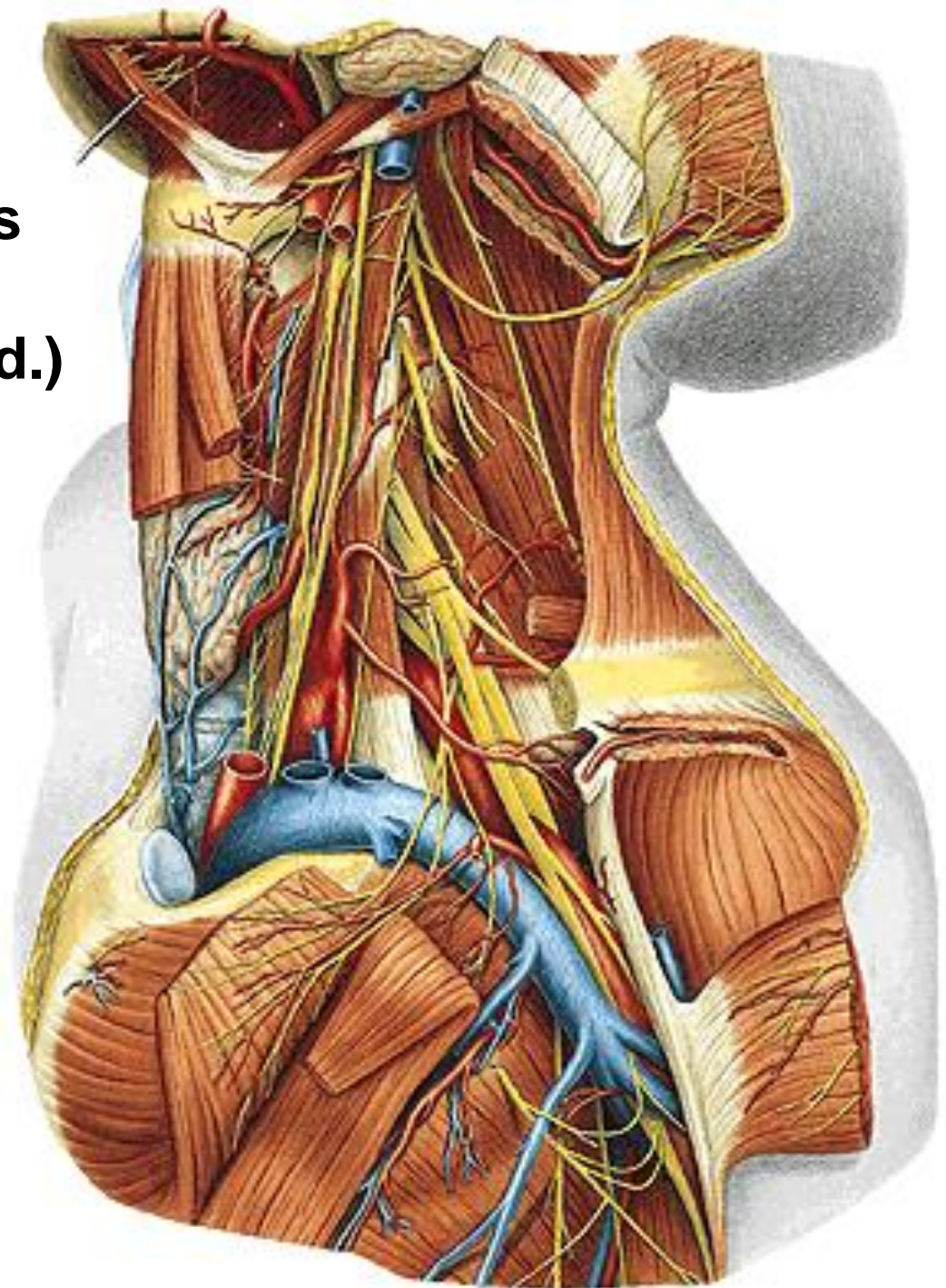

N. SUBCOSTALIS



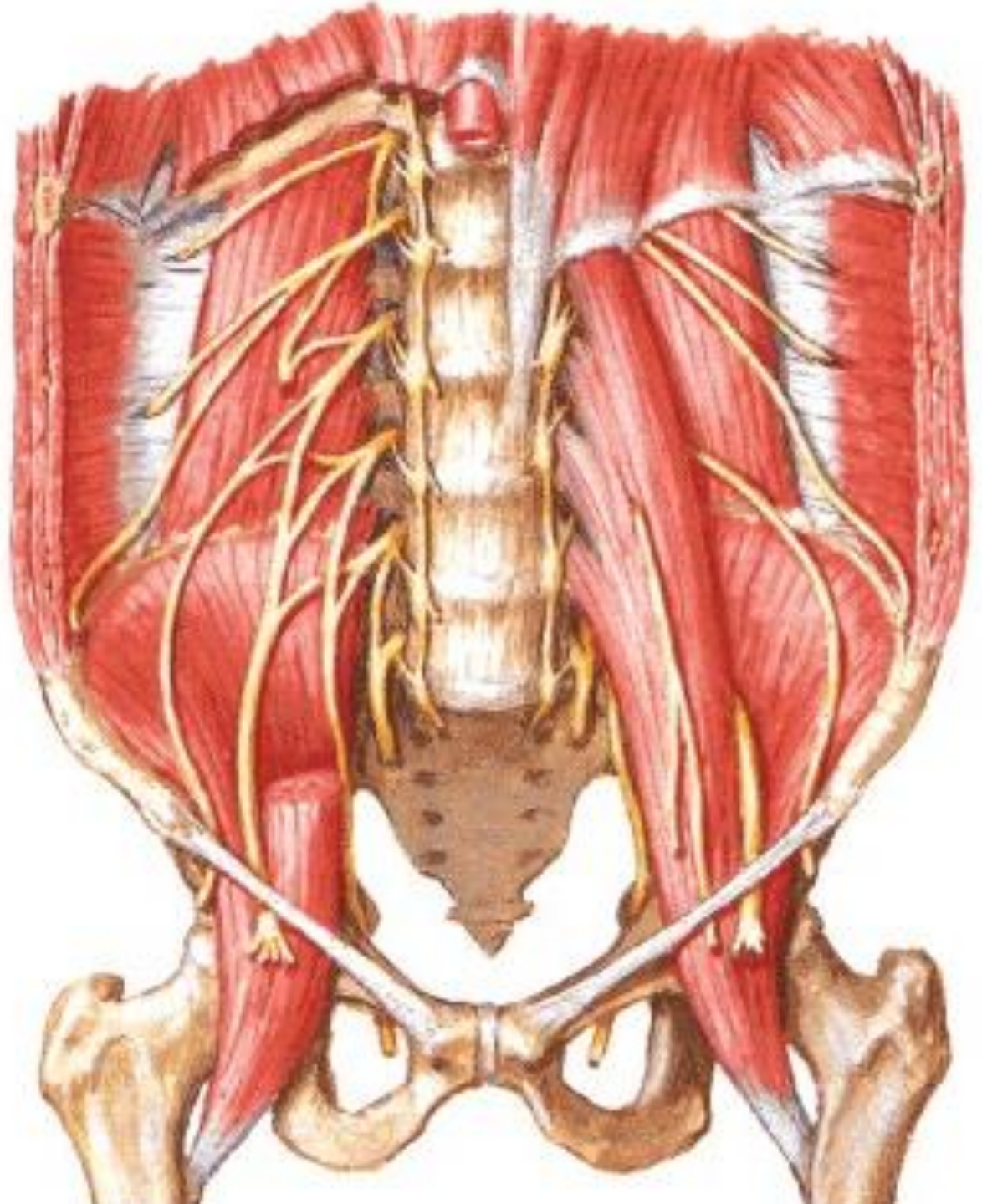

PLEXUS LUMBALIS (T12 – L4)

LUMBAR PLEXUS



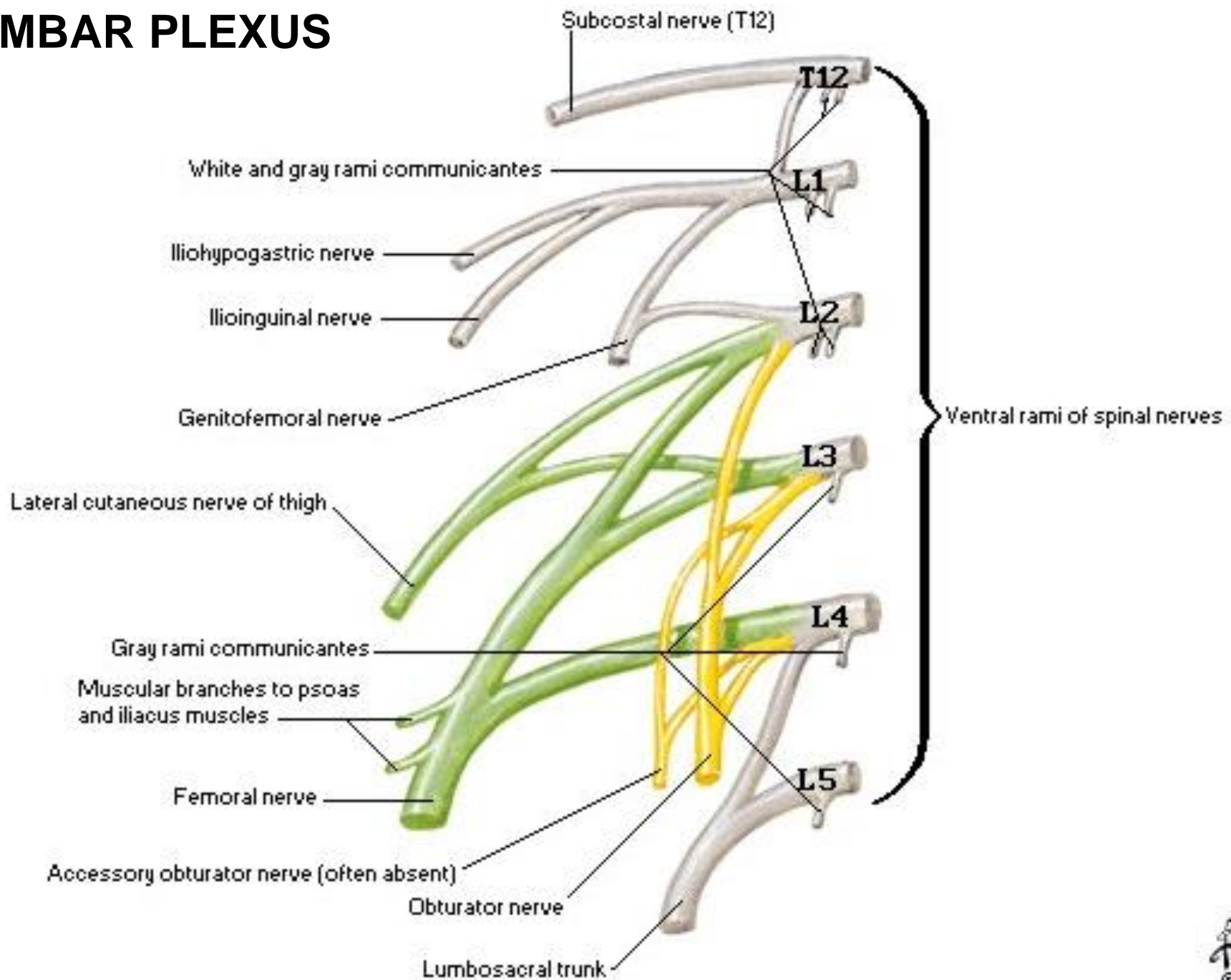

PLEXUS LUMBALIS

Rr. musculares

N. iliohypogastricus

N. ilioinguinalis

N. genitofemoralis

N. cutaneus femoris lateralis

N. femoralis

N. obturatorius

Truncus lumbosacralis

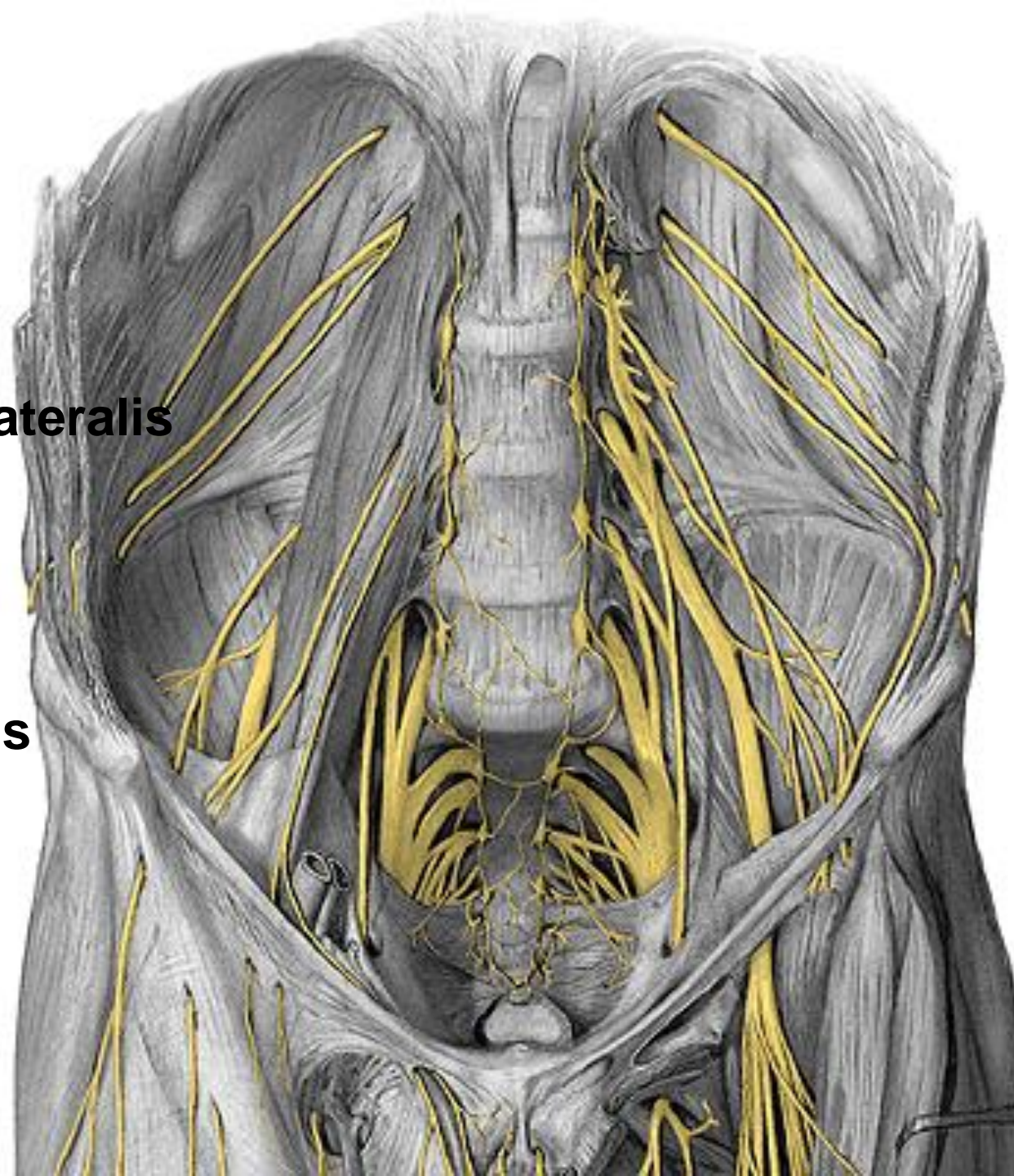

N. ILIOHYPOGASTRICUS (T12,L1)

- rr. musculares
- r. cutaneus lateralis
- r. cutaneus medialis

N. ILIOINGUINALIS (L1)

- rr. scrotales (labiales)





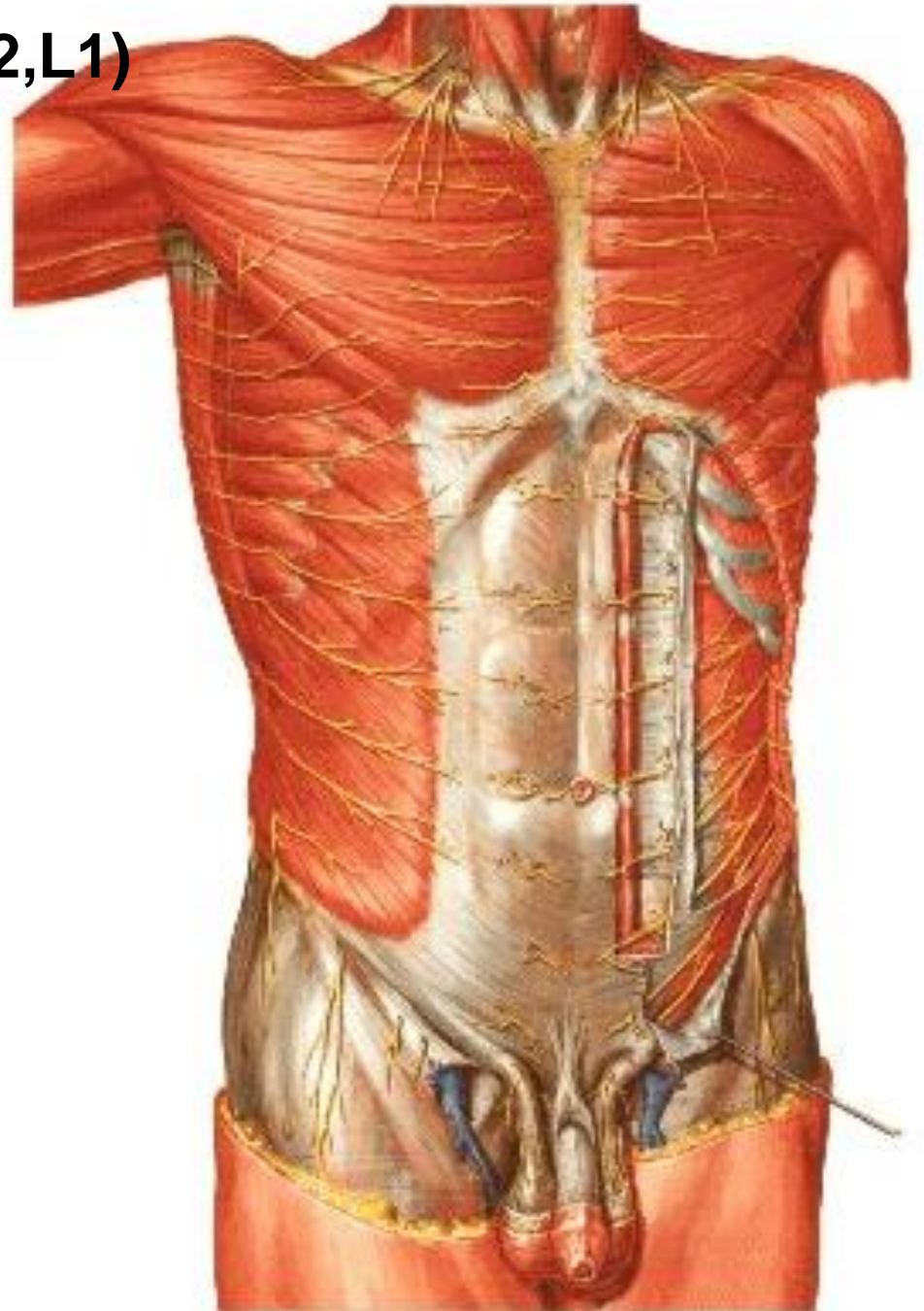

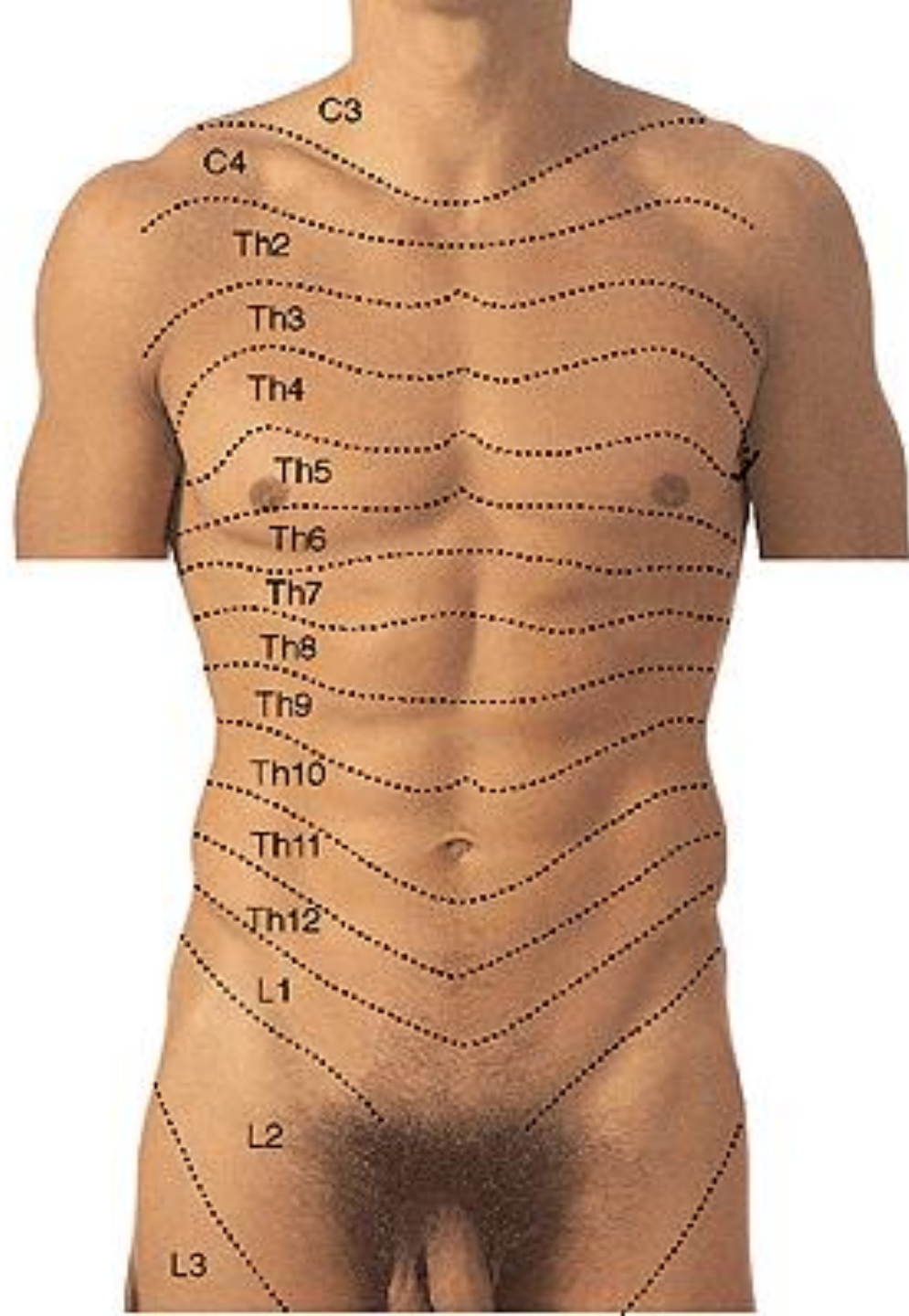

N. GENITOFEMORALIS (L1,L2)

- r. genitalis
- r. femoralis

N. CUTANEUS FEMORIS LATERALIS (L2,L3)

N. FEMORALIS

- rr. cutanei anteriores (L2-L4)



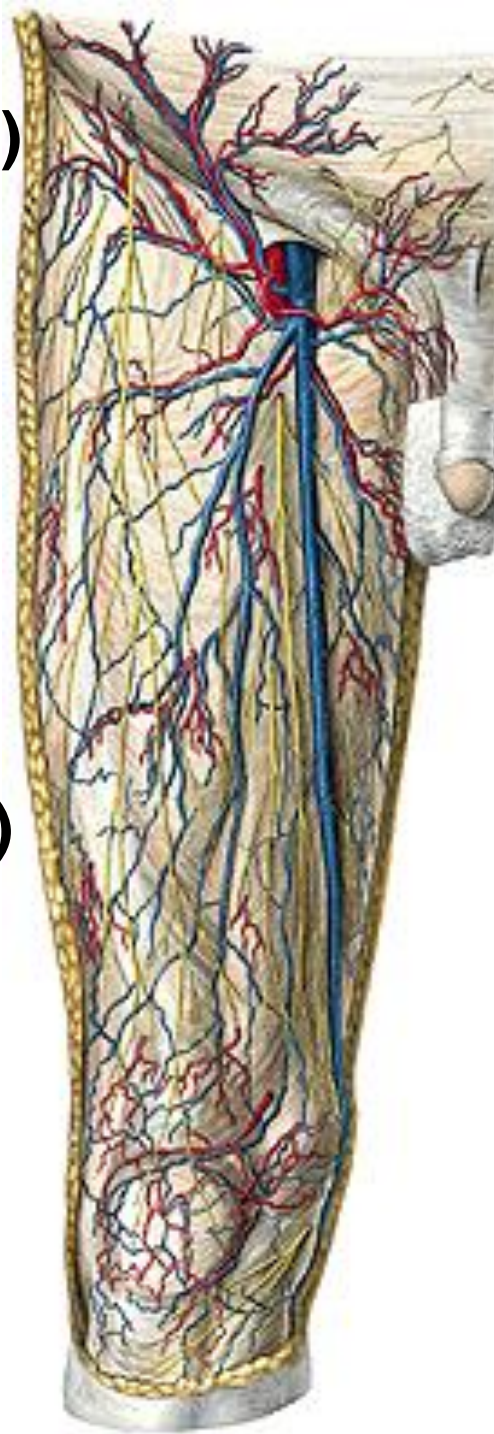

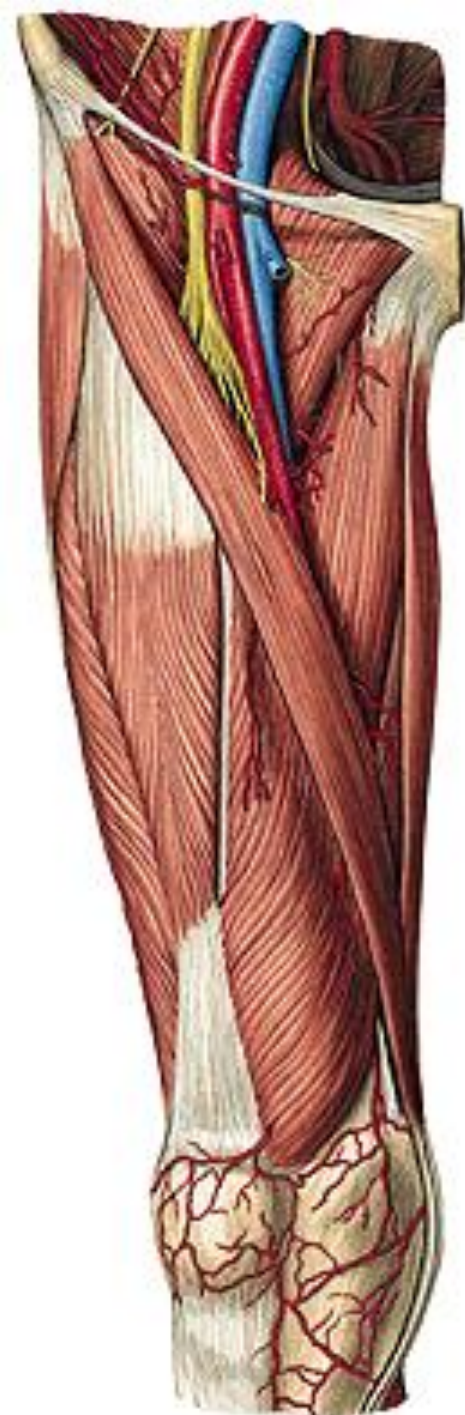

Lacuna vasorum

R. femoralis n. genitofemoralis



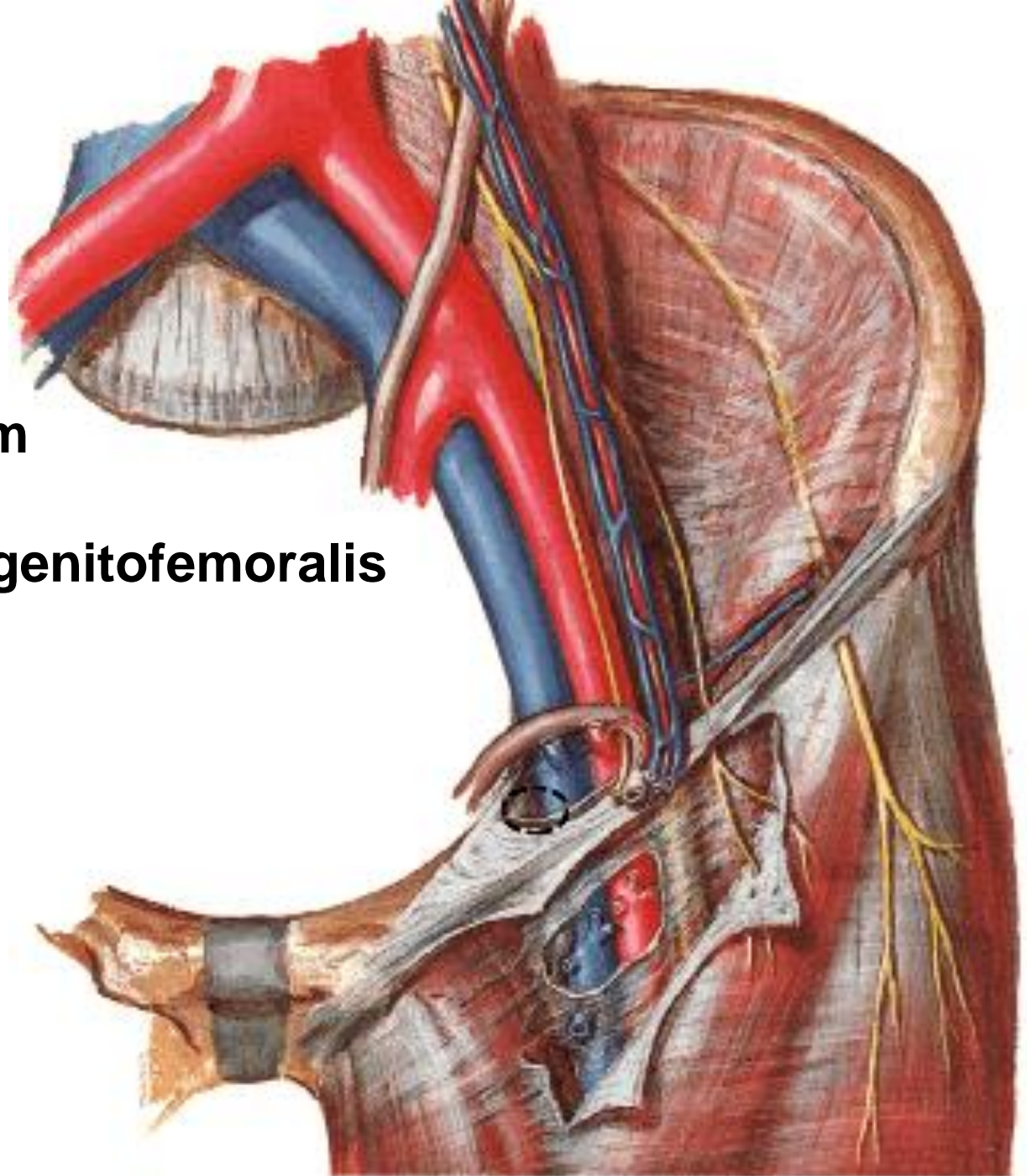

Lacuna musculorum

N. femoralis

N. cutaneus femoris lat.

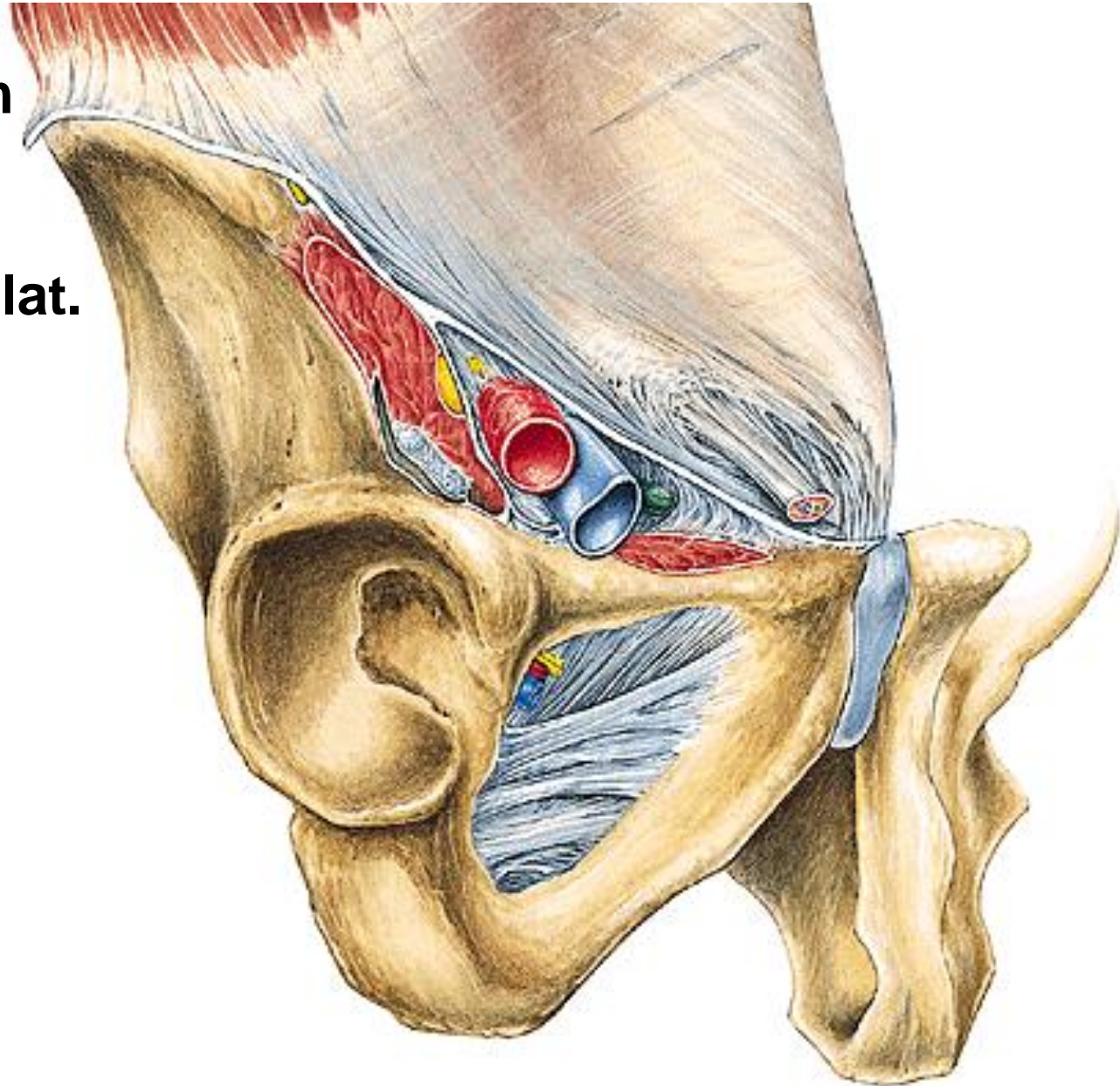

Canalis inguinalis

N. ilioinguinalis

R. genitalis n. genitofemoralis

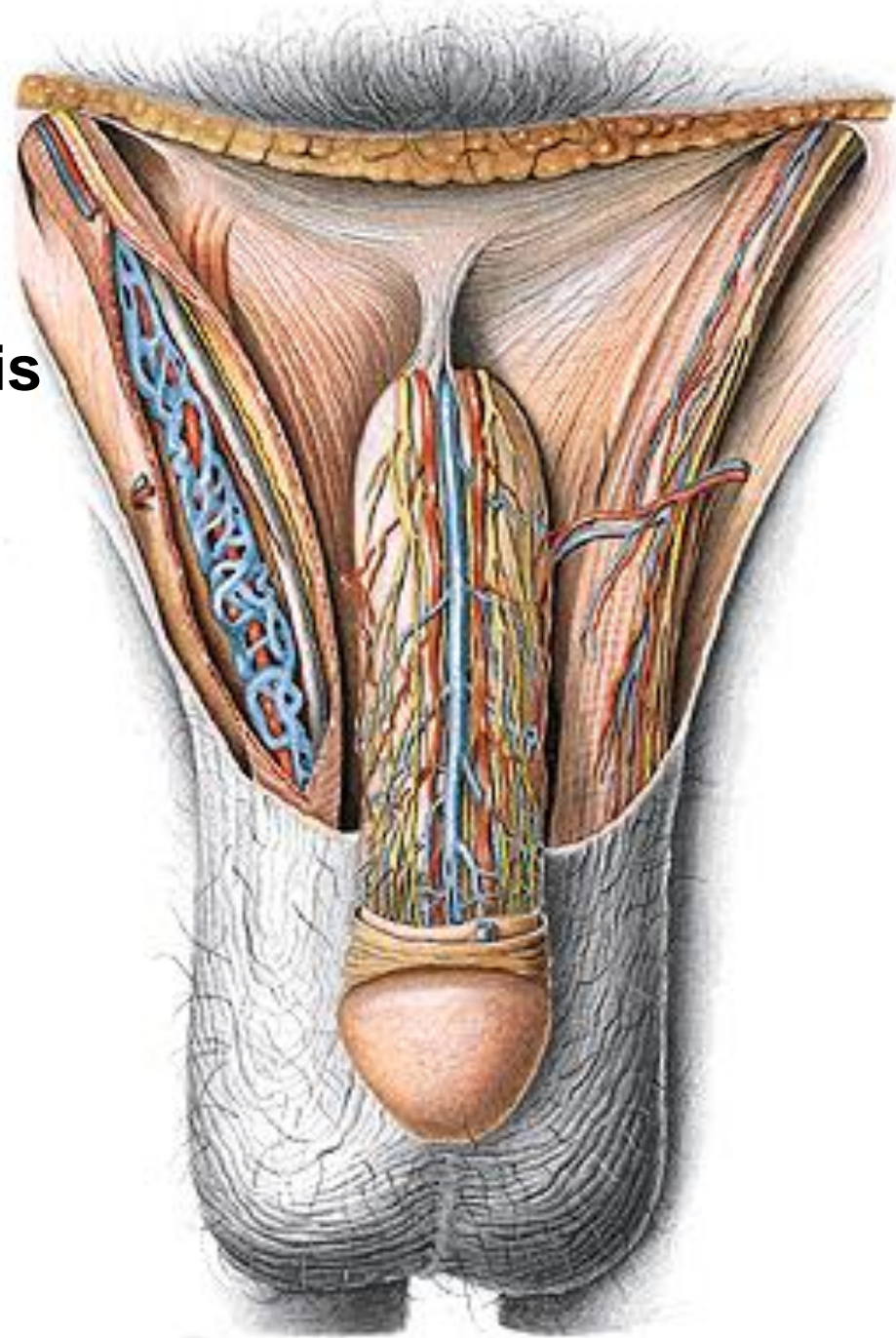

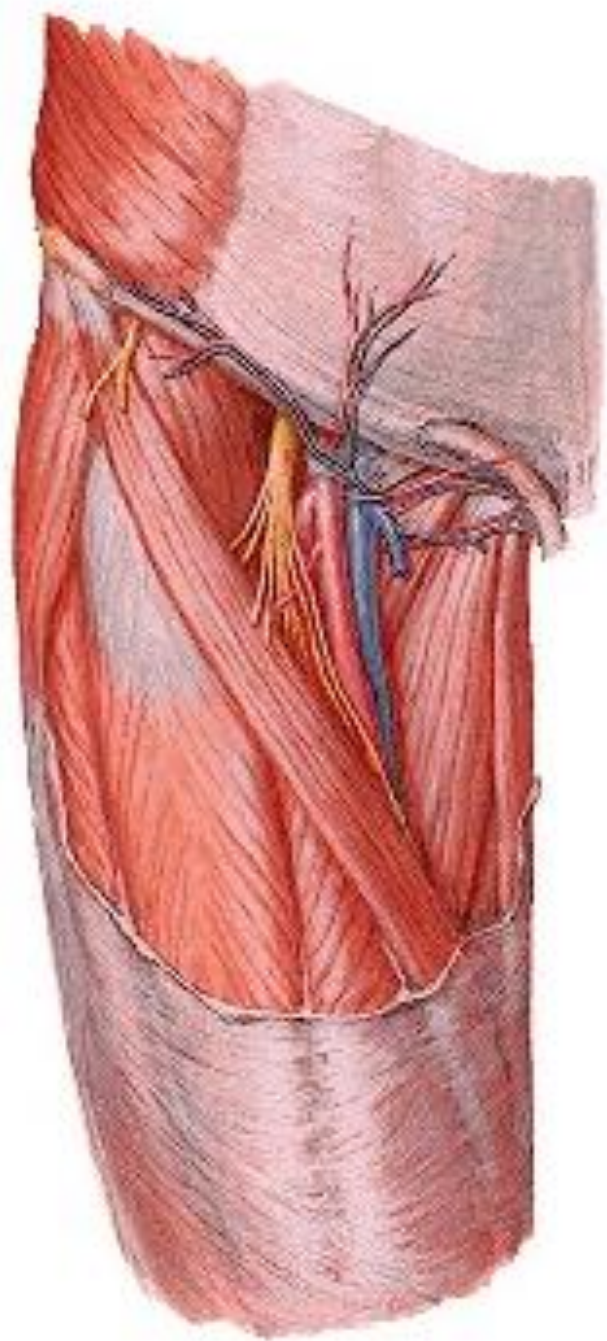

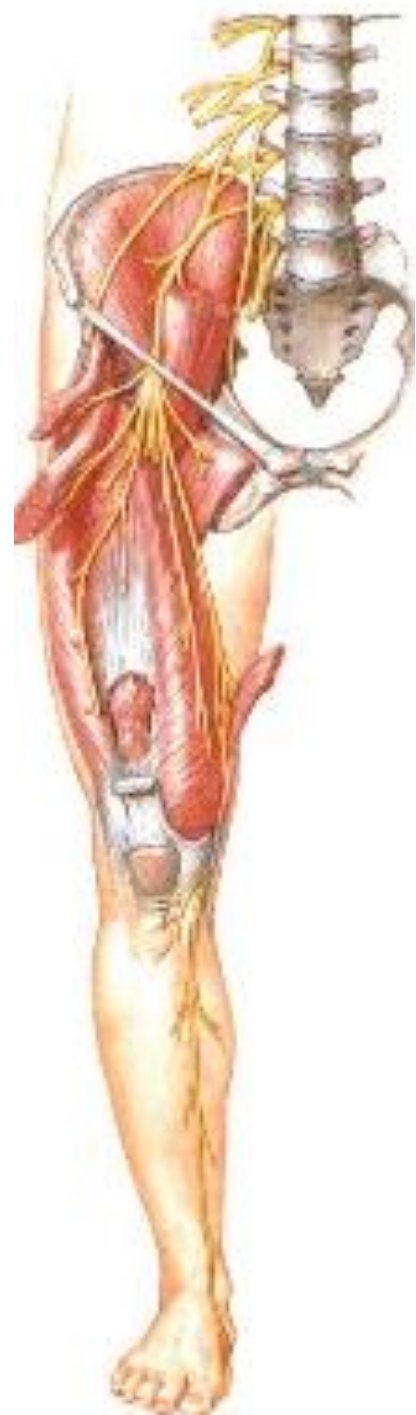

N. FEMORALIS

- rr. musculares
- n. saphenus





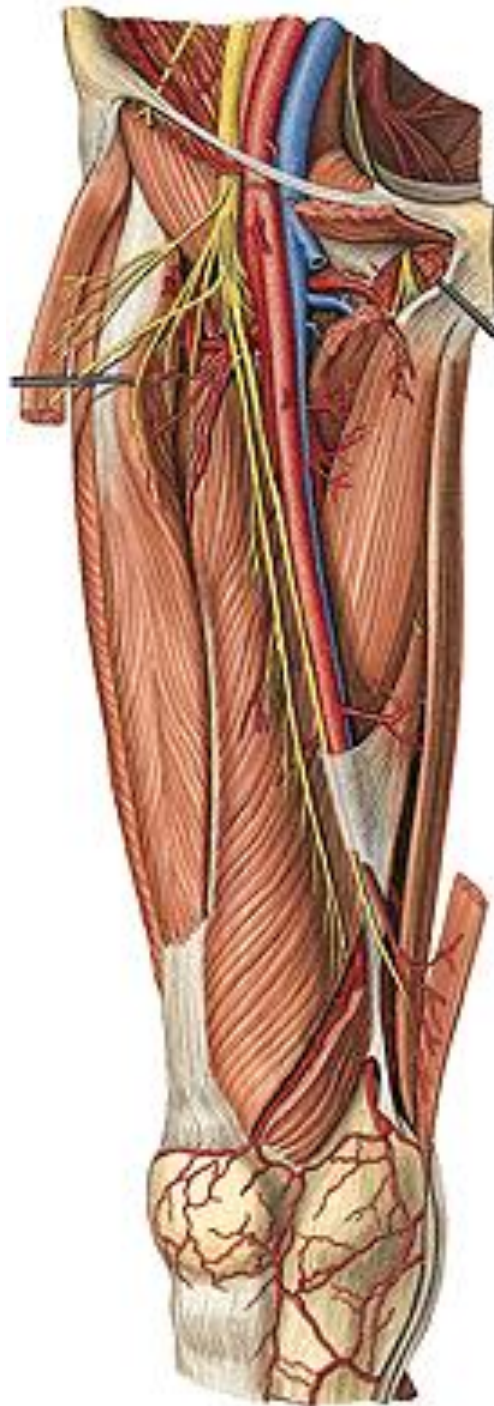

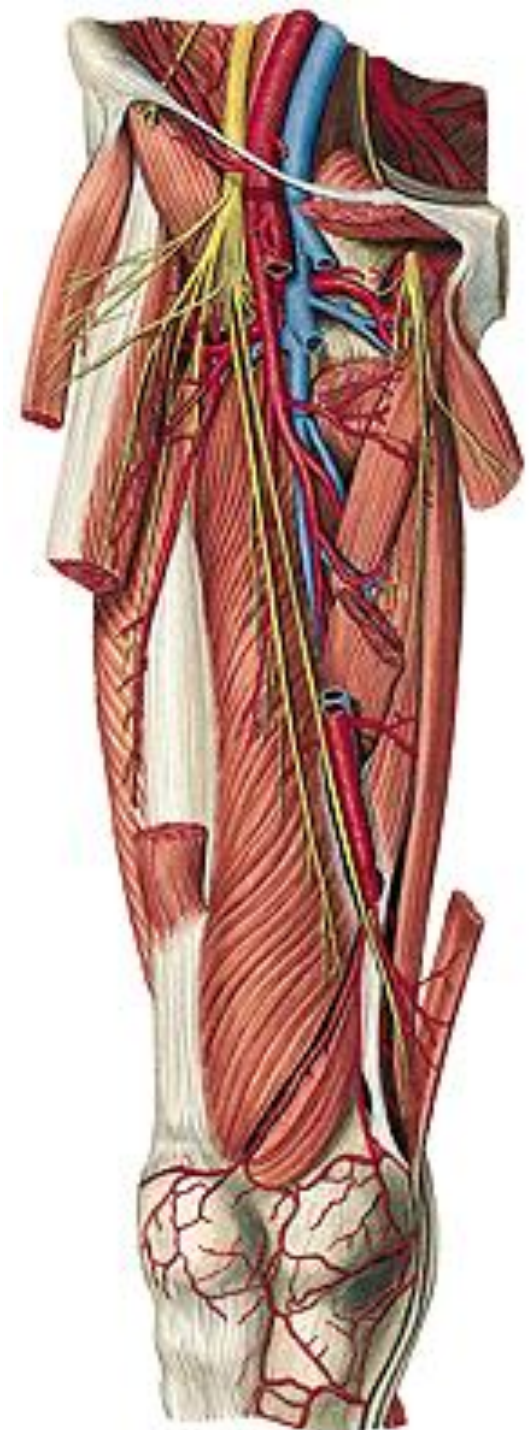

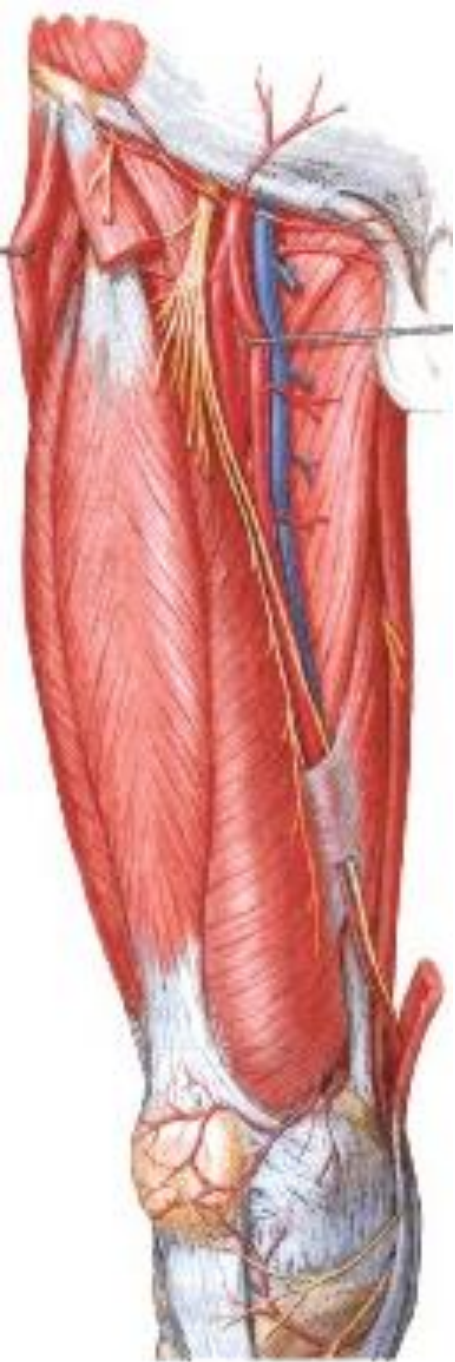

N. saphenus

- r. infrapatellaris
- rr. cutanei cruris mediales





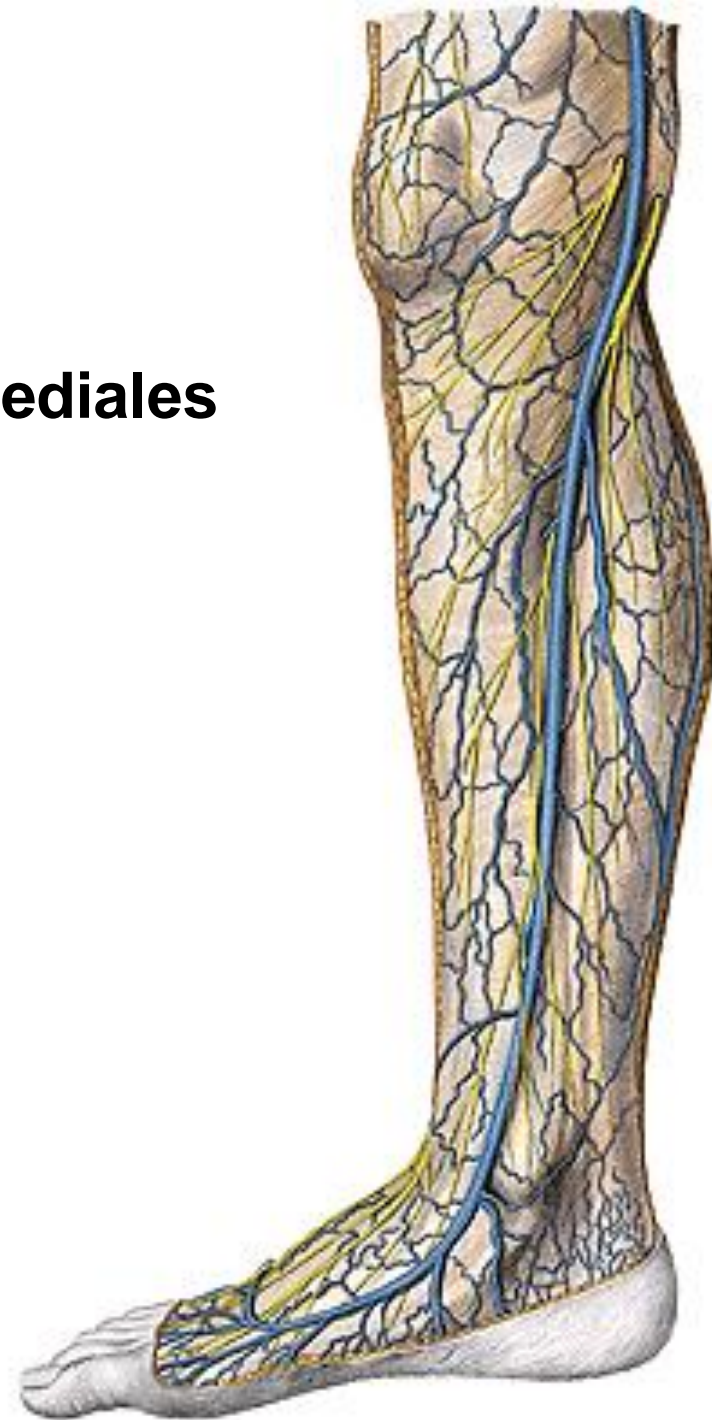

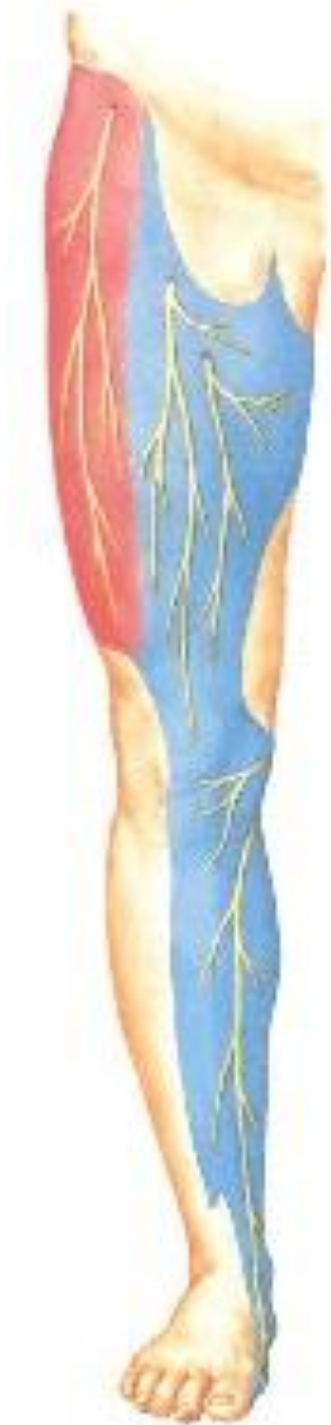

N. cutaneus femoris lat.
N. femoralis

N. OBTURATORIUS (L2-L4)

- r. anterior – r. cutaneus
- r. posterior – r. articularis

