Axial deformities of lower limb

Rozkydal Z.

Causes

Congenital
Fractures
infections
Neurological diseases
Endocrine diseases
Metabolic diseases
Osteopathies



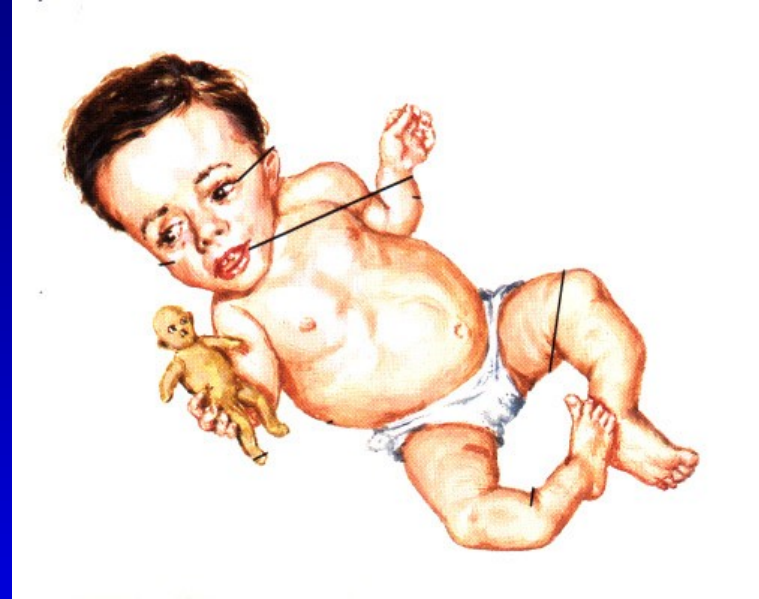

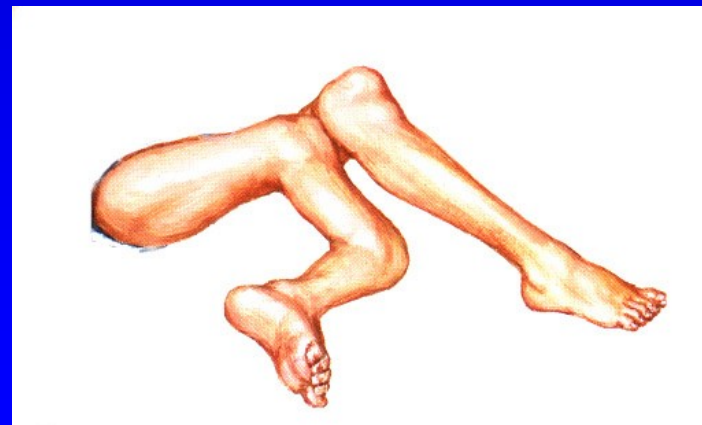

Basic items

Valgus - distal part goes laterally

Varus - distal part goes medially

Recurvation - bowing dorsally

Antecurvation - bowing anteriorly

Mikulicz line



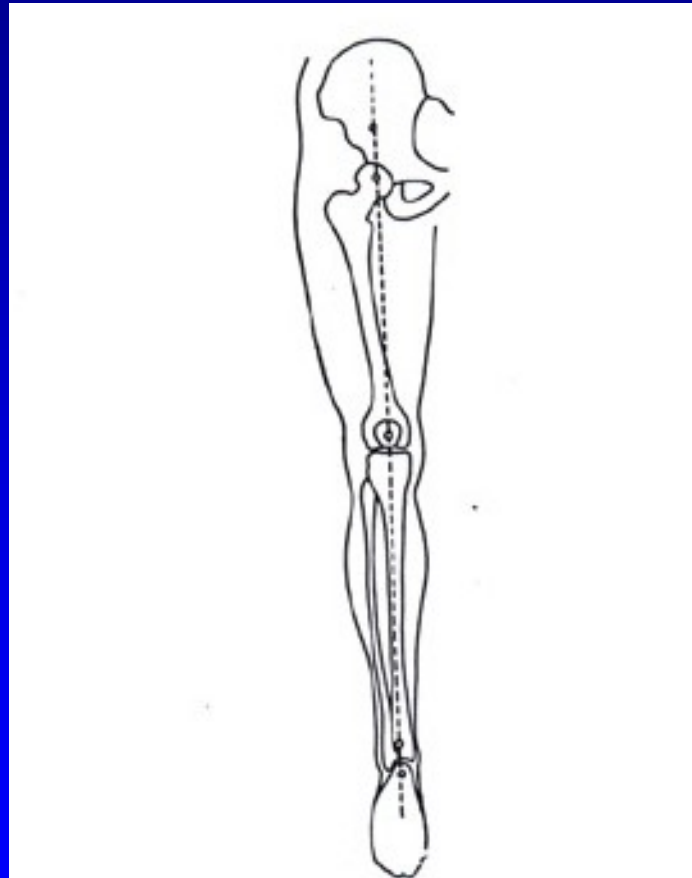

Chondroepiphysis of proximal femur



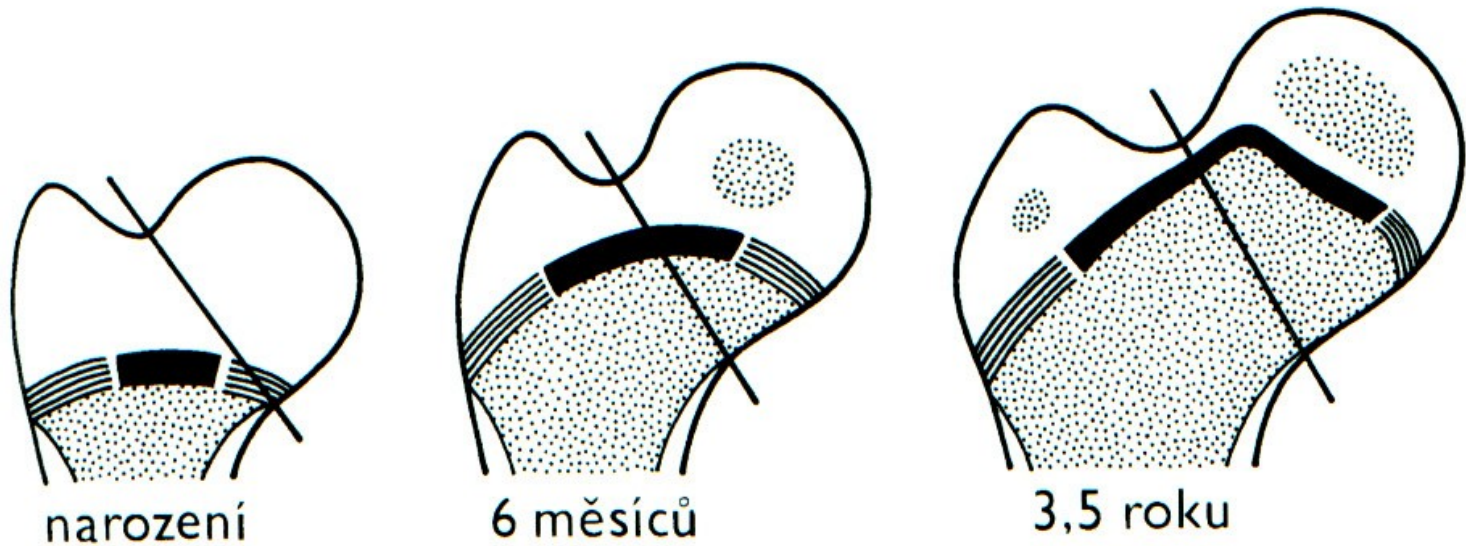

Changes of CCD angle



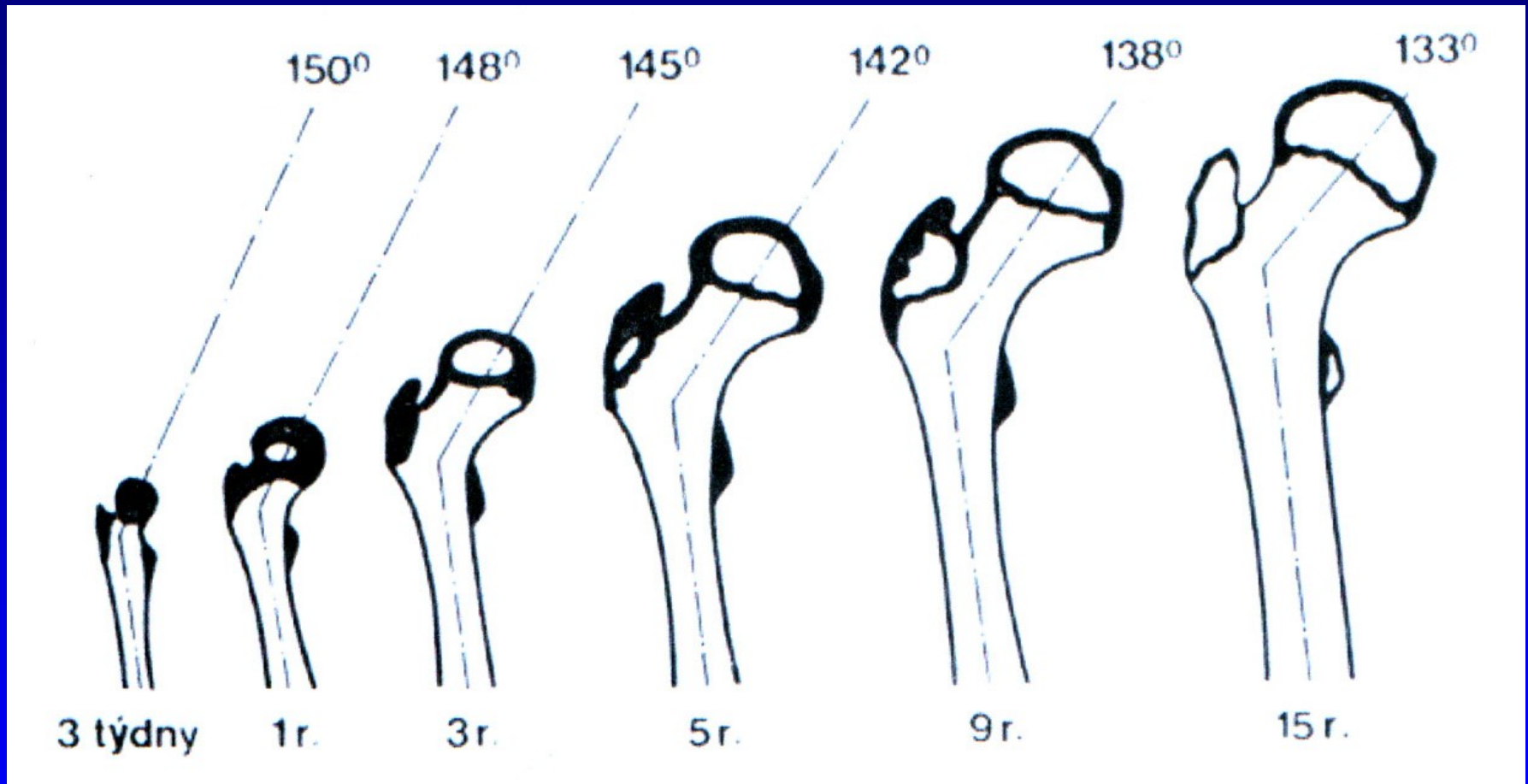

Change of anteversion of the femur: birth 40
puberty 10-15
adult 11

Coxa valga

- Coxa valga
- Coxa valga subluxans
- Coxa valga anteverta
- Coxa valga in crebral palsy



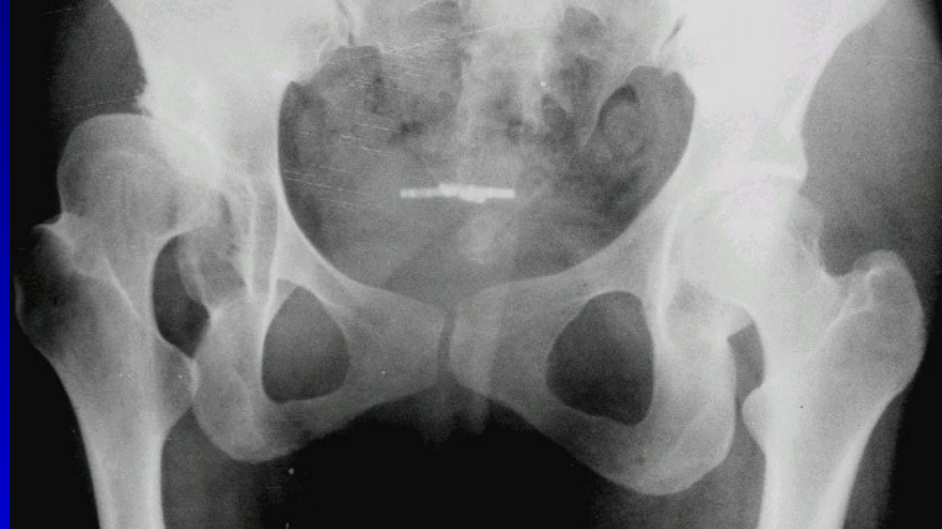

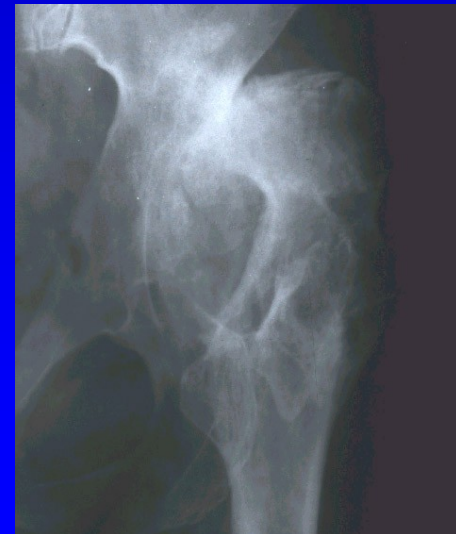

Pauwels osteotomy



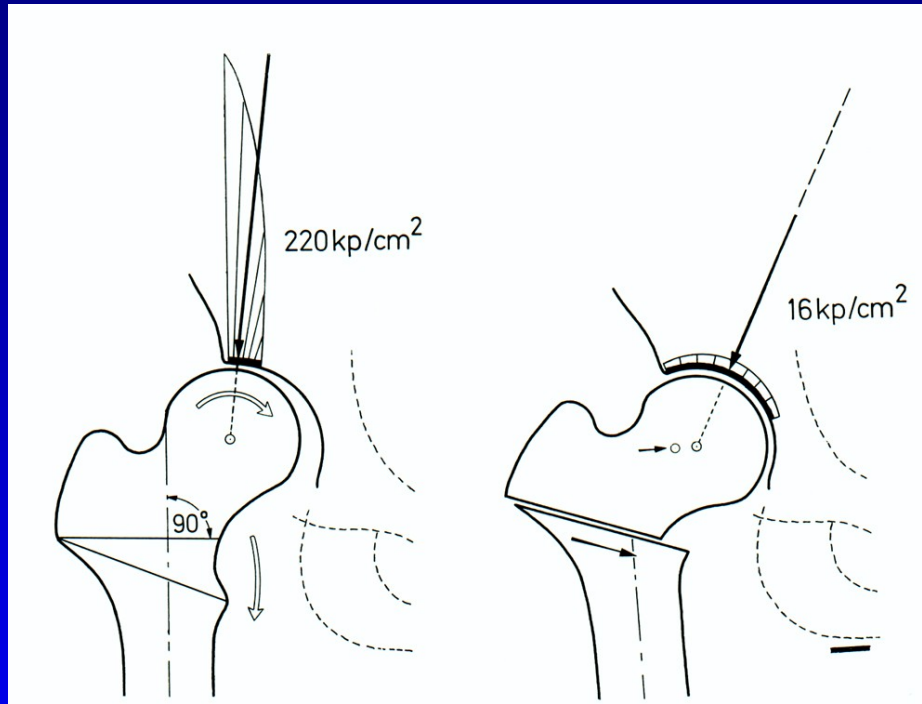

Varus osteotomy

Coxa vara

- Coxa vara congenita
- Coxa vara adolescentium
- Coxa vara posttraumatica
- Coxa vara after infection
- Coxa vara in osteopathy

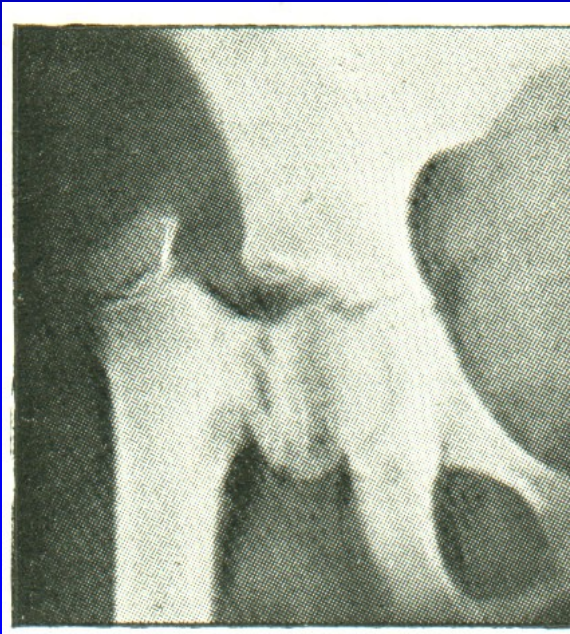

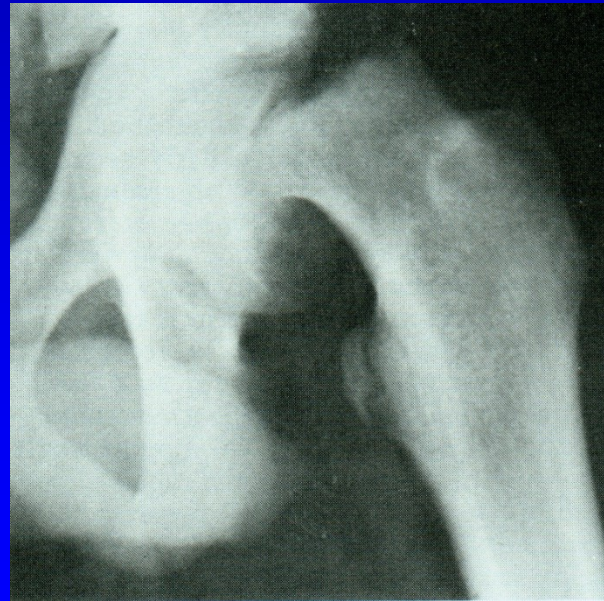

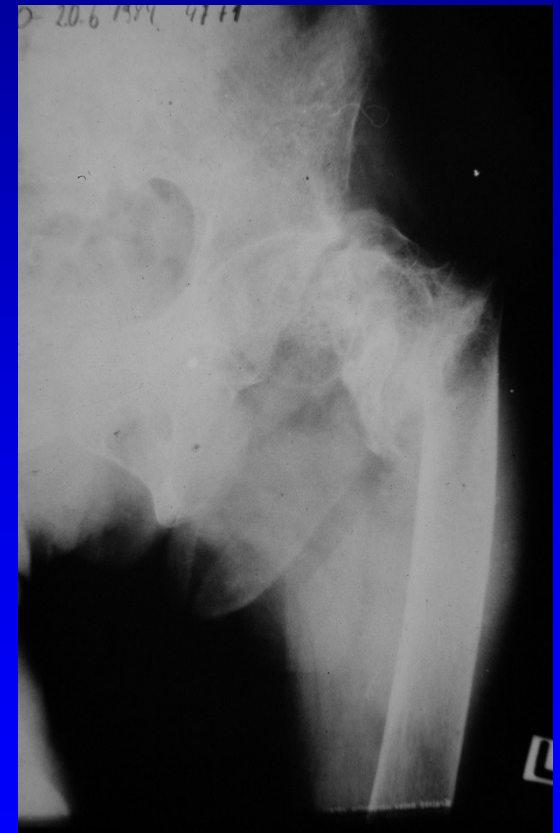

Pauwels osteotomy



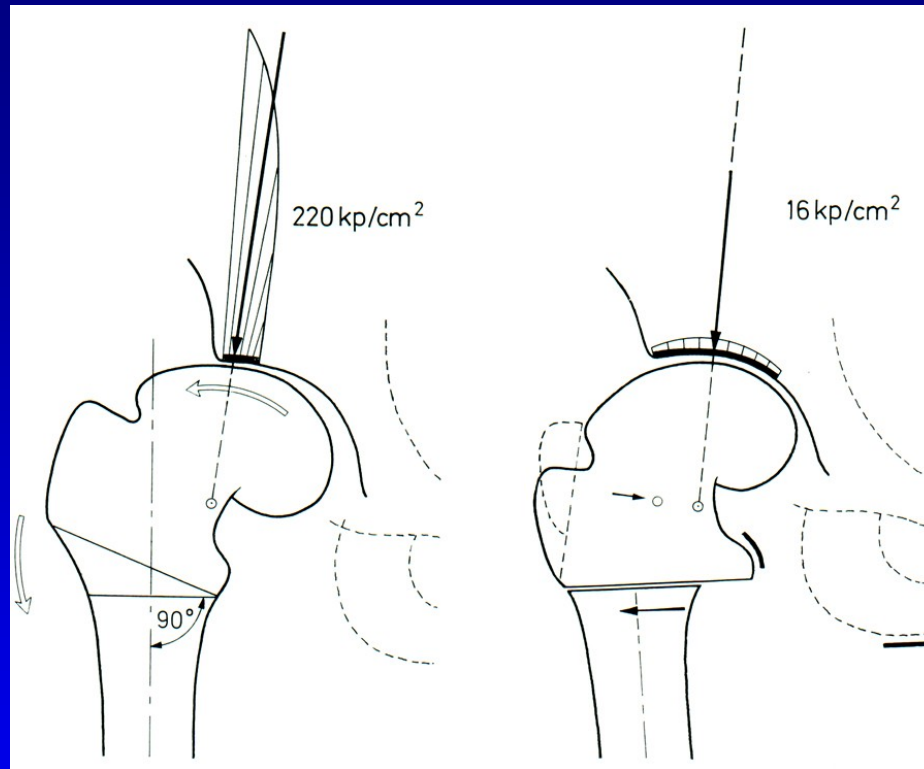

Valgus osteotomy

Anteversión



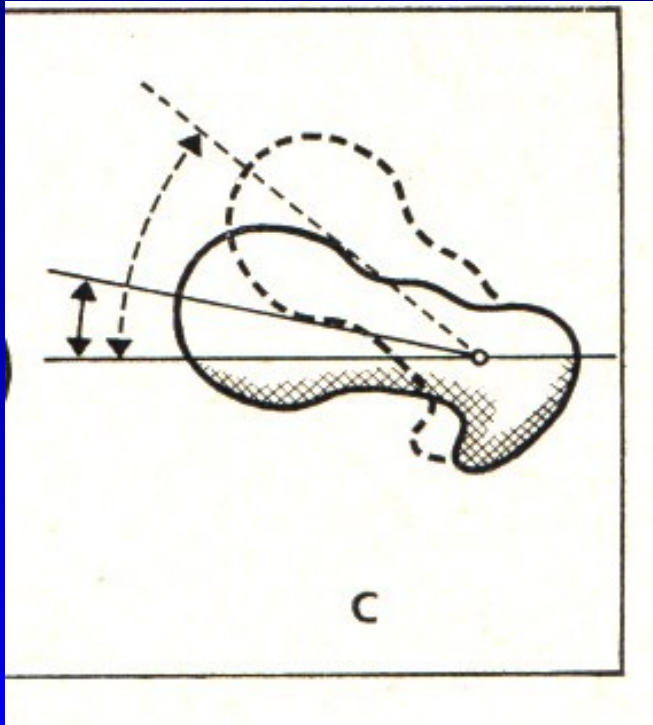

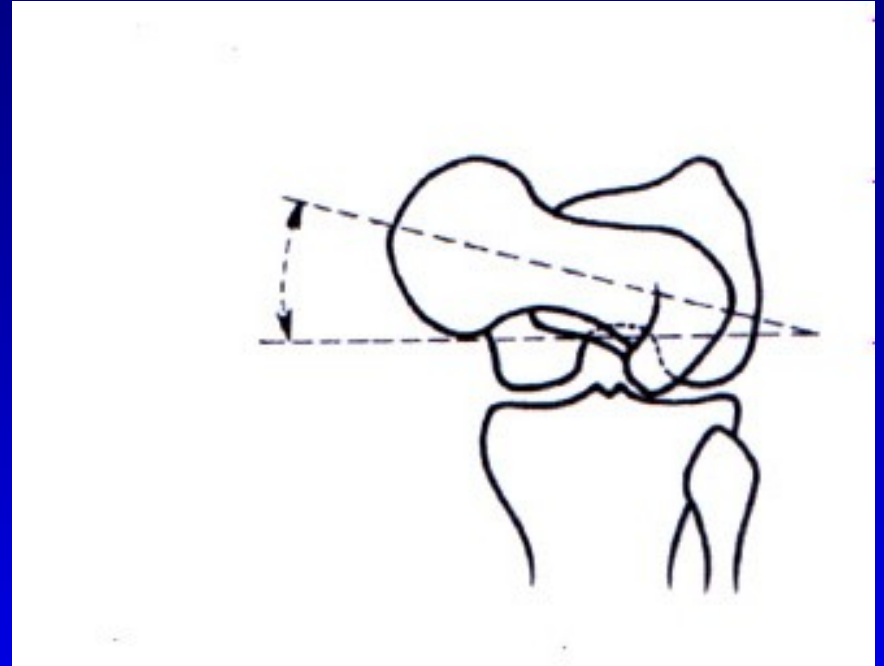

Deformity in femur

Varus

Valgus

Antecurvation

Recurvation



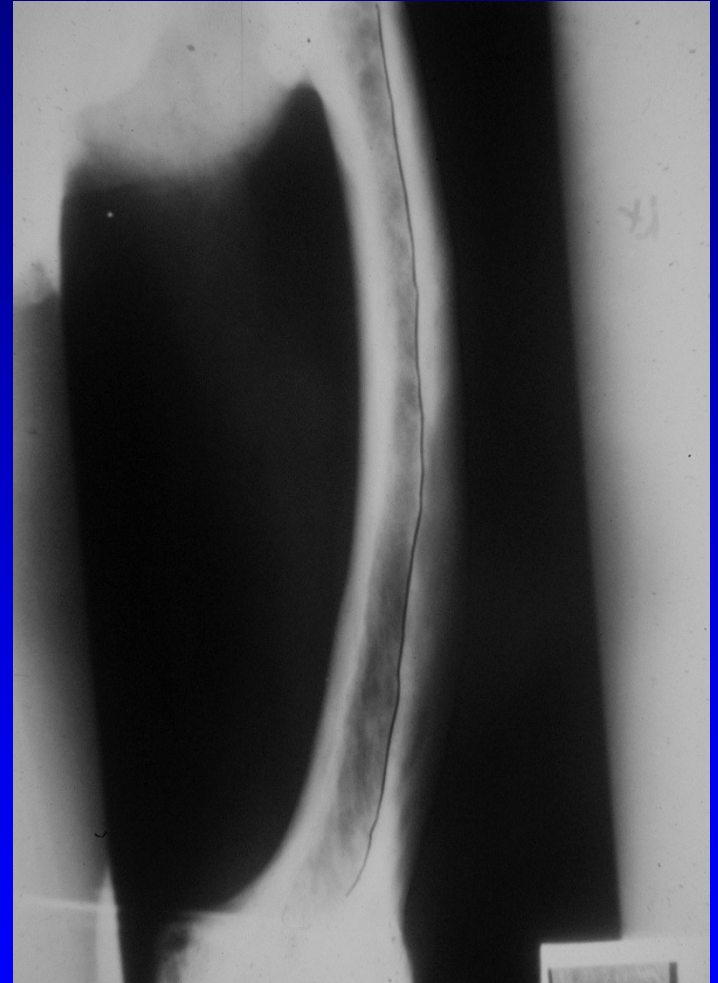

Paget disease

The knee



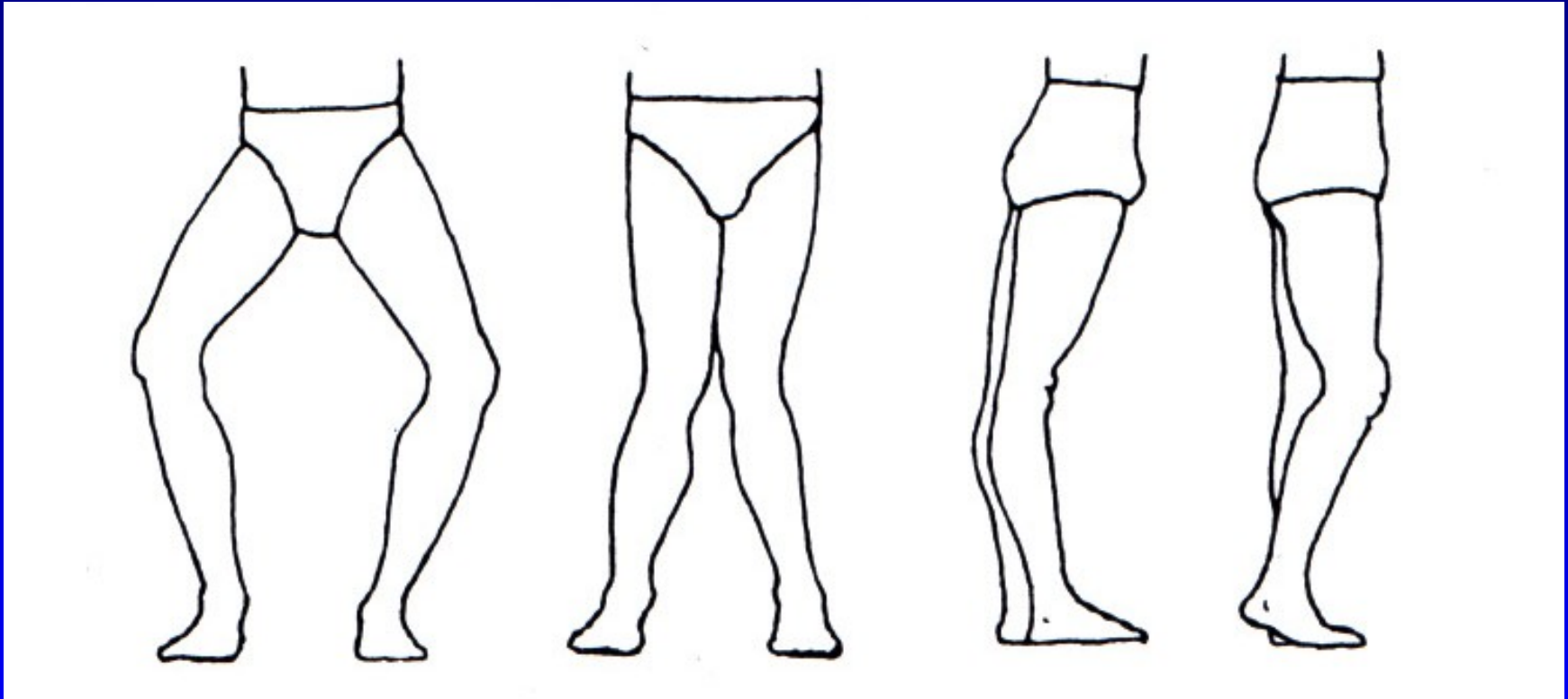

Genu varum

genu valgum

genu recurvatum

genu flectum

Tibia vara Blount



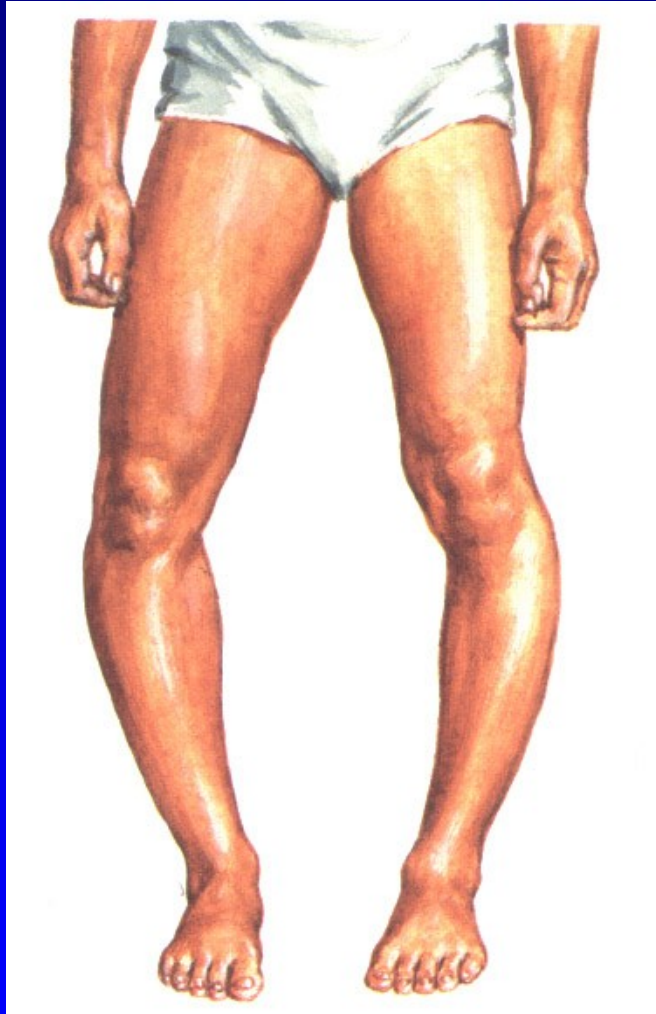

Genu recurvatum congenitum



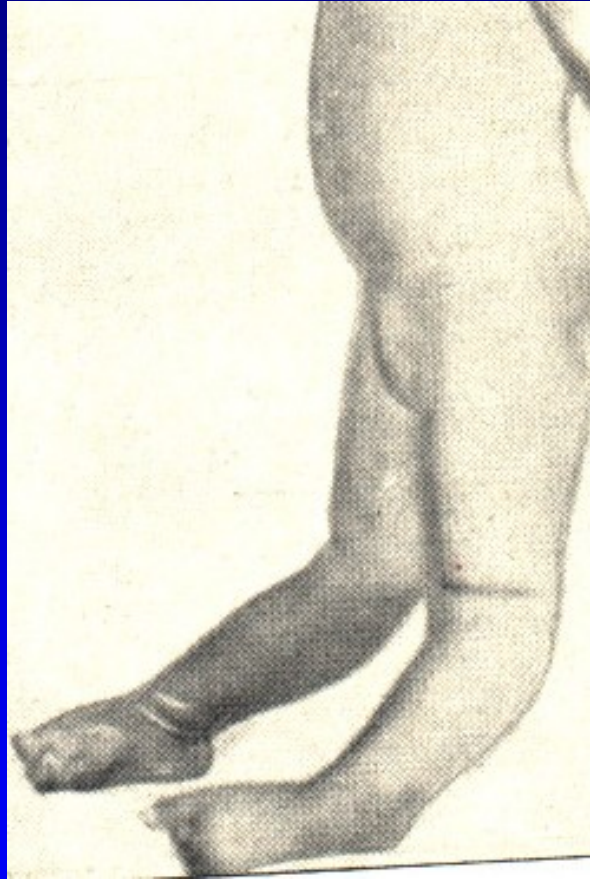

Osteoarthritis of the knee

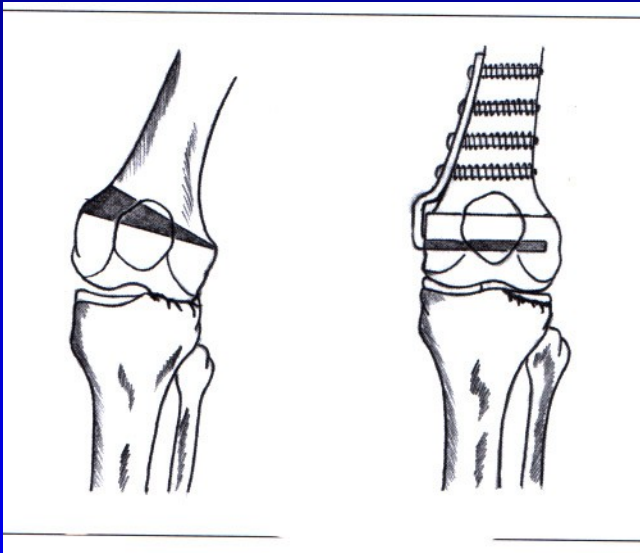

Obr. Genu valgum
Varus osteotomy



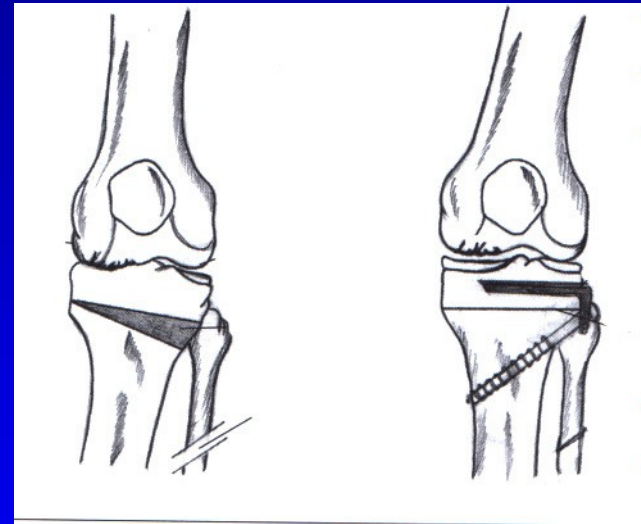

Obr. Genu varum
Valgus osteotomy

Coventry valgus osteotomy



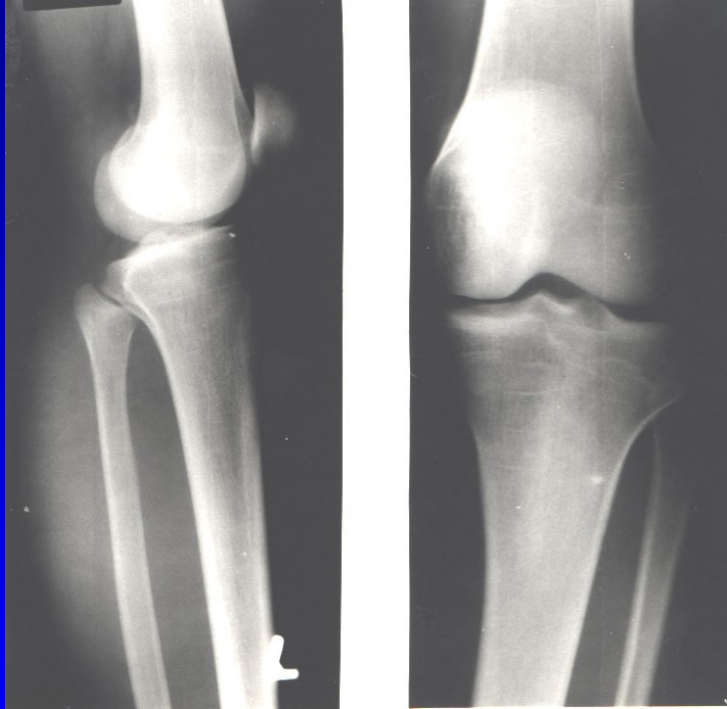

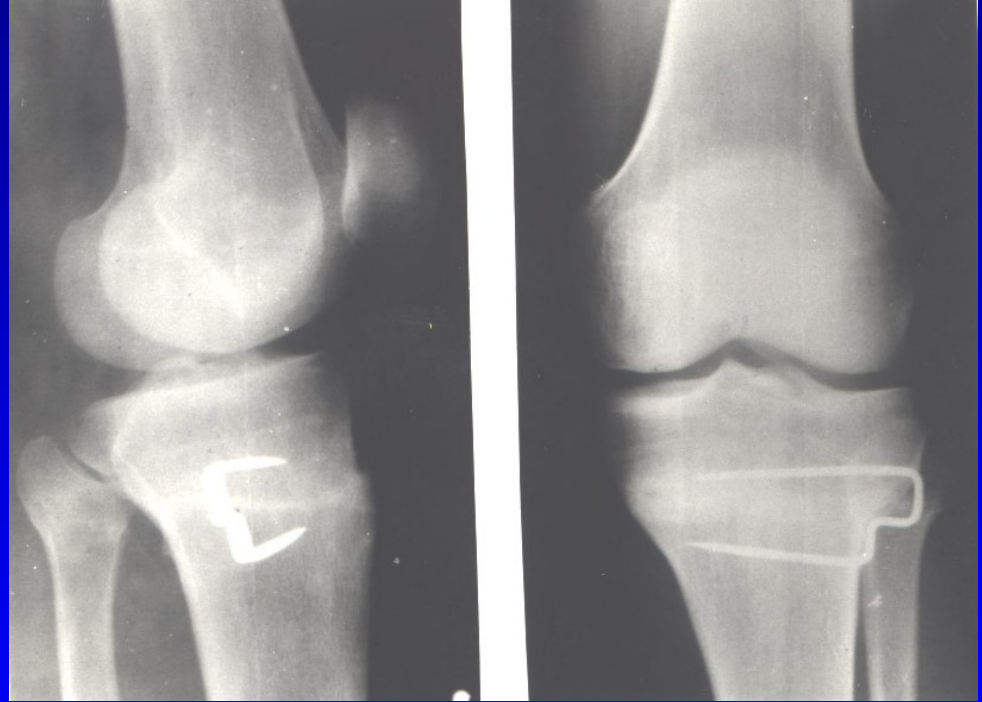

Deformity of the leg

- Crus varum
- Crus valgum
- Crus antecurvatum
- Crus recurvatum
- External rotation deformity



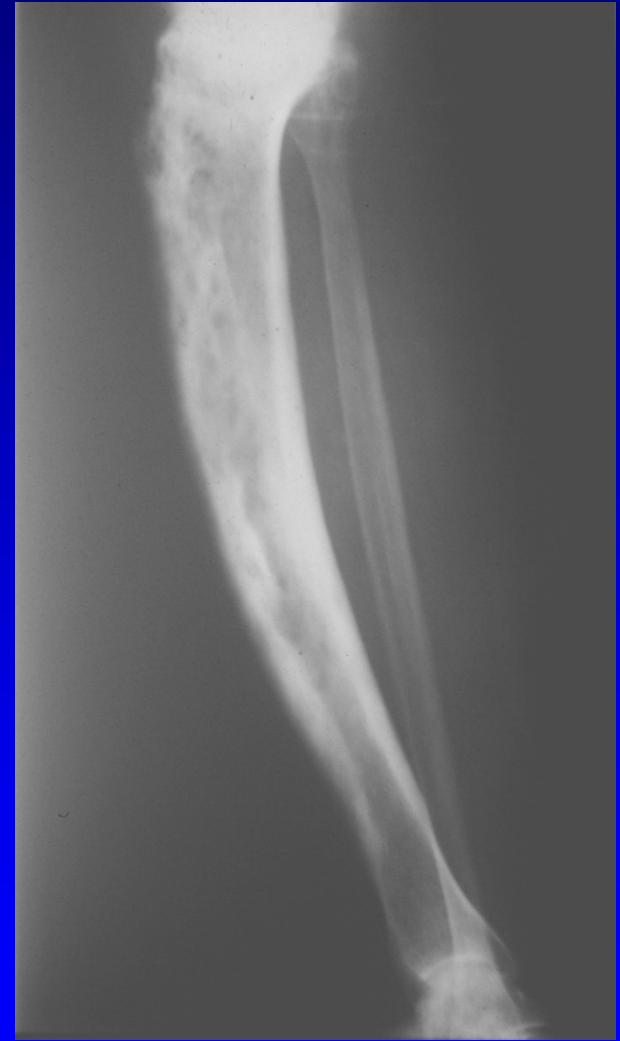

Paget disease