Imaging techniques Preparation for the dissection II

1

Description of the X-ray picture

2



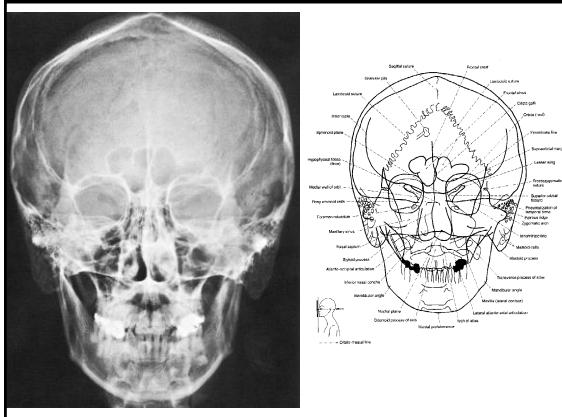

3



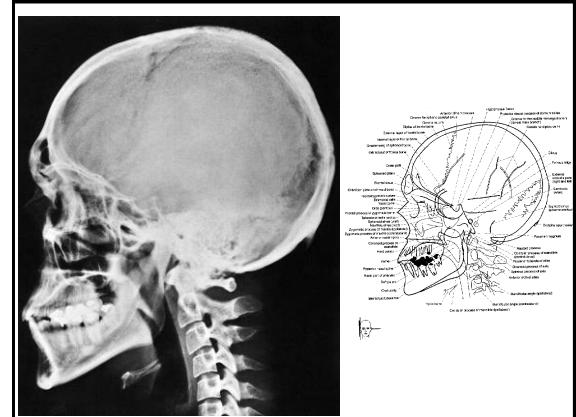

4



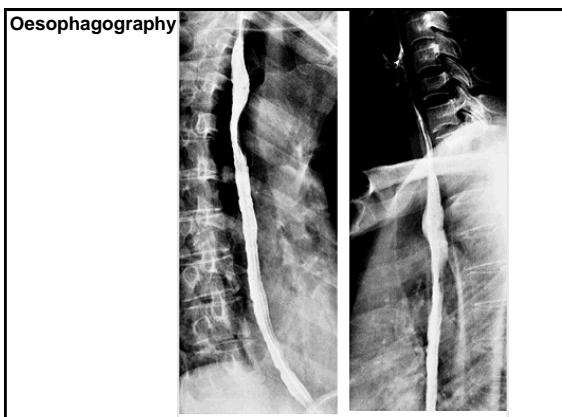

5



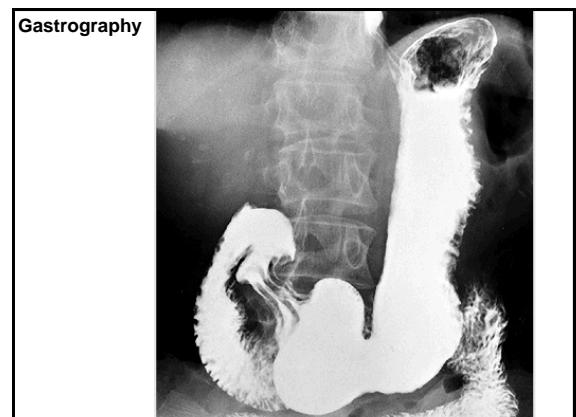

6



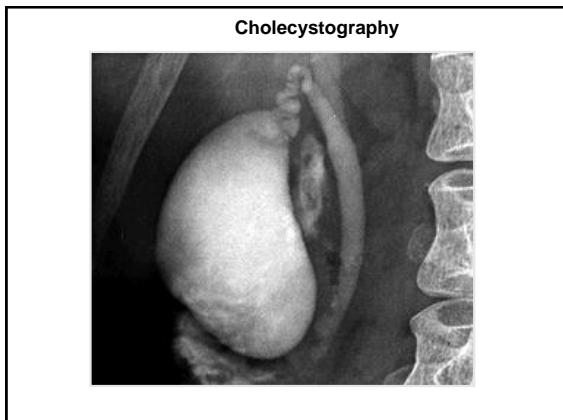

7



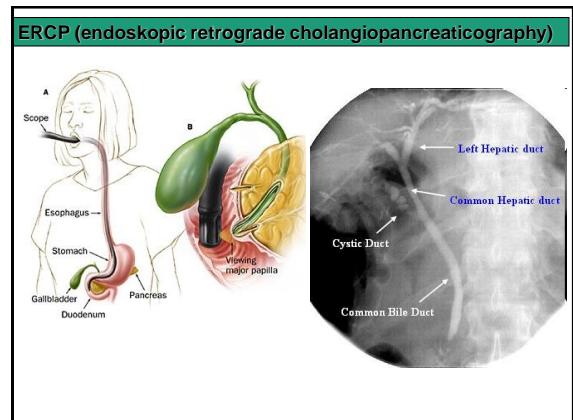

8



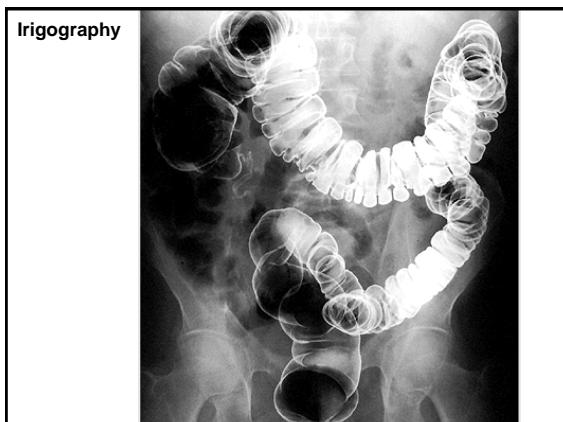

9



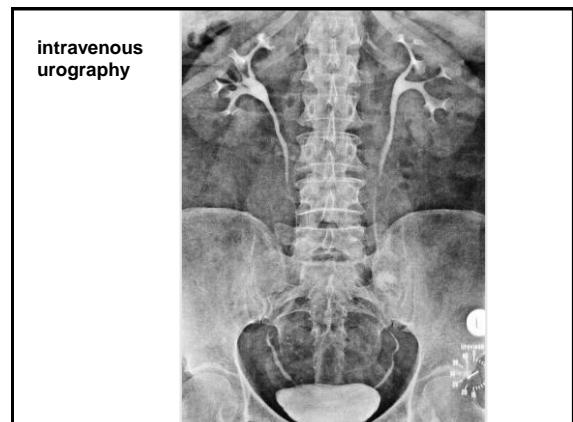

10



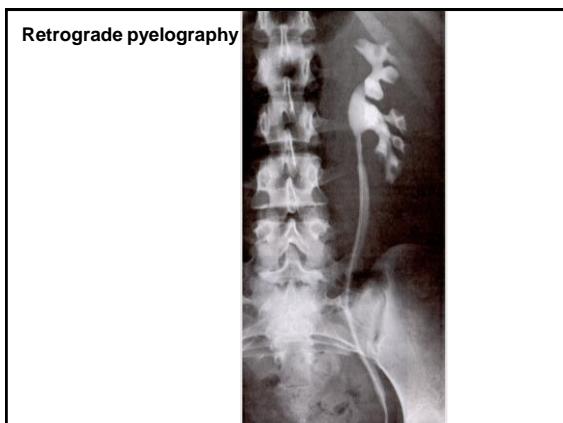

11



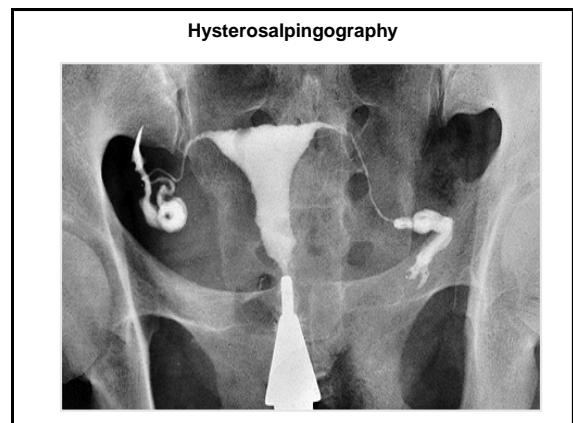

12



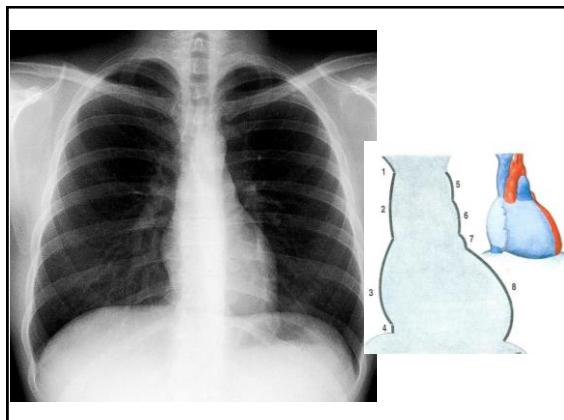

13



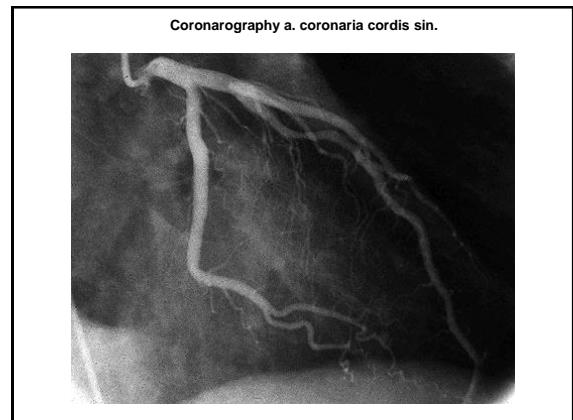

14



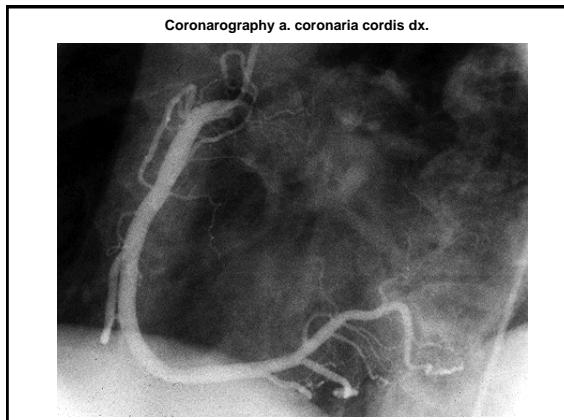

15



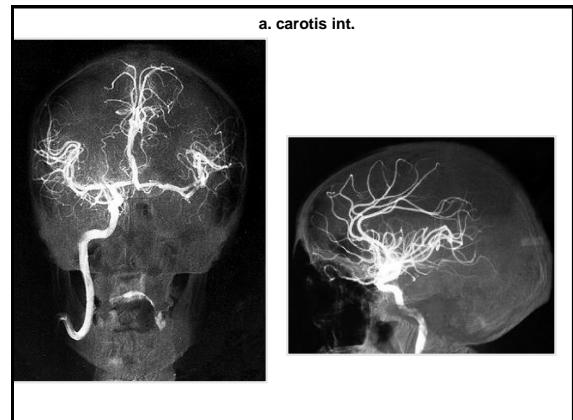

16



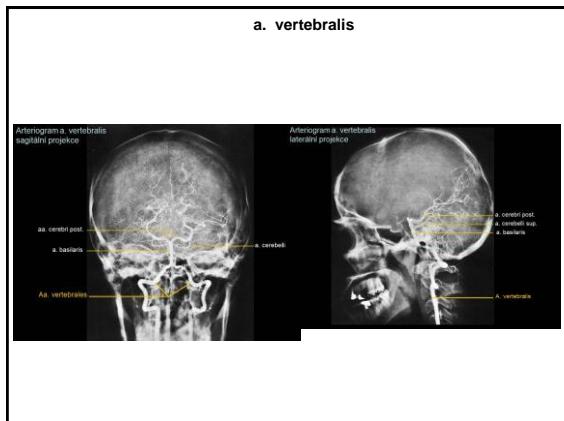

17



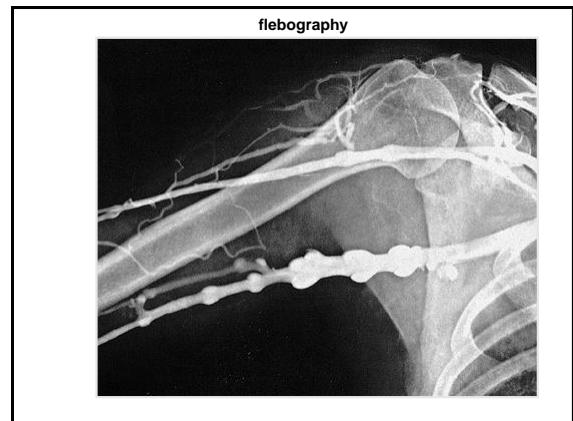

18



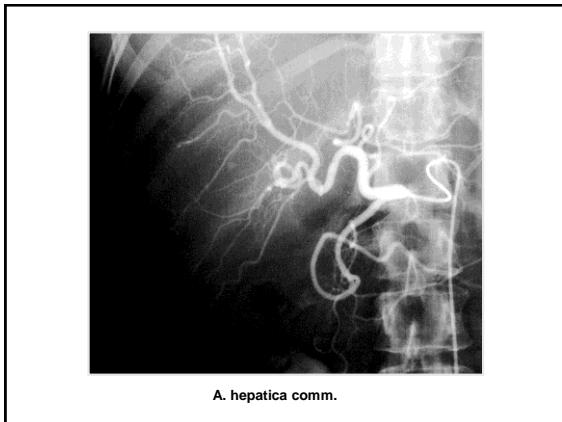

19



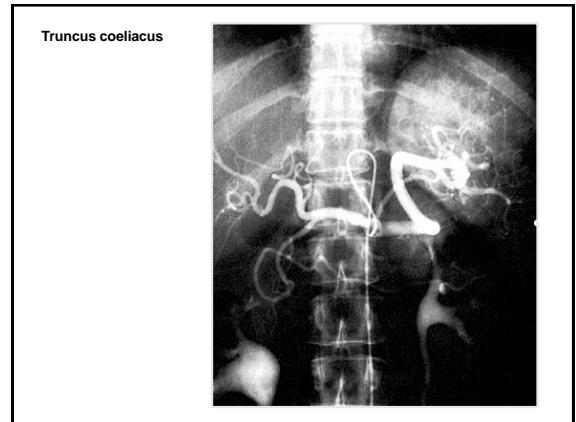

20



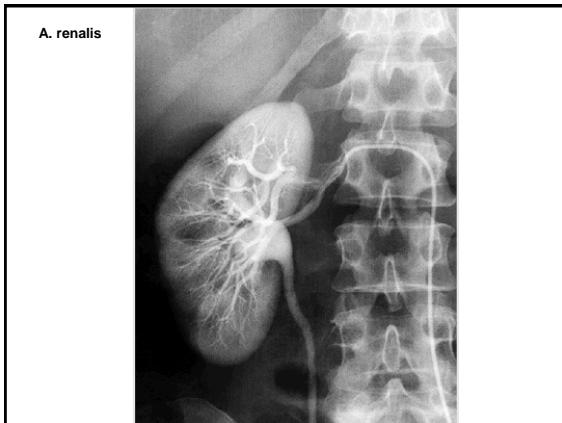

21



22



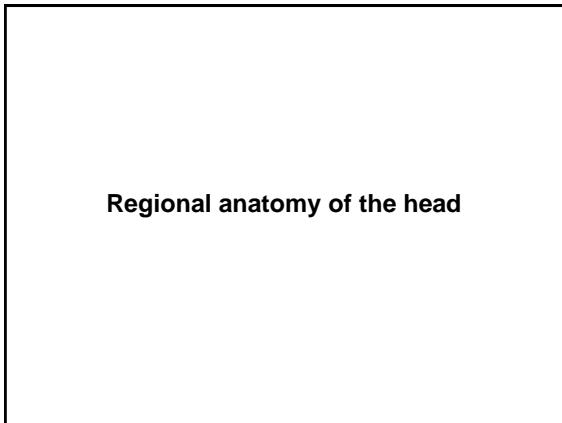

23



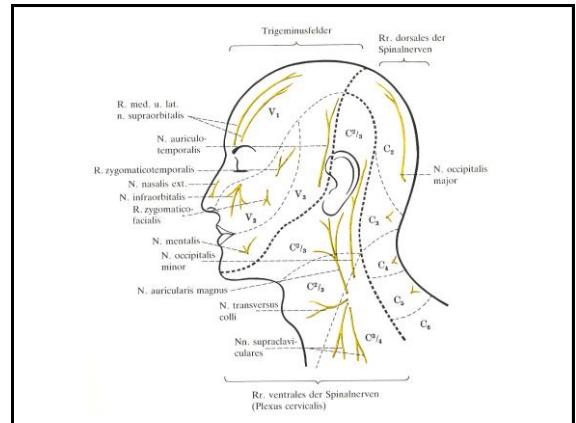

24

Regio parotideomasseterica

- Tragus, zygomatic arch, angulus mandibulae, masseter
- Nervus auriculotemporalis
- Parotid gland
- A. et v. temporalis supf.
- Nervus facialis !!!



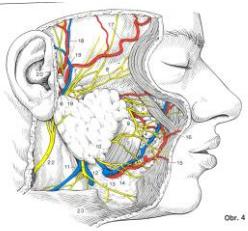

Obr. 4



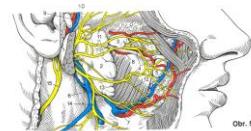

Obr. 5

25

26

Fossa infratemporalis

- Ramus mandibulae, tuber maxillae, styloid septum, pharynx
- N. mandibularis
- A. et v. maxillaris



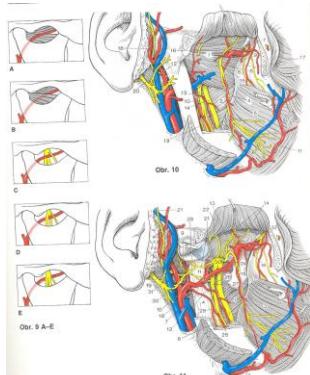

Obr. 11



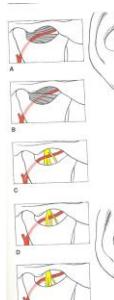

Obr. 9 A-E



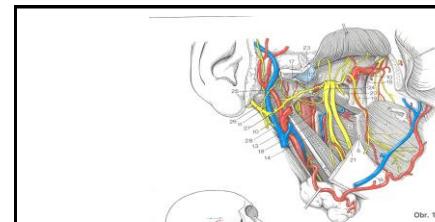

Obr. 12



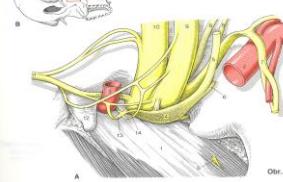

Obr. 13

27

28

Regiones faciei

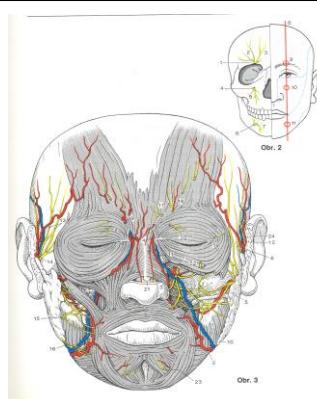

Obr. 2

Obr. 3

29

30



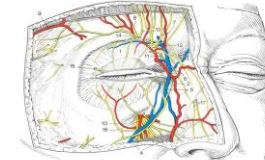

Obr. 20



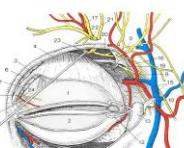

Obr. 21

Fossa cranii interna

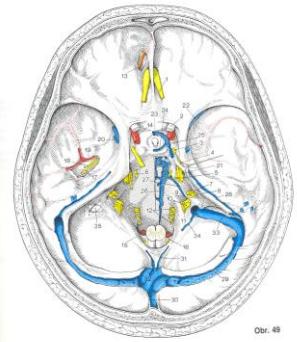

31

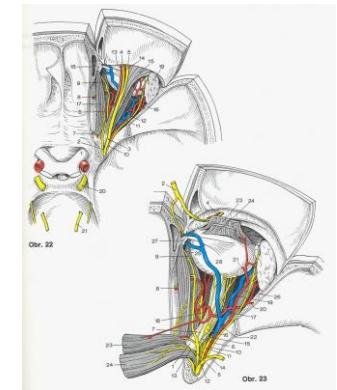

32

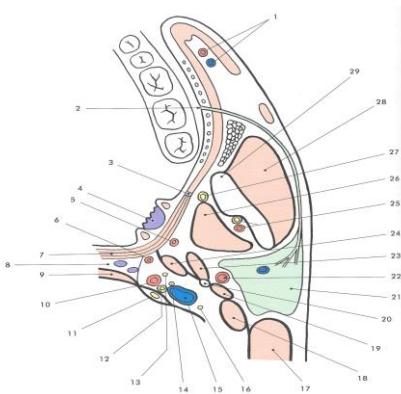

**REGIONAL ANATOMY OF THE NECK**

33

34

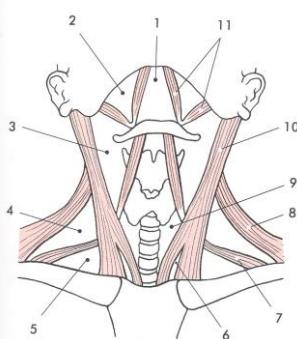

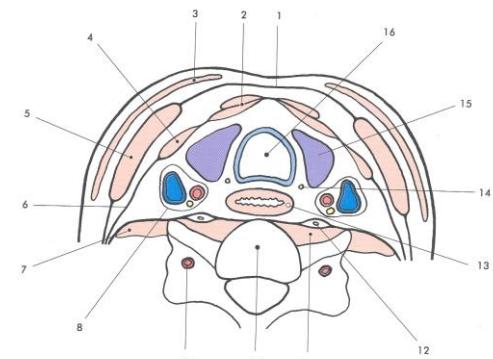

35

36



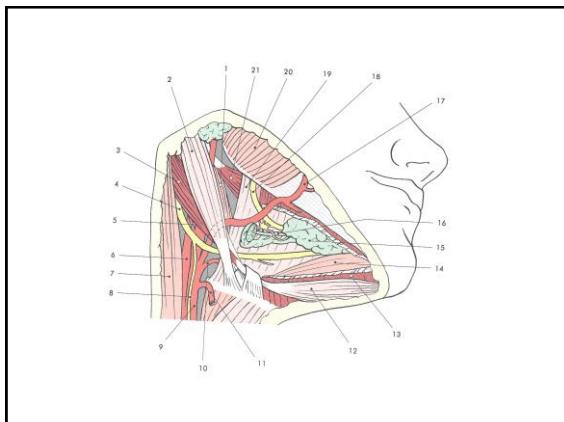

37



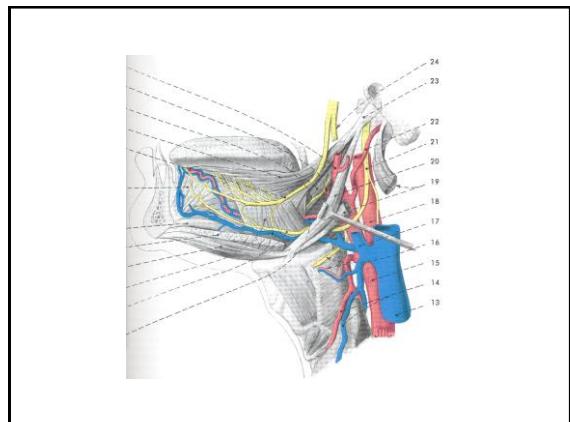

38



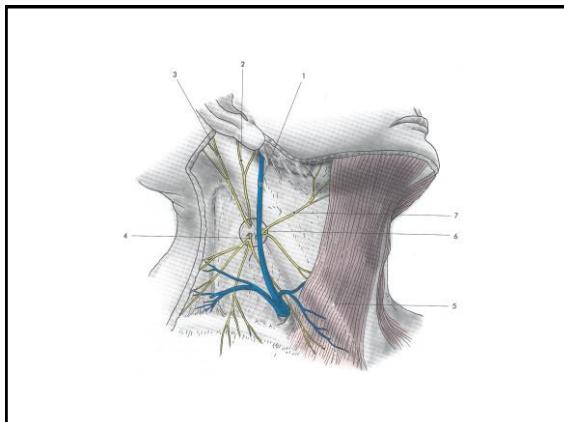

39



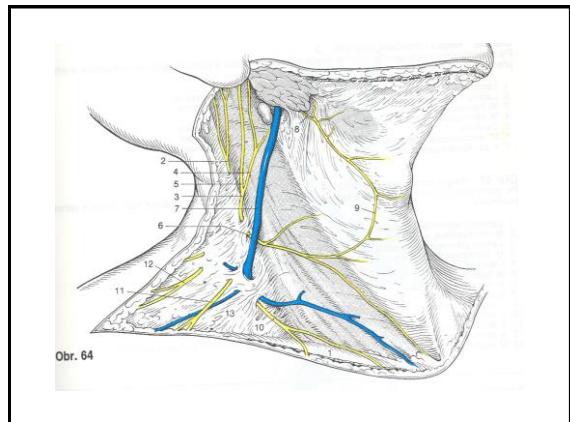

40



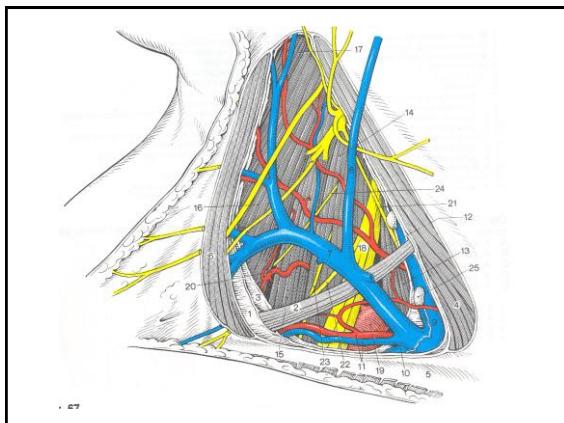

41



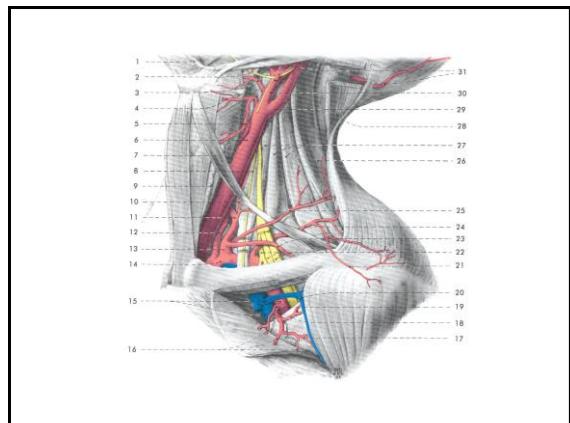

42



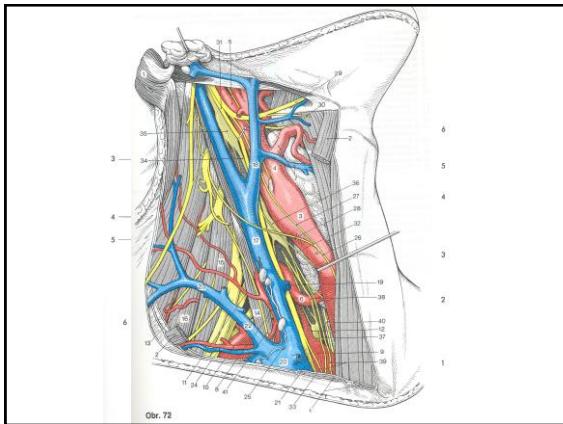

43



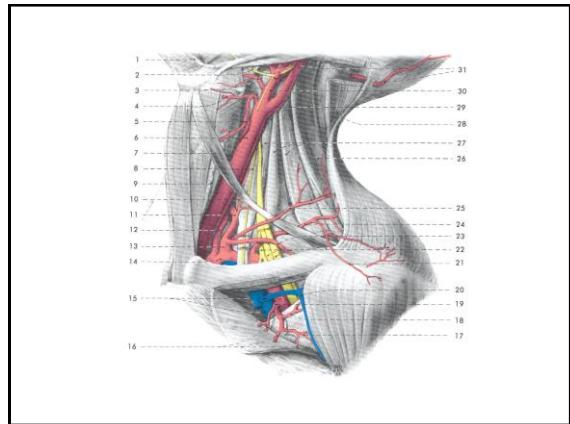

44



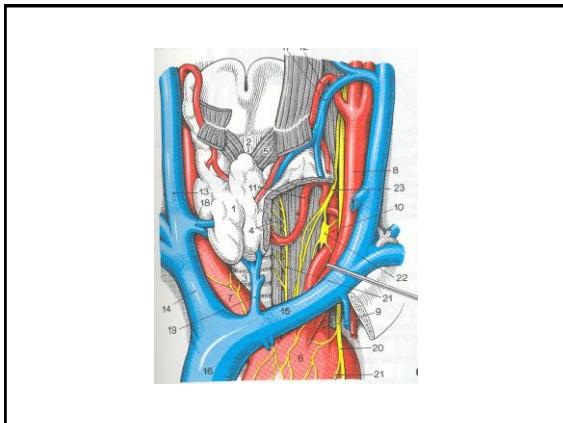

45



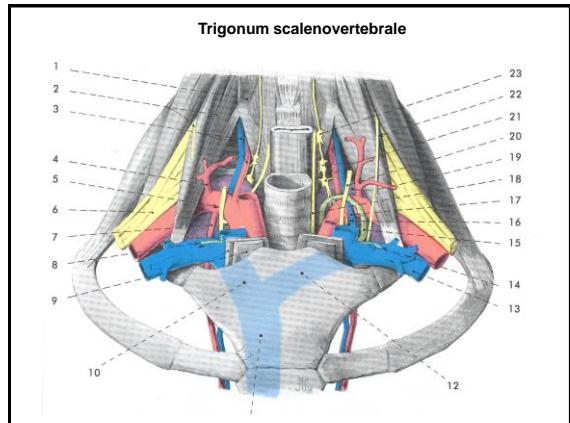

46



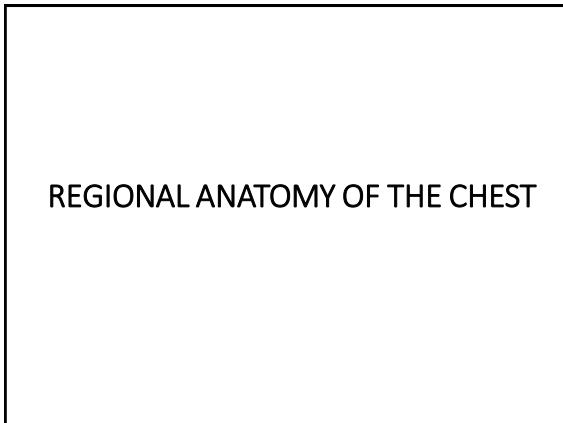

47



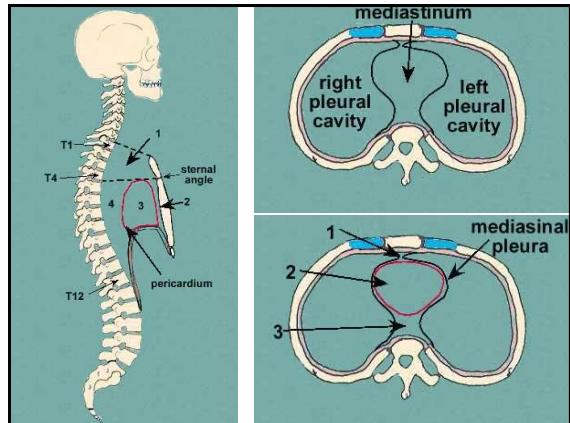

48



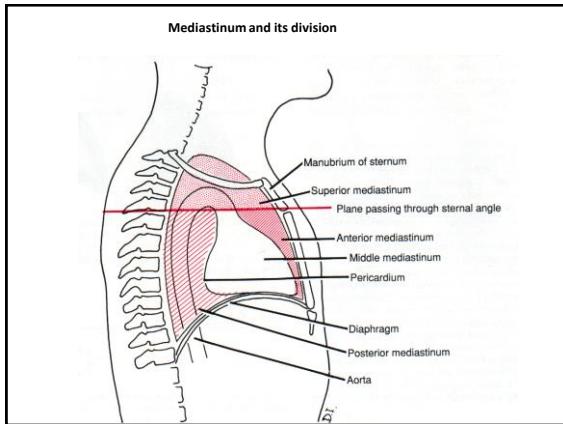

49



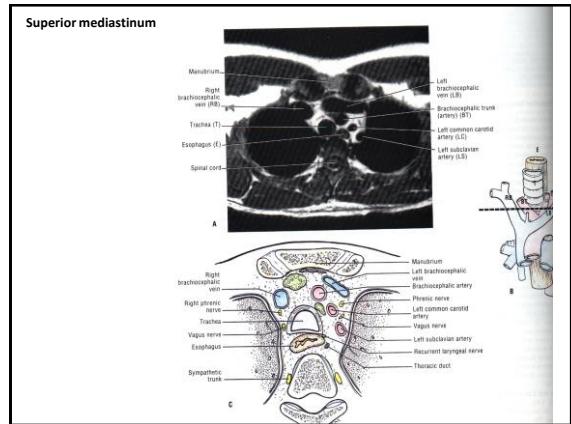

50



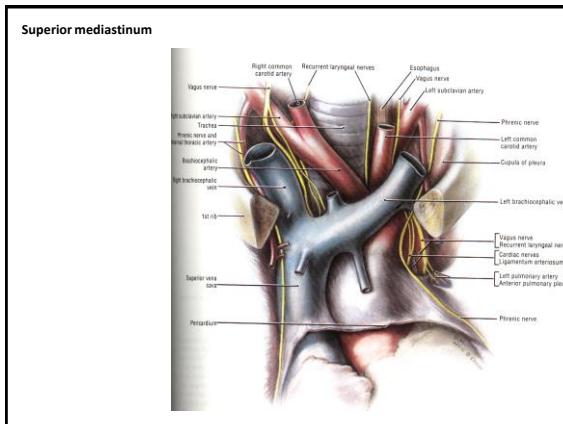

51



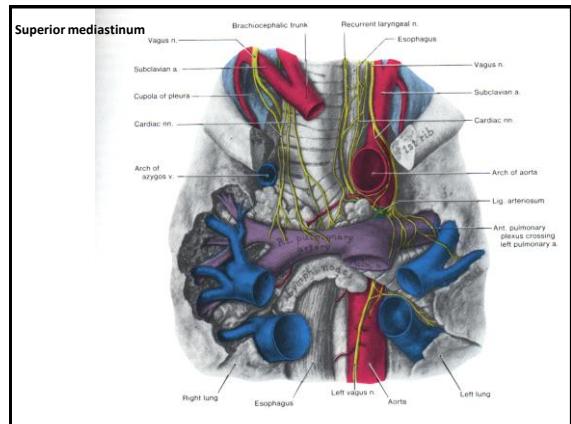

52



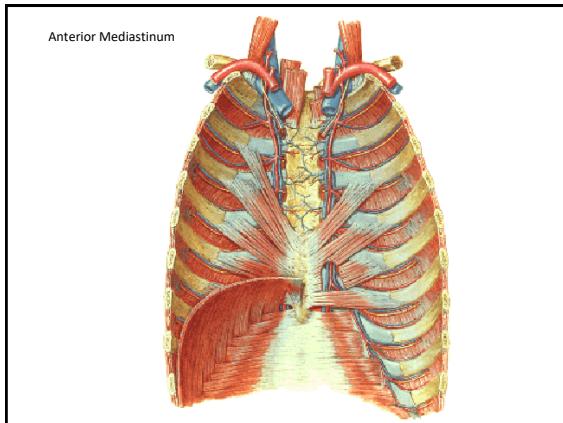

53



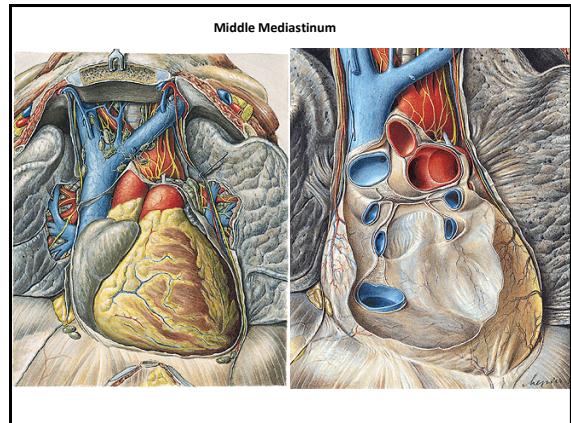

54



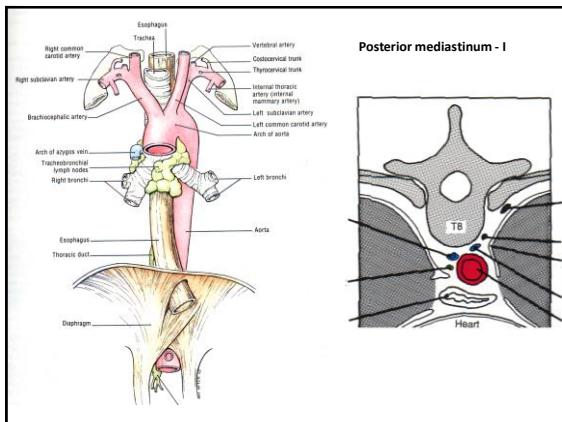

55



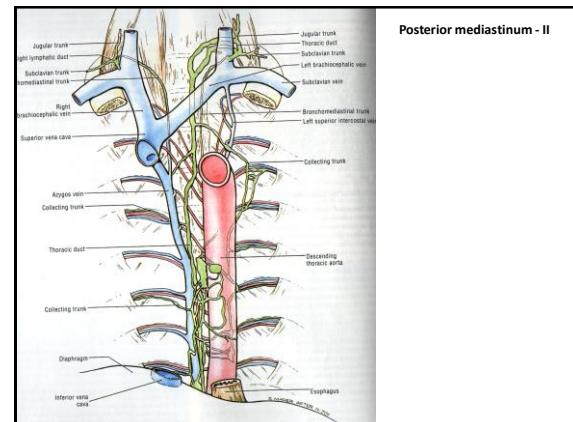

56



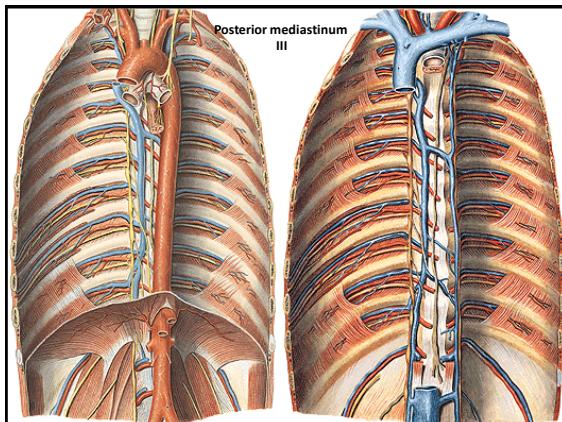

57



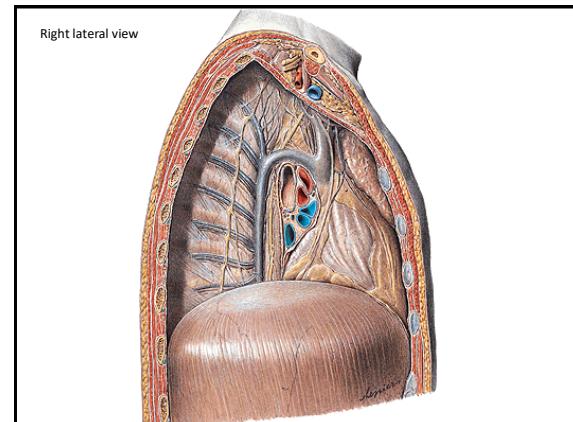

58



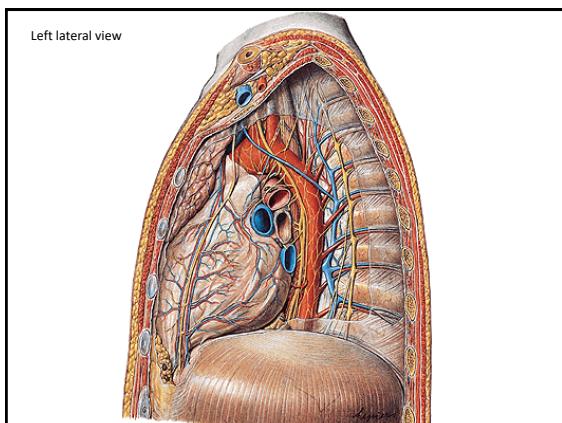

59



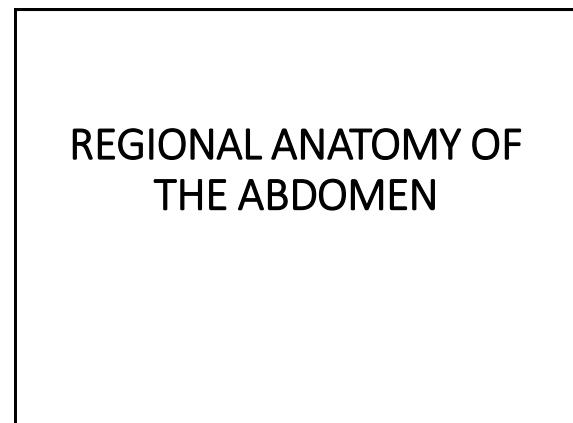

60



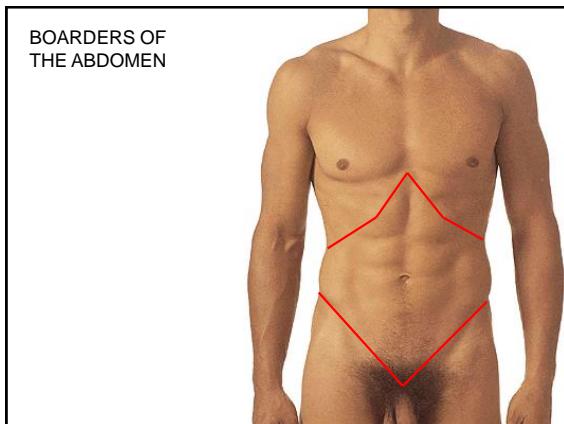

61



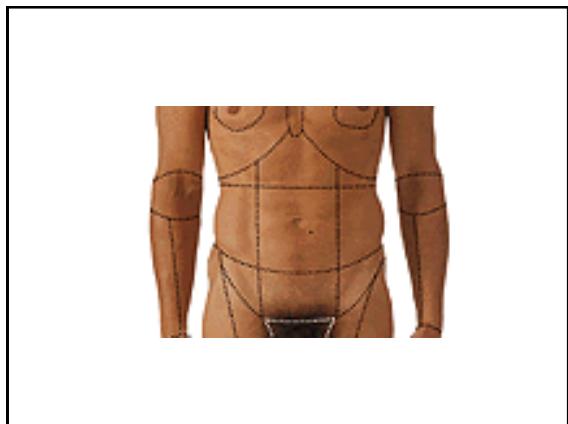

62



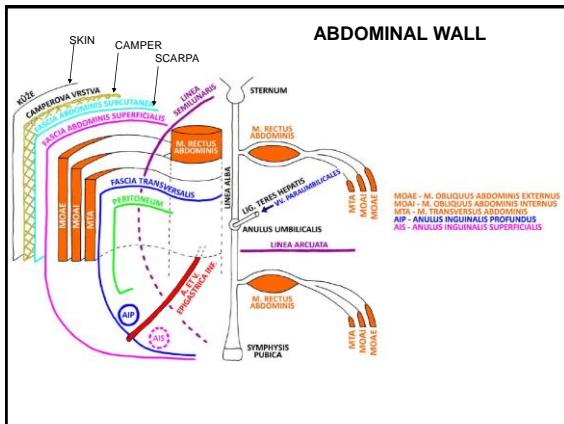

63



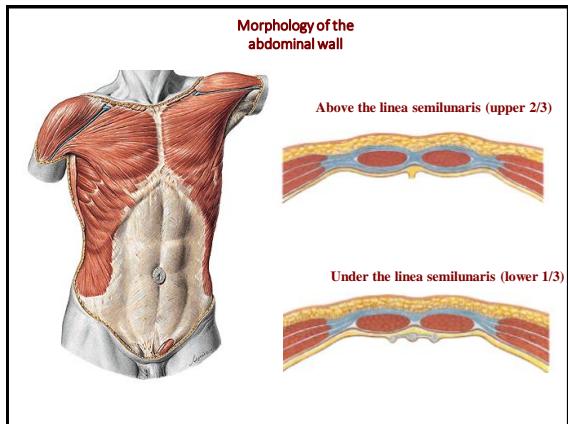

64



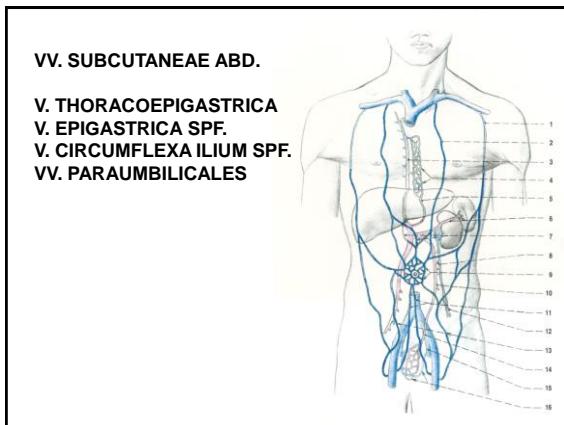

65



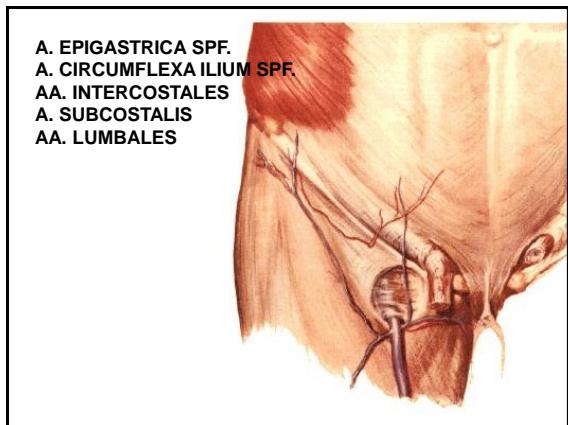

66



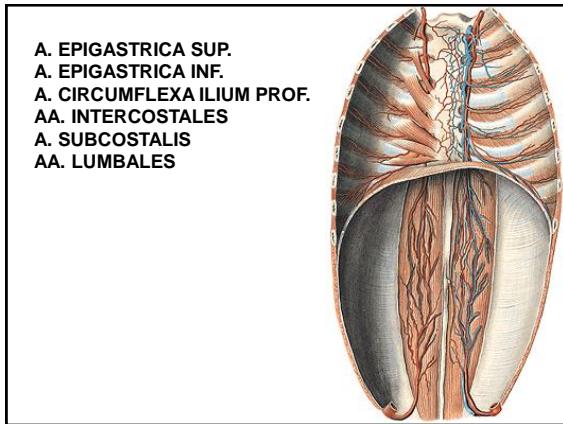

67



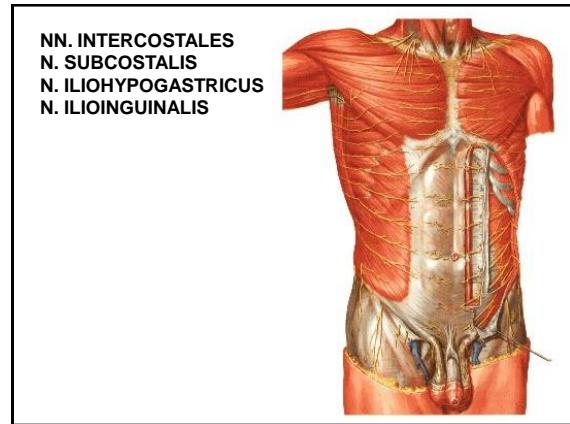

68



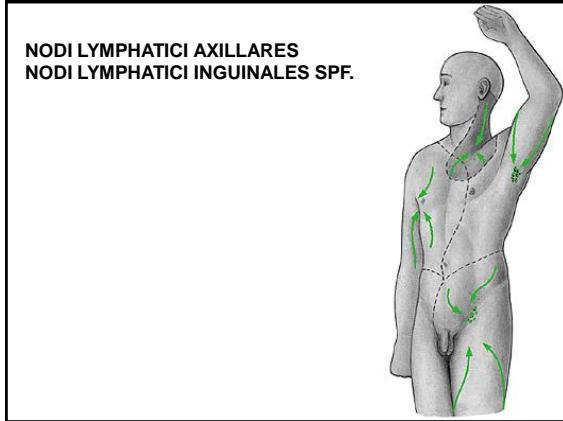

69



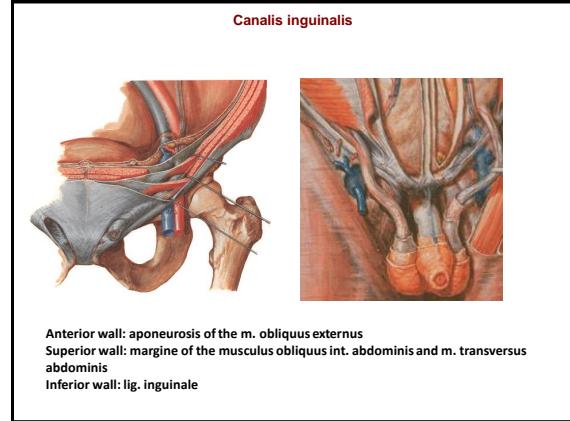

70



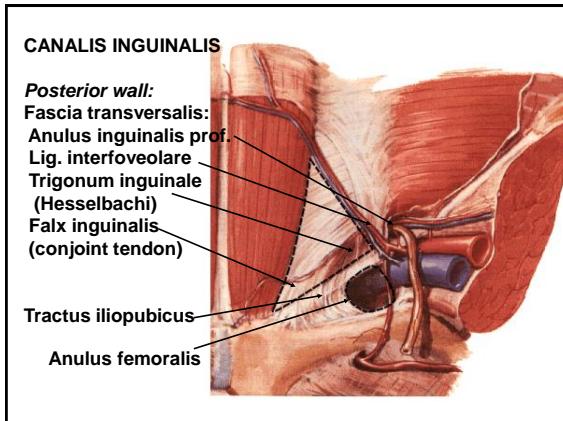

71



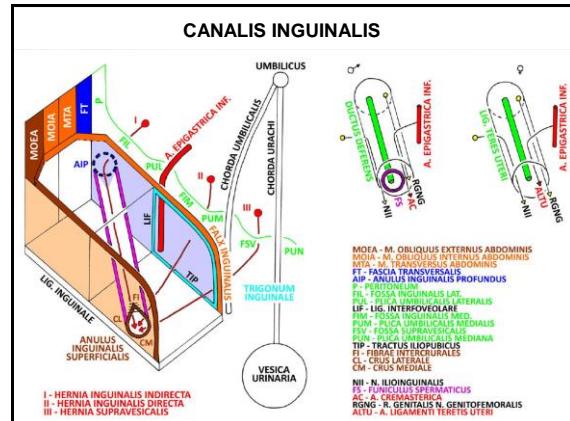

72

Plica umbilicalis mediana
 - lig. umbilicale medianum
 (chorda urachi)

Fossa supravesicalis

Plica umbilicalis medialis
 - lig. umbilicale mediale (laterale)
 (pars oclusa a. umbilicalis s.
 chorda umbilicalis)

Fossa inguinalis medialis
 - direct inguinal hernia

Plica umbilicalis lateralis
 - vasa epigastrica inf.

Fossa inguinalis lateralis
 - indirect inguinal hernia



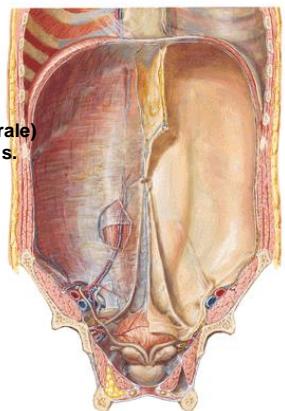

73

Projection of the organs

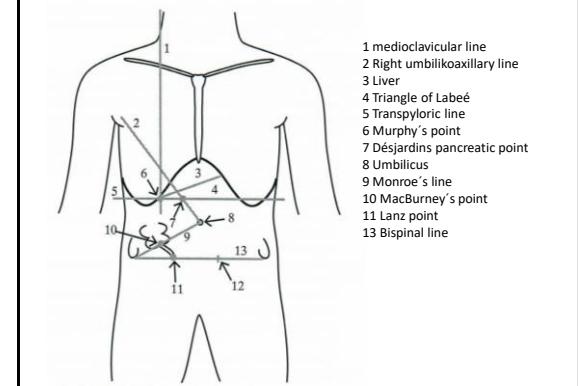

74

CAVITAS ABDOMINALIS

P – cavitas peritonealis
 A – spatium preperitoneale
 R – spatium retroperitoneale
 S – spatium subperitoneale
 (infraperitoneale)

ascites



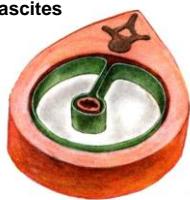

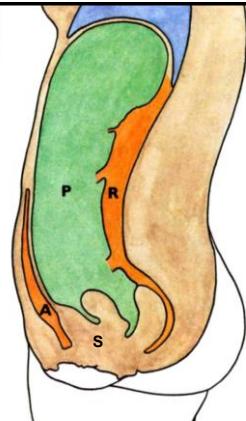

75

Intraperitoneal organs:

Abdominal part of the oesophagus, stomach, superior part of the duodenum, jejunum, ileum, appendix vermiformis, colon transversum, colon sigmoideum, liver, spleen

Secondarily retroperitoneal organs:

Most of duodenum, pancreas, caecum, colon ascendens, colon descendens

Primarily retroperitoneal organs:

Kidneys, suprarenal glands, aorta, vena cava inf.

Cavitas peritonealis - pars supramesocolica, inframesocolica

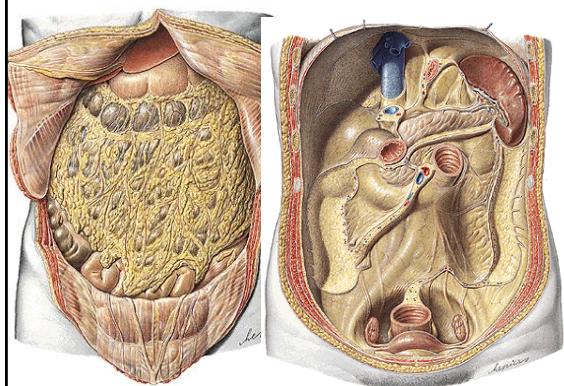

77

Pars supramesocolica

Truncus coeliacus

78

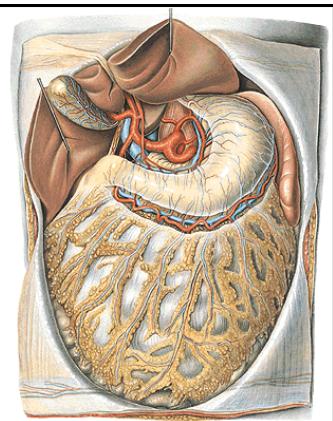

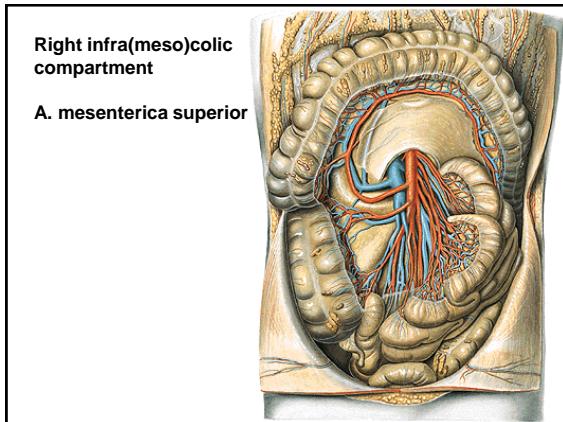

79



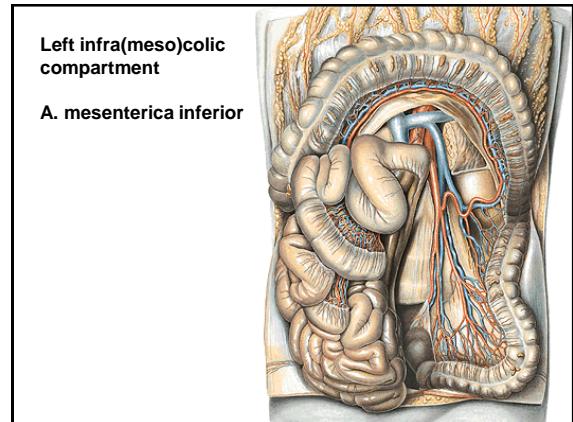

80



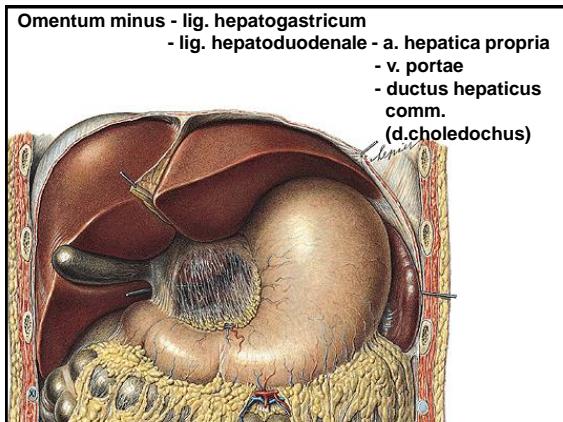

81



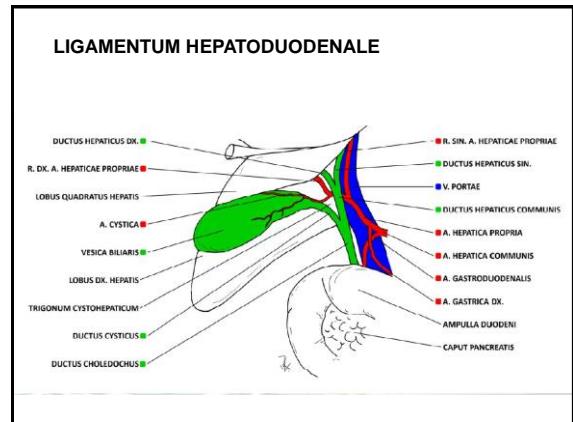

82



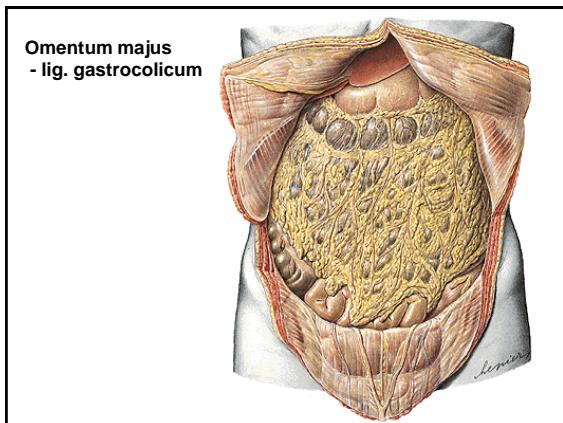

83



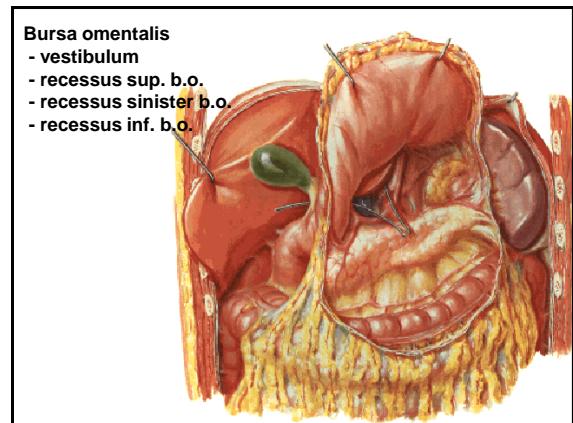

84



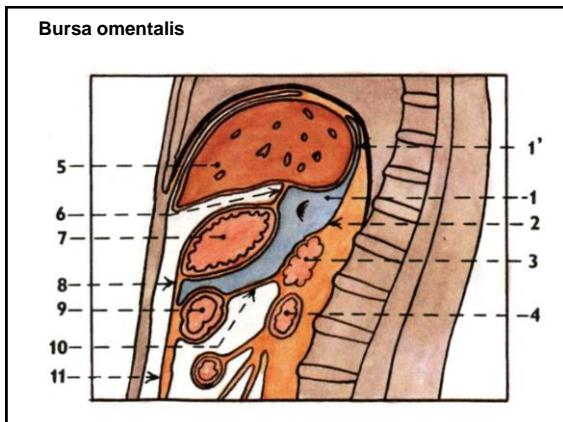

85



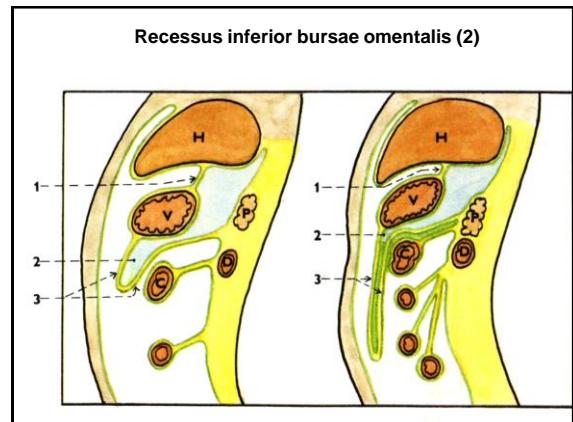

86



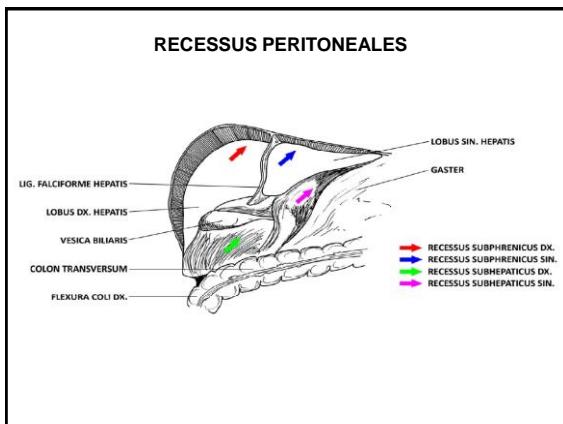

87



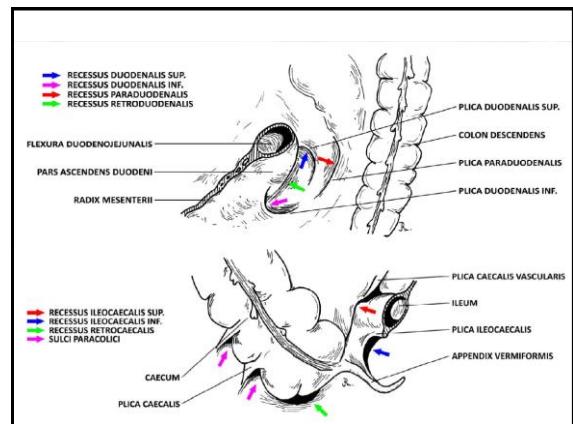

88



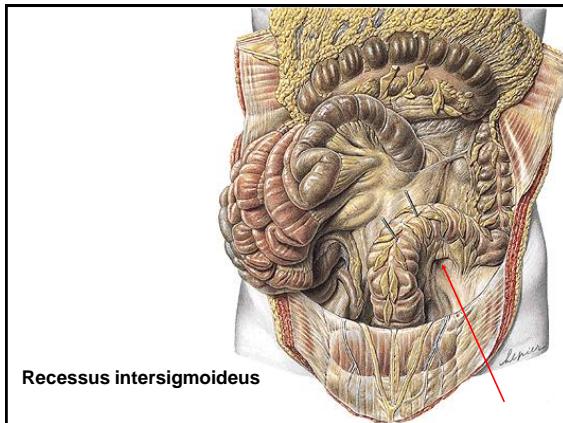

89



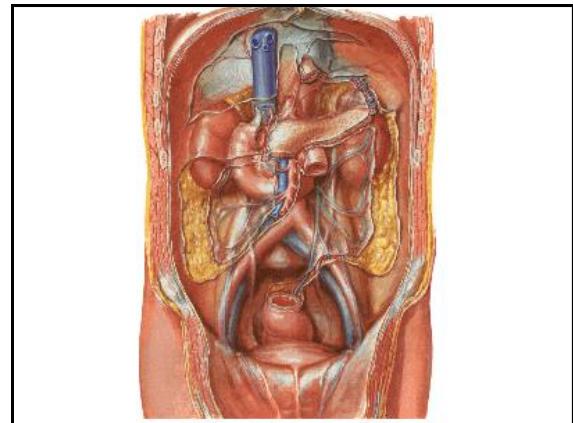

90



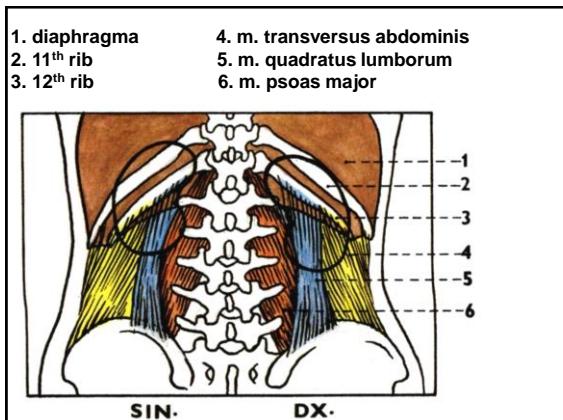

91



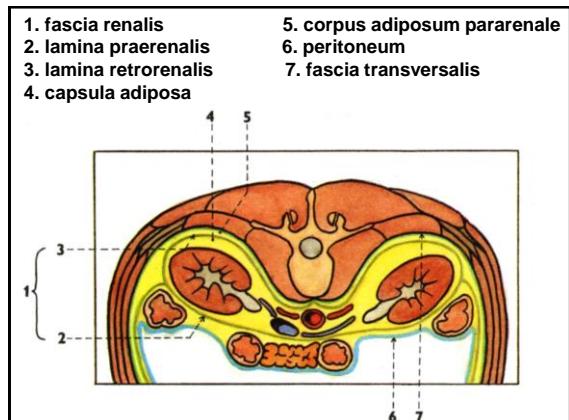

92



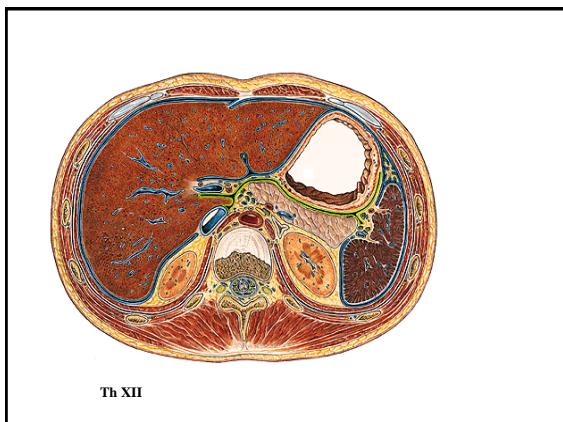

93



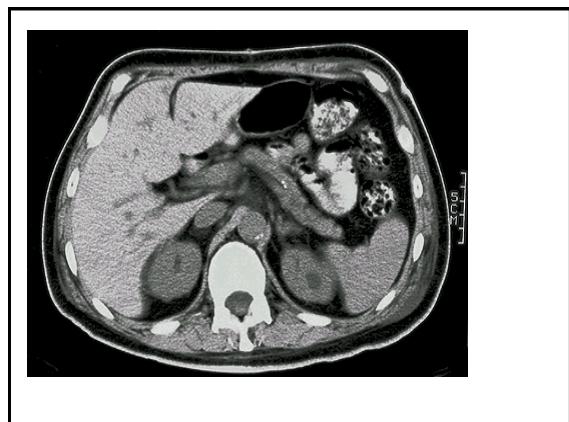

94



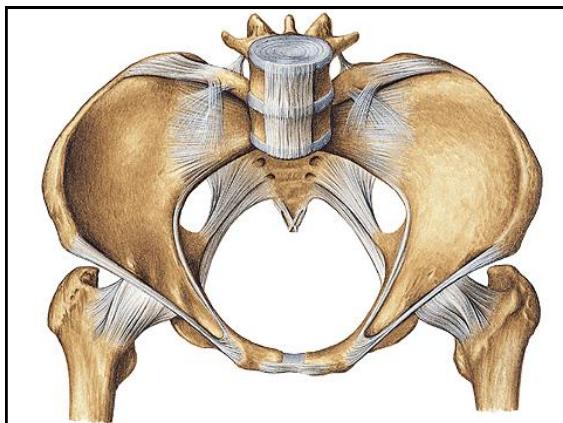

95



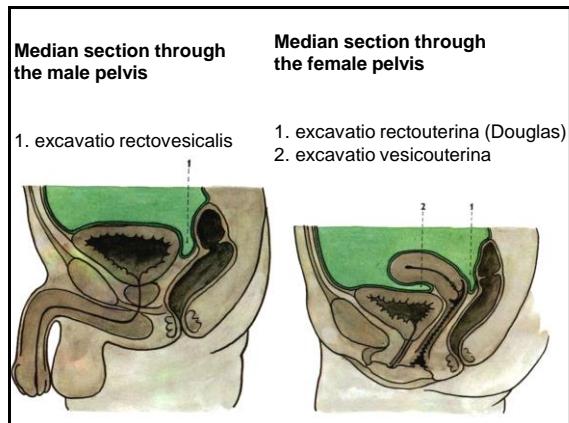

96



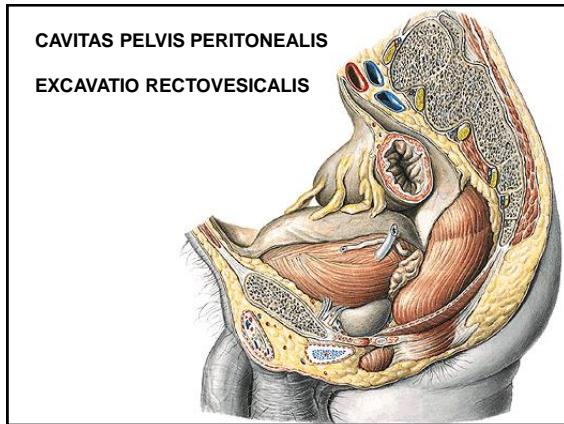

97



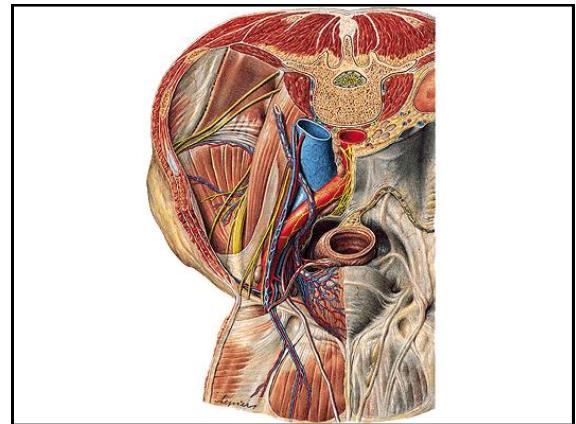

98



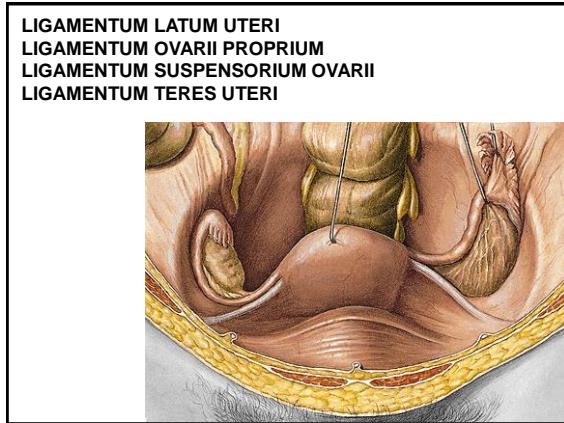

99



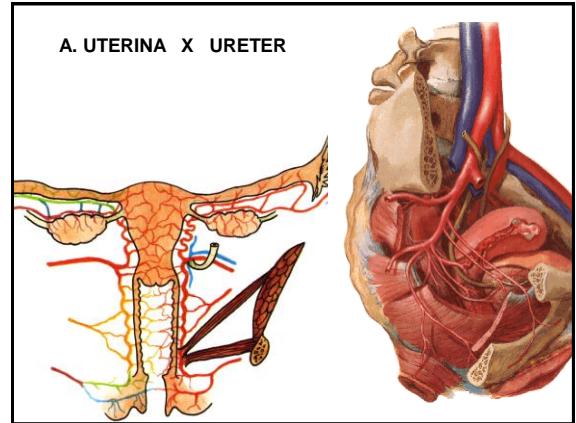

100