EMBRYOLOGY

- Implantation.
- Changes in blastocyst during implantation.
- Differentiation of embryoblast.
- Development of the extraembryonic structures - extraembryonic mesoderm, extraembryonic coelom, yolk sac, fetal membranes: amnion and chorion. Development of the placenta.
- Germ disc. Development of embryonic mesoderm and notochord. Somites. The other axial organs of embryo.
- Flexion of embryo. Development of the umbilical cord.

GROWTH AND MATURATION OF OVARIAN FOLLICLES



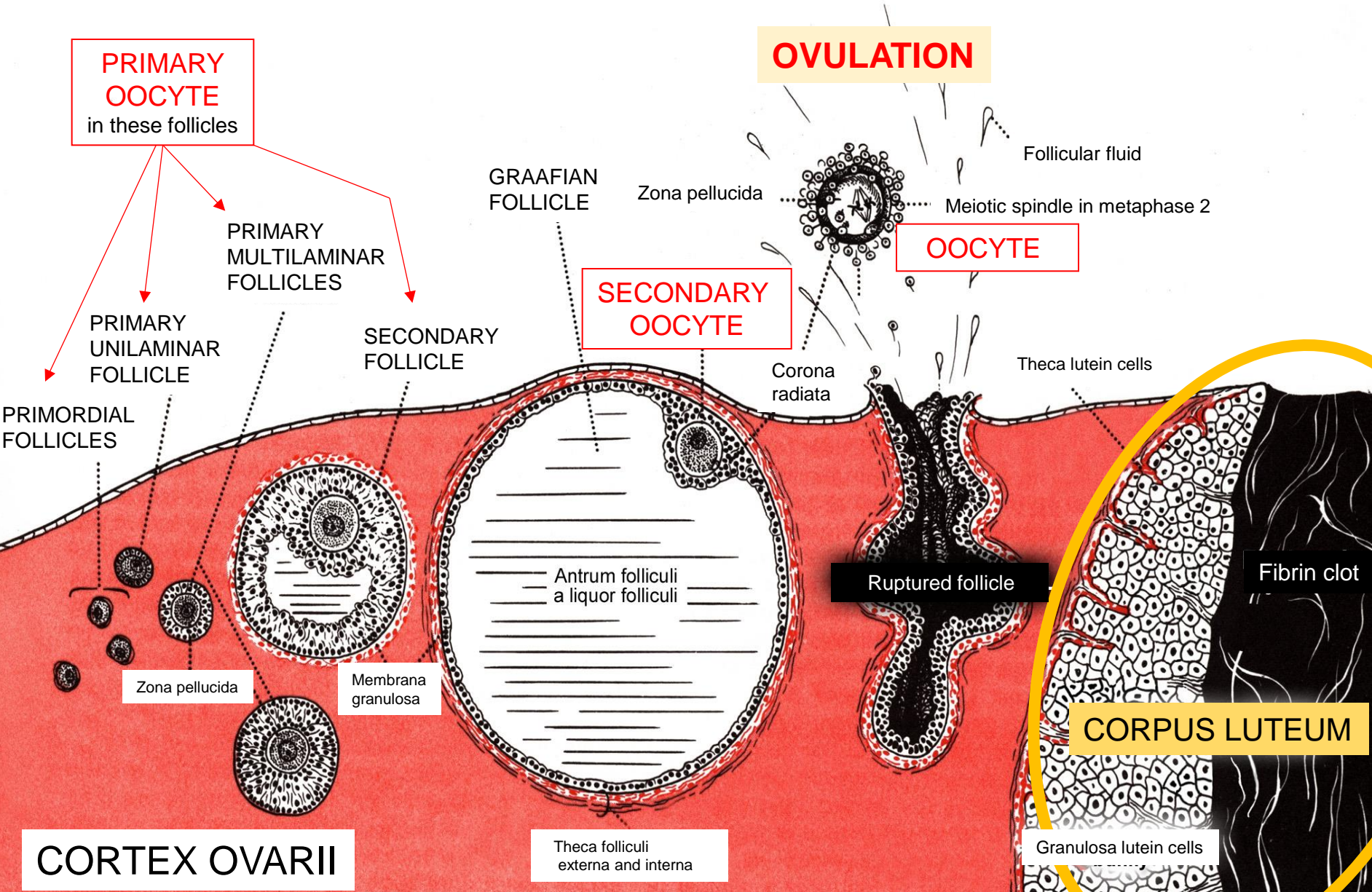

FERTILIZATION AND IMPLANTATION

oocyte II



cumulus oophorus

sperm penetration



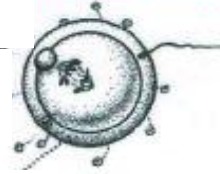

polar body
meiotic spindle
zona pellucida

ovum



pronuclei

beginning of cleavage



diploid set of chromosomes

cleavage



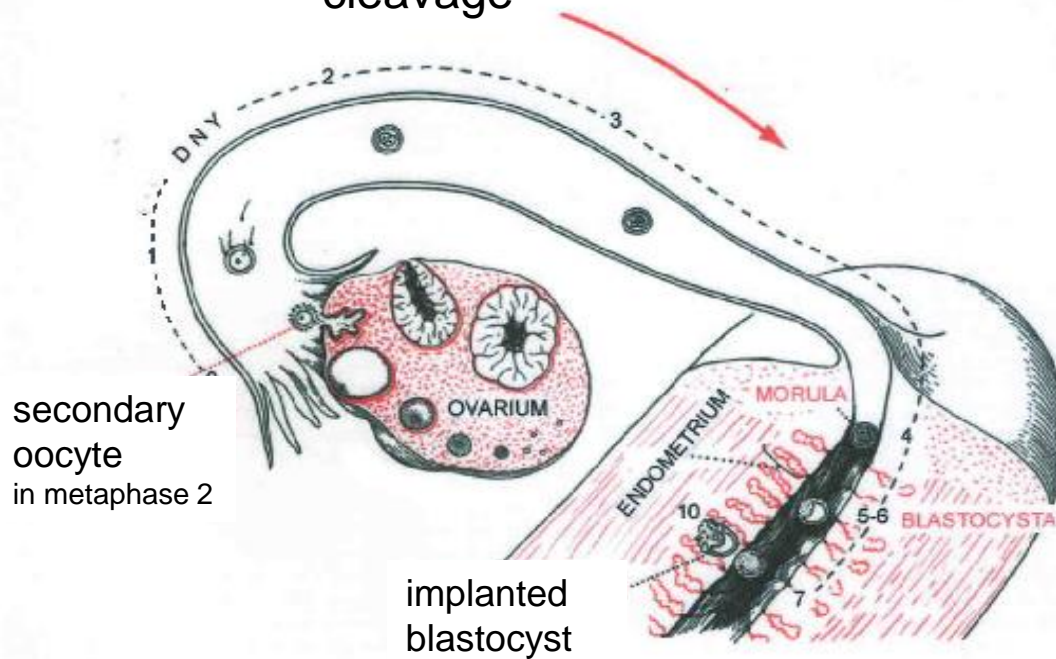

FERTILIZATION

Zygote

– 18 h after fertilization



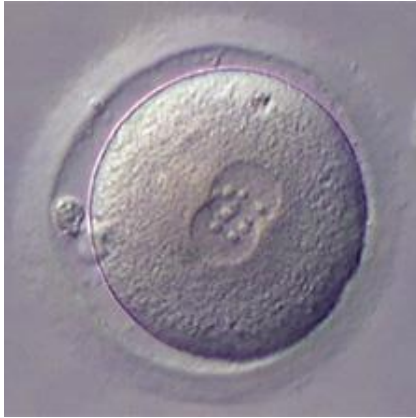

24 h



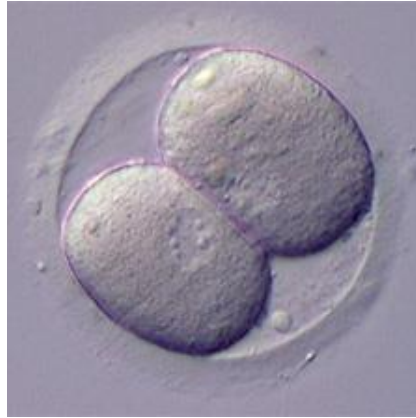

45 h



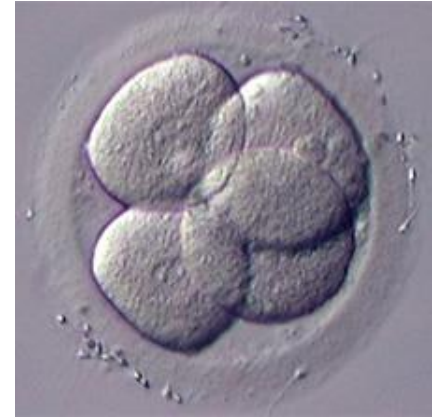

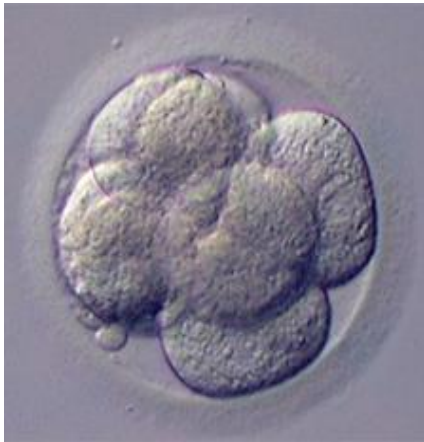

72 h

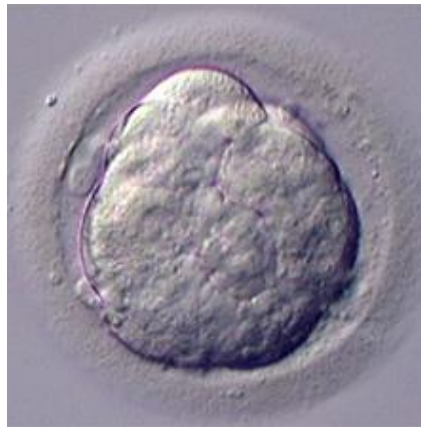

Morula – 96 h

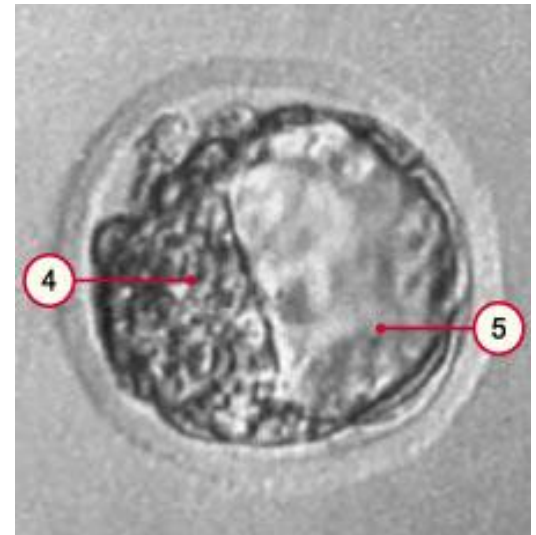

Blastocyst

CLEAVAGE AND IMPLANTATION



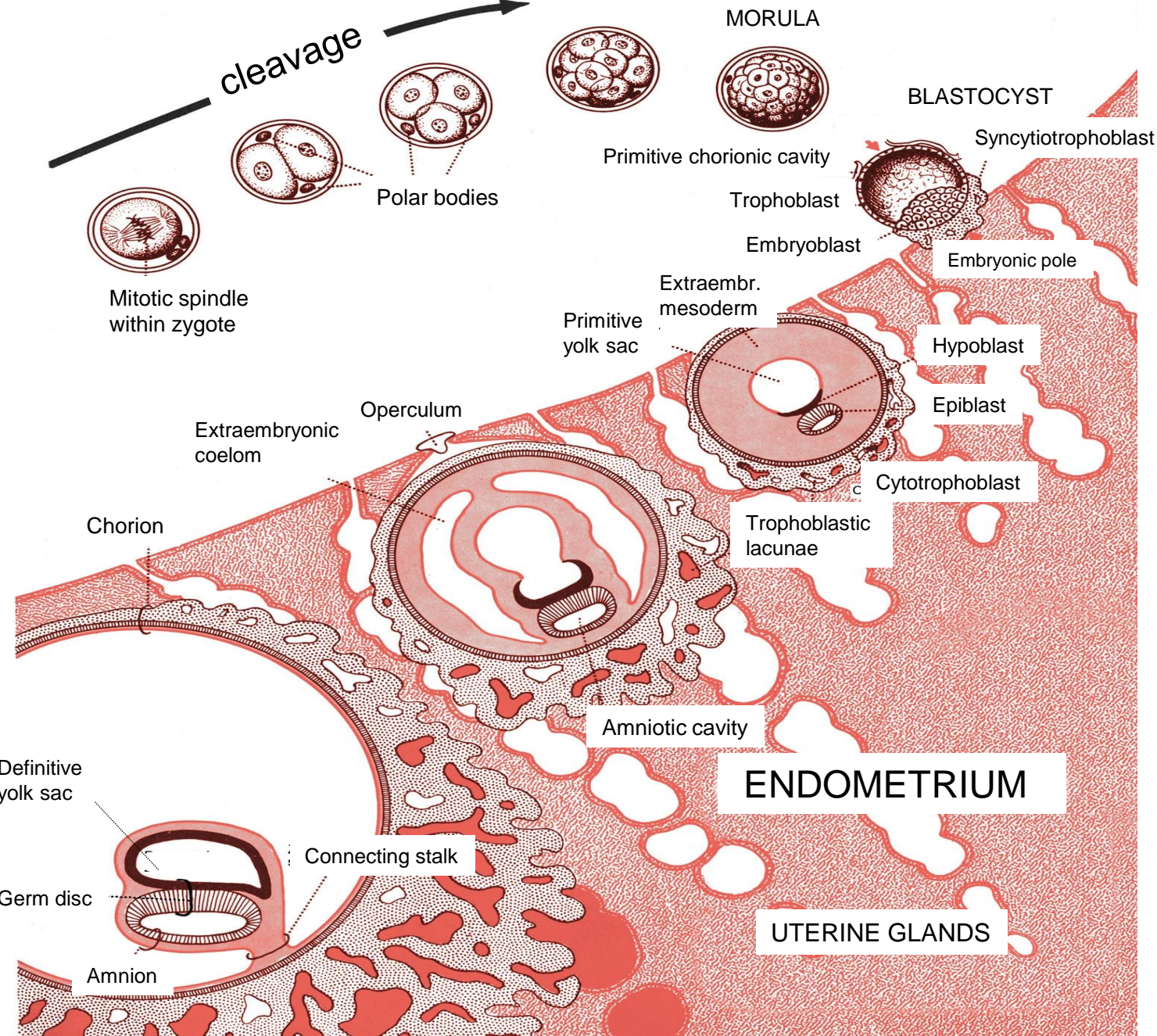

IMPLANTATION – DAY 7



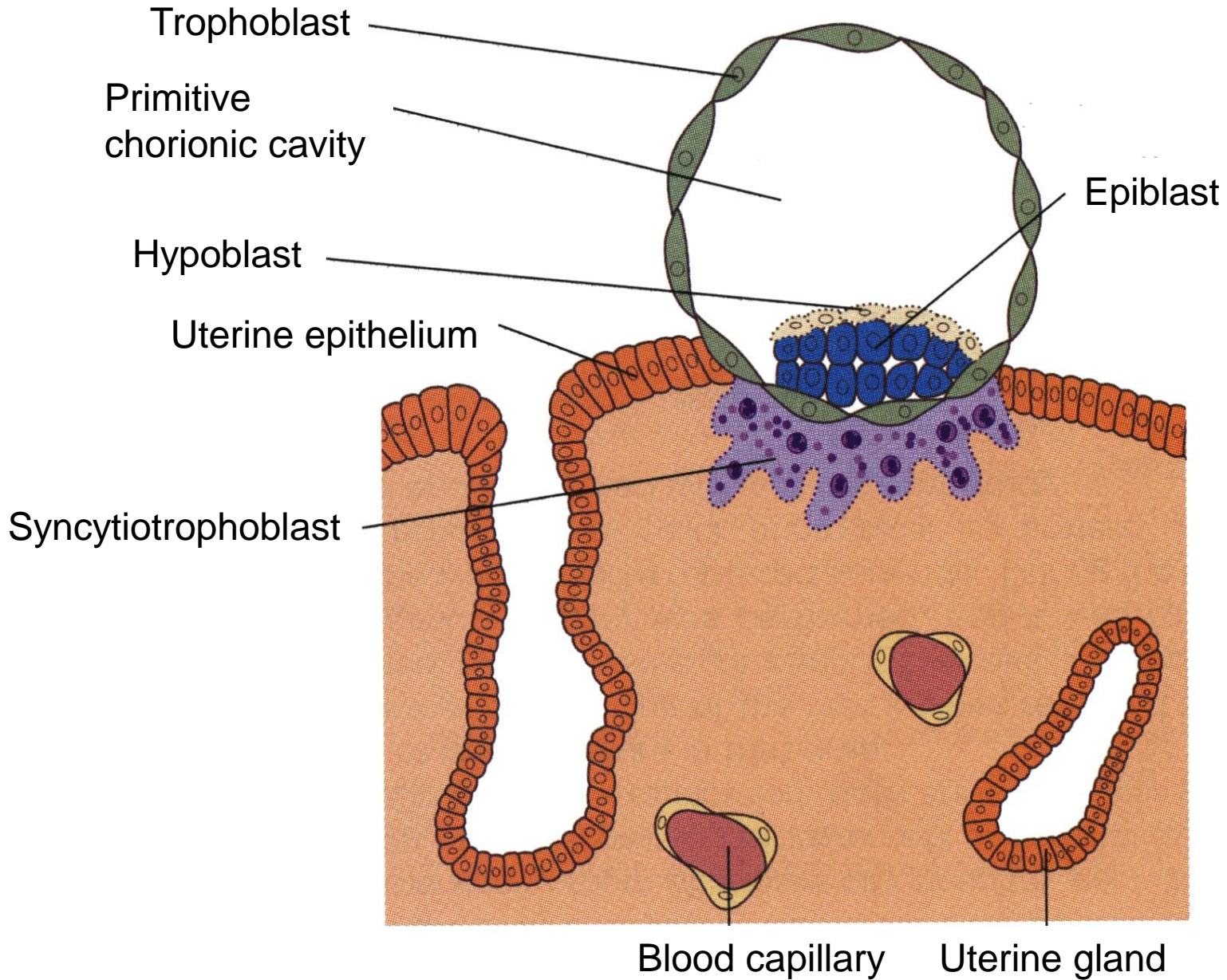

IMPLANTATION – DAY 8 1/2



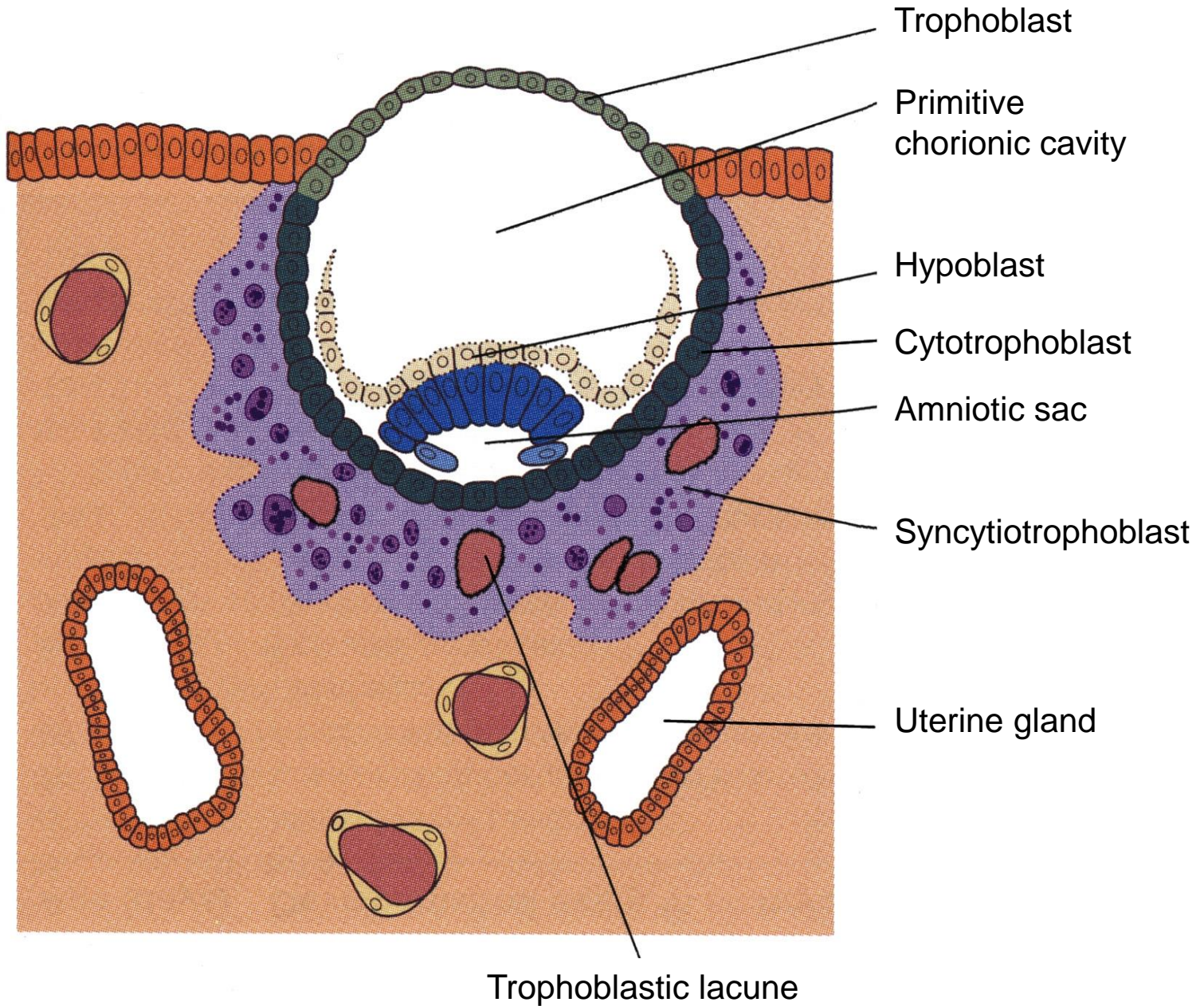

IMPLANTATION – DAY 10



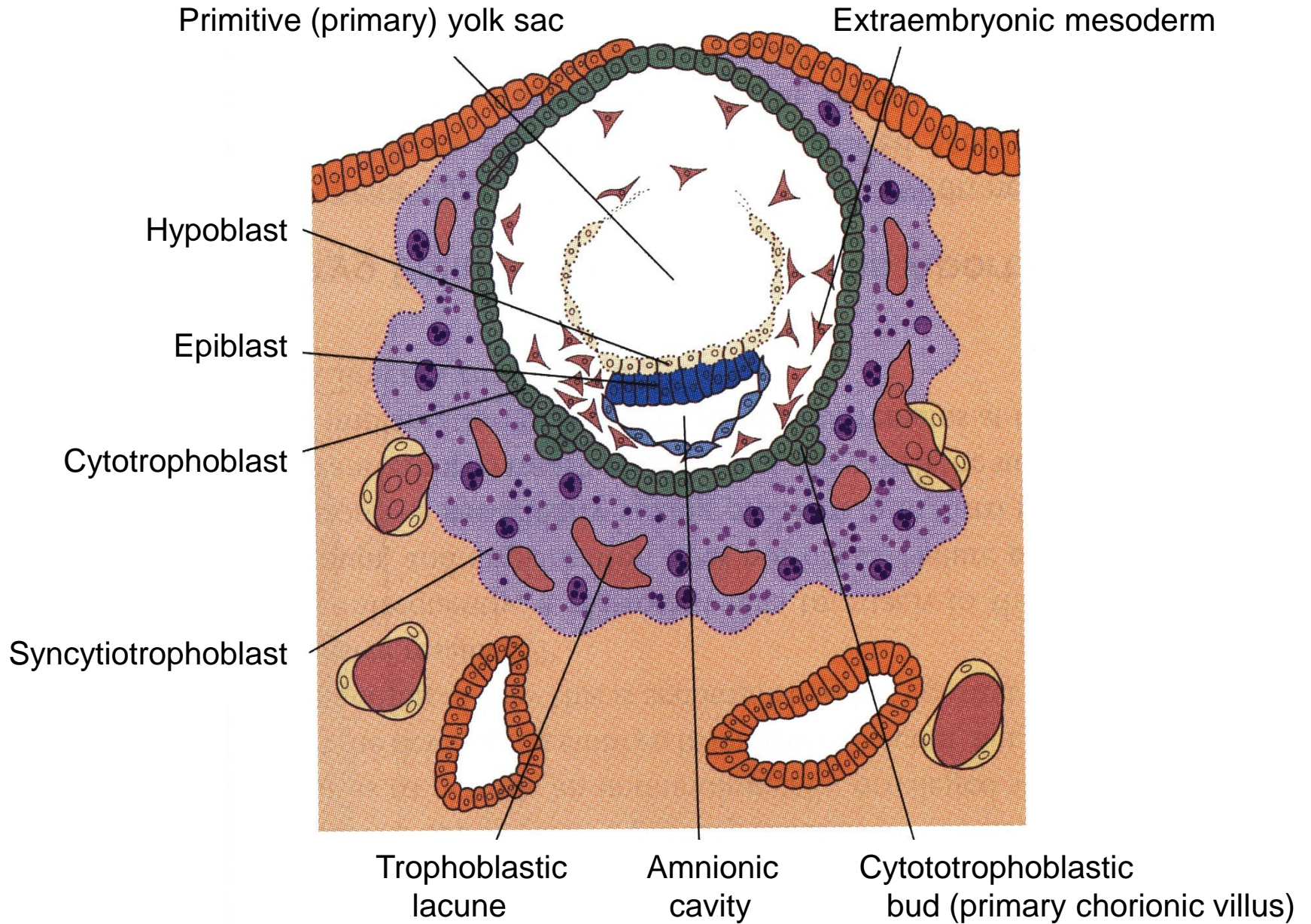

IMPLANTATION – DAY 13

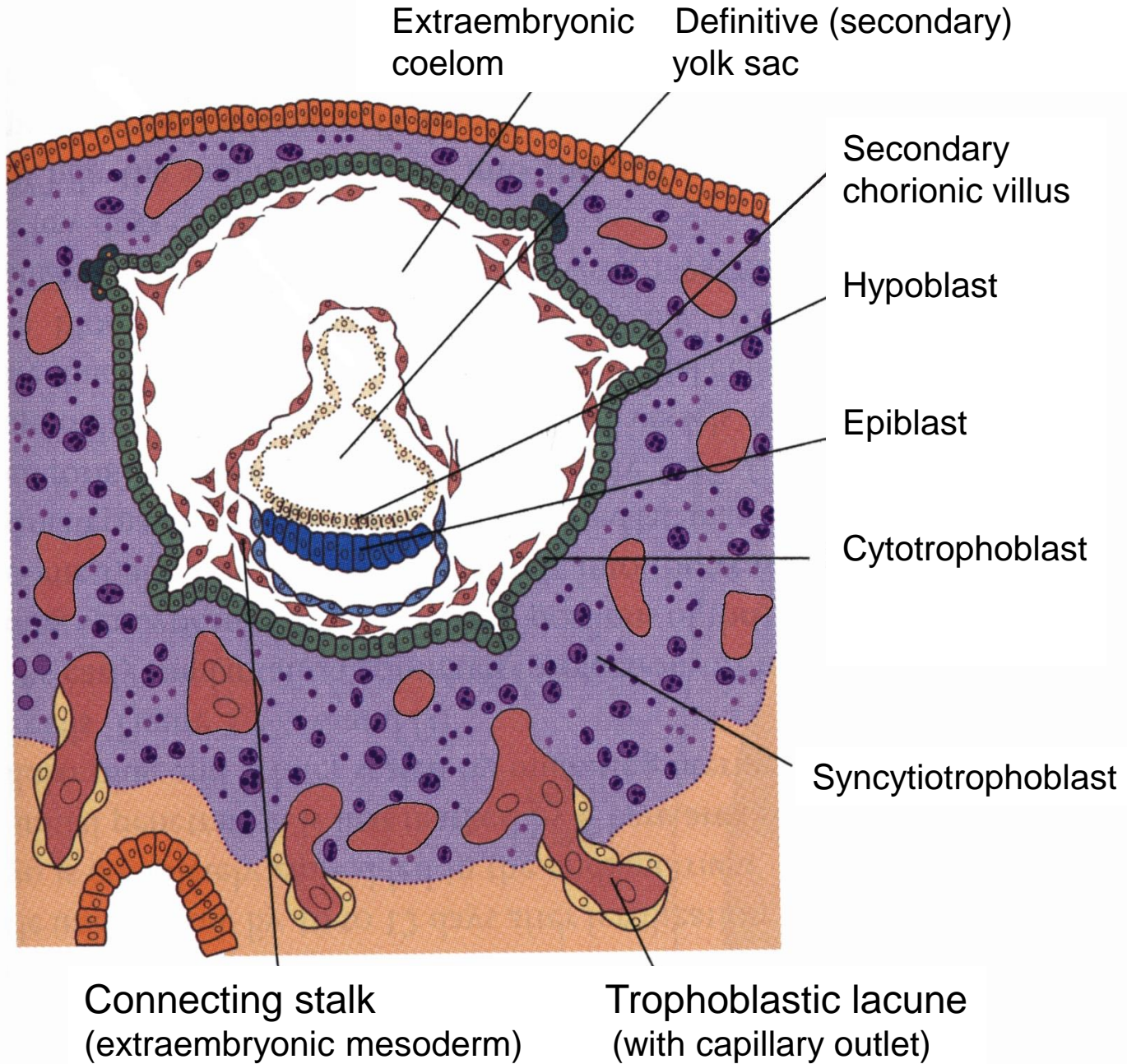

DORSAL SIDE OF GERM DISC – DAY 14

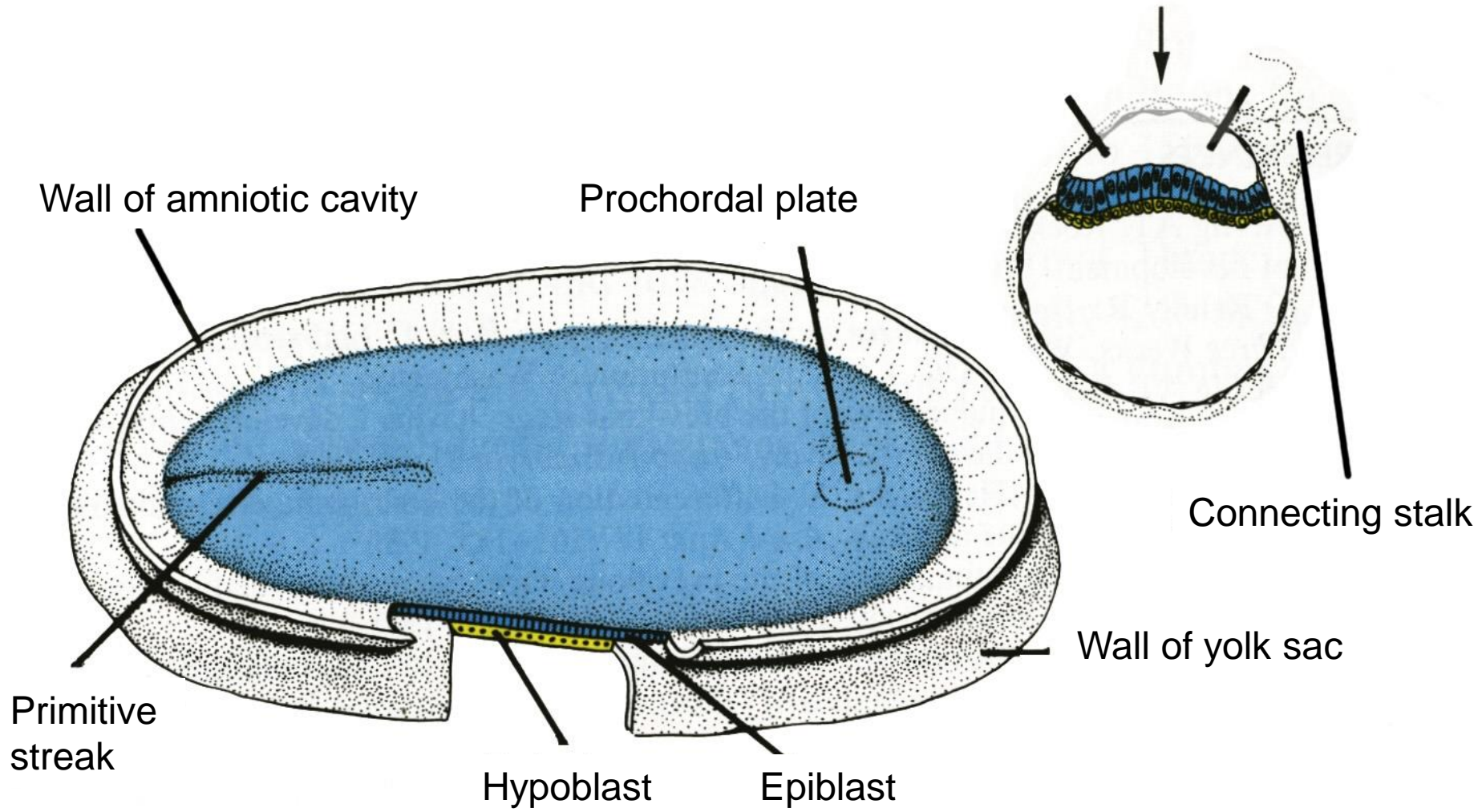

GERM DISC - DAY 16

A – view on dorsal side:



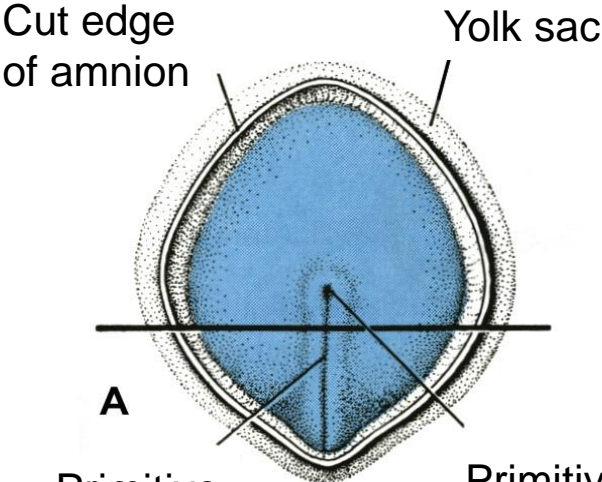

B – transverse section through germ disc:



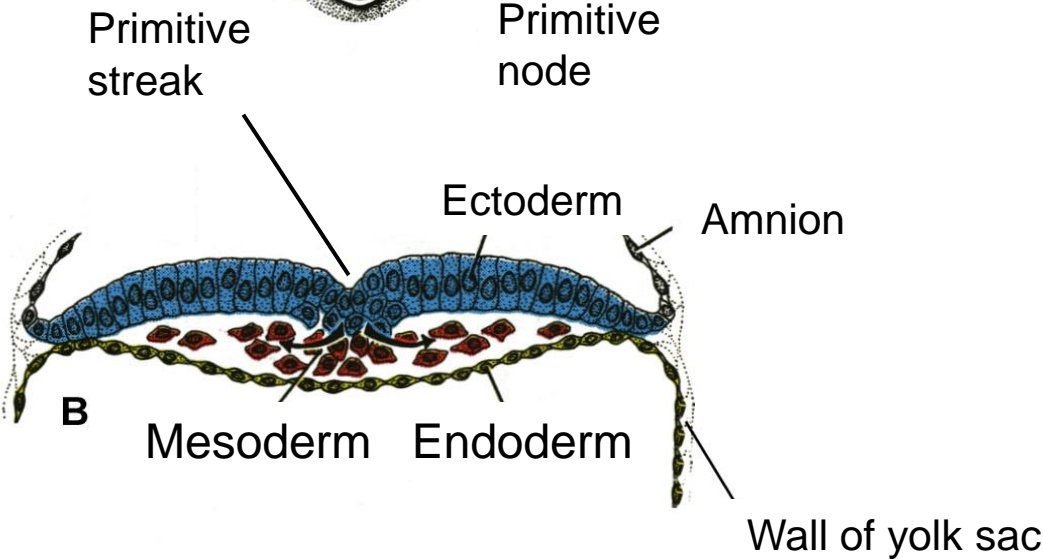

GERM DISC - DAY 16

A – view on dorsal side

B – longitudinal section

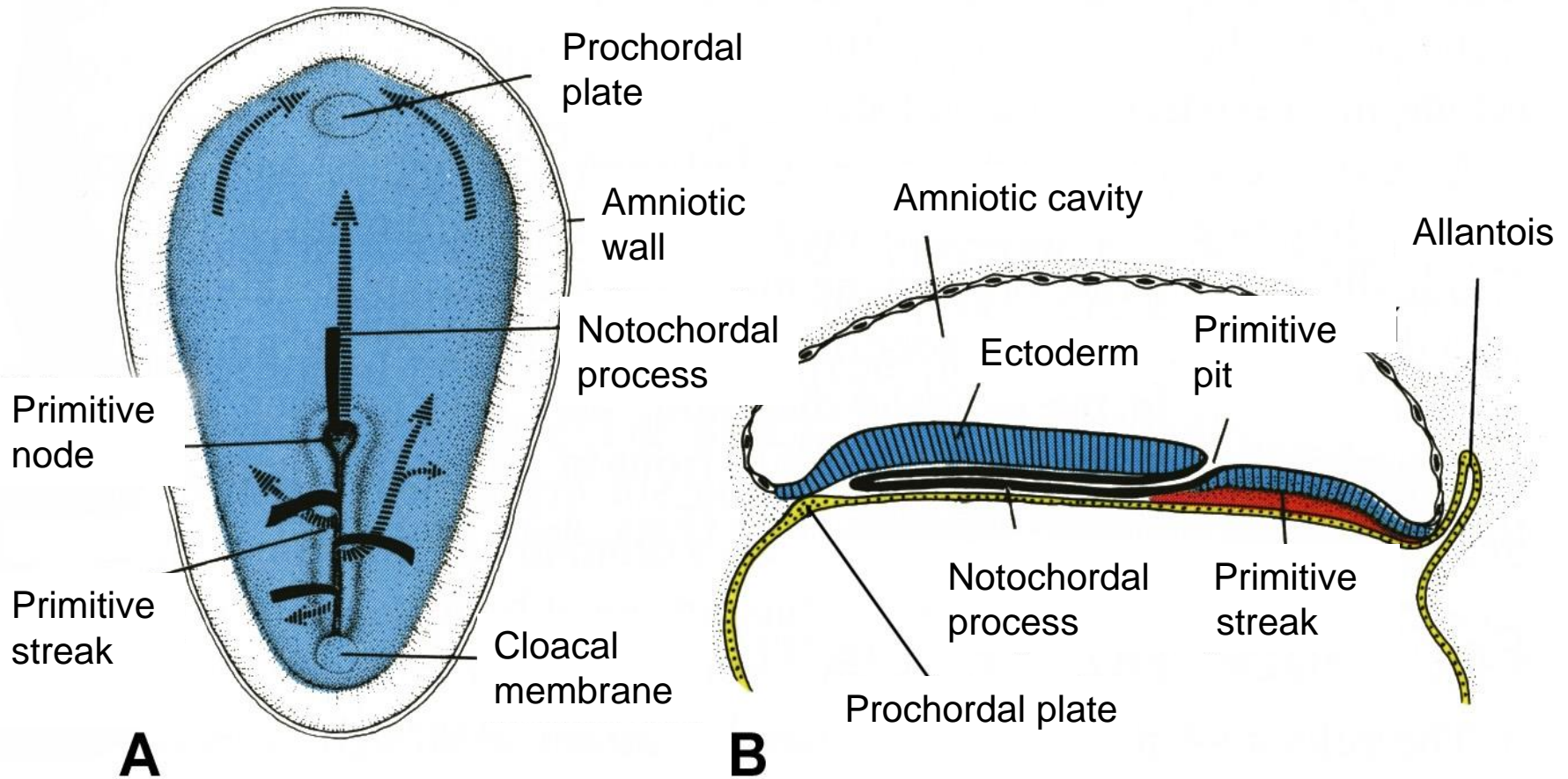

GERM DISC - DAY 17

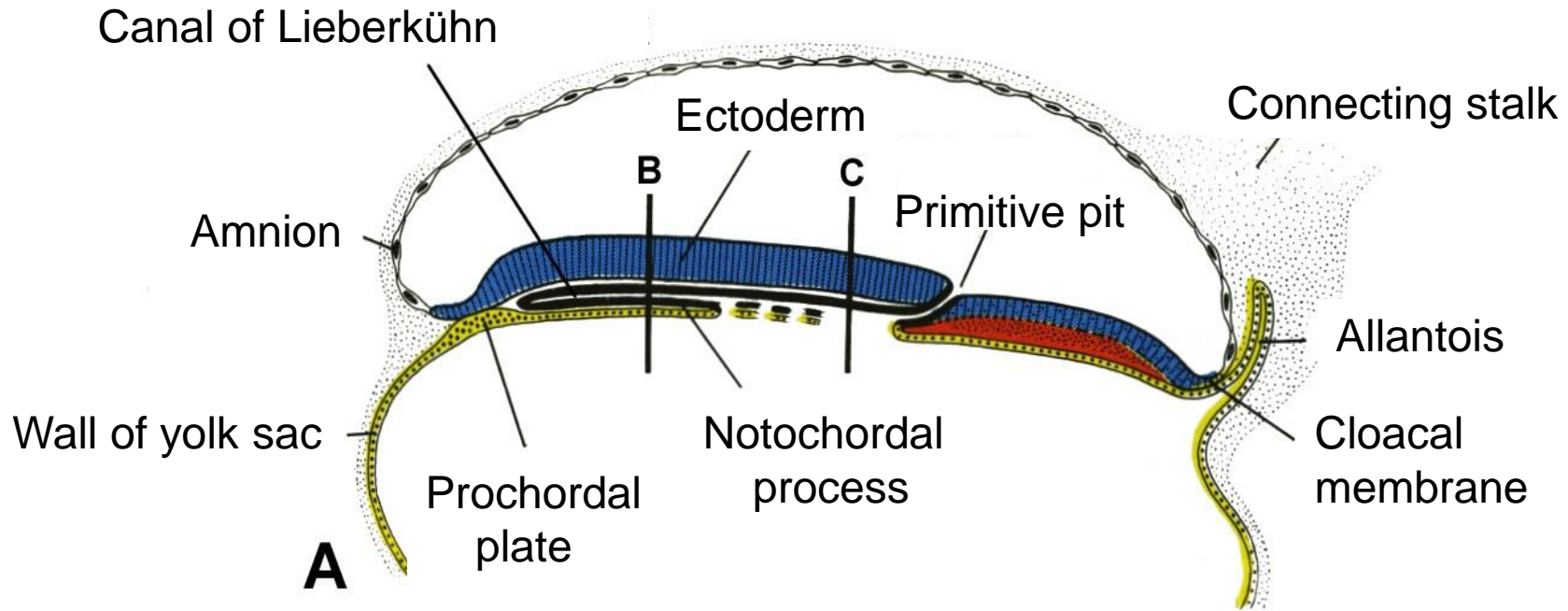

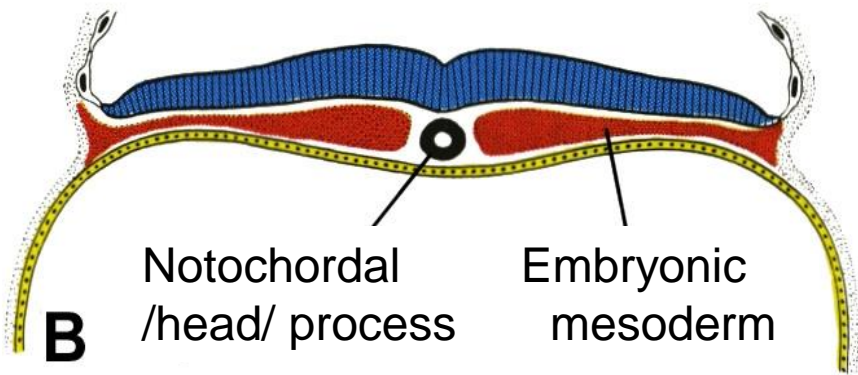

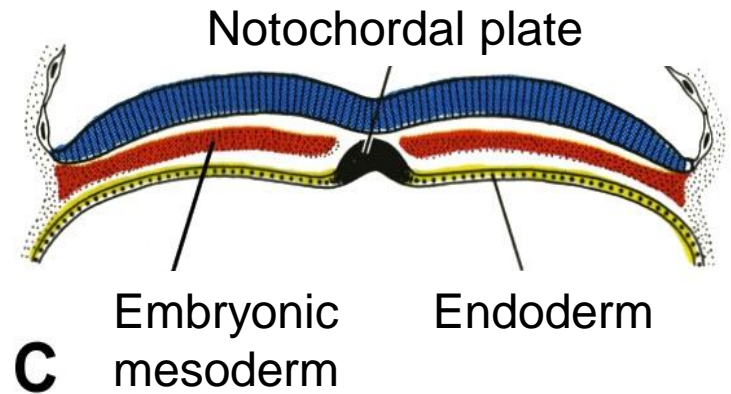

A – longitudinal section, **B**, **C** – transversal sections

DIFFERENTIATION OF MESODERM



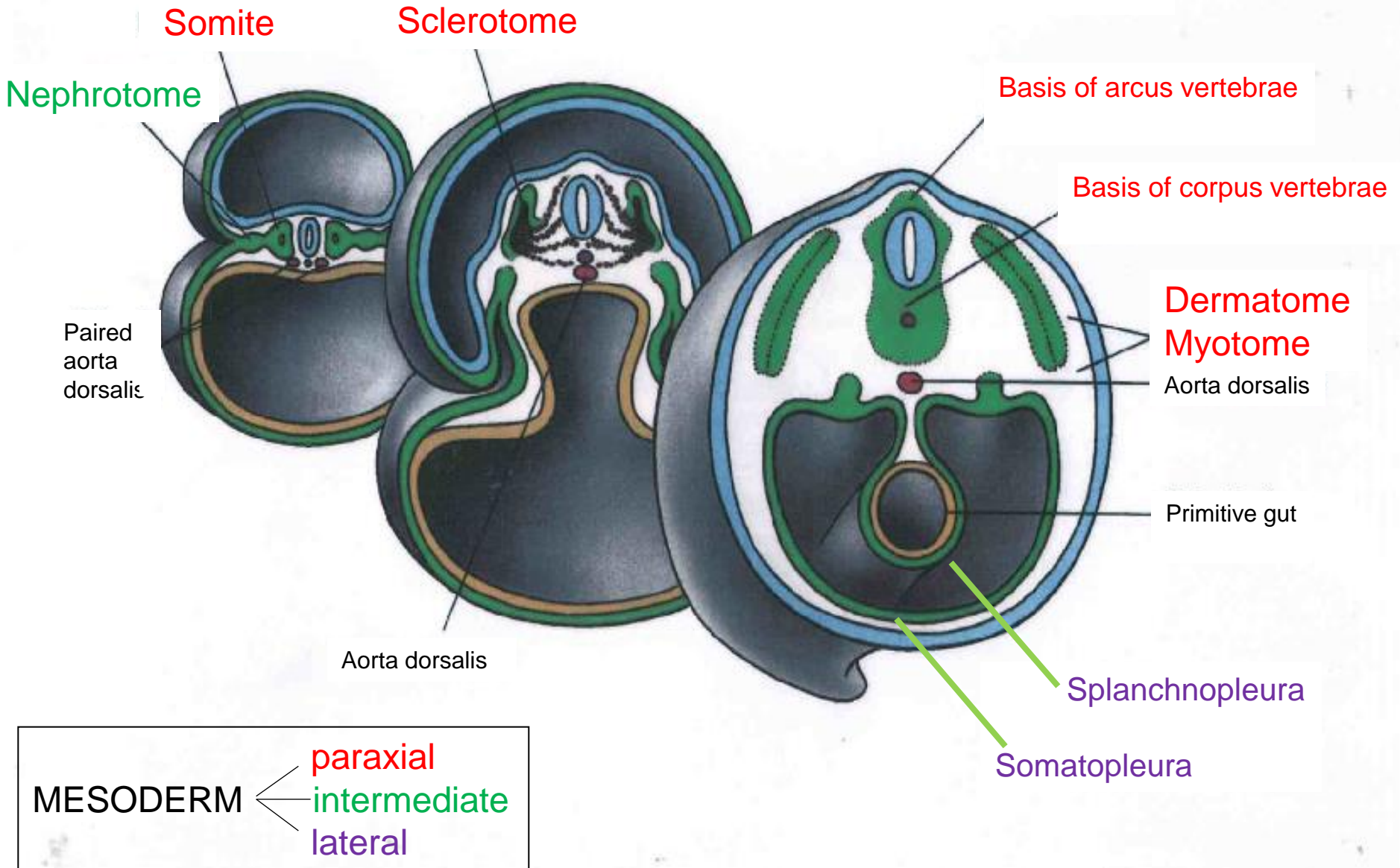

EMBRYO



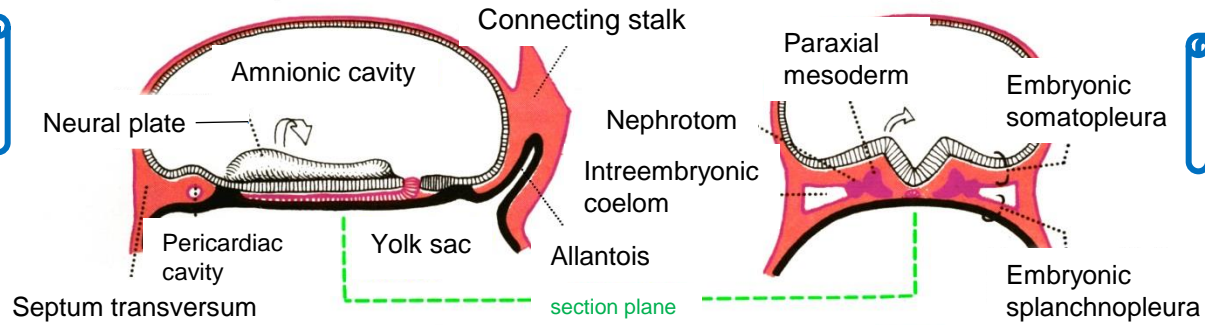

FLEXION





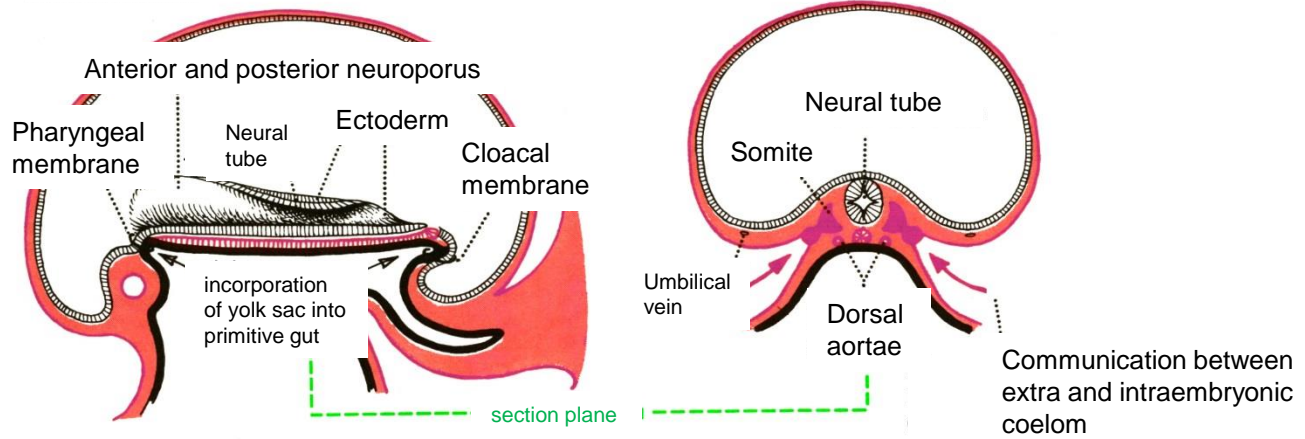

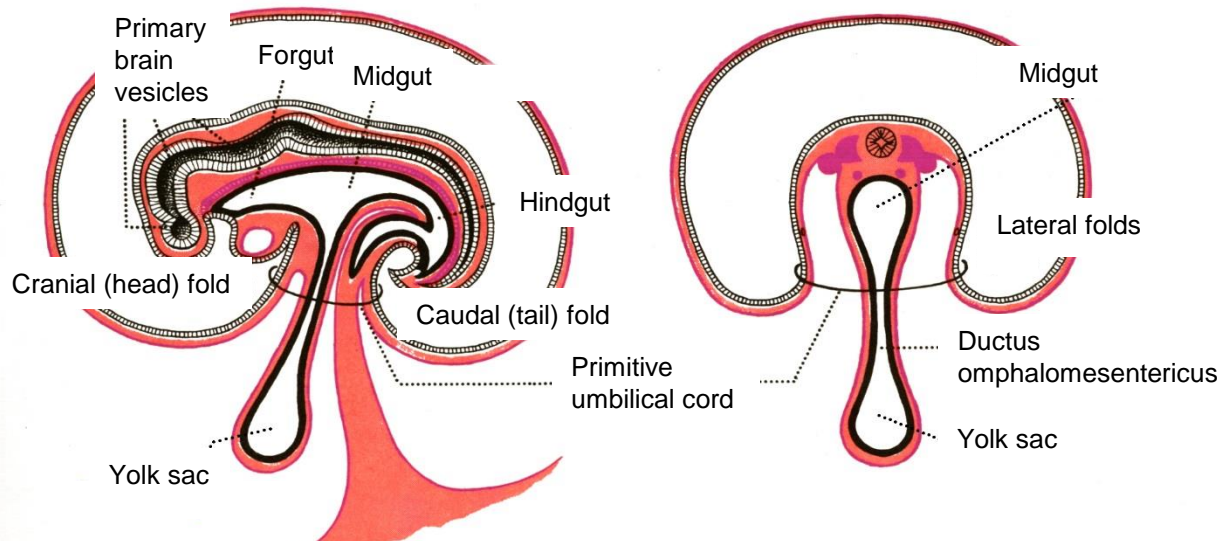

EMBRYOLOGY

Set of embryological images I, II