## PROTOCOL-TELENCEPHALON

1) Describe the functional cortical areas:

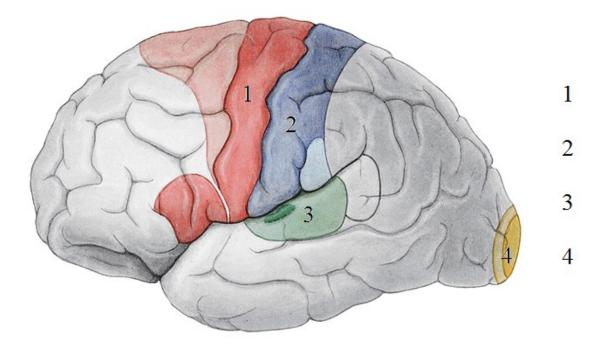

2) Mark capsula interna in the picture:

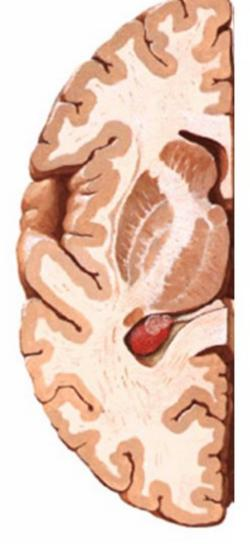

3) Describe the picture:

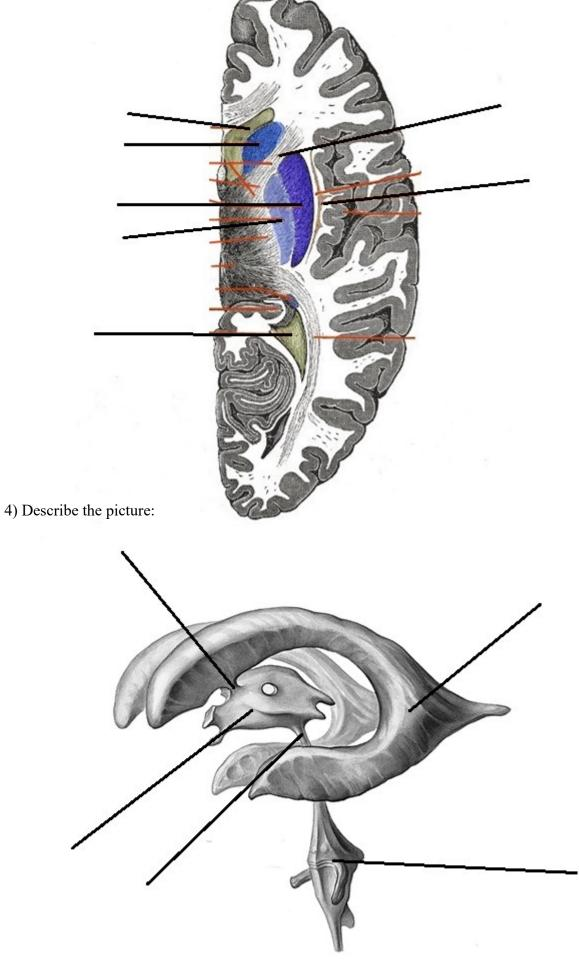

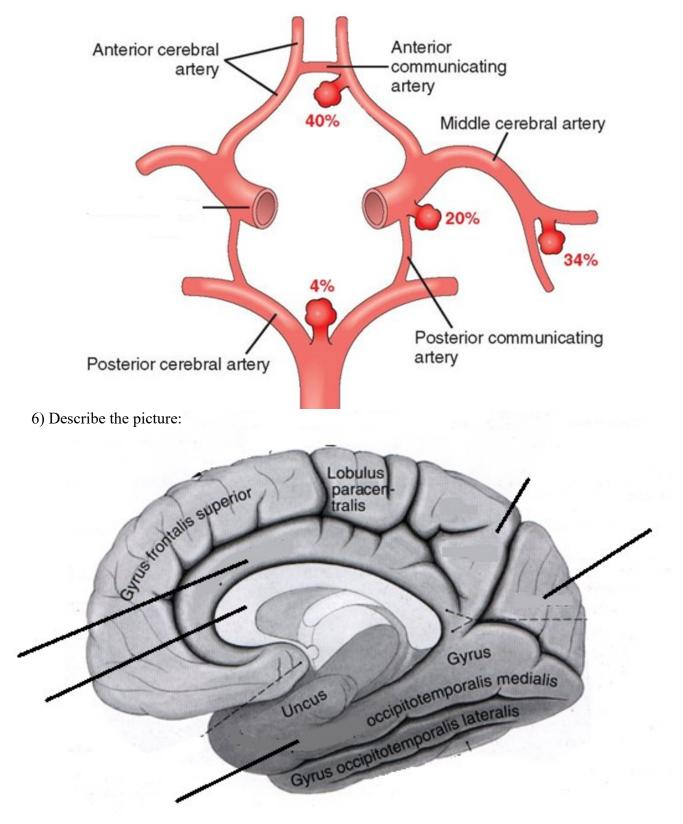

5) What is the name of this structure? Complete the description:

7) Describe the parts of the limbic system:

