PROTOCOL-ANS

1) Describe the picture

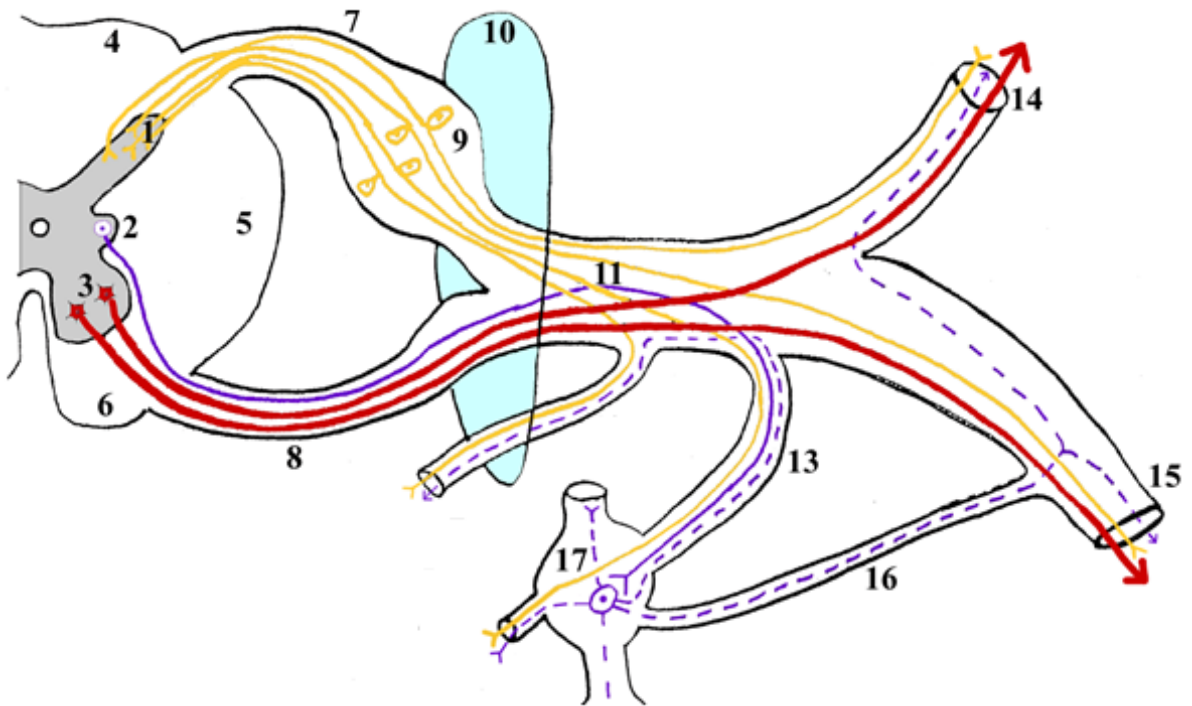

2) Which ganglion is sympathetic and which parasympathetic?



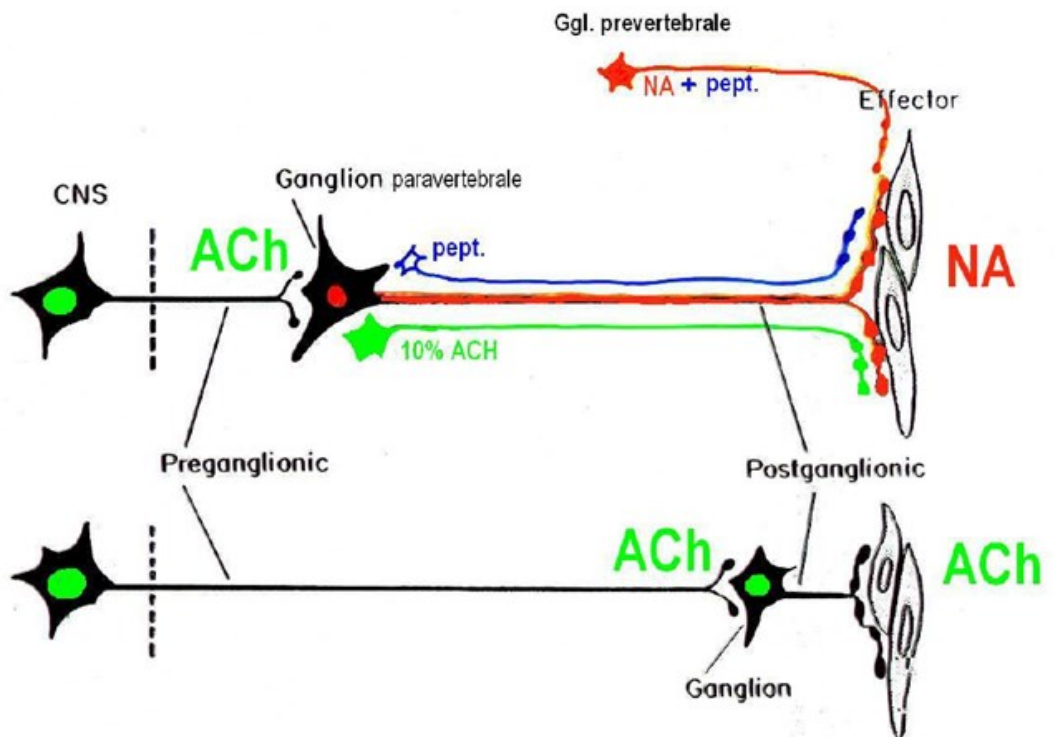

- 3) Parasympathetic information for which gland are transferred through this ganglion?
And what's the name of this ganglion?

BRANCHES:



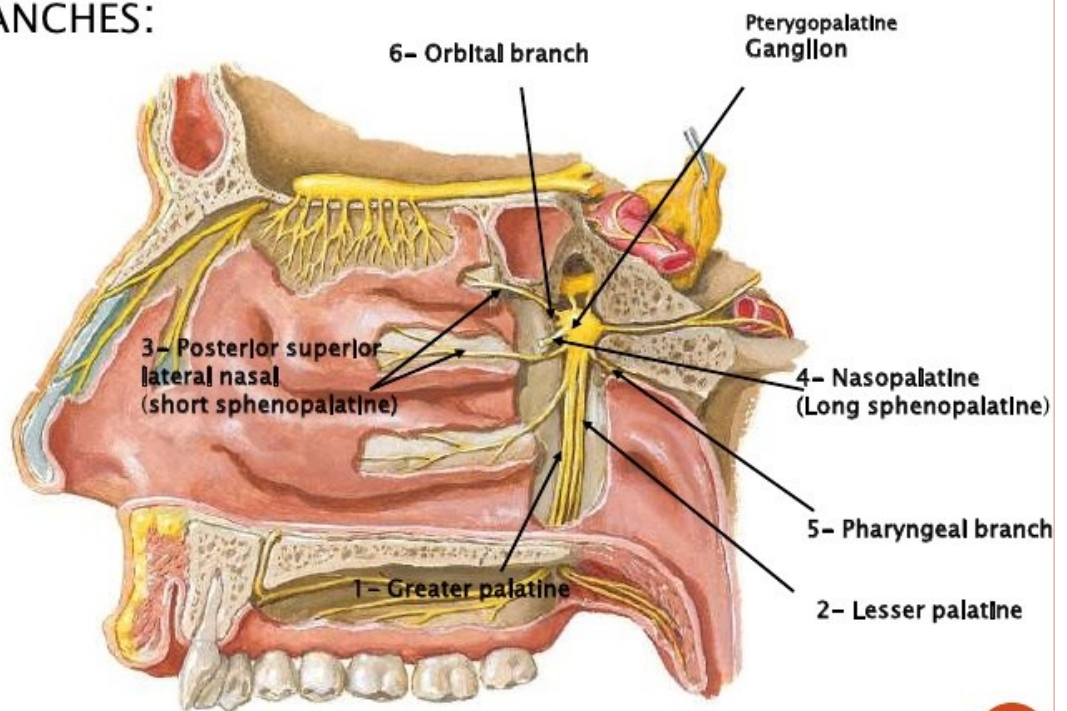

- 4) What is the name of this structure and where (in which space) we can find it?

