#### Lecture 4

# Reproductive biology and Embryology

- Early embryo cleavages
- Implantation
- Somatic nuclear transfer

   cloning
- Gastrulation
- Extraembryonal structures
- Fetal membranes
- Placenta

## **Fertilization**

# **Zygote formation and the first cleavages**

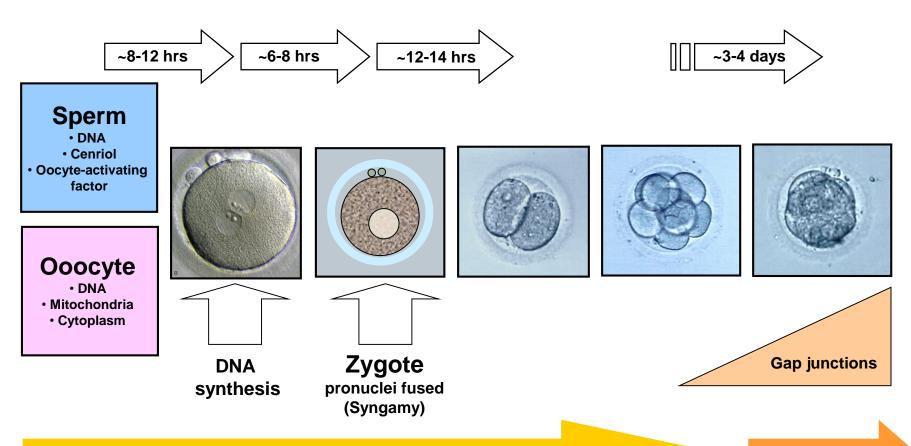

Oviduct

Uterus

# **Blastocyst formation**

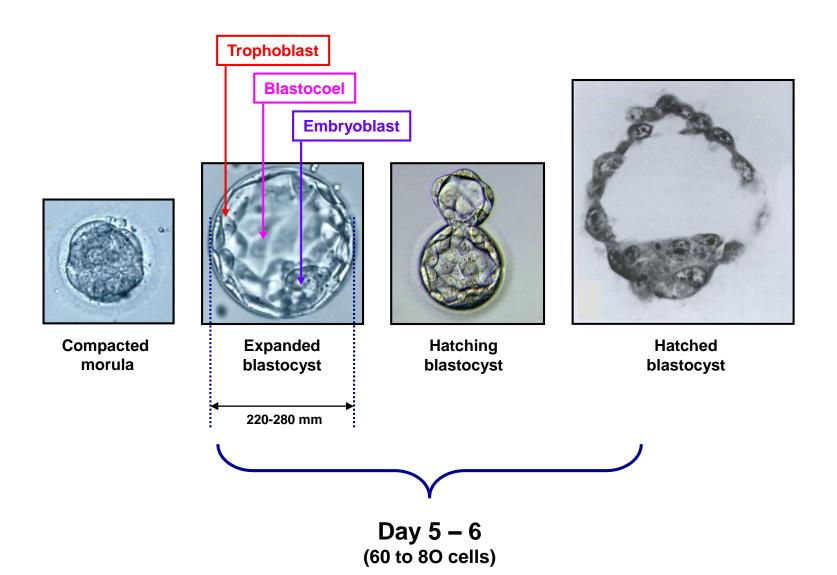

# Early embryogenesis of human embryo



Dr. Zuzana Holubcová Dept. Histology and Embryology + REPROFIT, Brno

# A potency of oocyte cytoplasm

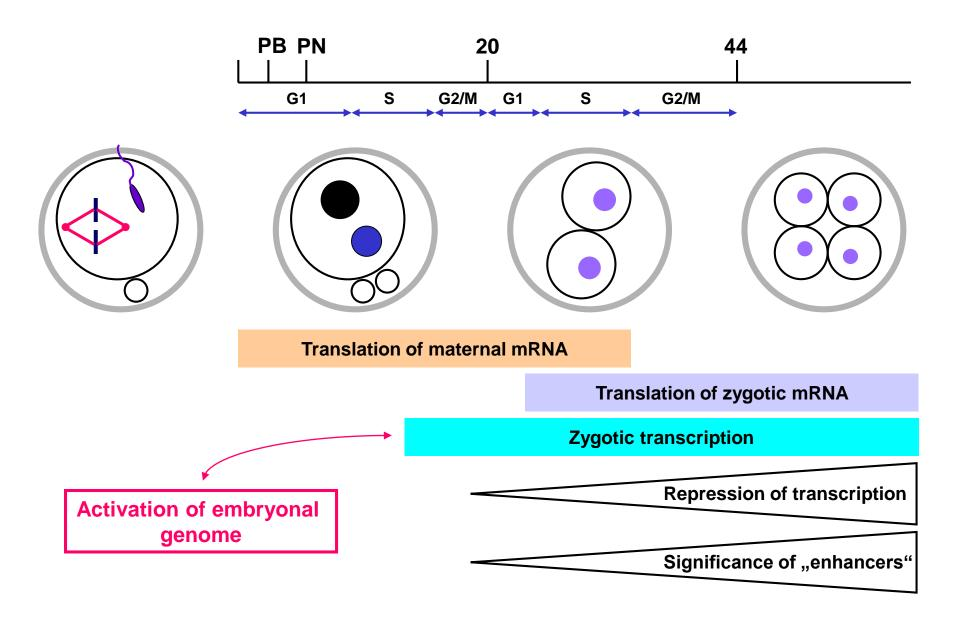

#### **Activation of embryonal genome**

#### It is not a single discrete event

(first signs occur in zygote, in man it reaches its maximum in 4- to 8-cell embryo)

Two types of transcripts

Transcrips that replace degraded maternal mRNAs

Novel transcripts that underlie new pattern of gene expression

It is "responsible" for establishment of totipotency of blastomeres

&

It represents phenomenon known as genome REPROGRAMMING

## **Nuclear transfer (cloning) - principle**

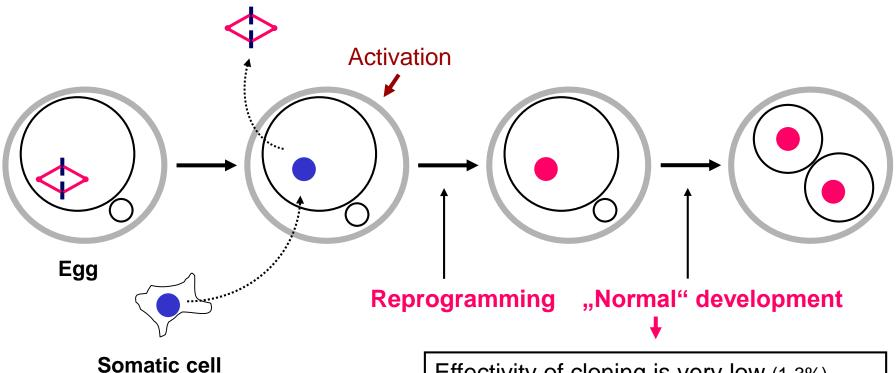

Effectivity of cloning is very low (1-3%)

Reprogramming is slow and most likely incomplete (as the result, gene expression is often abnormal)

Effectivity of reprogamming depends on many factors (type of somatic cells, position in cell cycle phase, ...)

## **Blastocyst implantation**

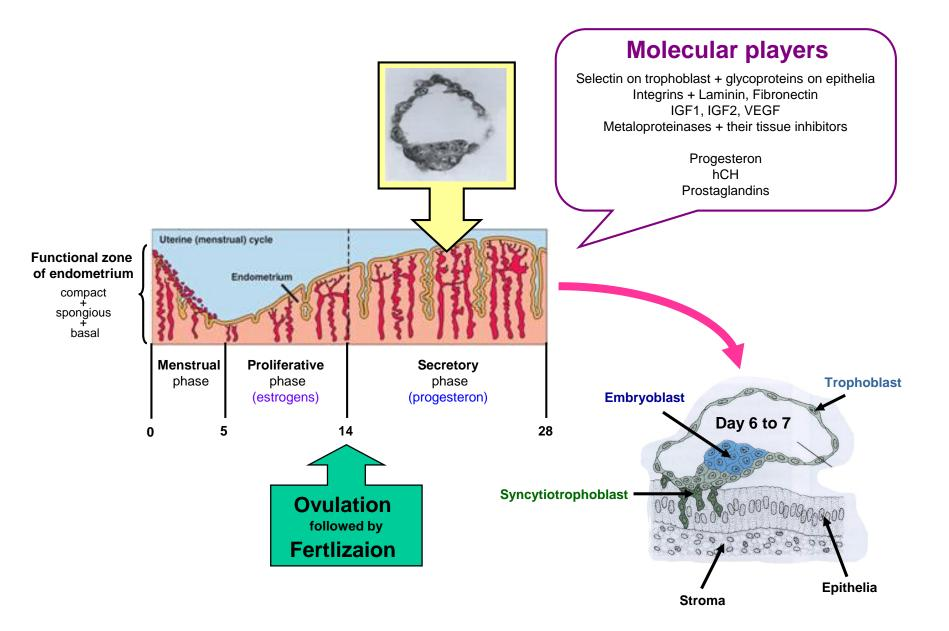

# **Blastocyst implantation**

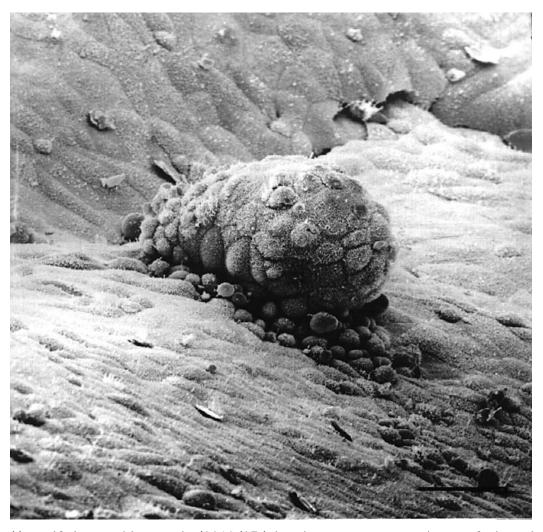

http://myselfishgenes.blogspot.hu/2013/05/what-happens-to-my-embryos-if-they-do.html

# Blastocyst impantation – place of implantation

**Normal** (posterior / anterior wall of uterus)

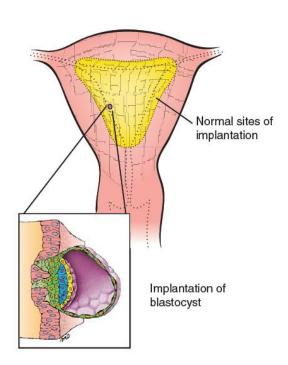

#### **Abnormal**

(0,25 až 1%of all implantations)

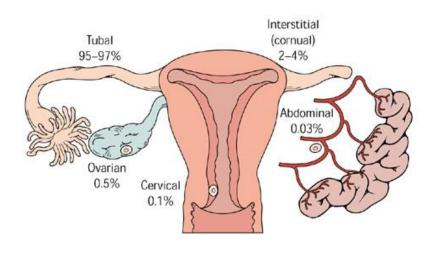

## Early development – The second week (1)

#### Completion of implantation + Further embryo development

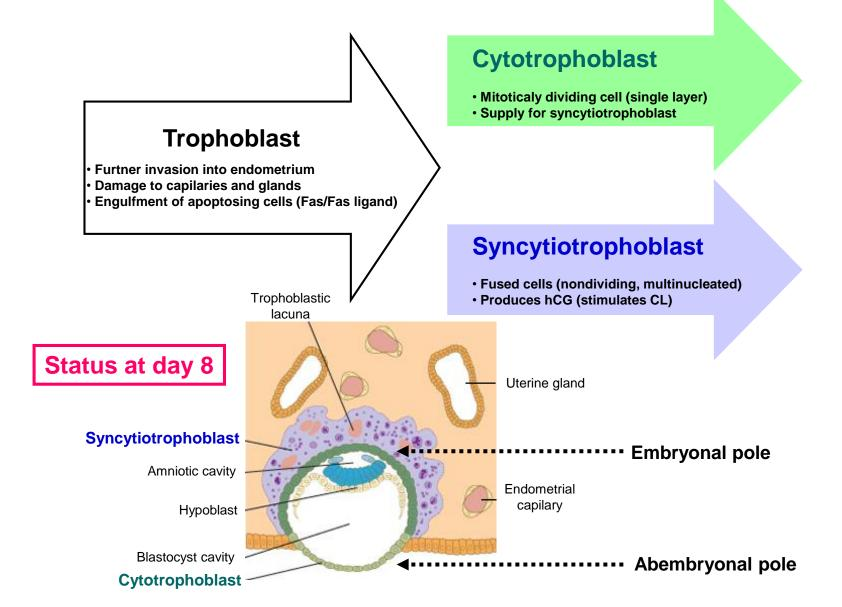

## Early development – The second week (2)

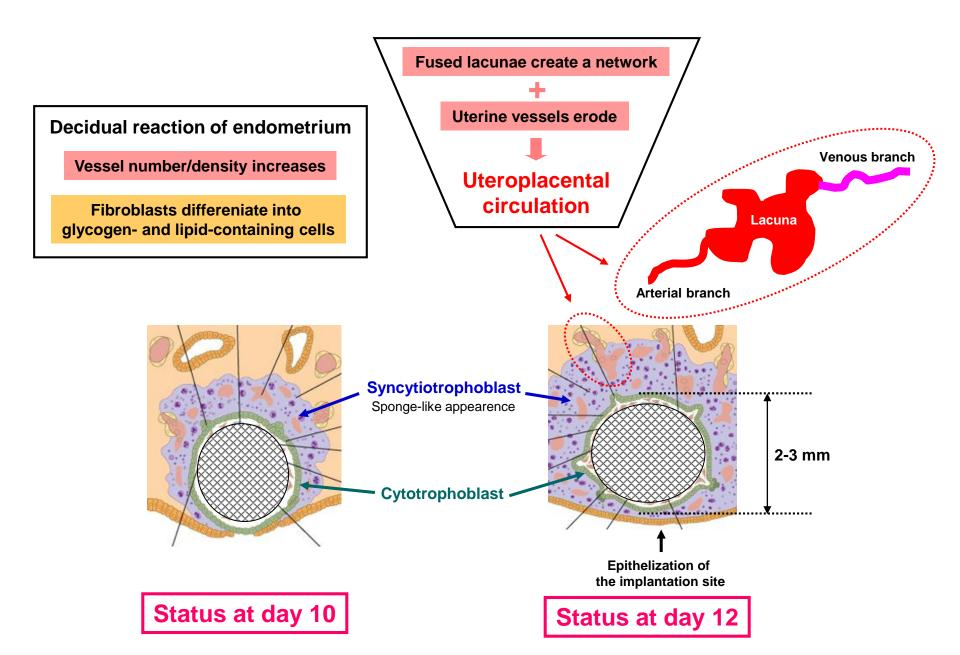



# **Human Embryonic Stem (hES) Cells**

(Thompson et al, 1998)

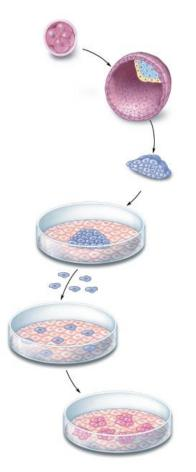

Early embryo at blastocyst stage

**Isolated embryoblast (ICM - Inner Cell Mass)** 

Isolated embryoblast after placing to in vitro conditions (+ feeder cells + FGF2)

Propagation in culture by enzymatic disaggregation (repeated passaging)

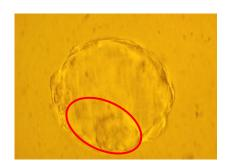

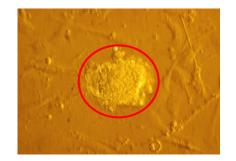

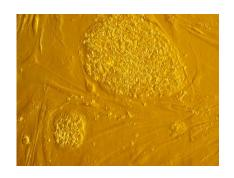

#### **Derivation of postmeiotic germ cells from hESC**

**Prof. Harry Moore, University of Sheffield, 2009** 

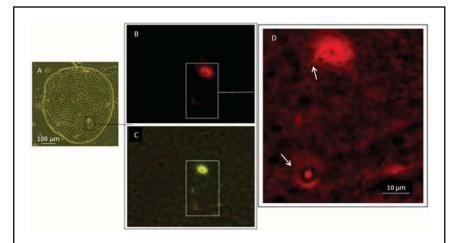

- B) C-KIT
- C) I-97 antigen
- D) Cells with condensed chromatin and signs of flagellum

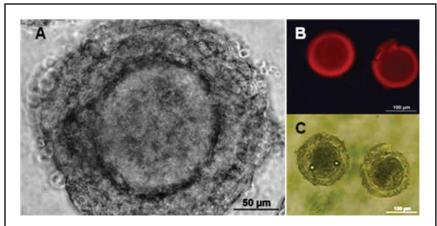

Structures that are highly reminiscent to oocyte-granulosa complexes (zona pellucida is not developed)

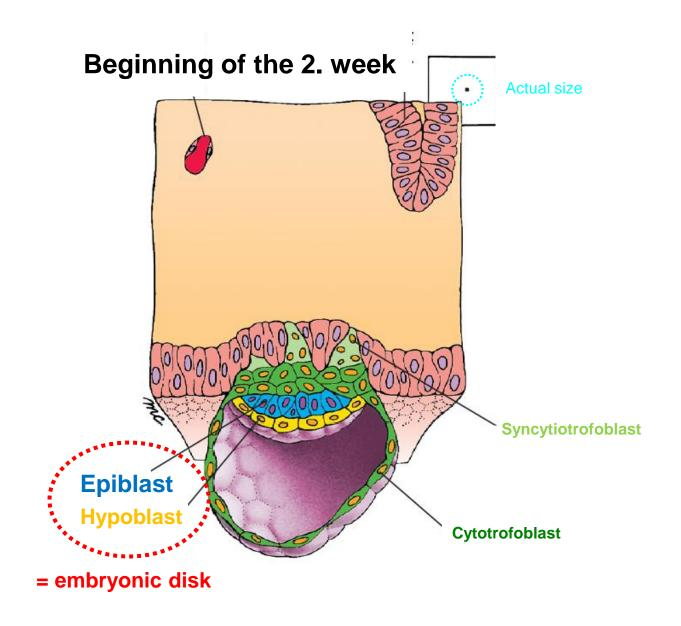

Day 8 to 9

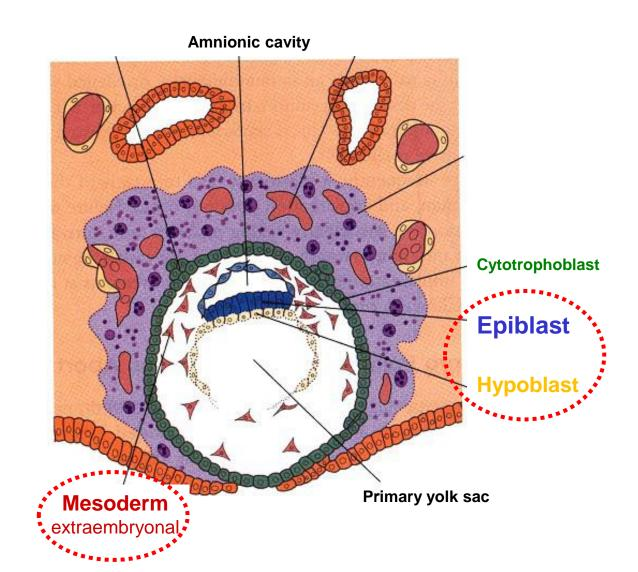

#### Embryonic disk – first at day 6 to 7

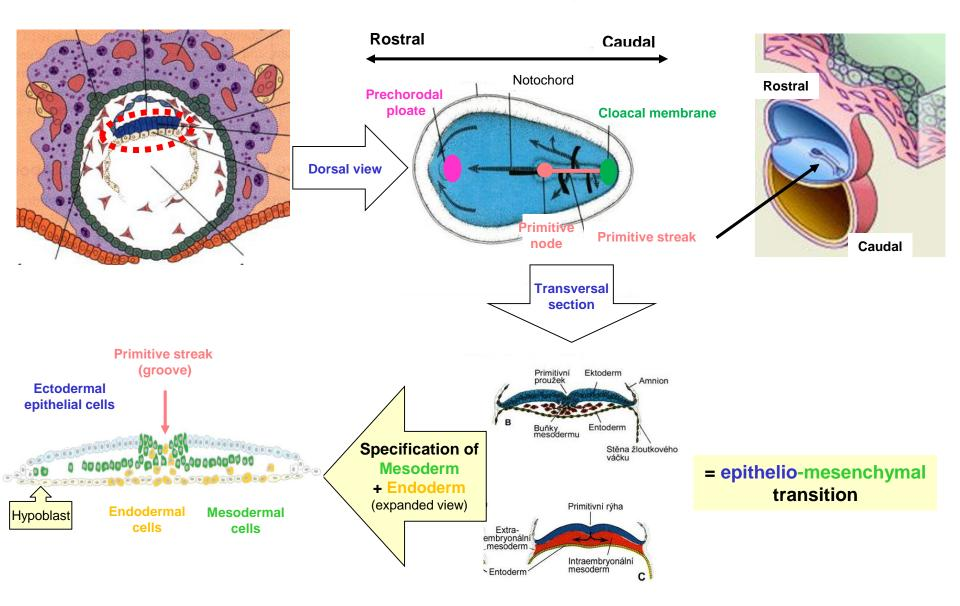

Day 9 - primary yolk sac

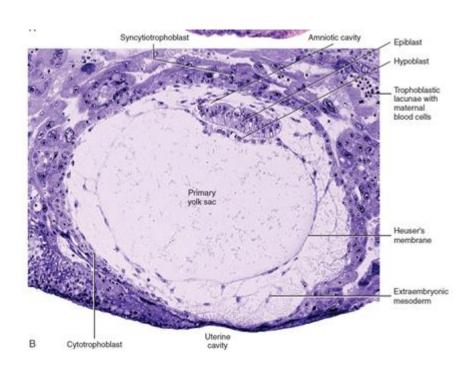

Day 12 - 13

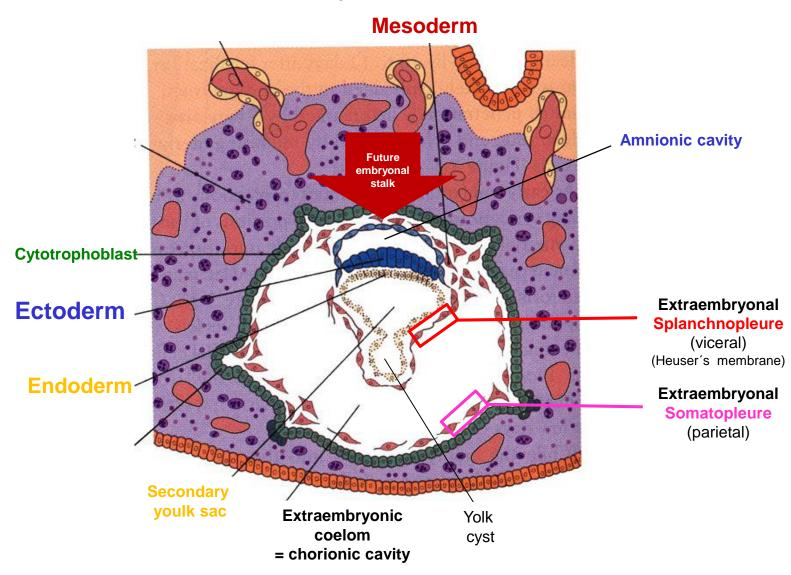

## Extraembryonal structures – yolk sac 1

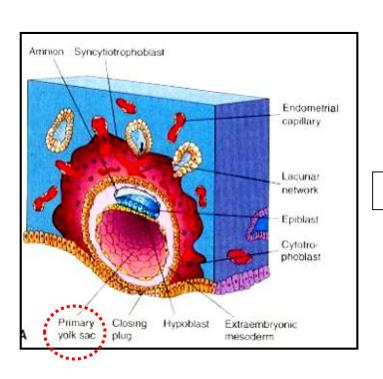

#### End of the 2. week

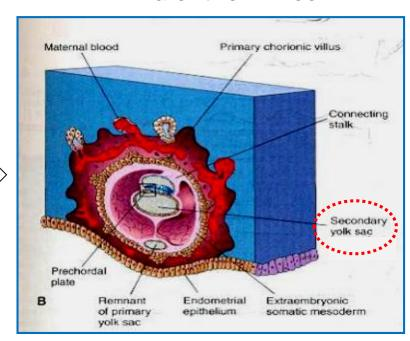

Wall of secondary yolk sac = endoderm + mesoderm

Heuser's membrane

# Extraembryonal structures – yolk sac 2

approx 8. week

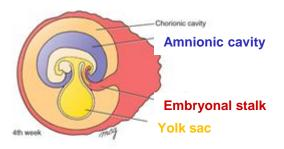

#### Functions of yolk sac:

- does not contain yolk (oligolecithal egg)
- 3. week hematopoesis (since 6. week in liver)
- 3.- 4. week- PGC
- 4. week incorporation into primitive gut
- since 6. week loss of link to gut obliteration
- · abnormal persistence Meckel diverticle

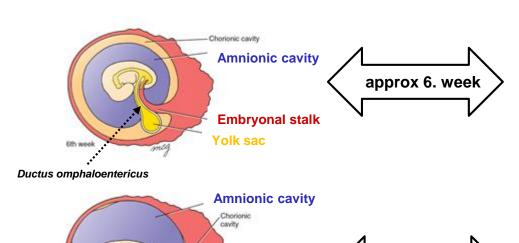

**Embryonal stalk** 

Yolk sac

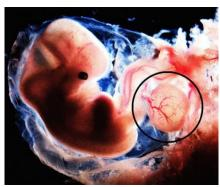

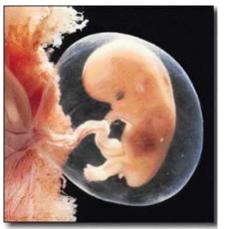

#### **Extraembryonal structures – alantois**

Beginning of the 3. week - diverticle of caudal wall of yolk sac

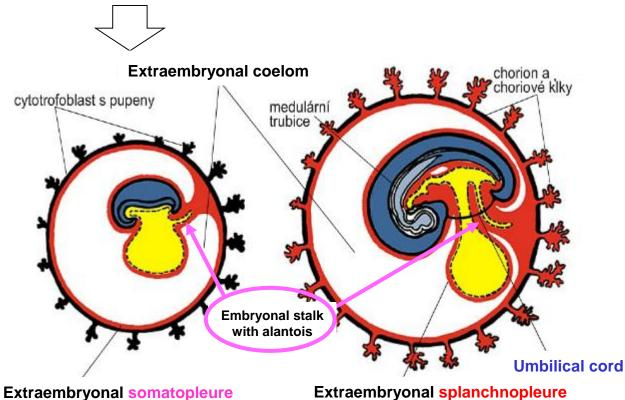

#### **Functions:**

- In humans rudimentar structure
- vessels of alantois umbilical vein and arteries
- 2. month extraembryonal part degenerates
- 3. month intraembryonal part urachus (link to urinary bladder)

#### Extraembryonal structures – amnion (internal fetal membrane)

thin, transparent = flat simple ectodermal epithelium + extraembryonal mesoderm (somatopleure)

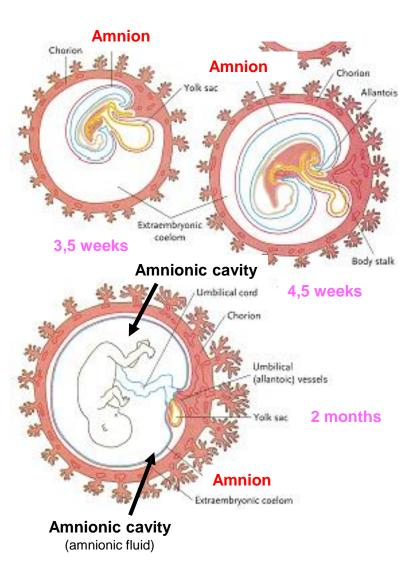

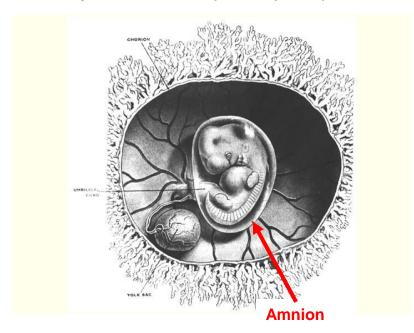

#### Amnionic fluid:

- 99% water; 800 až 1000 ml in the last month of pregnancy
- source = diffusion from endometrium through amniochorion
- source = transfer through placenta
- source = transfer through skin of fetus
- source = excretion by fetal kidneys (since 11. week)
- very fast turnover passage via fetus (digestive + respiratory tracts)
- function free movement without adhesion (space for symmetrical growth)
- function barrier (temperature, mechanical damage, infection)
- function chemical homeostasis

## Extraembryonal structures – chorion (external fetal membrane)

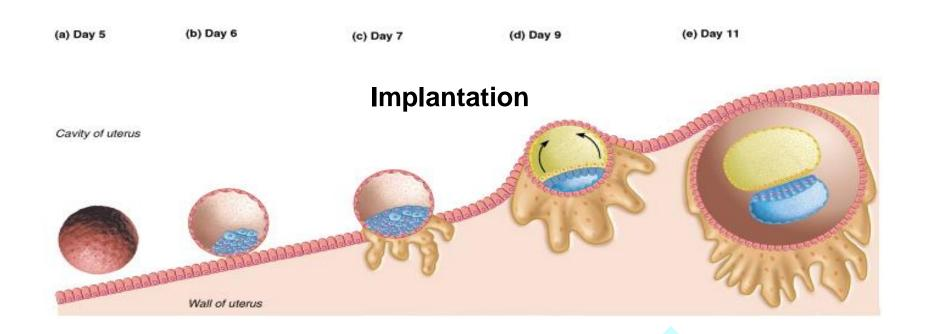

Copyright @ Pearson Education, Inc., publishing as Benjamin Cummings.

Syncytiotrophoblast invades into surrounding stroma

# Extraembryonal structures – chorion – chorionic villi

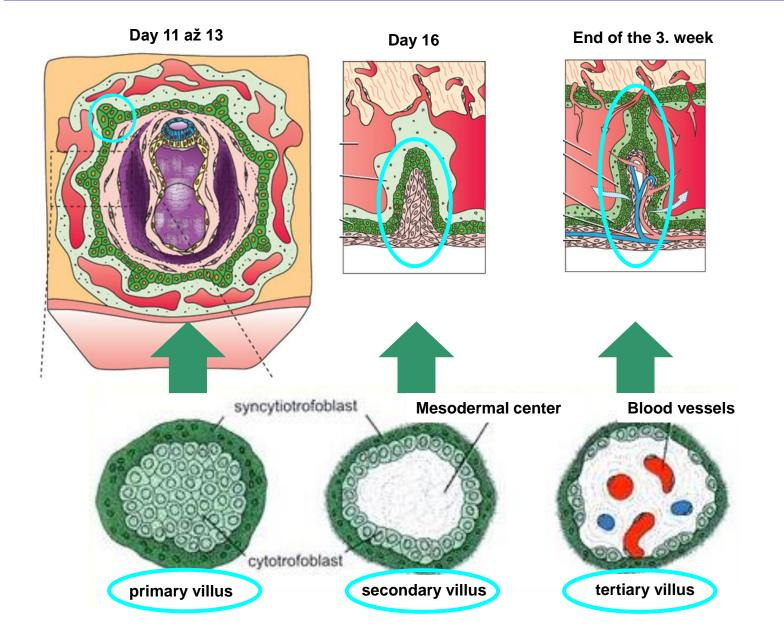

# Extraembryonal structures – chorion – expansion of amnion

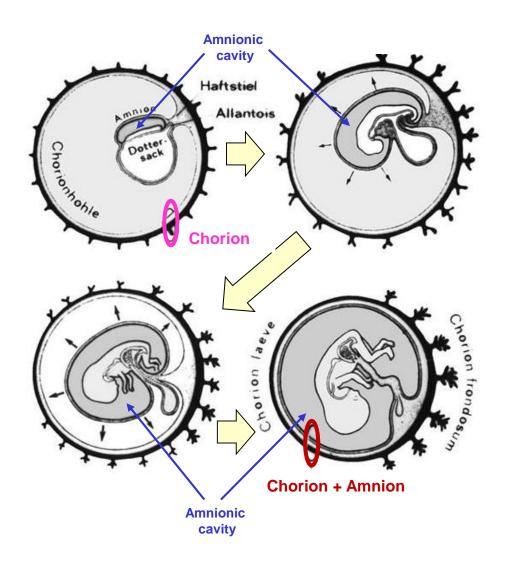

# Extraembryonal structures – growth of amnion and chorion

CHORION = cytotrofoblast + mezoderm (ex.) AMNION = mezoderm (ex.) + ektoderm

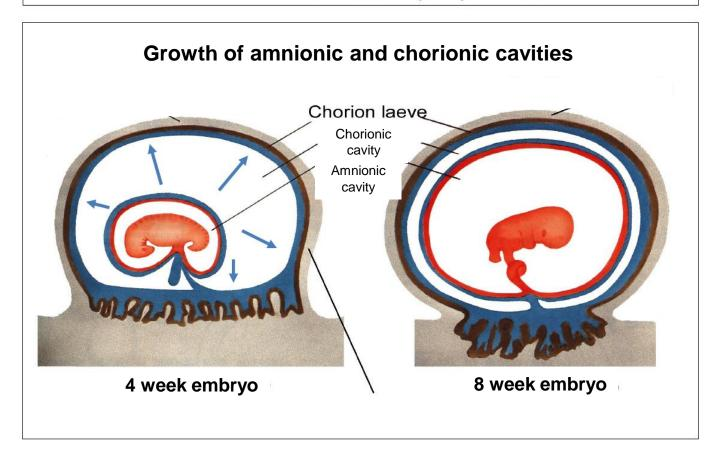

# Extraembryonal structures – chorion – *frondosum x laeve*

Ch. frondosum – vilous Ch. laeve - smooth

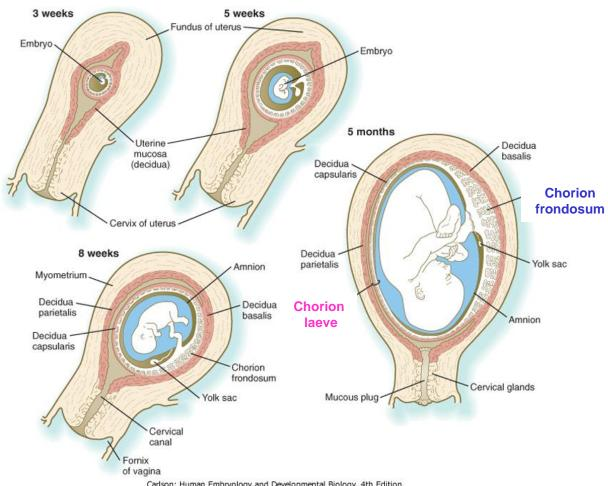

Carlson: Human Embryology and Developmental Biology, 4th Edition.
Copyright © 2009 by Mosby, an imprint of Elsevier, Inc. All rights reserved.

## Extraembryonal structures – chorion – decidua

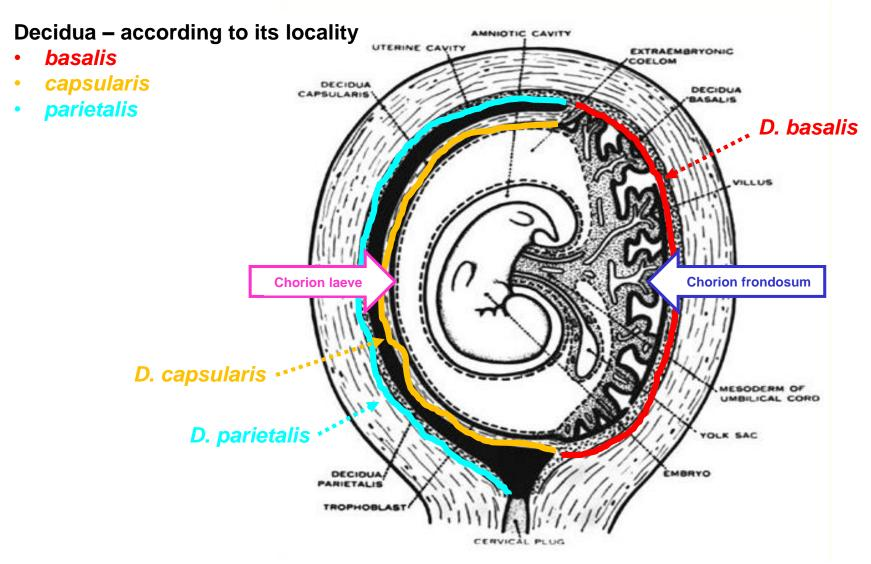

Decidua basalis – between embryo and myometrium

Decidua capsularis – between embryo and uterine cavity (becomes thinner)

Decidua cparietalis – opposite wall of uterus

# Extraembryonal structures – chorion – decidua

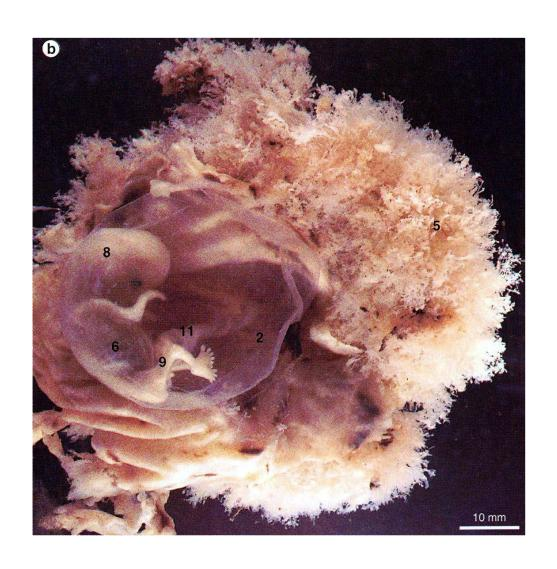

#### Extraembryonal structures – chorion – placenta

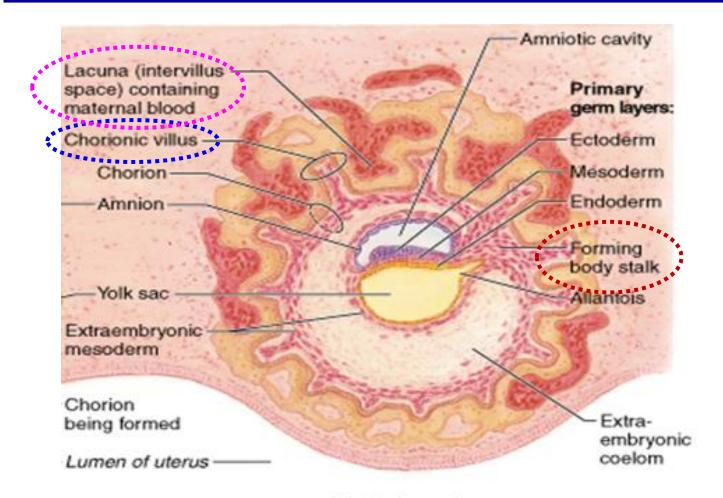

(c) 16-day embryo

Chorionic villi - finger like projection of embryonic tissue that come in contact with bleeding endometrium Decidual cells – fibroblast of endometrium (large, cuboidal, very active proteosynthesis)

Placenta – thick disk made by decidua and chorionic villi (formed at the start of month 4) discoid 15 – 20 cm 400 – 600 g

# **Placenta**

# 1111 CATALON CONTROL C

#### **Discoidalis + Hemochorialis**

- pars fetalis chorion plate, chorion villi (anchored, free = terminal)
- pars materna decidua basalis
- intervilous spaces develop from lacunes

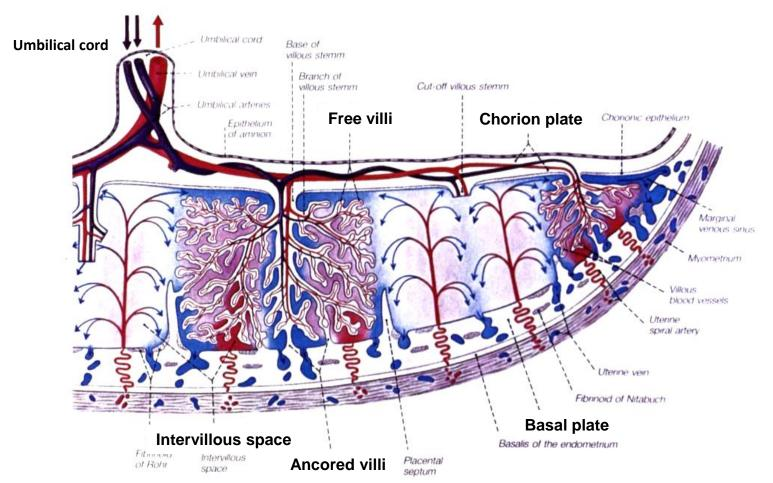

#### Placenta – blood circulation

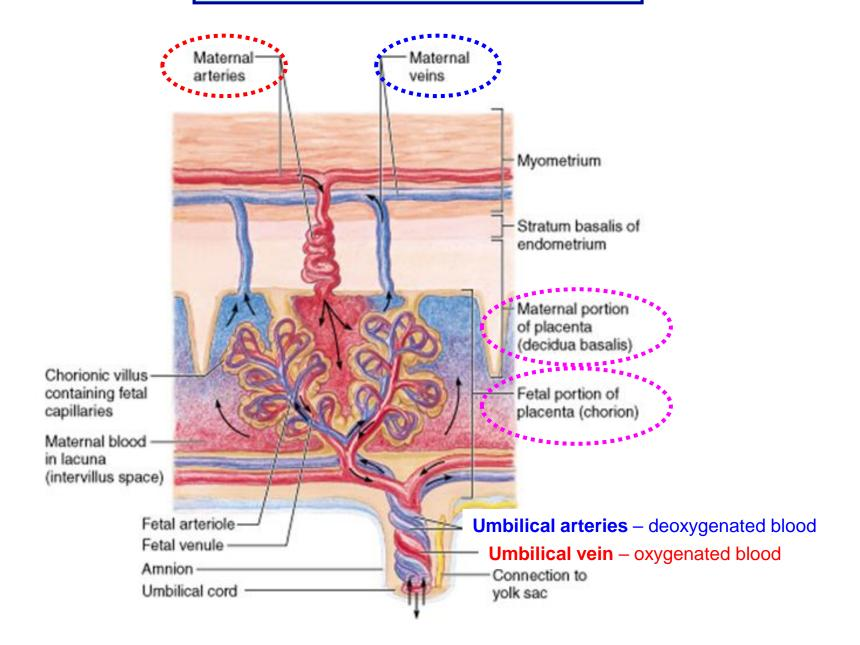

# Placenta – terminal villi

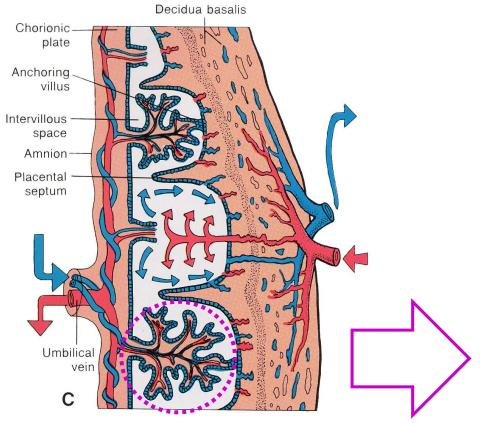

#### Terminal villi – human – end of pregnancy

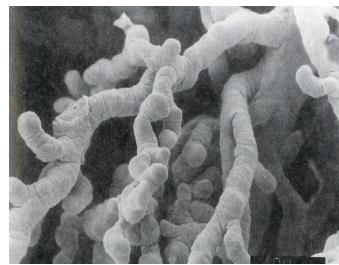

#### Placenta - fetomaternal barrier 1

Terminal villi - human - end of pregnancy

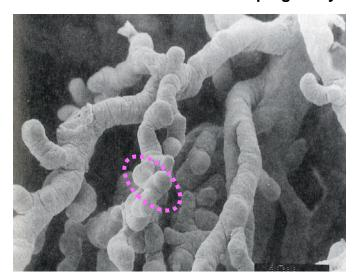



#### **Barrier = 5 elements**

- Endothelium of fetal capilaries
- Basal membrane of endothelium
- Mesenchyme of villi (extraembr. mesoderm)
- Basal membrane of trophoblast cells
- Cells of cyto- a syncytio-trophoblast

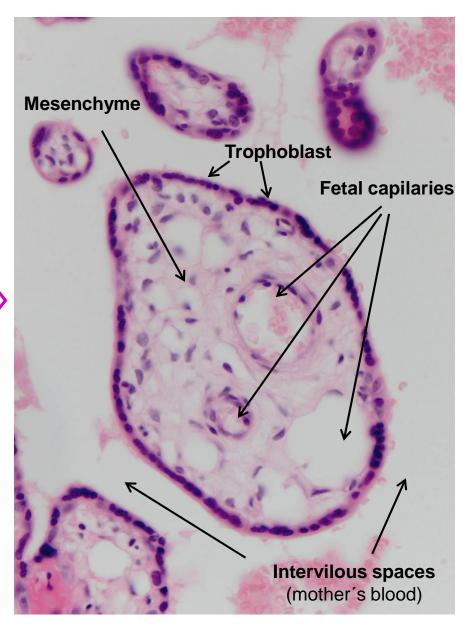

since month 5 cytotrophoblast looses its continuity

#### Placenta - fetomaternal barrier 2

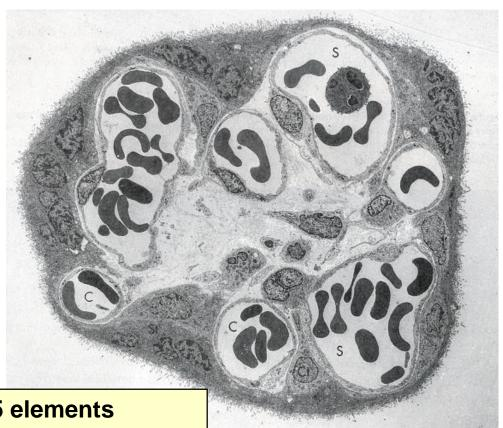

#### Barrier = 5 elements

- Endothelium of fetal capilaries
- Basal membrane of endothelium
- Mesenchyme of villi (extraembr. mesoderm)
- Basal membrane of trophoblast cells
- Cells of cyto- a syncytio-trophoblast

since month 5 cytotrophoblast looses its continuity

# Placenta - cotyledons

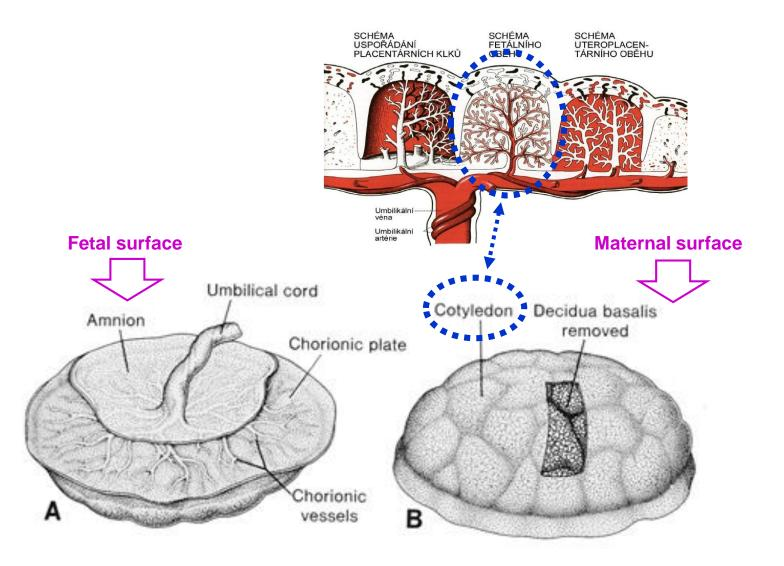

#### Placenta – umbilical cord 1

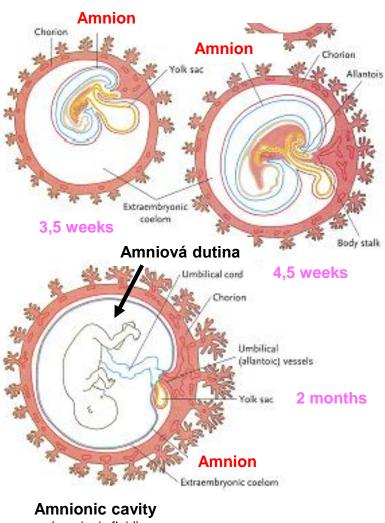

(amnionic fluid)

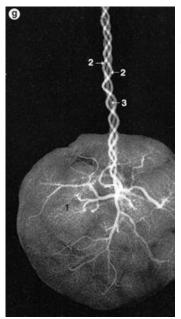

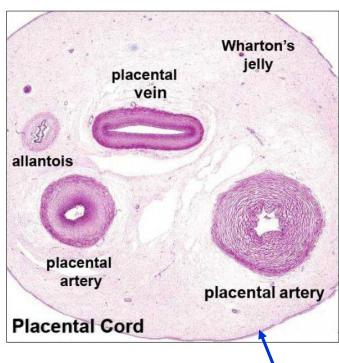

- diameter 1,5 to 2 cm
- length 50 to 60 cm
- 1x vein + 2x artery (spiral organization)
- Wharton's jelly loose connective tissue

**Amnionic ectoderm** 

#### Placenta – umbilical cord 2

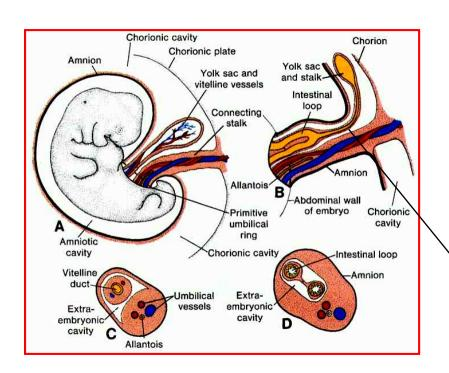

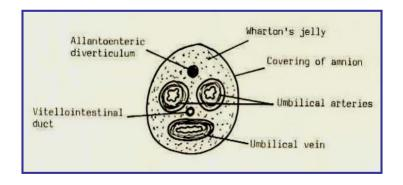

#### **1-Connecting stalk:**

#### **Allantois**

<u>Umbilical vessels</u> (two arteries & one vein), they all embedded in

Wharton's jelly (extra embryonic mesoderm)

#### 2-Yolk stalk (Vitello-intestinal duct):

(Ductus omphaloentericus)

A narrow, elongated duct which connects gut to yolk sac

It contains Vitelline Vessels

(Later on , it is obliterated and the vitelline vessels disappear).

#### **Umbilical cord - anomalies**

- Short umb. cord < 40 cm</li>
- Long umb. cord > 60 cm

Absence of one artery — fetal hypotrophy

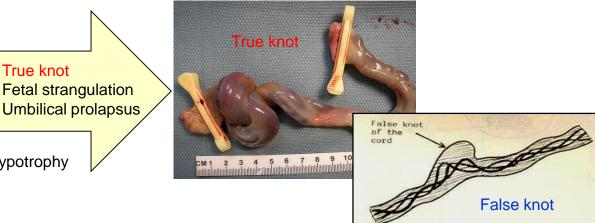

#### Attachment of umbilical cord to placenta

*Insertio centralis* (norm)

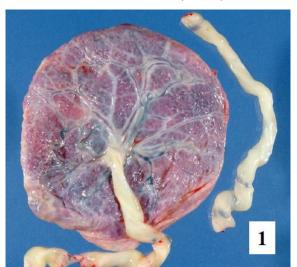

Insertio marginalis

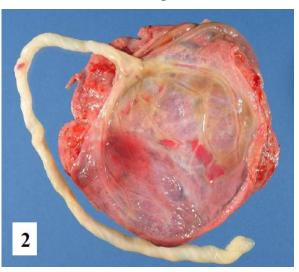

*Insertio veluminosa* (to chorion laeve)

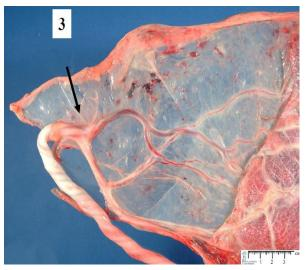

#### Placenta – anomalies 1

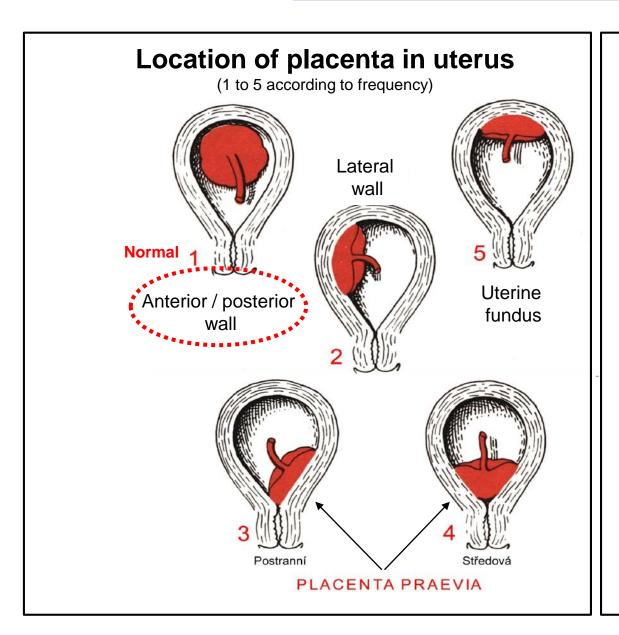

#### **Attachment of placenta**

(related to myometrium)

Placenta accreta

attached to myometrium

· Placenta increta

grown into myometrium

Placenta percreta

grown through myometrium

## Placenta – anomalies 2

#### **Shape and formation of placenta**

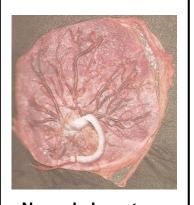

Normal placenta

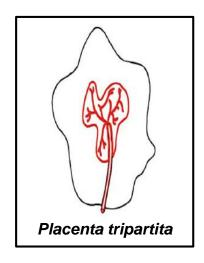

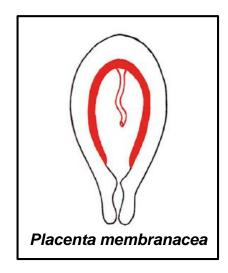

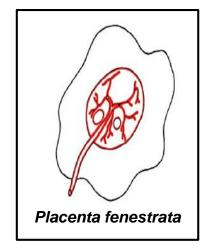

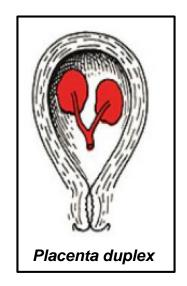

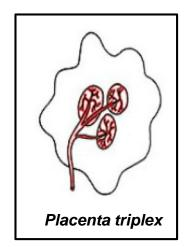

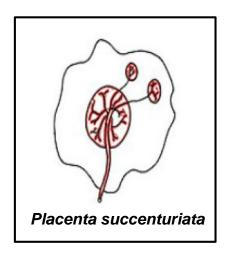

#### **TWINS**



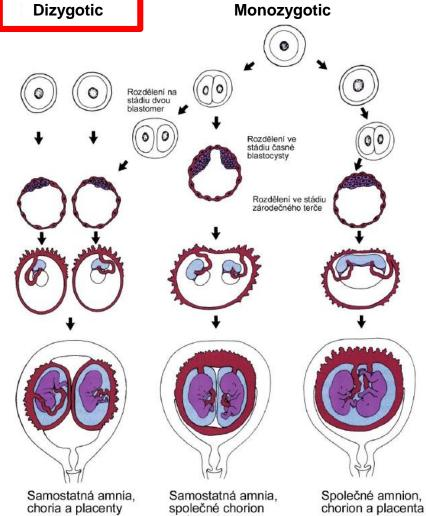

společné chorion a placenta

choria a placenty

2x amnion + 2x chorion + 2x placenta

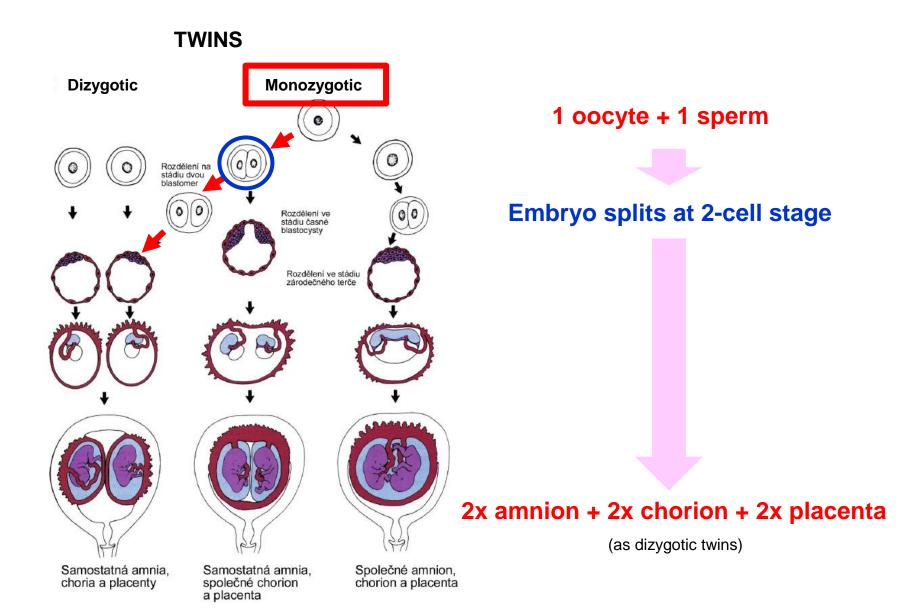

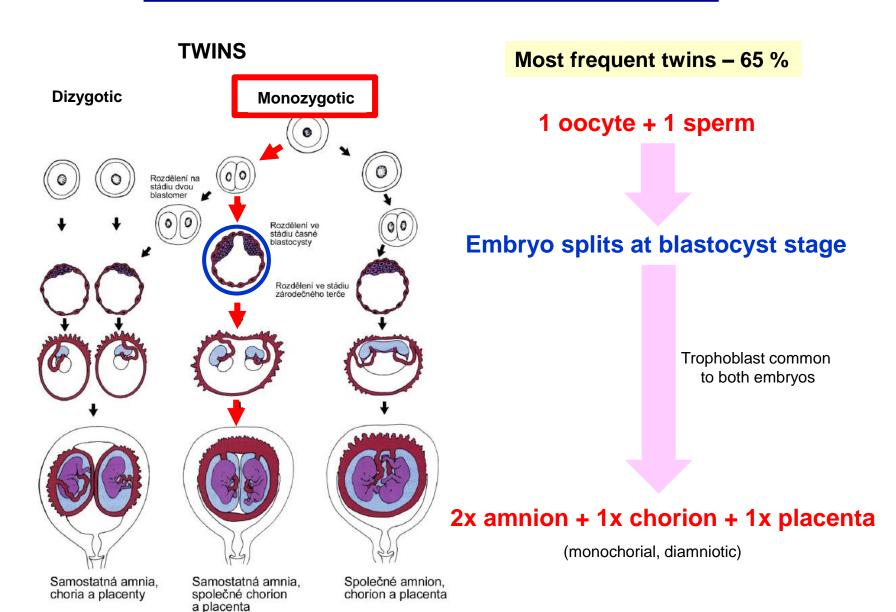

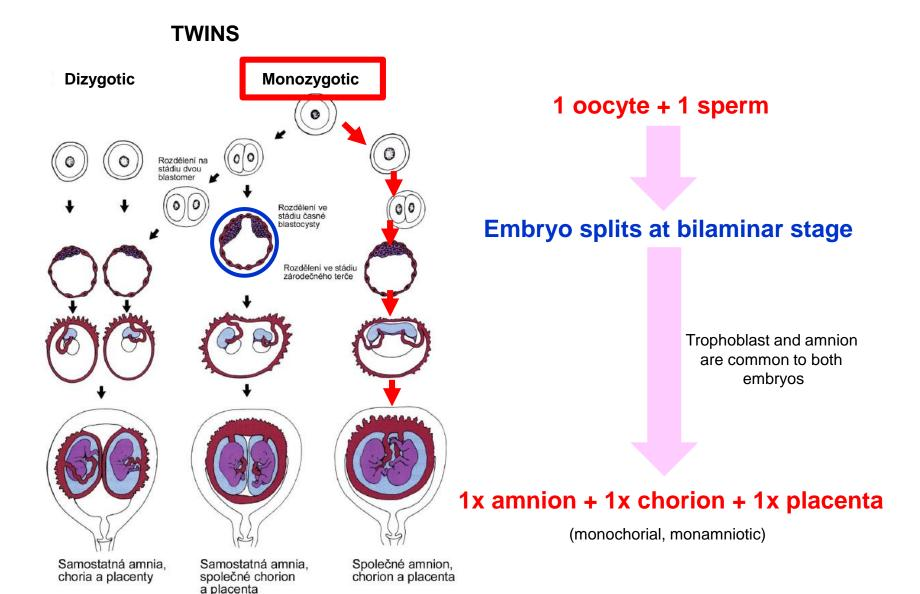

# Thank you for your attention!

Questions and comments at: ahampl@med.muni.cz