

# Keratoses and precancerous and premalignant lesions and conditions.

Markéta Hermanová

# Keratoses

- Increase and/or abnormal keratin production
- Not removed by scraping
- Classified on basis of aetiology

# Histopathological terms

- Orthokeratosis
- Parakeratosis
- Hyperkeratosis
- Hyperparakeratosis
- Acanthosis
- Epithelial atrophy
- Cellular atypie
- Epithelial dysplasia

# Precancerous and premalignant lesions and conditions: pre-malignant and tissue lesions and changes with statistically increased risk of progression to cancer

## ■ Precancerous/premalignant lesions:

- dysplasia/intraepithelial neoplasia
- *in situ* carcinoma
- actinic keratosis (lips)

## ■ Precancerous conditions/facultative precanceroses

- morphologically and cytologically still no signs of neoplastic transformation, but in these lesions statistically significant increased risk of cancer

# Precancerous/premalignant lesions:

- **Dysplasia/intraepithelial neoplasia:** loss of uniformity and architectural arrangement of epithelial cells
- Progression of dysplastic changes/intraepithelial neoplasias in invasive cancer:  
low grade dysplasia → high grade dysplasia → *carcinoma in situ* → invasive carcinoma (with invasion through basement membrane)
- *carcinoma in situ*: dysplastic changes involve all thickness of the epithelium – preinvasive neoplasia – high risk of progression into invasive carcinoma
- most low grade dysplasias do not progress into carcinoma, but the risk of progression of high grade dysplasias and in situ carcinomas is very high

# Precancerous conditions/facultative precanceroses

- Conditions assoc. with epithelial atrophy (e.g. siderophenic dysphagia)
- Oral submucous fibrosis
- Lichen planus
- Lupus erytematodes
- Epidermolysis bullosa
- Xeroderma pigmentosum (AR, defect of DNA reparation)

# Aetiological classification of white lesions of the oral mucosa

## ■ Hereditary

- oral epithelial naevus (white sponge nevus); AD, genes encoding CK 4 and 13 mutated
- oral manifestation of other rare genodermatoses
- leukoedema (in persons with racial pigmentation; whiteness of slightly folded mucosa)

## ■ Traumatic (mechanical – frictional keratosis, chemical, thermal injury, nicotinic stomatitis)

## ■ Infective

- Candidosis
- Syphilitic leukoplakia
- Hairy leukoplakia

## ■ Idiopathic (leukoplakia)

## ■ Dermatological

- Lichen planus
- Lupus erythematosus

## ■ Neoplastic

- Carcinoma *in situ*
- SCC

# Genodermatoses

## ■ Pachyonychia congenita

- AD, thickening of nail, oral white lesions

## ■ Dyskeratosis congenita

- ?, M, skin pigmentation, dystrophic nails, mucosal hyperkeratosis, gingivitis/periodontal destruction, premalignant hyperkeratotic lesions

## ■ Tylosis

- AD, hyperkeratosis palms/soles; predisposes to oesophageal ca, oral hyperkeratosis

## ■ Hereditary benign intraepithelial dyskeratosis

- AD, US, oral epithelial naevus-like lesion, premature keratinisation-dyskeratosis

## ■ Follicular keratosis (Darier's disease)

- AD, keratotic coalescing papules skin (e.g. forehead, scalp, oral lesions in 50 % - hard palate and gingiva)
- intraepithelial acantholytic clefts with dyskeratotic cells



# Darier's disease (follicular keratosis)

- inherited disease - AD
- keratotic white coalescing papules skin (e.g. forehead, scalp; oral lesions in 50 % - hard palate and gingiva)
- intraepithelial acantholytic clefts with dyskeratotic cells



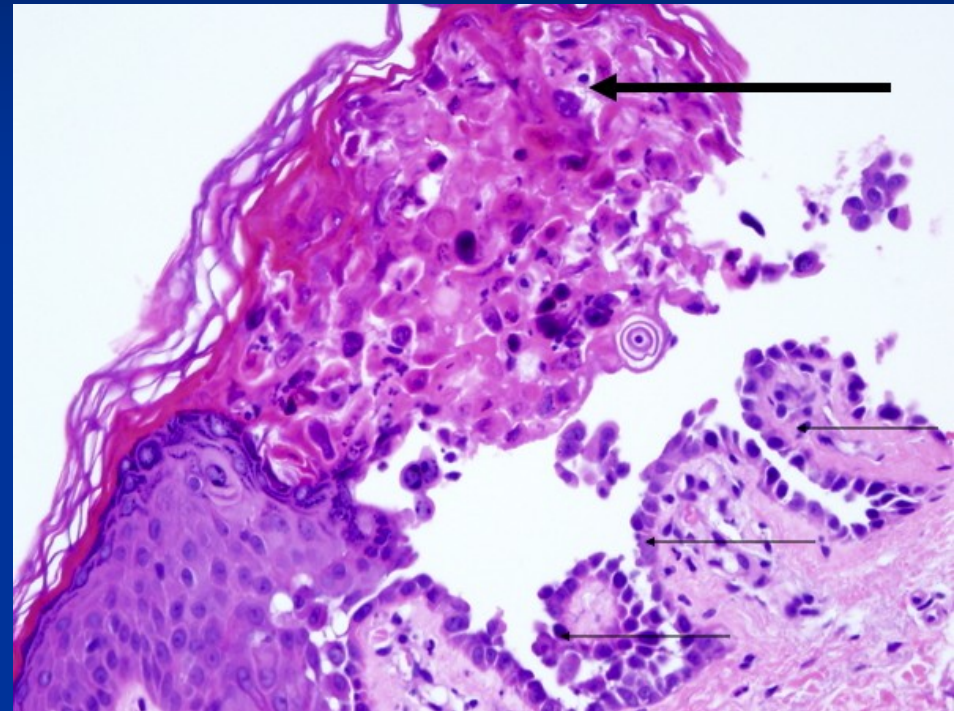

Acantholytic dyskeratosis with loss of cohesion between keratinocytes (thin arrows) and abnormal premature keratinization of epidermal cells (thick arrow)

# Leukoplakia

- WHO definition: white patch or plaque that cannot be characterized clinically or histopathologically as any other disease
- Dysplastic or non-dysplastic

# Leukoplakia

- The diagnosis of leukoplakia is one of the exclusion
- It is a clinical diagnosis
- It has no histological connotation
- Epithelial dysplasia may or may not be present (may be precancerous)
- The severity of dysplasia is assessed subjectively

# Clinical features of leukoplakia

## ■ Homogeneous

- flat, uniform, predominantly white plaques
- may show shallow cracks/fissures

## ■ Non-homogeneous

- irregular nodular/thickened surface
- often speckled with areas of erythroplakia

## ■ Non-homogeneous lesions have a worse prognosis (more likely to be dysplastic, precancerous)

- **Erythroplakia:** a bright red velvety plaque on oral mucosa, homogeneous and well defined or intermingled with leukoplakia (erythroleukoplakia), may represent carcinoma *in situ*

# Aetiological factors – multifactorial aetiology

- Tobacco
- Alcohol
- Candida (superimposed infection?)
- Viruses
- Oral epithelial atrophy (in iron deficiency, tertiary syphilis, submucous fibrosis, in vitamin deficiencies, sideropenic dysphagia)
- Inactivation of tumor suppressor genes

## Epithelial dysplasia – reflects abnormalities in proliferation, maturation and differentiation of cells

- Increased and abnormal mitoses
- Basal cell hyperplasia
- Drop-shaped rete ridges (wider at their deepest part)
- Disturbed polarity of cells, loss of cellular orientation
- Increased N/C ratio
- Nuclear hyperchromatism
- Prominent and enlarged nucleoli
- Irregular epithelial stratification and disturbed maturation
- Nuclear and cellular pleomorphism
- Abnormal keratinization
- Loss or reduction of intercellular adhesion (or cohesion)

# Prognosis of oral leukoplakia

- A proportion undergo malignant transformation
- Transformation times vary from one to several years
- Dysplastic lesions carry the risk of malignant transformation
- Malignant transformation likely to be due to progressive accumulation of genetic abnormalities over the time
- The potential for malignant transformation greater in high-risk sites (ventral tongue, floor of the mouth, lingual aspect of the lower alveolar mucosa)
- Lesions with abnormal DNA content (e.g. aneuploid – abnormal number of chromosomes) likely to progress to carcinoma

**Elevated keratotic lesion of lateral part of the tongue –  
biopsy: focal benign keratosis.**





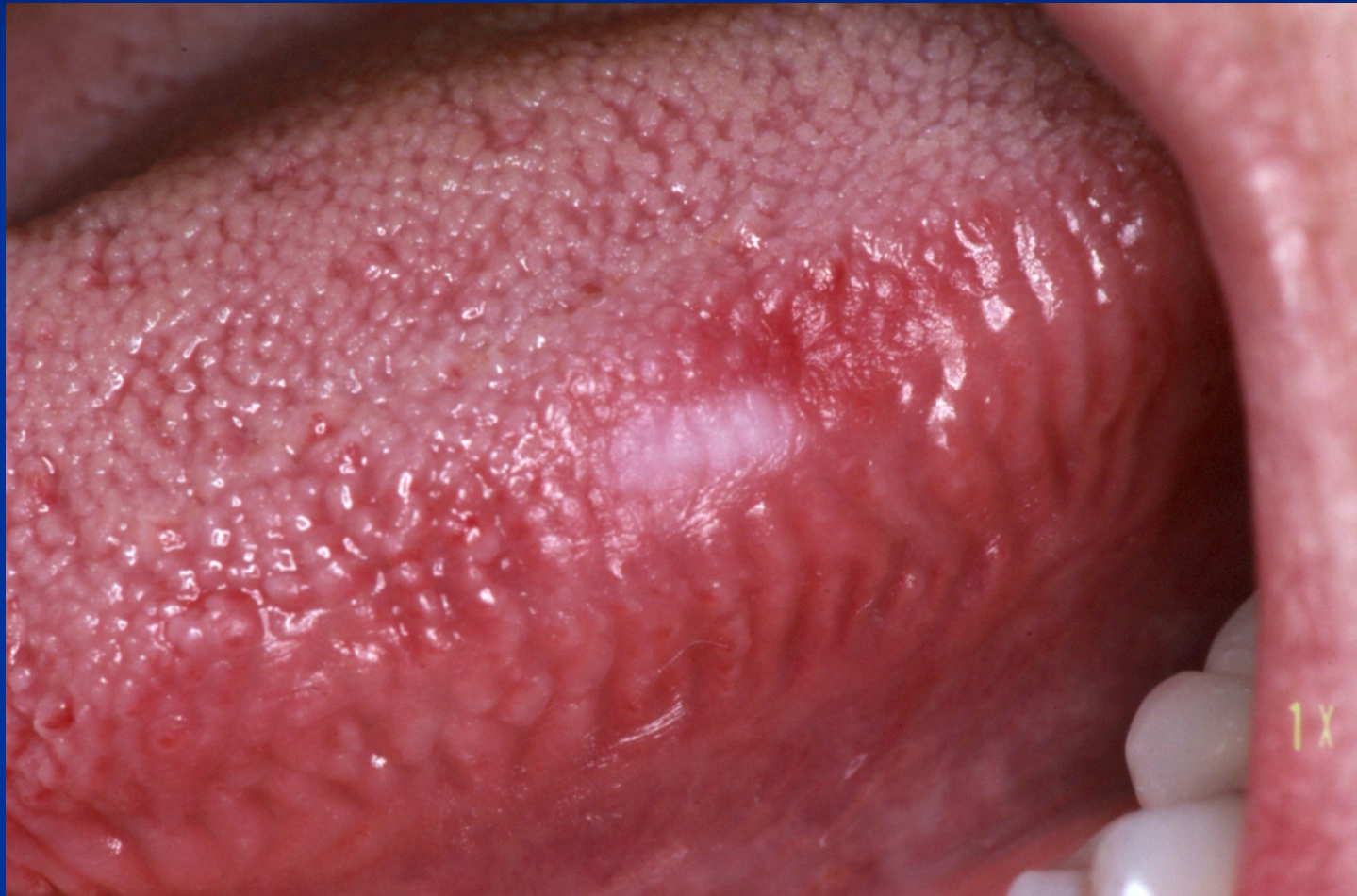

**Patchy, focally thickened, keratotic lesions over the right lateral and ventral tongue surfaces – biopsy: focal moderate dysplasia**



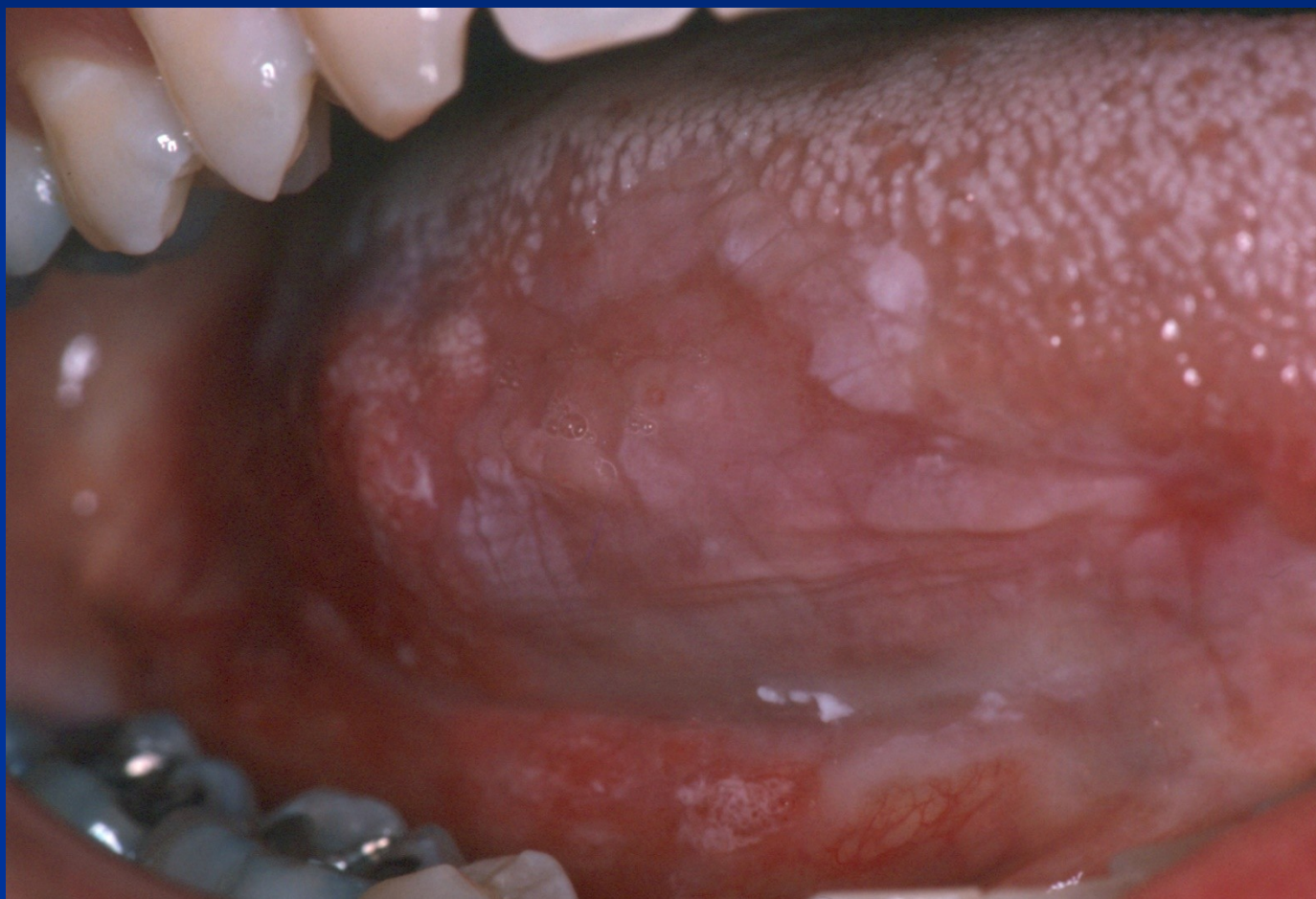

**A mixed red and white lesion on the right ventral part of the tongue with atypical brush biopsy results and corresponding severe dysplasia by scalpel biopsy.**





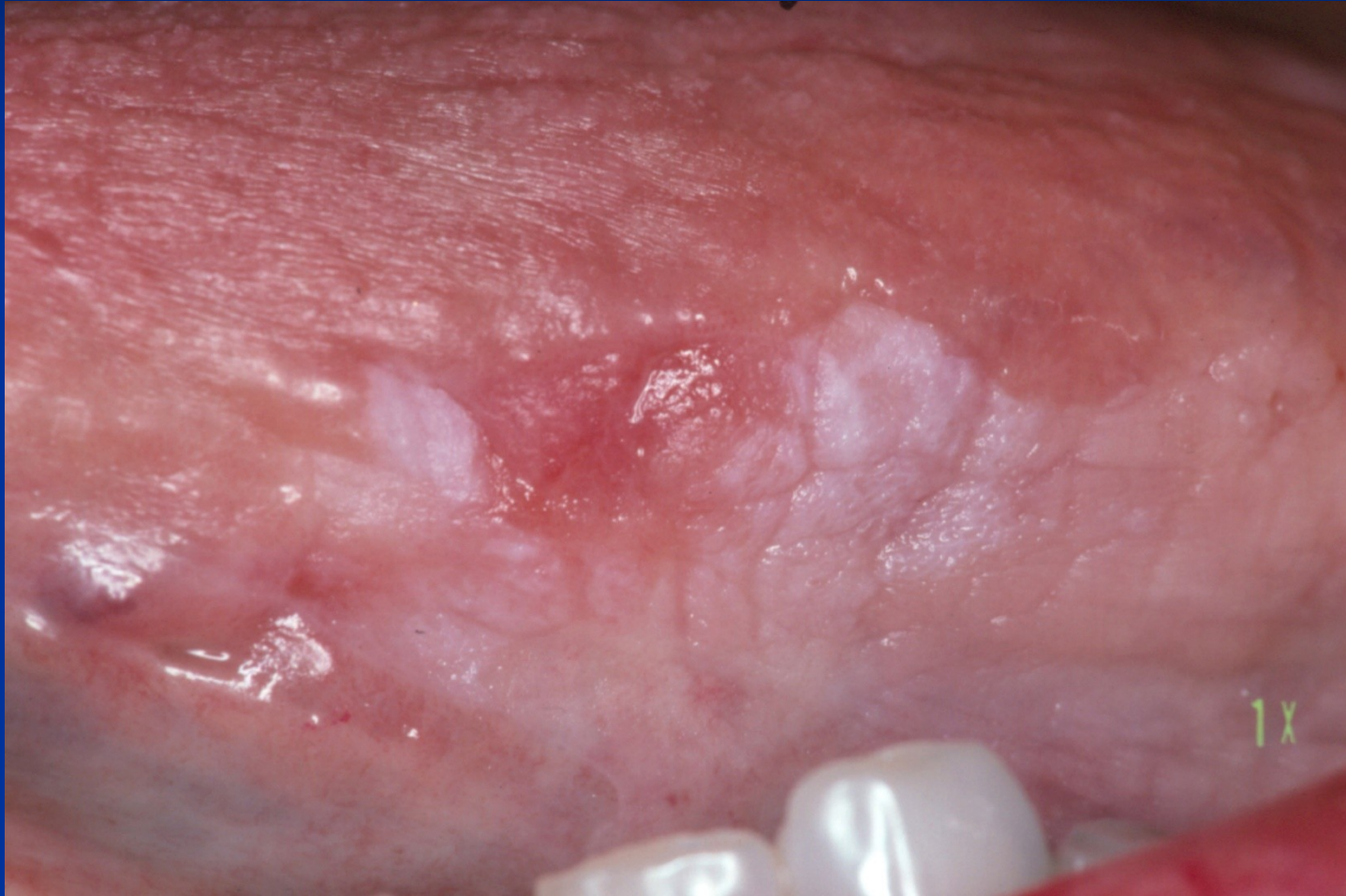

**Well-defined velvety patch of the maxillary alveolar ridge – biopsy:  
carcinoma in situ.**

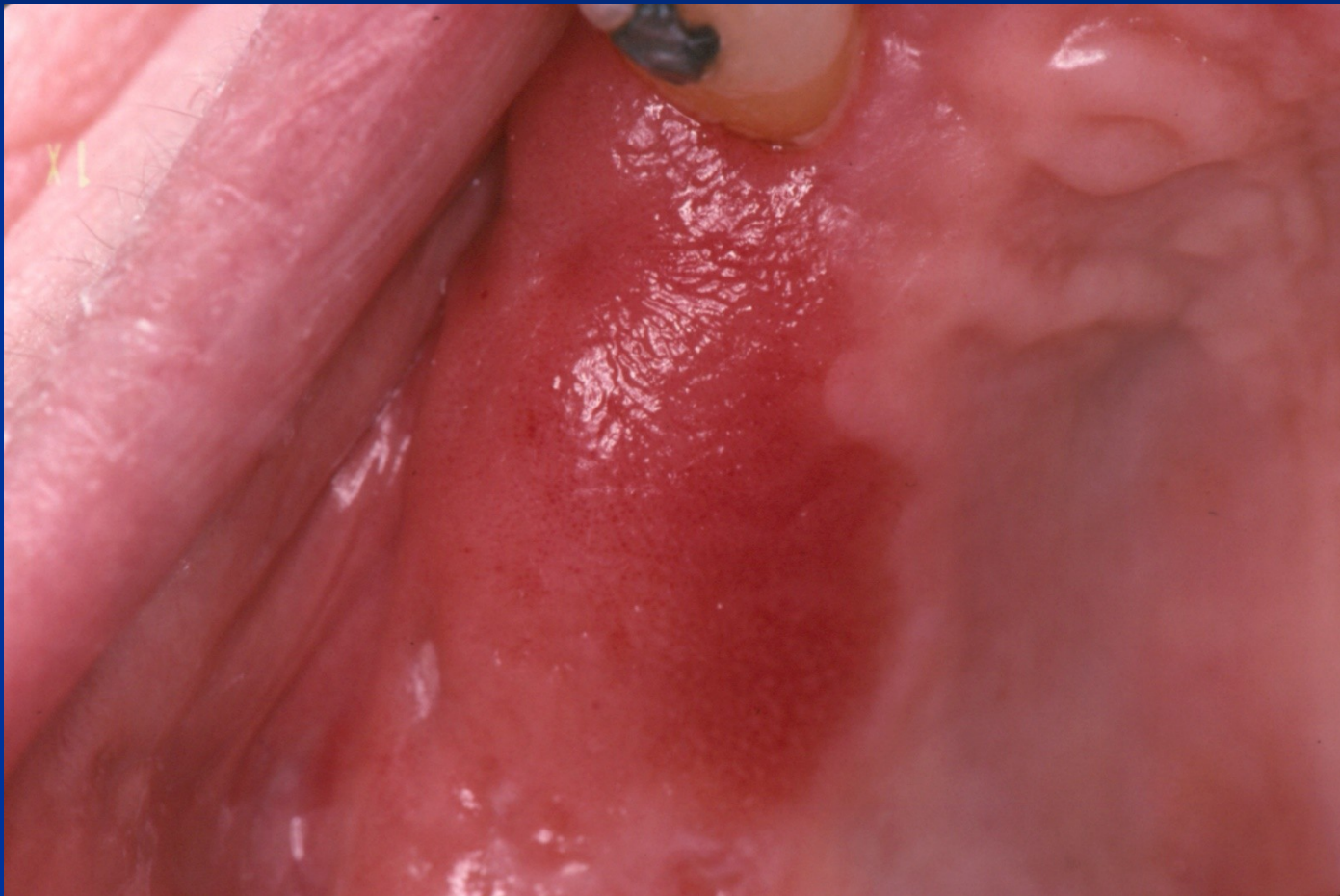

**During a routine postradiation therapy examination, a focal red granular surface lesion was detected – biopsy: identification of recurrent invasive squamous cell carcinoma**



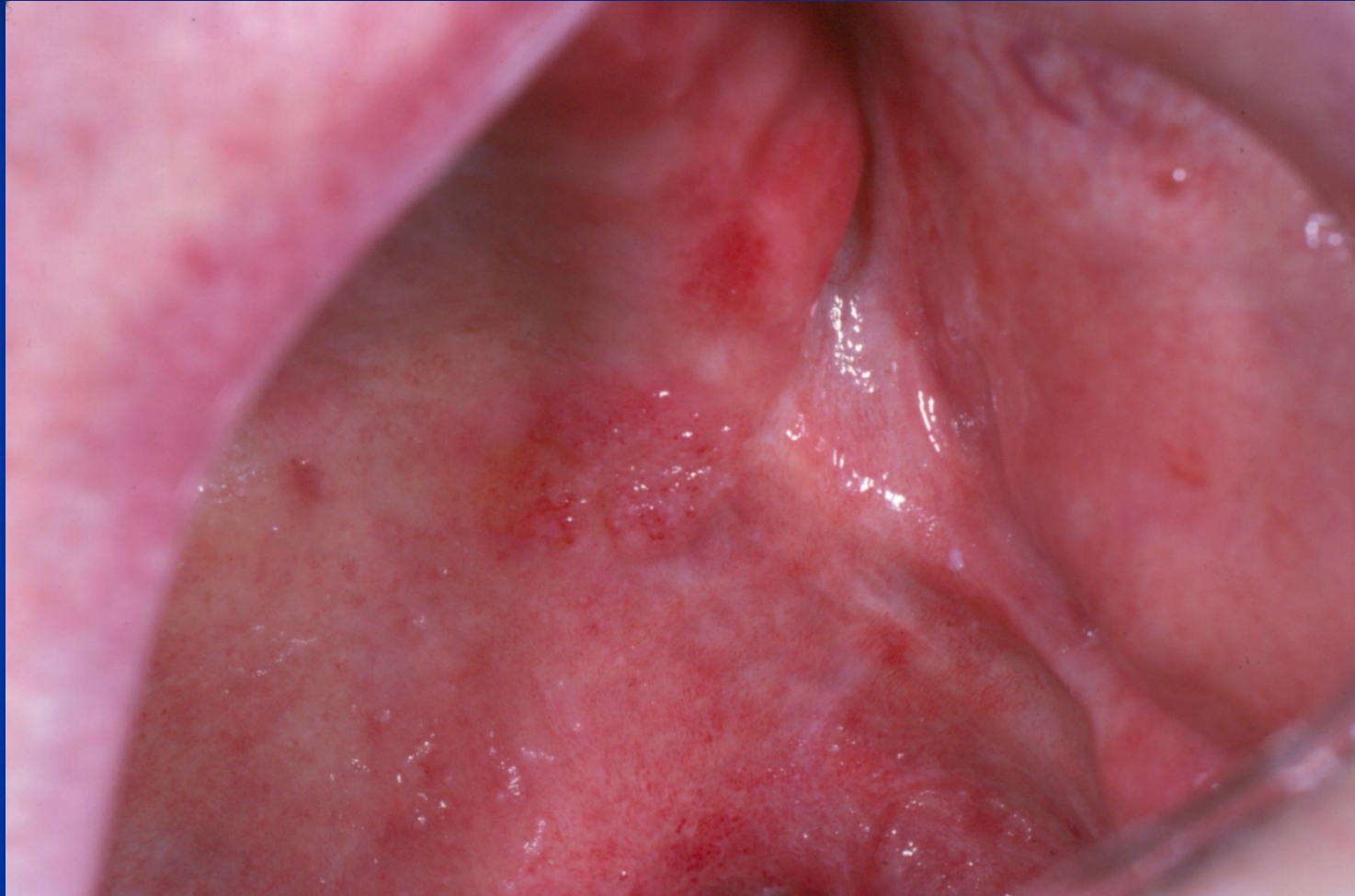

Mcm-2

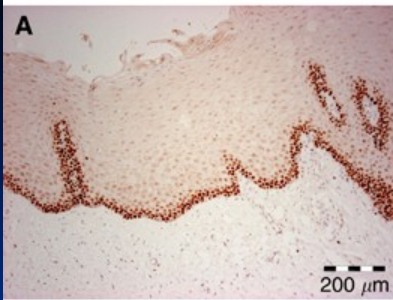

Oral keratosis

Ki67



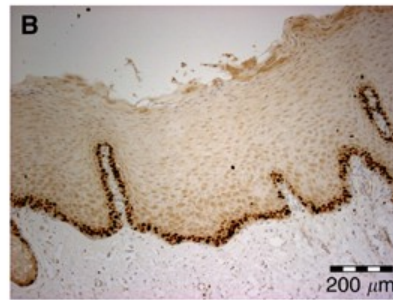

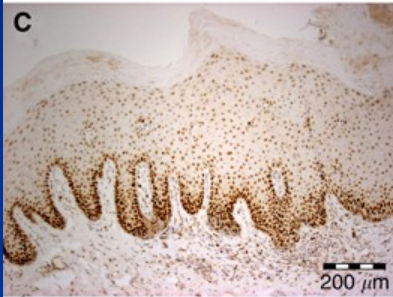

Mild dysplasia



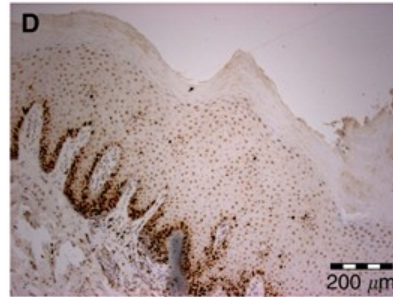

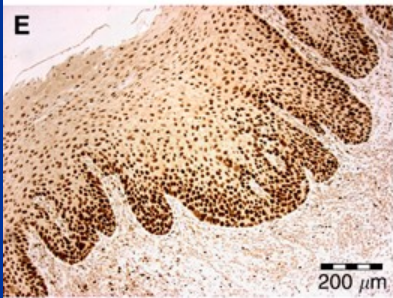

Moderate dysplasia

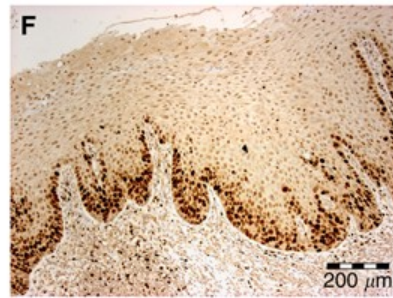

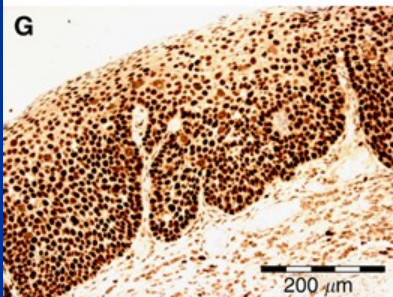

Severe dysplasia



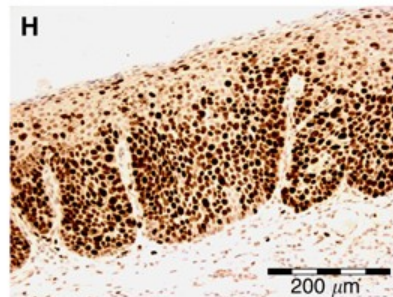

Proliferative activity in benign and dysplastic oral lesions.

# Carcinoma in situ



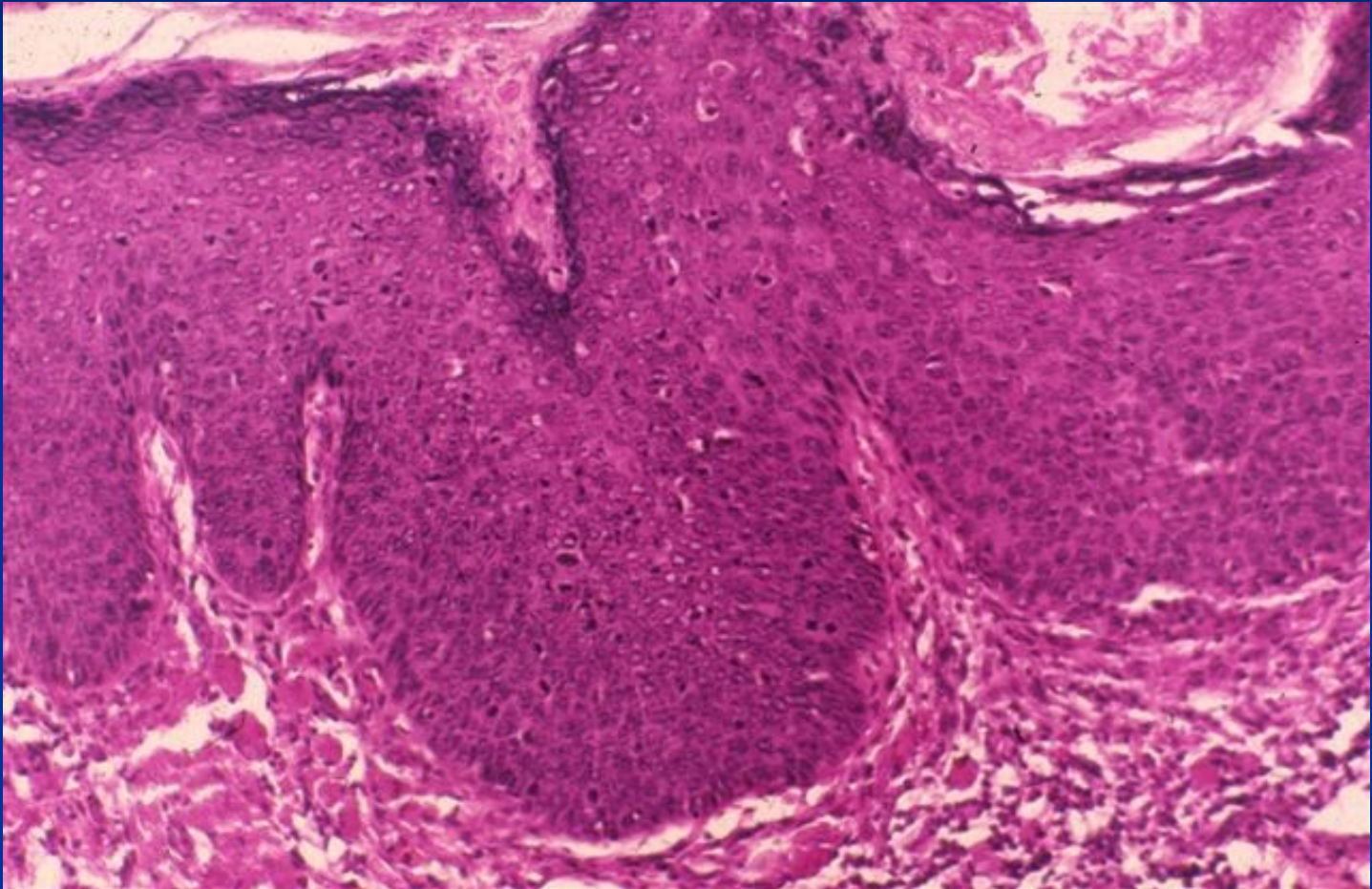

# Oral lichen planus

- Alone or associated with skin lesions
- F>M; adults 3rd-5th decade
- Usually bilateral mucosal oral lesions
- Non-erosive forms symptomless
- Buccal mucosa mostly affected
- Gingival lesions presented as desquamative gingivitis



# Aetiology of lichen planus

- Aetiology not fully understood – cell-mediated immune responses to an external antigen, or to internal antigenic changes in the epithelial cells (T-cell mediated, resembles type IV hypersensitivity reaction, CD8+ T cells damage basal epithelium)
- Often associated with other systemic disease
- May be associated HCV
- May be a part of GVHD (graft versus host reaction in recipients of transplants)
- Differential diagnosis: lichenoid reactions – hypersensitivity to drugs or dental materials



# Clinical type of lichen planus

- Reticular (lace-like striae)
- Atrophic (resemble erythroplakia)
- Plaque-like (resemble leukoplakia)
- Papular
- Erosive
- Bullous

# Lichen planus morphology and histopathology

- Violaceous, itchy papule with white streaks on the surface (Wickham's striae)
- Papules have a variable pattern (discrete, annular, linear, widespread rash,...)
- Typically flexor surface of the wrists affected, fingernail also affected (10 %); skin LP – 85 % resolve in 18 months; oral LP more chronic
- Ortho- or parakeratinized surface
- Acanthotic or atrophic epithelium
- Subepithelial band of T lymphocytes
- Liquefactive degeneration of basal cells

# Oral lichen planus



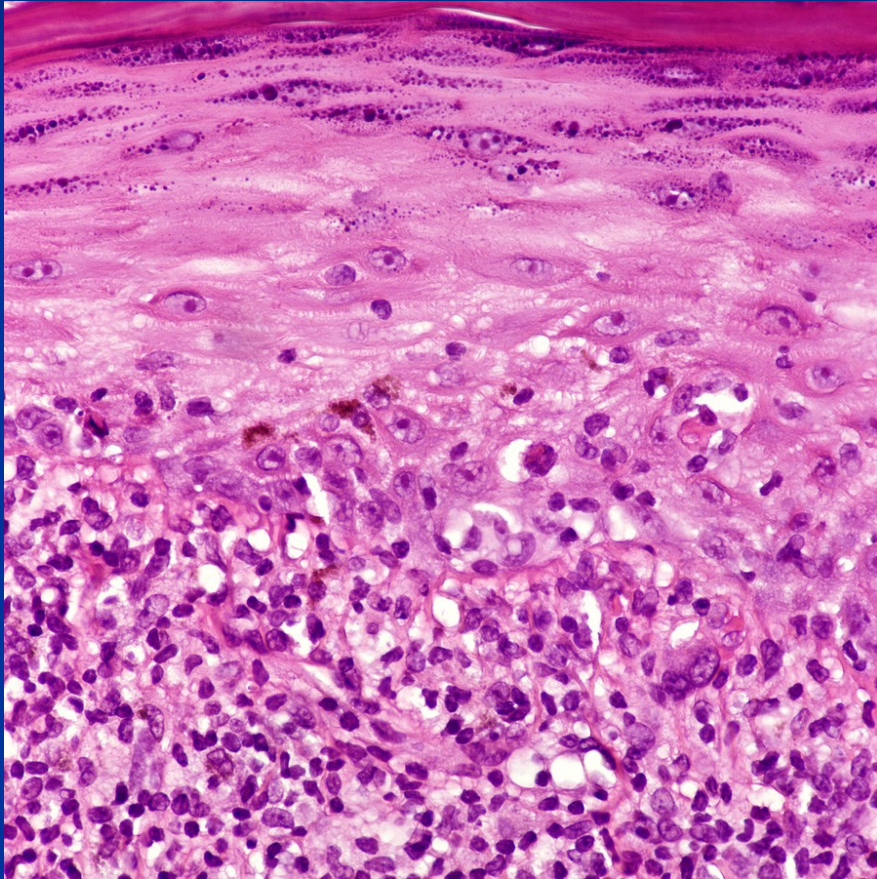

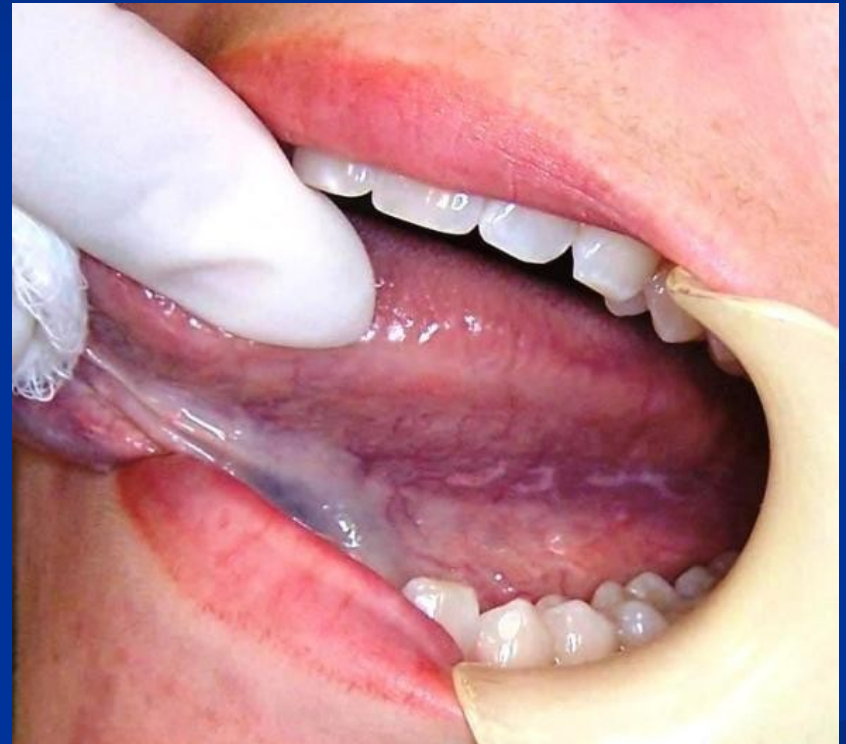

# Lupus erythematosus (LE)

## ■ **Chronic discoid LE (localized LE)**

- Facial skin may be involved (butterfly pattern)
- Cheeks commonest oral site
- Discoid area of erythema with keratotic borders

## ■ **Systemic LE (disseminated disease)**

- Skin rashes and systemic involvement
- Oral lesion variable

## ■ **F>M**

## ■ **Autoimmune disease** (a variety of autoantibodies (ANA))

- **Histology** of oral lesion often nonspecific (lymphocytic infiltration – perivascular, in connective tissue, may be liquefactive degeneration of basal cells; abundant deposits of Ig (IgG) and complement in the basement membrane zone forming a prominent „lupus band“



# Lupus erythematosus (LE)

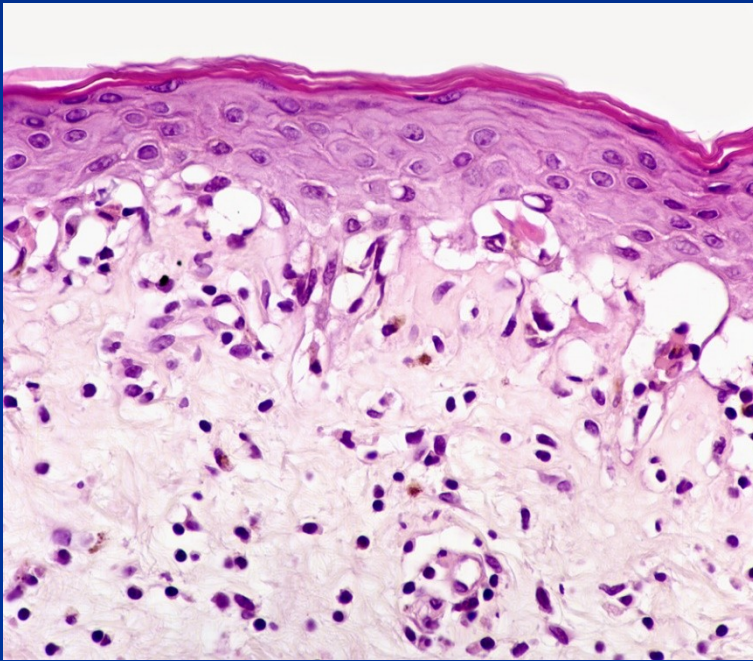

Lupus erythematosus subacutus

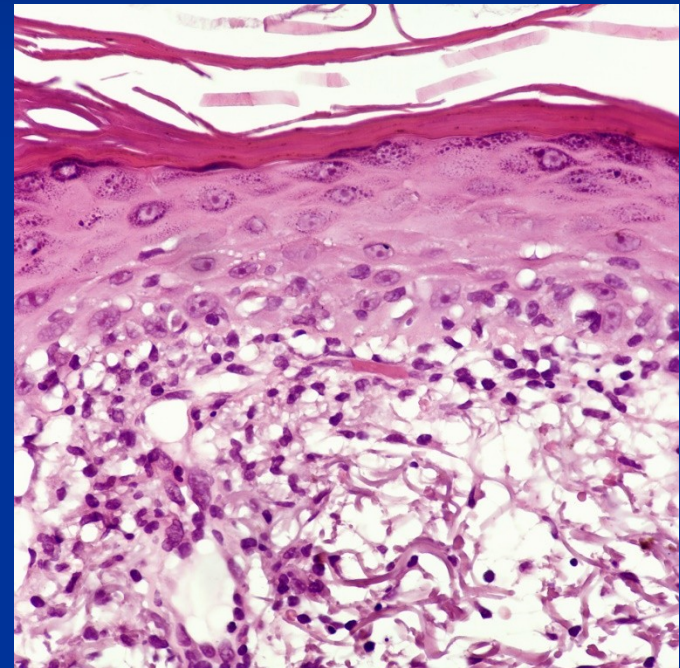

Lupus erythematosus chronicus

# Lupus erythematosus (LE)



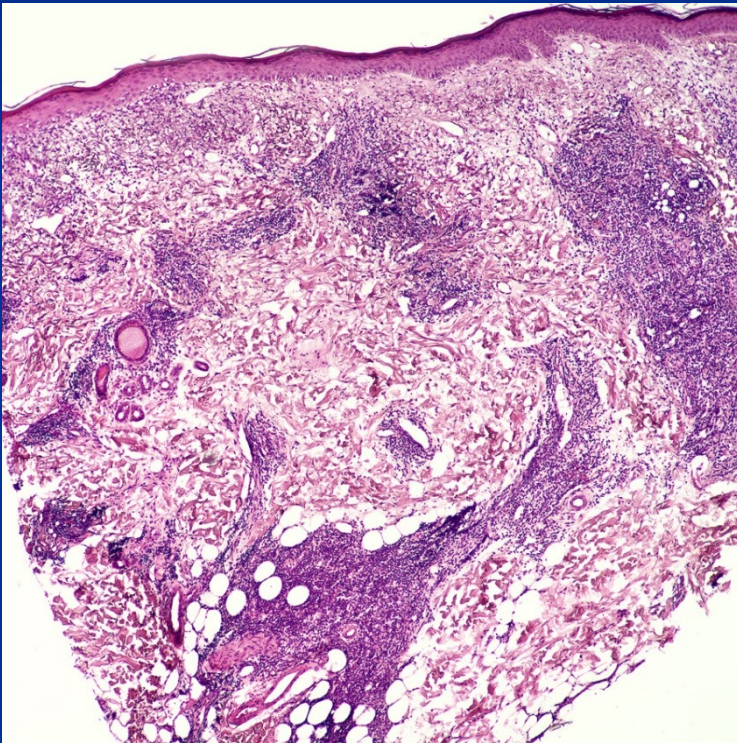

Lupus erythematosus chronicus



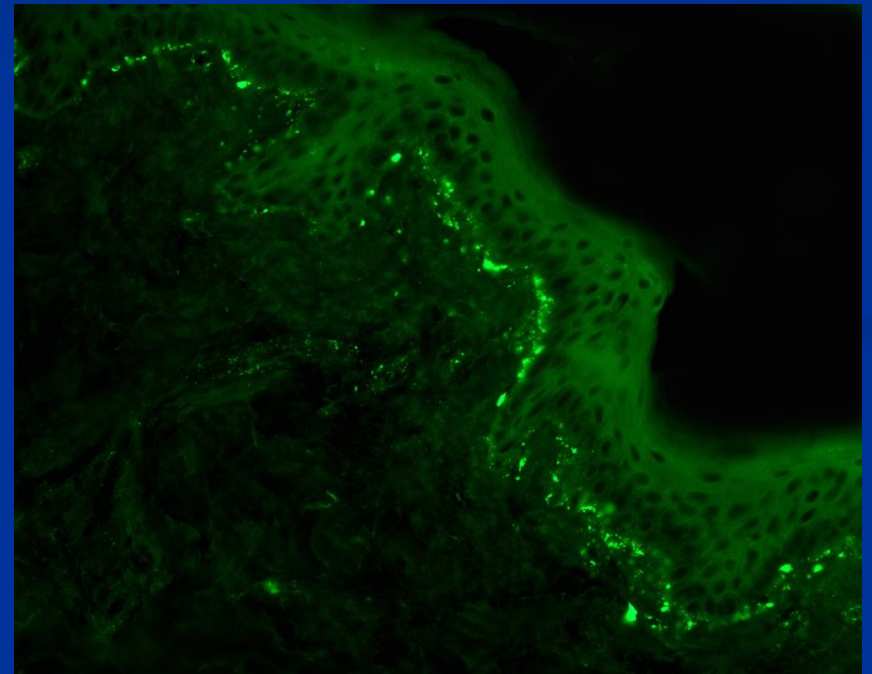

Direct immunofluorescence: granular deposits subepidermally

# Epidermolysis bullosa

- Inherited disease, 30 types
- Mutations in genes coding specific keratins in the basal epithelial layer (intraepithelial bullae), collagens and other attachment proteins (subepithelial bullae)
- Extreme fragility of the skin
- Mucosae also affected

EB type	EB subtype	Involved genes
<b>EBS</b>	EBS, Weber-Cockayne	K5, K14
	EBS, Koebner	K5, K14
	EBS, Dowling-Meara	K5, K14
	EBS with muscular dystrophy	plectin
<b>JEB</b>	JEB, Herlitz	laminin 5
	JEB, non-Herlitz	laminin 5, collagen XVII
	JEB with pyloric atresia	$\alpha 6\beta 4$ integrin
<b>DEB</b>	DDEB	collagen VII
	RDBE, Hallopeau-Siemens	collagen VII
	RDEB, non- Hallopeau-Siemens	collagen VII

EBS, epidermolysis bullosa simplex

JEB, junctional epidermolysis bullosa

DDEB, dominant dystrophic epidermolysis bullosa

RDEB, recessive dystrophic epidermolysis bullosa



# Epidermolysis bullosa: immunofluorescence

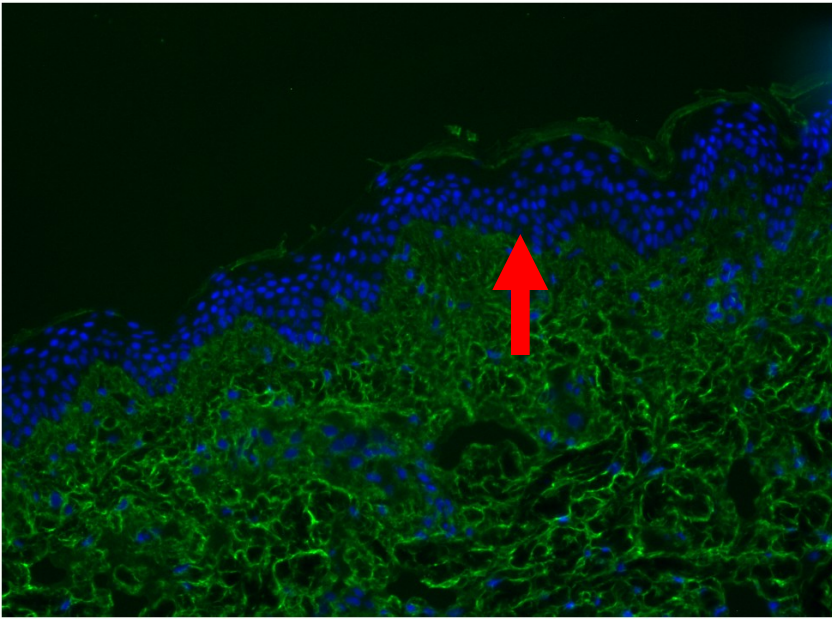

Absence of collagen VII in DE junction

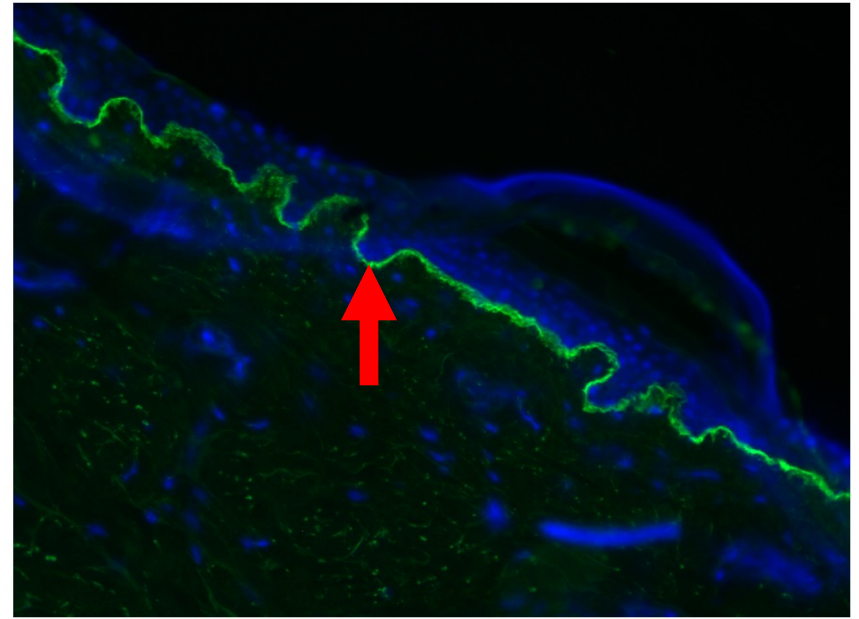

Normal control with presence of collagen VII

# Epidermolysis bullosa: ultrastructural examination



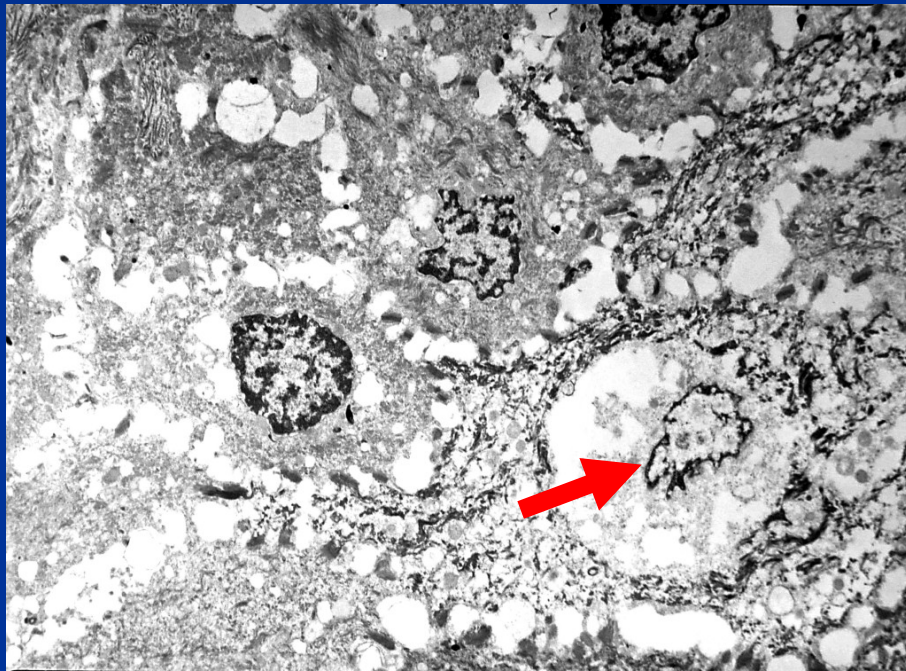

Lysis of keratinocytes in EB dystrophica



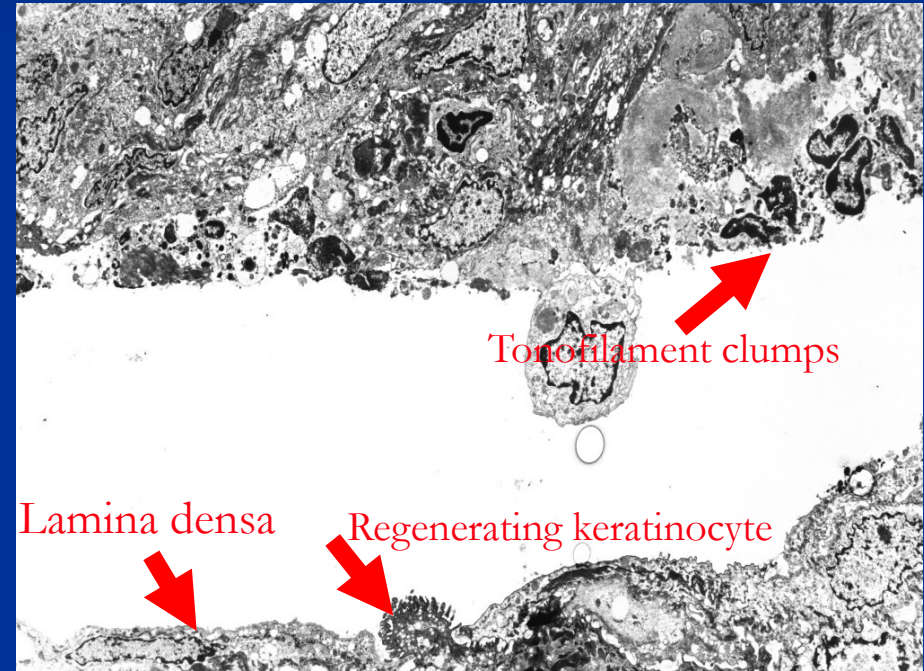

EB simplex



# Epidermolysis bullosa acquisita



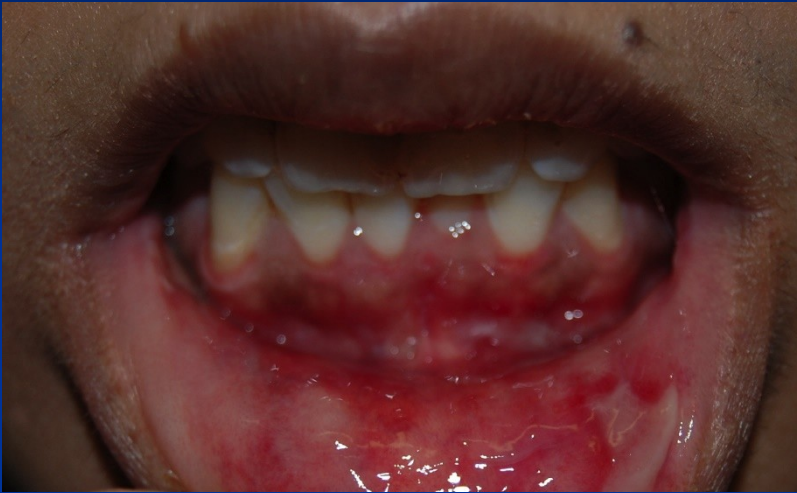

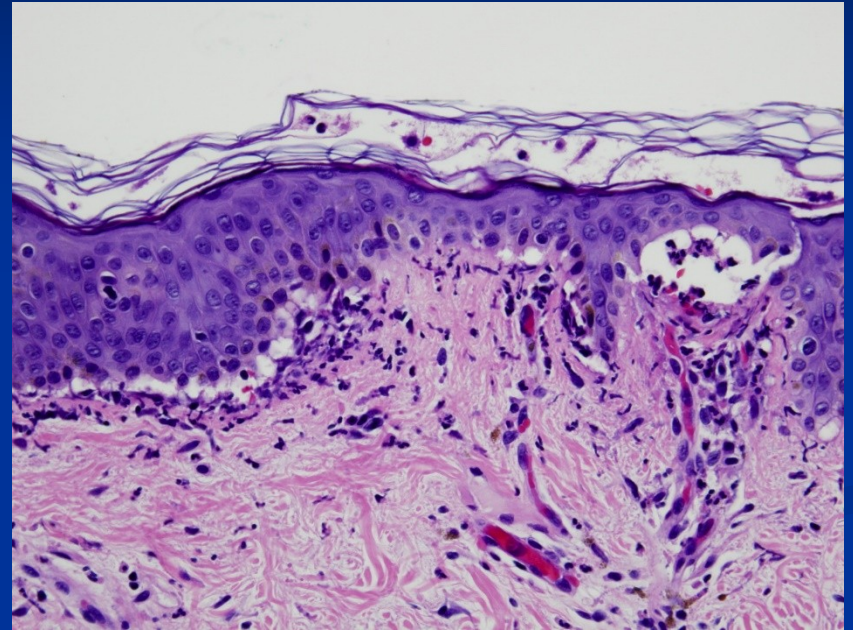

- Autoimmune blistering
- Subepithelial bullae, oral lesion also
- Linear binding of IgG and C3 along the basement membrane

