MUNI
MED

Autonomní nervový systém

ANS



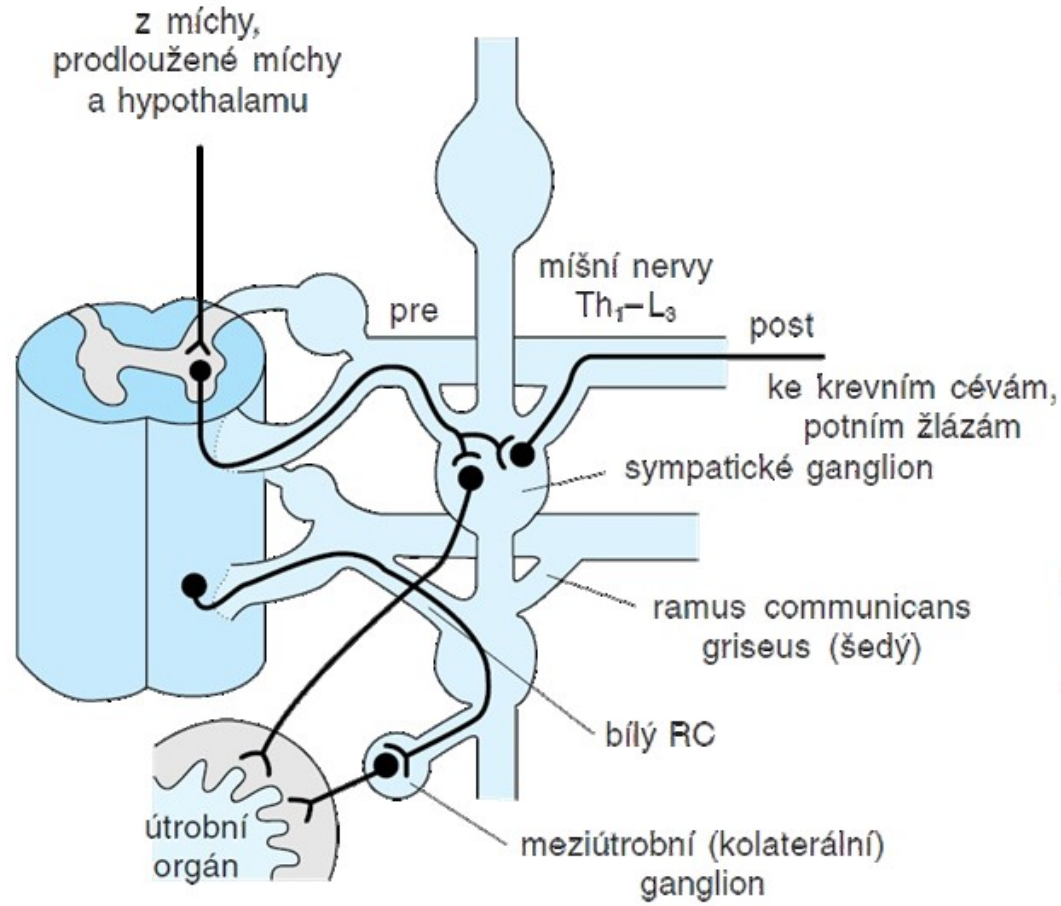

SYMPATICKÁ ČÁST



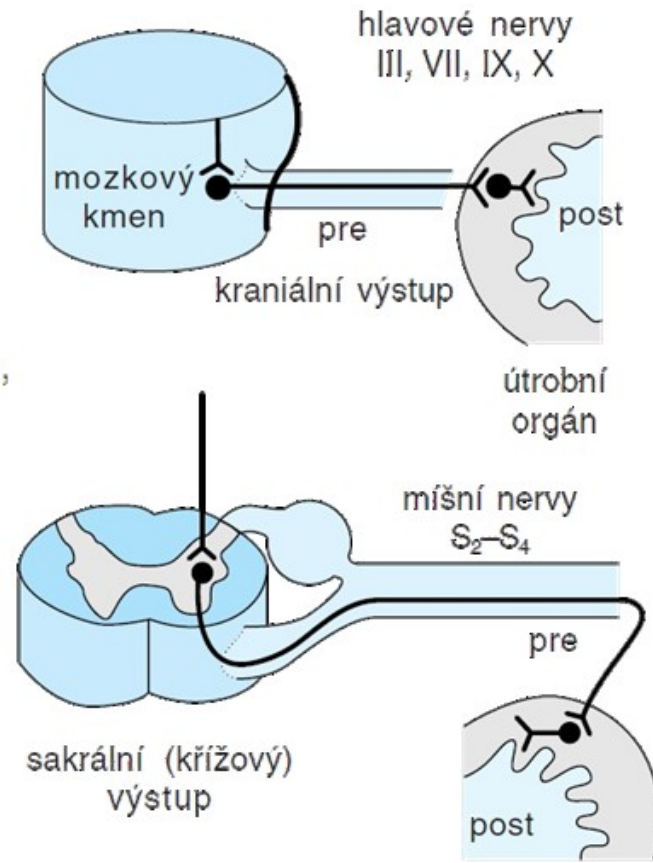

PARASYMPATICKÁ ČÁST

ANS inervuje:

- žlázy s vnější sekrecí (slinné, potní, slzné, různé sliznice produkující hlen)
- hladkou svalovinu
- srdeční svalovinu
- srdce a krevní cévy pro kontrolu krevního tlaku a průtoku
- průdušky v plicích pro řešení kyslíkové náročnosti organismu

ANS reguluje:

- trávicí a metabolické funkce jater, GIT, pankreatu
- funkce ledvin, močového měchýře, tlustého střeva, rekta
- ANS je nezbytný pro sexuální reakce genitálií a reprodukčních orgánů
- interaguje s imunitním systémem těla

Ve většině případů jsou úrovně aktivity obou částí ANS reciproční=vzájemné

- když je jedna vysoká, druhá má tendenci být nízká a naopak.

autonomní NS versus somatický (motorický) NS

Comparison of Somatic Motor and Autonomic Divisions

	SOMATIC MOTOR	AUTONOMIC
Number of neurons in efferent path	1	2
Neurotransmitter/receptor at neuron-target synapse	ACh/nicotinic	ACh/muscarinic or NE/ α - or β -adrenergic
Target tissue	Skeletal muscle	Smooth and cardiac muscle; some endocrine and exocrine glands; some adipose tissue
Neurotransmitter released from	Axon terminals	Varicosities and axon terminals
Effects on target tissue	Excitatory only: muscle contracts	Excitatory or inhibitory
Peripheral components found outside the CNS	Axons only	Preganglionic axons, ganglia, postganglionic neurons
Summary of function	Posture and movement	Visceral function, including movement in internal organs and secretion; control of metabolism

Autonomní nervový systém

AUTONOMIC PATHWAYS

(a) Parasympathetic Pathway



(b) Sympathetic Pathway



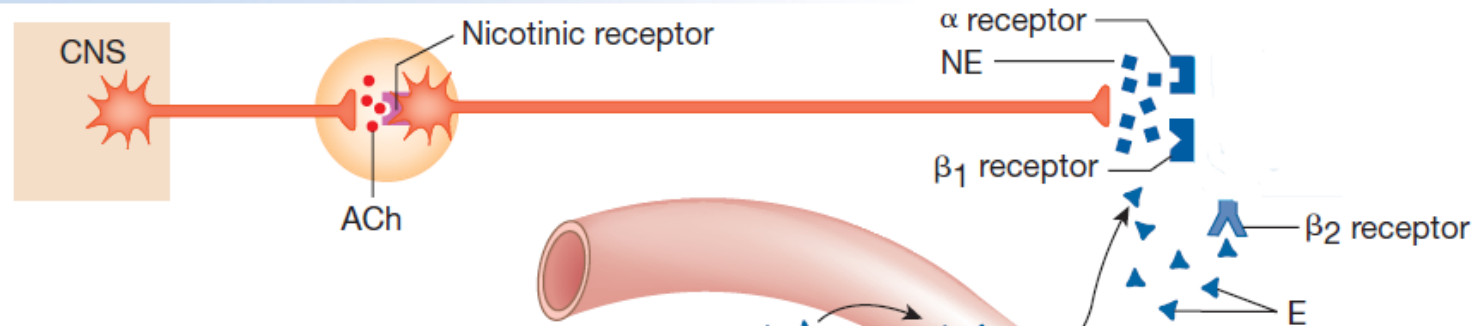

(c) Adrenal Sympathetic Pathway



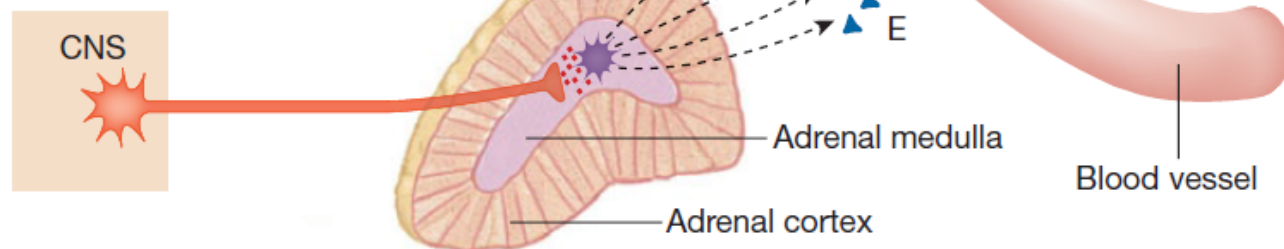

Autonomní nervový systém

Pregangliová vlákna

SNS, PNS

Nikotinový recepto

N_N typ a N_M typ

Excitační typ receptoru

Ionotropní receptor

(po navázání se otevírá iontový kanál)



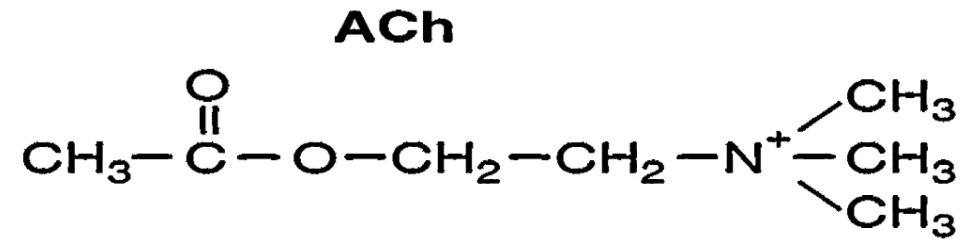

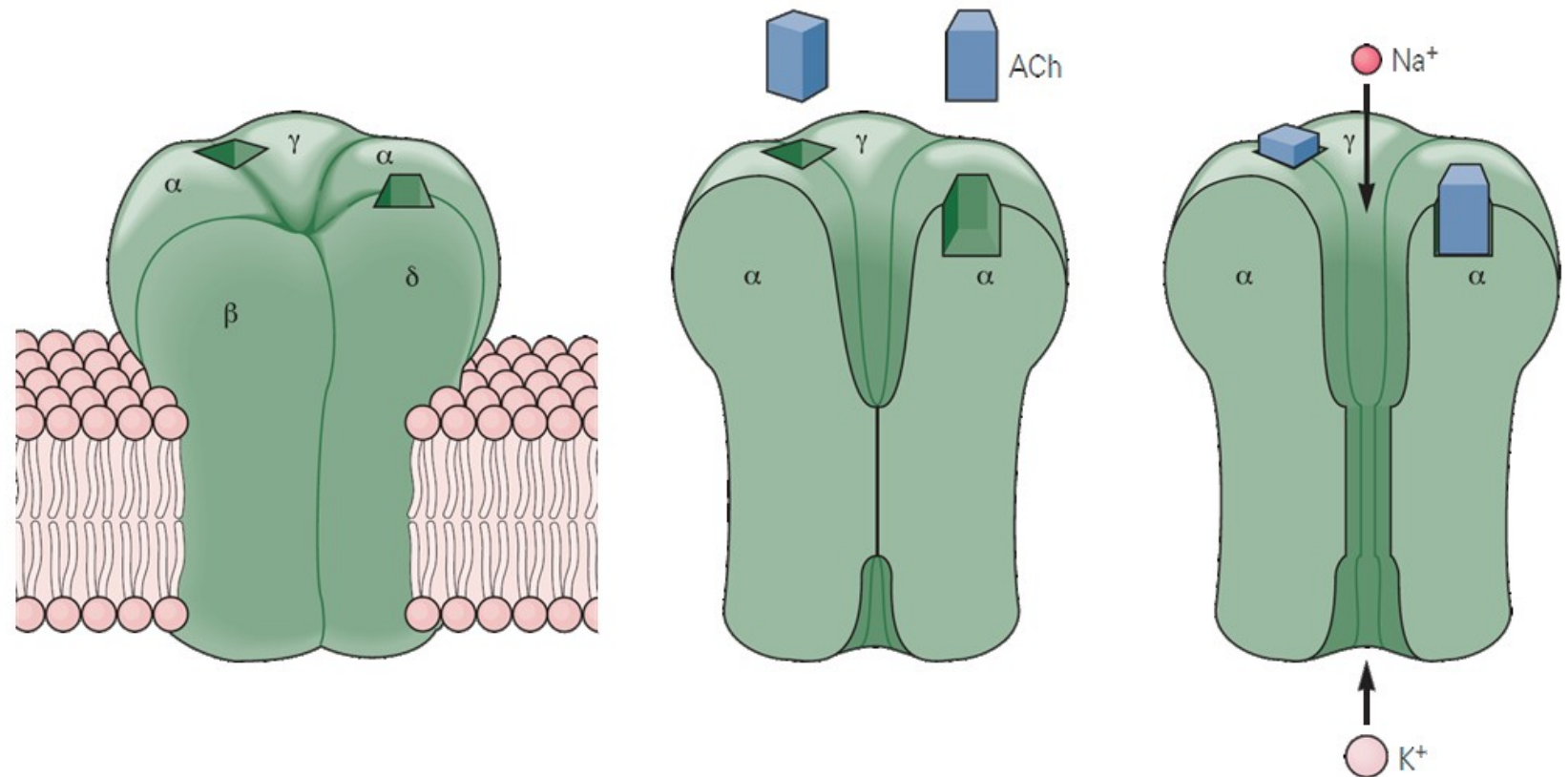

Autonomní nervový systém

Postgangliová vlákna

PNS

Muscarinový receptor

Spřažený s G proteinem

Excitací efekt mají: M_1 , M_3 , M_5

Inhibiční efekt: M_2 , M_4

Metabotropní receptor



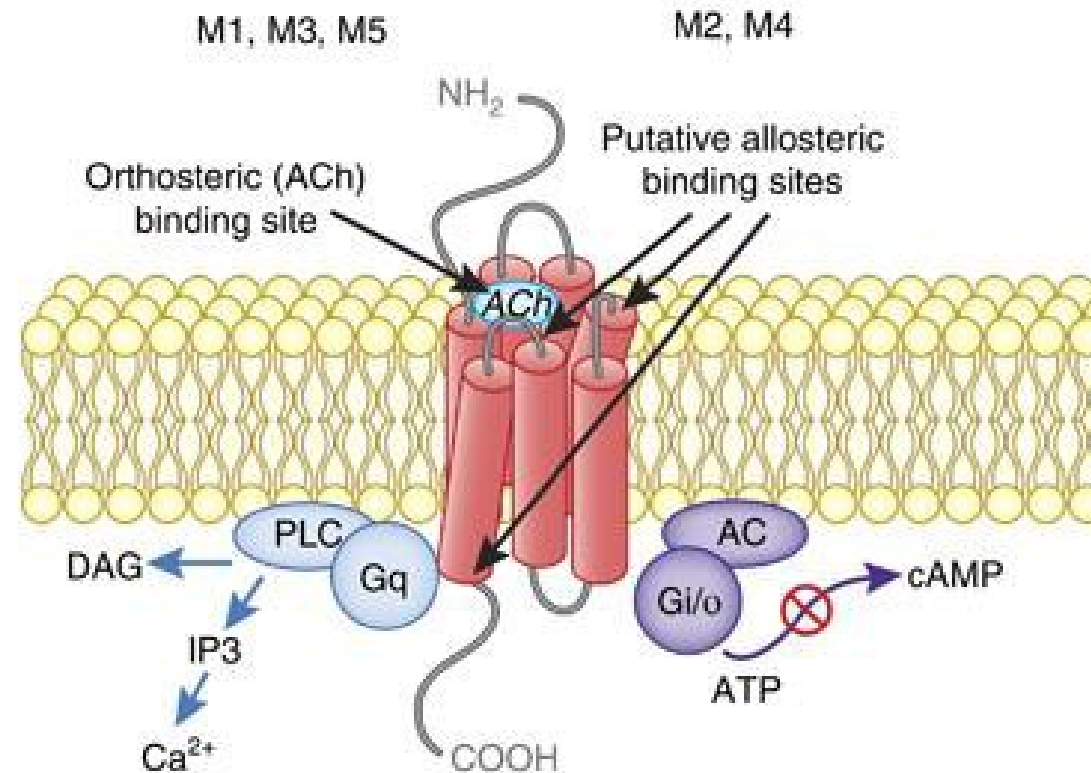

Autonomní nervový systém

□ Postgangliová vlákna

□ SNS

□ *Adrenergní receptor*

□ Spřažený s G-proteinem



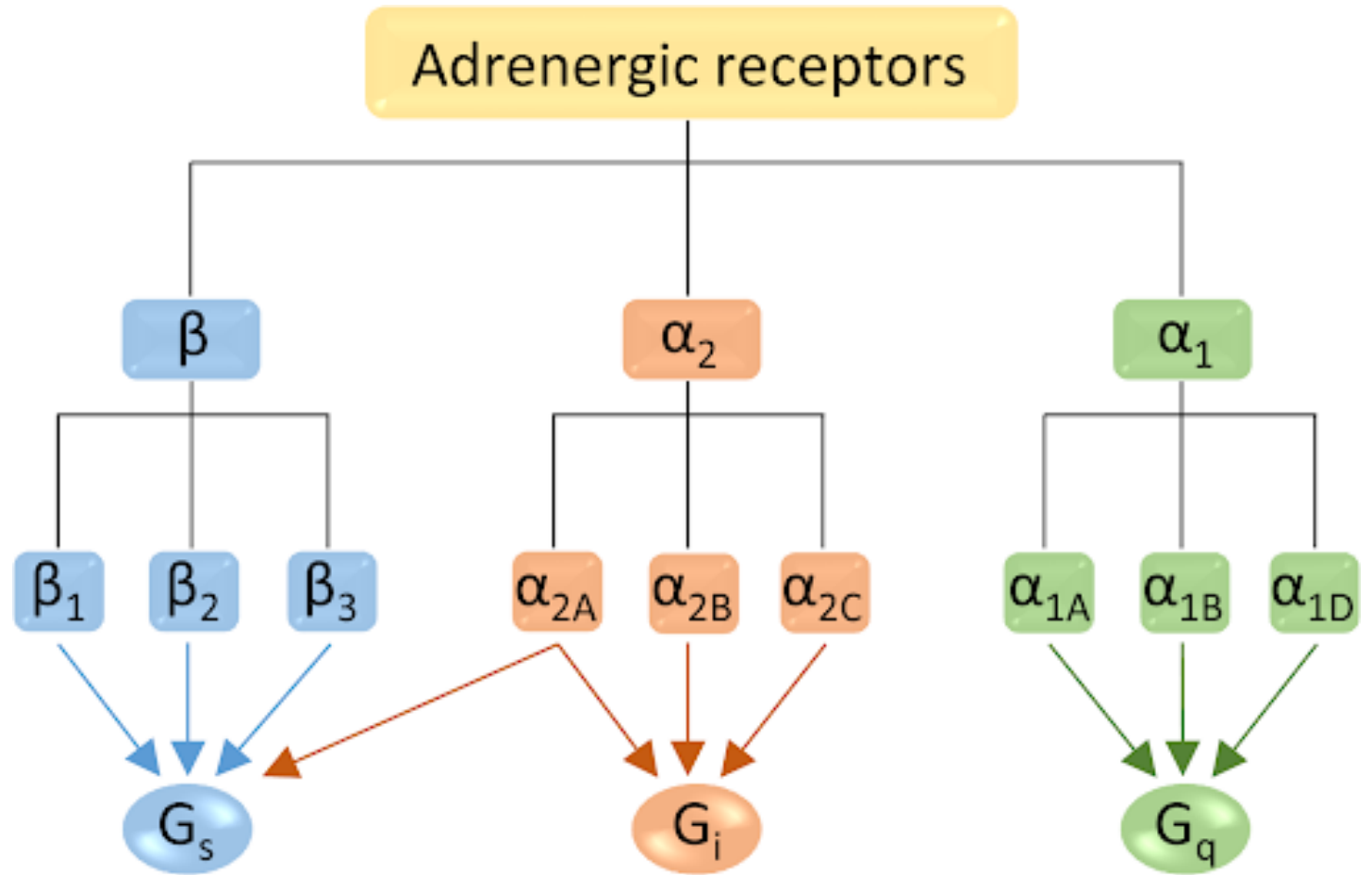

System druhéh poslů



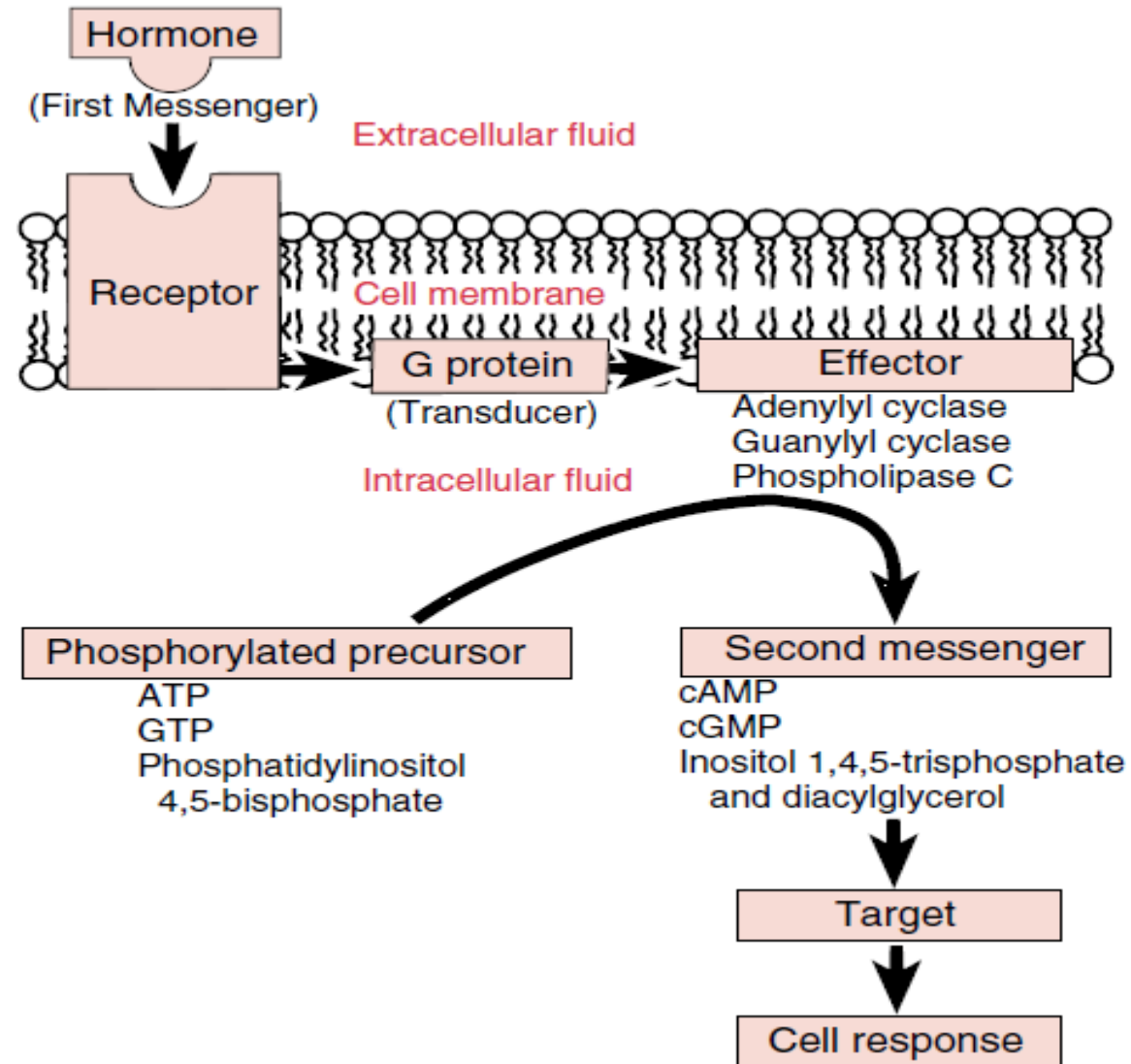

Autonomní nervový systém

Adrenergní receptor

- Spřažený s G-proteinem
- Typ α – Excitační receptory
- Typ β – Inhibiční receptory



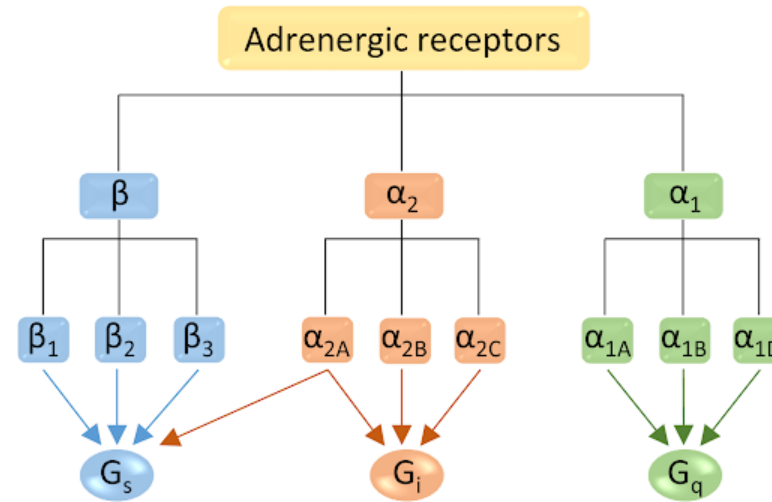

Receptor Type	Primary Mechanism of Action	Examples of Tissue Distribution	Examples of Action
α_1	\uparrow IP3 and Ca^{++} , DAG	Sympathetic postsynaptic nerve terminals	Increase vascular smooth muscle contraction
α_2	\downarrow cAMP	Sympathetic presynaptic nerve terminals, beta cell of pancreatic islets	Inhibit norepinephrine release, inhibit insulin release
β_1	\uparrow cAMP	Heart	Increase cardiac output
β_2	\uparrow cAMP	Liver; smooth muscle of vasculature, bronchioles, and uterus	Increase hepatic glucose output; decrease contraction of blood vessels, bronchioles, and uterus
β_3	\uparrow cAMP	Liver, adipose tissue	Increase hepatic glucose output, increase lipolysis

Autonomní nervový systém

FIGHT OR FLIGHT
BOJUJ nebo UTEČ



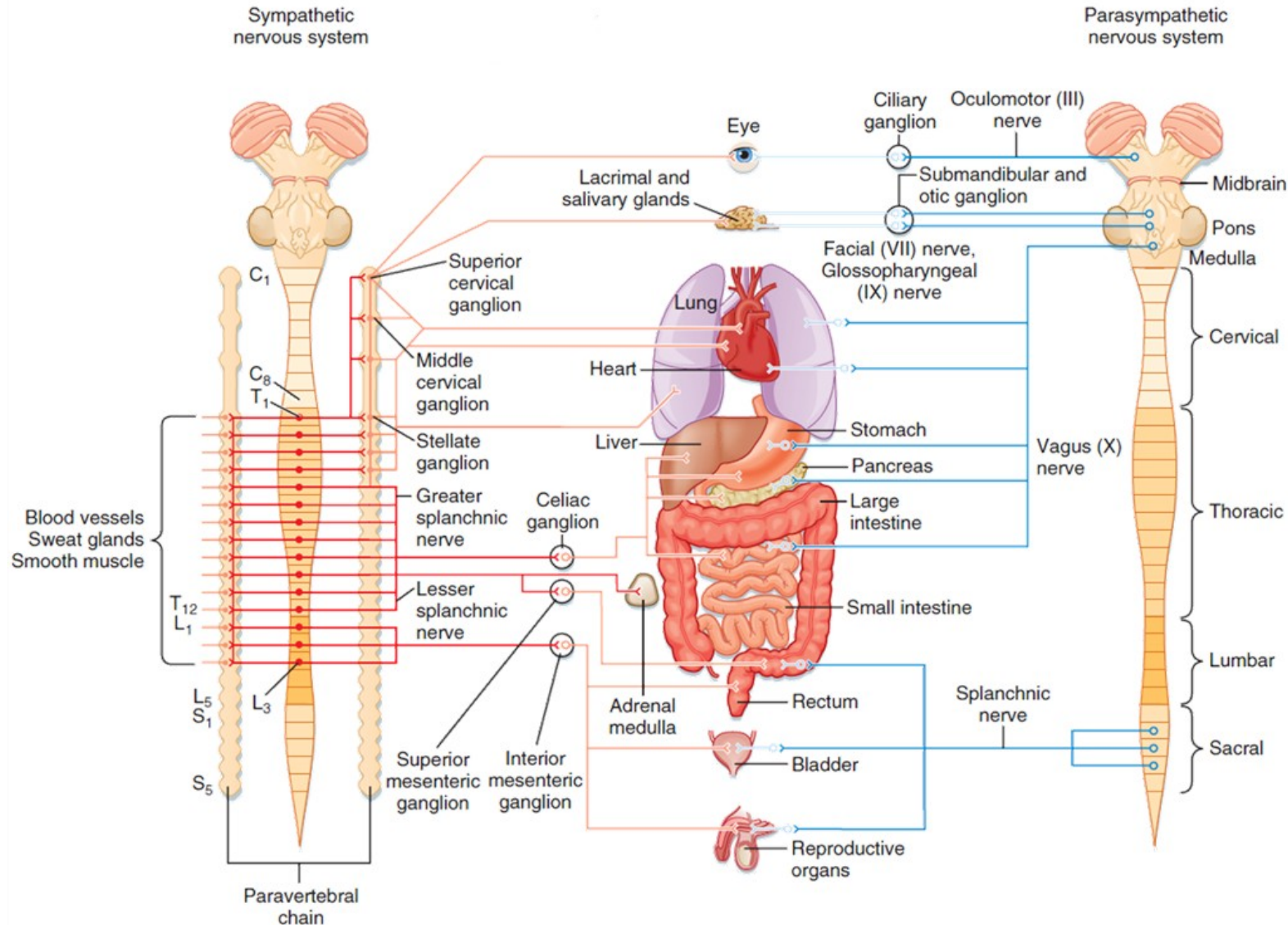

REST OR DIGEST
ODPOČÍVEJ nebo
ZPRACOVÁVEJ POTRAVU

Sympathetic nervous system

Fight or flight response

Energy/store consumption

Preganglionic neuron
– Spinal cord
-Thoraco - lumbar system

Ganglia *Paravertebral*
-Truncus sympathicus
- Majority
Prevertebral
-Plexus aorticus

Mostly diffuse effect



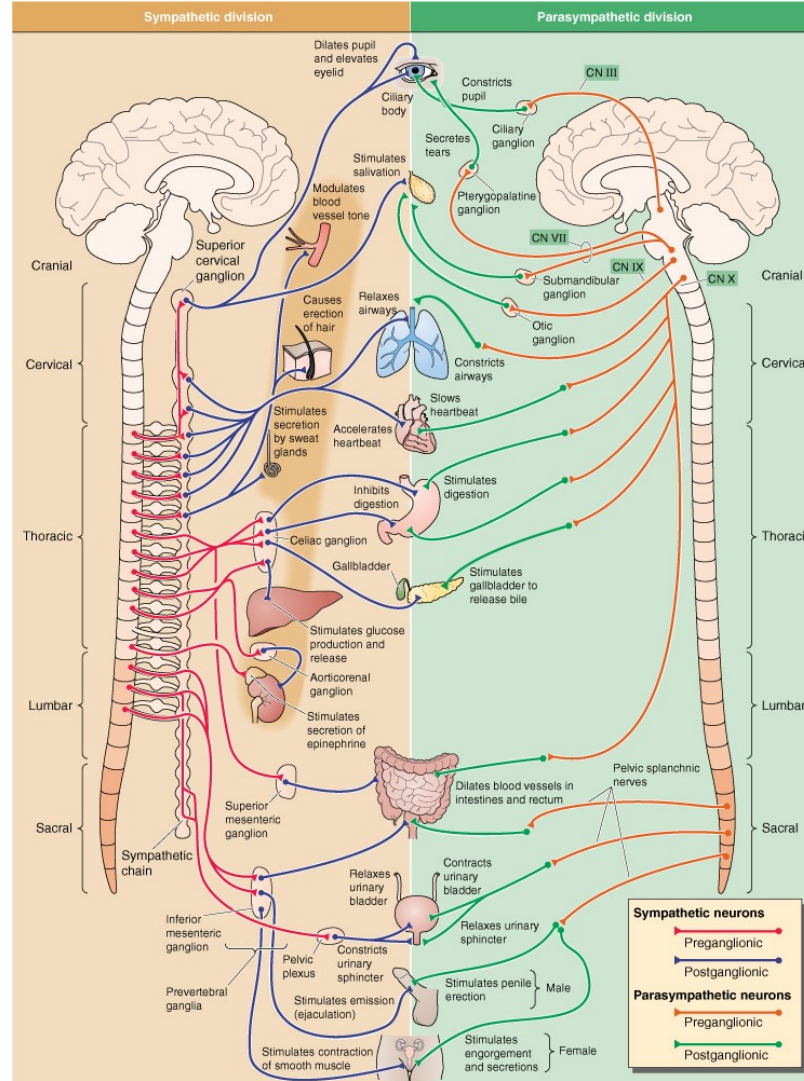

Parasympathetic nervous system

Rest and digest response

Energy conservation/en.
store production

Preganglionic neuron
– Brain stem and spinal cord
– cranio-sacral system

Ganglia
Close to target organs or intramurally

Mostly local effect

Sympathetic nervous system



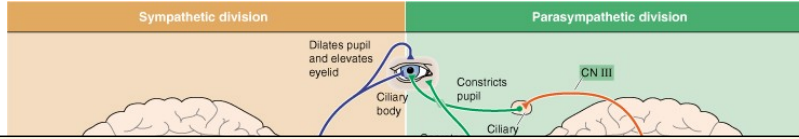

Parasympathetic nervous system

	System/function	Parasympathetic	Sympathetic	
Fight or flight response	Cardiovascular	Decreased cardiac output and heart rate	Increased contraction and heart rate; increased cardiac output	digestive
Energy consumption	Pulmonary	Bronchial constriction	Bronchial dilatation	ly
	Musculoskeletal	Muscular relaxation	Muscular contraction	on/ene
Preganglionic neurons	Pupillary	Constriction	Dilatation	ore
	Urinary	Increased urinary output; sphincter relaxation	Decreased urinary output; sphincter contraction	tion
	Gastrointestinal	Increased motility of stomach and gastrointestinal tract; increased secretions	Decreased motility of stomach and gastrointestinal tract; decreased secretions	ionic
- Spinal -Thoraco system	Glycogen to glucose conversion	No involvement	Increased	on
Ganglionic neurons	Adrenal gland	No involvement	Release epinephrine and norepinephrine	m and
	Paravertebral -Truncal sympathetic - Majority			ord
Prevertebral -Plexus aorticus				l system
Mostly diffuse effect				ia



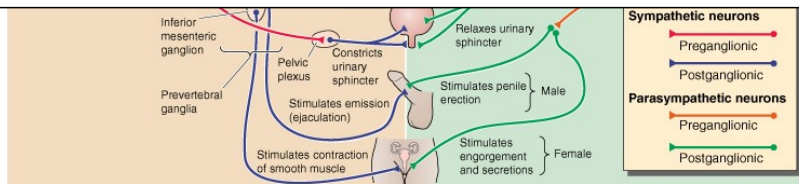

intramurally

Mostly local effect

Ovládání mozku ANS

Autonomic centers—brain stem and hypothalamus

1. Medulla

- Vasomotor center
- Respiratory center
- Swallowing, coughing, and vomiting centers

2. Pons

- Pneumotaxic center

3. Midbrain

- Micturition center

4. Hypothalamus

- Temperature regulation center
- Thirst and food intake regulatory centers

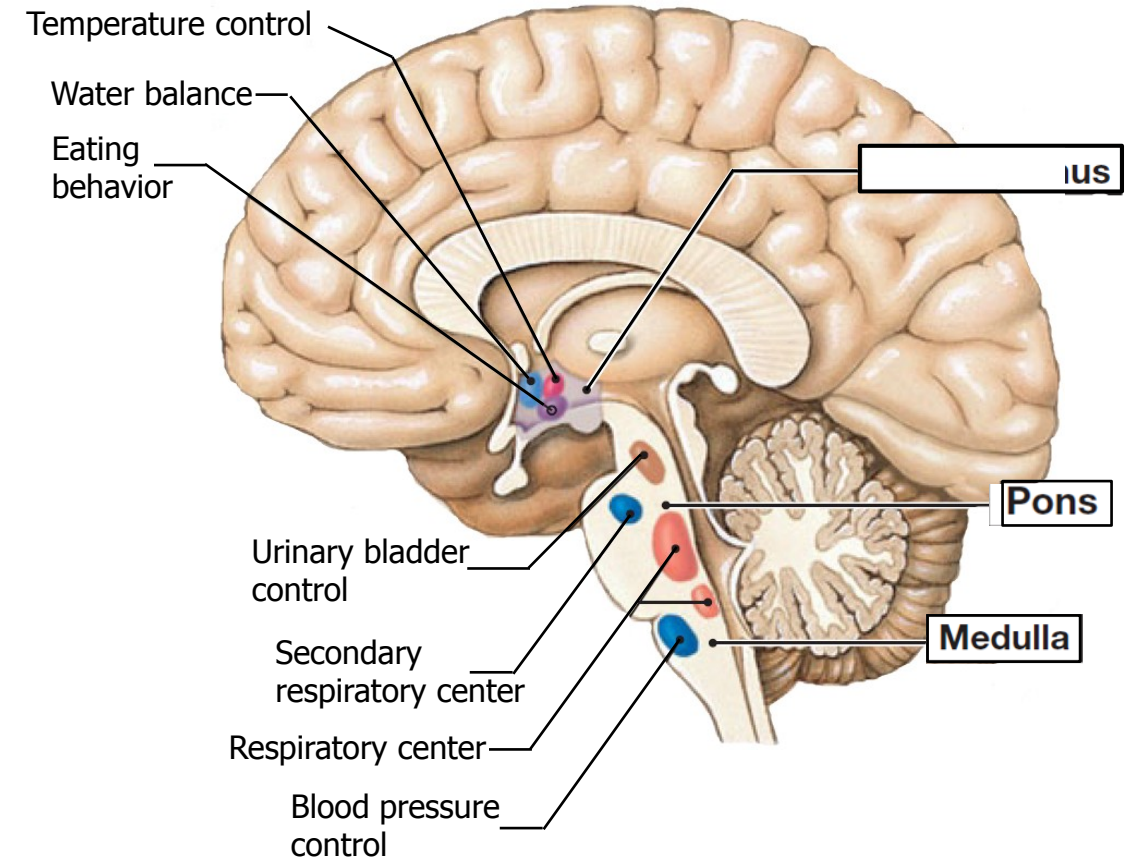

Baroreceptor vs. Chemoreceptor

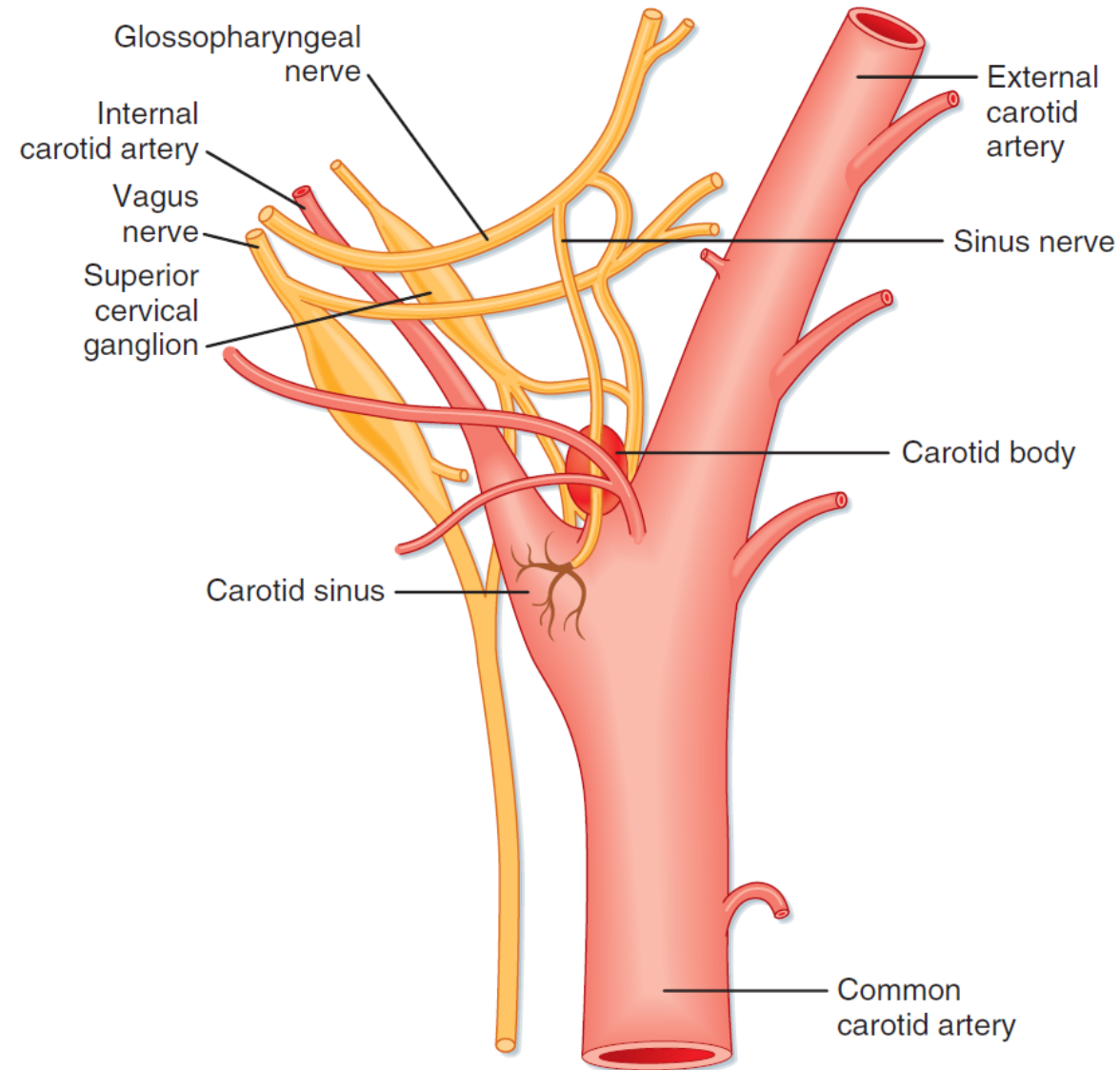

Baroreflex

- Aferentní dráha
- Parasympatická dráha
- Sympatická dráha



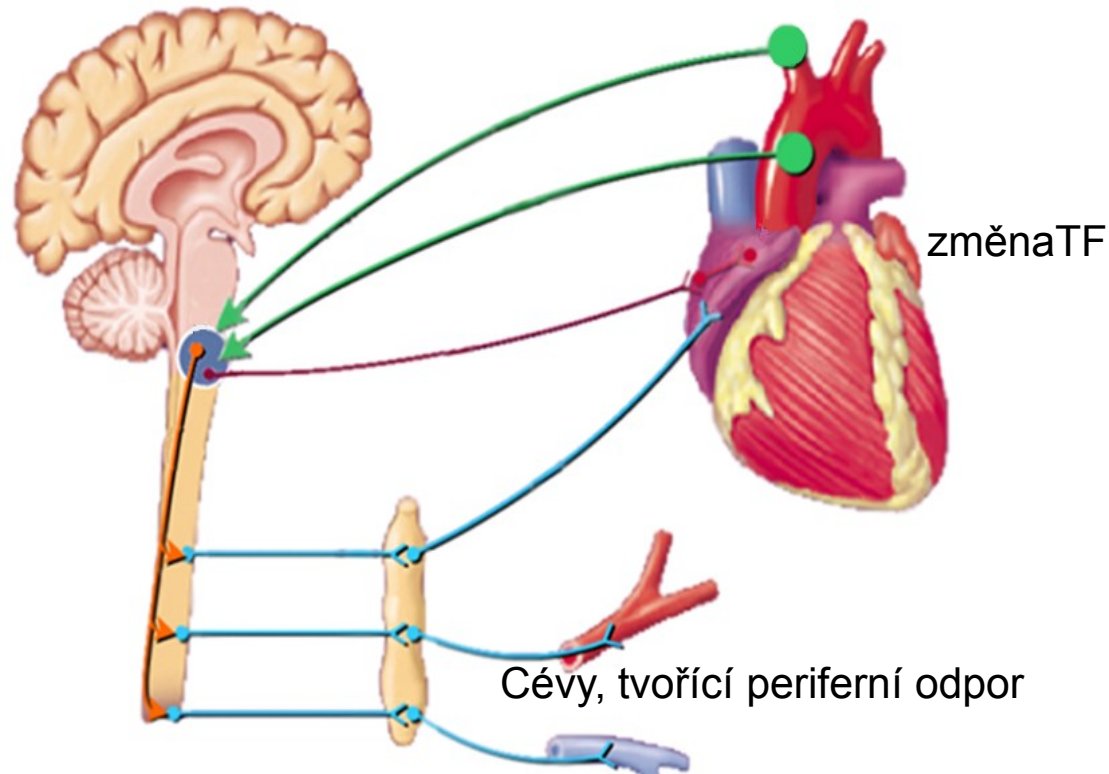

- Inotropní
 - Chronotropní
 - Dromotropní
 - Bathmotropní
- } efekt



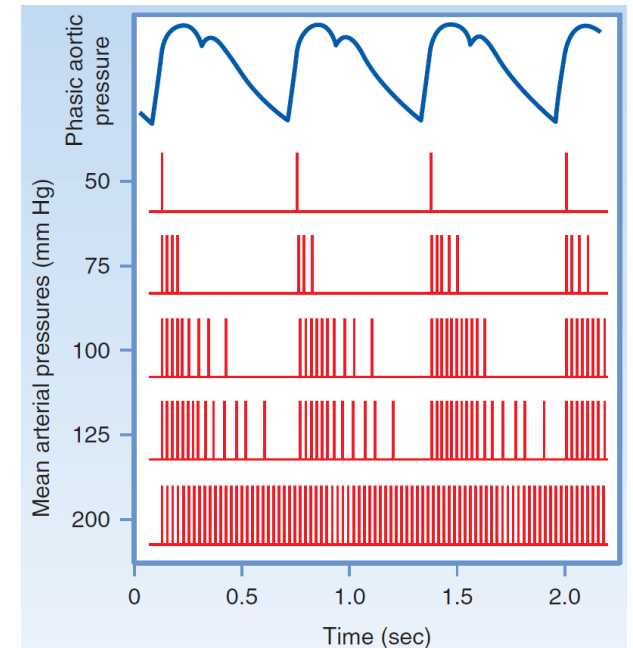

$$TK = TF \times SO \times PO$$

TF - tepová frekvence, SO - systolický objem, PO - periferní odpor

Respirační sinusová arytmie



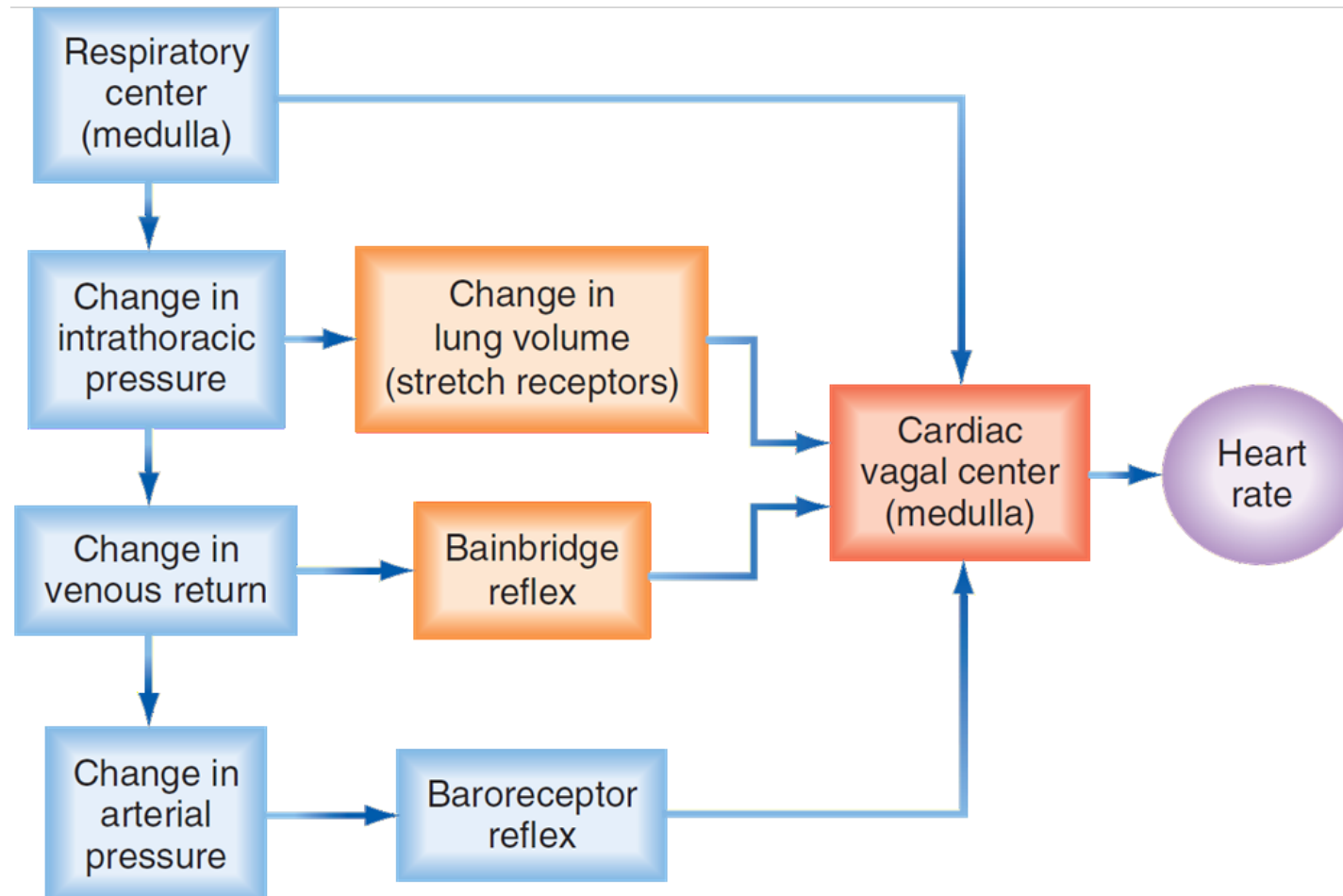

Něco navíc....

Okulokardiální reflex

- Tlak na oční bulby snižuje tepovou frekvenci (aktivace n.vagus)
- Lze využít k potlačení či úplnému zastavení náhle vzniklé srdeční tachykardie

Potápěcí reflex

- Ponoření obličeje do studené vody je doprovázeno zástavou dýchání, periferní vazokonstrikcí, bradykardií (až srdeční zástavou).

Koronární chemoreflex (Bezoldov-Hirtov-Jarischův reflex)

- Při aplikaci některých látek do levé koronární arterie (např. veratridine, kapsaicin, některé kontrastní látky, produkty ischemizující tkáň) vyvolají zástavu dechu (apnoe) a poté hyperpnoe, hypotenzi, bradykardii (aktivace n.vagus)

Chemoreflex

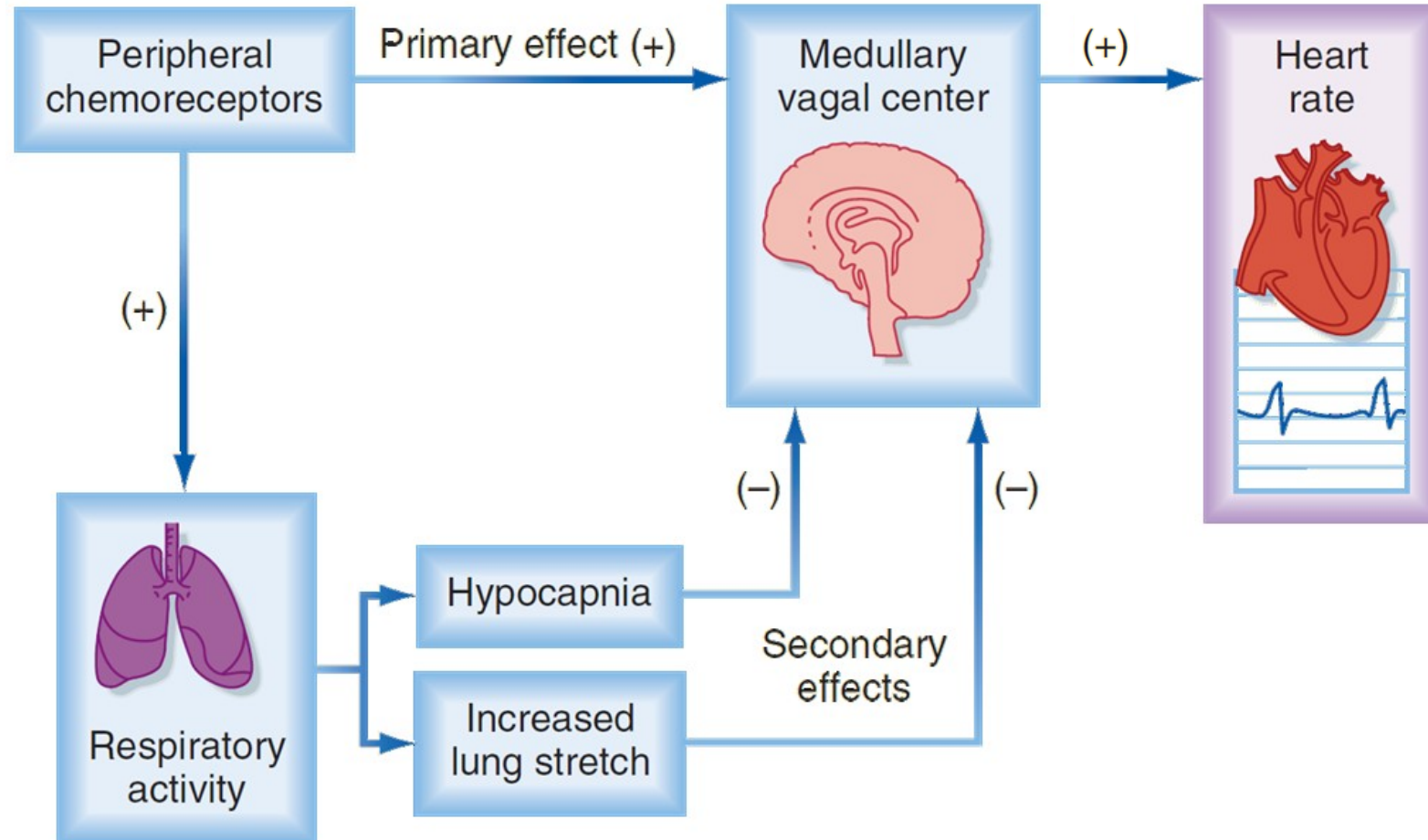

ANS and cévy



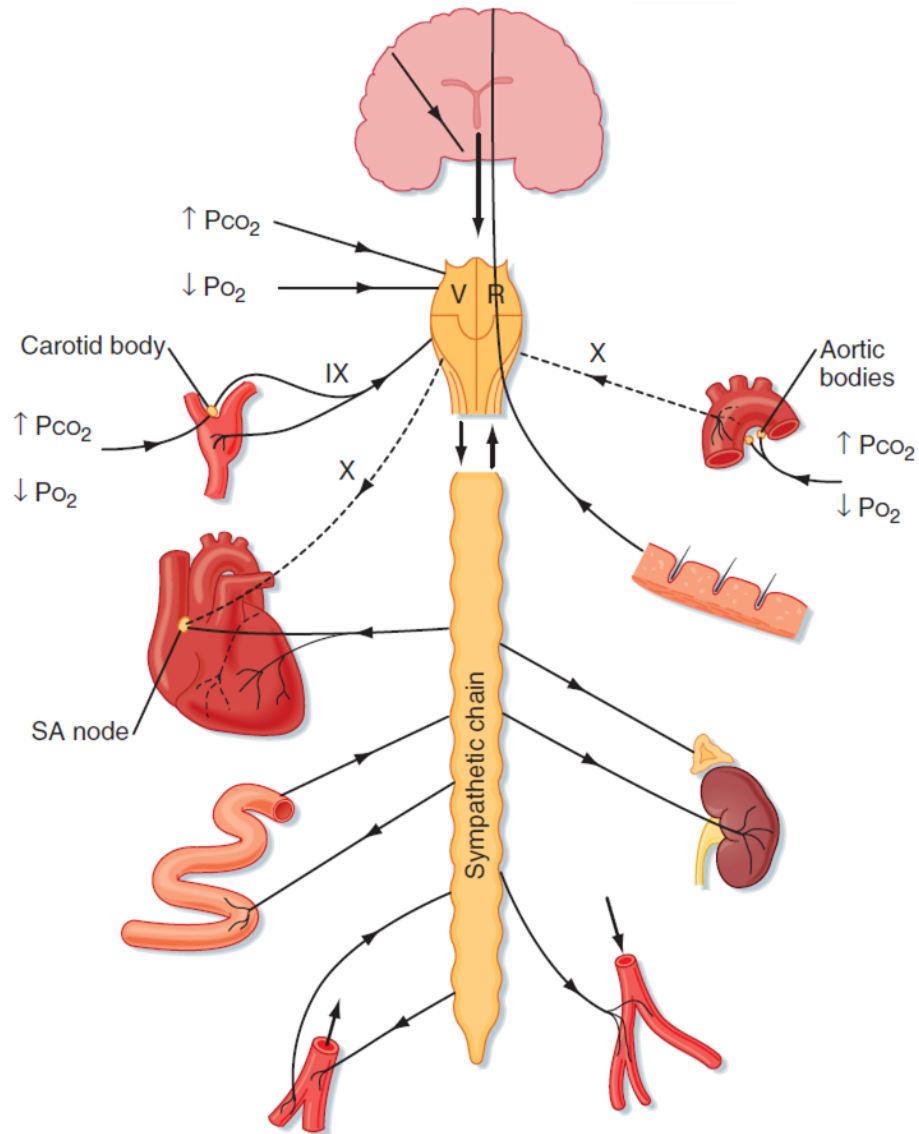

EFFECTORS	RECEPTORS	ADRENERGIC REACTION
CORONARY A.	α, β_2	C, D
SKIN A.	α	C
SKELETAL MUSCLE	α_1, β_2	C, D
BRAIN A.	α	C
LUNGS A.	α, β_2	C, D
ABDOMINAL A.	α, β_2	C, D
VEINS	α, β_2	C, D

GIT – Enterický nervový systém

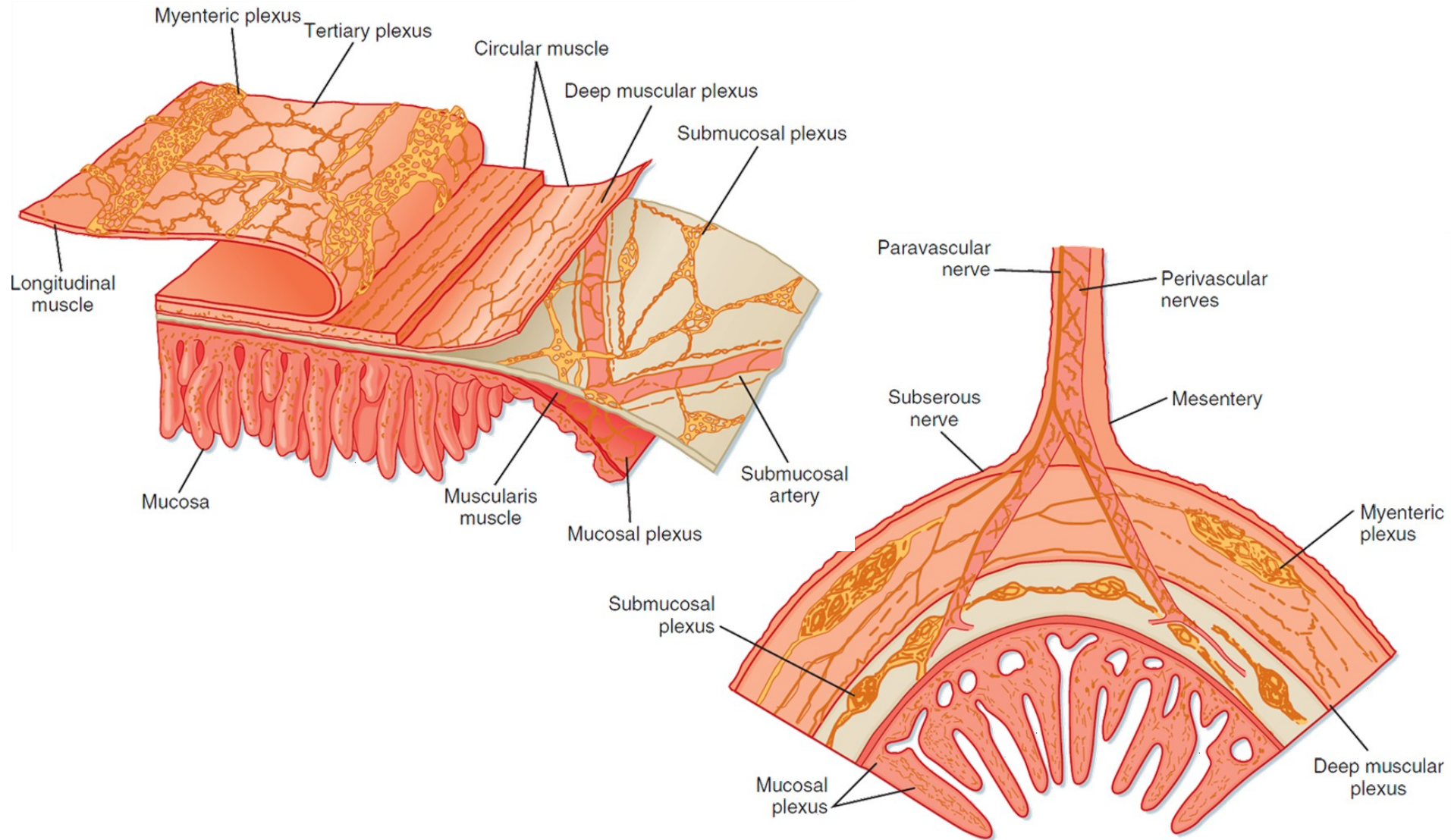

GIT a ANS

SNS



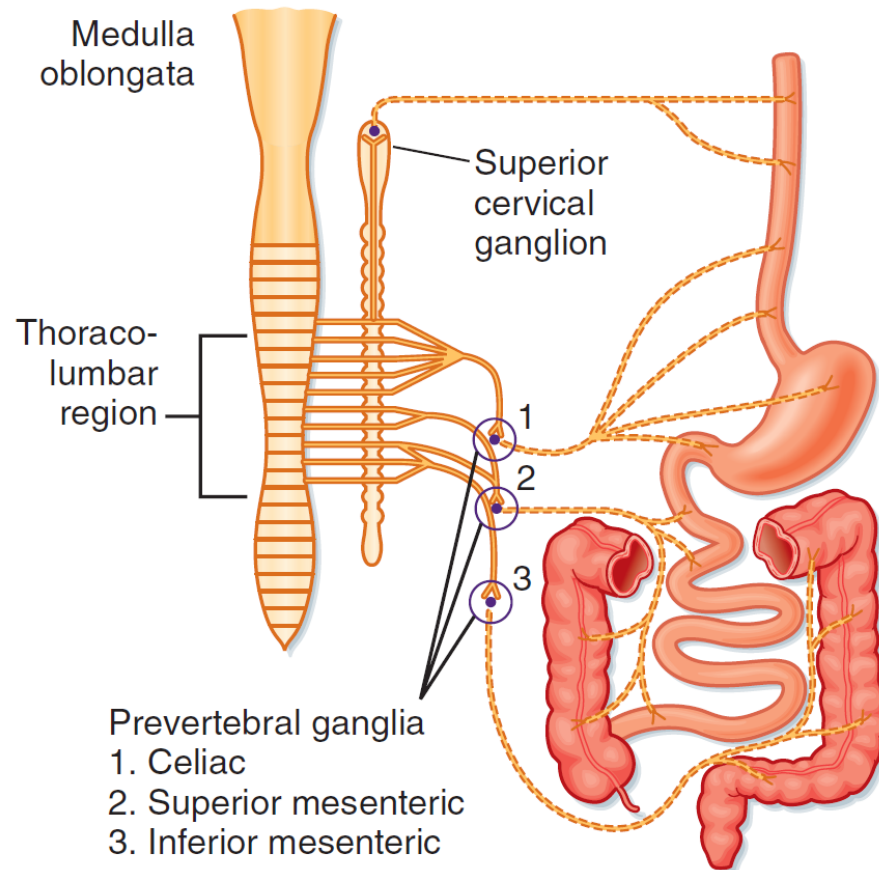

PNS



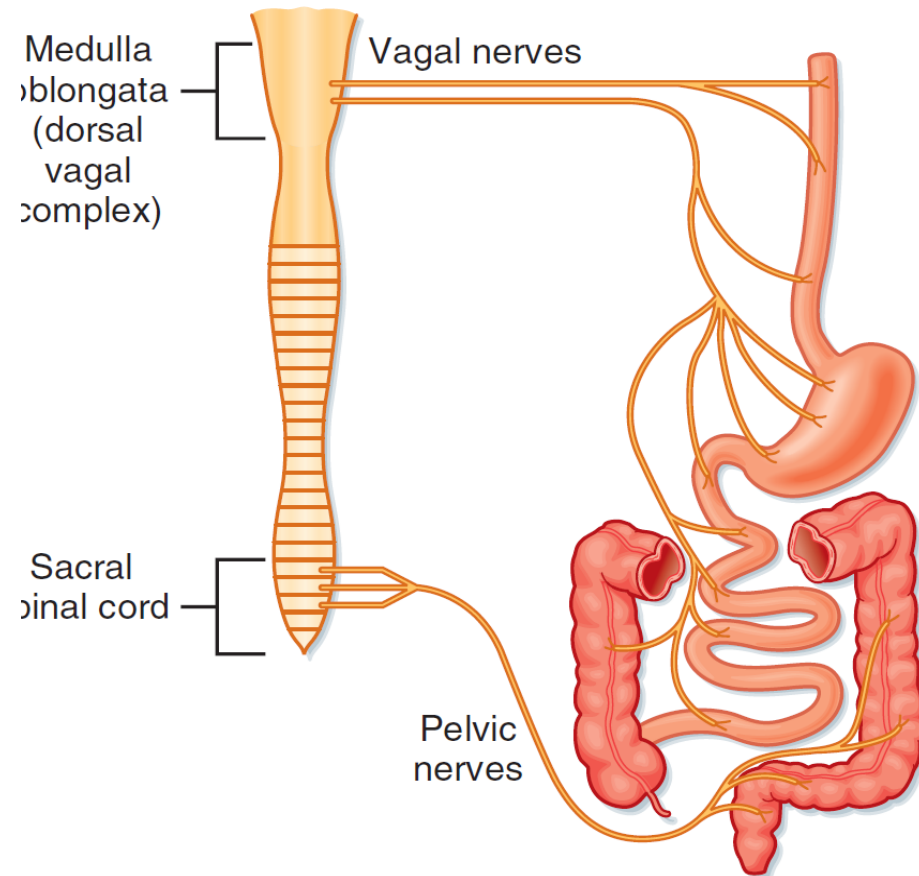

ANS a močový měchýř

SNS	
DETRUSOR	RELAXATION
SPHINCTER	CONTRACTION

PSN	
DETRUSOR	CONTRACTION
SPHINCTER	RELAXATION



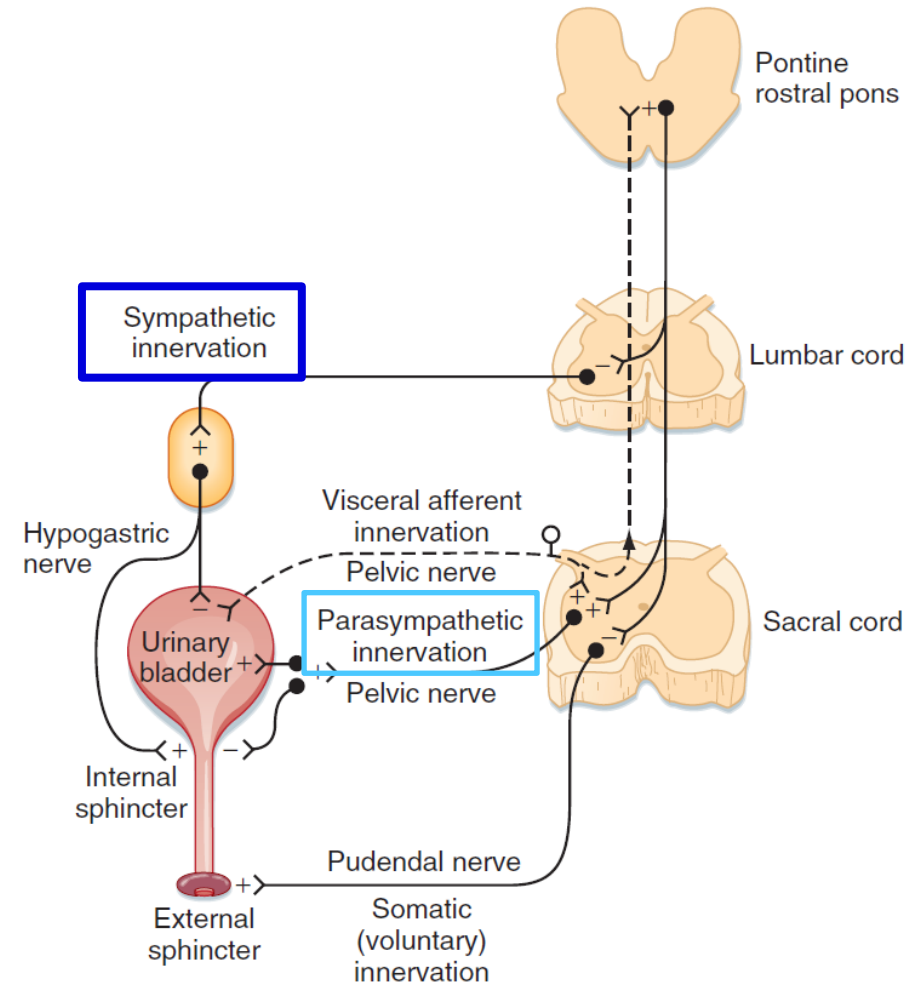

Neurogenní močový měchýř

NAME	COMMENTS
Uninhibited bladder	Lesion: above the pontine micturition center Signs: reduced awareness of bladder fullness, incontinence may occur
Upper motor neuron bladder (Detrusor-sphincter dyssynergia)	Lesion: between the pontine micturition center and sacral cord Signs: detrusor is usually spastic, simultaneous detrusor and urinary sphincter contractions increase pressures in the bladder, can lead to vesicoureteral reflux that and renal damage
Mixed type A bladder	Lesion: sacral cord lesion at the detrusor nucleus with sparing of the pudendal nucleus Signs: the detrusor muscle is flaccid, bladder is large, external urinary sphincter is spastic, incontinence uncommon
Mixed type B bladder	Lesion: sacral cord lesion at the pudendal nucleus with sparing of the detrusor nucleus Signs: the bladder is spastic and the external urinary sphincter is flaccid, incontinence is common
Lower motor neuron bladder	Lesion: sacral cord or sacral root while the thoracic sympathetic outflow to the lower urinary tract is preserved Signs: bladder is large and hypotonic, incontinence uncommon

ANS a sexuální funkce



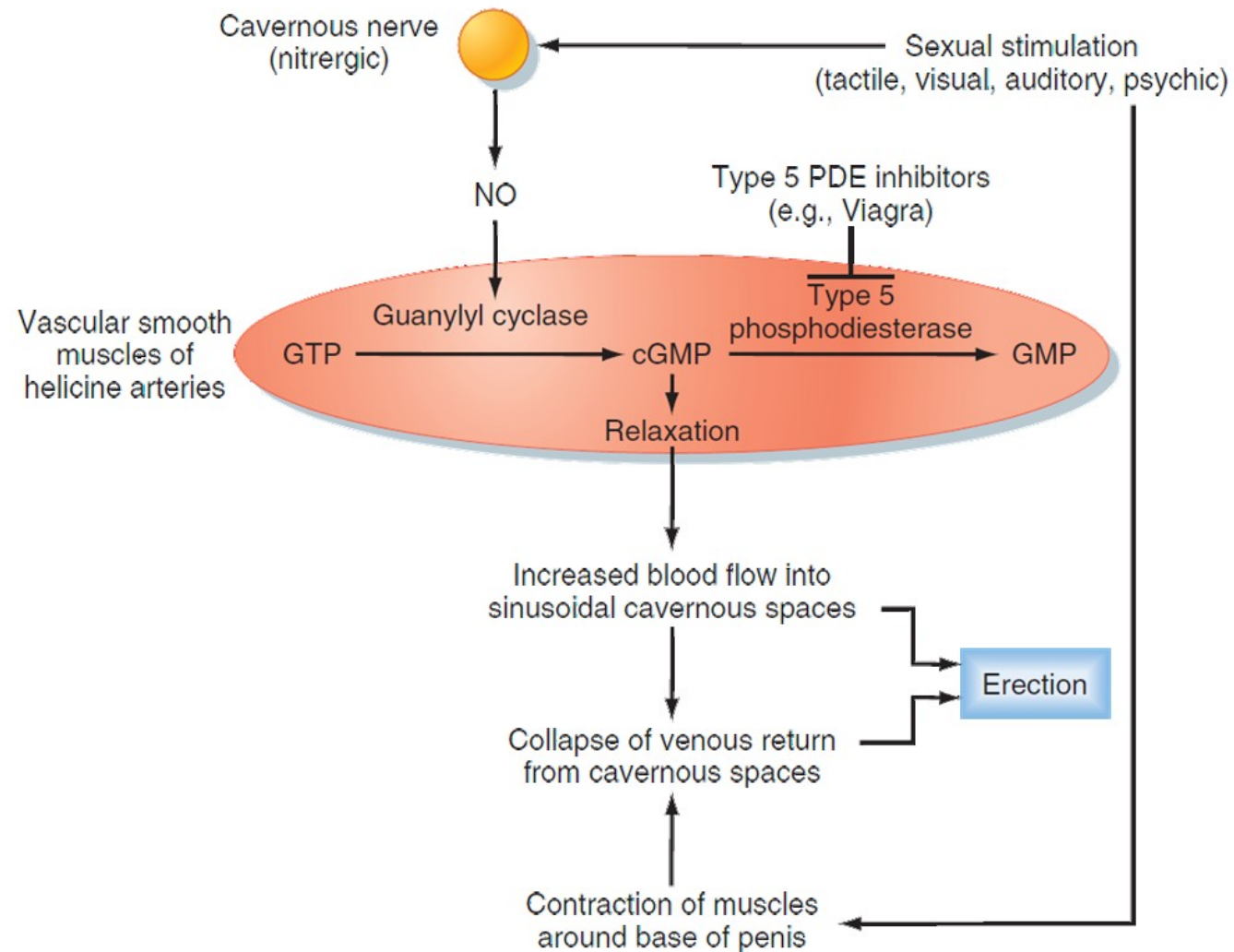

ANS a sexuální funkce



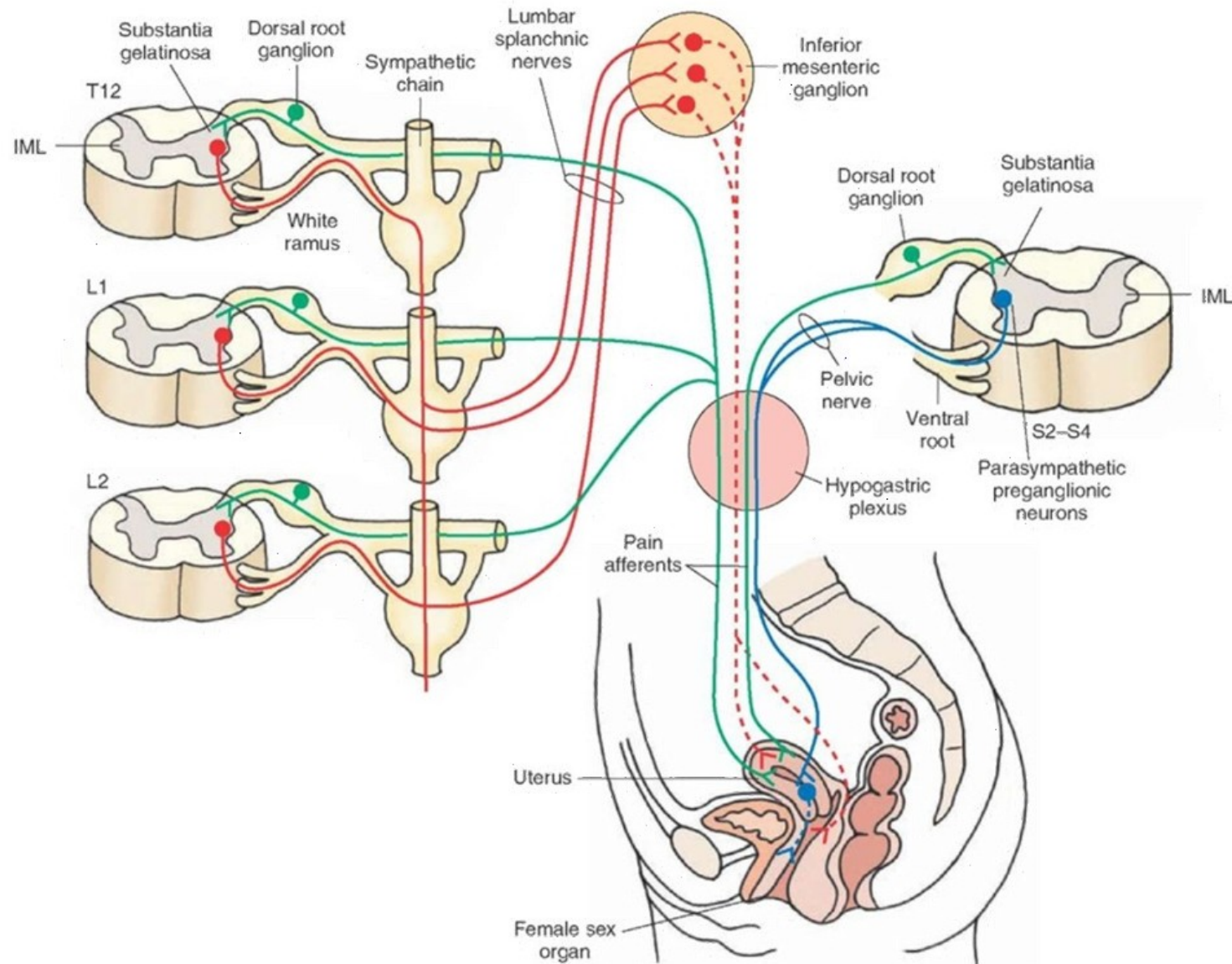

Děkuji za pozornost