SKELETON



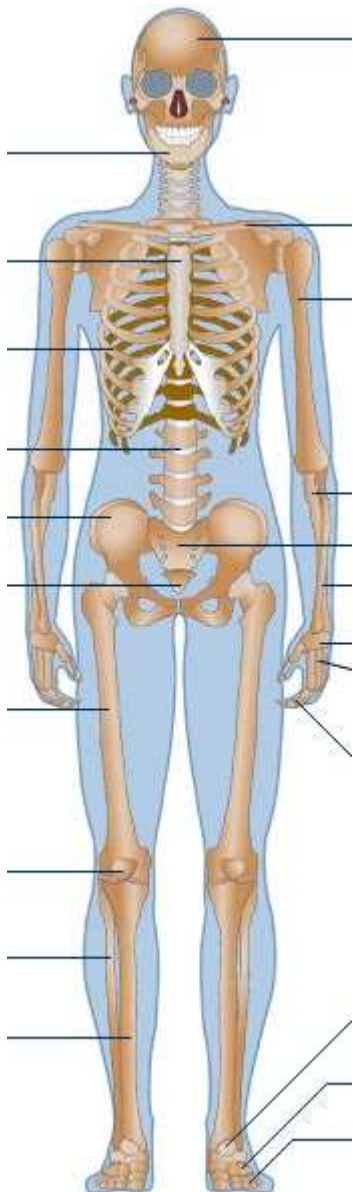

- Cranium

- Clavicle
- Humerus

- Ulna
- Sacrum
- Radius
- Carpals
- Metacarpals
- Phalanges

- Tarsals
- Metatarsals
- Phalanges