

**Institute for Microbiology, Medical Faculty of Masaryk University
and St. Anna Faculty Hospital in Brno**

Agents of wound infections

Types of wound

- Common **superficial** injuries
- Severe **contused** wounds
- Wounds sustained **in water**
- Injuries sustained in the **tropics**
- **Surgical** wounds
- **Burns**
- **Bites** inflicted by **man**
- **Animal** bites and other injuries

Common superficial injuries

- *Staphylococcus aureus*
- *Streptococcus pyogenes*
- beta-hemolytic streptococci of other groups (above all G, F, C)

! Attention in case of the foreign body in the wound (splinter, thorn) and in case of deeper stab wounds (fork soiled by horse manure): *Clostridium tetani*



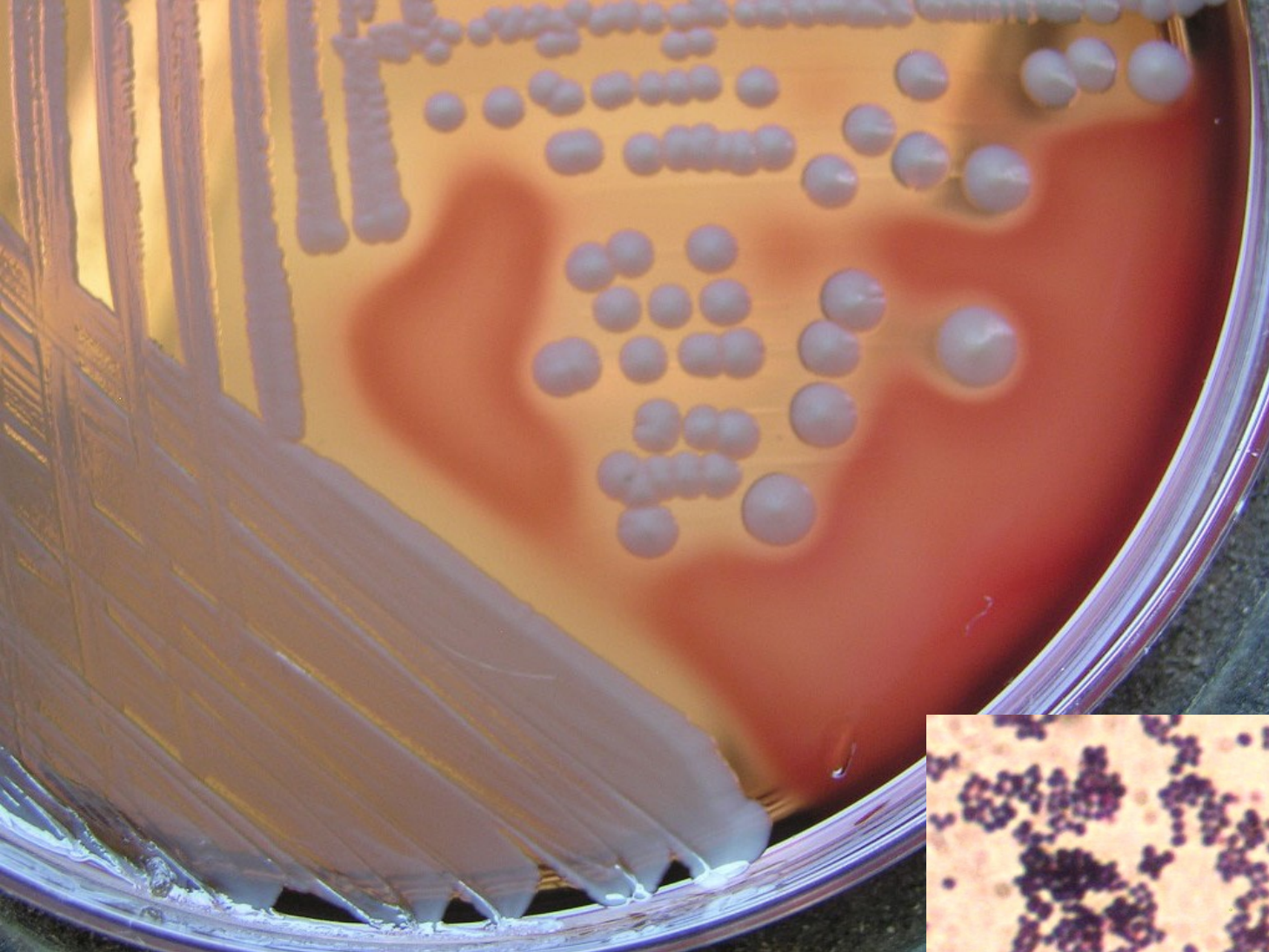

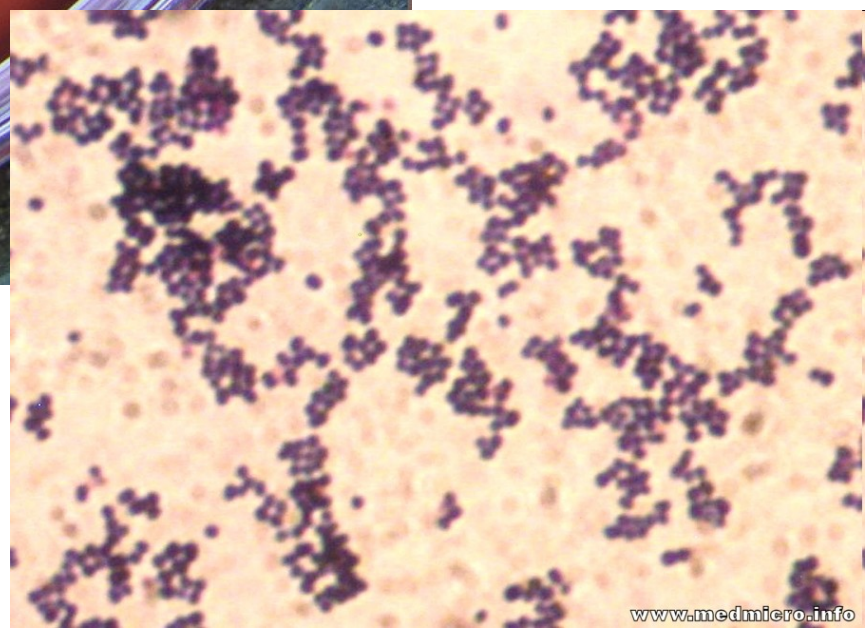

STAPHYLOCOCCI

STREPTOCOCCI

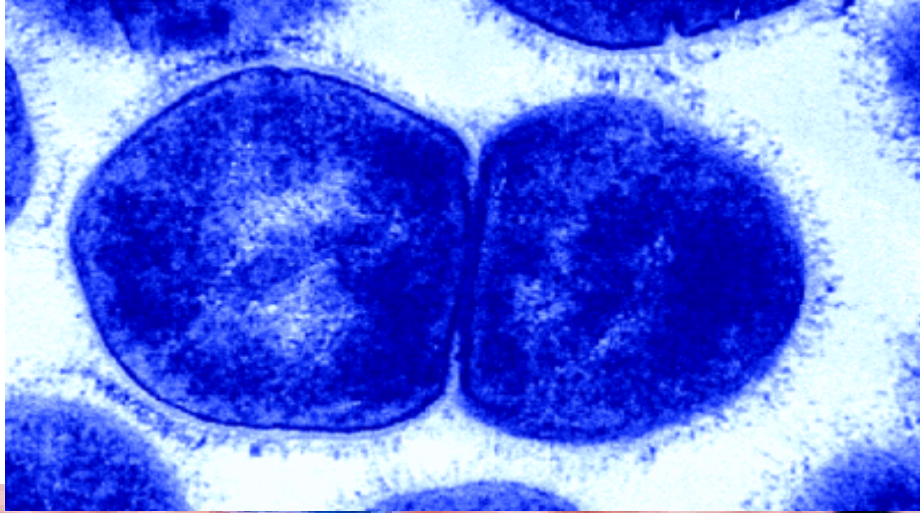

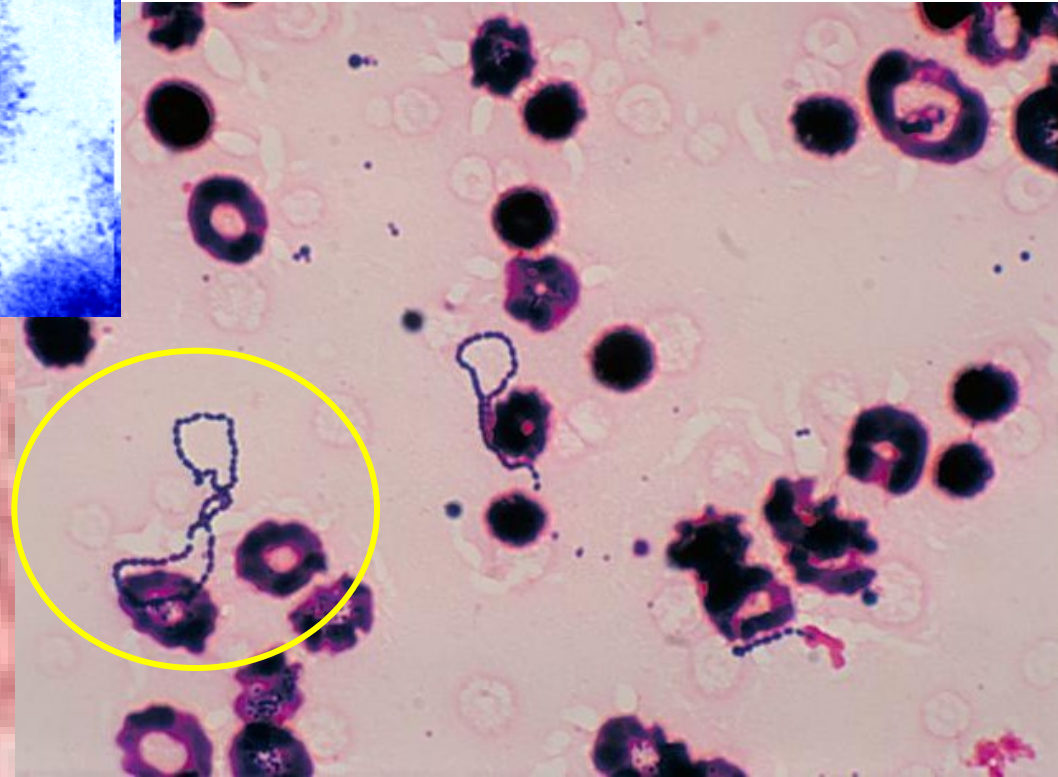

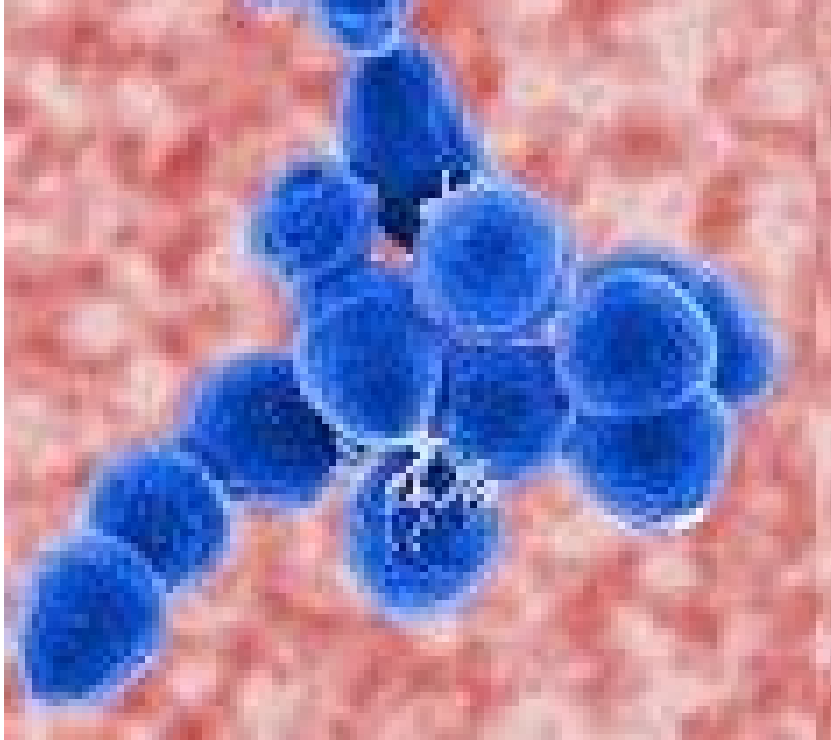

Left: microbewiki.kenyon.edu.

Below: <http://upload.wikimedia.org>



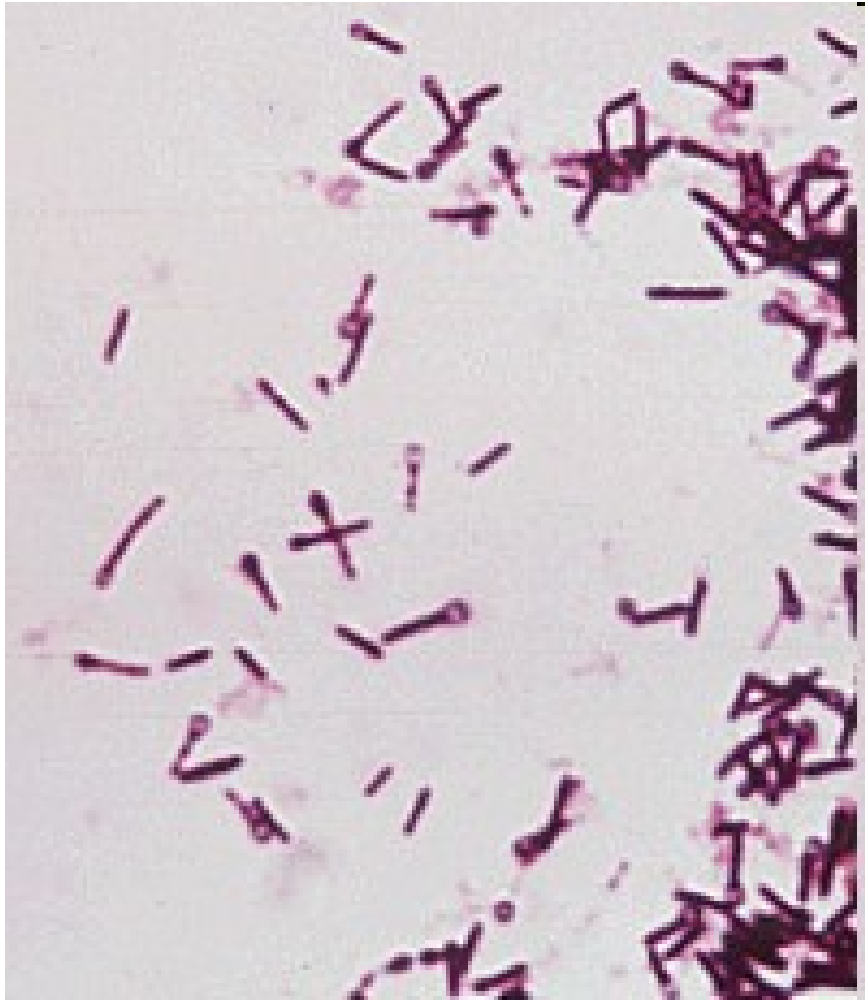

CLOSTRIDIUM TETANI



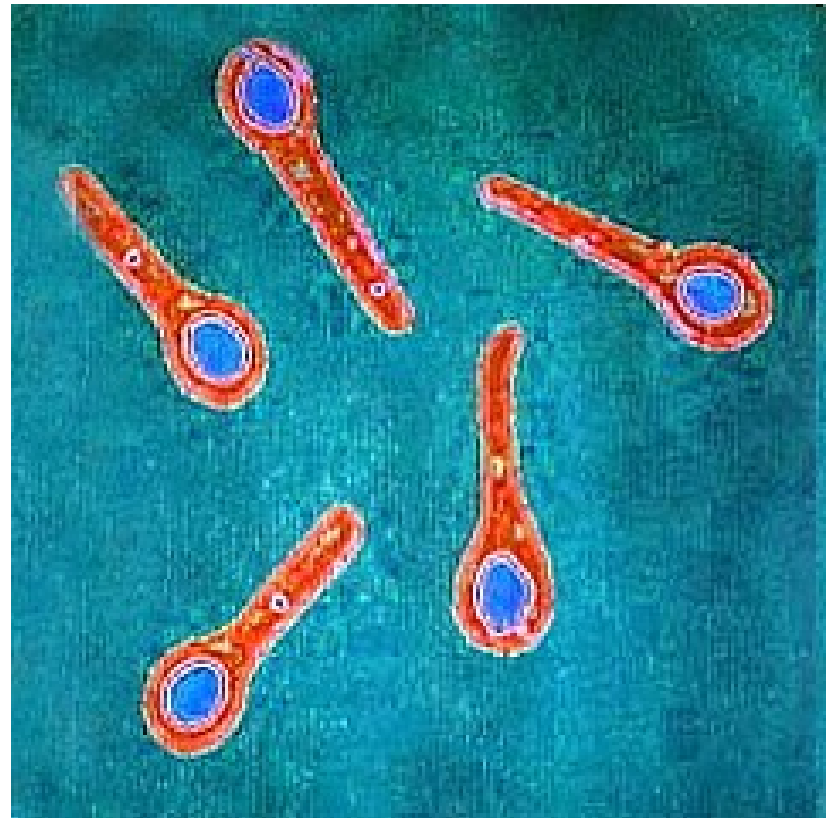

microbiologybytes.wordpress.com/

Sir Charles Bell's portrait of a soldier dying of tetanus.

The characteristic **rigidity of the body** is referred to as **opisthotonus** and **risus sardonicus**.

(Original in the Royal College of Surgeons of Edinburgh, Scotland)



Severe contused wounds

- **Agents of clostridial myonecrosis**
(*Clostridium perfringens*, *C. septicum*,
C. novyi, *C. histolyticum*)
clostridial myonecrosis = anaerobic
traumatosis = **gas gangrene** ~ malignant
edema
- ***Clostridium tetani***



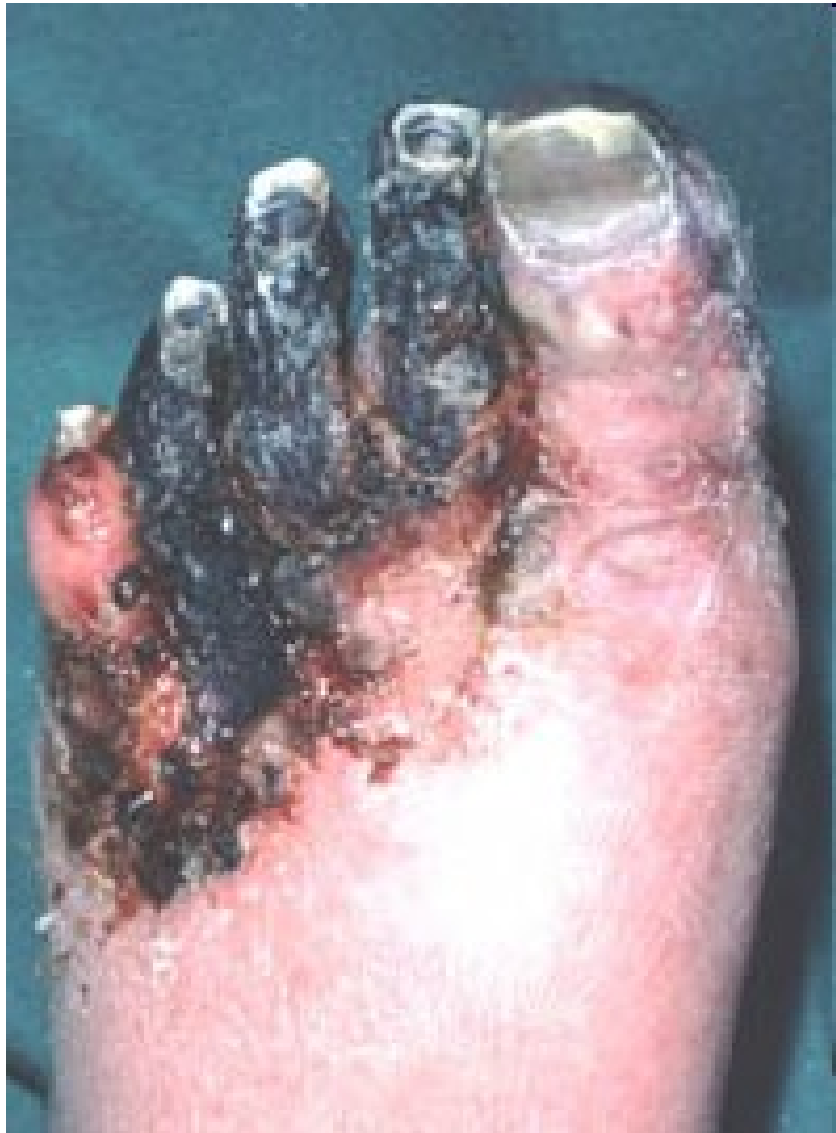

<http://www.thewoundcarecenter.com>

Wounds sustained in water

- In fresh water:

Pseudomonas aeruginosa

Aeromonas hydrophila

other pseudomonads and aeromonads

- In salt water:

Vibrio parahaemolyticus, V. vulnificus

Mycobacterium marinum (also in fresh-water swimming pools, tanks and aquaria)

Injuries sustained in the tropics

Mainly on feet

- **soil nocardiae**
(*Dermatophilus congolensis*, *Rhodococcus equi*)
- **atypical mycobacteria**
(*Mycobacterium ulcerans*, *Mycobacterium haemophilum*)
- **micromycetes**
(*Sporothrix schenckii*, *Paracoccidioides brasiliensis*)



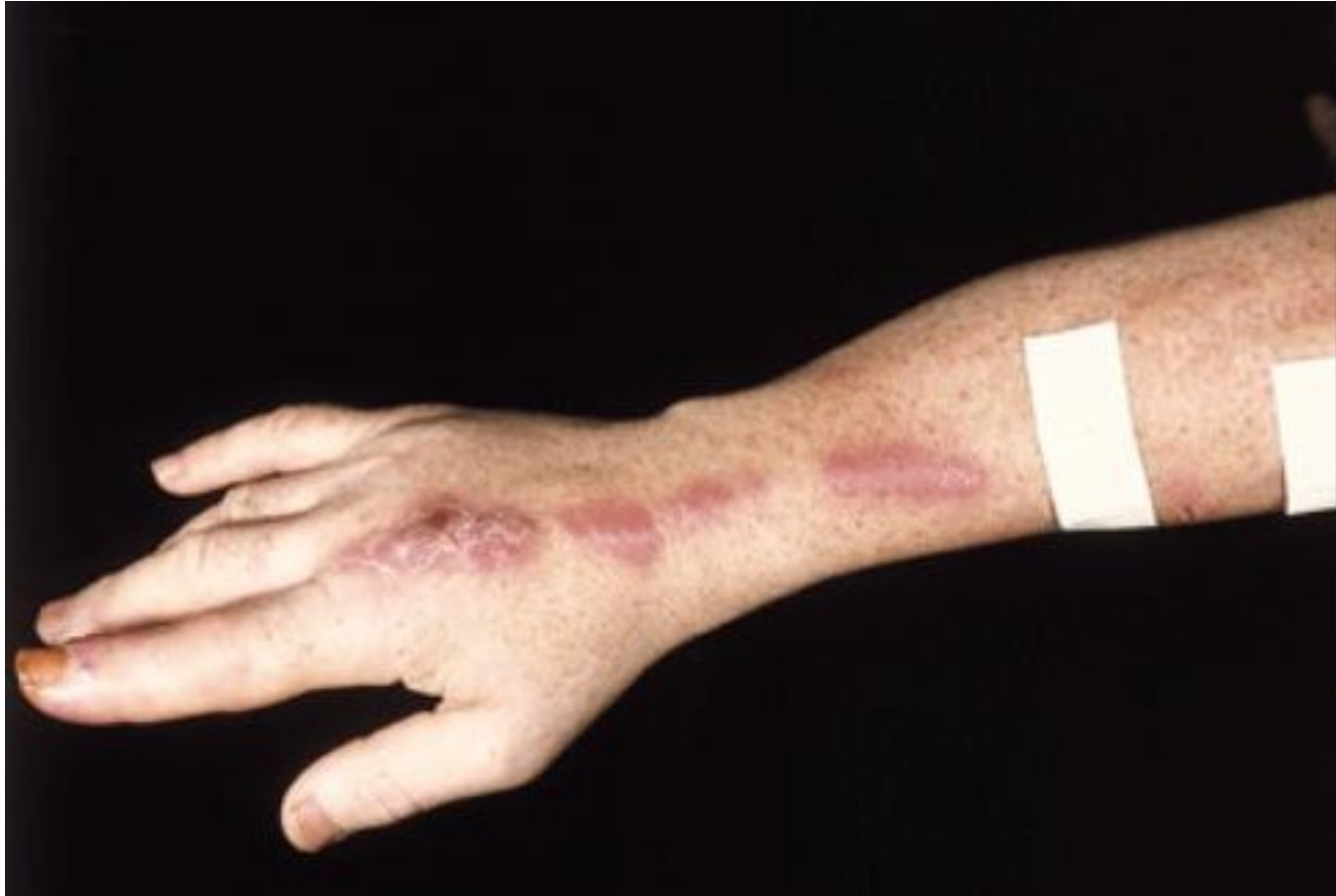

Sporothrix schenckii (a dimorphic fungus that is a yeast in the body) - usually acquired by implantation of spores at the site of minor trauma in an extremity.

Note the erythematous papule on the index finger just proximal to the nail (site of inoculation) and the linear pattern of erythematous nodules (dermal and subcutaneous) extending proximally along lymphatic vessels.

Surgical wounds

Staphylococcus aureus

coagulase-negative staphylococci
(mainly *Staph. epidermidis*)

Enterobacteriaceae (*Esch. coli*, *Pr. mirabilis*)

Streptococcus pyogenes

anaerobes

(*Peptostreptococcus micros*, *Peptostreptococcus anaerobius*, *Bacteroides fragilis*)

Burns

Mostly:

Pseudomonas aeruginosa

Staphylococcus aureus

Streptococcus pyogenes

other streptococci

enterococci

candidae and aspergilli



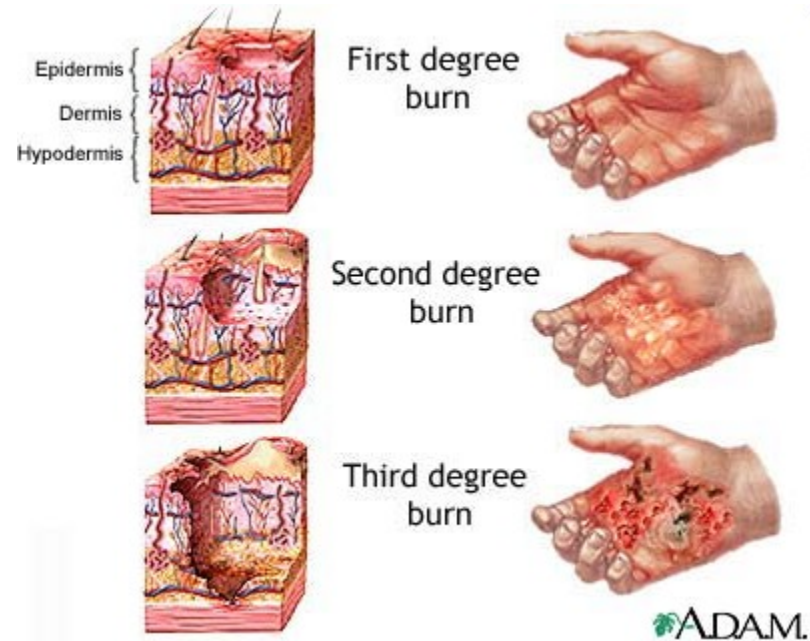

P.AERUGINOSA



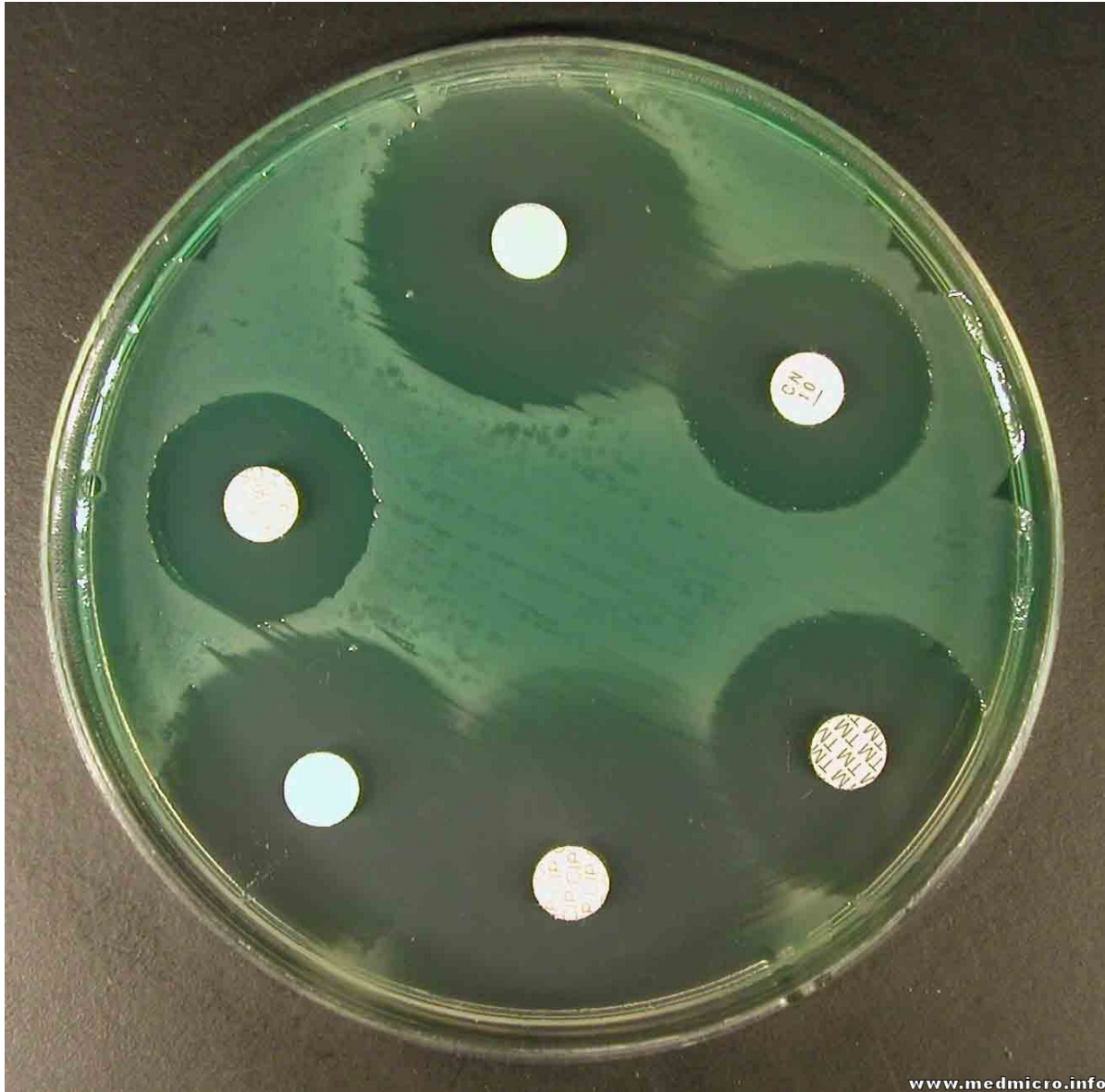

Bites inflicted by man

members of oral microflora:

- „oral streptococci“ (*Streptococcus sanguinis*, *S. oralis*, *S. anginosus*)
- anaerobes (*Fusobacterium nucleatum* ssp. *nucleatum*, *Porphyromonas gingivalis*)

Staphylococcus aureus

Animal bites

Pasteurella multocida (cats, dogs)

Staphylococcus aureus (any animal)

Capnocytophaga canimorsus (dogs)

Streptobacillus moniliformis (rats)

Spirillum minus
(mice, rats, cats, dogs)

Other injuries by animals

Francisella tularensis (rodents, hares – tularemia)

Bartonella henselae (cat scratch disease)





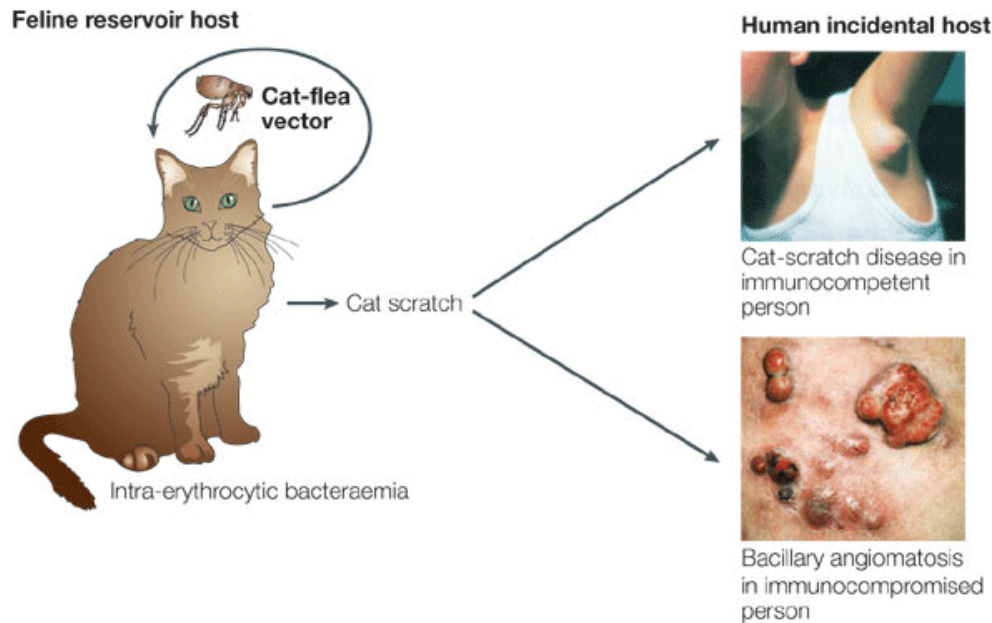

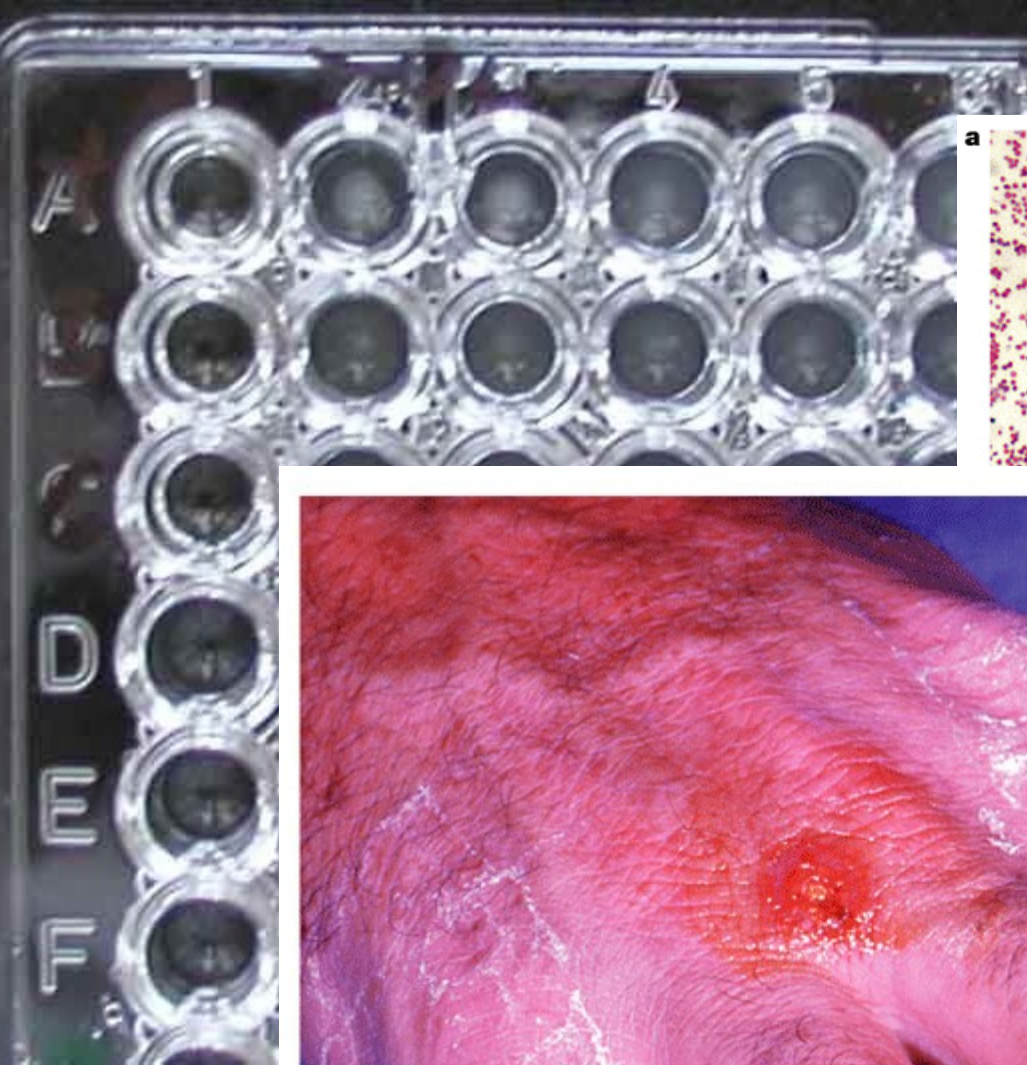

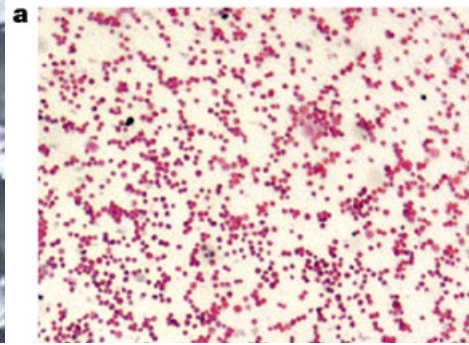

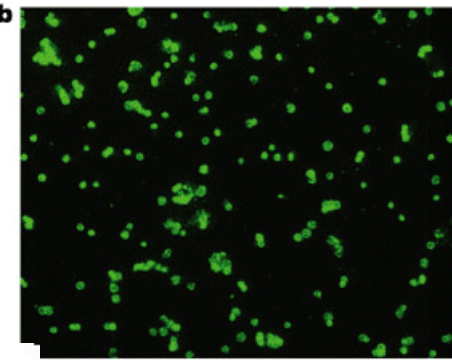

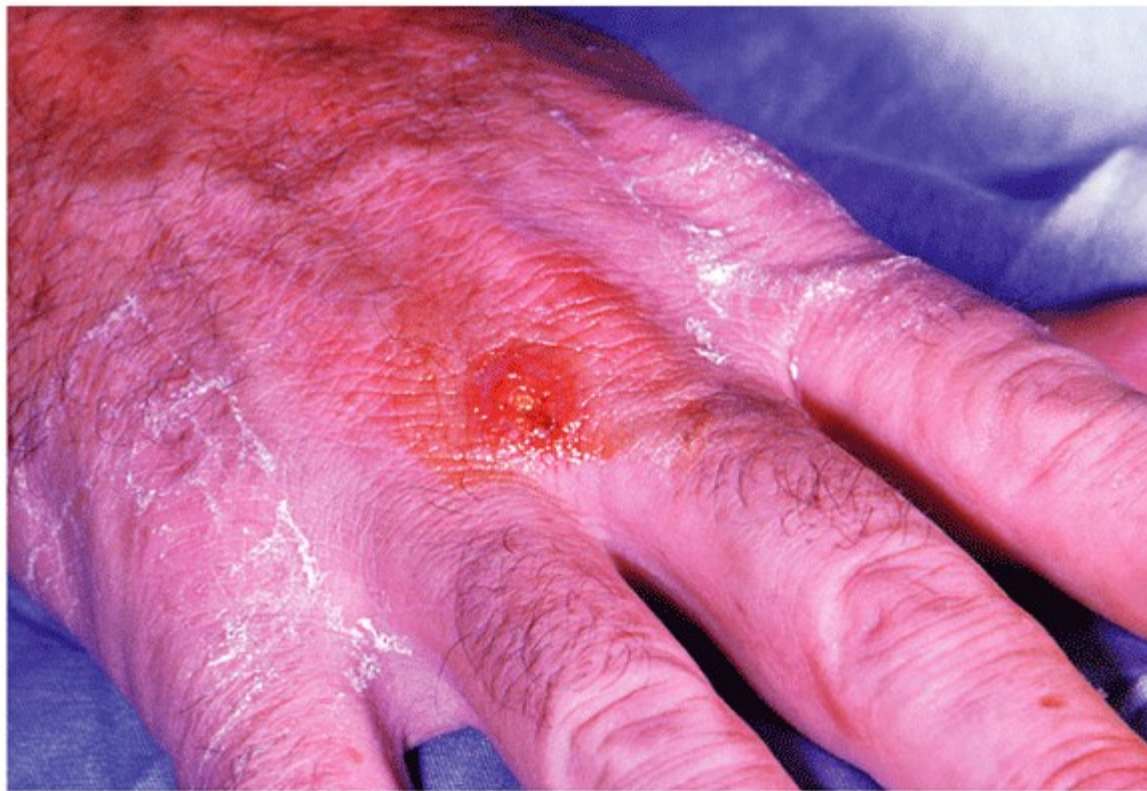

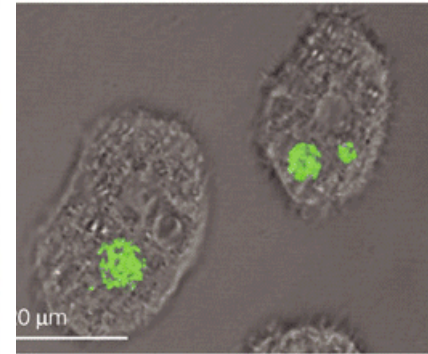

Nature Reviews | Microbiology

FRANCISELLA TULARENSIS

Nature Reviews | Microbiology

Other injuries by animals

Erysipelothrix rhusiopathiae
(pigs, carps – erysipeloid)



Bacillus anthracis (herbivores – skin anthrax,
pustula maligna)

Burkholderia mallei (horses, donkeys –
glanders, malleus)





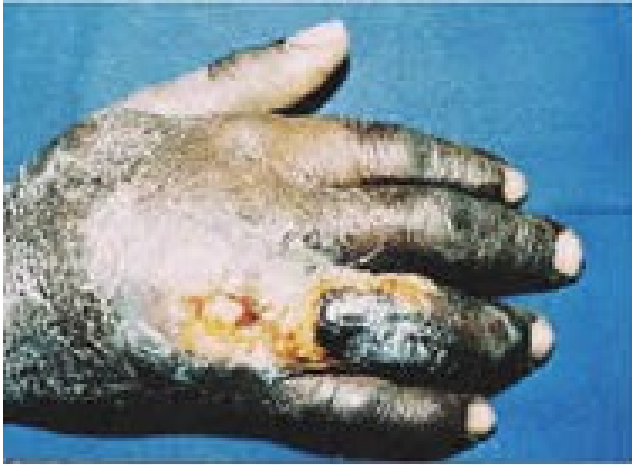

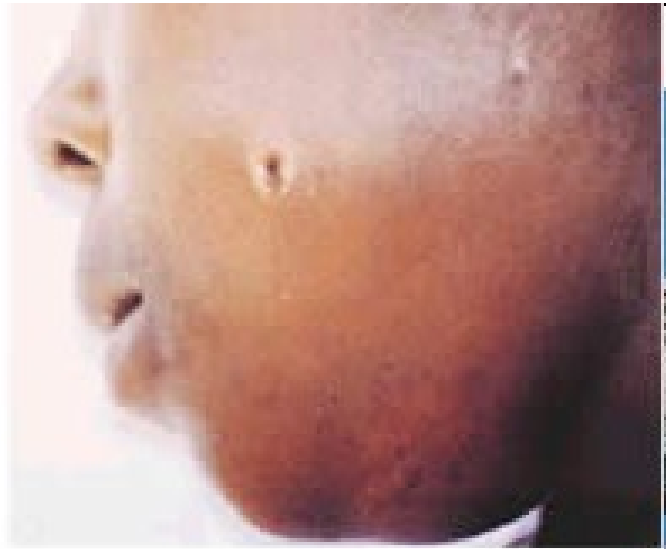

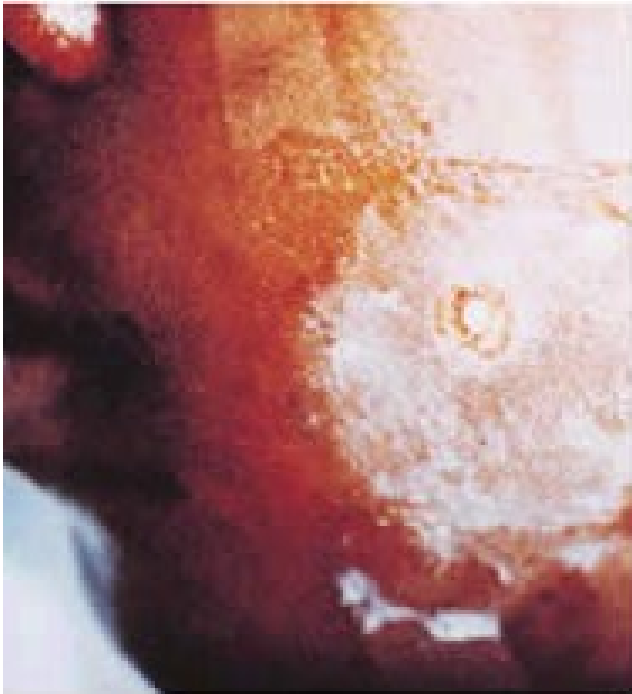

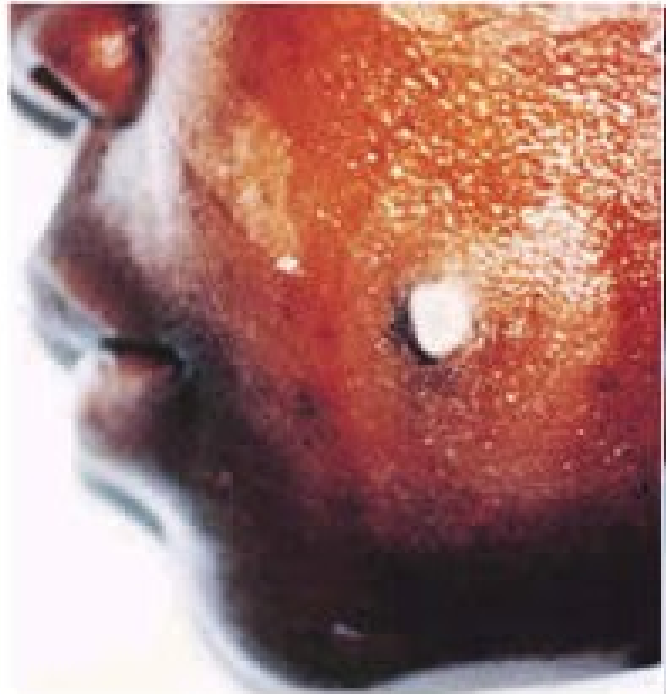

CUTANEOUS FORMS OF ANTHRAX

<http://www.bt.cdc.gov>

Homework 6

Egon Schiele
(1890-1918):
Dead mother
(1910)



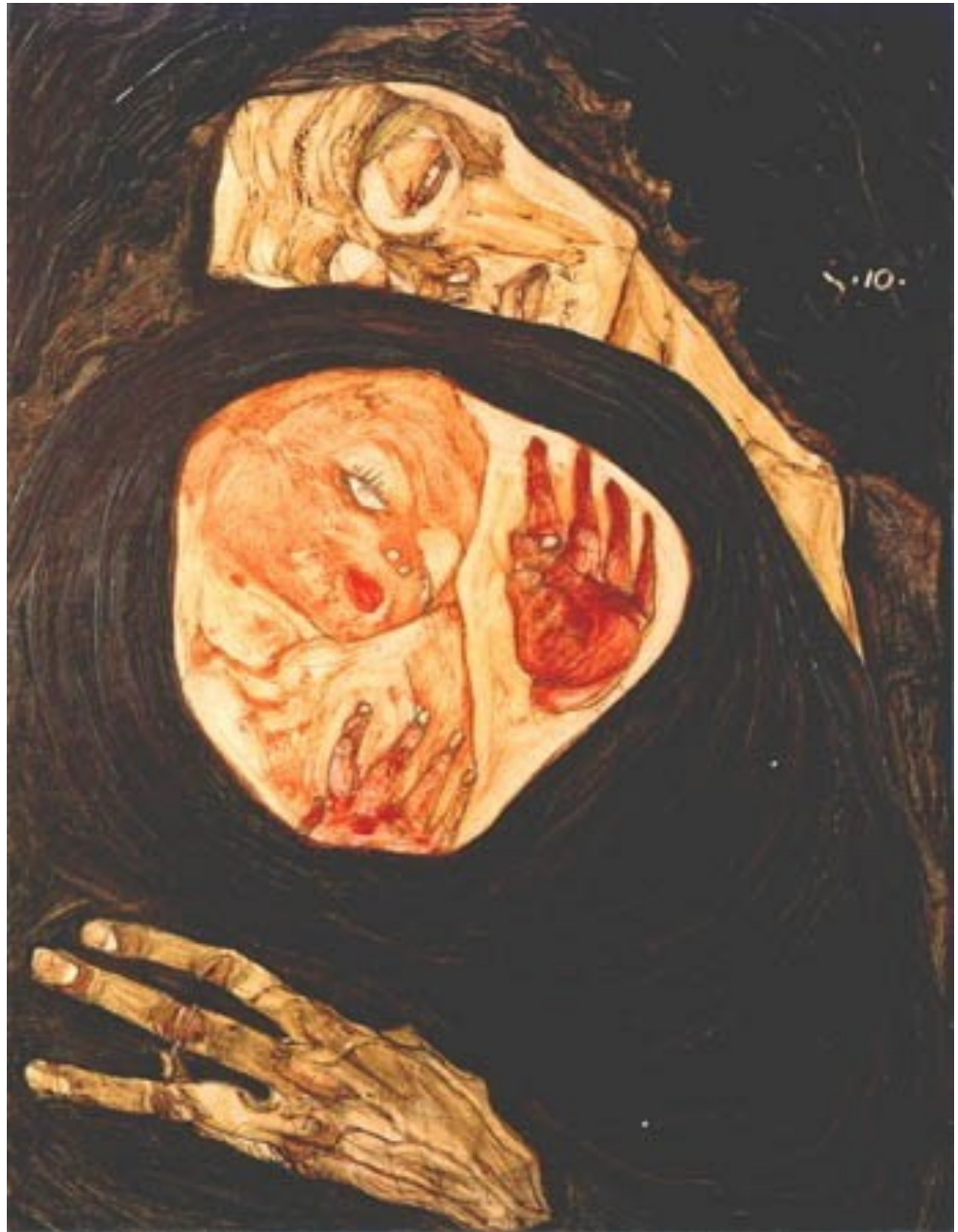

Homework 7

Who is the author of this painting and what is its name?

