CRANIAL NERVES I

CN I – NN. OLFACTORII
CN II – N. OPTICUS



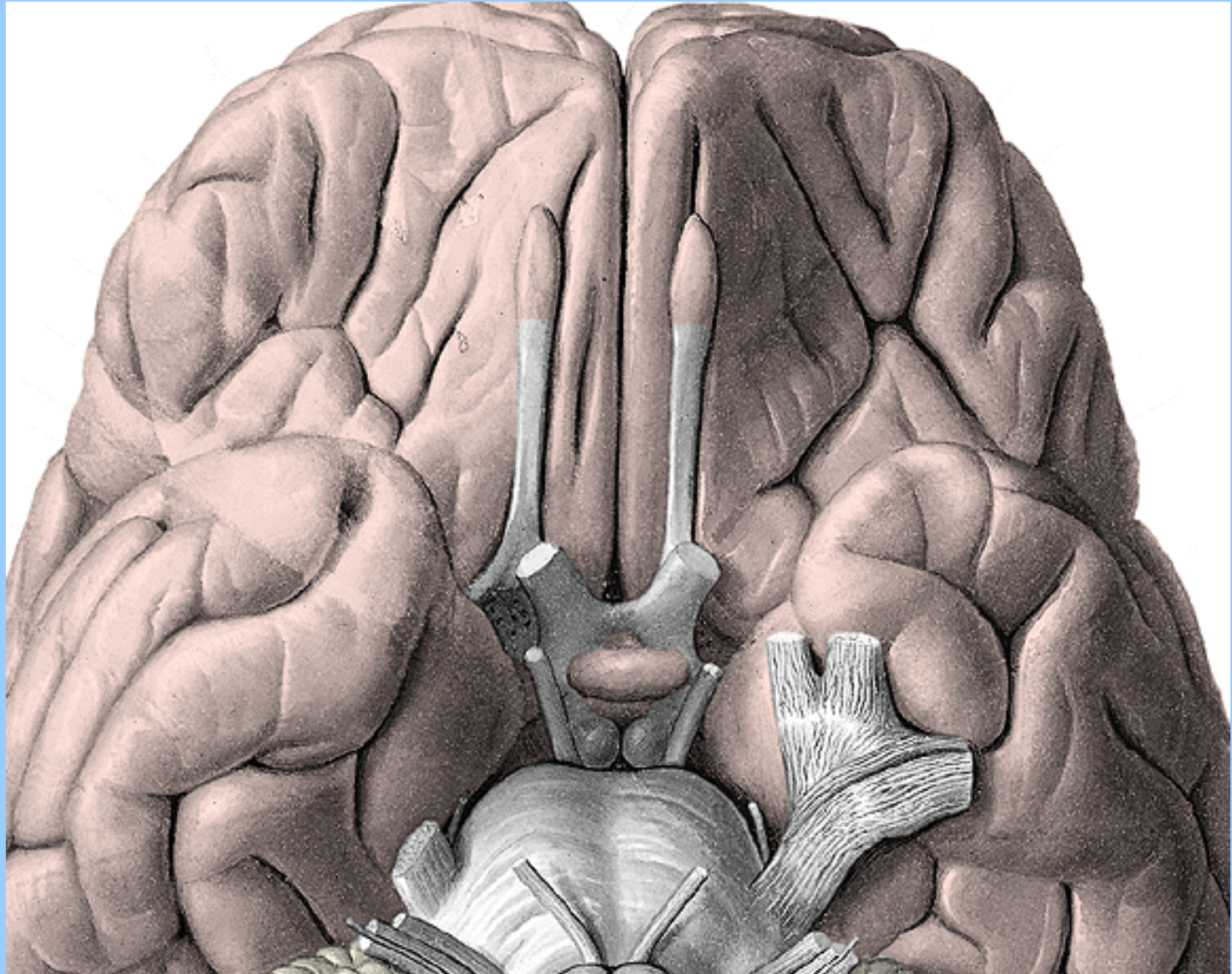

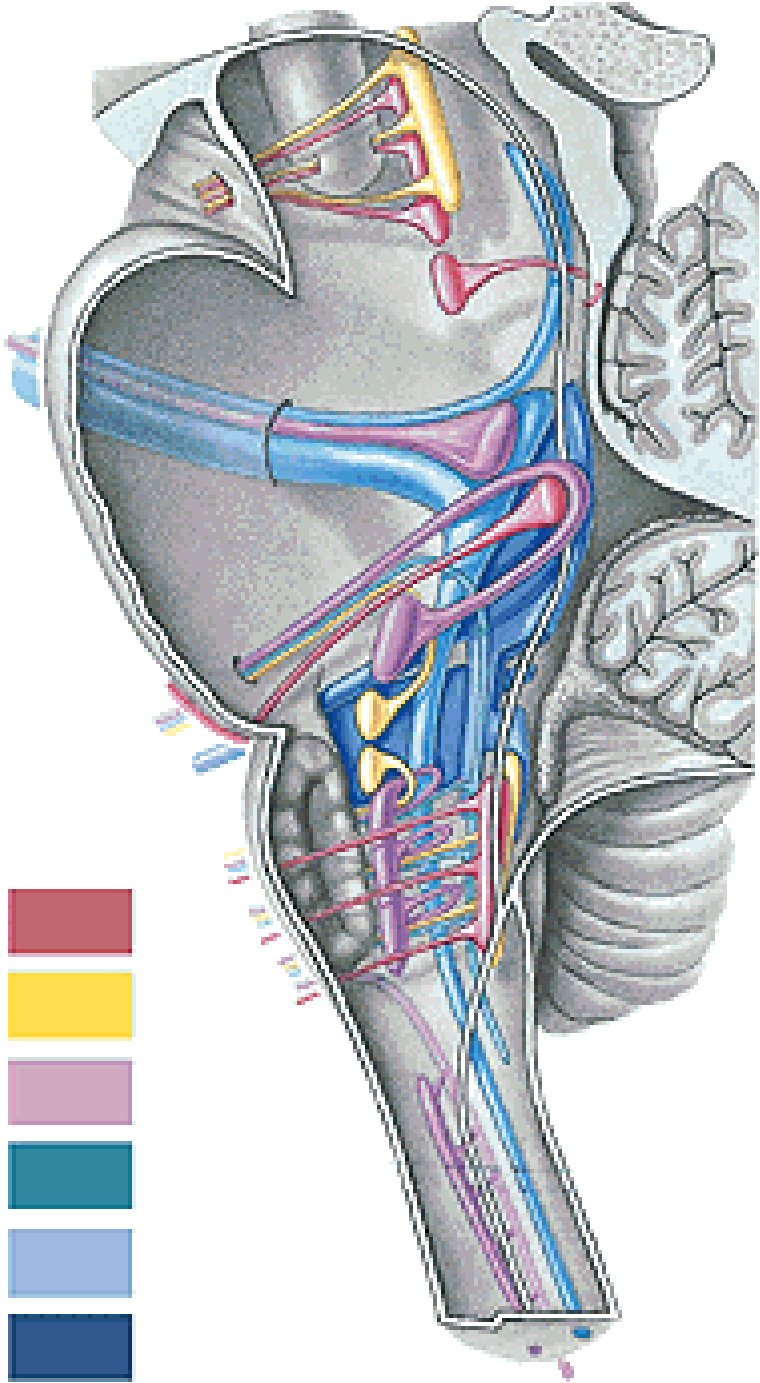

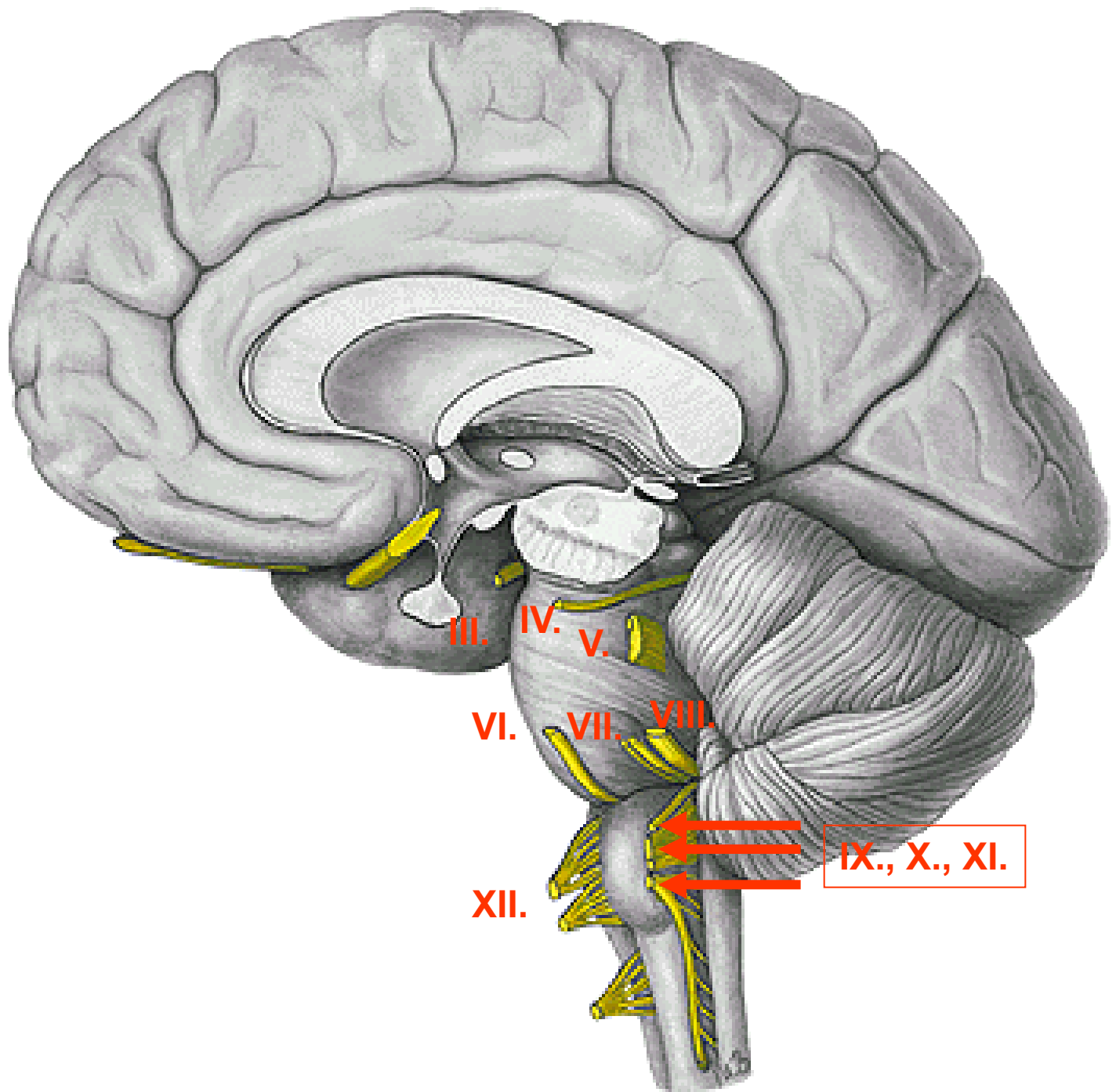

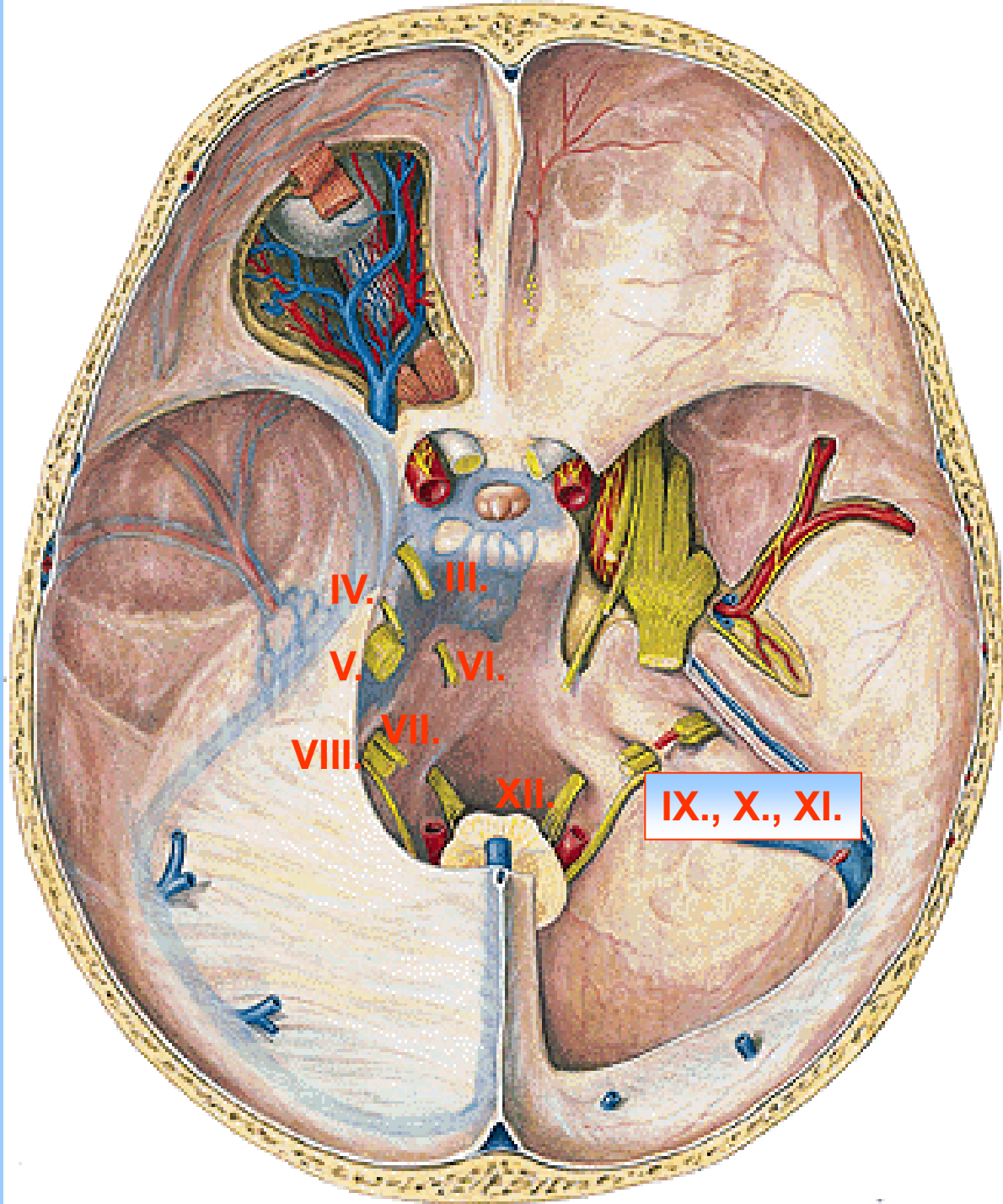

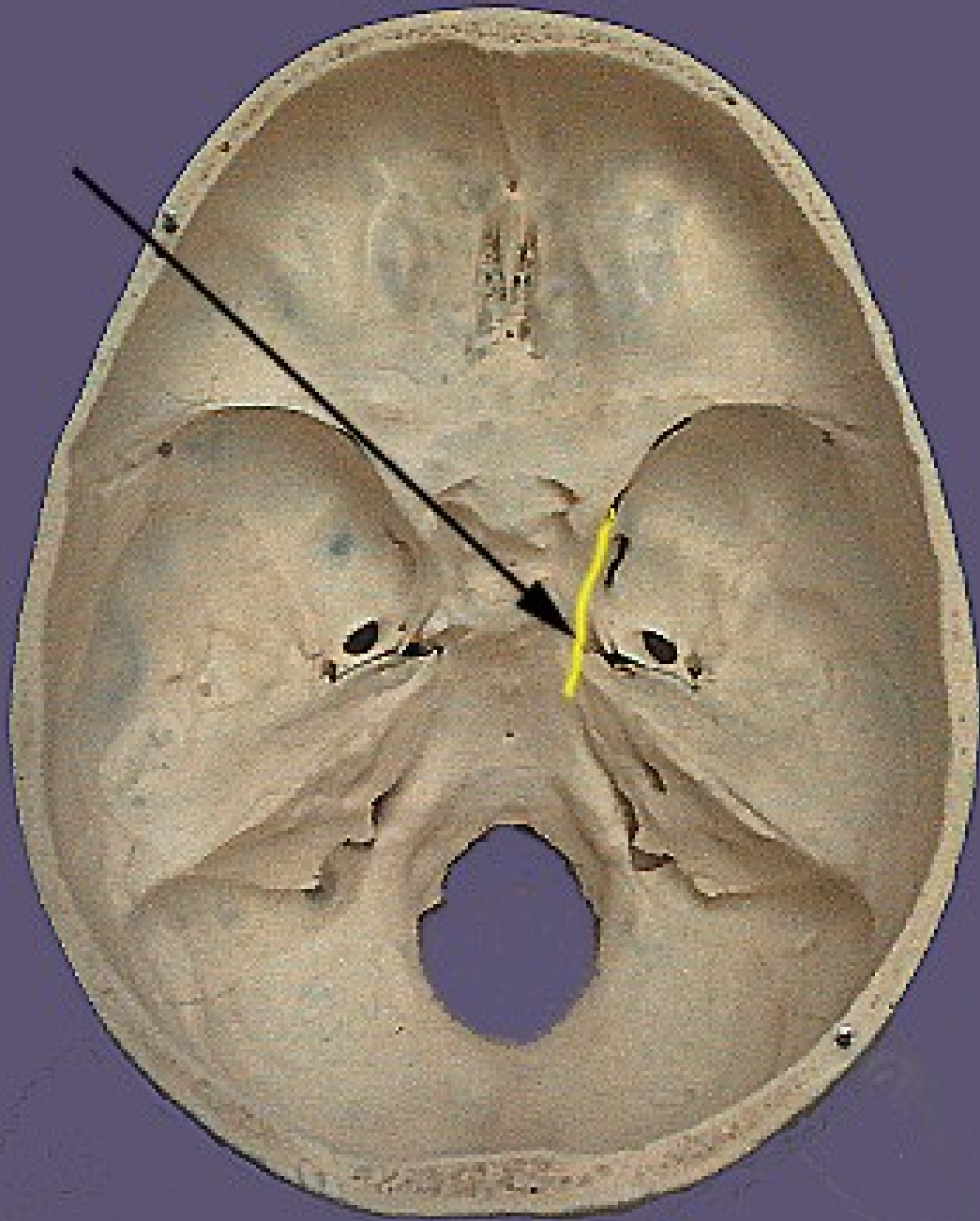

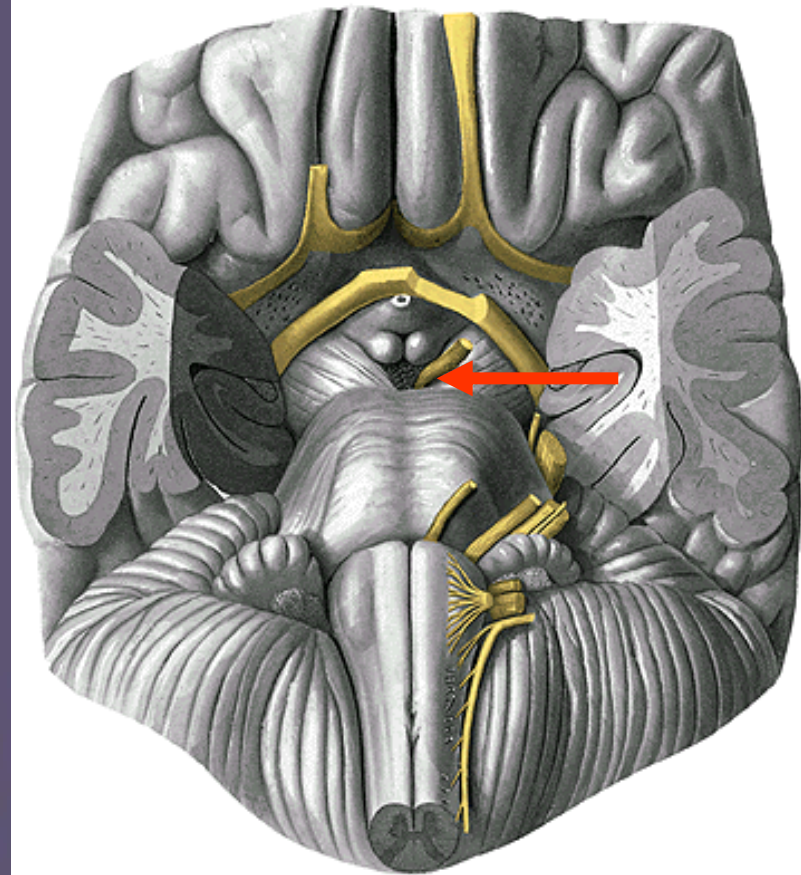

n.III.



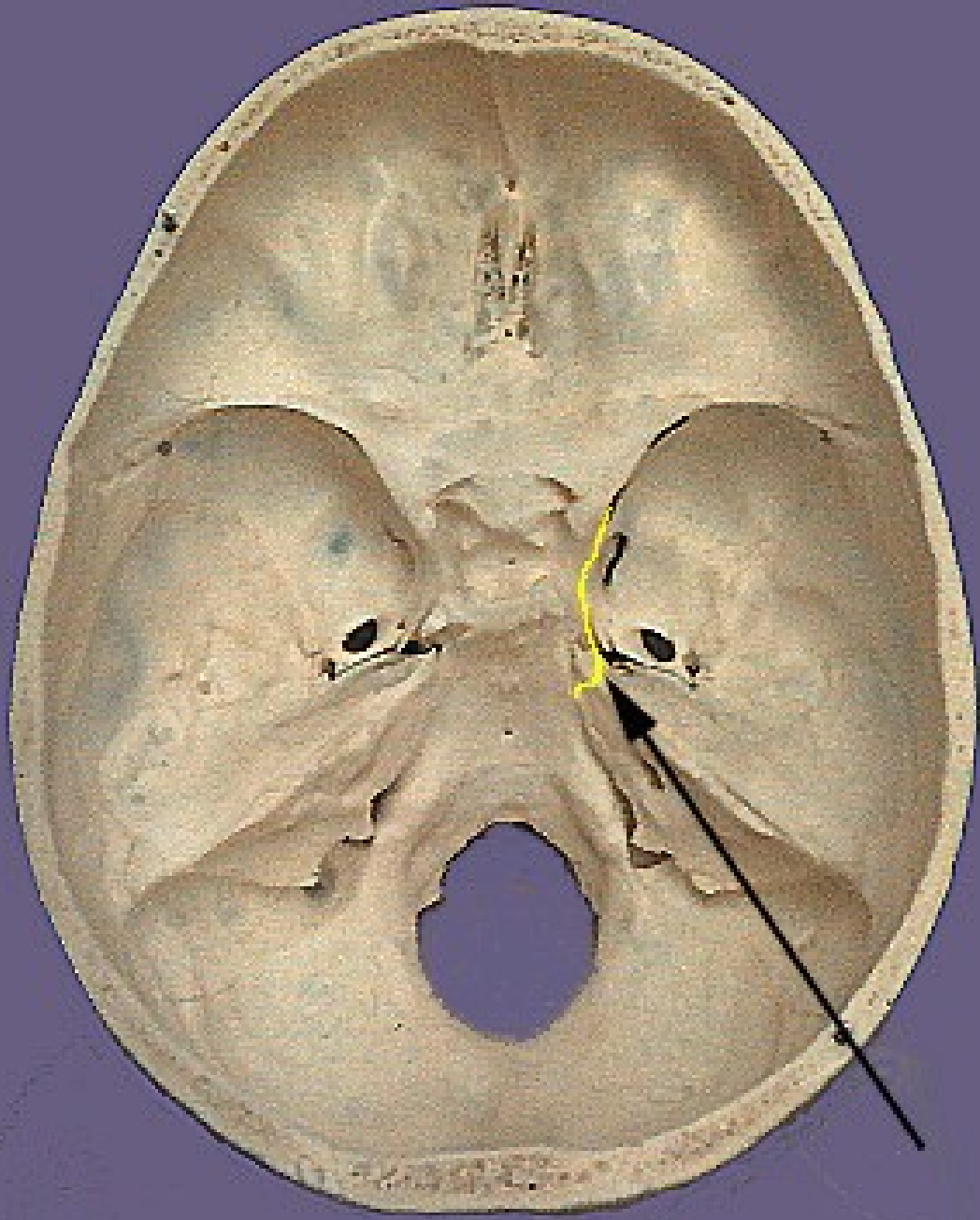

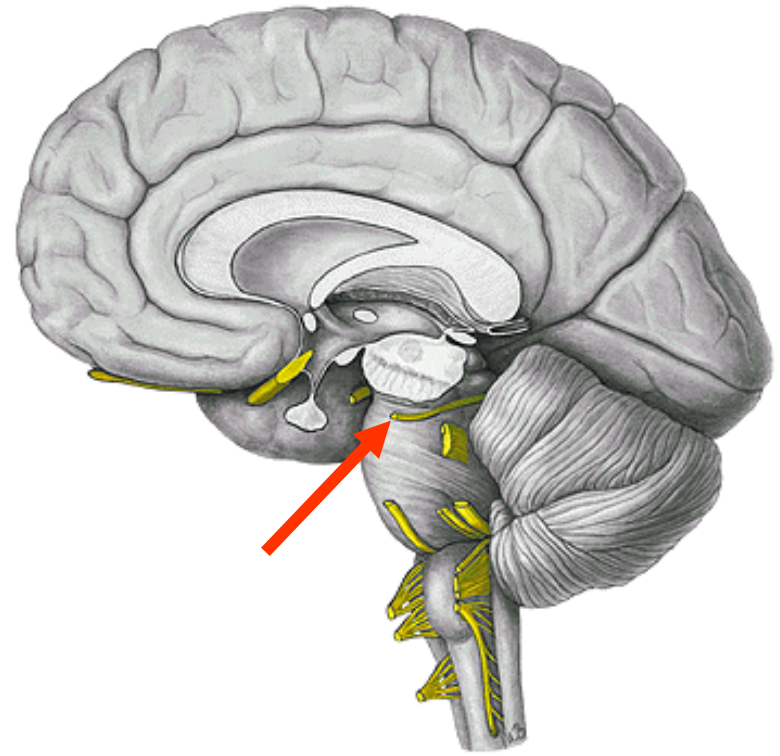

n.IV.

n.VI.

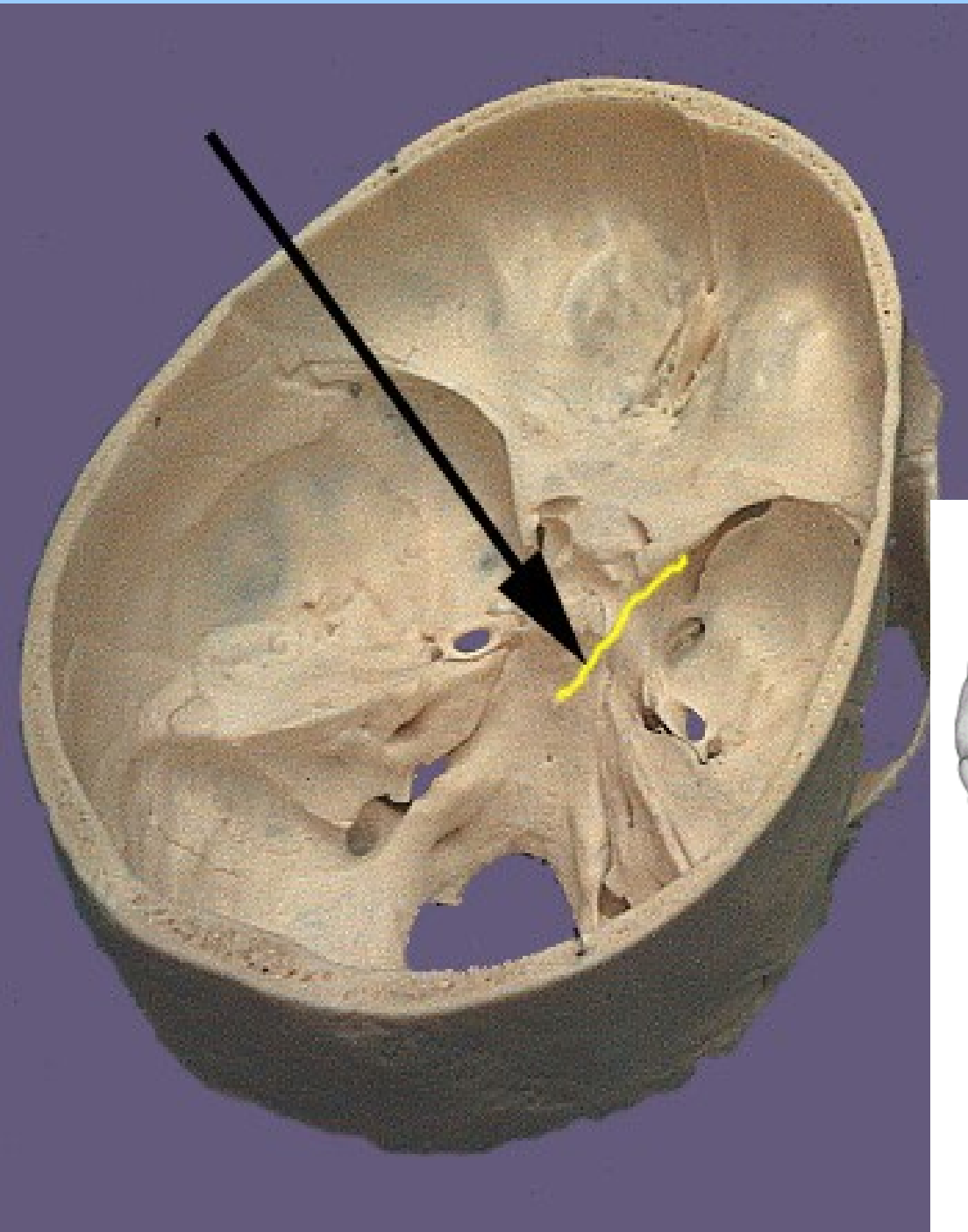

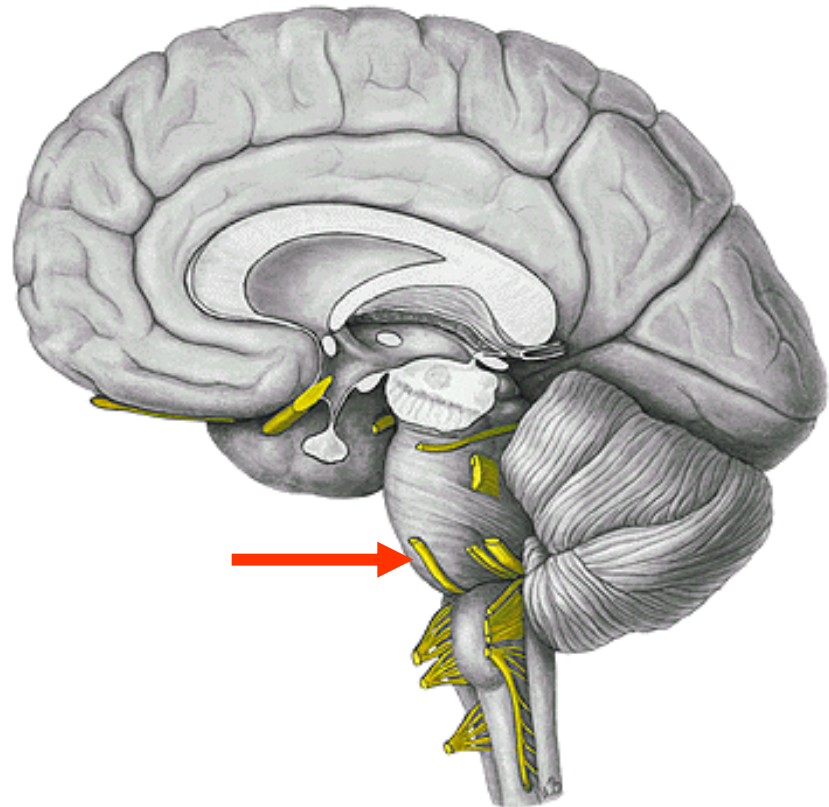

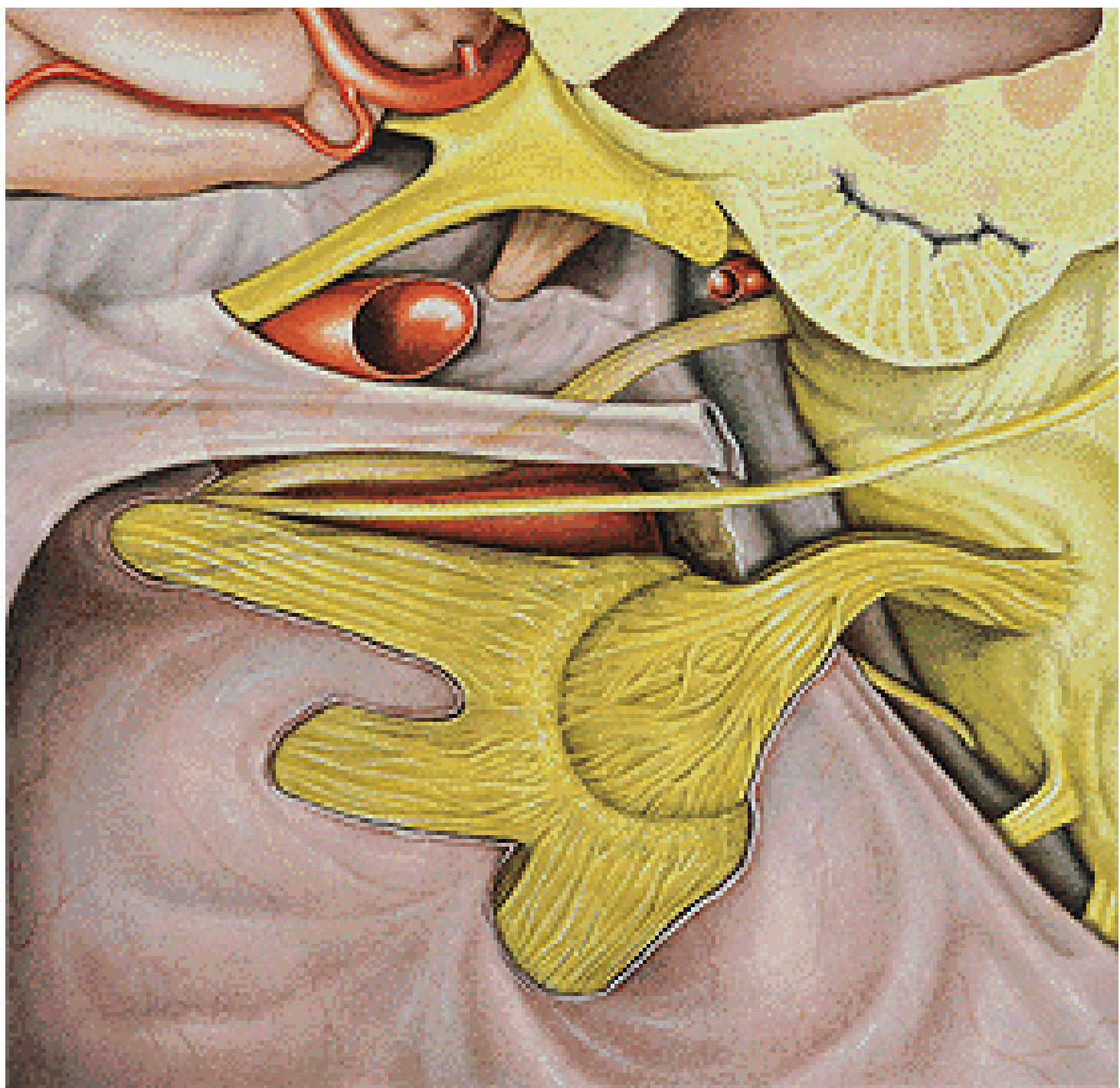

Cavernous Sinus

Coronal Section

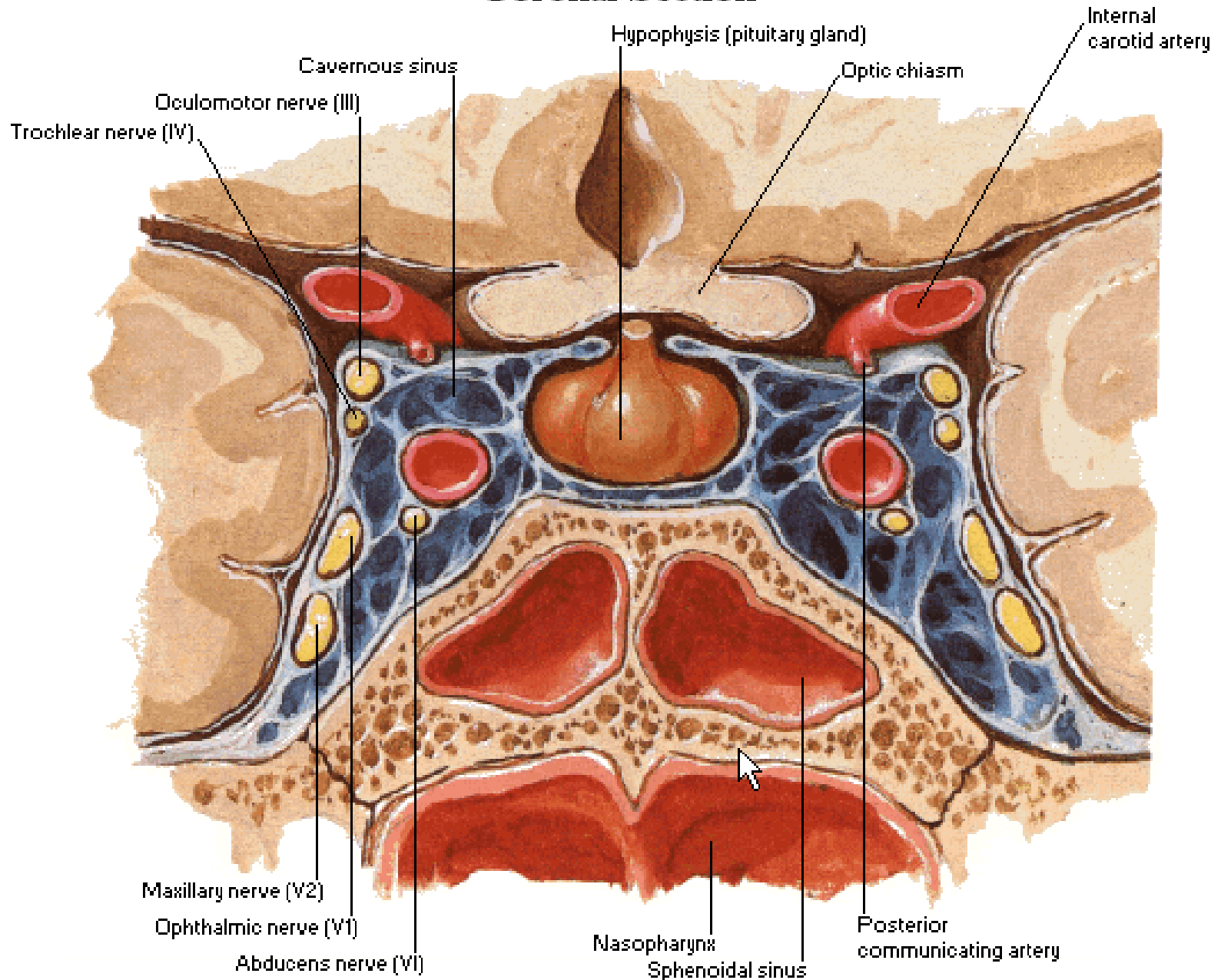

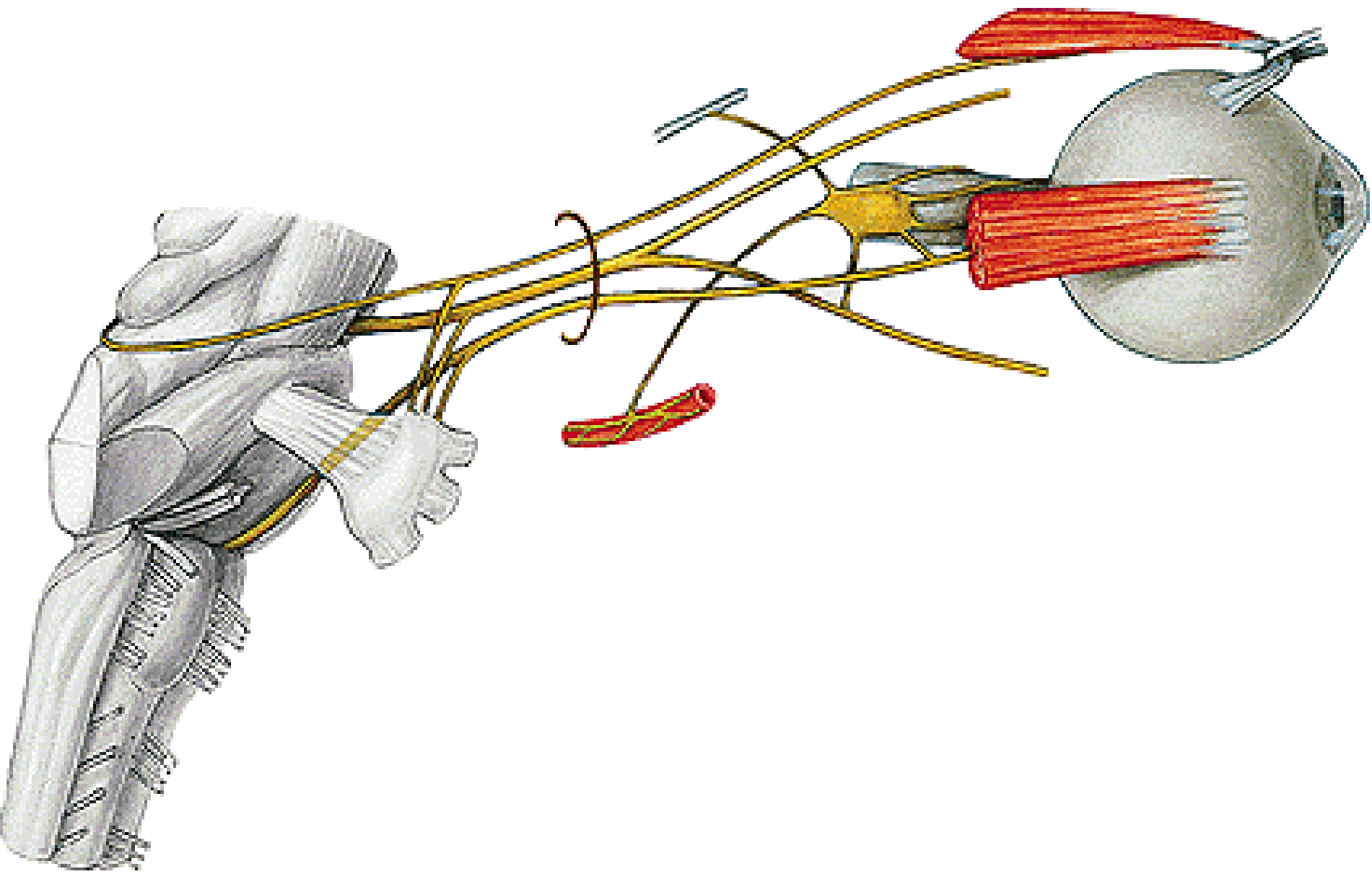

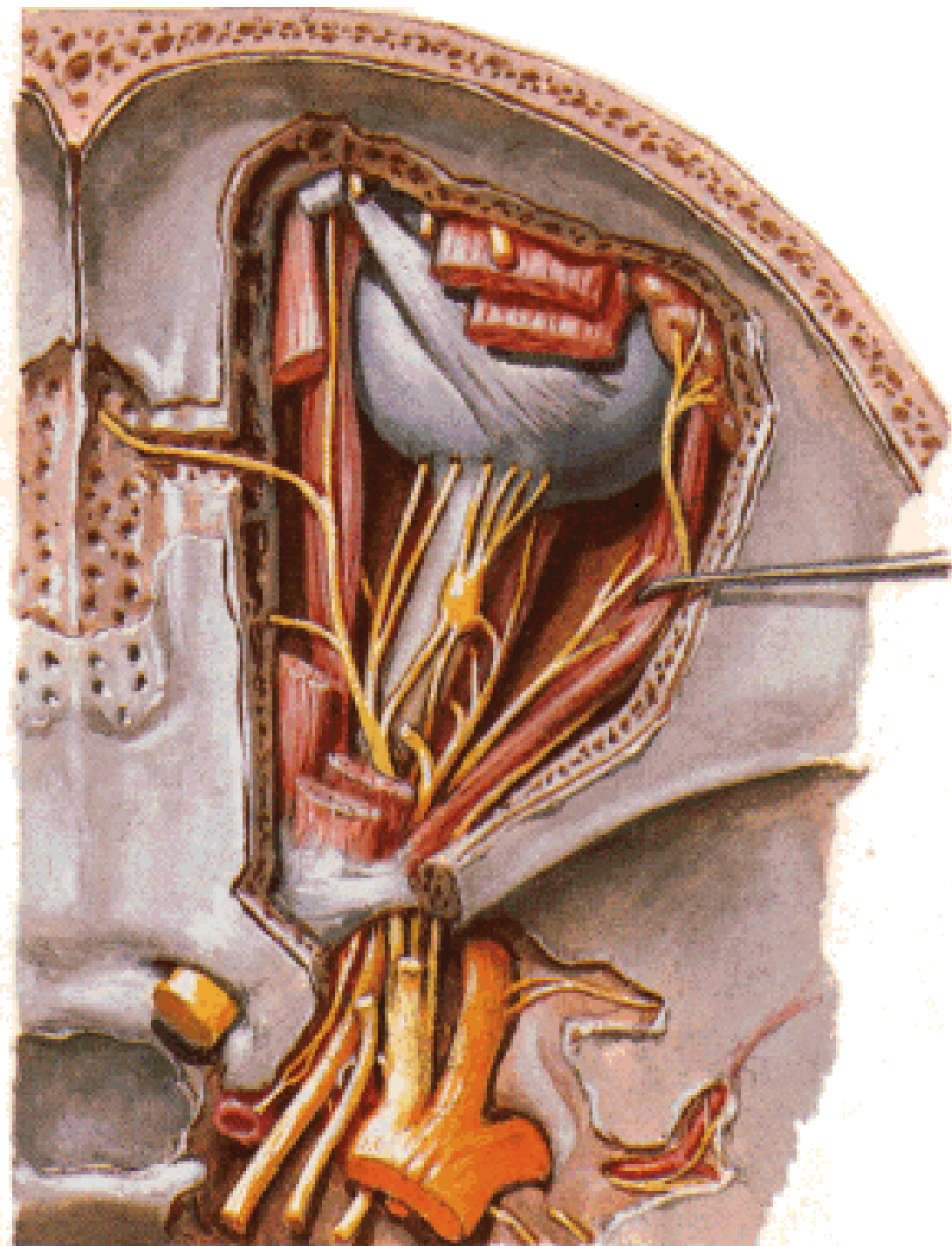

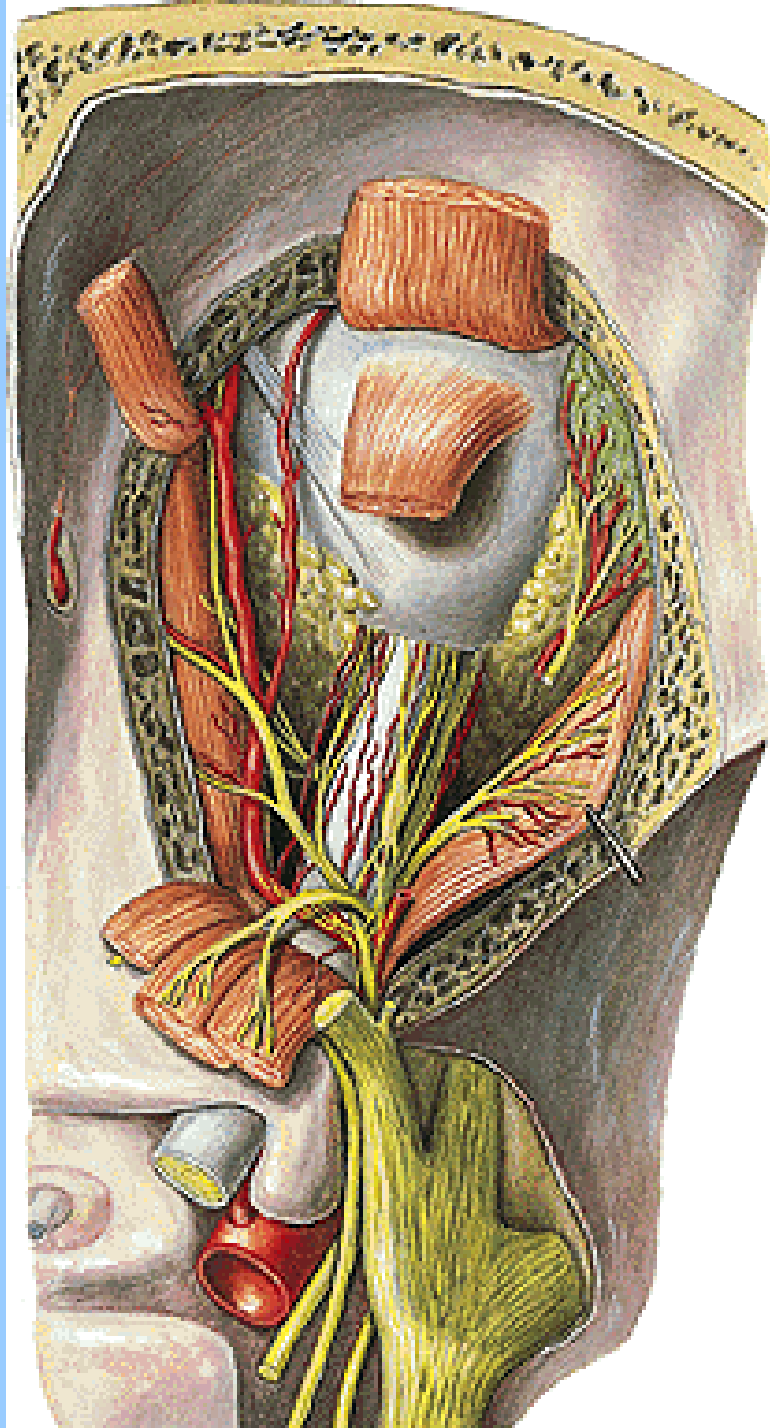

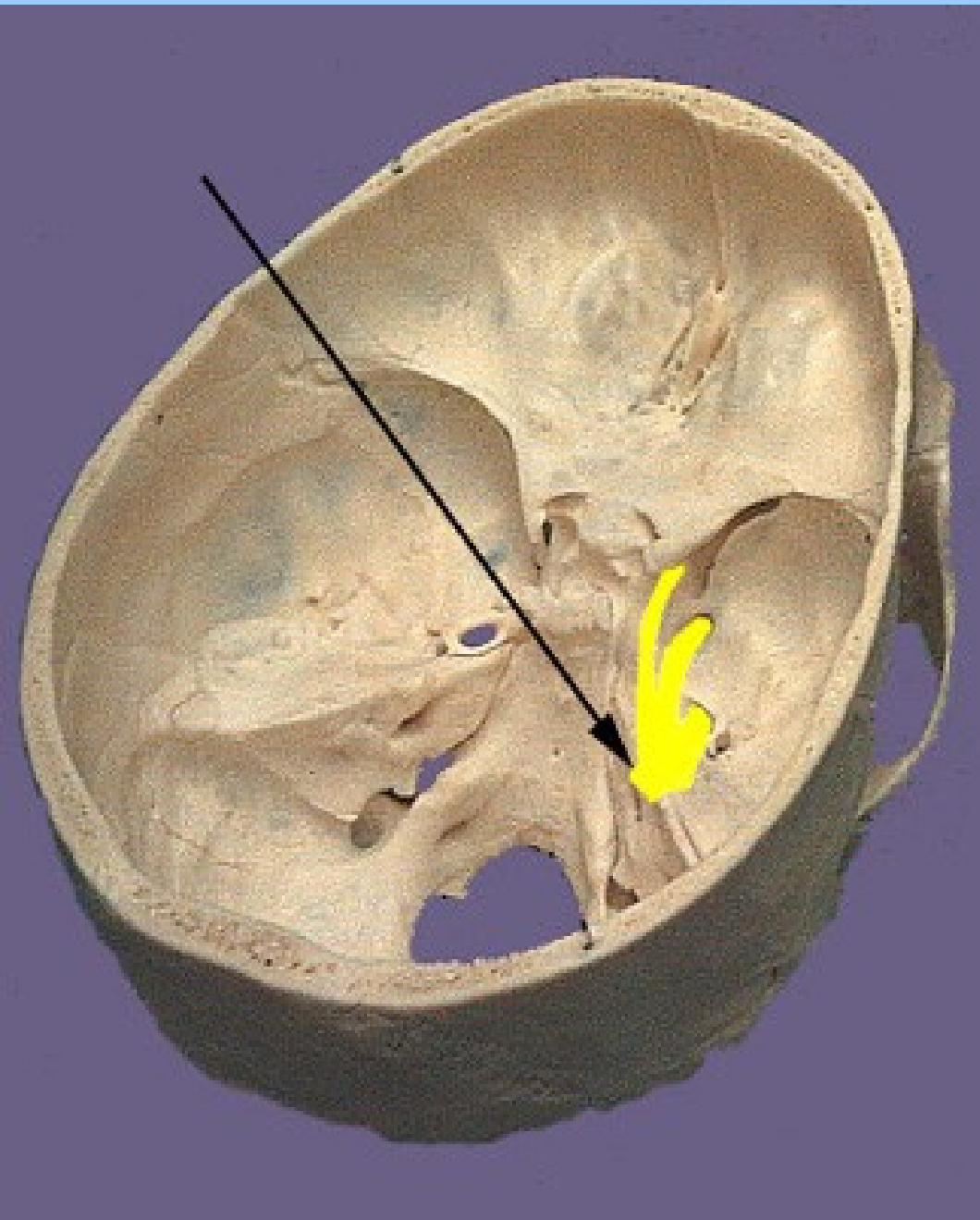

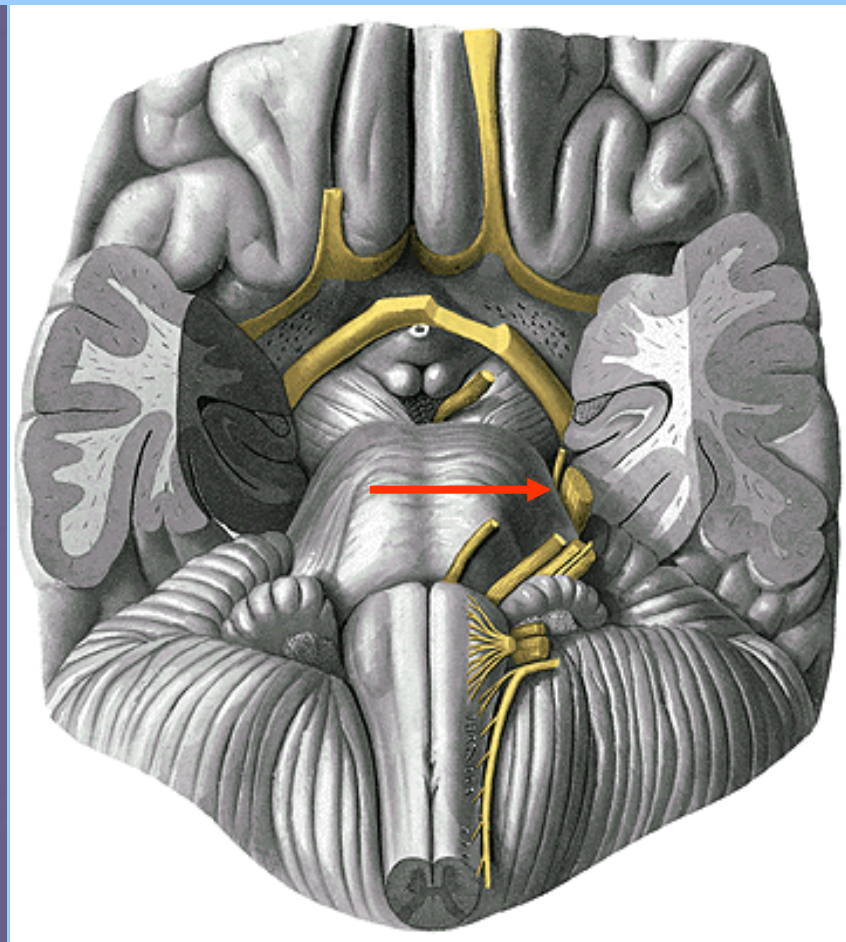

n.V.



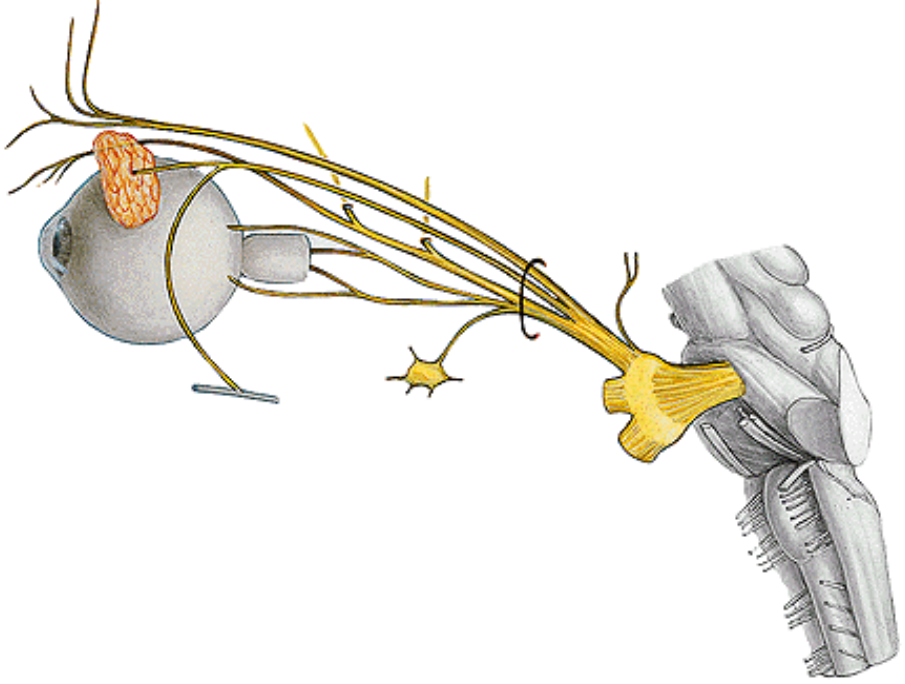

n. V/1 - n. ophthalmicus



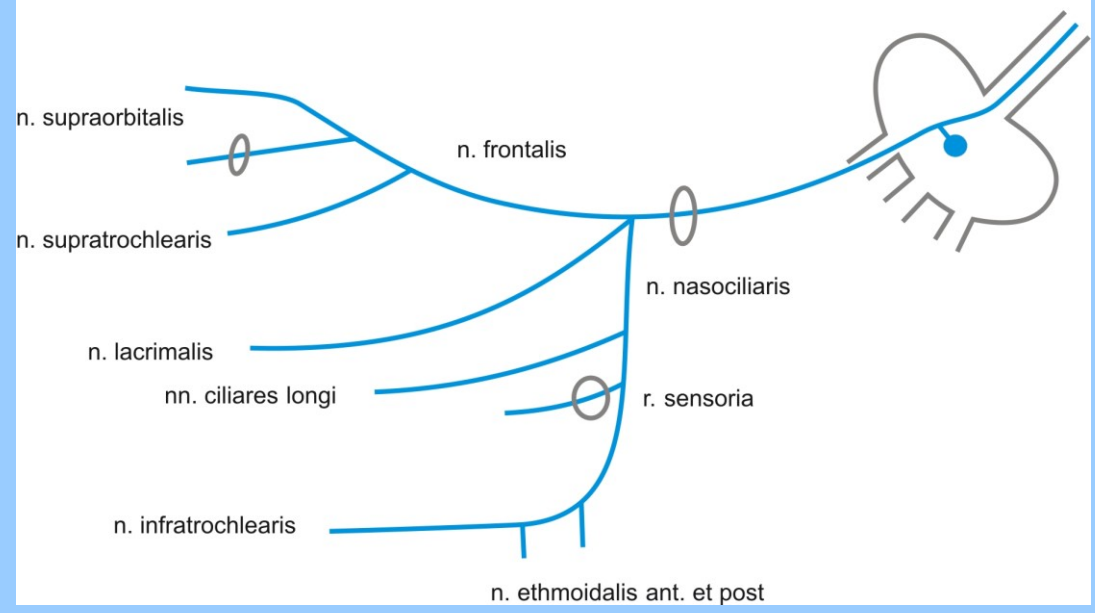

n. V/2 - n. maxillaris



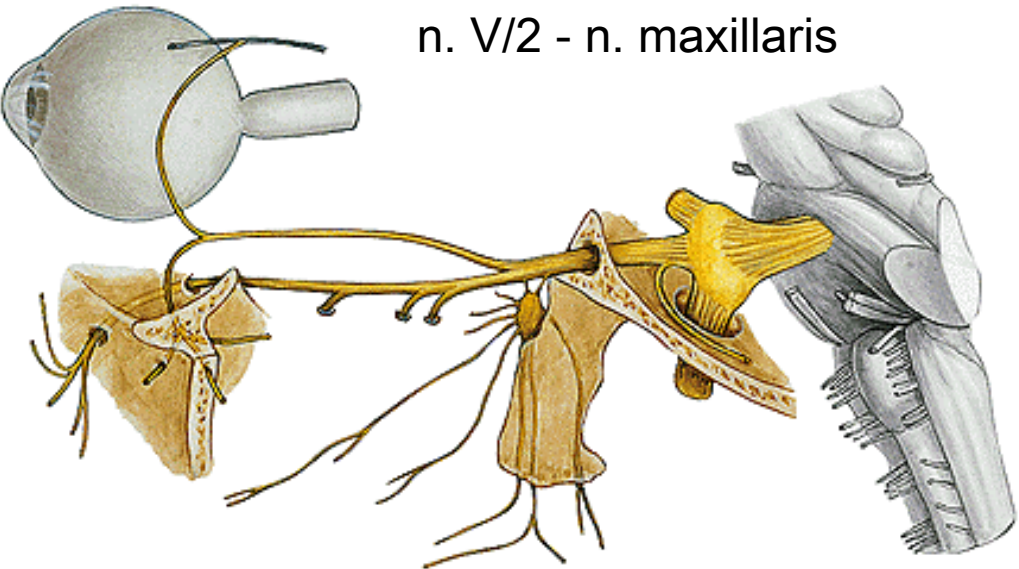

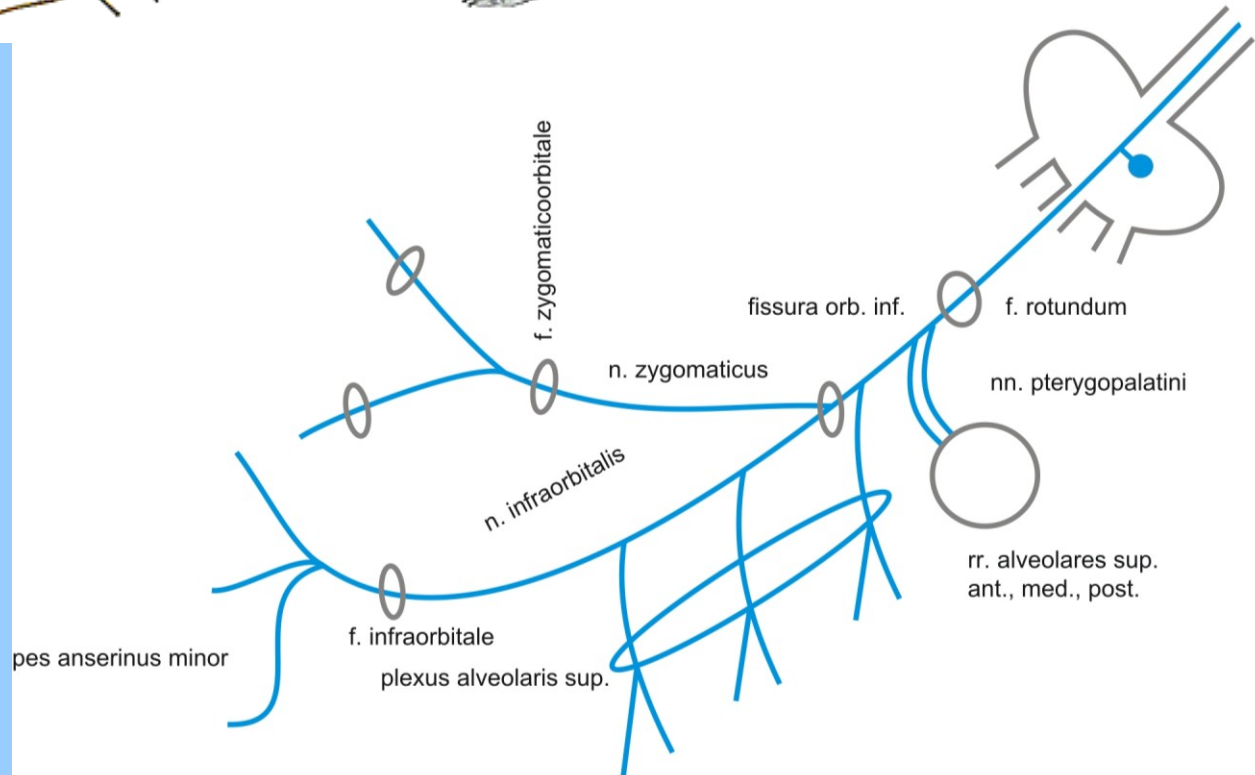

ggl. pterygopalatinum



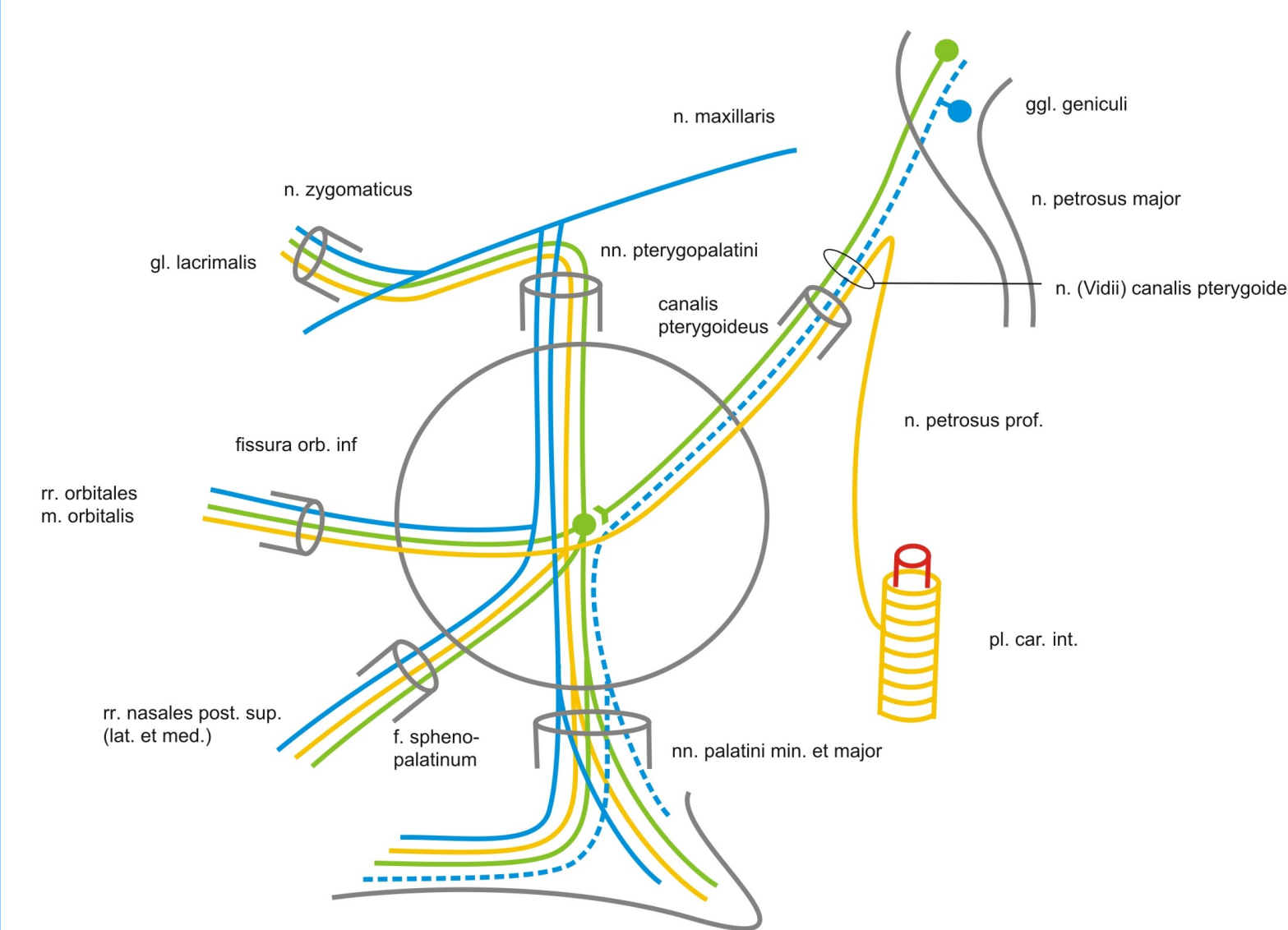

n. V/3 - n. mandibularis

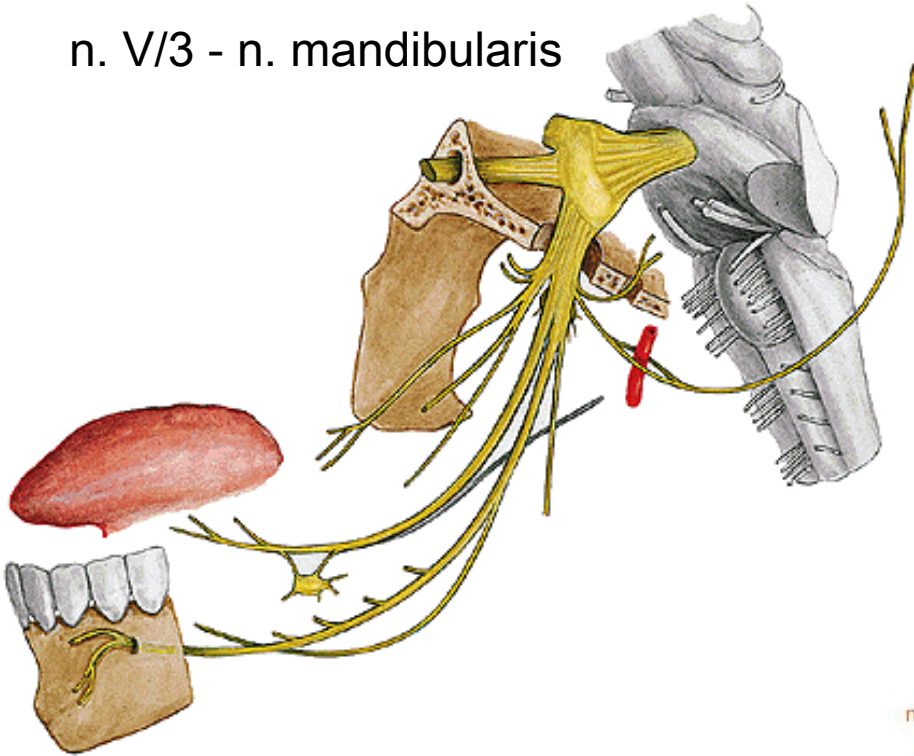

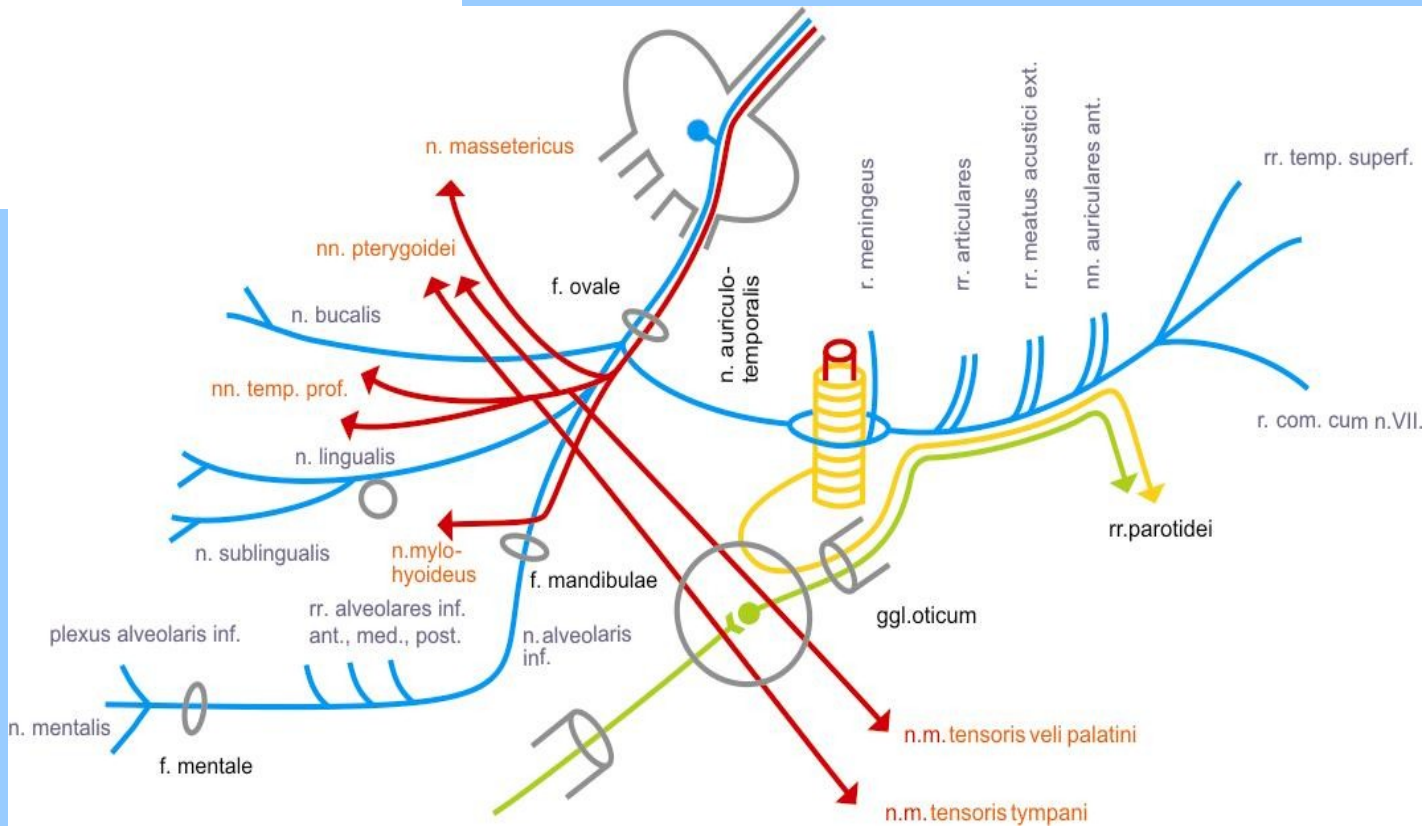

Ggl. oticum et submandibulare

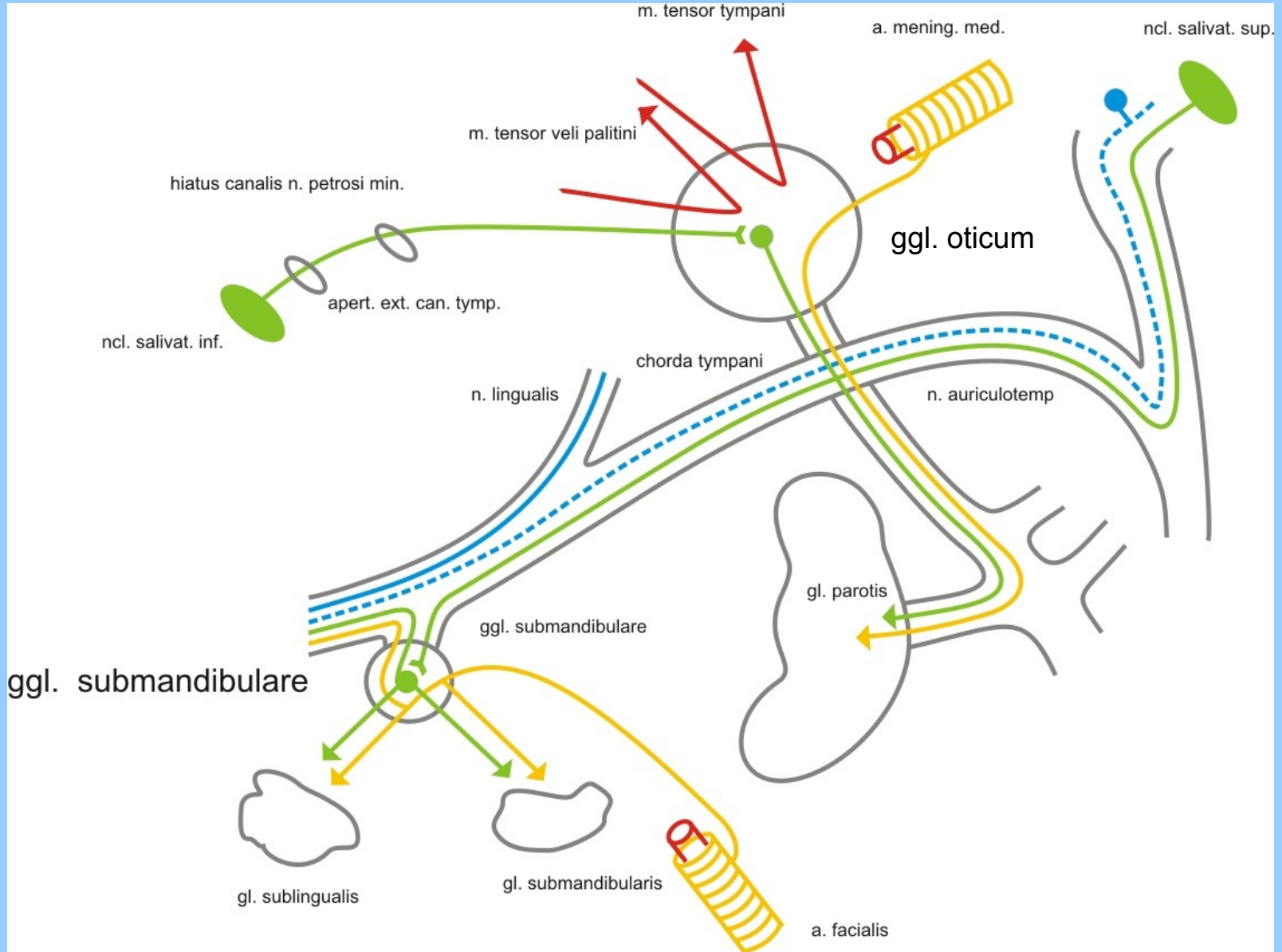

Cavernous Sinus

Coronal Section

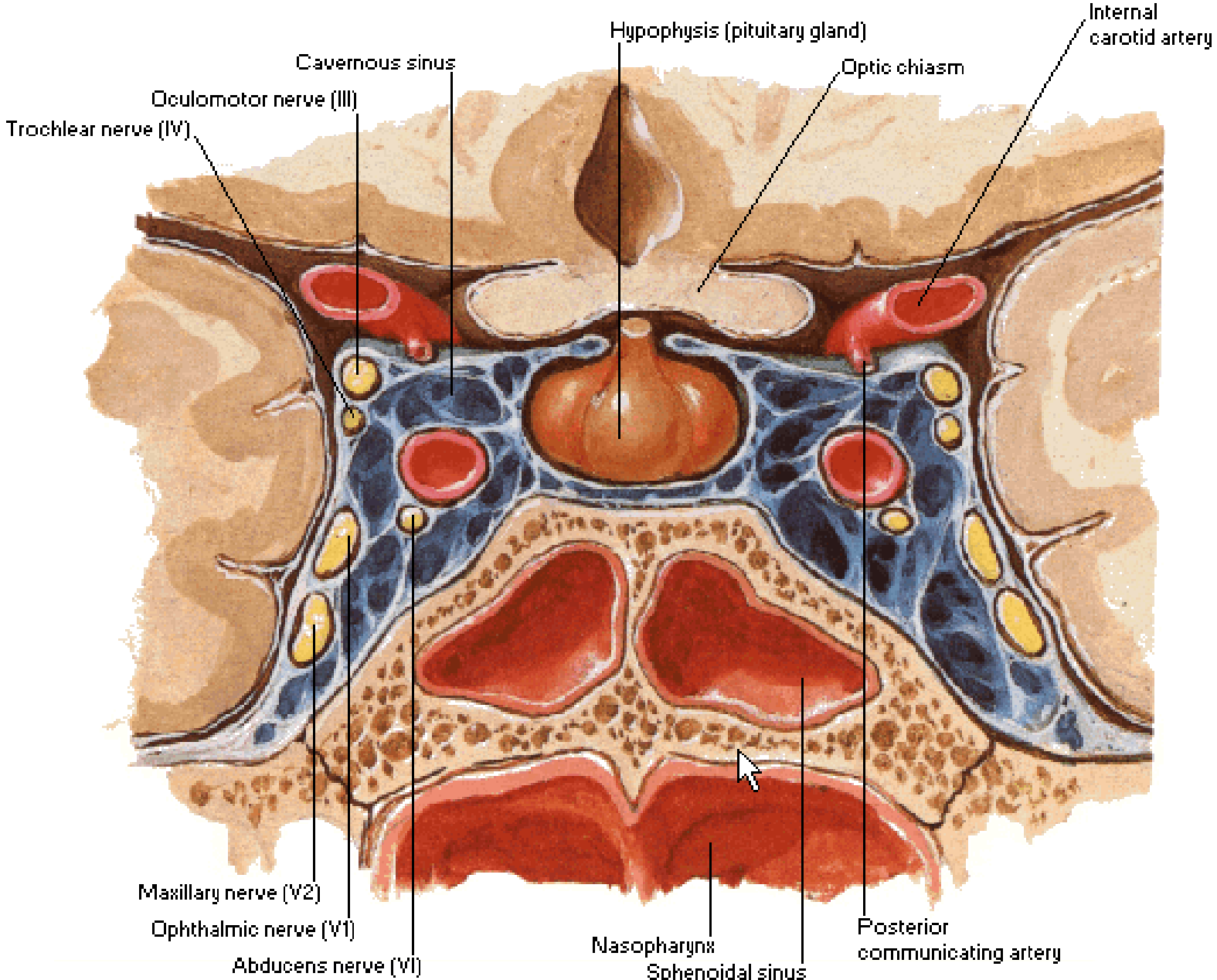

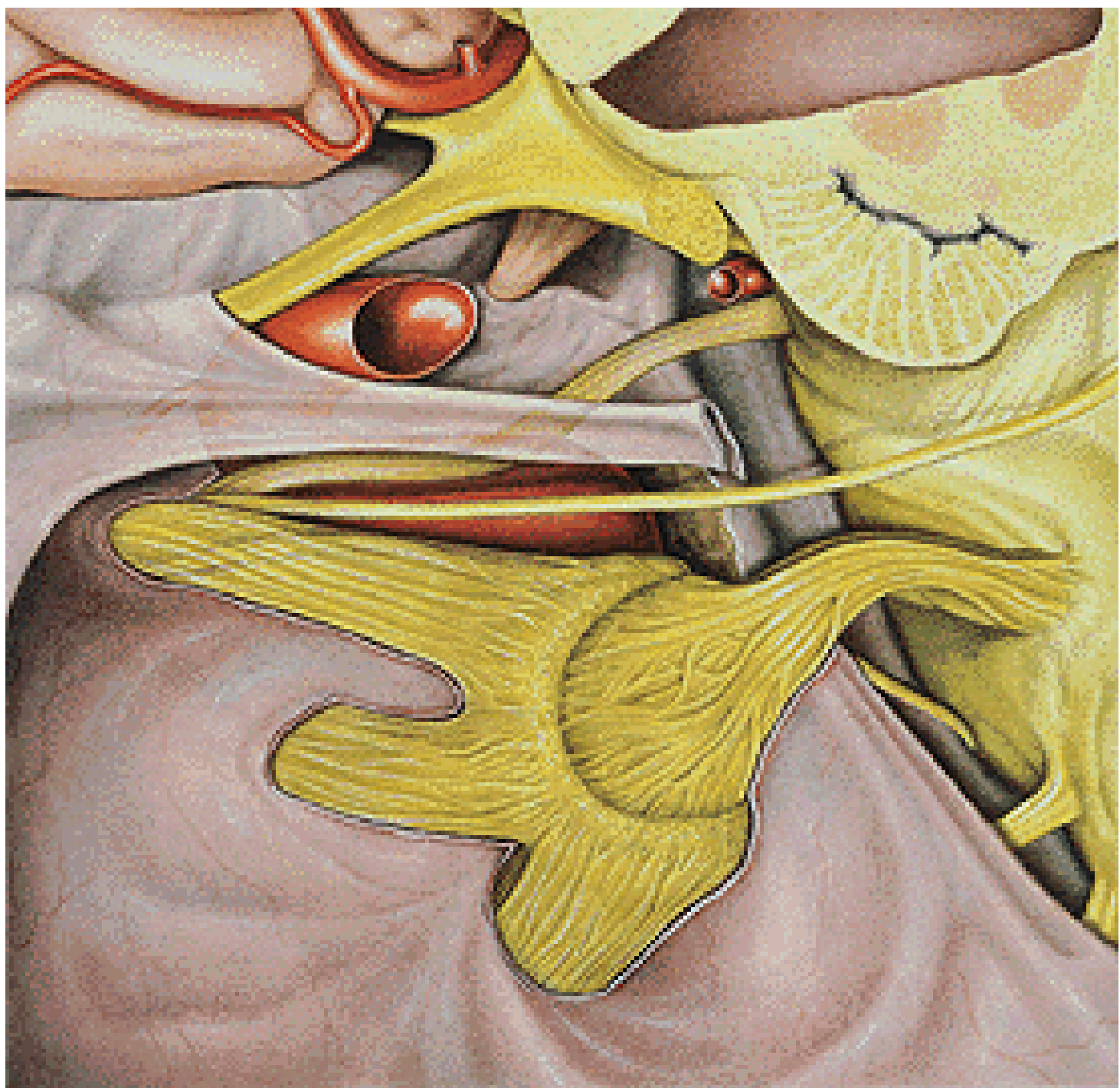

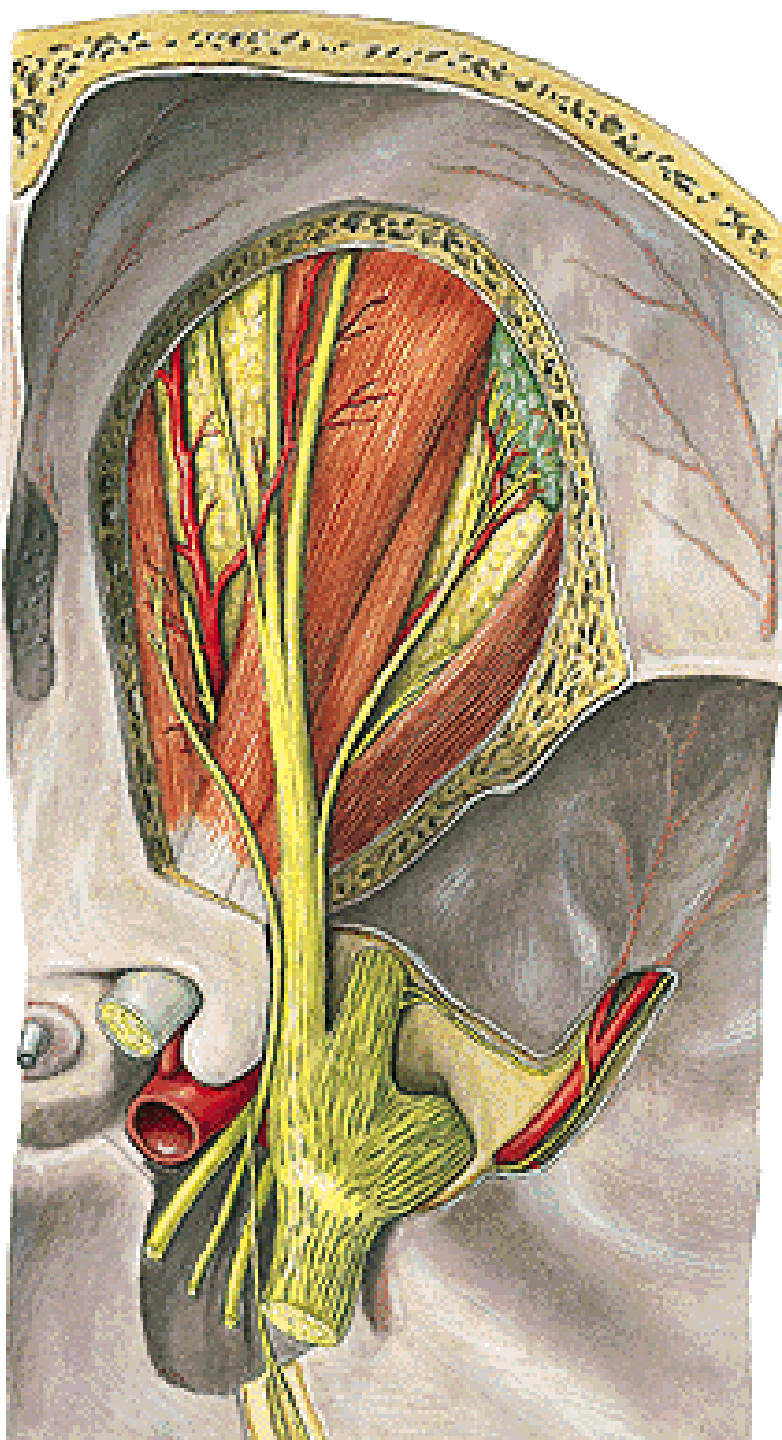

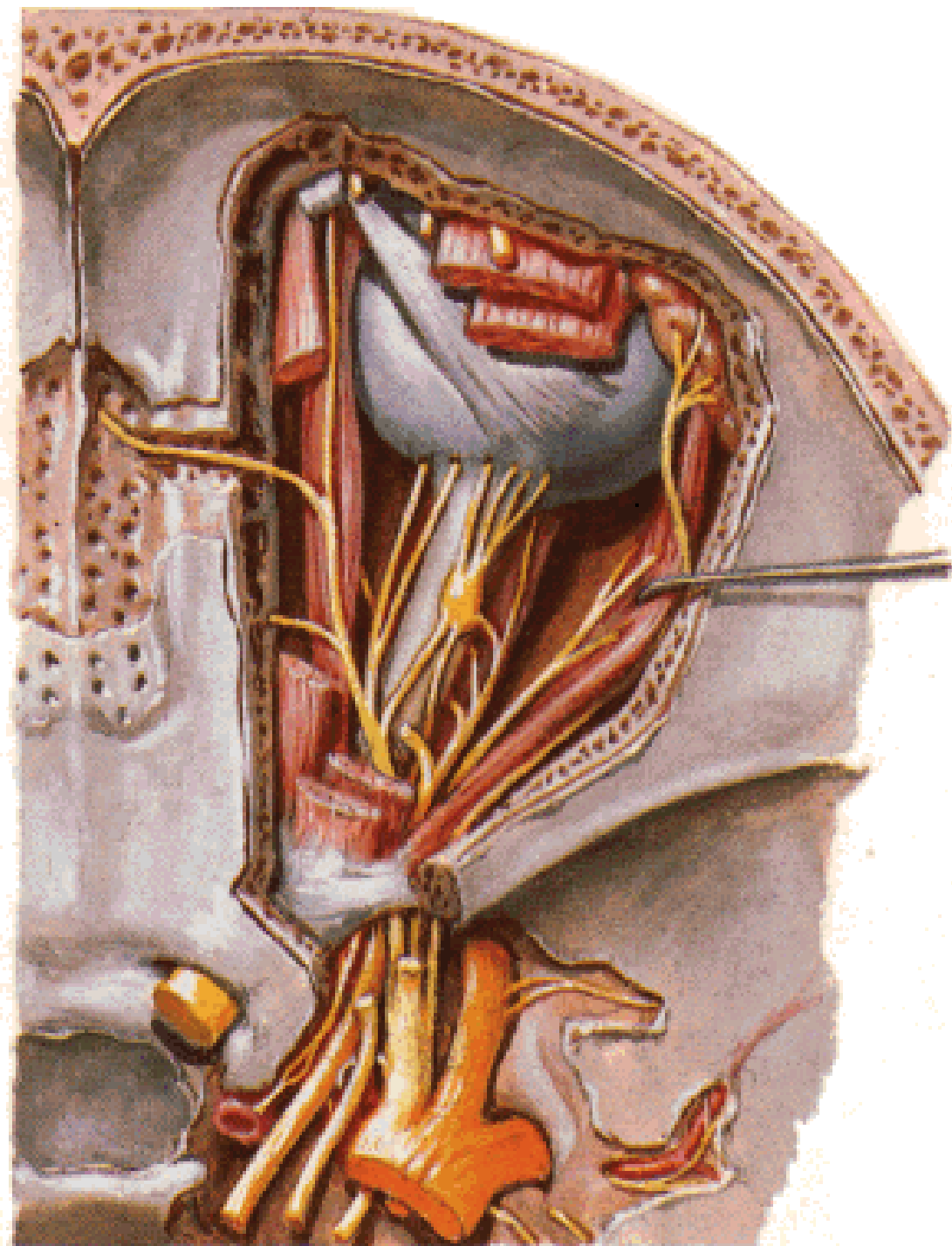

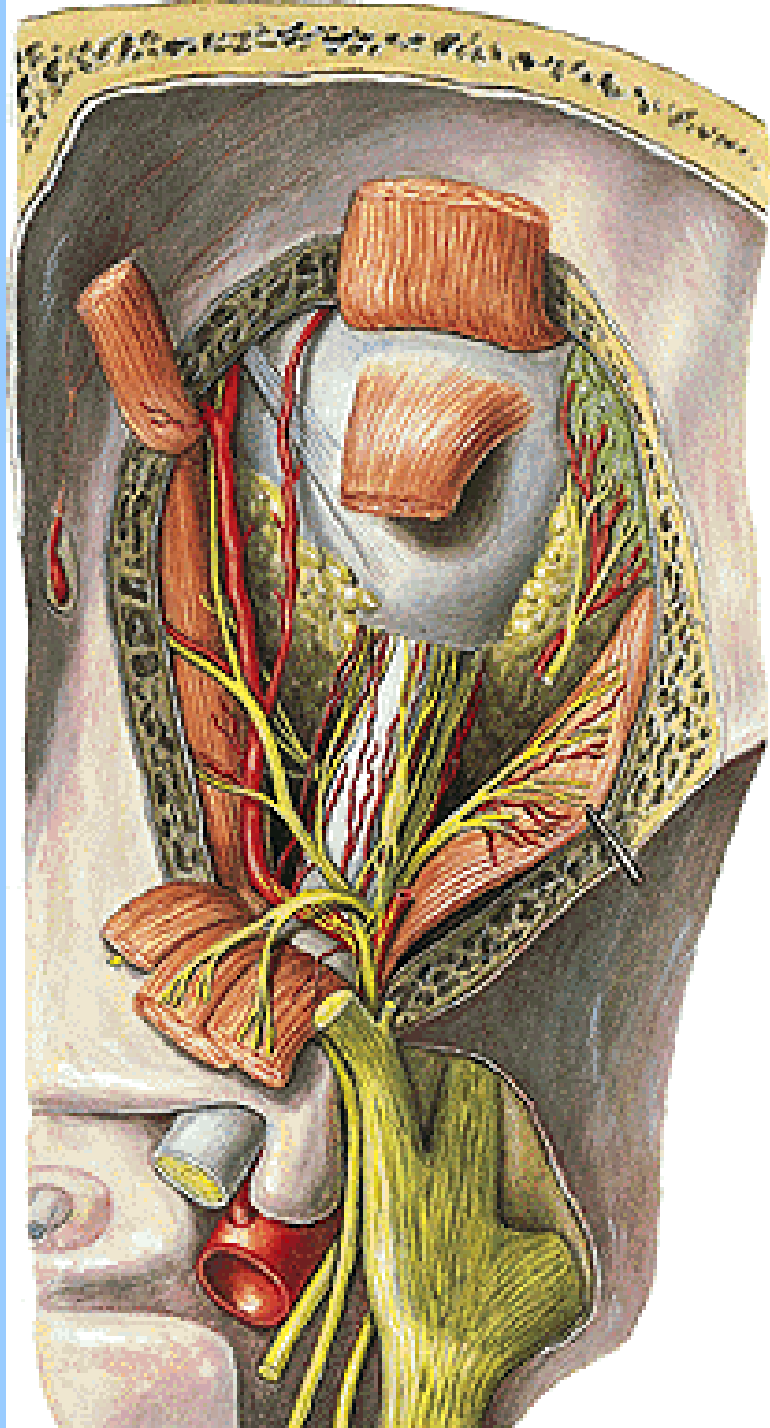

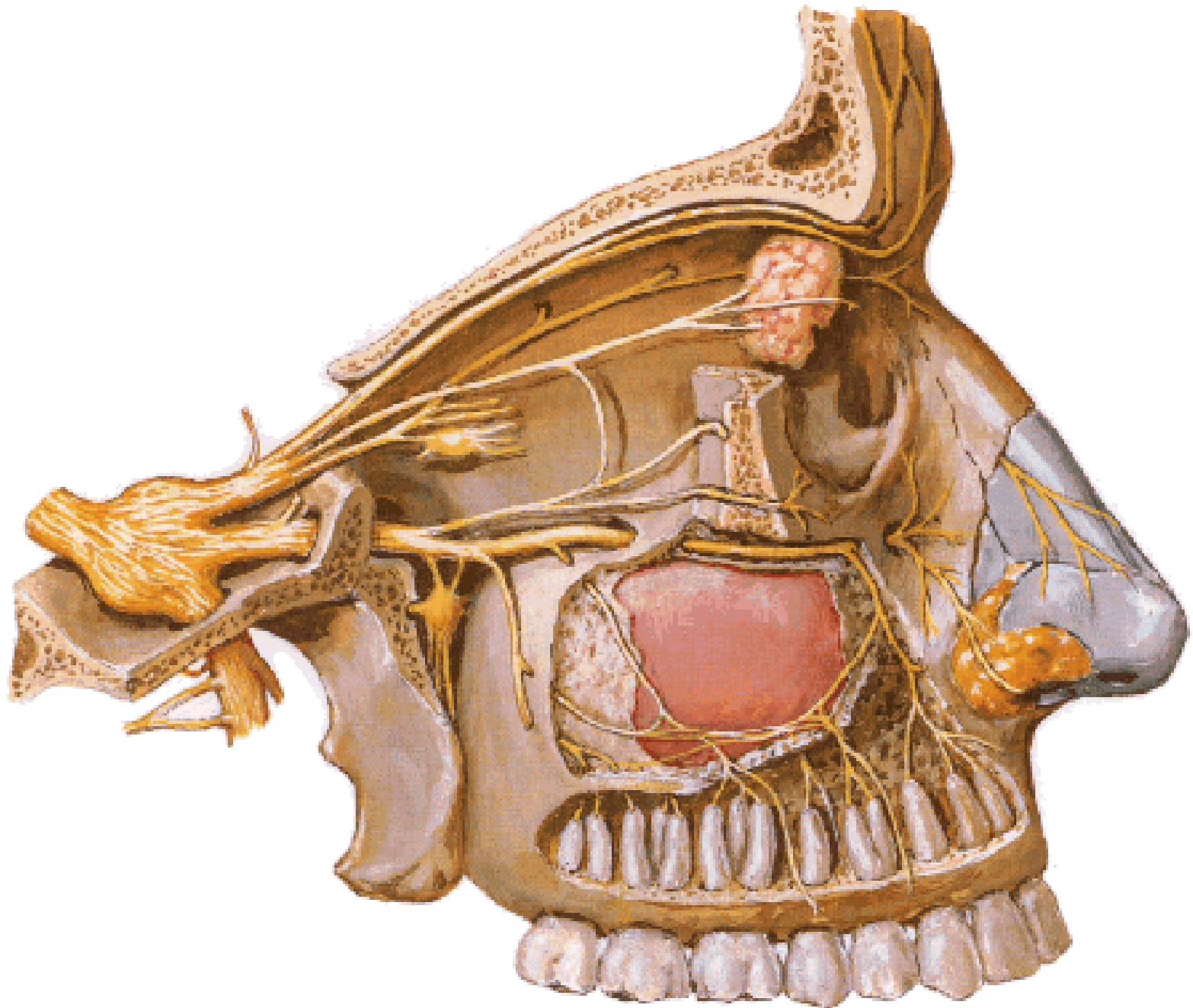

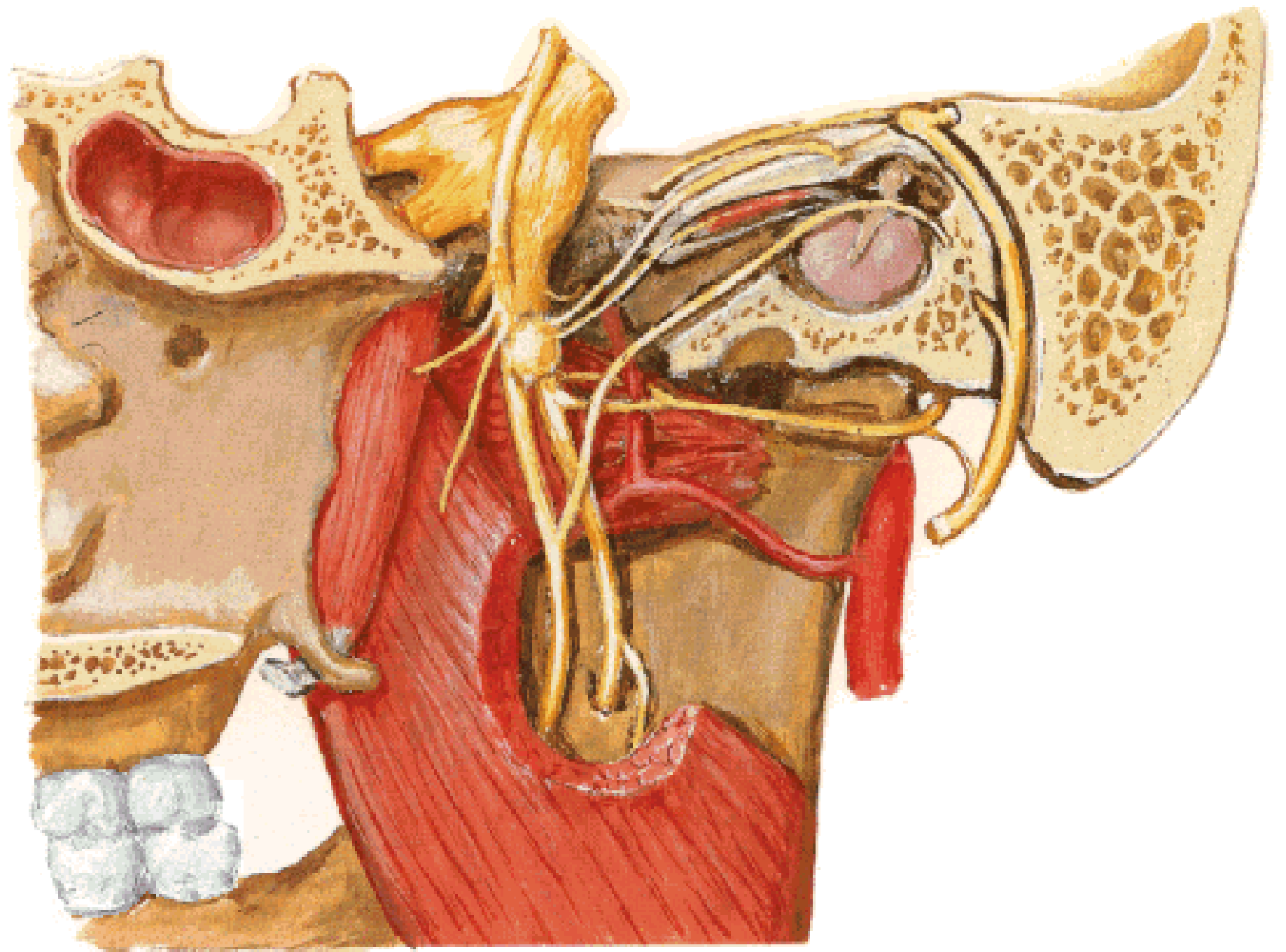

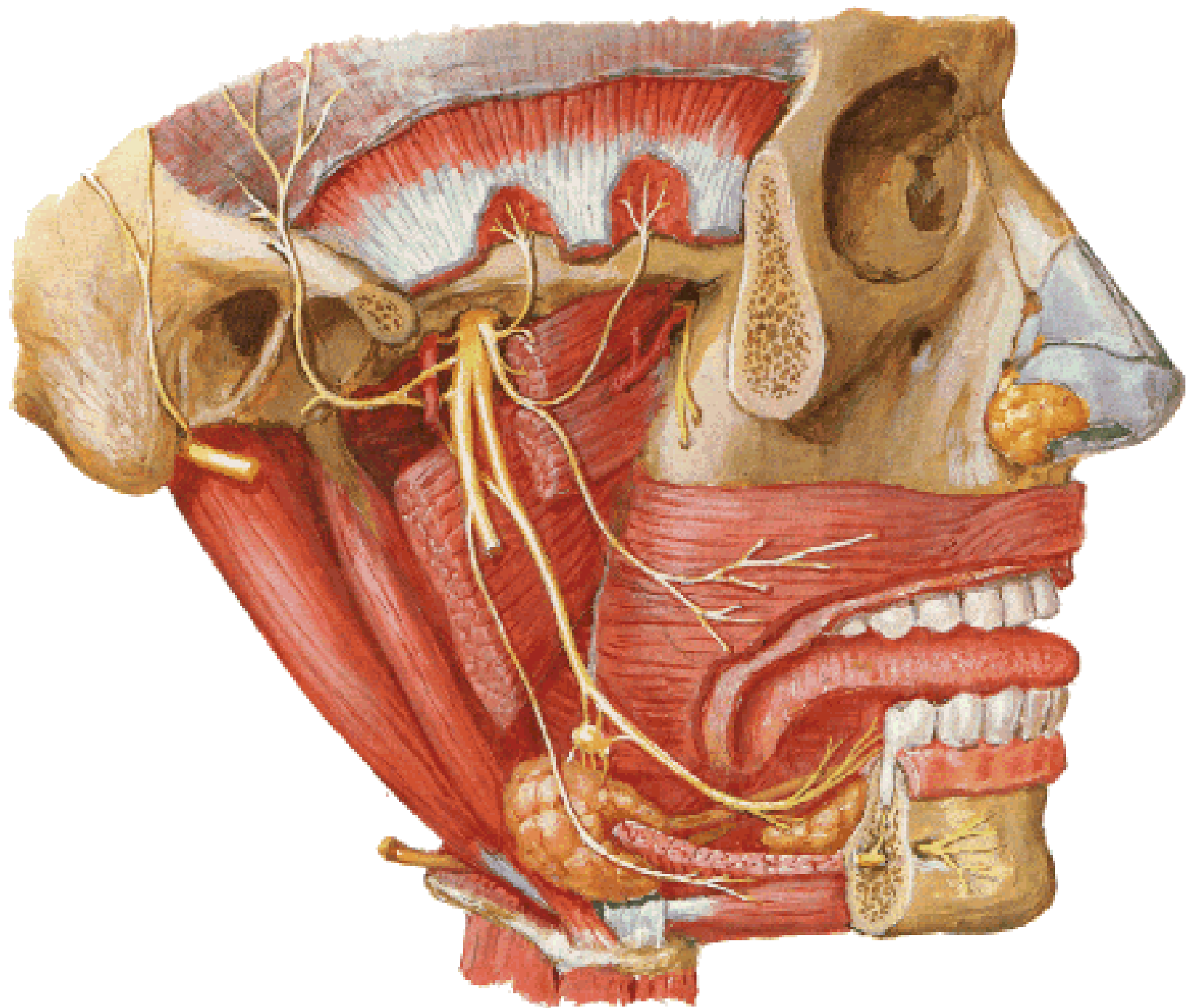

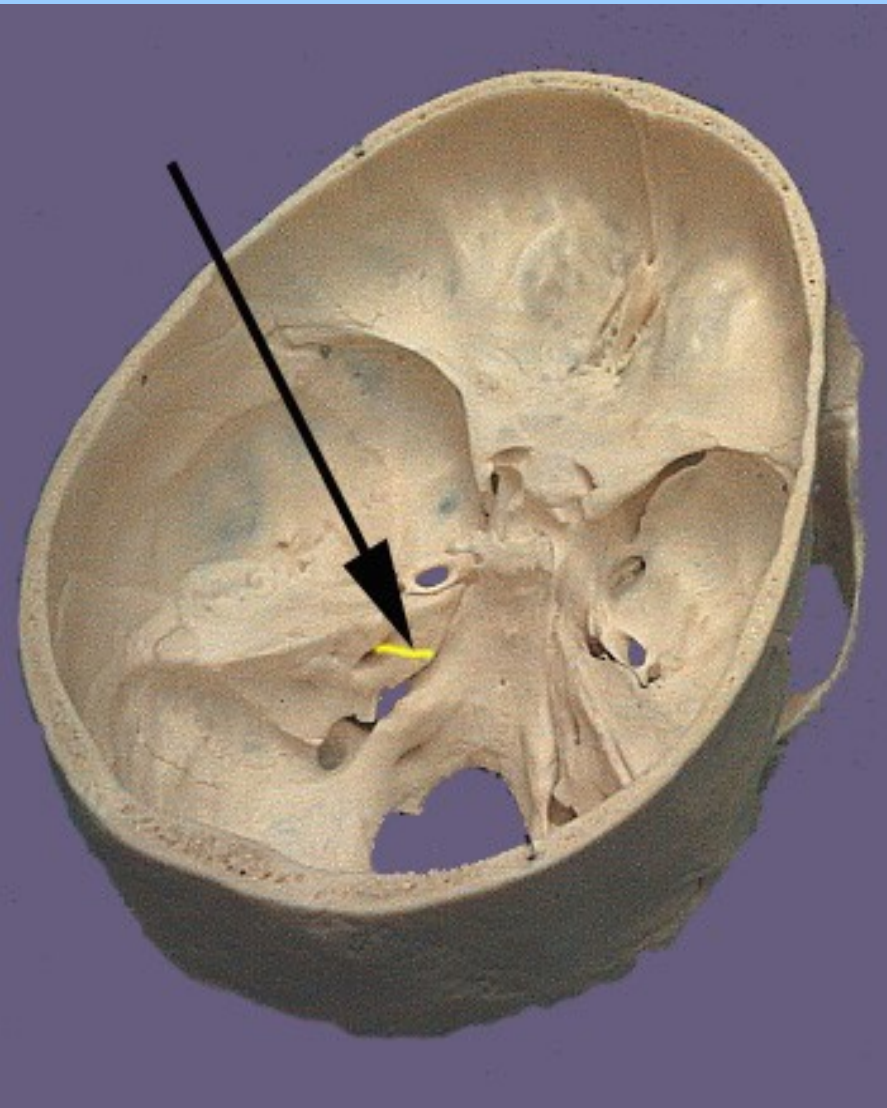

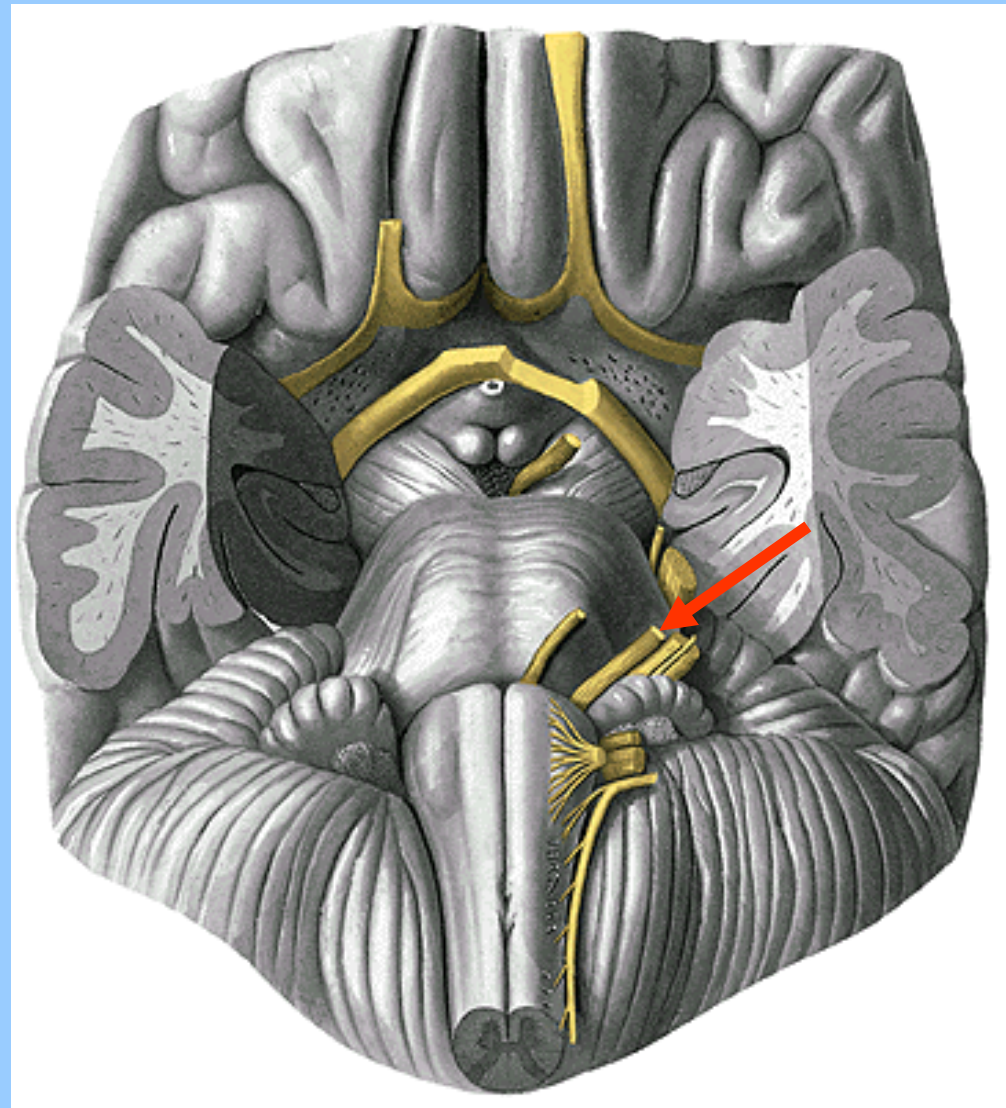

n. VII.







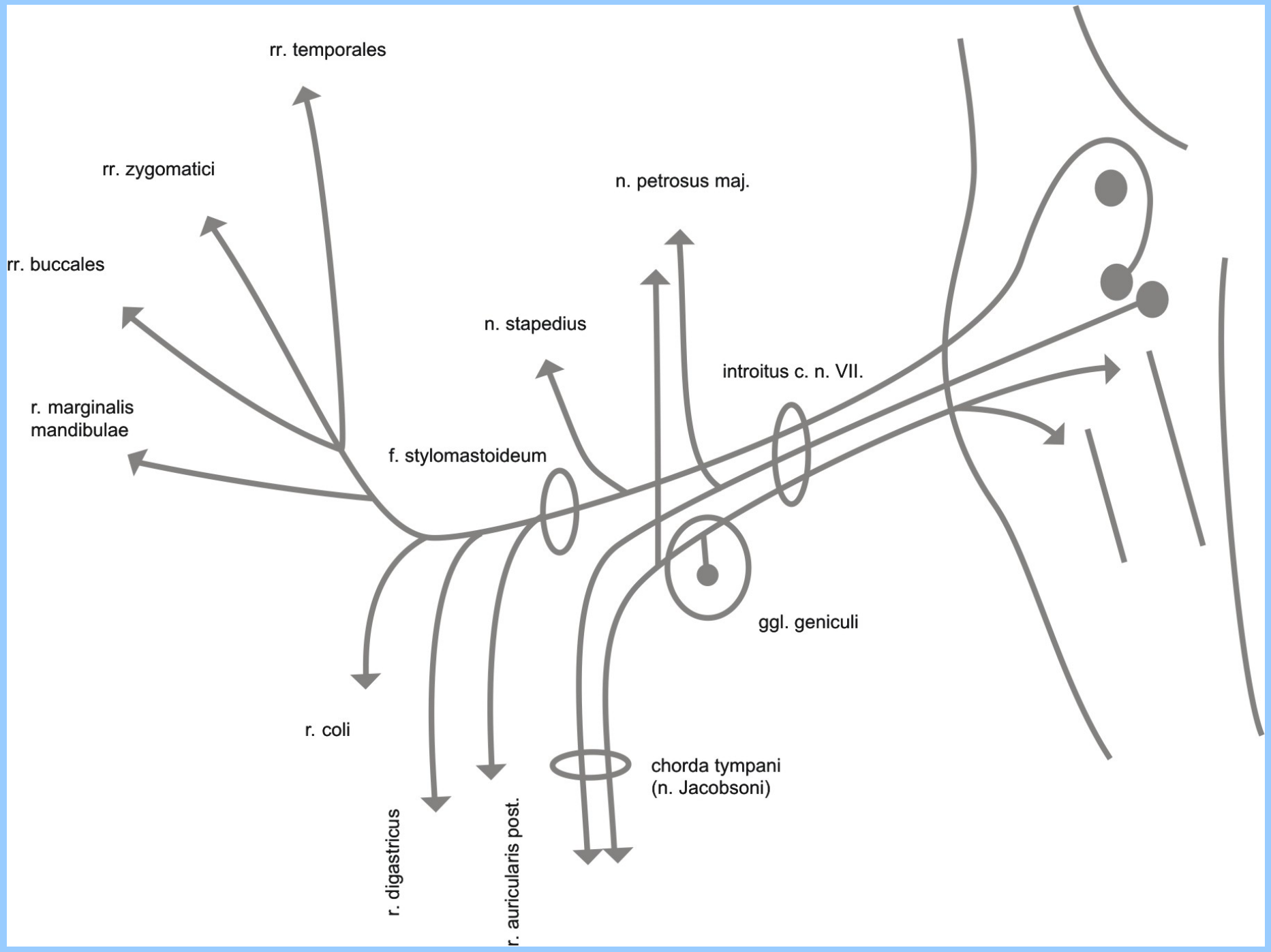

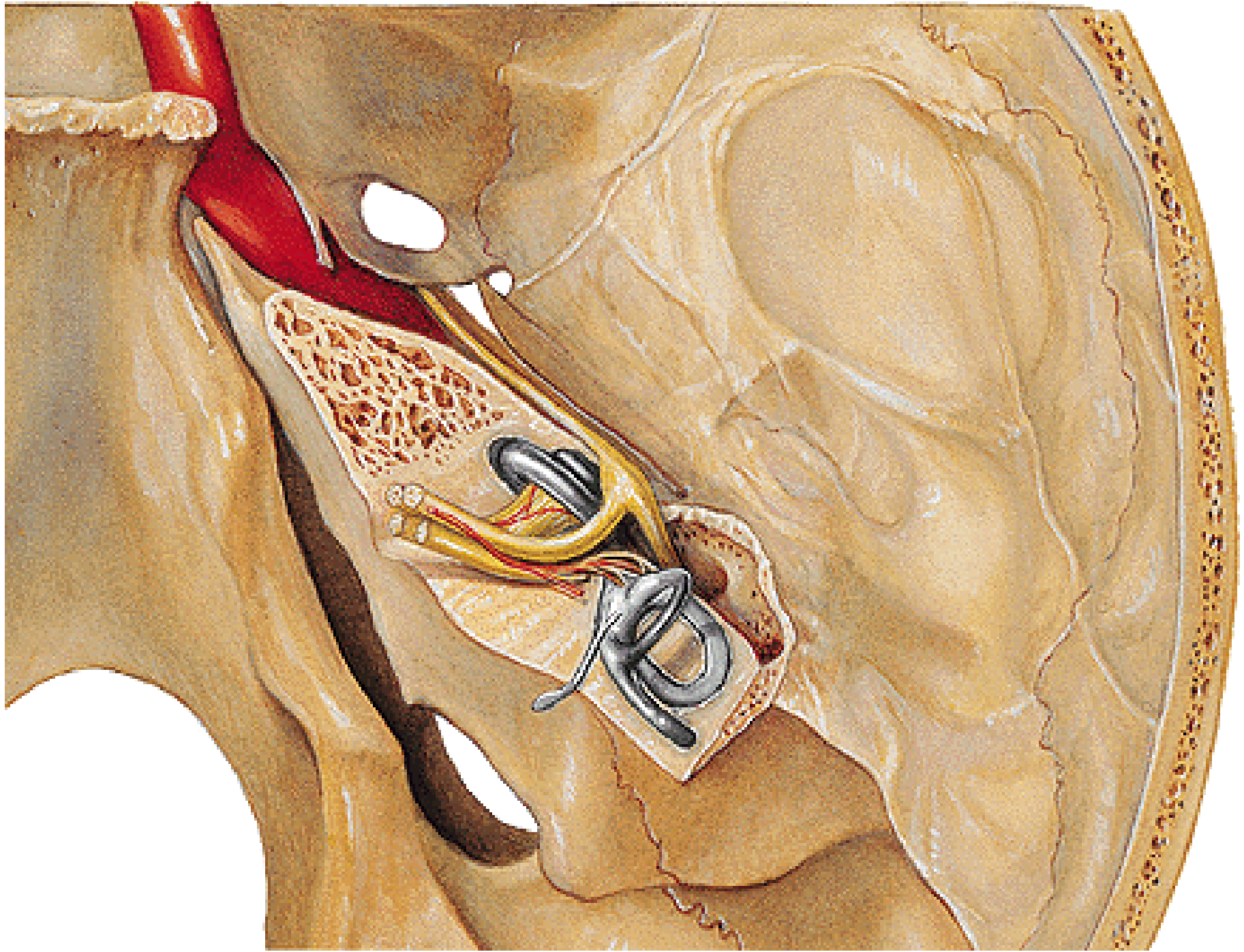

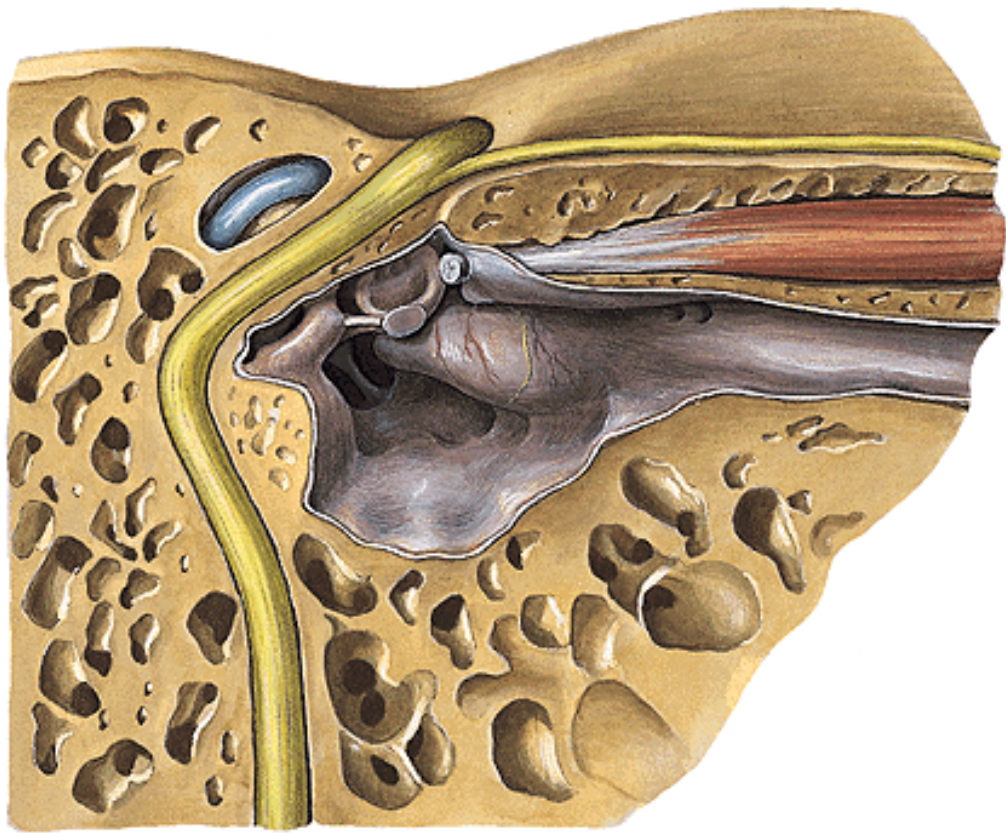

Tympanic Cavity - Lateral Wall
Medial View

