CN VII



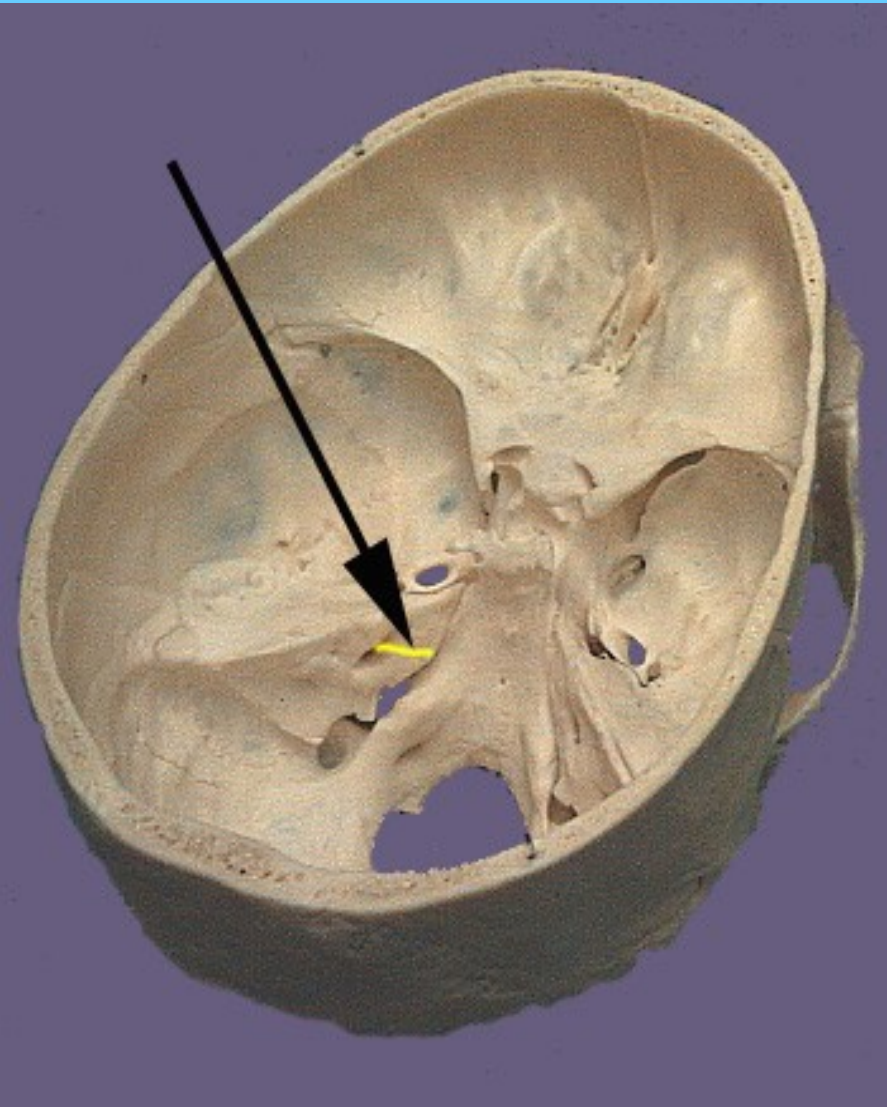

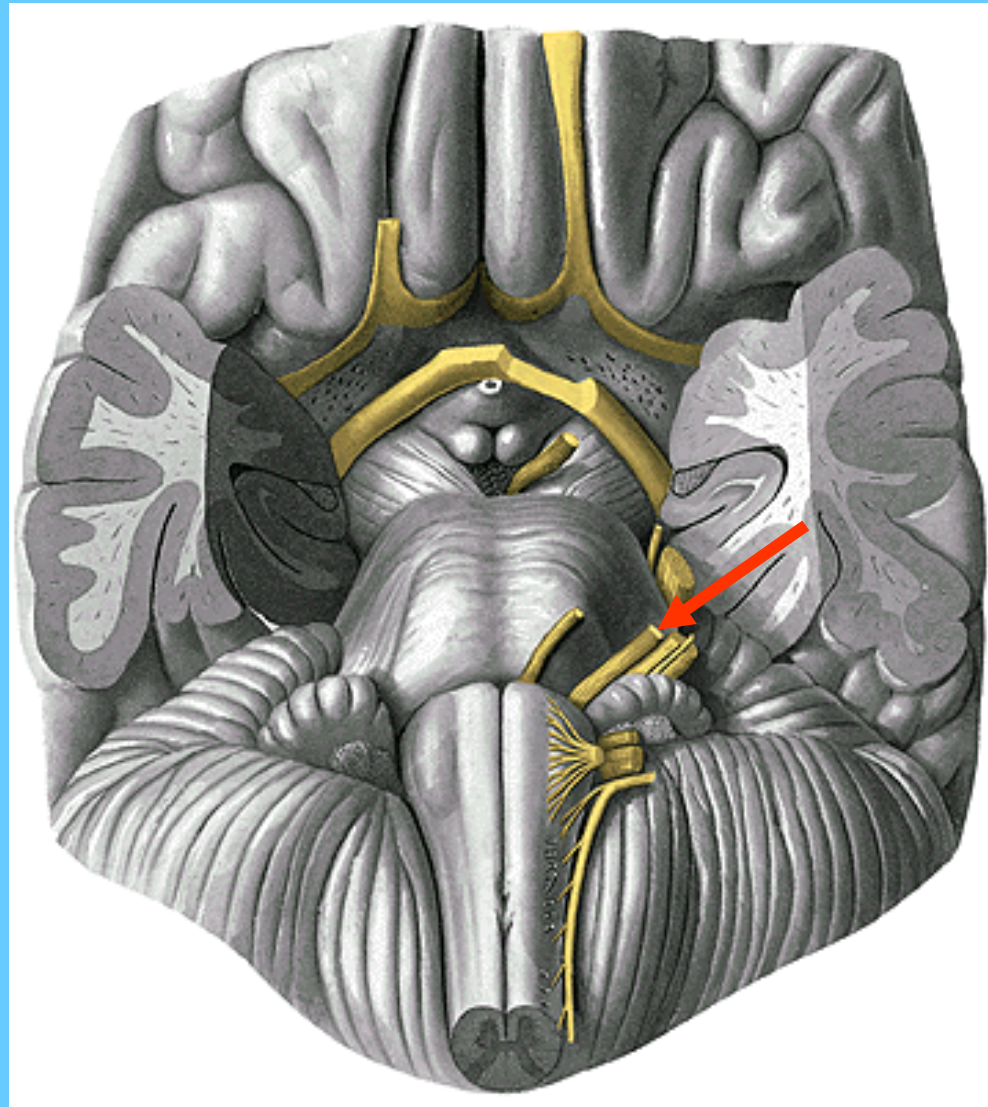

CN VII



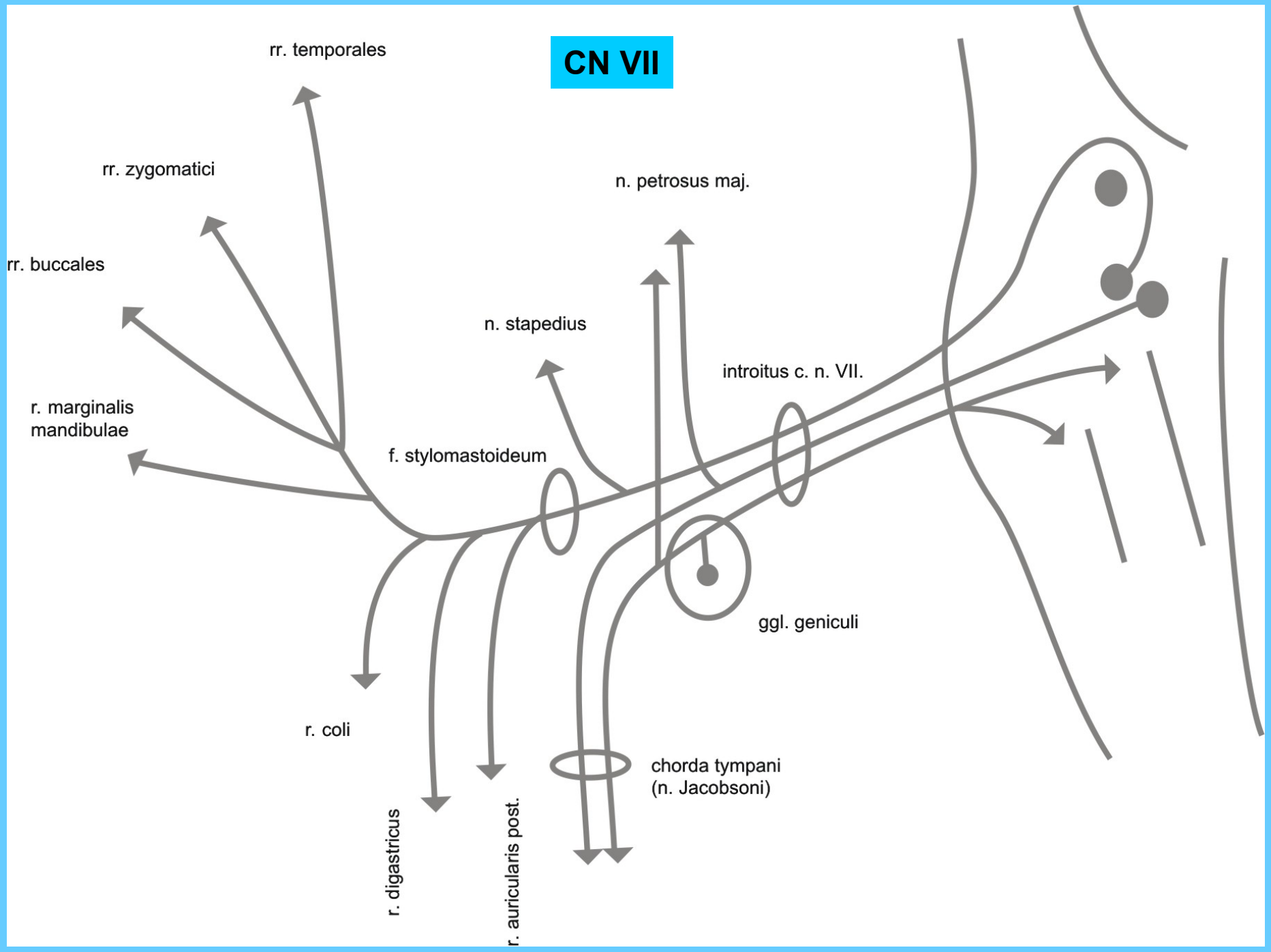

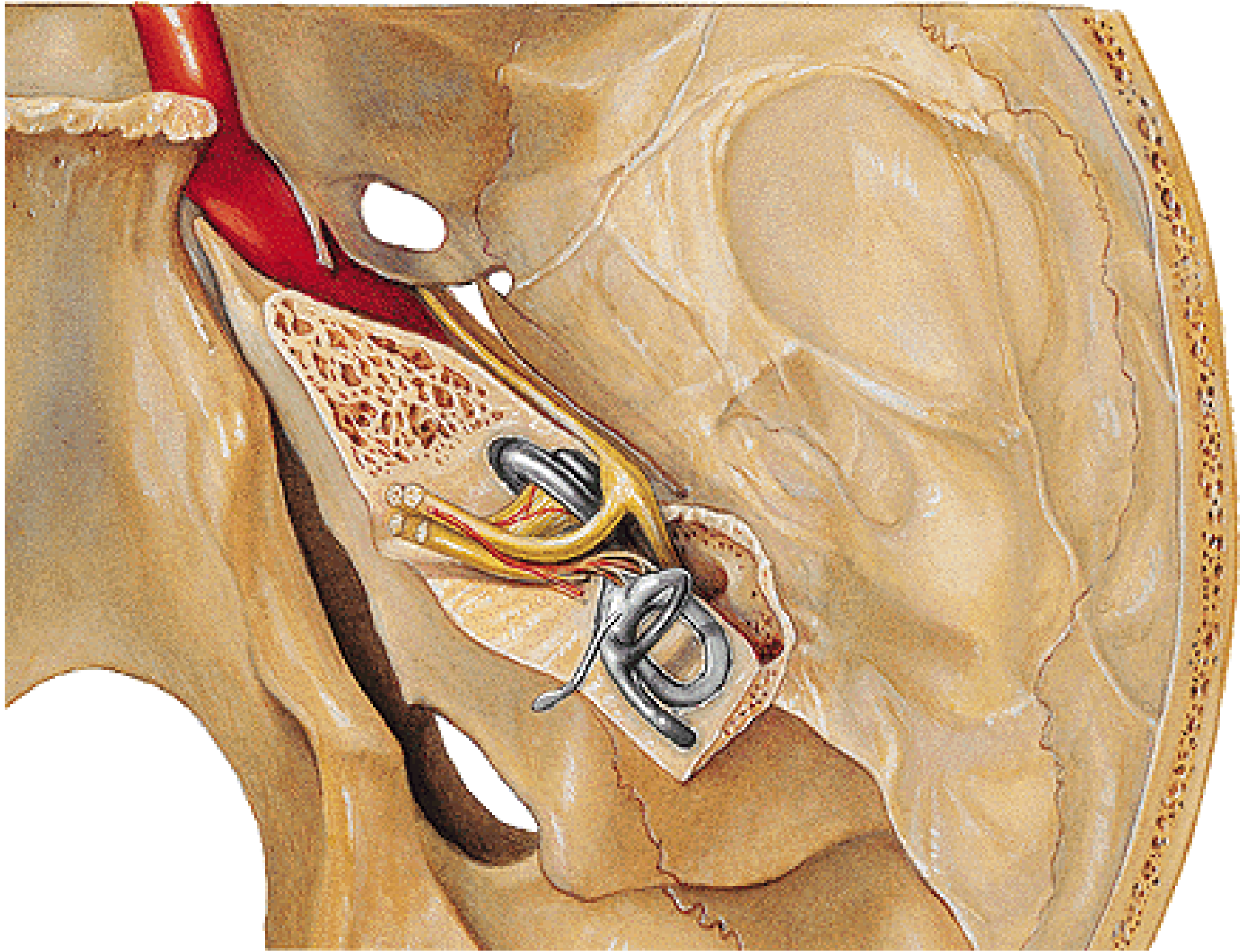

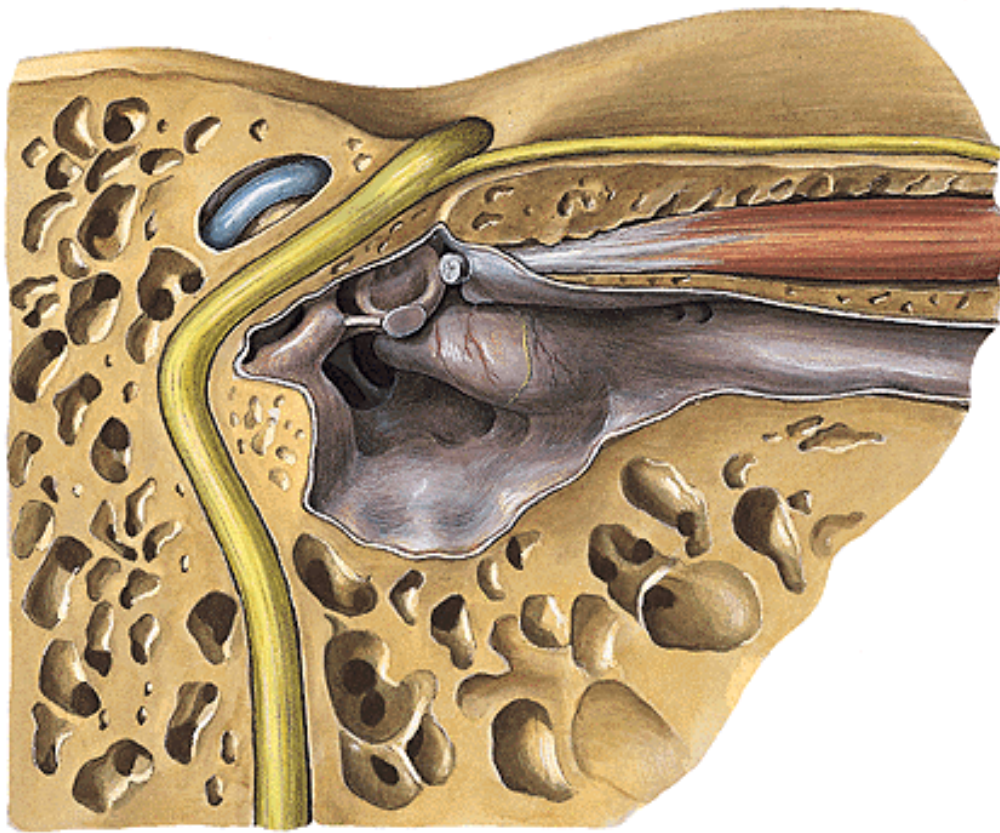

Chorda tympani

Tympanic Cavity - Lateral Wall
Medial View

N. petrosus major

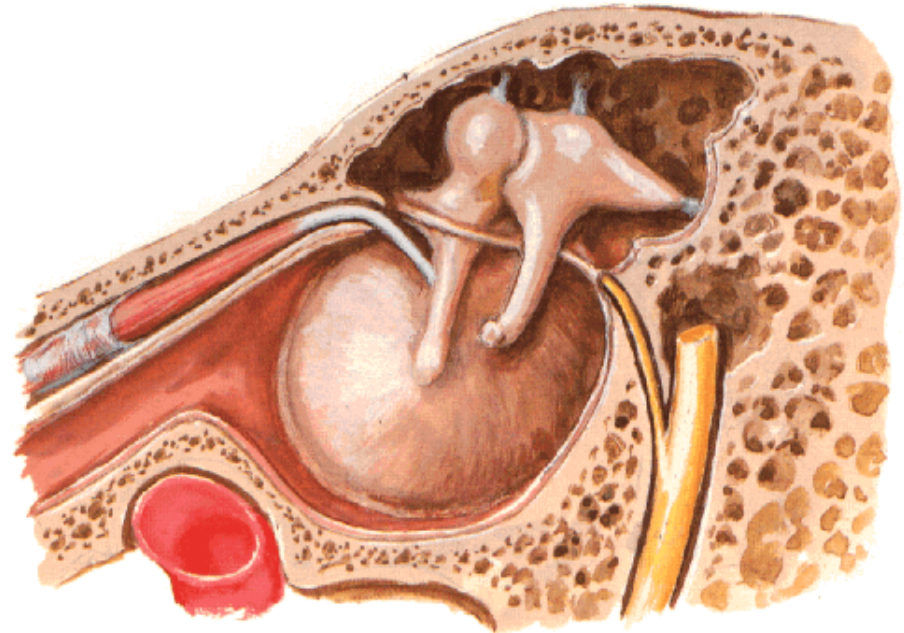

N. auricularis post.
Rr. musculares



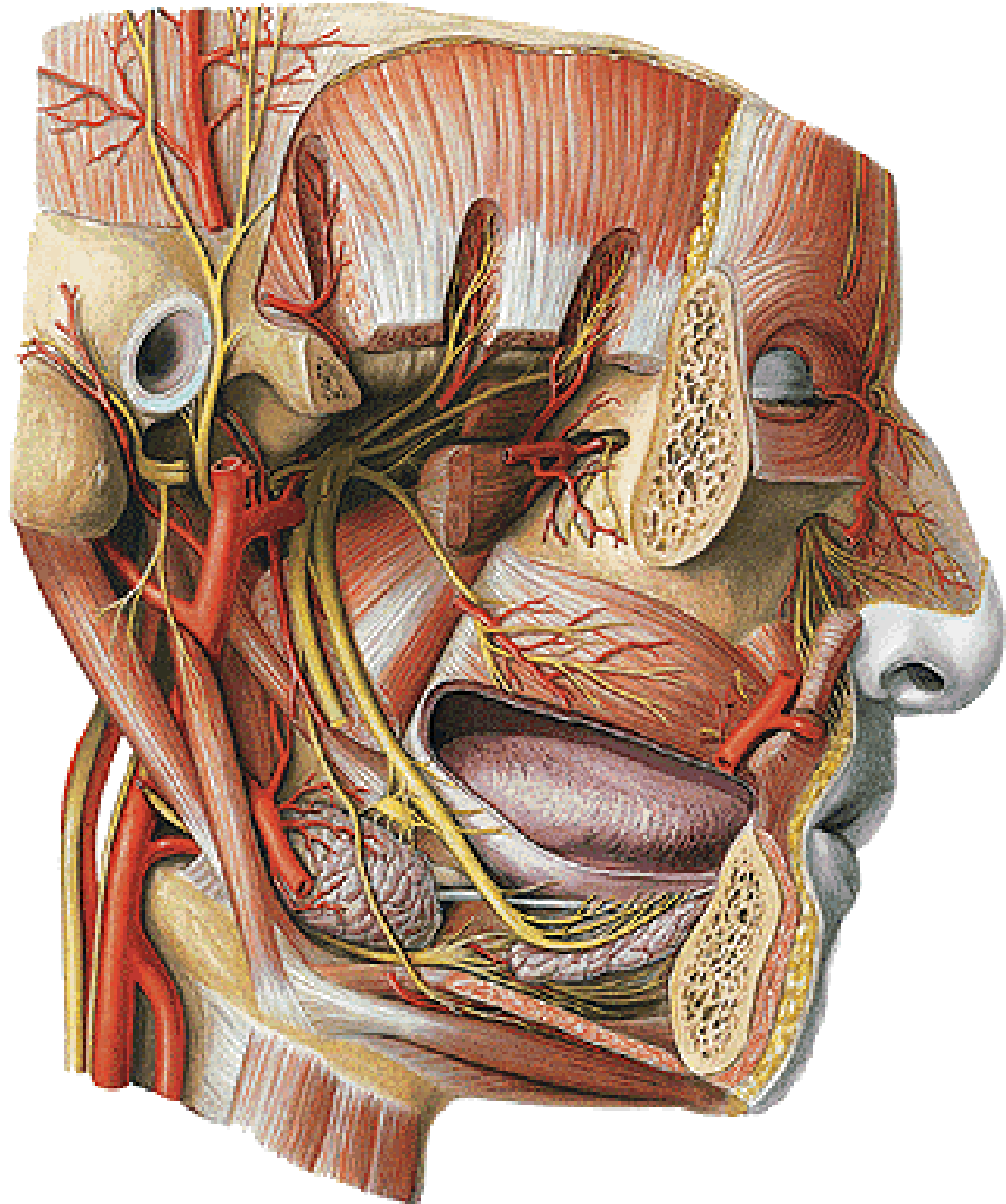

- Plexus parotideus
(pes anserinus major)**
- rr. temporales
 - rr. zygomatici
 - rr. bucales
 - r. marginalis mandibulae
 - r. colli





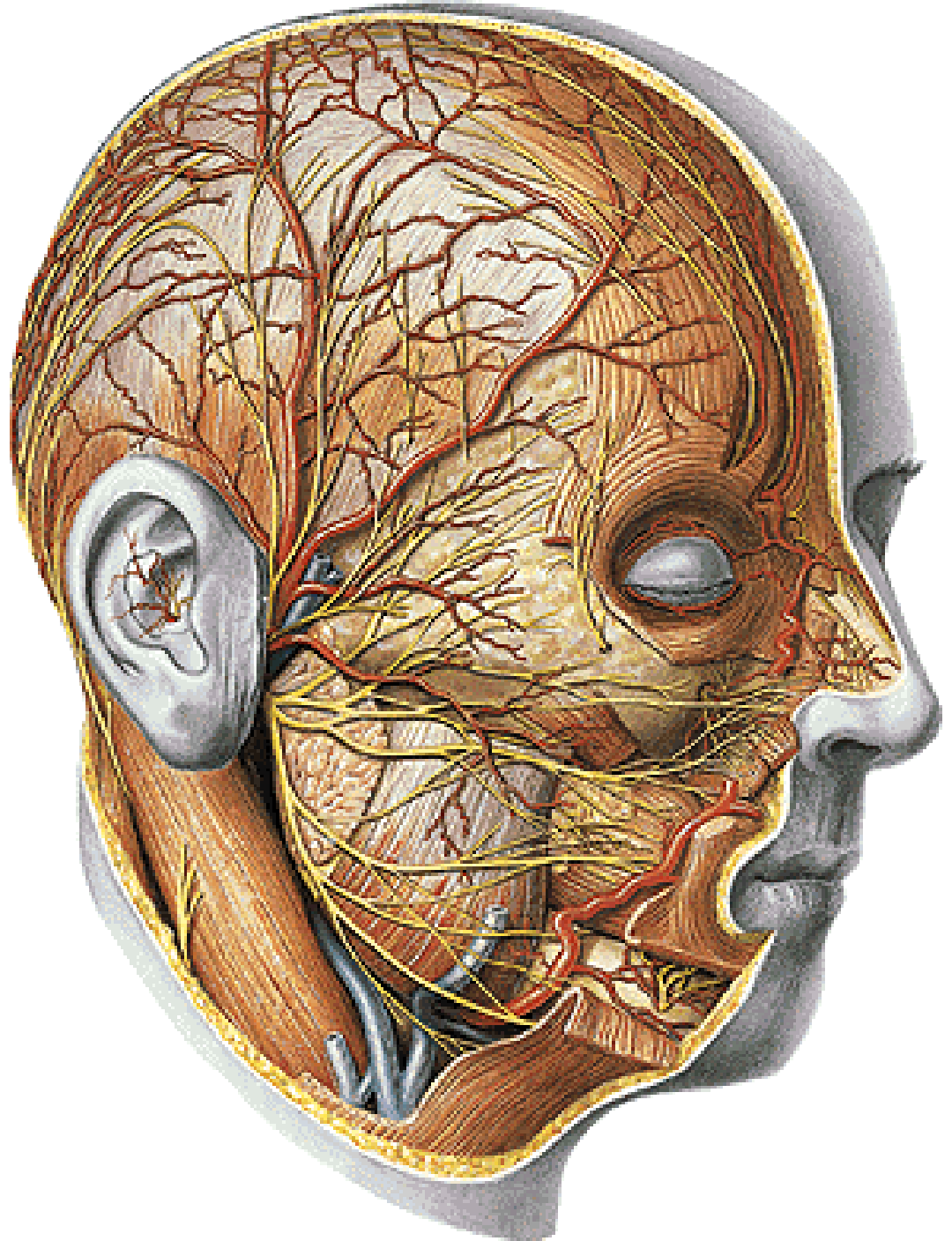

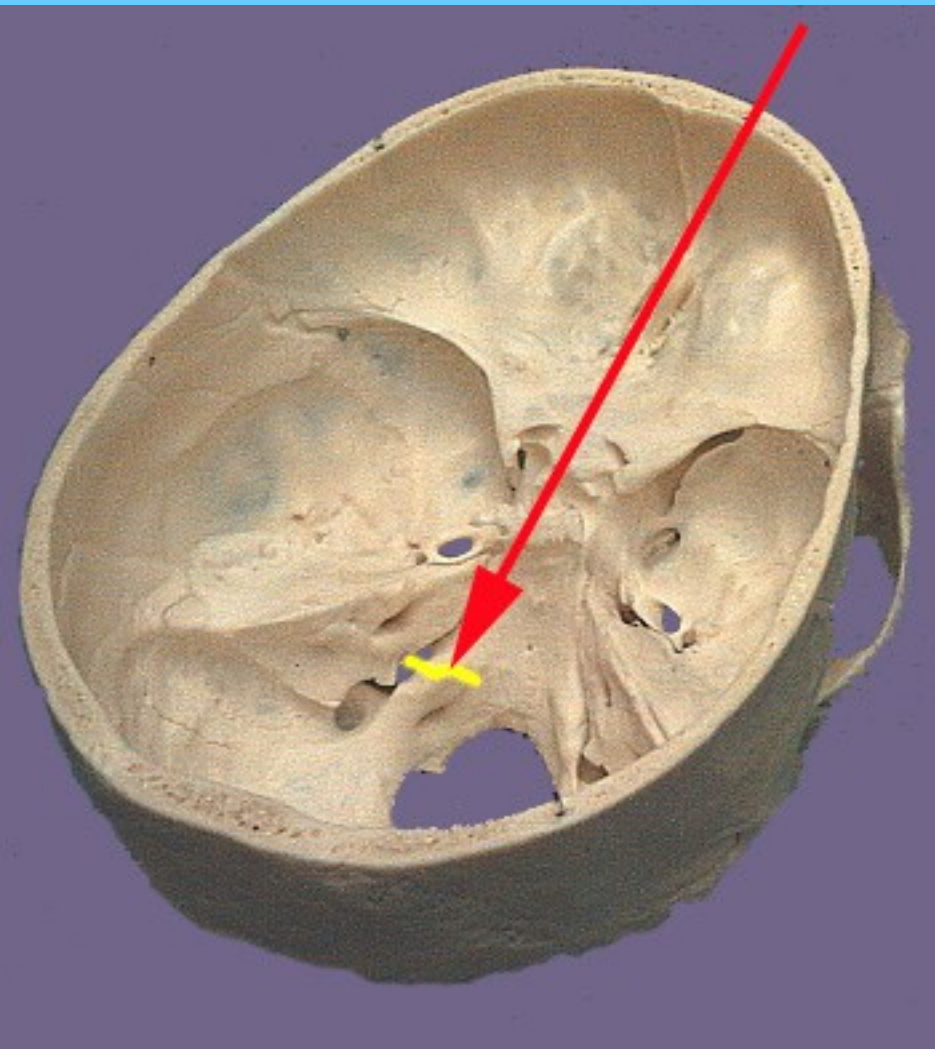

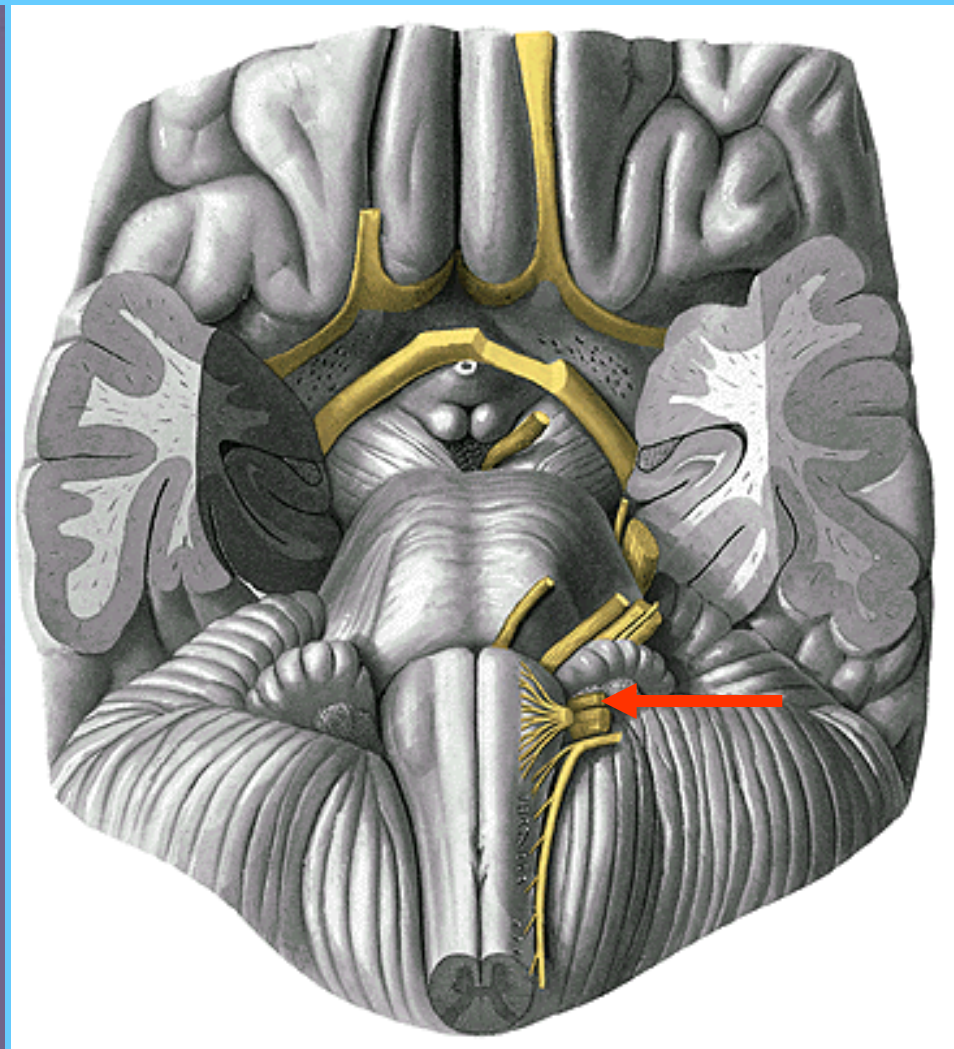

CN IX

CN IX



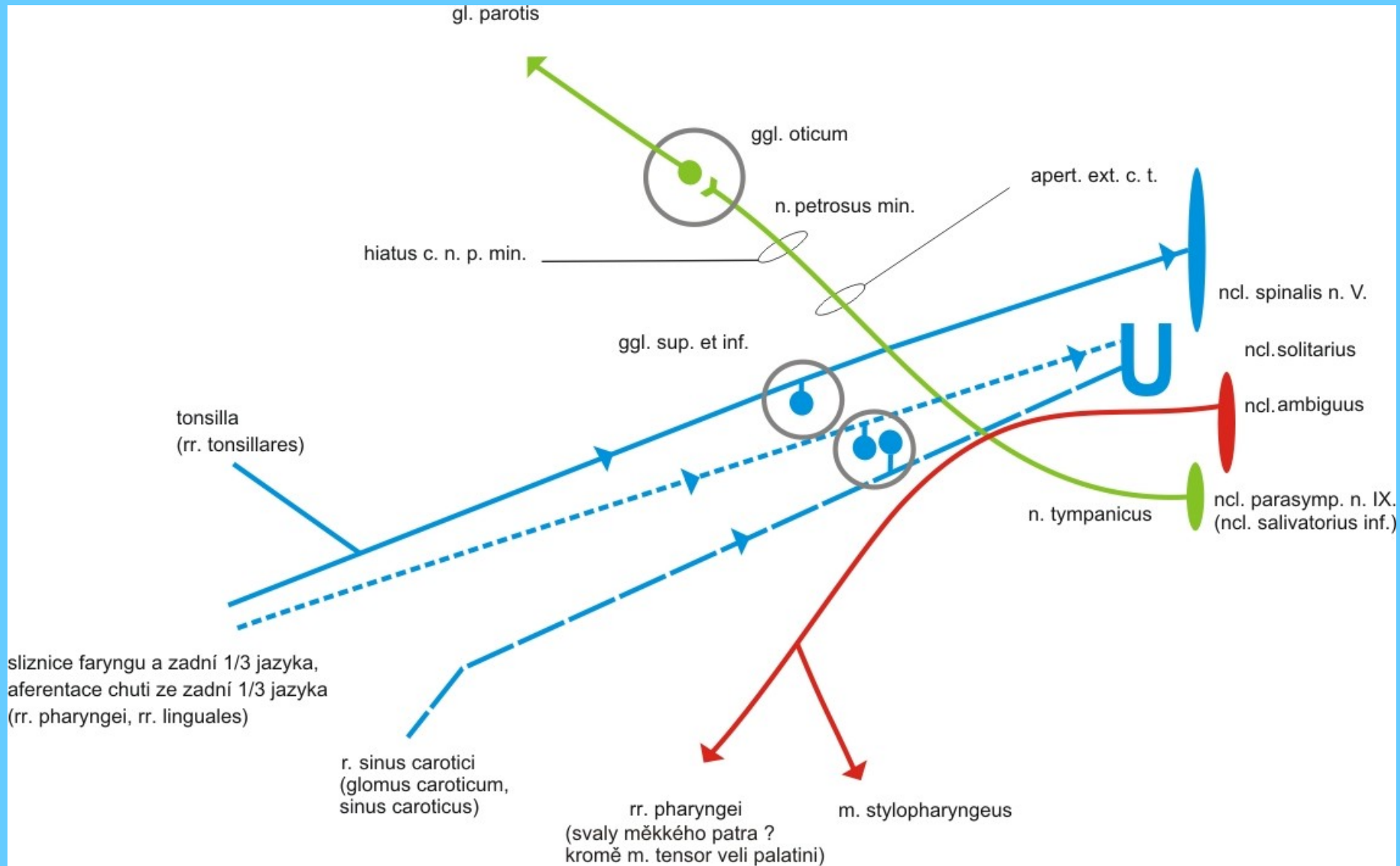

Glossopharyngeal Nerve

Schema

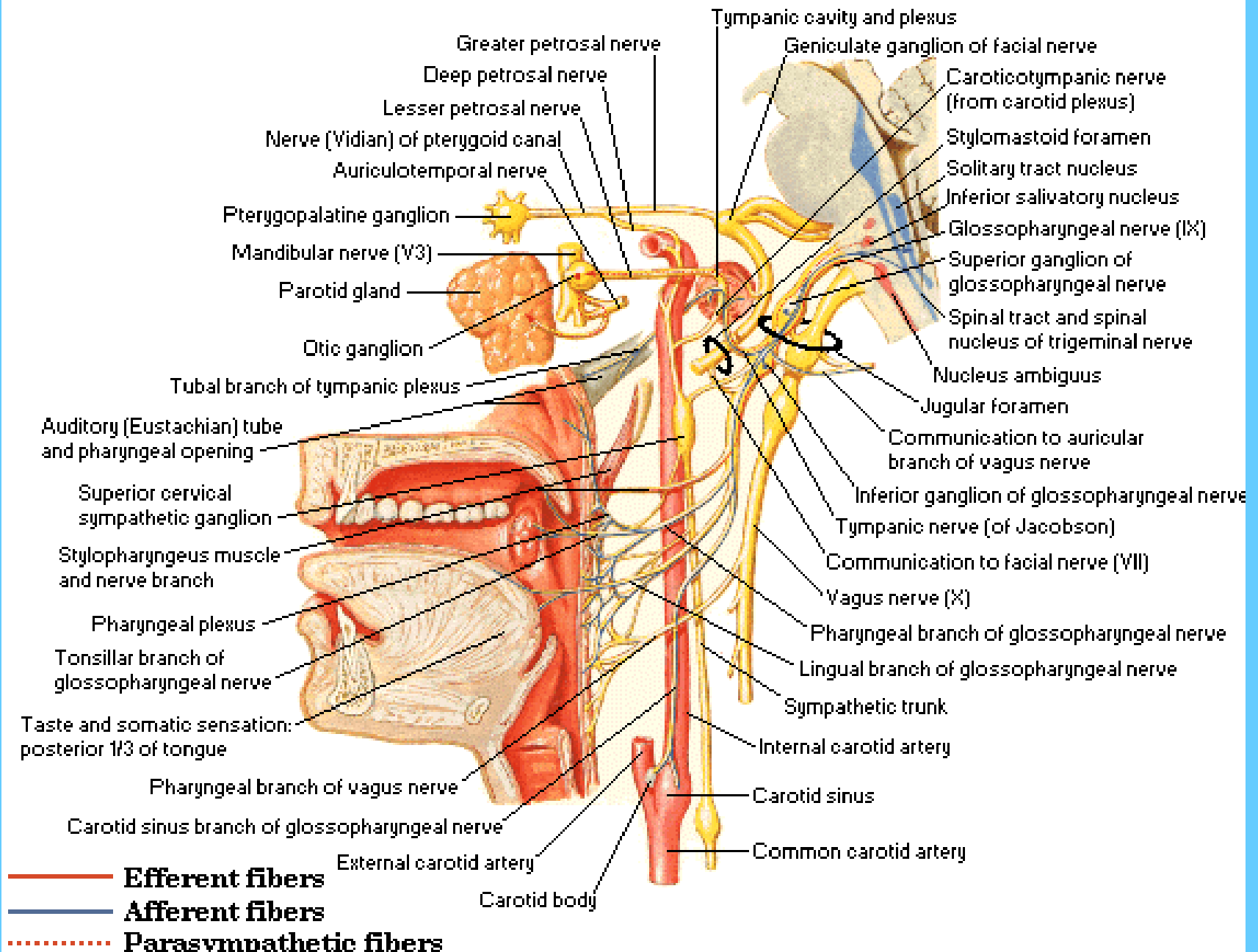

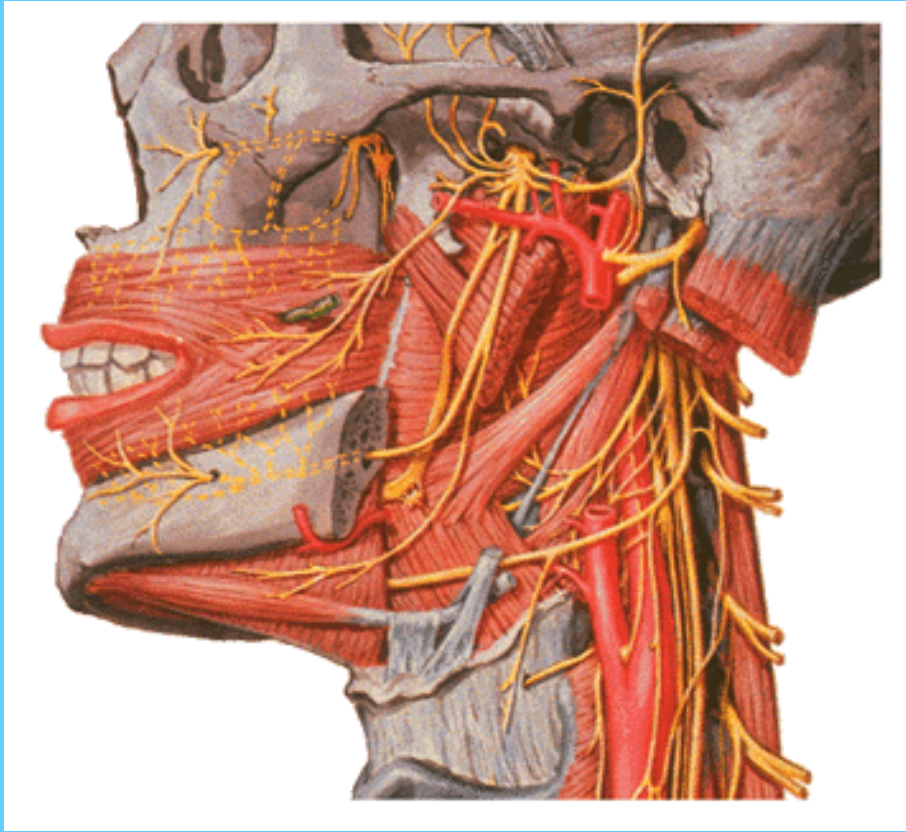

Rr. tonsillares
Rr. linguales

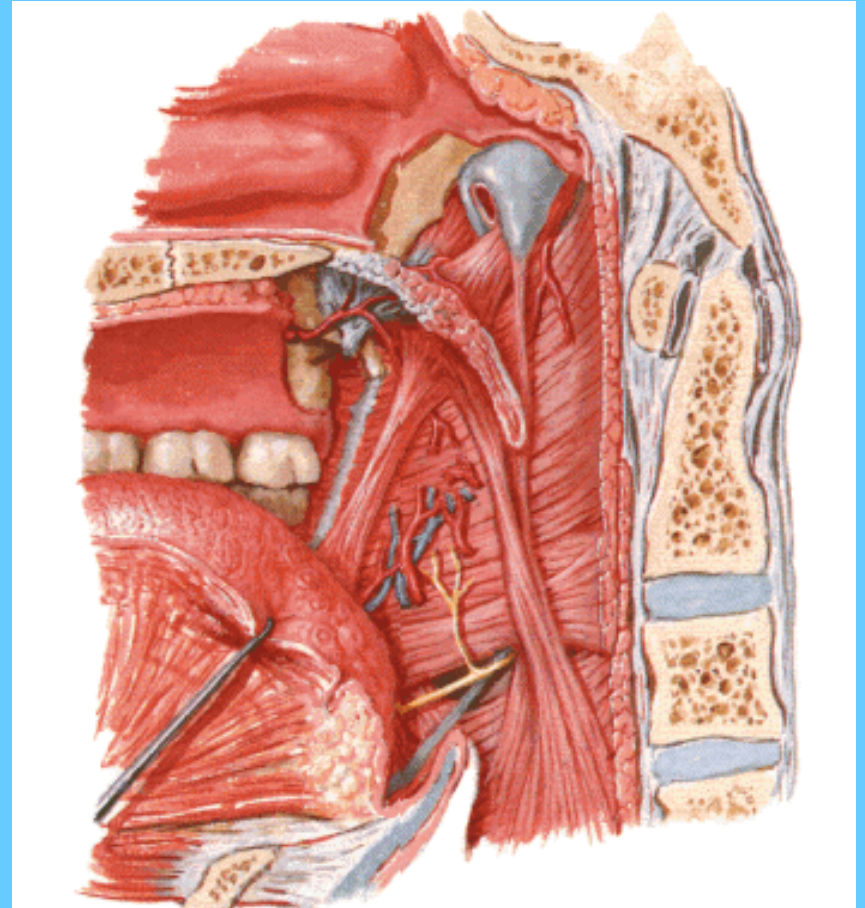

Rr. pharyngei
R. stylopharyngeus

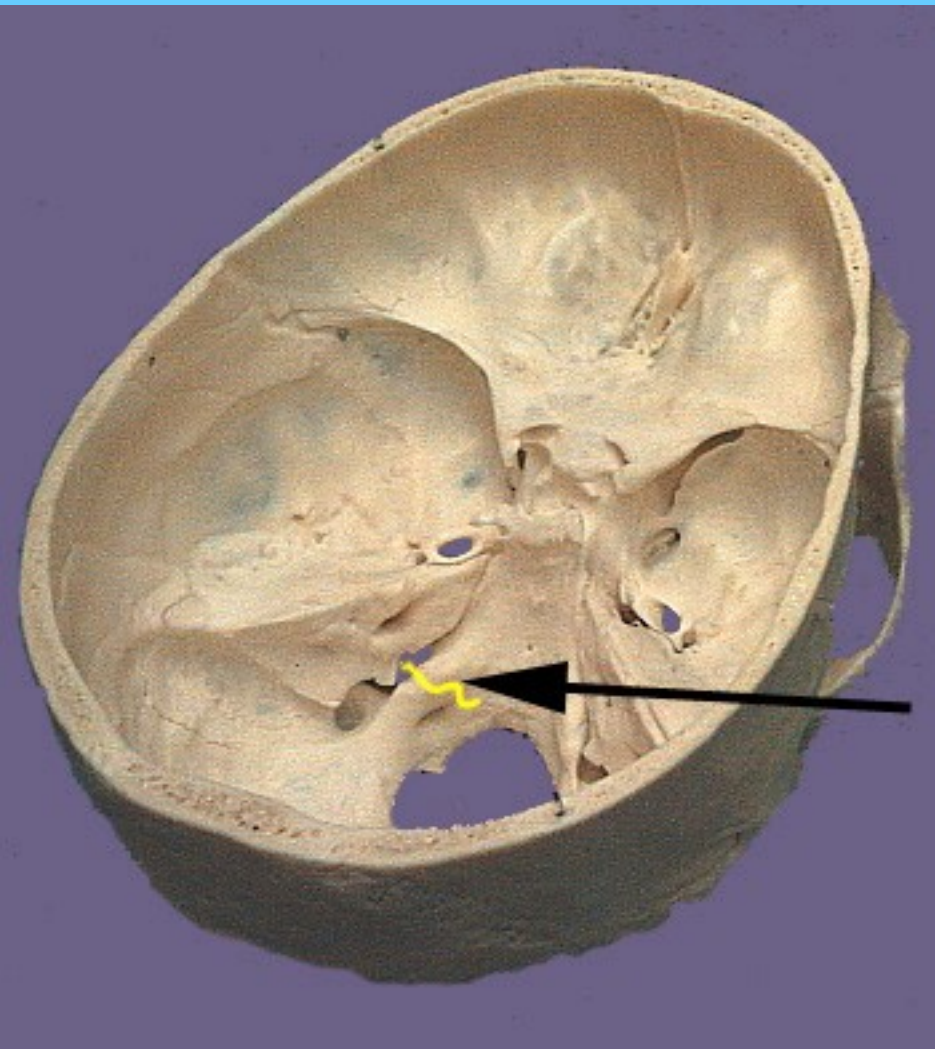

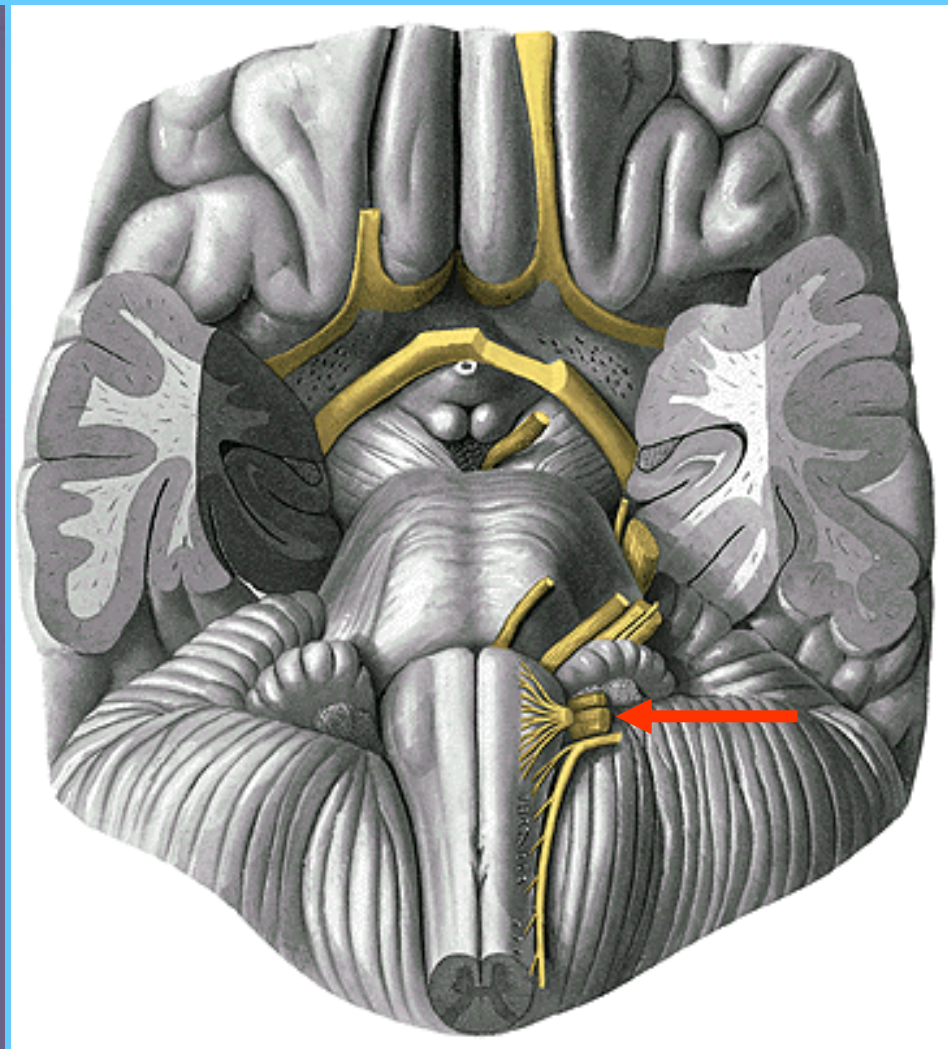

CN X

CN X



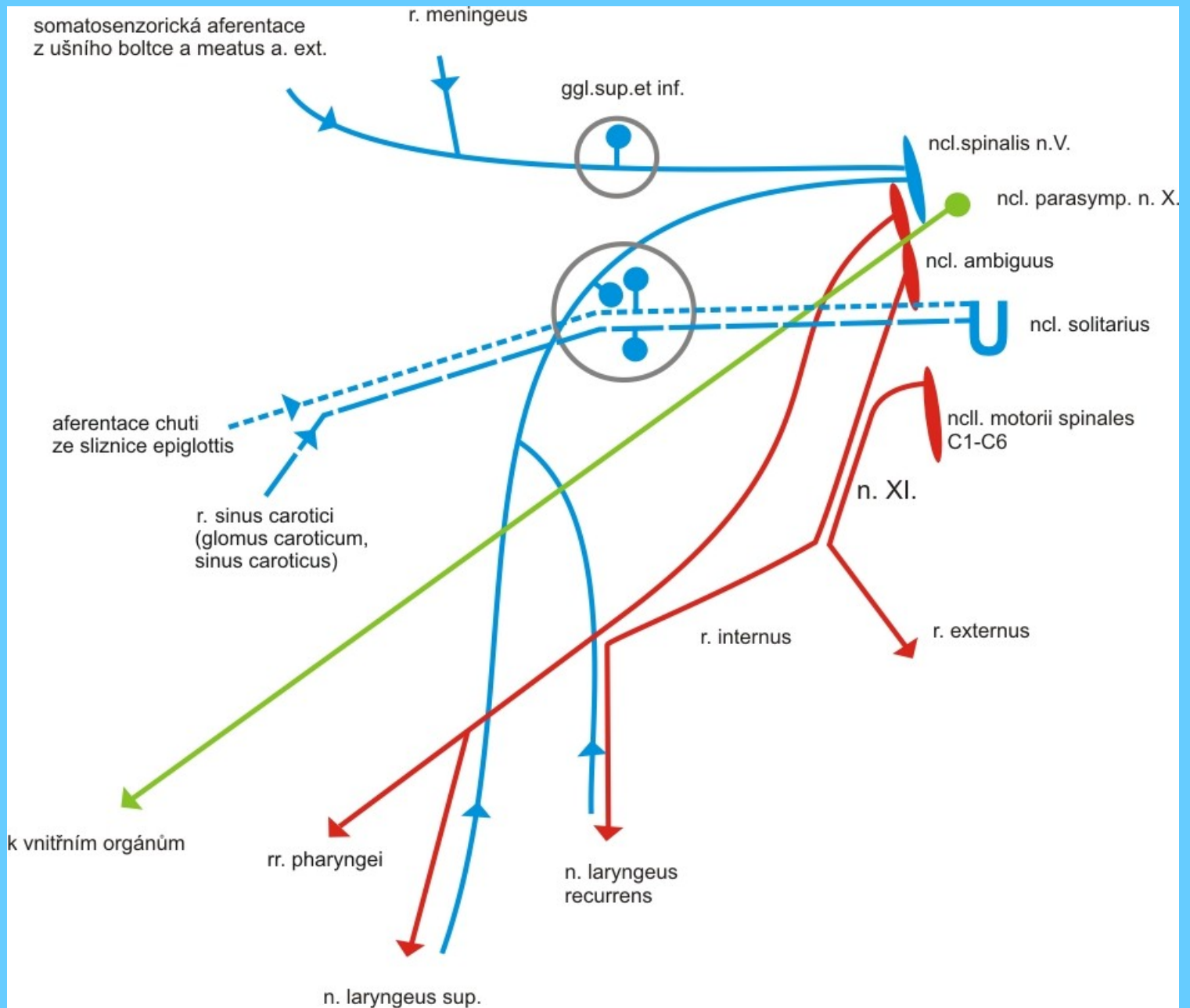

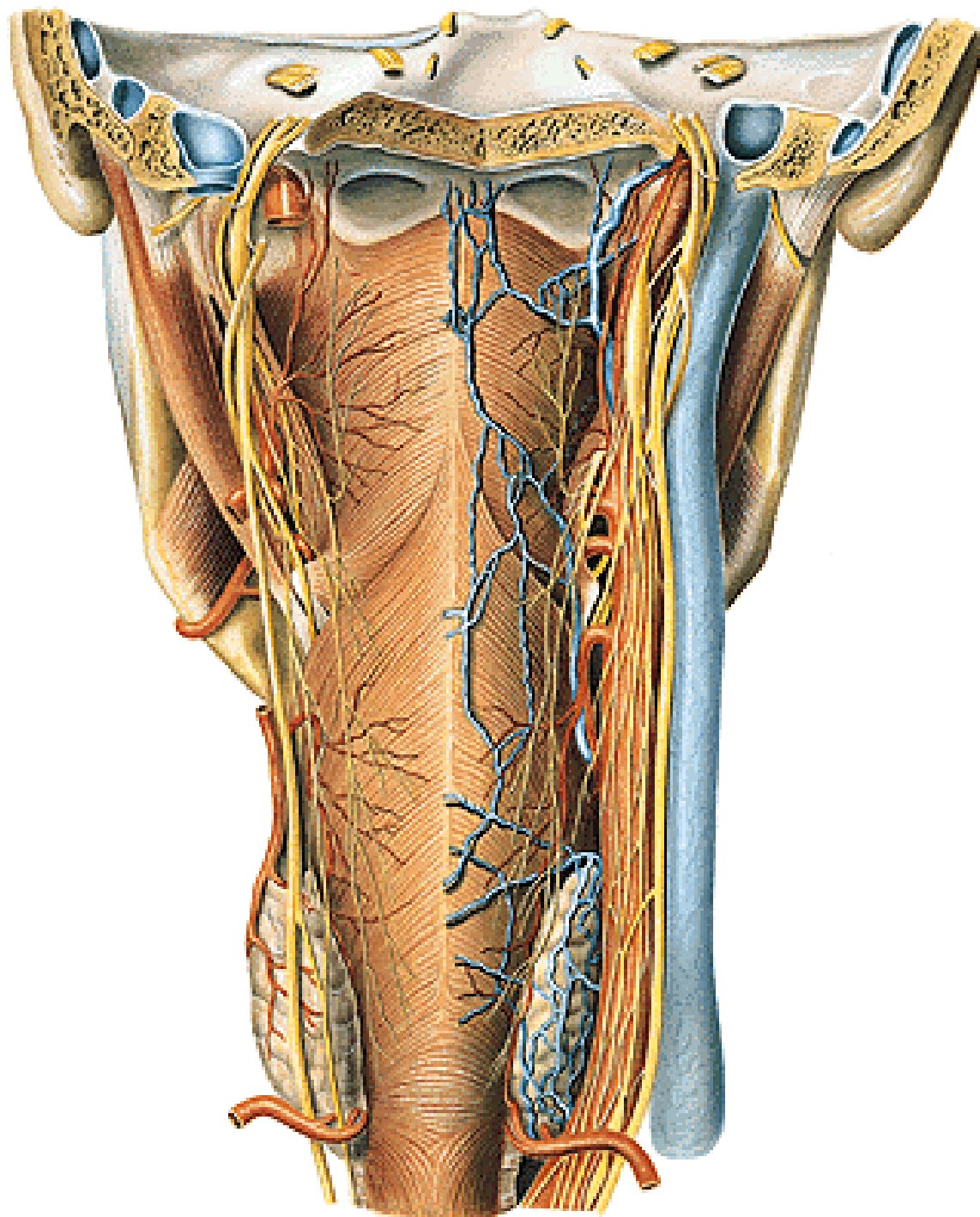

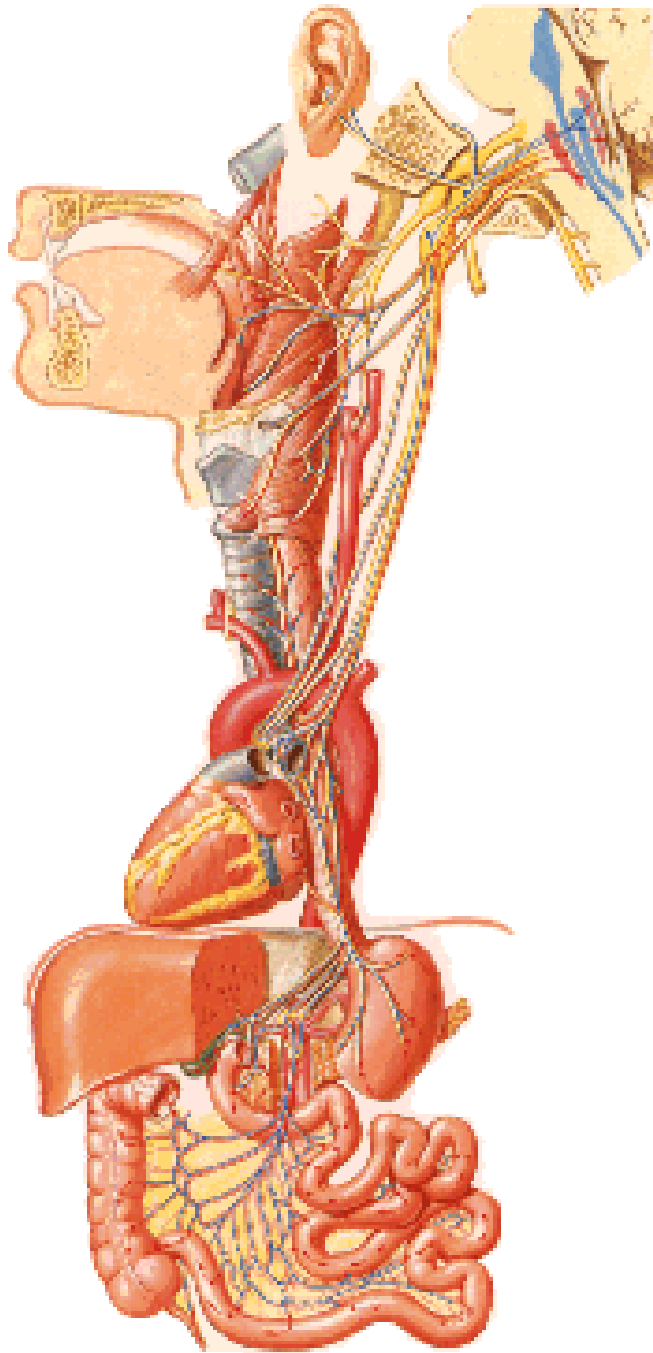

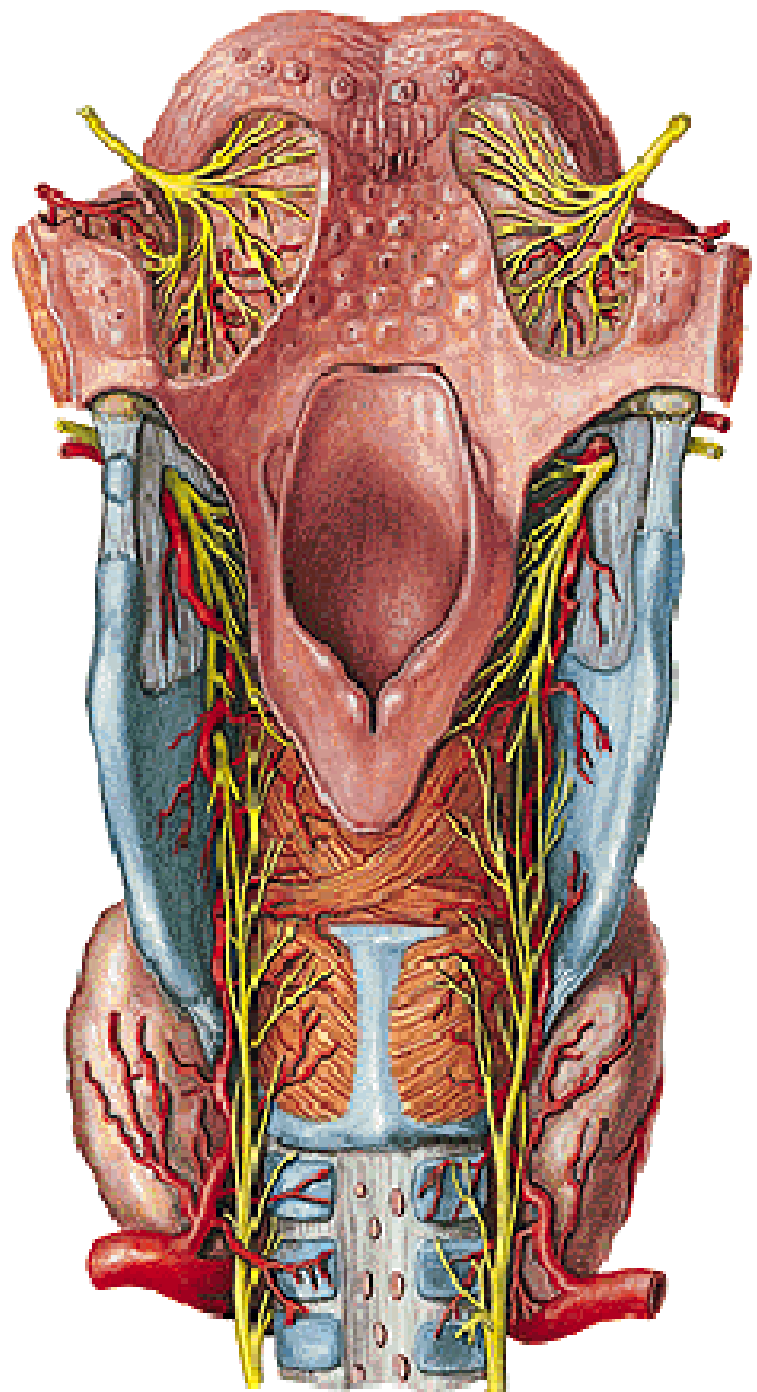

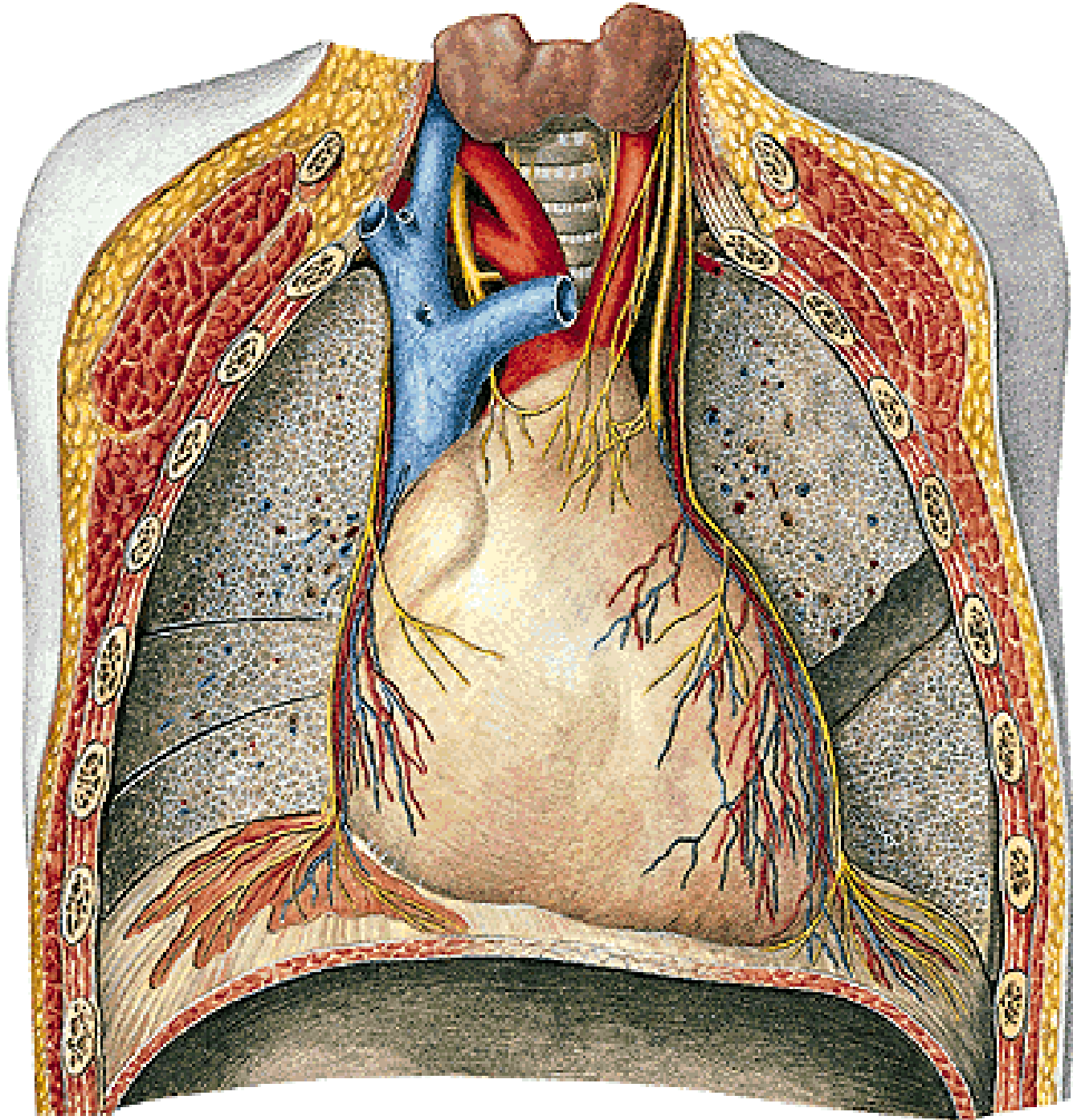

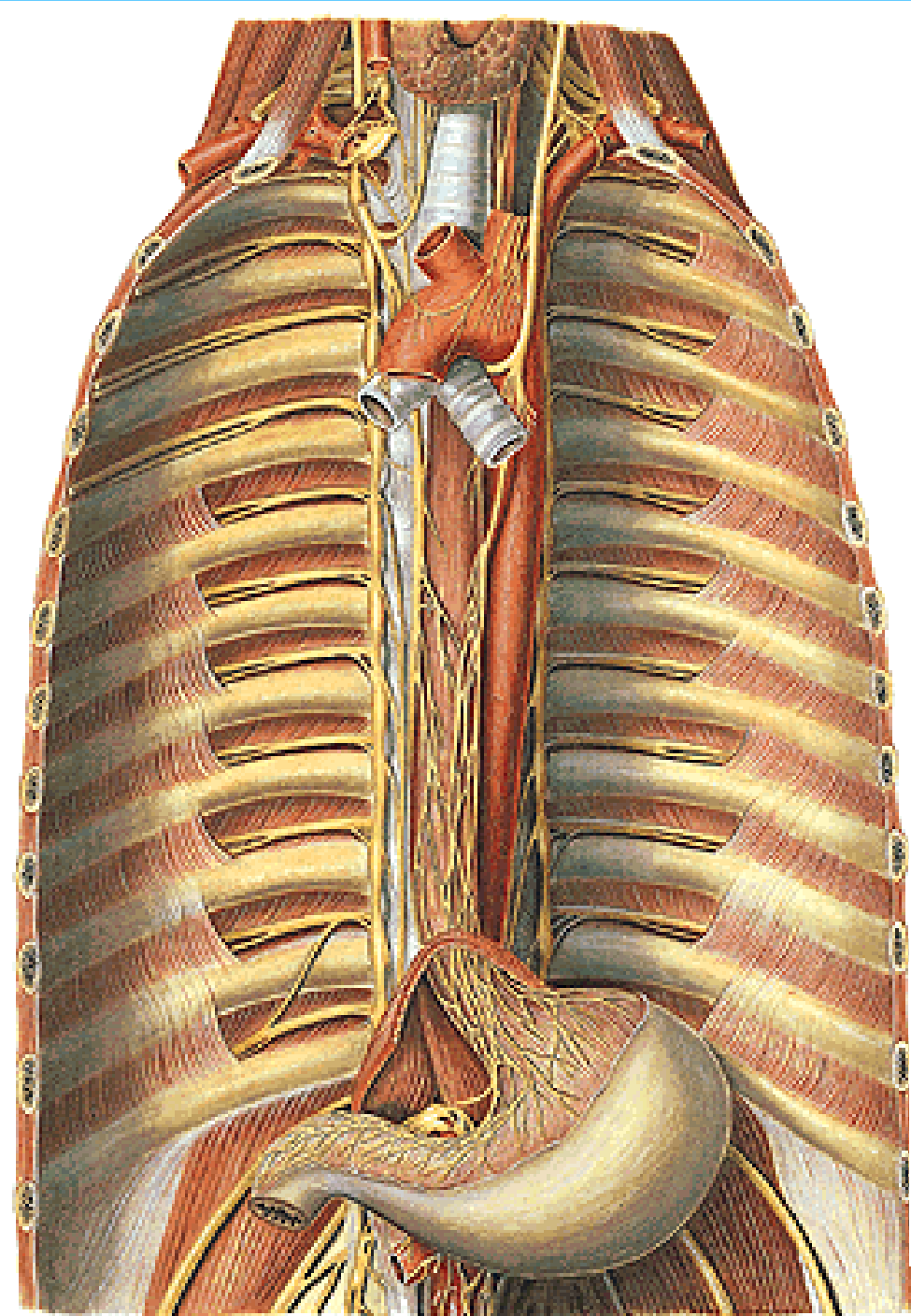

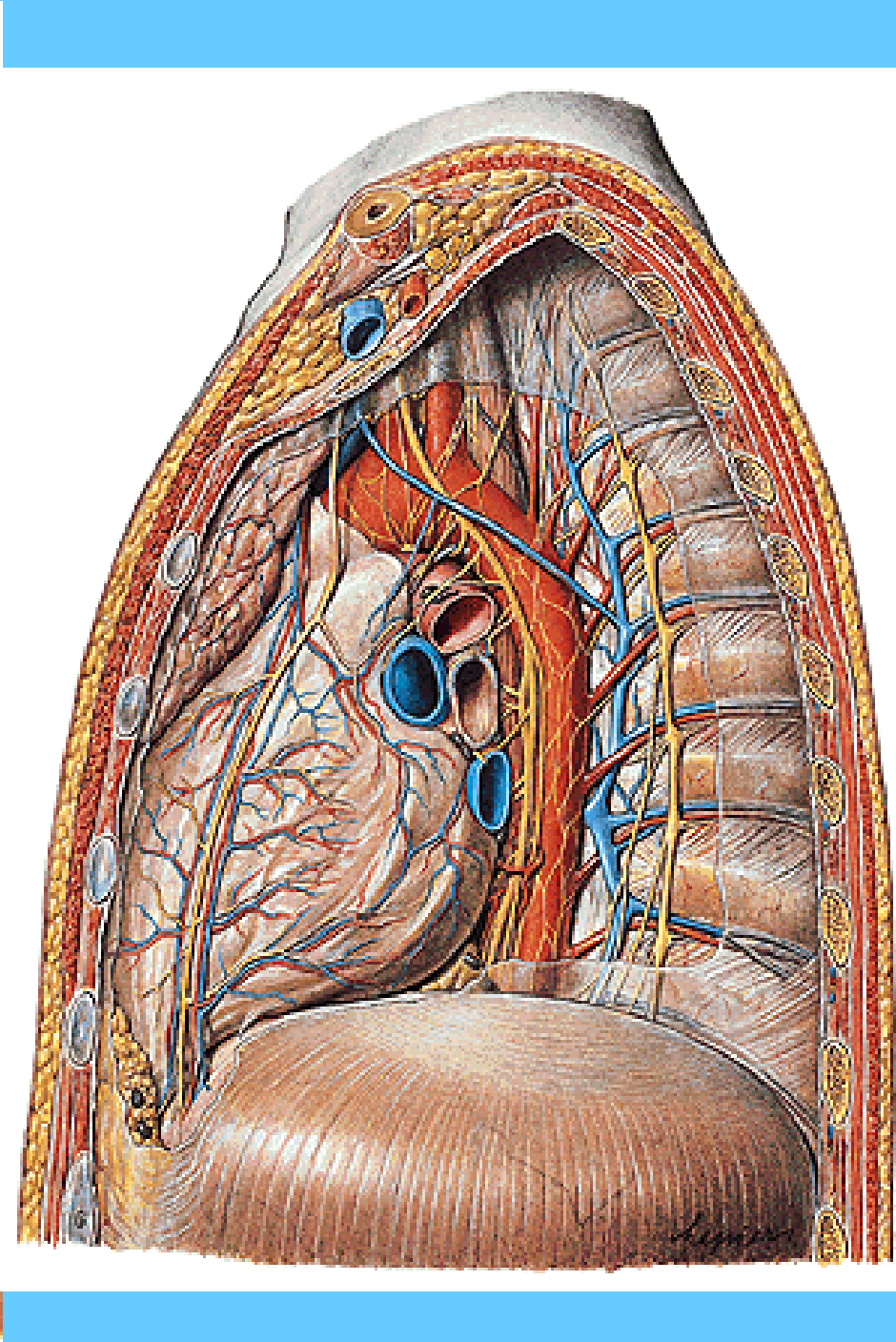

n. XI.

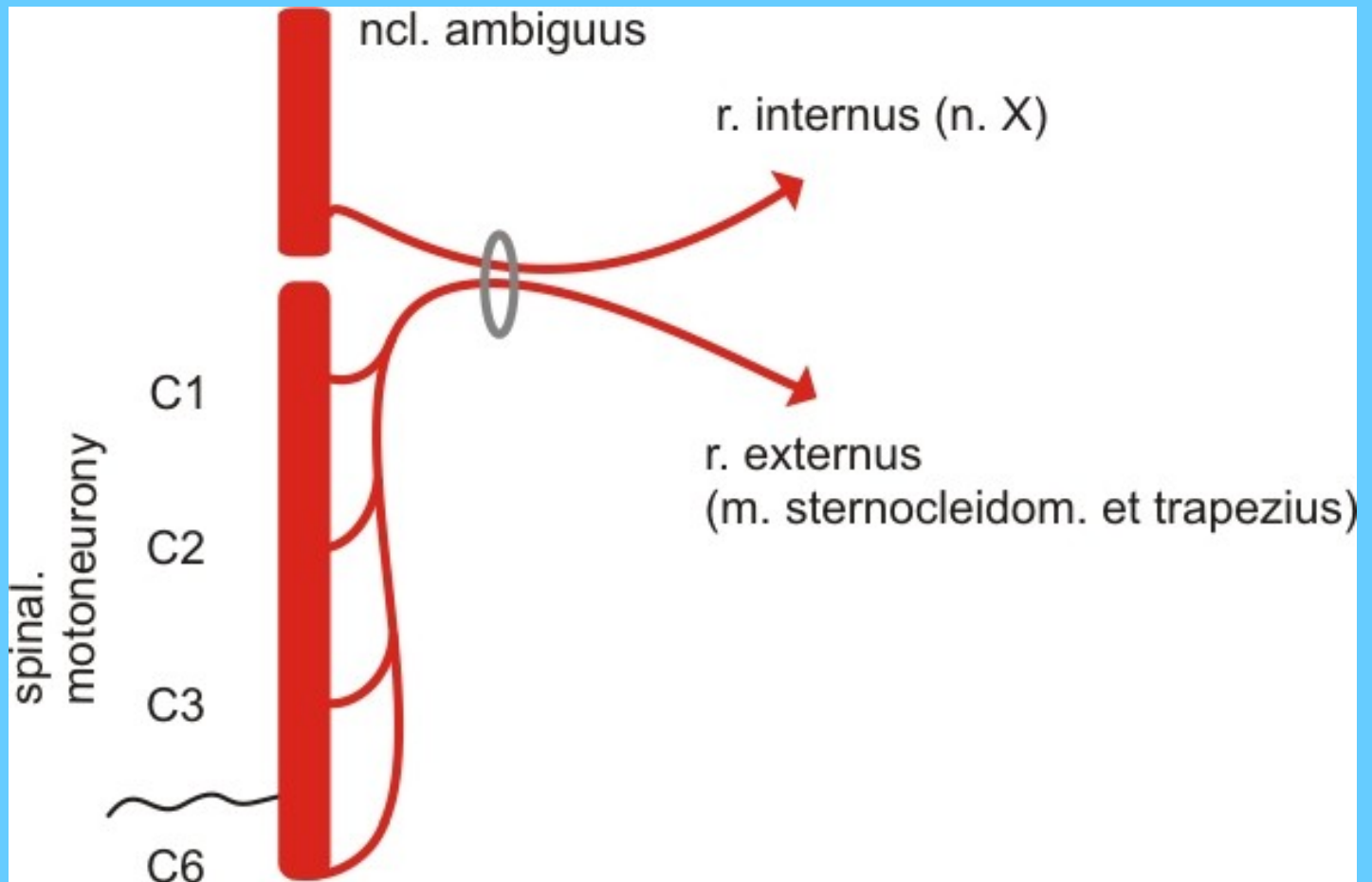

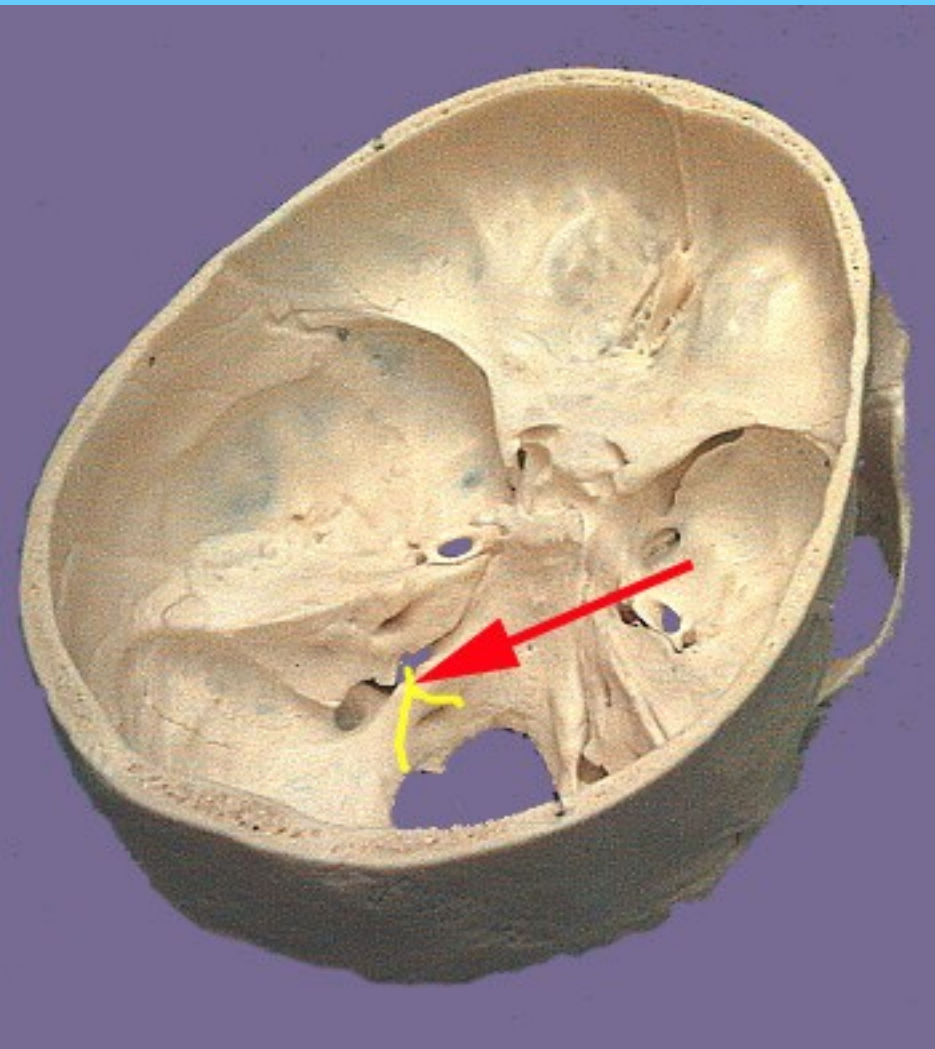

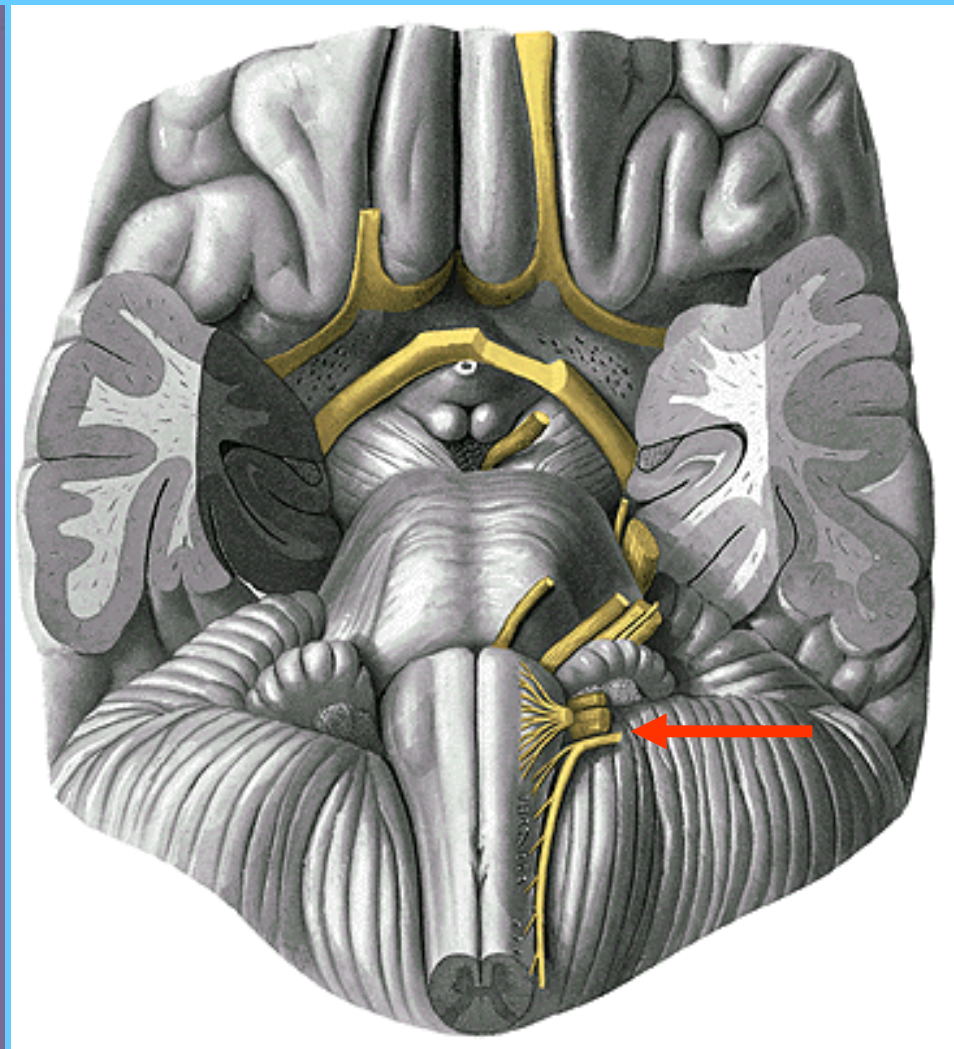

n. XI.



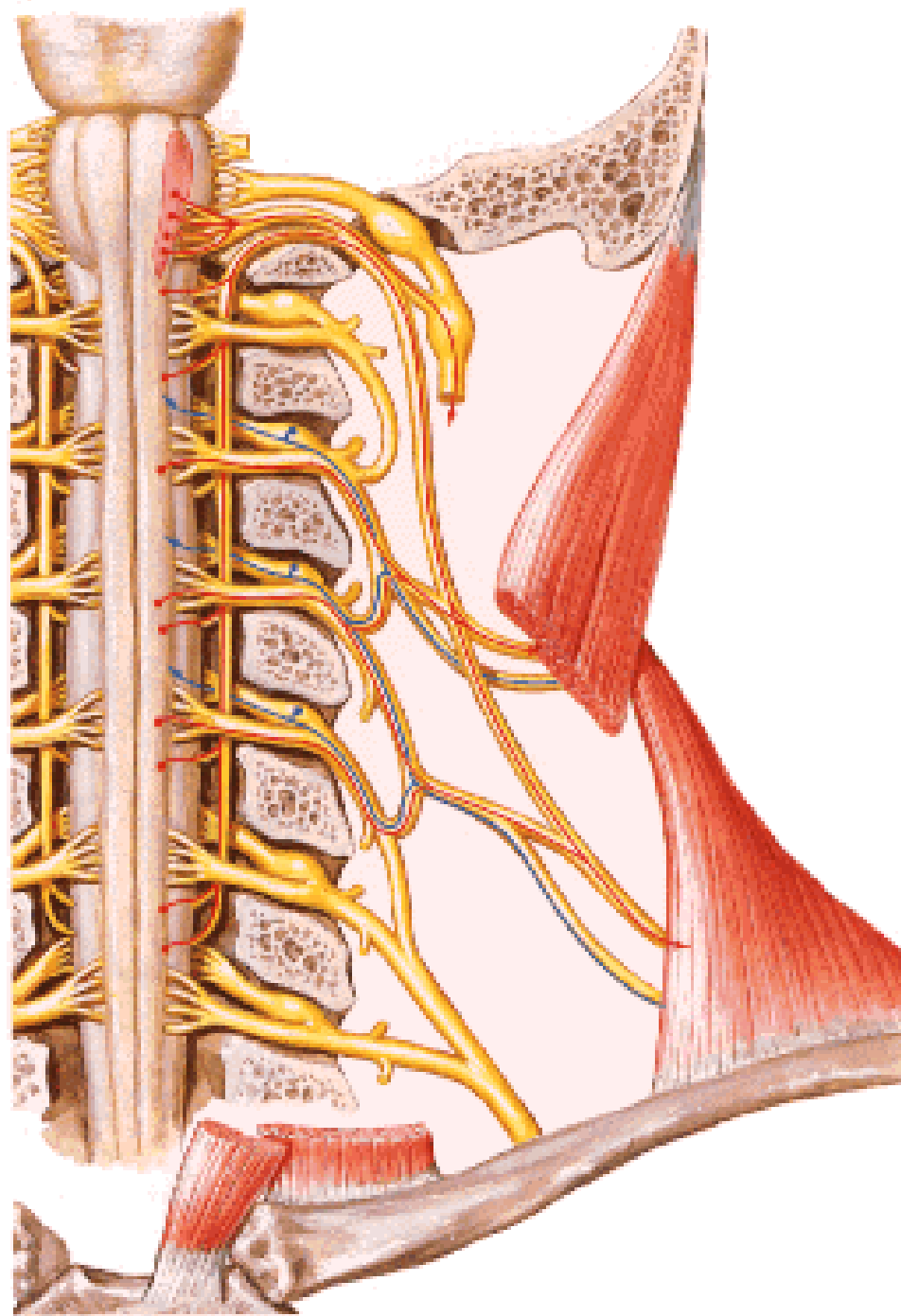

CN XII

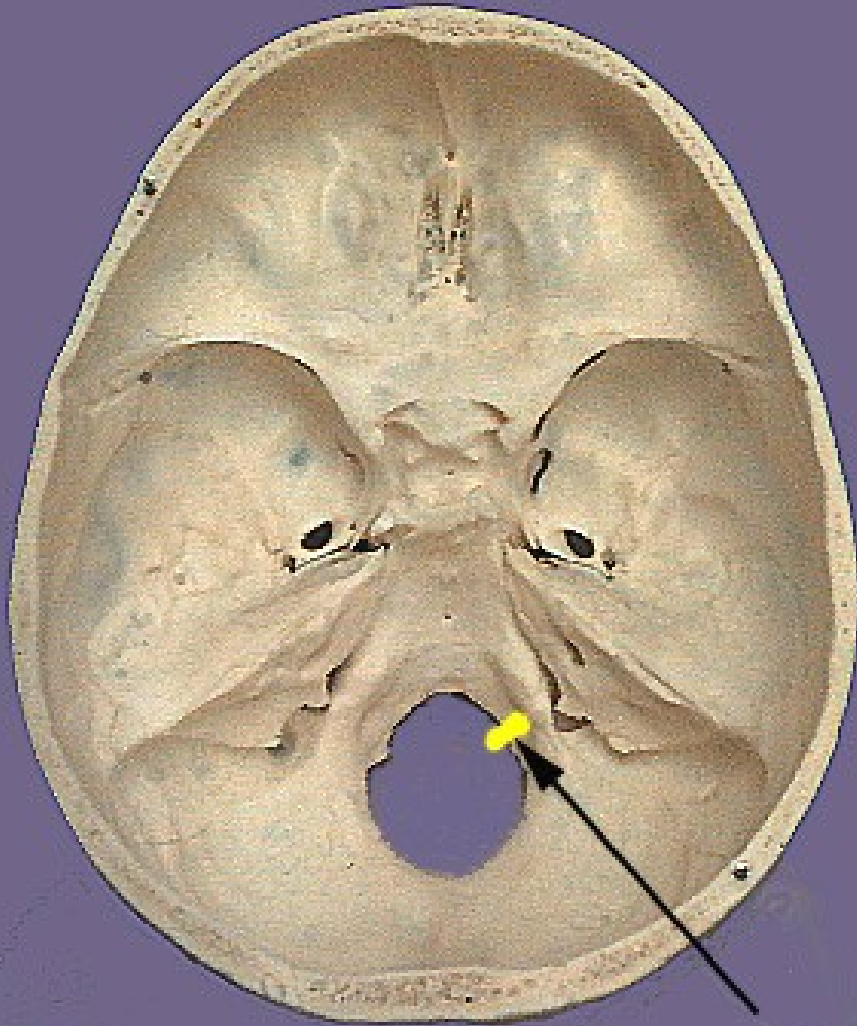

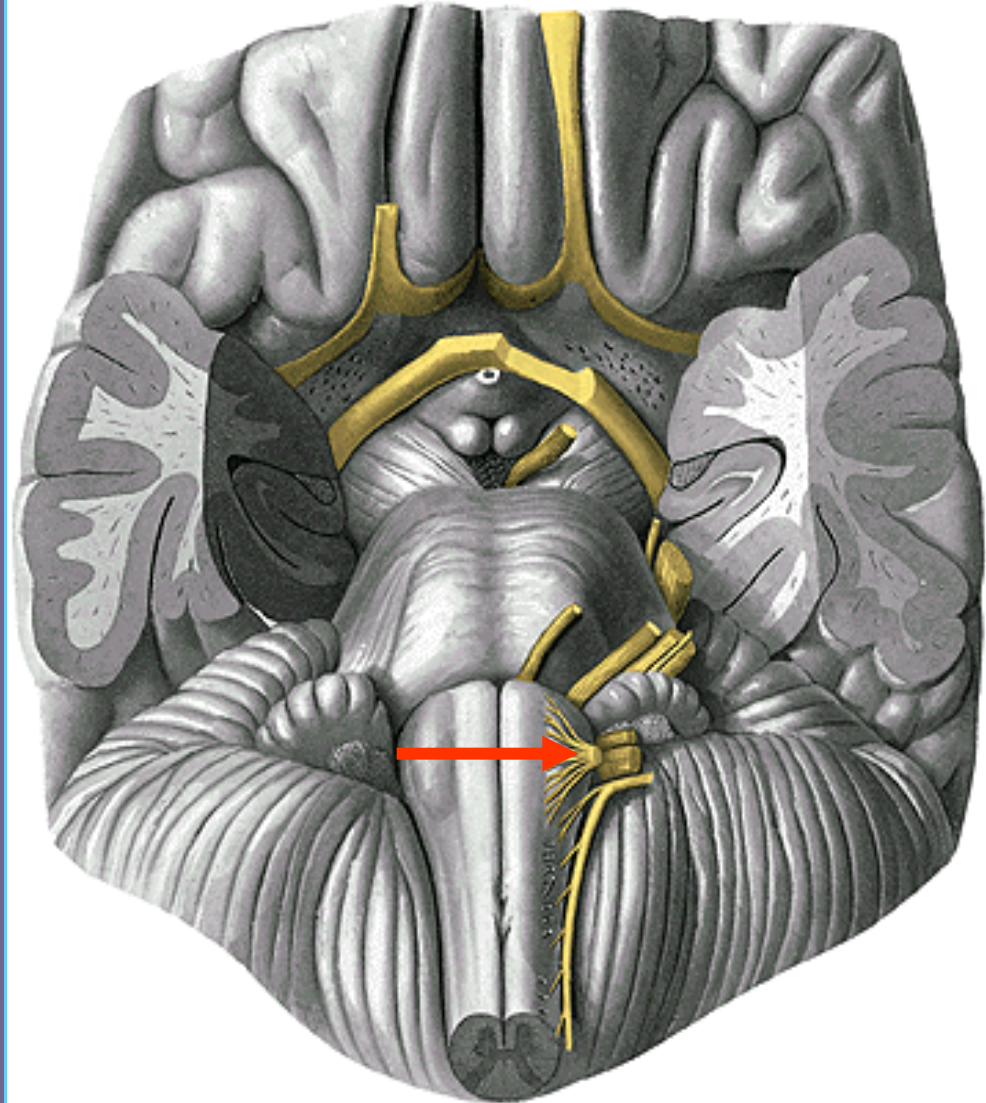

n. XII.

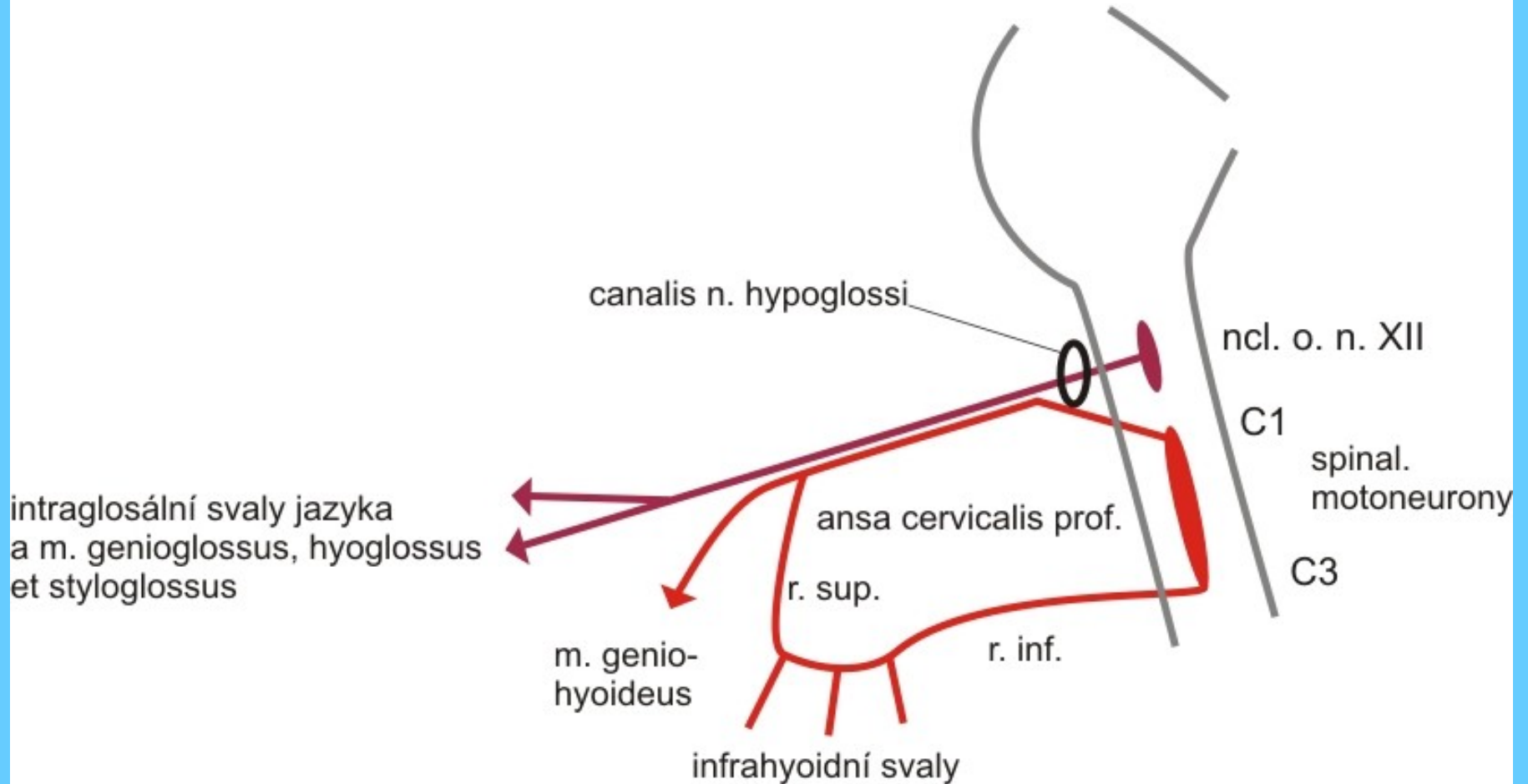

CN XII

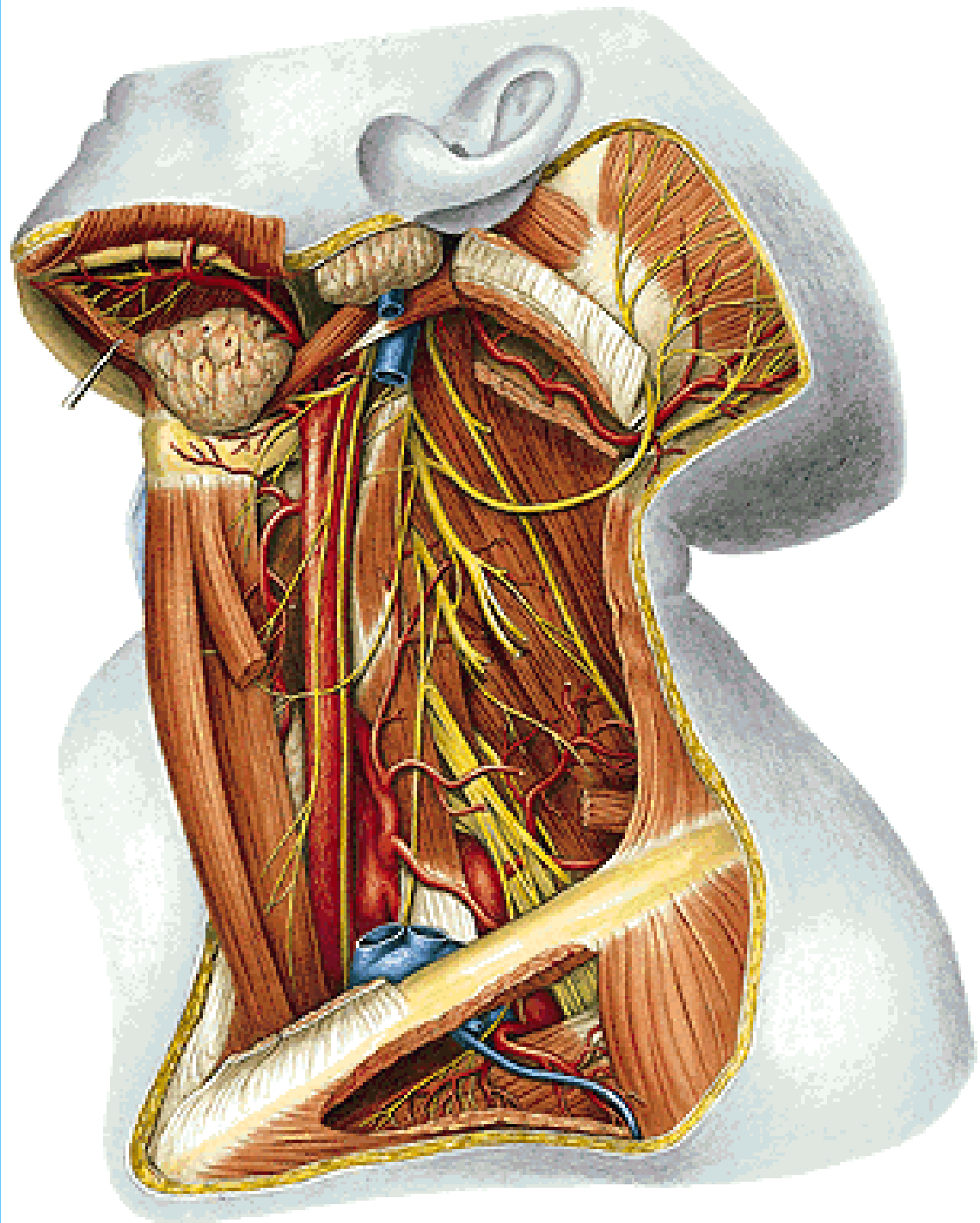

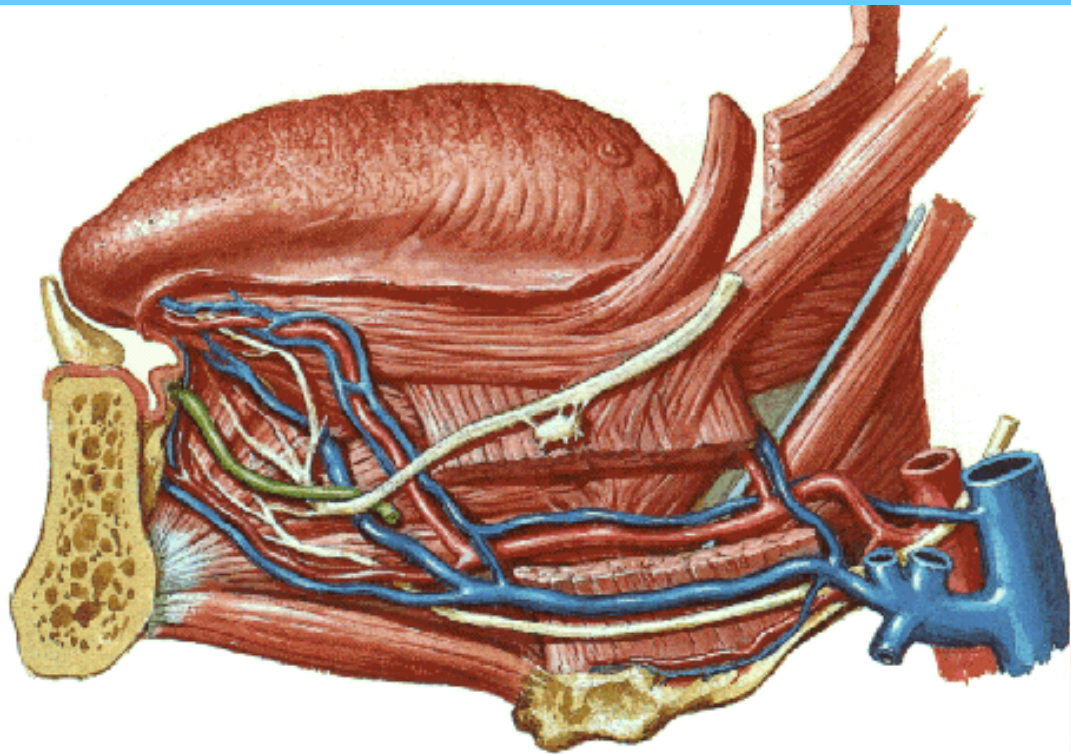

CN XII

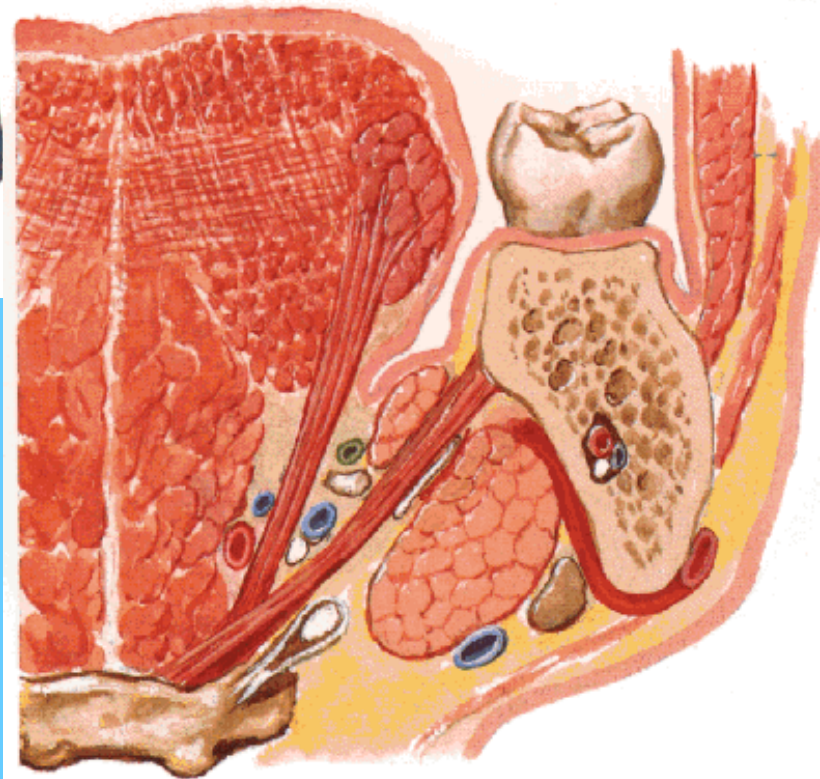

Sectioned behind 1st molar tooth



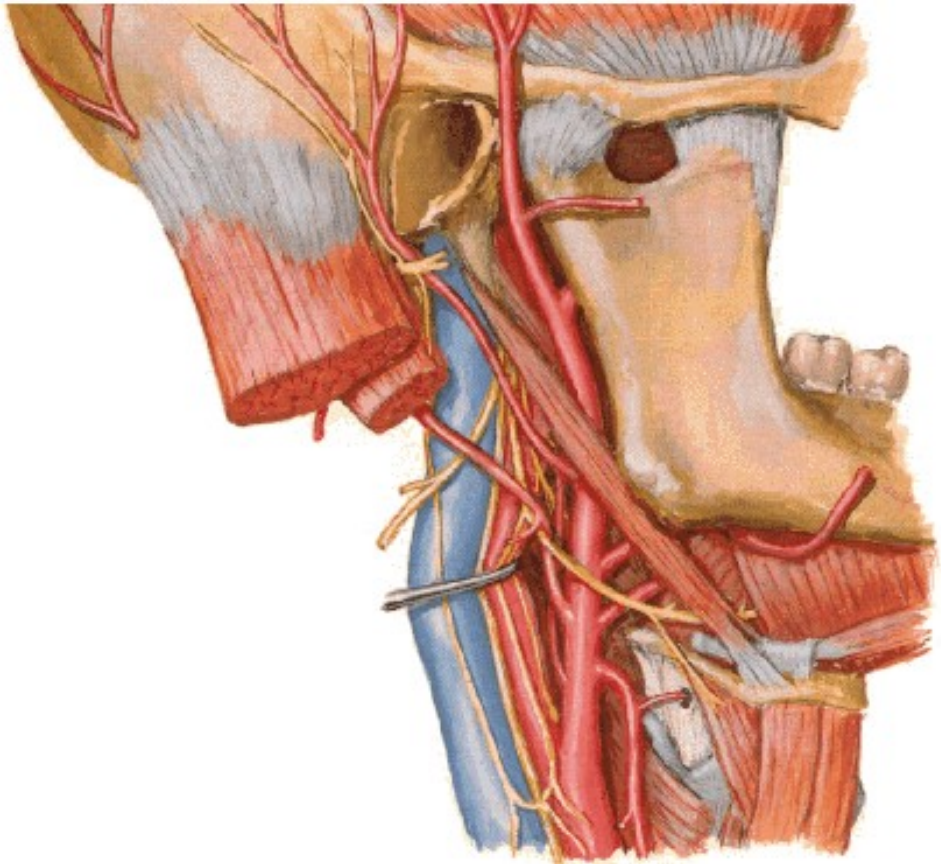

CN XII



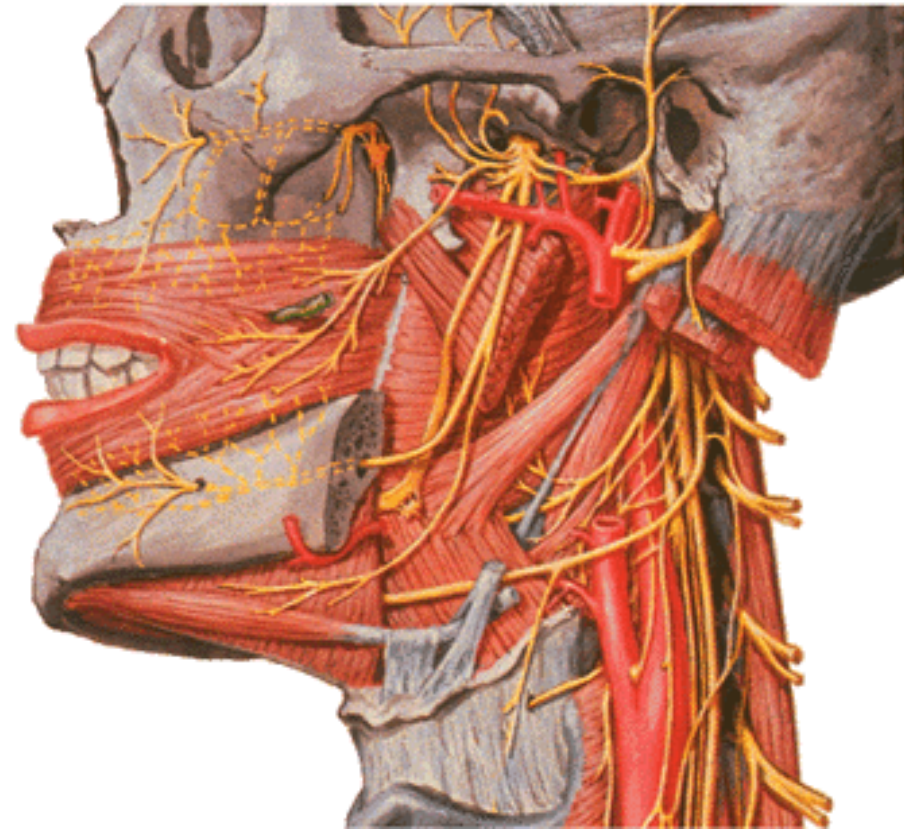

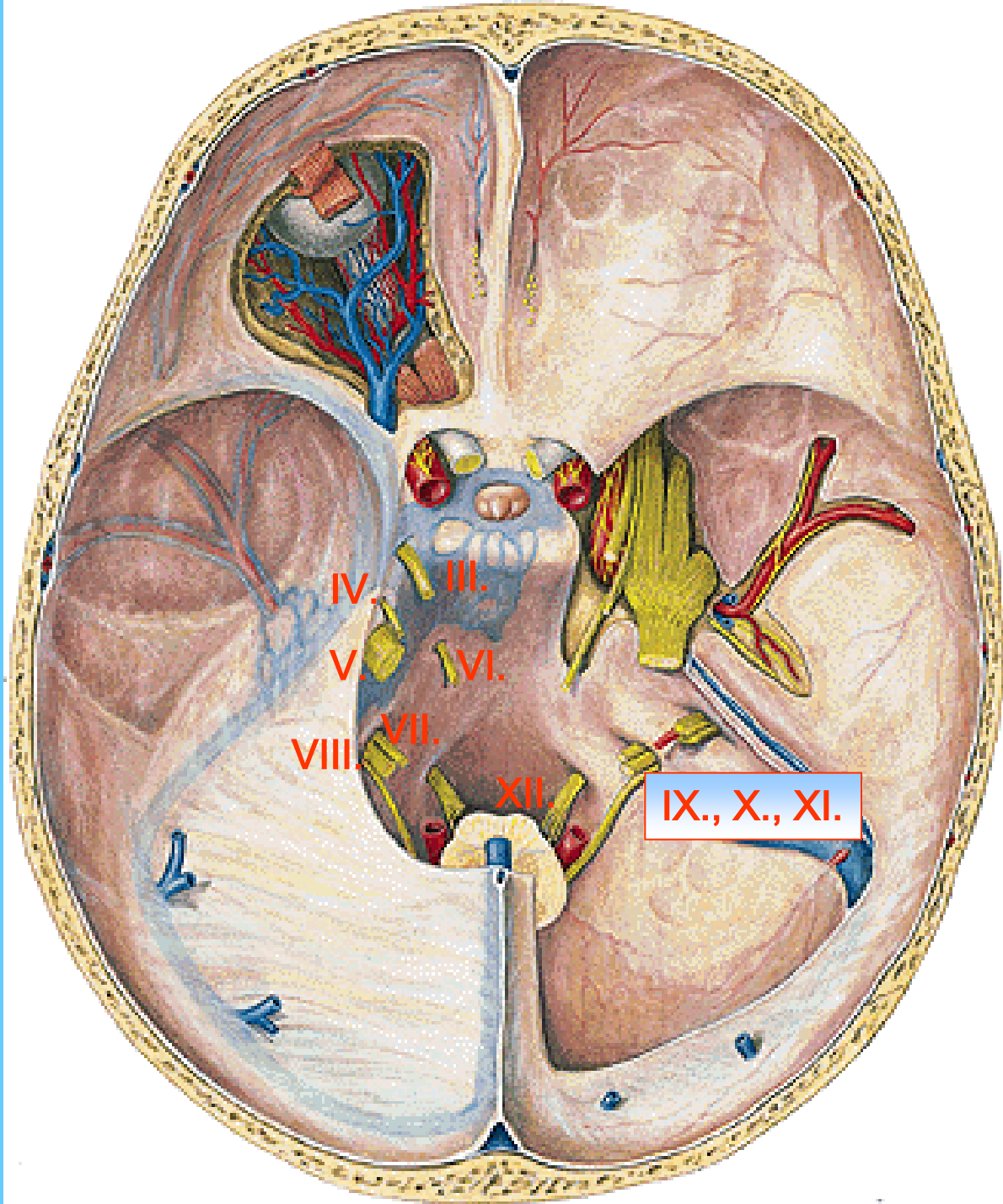

PARASYMPATHETIC GANGLIA

GANGLION CILIARE



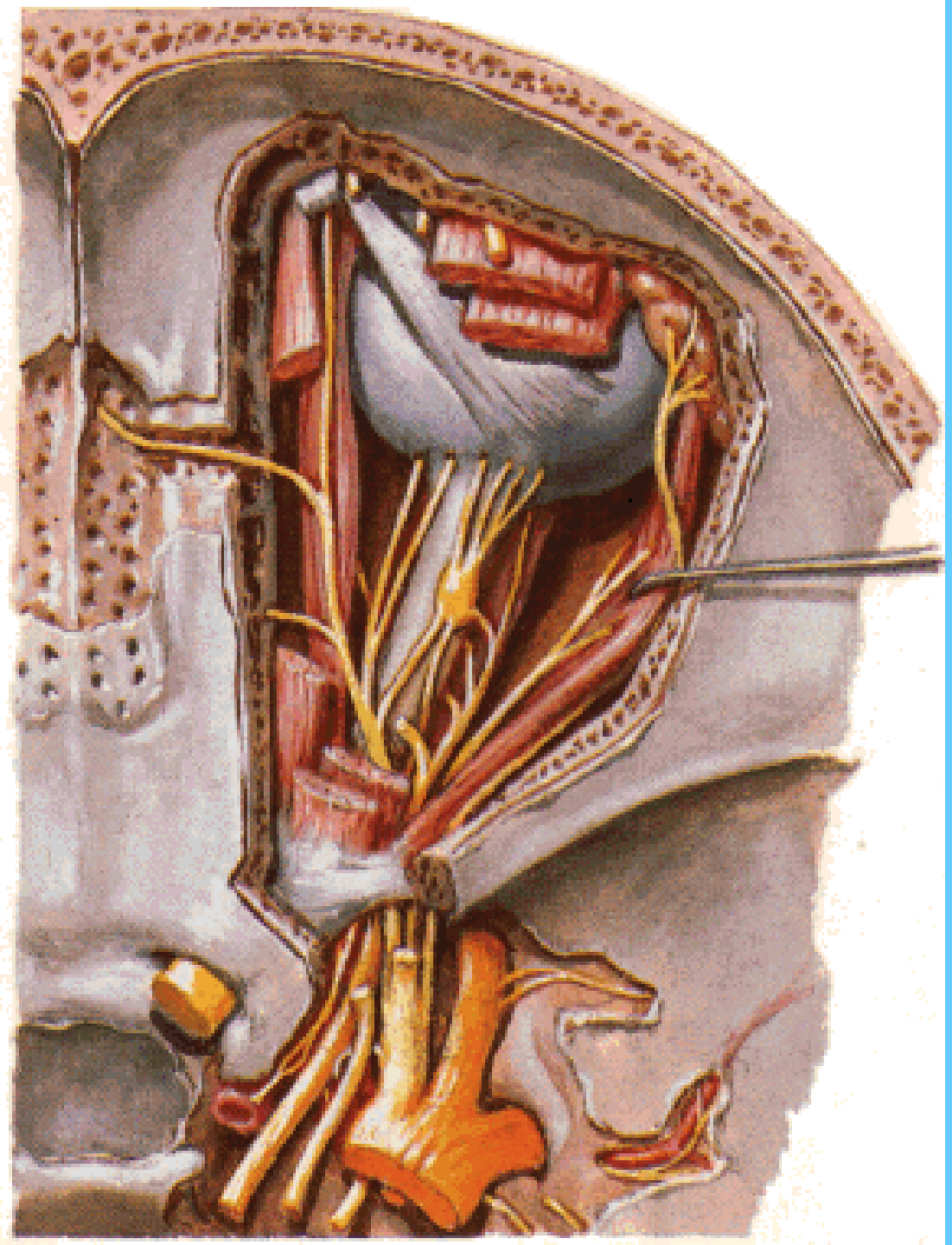

Ggl. ciliare



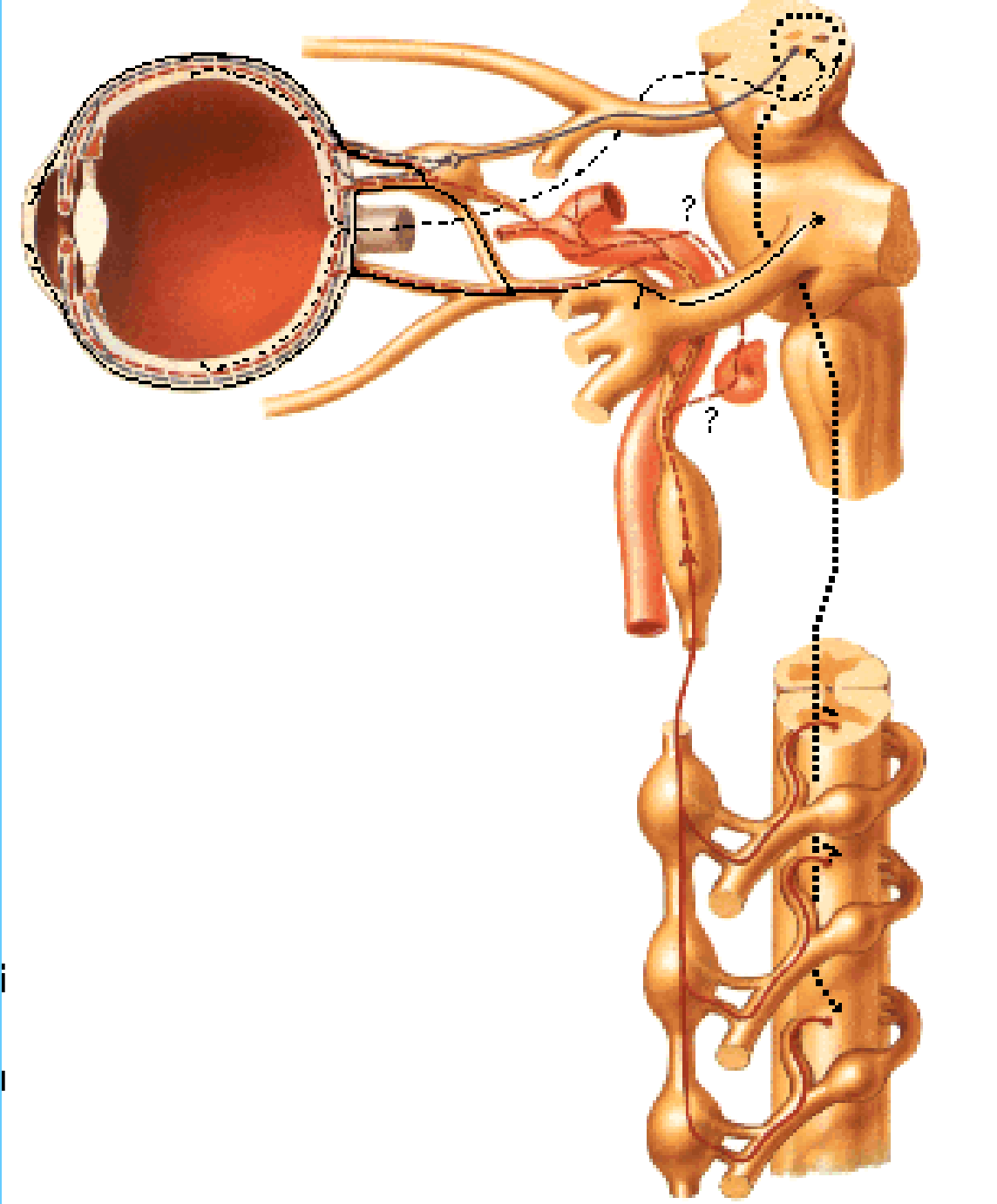

Parasympathetic fibres

M. sphincter pupillae

Miosis



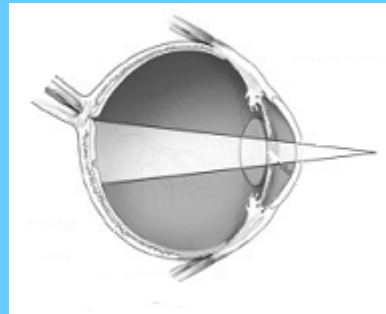

Sympathetic fibres

M. dilatator pupillae

Mydriasis

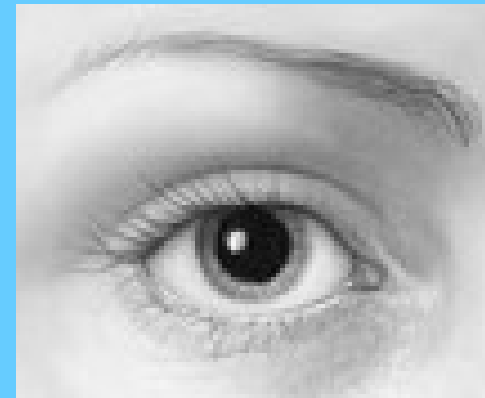

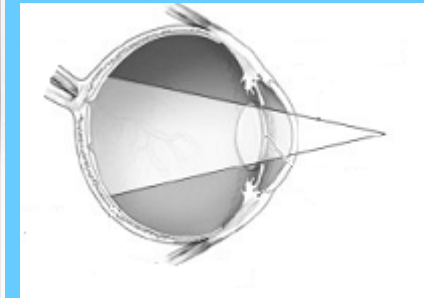

M. ciliaris

Akomodation



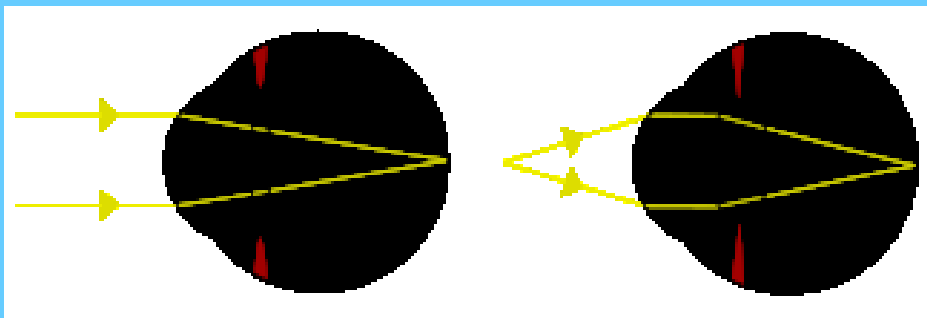

GANGLION PTERYGOPALATINUM



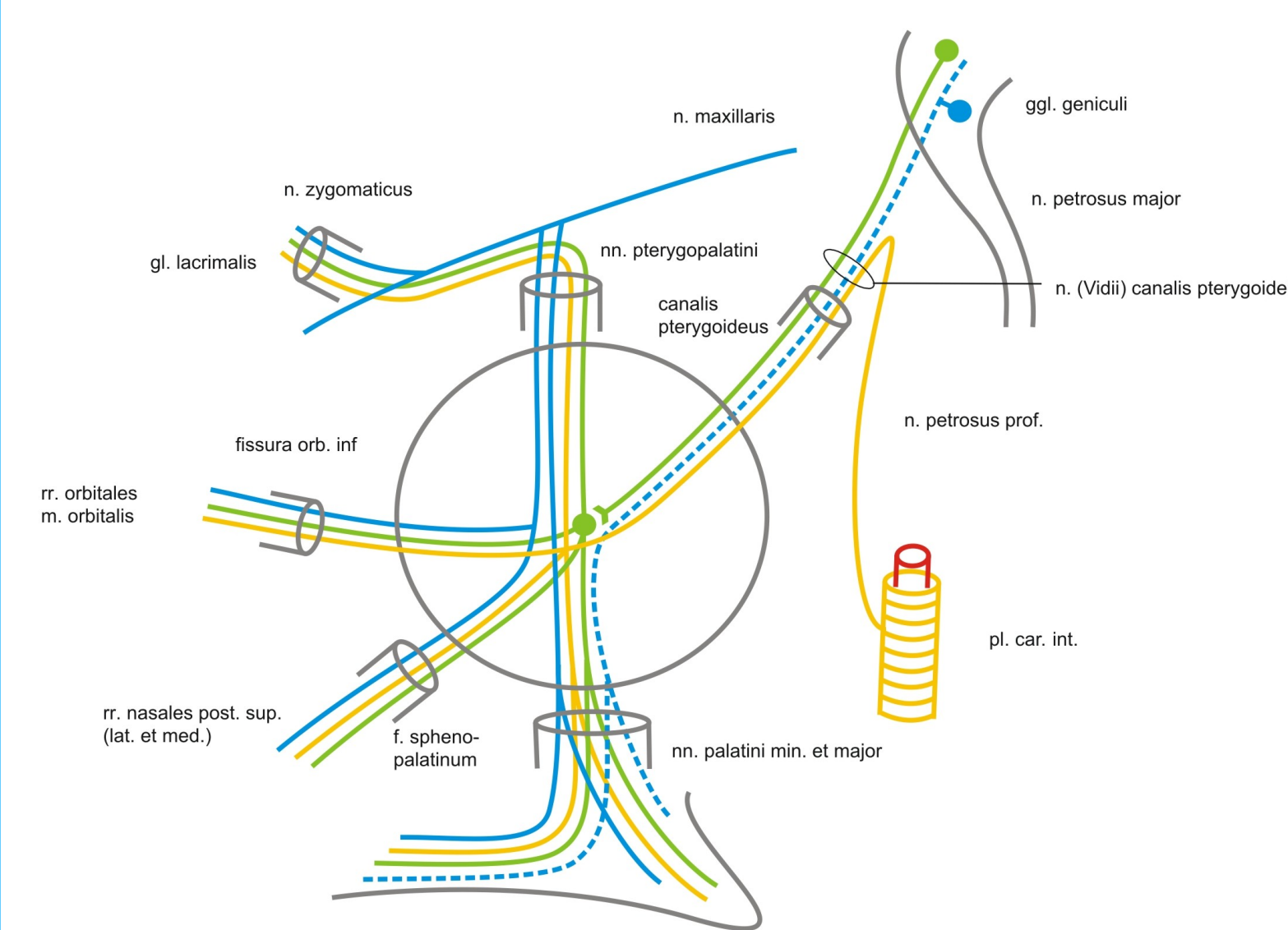

N. canalis pterygoidei



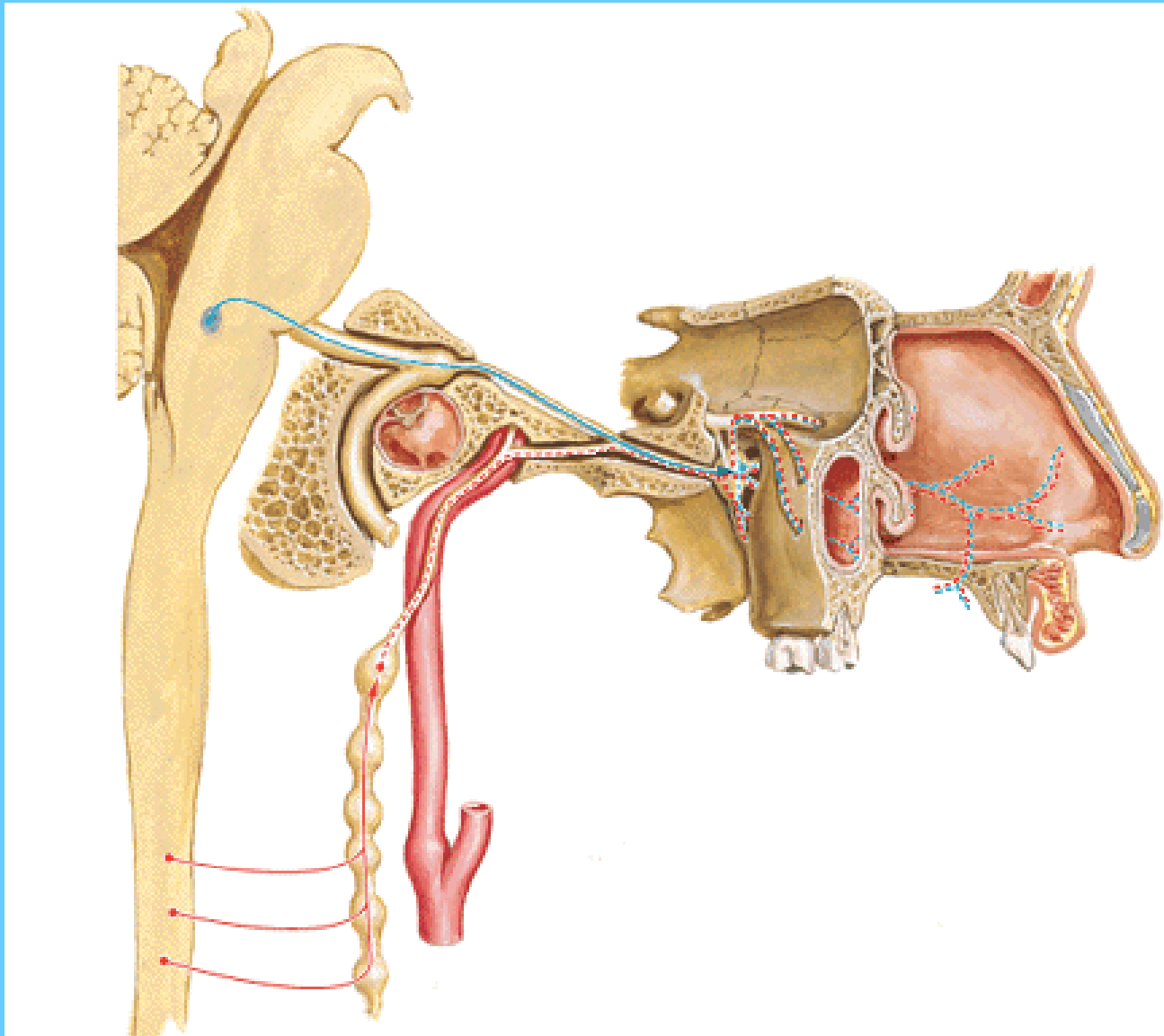

N. petrosus major



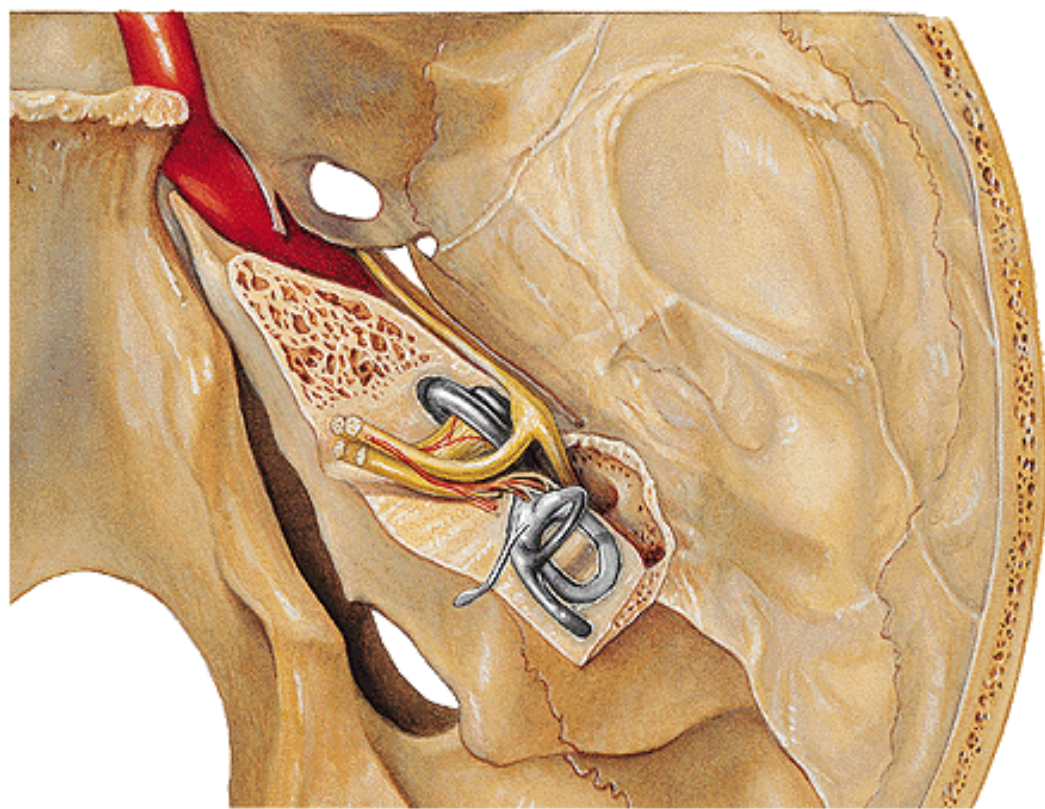

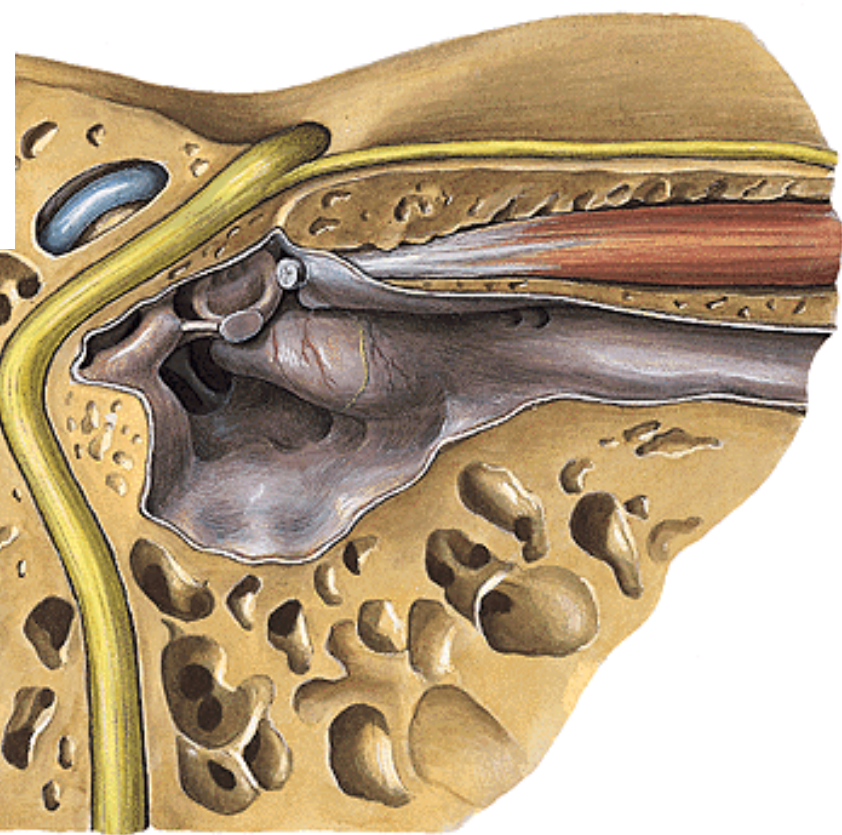

R. communicans cum nervo zygomatico



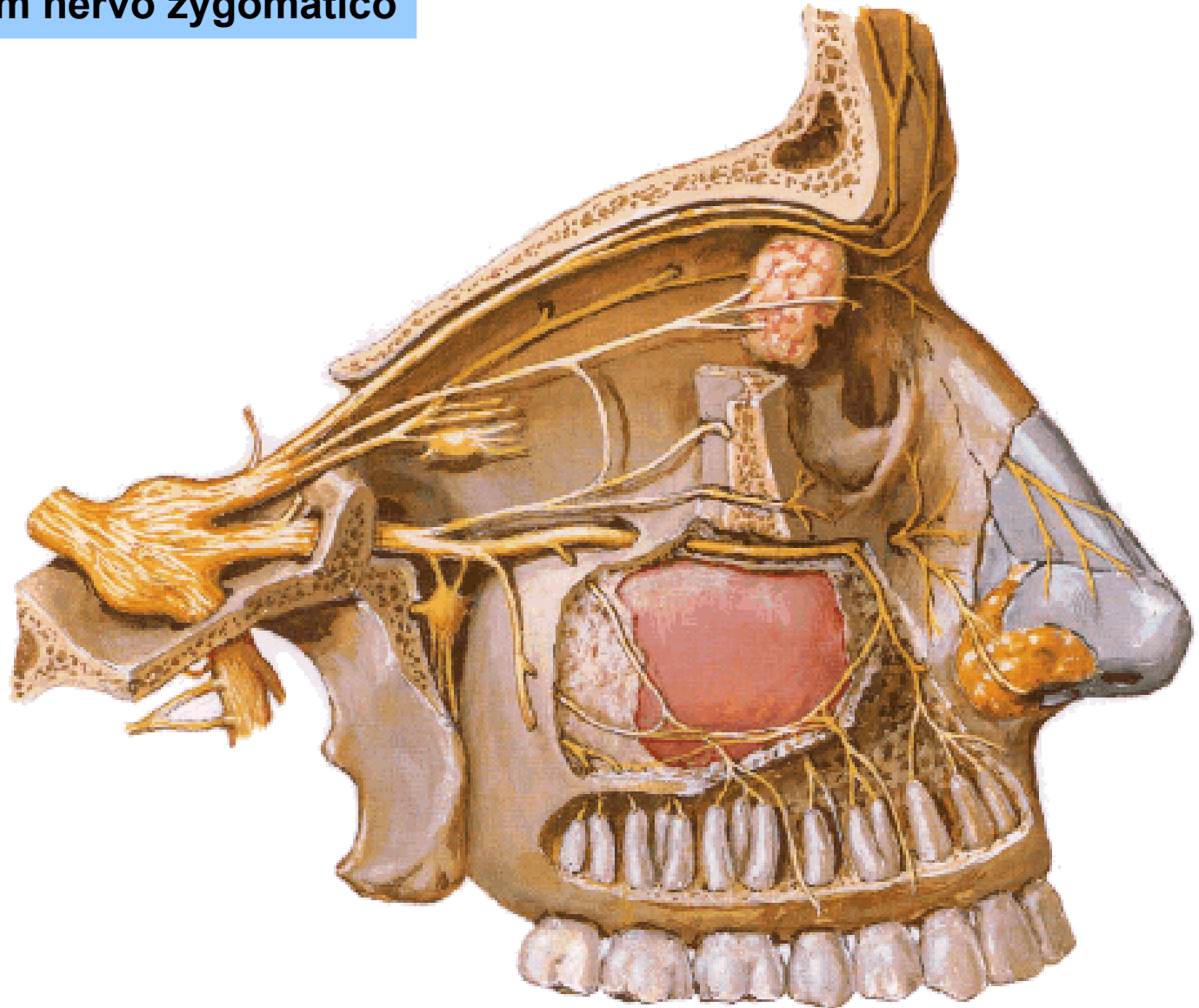

Rr. nasales posteriores mediales et laterales



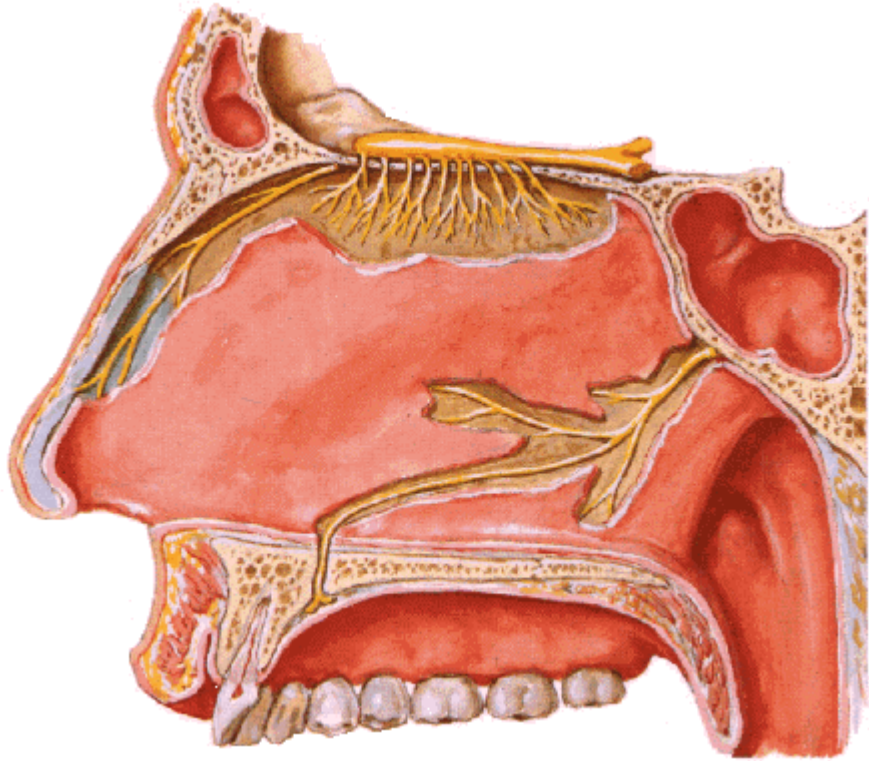

N. nasopalatinus



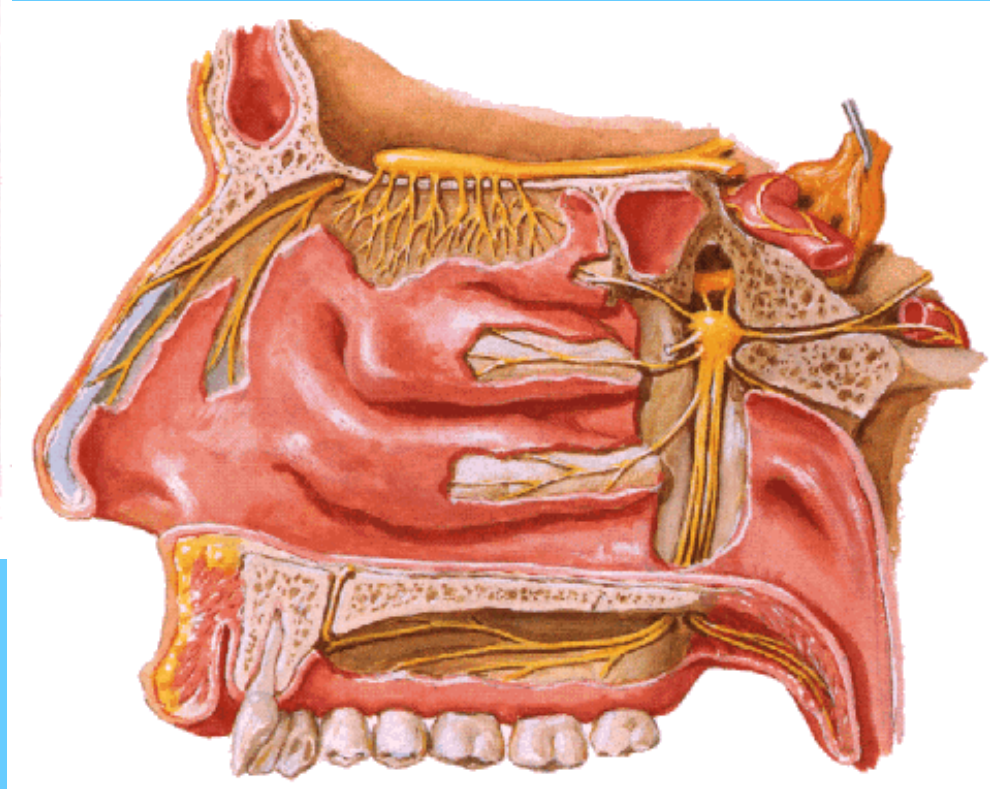

N. palatinus major
Nn. palatini minores



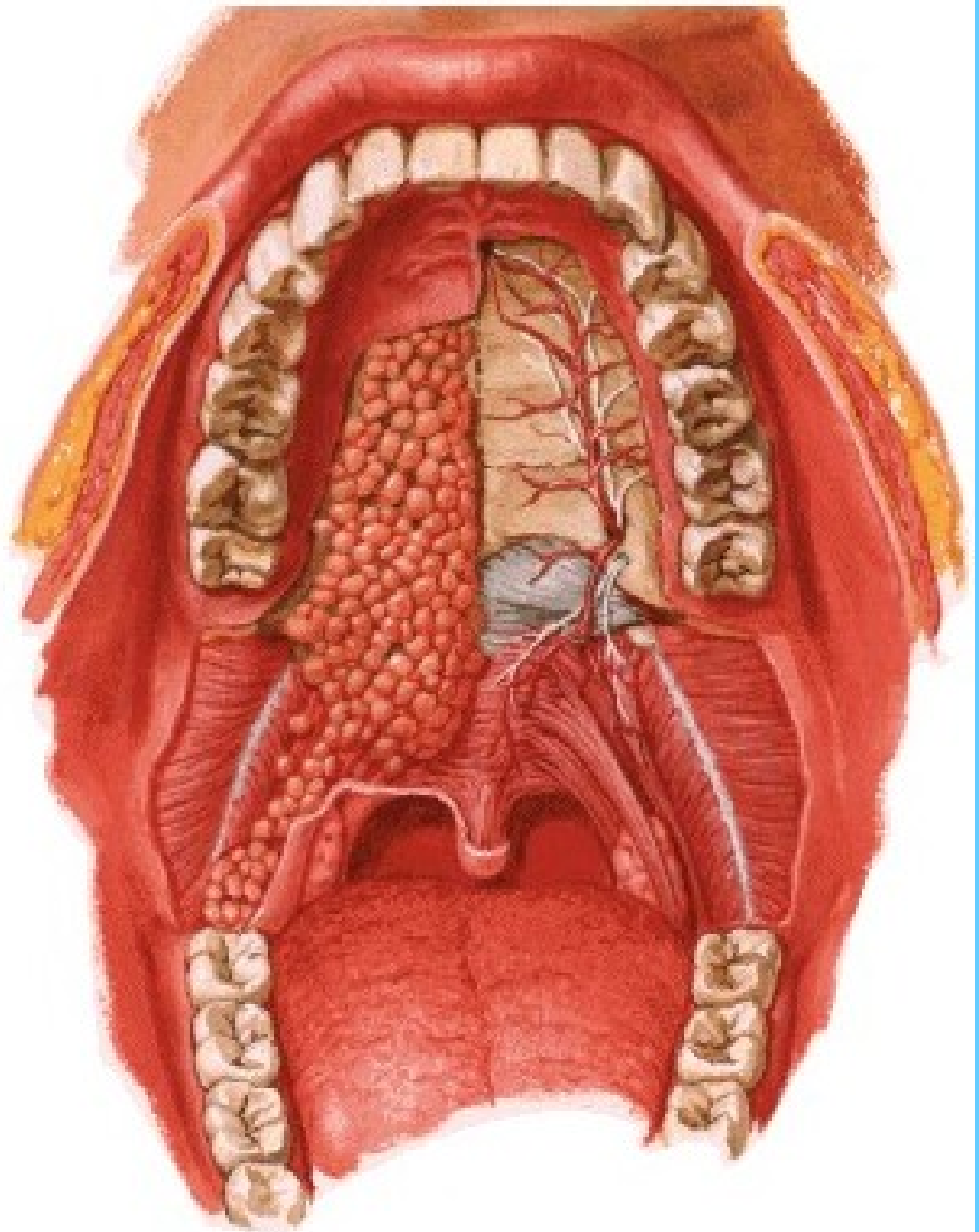

GANGLION OTICUM ET SUBMANDIBULARE

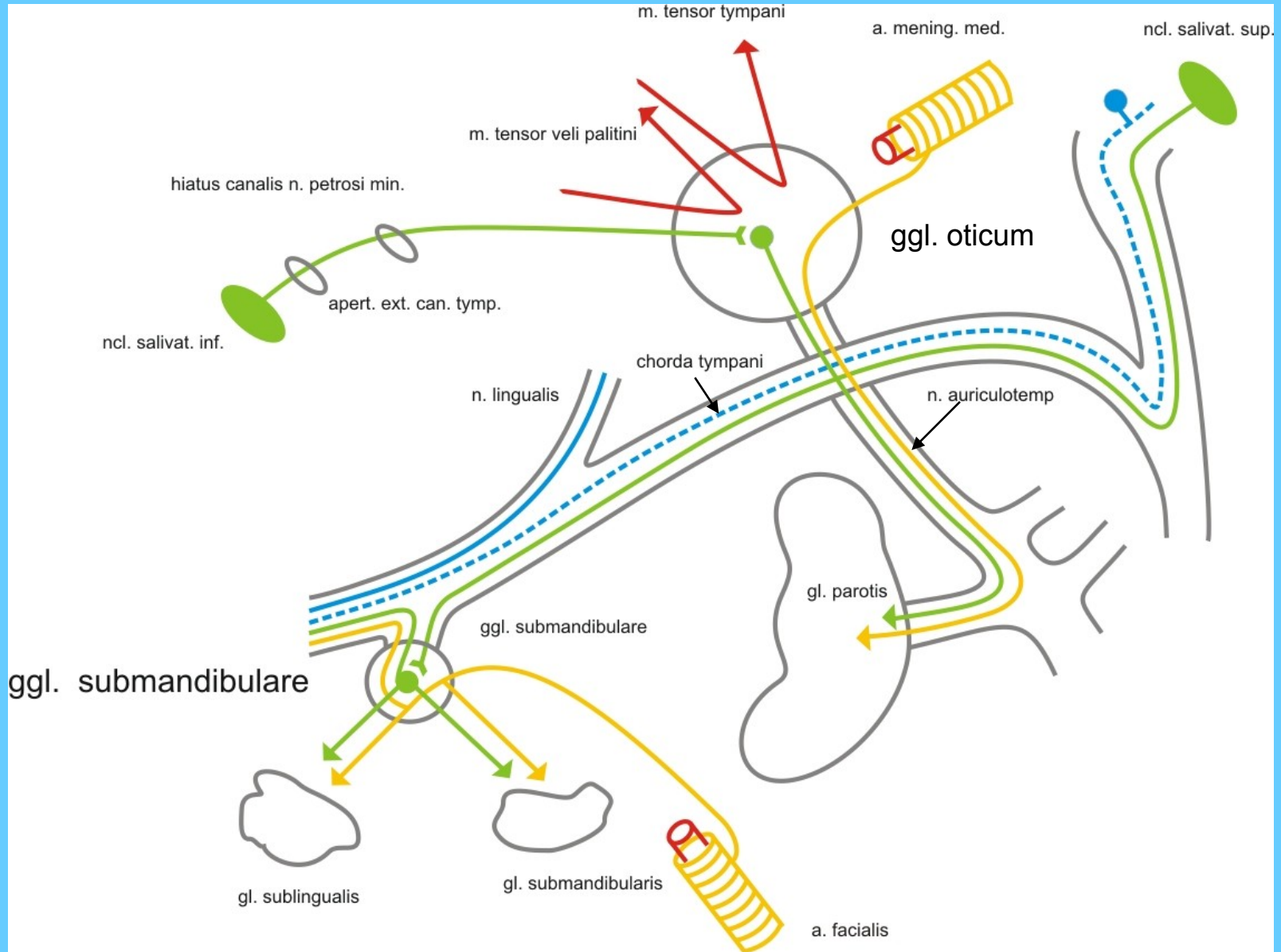

Ggl. submandibulare



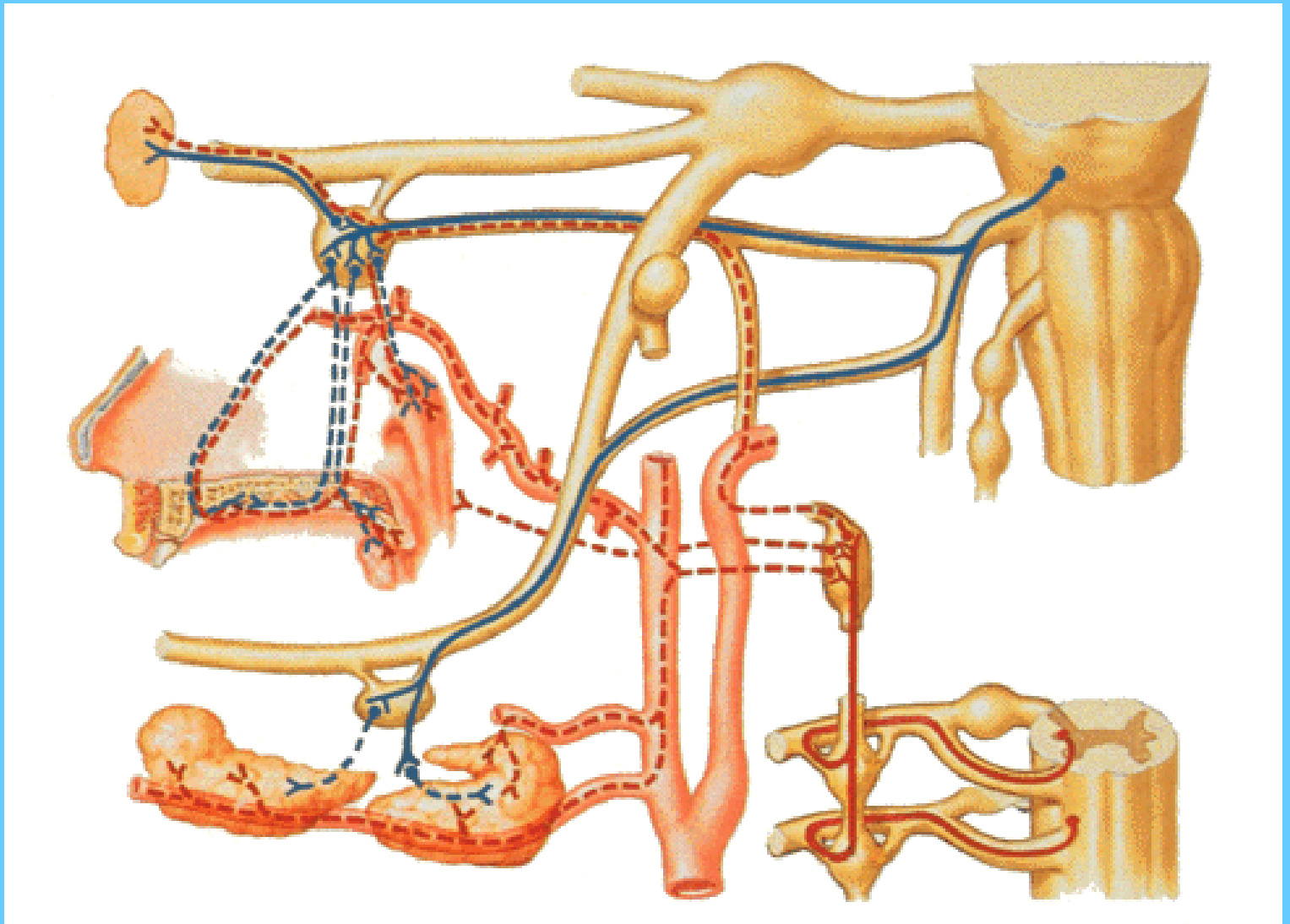

Ggl. oticum







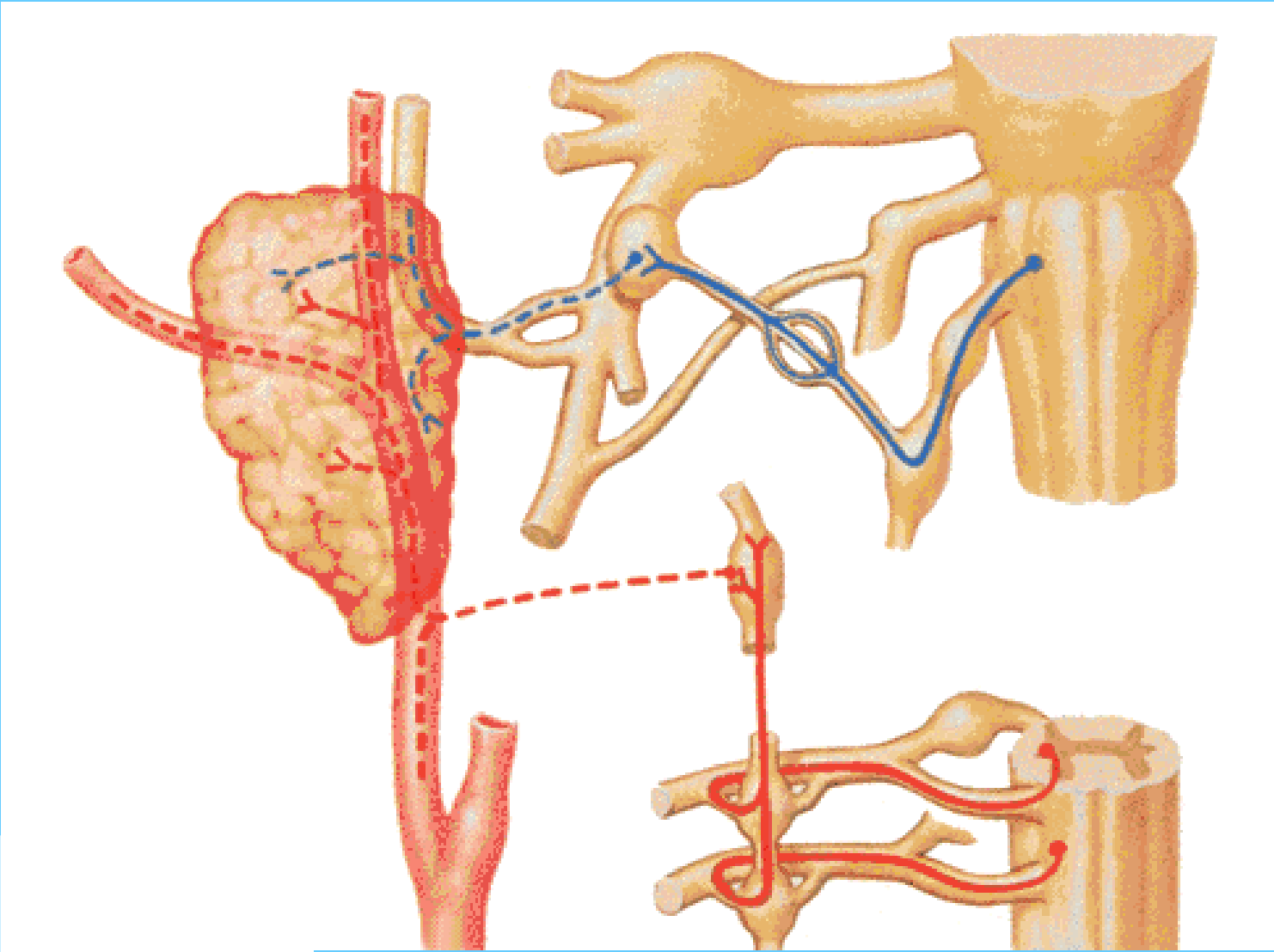

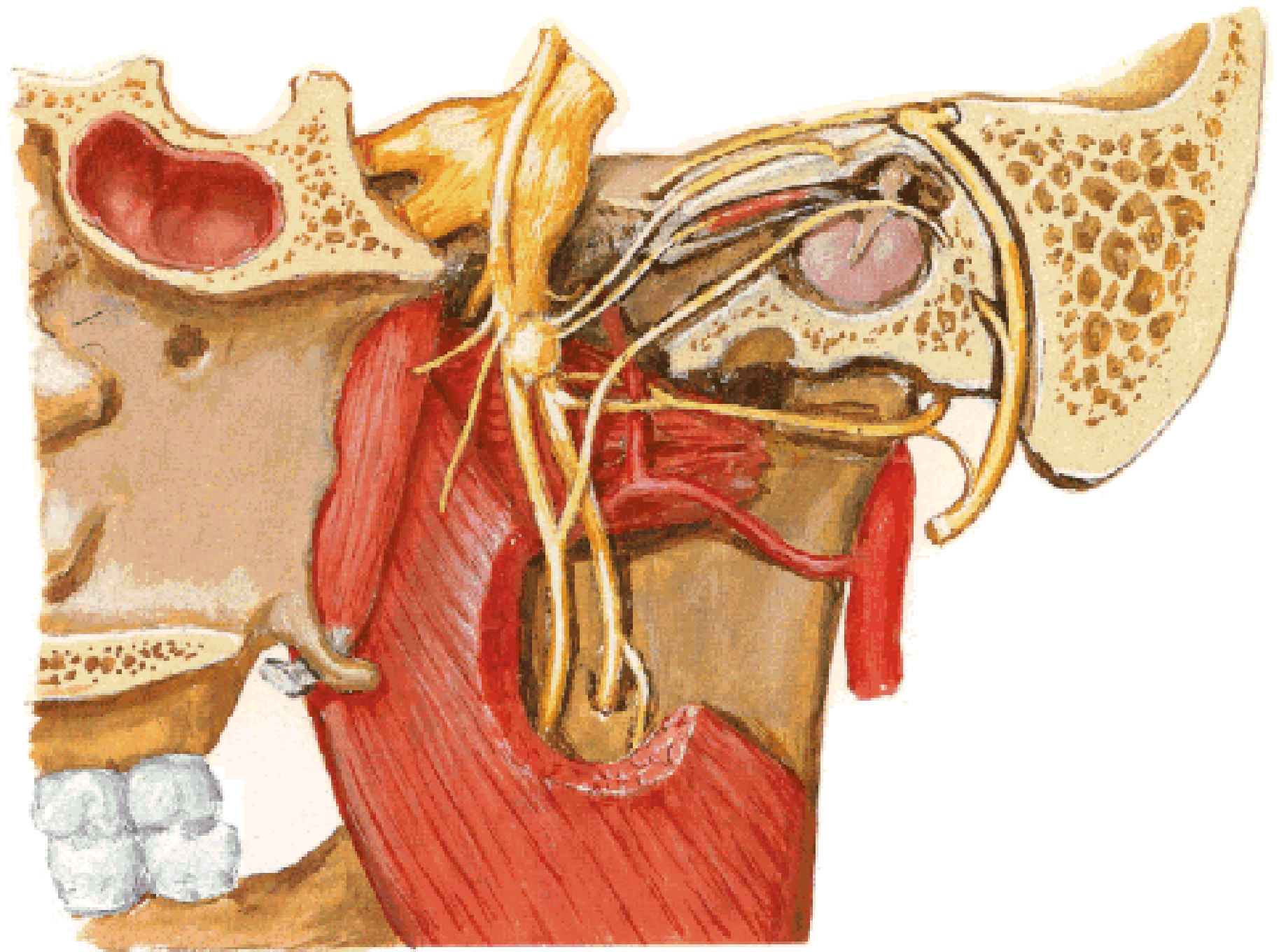

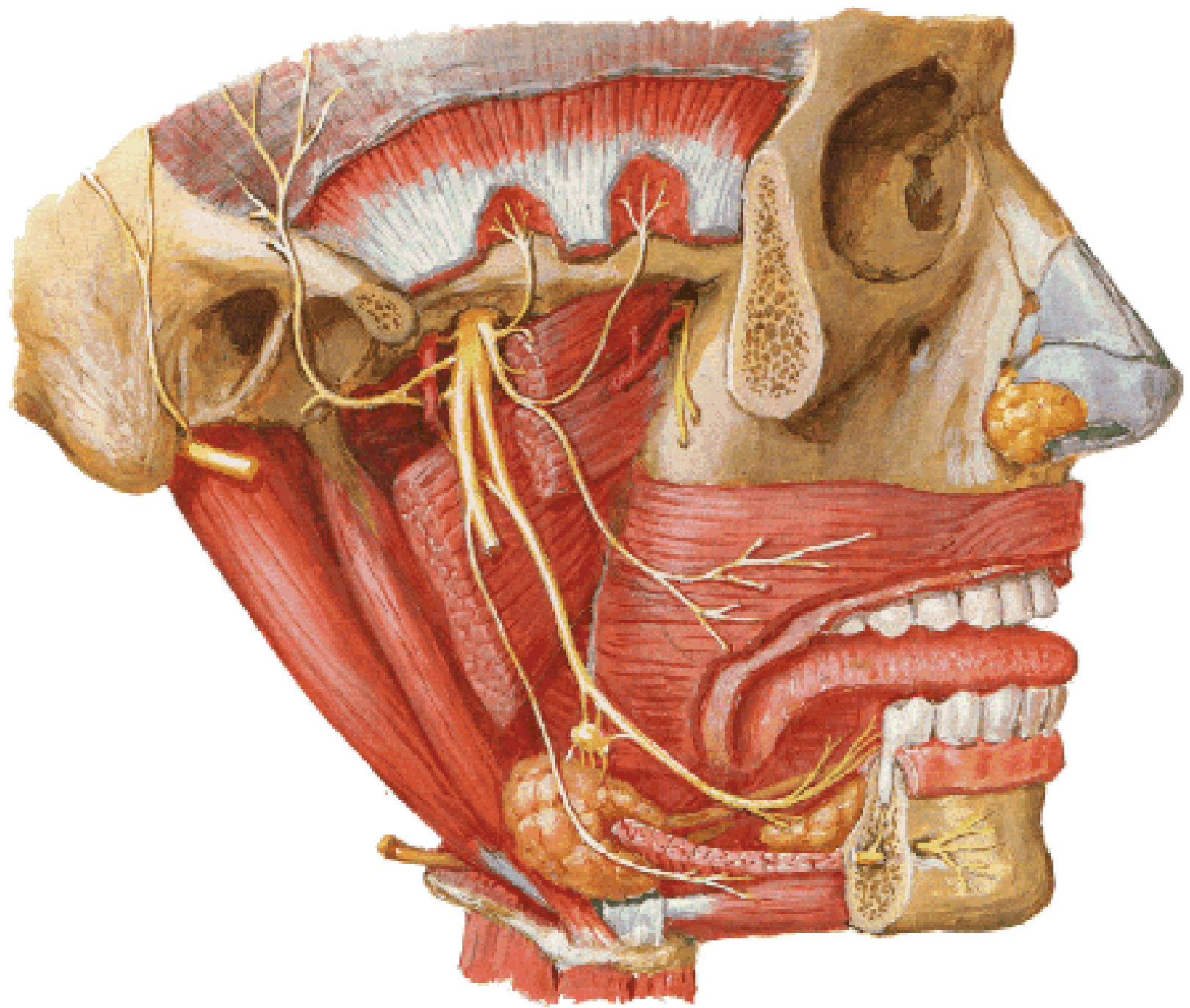

- Illustrations were copied from:
- **Atlas der Anatomie des Menschen/
Sobotta. Putz,R., und Pabst,R. 20.
Auflage. München: Urban &
Schwarzenberg, 1993**
- **Netter: Interactive Atlas of Human
Anatomy. Windows Version 2.0**