CRANIAL NERVES I

CN I – NN. OLFACTORII
CN II – N. OPTICUS

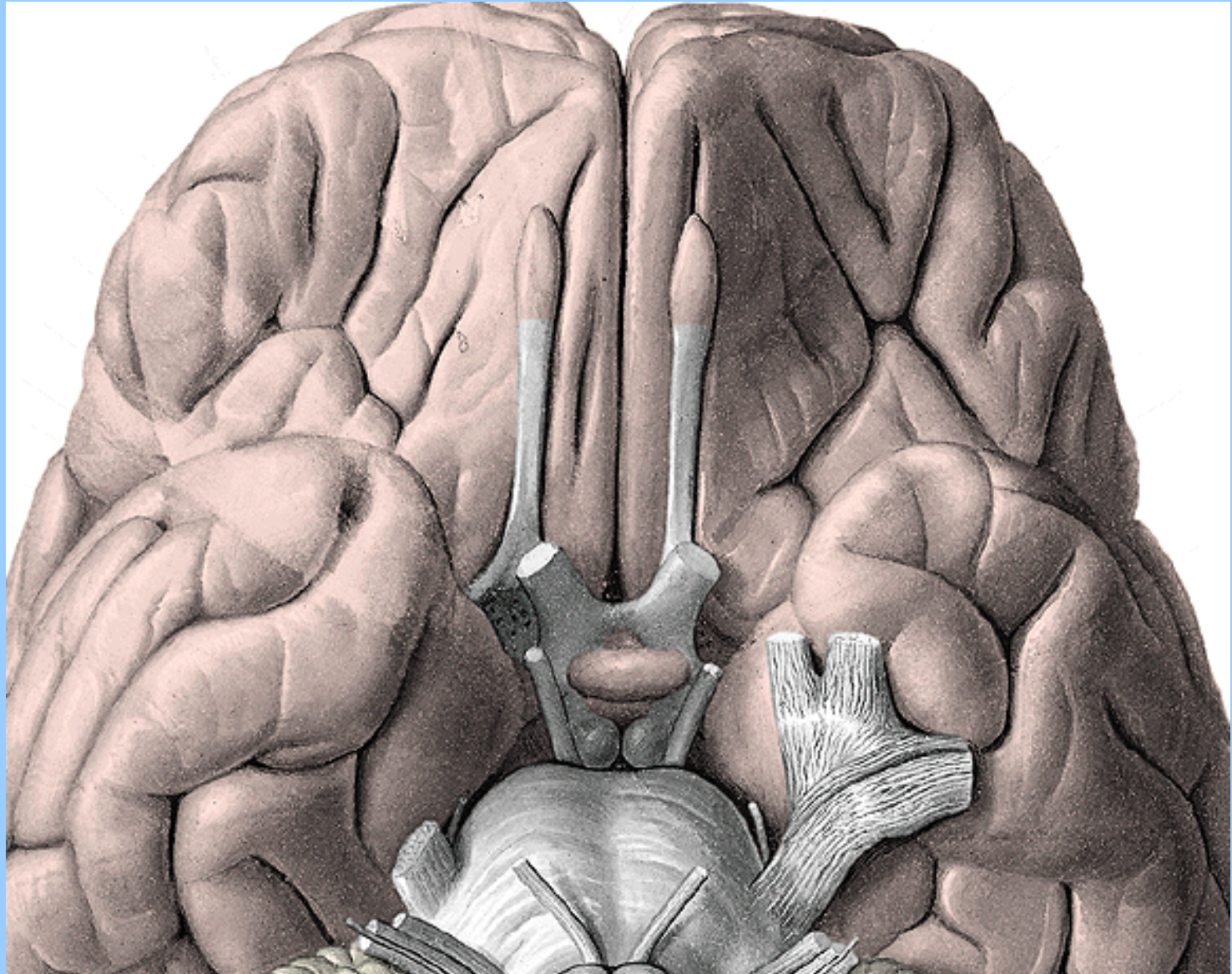

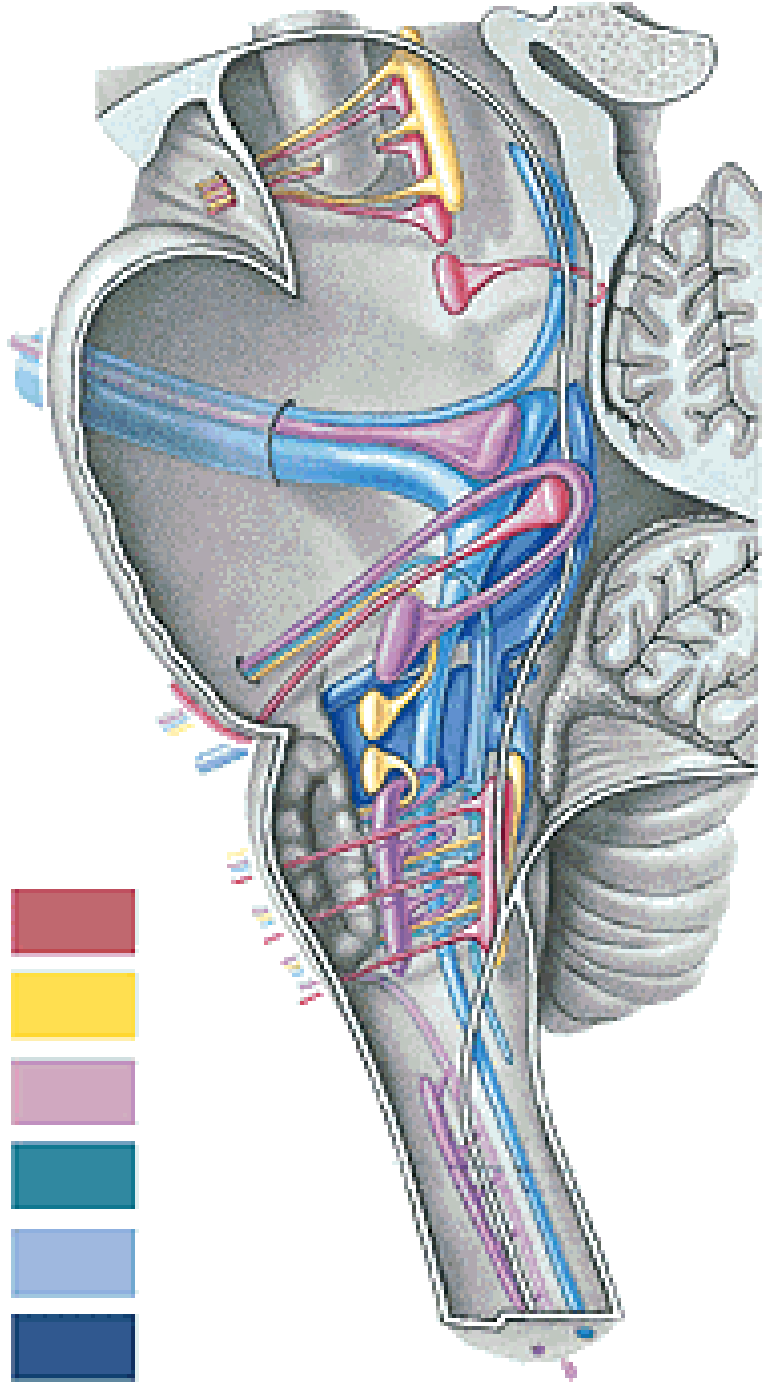

- SOMATOMOTOR
- VISCEROMOTOR
- BRANCHIOMOTOR
- SOMATOSENSORY
- VISCEROSENSORY
- SPECIAL SENSORY

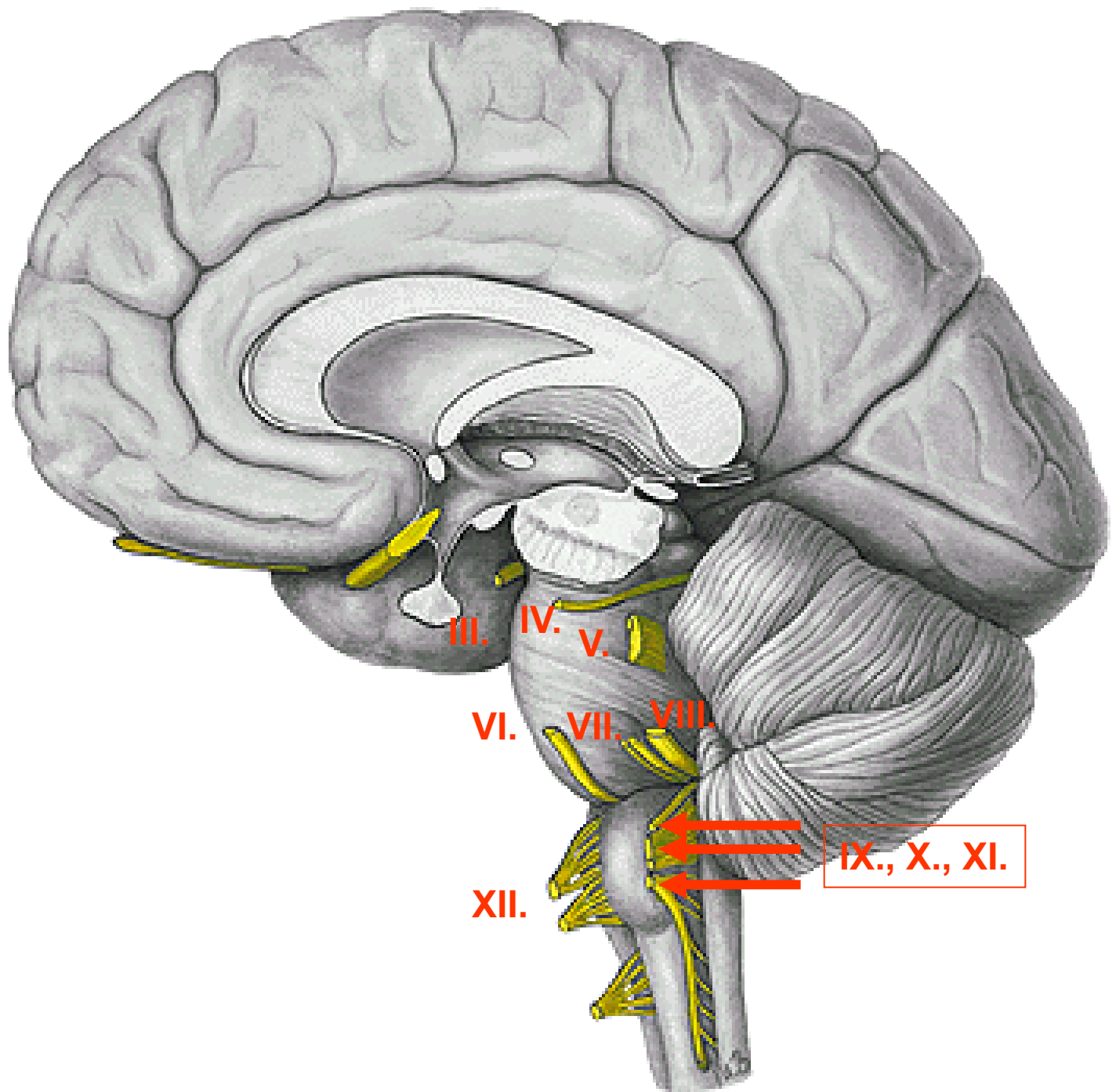

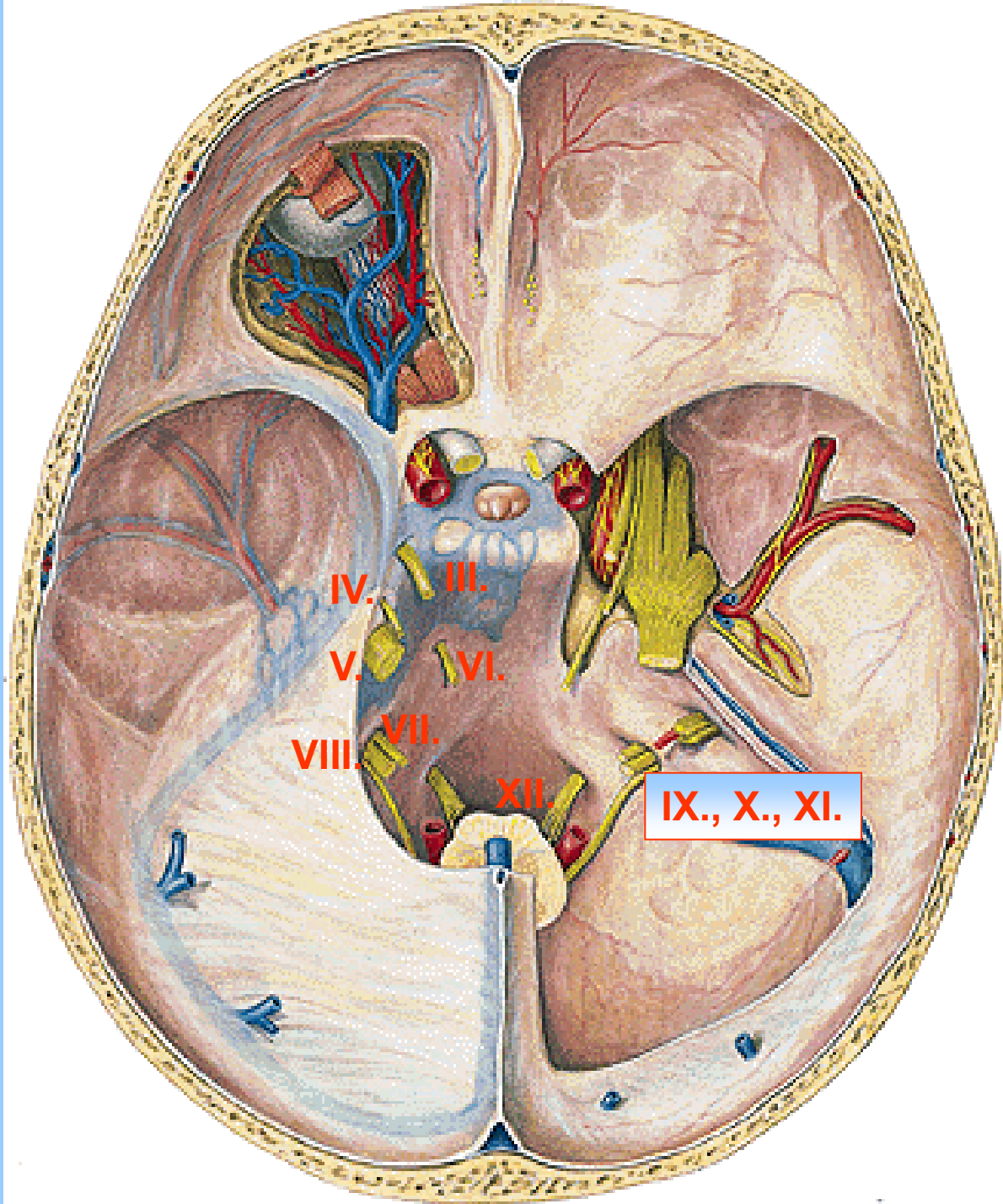

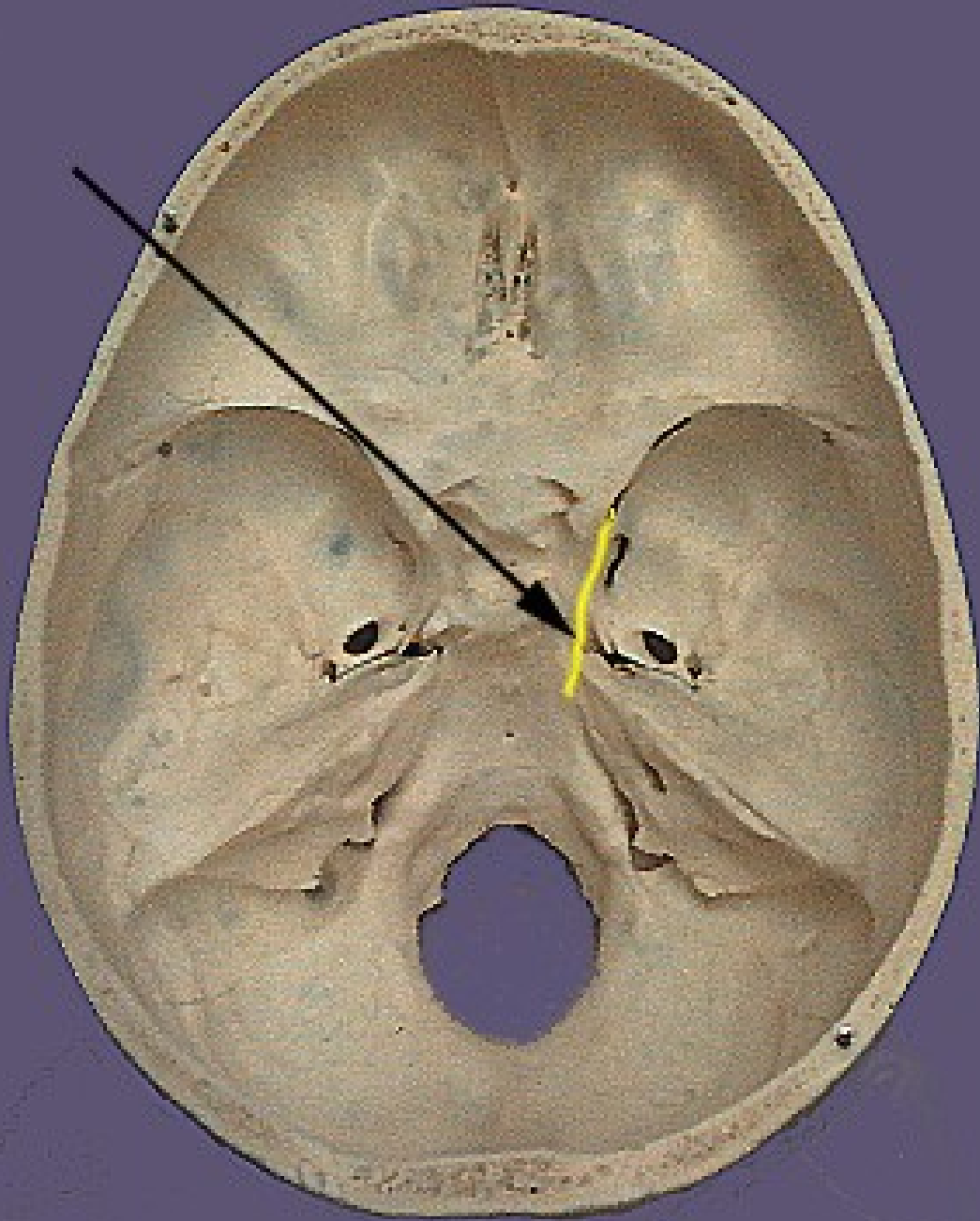

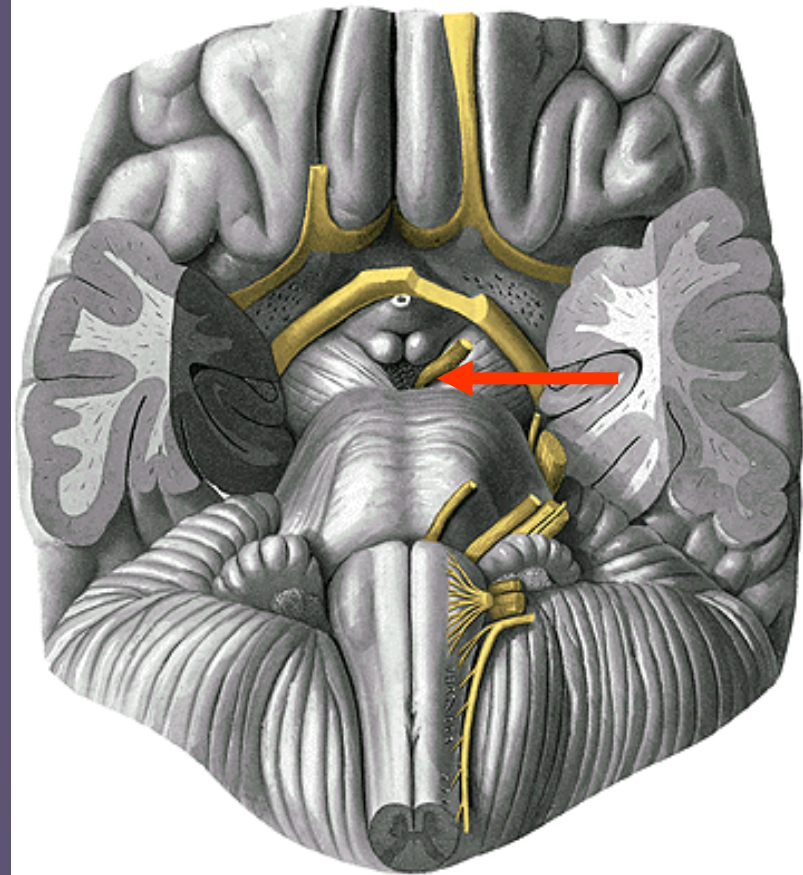

n.III.



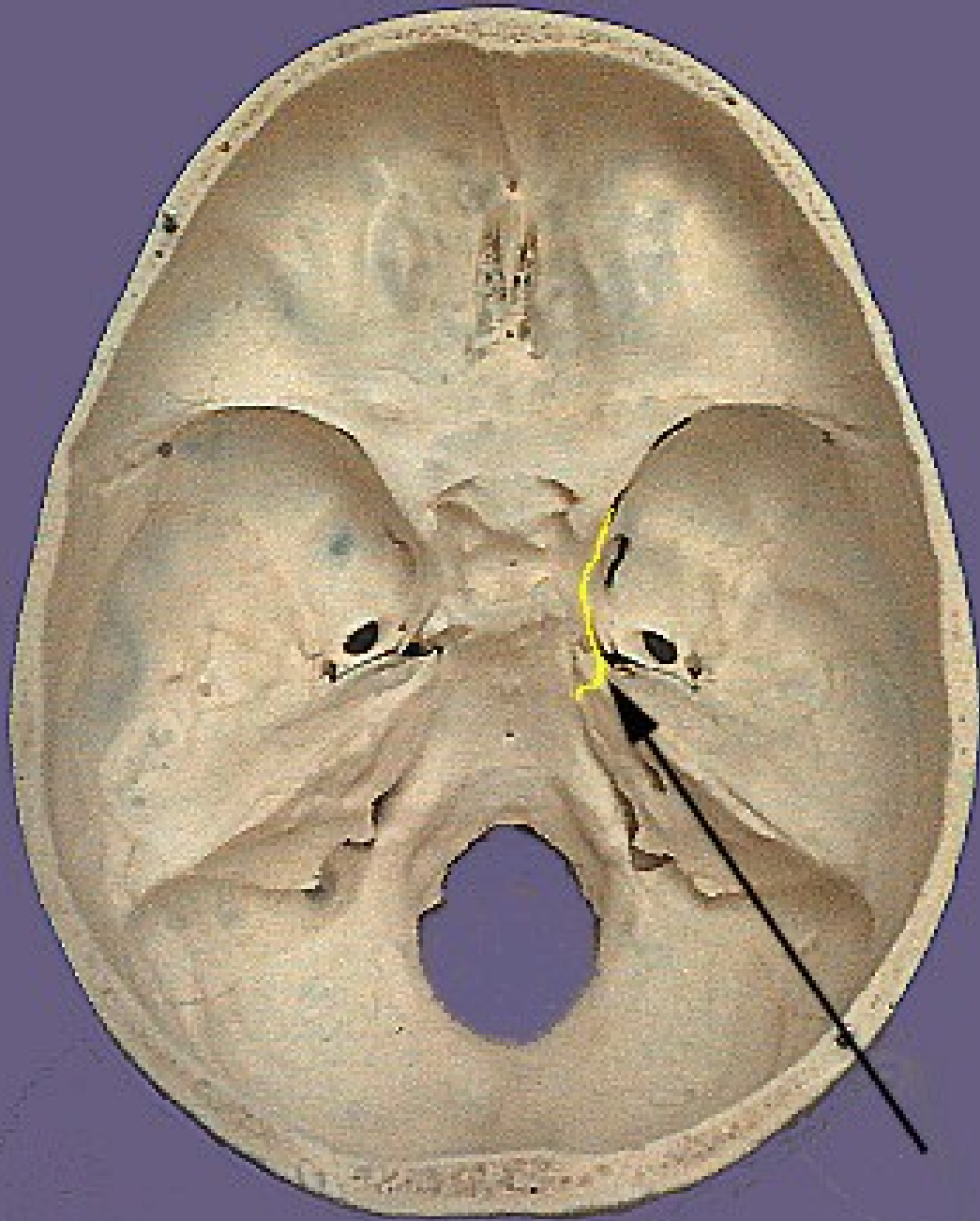

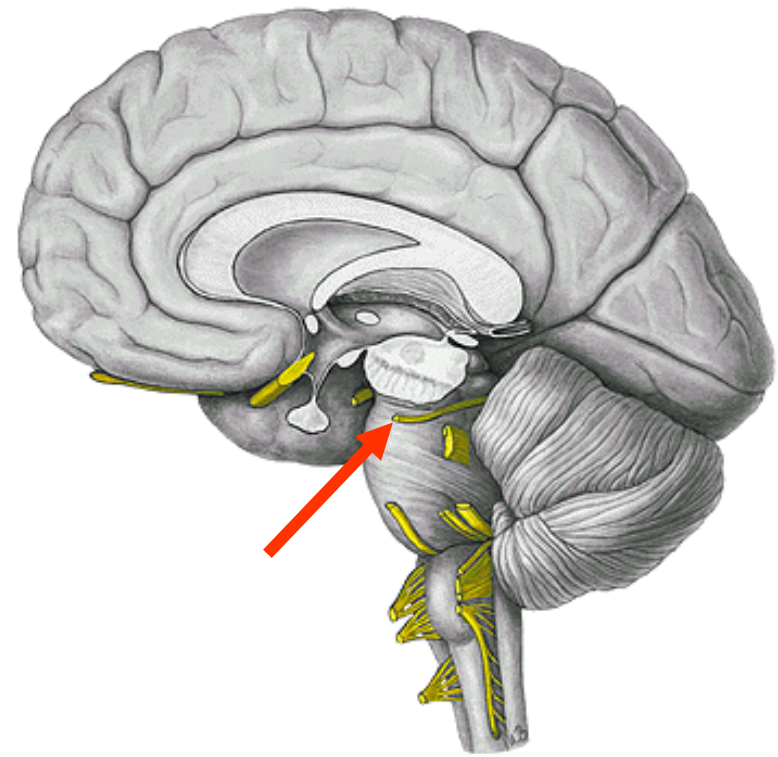

n.IV.

n.VI.

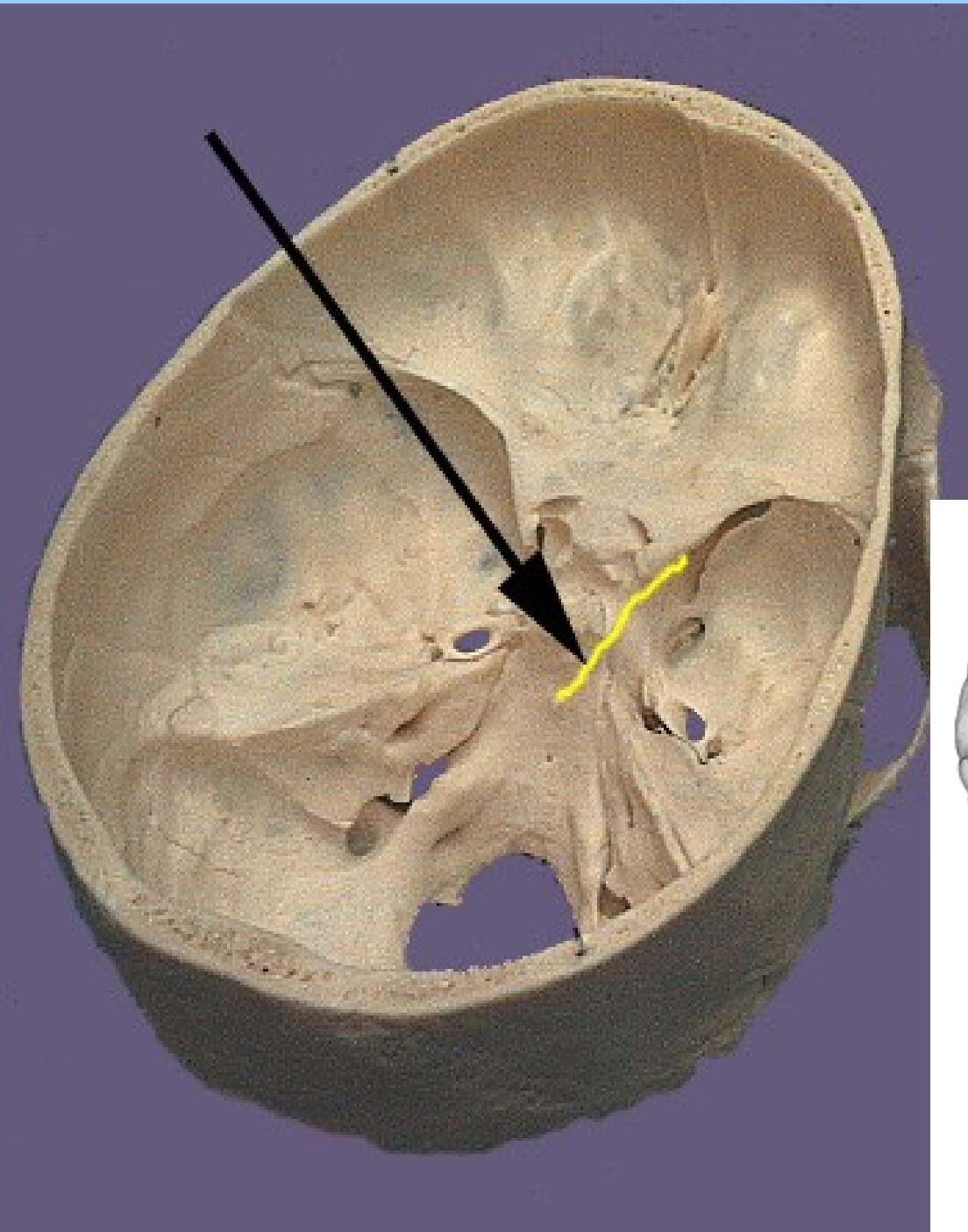

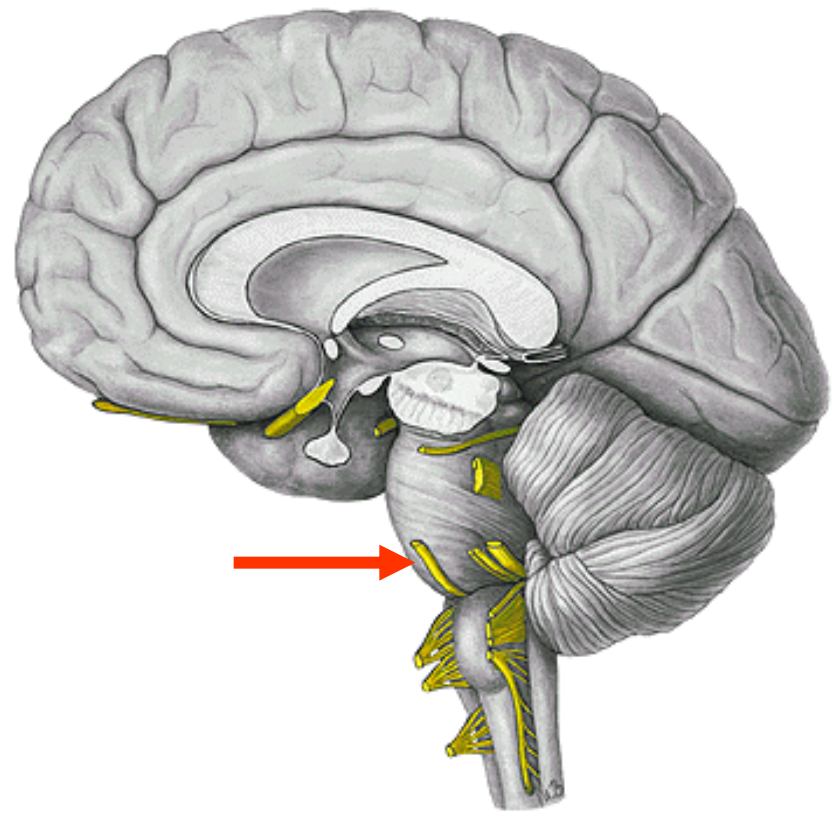

Cavernous Sinus

Coronal Section

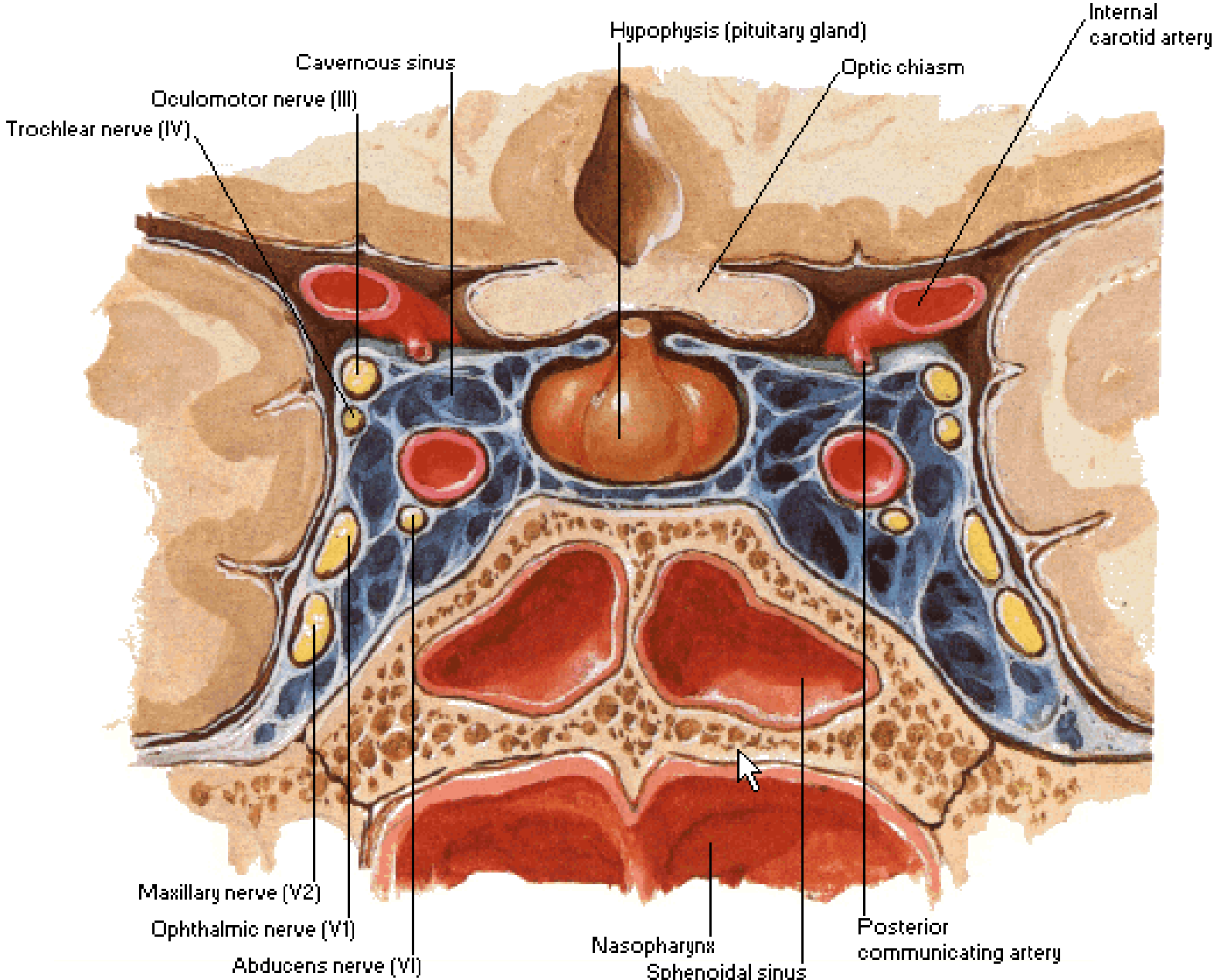

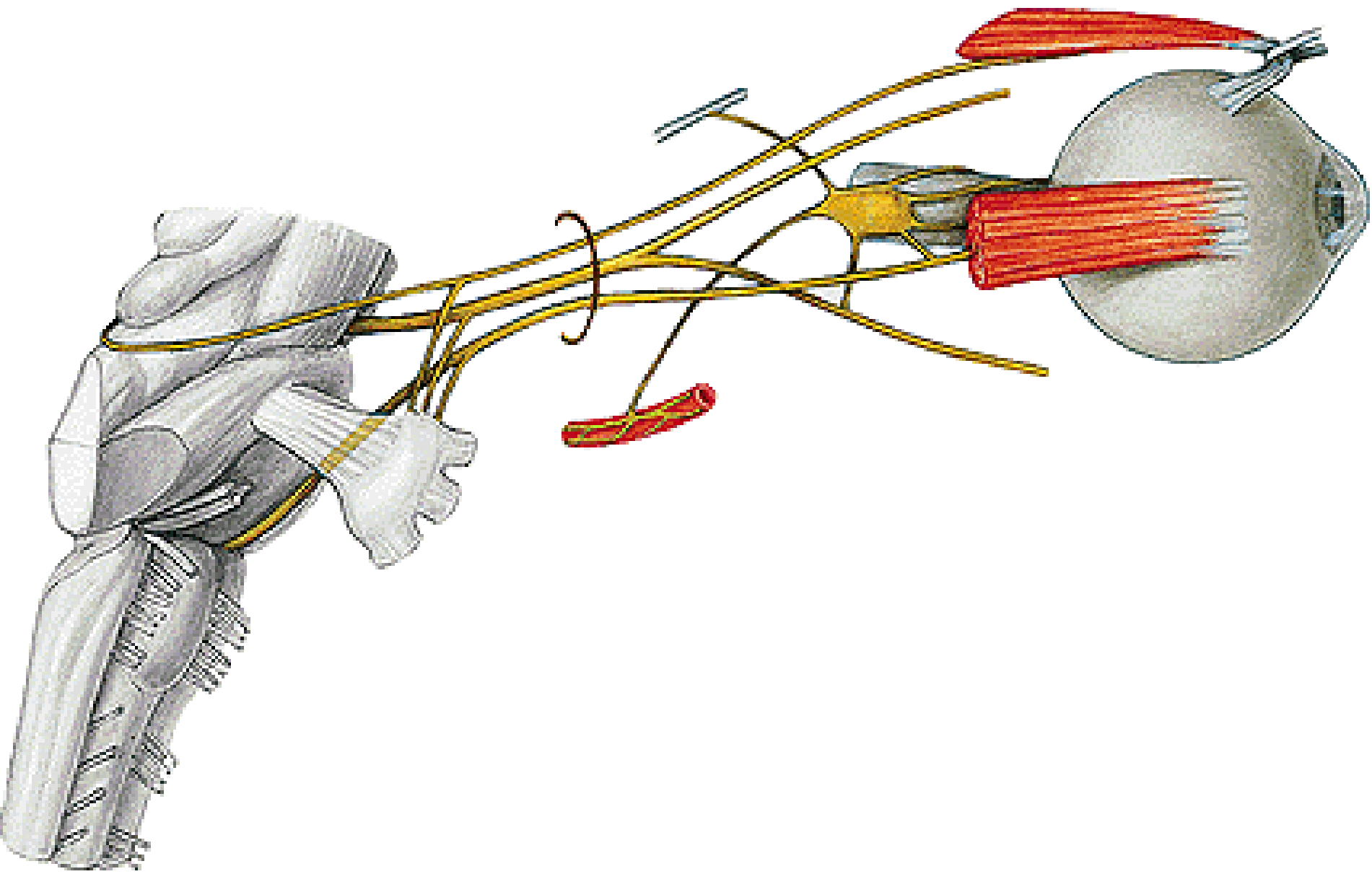

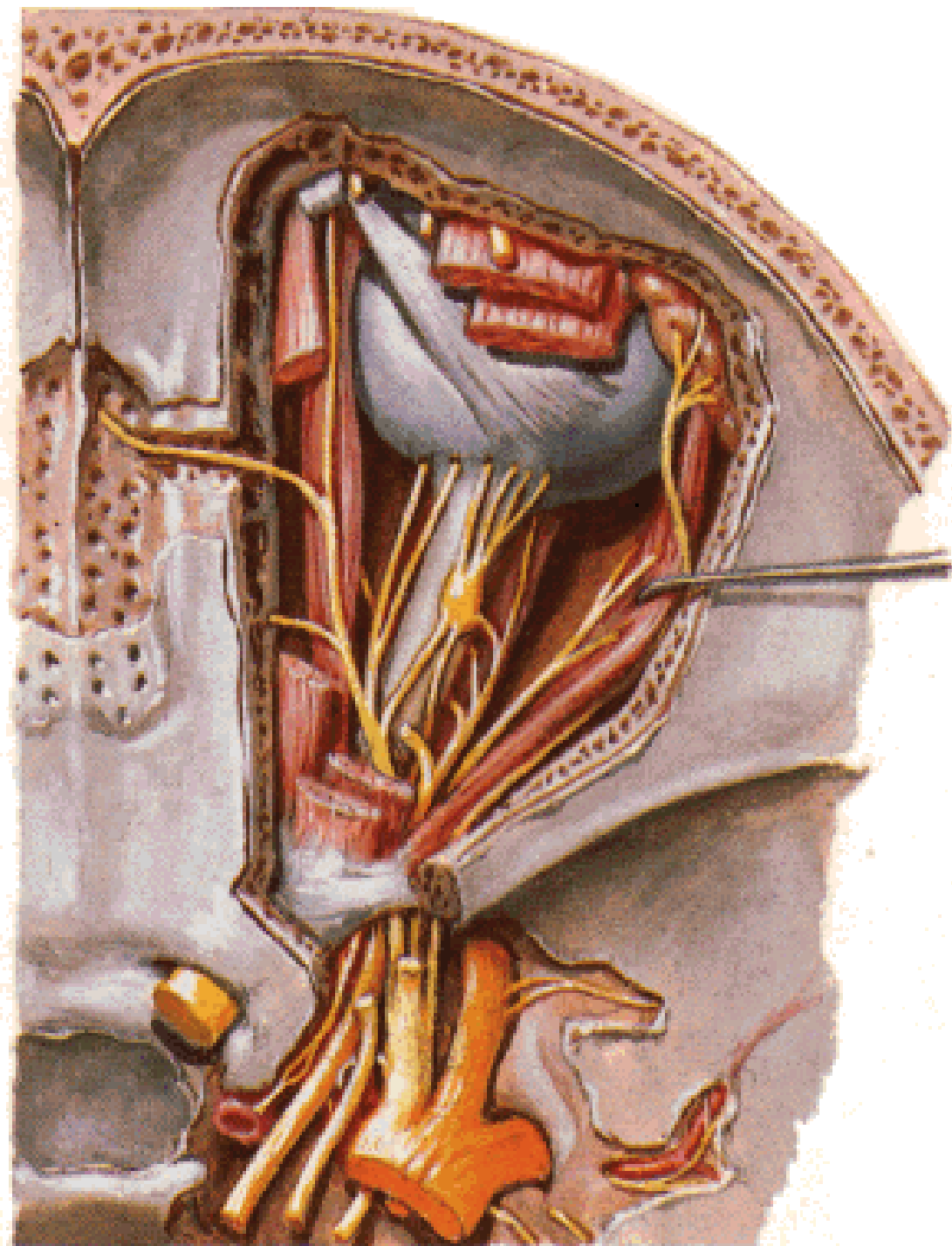

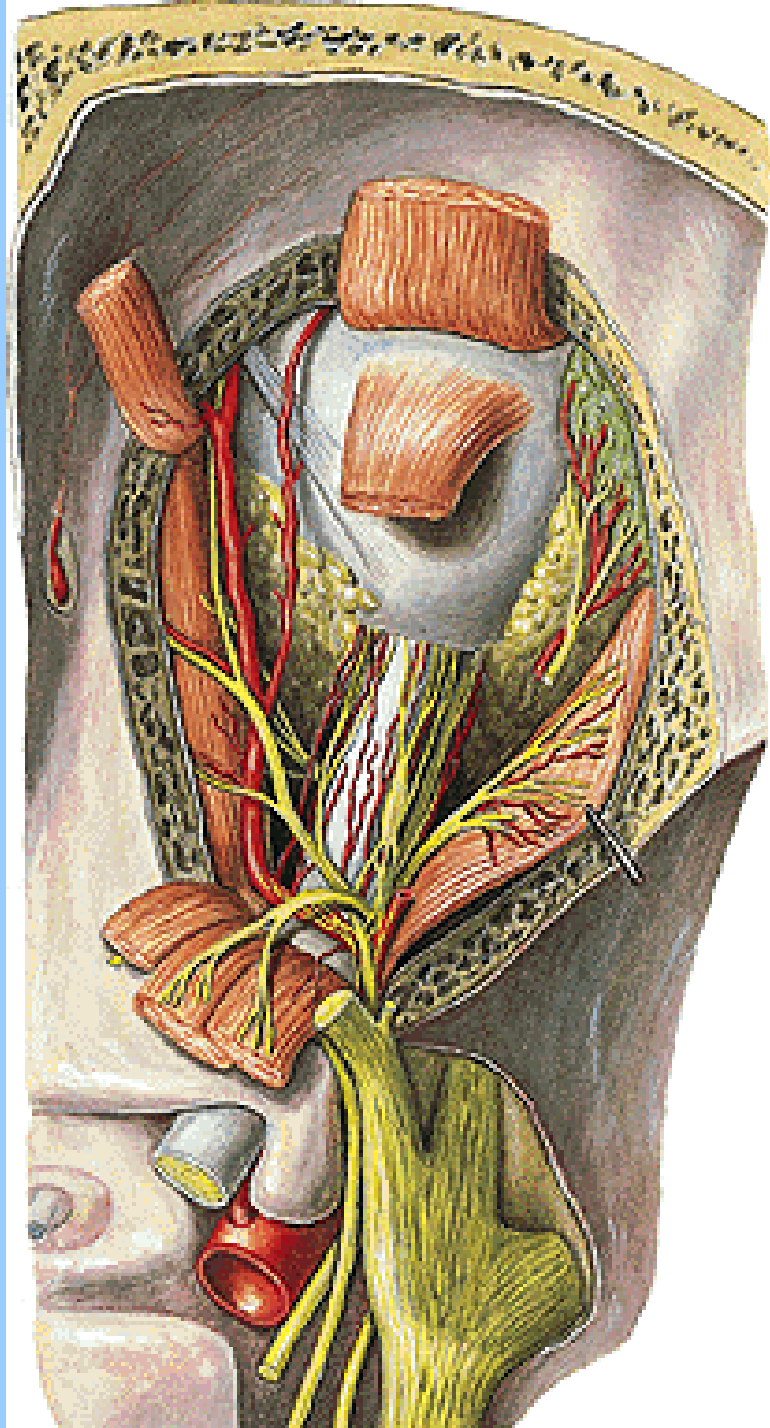

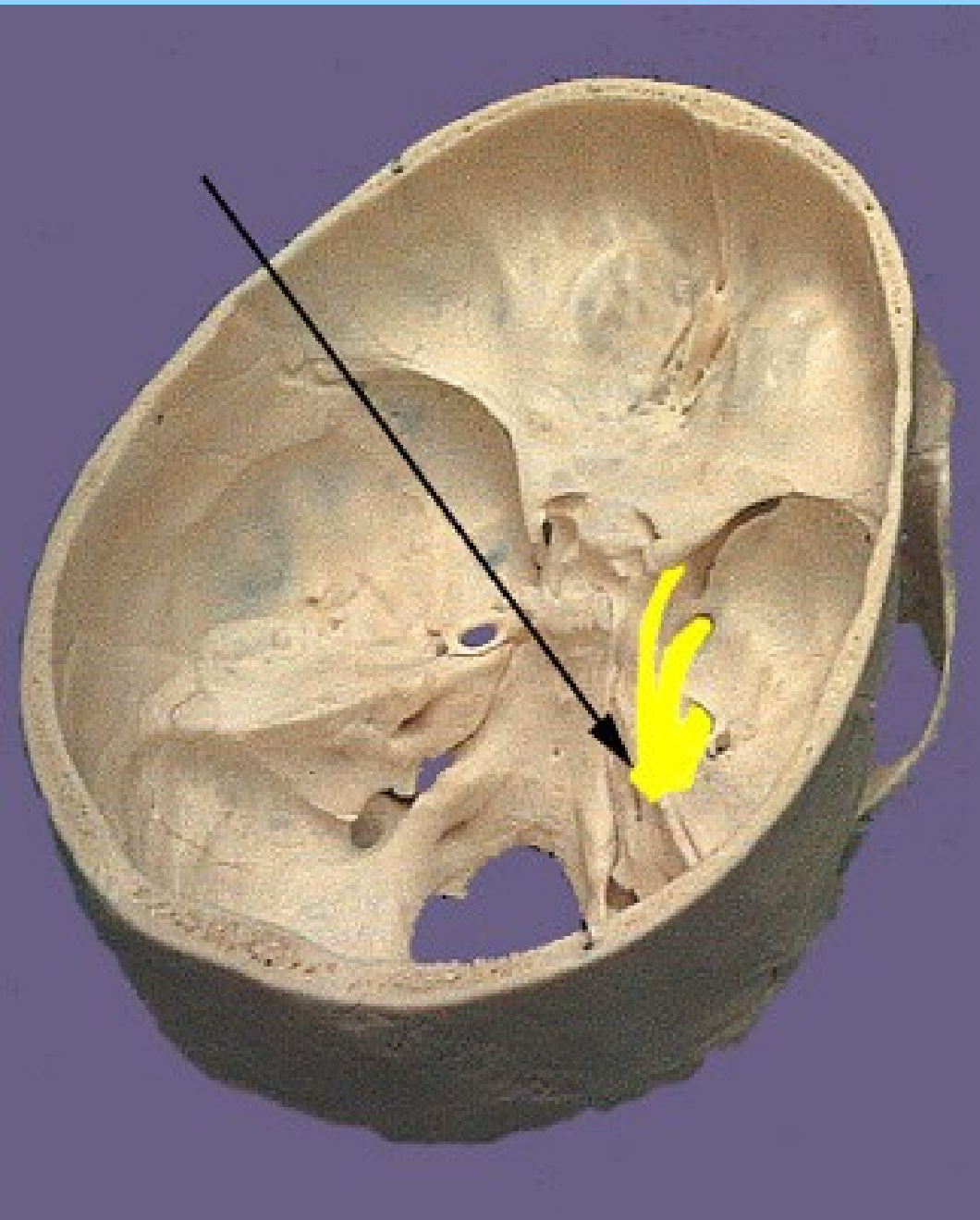

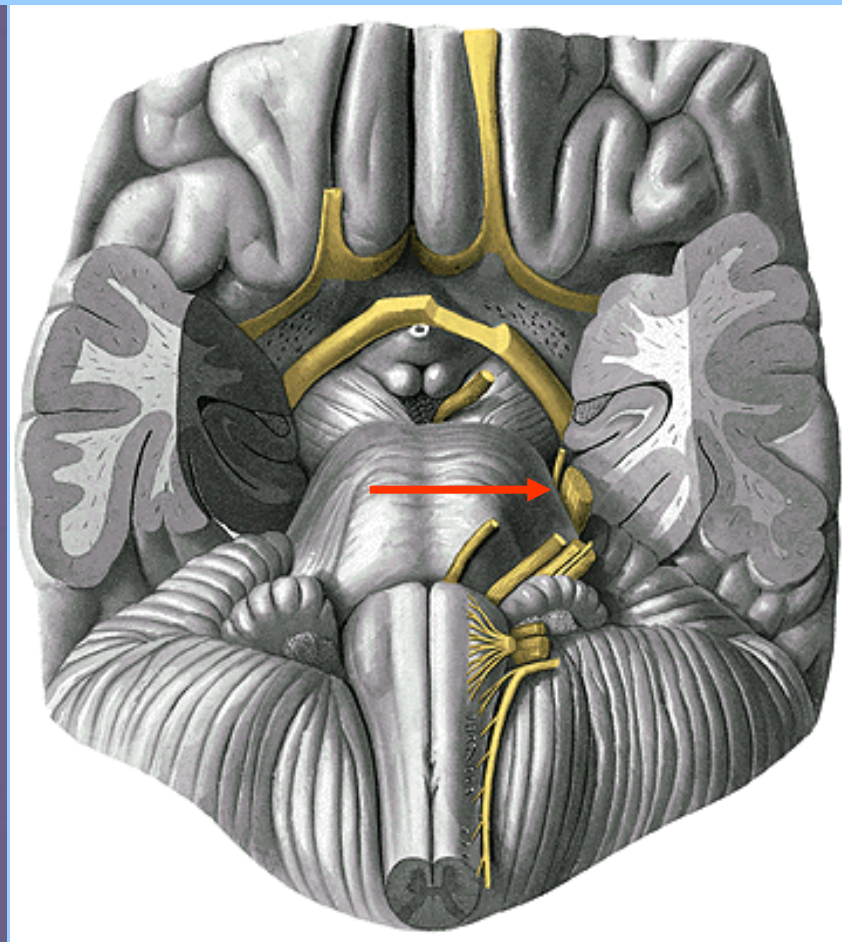

n.V.



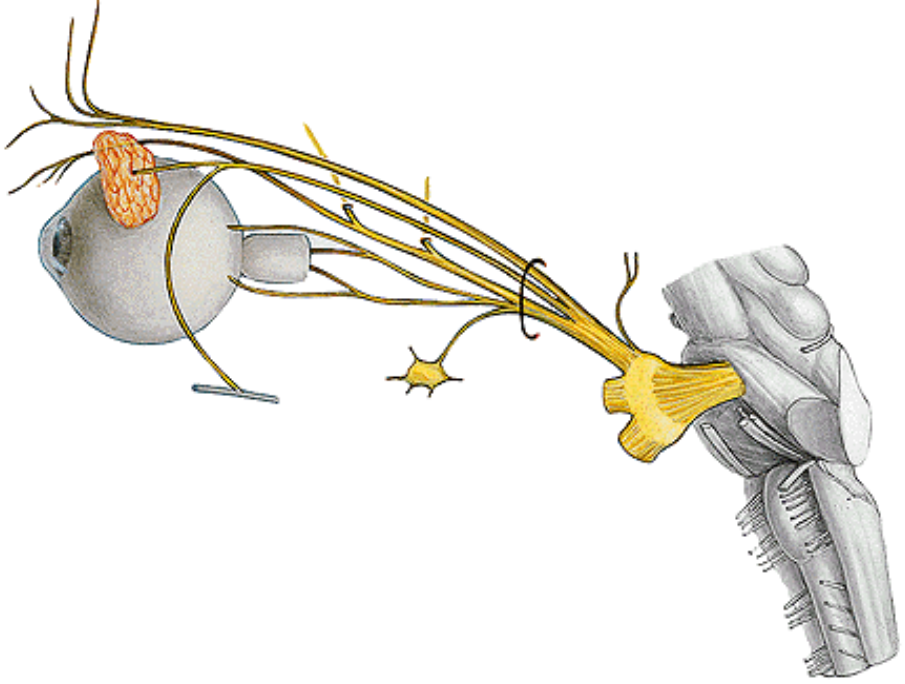

n. V/1 - n. ophthalmicus



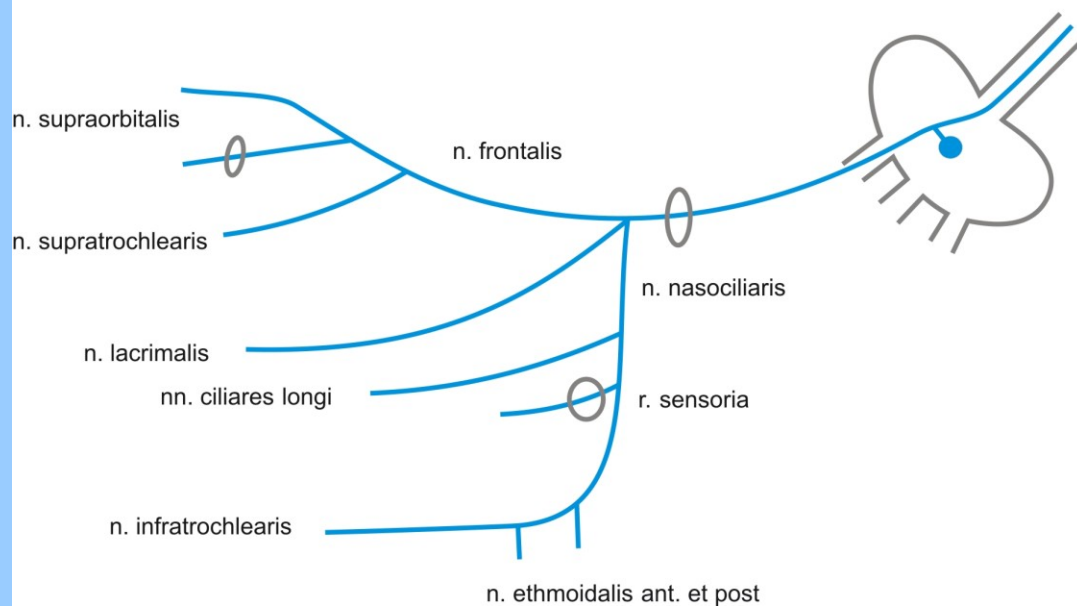

n. V/2 - n. maxillaris



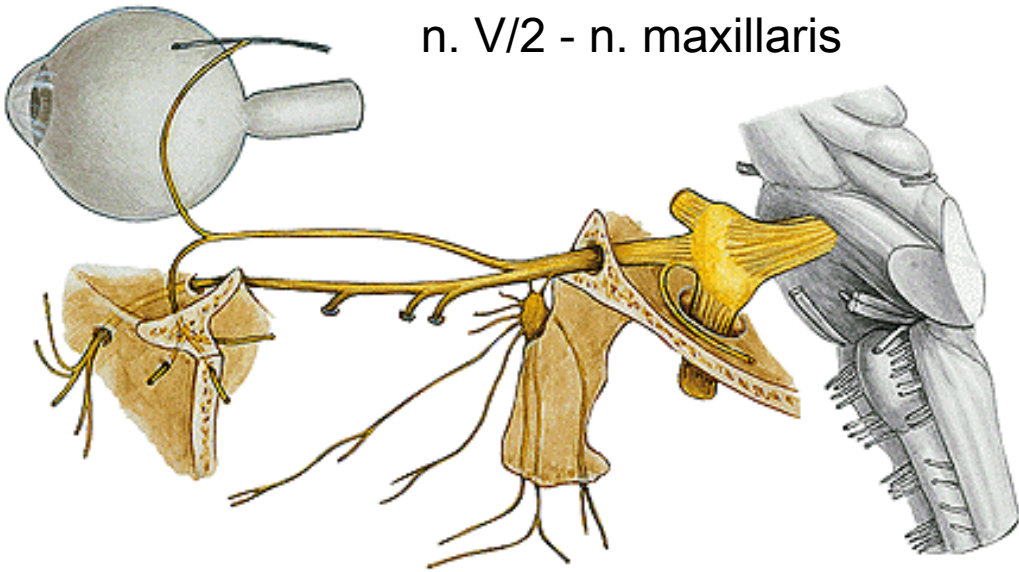

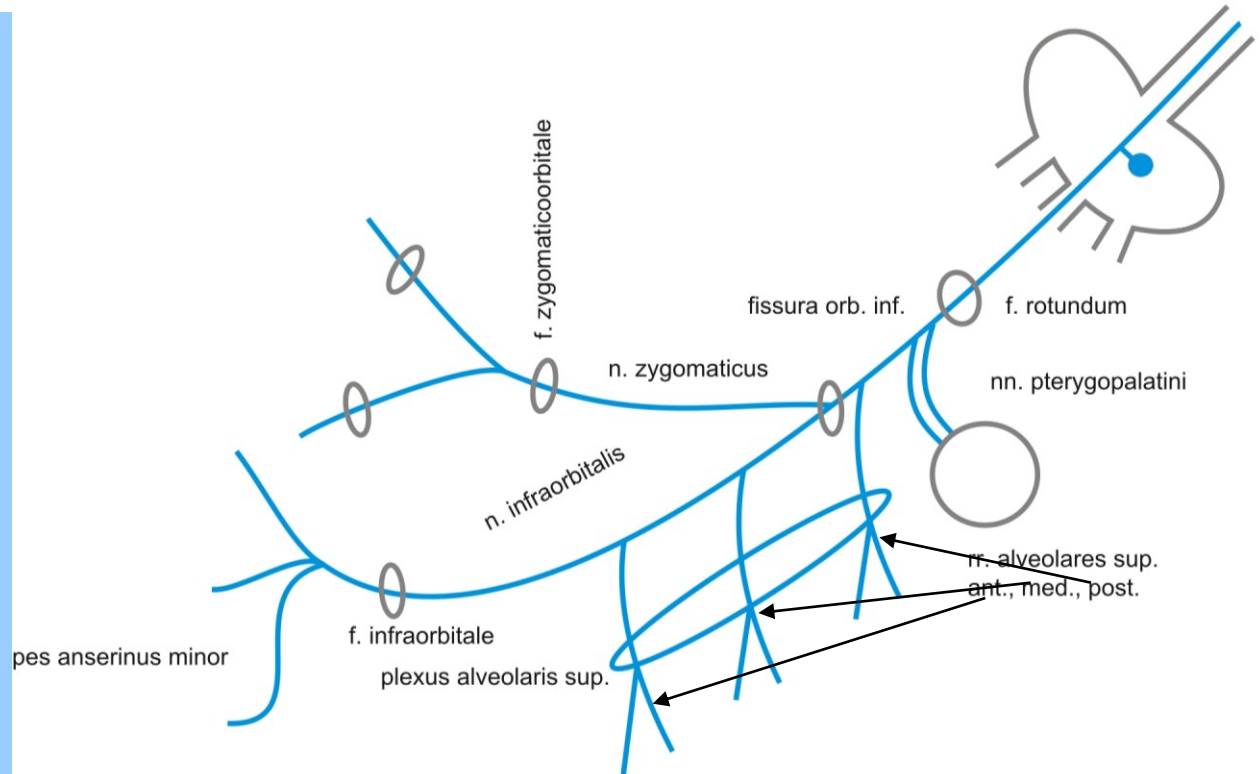

ggl. pterygopalatinum



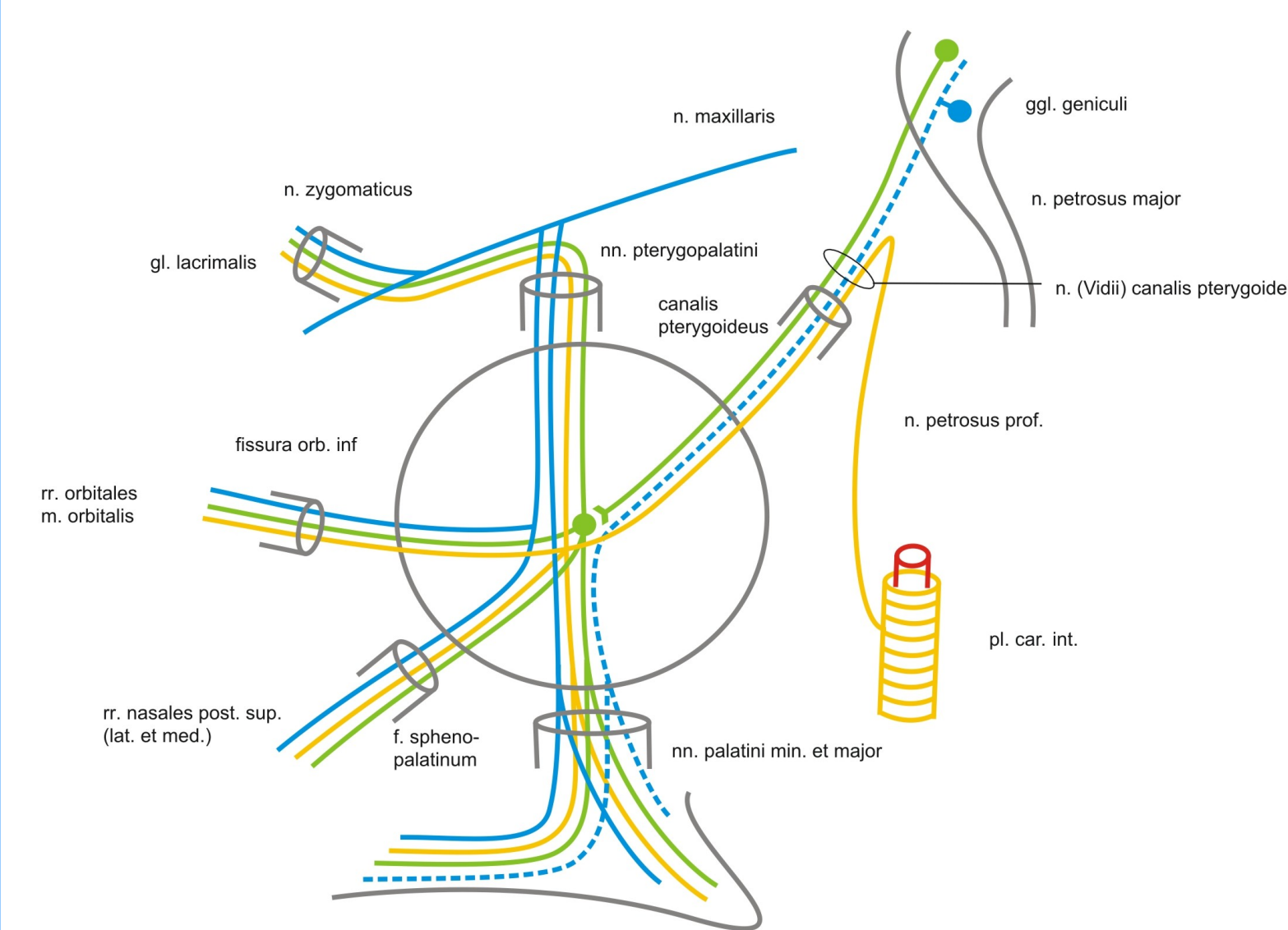

n. V/3 - n. mandibularis

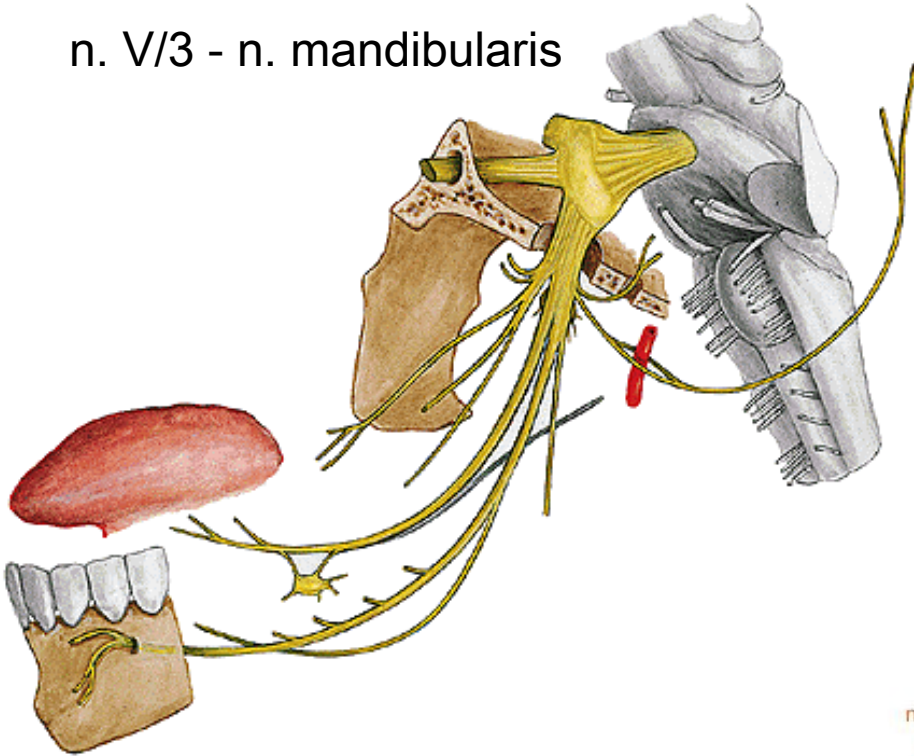

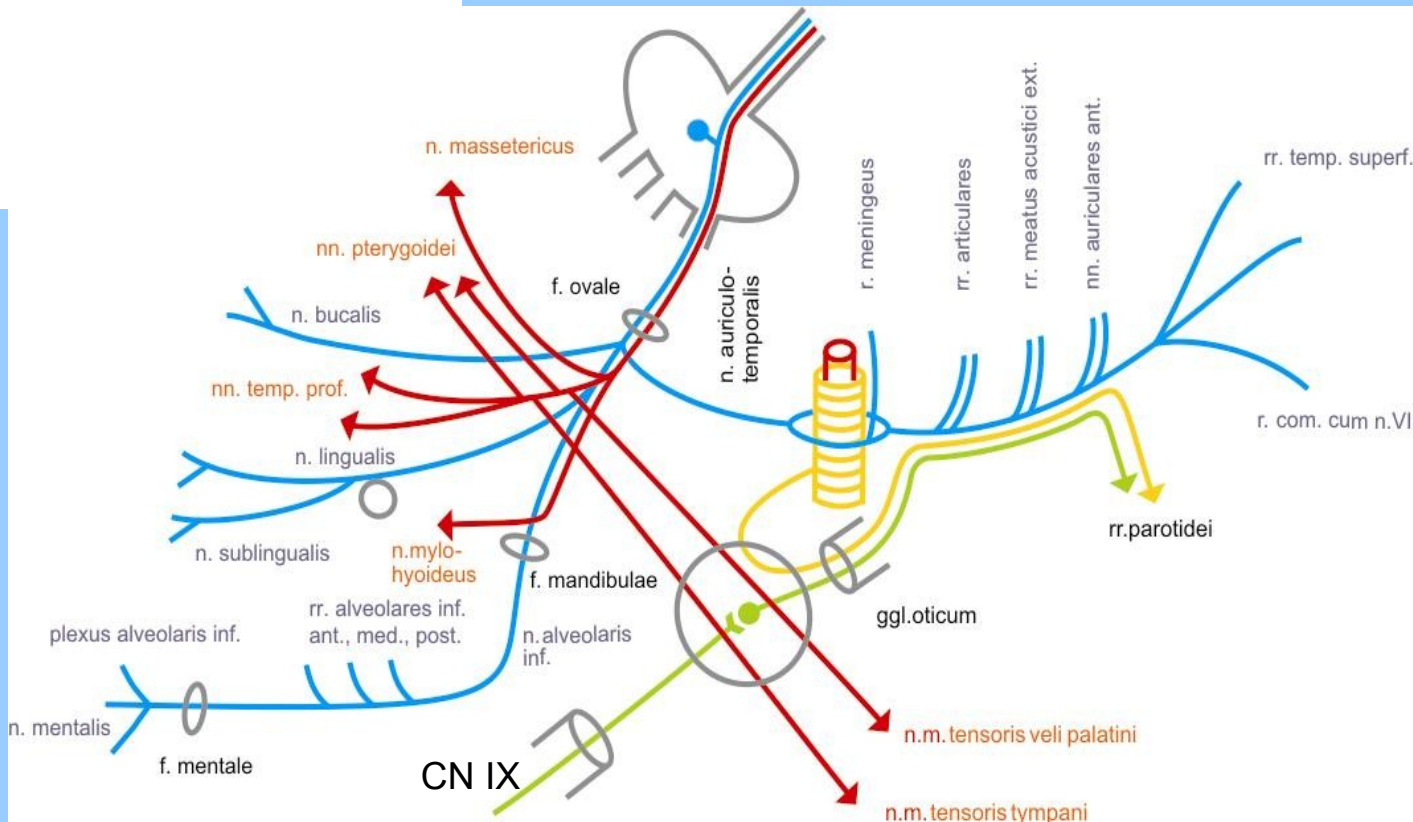

Ggl. oticum et submandibulare

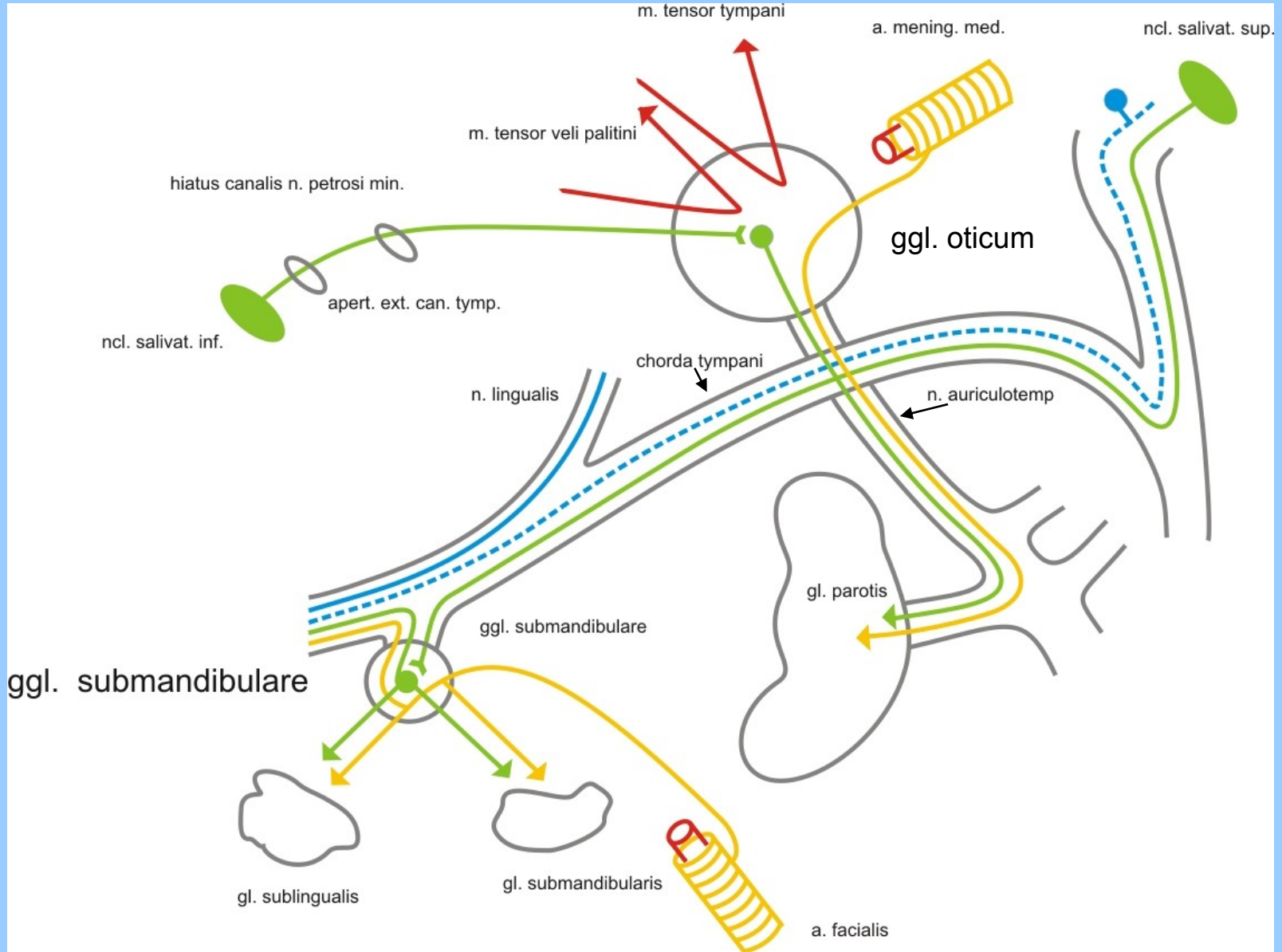

Cavernous Sinus

Coronal Section

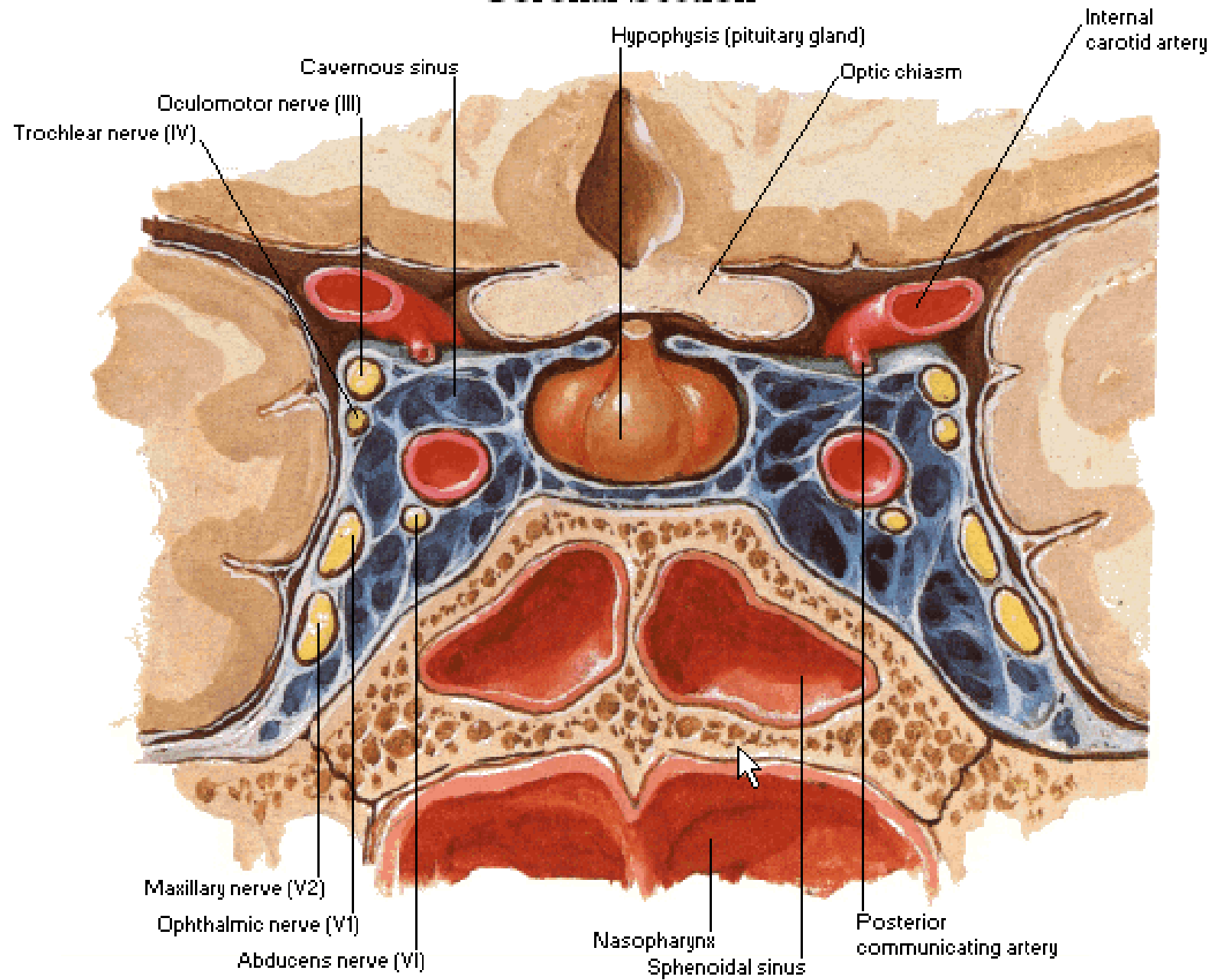

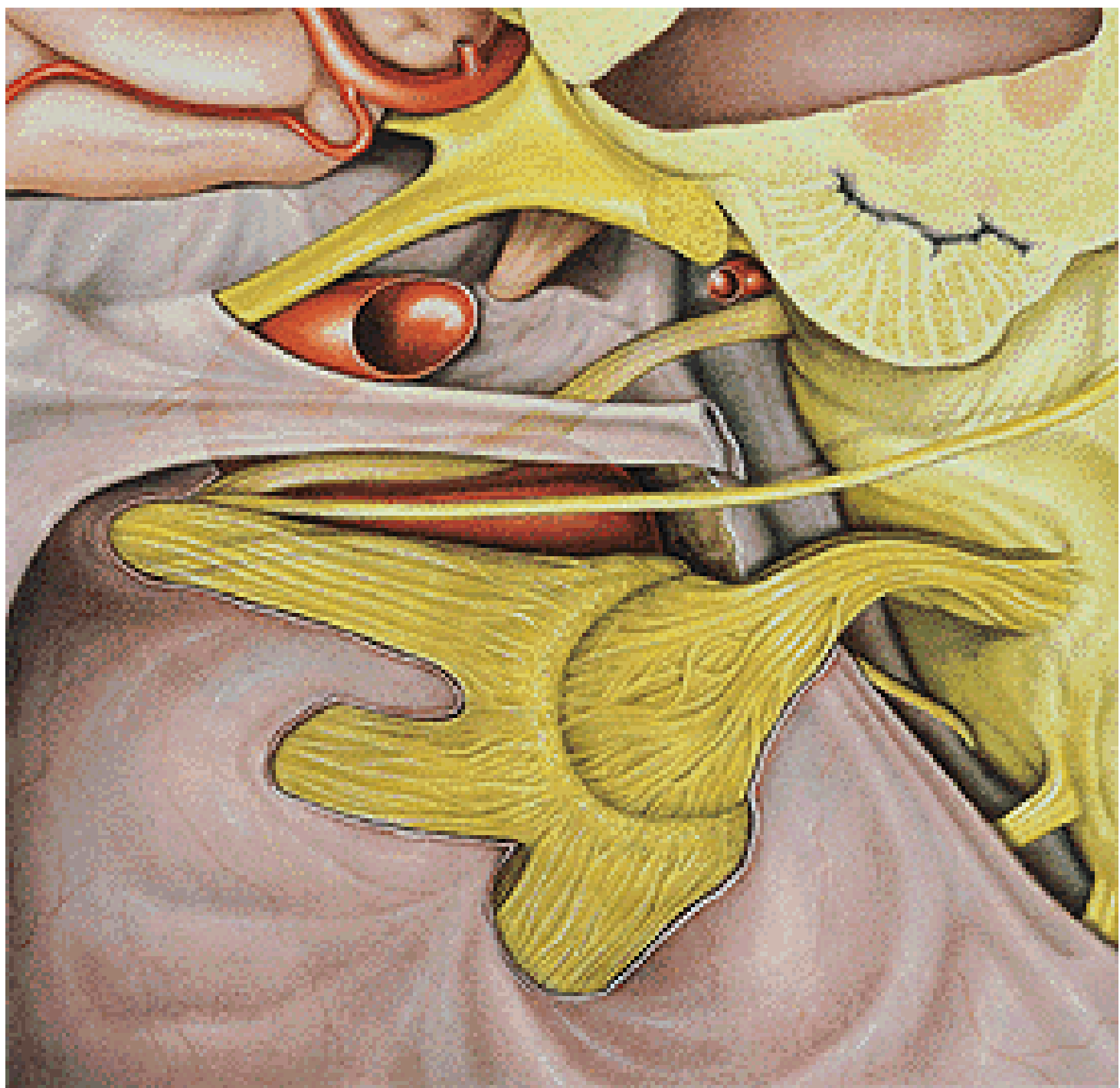

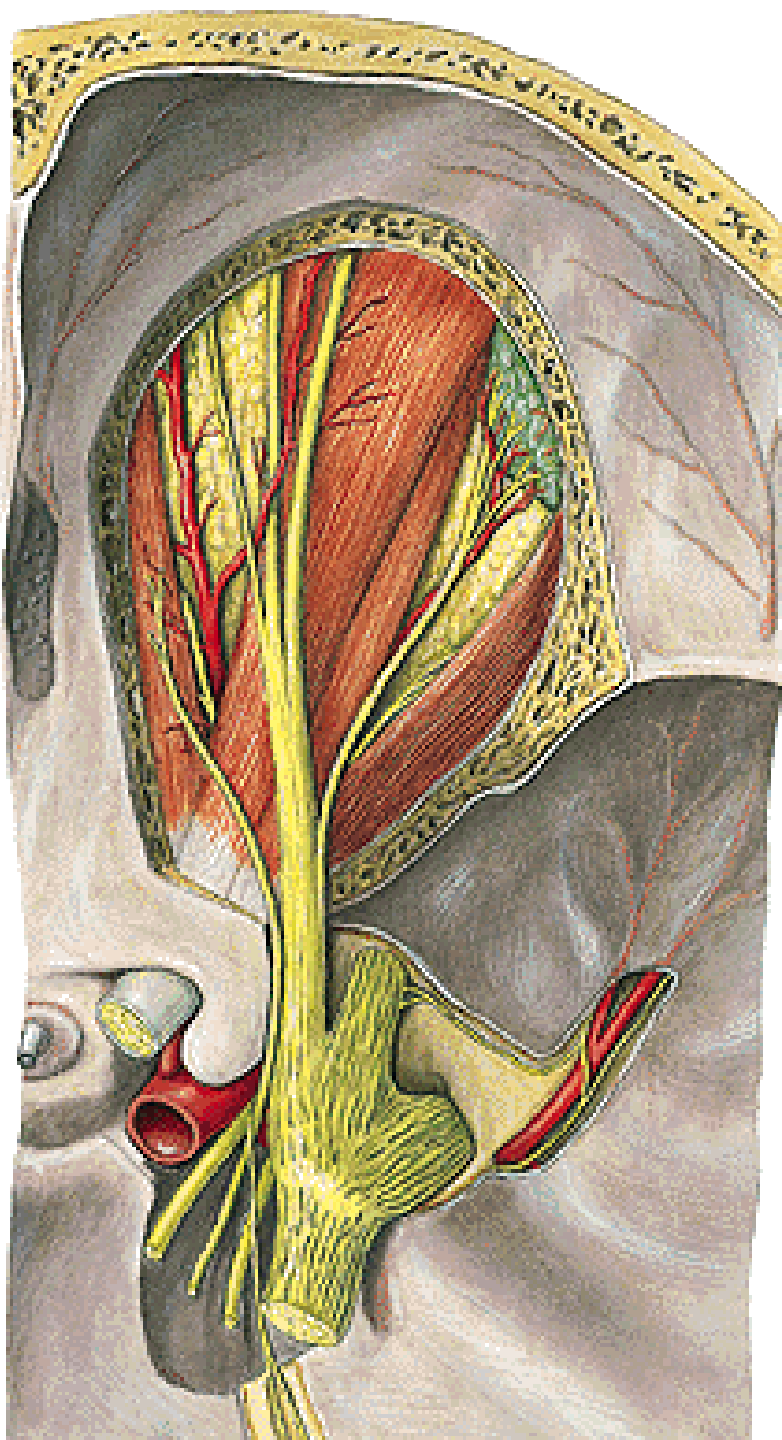

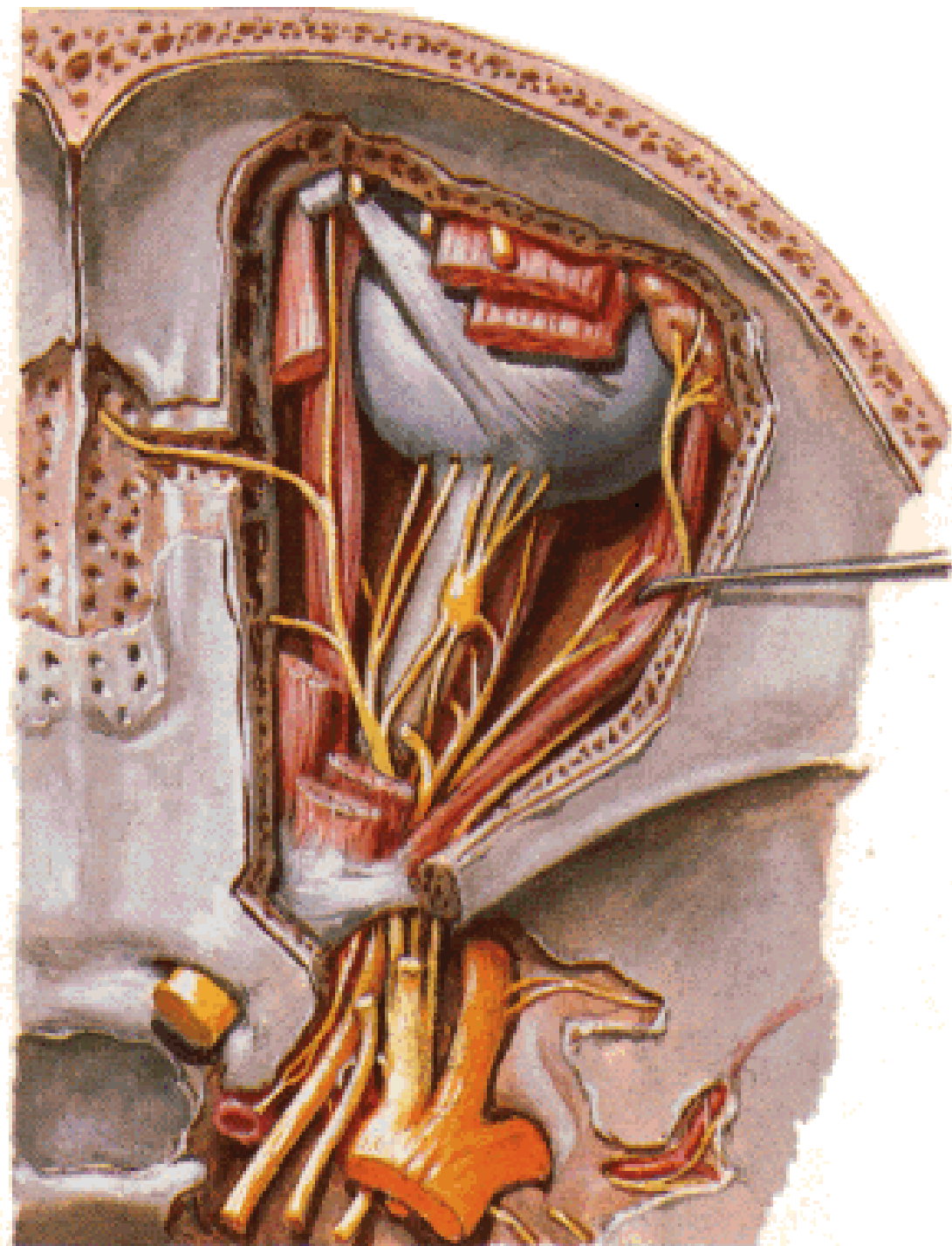

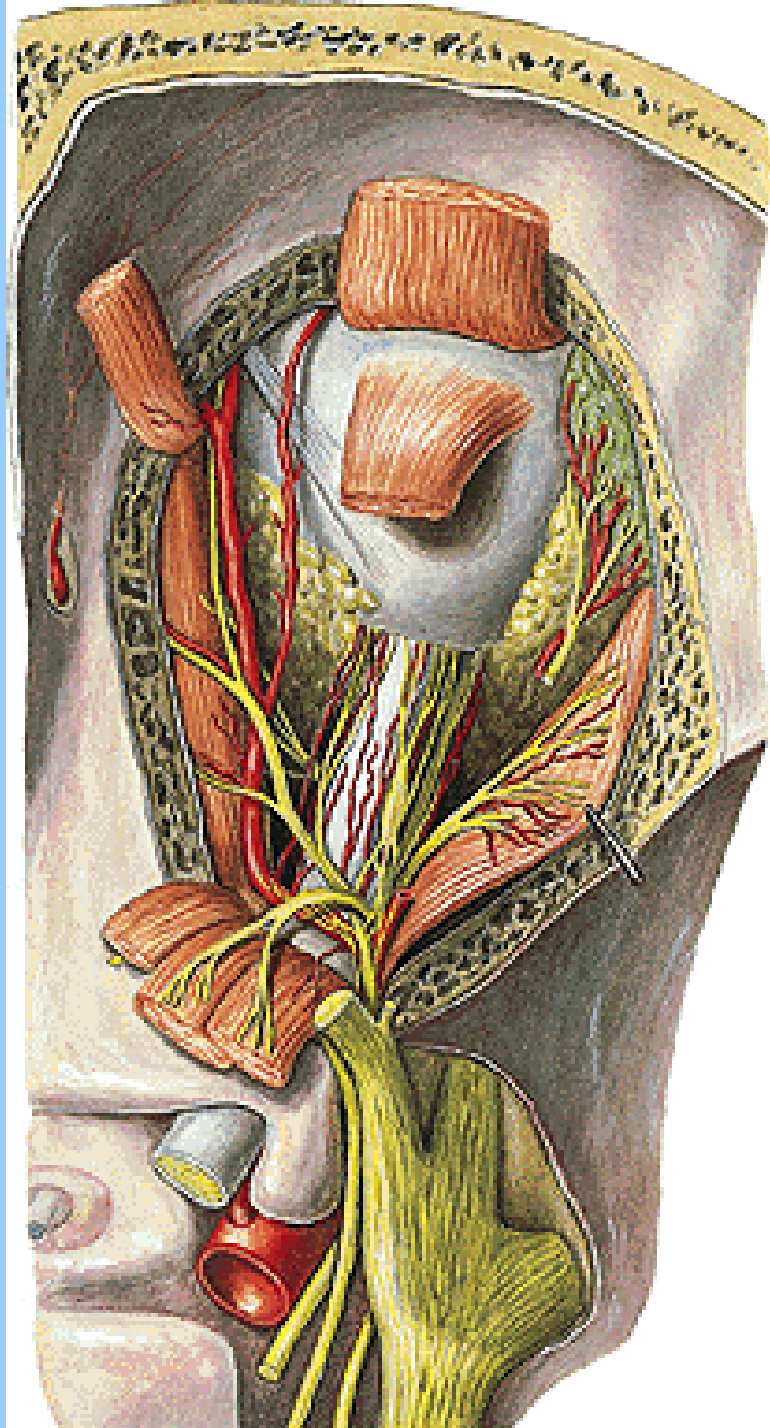

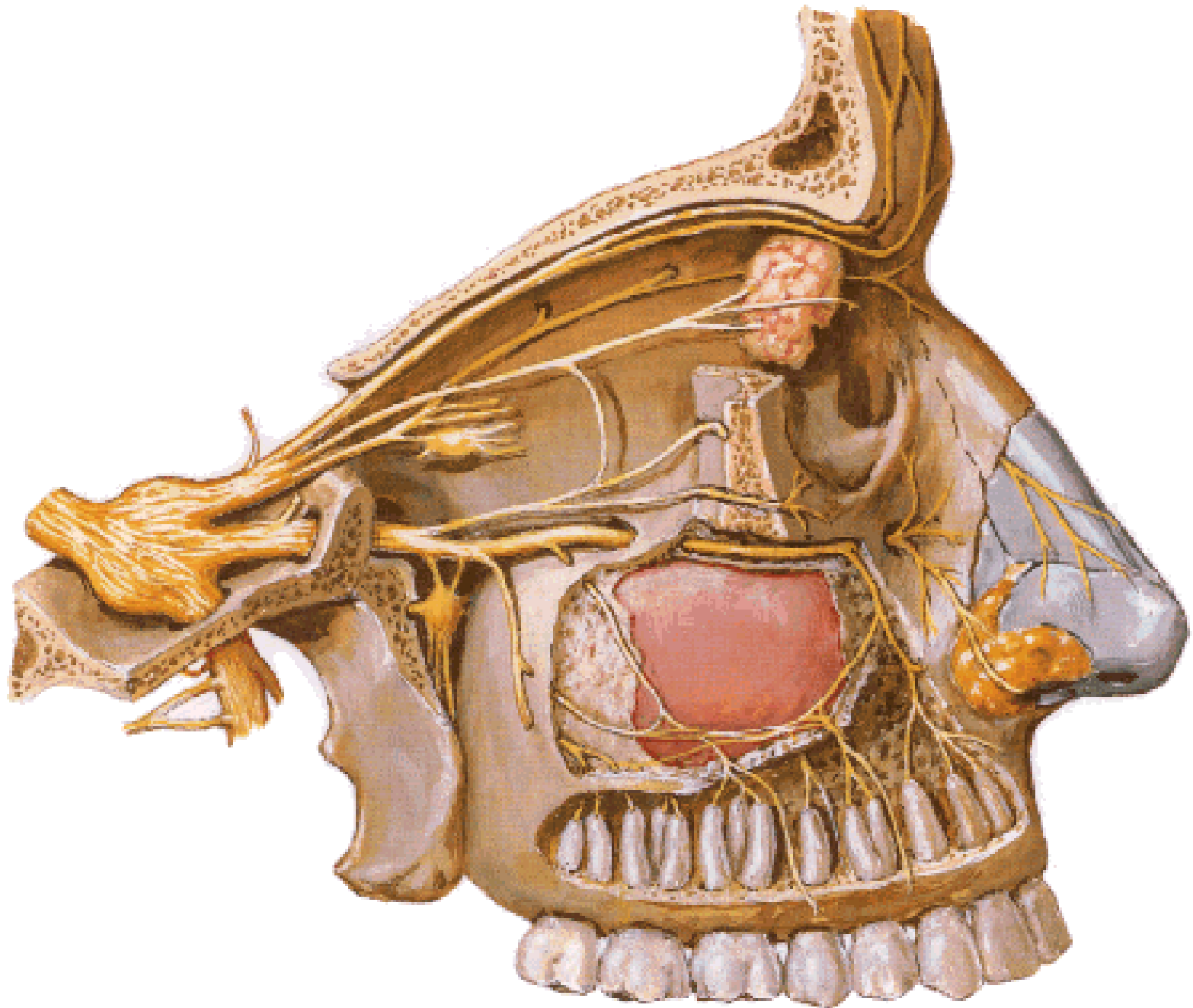

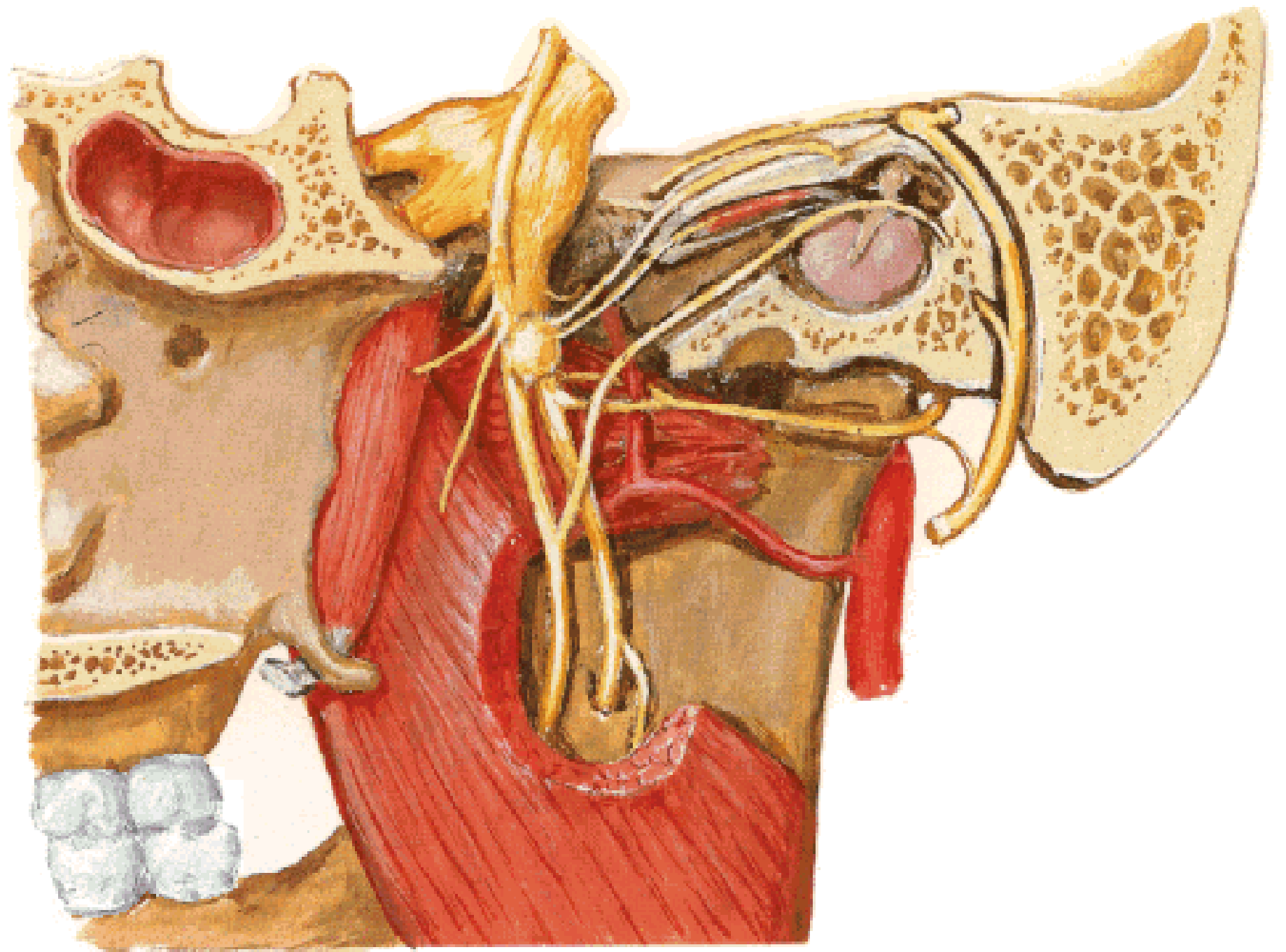

Výstupy 3 hlavních větví n. V.



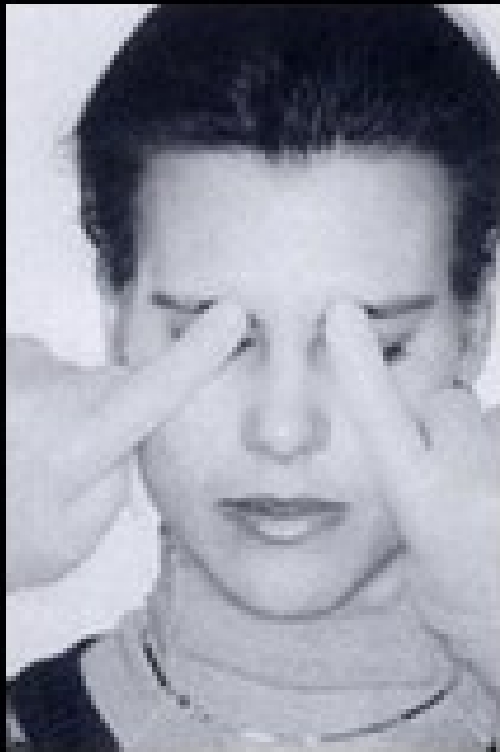

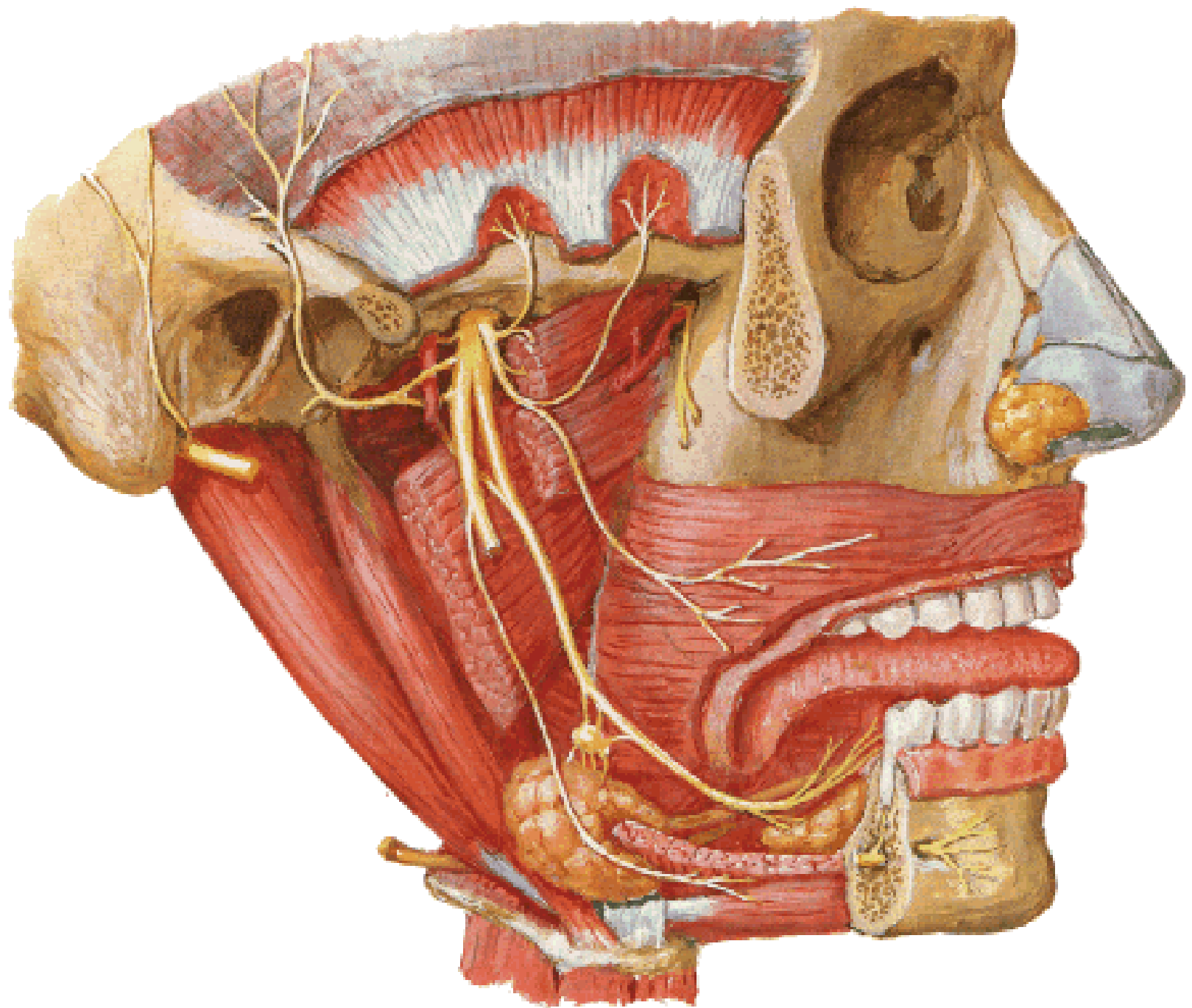

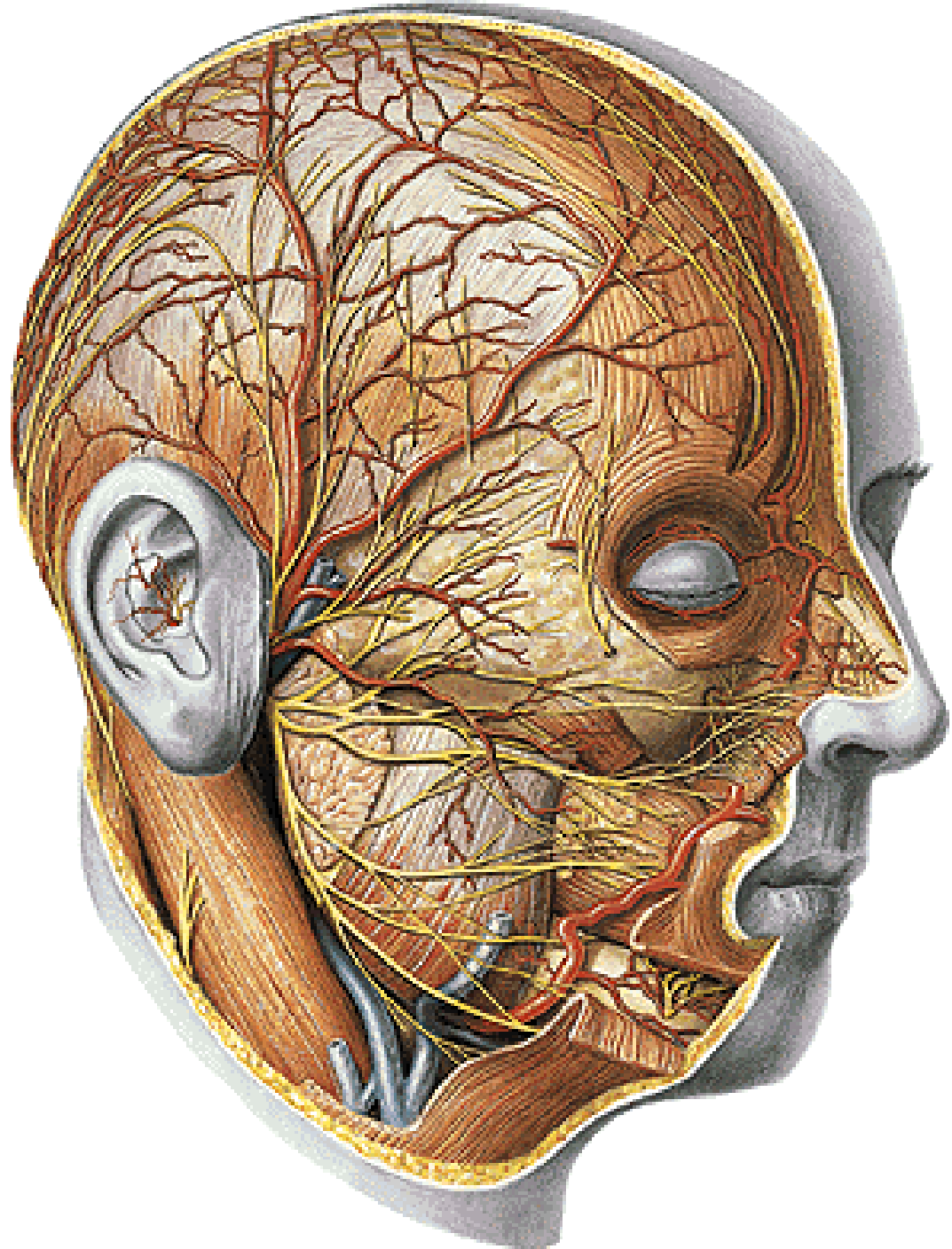

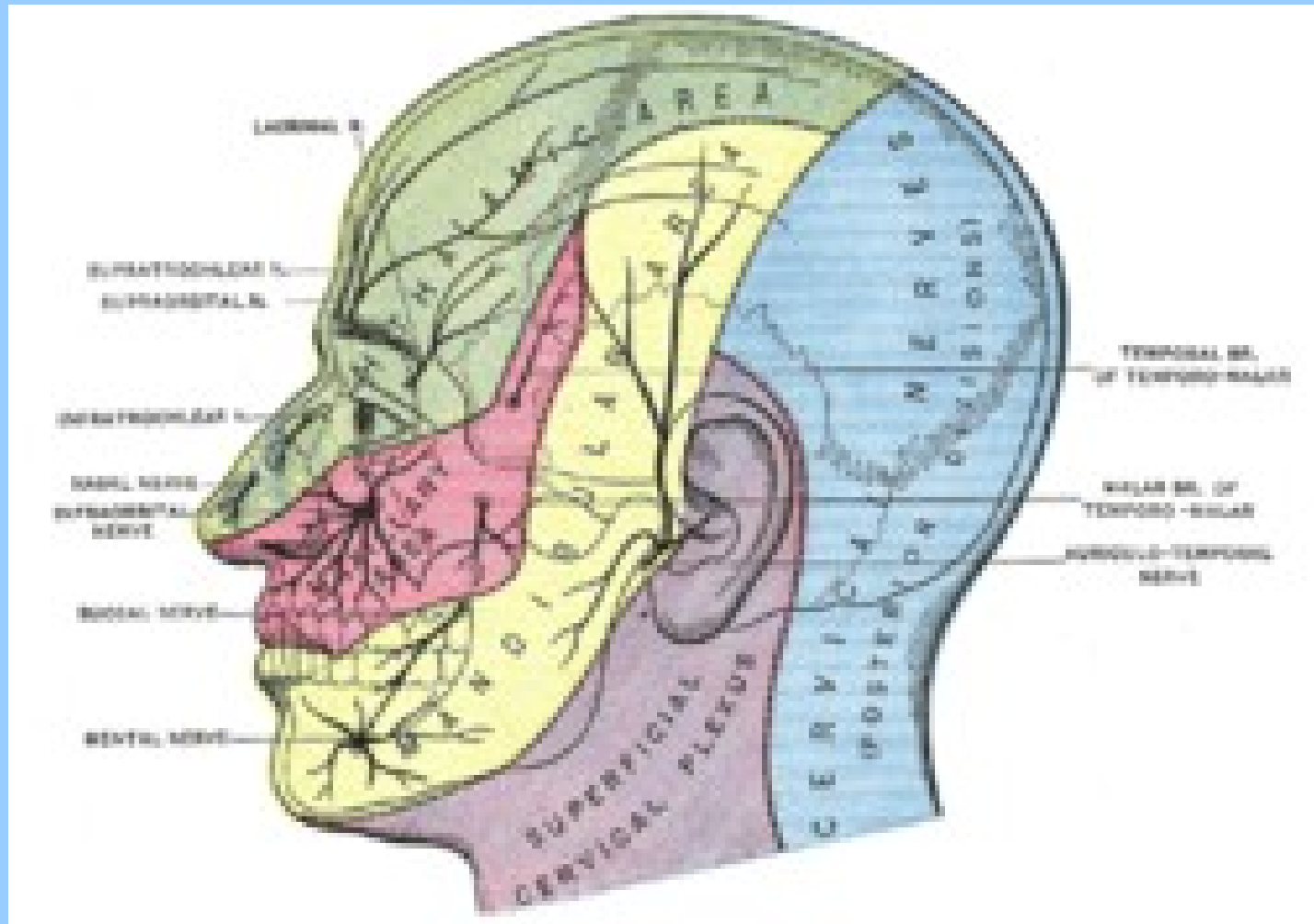

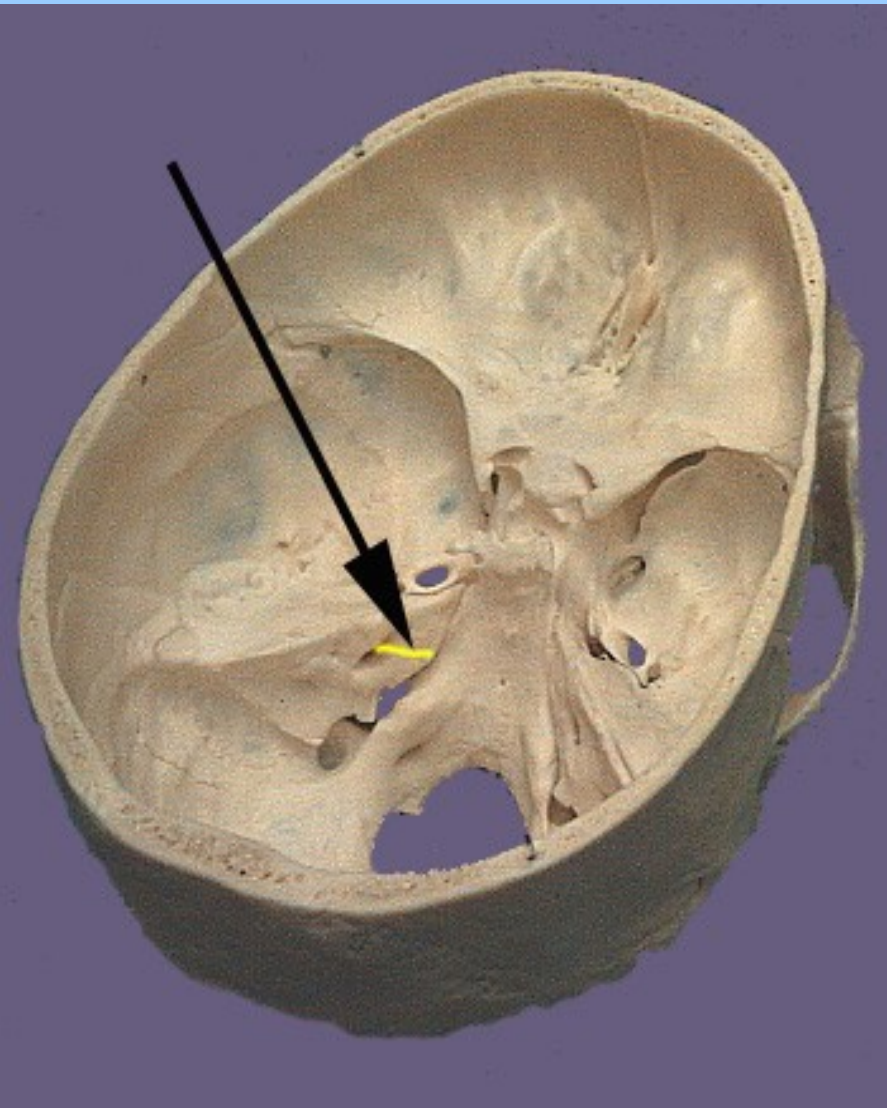

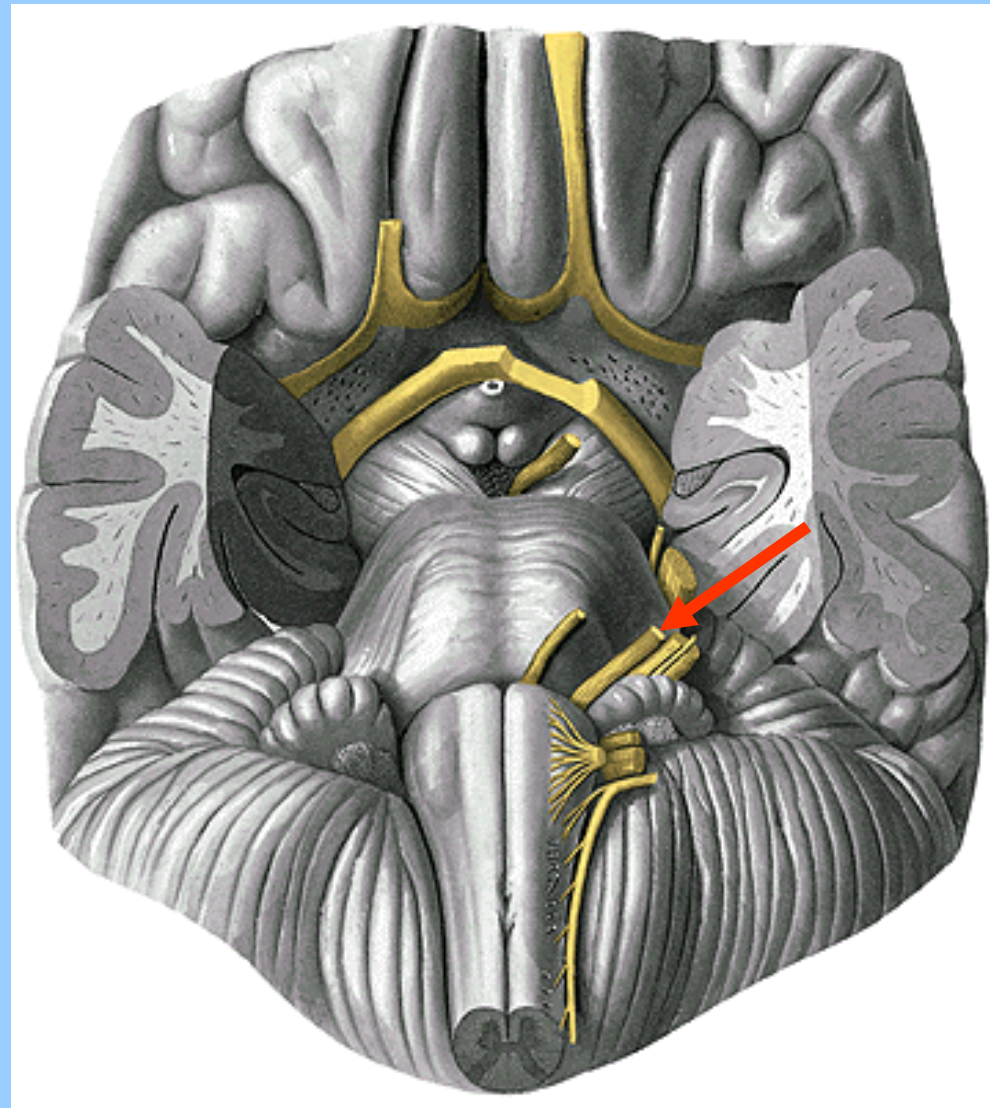

n. VII.



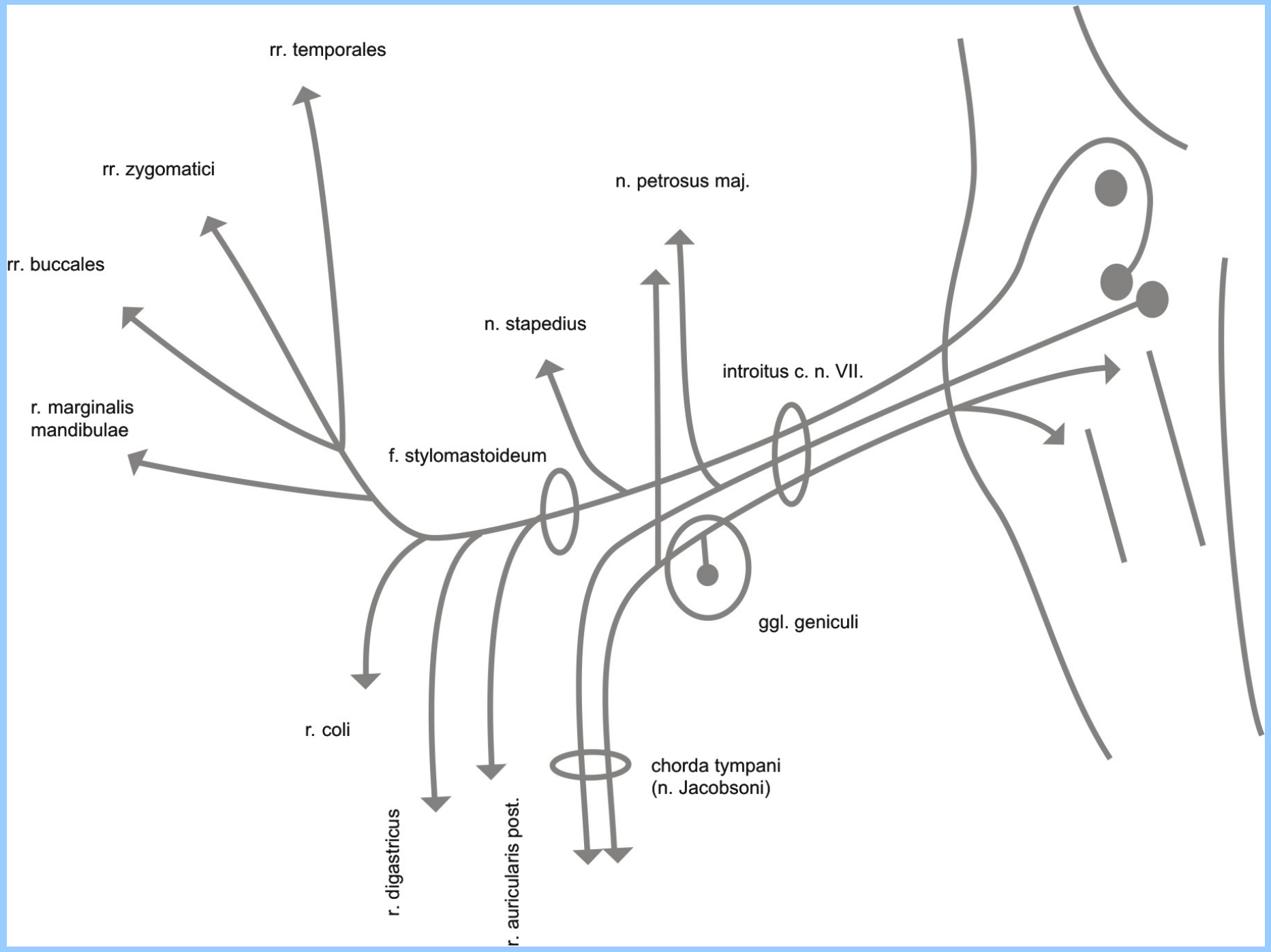

rr. temporales

rr. zygomatici

rr. buccales

r. marginalis mandibulae

f. stylomastoideum

n. stapedius

n. petrosus maj.

introitus c. n. VII.

ggl. geniculi

r. coli

chorda tympani (n. Jacobsoni)

r. digastricus

r. auricularis post.

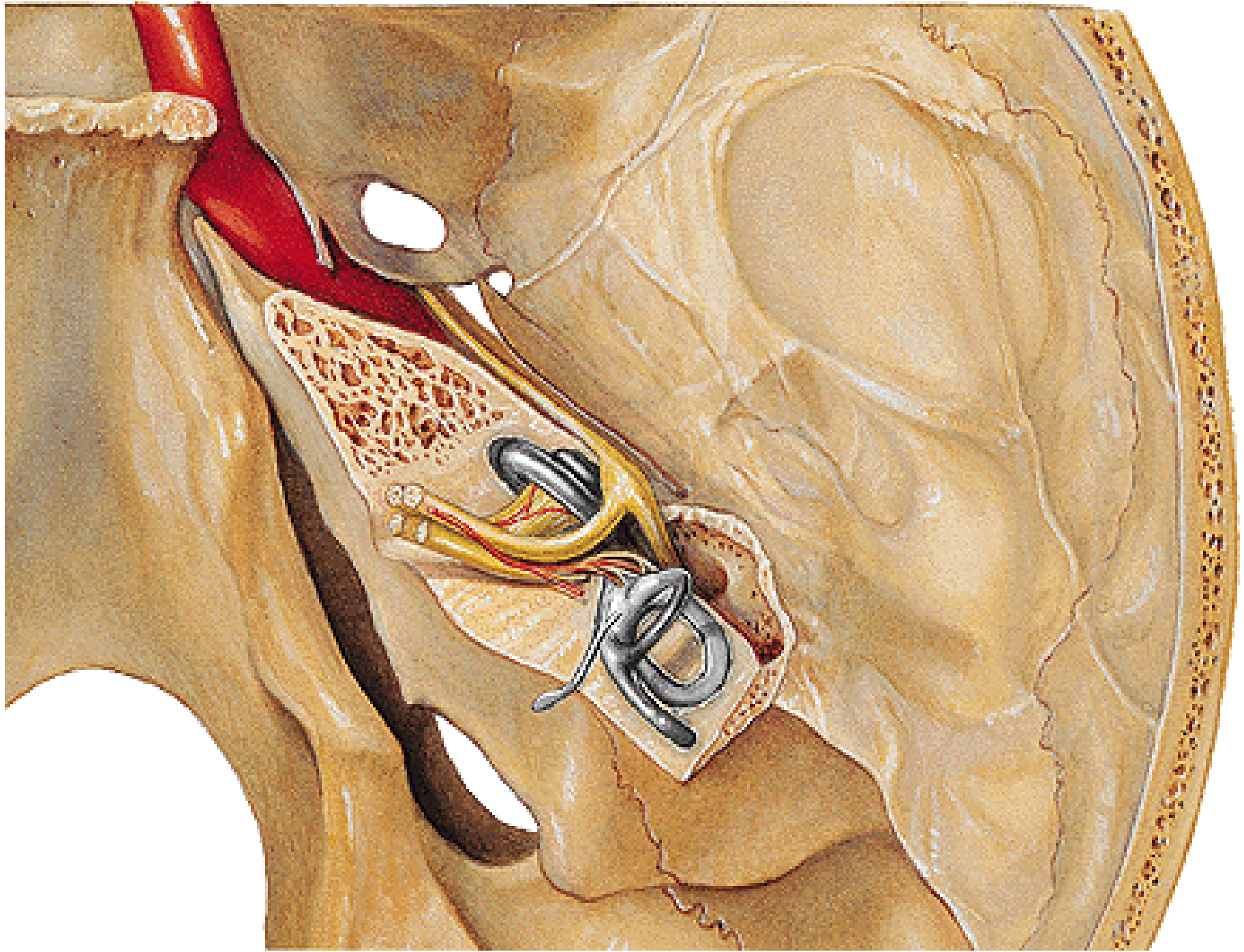

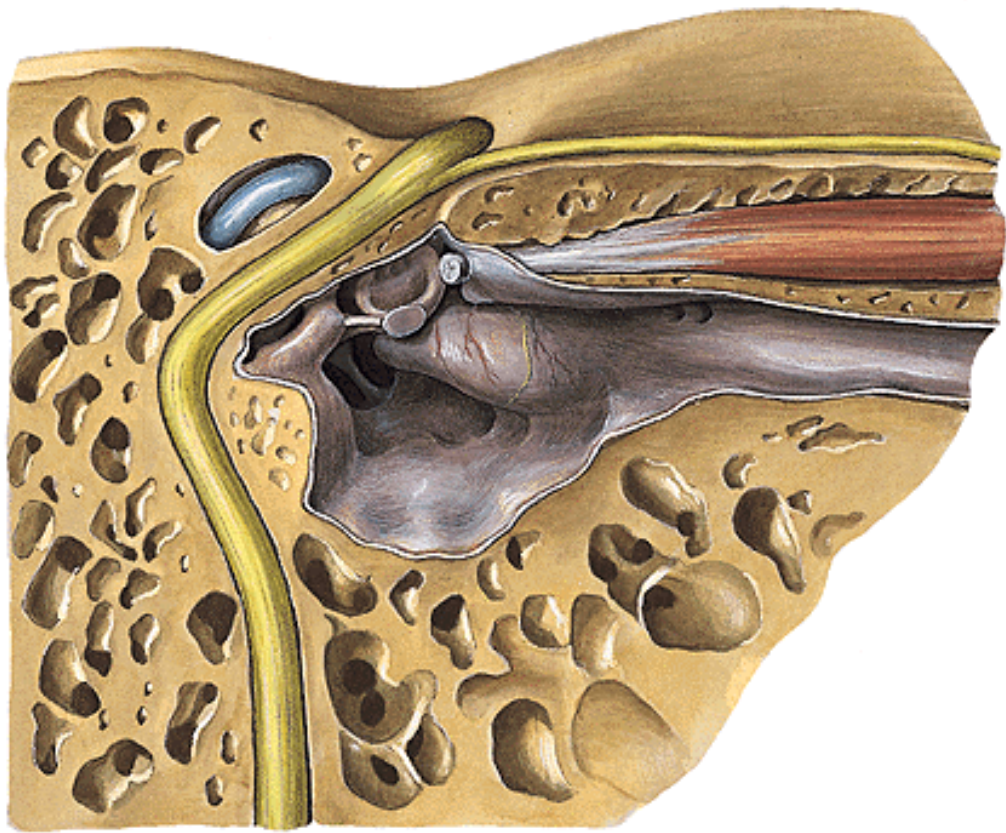

Tympanic Cavity - Lateral Wall
Medial View







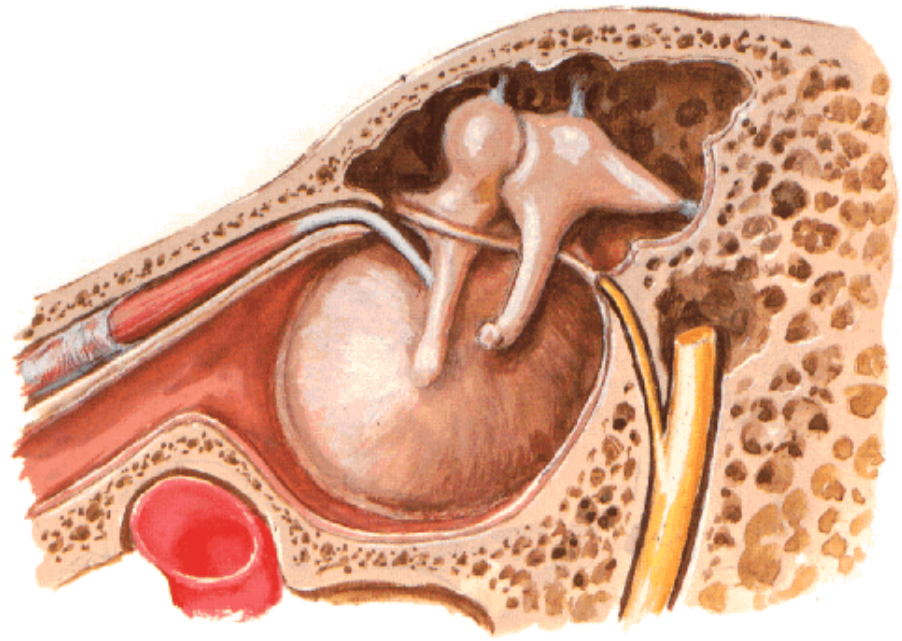

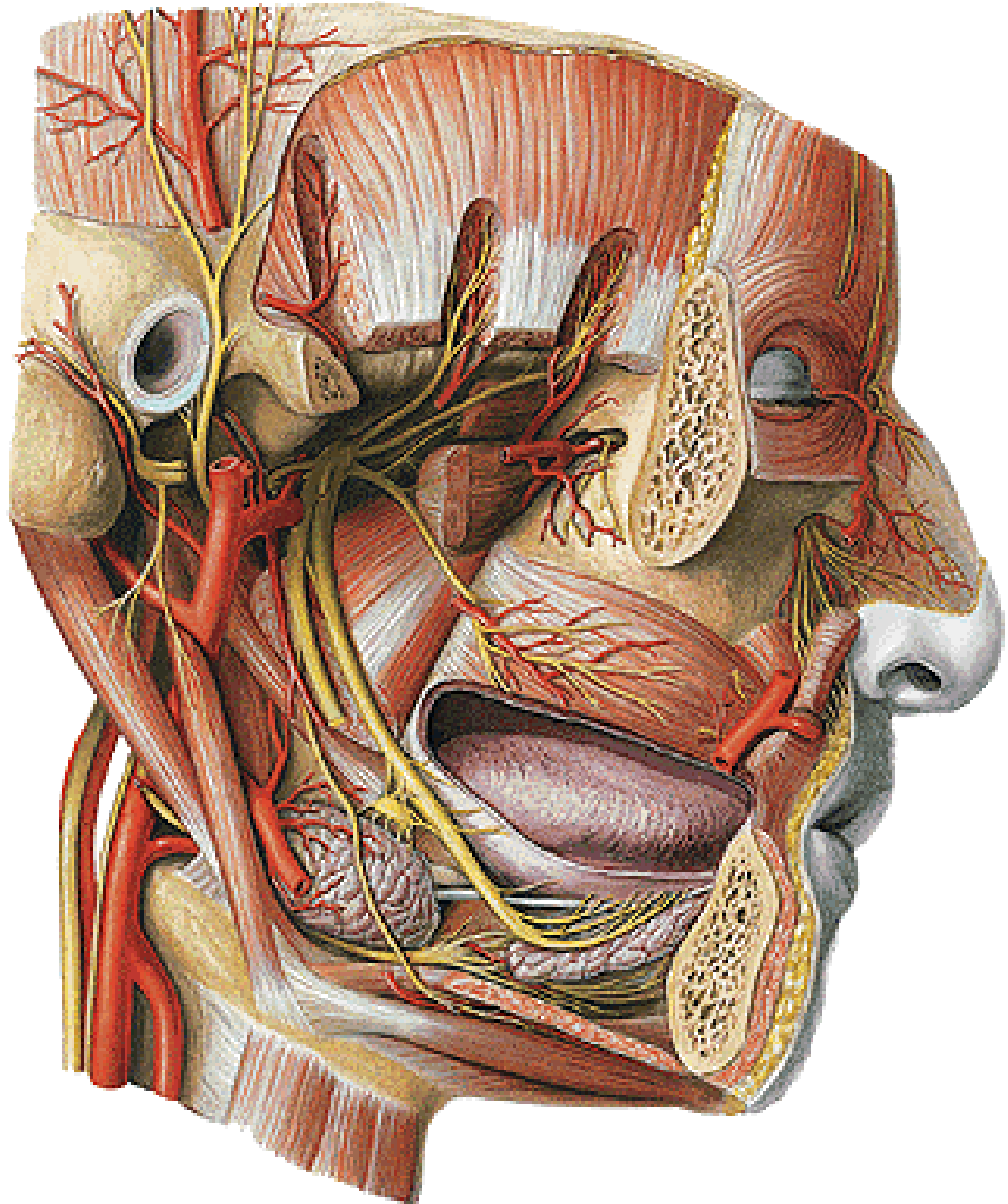

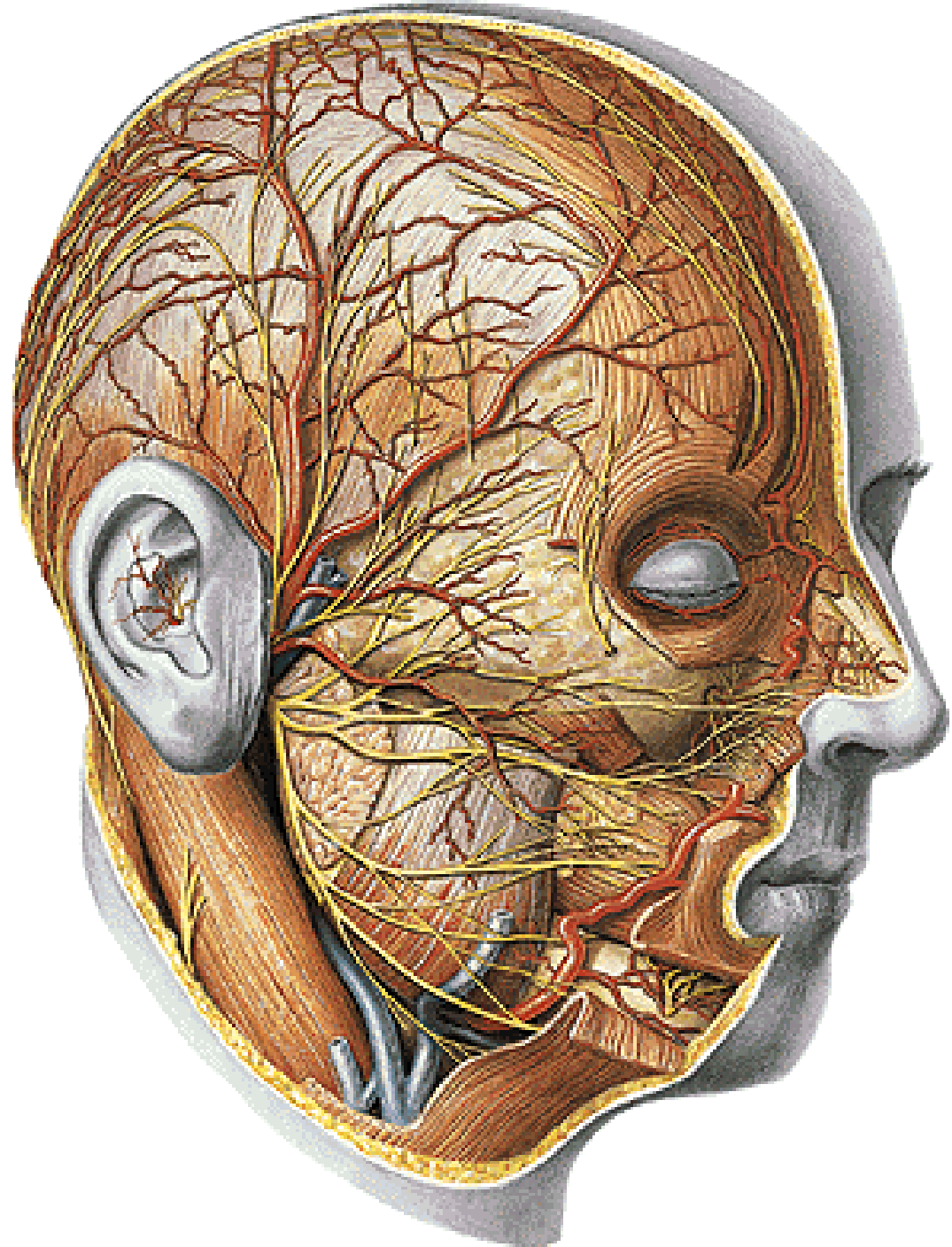

- Illustrations were copied from:
- **Atlas der Anatomie des Menschen/
Sobotta. Putz,R., und Pabst,R. 20.
Auflage. München: Urban &
Schwarzenberg, 1993**
- **Netter: Interactive Atlas of Human
Anatomy. Windows Version 2.0**