# Head – axial projection

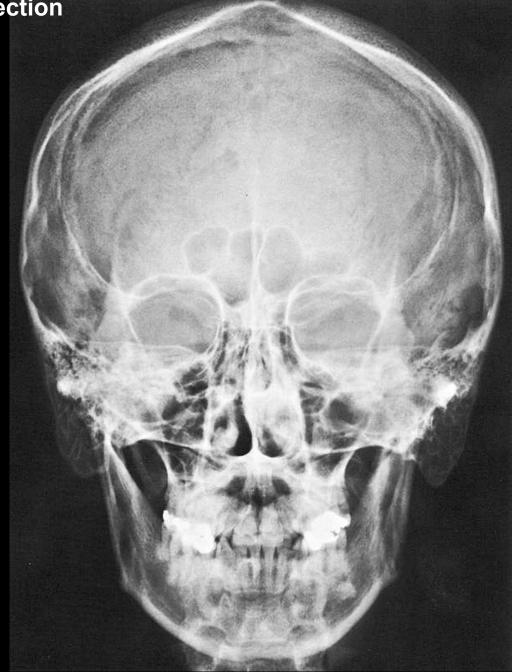

## Head – lateral projection

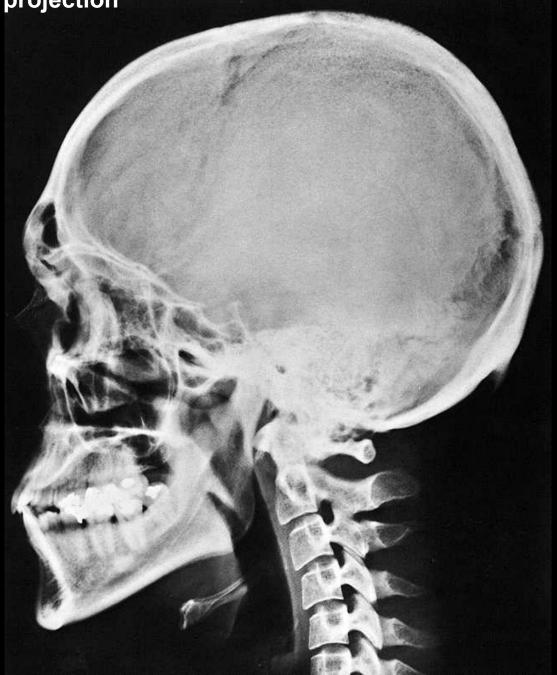

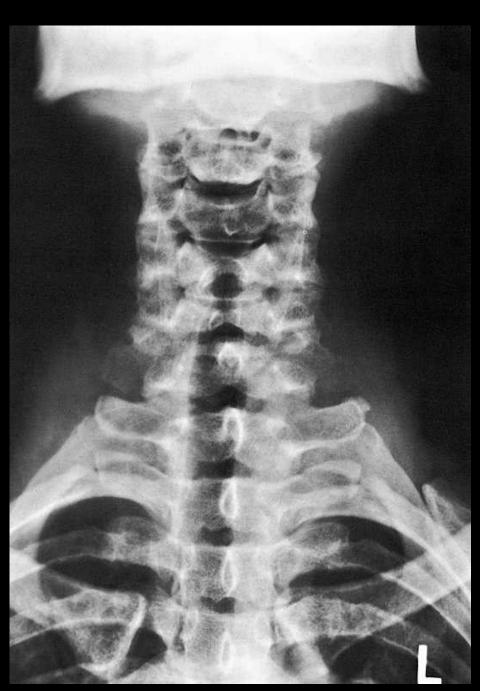

Cervical part of the spine: axial and lateral projection

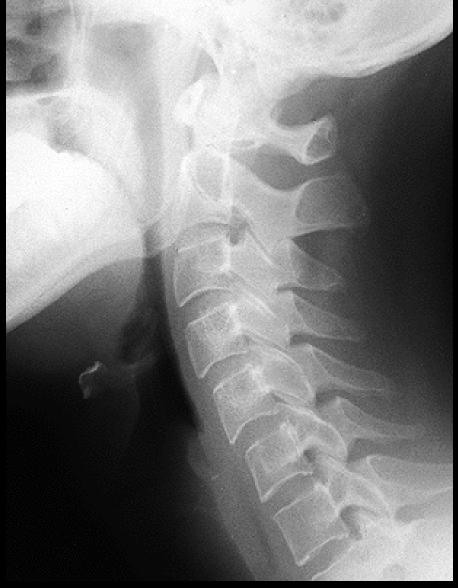

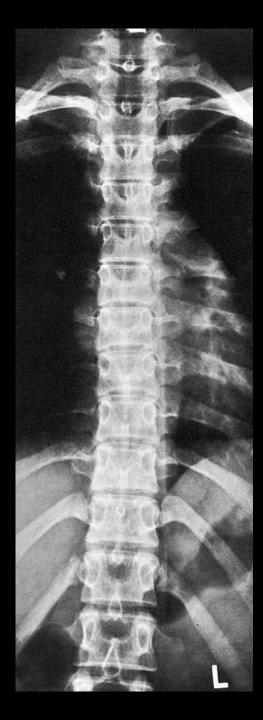

#### Thoracic part of the spine: axial and lateral projection

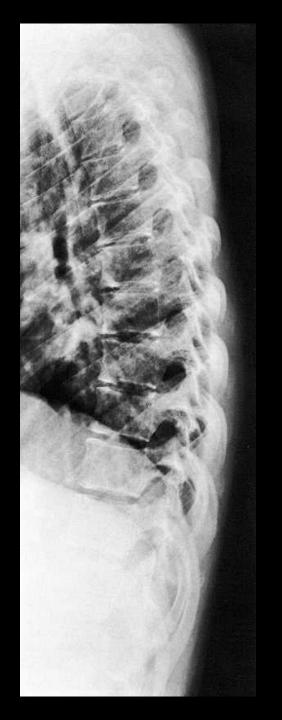

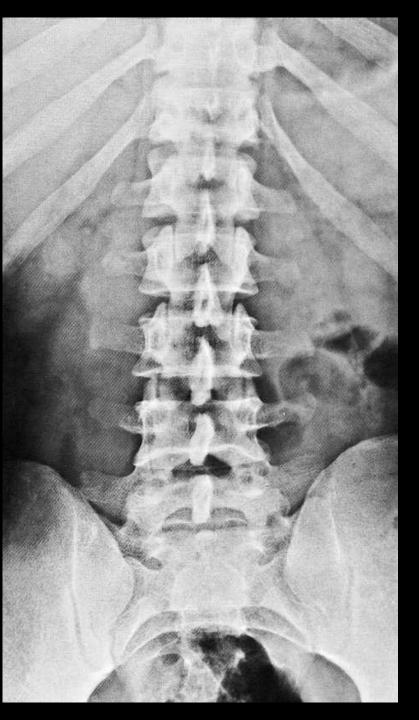

Lumbar part of the spine: axial and lateral projection

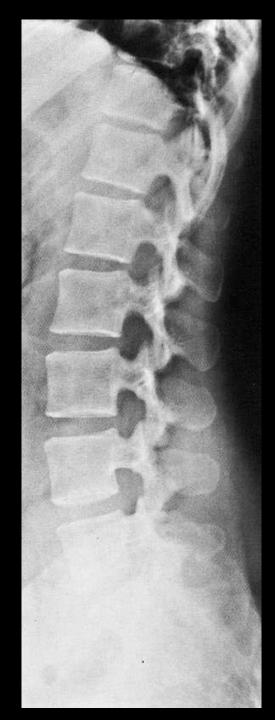

### Pelvis

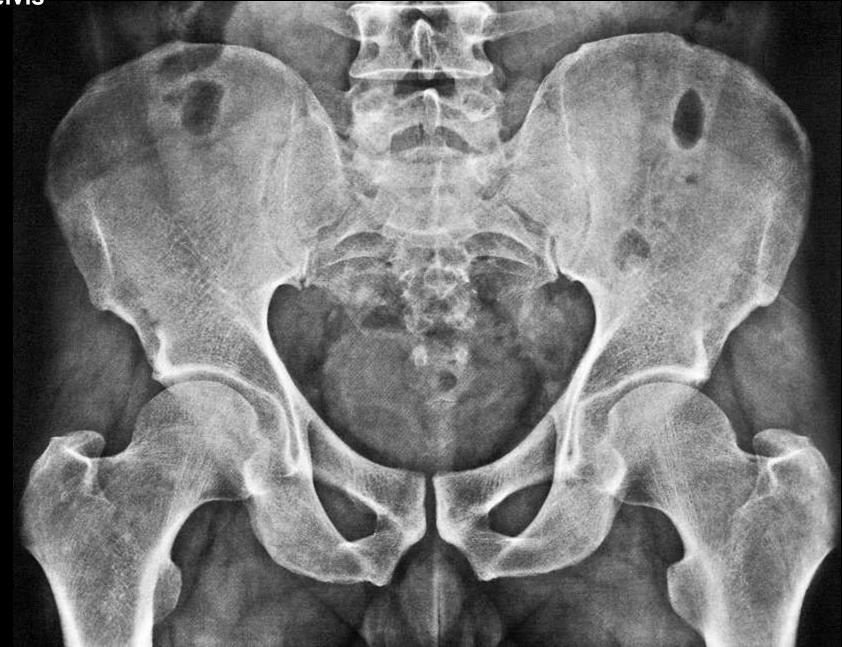

Knee joint: axial and lateral projection

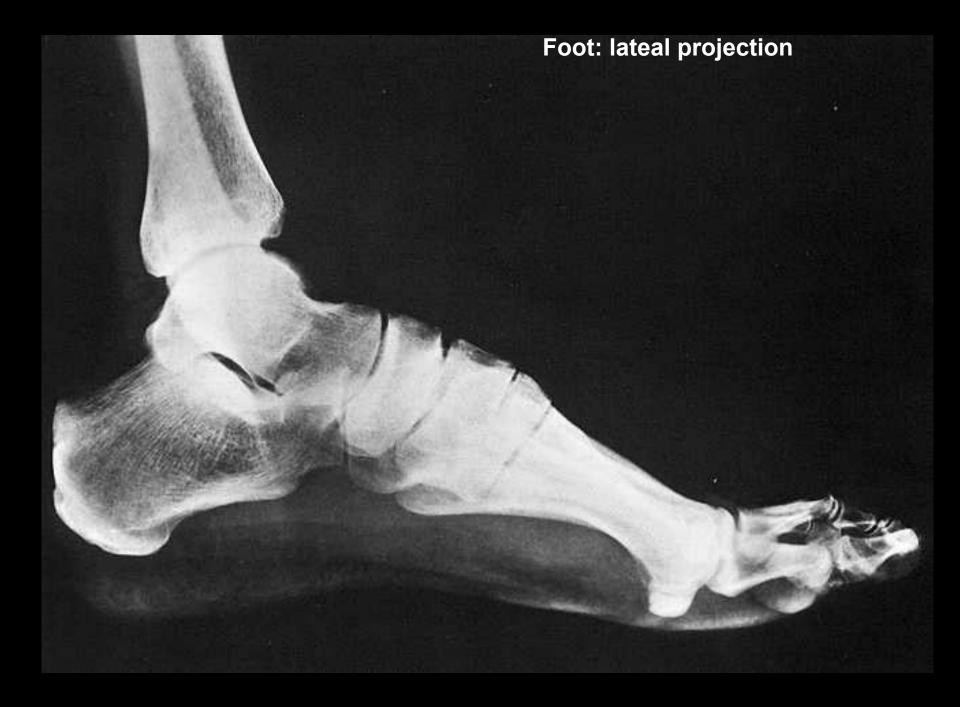

## Foot: dorsoplantar projection

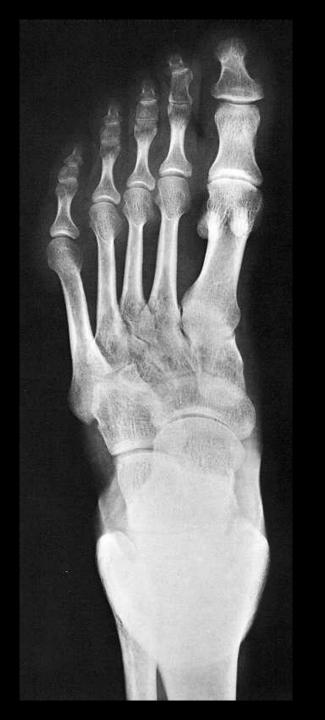

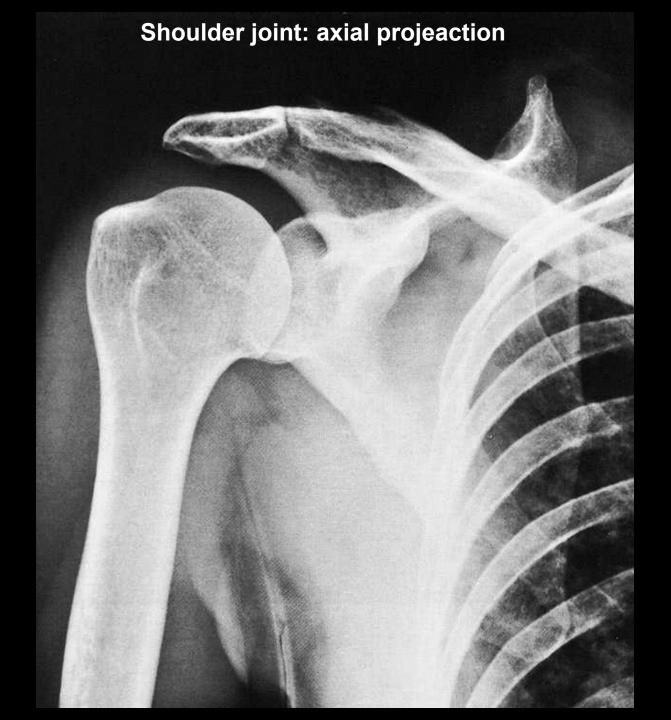

### Elbow joint: axial and lateral projection

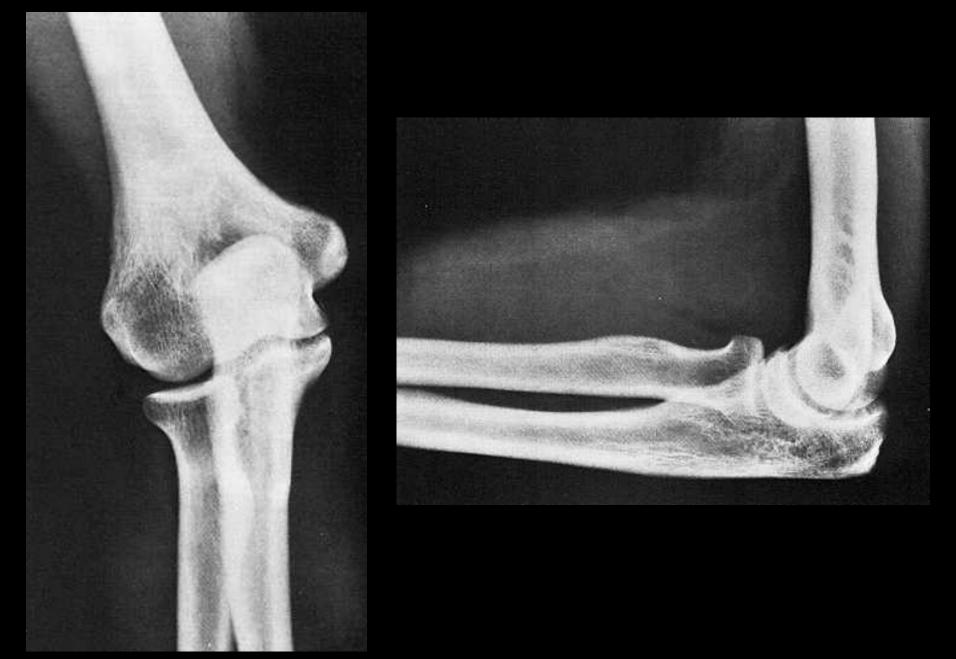

### X-ray of an child's hand and wrist

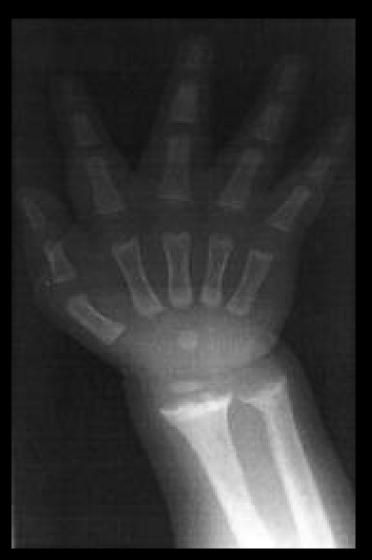

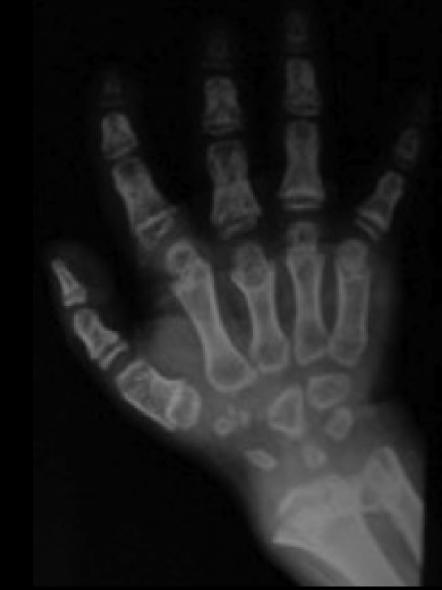

### X-ray of an adult's hand and wrist

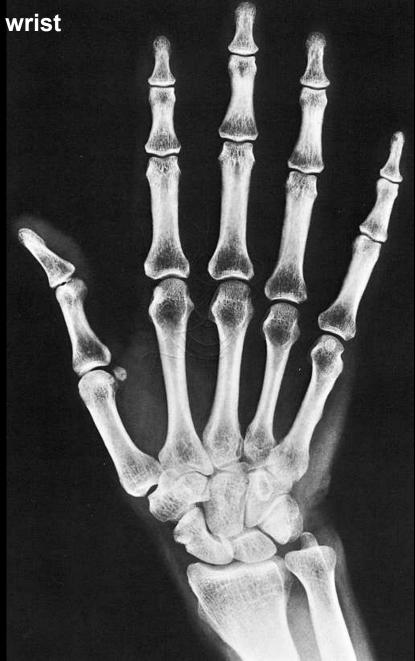

### X-ray of the chest

