Parasites (protozoa, helmintes, arthropoda)

I. Protozoa

- Giardia intestinalis
- **Patogenicity:** watery diarrhea
- Therapy: metronidazol

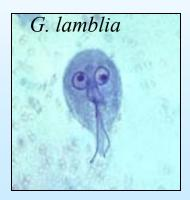

- Dg.: cysts + trofozoits in stool, trofozoits in duodenal fluid
- **Epidemiology:** contaminated water



Trichomonas vaginalis

Patogenicity: kolpitis, uretritis
Therapy: metronidazol
Epidemiology: STD
Dg.: native - CAT medium
/Gram – Giemsa staining (MOP V)

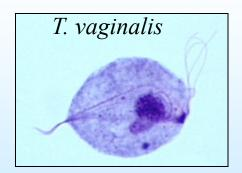

Entamoeba histolytica

2 forms: invasive (magna) and non-invasive (minuta)
 <u>Pathogenicity:</u> invasive form damages intestine and causes dysenteric diarrhea, liver absces

Therapy: metronidazol

<u>Dg.</u>: microscopy, cultivation



Trypanosoma cruzi

Patogenicity: Chagas disease Therapy: benzonidazol, insecticids Epidemiology: bug

<u>Dg.</u>: blood smear, serology

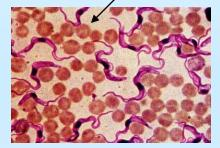

T. brucei

sleeping sickness pentamidin, suramin fly tse-tse (*Glossina*)

blood smear

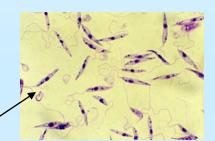

Leishmania sp.

Patogenicity: Old and New world – skin and visceral forms (kala azar, dum dum etc.)

Therapy: amphotericin B, Sb (antimon)

Epidemiology: *Lutzomya, Phlebotomus*

Dg.: cultivation, biopsy, serology in visceral form

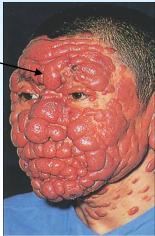

Toxoplasma gondi

Epidemiology and life cycle: infection via oocyst from cats dung or tissue cyst from host meat (pig). Human ingest cyst and parasite migrates to tissues + forms cysts in these tissues

Pathogenicity: elevated temperature, torpidity, enlargement of lymph nodes, in pregnant leads to malformation and abortion

<u>Therapy + prevention</u>: spiramycin – pyrimethamin, cooked meat, pregnant screening

Dg.: indirect – KFR, ELISA (IgA, IgG)

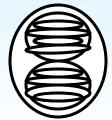

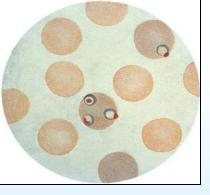

Plasmodia (P. falciparum, P. malariae,

P. vivax, P. ovale)

Pathogenicity: malaria

- **Symptoms:** freezing, shakes, fever, swelling patient feels better until the next attack. Sometimes occurs also anemia, kidney damage or CNS (depends of plasmodium type)
- **Epidemiology:** transfer via mosquito Anopheles, difficult life cycle
- **Therapy:** chlorochin, primachin, meflochin, chinin, atremisins etc., prophylaxis before travelling to malaric areas
- **Dg.:** thick **blood drop** stained with Giemsa-Romanovsky, fluorescence microscopy, PCR

II. Helmints (trematodes, taenia, nematodes)

Taenia saginata (taenia, tapeworm)

Morphology + life cycle: human ingests slack cooked beef (cysticercus), maturates in small intestine and form articles full of eggs, come out with stool and infect animals. From their bowels migrate to muscles and form cysticercus. Cycle repeats.

Symptoms: abdominal pain, vomiting, diarhea, tabitude

Dg.: eggs in stool, article observation (more branches womb)

Therapy: praziquantel, niklosamid

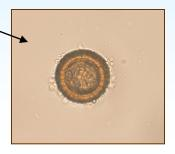

T. solium (tapeworm, taenia)

- Morphology and life cycle: human ingests slack cooked pork (cysticercus), maturates in small intestine and form articles full of eggs, come out with stool and infect animals. From their bowels migrate to tissues (muscles, spinal cord etc.) and form cysticercus. Infection from eggs is also possible, in this case rises cysticercus direct in human (human is a host as well as intermediate host). Cycle repeats.
- **Symptoms:** abdominal pain, vomiting, diarhea, tabitude, cysticercus headache, pain in muscles, eye damage...

Dg.: eggs in stool, article observing (less branches womb), cysticercus: serology – ELISA, WB, CT, PCR

Therapy: praziquantel, niklosamid

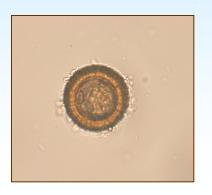

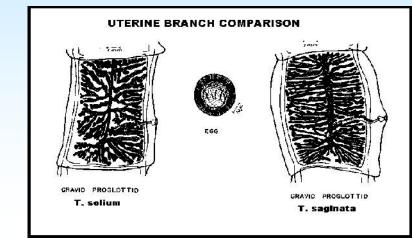

Echinococcus granulosus

Morphology: tapeworm of dogs. Egg come out of dog, is ingested by human, in bowel come out larva, migrates to liver/lung/brain where changes to cyst

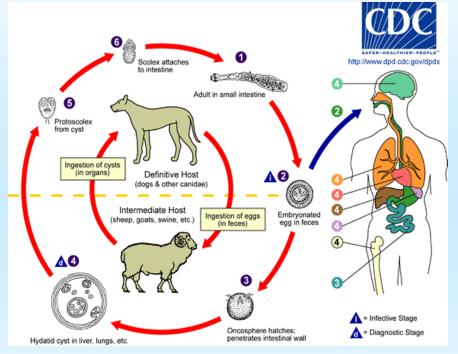

Symptoms: damage organe function – most frequently liver function, cyst rupture - anaphylactic shock

<u>Therapy:</u> killing with formalin + surgical removement, albendazol <u>Dg.:</u> indirect – KFR, ELISA, SONO, CT

Nematodes

Enterobius vermicularis (pinworm)

Morphology: ingestion of infectious eggs, live in large intestine, female put eggs in perianal area

Symptoms: restless children, vomiting, intensive claw

Therapy: pyrvinium, prevention - hygiene

<u>Dg.</u>: eggs on sticky tape (lepex)

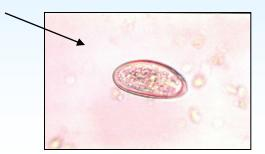

Ascaris lumbricoides (roundworm)

<u>Morphology:</u> ingest of eggs, in bowel larva come out, migrates to lungs, expectorate and get down, maturate in intestine

Symptoms: depends on life cycle – cough, tiredness, pressure on chest, digestive

problems, loss of appetite <u>**Dg.:**</u> intestinal phase- eggs in stool, penetration to tissue - ELISA <u>**Therapy:**</u> mebendazol, pyrantel

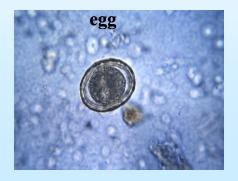

Trichinella spiralis (trichina)

Morphology: ingest of uncooked meat with encysted larvas, larvas free themselves in digestive tract, where maturate. An adult female bear larvas and they migrate into muscles, where form cysts

Symptoms: intestinal phase - vomiting, pain in muscles **Therapy:** mebendazol

Dg.: ELISA, WB, muscle tissue biopsy

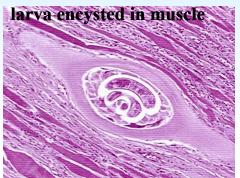

III. Ectoparasites - arthropods

Serve as vehicle of infection

Ixodes ricinus (dog tick) - boreliosis, tick born encephalitis etc.

Neotrombicula autumnalis - autumn rash

Sarcoptes scabiei - scabies

Pediculus capitis (hair lice), P. humanus – spotted fever, Phtirus pubis (crab louse)

Mosquitos (Anopheles – malaria, Aedes aegypti – yellow

fever)

Flea, bug etc.



