Angulus costae, caput costae, tuberculum costae



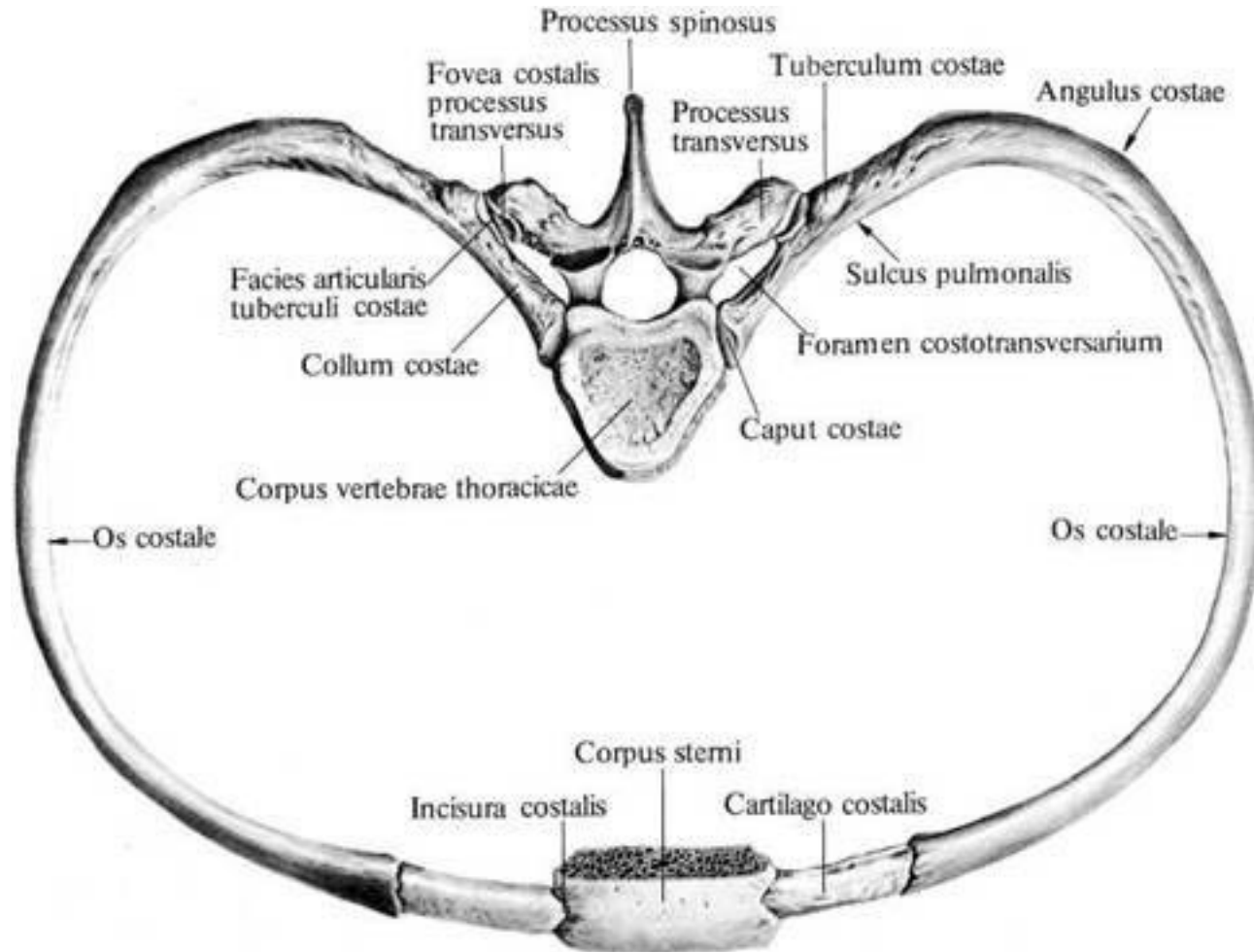

Isthmus aortae



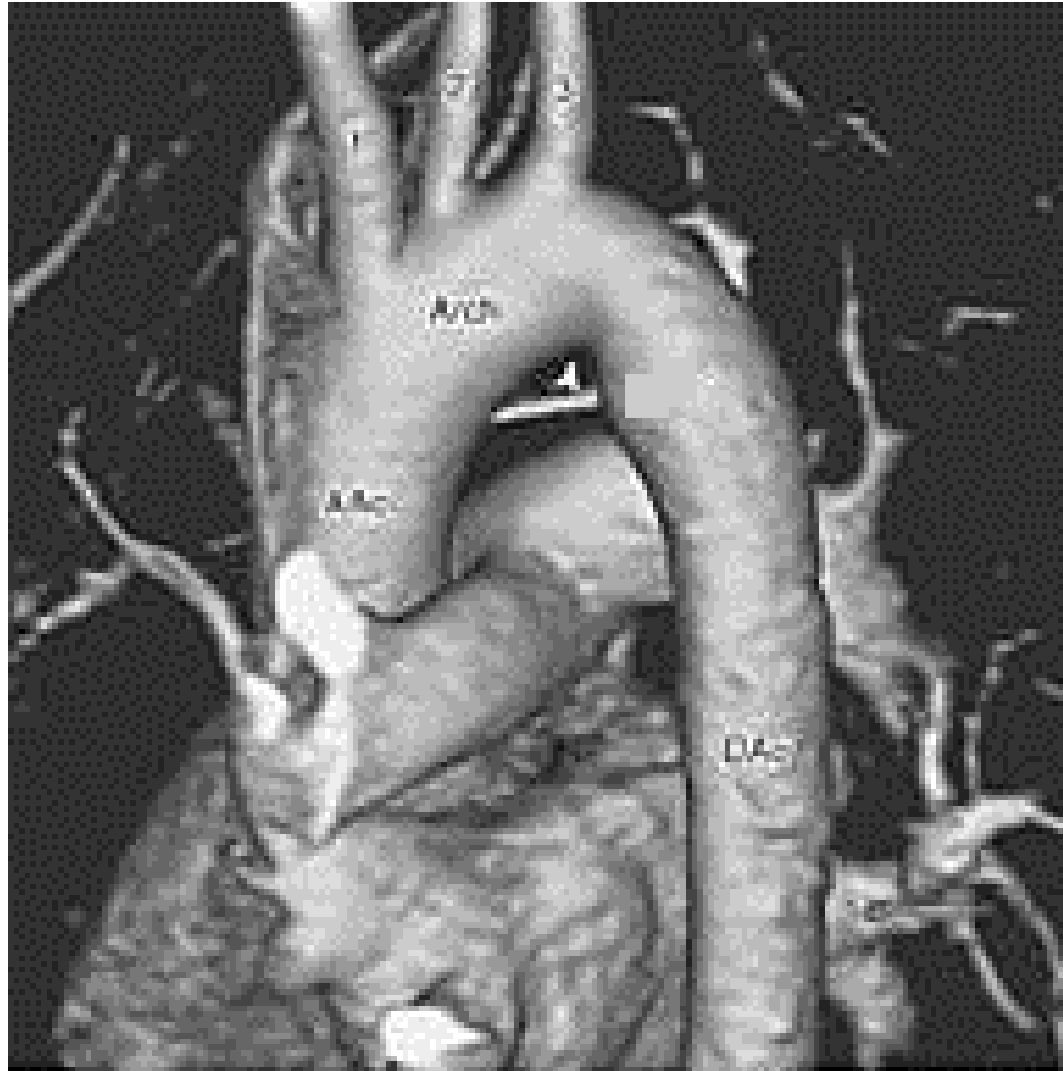

Ala nasi



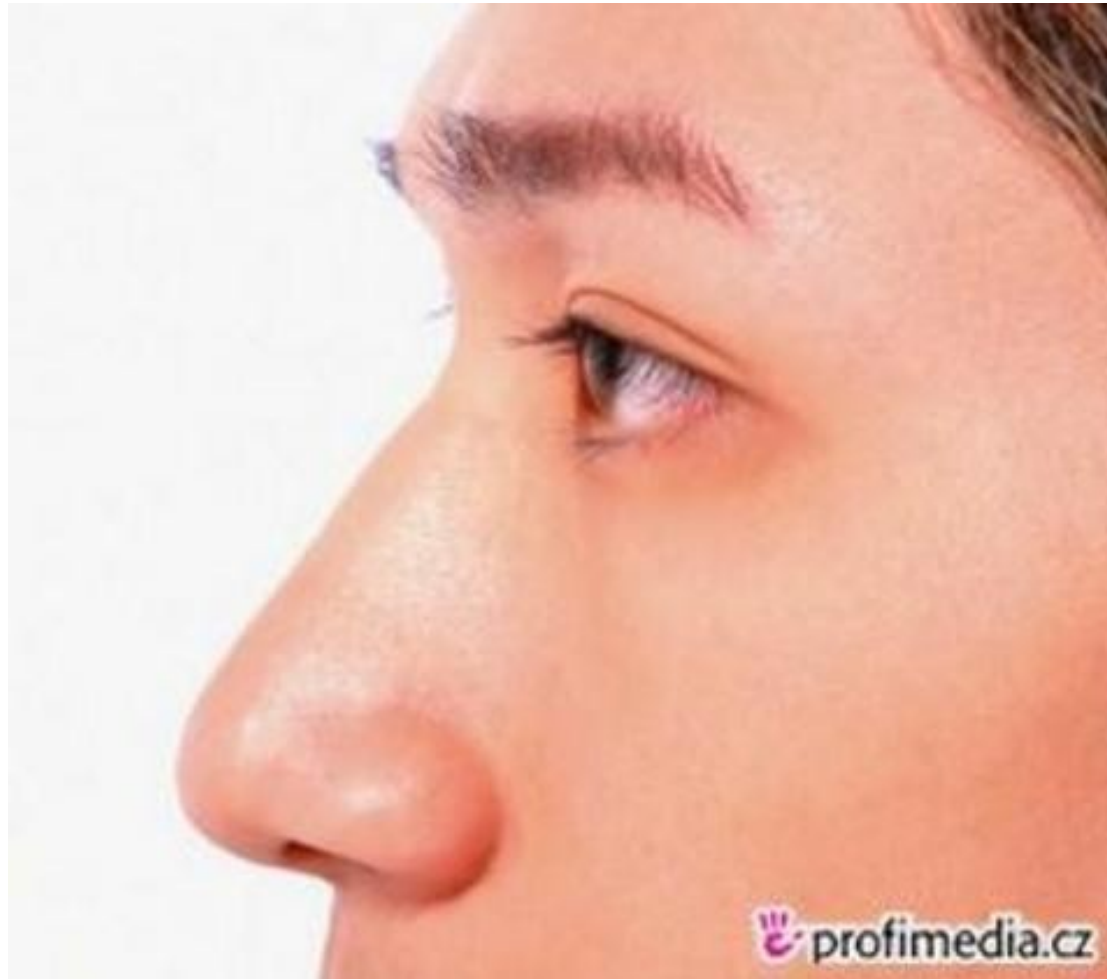

Fundus gastricus



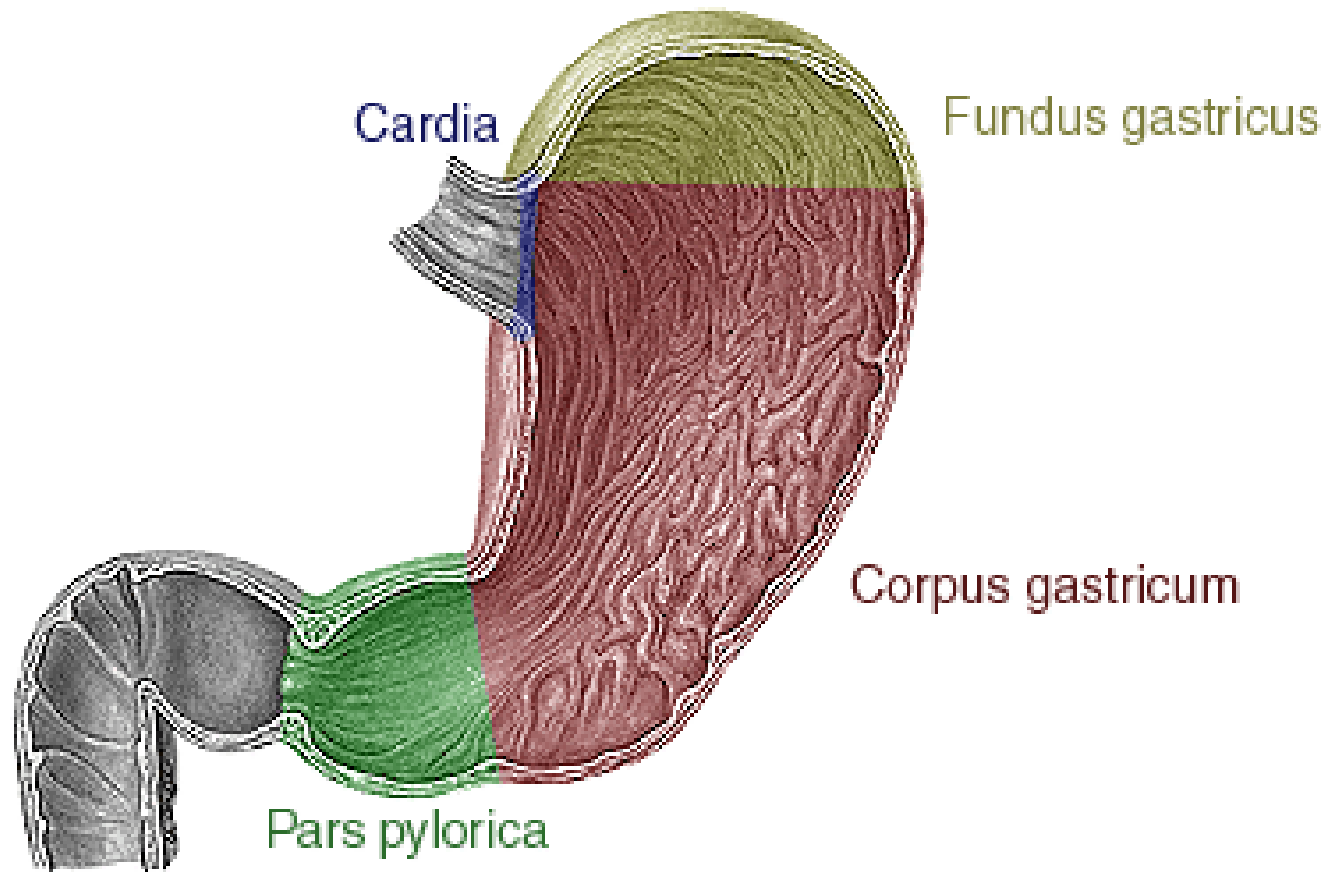

Condylus humeri, fossa olecrani



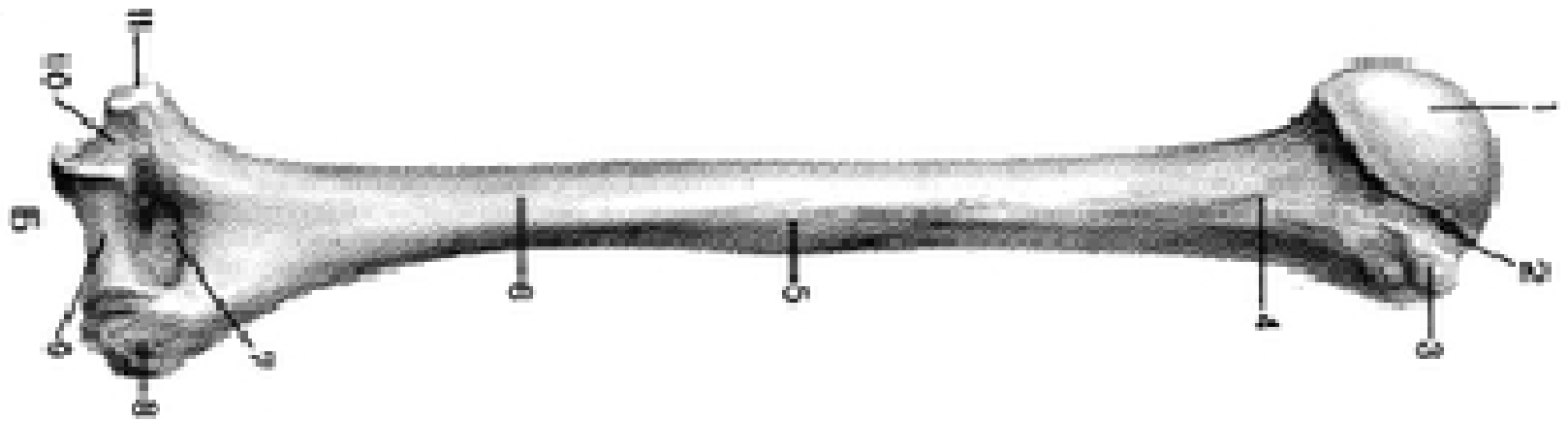

Nucleus ruber

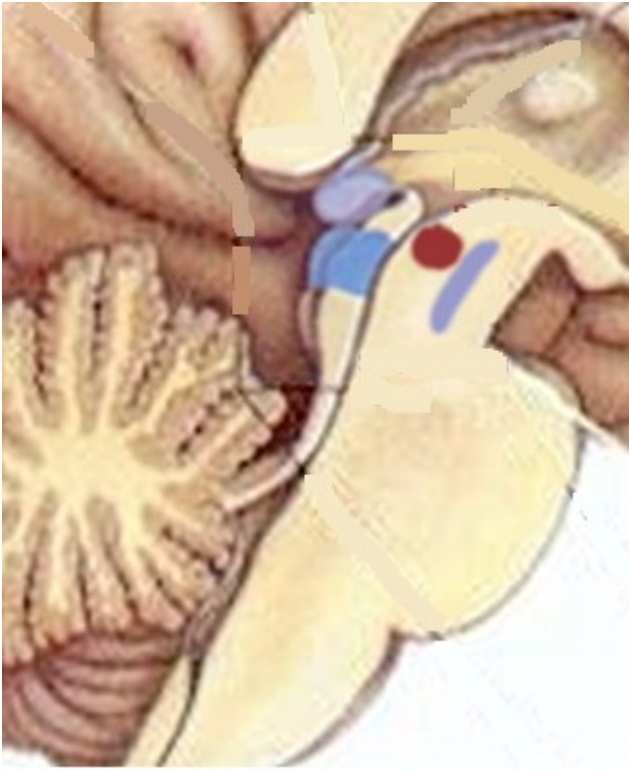

nucleus ruber

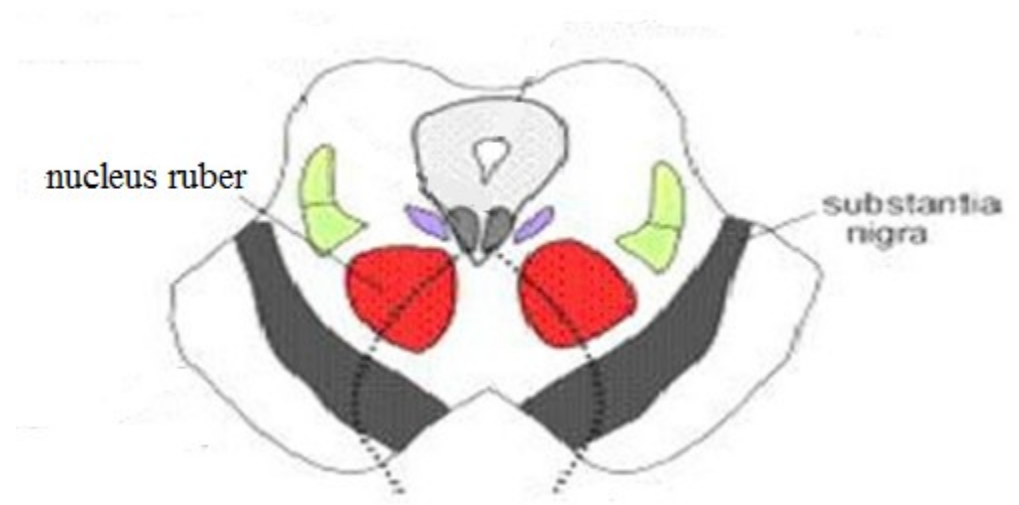

substantia nigra

Collum radii



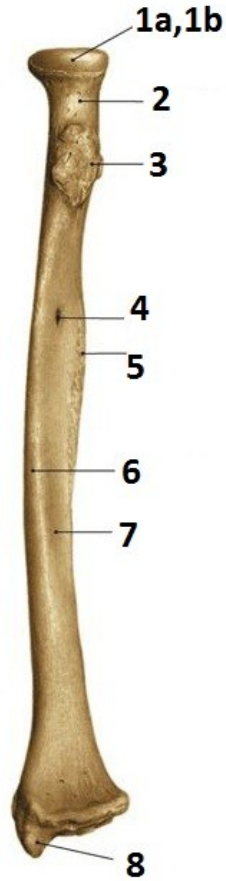

ventral



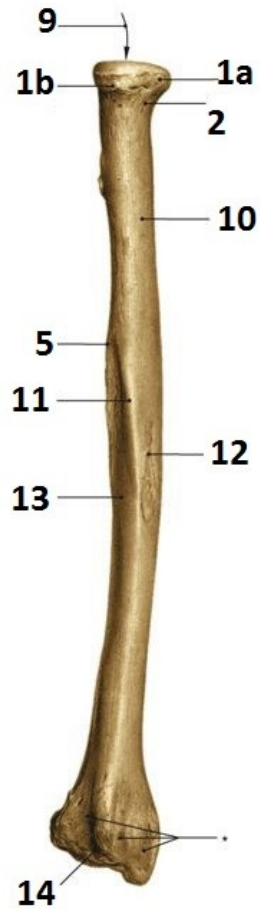

dorsal

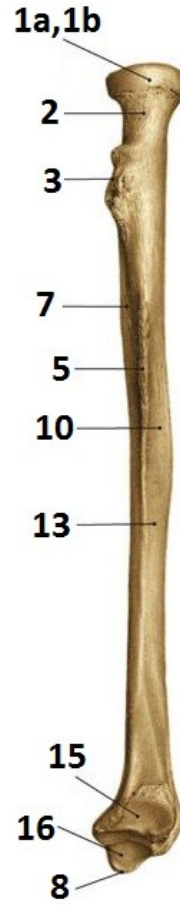

ulnar view

Olecranon



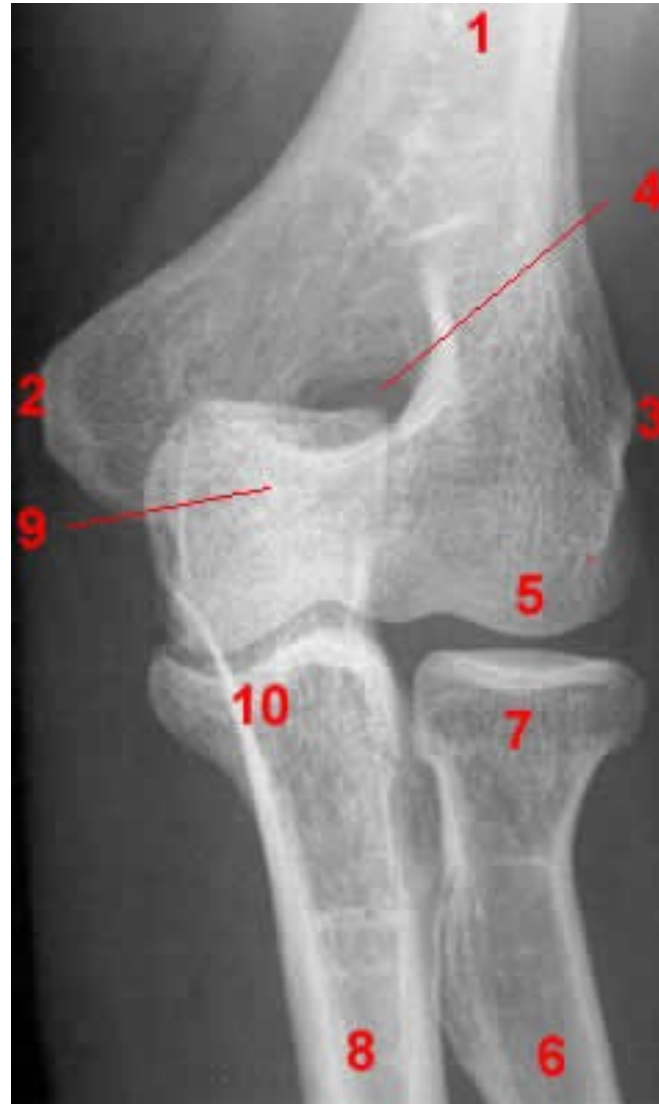

Calculus felleus



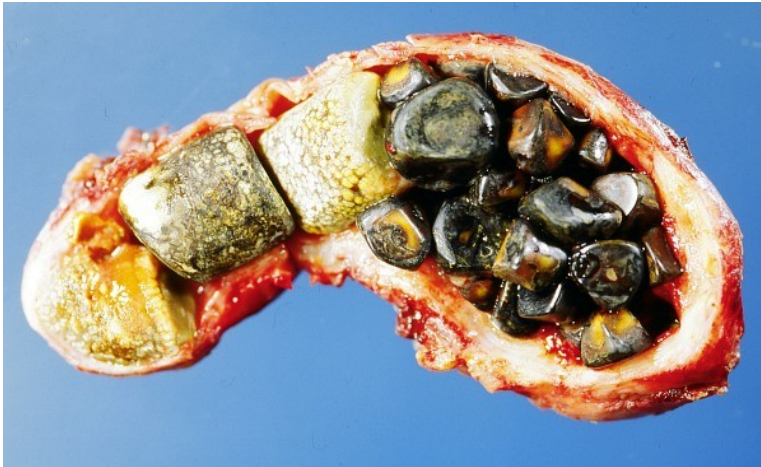

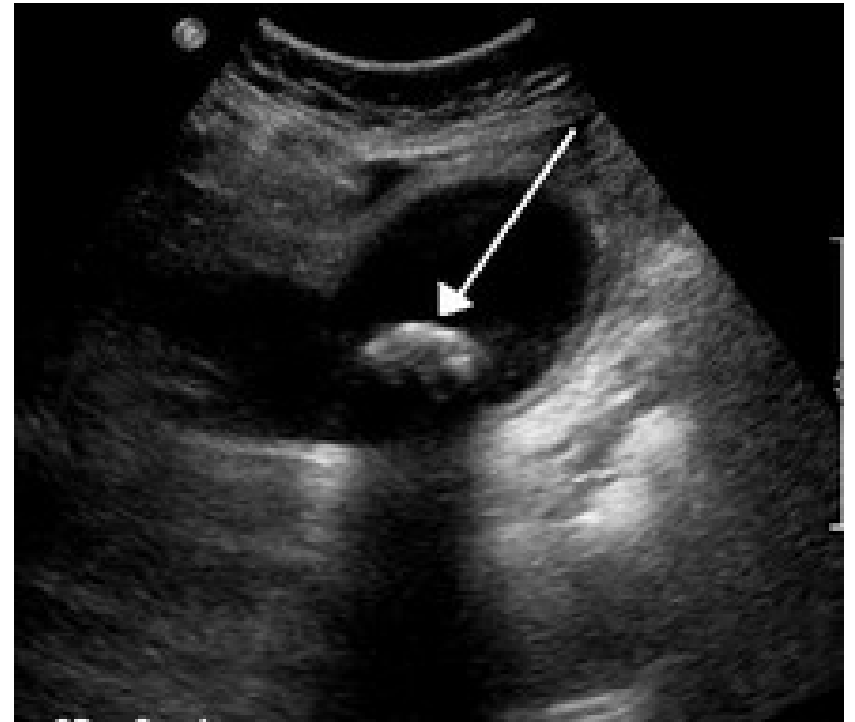

Talus



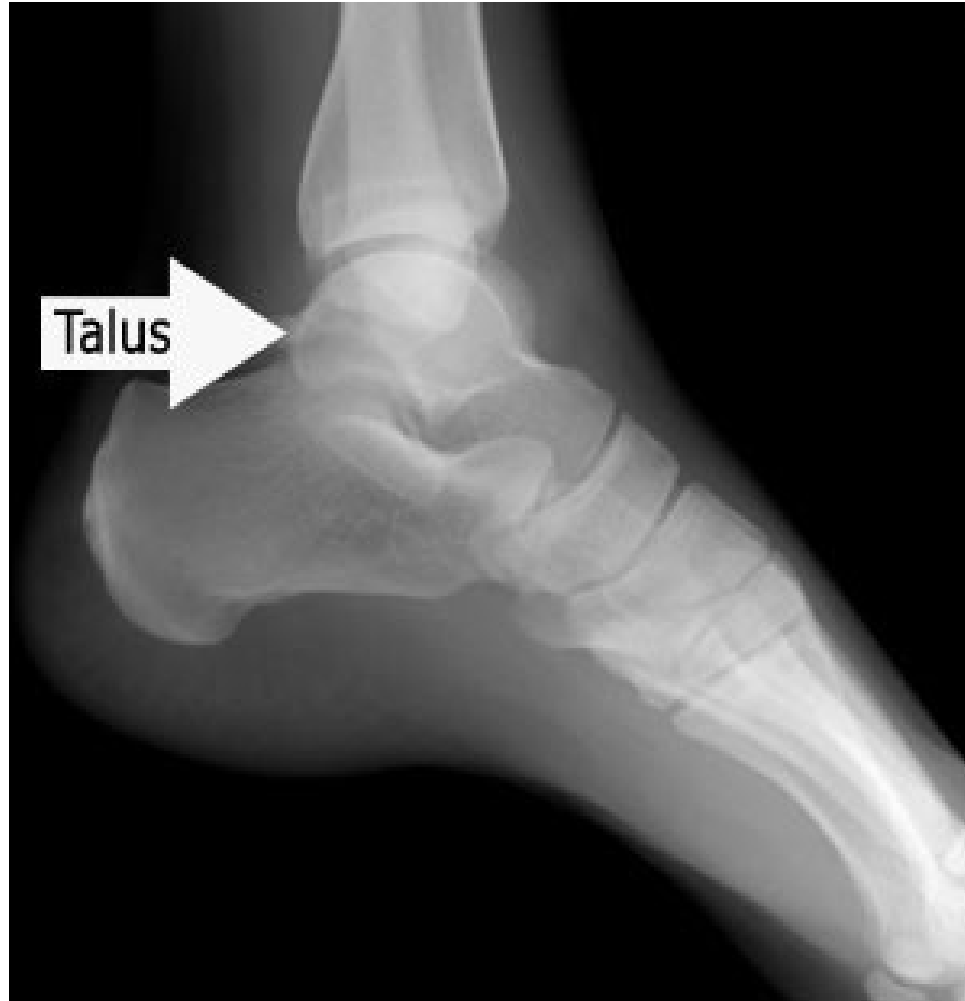

Furunculus



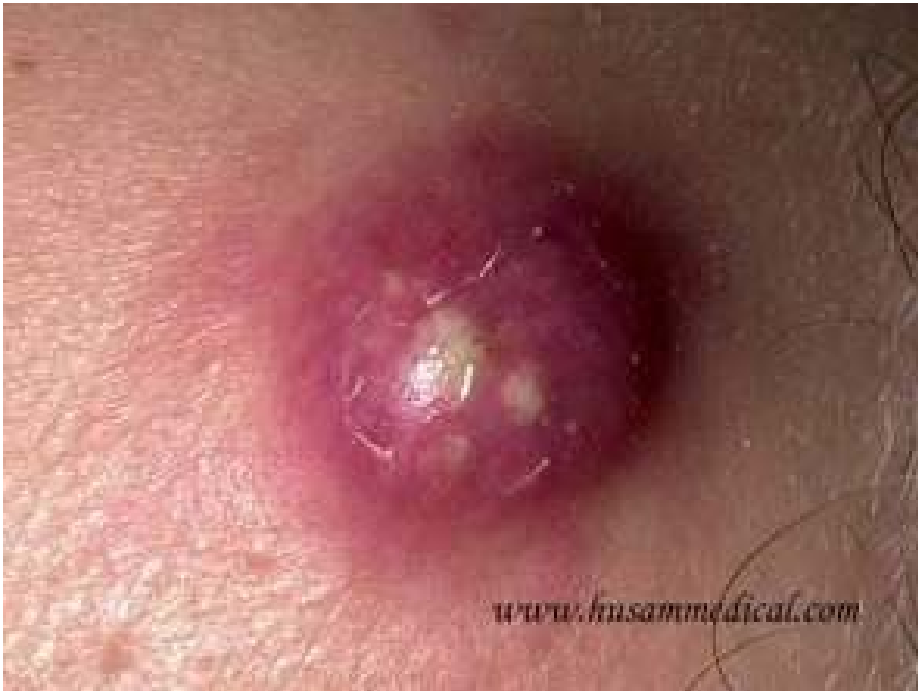

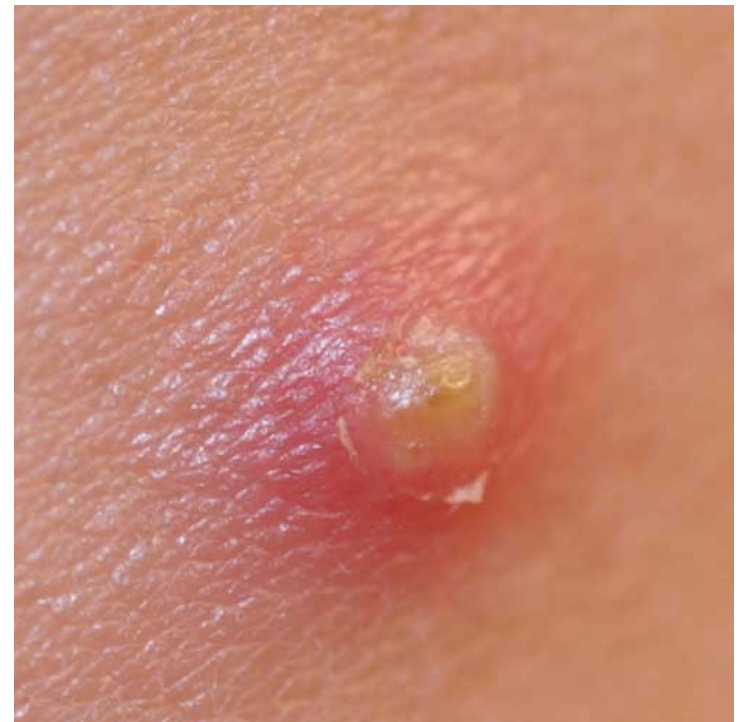

Ricinus communis



Sambucus nigra



<http://botanika.wendys.cz>