

### Laesio

### Any damage of an organ or tissue that leads to its damaged function

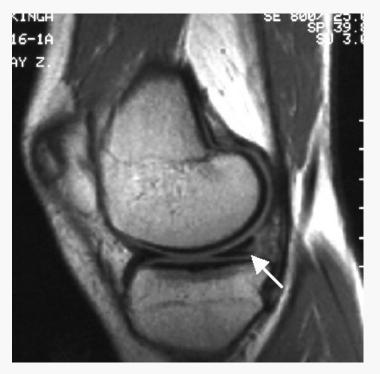

#### Torn meniscus

# Deformitas

### Permanent bodily malformation of the shape of and organ or part of the body

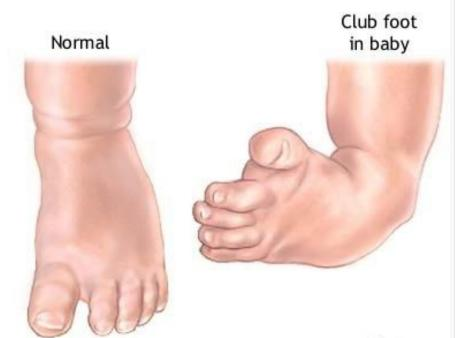



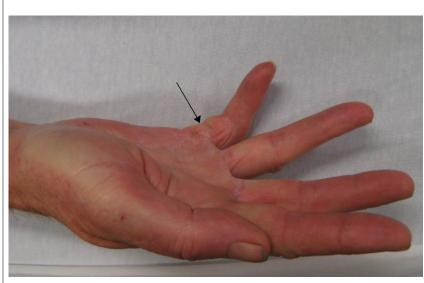

Laesio – ligamentum – musculus – flexor – digitus – quintus– manus – latus – dexter

ENDINGS?

Laesio ligamenti musculi flexoris digiti quintii manus lateris dextri

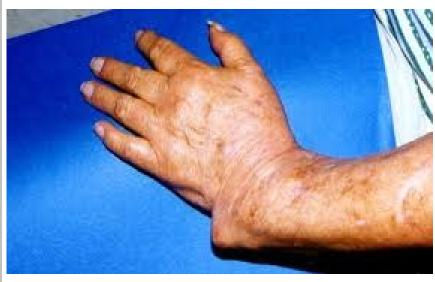

FORMULATE A DIAGNOSE: Deformitas antebrachii l. sin.

Derformitas antebrachii lateris sinistri

# Laceratio, onis, f. = vulnus lacerum

A torn ragged wound. A wound produced by the tearing of body tissue. External lacerations may be small or large and may be caused in many ways, such as a blow from a blunt instrument, a fall against a rough surface, or an accident with machinery.

Lacerations within the body occur when an organ is compressed or moved out of place by an external or internal force.

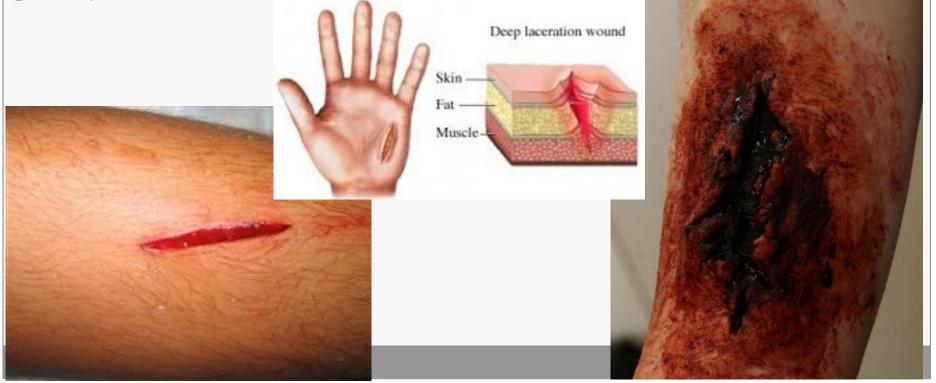

# Contusio, onis, f. = vulnus contusum

**Bruise wound**, an injury to tissues with skin discoloration and without breakage of skin. Blood from the broken vessels accumulates in surrounding tissues, producing pain, swelling, and tenderness, and the discoloration is the result of blood seepage just under the skin.

#### Haematoma

=Localized swelling filled with blood

#### Subdural Hematoma

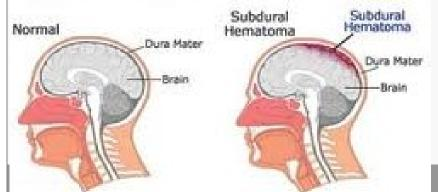

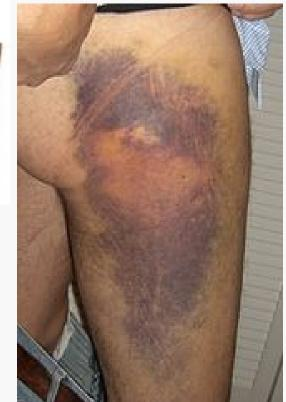

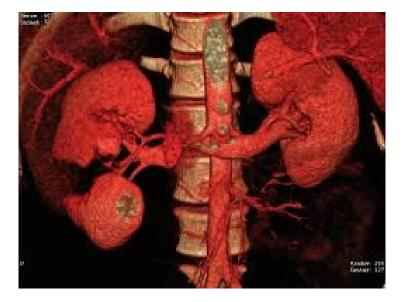

### ABBREVIATIONS? Laceratio renis l. dx.

(lateris dextri)

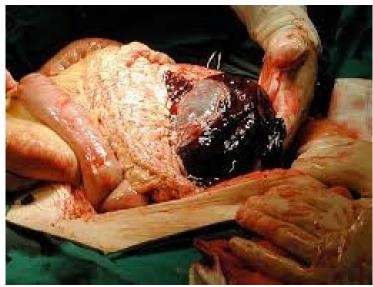

Contusio lienis

Mors ex

contusione lienis

### Vulnus contusolacerum

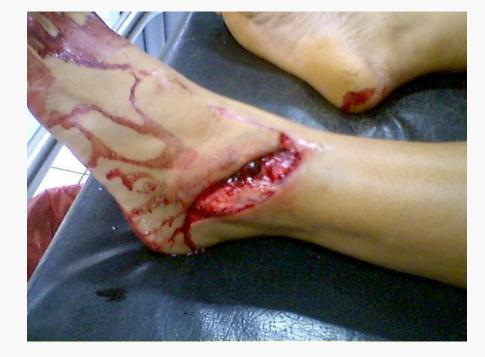

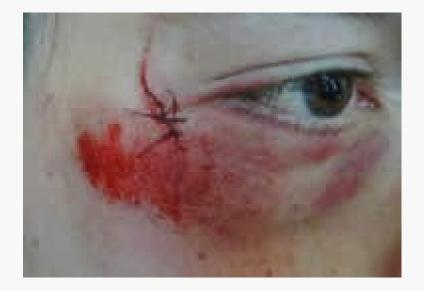

### Vulnus morsum

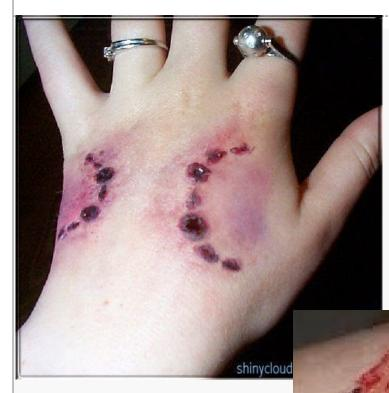

**Bite wound** – this wound is usually also contusolacerum (torn and bruise)

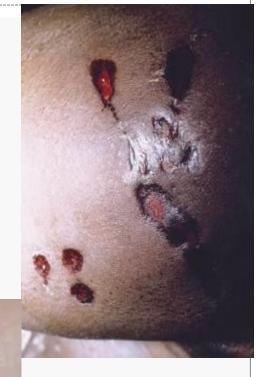

# Perforatio, onis, f.

#### **Perforation -**

#### Hole through the whole thickness of a tissue or membrane

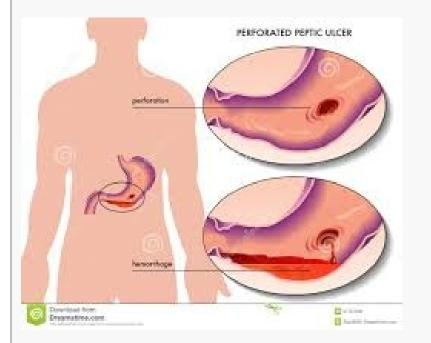

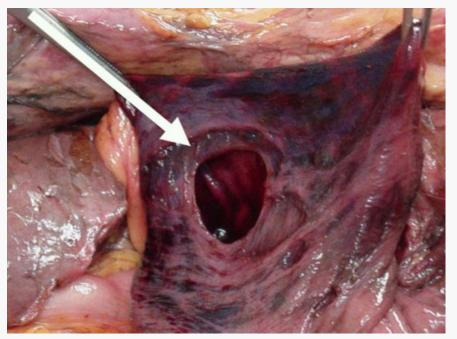

#### Perforatio fundi gastrici

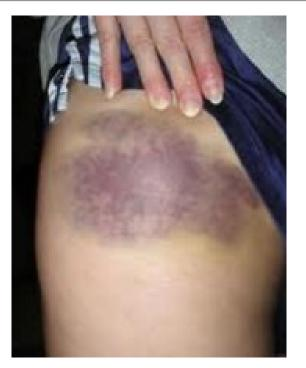

Contusio femor<u>is</u> later<u>is</u> dextr<u>i</u> cum haematomat<u>e</u>

### FILL IN MISSING ENDINGS

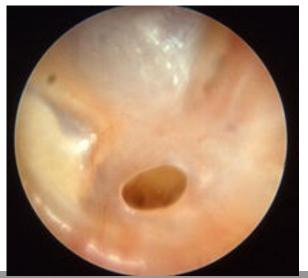

Perforatio membranae tympani

*Status post* p<u>erforationem membranae tympa</u>ni

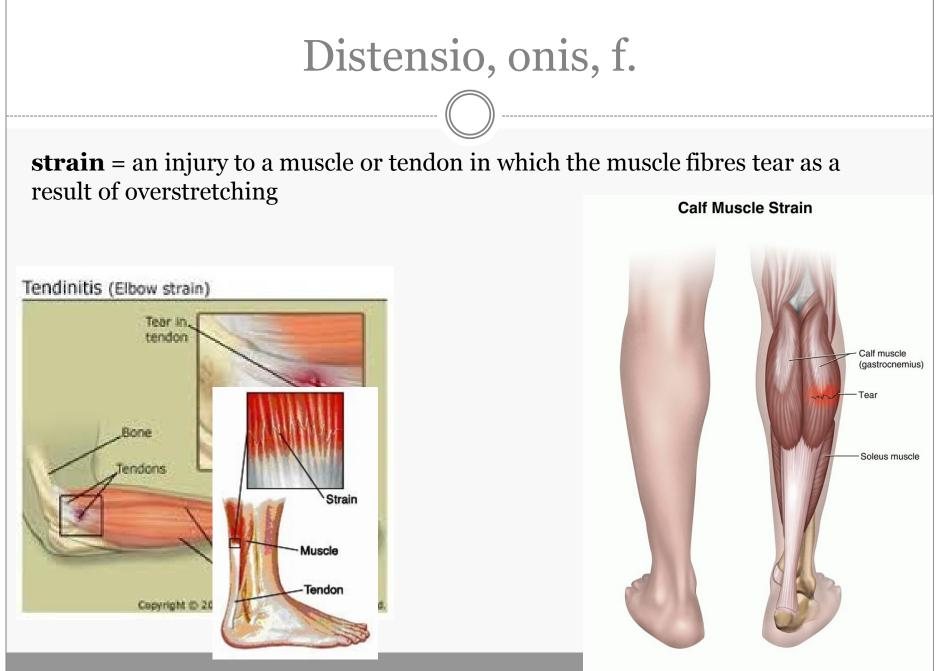

# Excoriatio, onis, f.

#### scrape

= skin surface removed

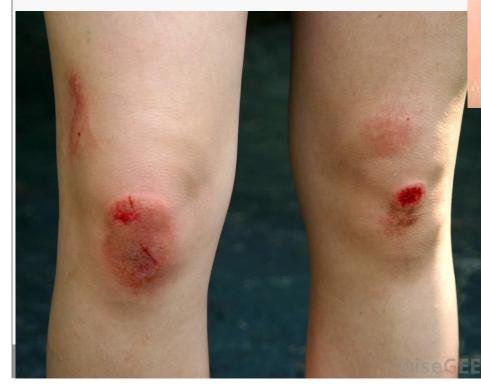

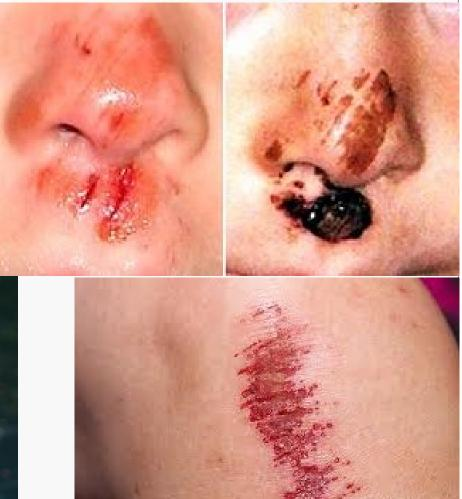

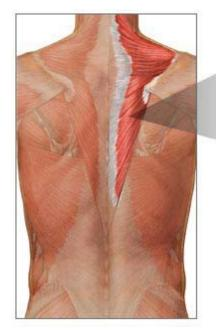

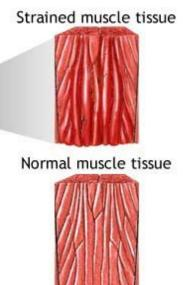

@ ADAM, Inc.

Musculus trapezius l. dx.

*Distensio* musculi trapezii lateris dextri

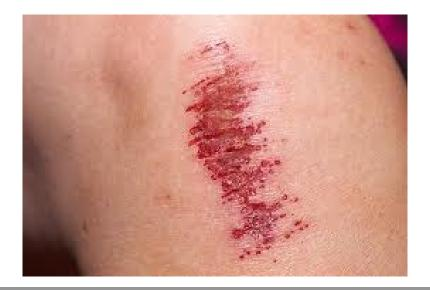

Excoriationes <u>faciei</u> (face), <u>manus</u> (hand) l. utr. et <u>genus</u> (knee)

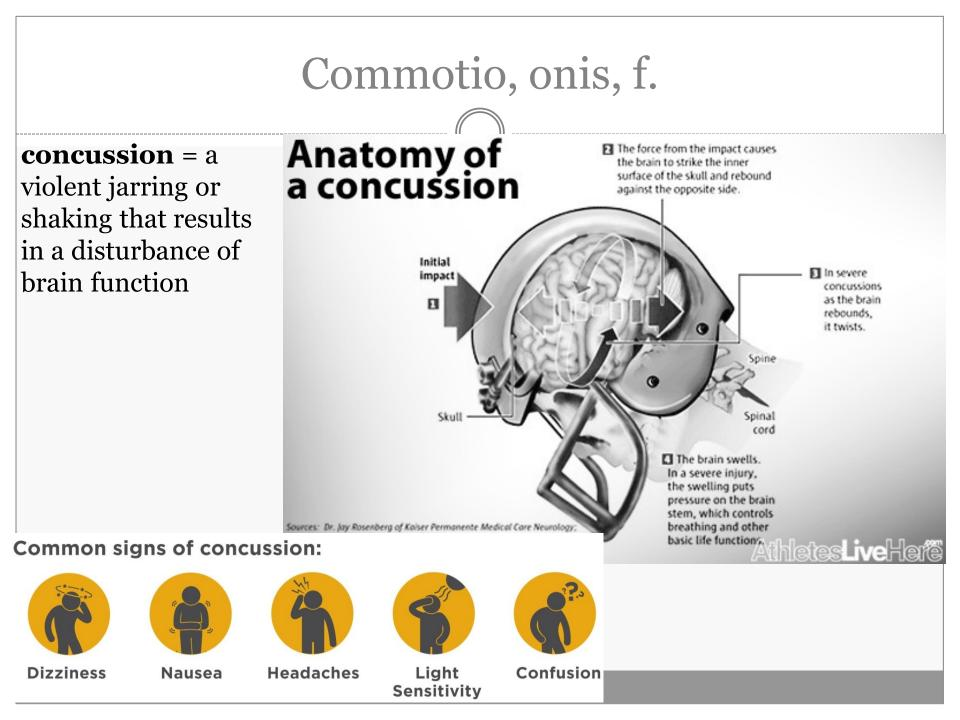

# Distorsio, onis, f.

**sprain, distorsion** =a joint injury in which some of the fibers of a supporting ligament are ruptured but the continuity of the ligament remains intact

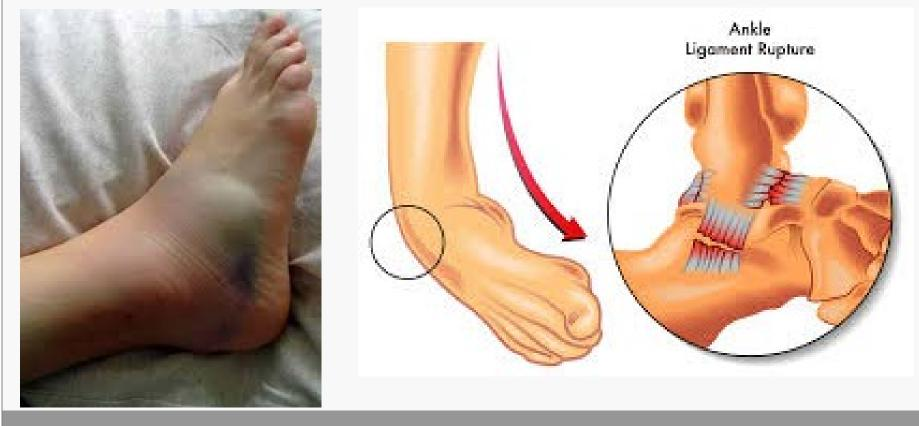

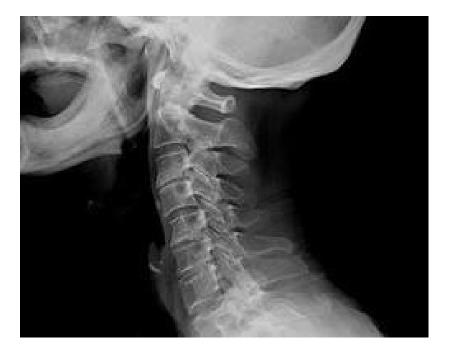

# Susp. distorsionis columnae vertebralis partis cervicalis

*Susp.* = ? suspicio = suspicion

### Luxatio, onis, f.

### **Luxation** = displacement of a bone from a joint

Luxation du genou

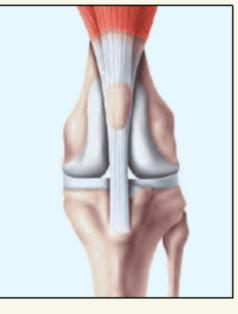

Normal patellar alignment. The patella and quadriceps are in alignment and the patella is seated in the groove.

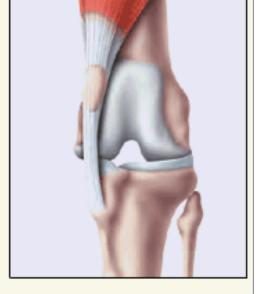

Medial patellar luxation. The quadriceps and patella are medial to the trochlear groove and the tibia is rotated medially.

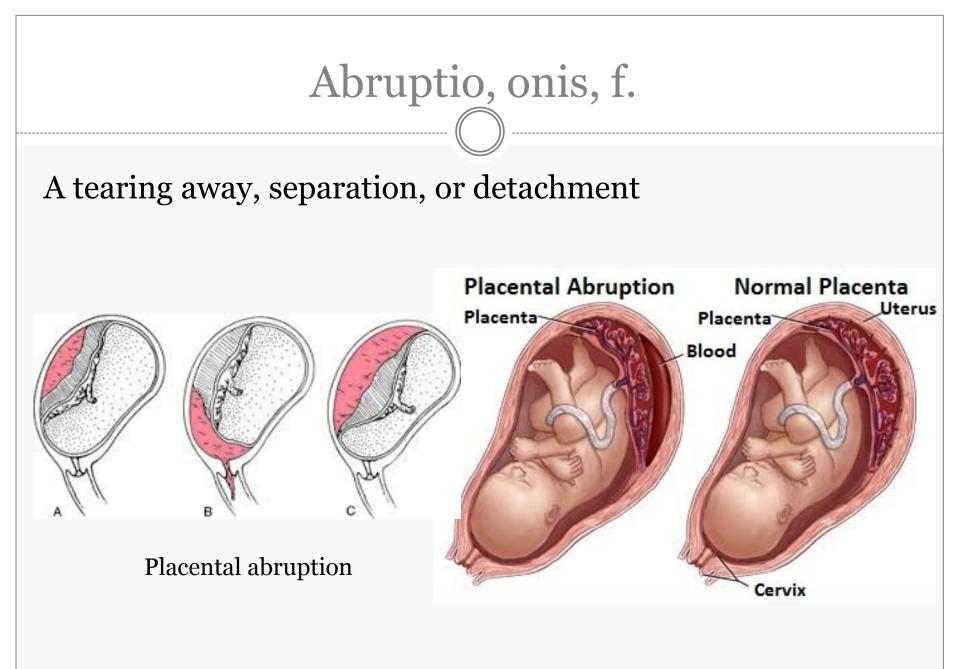

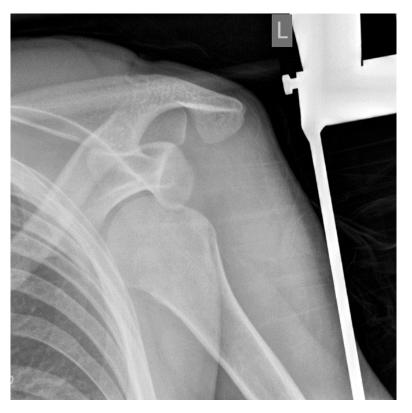

### humeri | sinistri | fractura | luxatione | cum | lateris

### PUT IN THE CORRECT ORDER

fractura humeri lateris sinistri cum luxatione

# Combustio, onis, f.

#### burn wound

Epidermis

Dermis

Subcutaneous

Muscle



Superficial (first degree) burn

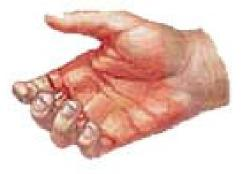



Partial thickness (second degree) burn

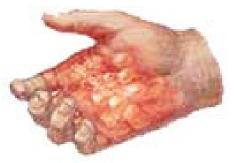

Full thickness (third degree) burn

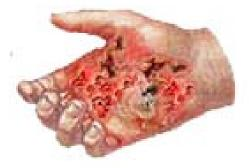

# Combustio, onis, f.

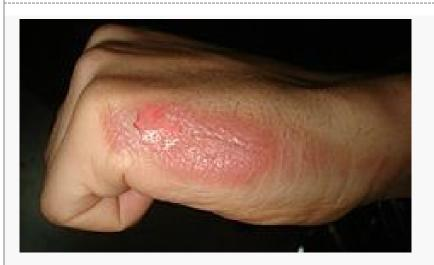

#### 2<sup>nd</sup> degree/grade burn

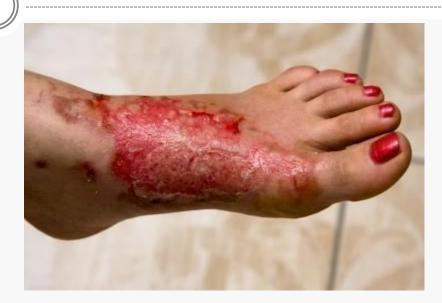

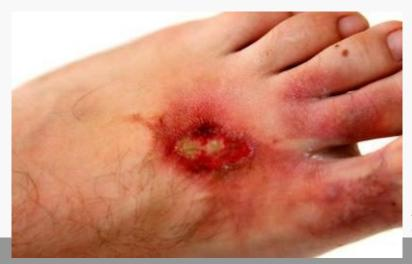

#### 3<sup>rd</sup> degree/grade burn

#### infected burn wound

-change in the color of the skin around the burn, swelling, strange odor, the wound sinks deeper into the skin and gets larger, green or yellow pus develops, a fever

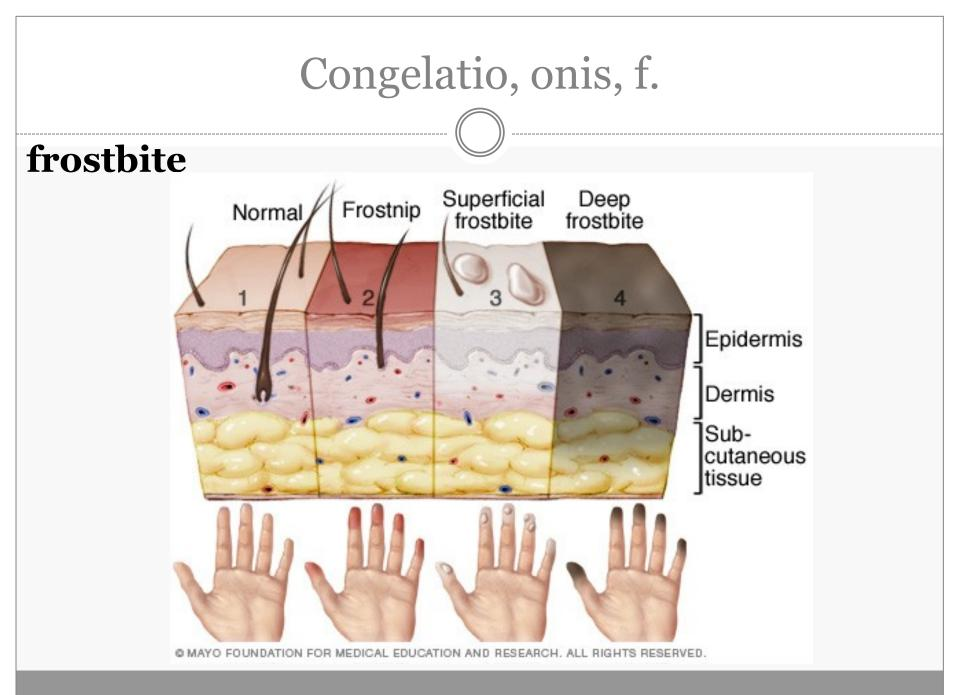

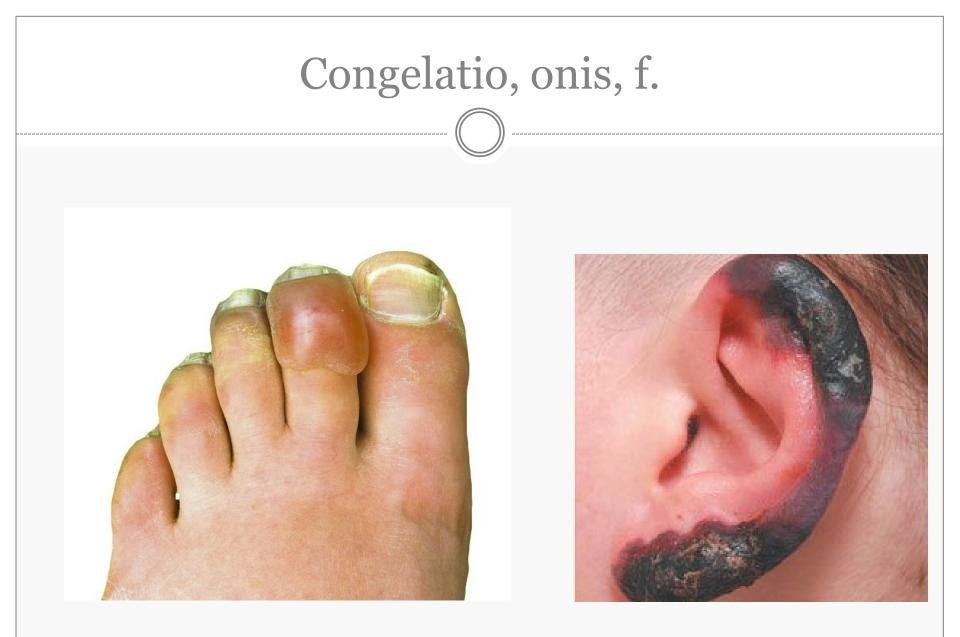

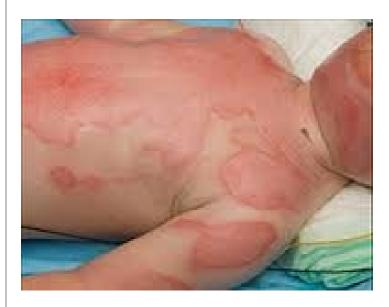

Combustio thoracis, cervicis et faciei

**PLURAL?** 

combustiones thoracis, cervicis et faciei

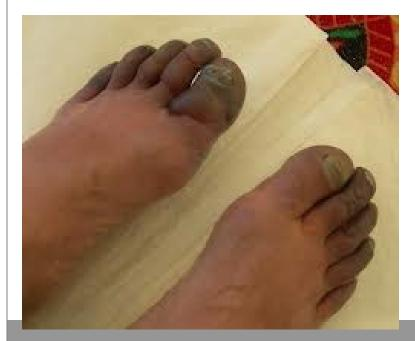

Congelationes extremitatum inferiorum gr. IV.

WHAT DOES "GR. IV." MEAN?