

**General oncology:
benign and malignant tumors.
Classification. Cancerogenesis.**

Markéta Hermanová

Neoplasia, tumor - definition

- „abnormal mass of tissue, the growth of which exceeds and is uncoordinated with that of the normal tissues and persists after cessation of the stimuli which evoked the change“ (Willis)
- Genetic and regulatory changes → functional dysregulation of proliferation that becomes autonomous + failure of the process of natural cell death
- Clonal proliferation/expansion of the transformed cell (tumors are monoclonal)
- Sporadic mutations in somatic cell or germline mutations

Carcinogenesis

- Multistep process at both phenotypic and genetic levels
- Nonlethal genetic damage (or mutation)
 - exogenic factors (radiation, chemicals, viruses,...)
 - endogenic factors (toxic radicals, genome instability, failure of DNA damage repair, chromosomal rearrangements,...)
 - germline mutations
- Clonal expansion of a single precursor cell that has incurred the genetic damage (tumors are monoclonal)

Targets of genetic damage

- The growth-promoting protooncogenes
(dominant; support of cell proliferation)
- The growth-inhibiting tumor suppressor genes
(recessive; inhibition of growth)
 - Gatekeepers (p53, RB)
 - Caretakers (genes involved in maintenance of genome integrity and DNA repair)
- Genes regulating the programmed cell death (apoptosis)
- Genes involved in DNA repair
- Oncogenic microRNA

Molecular basis of cancer



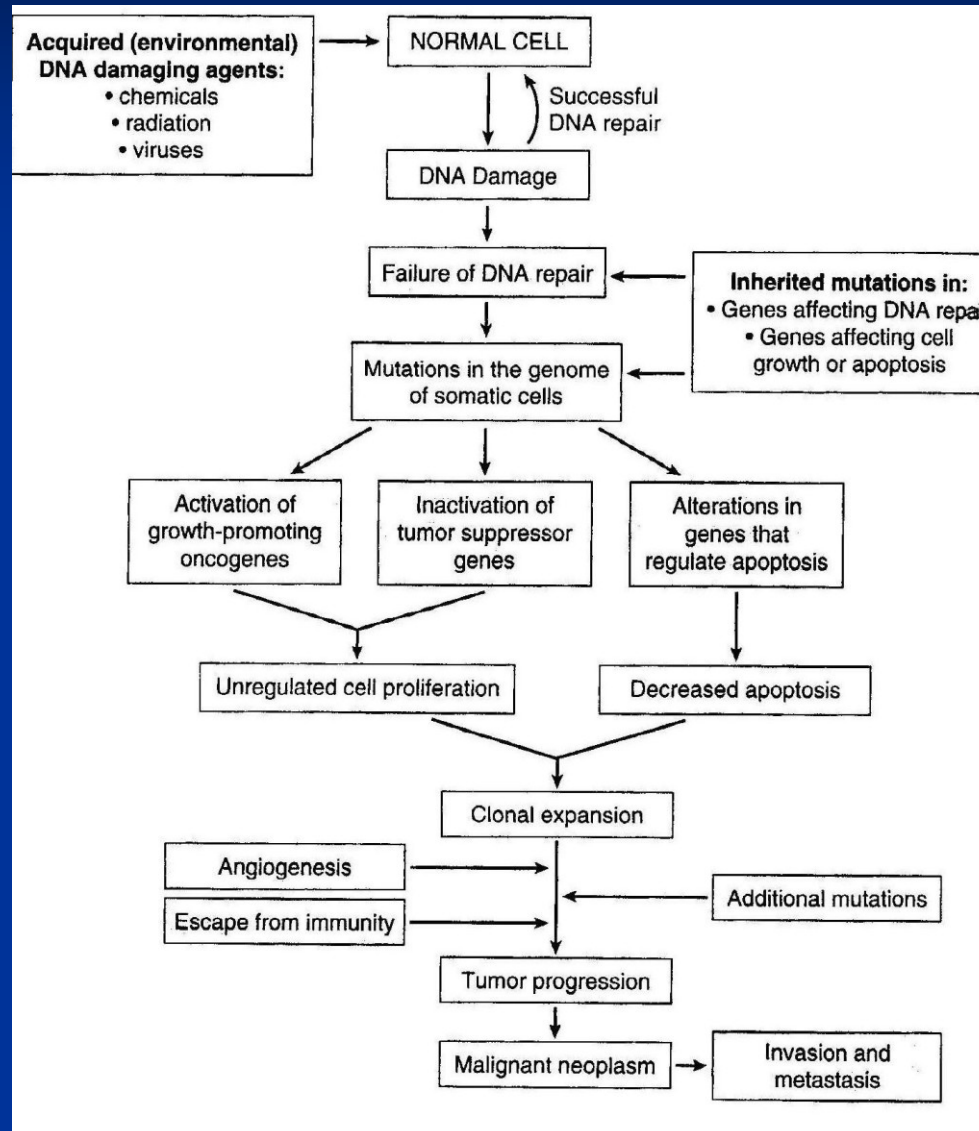

The role of tumor suppressor p53



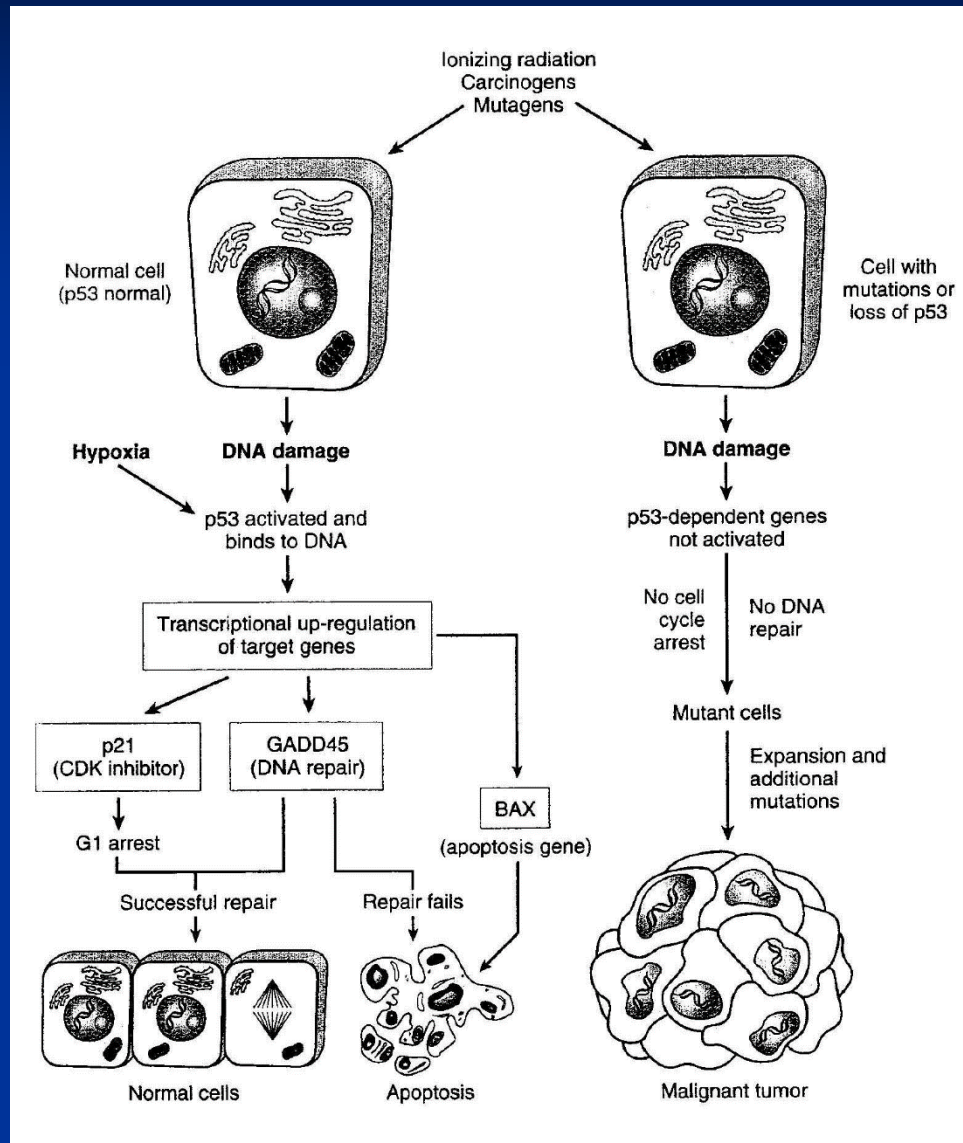

Composition of tumors:

- **Parenchyma** (proliferating neoplastic cells)
 - **Stroma** (connective tissue and blood vessels, source of mediators promoting the tumor growth and angiogenesis)
 - (Cancer stem cells – tumor initiating cells)
-
- Cross-talk between stroma and parenchyma
 - Tumors with abundant parenchyma: soft and fleshy
 - Tumors with abundant collagenous stroma – with desmoplastic stroma: stony hard - scirrhous

Cancer stem cells – tumor initiating cells

- subpopulation of tumor cells that possess self-renewal properties and are able to differentiate into multiple cell types providing various cell lines, which enable the progression of an incipient tumor
- resistant to conventional therapies
- a source of the tumor relapse after eradication of the bulk of the tumor
- oncological research focused in further understanding of CSCs and in the development of therapeutic strategies targeted at CSCs.

Cancer stem cell therapy

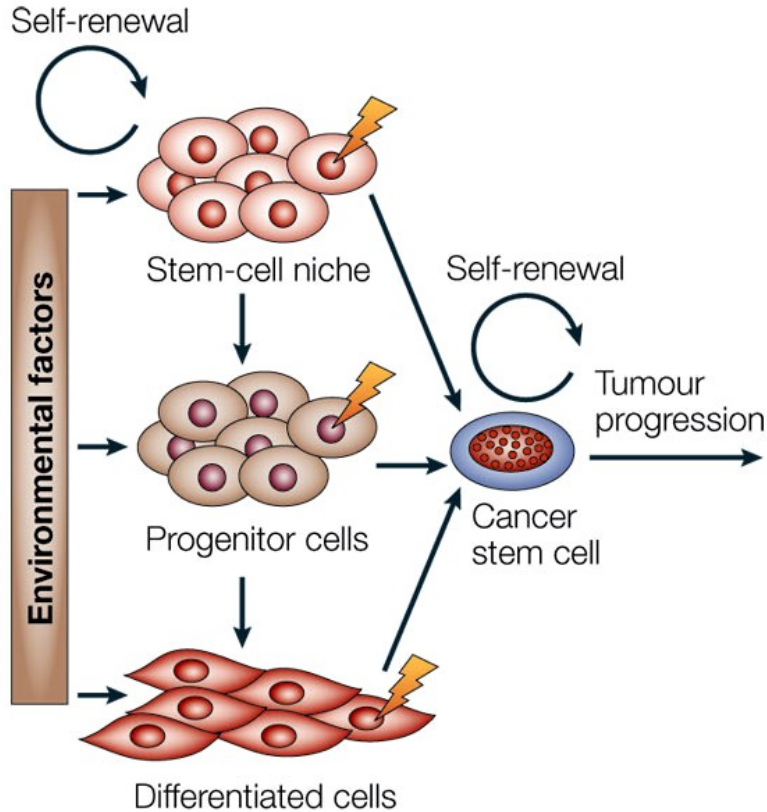

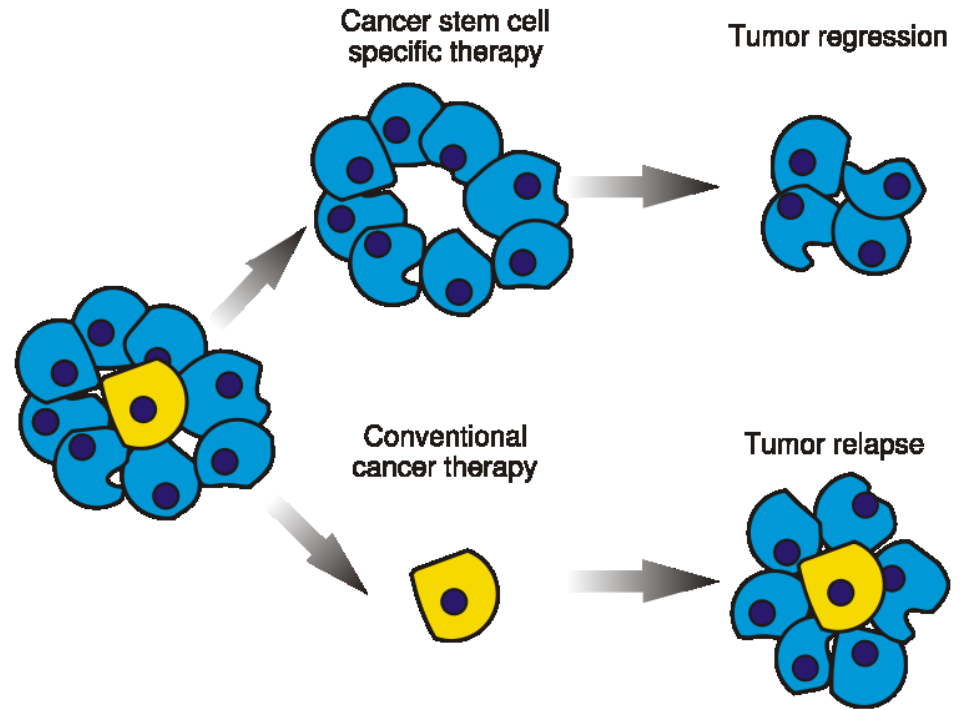

Feature	Benign tumors	Malignant tumors
Growth rate	slow	Relatively rapid
Mitoses	Infrequent	Frequent and often atypical
Differentiation	Good	Variable, often poor
Nuclear morphology	Often normal	Usually hyperchromatic, irregular outline, multiple nucleoli and pleomorphic
Invasion	No	Yes
Metastases	Never	Frequent
Border	Often circumscribed or encapsulated	Often poorly defined, irregular
Necrosis	Rare	Common
Ulceration	Rare	Common on skin and serous surfaces
Growth on skin or mucosal surfaces	Often exophytic	Often endophytic

Semimalignant and potentially malignant tumors

- Different levels of loss of differentiation
- Tissue and cellular atypia
- Usually increased proliferation, atypical mitoses
- Invasive, poorly demarcated; sometimes partially expansively growing
- No metastases
- *Basalioma of the skin*
- Differentiated
- No tissue and cellular atypia
- No atypical mitoses
- Expansively growing, often encapsulated
- Sometimes metastases
- *Pleomorphic adenoma of salivary glands*

Comparison between benign leiomyoma and malignant leiomyosarcoma



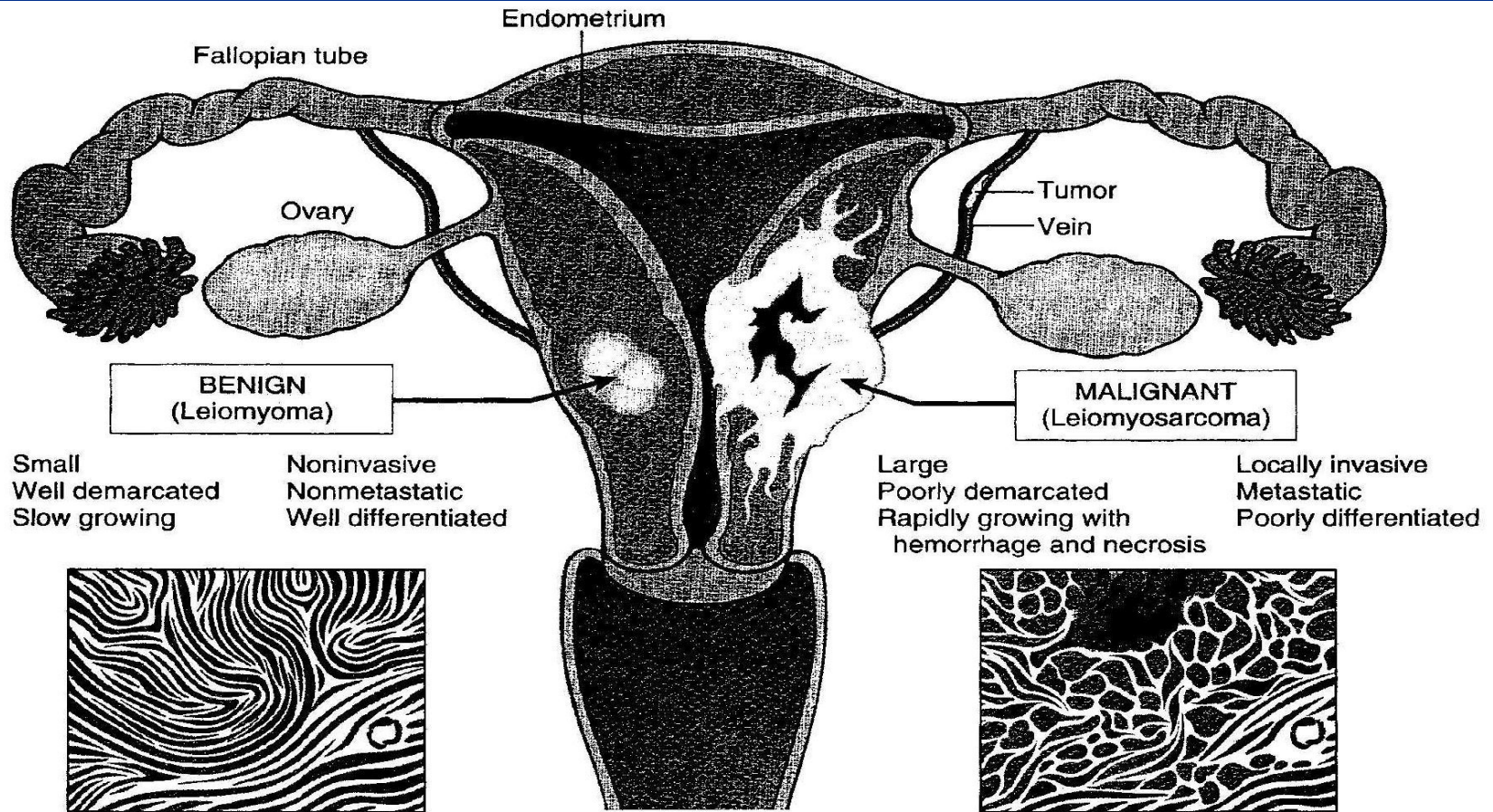

Differentiation

- The extent to which neoplastic cells resemble comparable normal cells, both morphologically and functionally
- Anaplasia: lack of differentiation (tumor parenchyma resembles the tissues of embryonal organs)

- Pleomorphism (variation of cells and nuclei in size and in shape)
- Increased size of nuclei
- Nuclear atypia (hyperchromasie due to the abundance of DNA, increased N/C ration (nucleus-to-cytoplasm ratio))
- Increased number and size of nucleoli
- Tumor giant cells
- Increased proliferation – mitoses (atypical, bizarre mitotic figures in malignant tumors)
- Loss of polarity
- Basophilic cytoplasm

Grading of pancreatic ductal adenocarcinoma

Grade	Glandular structure	Mitoses (per 10 HPF)	Nuclear structure
Well differentiated (I)	<ul style="list-style-type: none"> - well differentiated tubular or duct-like structures; mucin secreting columnar cells in single layers or papillary projections - desmoplastic stromal reaction 	<5	slight pleomorphism, small nucleolus
Moderately differentiated (II)	<ul style="list-style-type: none"> - moderately differentiated ductal, tubular, microglandular, cribriform structures - irregular mucin production 	6-10	conspicuous pleomorphism and nucleoli
Poorly differentiated (III)	<ul style="list-style-type: none"> - poorly differentiated glandular structures, mucoepidermoid and pleomorphic, undif. structures - abortive mucin production 	>10	pronounced pleomorphism, enlarged nuclei and prominent nucleoli

+ grade IV: undifferentiated tumor

Well differentiated vs poorly differentiated pancreatic ductal adenocarcinoma



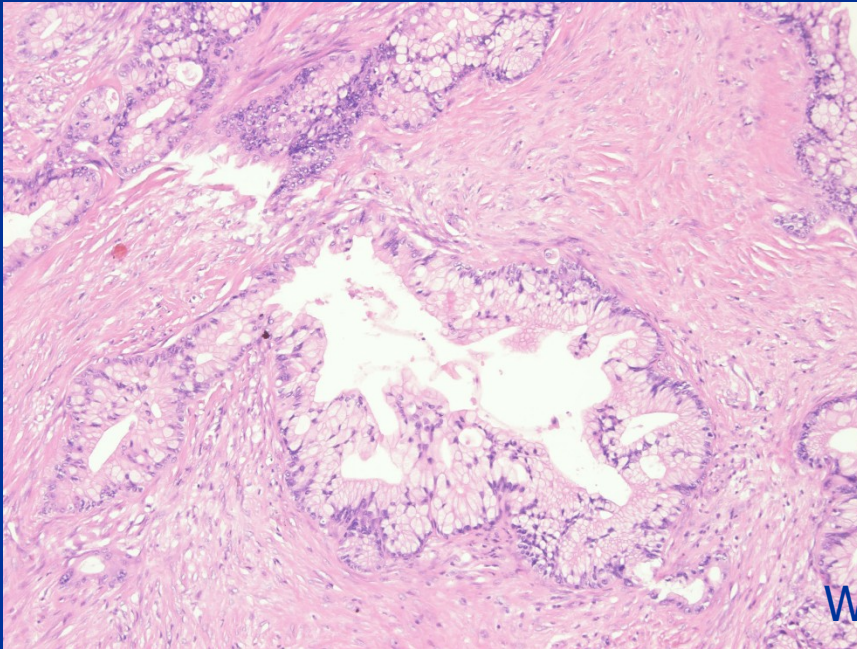

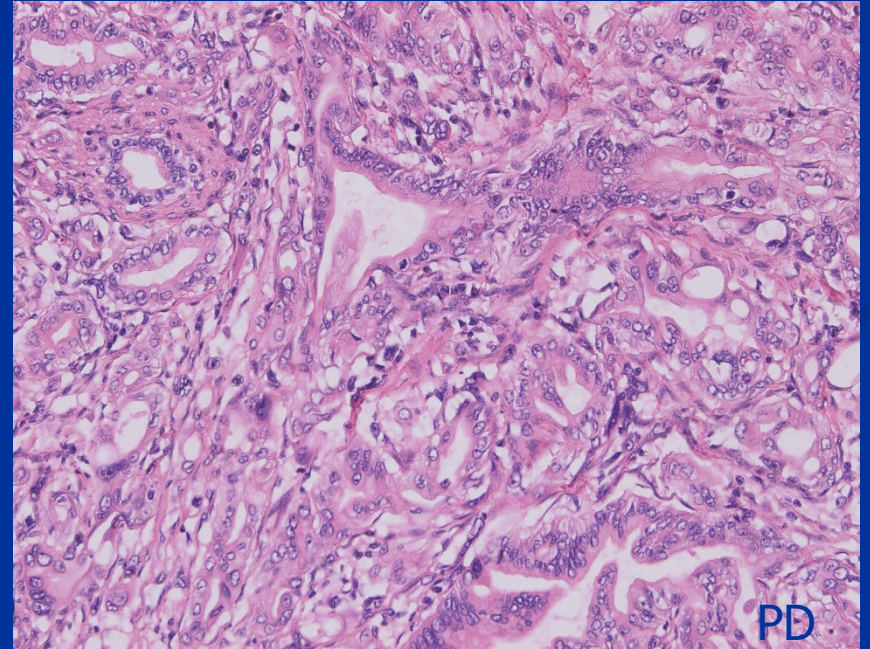

Metastases

- Benign tumors do not metastasize
- Invasiveness of malignant tumor enables metastatic spreading
- Three pathways of metastatic spreading:
 1. Hematogenous spread
 2. Lymphatic spread (especially in carcinomas; sentinel lymph node)
 3. Direct seeding of body cavities or surfaces (implantation on serous surfaces (peritoneum, pleura, pericardium), on mucosal layers of tubular organs , withinjoint space, in subarachnoid space,)

Genetic predisposition to cancer

- AD inherited cancer syndromes (inherited mutation in a single allele of a tumor suppressor gene; the second hit in somatic cells):
 1. *RB tumor suppressor gene* (childhood retinoblastoma)
 2. *APC tumor suppressor gene* (familial adenomatous polyposis)
 3. *p53 tumor suppressor gene* (Li-Fraumeni syndrome)(MEN 1, 2; NF1,2; p16; BRCA1, 2; VHL; Peutz-Jeghers sy,...)

- Defective DNA repair syndromes (AD)
(hereditary nonpolypoid colon cancer (Lynch sy); *MSH2, MSH6, MLH1*)

- Familial cancer (breast, pancreas, ovary)

- AR inherited cancer syndromes (defective DNA repair, genetic instability; Fanconi anemia, ataxia teleangiectasia, xeroderma pigmentosum,...)

- Interactions between genetic and epi-genetic factors

Nonhereditary predisposing conditions

- Chronic inflammation and cancer
- Precancerous conditions
 - Adenomatous polyps of colon
 - CIN, VIN, EIN, PanIN, PIN,
 - Atypical ductal or lobular hyperplasia

Dysplasia

- In epithelia
- A loss of uniformity of the individual cells as well as loss in their architectural orientation
- Low grade vs high grade dysplasia
- Intraepithelial neoplasia/dysplasia
- Dysplastic changes can involve the entire thickness of the epithelium – preinvasive neoplasm – *carcinoma in situ*



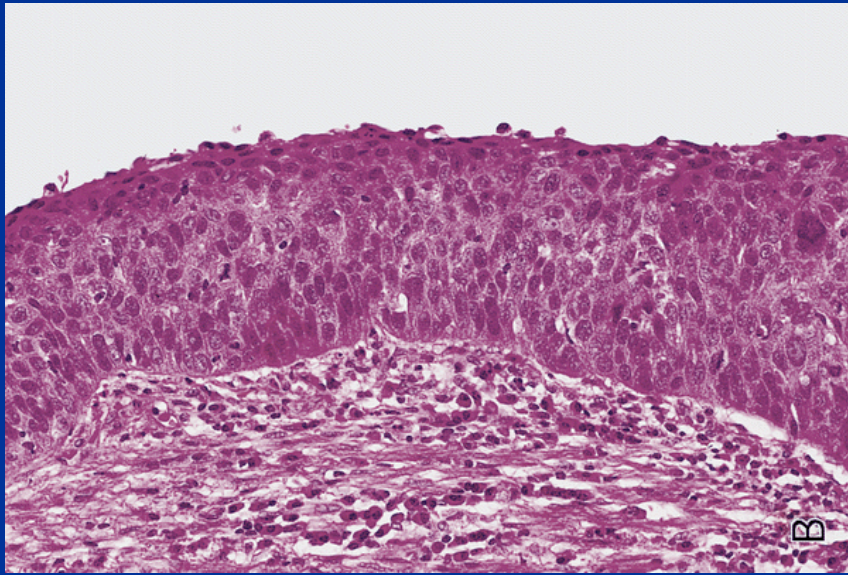

Carcinoma in situ



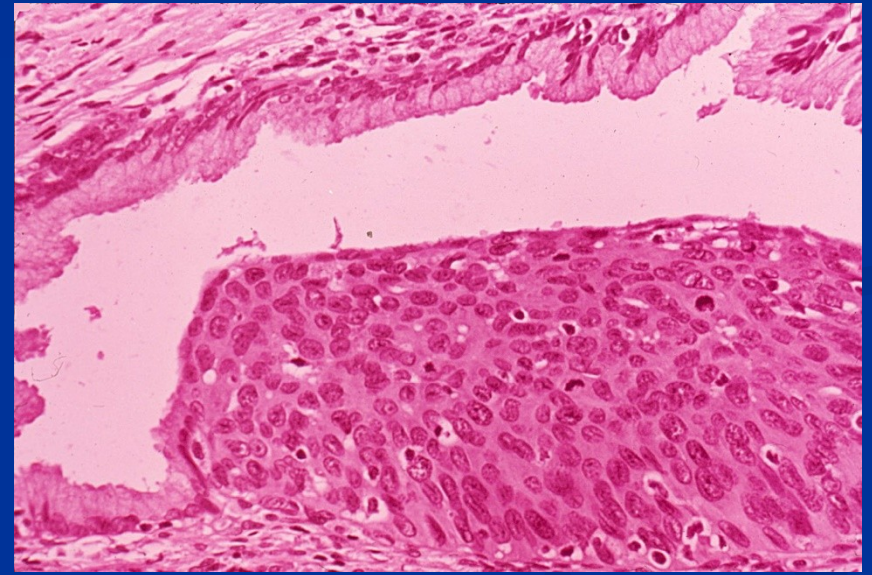

CIN III

The role of inflammation in carcinogenesis

- production of reactive oxygen species (ROS), cytokine release, and upregulation of pro-inflammatory transcription factors
- Mediators of the inflammatory pathways (e.g., NF- κ B, COX-2, 5-LOX, IL-8,...):
 - induce genetic damage
 - promote cell proliferation
 - inhibit apoptosis
 - regulate the tumor associated angiogenesis

Relationship between inflammation and cancer.

- IBD – colorectal cancer
- *Helicobacter pylori* chronic gastritis – gastric cancer
- chronic viral hepatitis – hepatocellular carcinoma
- esophagitis (Barret's esophagus) – esophageal carcinoma
- liver fluke infection – cholangiocellular carcinoma
- chronic pancreatitis – pancreatic cancer

Pancreatic intraepithelial neoplasms (PanIN): microscopic precursor of pancreatic ductal adenocarcinoma.

- PanIN-1A
- PanIN-1B
- PanIN-2
- PanIN-3



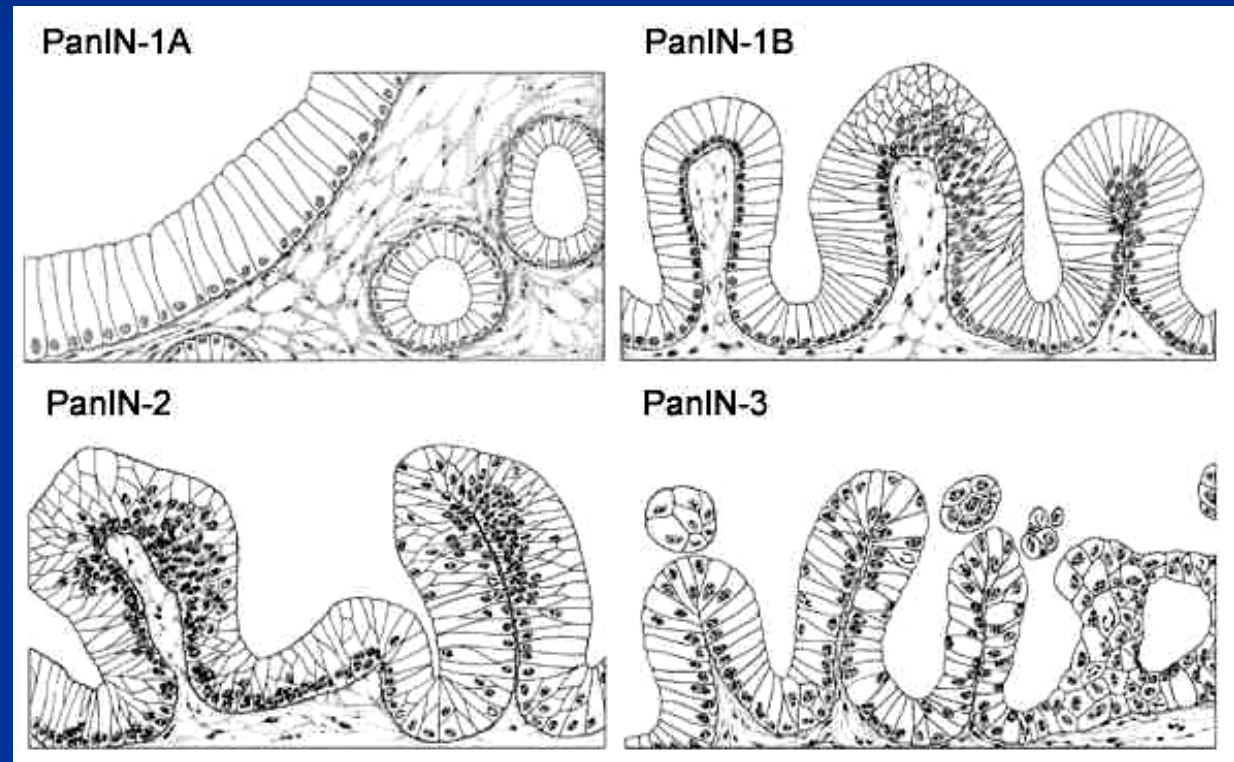

PanIN: non-invasive intraductal epithelial proliferation

Oncogenesis of pancreatic ductal adenocarcinoma: current accepted linear model of progression.

- Activation of oncogenes
KRAS, MYB, AKT2, AIB1
- Inactivation of tumor suppressor genes
p16, TP53, DPC4, BRCA2, LKB1/STK11
- DNA Mismatch Repair
MSH2, MLH1,....
- Epigenetic alterations, dysregulation of oncoproteins, activation of Hedgehog and Notch signalling pathways



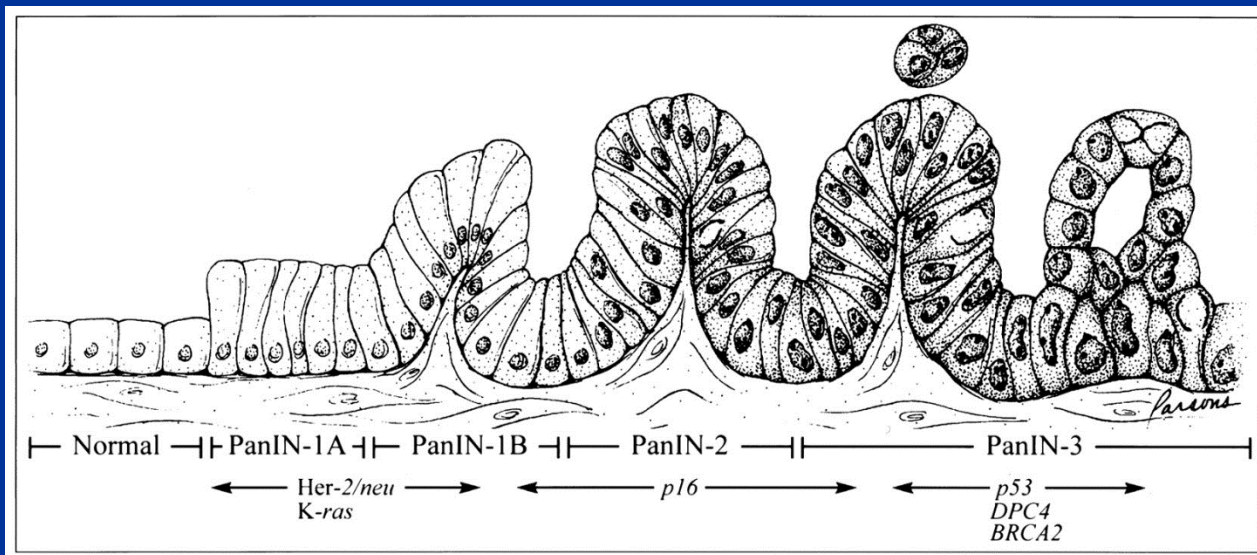

Hruban et al. Progression model of pancreatic cancer. Clin Cancer Res 2000; 6: 2969-2972.

PanIN lesions: low grade vs high grade



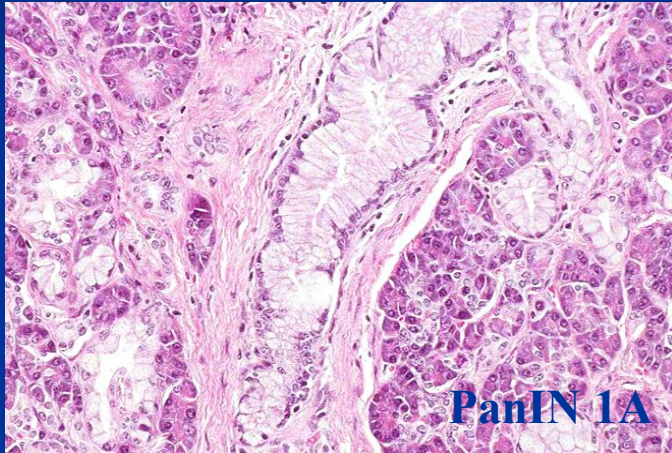

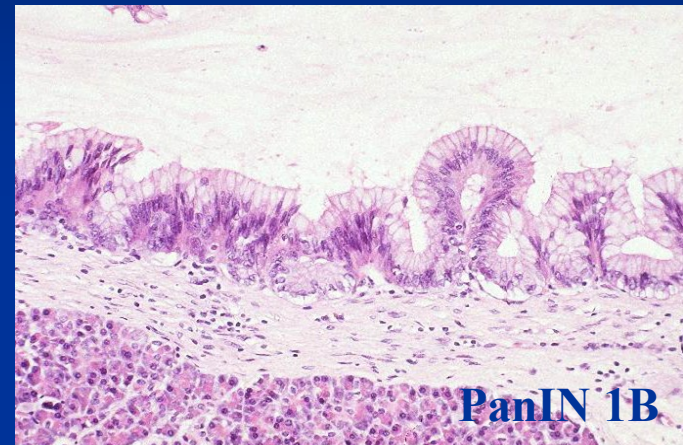

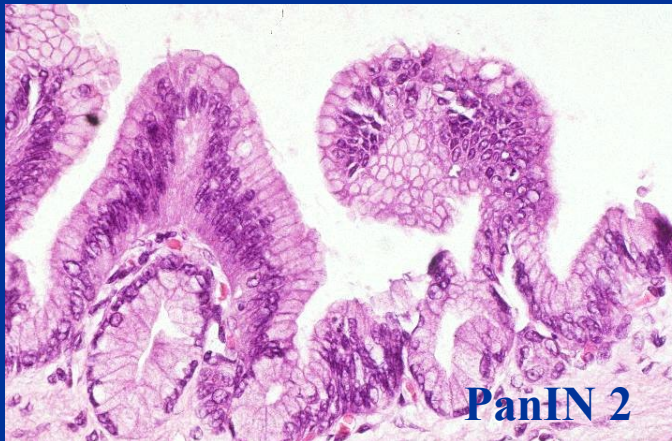

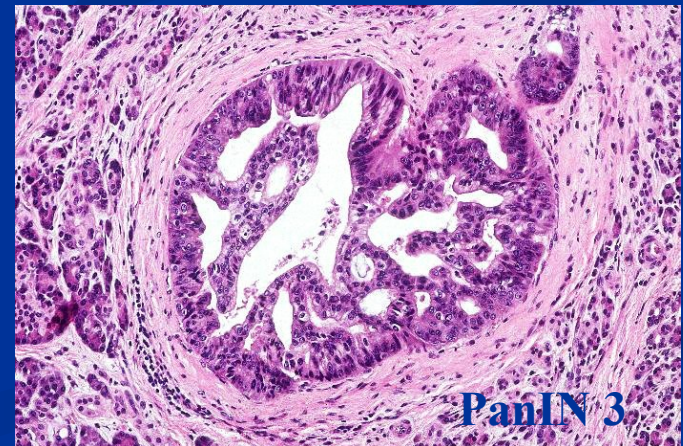

Histogenetic classification of tumors

- Epithelial tumors
- Mesenchymal tumors
- Neuroectodermal tumors
- Germinal tumors
- Mixed tumors

Principal characteristics of carcinomas and sarcomas

Feature	Carcinoma	Sarcoma
Origin	Epithelium	Connective/mesenchymal tissue
Behaviour	Malignant	Malignant
Frequency	Common	Relatively rare
Preferred route of metastasis	Lymph (into lymph nodes)	Blood (into liver, bones, brain,.....)
In situ phase	Yes	No
Age group	Usually over 50 years	Usually bellow 50 years

Epithelial tumors

Epithelium	Benign	Malignant
Squamous	Squamous cell papilloma	Squamous cell carcinoma
Transitional	Transitional cell papilloma	Transitional cell carcinoma
Basal cell	Basal cell papilloma	Basal cell carcinoma
Glandular	Adenoma	Adenocarcinoma



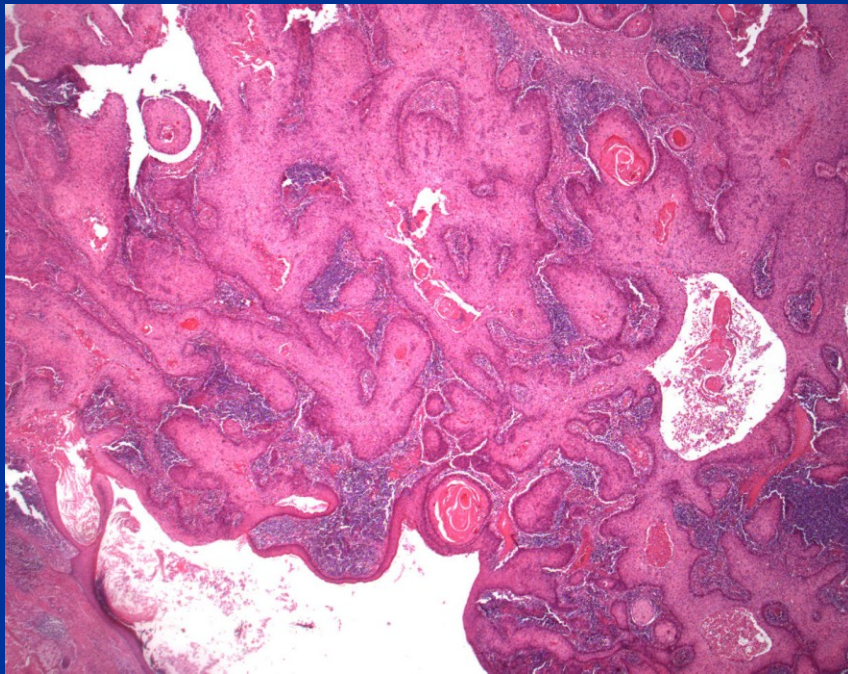

Squamous cell carcinoma



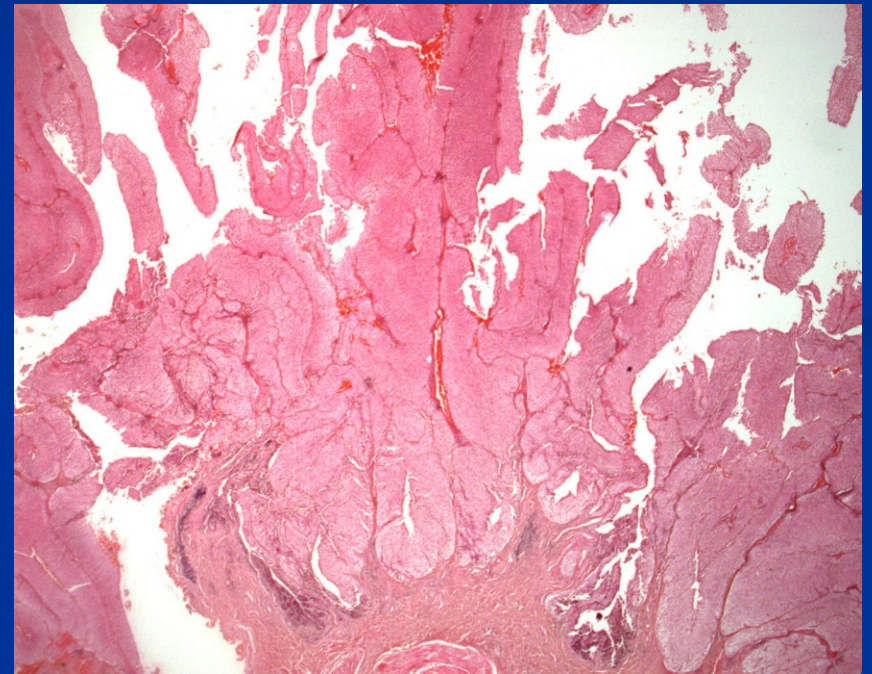

Papillocarcinoma

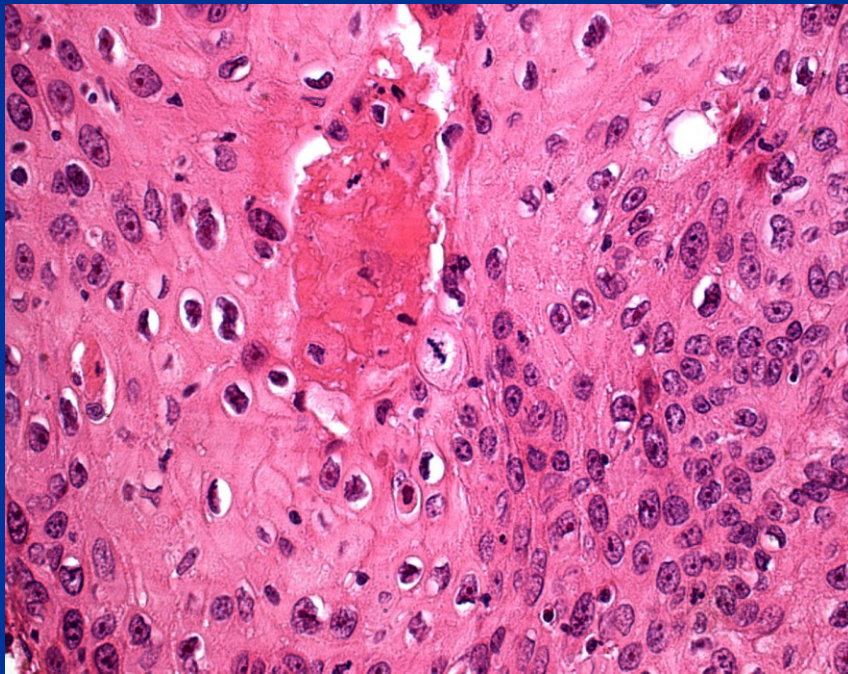

Keratinisation, mitoses in SCC



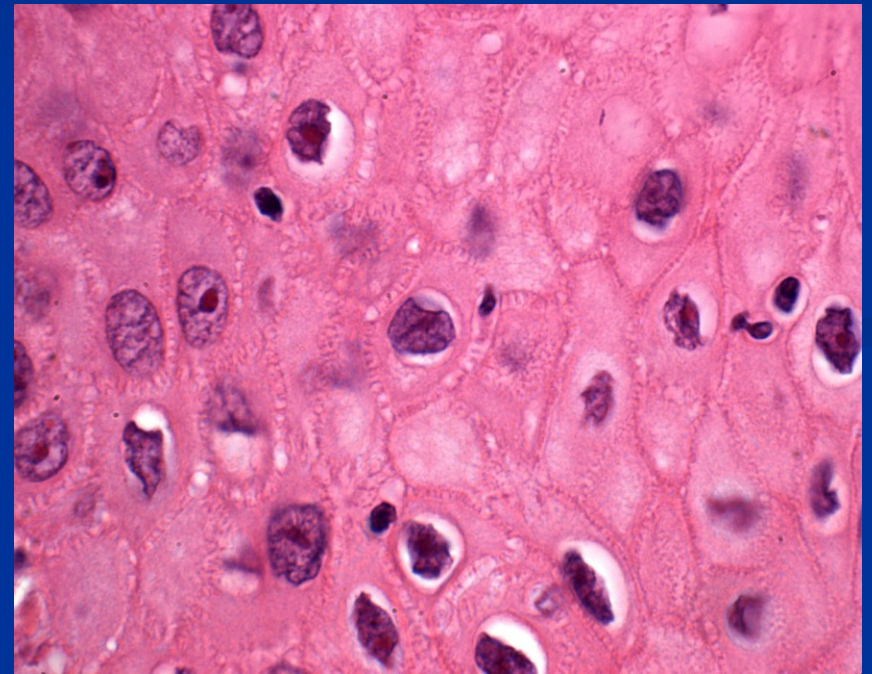

Intercellular bridges- tonofilaments

Poorly differentiated carcinoma, mitoses

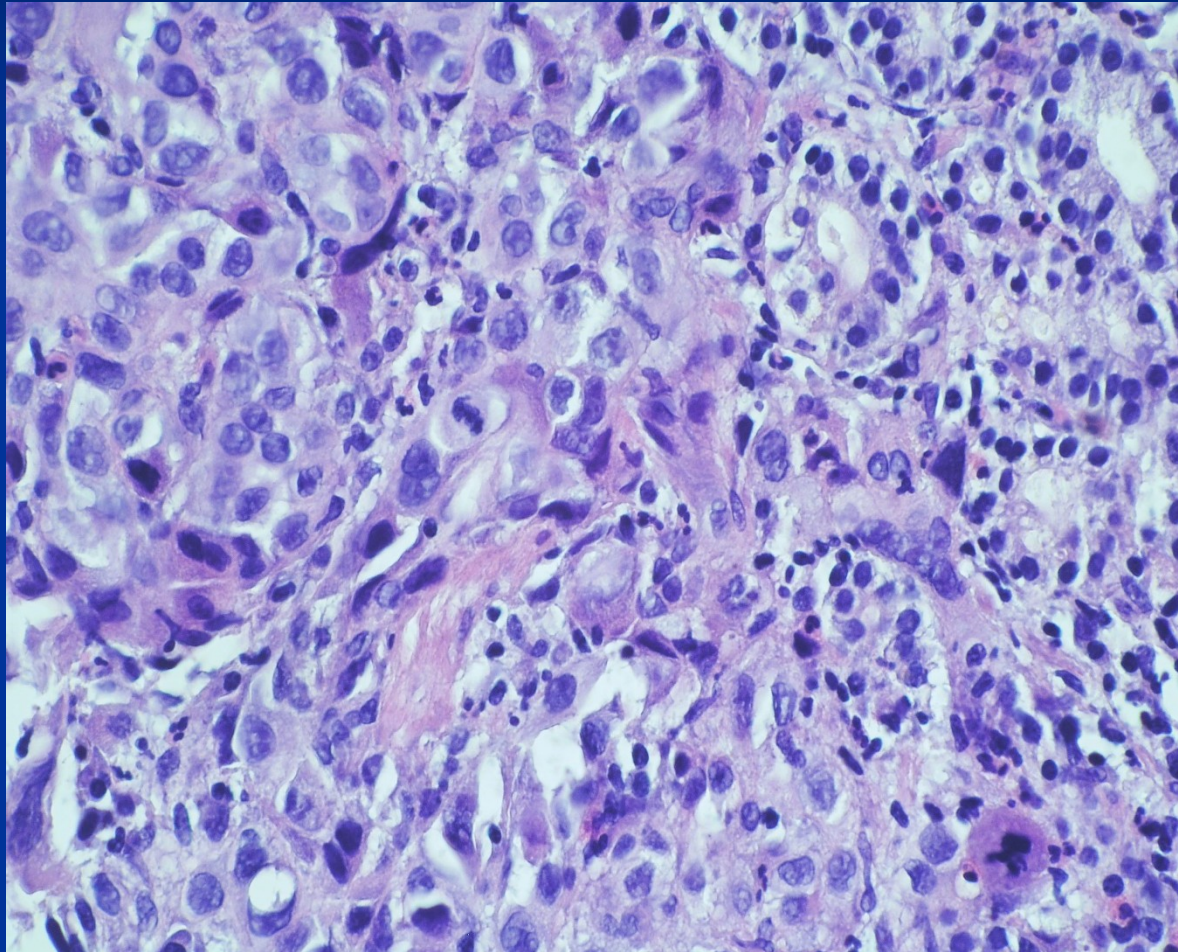

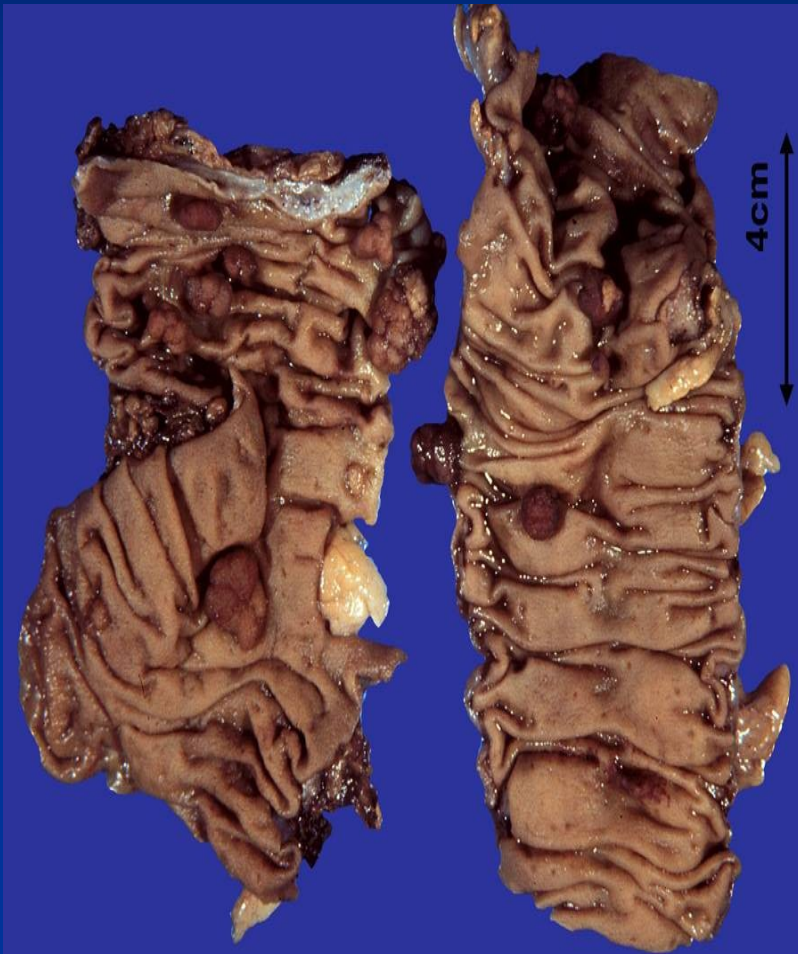

Adenomatous polyps of large intestine



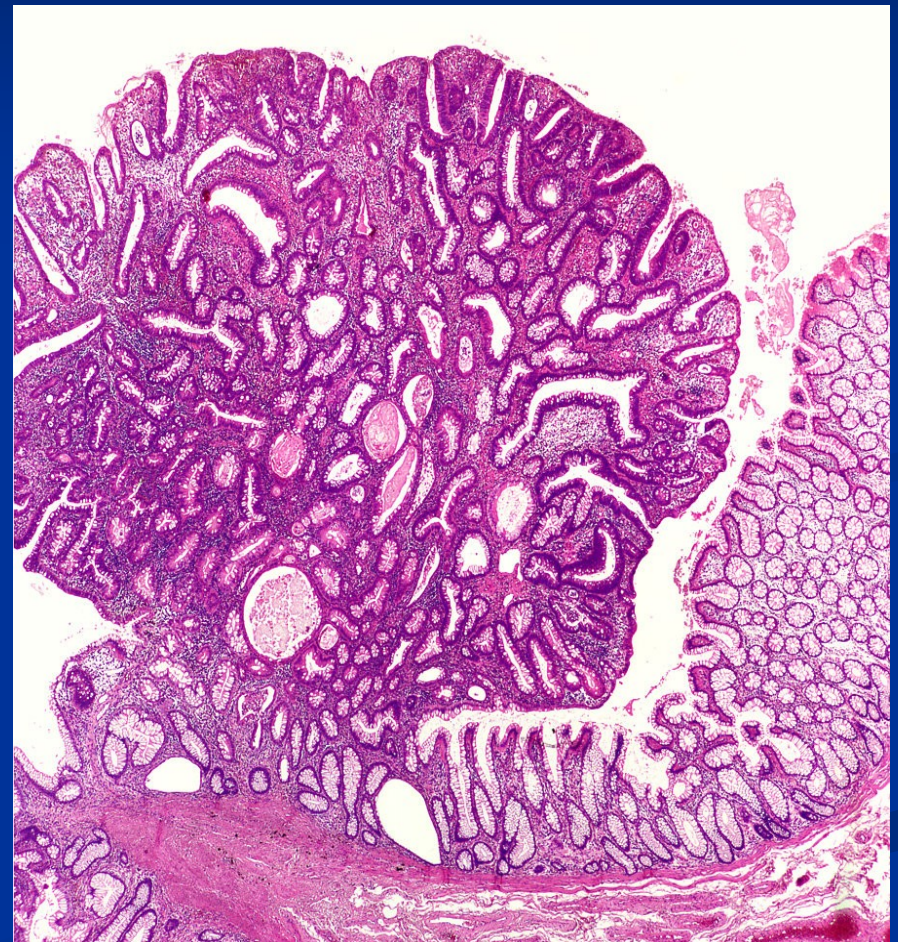

Tubular adenoma, low grade dysplasia



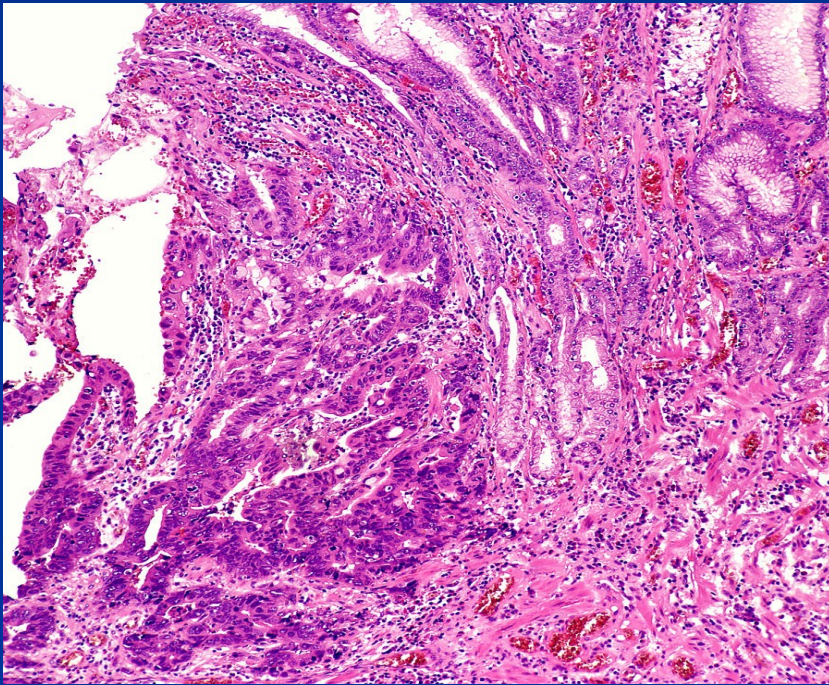

Adenokarcinoma, intestinal type



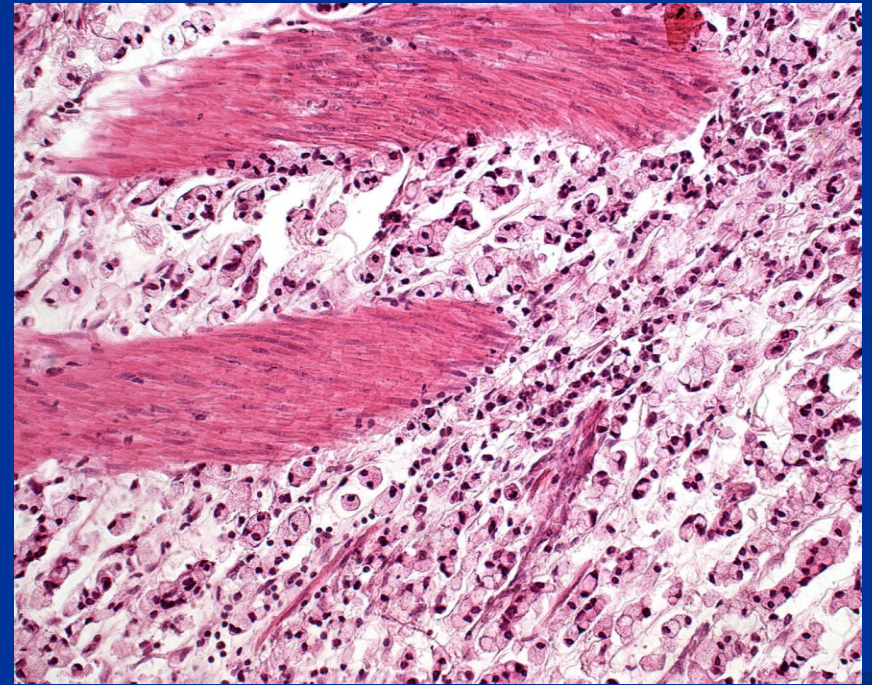

Adenocarcinoma – gelatinous, mucinous

Mesenchymal tumors

Tissue of origin	Benign	Malignant
Smooth muscle	Leiomyoma	Leiomyosarcoma
Striated muscle	Rhabdomyoma	Rhabdomyosarcoma
Adipose tissue	Lipoma	Liposarcoma
Blood vessels	Angioma	Angiosarcoma
Bone	Osteoma	Osteosarcoma
Cartilage	Chondroma	Chondrosarcoma

Germ cell tumors

- Derived from germ cells
- Somatic differentiation (teratomas – mature, immature)
- Extrasomatic differentiation (chorioncarcinoma, yolk sack tumor)
- testis, ovary + extragonadal germ cell tumors in mediastinum, retroperitoneum, epiphyseal region , sacrococcygeal localisation,...

Histogenesis of germ cell tumors

Differentiation of primitive cell along the gonadal line
(gonocyte, spermatogonia), without developed differentiation potencies
- **Seminoma**

Primitive germ cell of origin

Totipotent cell

Undifferentiated cell
- **Embryonal carcinoma**

Extraembryonally differentiated
- **Yolk sack tumor**
- **Chorioncarcinoma**

Intraembryonally differentiated
Teratoma (mature, immature, with malignant transformation of somatic elements)
- **(Polyembryoma)**

- Seminoma (dysgerminoma)
- Spermatocytic seminoma
- Embryonal carcinoma
- Yolk sack tumor
- Polyembryoma
- Chorioncarcinoma
- Teratoma (differentiated mature, differentiated immature, with malignant transformation)
- **Mixed germ cell tumor** (40 %)
- *Oncomarkers*: aFP, hCG, hPL, PLAP, CEA, LDH (detection in serum and/or tissues; diagnostics and monitoring of patients during/after a treatment)

Germ cell tumors characteristics

tumor	age	structure	oncomarker
Seminoma	40-50	Solid, polygonal clear cells, stromal lymphocytic infiltration.	10 % hCG
Embryonal carcinoma	20-30	Undifferentiated, pleiomorphic cells in sheets, solid, tubullary and papillary; necroses	90 % hCG and/or aFP
Yolk sack tumor	3	Poorly differentiated cells, broad spectrum arrangement of cuboidal and columnar cells, glomeruloid formation	90 % aFP
Chorioncarcinoma	20-30	Cytotrophoblast and syncytiotrophoblast without villous formation, haemorrhage, necroses	100 % hCG
Teratoma	*	Tissues of 3 germ layers in various stage of differentiation	50 % hCG and/or aFP
Mixed tumors	15-30	Variable presence of different components; e. g. teratoma+embryonal carcinoma	90 % hCG and/or aFP

* no age predilection

Seminoma



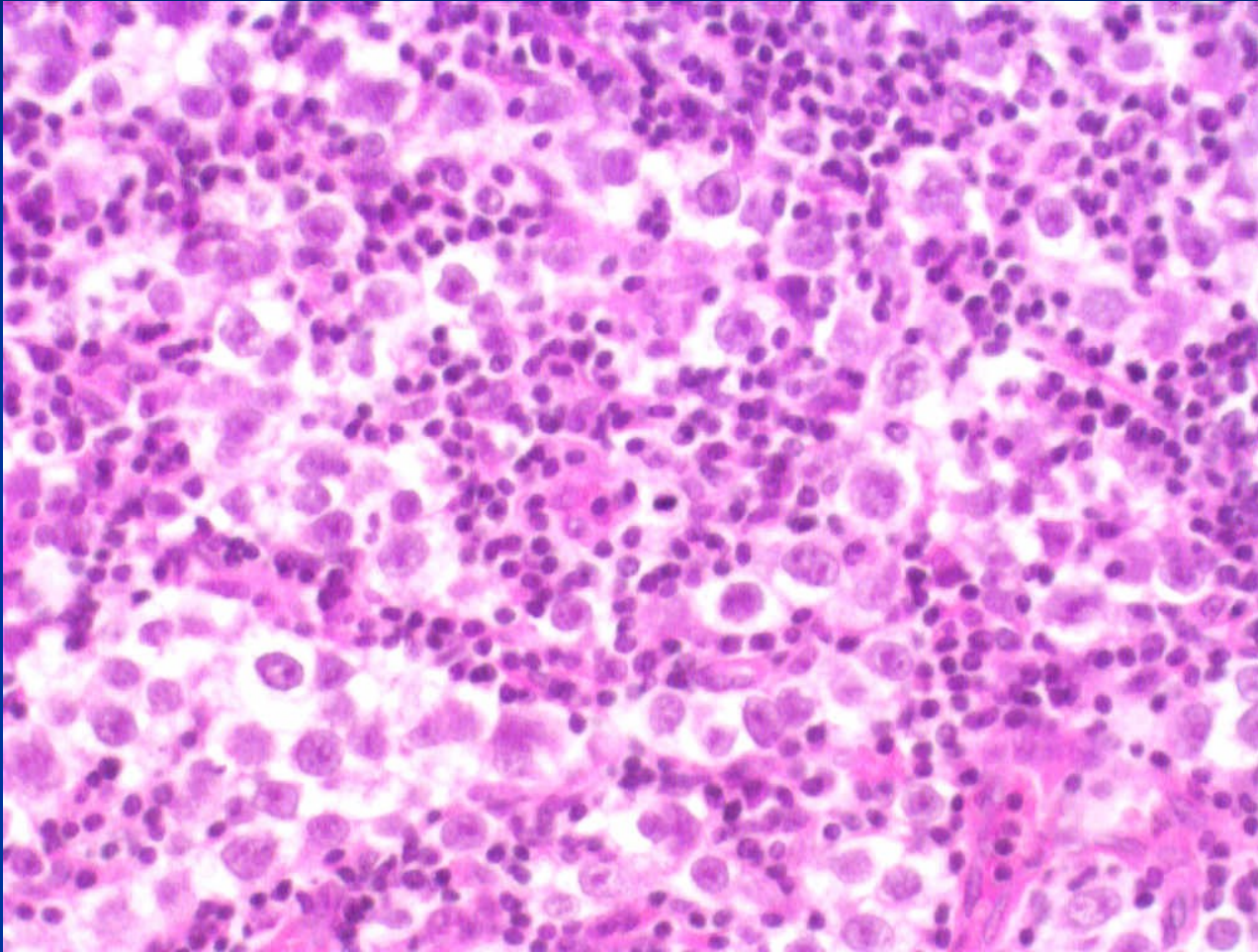

Germ cell tumors – undifferentiated: embryonal carcinoma



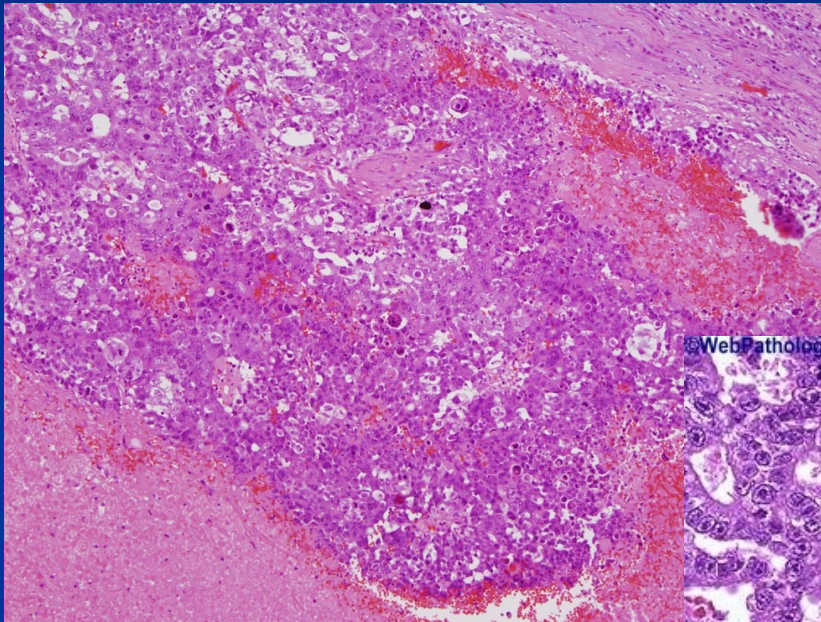

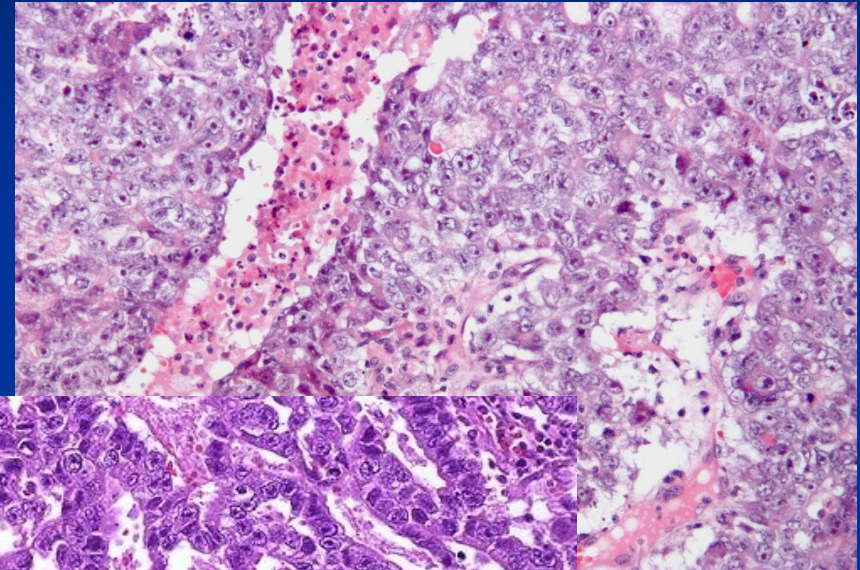

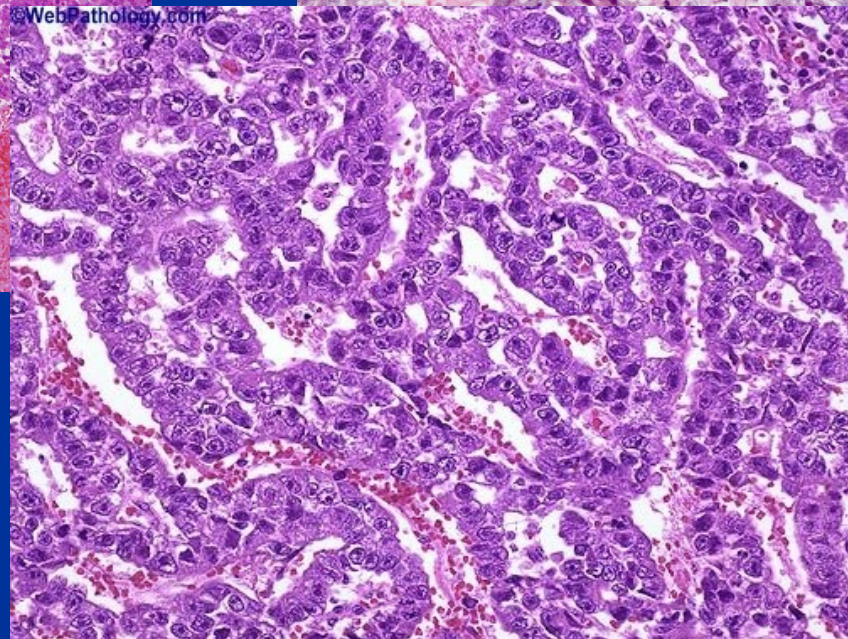

Germ cell tumors: extraembryonal differentiation

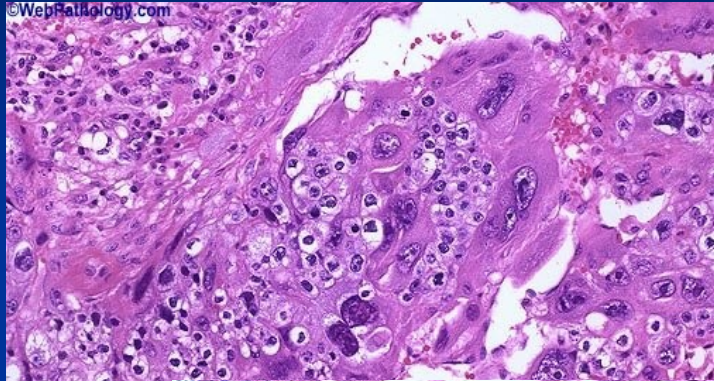

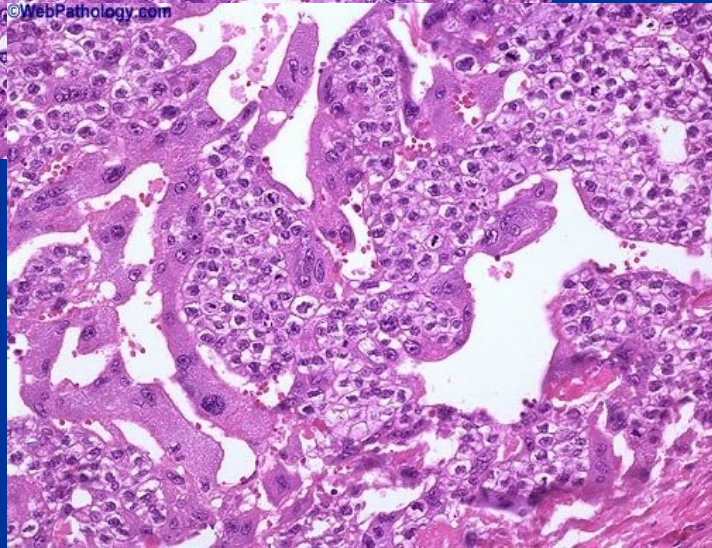

Choriocarcinoma

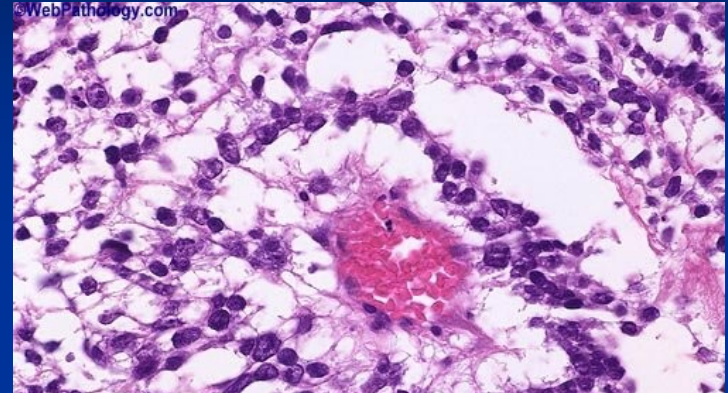

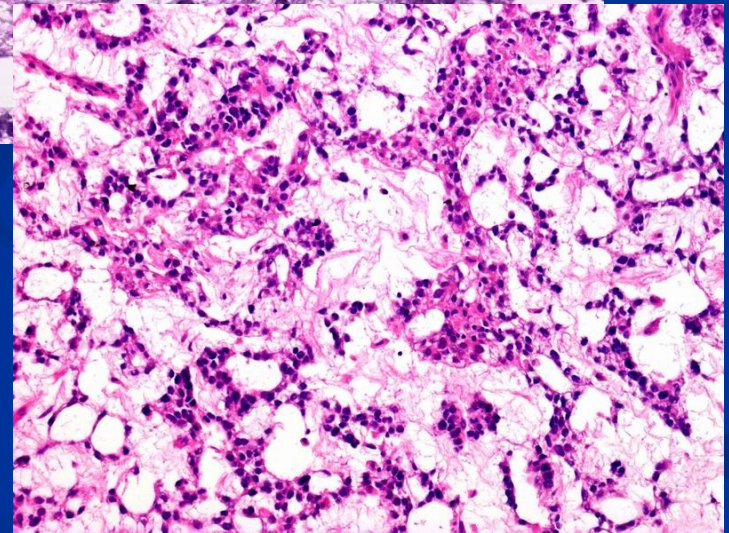

Yolk sack tumor

Germ cell tumors: intraembryonal differentiation



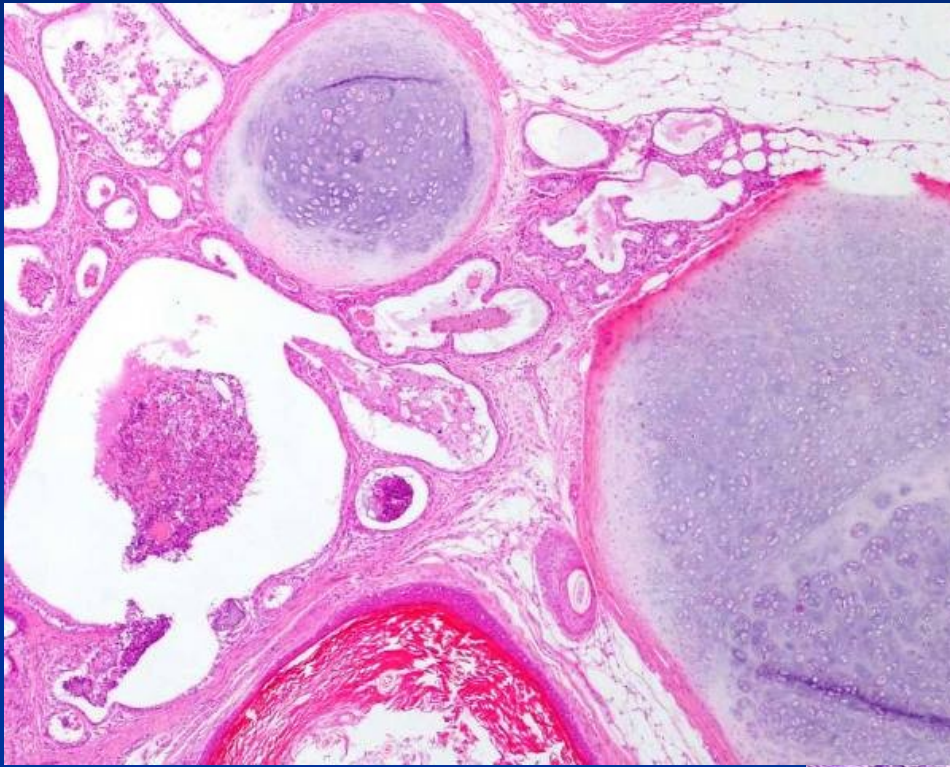

Mature teratoma



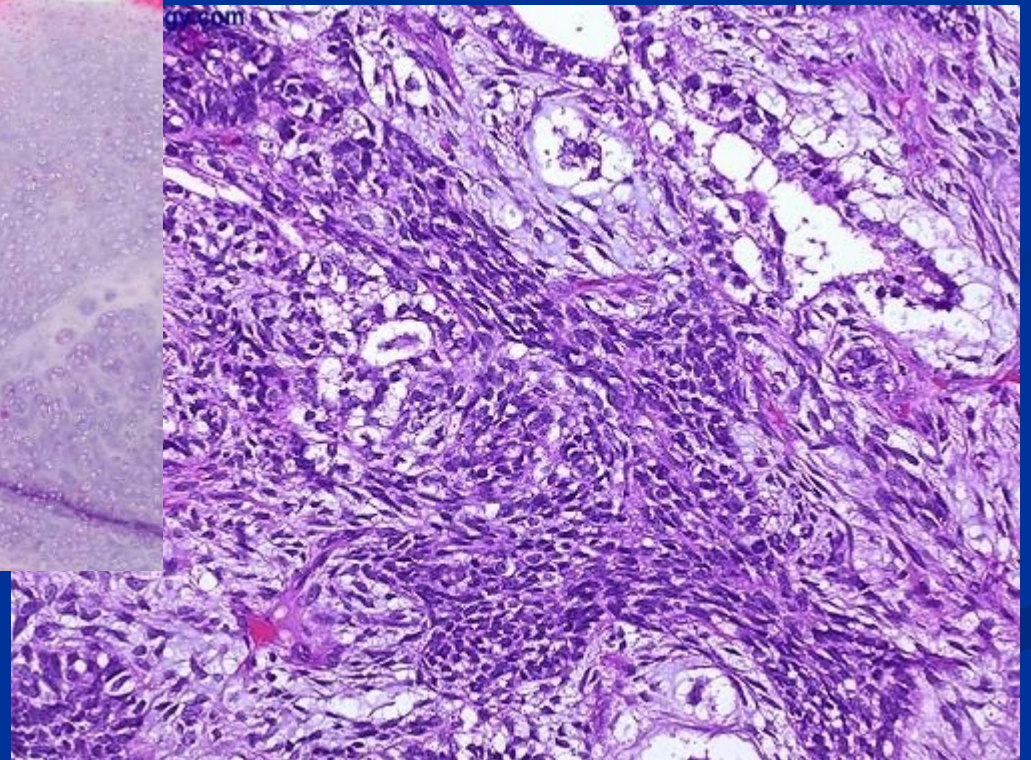

Immature teratoma

Extragonadal germ cell tumors (EGT)

- Germ cell tumor in primary extragonadal localisation, M>F
- From primordial germ cells? Migration failure? Localisation failure of totipotent cells? Ectopic germ cell in healthy individuals?
- In midline structures (descent tracts of germ cells into the gonadal blastema)
 - Diencephalopineal region, sacrococcygeal region, in anterior mediastinum, retroperitoneum, ..., thymus, prostate, stomach,
 - Seminomatous and nonseminomatous, both poor and mixed
 - A worse prognosis; exception: EG seminoma

Mesothelioma

- Pleural, peritoneum, pericardium, tunica vaginalis, genital tract (benign adenomatoid tumor)
- Solitary fibrous tumor – previously called benign mesothelioma
- **Malignant mesothelioma**
 1. Epitheloid type
 2. Sarcomatoid type
 3. Mixed type
 - Asbestos exposure
 - 50 % die within 12 months

Cell of origin	Tumor
Glial cells	Astrocytoma (both low grade and high grade) Oligodendroglioma (both low grade and high grade) Glioblastoma (Ependymoma)
Primitive neuroectodermal cells	Medulloblastoma (CNS; central nervous system, cerebellum) Neuroblastoma (PNS; peripheral nervous system, adrenals) Retinoblastoma <i>all mentioned are pediatric tumors</i>
Arachnoidal cells	Meningioma
Nerve sheath cells	Schwannoma, neurofibroma Malignant schwannoma, neurofibrosarcoma
ANS; autonomous nervous system	Paragangliomas, chemodectomas, pheochromocytoma

+ secondary, metastatic tumors

CNS tumors

■ Clinicopathological features:

■ CNS tumors do not metastasise to other organs

- (only infiltration of adjacent tissues and spreading through
- CSF pathways)

■ Local effects

- Signs related to the site of the tumor
- e.g. epilepsy with a temporal lobe tumor, paraplegia in spinal cord tumor

■ Mass effects

- Signs and symptoms of space occupying lesions
- Vasogenic oedema around CNS tumor
- Herniation
- Hydrocephalus in posterior fossa tumor

Diagnosis of neoplasias

- Early detection and staging important for successful treatment
- The role of screening programs in early diagnostics
- Laboratory values (incl. tumor markers), radiography, endoscopy, isotope scan, CT scan, mammography, MRI and **tissue biopsy** (histopathological examination (incl. molecular pathology and genetics) → tumor typing))

diagnostic algorithm



clinical signs
clinical examination



cancer suspicion

yes no

diagnostic imaging techniques
(x-ray, CT, MRI, ...USG, ...)



suspected cancer

benign tumor,
pseudotumor

Cancer staging →
therapy

exploratory biopsy

typing,
grading,
staging

malignant
tumor



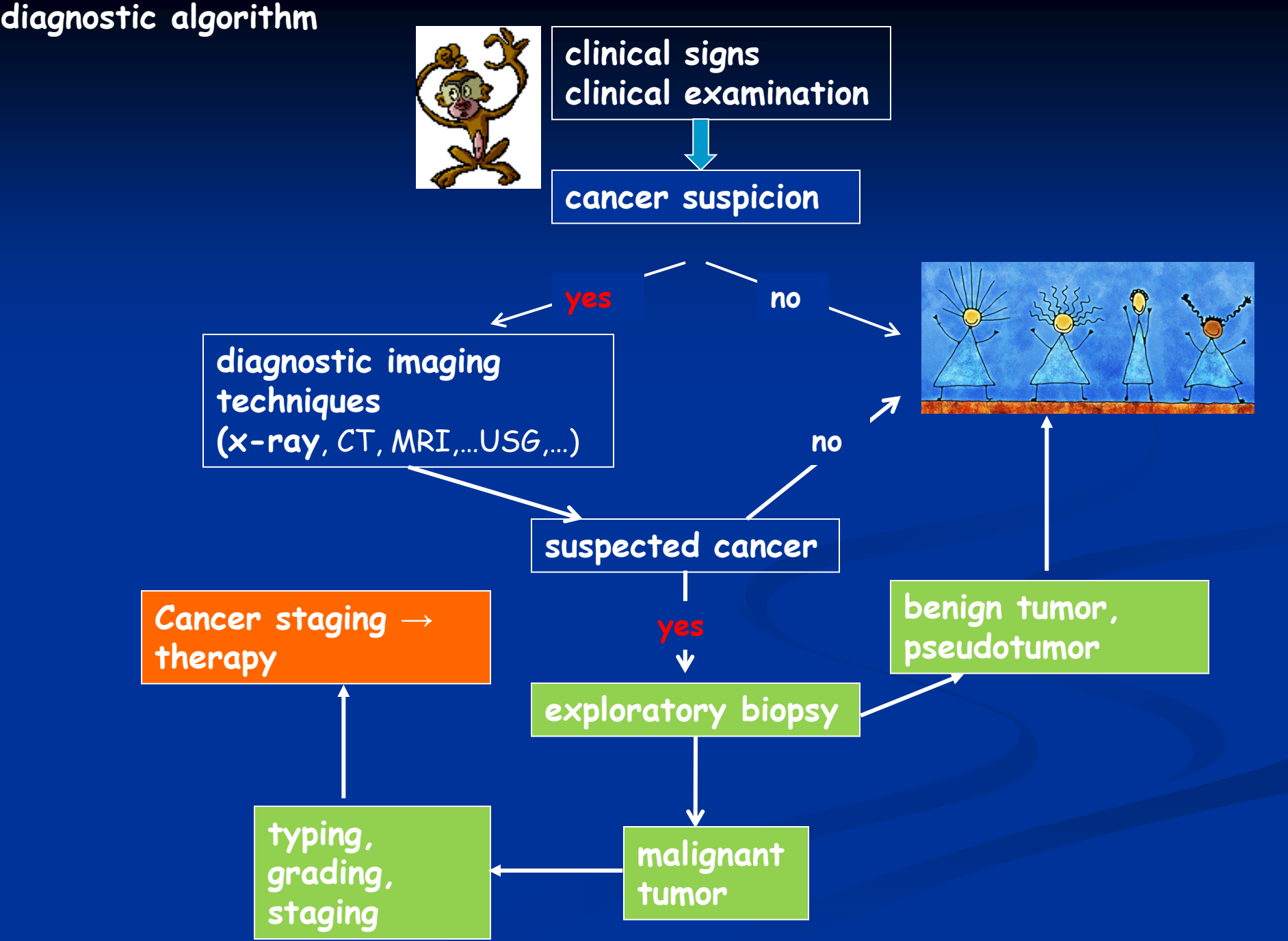

Antineoplastic treatment modalities

- Curative (with intent to cure)
- Palliative (provides symptomatic relief but does not cure)
- Surgical treatment (in solid tumors with a goal of total resection)
- Adjuvant therapies:
 - Irradiation therapy
 - Chemotherapy (especially effective in hematooncological malignancies)
 - Immunotherapy
 - Hormonal therapy (breast, prostate)
 - Targeted therapy (biologic therapy); individualized, personalized
 - Hematopoietic cell transplantation

*neoadjuvant therapy

(aims to reduce the size or extent of the cancer before using radical treatment intervention)

Paraneoplastic syndromes

- Local effects of tumor growth

- +paraneoplastic effects of tumors

(=signs and symptoms undirect to either primary tumor or its metastases)

Causes of paraneoplastic syndromes

- Vasoactive tumor products, produced by tumor cells (e.g. serotonin, histamin, catecholamins, prostaglandins,...)
- Ectopic hormone production by tumor cells (ACTH in small cell lung carcinoma,..)
- Osteolytic skeletal metastases causing hypercalcaemia
- Unidentified tumor products or circulating immune complexes (vasculitis, nephritis,...)
- Production of autoantibodies by tumor cells (paraneoplastic polymyositis, myastenic syndrome, scleroderma,...)

* musculoskeletal, neurologic and cutaneous manifestations are often in paraneoplastic syndromes

Thank you for your attention.....