1



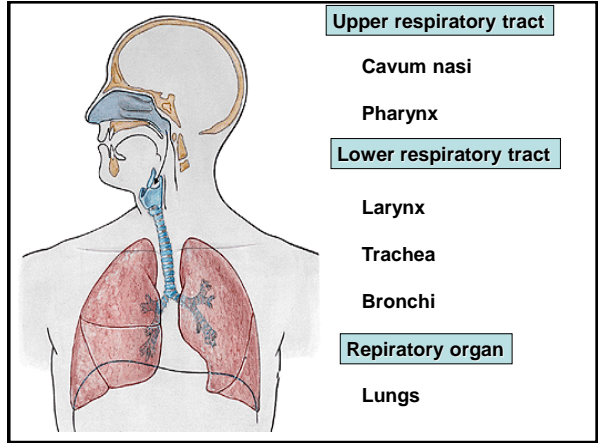

2

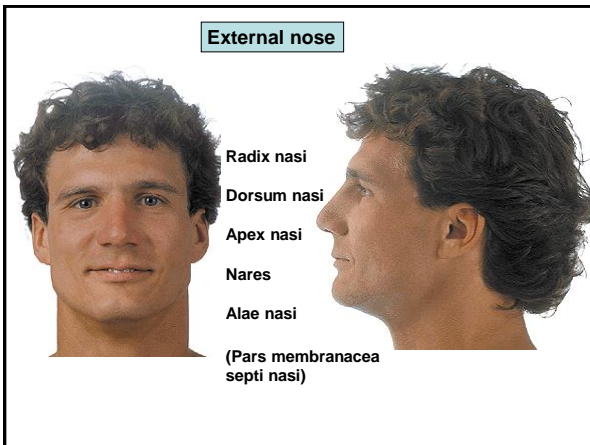

3



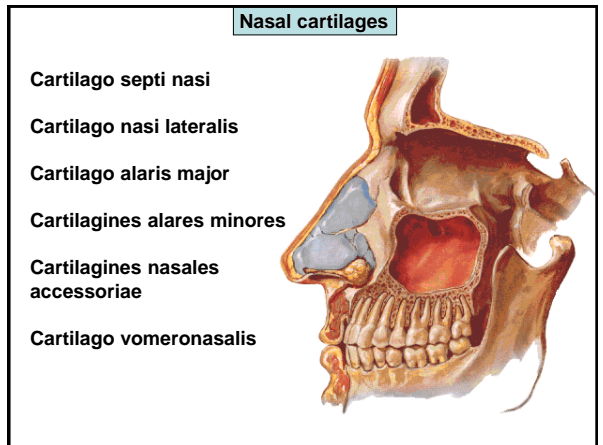

4

Septal cartilage



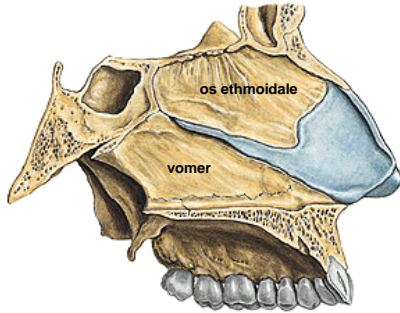

5

Lateral nasal cartilage



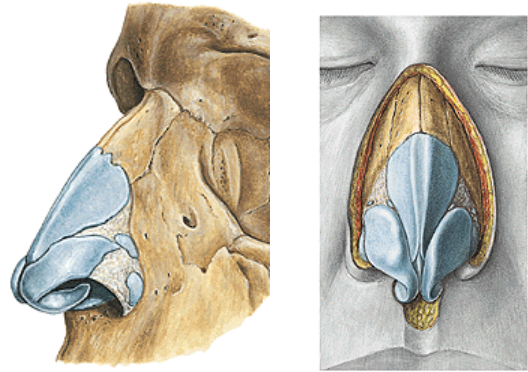

6

Nasal cavity

1. Vestibulum nasi

Skin with hairs -
vibrissae

2. Cavum nasi proprium



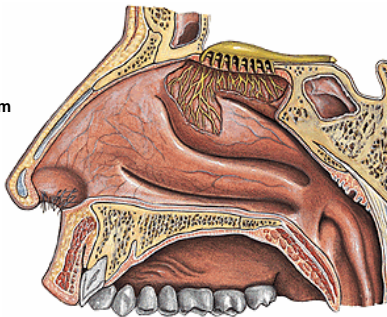

7

Proper nasal cavity

meatus nasi superior

meatus nasi medius

meatus nasi inferior

meatus nasi communis

meatus nasopharyngeus



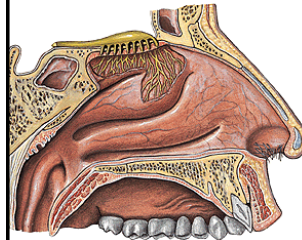

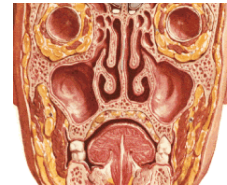

8



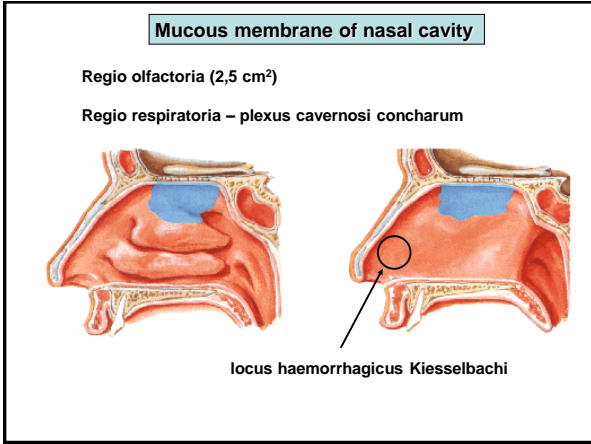

9



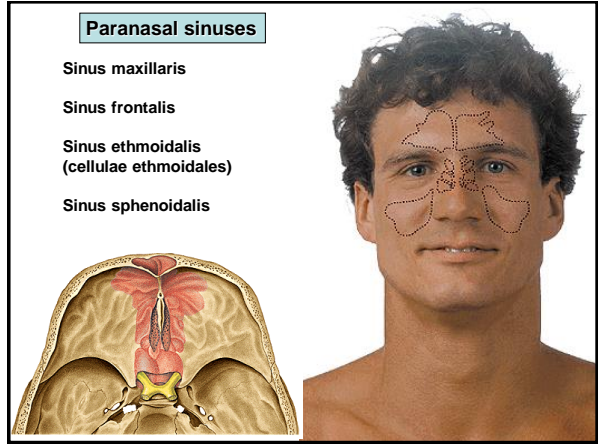

10



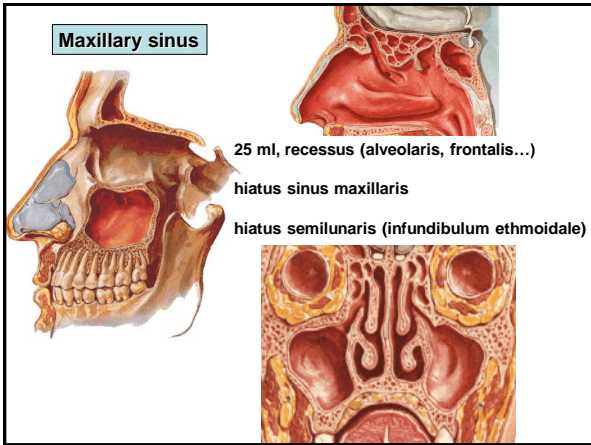

11



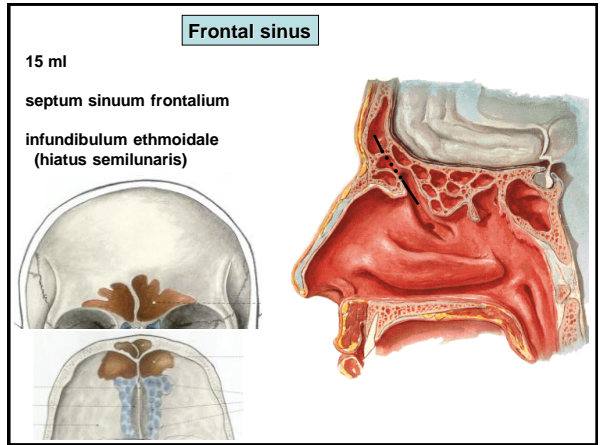

12



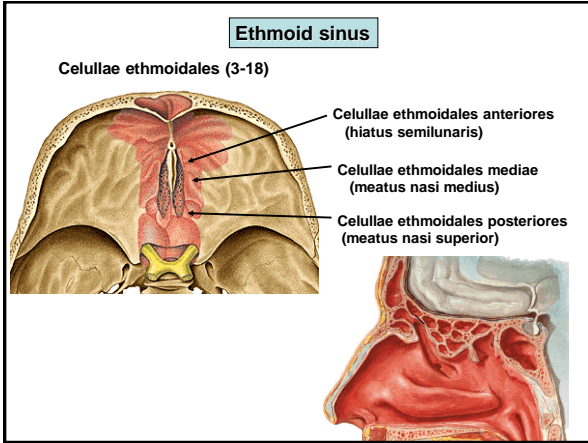

13



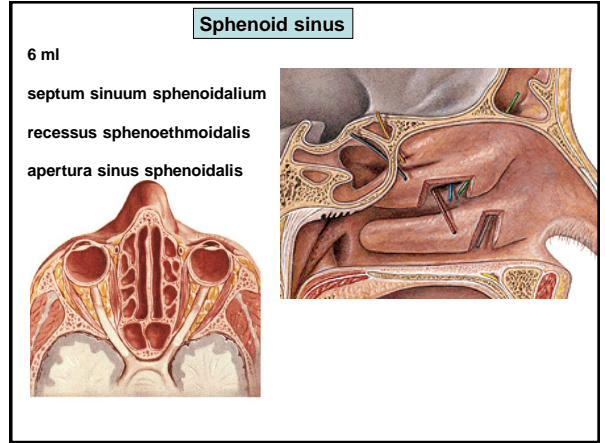

14



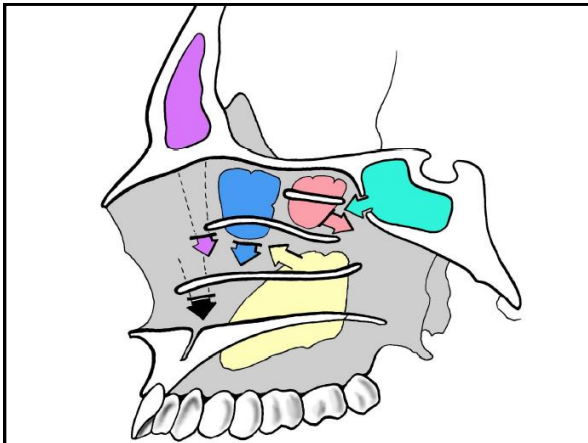

15



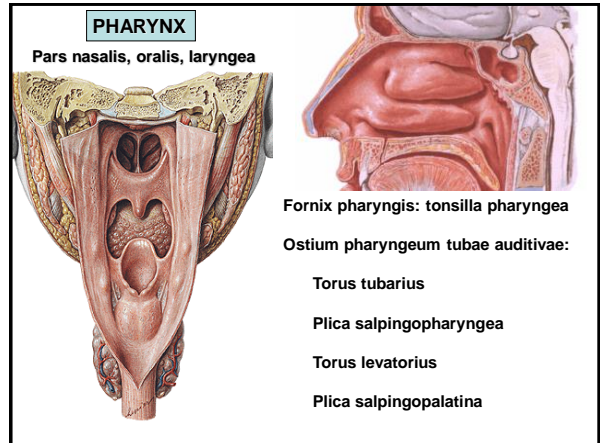

16



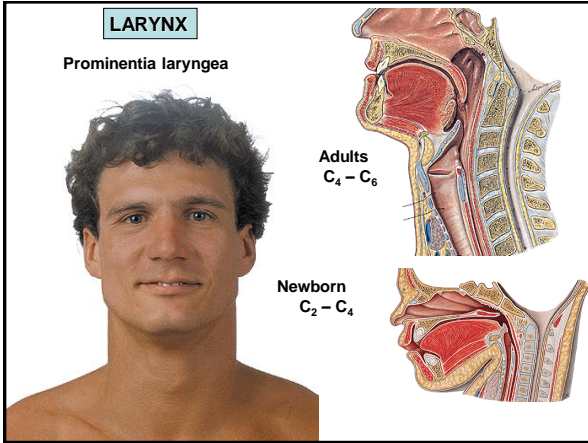

17



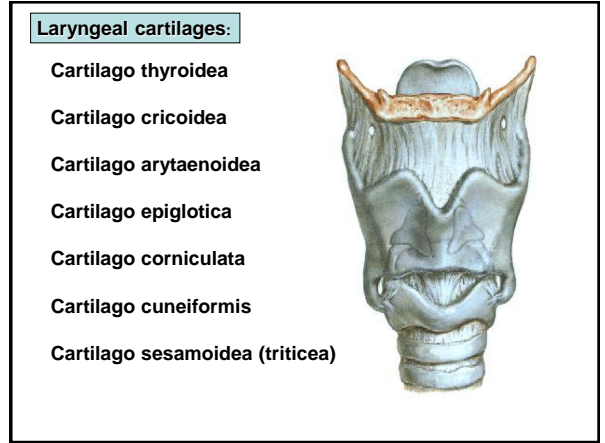

18



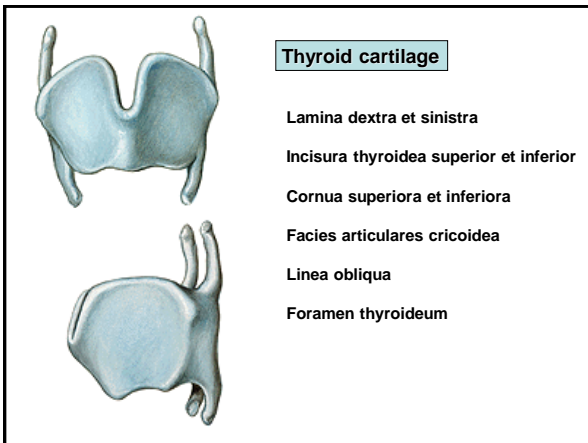

19



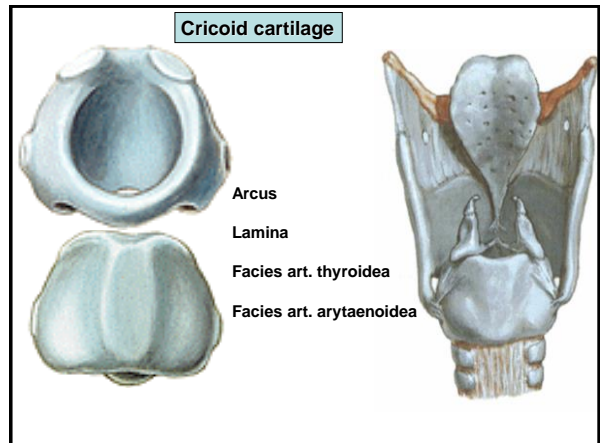

20



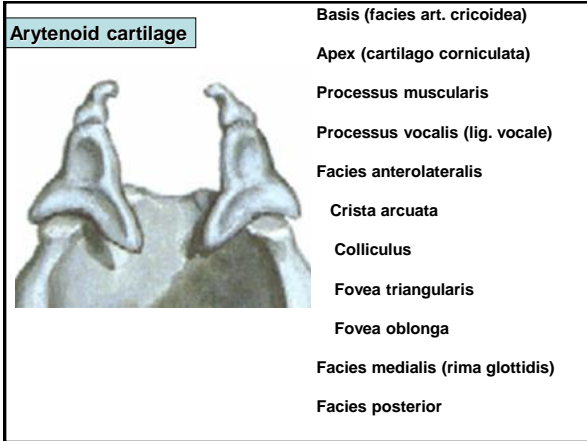

21



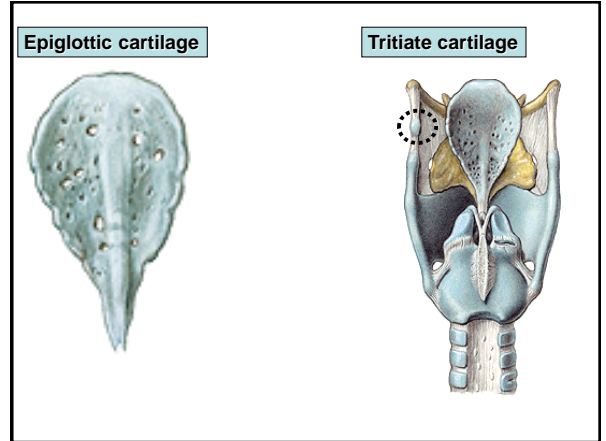

22



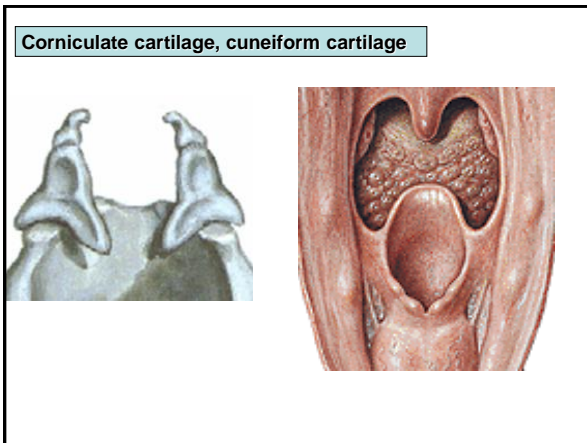

23



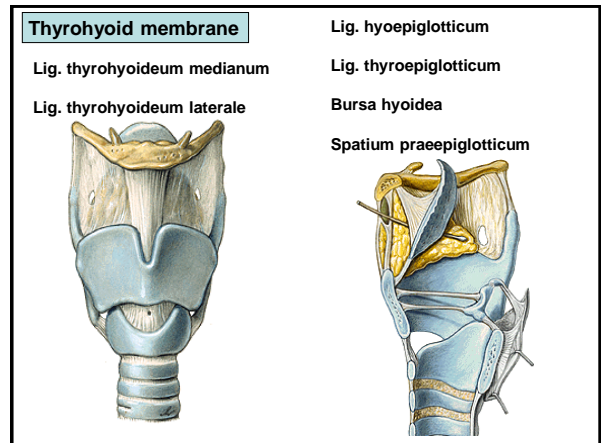

24



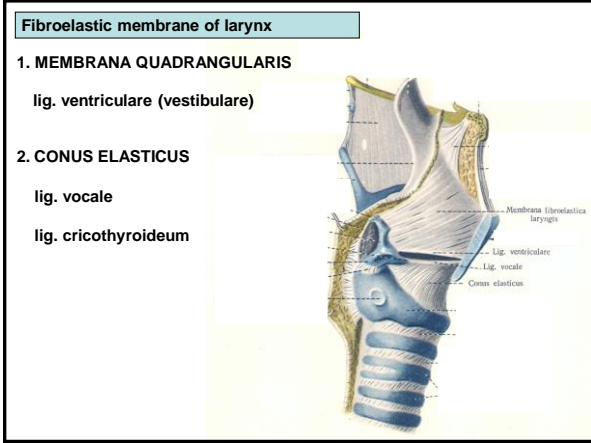

25



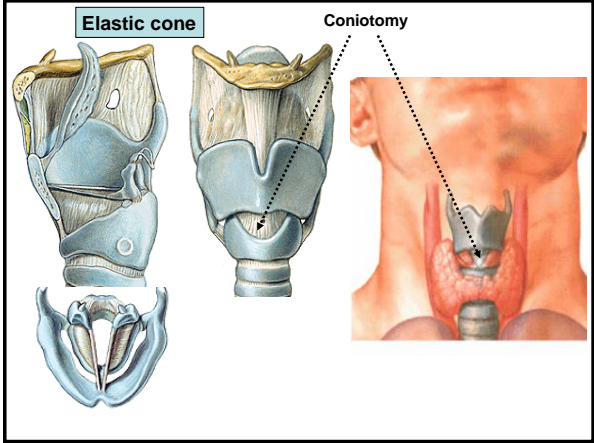

26



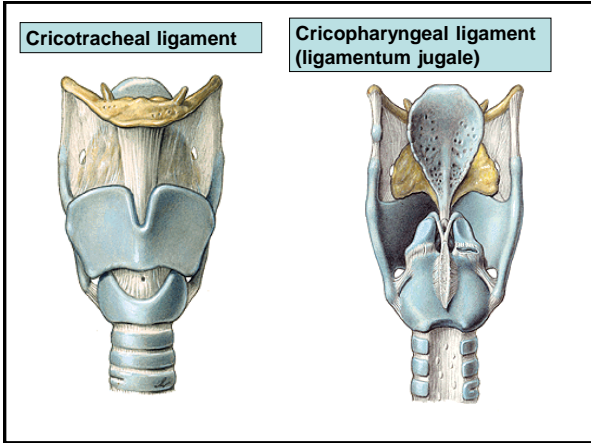

27



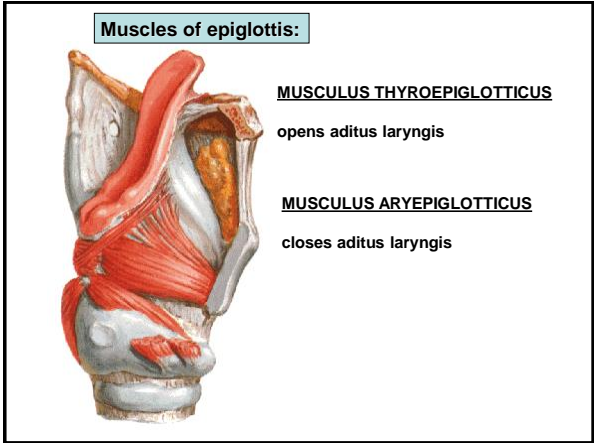

28



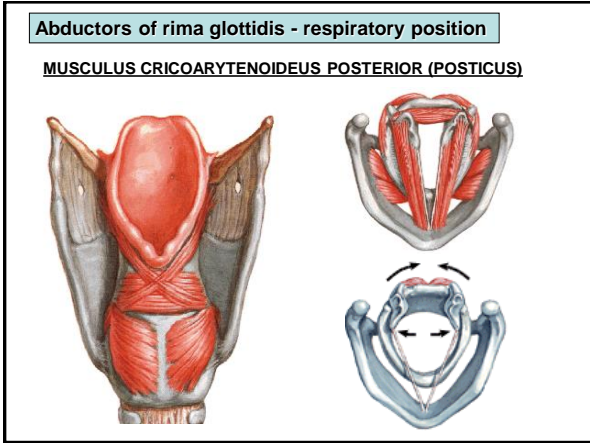

29



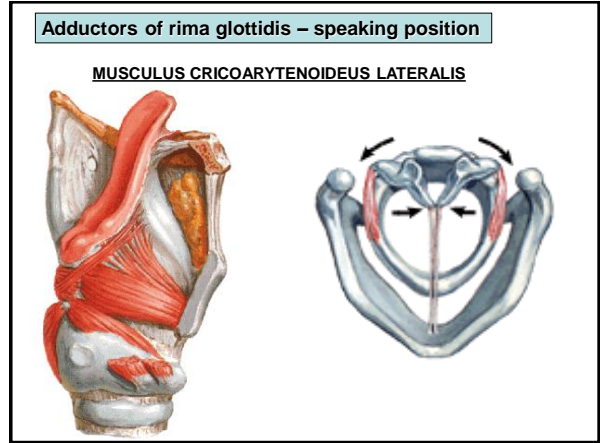

30



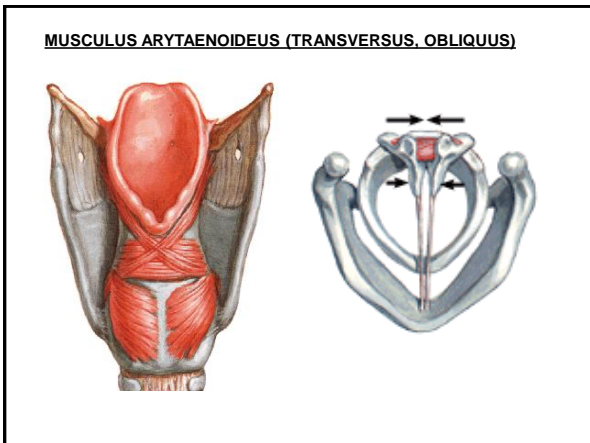

31



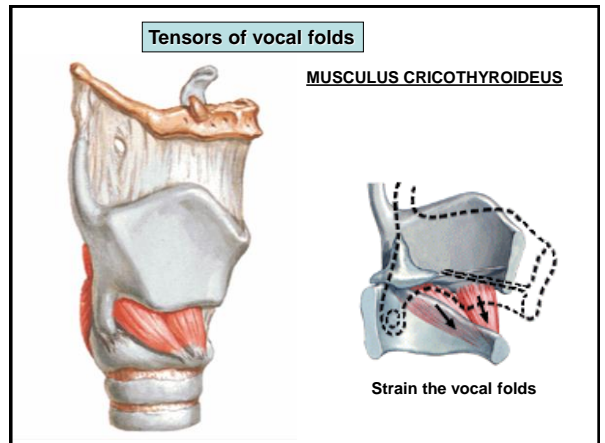

32



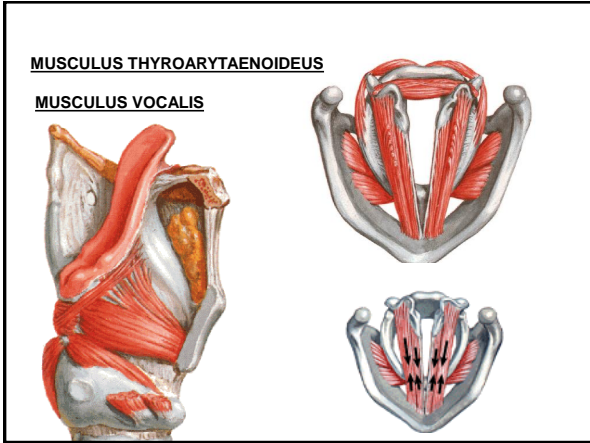

33



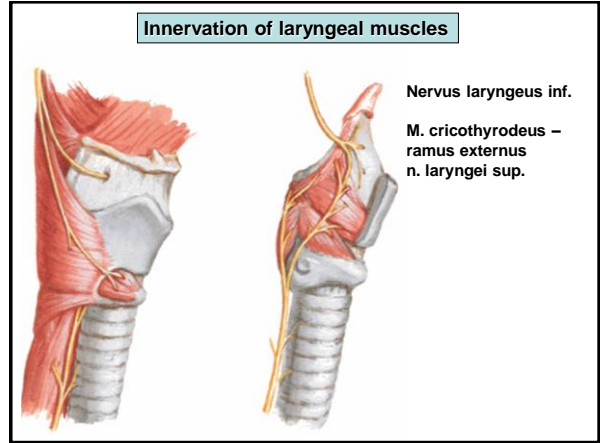

34



35



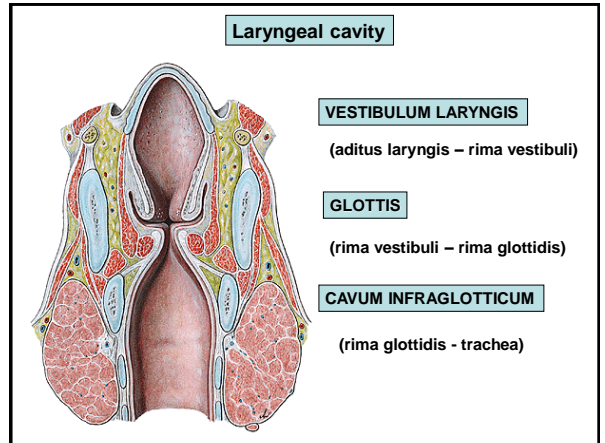

36



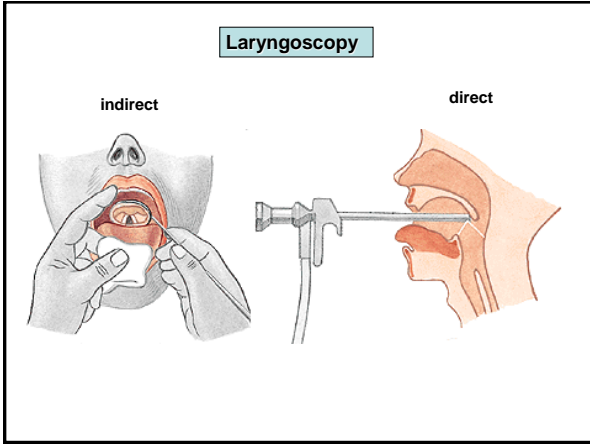

37



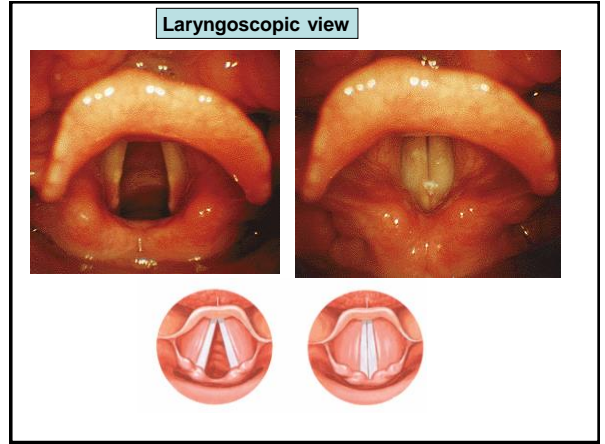

38



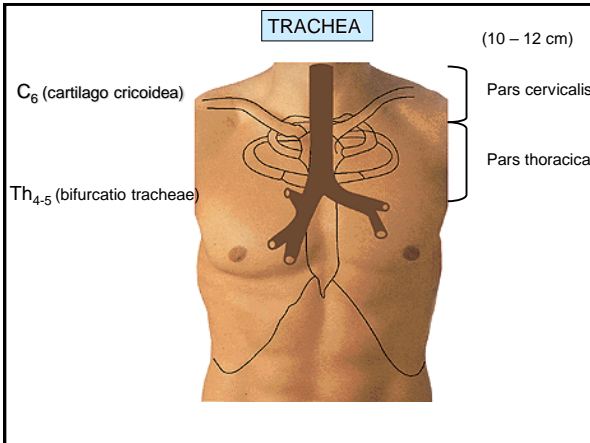

39



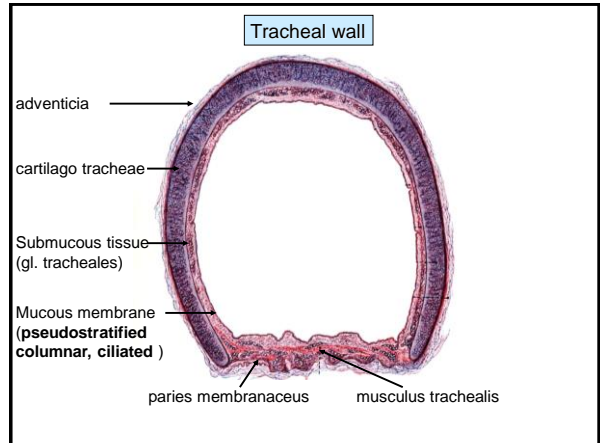

40



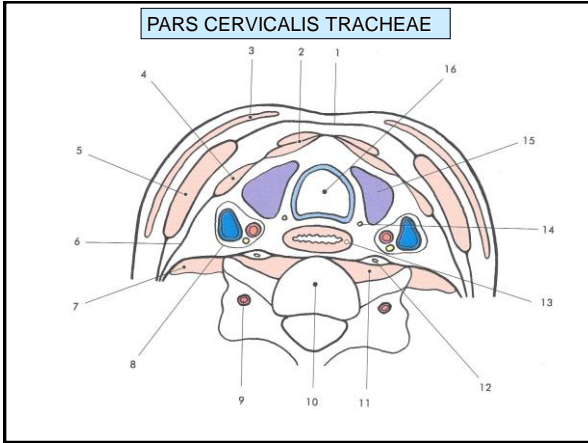

41



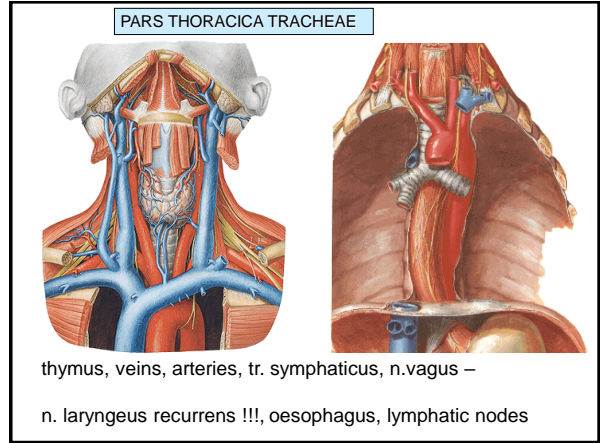

42



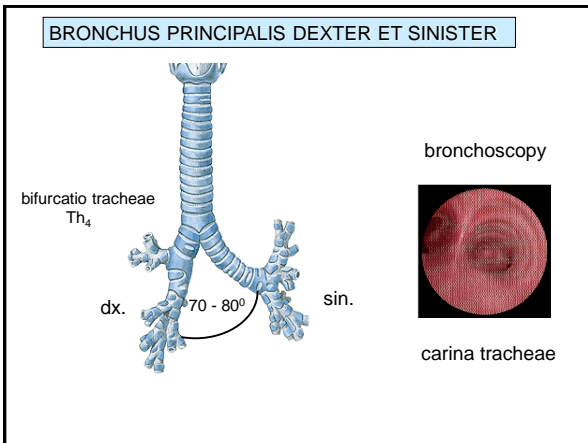

43



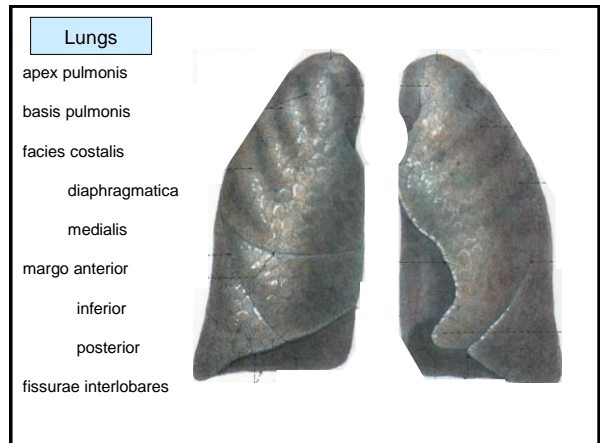

44



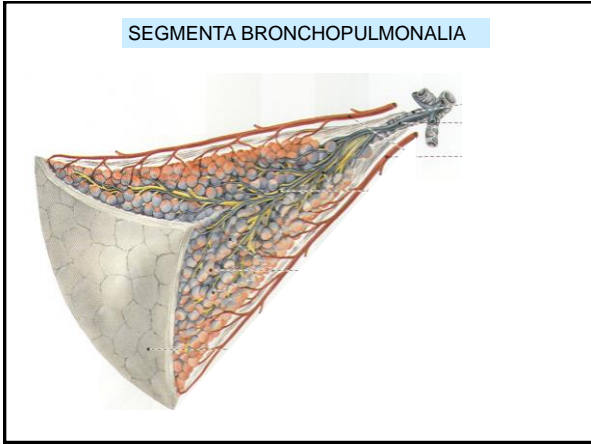

49



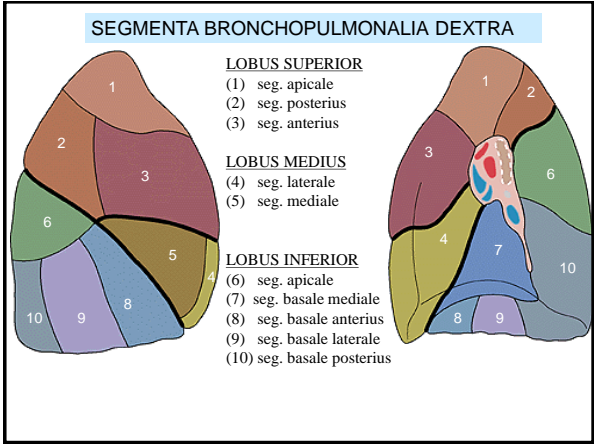

50



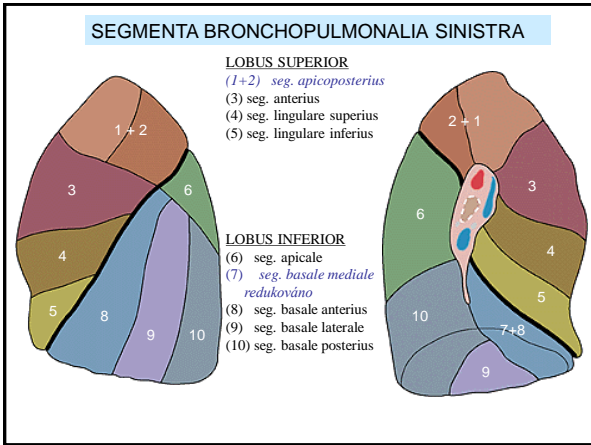

51



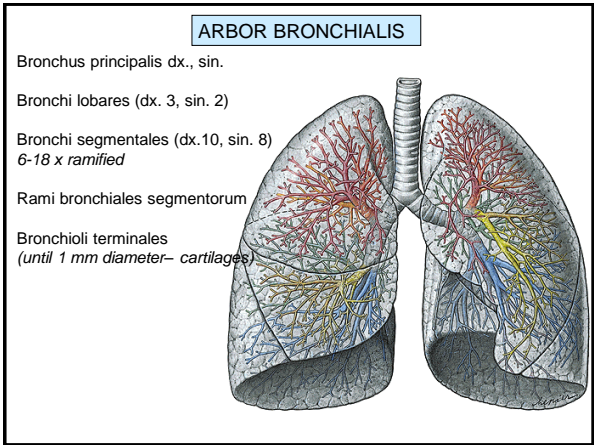

52



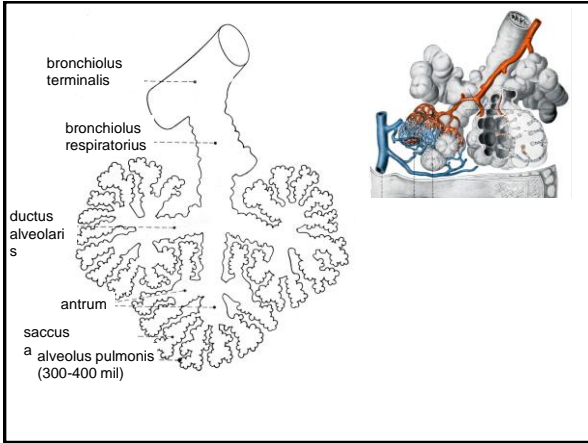

53



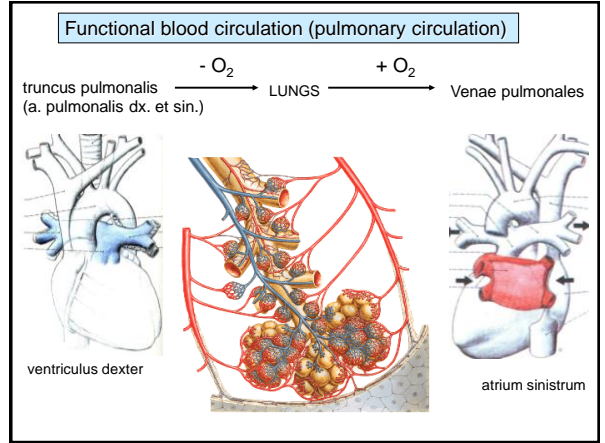

54



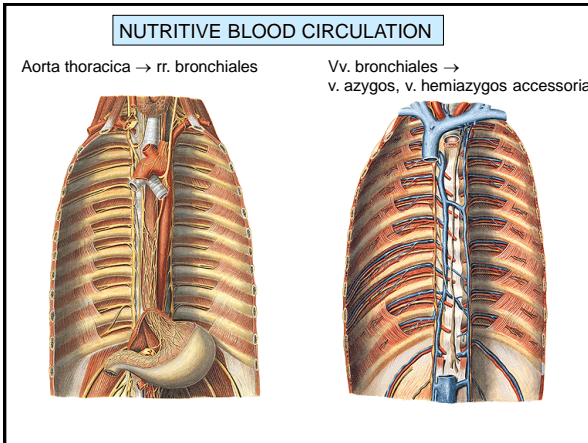

55



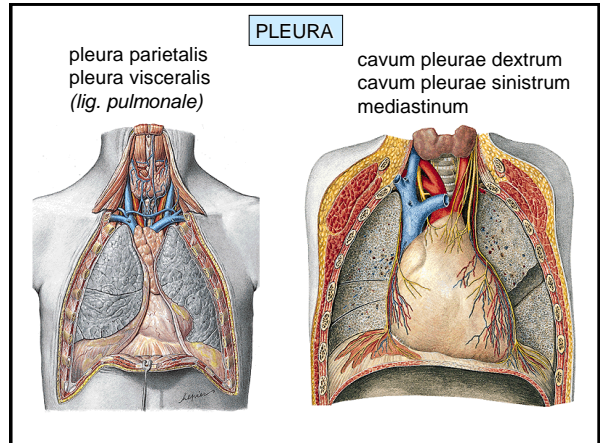

56



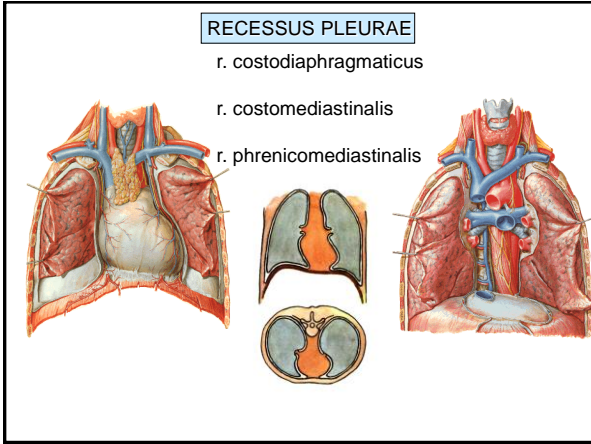

57



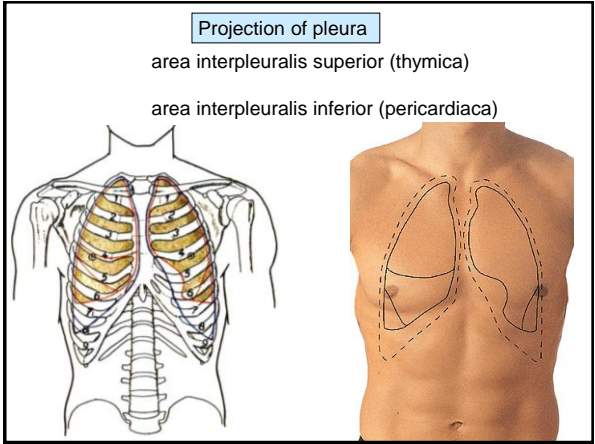

58



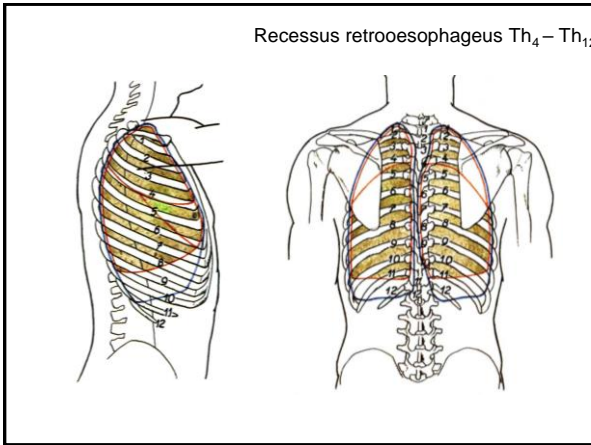

59



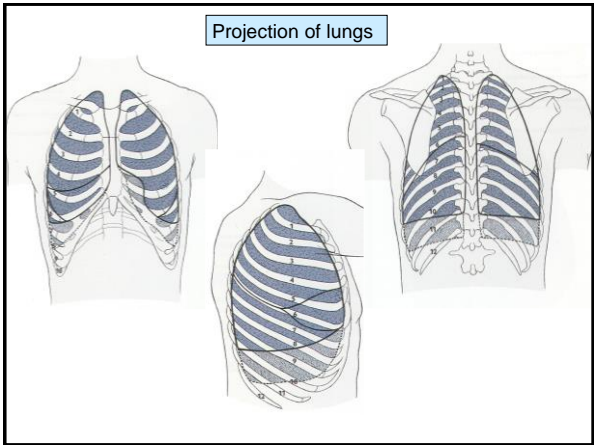

60



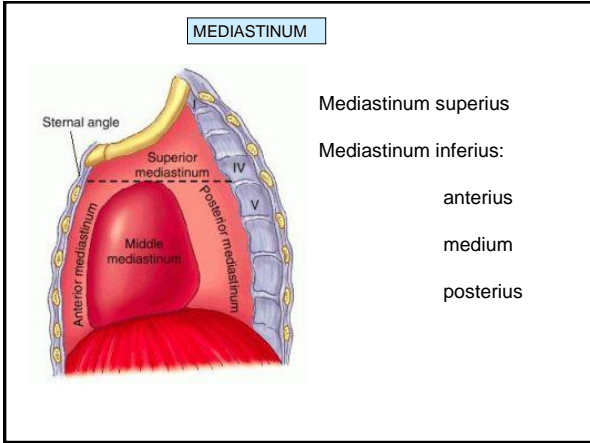

61



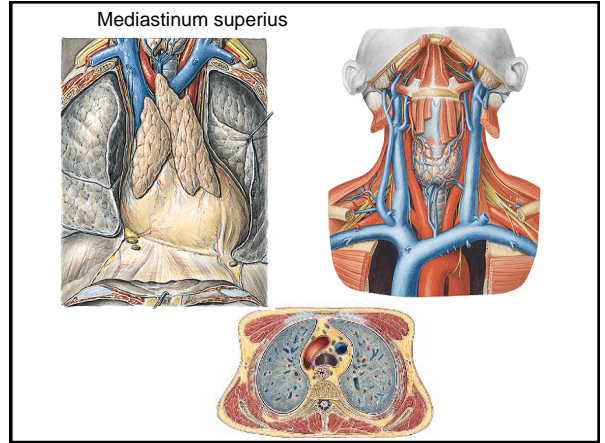

62



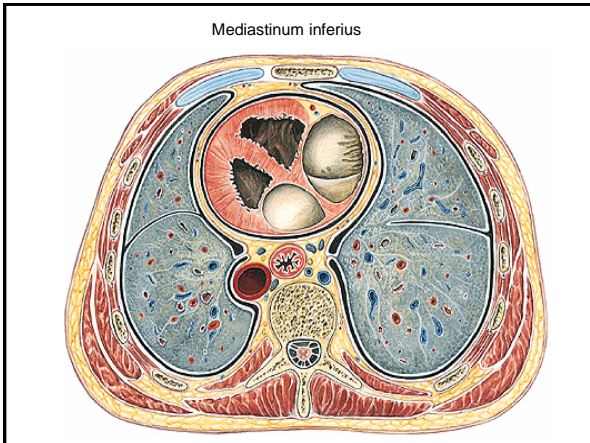

63



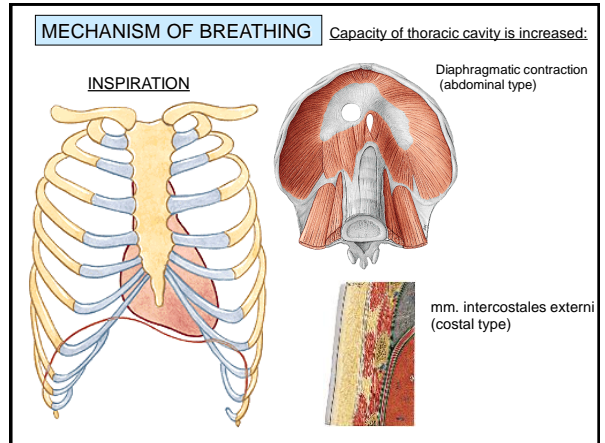

64



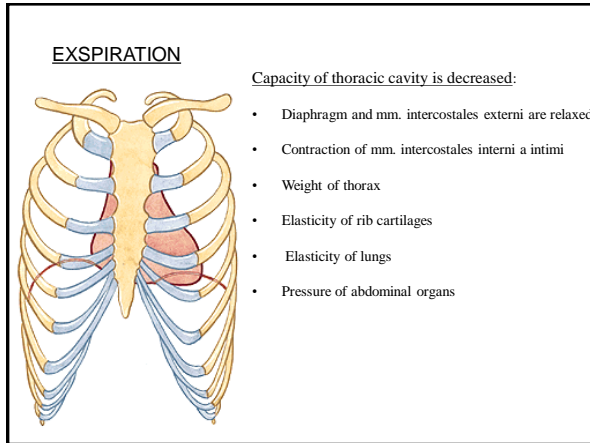

65



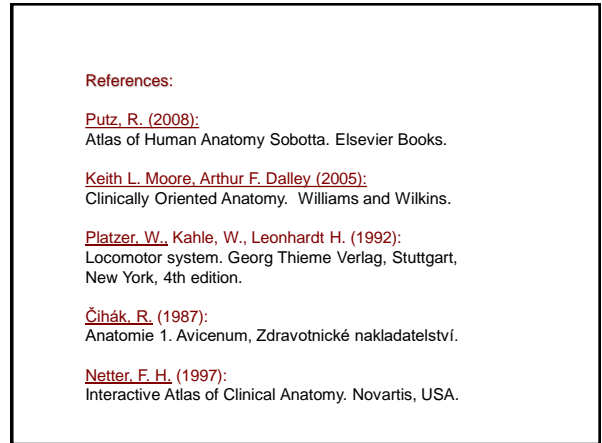

66