Digestive system I

1. **Microscopic anatomy of esophagus, stomach, small and large intestine**
2. Microscopic anatomy of liver, pancreas



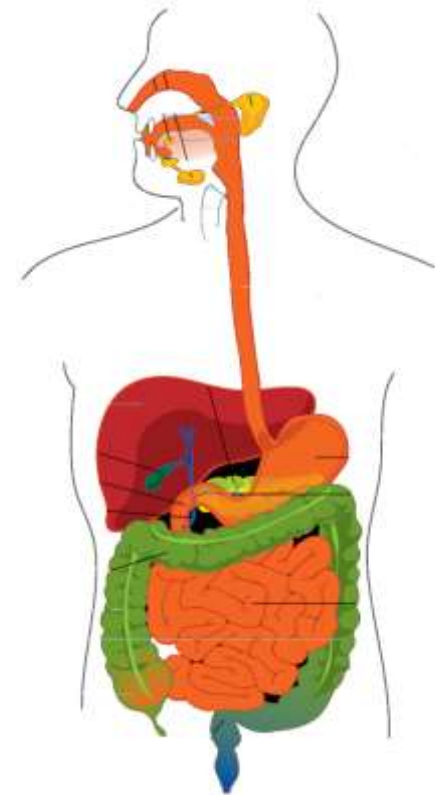

Petr Vaňhara, PhD

Department of Histology and Embryology LF MU
PVanhara@med.muni.cz

General architecture of hollow organs incl. gut tube

Four layers

- 1. **Mucosa** (Tunica mucosa)
- 2. **Submucosa** (Tela submucosa)
- 3. **Tunica muscularis externa**
- 4. **Serosa/adventitia**



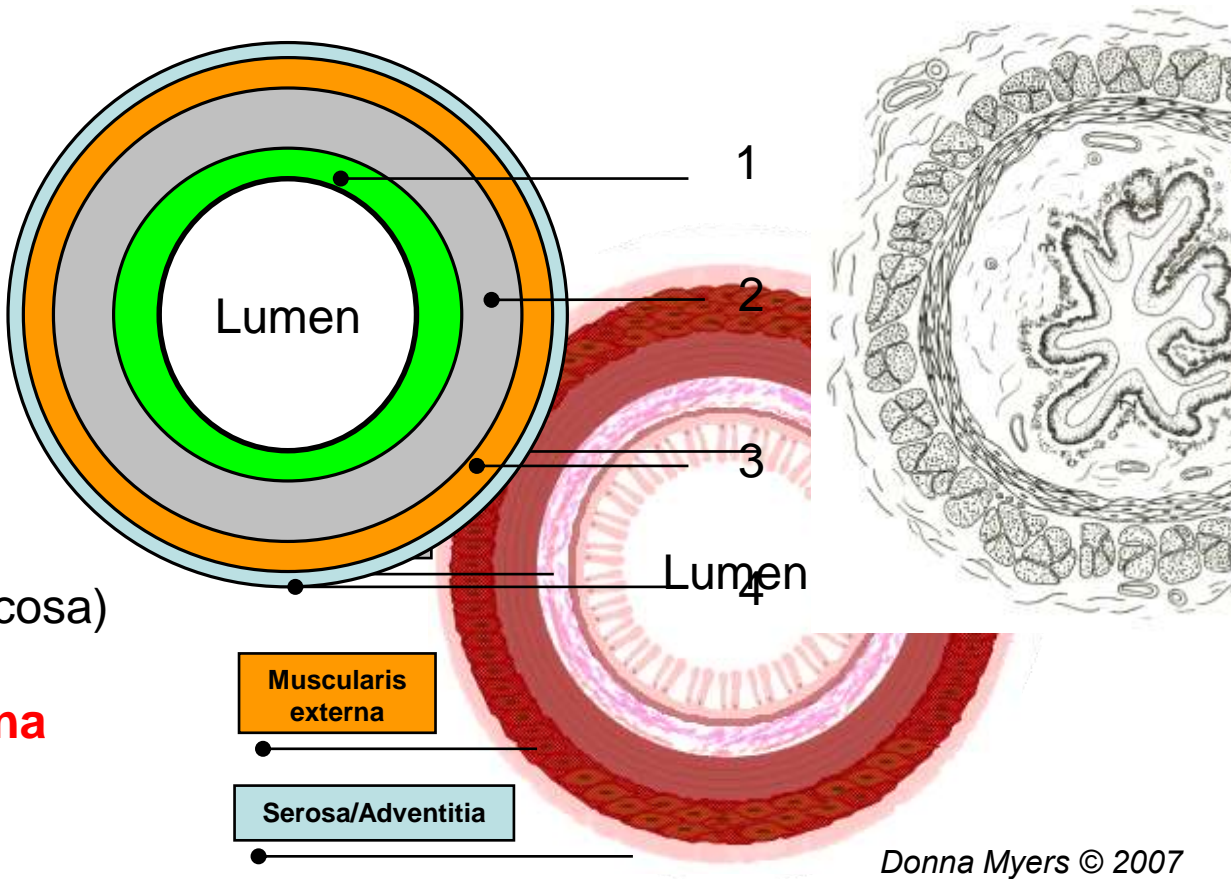

Esophagus
x-section



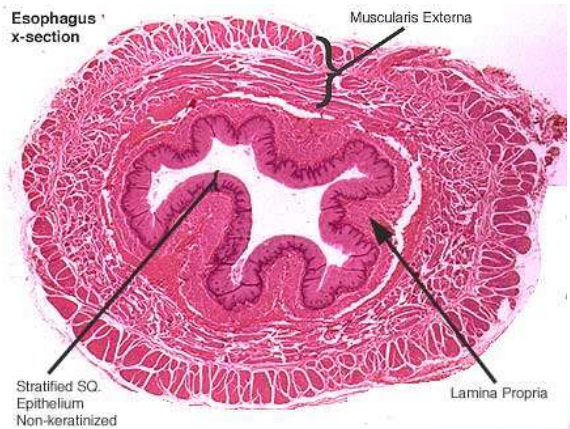

Muscularis Externa

Stratified SQ.
Epithelium
Non-keratinized

Lamina Propria



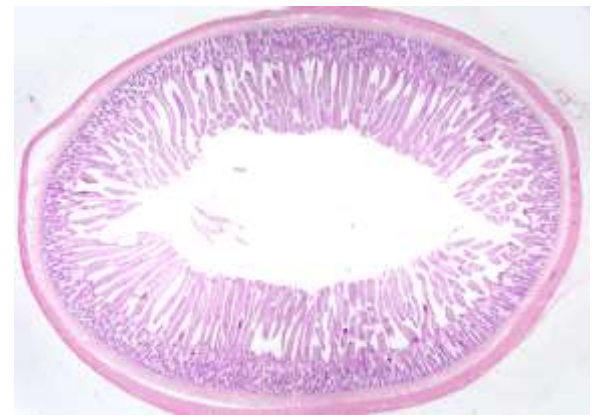

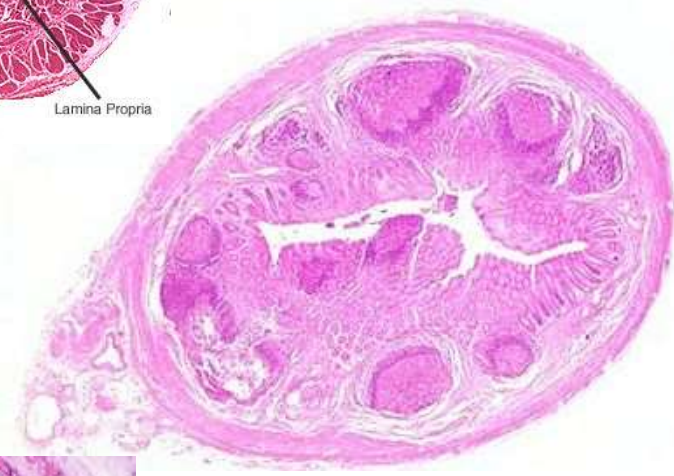

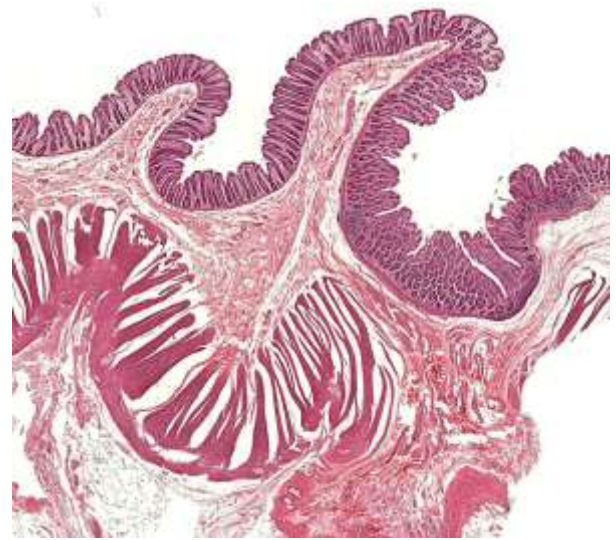

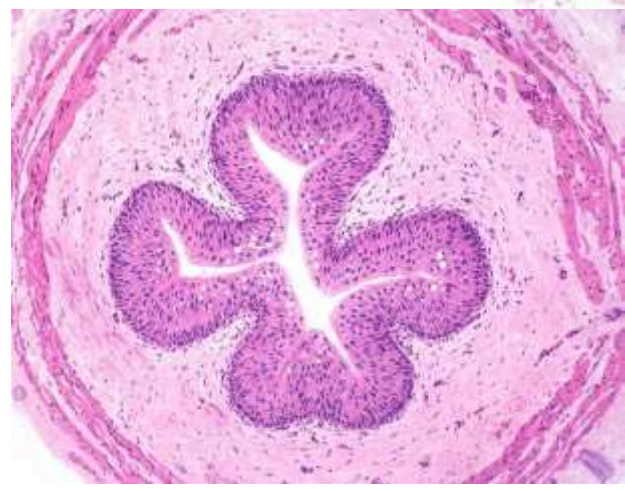

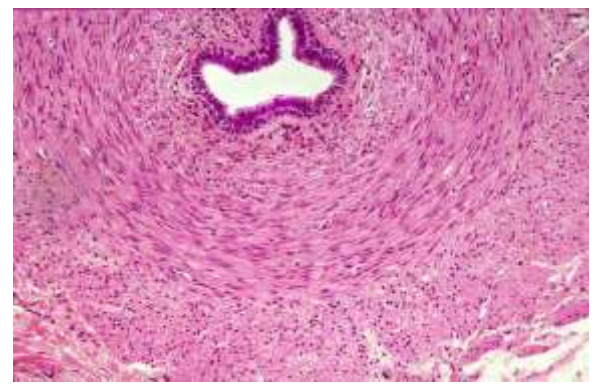

General architecture of hollow organs incl. gut tube



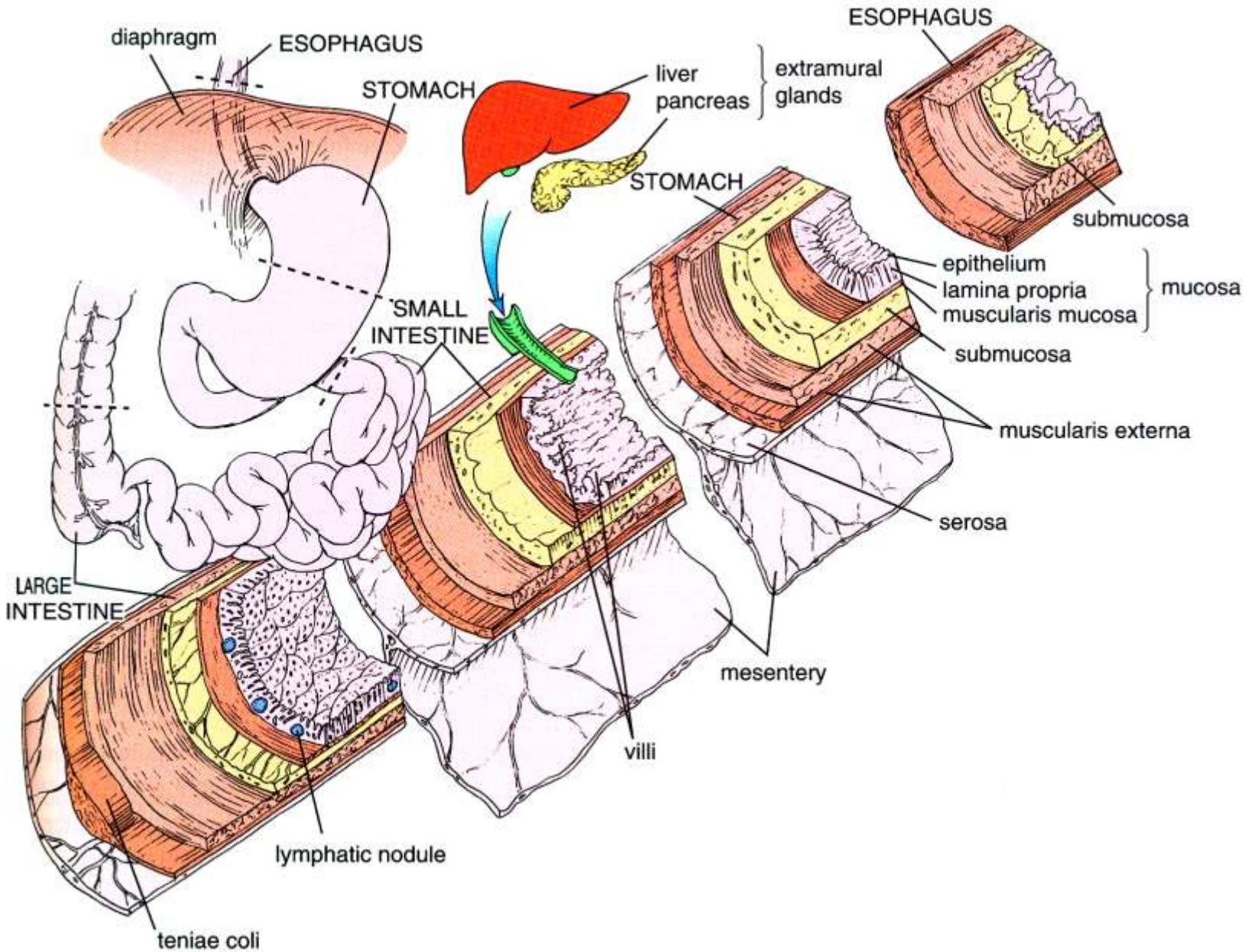

Mucosa (Tunica mucosa)

- inner layer of gut tube
- protective, absorption and resorption
- microscopic structure depending on localization

- **Lamina epithelialis** mucosae
- **Lamina propria** mucosae
- **Lamina muscularis** mucosae



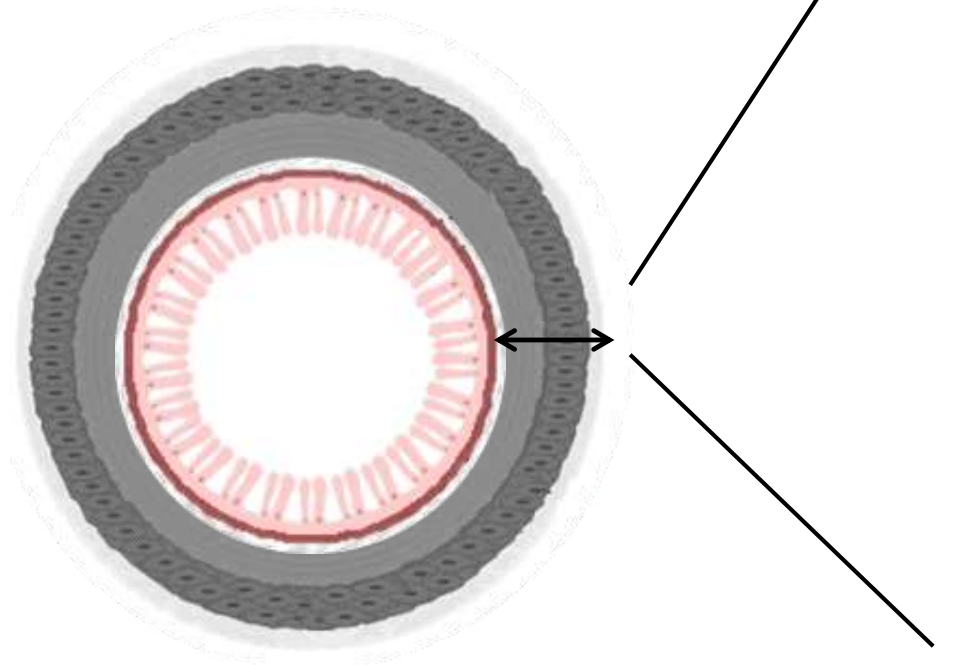

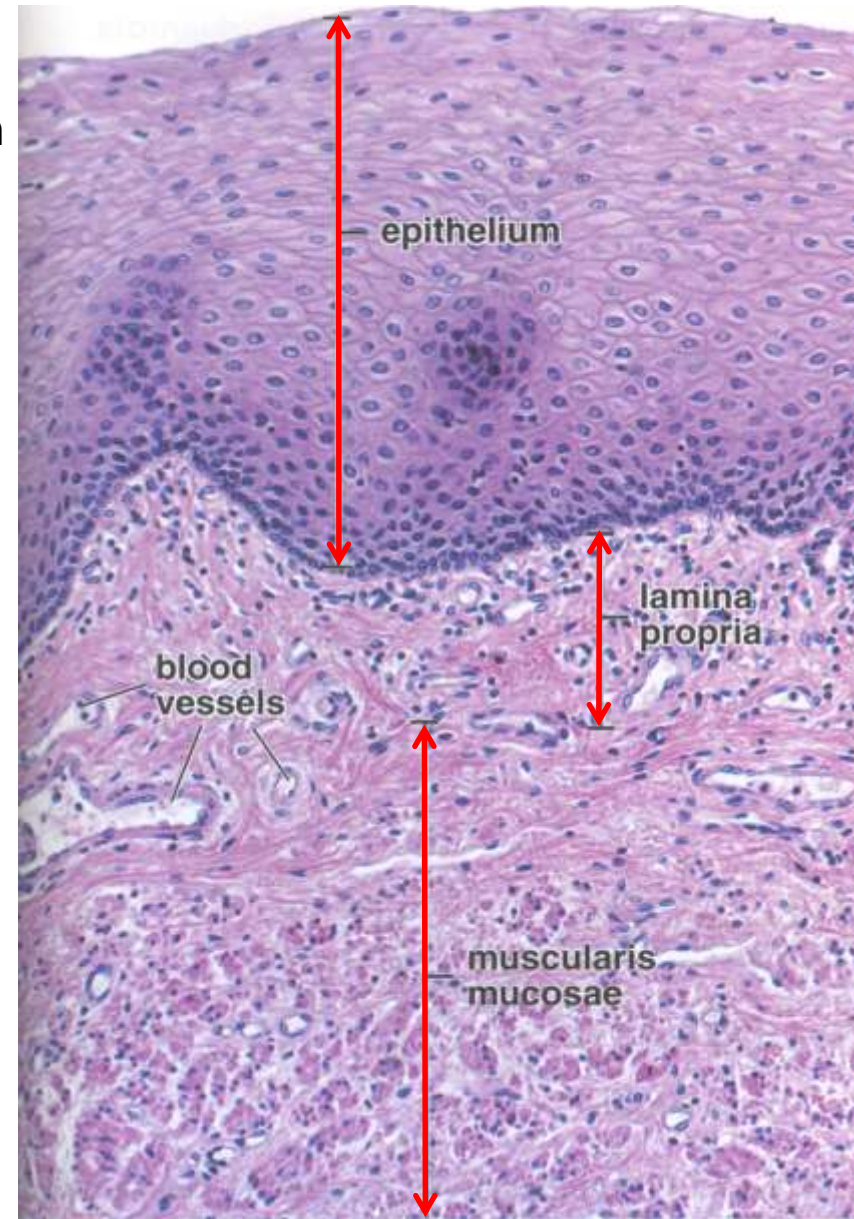

Mucosa (Tunica mucosa)

- Lamina epithelialis mucosae

- epithelium type corresponding to function of gut tube
- oral cavity, pharynx, esophagus, anus – **stratified squamous ep.**
- stomach, intestine – **simple columnar**
- **mucus** - secreted by mucosal or submucosal glands (oral cavity, esophagus), secretory epithelium (stomach) or goblet cells (intestine)



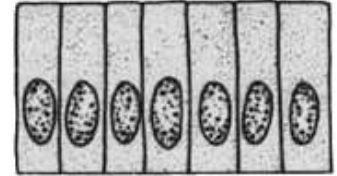

- Lamina propria mucosae

- Layer of mucosal connective tissue – loose collagen
- Fenestrated blood capillaries – transport of metabolite (intestine)
- mucosal glands in some regions /esophagus)
- innervations, immune system



- Lamina muscularis mucosae

- smooth muscles in two layers (inner circular, outer longitudinal)
- small mechanical movements of mucosa facilitating secretion and absorption independently on peristaltic movements.



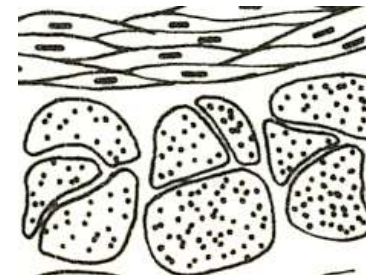

Submucosa (Tela submucosa)

Submucosal connective tissue

- distinct layer of loose connective tissue
- defines shape of mucosa (rugae, plicae)
- larger blood and lymph veins nourishing mucosa, muscularis externa and serosa
- **innervations** – nerve plexus - **plexus submucosus Meissneri**
 - = groups of multipolar neurons and small ganglions, visceral sensory fibers (sympaticus) and fibers and terminal ganglions of parasympaticus (enteric nerve system)
- glands – different in different regions
 - protective function

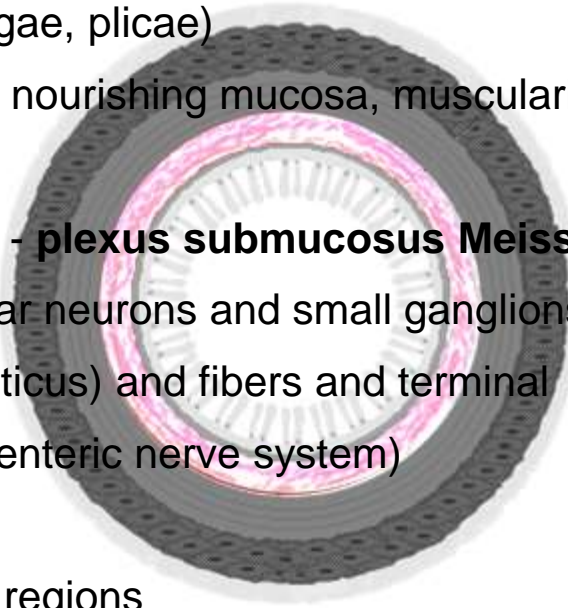

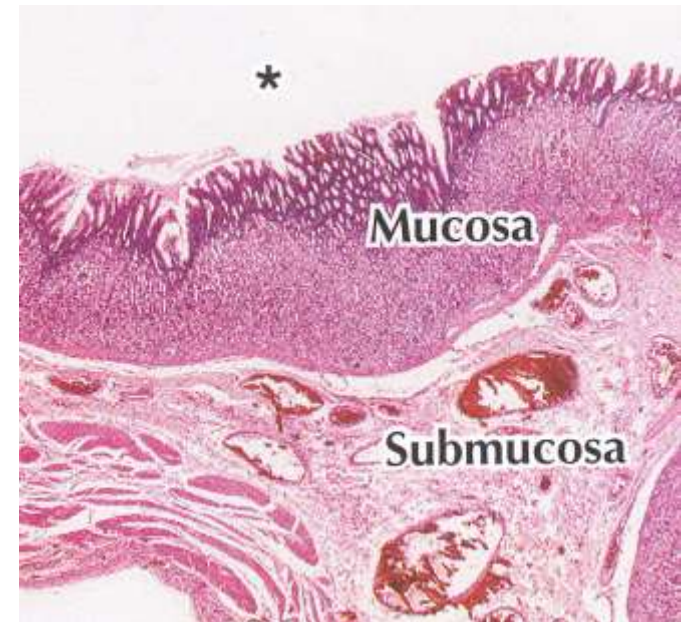

Outer muscular layers (Tunica muscularis externa)

- Two concentric, thick layers of smooth muscle, separated by thin layer of connective tissue
- Inner – **circular**, outer – **longitudinal** (spiral)
- Myenteric (Auerbach) plexus
- Peristaltic – passage through the gut tube
- **Local modifications of m.e.**
 - pharyngoesophageal sphincter + external anal sphincter – skeletal muscles
 - stomach – third - oblique - layer
 - taenie coli – thickened part of longitudinal layer in colon



Circular



Longitudinal



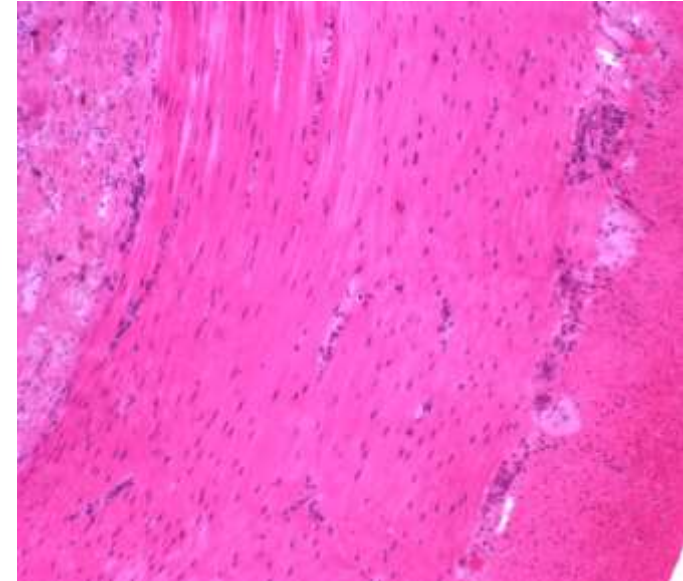

Serosa/Adventitia (Tunica serosa/adventitia)

- outermost layer of gut tube

- Serosa

- serous membrane of loose connective tissue (Lamina propria serosae) and single layer squamous epithelium (L. epithelialis serosae)
- syn. mesothelium, visceral peritoneum
- continuous with mesenterium
- barrier against various pathogens , antiadhesive properties – intracoelomic movements, immune functions (Ag presentation), ECM production, etc.

- Adventitia

- some parts of the tube are not covered with epithelium
- esophagus in thorax, parts of digestive system in peritoneal cavity in walls (duodenum, part of colon, rectum, anal canal)
- connective tissue only continuous with connective tissue of the walls



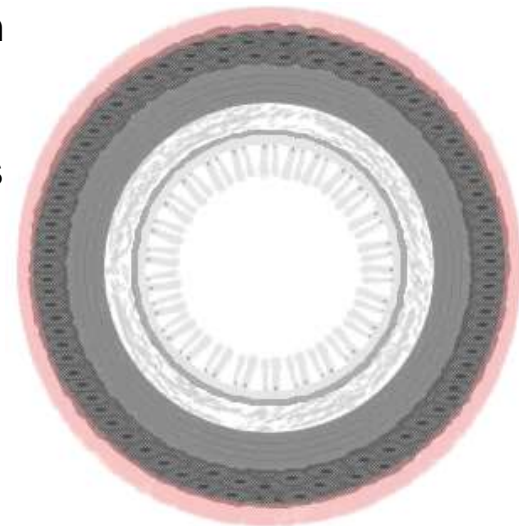

Esophagus (Oesophagus)

- Mucosa

- nonkeratinized stratified squamous epithelium → mechanically protects esophageal tissue
- L. propria contains cardiac glands (tubular mucinous) and diffuse lymphatic tissue

- Submucosa

- loose collagen connective tissue, defines shape of mucosa
- blood and lymph veins, plexus submucosus Meissneri
- submucosal glands (tubular mucinous)
- diffuse lymphatic tissue



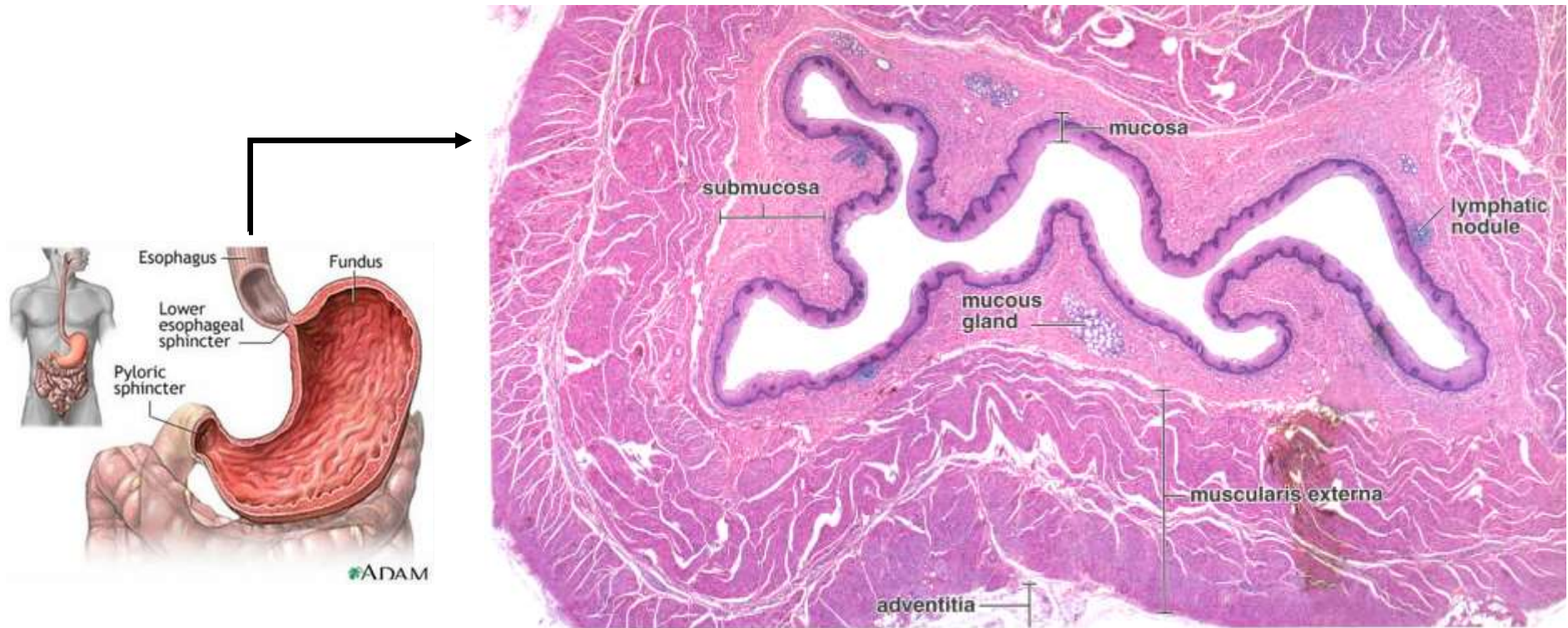

Esophagus (Oesophagus)

- Muscularis externa

- inner circular and outer longitudinal layer
- plexus myentericus Auerbachi
- upper third – skeletal muscle, mid third – mixed smooth and skeletal, lower third – smooth muscles only

- Adventitia

- neck and chest – connects esophagus with surrounding tissue
- loose connective tissue
- in peritoneal cavity - serosa



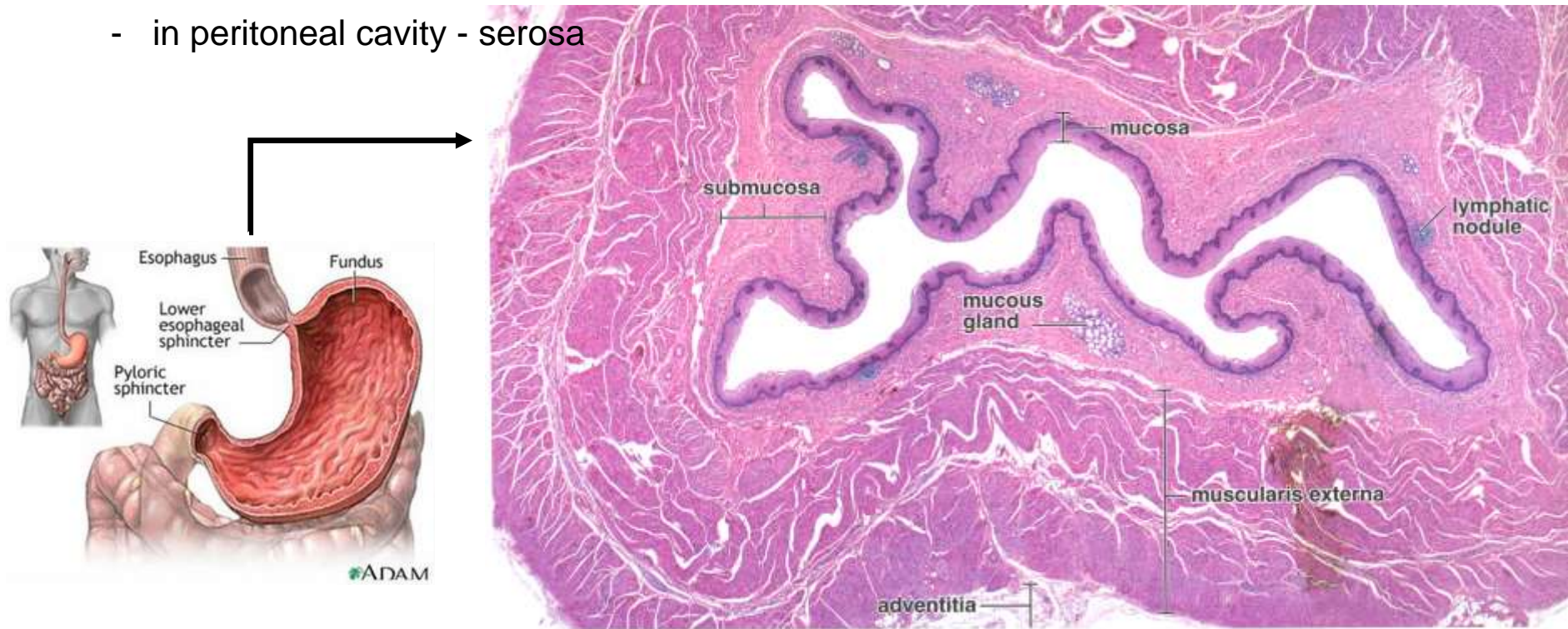

Cardia of stomach – connection with esophagus

Nonkeratinized stratified squamous epithelium → simple columnar epithelium



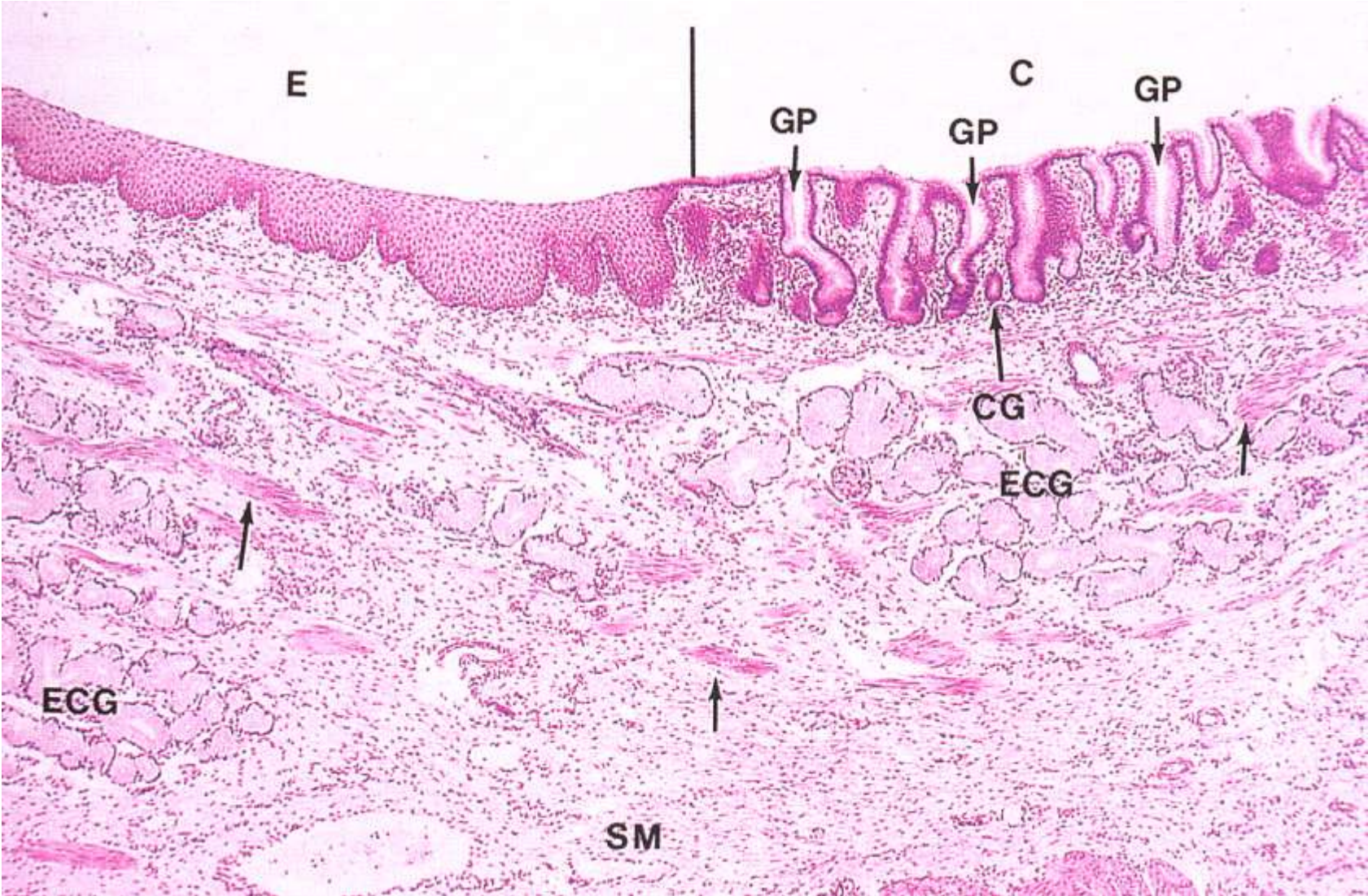

Stomach (Ventriculus, Gaster)

- general anatomy of hollow tube
- anatomical regions differ also in histologic structure
- rugae gastricae (submucosa)



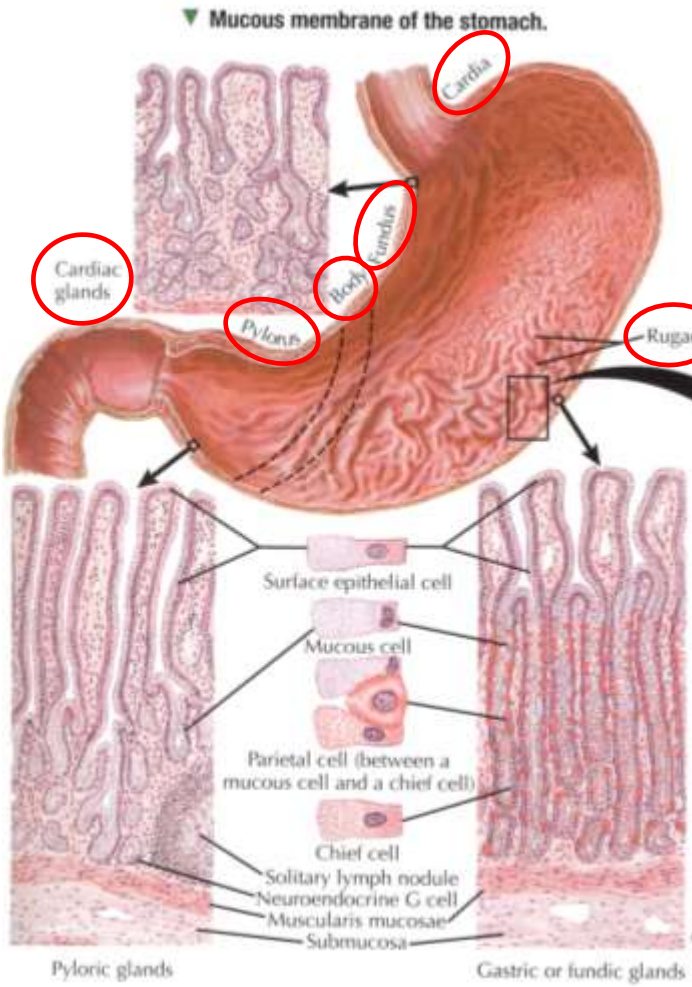

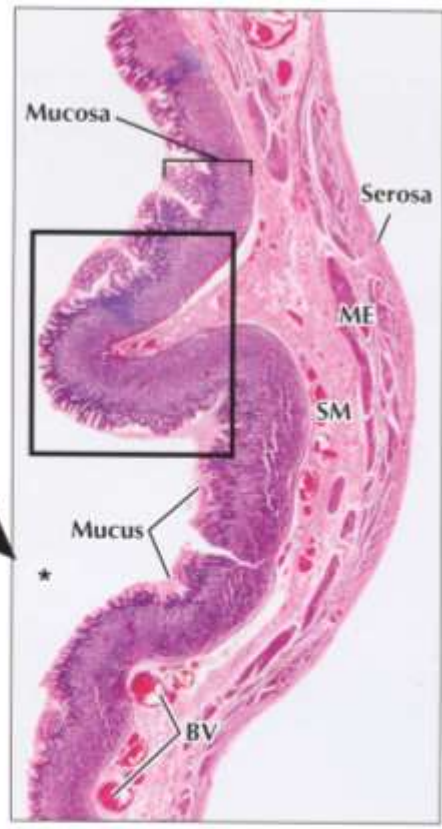

▲ Light micrograph (LM) of the stomach wall showing four concentric layers at low magnification. A thick mucosa (formed mostly of tightly packed gastric glands) lines the lumen (★). The rectangle indicates a ruga consisting of a submucosal connective tissue core covered by mucosa. A thick layer of mucus secreted by surface cells forms a barrier over the mucosa for protection of tissues from acid and proteolytic enzymes in the lumen. The submucosa (SM) has prominent blood vessels (BV). Serosa covers the muscularis externa (ME) externally. 10×. H&E.

F. Netter

Stomach (Ventriculus, Gaster)

- Gastric mucosa

- simple columnar epithelium

- surface epithelium produces mucus

(mucinogenic granules, high content of HCO_3^- , K^+)

= protective function

- areae gastricae, foveolae gastricae

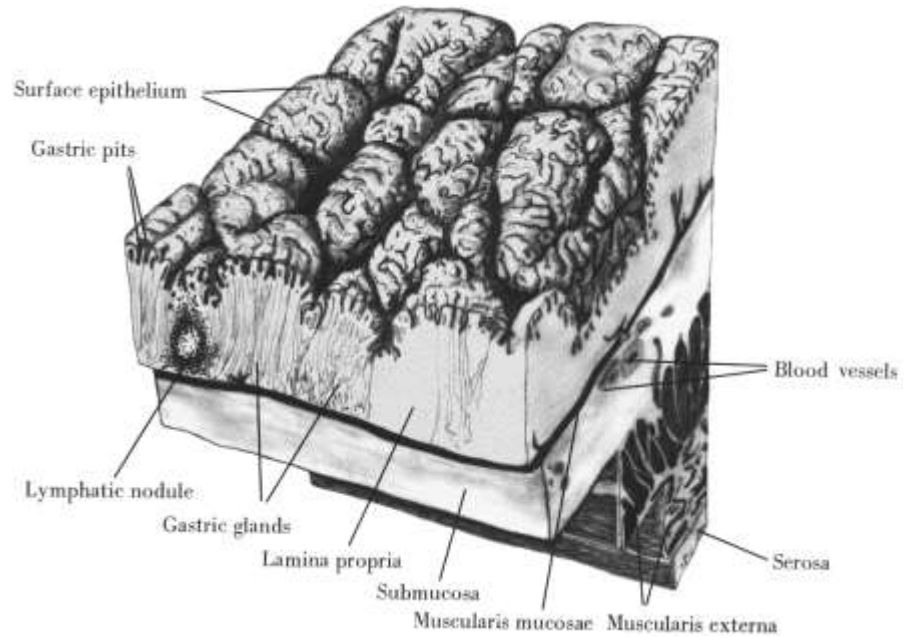

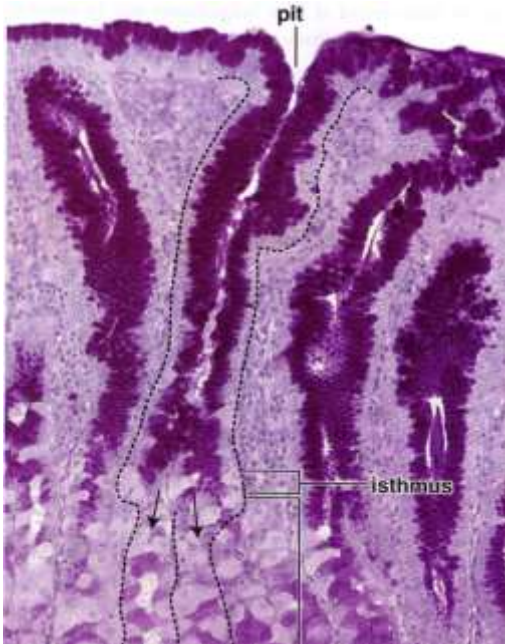

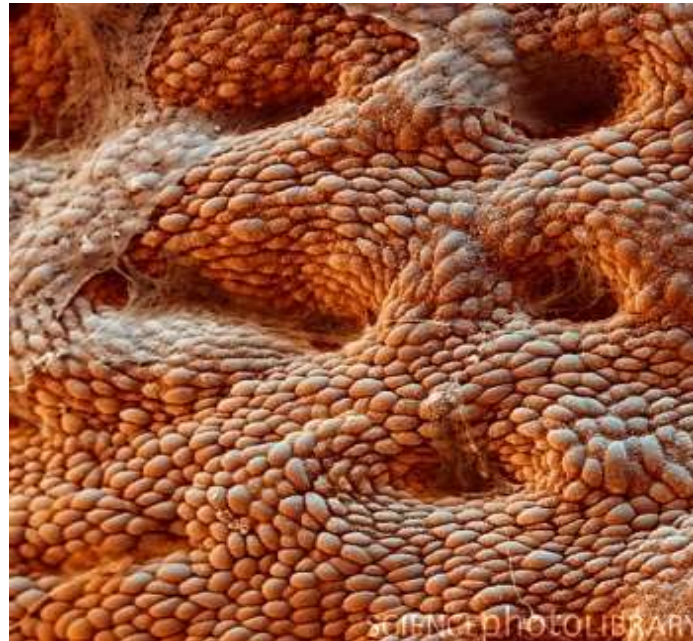

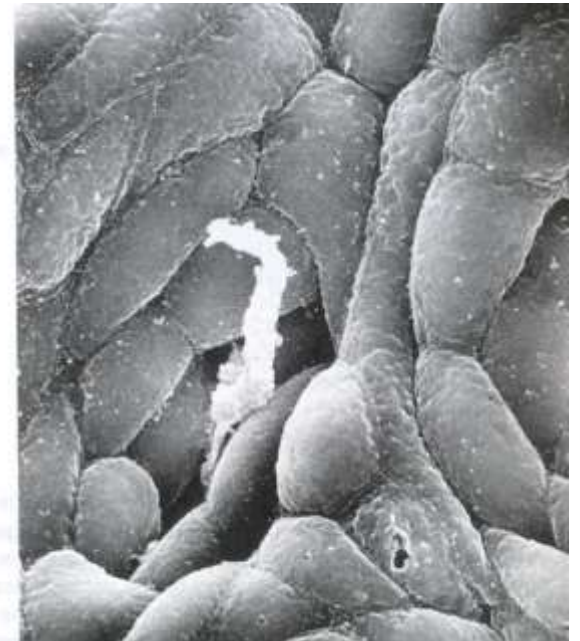

Stomach (Ventriculus, Gaster)

- Gastric mucosa
- L. propria contains large amount of glands

- Gl. cardiacae
- Gl. pyloricae
- Gl. gastricae propriae

Mucous
Secrete gastric juice



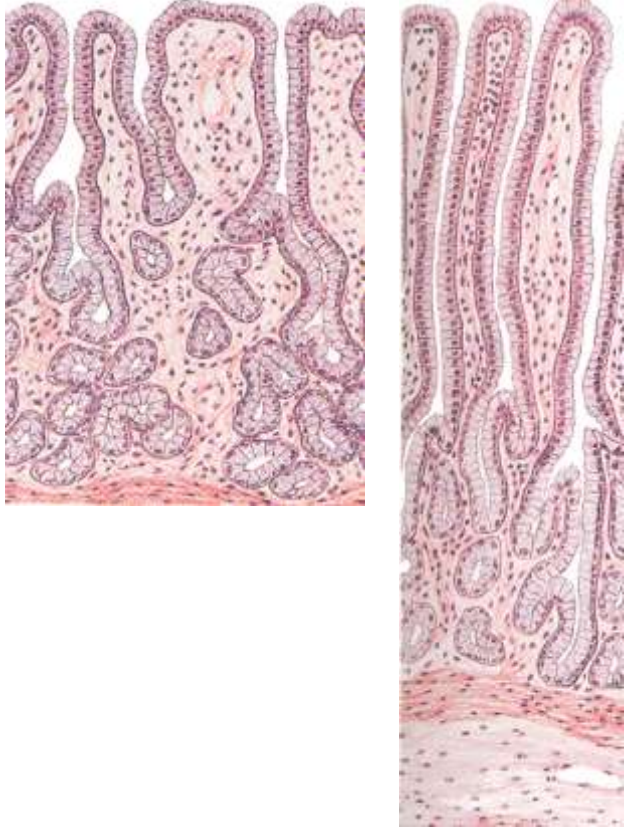

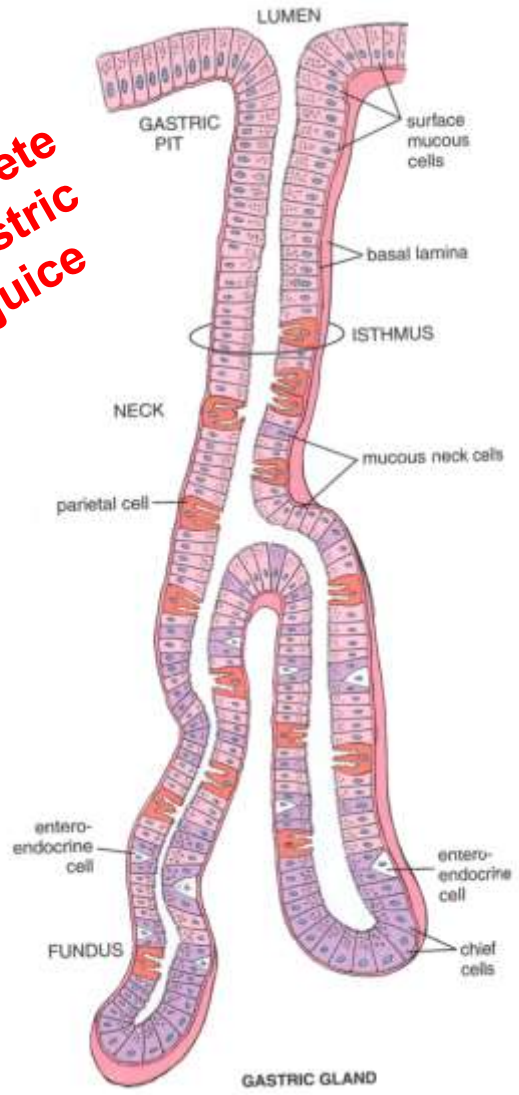

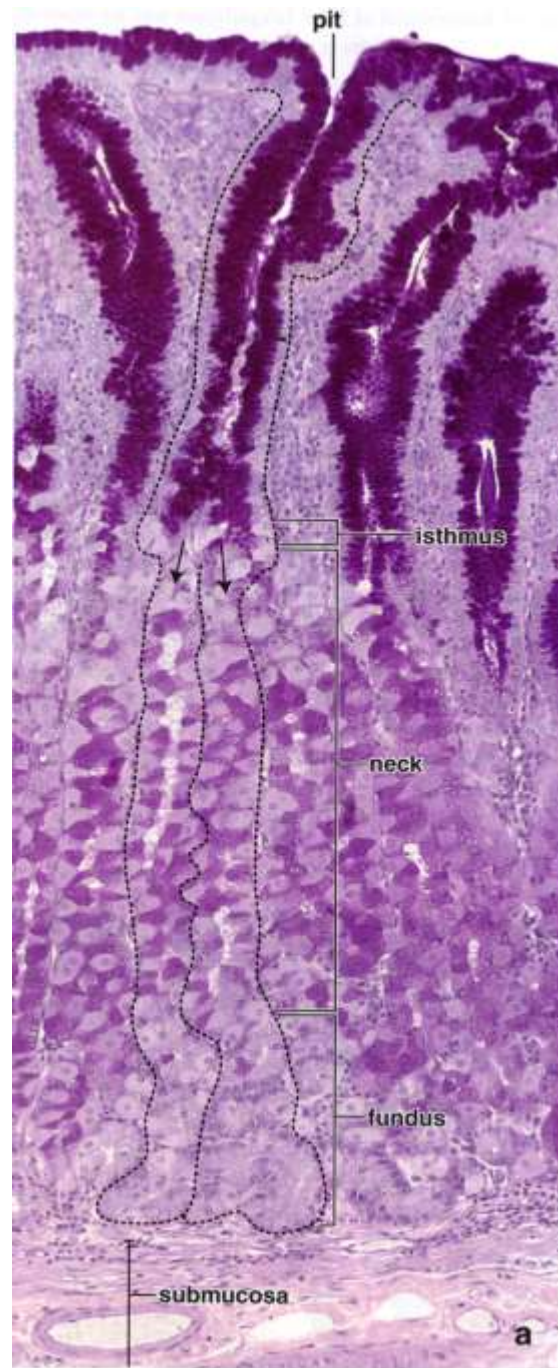

Stomach (Ventriculus, Gaster)

- **Gl. gastricae propriae**
- glands of fundus and body
- simple tubular or branched
- 2-4 opens to the gastric pits

- **four cell types of gl. gastricae propriae**



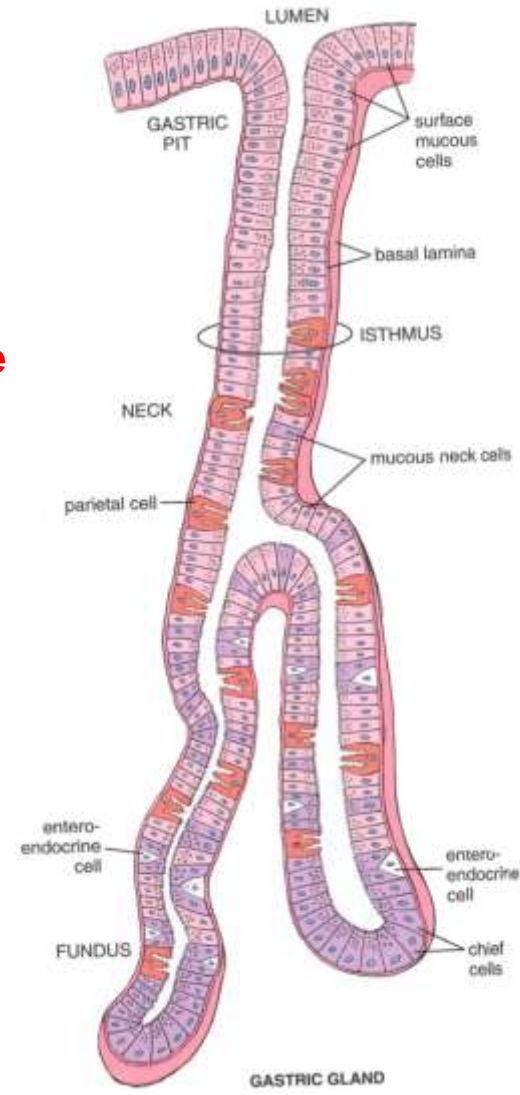

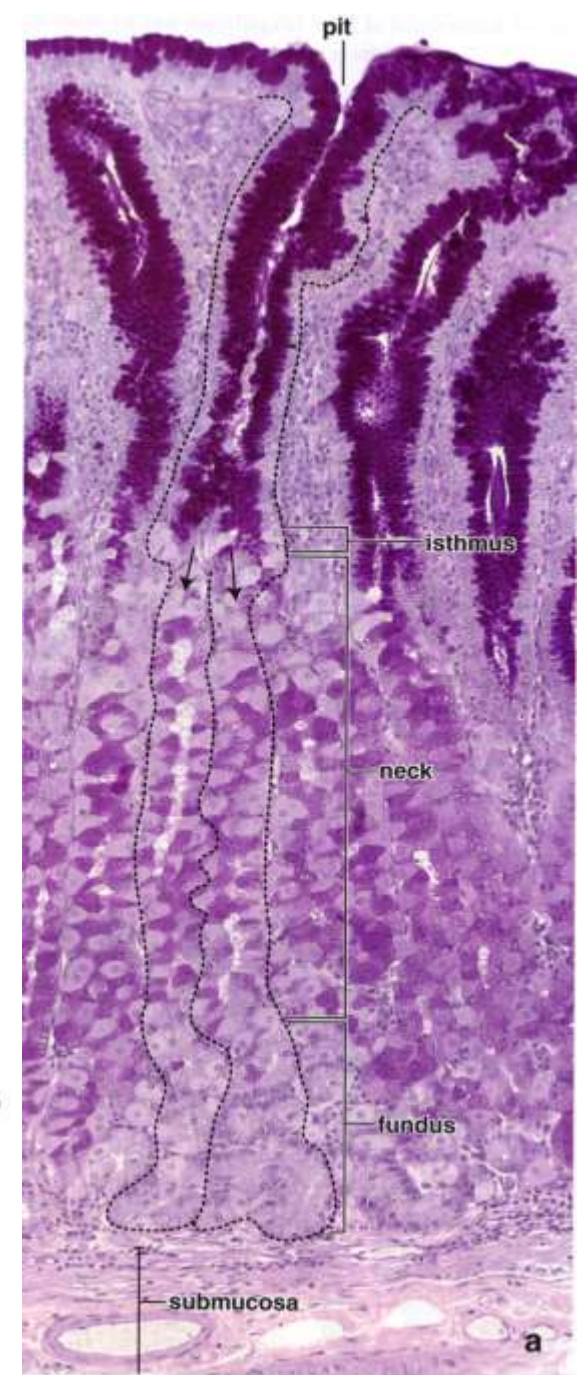

Stomach(Ventriculus, Gaster)

Gl. gastricae propriae

chief

- most abundant, lower part of body and fundus of the gland
- pyramidal shape, basophilic cytoplasm, RER, pepsinogenic granules

parietal

- neck-body junction
- eosinophilic cytoplasm, high numbers of mtch., SER
- complex and dynamic ultrastructure
- intracellular canals in apical part with microvilli – membrane bound enzyme complexes producing H^+ a Cl^- (HCl originates extracelullarly)

neck cells

- cubic, mucinous
- capable of regeneration of all cell types in gastric epithelium

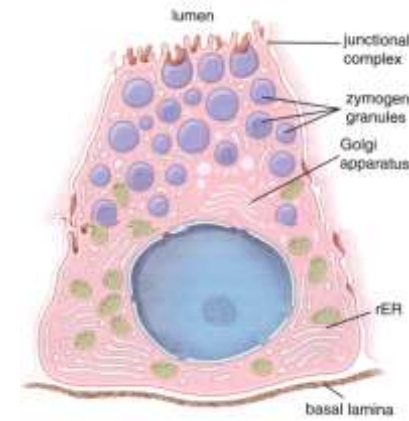

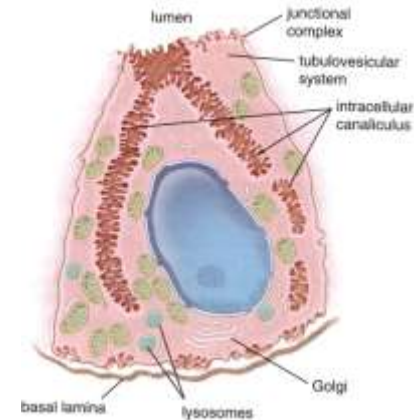

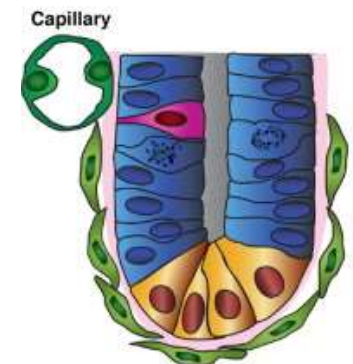

Stomach (Ventriculus, Gaster)

Gl. gastricae propriae

(entero)endocrine

- minor, secretion
- granules
- different cell types with different sensitivity to various histological stainings
- secretion of various biologically active compounds
- DNES/APUD
- GIT chemosensing
- see lesson spring semester 2012 - Epithelial tissue



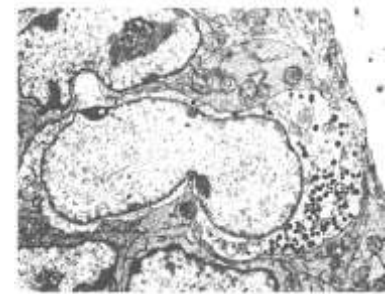

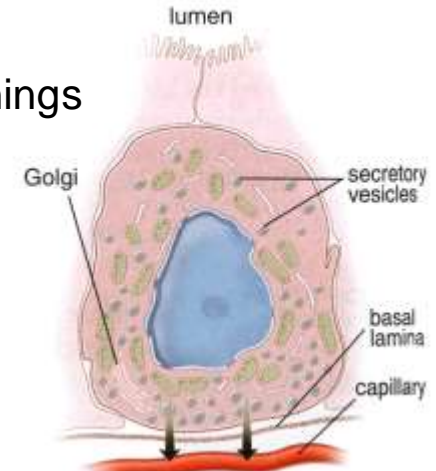

"CLOSED" CELL



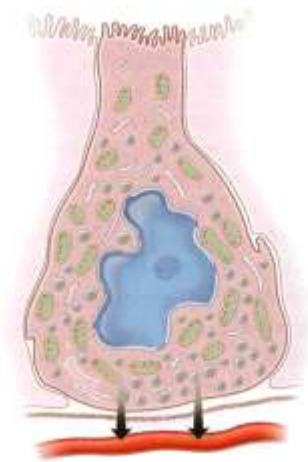

"OPEN" CELL

Type	Hormone	Localization/Function
D cells	Somatostatin	- Stomach, intestine, hepatic and pancreatic ducts
EC cells	Serotonin	- Stomach, gallbladder, intestine - Peristaltics
ECL cells	Histamin	- Stomach - HCl secretion
G cells	Gastrin	- Pars pylorica, duodenum - HCl, pepsin secretion
L (EG) cells	Enteroglucagon	- Stomach, intestine - attenuates secretion of pancreatic enzymes and peristaltics

Gastroduodenal junction



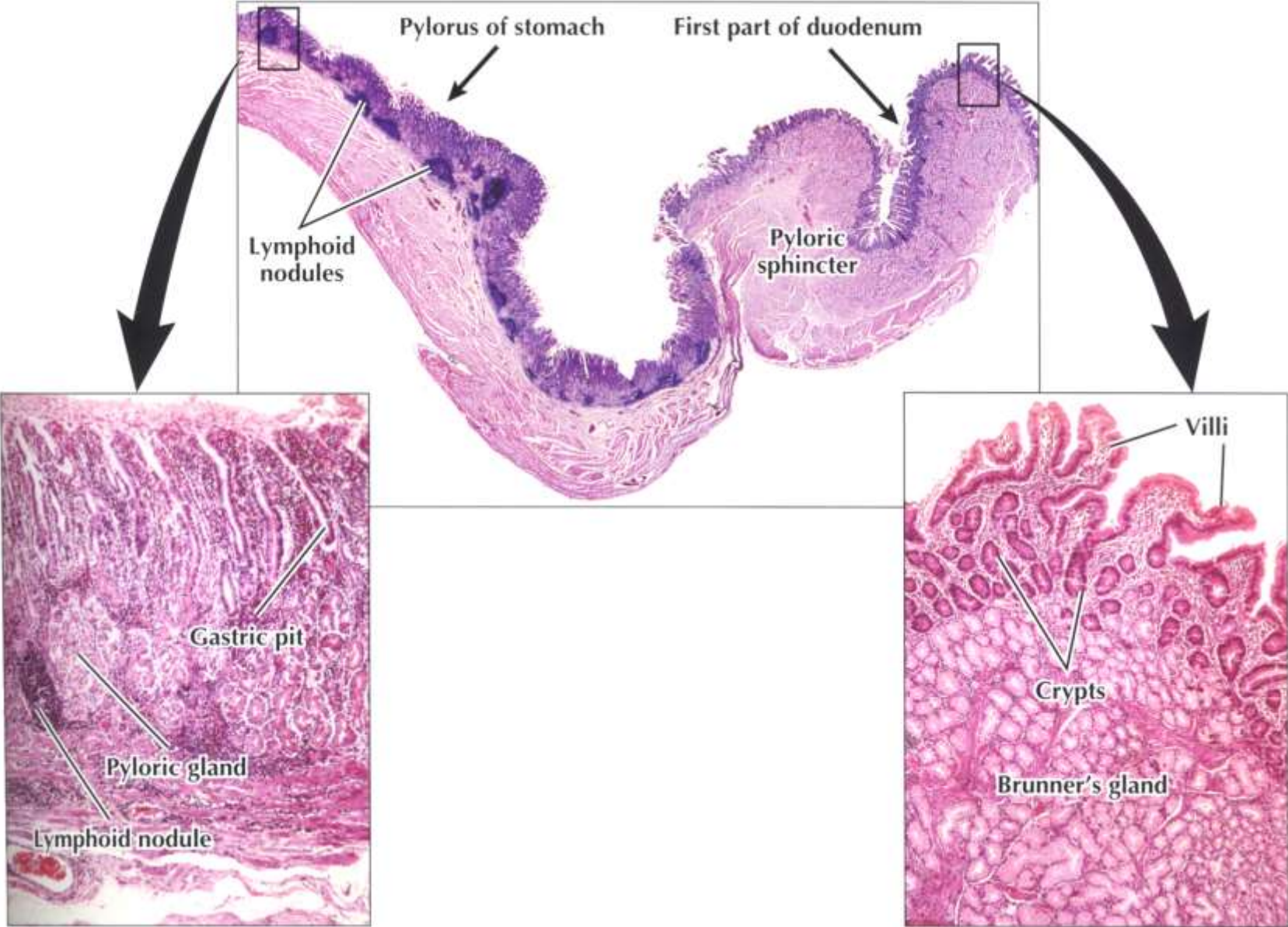

General architecture of the intestine



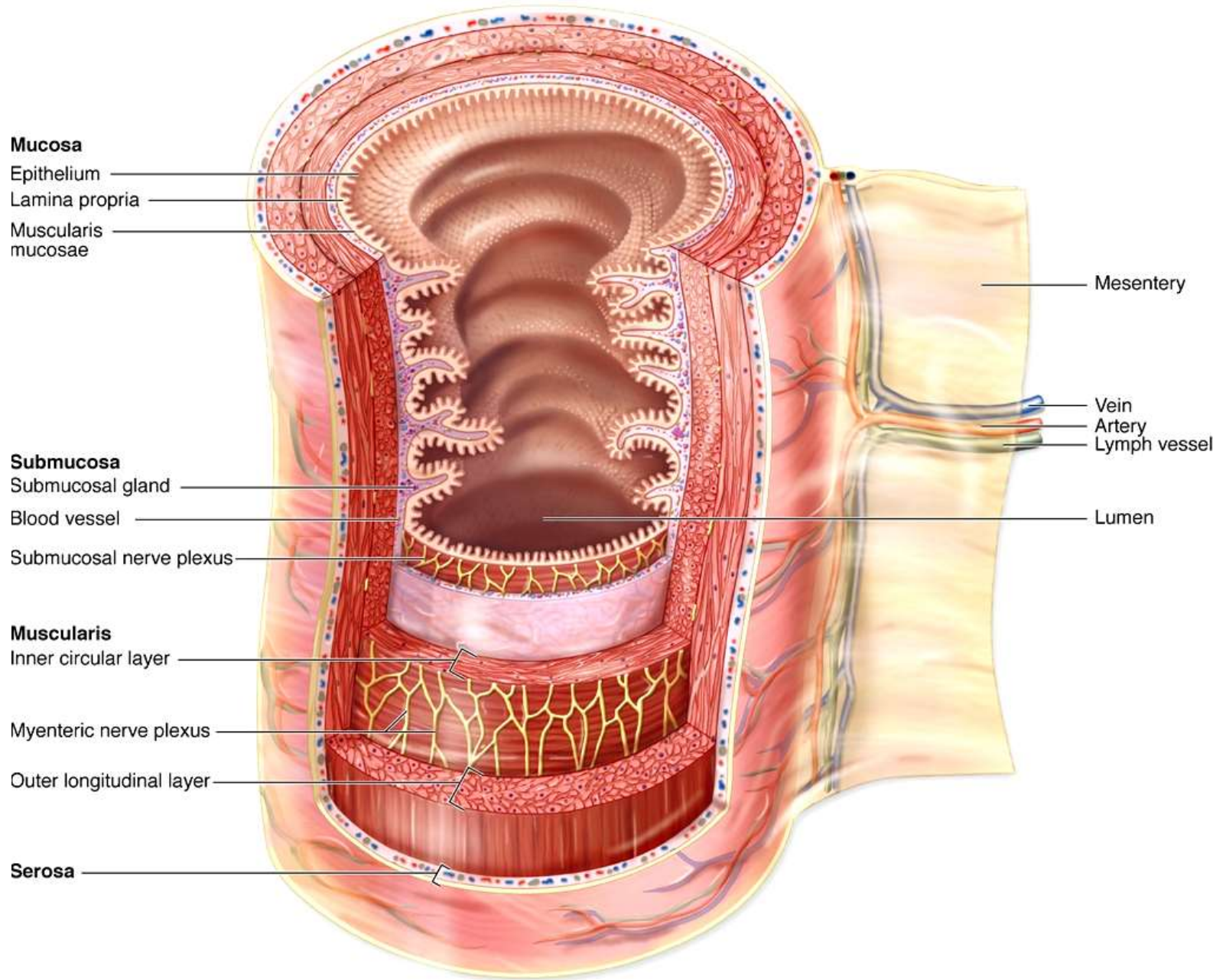

Small intestine – adaptation to efficient resorption

Four basic layers: **mucosa, submucosa, muscularis externa, serosa**
mucosa and submucosa maximise the resorptive area

- **plicae circulares** (Kerckringi) – **mucosa + submucosa**, ca 800, increase **2-3x**, distal region of duodenum



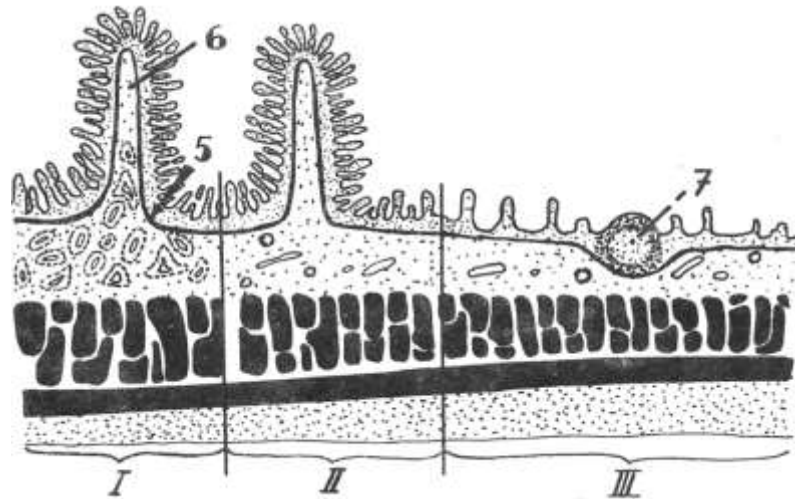

- **villae** (villi intestinales) – **mucosa** (l. propria + epithelium) 0,5-1,5 mm long, 10-40/mm², 4 000 000, increase **5-10x**
- **microvillae** – **apical part of enterocytes** – 1- 2 μm long, 0,1 μm wide, 100 mil./mm², increase **20x**

Small intestine adaptation to effective resorption

plicae circulares (Kerckring's folds)
 - 2-3x

villi (villi intestinales)
 - 5-10x

microvilli (striated border)
 - 20x

Crypts of Lieberkühn

200-600x



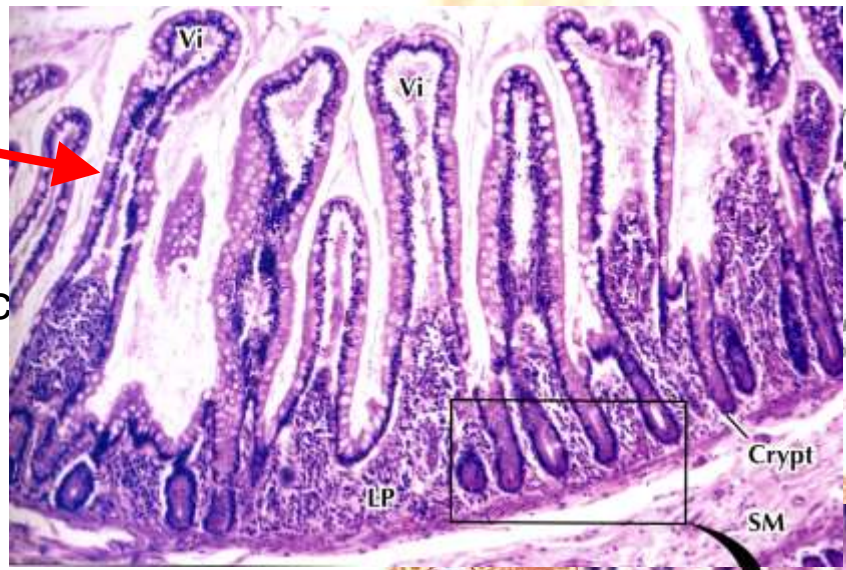

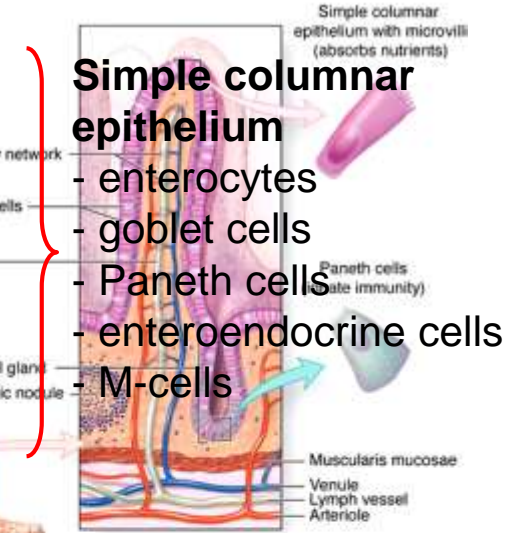

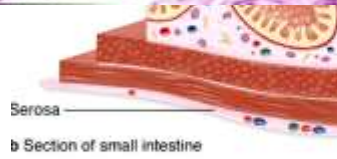

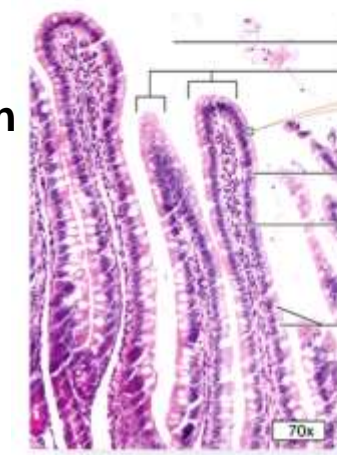

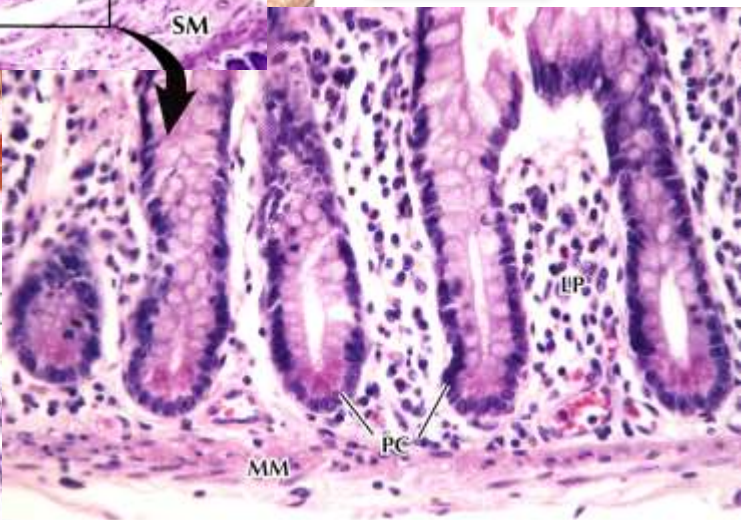

Crypts of Lieberkühn (gl. intestinales)

- simple tubular structures of intestinal mucosa, depth 0,3-0,5 mm
- pass through l. propria and open to lumen
- different cell types
 - secretion of digestive enzymes
 - epithelial renewal
 - enteroendocrine cells
 - immune response



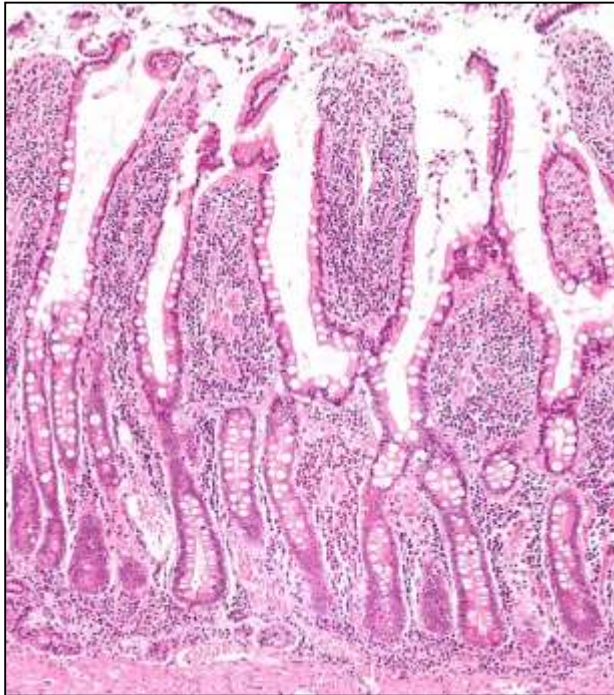

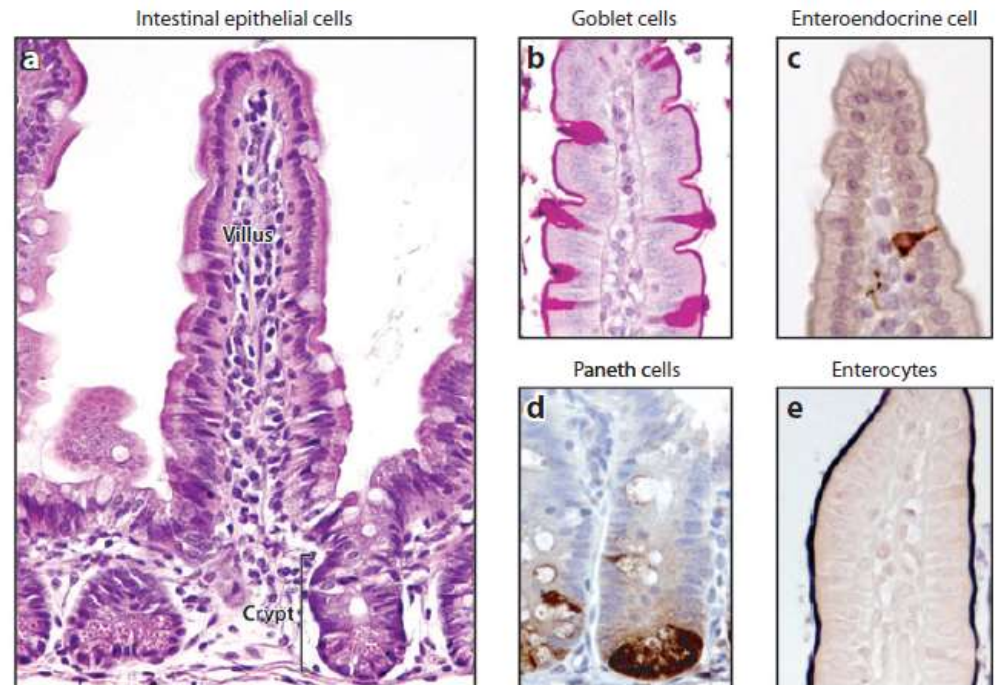

Intestinal mucosa

Enterocytes

- tall, columnar cells
- nucleus located in basis of the cell
- apical surface modified- microvilli (3000) + glycocalyx (0,5 μ m) = *striated border (cuticle)*
- tight intercellular connections, interdigitations

Function:

- digestion – enzymatic complexes on microvilli membrane
- absorption and transport – passive, facilitated i active
- lipid uptake - chylomicrons

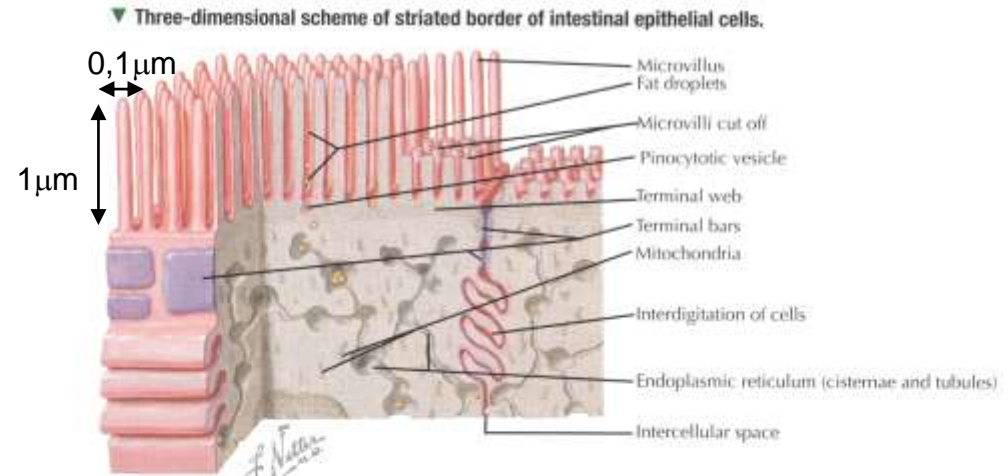

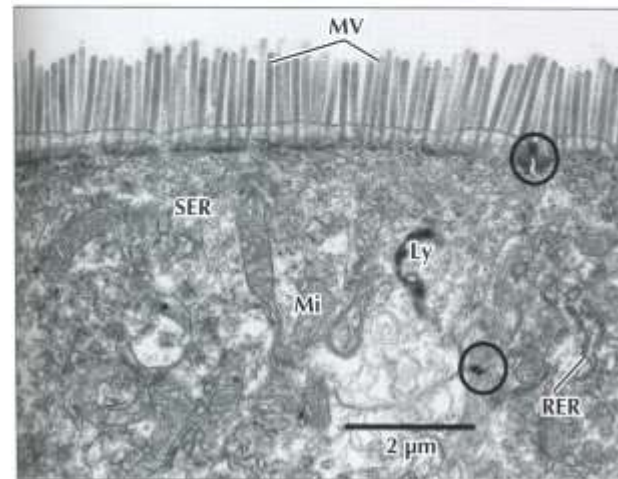

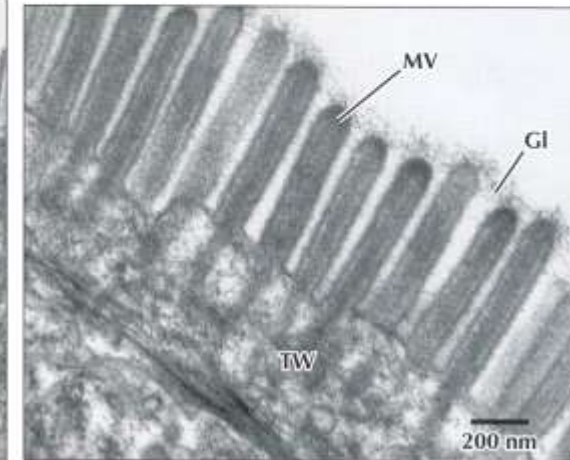

▲ EMs of enterocytes at low (Left) and high (Right) magnification. Apical microvilli (MV) make up a striated border and extend from free surfaces of the cells. A fuzzy glycocalyx (GI) covers them. A terminal web (TW) of actin filaments in the apical cytoplasm reaches into microvilli. Intercellular junctions (circles) are between adjacent cells. The cytoplasm contains mitochondria (Mi), lysosomes (Ly), and smooth (SER) and rough (RER) endoplasmic reticulum. Left: 10,000 \times ; Right: 50,000 \times .

Microvilli



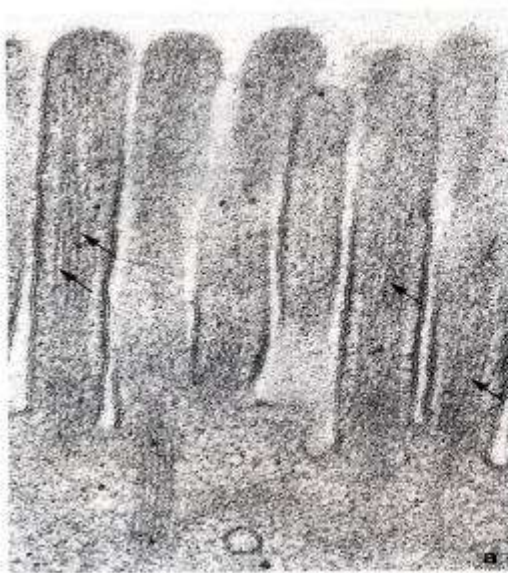

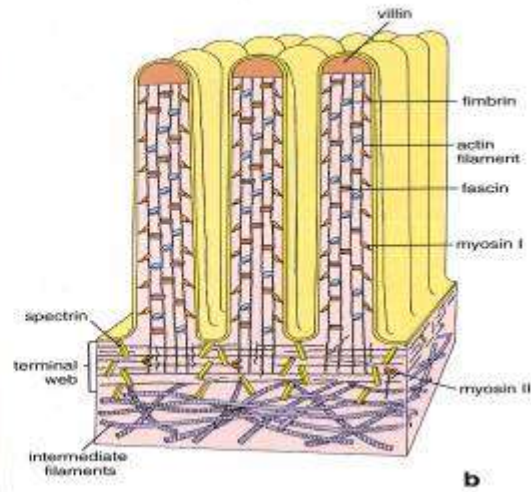

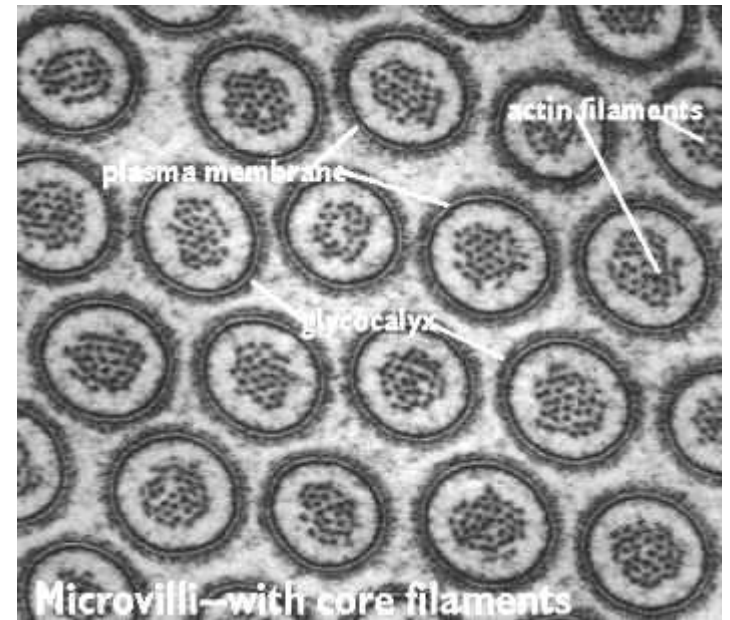

Transportation and resorption



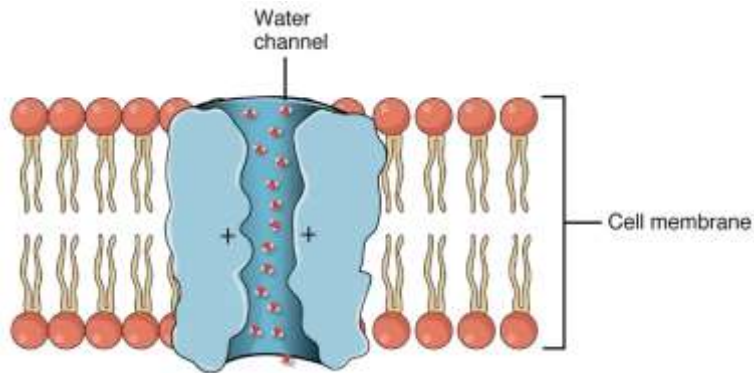

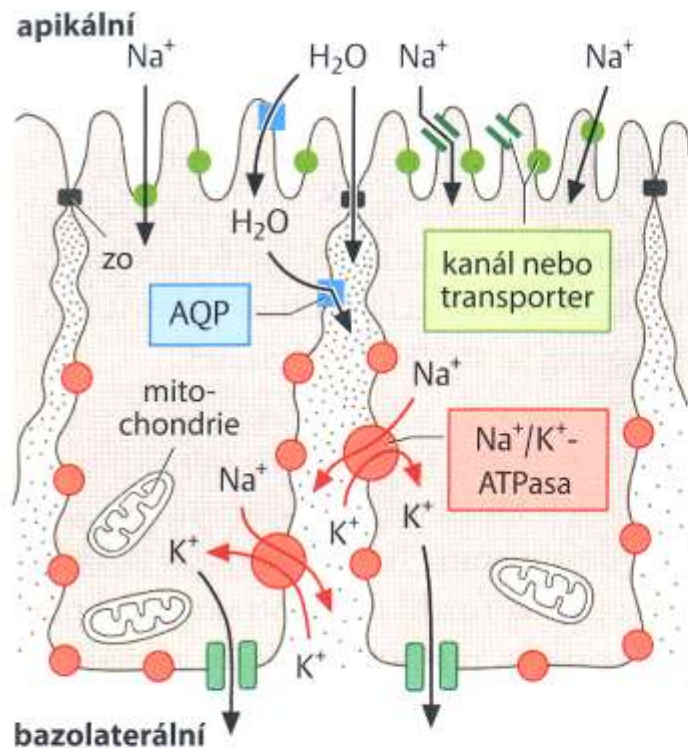

a vodu resorbující epitel

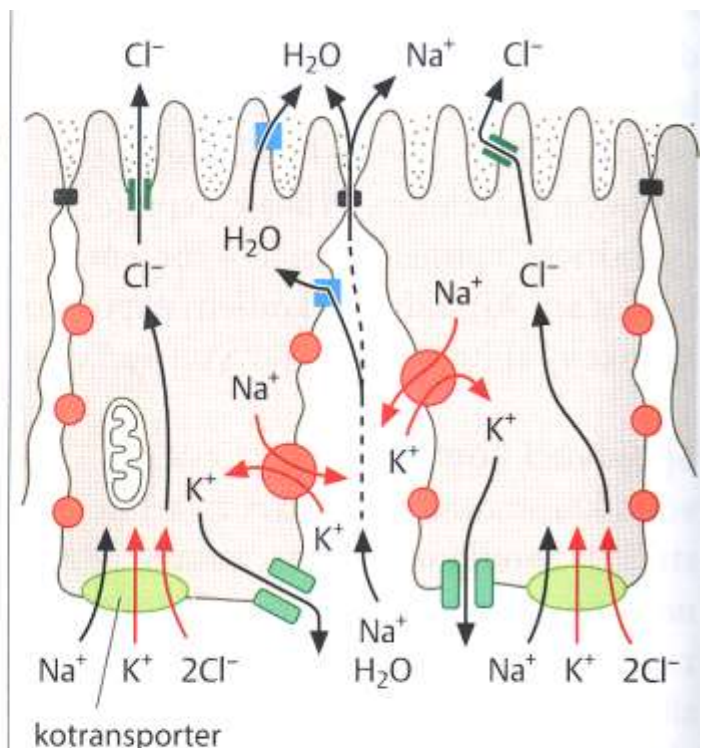

b vodu vylučující epitel

Intestinal mucosa

Goblet cells

- Cylindrical glandular epithelial cells
- Apical surface – apocrine/merocrine secretion of mucin
- Basal part – RER, GA, nucleus, mitochondria
- Mucinogenic granules
- see lesson spring semester 2015 - Epithelial tissue

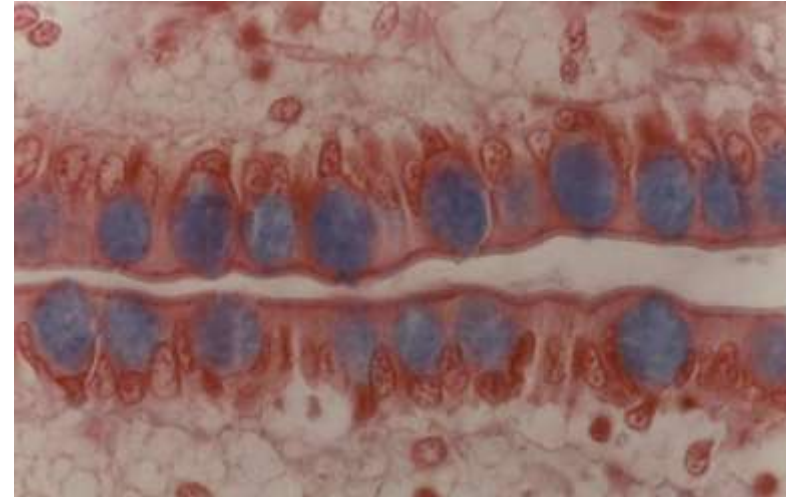

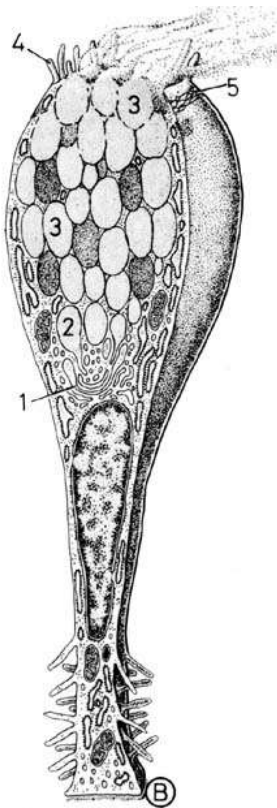

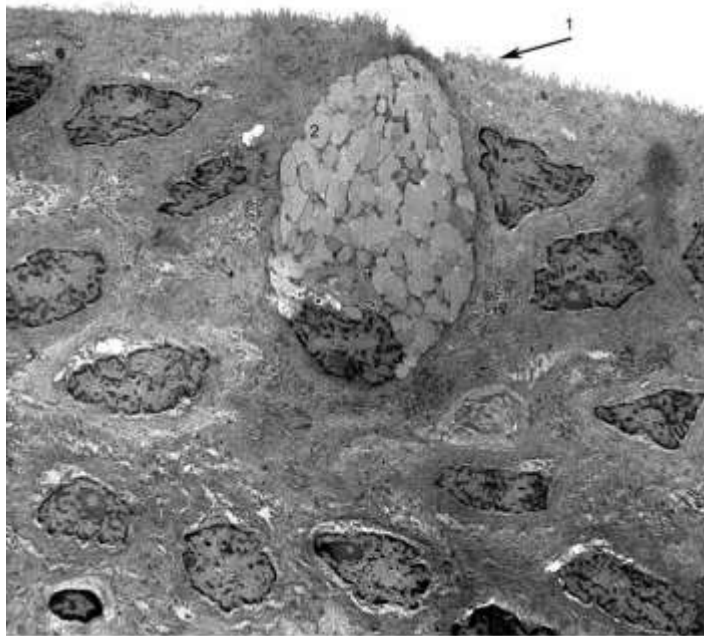

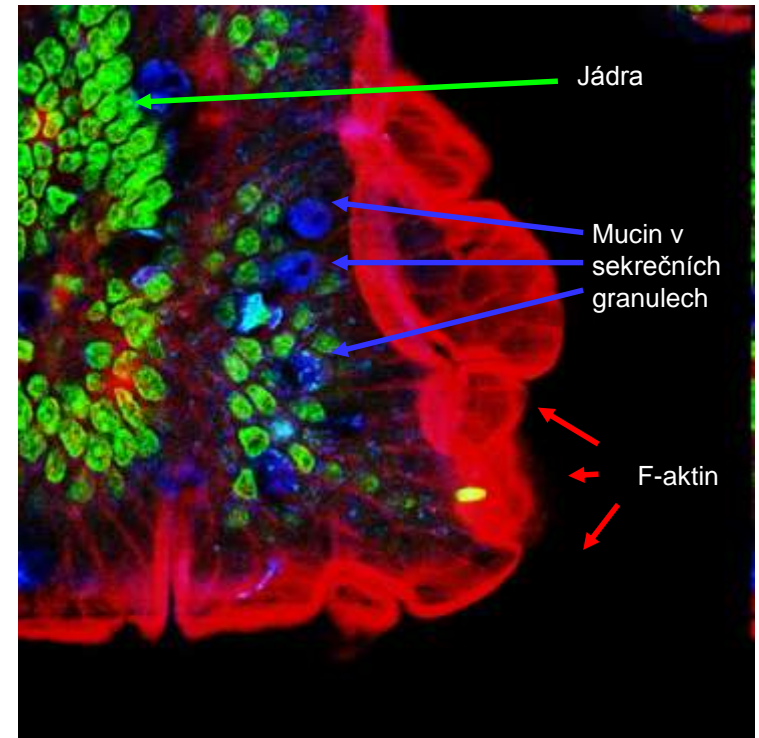

Intestinal mucosa

Goblet cells



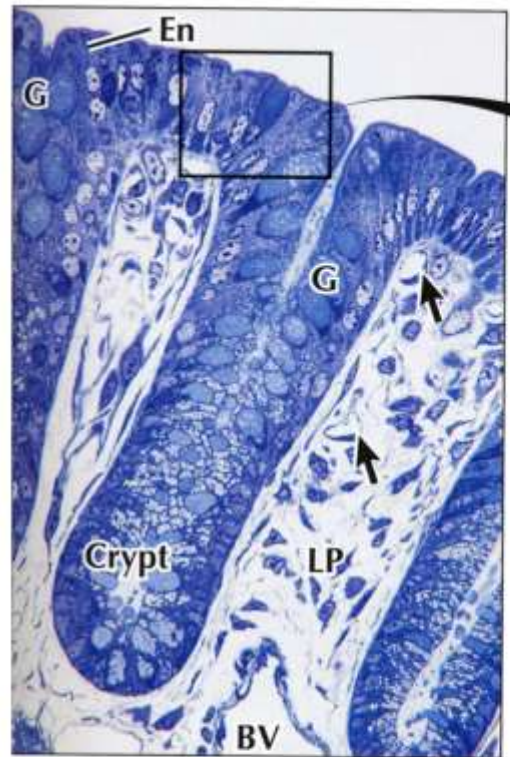

▲ LM of the colonic mucosa. Surface epithelium containing goblet cells (G) and enterocytes (En) invaginates to form an intestinal crypt. The lamina propria (LP), with capillaries (arrows) and larger blood vessels (BV), is richly cellular. 600x. Toluidine blue.



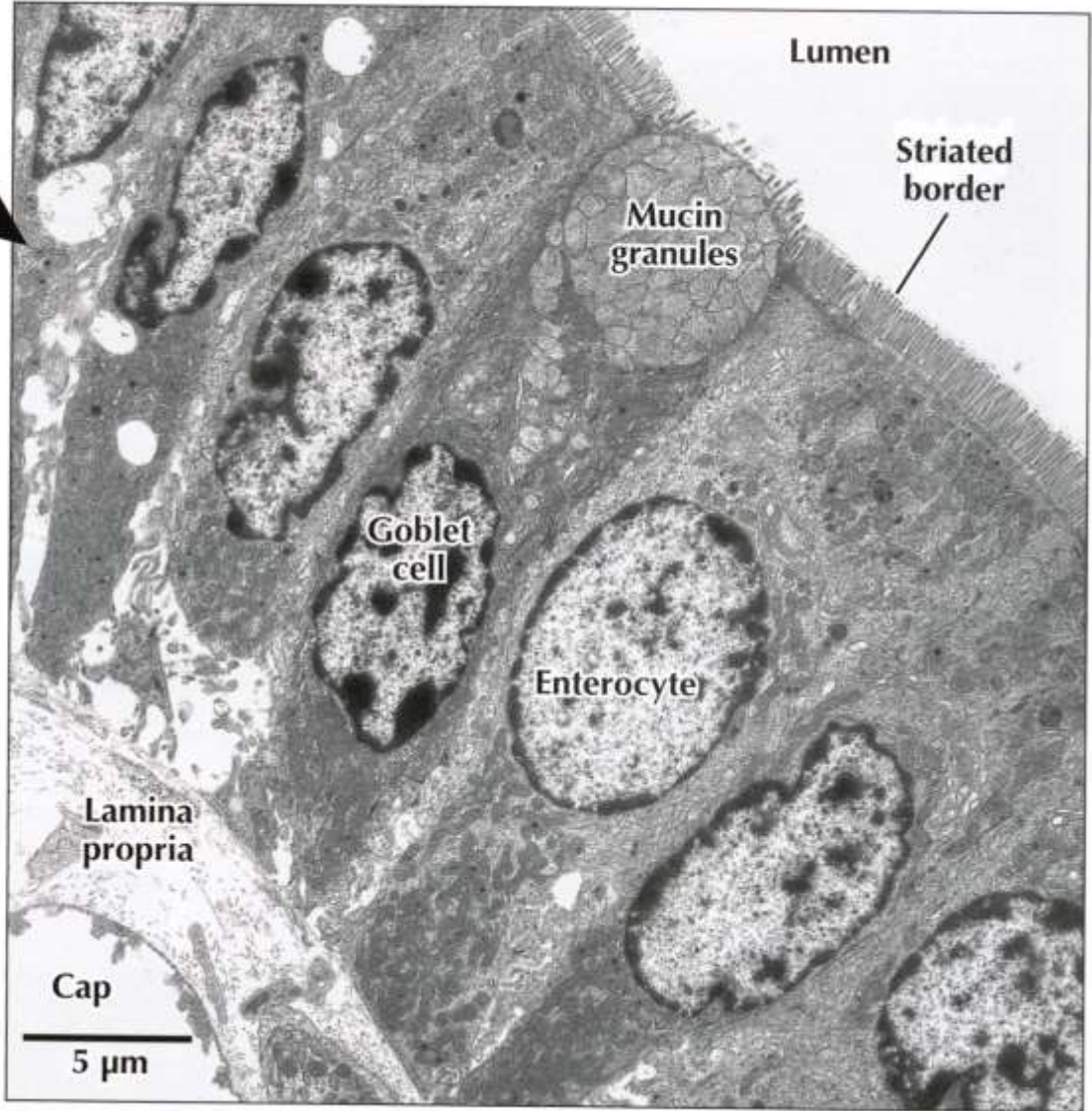

Intestinal mucosa

Paneth cells

- basal part of crypts of Lieberkühn
- basophilic cytoplasm
- GA located above nucleus
- acidophilic (red) granules
- immune system
- secretion granules contain biologically active substances e.g. lysozym)
- influence intestinal microflora



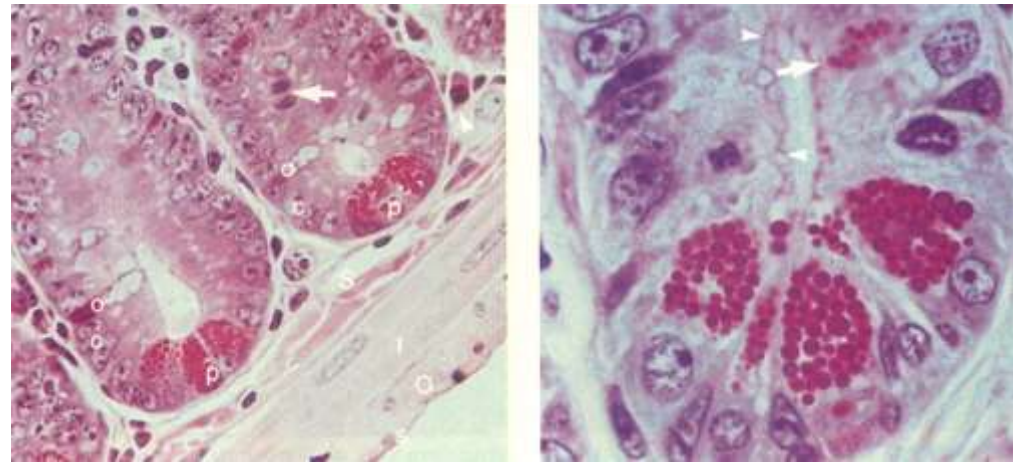

Enteroendocrine cells

- similar to gastric enteroendocrine cells
- regulate pancreatic secretions
- homeostatic axis (brain-intestine-adipose tissue)
- cholecystokinin, secretin, GIP, motilin, neurocrine peptides etc.



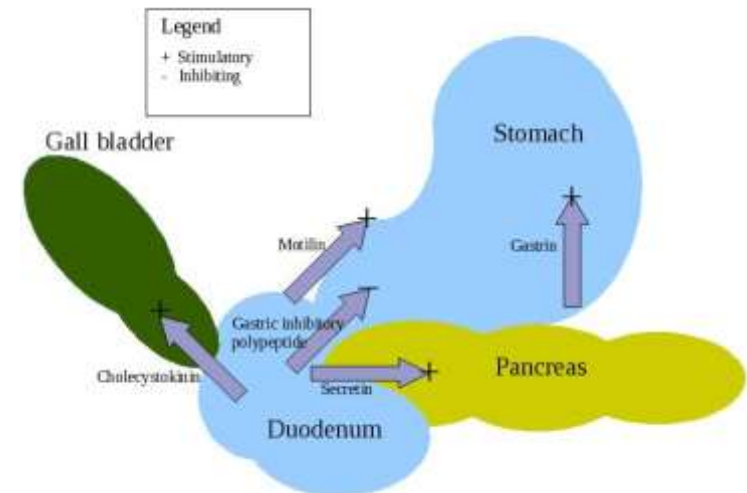

Intestinal mucosa

M cells (microfold)

- epithelial cells above Peyer's patches and lymphatic nodules
- no microvilli
- induces immune response
- MHCII
- antigen presentation to dendritic cells and lymphocytes



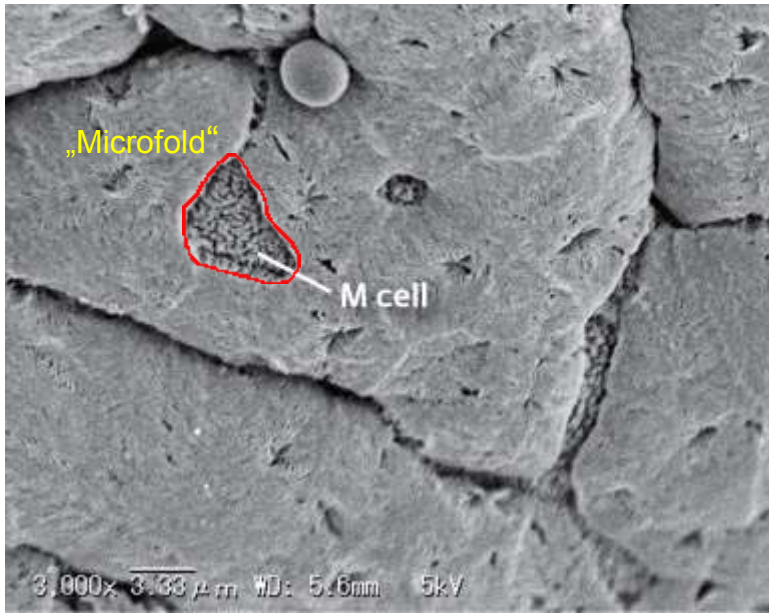

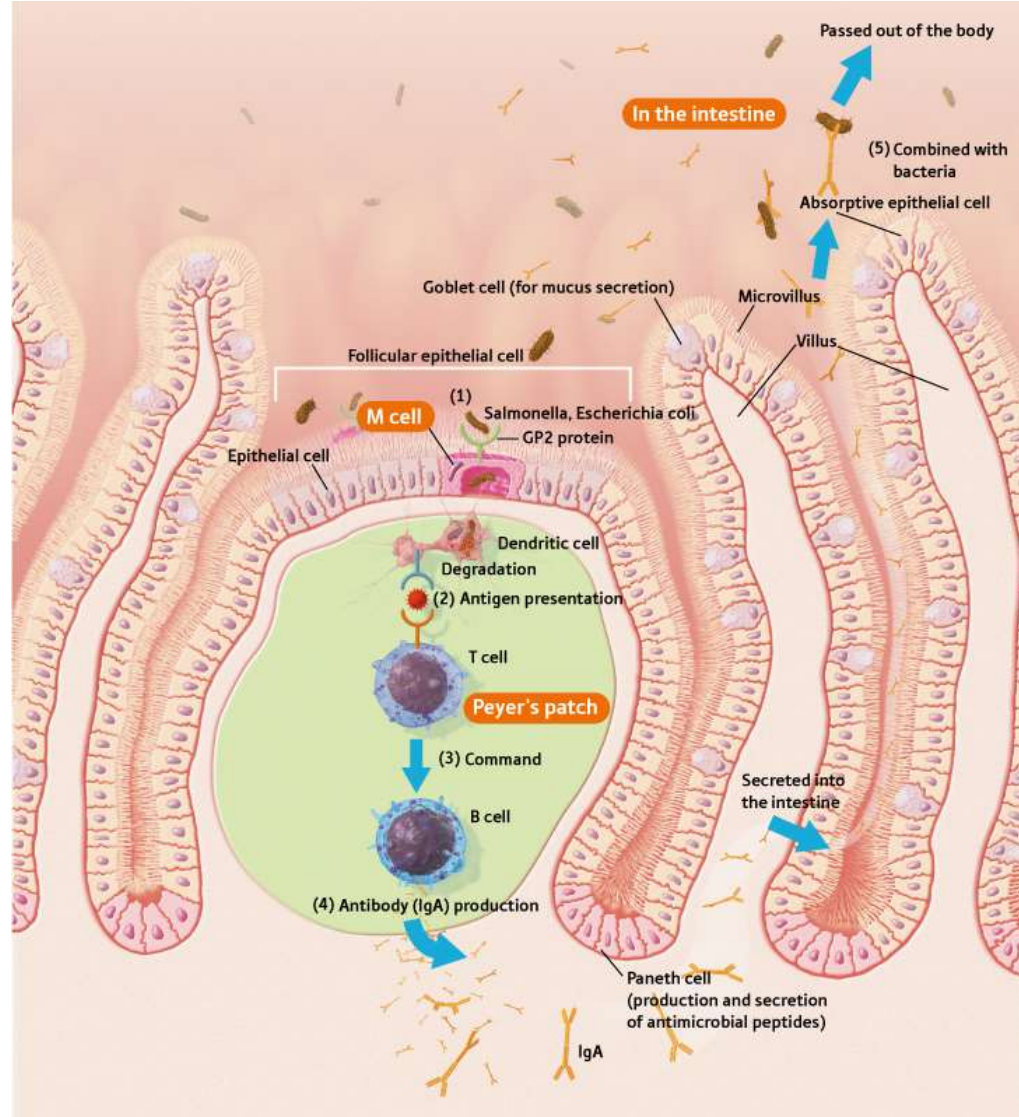

Intestinal mucosa

Intestinal stem cells

- bottom of crypts of Lieberkühn
- epithelial renewal (4-5 days)
- stem cell niche
- tumour transformation



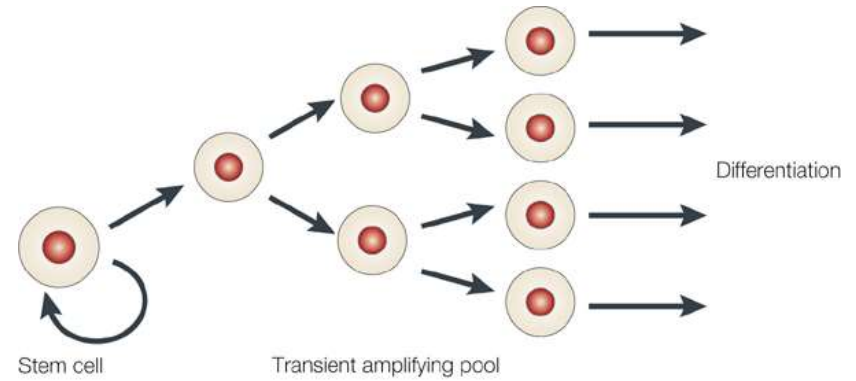

Nature Reviews | Molecular Cell Biology



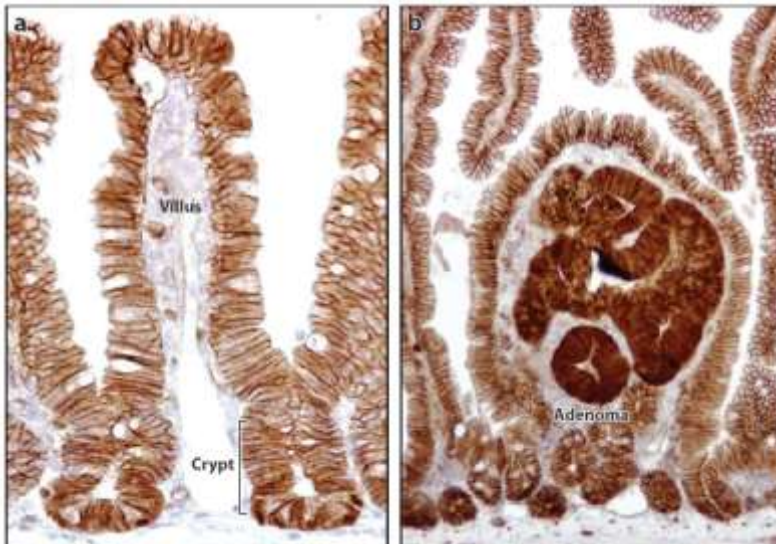

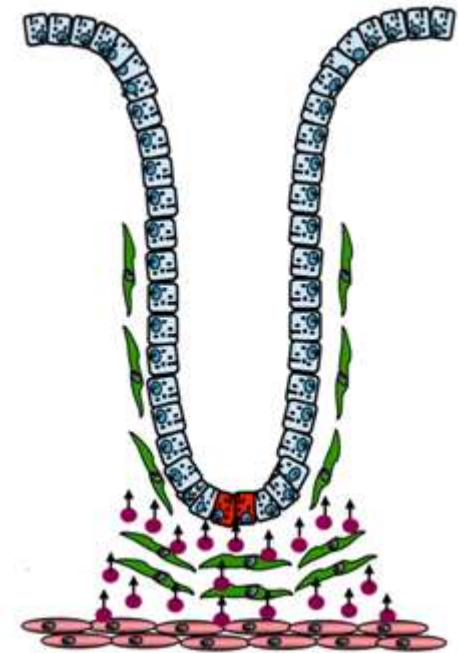

Submucose

Brunner's glands

- gl. duodenale Brunneri
- branched tuboalveolar glands, columnar mucinous cells
- connective tissue reduced to thin septa between glandular lobules
- open to crypts of Lieberkühn

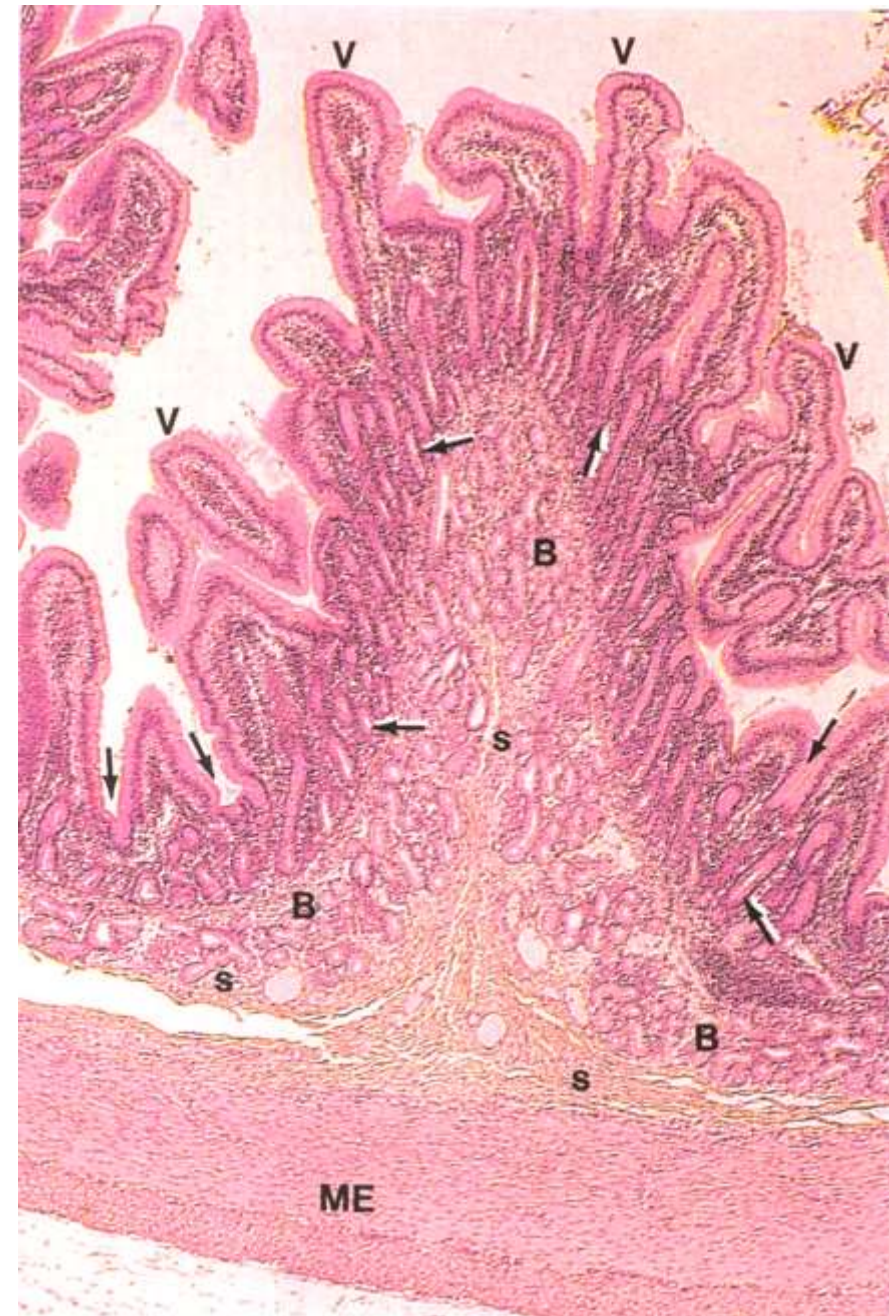

Muscularis externa

- two layers of smooth muscle (inner circular, outer longitudinal)
- plexus myentericus Auerbachi

Serosa

- loose collagen connective tissue + simple squamous epithelium (mesothelium)

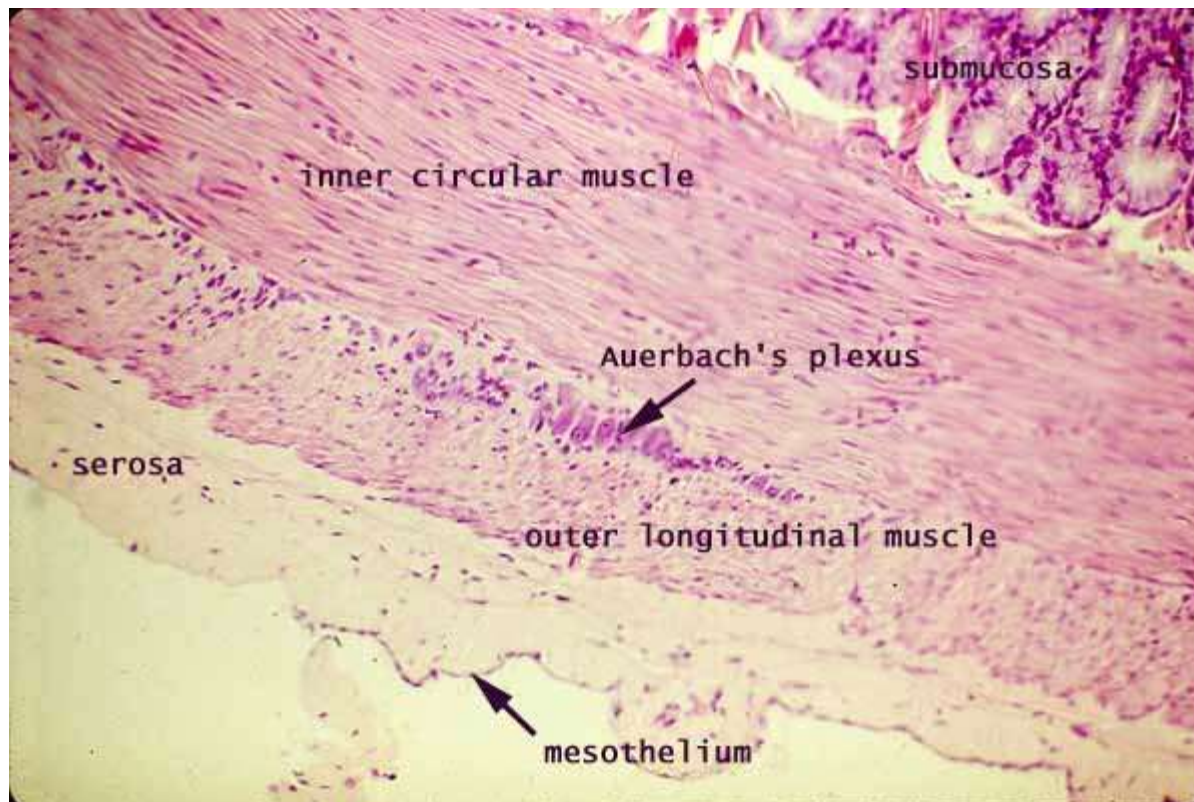

Colon

- no plicae of Kerckring, villi
- muscularis externa – longitudinal layer forms taenie coli
- surface serosa forms appendices epiploicae (adipose)



Small intestine



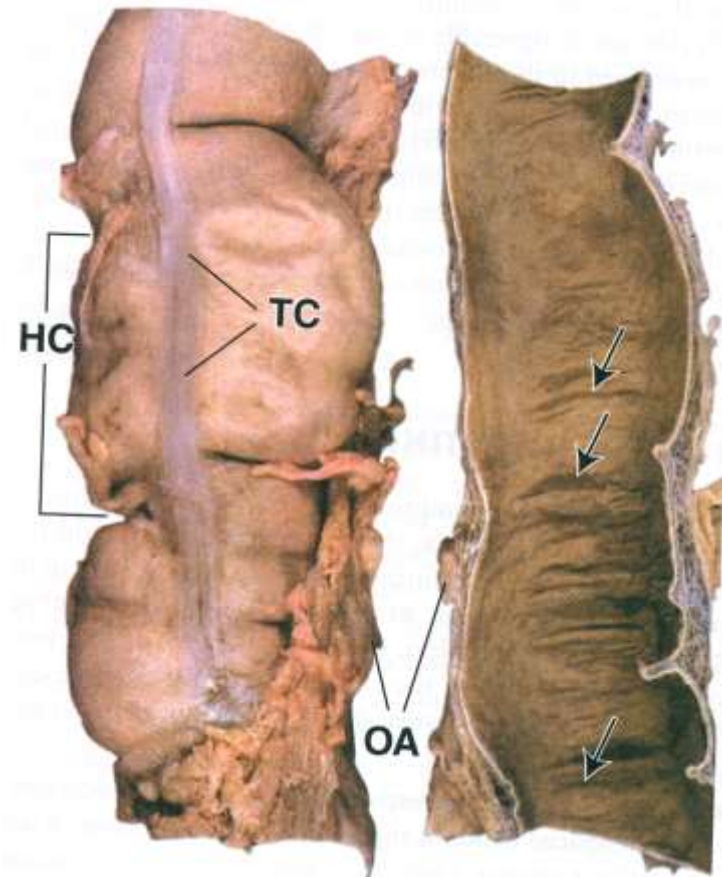

Colon

Colon

- absorption of water, electrolytes
- deeper crypts of Lieberkühn, no Paneth cells
- abundant goblet cells
- abundant lymphatic follicles in l. propria (GALT)



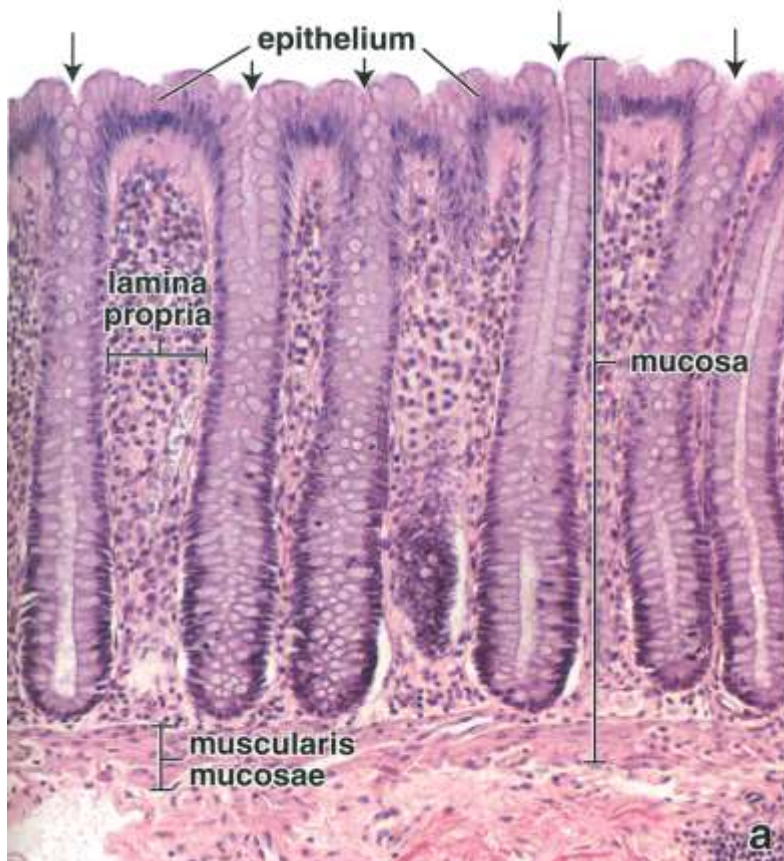

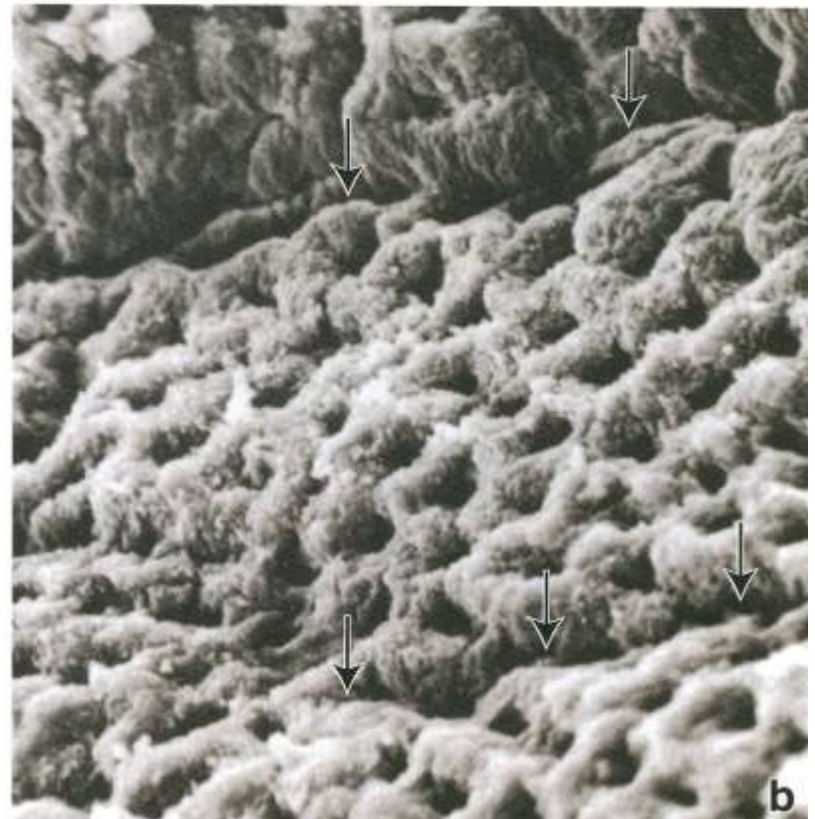

Apendix

- develops from and is connected to caecum 8-10 cm (0,5-1cm)
- continuous longitudinal layer of m. externa
- lymphatic follicles reaching submucosa
- irregular crypts of Lieberkühn with Paneth cells

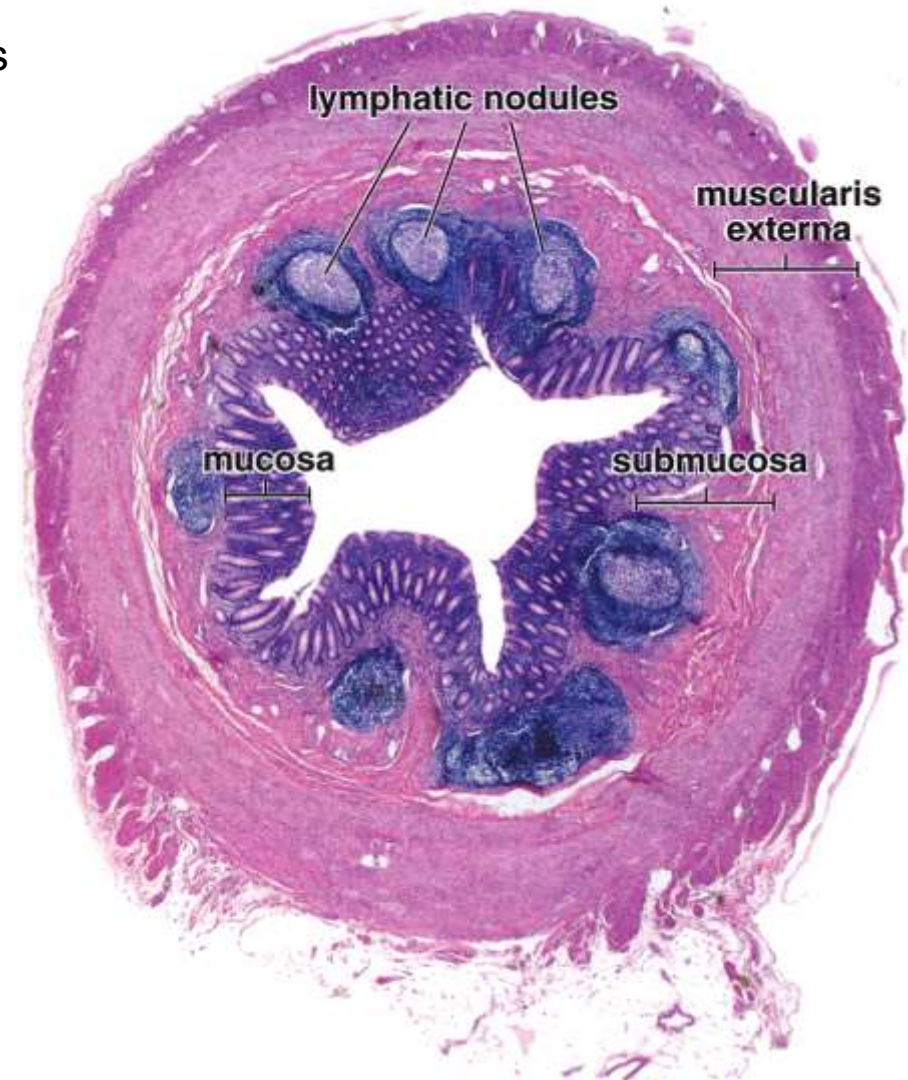

Rectum and anal canal

- Pars pelvina
 - *plicae transversae recti*
 - histological architecture identical to colon
- Canalis analis
 - simple columnar epithelium replaced by stratified squamous epithelium
 - rich venous plexus
 - *columnae rectales, sinus rectales* and *valvulae rectales*
 - *zona cutanea* – typical skin
- Rectal submucosa – high and loose (prolapse of mucose)



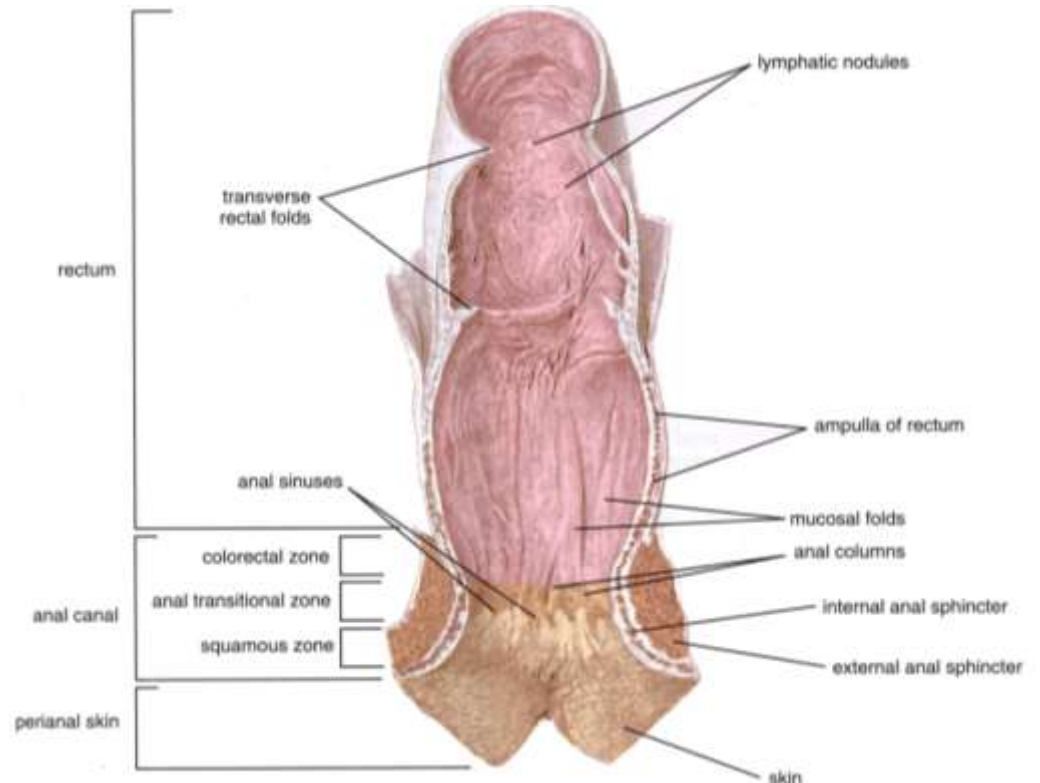

Rectum and anal canal



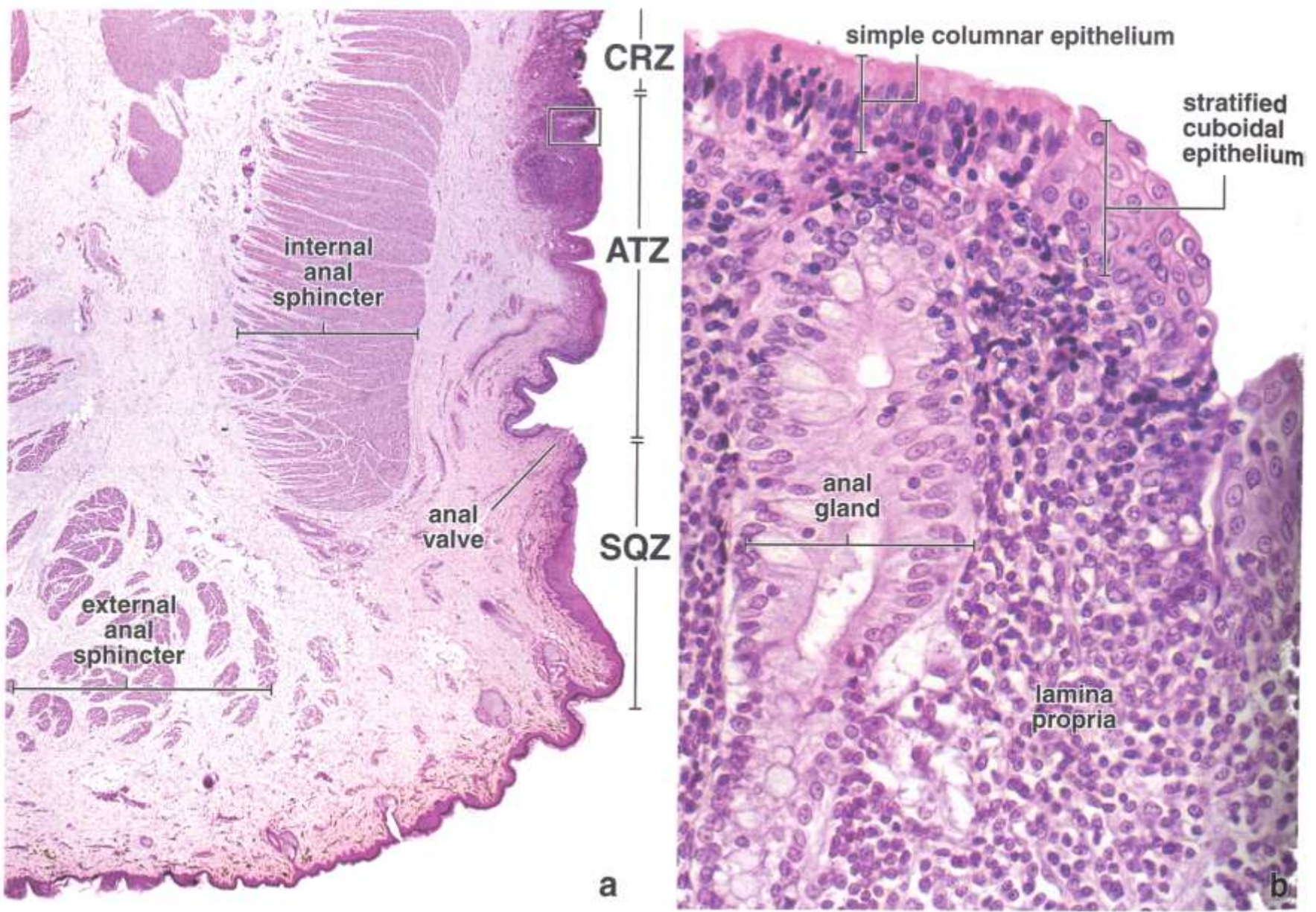

Organ	Region	Mucosa			Submucosa	Muscularis externa	Serosa/ Adventitia
		LEM	LPM	LMM			
Esophagus	1/3	stratified squamous e.	glandulae oesophageae cardiaca	full	gll. oesophageales	skeletal	A
	2/3					both	
	3/3					smooth	S
Stomach	cardia	simple columnar e.	gll. cardiaca	full		three layers oblique, circular, longitudinal	S
	fundus/ corpus		gll. gast. prop.				
	pylorus		gll. pyloricae				
Small intestine	duoenum	simple columnar e. brush border goblet cells	L. crypts villi	full	gll. duodenales Brunneri		A+S
	jejunum		Peyer's plaque		plicae circulares		S
	ileum						
Colon and rectum	apendix	simple columnar e. brush border goblet cells	lymph. follicles	partial	lymph. nodes	taeniae coli	S
	caecum		villi absent	full			A+S
	colon						A+S
	rektum	columnae rectales					A
Canalis analis	anorectal/ anocutaneous	stratified squamous e. non-keratinized	venous plexus	partial-absent	mucosal folds venous plexus	inner anal sphincter	A
	zona cutanea	stratified squamous e. keratinized	hair follicles, sweat glands				

Brief overview of embryonic development

Primitive gut development

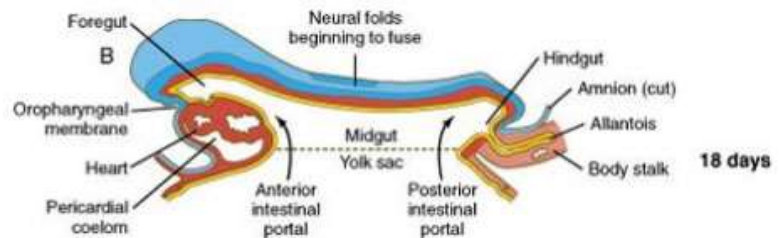

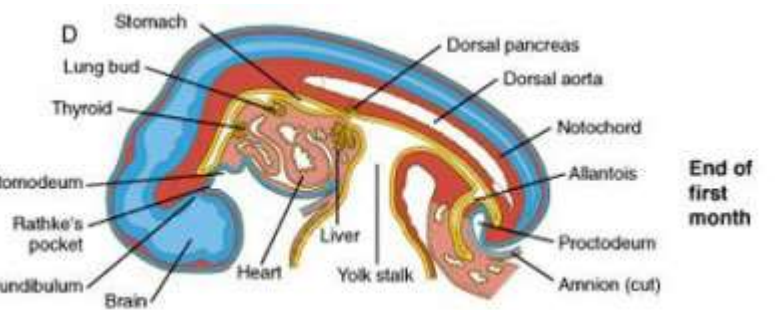

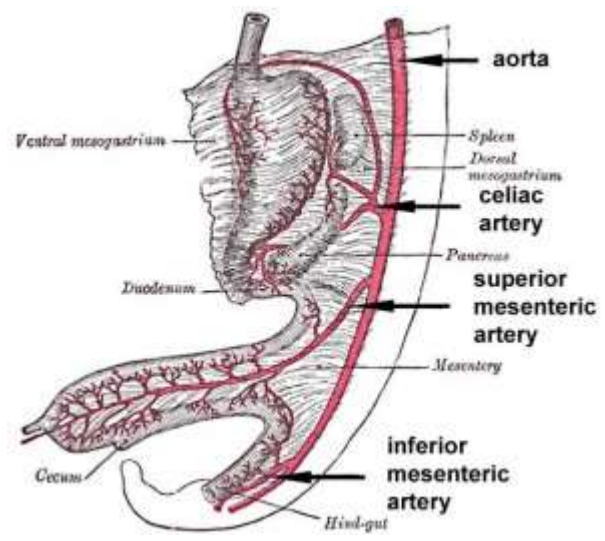

E7.5
Late gastrula

E8.5
Hindgut

E9.5
Primitive gut tube





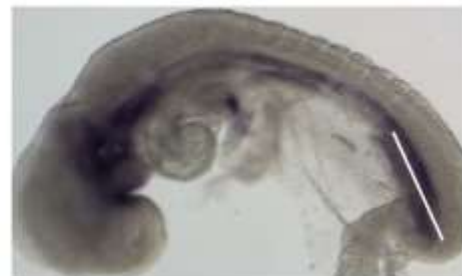

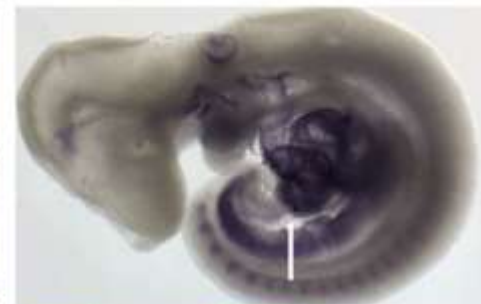

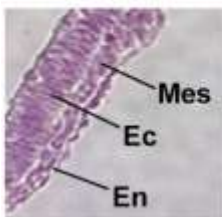

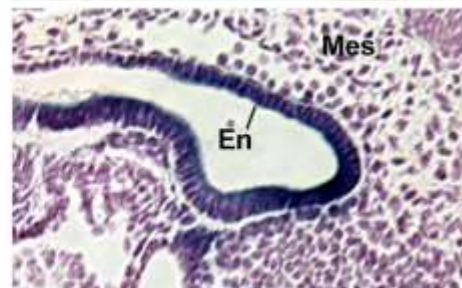

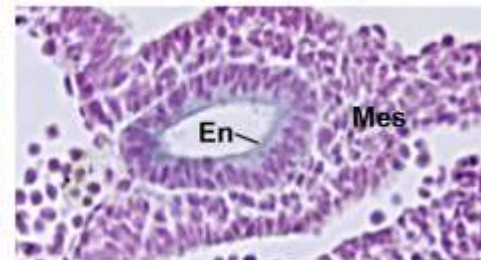

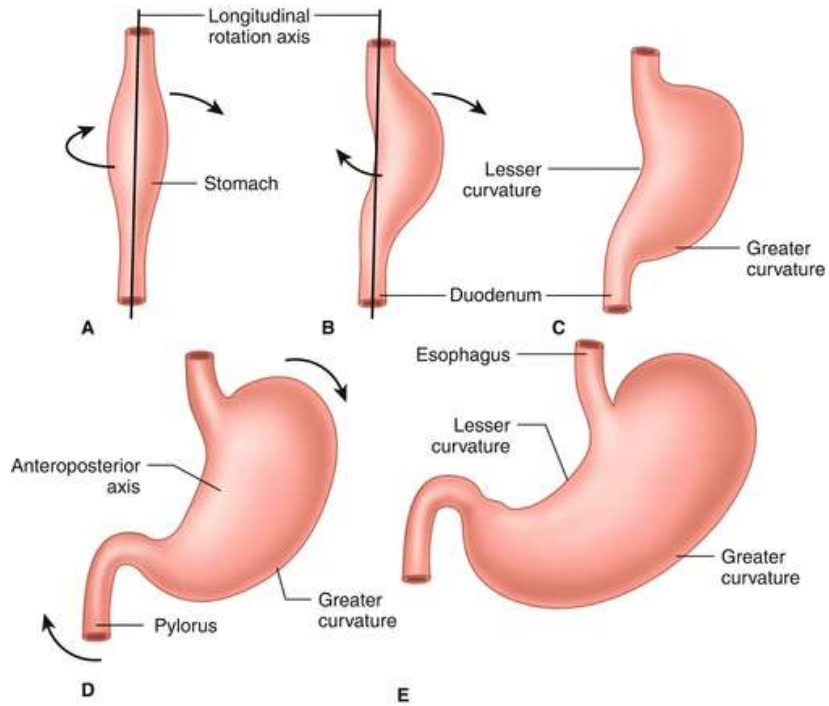

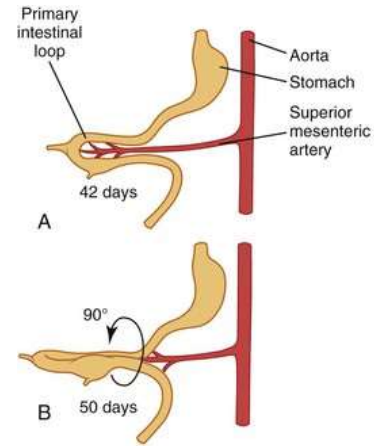

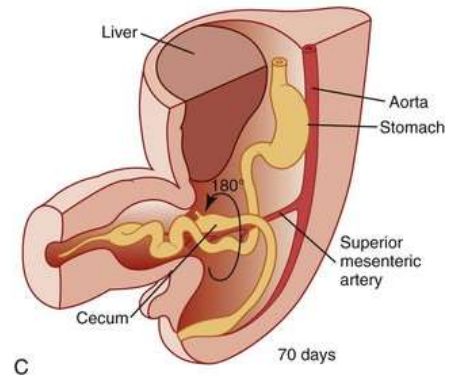

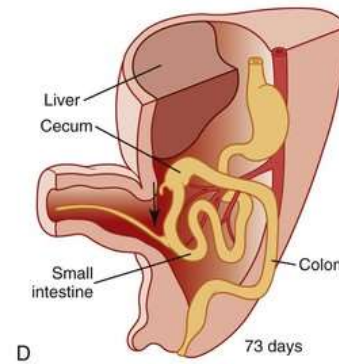

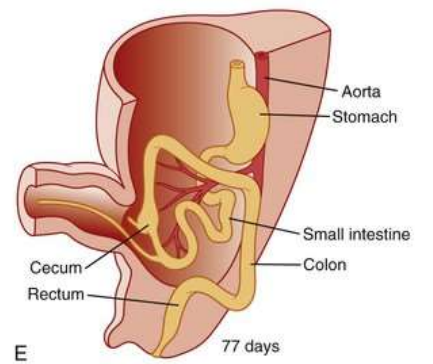

<https://www.youtube.com/watch?v=cBSyOgjTGVU>



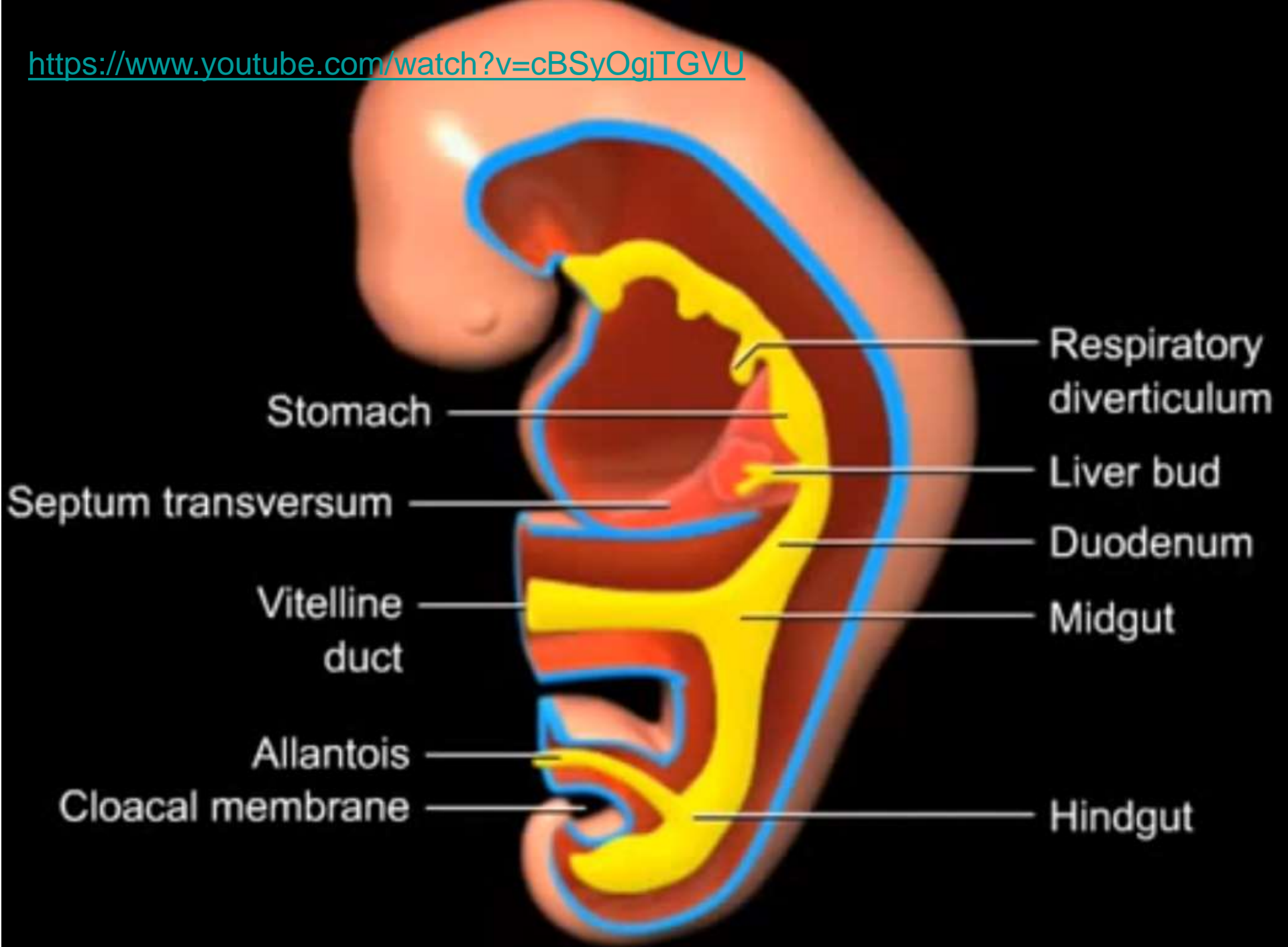

- **General architecture of hollow organs and gut tube:** mucosa (l. epithelialis m., l. propria, l. muscularis m.), submucosa, t. muscularis externa, serosa (l. propria s., l. epith. s.), adventitia
- **Esophagus** - structure, epithelium, mucosal and submucosal glands, differences in t. muscularis ext.
- **Stomach** – anatomical and histological structure, mucosa - areae gastricae, foveolae gastricae, gastric glands (pyloricae vs. propriae), localization, ultrastructure and function of gl. gastricae propriae and its cells (chief, parietal, neck, enteroendocrine)
- **Small and large intestine, appendix** - anatomical and histological structure, mucosa, glands (crypts of Lieberkühn, Brunner's glands), cell types of intestinal mucosa, lymphatic system, modifications of intestinal wall
- **Rectum and anal canal** - anatomical and histological structure, mucosa, epithelium, description of associated structures

Embryonic development

- Development of primitive gut and its derivatives, embryonic flexion, differentiation and characteristics of individual regions and associated organs

Study materials



- **Sadler: Langman's Medical Embryology, 2000**
- **Ovalle&Nahirney: Netter's Essential Histology, 2008**
- **Klika&Vacek: Histologie, 1974**
- **Ross&Pawlina: Histology (a text and atlas), 2011**
- **Ross&Romrell: Histology (a text and atlas), 1989**
- **Berman: Color Atlas of Basic Histology**
- **Ústav histologie & embryologie LF MU, www.med.muni.cz/histol/histolc.html**
- **Čech S., Horký D., Sedláčková M.: Přehled embryologie člověka, Brno, LF MU, 2011**
- **Horký D., Čech S.: Mikroskopická anatomie, Brno, LF MU, 2011**

References

- **About.com Health's Disease and Condition, Donna Myers © 2007**
- **Mutsaers SE, The mesothelial cell, The International Journal of Biochemistry & Cell Biology, 2004, 36(1):9-16**
- **A.D.A.M. Education /University of Maryland Medical Center (UMMC)**
<http://www.umm.edu/>; <http://www.adameducation.com/index.aspx>
- **Science Photo Library**
- **Barker N, Bartfeld S, Clevers H. Tissue-resident adult stem cell populations of rapidly self-renewing organs. Cell Stem Cell. 2010 Dec 3;7(6):656-70.**
- **Mills JC, Shivdasani RA. Gastric epithelial stem cells. Gastroenterology. 2011 Feb;140(2):412-24.**
- **Ohno H. M cells hold the key to gut immunity. Riken Research Frontlines. 2010. <http://www.rikenresearch.riken.jp/eng/frontline/6346>**
- **Kosinski C et al. Gene expression patterns of human colon tops and basal crypts and BMP antagonists as intestinal stem cell niche factors. PNAS 2007;104:15418-15423**
- **Knoblich JA. Asymmetric cell division during animal development. Nature Reviews Molecular Cell Biology 2001, 2, 11-20**
- **van der Flier LG, Clevers H. Stem Cells, Self-Renewal, and Differentiation in the Intestinal Epithelium. Annu. Rev. Physiol. 2009.71:241-260**
- **Southern Illionis University, <http://www.siumed.edu/~dking2/erg/GI015b.htm>**