Institute of Microbiology shows:



TRACING THE CULPRIT

Part three: More G+ culprits

Survey of G+ bacteria

Story	Shape	In police evidence written as
P01	Medically	Staphylococci (S. aureus, CONS)
P02	important Cocci	Streptococci (viridating, haemolytic)
1.	COCCI	Enterococci (E. faecalis, E. faecium)
2.	Medically	Listerias (L. monocytogenes)
3.	important Rods	Corynebacteria
4.	Rous	Bacilli

Listeriae a coryneforms do not sporulate, unlike Bacilli

Contents

Clinical characteristics – enterococci

Clinical characteristics – G+ rods

Enterococci and G+ rods: therapy

Diagnostics of enterococci and G+ rods (+ pictures)

Differential diagnostics of enterococci and G+ rods

Clinical characteristics enterococci

Story 1

 Lucy has problems with urination. Doctor prescribed Zinnat, but problems did not change. On the next visit, he let Lucy to urinate in a glass and sent her urine sample to microbiology. But the specimen could not be examined: urine was contaminated. Finally, it was possible to take urine aseptically and to change the therapy.

Culprit No 1

- Enterococcus faecalis
- As the "entero-" in his name tells us, it is a bug normally present in the intestine. Nevertheless, it is also a common UTI pathogen.
- The doctor is guilty, too prescribed antibiotics before knowing microbial susceptibility. Enterococci are resistant to all cephalosporin atb. And he did not perform aseptic urine sampling in the first phase.
- UTI (urinary tract infections) are mostly bacterial, and many pathogens are primarily or secondarily resistant to some atb-s. So bacteriological examination of urine is recommended, although often not done in practice.

More about enterococci

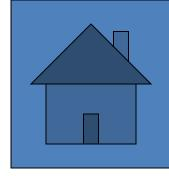

- There are tens of species of them today
- All of them may be found
 - in stool (as a normal flora)
 - in the urinary bladder (as pathogen)
 - in the vagina (both symptomatically and asymptomatically)
 - sometimes in other sites (wounds, bloodstream)
- Among two most common species, E. faecalis is slightly more often a pathogen, E. faecium is more often part of normal intestinal flora
- Vancomycin-resistant enterococci (VRE) are dangerous
- One of Enterococci, found in Brno, is named Enterococcus moraviensis

Clinical characteristics -G+ rods

Story 2

- European commission had to solve one more problem. French farmers protested against several EU-members, that do not want to import some delicates French cheese specialities to their area.
- German officials stated, that one pregnant woman, Mrs. Hildegarda Messerschmidt, after having eaten the cheese had elevated body temperature and after delivery, her baby suffered newborn meningitis that needed prolonged and complicated treatment

Culprit No 2

 Listeria monocytogenes is a G + rod, able to grow at low temperatures and high NaCl concentrations, typically in cheese storehouses. Nevertheless, people may get infected also by eating other food (salads, sausages, delicatessens, not properly cleaned vegetables)

Listeria – more info

- In adults, symptomatic infections are rare. In pregnant women there is a risk of congenital infection of the fetus through placenta with abort of foetus infection (in the last three months) as a result, or also perinatal infection during delivery (infection by contaminated vaginal secretion). In newborns, meningitis or septicaemia are common
- Infection is not very frequent, but it has high lethality (% of dead people of all infected people)
- Sometimes it is used as a pretence for import limitation – it should be always decided individually according to real risk in a specific case

Story 3

 Mr. Ulcerous, chronic diabetic, treated for ulcerations on his legs. He is often infected by various pathogens. What will be the newest one?

Culprit No 3

- Corynebacterium jejkeium, the worst among nondiphtheria coryneforms. Its name is derived from "corynebacterium group JK".
- Corynebacteria are gram-positive rods, sometimes pleomorphic, usually arranged in palisades (see later).
- In the same genus, we have also causative agent of serious disease diphtheria Actually, it is rare in Europe, because of vaccination: Corynebacterium diphtheriae.
- The name is derived from "being club-shaped" (koryné = club), but this morphology is typical for *C. diphtheriae* rather than for non-diphtheric corynebacteria

More about non-diphtherical corynebacteria

 Part of normal flora of skin, together with staphylococci and yeast. Pathogens in wounds. In microscopy, they form "palisades" – like the early medieval wooden fortifications

File:St Fagans Celtic village palisade.jpg, From Wikipedia, the free encyclopedia, available at http://en.wikipedia.org/wiki/File:St_Fagans_Celtic_village_palisade.jpg, visited 2012-10-02



What are "coryneform rods"

- "Coryneform rods" (eventually "diphtheroids") are various rods that share similar morphology (although size of rods may vary considerably).
- All of them are rare causative agents of various human infections.
- Arcanobacterium haemolyticum is a rare causative agent of pharyngitis
- Other genera: *Dermatophilus, Rhodococcus*, Turicella* etc.
- Similar is also Erysipelothrix rhusiopathiae causative agent of a zoonosis (erysipeloid)

Rhodococcus jostii was found on the body of the Moravian Marques and uncrowned Roman Emperor Jodocus (Jošt), that died 1411. The body is burried in St. Thomas church in Brno.

Story 4

 Nurse Eileen was shocked: microbiology examination of ward furniture, week ago taken by hospital epidemiologists, were released, and in half of them contained some bacteria, even BACILLI! Yes, it is here — Bacillus sp. Poor Eileen was worrying all the night about it and slept badly. In the morning, she asked microbiologists, what type of bacterium the "Bacillus" is...

And she was very glad:

• it is no culprit! Usual members of *Bacillus* genus are harmless microbes from external environment. When found in clinical material, it is usually a contamination. So, the finding was not a problem – problem would be only when a *Bacillus* would be found from a site that is supposed to be sterile.

But some Bacilli are important

- Bacillus anthracis causes a veterinary disease anthrax. It
 was one of first diseases where vaccination was attempted
 (already by Louis Pasteur). Its spores are abusable for
 biological war or bioterrorism (about a case of leak of
 anthrax spores in the Soviet Union in 1979 see:
 http://en.wikipedia.org/wiki/Sverdlovsk anthrax leak)
- Bacillus cereus is causative agent of intoxications coming from cereals
- Geobacillus (formerly Bacillus) stearothemophillus &
 Bacillus subtilis are able to survive hot temperatures → we
 use them as control organisms for hot air and steam
 sterilisers.

Bacillus and its spores

Spores of *Bacillus* sp. are sometimes larger than the vegetative cell, sometimes not; sometimes they are terminal, in other species they are subterminal or central

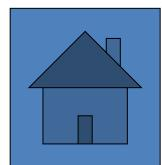

Enterococci and G+ rods: therapy

Therapy of infections caused by enterococci and G+ rods

 No cephalosporins to fight enterococci and listerias! In *E. faecalis*, ampicillin, is good, but in *E. faecium* there is a primary resistance. More atb's are co-trimoxazol, doxycyklin, and, as a reserve, vankomycin. In haematooncological patients we can find epidemiologically serious vancomycin resistant strains – VRE. In such strains, only a new atb - linezolid - is effective

Reference zones for the most common antibiotics

Enterococci: tested on MH. G+ rods: tested on MH + red blood cells.

Antibiotic	Abb.	"S" if ≥ than (mm)	"I" if between (mm)	"R" if < than (mm)
Ampicillin (aminopenicilin)	AMP	≥ 10	8–9	< 8
Nitrofurantoin (nitrofuran)	F	≥ 15		< 15
Vancomycin (glycopeptide)	VA	≥ 12		< 12
Tetracycline*	TE	≥ 19	15–18	< 15
Quinu-/dalfopristine**	QD	≥ 22	20–22	< 20
Gentamicin (aminoglykoside)***	CN	≥ 8		< 8

^{*}valid also for doxycycline **mixture of two streptogramins ***only for combination with beta-lactams

Diagnostics of enterococci and G+ rods (+ pictures)

Description of culprits (diagnostics 1)

	Enterococ.	Listeria	Coryneform	Bacillus
Microscopy	G+ cocci short chains	G+ rods chains or palisades	G+ rods palisades	G+ robust rods, sporulating (sometimes non visible)
Cultivation	greyish, as large as that of <i>S.</i> agalactiae, various types of haemolysis	like enterococci of <i>Strep</i> . agalactiae	very tiny colonies, like flour	large colonies, sometimes intensive haemolysis

Description of culprits (diagnostics 2) Enterococci

- Biochemical tests: catalase negative, possible biochemical determination, arabinose splitting (E. faecalis does not split, green medium, E. faecium makes it yellow)
- Antigen analysis used rarely. (Originally "group D streptococci" according to Lancefield, as genus Enterococcus did not exist in time of Lancefield research)
- Atb testing on common MH agar. There exist also screening media for VRE.

Description of culprits (diagnostics 3) G+ rods

- Biochemical tests: catalase positive in all three of our genera. But e. g. genus *Arcanobacterium* (not member of *Corynebacterium* genus, but nevertheless a coryneform) is CAT neg. Biochemical detection possible (API Coryne, Remel)
- Growth at low temperatures, high NaCl concentrations etc. used in Listeria dg.
- Biochemical dg. and atb testing are also a part of the diagnostics
- Antigen analysis e. g. searching diphtheria toxin

Differential diagnostics of enterococci and G+ rods

Differential diagnostics: enterococci

- Gram staining differentiates Gram + cocci,
 Gram + rods and other bacteria.
- Catalase of NaCl differentiates staphylococci
- Slanetz-Bartley / Bile-aesculin, PYR test differentiates enterococci from streptococci
- Arabinose test/other biochemical tests mutual differentiation of Enterococci

Differentiation of Enterococcus



 Arabinose test: colonies are mixed with arabinose and indicator, and let to incubate

Green	negative	E. faecalis
Yellow	positive	E. faecium

 ENCOCCUStest has only 8 reactions, but otherwise it is like other similar tests

Differential diagnostics – Bacillus

- Gram staining differentiates G+ rods from other bacteria
- Bacillus has typical Gram staining result long and large rods; sometimes (not always) also endospore formation may be seen (empty places in the rod)
- Cultivation is also characteristic (large, felt-like colonies)
- Species determination available by biochemical tests, susceptibility to antibiotics etc.

There is no clear algorithm for G+ rods!

Differential diagnostics – *Listeria* and coryneforms

- Gram staining differentiates G+ rods from other bacteria
- In case of spore-non forming, non-robust rods the microbe is likely *Listeria* or one of coryneform rods (mere absence of endospore is not sure!) Further diagnostics is available by means of biochemical methods, growth at various temperatures, tests of haemolytic interactions (synergisms, antagonisms) etc.

There is no clear algorithm for G+ rods!

Listeria growth at 4 °C

- Among Gram positive rods, only Listeria is able to grow in low temperatures. This enables it to spread in cheese factories
- Among other bacteria (not being G+ rod), there are some more species able to grow at such low temperatures (Yersinia, some Pseudomonas sp.)

Chromogenic medium for Listeria

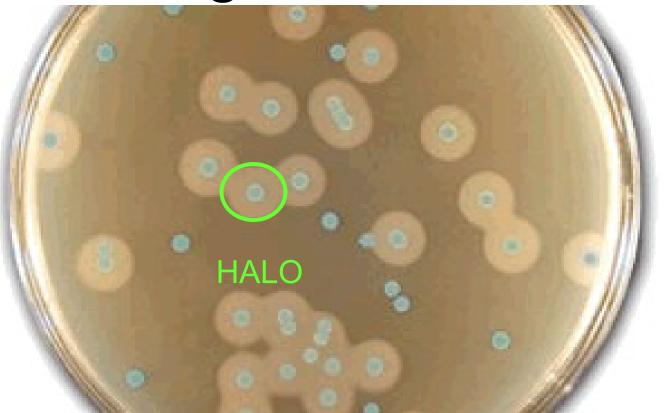

www.oxoid.com

There exist various chromogenic media to *Listeria* diagnostics. The one on the picture is called ALOA and it is typical by o blue colour of all *Listeria* colonies, furthermore, pathogenic species have also halo around them (halo = differently coloured surrounding).

Elek test

It is a detection of a toxin of Corynebacterium diphtheriae. We use a paper with specific antitoxin, that is put on the surface of the agar, then tested strains are inoculated. Positive result = precipitation lines.

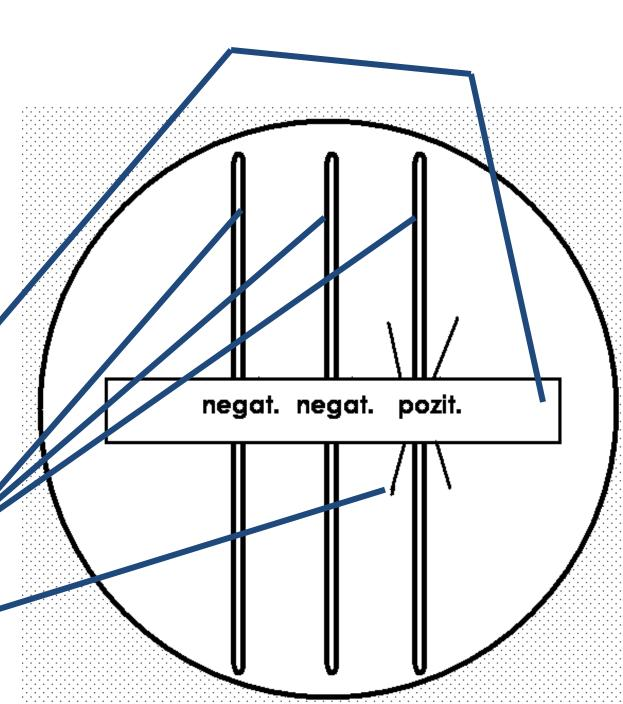

The end



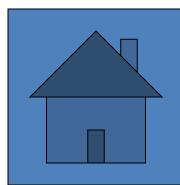

Hemolytic antagonism ("reverse CAMP test") in *Arcanobacteriumhaemolyticum*)