NAME BONES OF SKULL USING ADJECTIVES DERIVED FROM THE FOLLOWING NOUNS

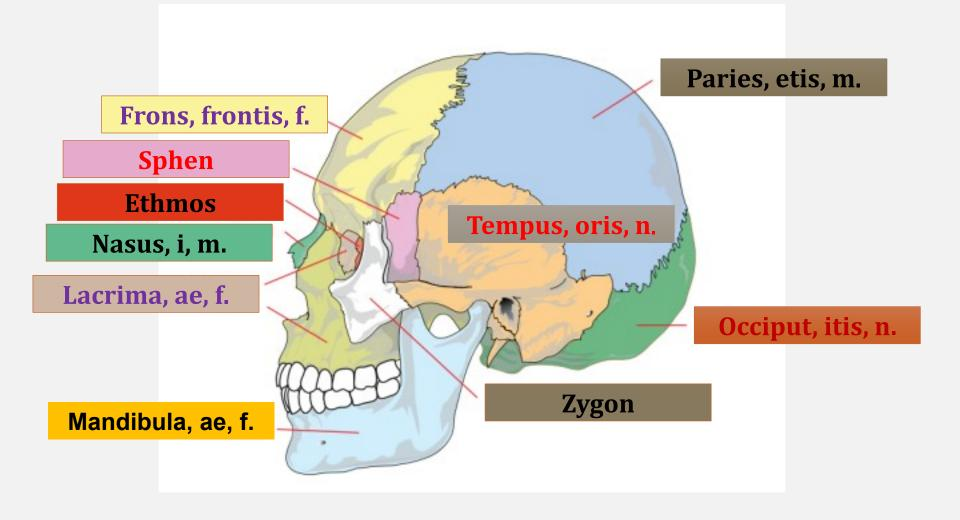

NAME TYPES OF PERMANENT TEETH

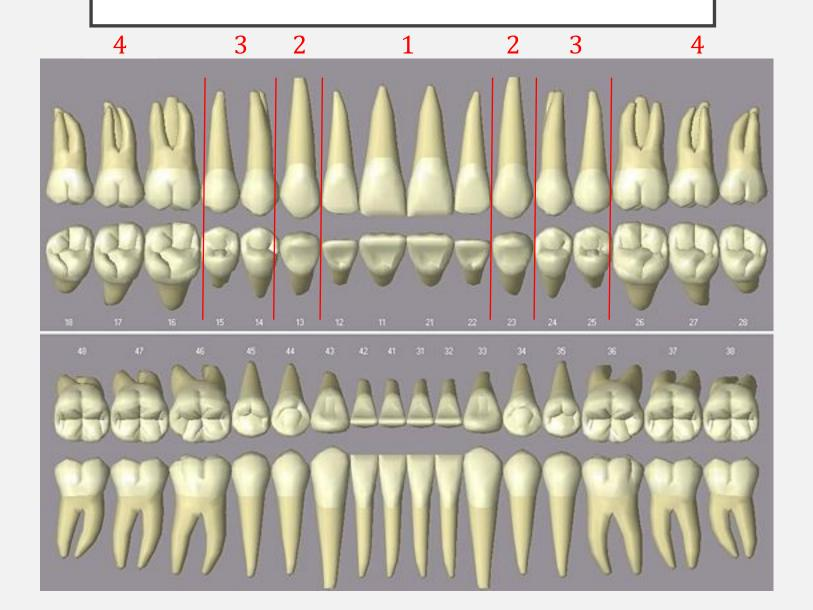

Mandibula

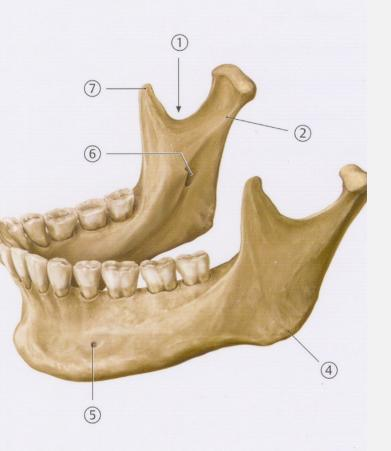

NAME THE MAIN PARTS OF THE LOWER JAW

- The notch of lower jaw?
- Processus condylaris
- Process that projects superiorly to the upper jaw:
 r _ _ _ m _ _ _ _
- Angle between the body and the process of the upper jaw: a____ m___
- opening for the mental nerve: f____
- Opening on the inner aspect of the process of lower jaw:
 f_____ m__
- Coronoid process?

NAME THE MAIN PARTS OF THE TOOTH

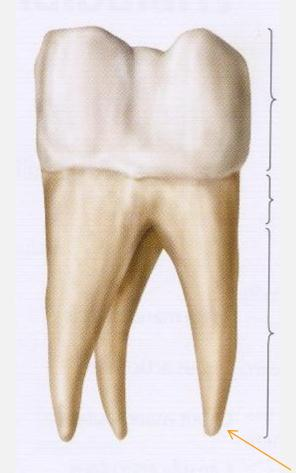

- A C____ d____
- B C____ d__ = C__ d___ =
- © R _ _ _ d _ _ _ _

A _ _ r _ _ d _ _ _ _

NAME THE PARTS OF TOOTH AS SEEN IN THE LONGITUDINAL SECTION

the extremely hard substance surrounding the crown of tooth? E____ = s___ a__



predominant mass of tooth?

D____ = s____ e____ e____ pulp cavity of tooth?

C d

gingival margin?

M __g_____

Alveolus dentalis

substance similar to bone surrounding the tooth? C _ _ _ _ = s _ _ _ _ o_ _ _

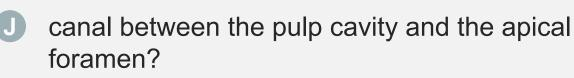

C____ r___ r___ d____

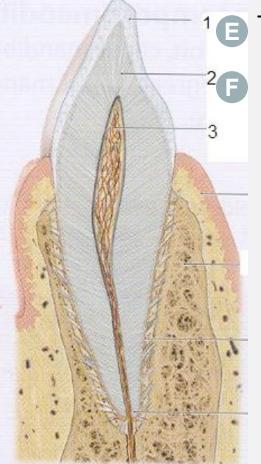

CREATE STOMATOSURGICAL DIAGNOSES

Fractura Laceratio Luxatio Vulnus

alveolus
caput mandibulae
gingiva
enamelum
radix
corona
corpus mandibulae
labium

contusolacer, a, um
complicatus, a, um
traumaticus, a, um

FRACTURAE DENTIUM

the fracture of enamel

the noncomplicated fracture of the crown of tooth (not pertaining to the dentine) the complicated fracture of the crown of tooth (pertaining to the dentine)

the fracture of the root of tooth

the fracture of the crown and root of tooth

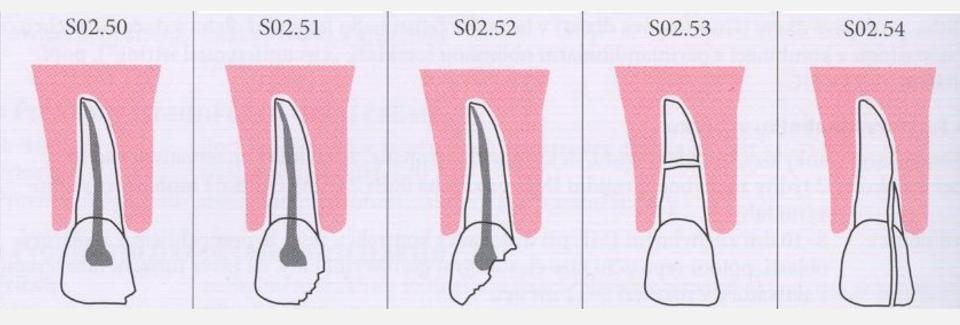

PUT THE DIAGNOSES INTO PROPER ORDER BASED ON THE EXTENT OF THE DAMAGE

- caries profunda simplex
- caries media
- caries ad pulpam penetrans
- caries superficialis
- caries profunda pulpae proxima
- caries incipiens

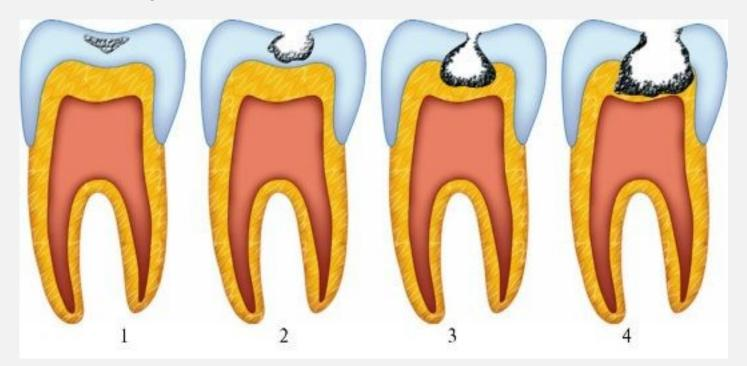

OSTEOSYNTHESIS ACCORDING TO CHAMPY DUE TO FRACTURE OF THE PROCESS OF LOWER JAW ON THE LEFT SIDE?

according to = secundum + Acc

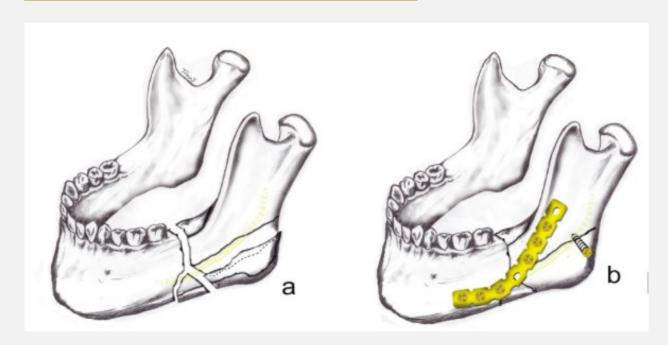

Fixation via the miniplate according to Champy

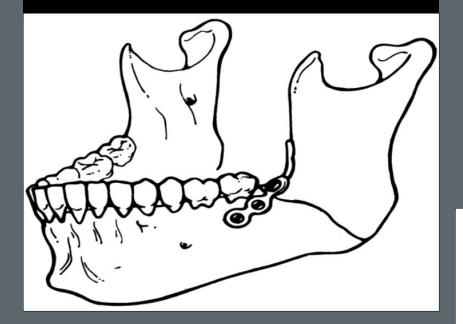

miniplate load-sharing semirigid fixation technique popularized by French doctor M. Champy Champy's line of the osteosynthesis of lower jaw

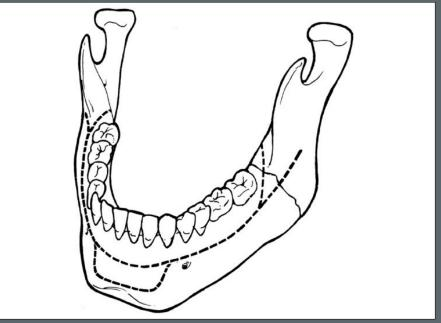

NAME THE INFLAMMATIONS

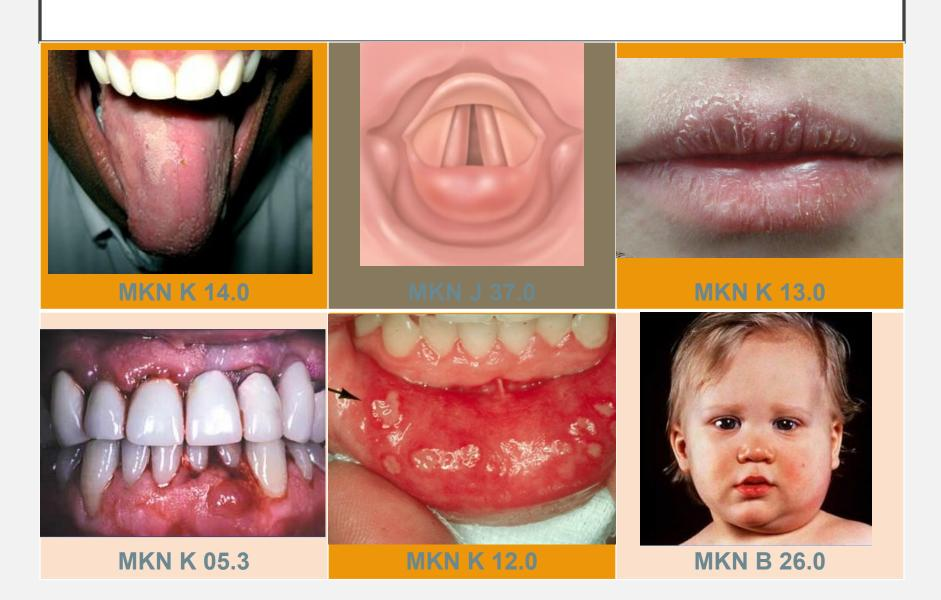

TRANSLATE THE UNDERLINED PHRASE GUESS THE MEANING OF THE ABBREVIATIONS

```
hospitalizován od: 26.10.2010 do: 28.10.2010

DG: C023 Carcinoma linguae et baseos oris

Stp. chir. intervenci

Stp. CHT a RT

PEG

I10 Morbus hypertonicus

Stp. transpl.ledviny

DM II na inzulinu

Hydrokéla testis l.sin., po transplantaci

Chron. bronchitis, t.č. v klidu

NO: pac. s verifikovaným spino Ca linguae et baseos oris l. dx, pac

3.cyklu CHT.Zmenšení Tu asi o 20%, LU submandibulárně hmatné.

Stp. radikální resekci a radikálnímu krčnímu bloku vpravo.

Nyní přijat s krvávení z nádoru k observaci a i.v. terapii.
```