DÝCHACÍ SYSTÉM

- Dýchací cesty
 - Dutina nosní (concha nasi)
 - Pharynx
 - Larynx
 - Trachea
 - Bronchy
- Plíce

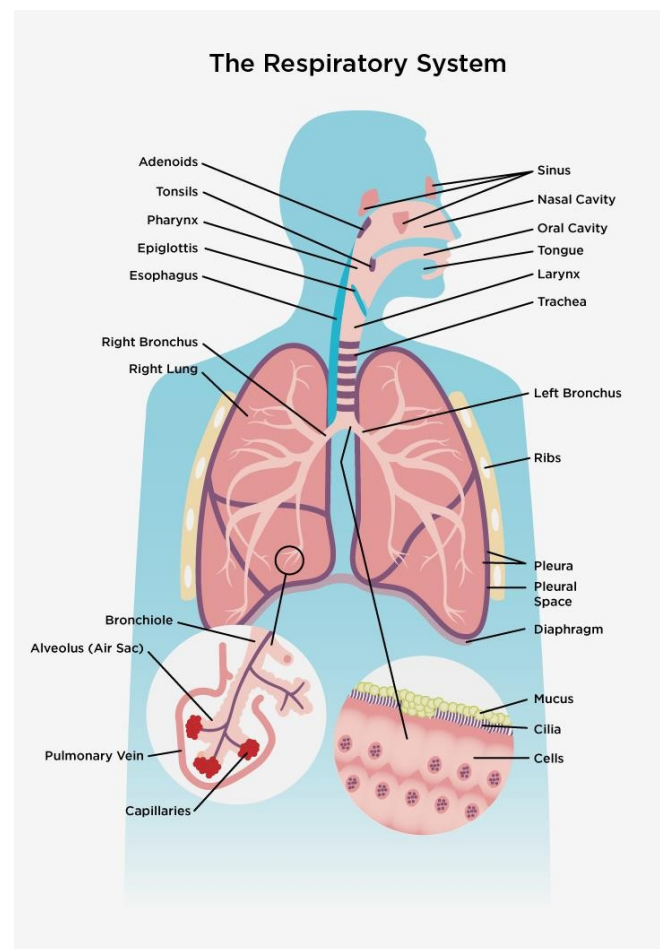

Concha nasi

sliznice (tunica mucosa)



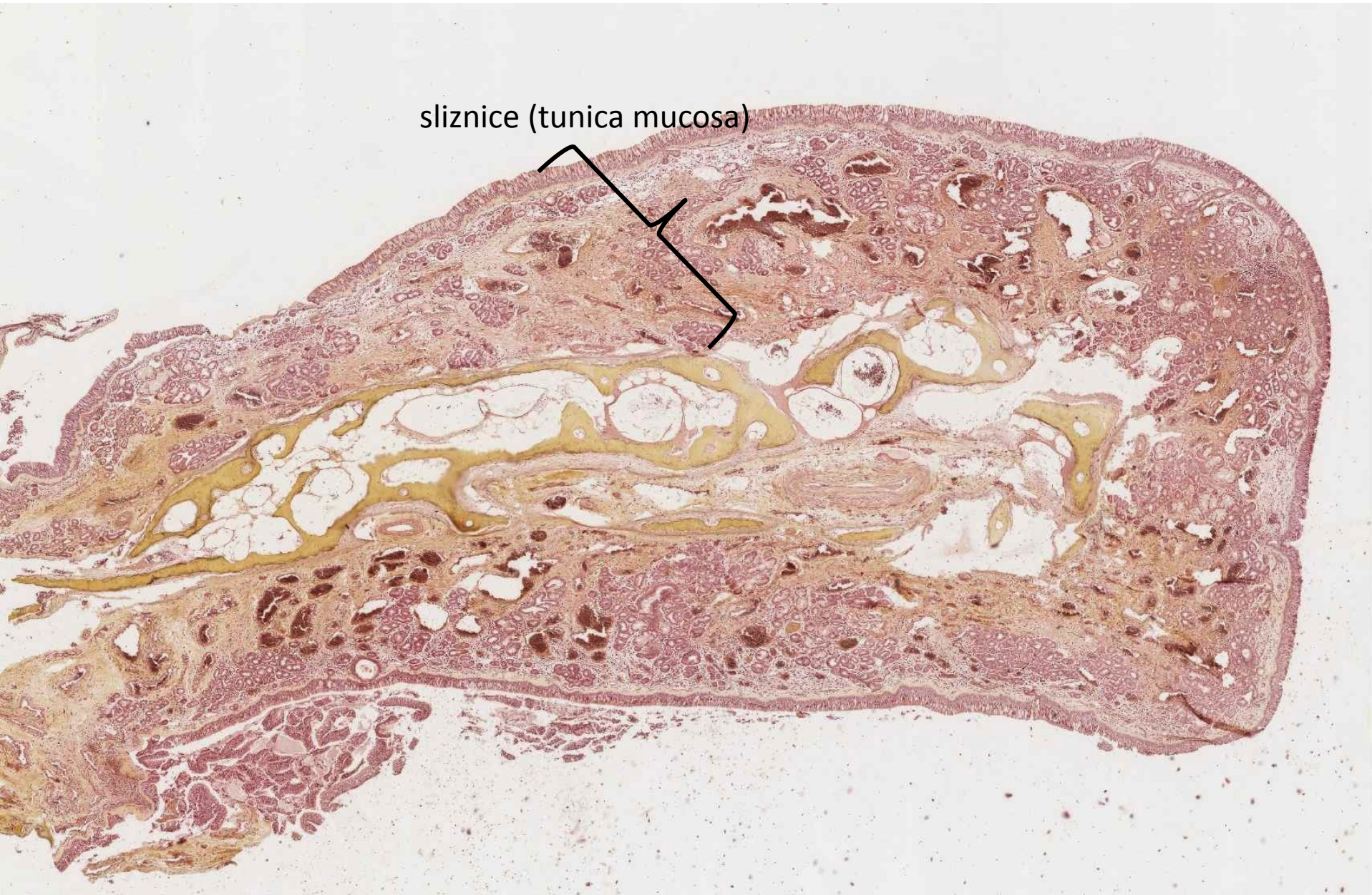

Concha nasi – smyslový epitel (myš)



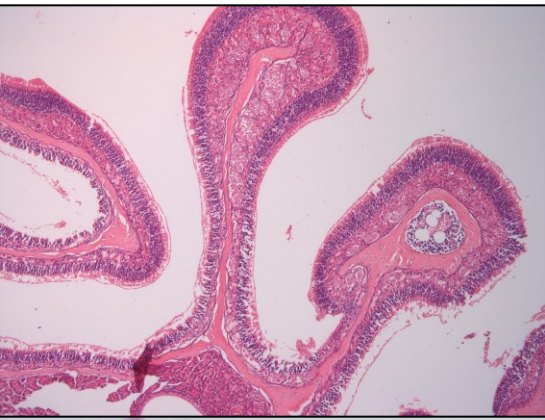

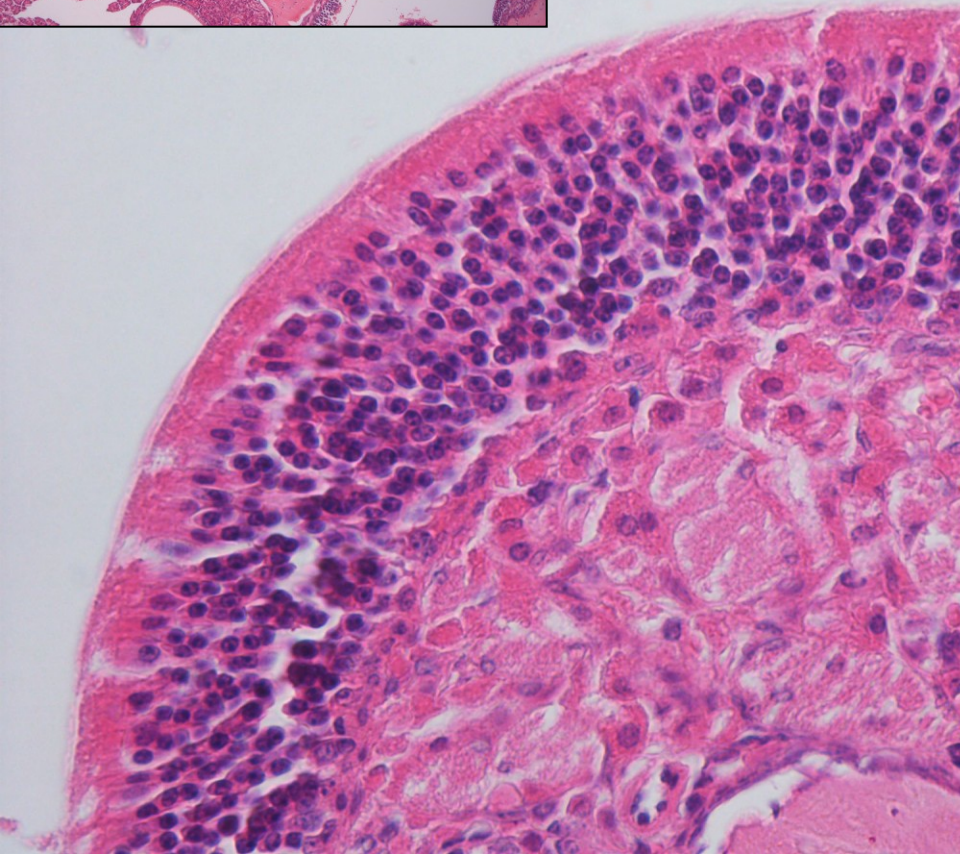

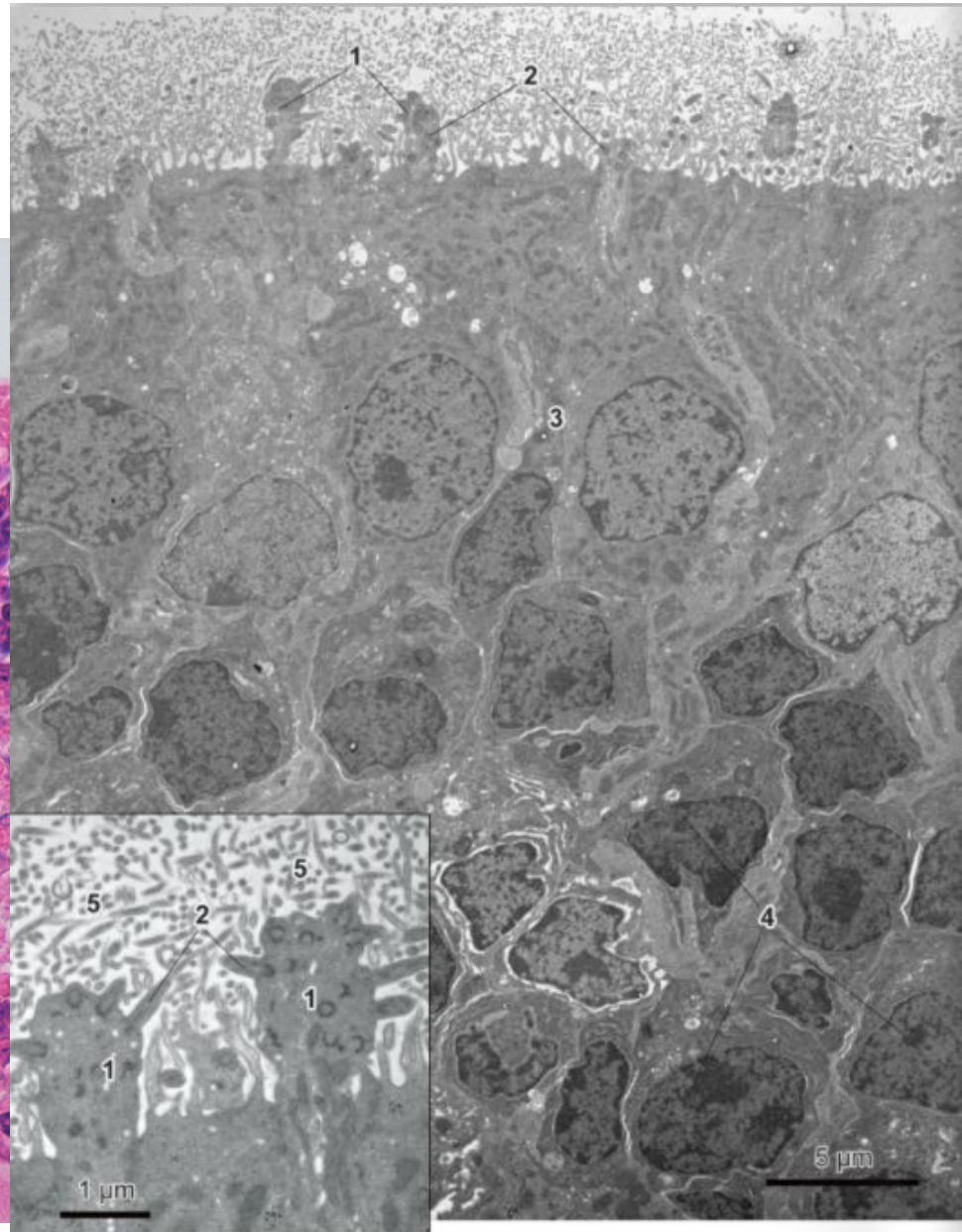

Larynx



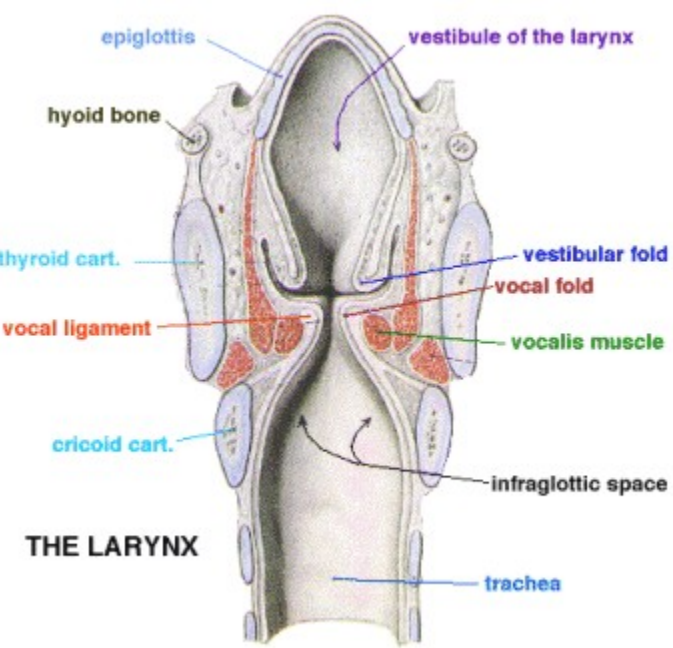

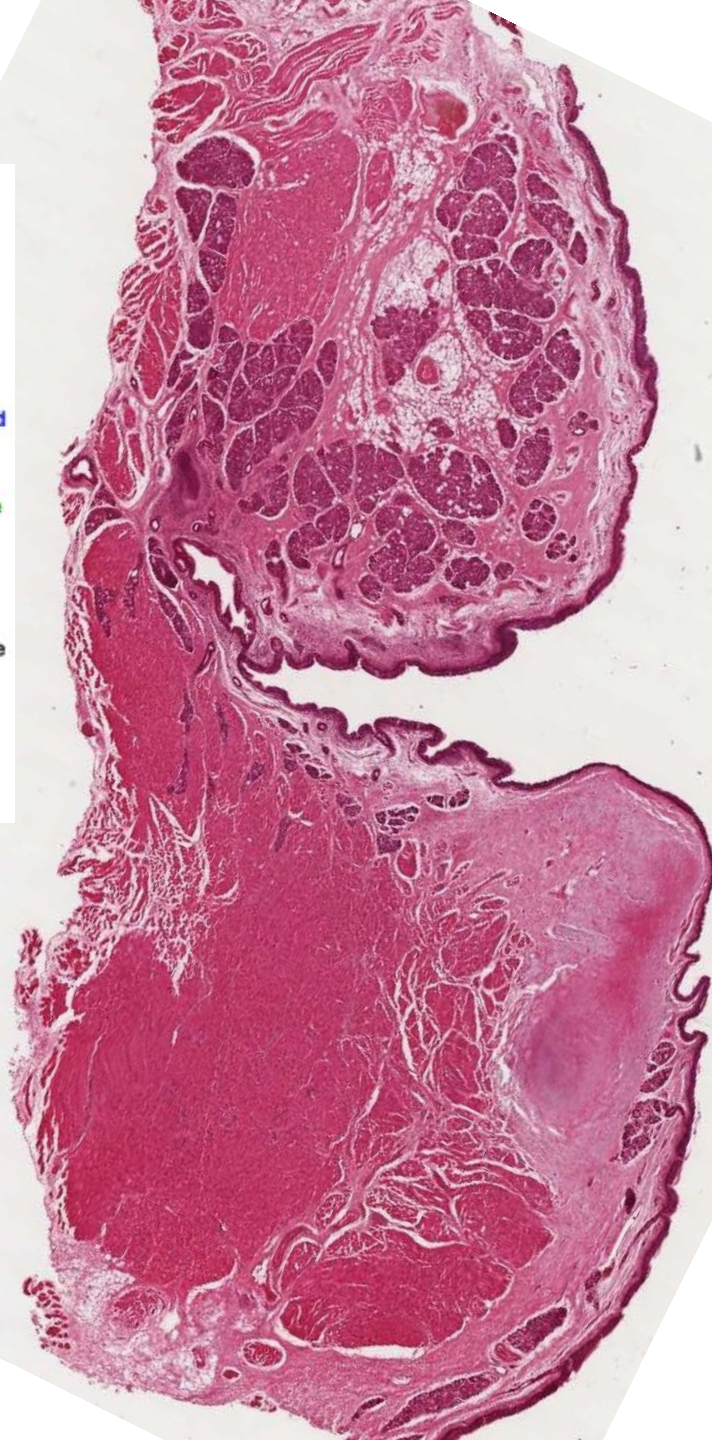

Larynx – plica vocalis



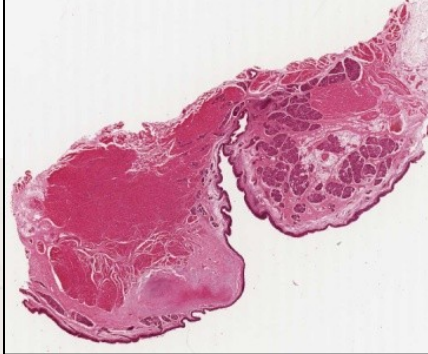

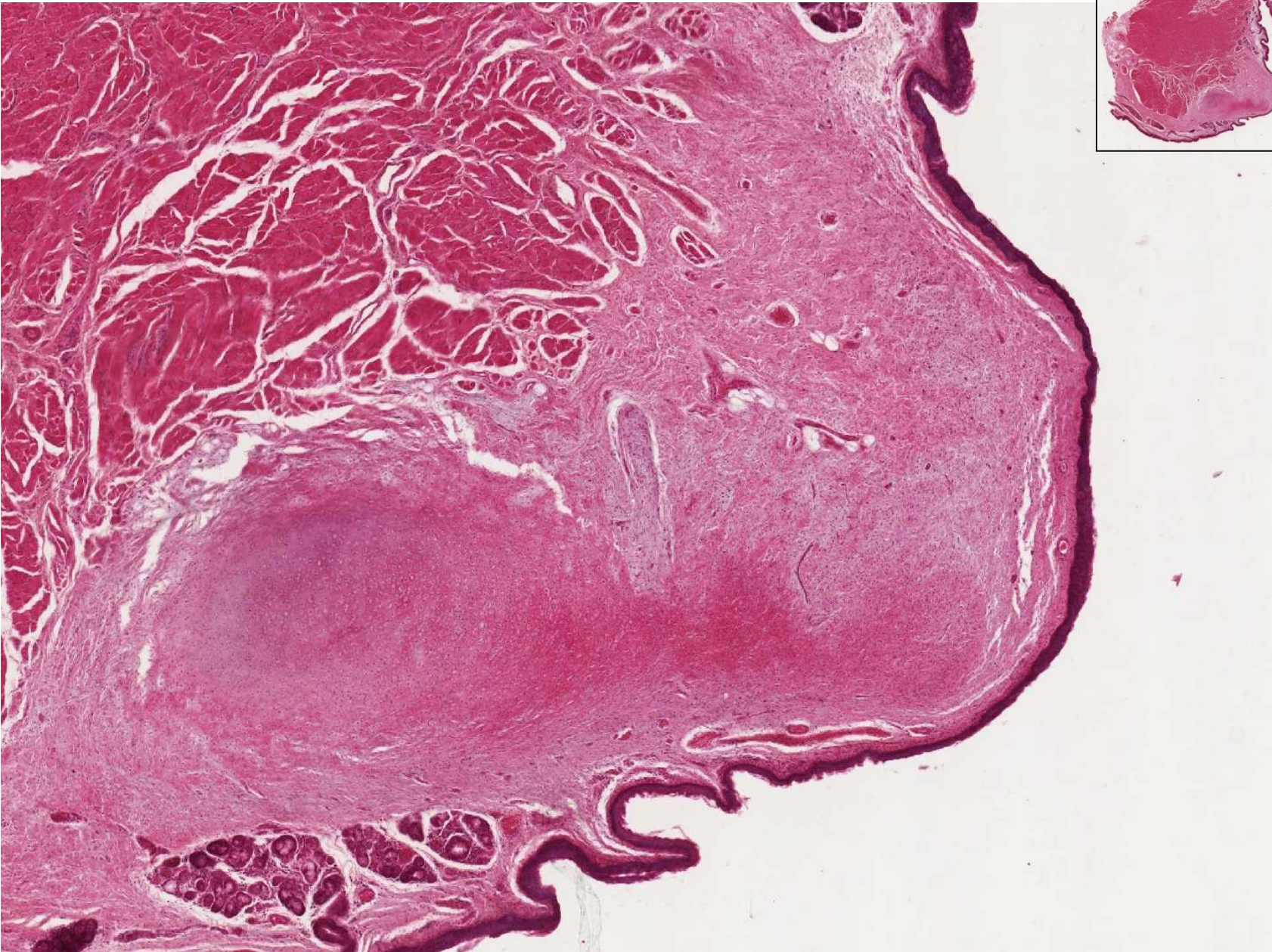

Larynx – plica ventricularis



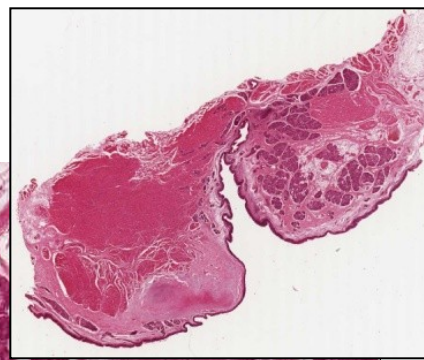

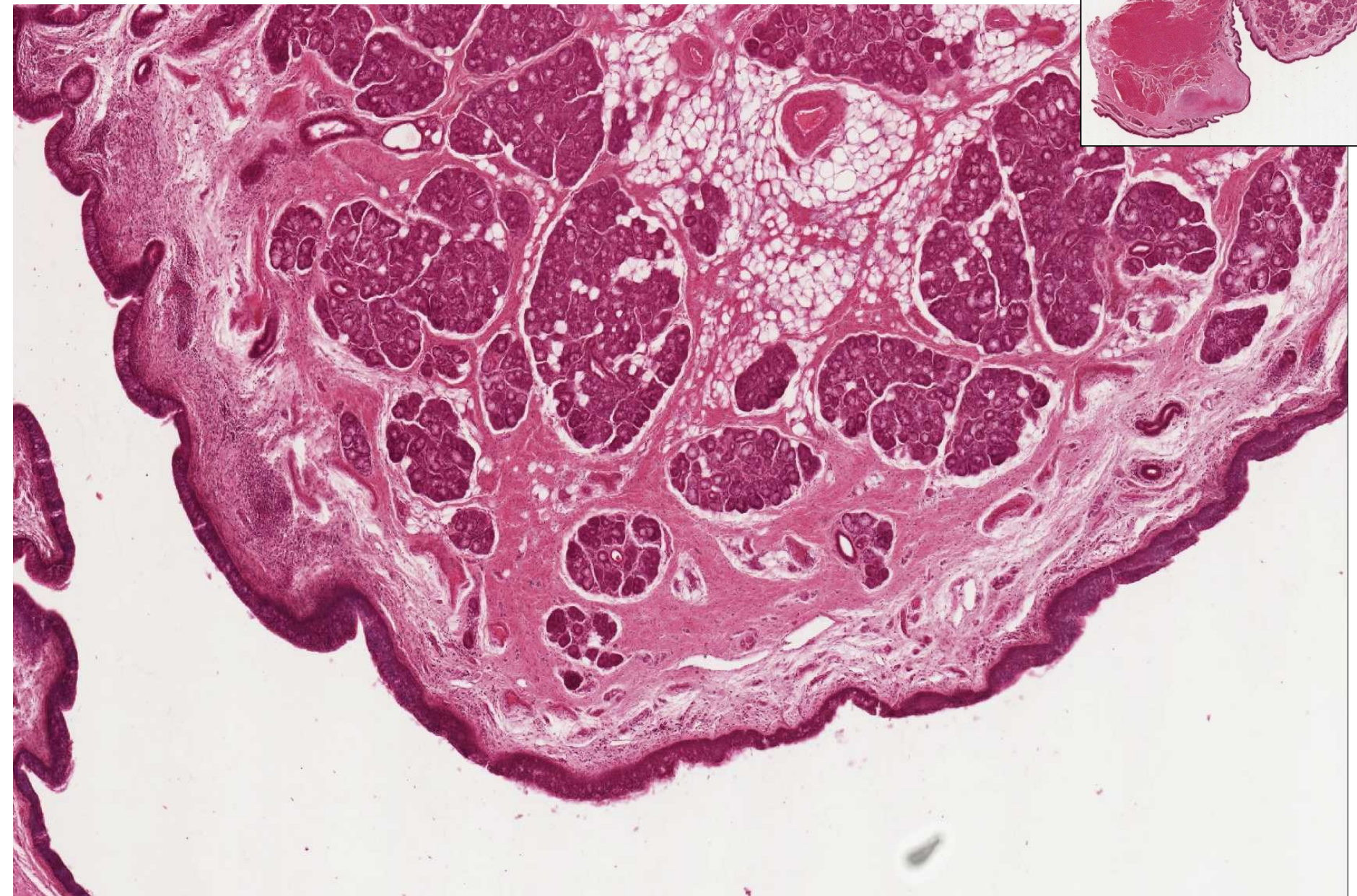

Epiglottis



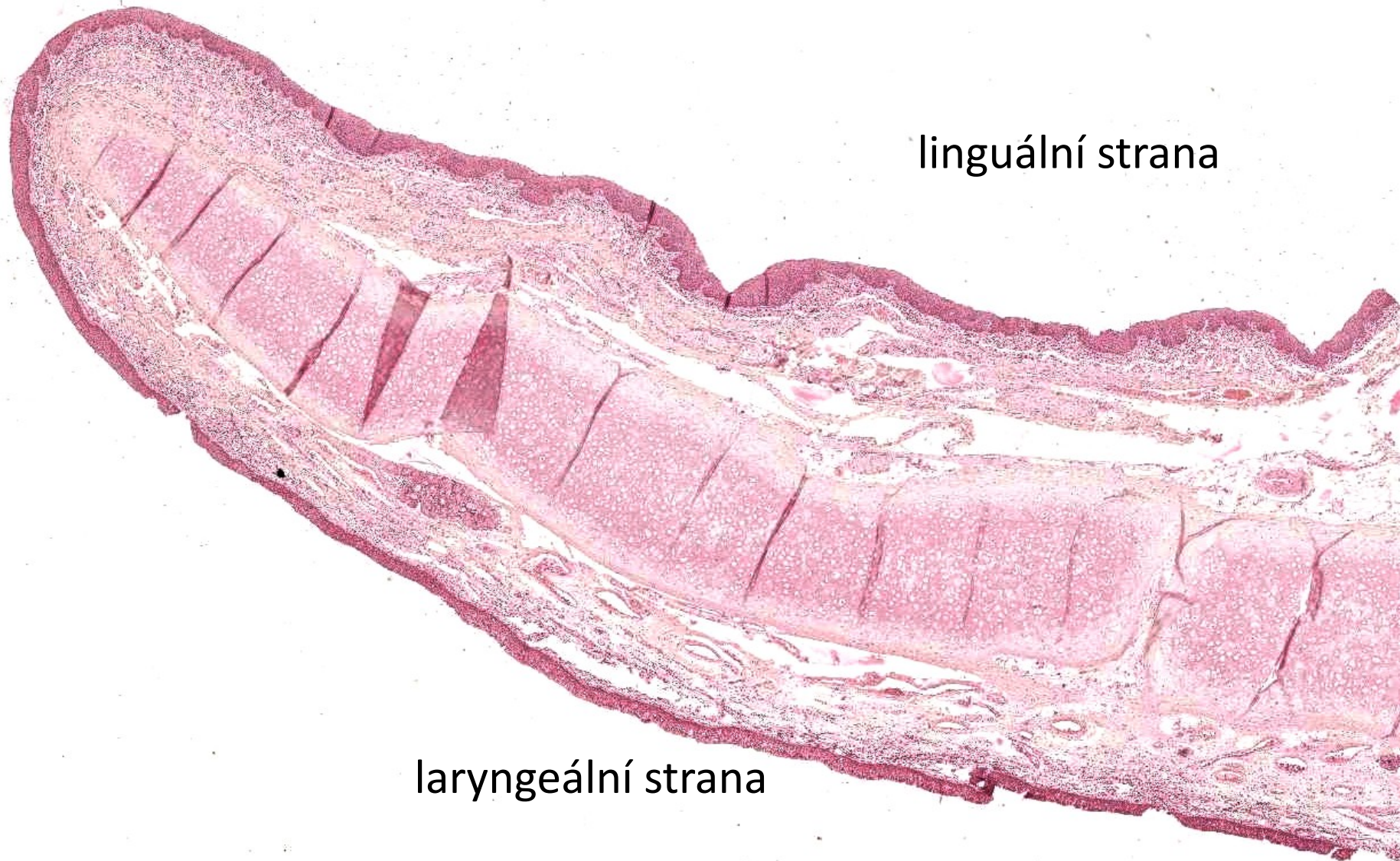

linguální strana

laryngeální strana

Epiglottis

laryngeální strana



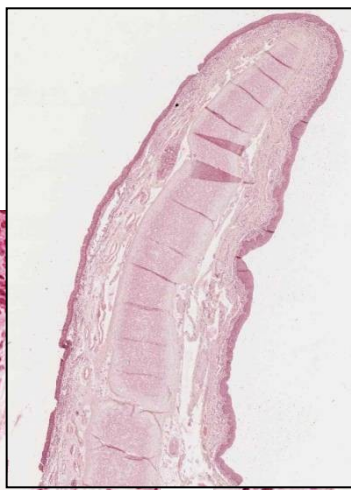

linguální strana



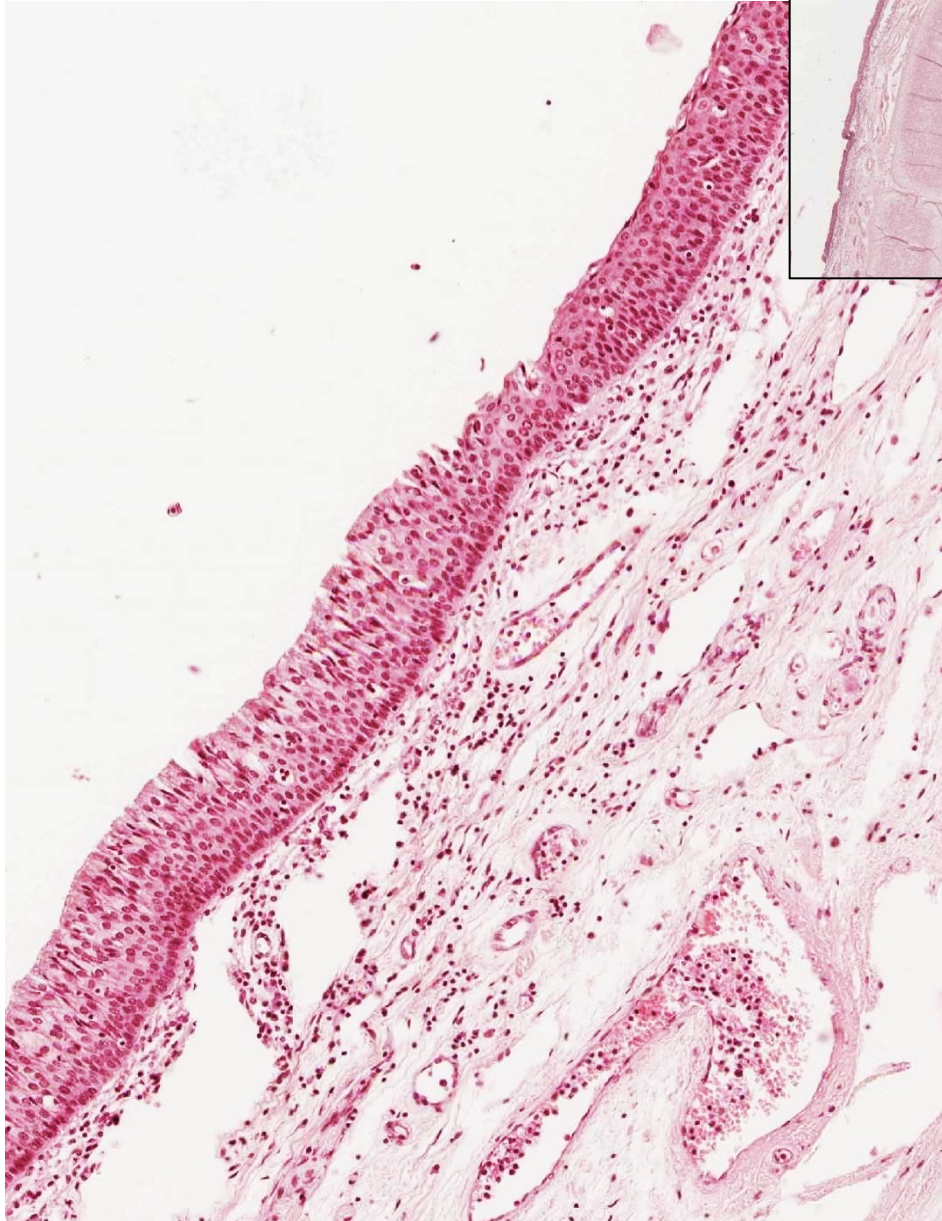

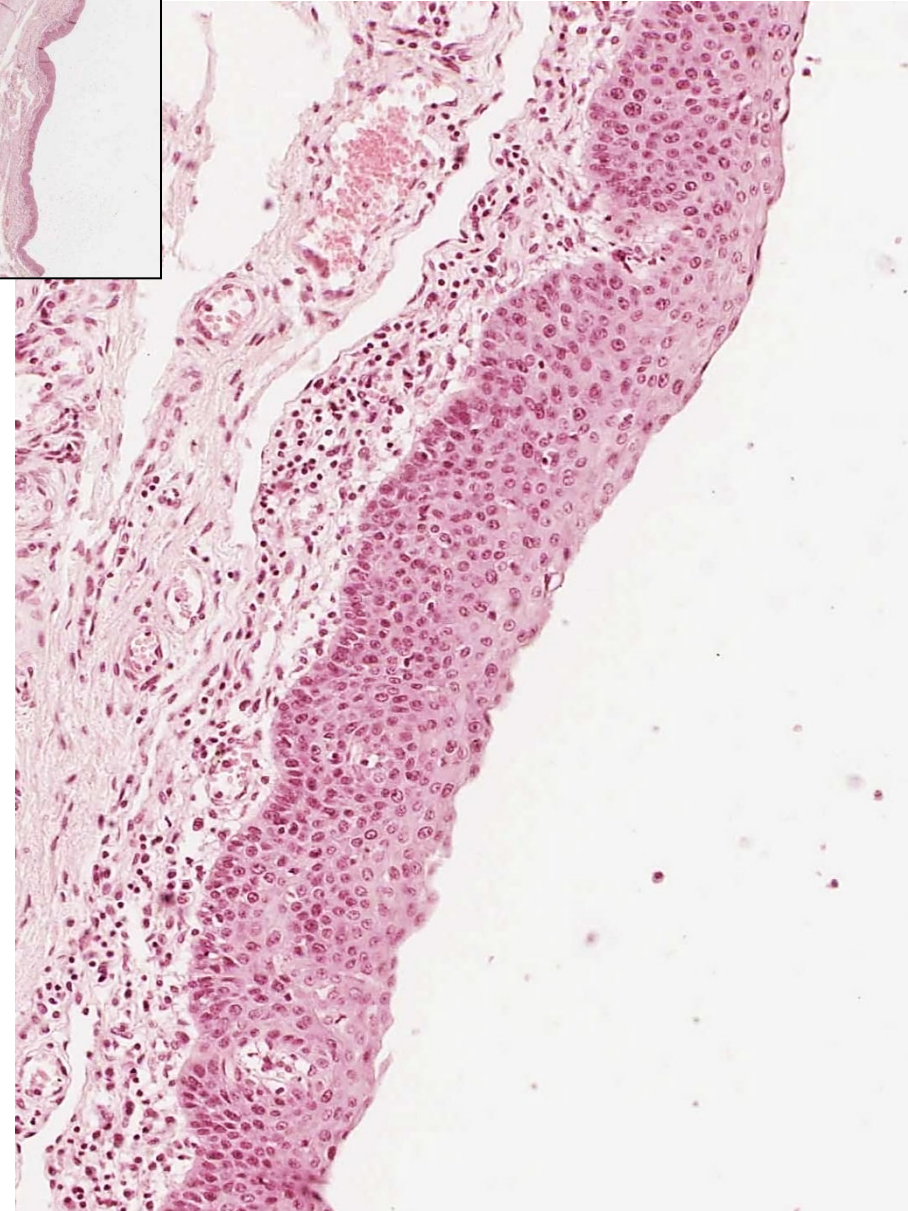

Trachea

sliznice (tunica mucosa)

20 μ m



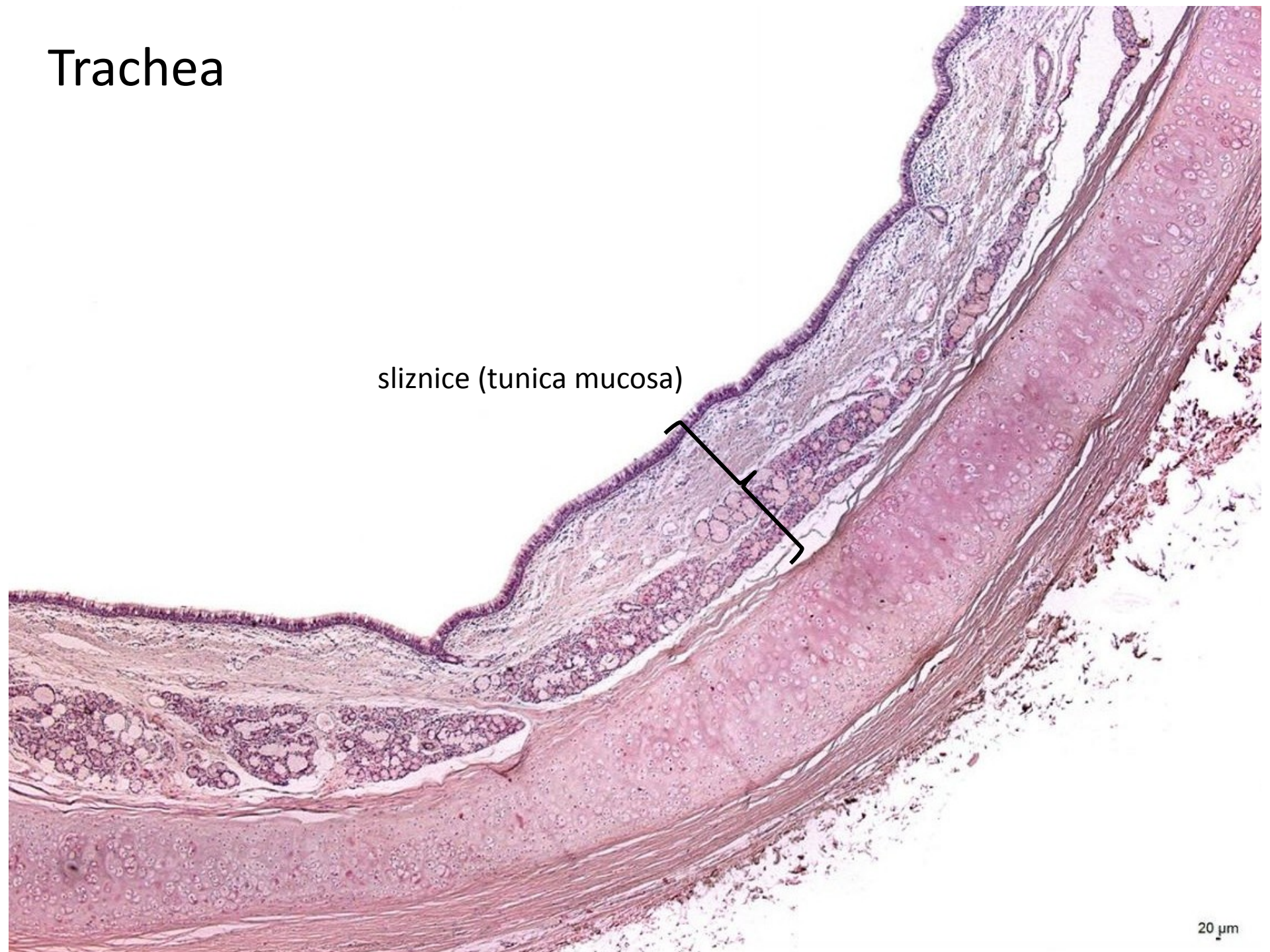

Trachea - sliznice



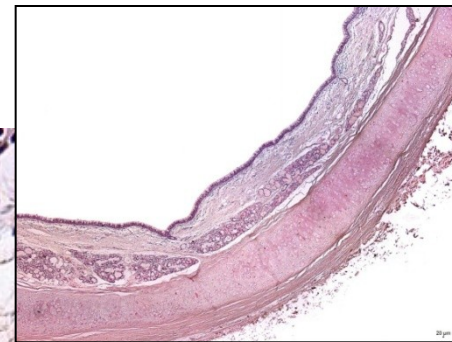

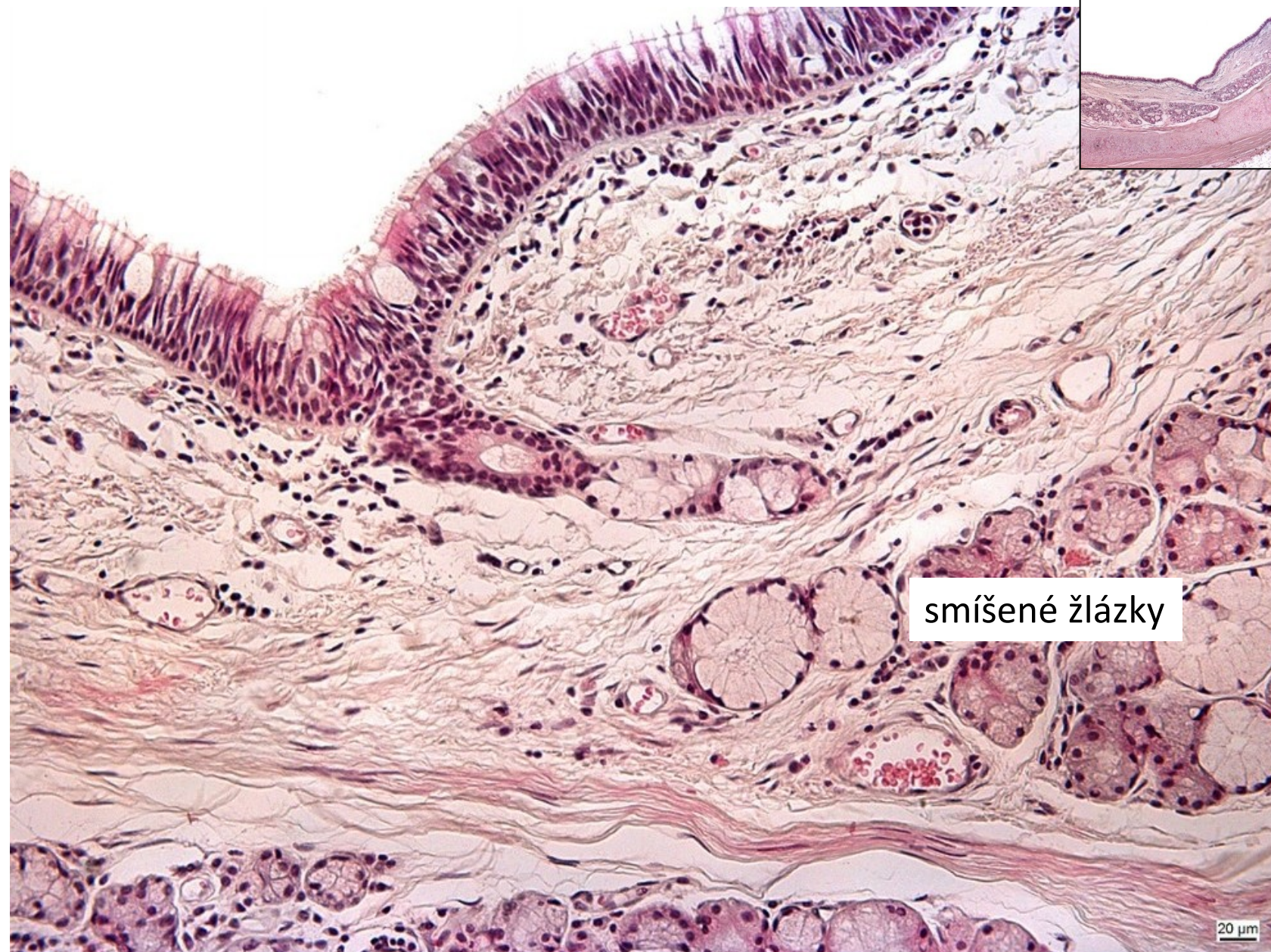

smíšené žlázy

20 μ m

Plíce



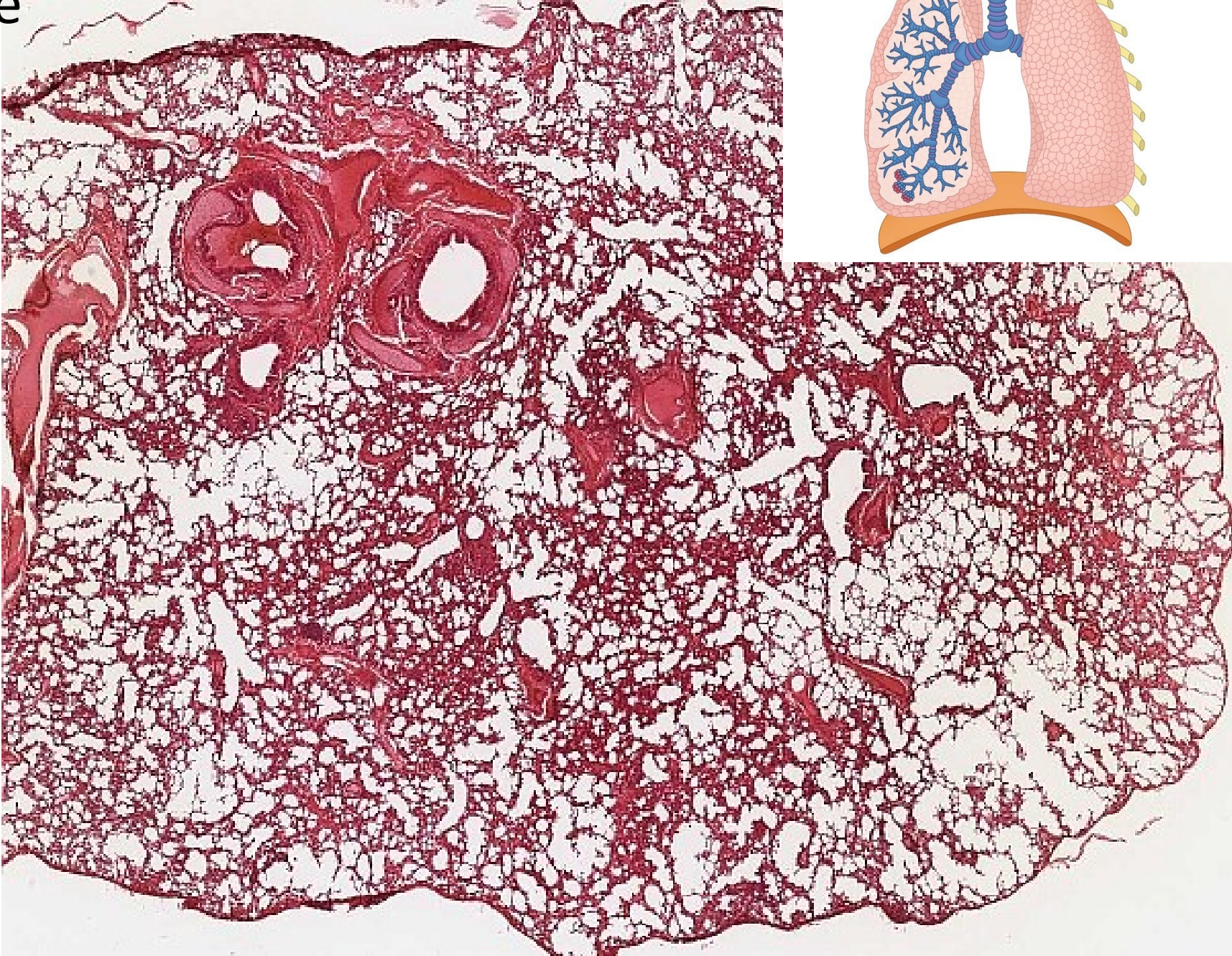

Intrapulmonální bronchus / bronchiolus



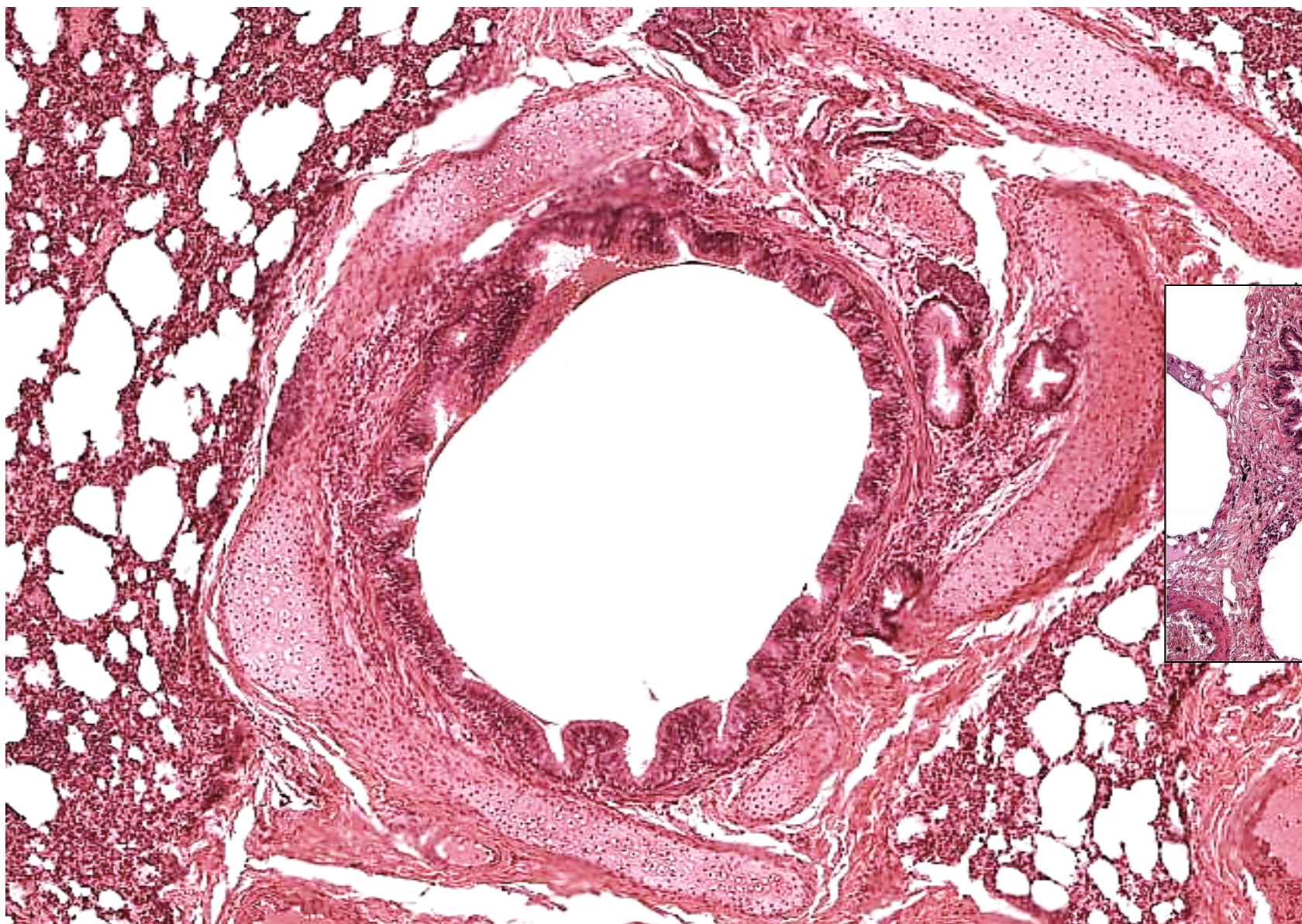

Terminální bronchiolus / alveoly



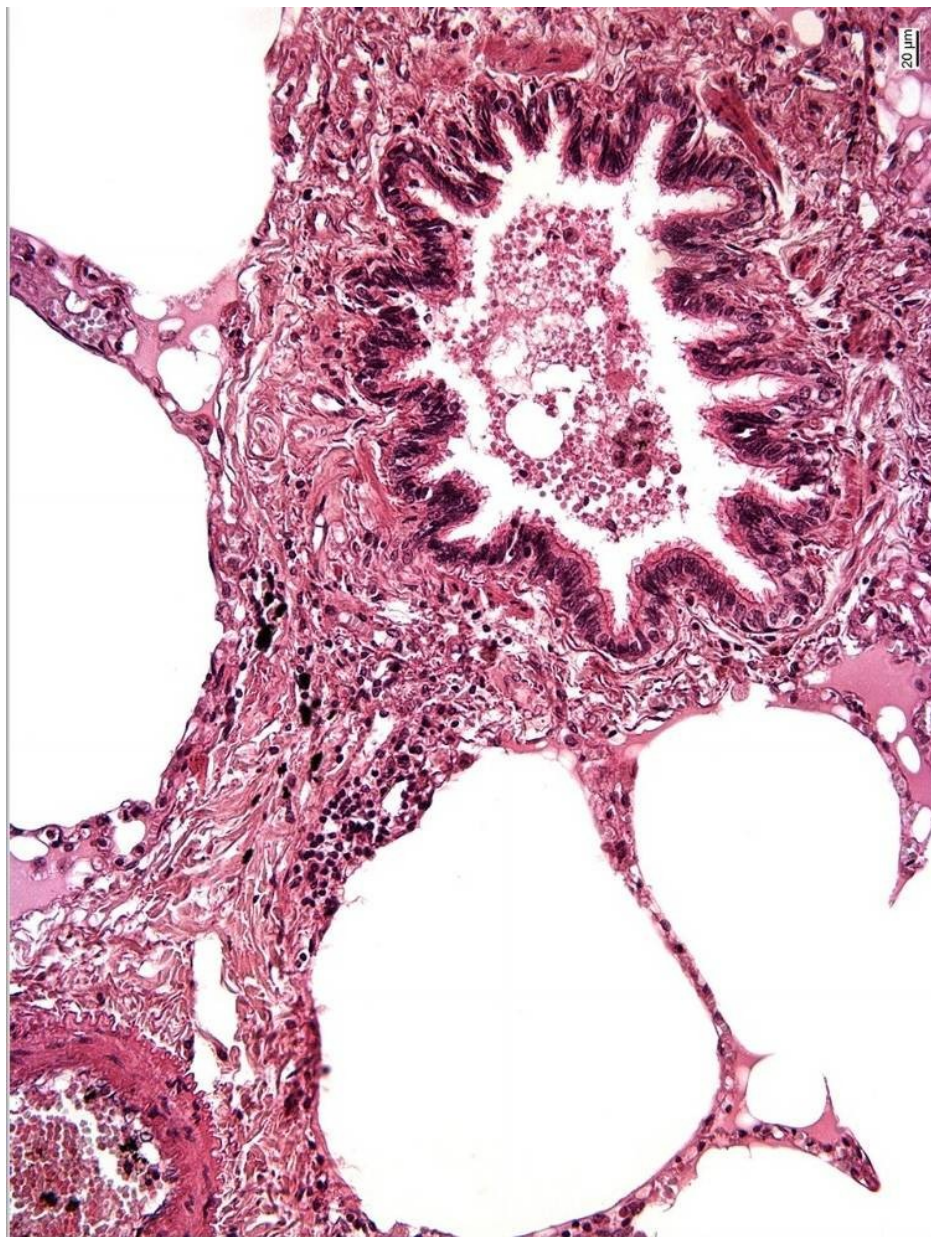

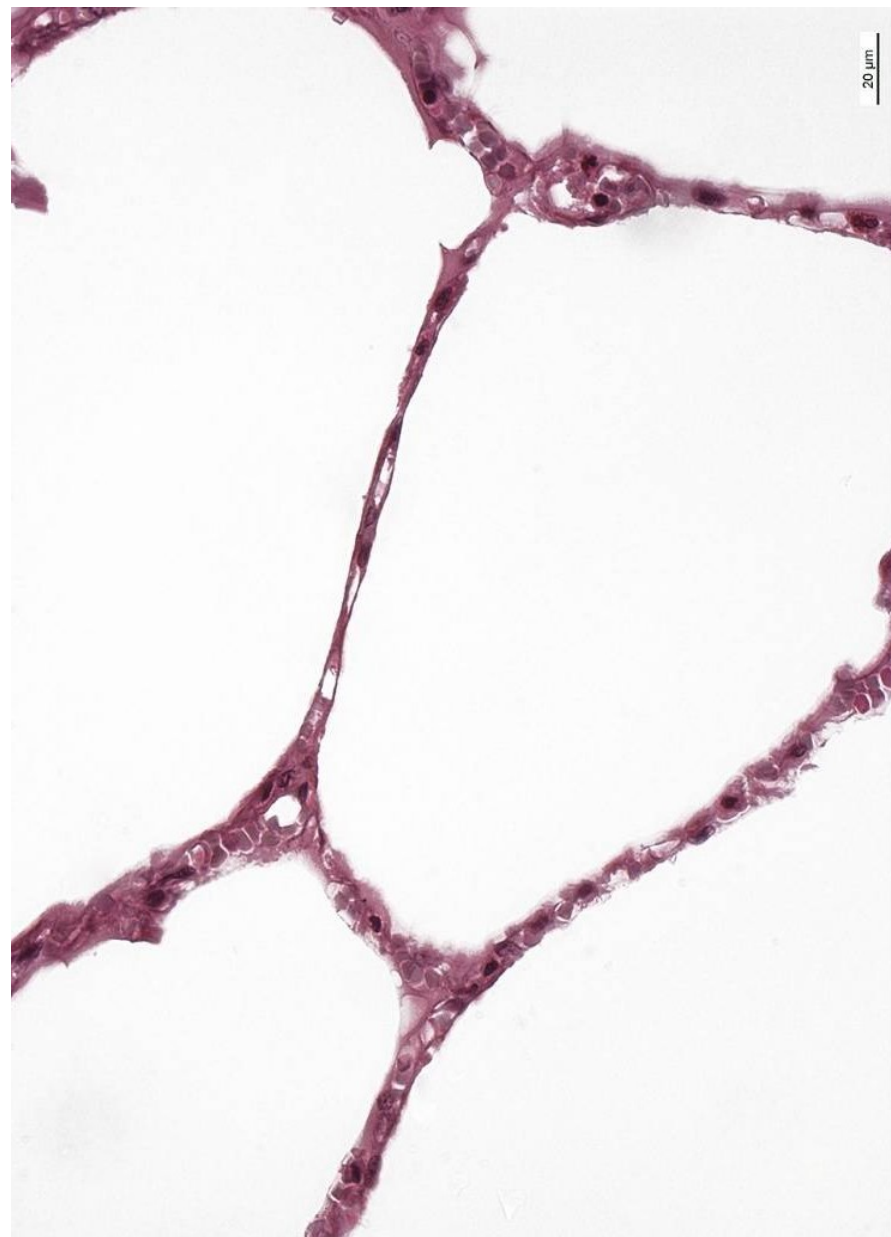

Ductus alveolaris

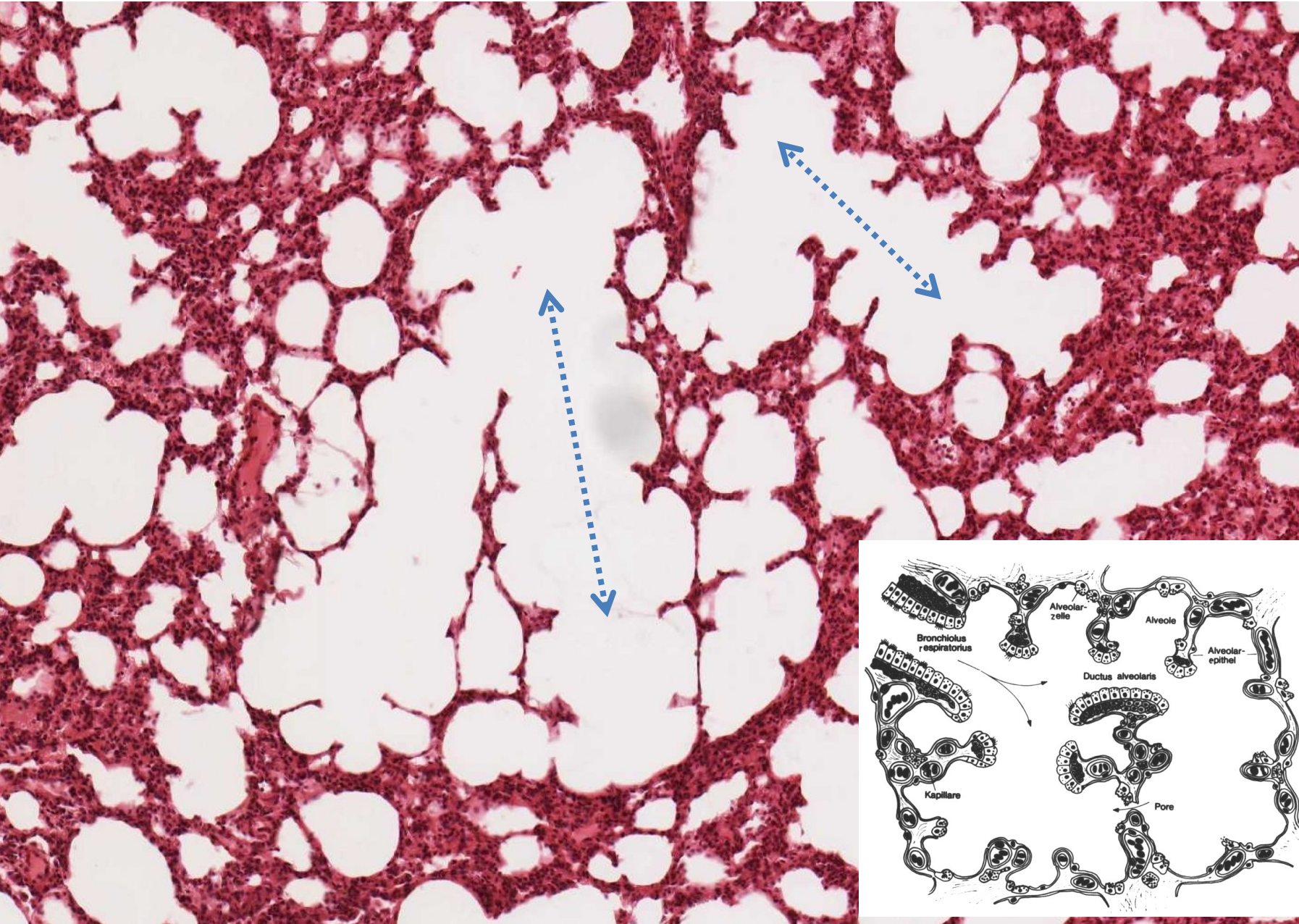

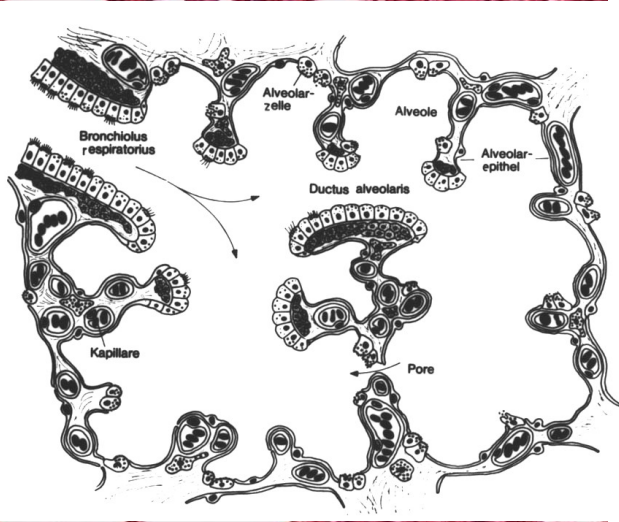

Interalveolární septum, alveolární epitel



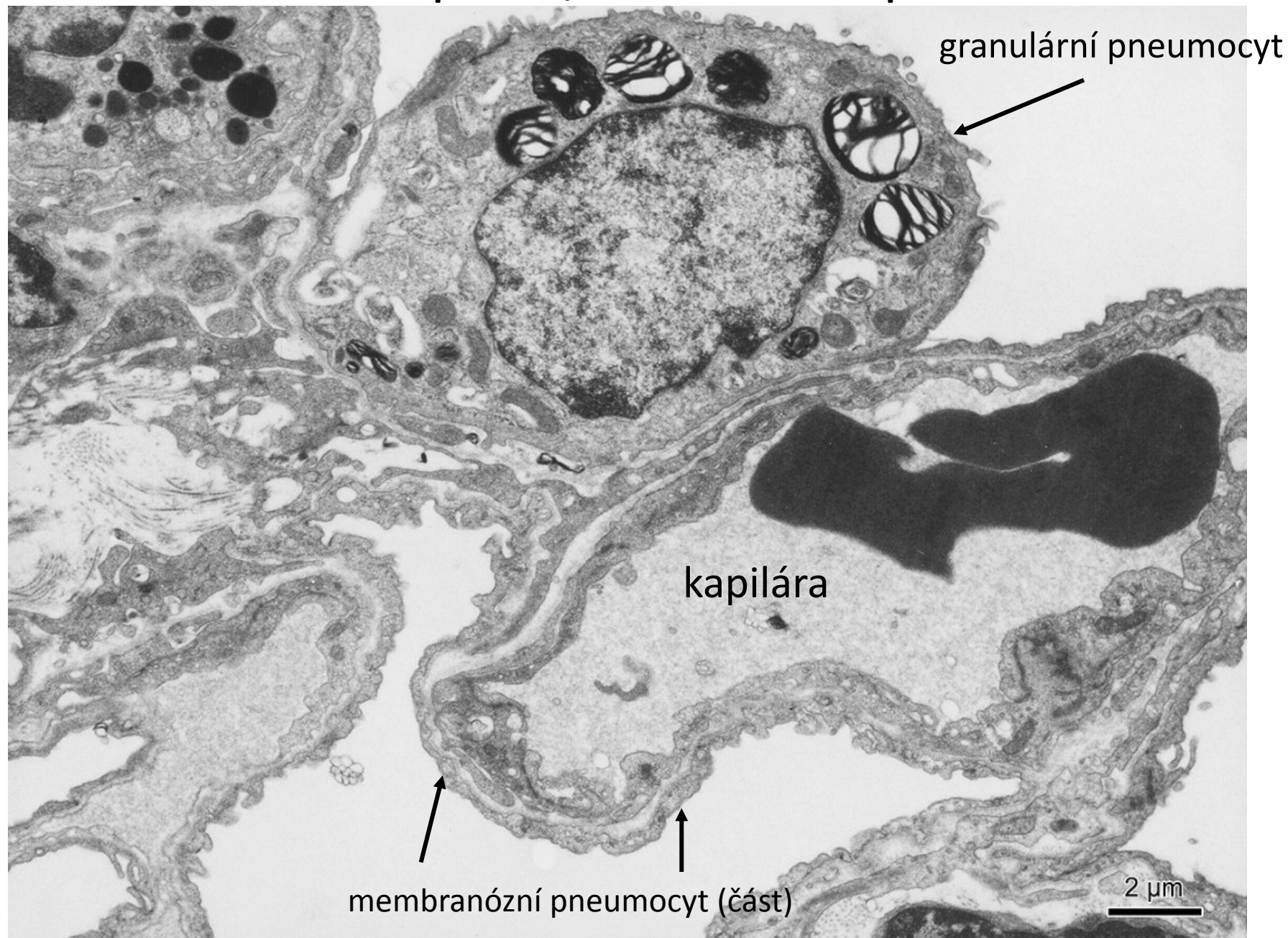

Vývoj dýchacího systému







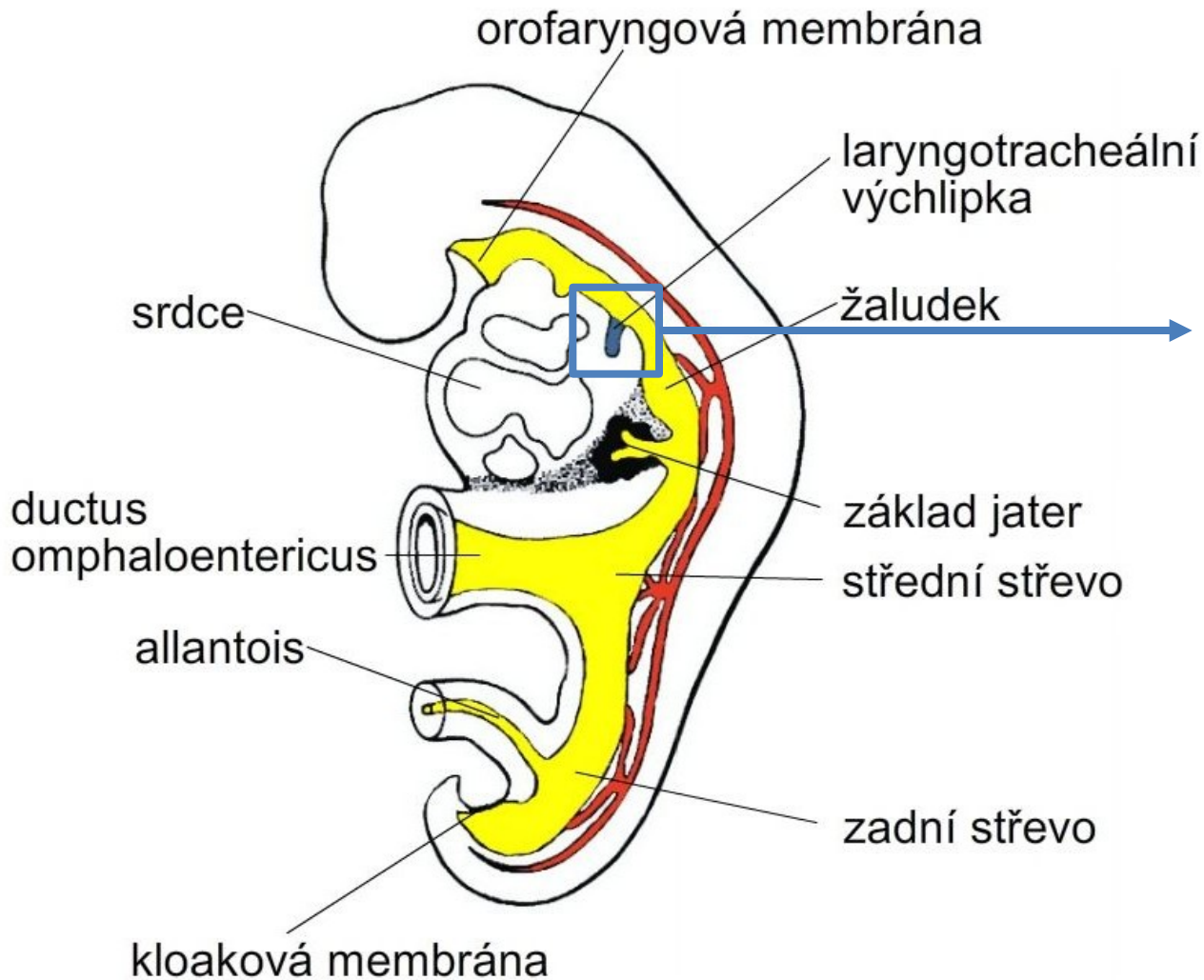

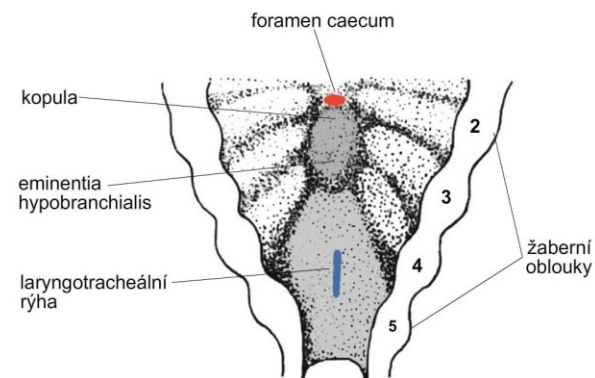

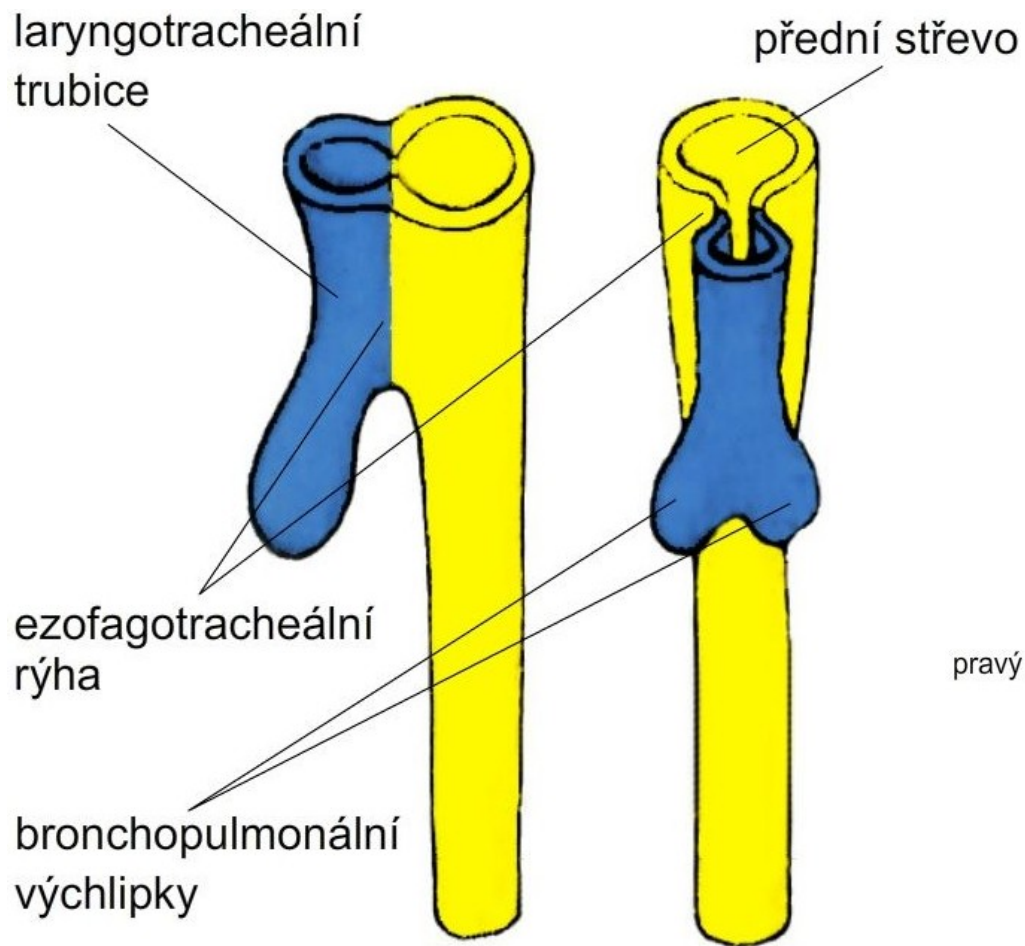

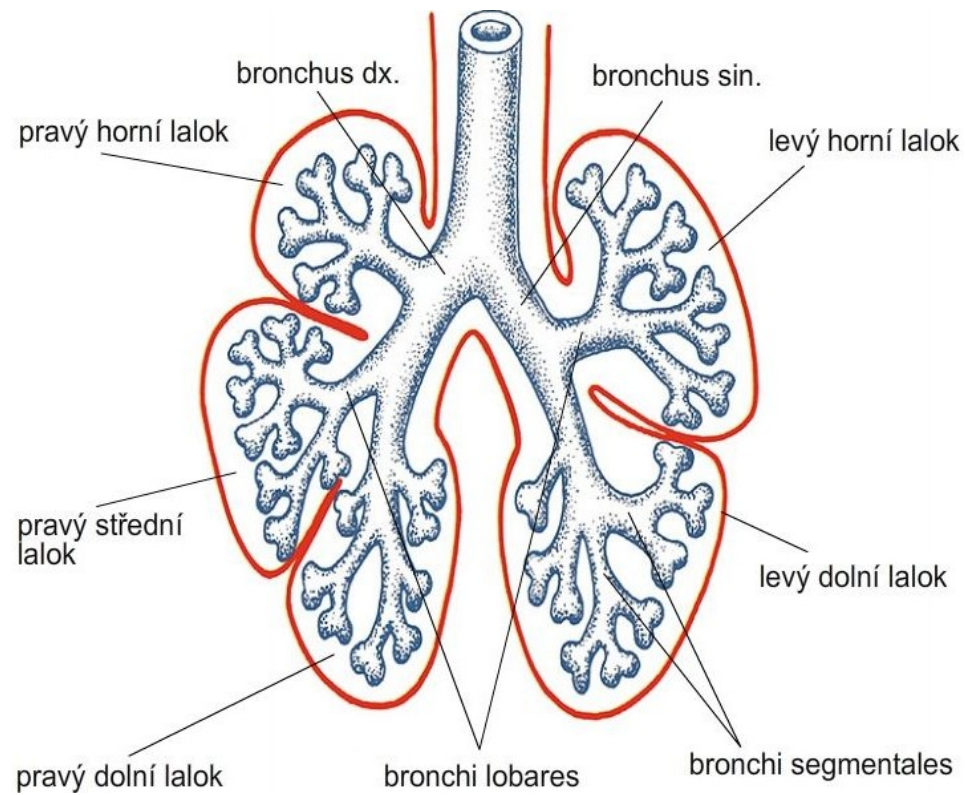

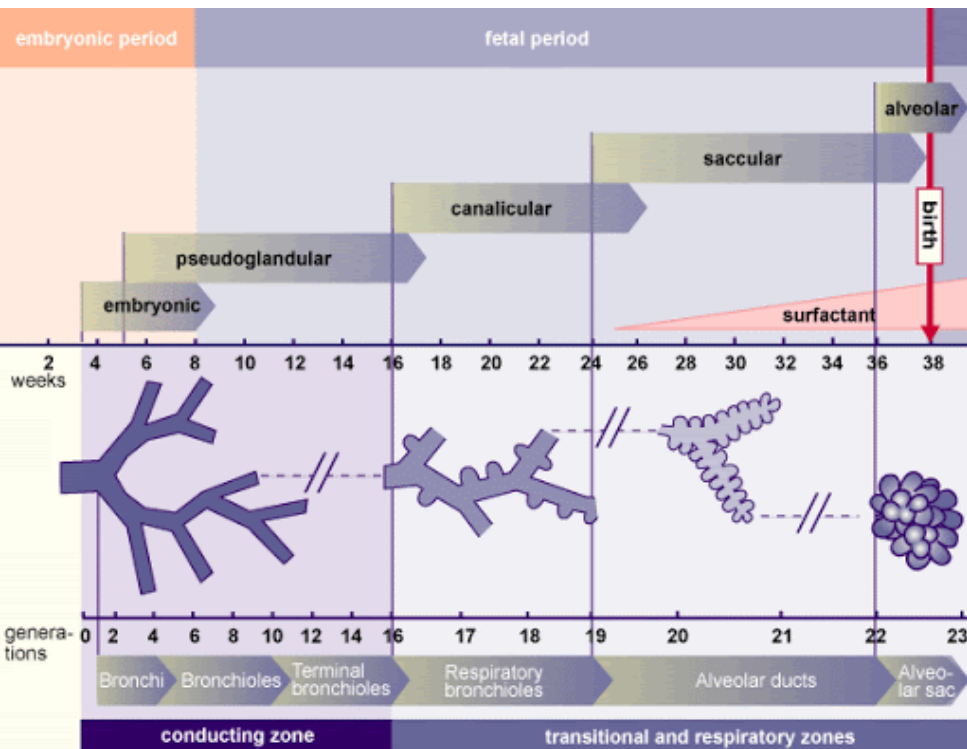

Zárodek člověka (8. týden)





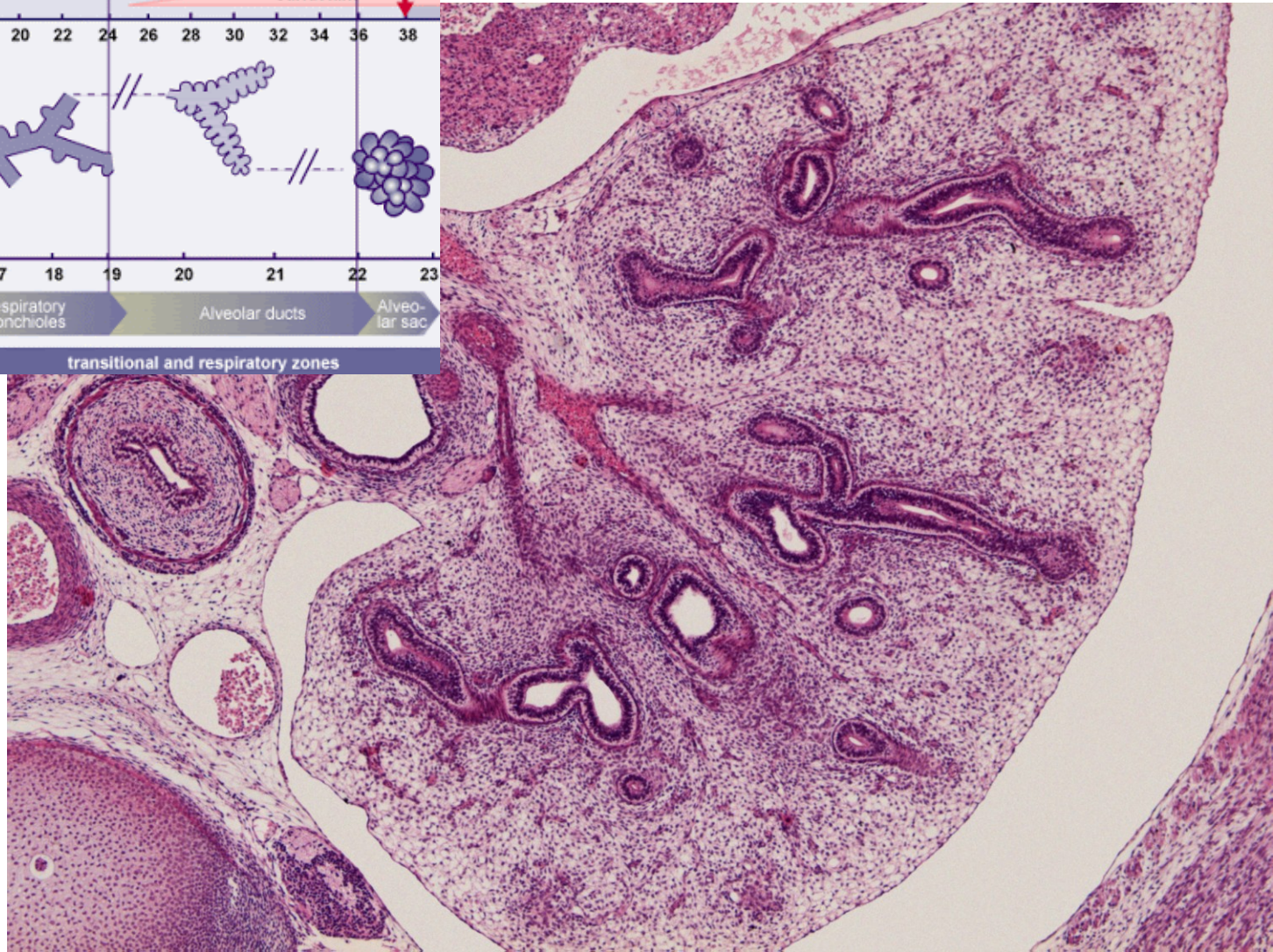

Dýchací systém

Preparáty

24. Concha nasi

25. Epiglottis (+ 28.)

26. Larynx

27. Trachea

29. Pulmo

Atlas EM

Čichový epitel (23)

Bronchiolus (60)

Alveolární epitel (61)

Vývoj plic (83)