LYMFATICKÝ SYSTÉM

- Lymfatická tkáň, lymfatický uzlík
- Lymfatické orgány:
 - Centrální → thymus, (kostní dřeň)
 - Periferní
 - lymfatická uzlina
 - slezina
 - tonsily
 - lymfatická tkáň ve sliznicích
- Lymfatické cévy

Lymfatický uzlík ve stěně střeva



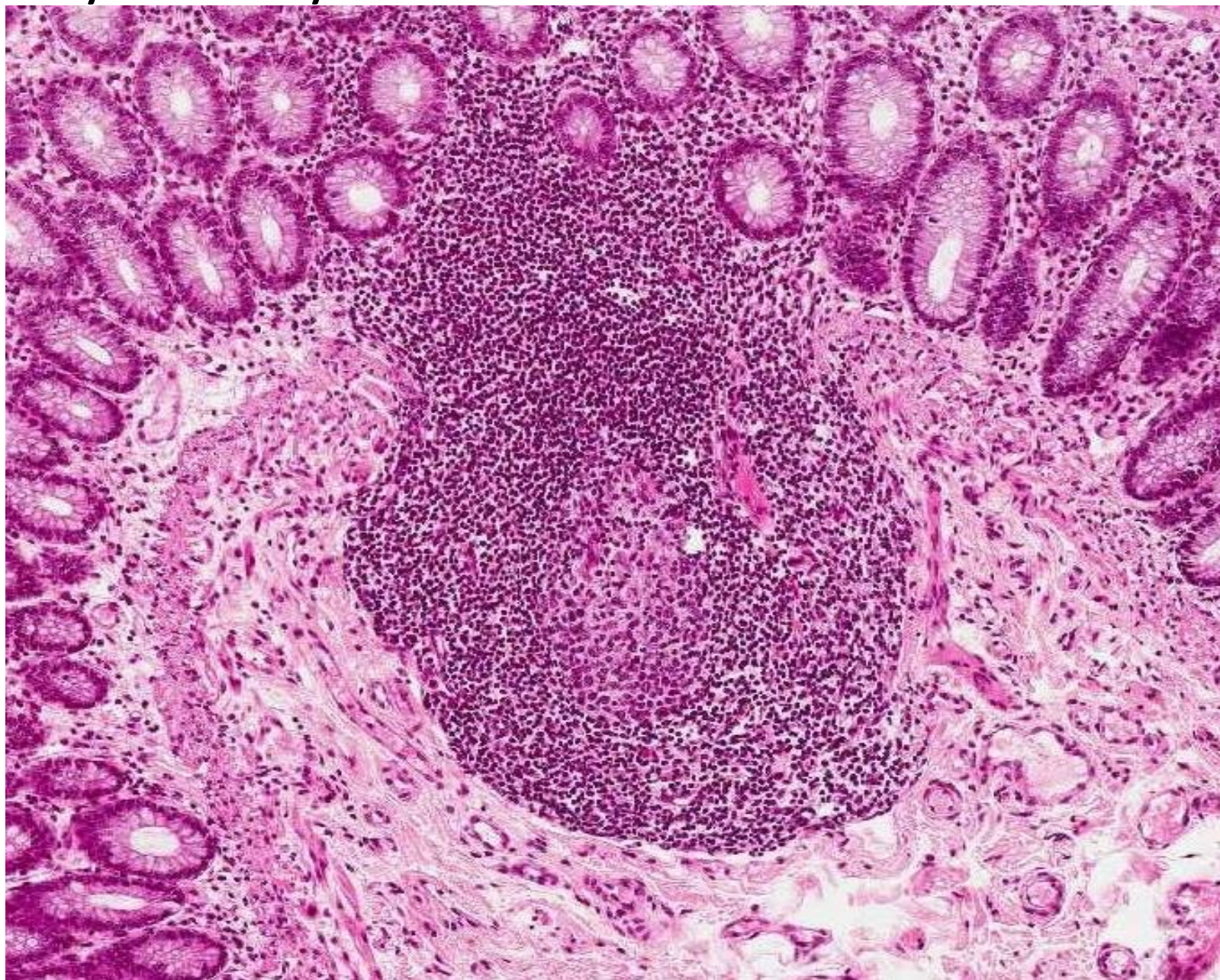

Lymphonodus



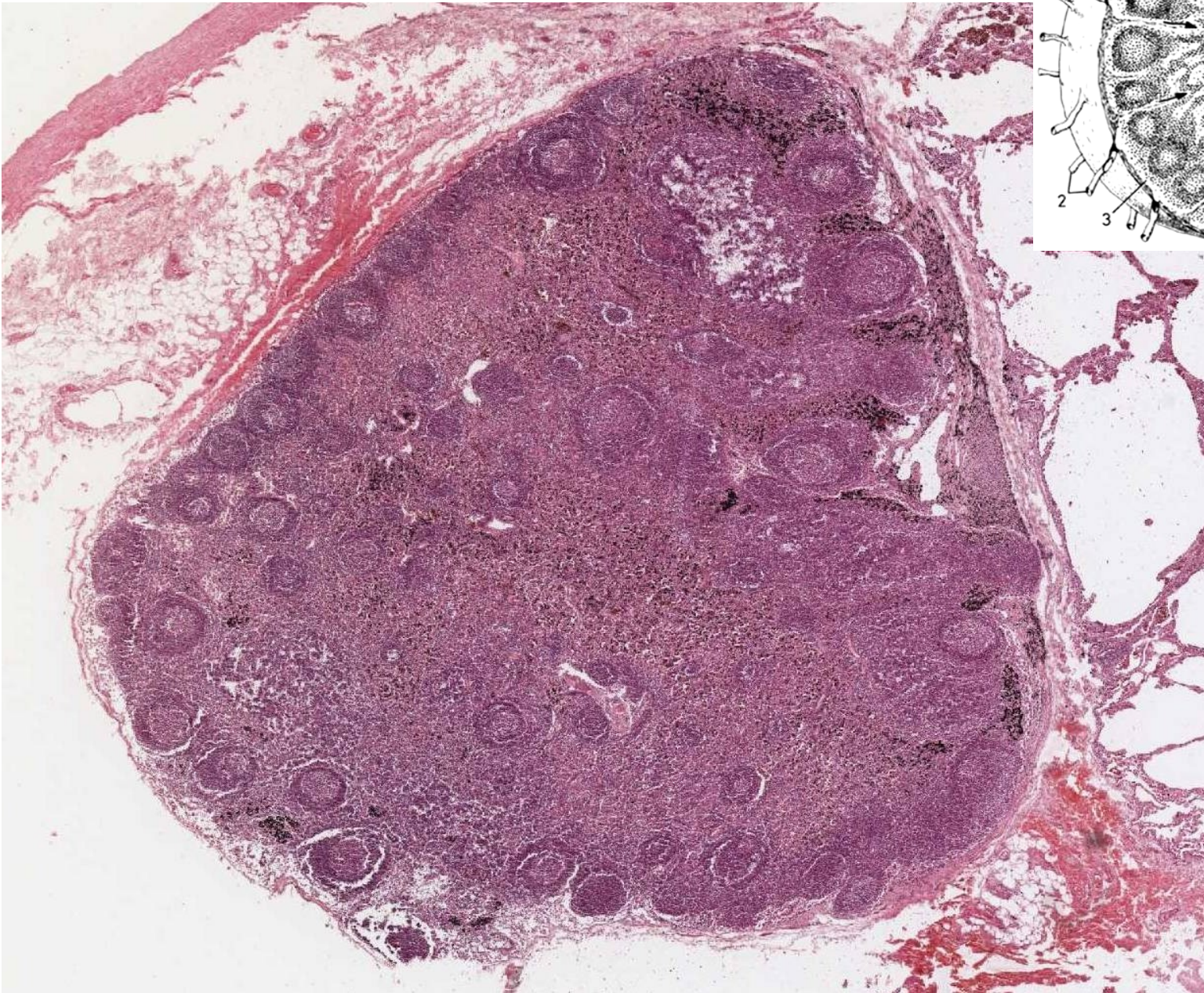

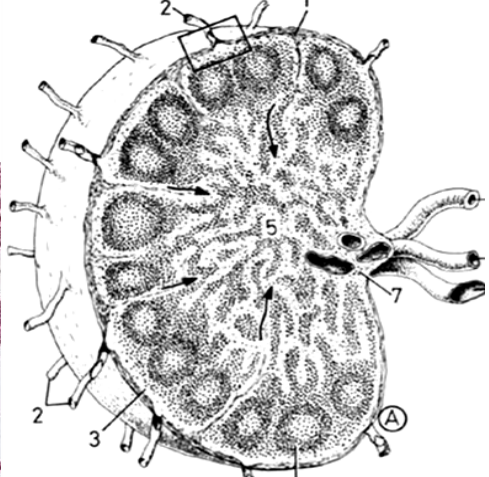

Lymphonodus – pouzdro, subkapsulární sinus, kůra



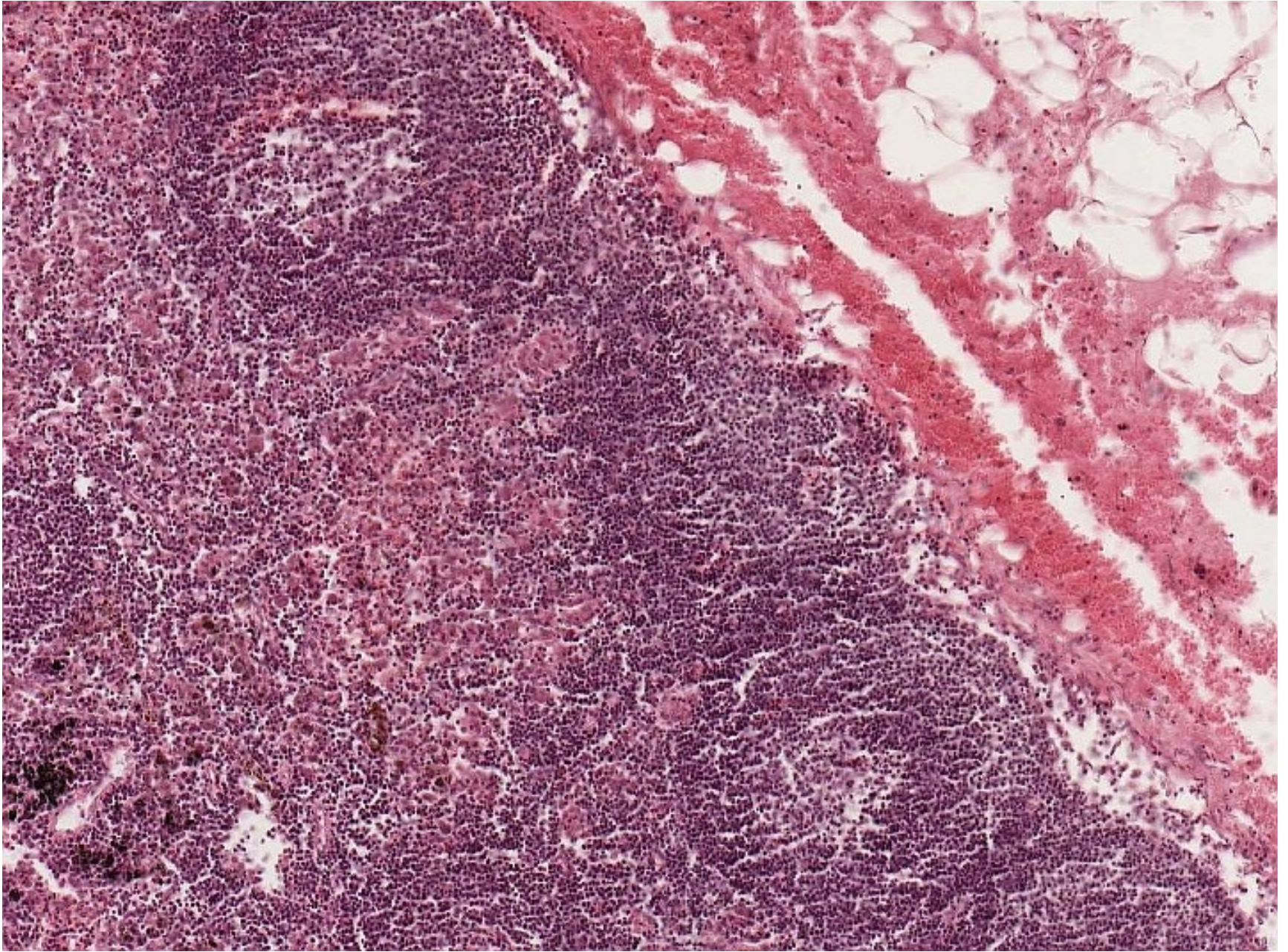

Lymphonodus – pouzdro, subkapsulární sinus, kůra



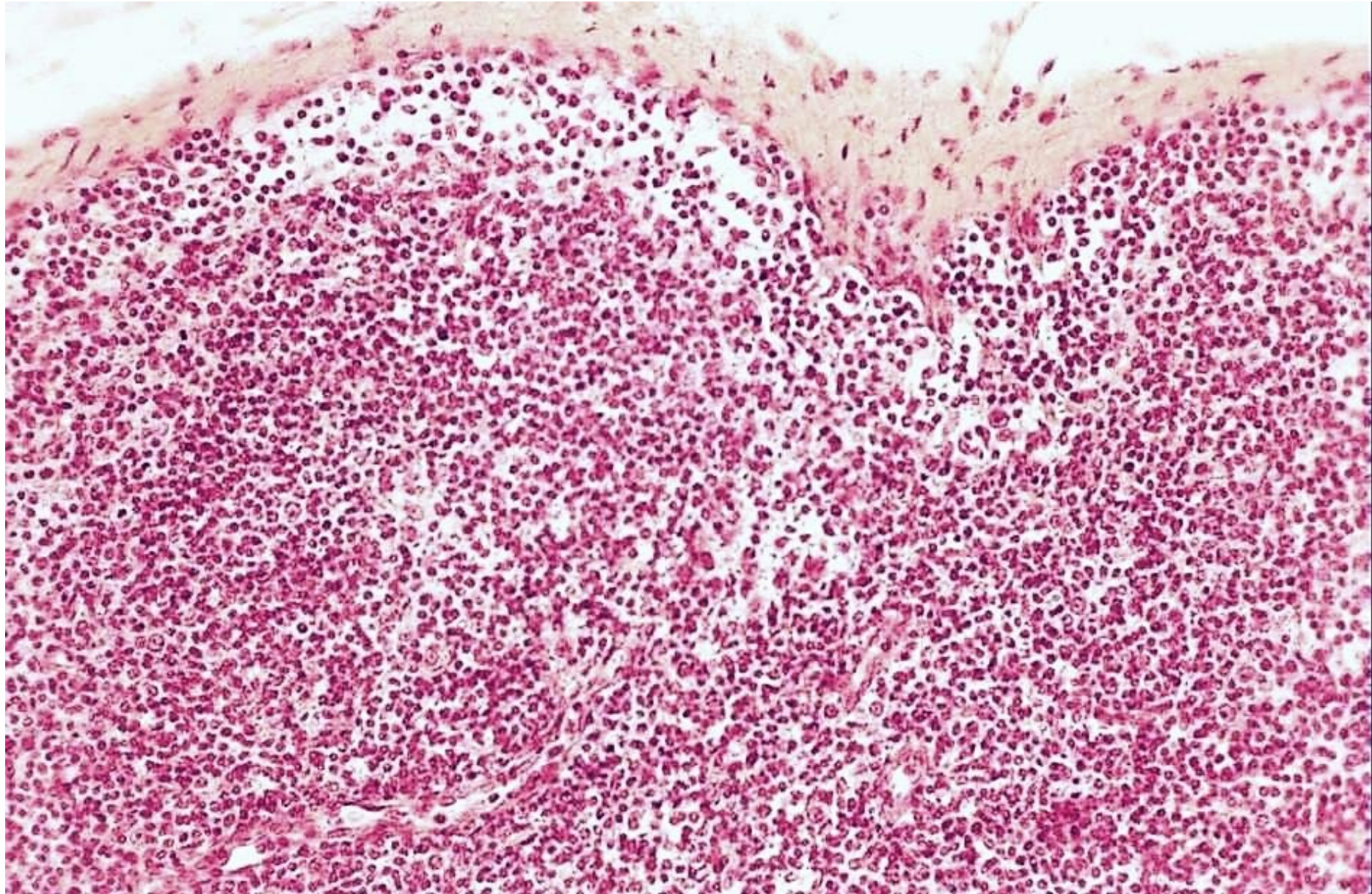

Lymphonodus – kůra, dřeň



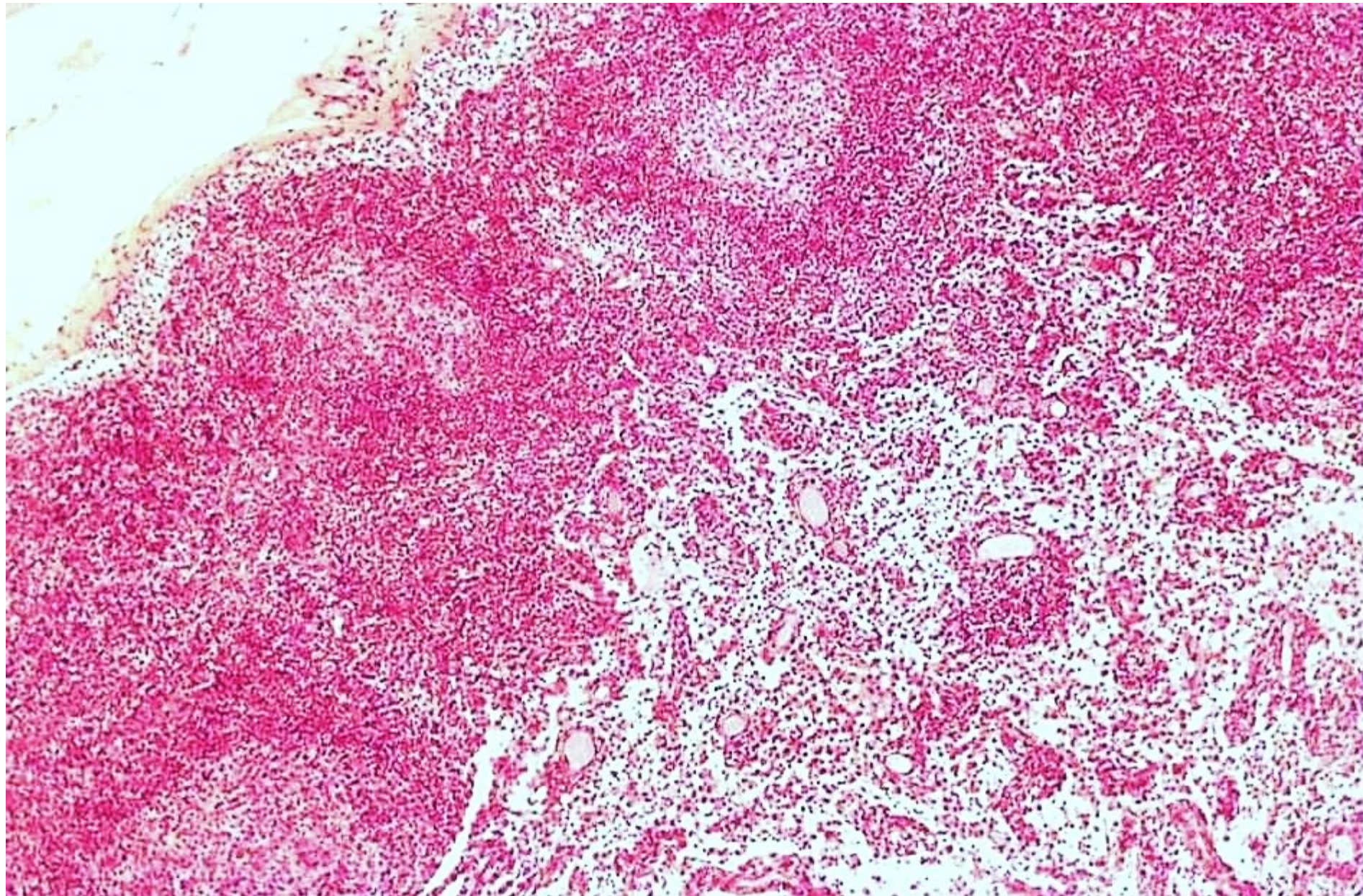

Slezina (HE)



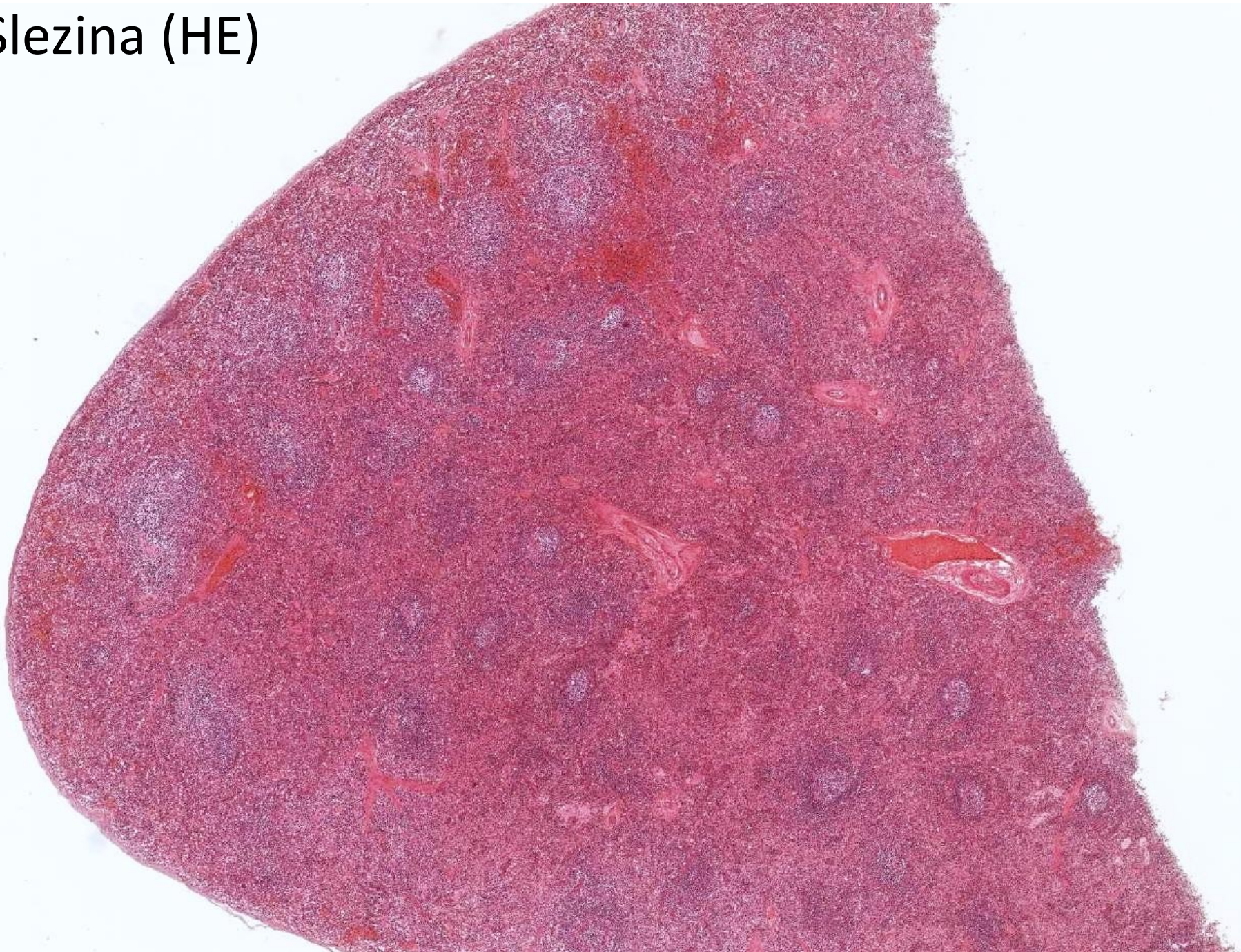

Slezina (HE) – bílá a červená pulpa, trabekuly



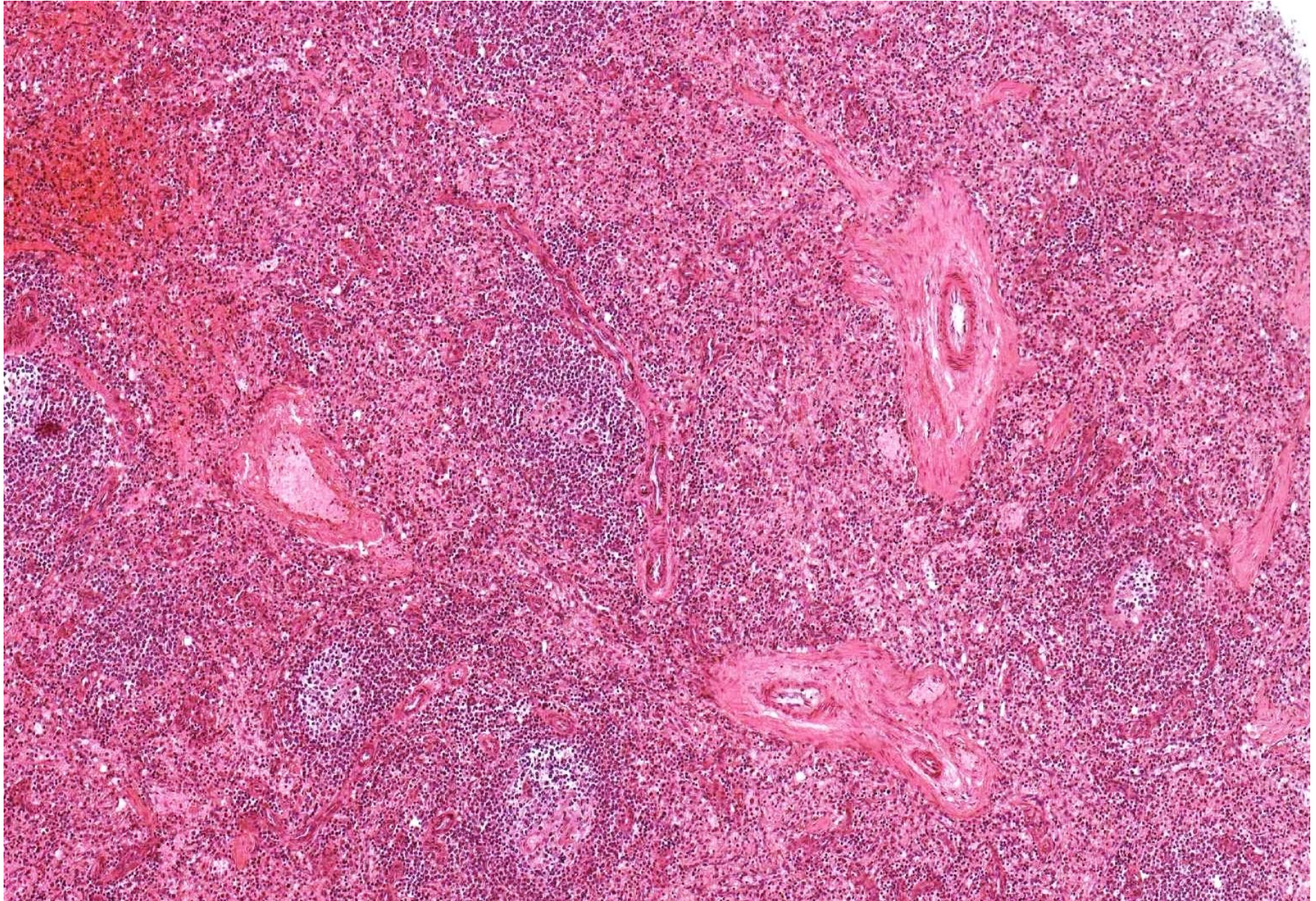

Slezina (HE) – bílá a červená pulpa, a. centralis



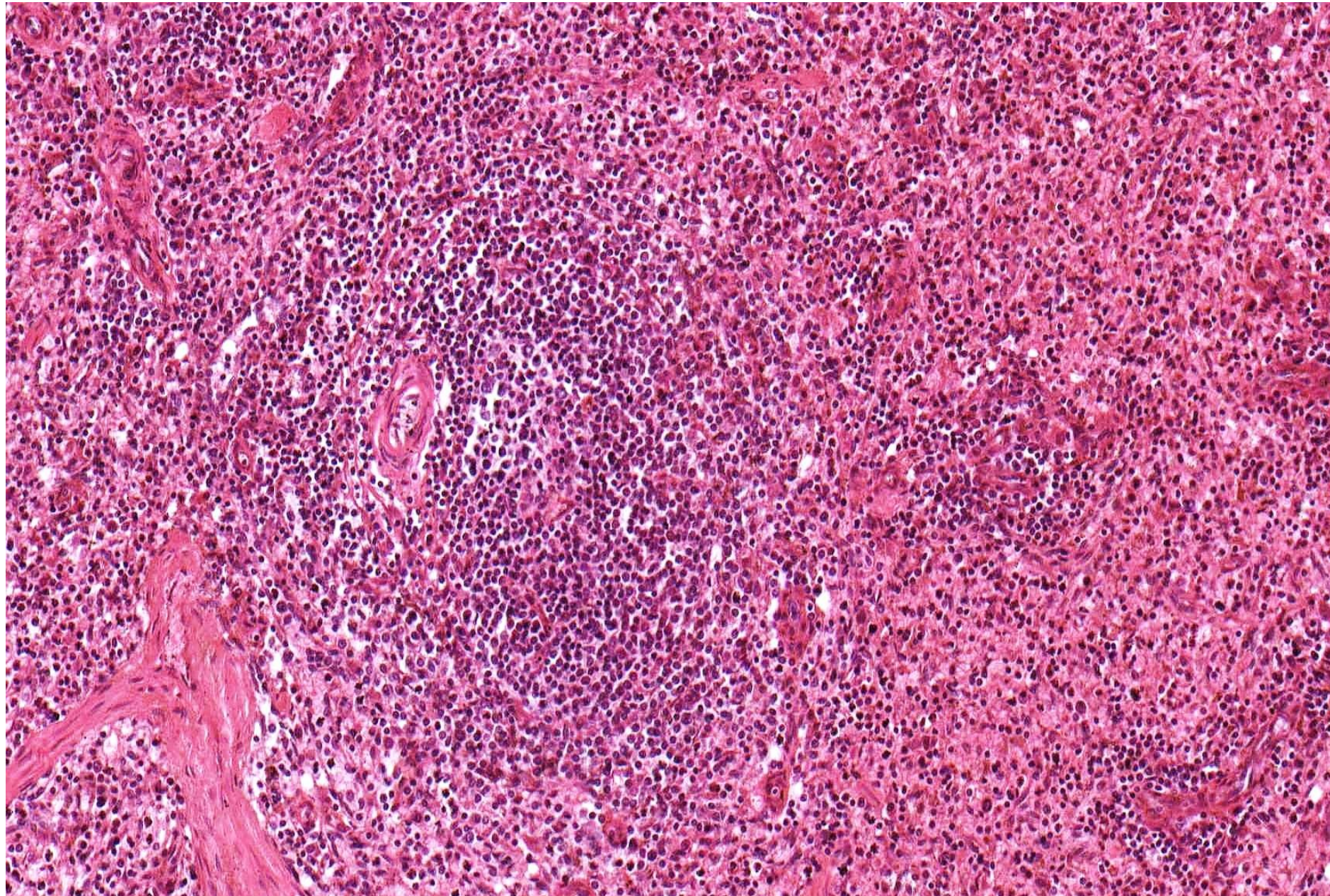

Slezina - impregnace

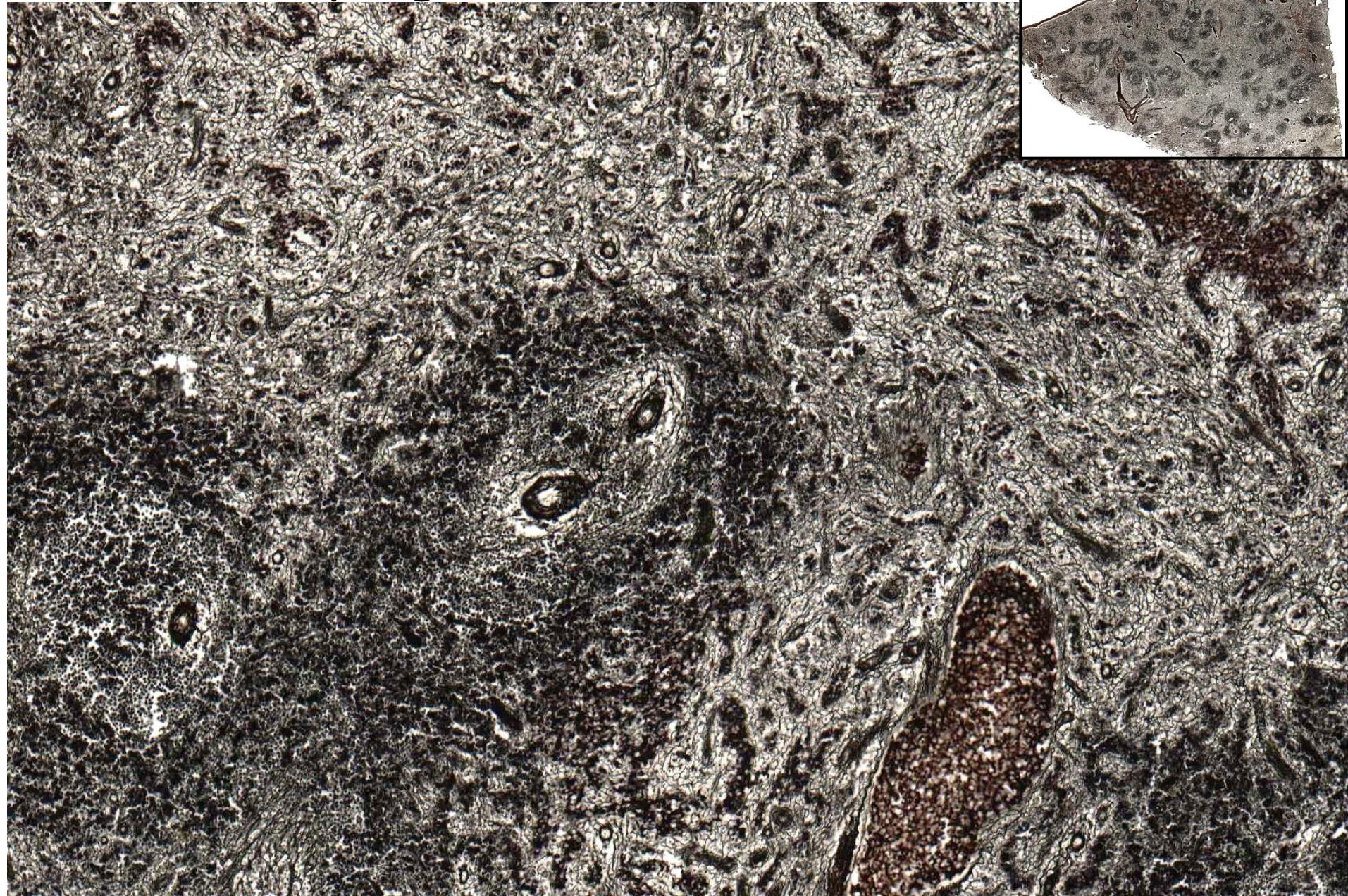

Slezina, červená pulpa - impregnace

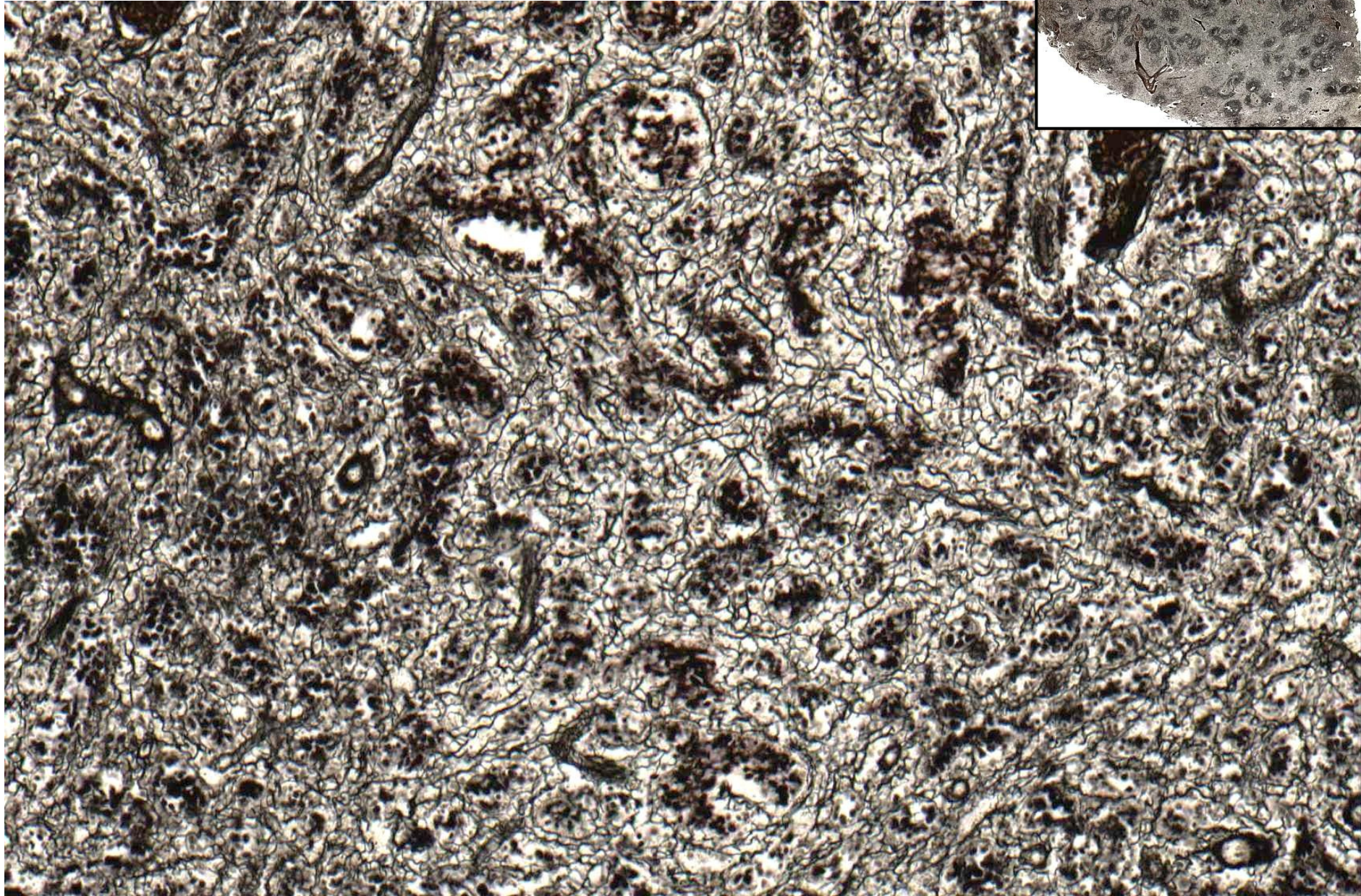

Thymus mladý (HE)

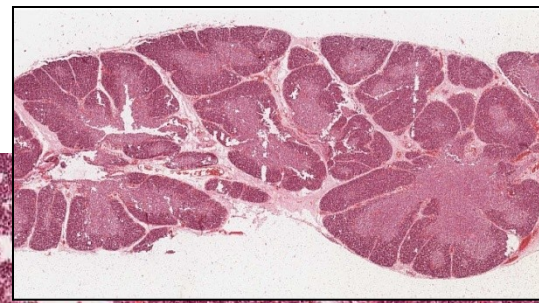

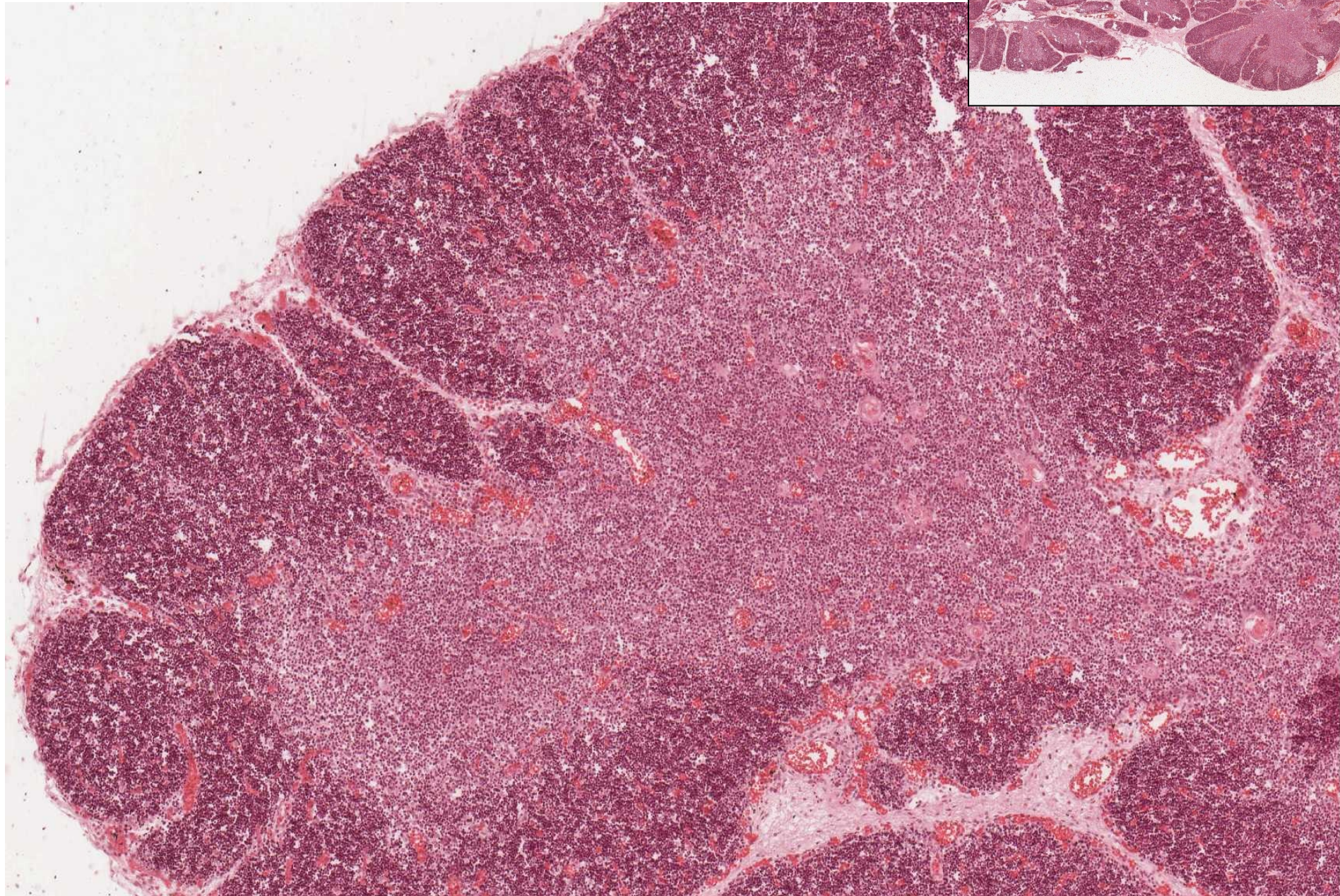

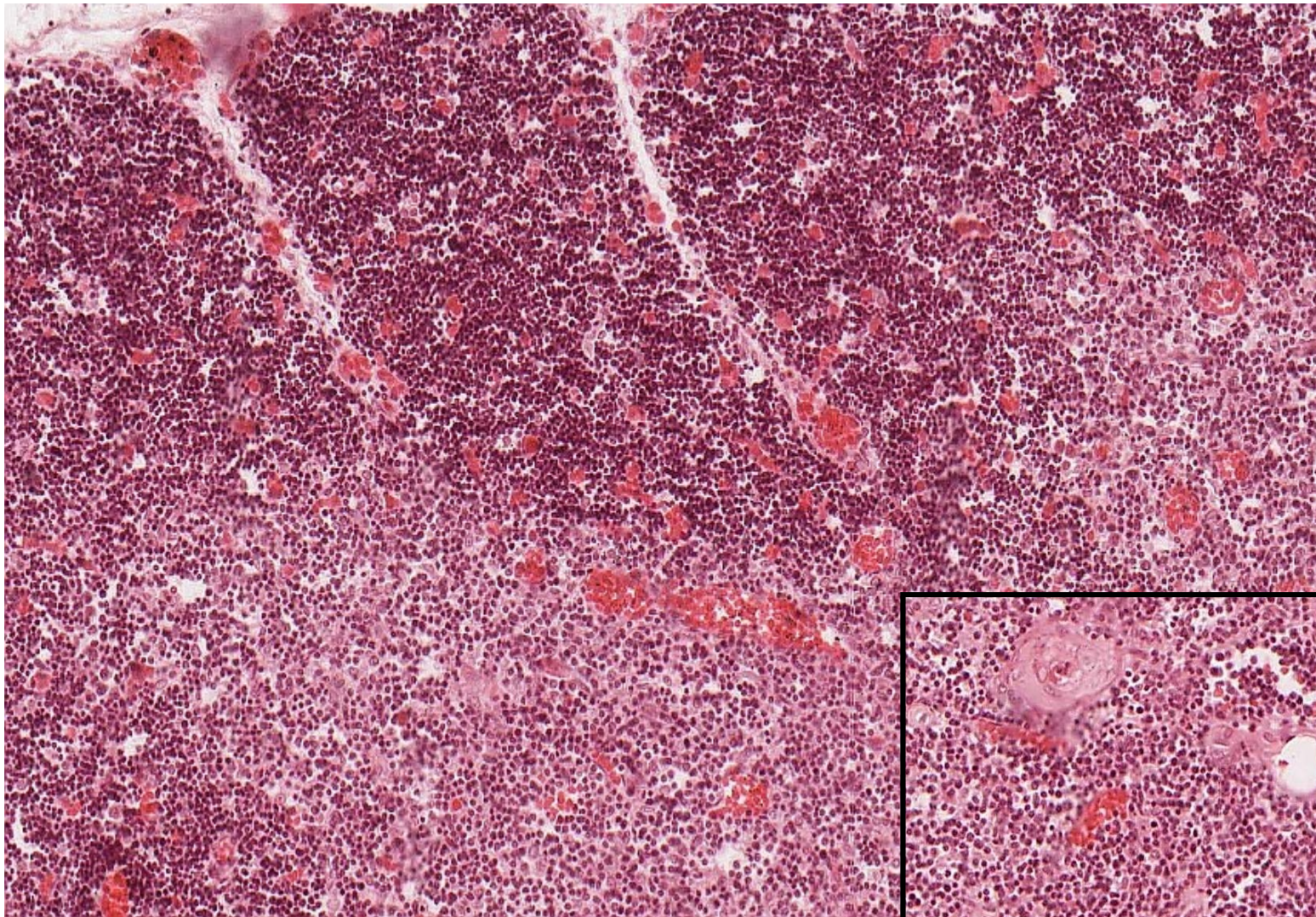

Thymus mladý – kůra a dřeň
Hassalova tělíška



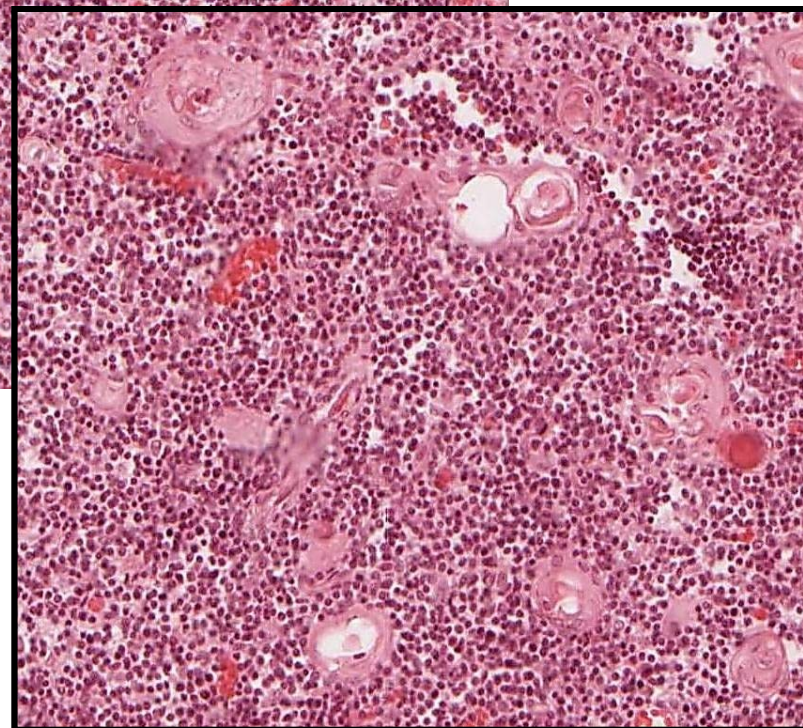

Thymus v involuci (HE)



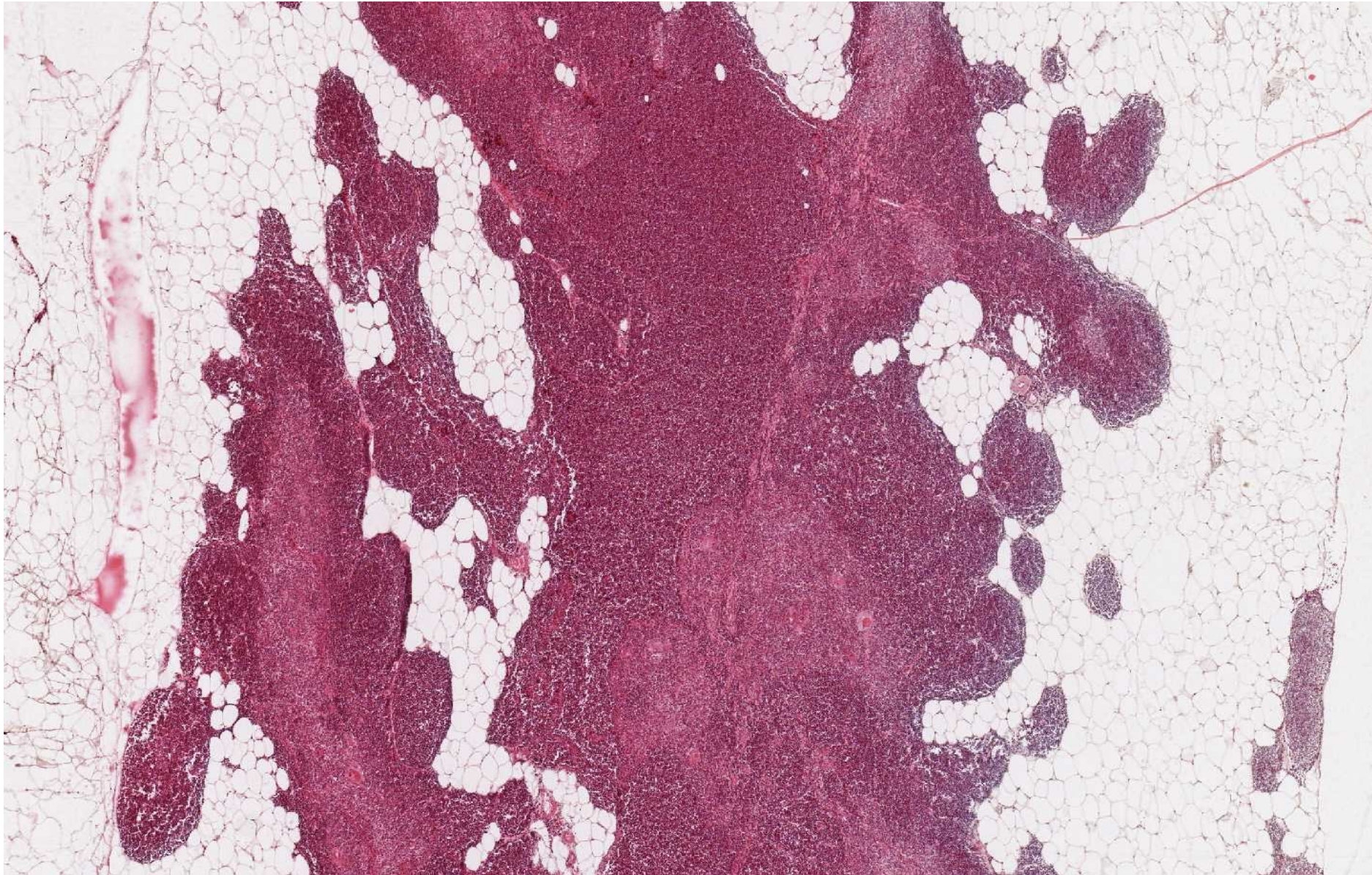

Tonsilla lingualis (HE)



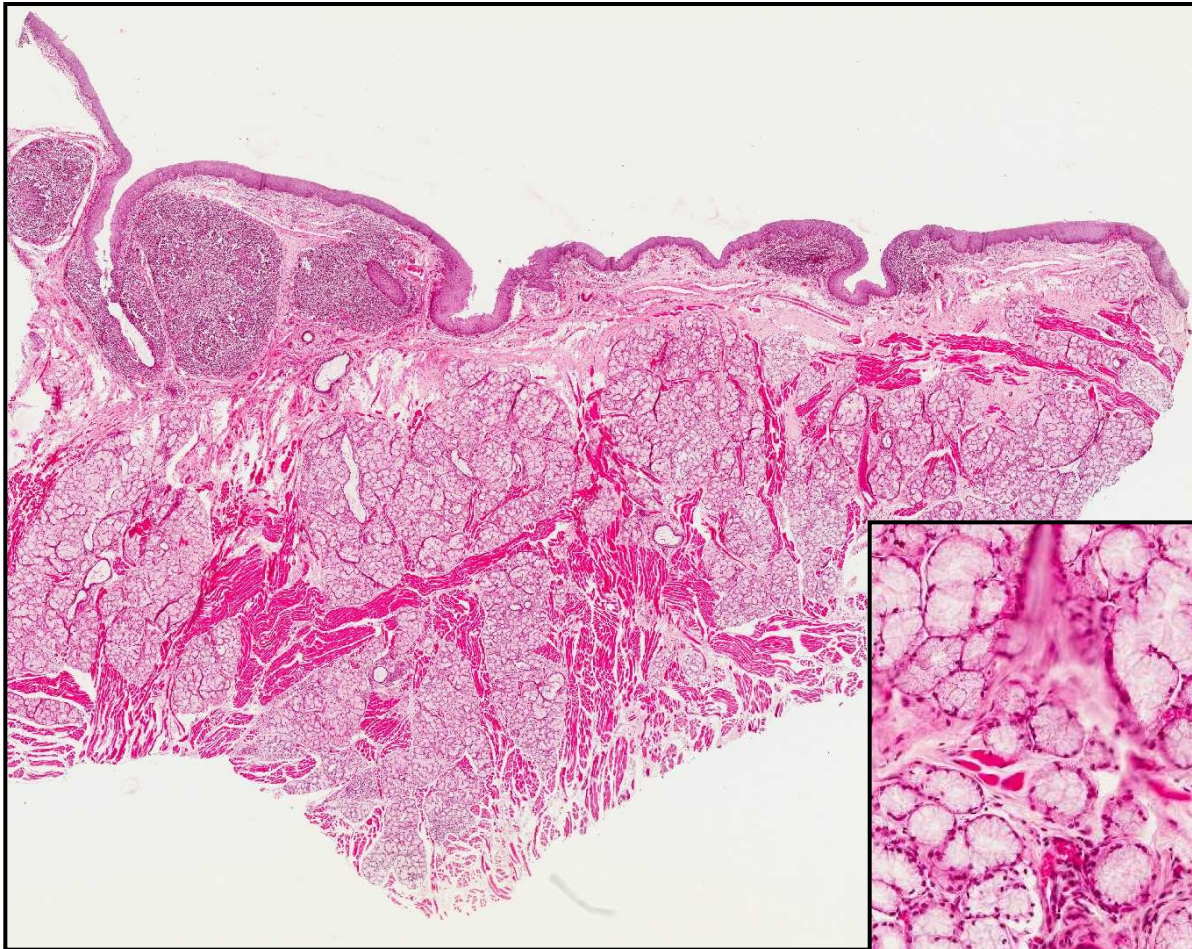

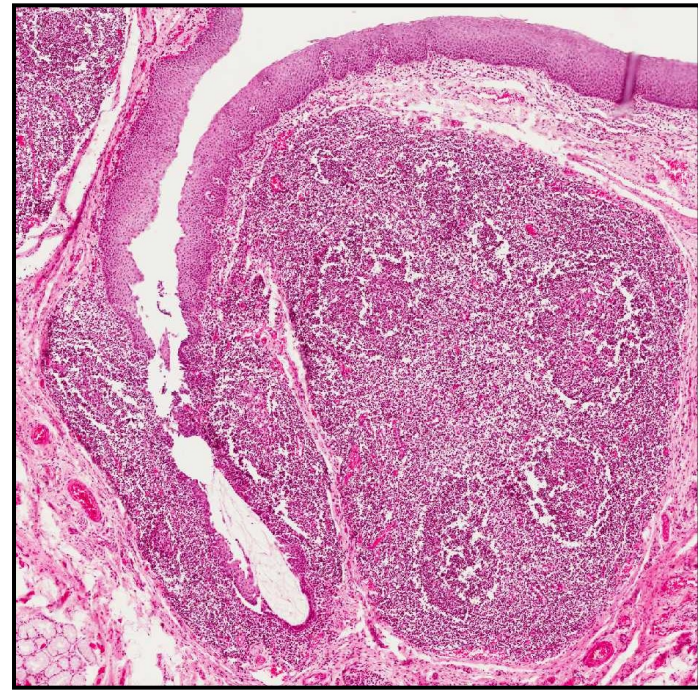

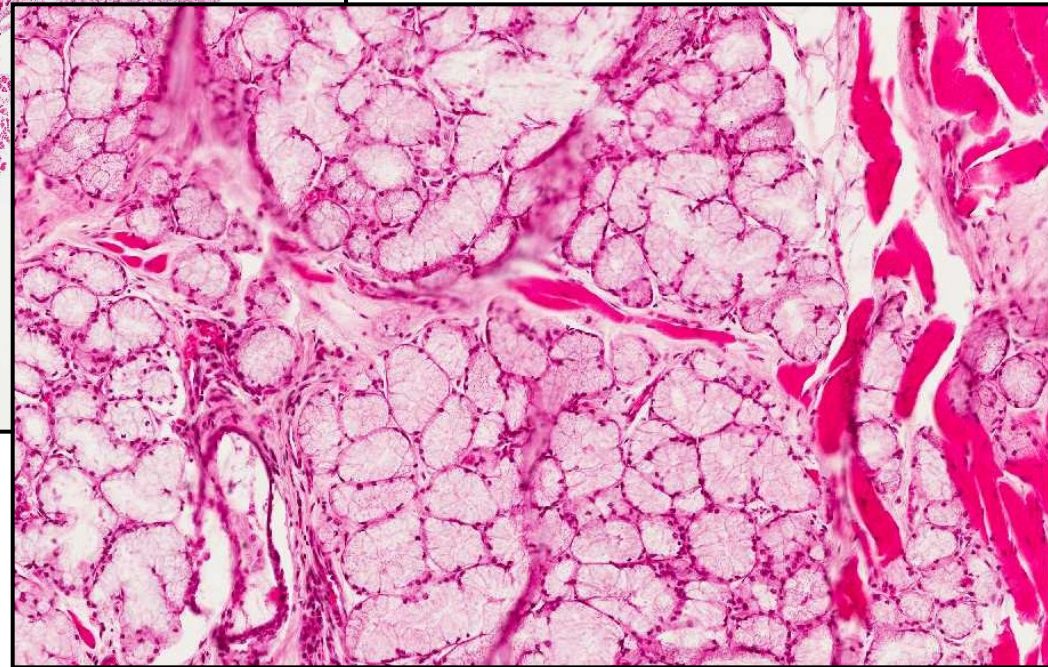

Tonsilla palatina (HE)





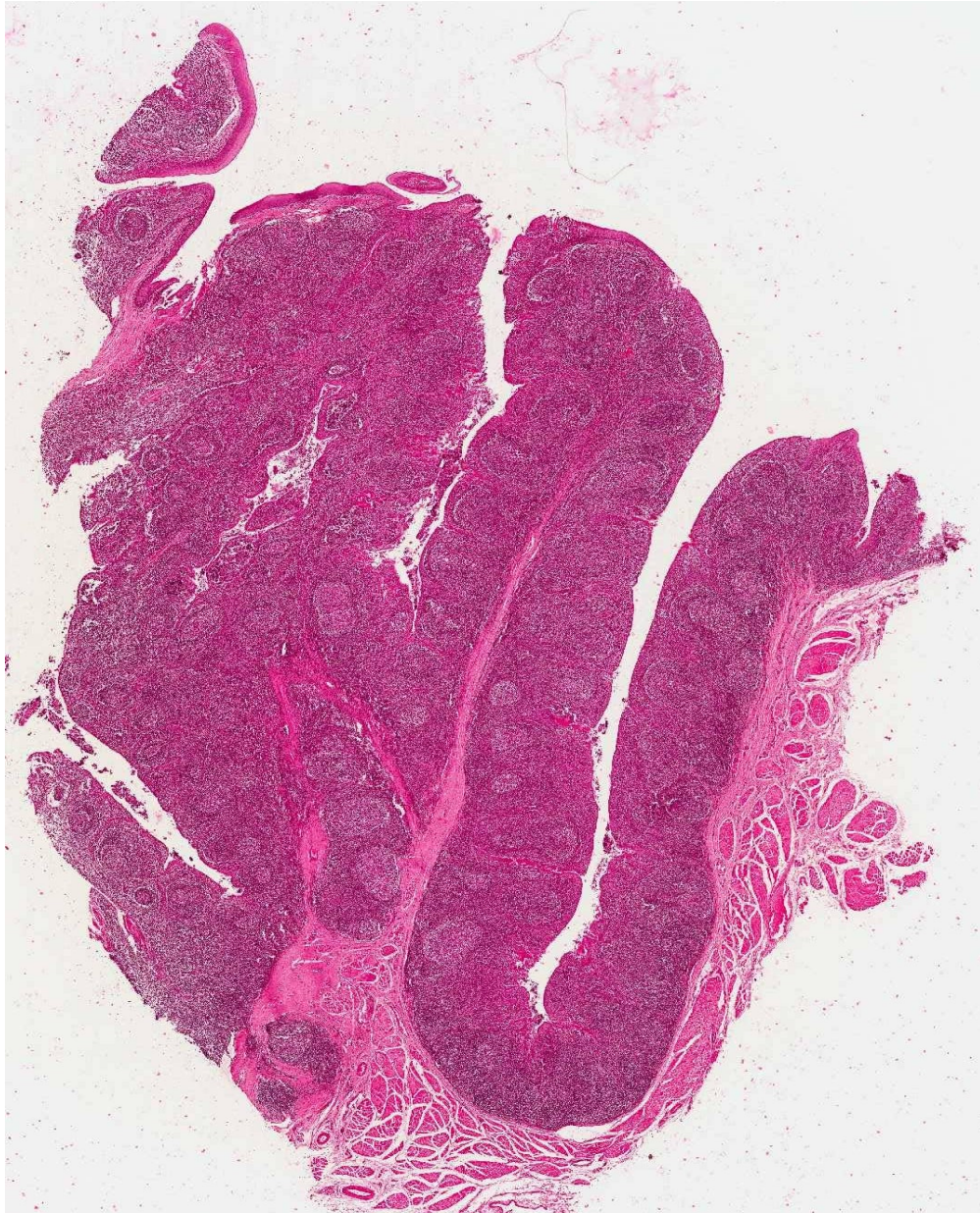

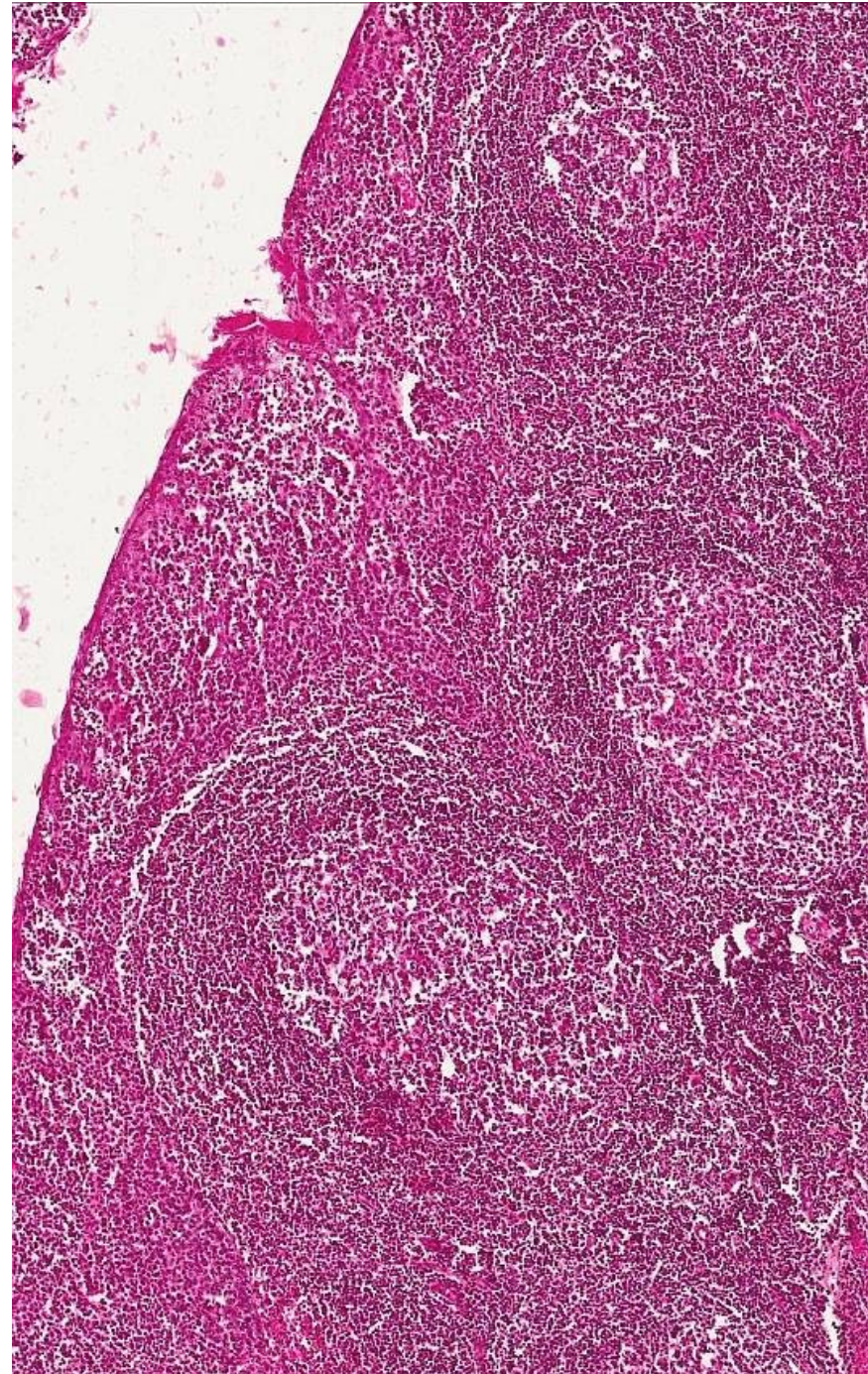

LYMFATICKÝ SYSTÉM

Preparáty

66. Lymphonodus (HE)

67. Lien (HE)

68. Lien (impregnace)

57. Thymus mladý (HE)

58. Thymus v involuci (HE)

4. Tonsilla lingualis (HE)

6. Tonsilla palatina (HE)