

# Male reproductive system

Aleš Hampl

November 2020

# Key components & Gross anatomy

**Paired gonads (glands) = testes**

<b>Genital ducts</b>	<b>Intratesticular</b> <ul style="list-style-type: none"> <li>• Tubuli recti</li> <li>• Rete testis</li> <li>• Ductuli efferentes</li> </ul>
	<b>Extratesticular</b> <ul style="list-style-type: none"> <li>• Epididymis</li> <li>• Ductus (vas) deferens</li> <li>• Ejaculatory duct</li> <li>• Urethra</li> </ul>

## Associated glands

- Seminal vesicles (paired)
- Prostate
- Bulbourethral glands (paired)

## External genital organs

- Scrotum
- Penis



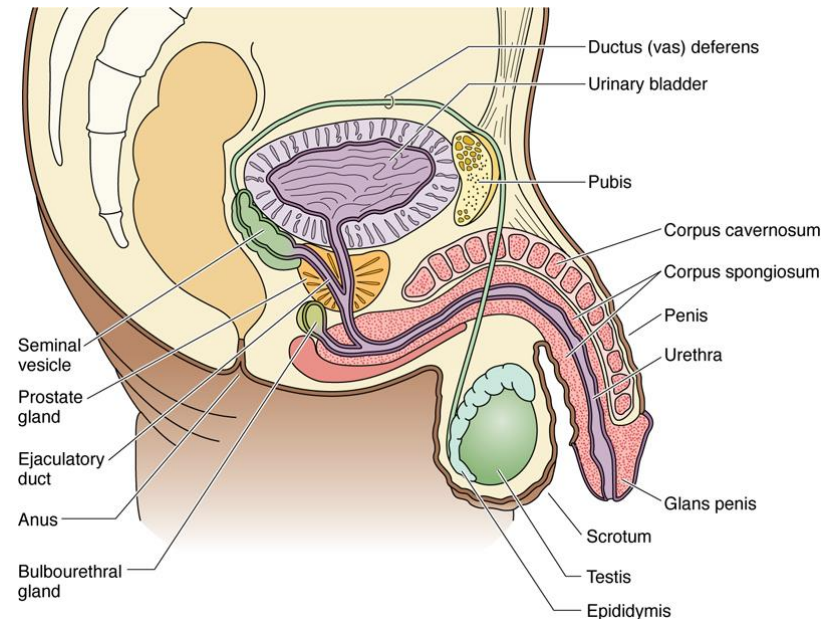

# Testis - 1

Length: 4 cm  
Width: 2-3 cm  
Thickness: 3 cm



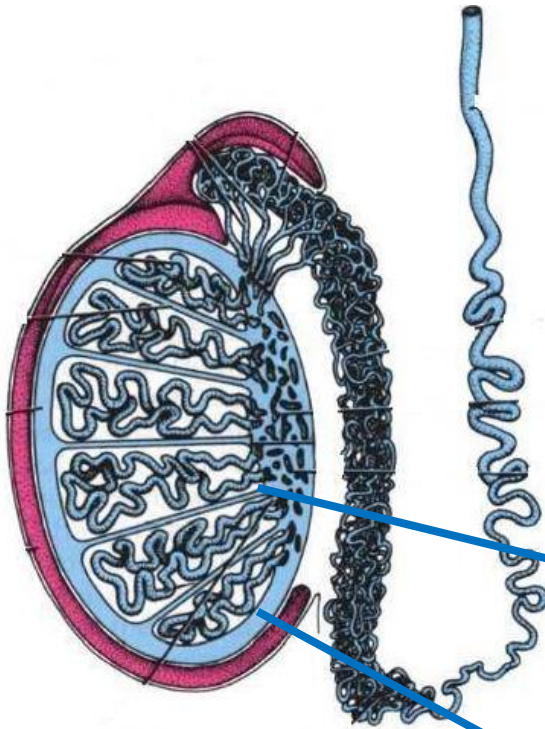

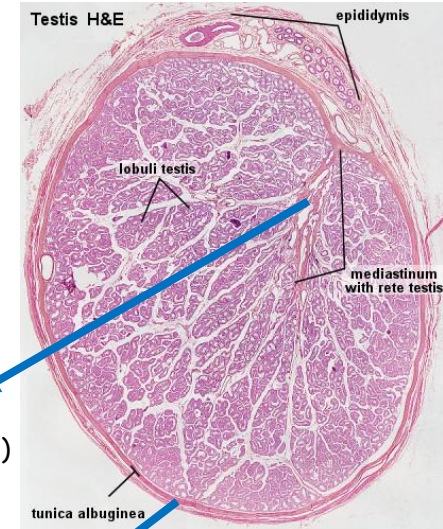

## Mediastinum + Septa

- divide testis into **lobuli** (250-300)

## Tunica albuginea - capsule

- dense connective collagenous tissue

## Tunica vasculosa

- inside of T. albuginea + adjacent to septa

## Tunica vaginalis (epiorchium + periorchium)

- serous, originates from peritoneum

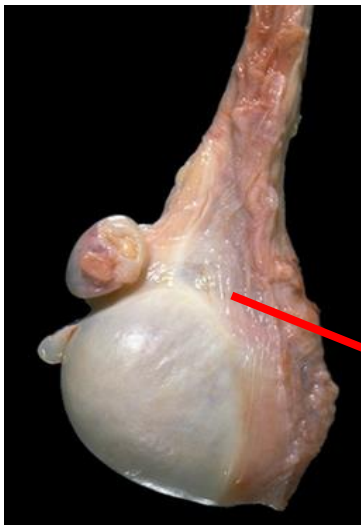

# Testis - 2

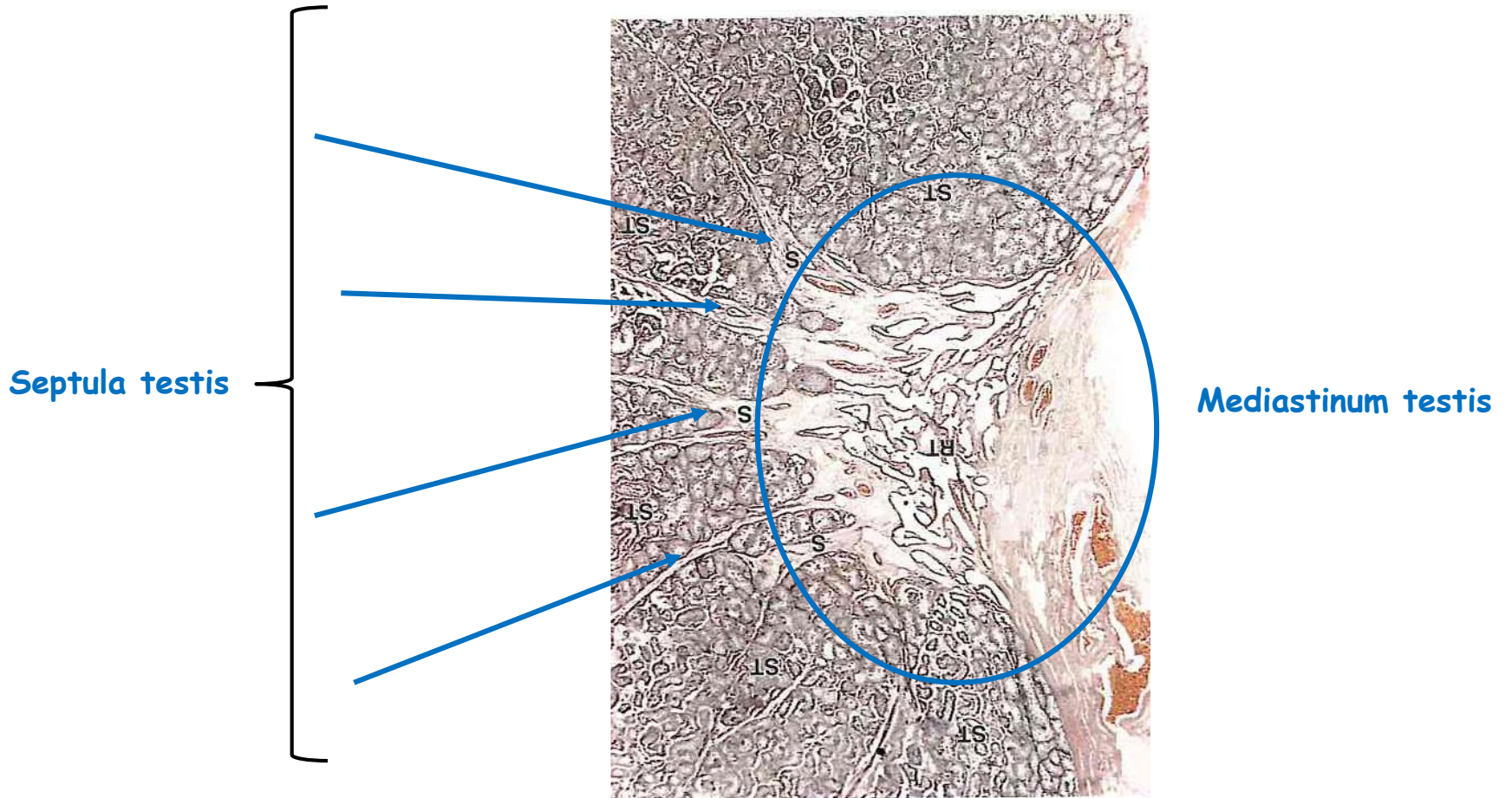

# Testis - 3

Septulum testis



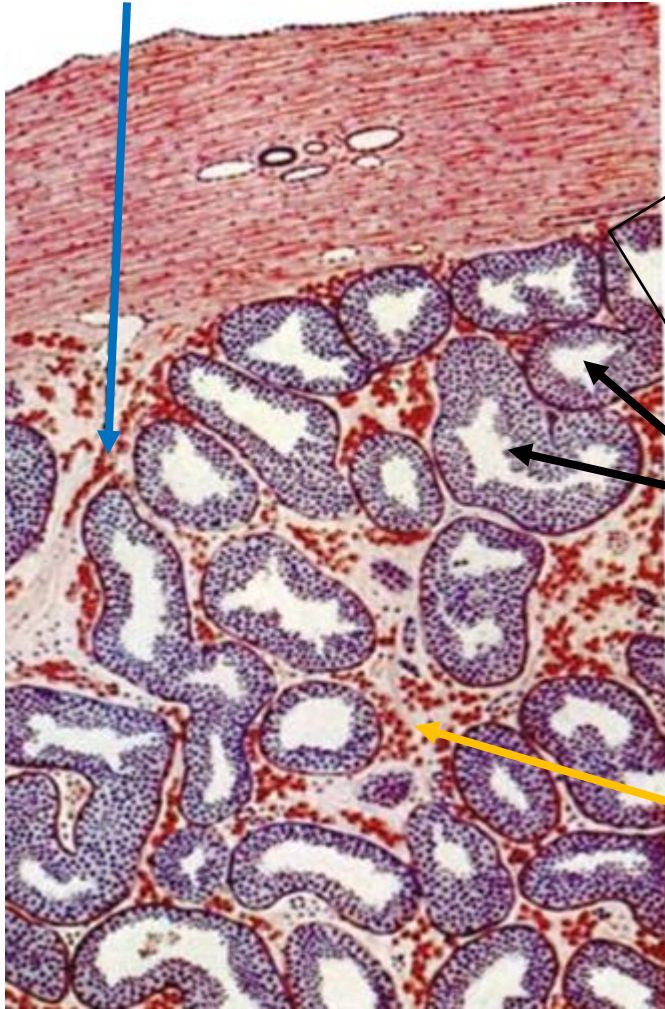

Tunica albuginea



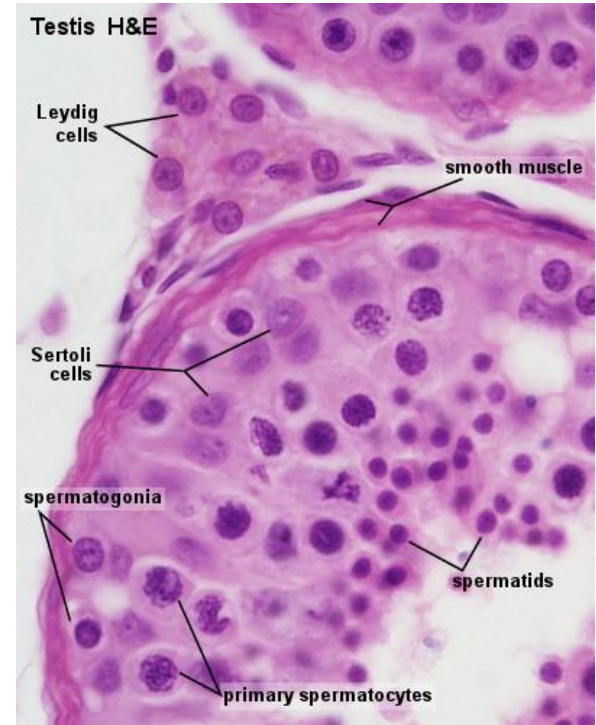

Testis H&E

Leydig cells

smooth muscle

Sertoli cells

spermatogonia

spermatids

primary spermatocytes

## Seminiferous tubules

- 1 to 4 in one lobule
- 1 tubule - 30 to 70 cm in length
- total number about 1000
- total length about 500 m

## Interstitial tissue

- derived from T. vasculosa
- contains dispersed Leydig cells (brown)

# Testis - 4 - continuation of seminiferous tubuli



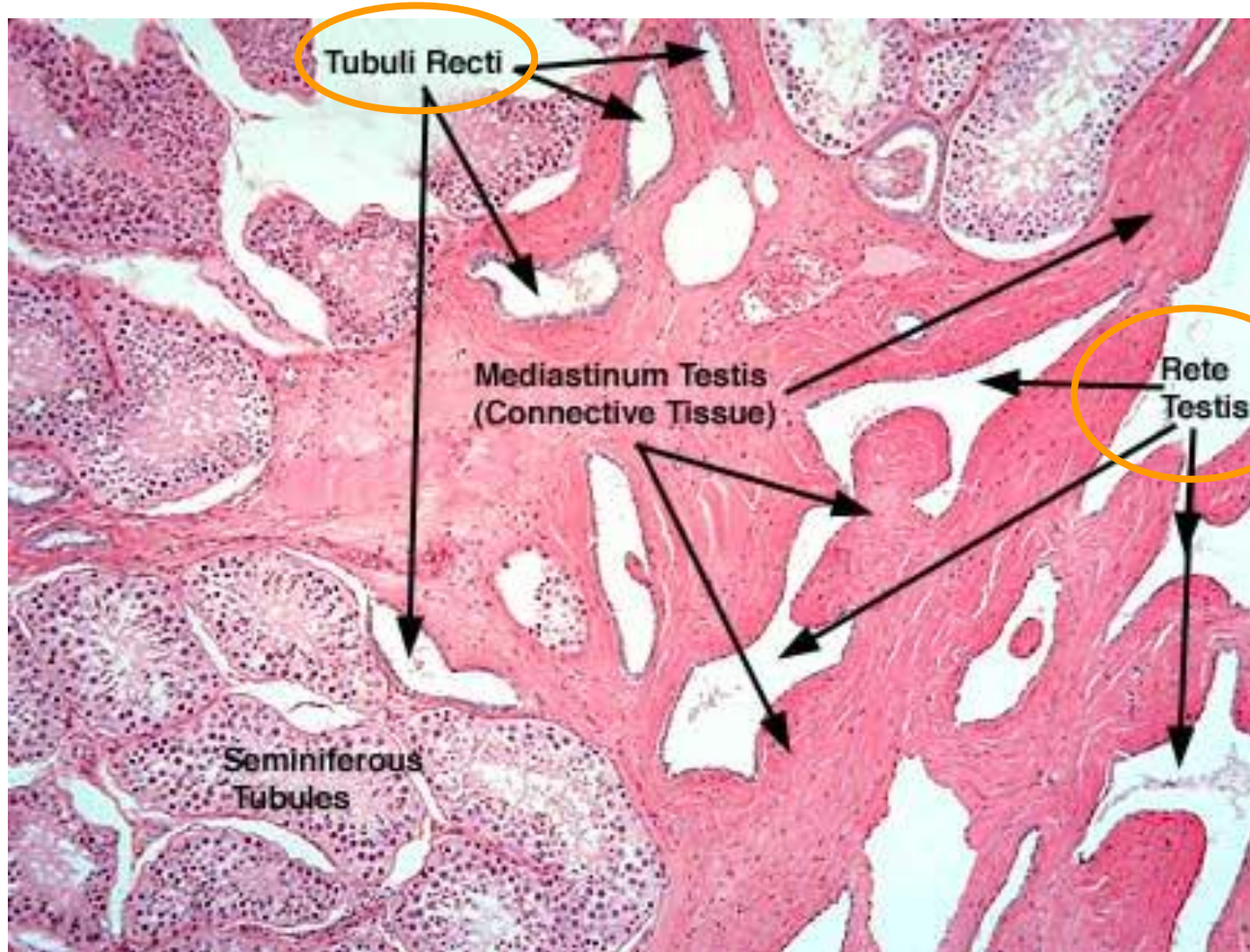

# Testis - 5



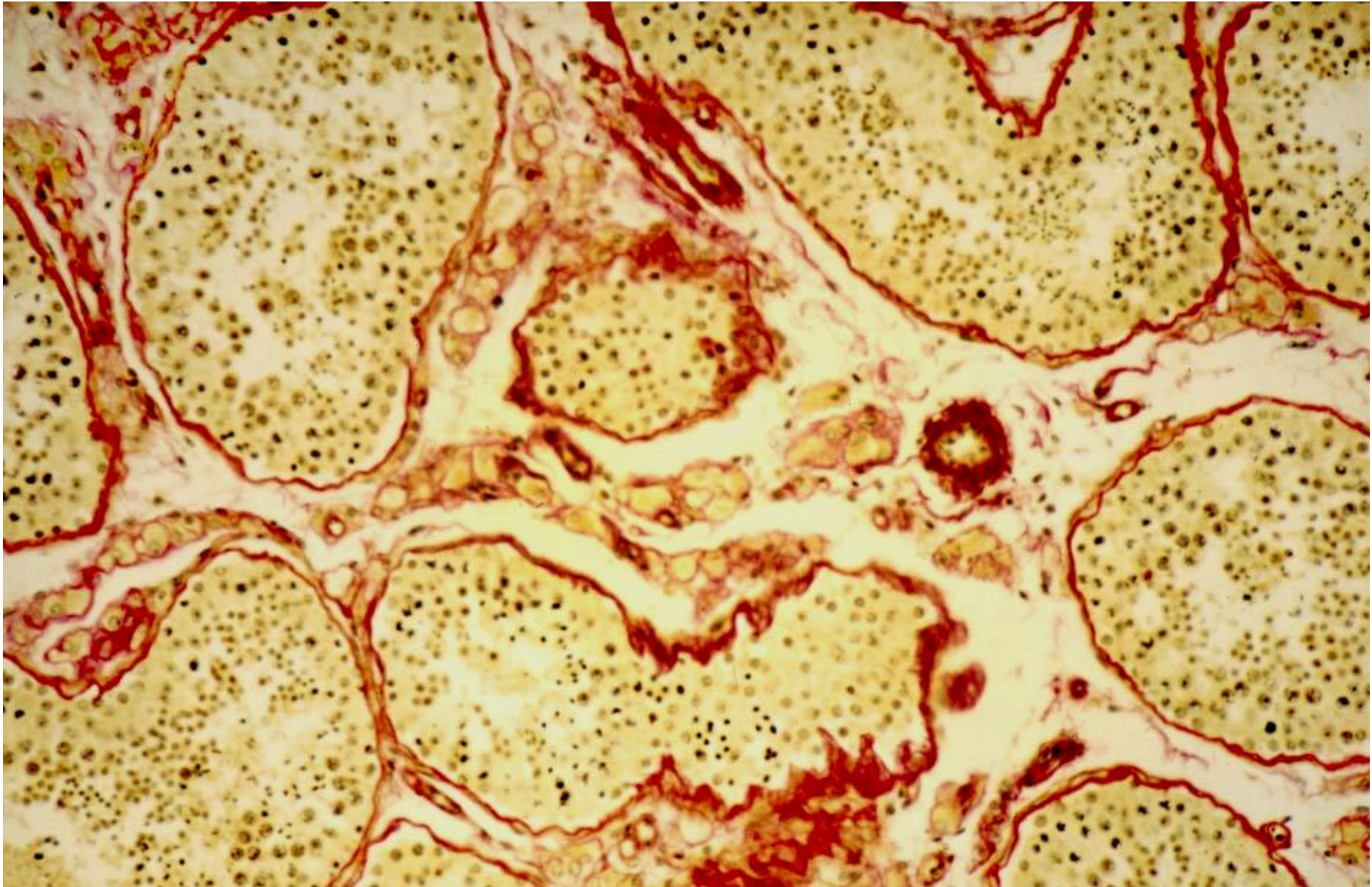

# Testis - 6 - interstitium - Leydig cells

## Interstitium

- loose connective tissue
- fenestrated capillaries + lymphatics + nerves
- mast cells + macrophages + **Leydig cells**

Myofibroblasts

Capillaries



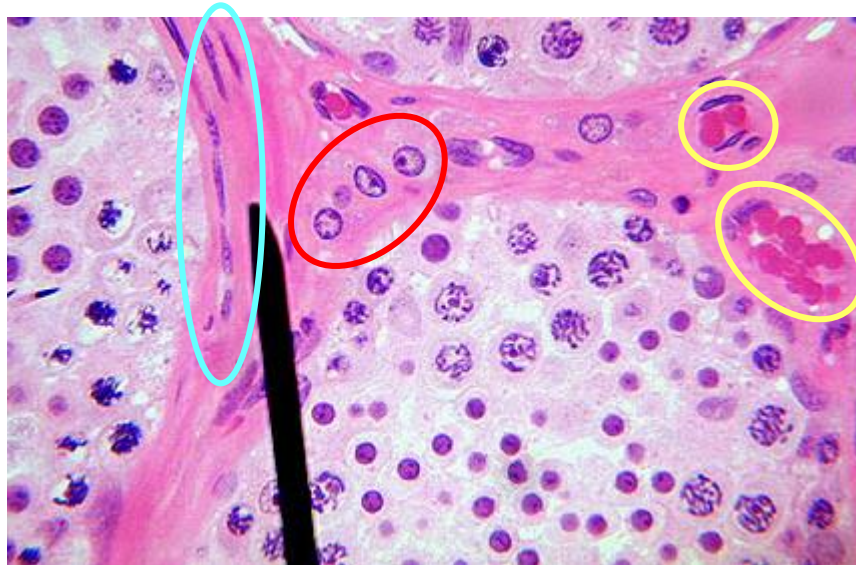

Leydig cells

- round shaped
- large centrally located nuclei
- eosinophilic cytoplasm
- lipid droplets
- **testosterone** synthesis

# Testis - 7 - interstitium - Leydig cells

Mitochondria  
+  
Smooth ER

Testosterone

Lipid droplets

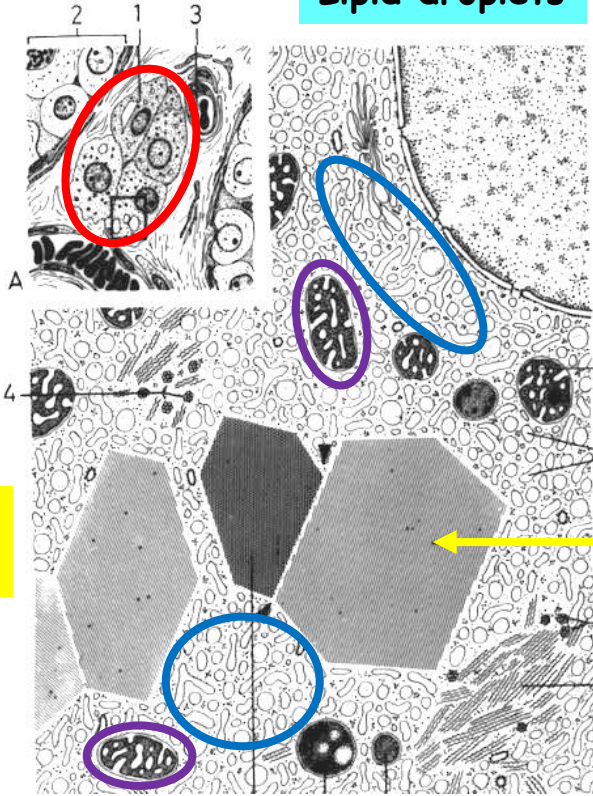

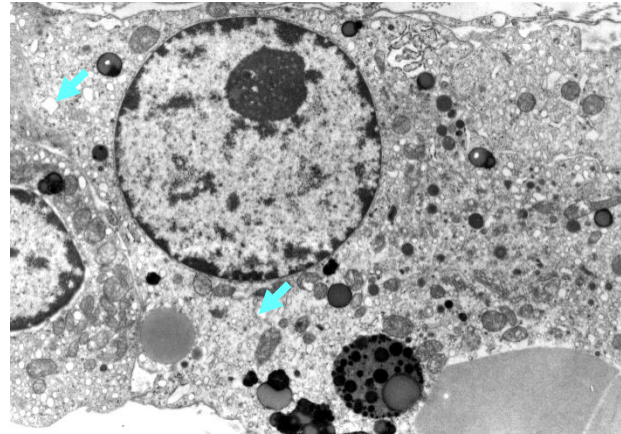

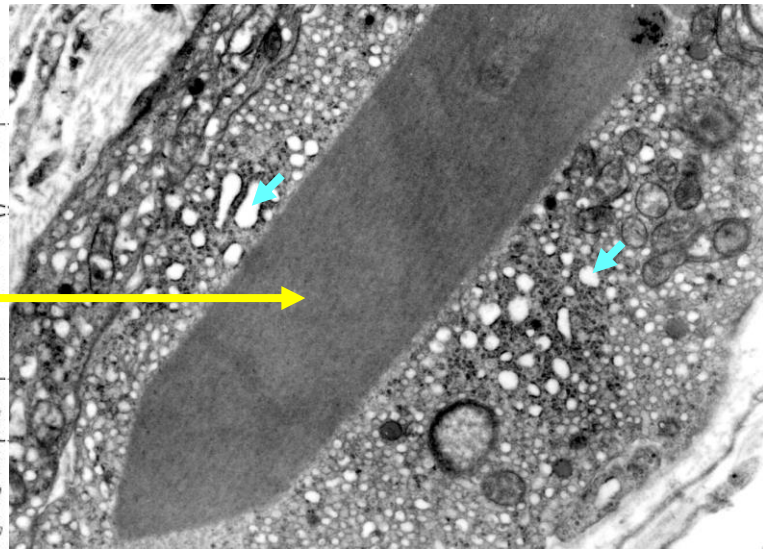

crystals  
of Reinke

# Testis - 8 - Blood supply - Plexus pampiniformis

## Spermatic cord

**Funiculus spermaticus**



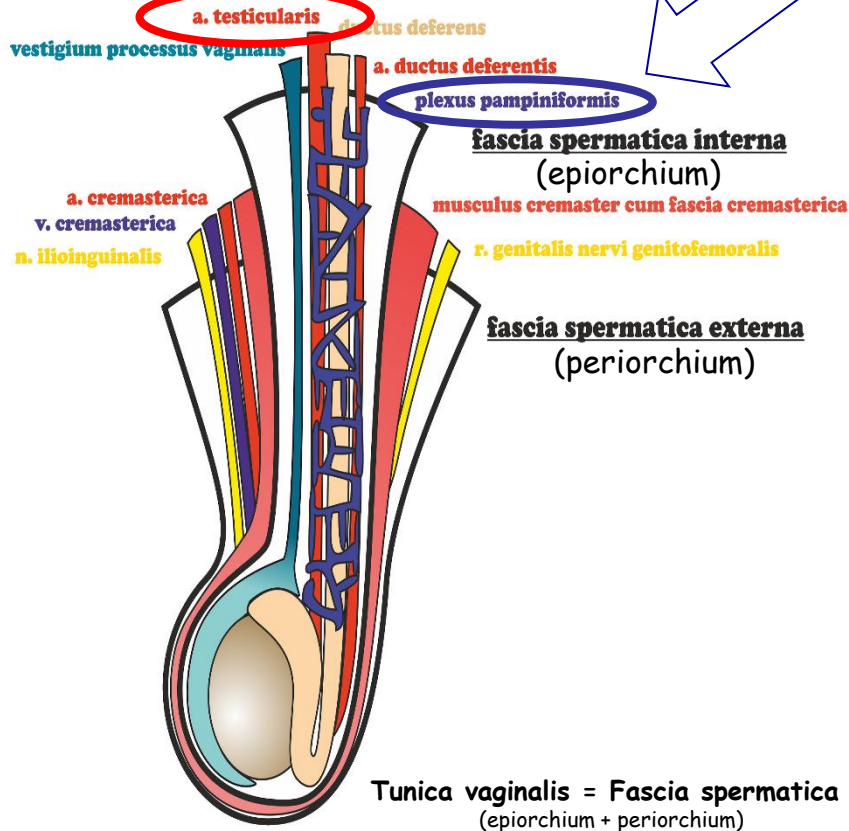

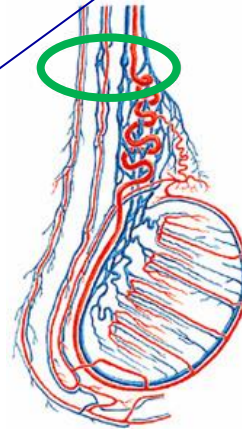

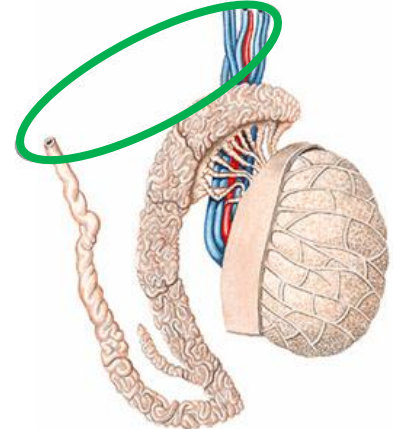

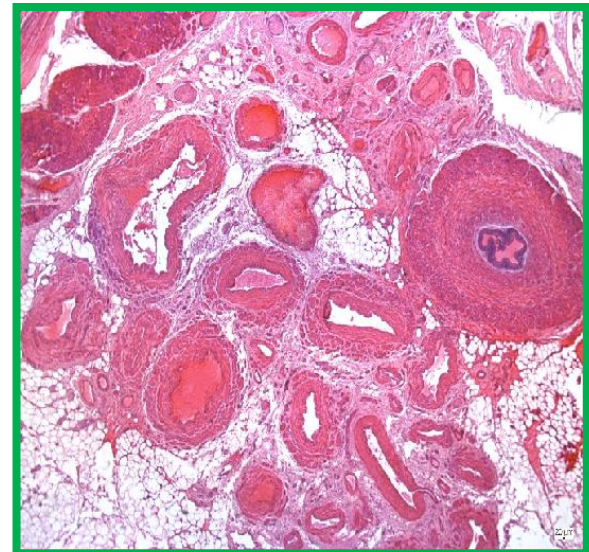

# Testis - 9 - Seminiferous / Germinal epithelium



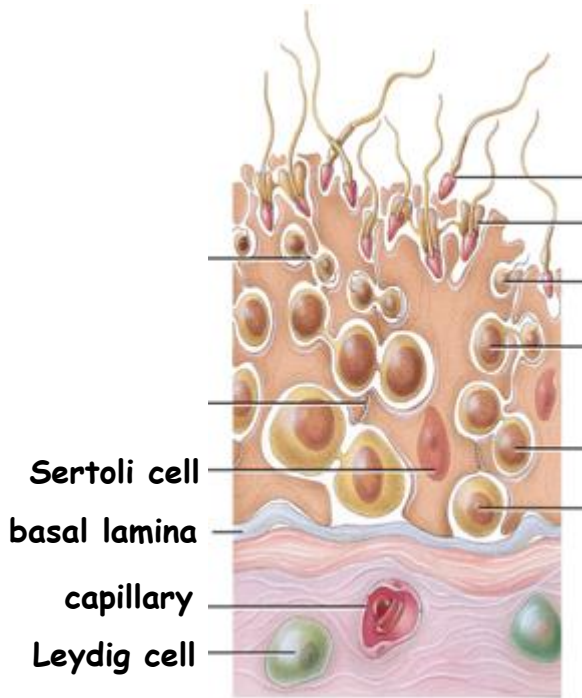

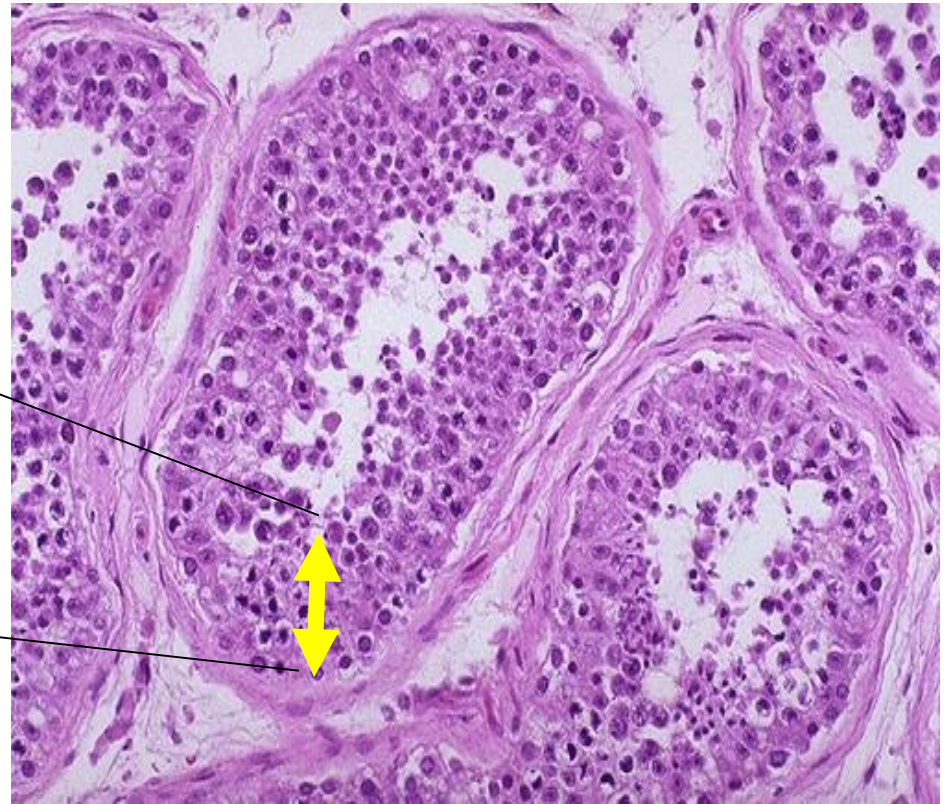

# Testis - 10 - Sertoli cells

## Morphology:

- tall, columnar
- highly folded membranes, undistinguishable boundaries
- hosts 30 to 50 germ cells
- abundant SER, minimal RER
- numerous mitochondria + well developed Golgi
- abundant cytoskeletal elements
- **occluding + gap junctions**

## Function:

- support - physical + nutritional
- blood-testis barrier
- phagocytosis
- secretion of sperm transporting fluid + fructose
- endocrine: **anti-Mullerian hormone** + **inhibin** + **androgen-binding protein**



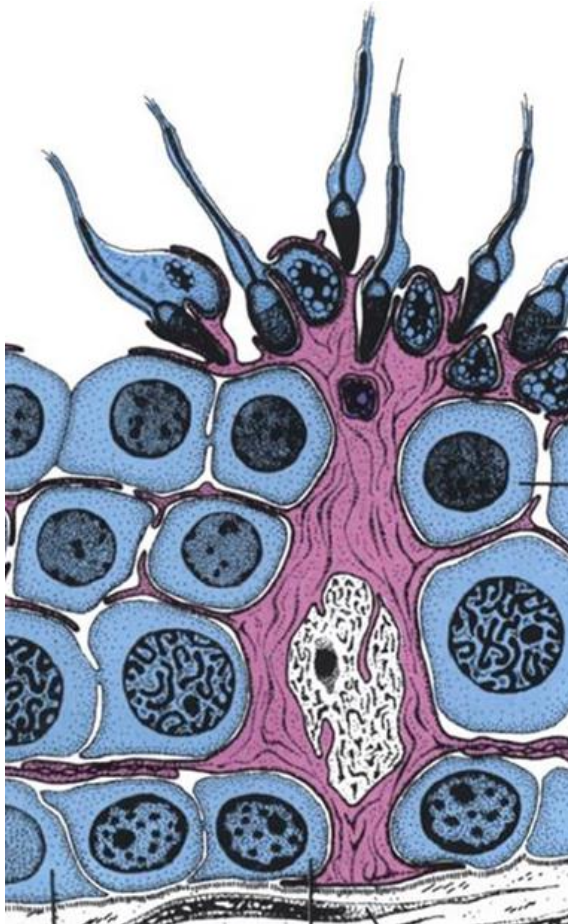

adluminal  
compartment

basal  
compartment

Sertoli - Sertoli  
junctional complexes  
=  
blood-testis barrier  
occluding + gap junctions

# Testis - 11 - Sertoli cells - Junctional complexes



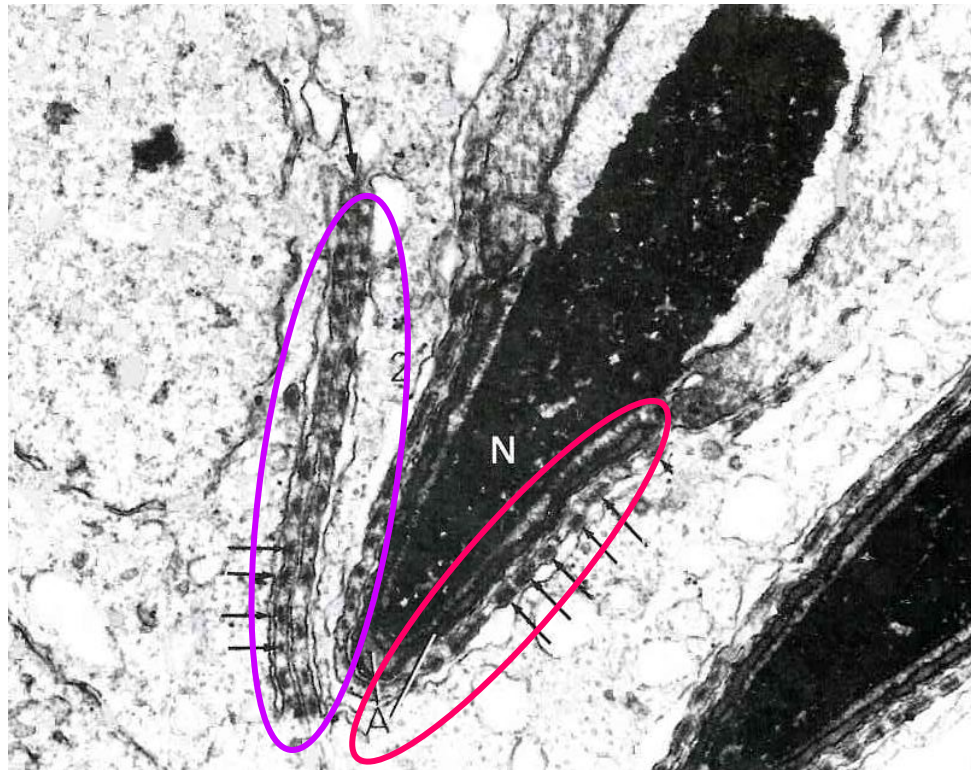

Sertoli-to-Sertoli

Sertoli-to-Spermatid

# Spermatogenesis



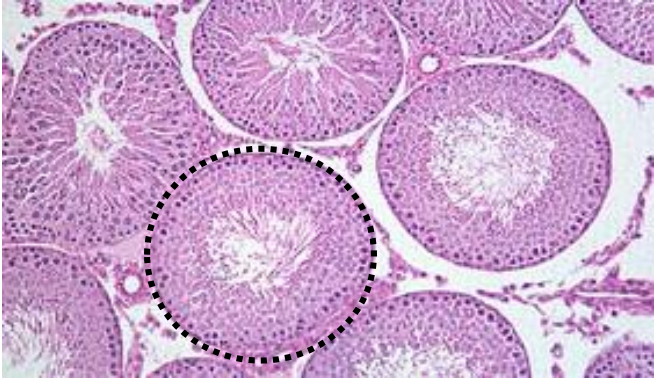

Before puberty → Slowly mitotically dividing spermatogonia in cords



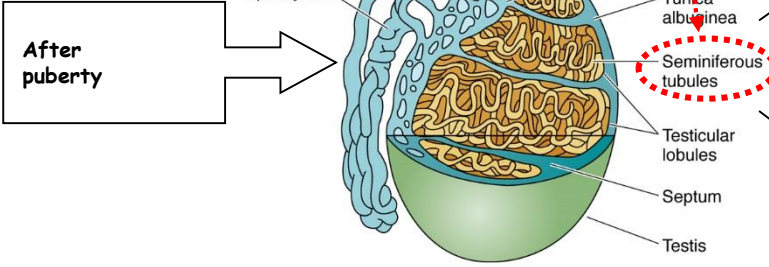

~0.25 mm  
~0.5 km



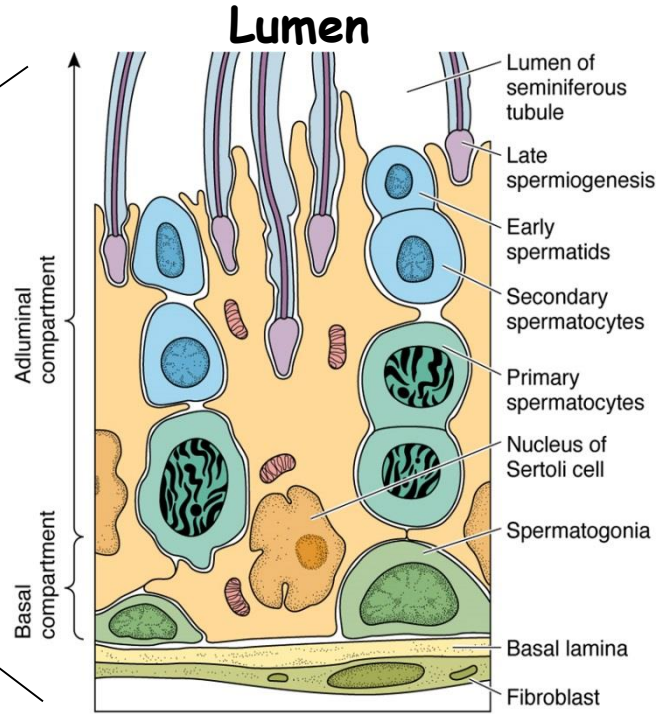

Spermatocytogenesis (mitotic)

Meiotic phase

Spermiogenesis

# Spermatogenesis

BASAL



A<sub>0</sub> Spermatogonia - **Stem cells**



A<sub>1</sub> Spermatogonia



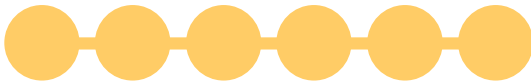

A<sub>2</sub> Spermatogonia



A<sub>3</sub> Spermatogonia



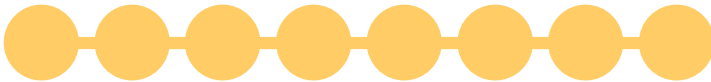

B Spermatogonia

- Mitotic divisions
- Connected to basal membrane

ADLUMINAL



Primary Spermatocytes - 2N, 4C



Secondary Spermatocytes - 1N, 2C

Spermatides - 1N, 1C

1. Meiotic division

2. Meiotic division

- Spermiogenesis
- No division
- Differentiation



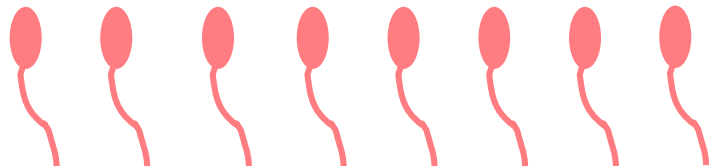

# Spermatogenesis - Spermatogonia

About 12  $\mu\text{m}$

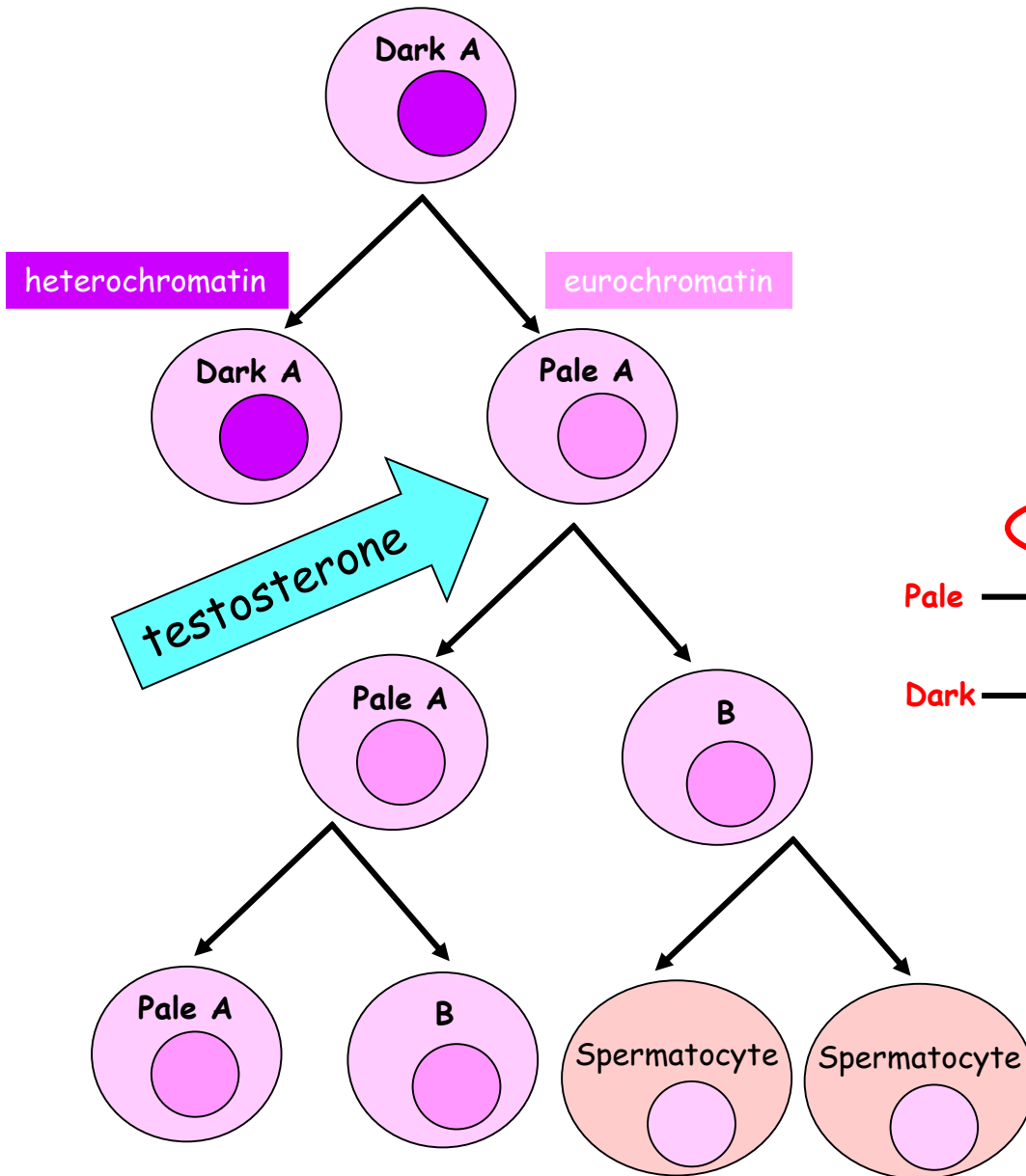

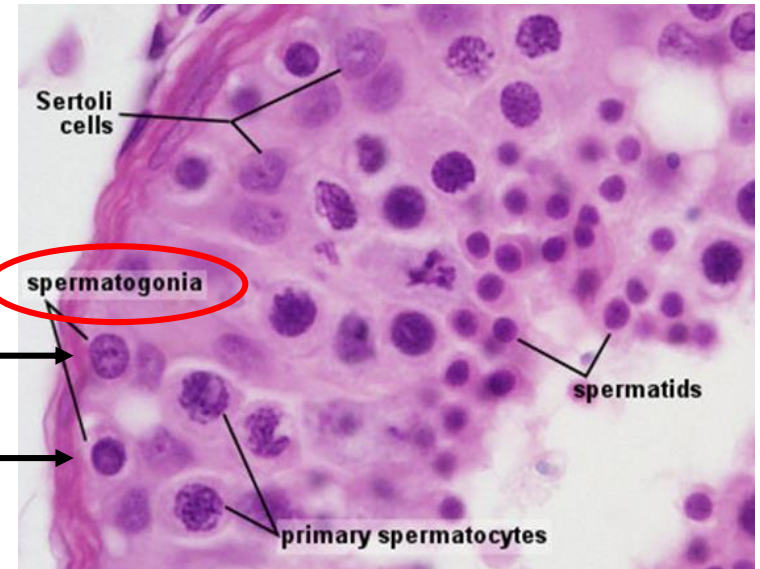

# Spermatogenesis - Spermatocytes

## Primary spermatocytes

- largest germ cells (16  $\mu\text{m}$ )
- at various stages of Mei 1 (~24 days)
- from basal to adluminal compartment
- occlusion junctions with Sertoli cells



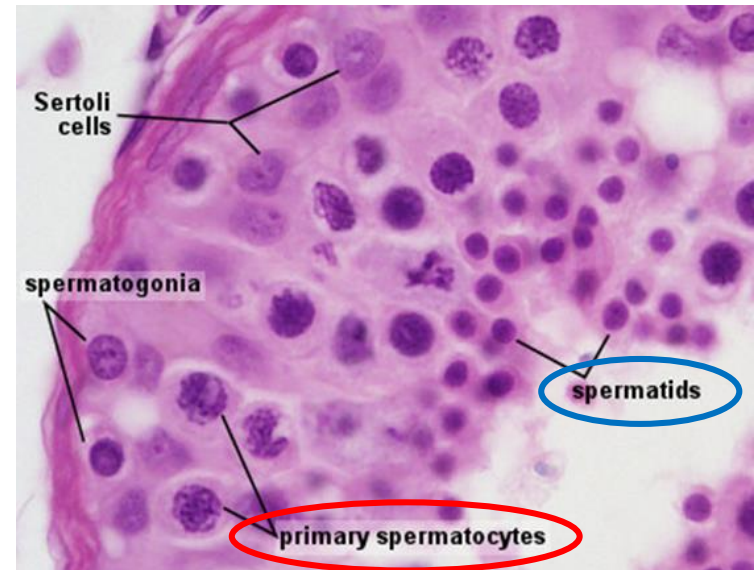

## Secondary spermatocytes

- smaller (12  $\mu\text{m}$ )
- short living (~8 hrs)
- infrequently seen

equatorial division - Mei 2

Spermatids

# Spermatogenesis - Spermatocytes



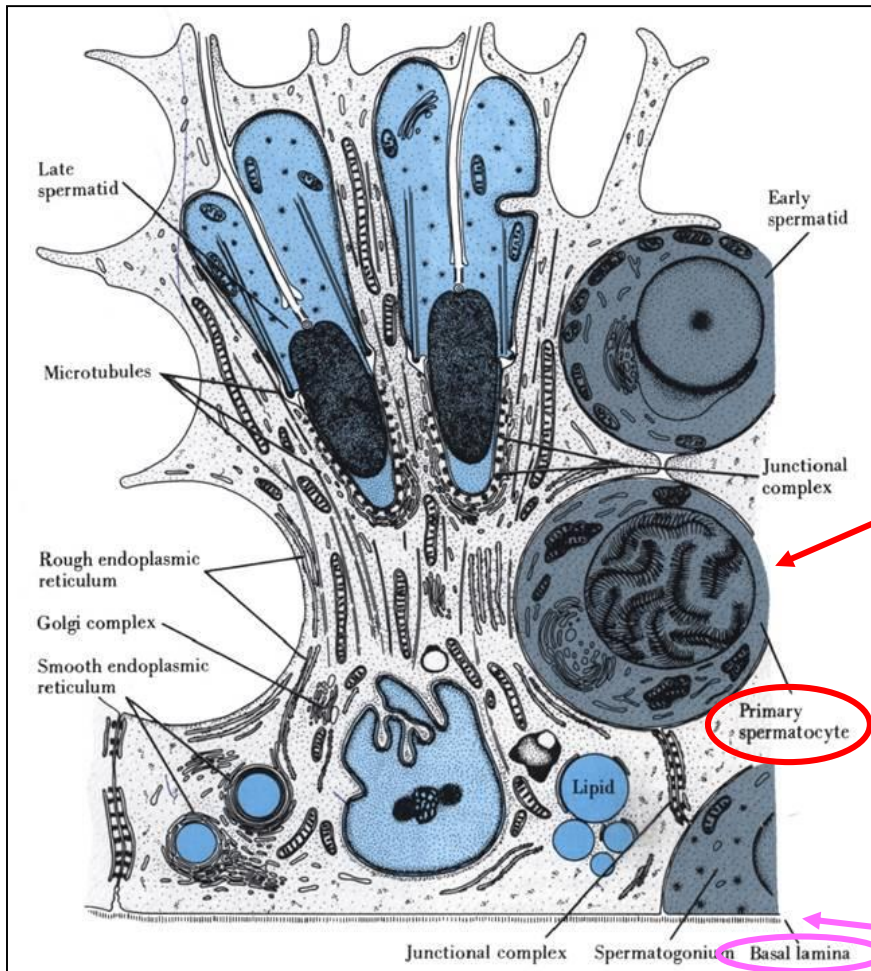

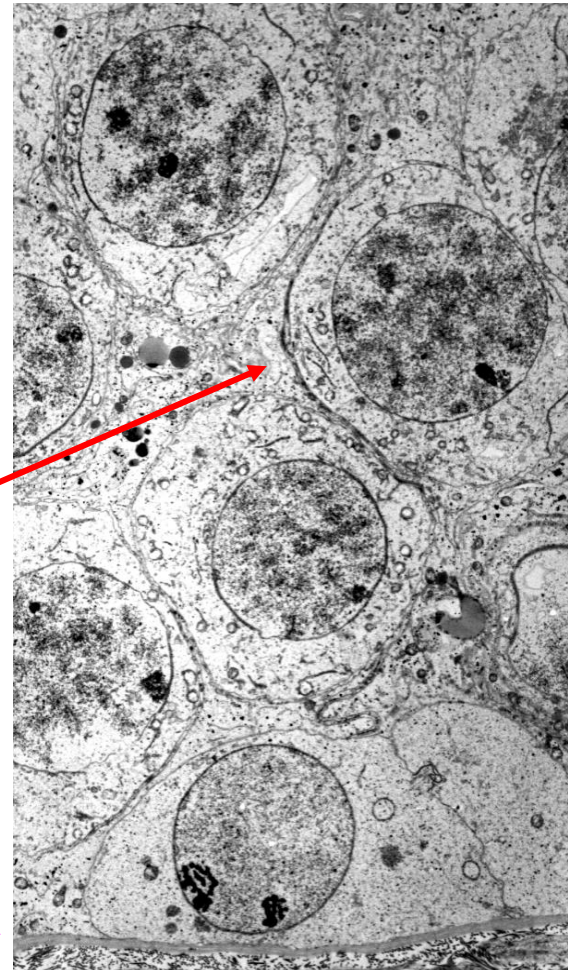

# Spermatogenesis - Cytoplasmic bridges



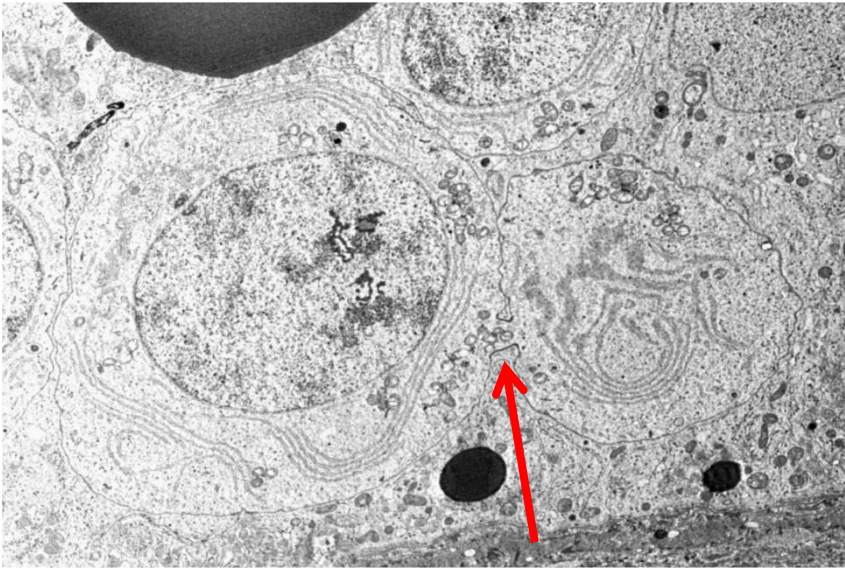

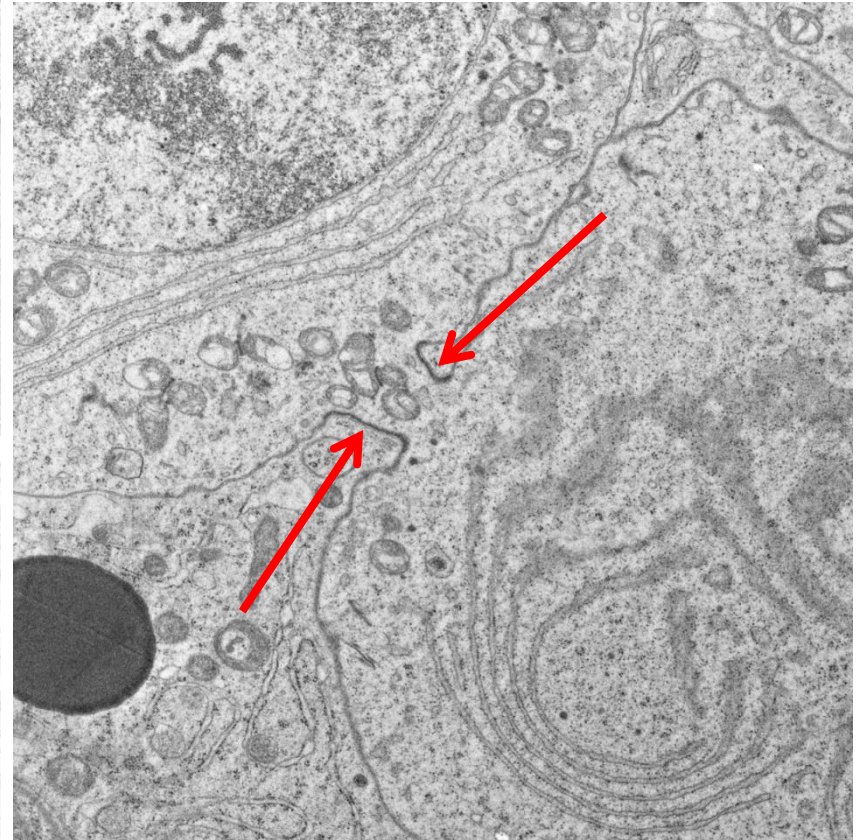

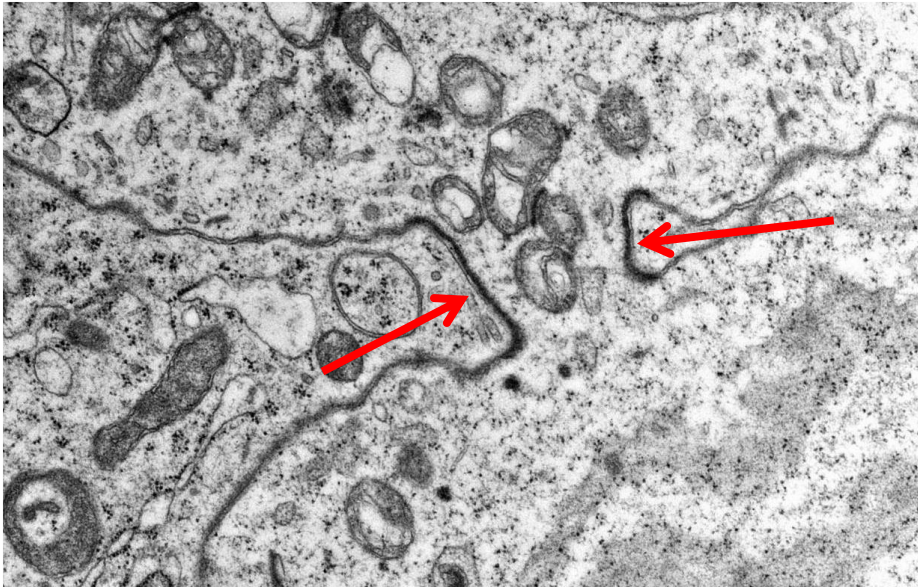

# Spermatogenesis - Spermiogenesis

## Spermatides

- small germ cells (6-8  $\mu\text{m}$ )
- cytoplasmic bridges



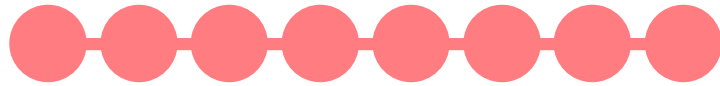

morphogenesis

## Spermatozoa



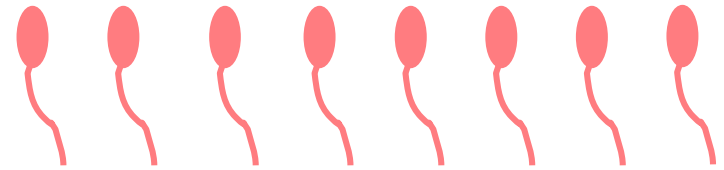

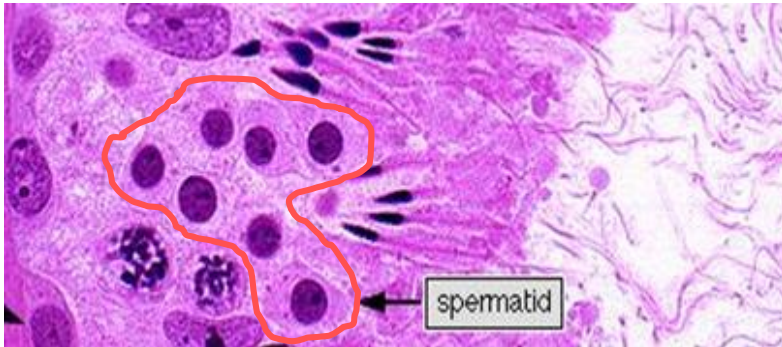

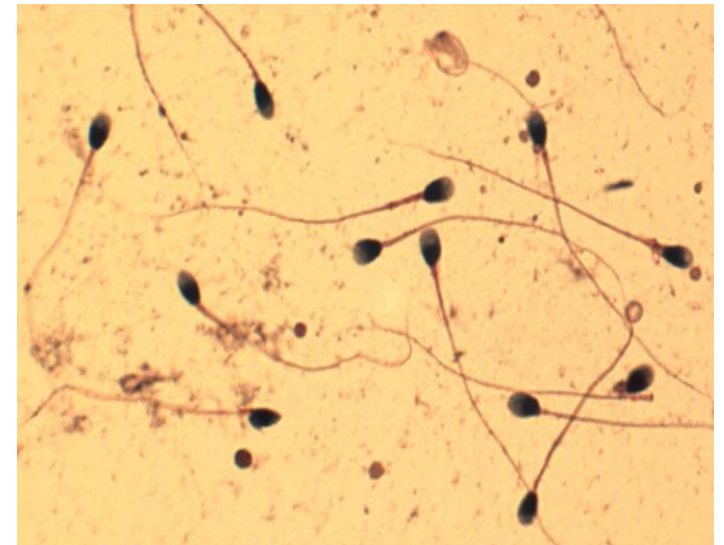

## Key elements

1. Formation of acrosome
2. Development of flagellum
3. Chromatin condensation + shaping the nucleus
4. Reduction of cytoplasm

# Spermatogenesis - Spermioogenesis

- Prominent Golgi complex
- Numerous mitochondria
- Pair of centrioles

- Transgolgi pathway produces granules
- Granules form **acrosomal vesicle**

- Acrosomal vesicle flatten - **cup**
- Microtubules arrange into **manchette**
- Chromosomes begin to condensate

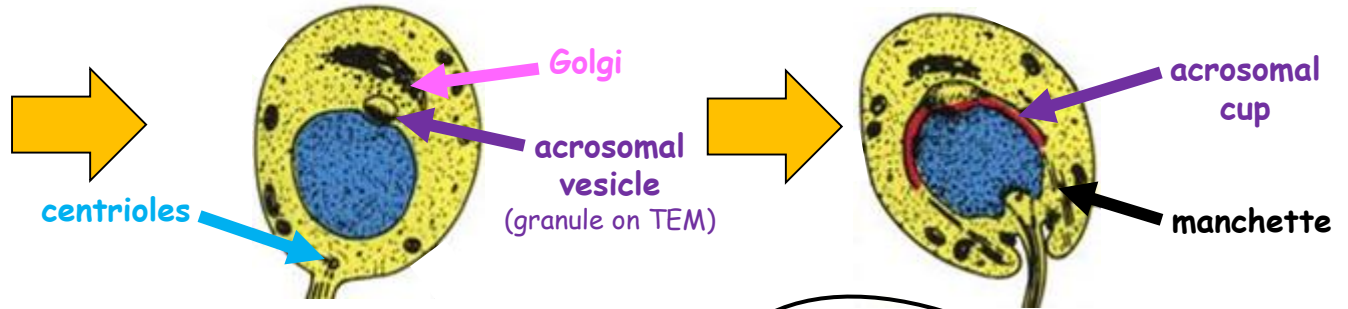

## Acrosomal enzymes

- hyaluronidase
- acrosin
- acid phosphatase
- neuraminidase



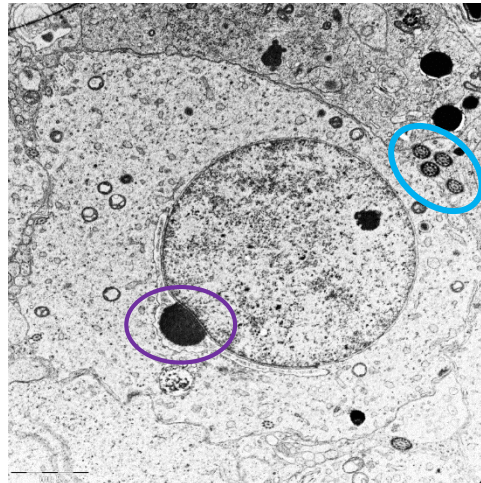

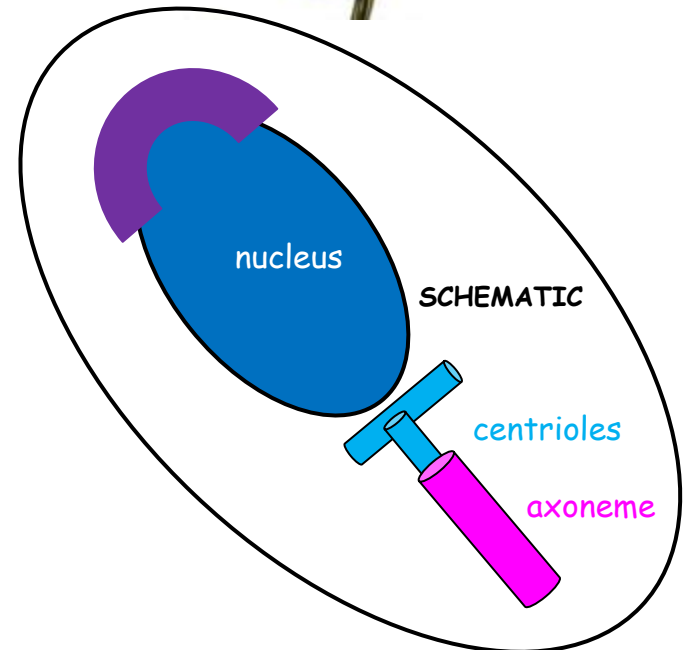

# Spermatogenesis - Spermio genesis



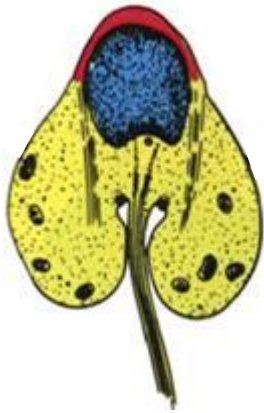

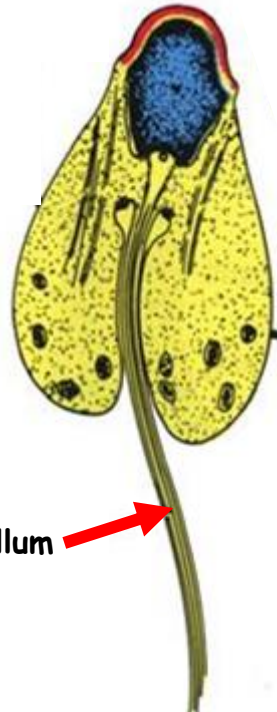

manchette

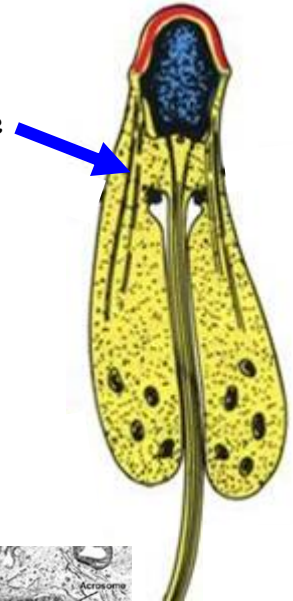

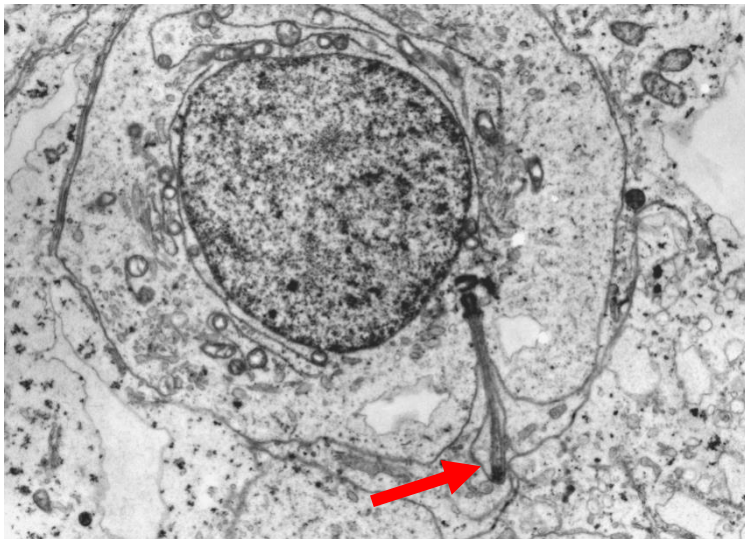

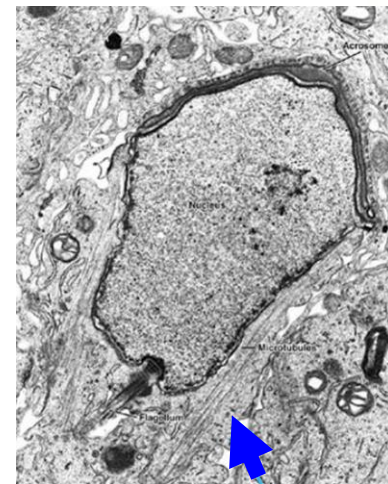

# Spermatogenesis - Spermogenesis



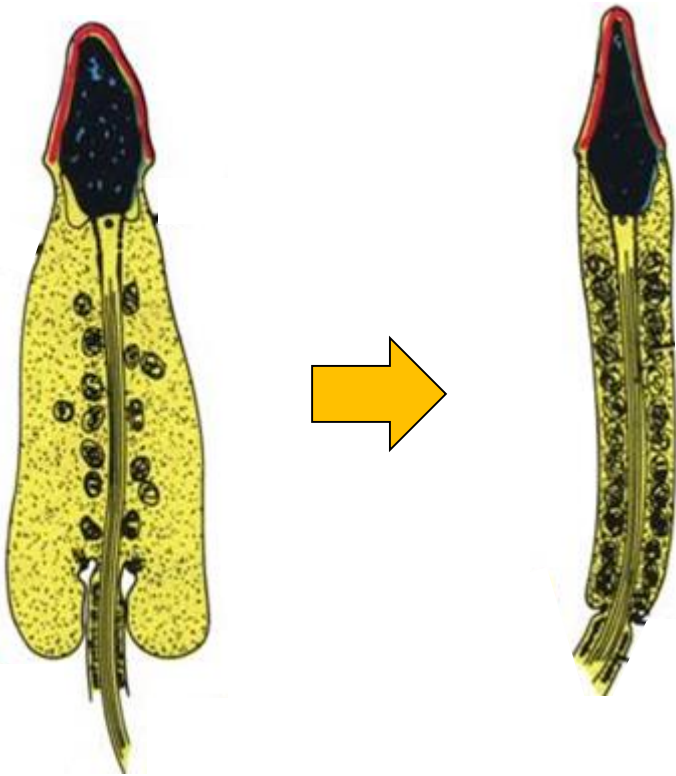

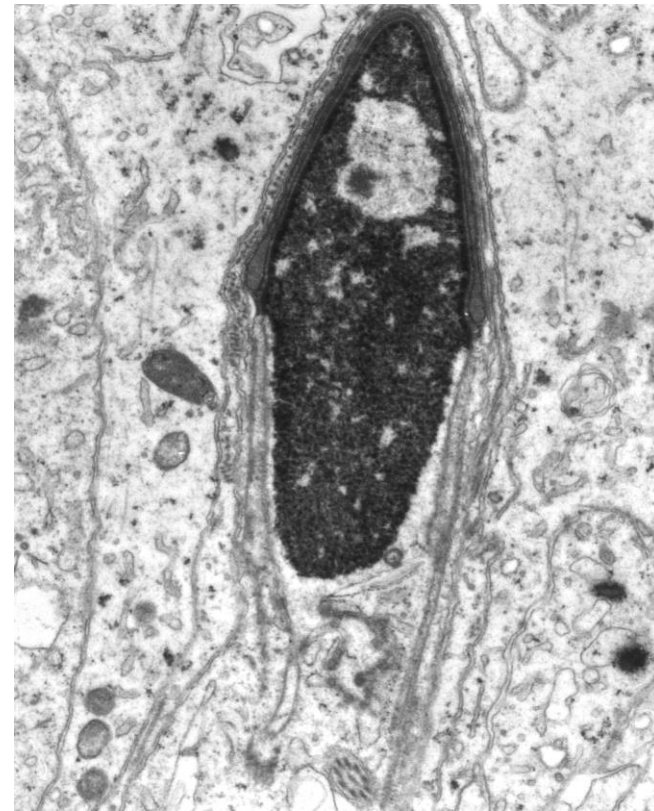

# Spermatogenesis - Spermiation

= final stage of spermiogenesis

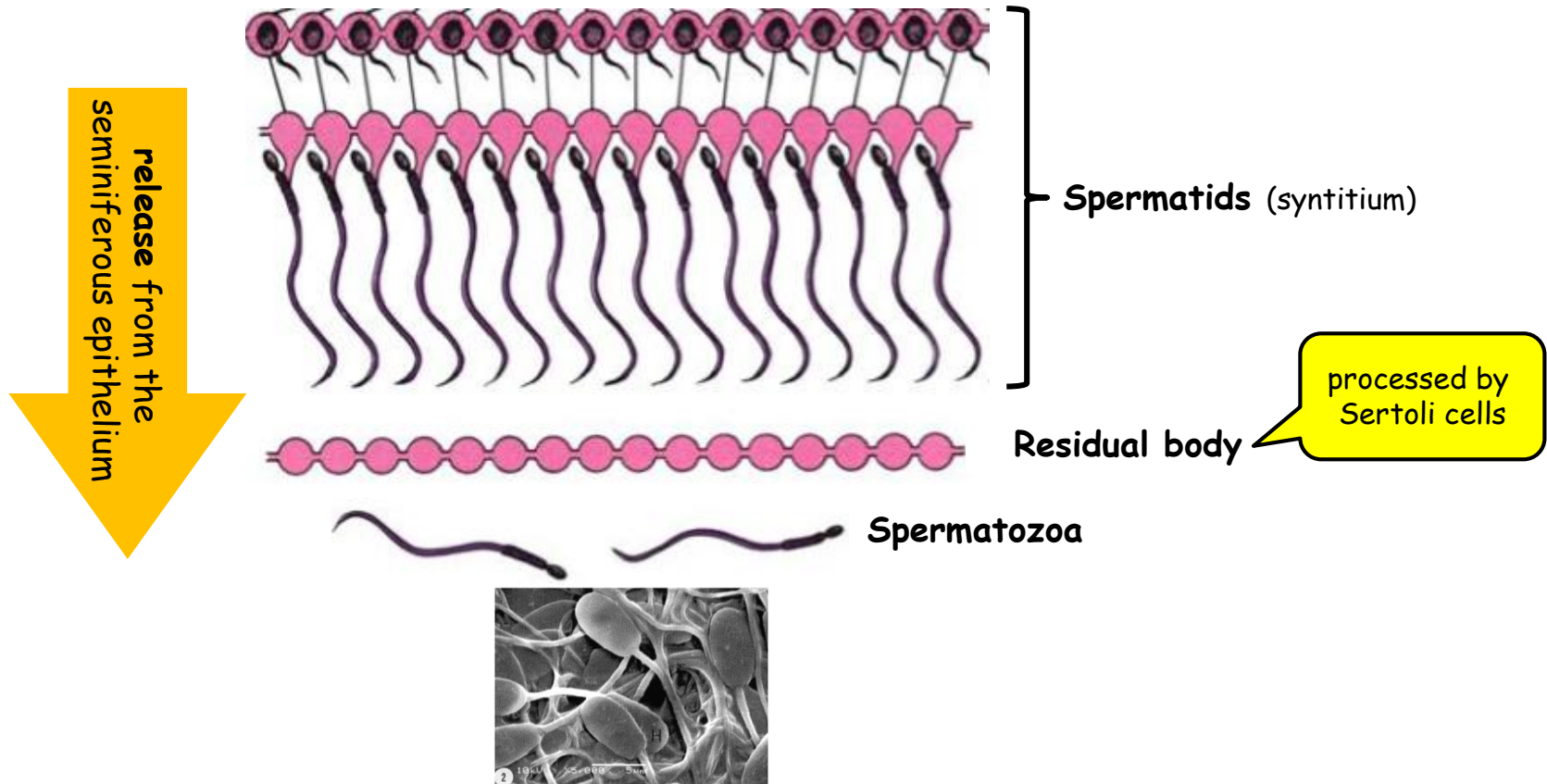

# Spermatozoon



Total length = 65  $\mu\text{m}$

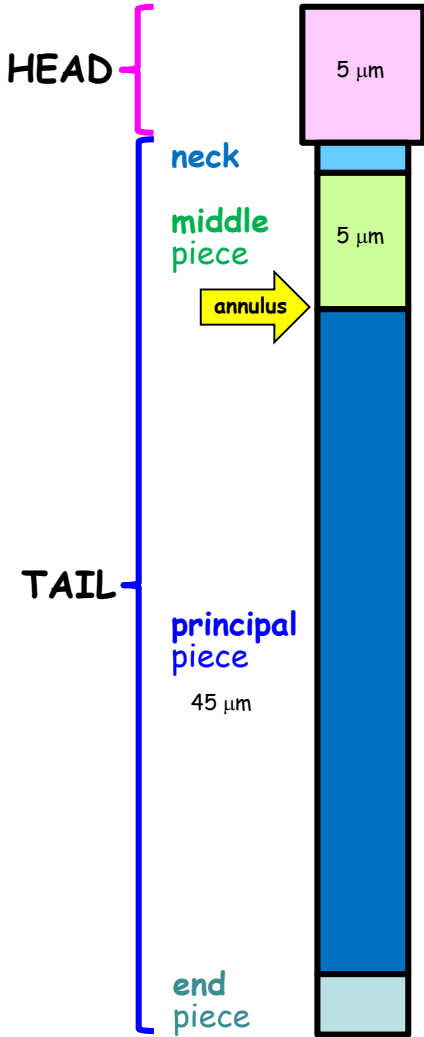

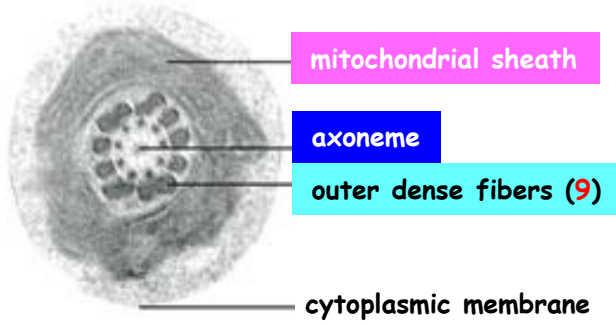

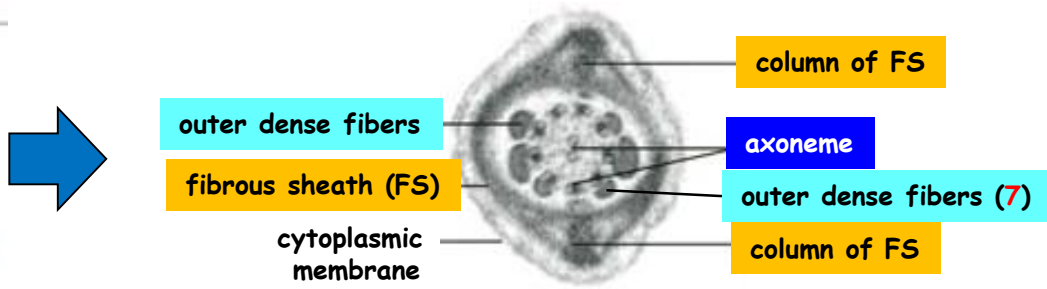

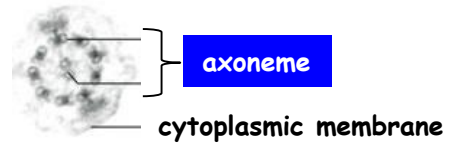

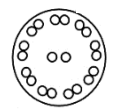

# Spermatozoon



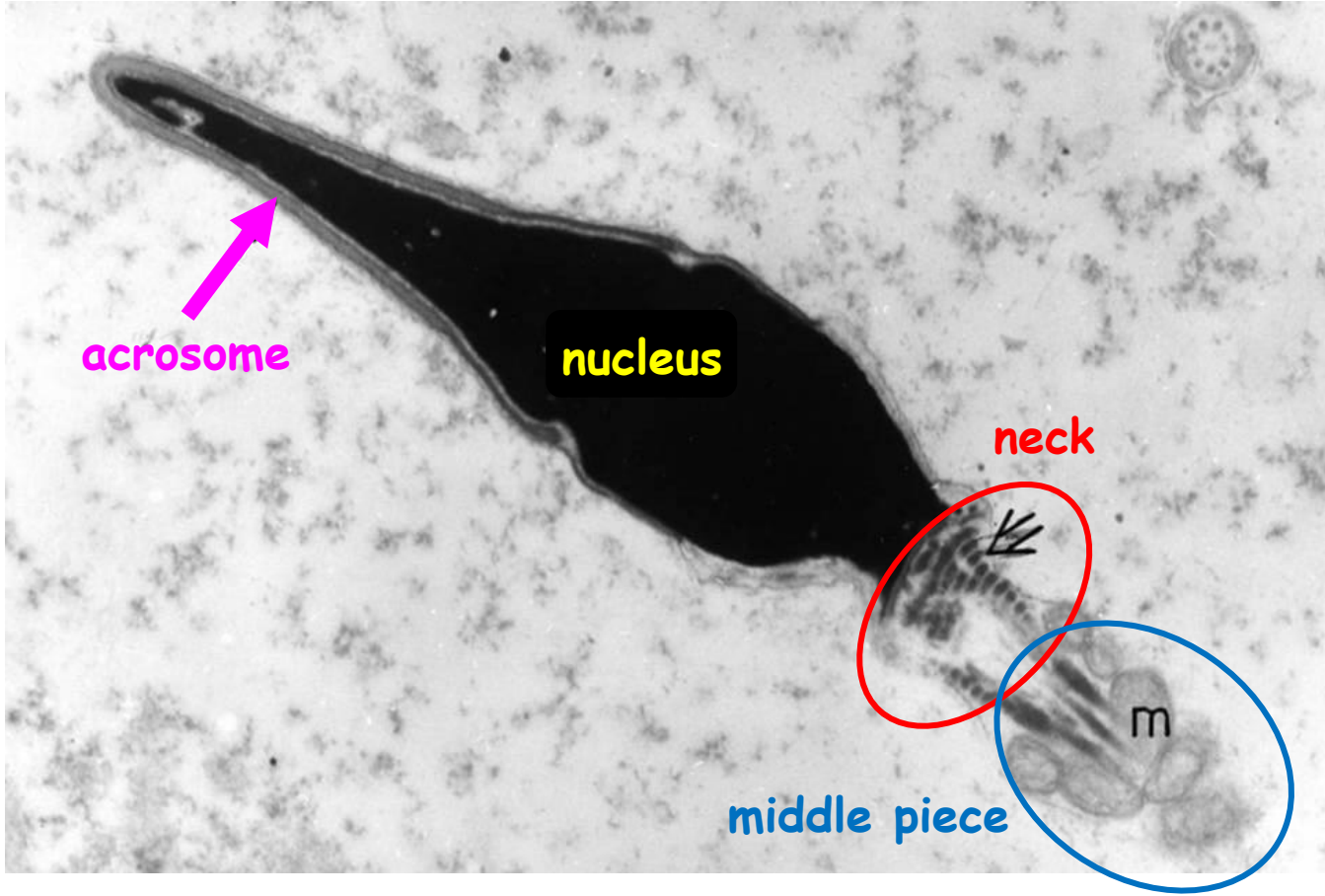

# Spermatogenesis - Hormonal regulation

- Male pattern of development (before birth)
- Growth of male sex organs and expression of male secondary sex characteristics (starting at puberty)
- Anabolism (protein synthesis)



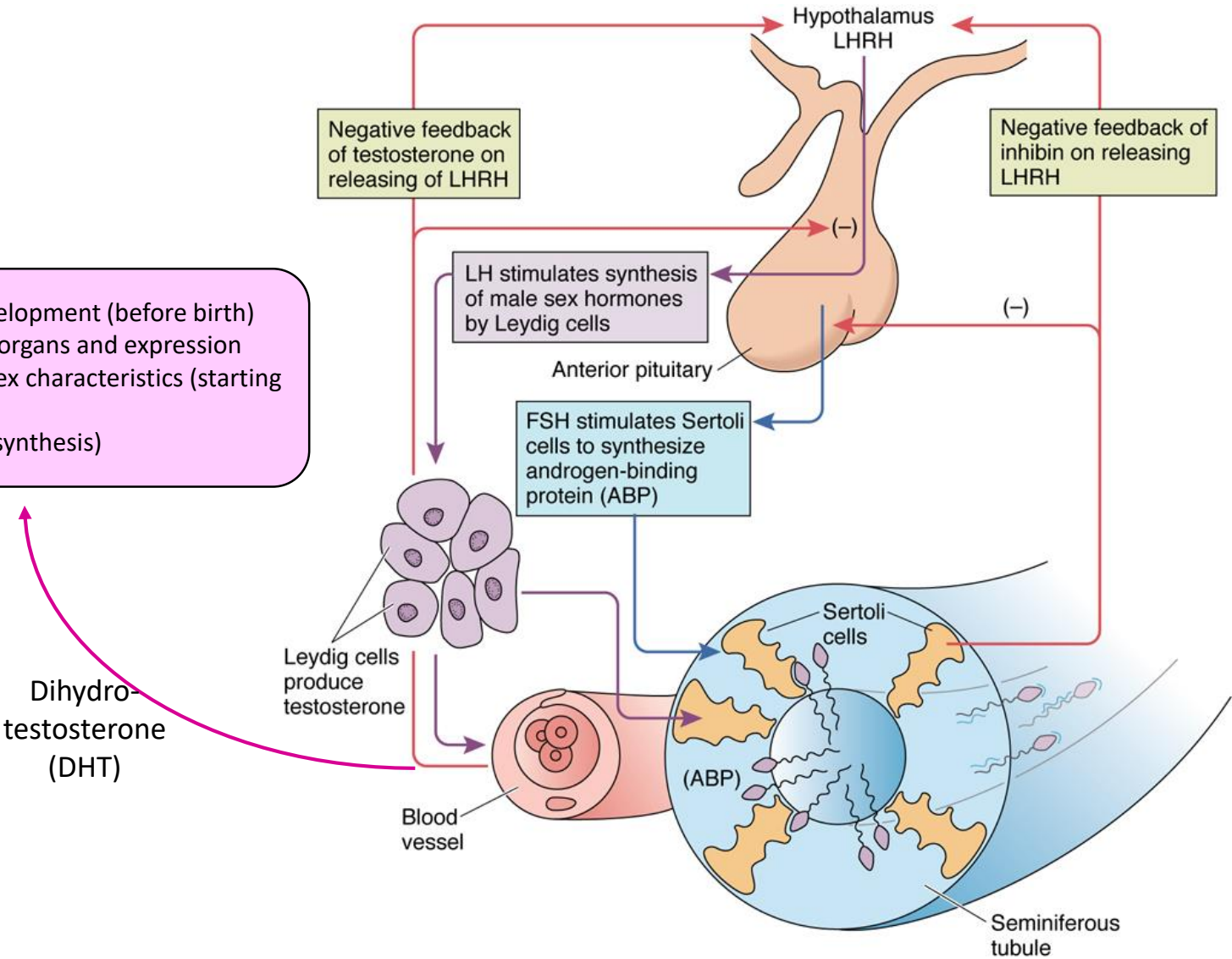

# Spermatozoa + Ejaculate

## Properties of spermatozoa

- life-span: 2 to 3 dys in female reproductive tract  
several weeks in epididymis
- fertilising ability: up to 2 days
- velocity: 3-5 mm/min.
- 2 types of spermatozoa: with X or Y chromosome

## Composition of ejaculate

### Corpuscular:

- spermatozoa (40-100 mil./1ml)
- desquamated epithelia
- residual bodies
- prostatic concretions

### Seminal plasma:

- secretions of seminal vesicles, prostate, bulbourethral, and Littré's glands
- testicular fluid
- secretions of epithelia of excretory ducts

# Spermatozoa + Ejaculate

## Normozoospermia - WHO standard

- **volume** of ejaculate: 2,0 ml and more
- **pH** of ejaculate: 7,2-7,8
- **sperm concentration**: minimally 20 mil. spermatozoa/1ml, total at least 40 mil./ejaculate
- **movability**: min. 50 % movable with 25 % quickly and progressively moving
- **morphology**: min. 30 % normal spermatozoa
- **vital spermatozoa**: minimally 50 %

## Abnormal spermiogram - Nomenclature

- **Asthenozoospermia**: reduced sperm motility
- **Oligozoospermia**: reduced sperm concentration in ejaculate
- **Teratozoospermia**: large numbers of morphologically abnormal sperm
- **Oligoastenoteratospermia**: combined abnormality in numbers, motility, and morphology of sperm
- **Azoospermia**: complete absence of sperm in ejaculate
- **Necrozoospermia**: high percentage of dead sperm (norm = minimum 58%)
- **Pyospermia**: unusually high numbers of leucocytes in ejaculate (norm = max. 1 million)

# Male efferent passages = Genital ducts

# Intartatesticular genital ducts - **Tubuli recti**



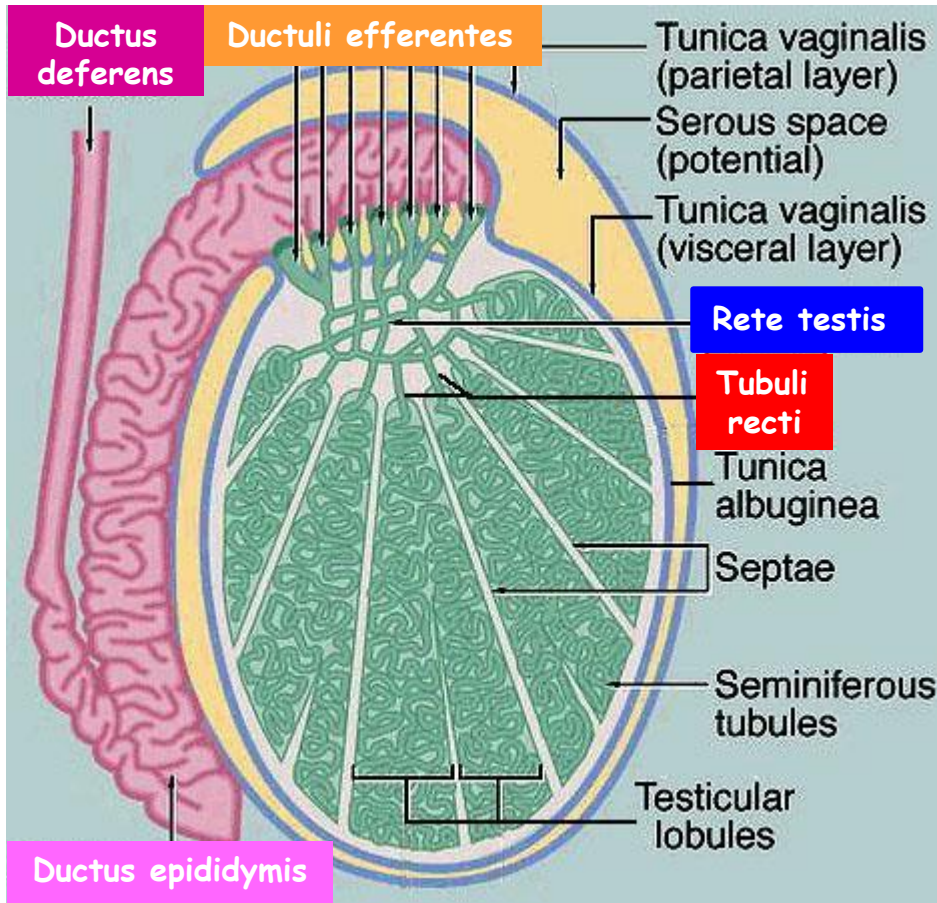

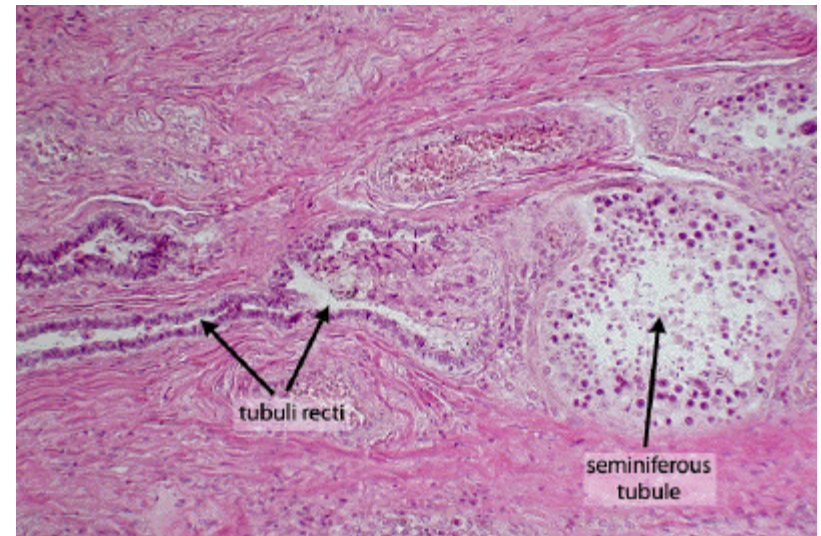

- short - about 1 mm
- in septula
- proximal part: Sertoli cells
- distal part: simple cuboidal epithelium  
(with microvili + cilium)

# Intartatesticular genital ducts - Rete testis



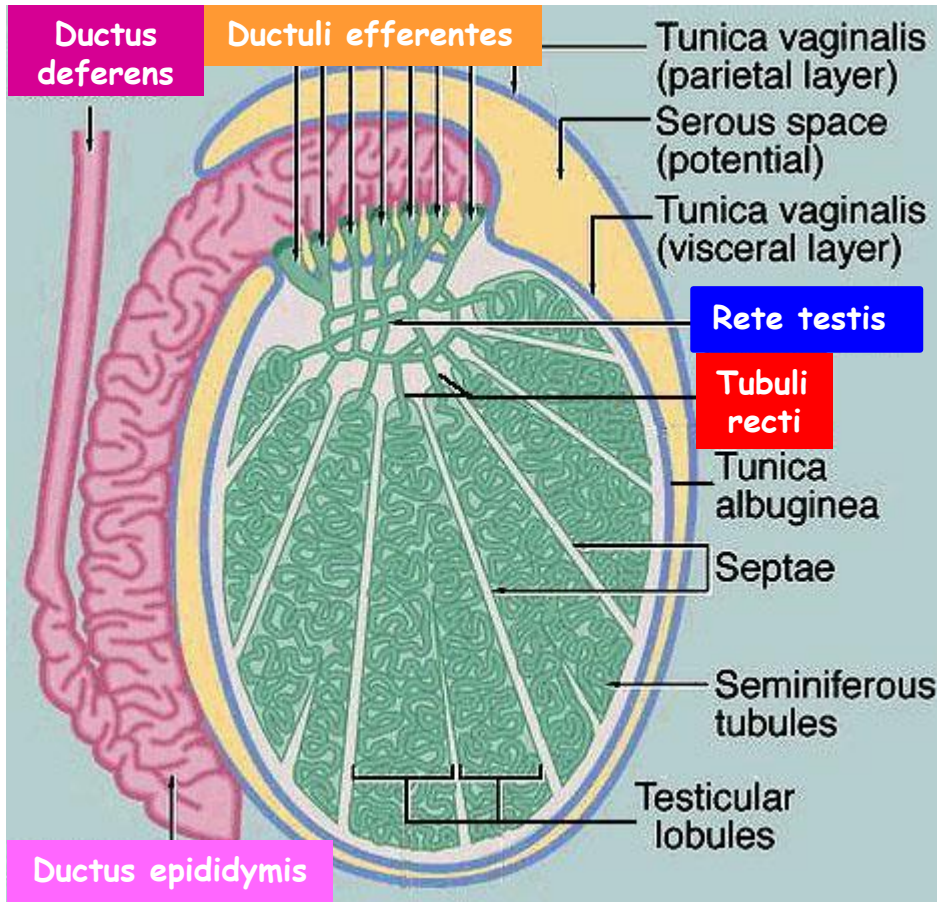

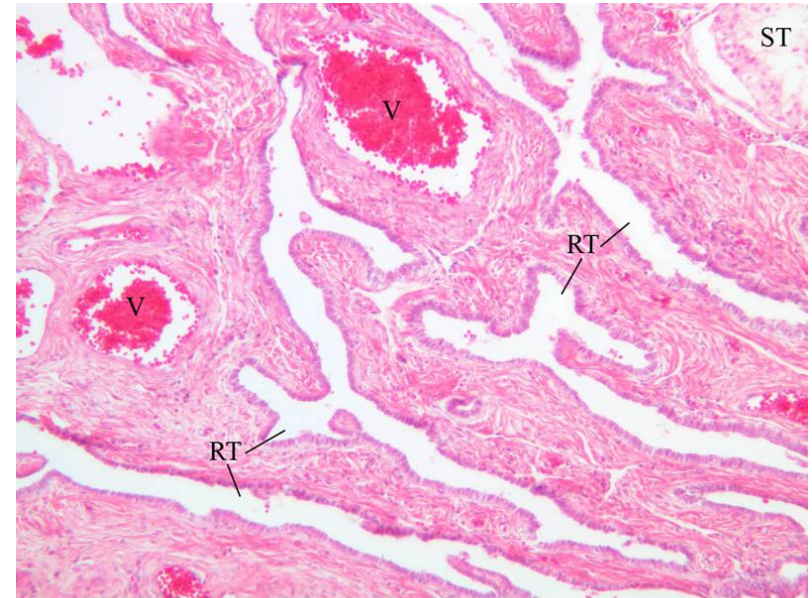

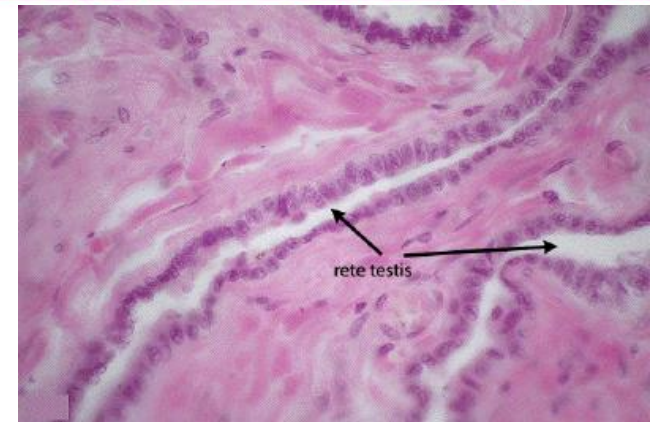

- labyrinth - interconnected channels
- in mediastinum
- simple cuboidal epithelium (as in Tubuli recti)  
(with microvili + cilium)

# Intartatesticular genital ducts - **Ductuli efferentes**



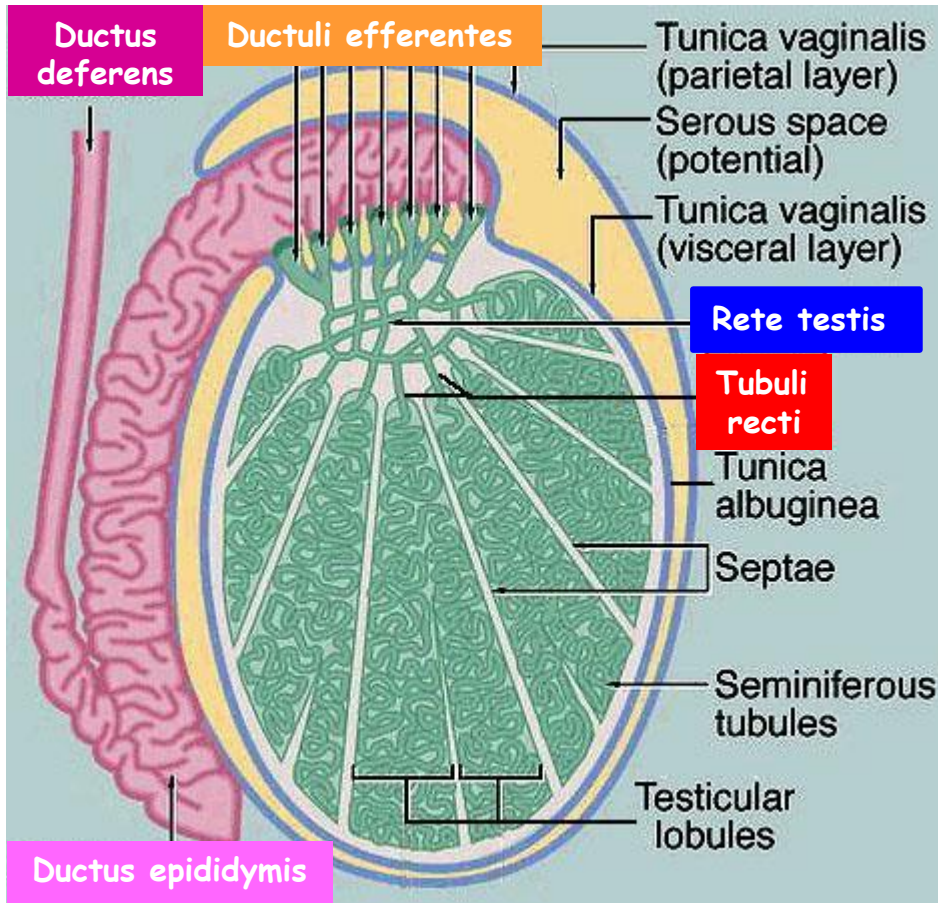

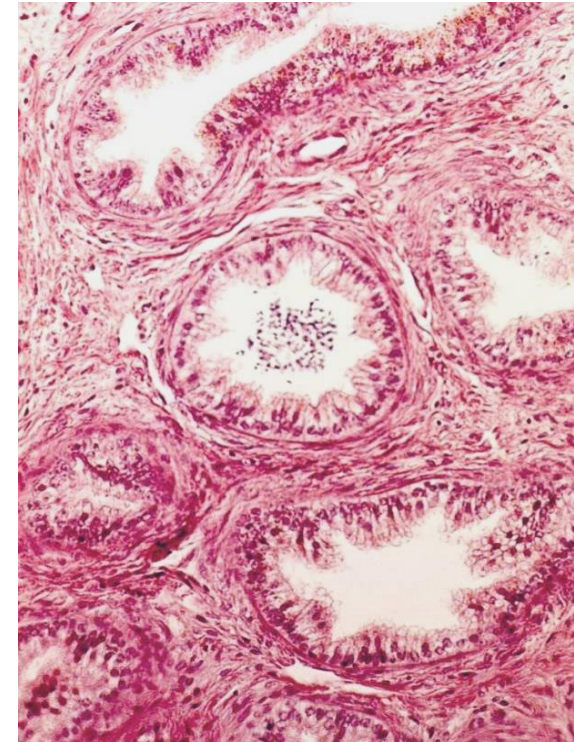

- 10 to 20
- penetrate tunica albuginea
- cuboidal + columnar cells (patches)
- **non-ciliated + ciliated** - sperm passage
- microvili + lysosomes - absorption of luminal fluid
- **smooth muscle cells** - passage of sperm

# Extratesticular genital ducts - Ductus epididymis 1

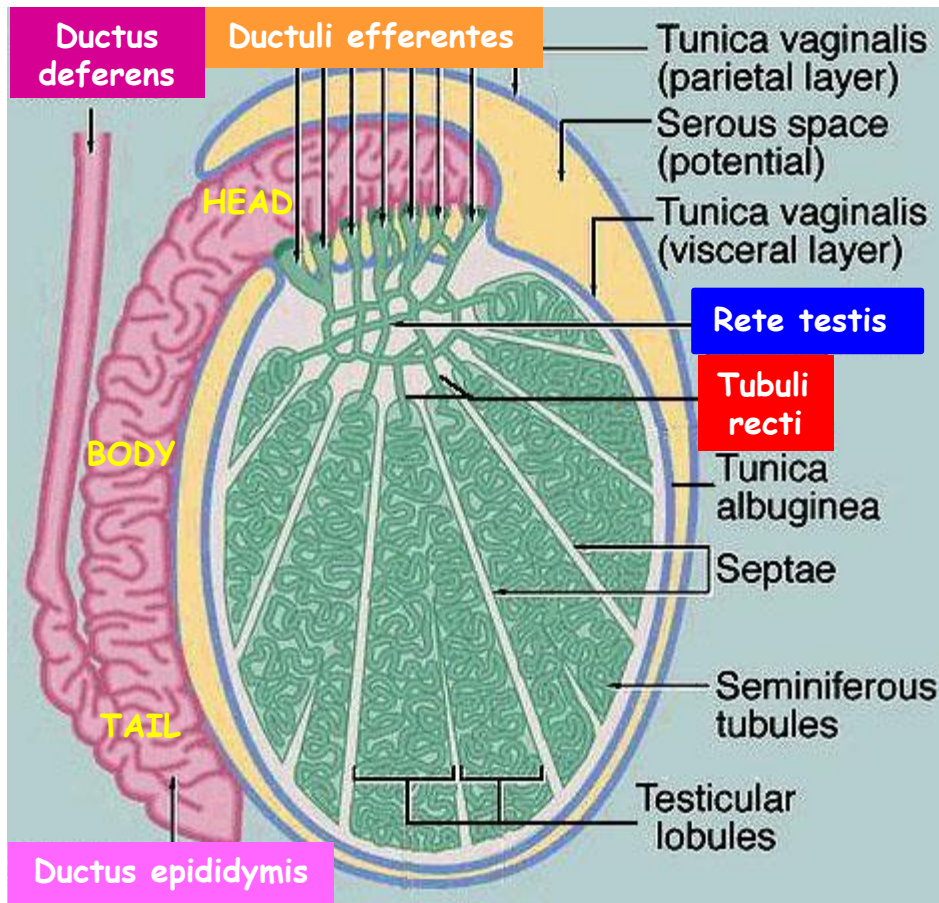

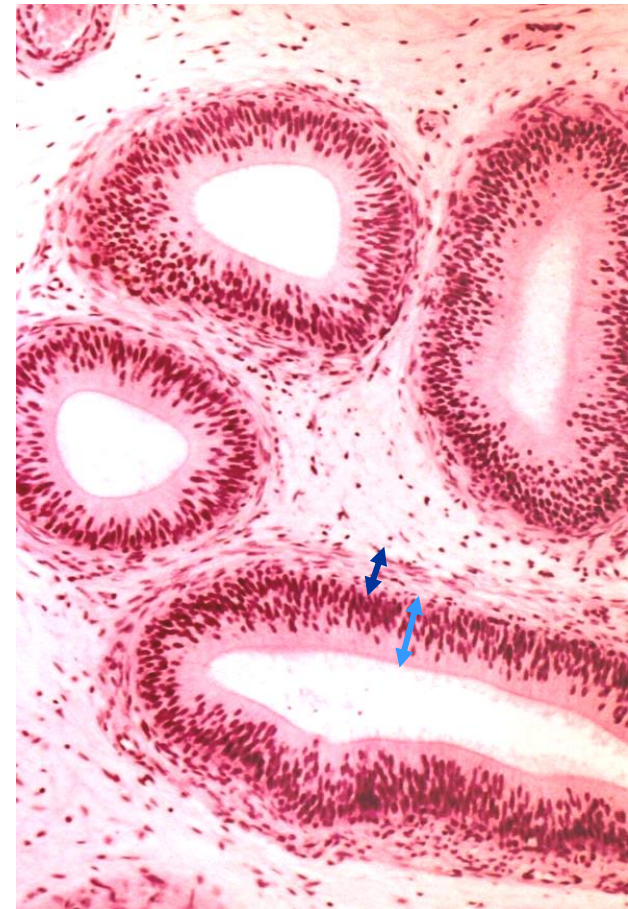

- about 5 meters long
- highly convoluted (head + body)
- tail (cauda) straight - sperm storage + maturation (under hormonal influence)
- columnar **pseudostratified** lining: **basal cells** (polyhedral) + **principal cells** (columnar)
- principal cells with **stereocilia**
- surrounded by circular **smooth muscle** layer (peristaltic motion)

# Extratesticular genital ducts - Ductus epididymis 2

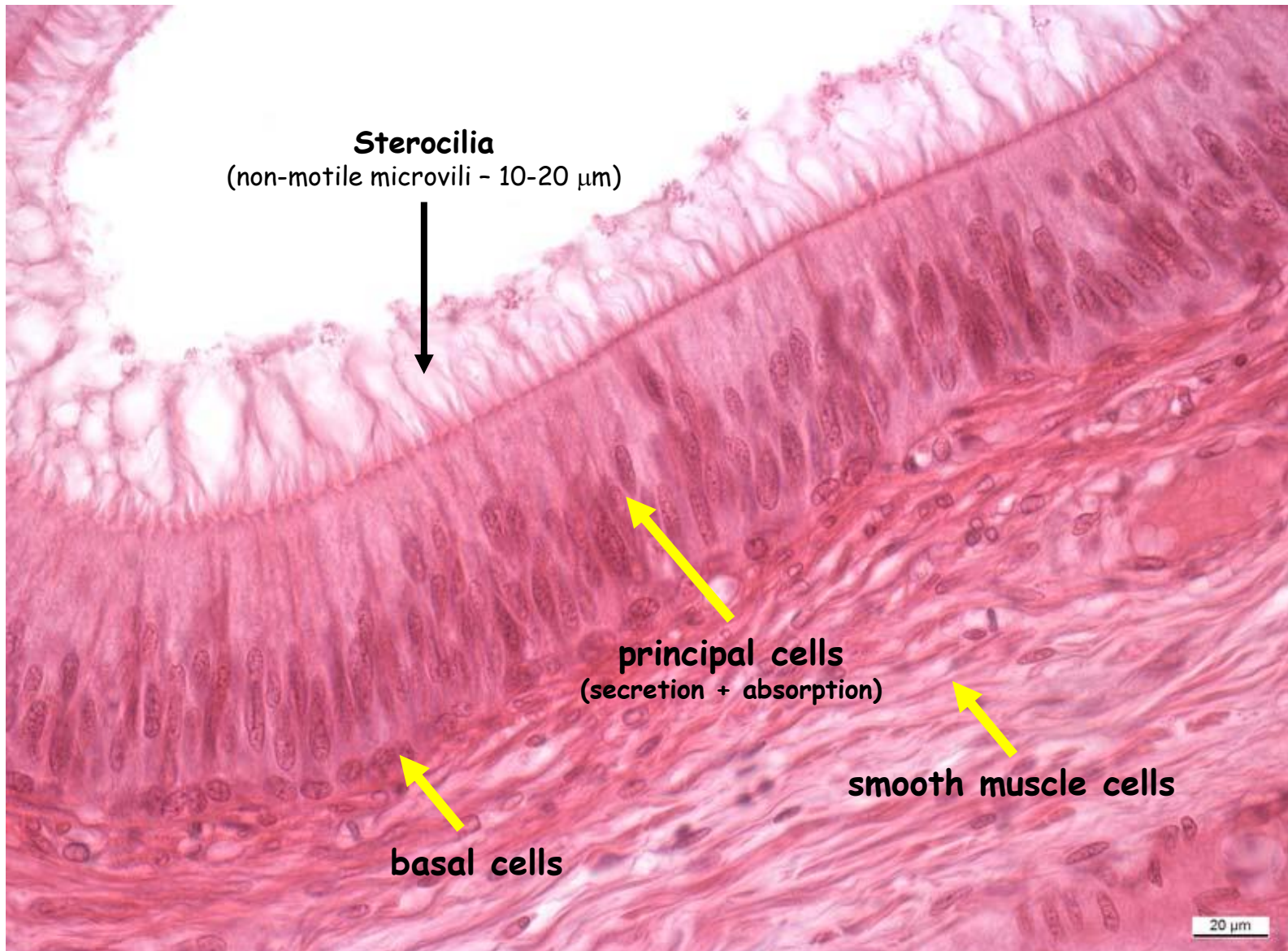

# Extratesticular genital ducts - Ductus deferens 1

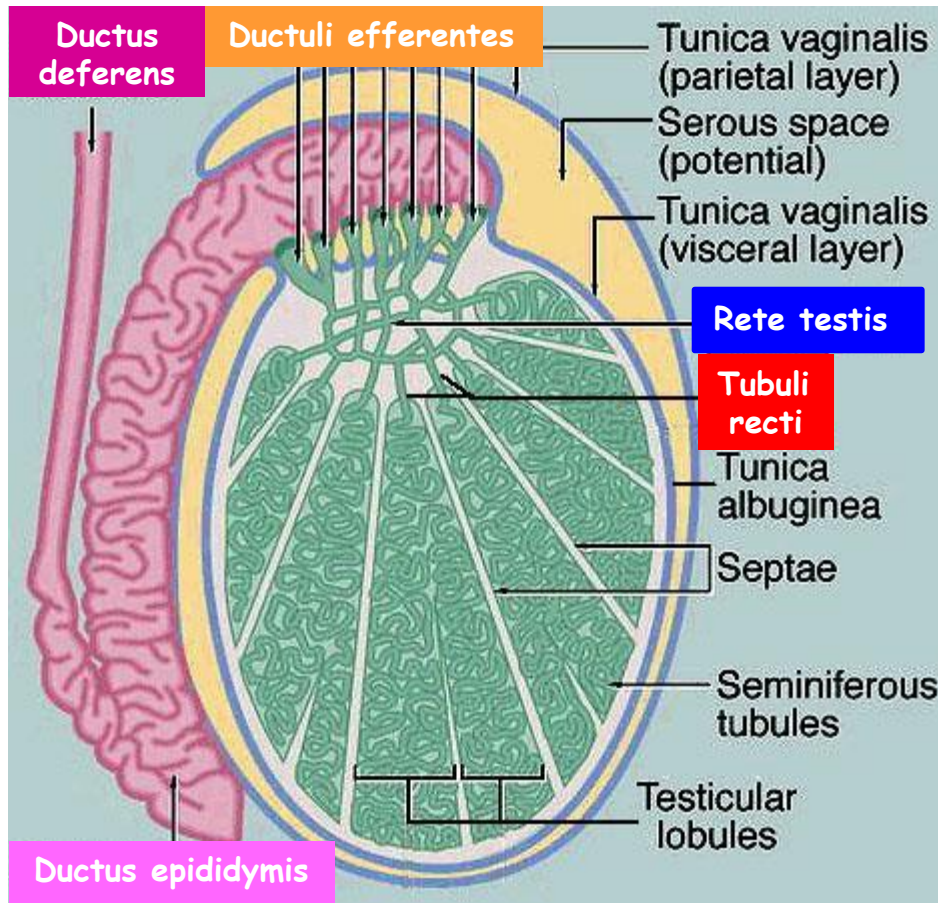

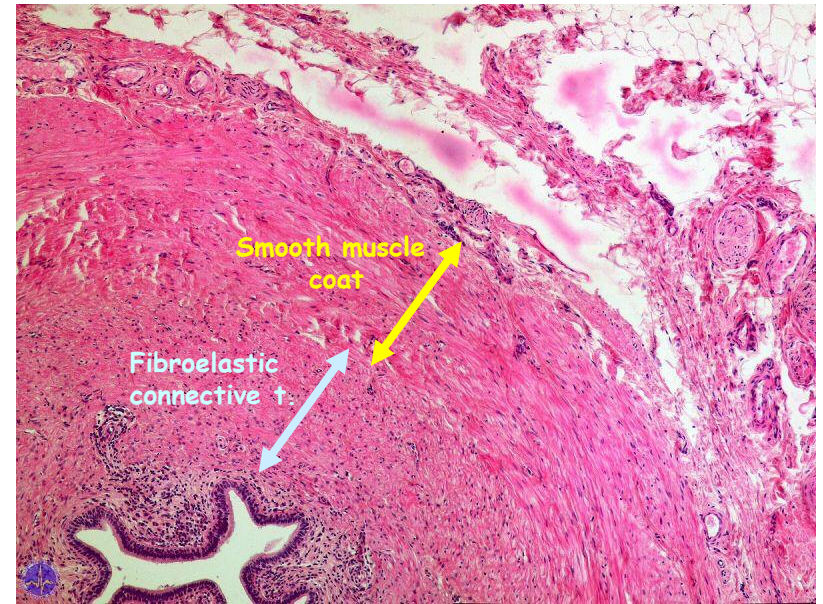

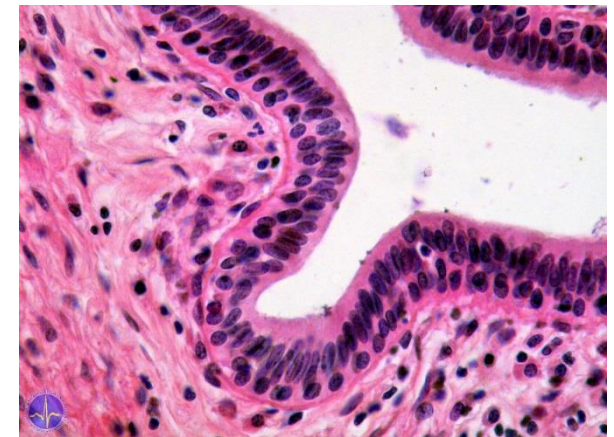

- thick walled + folded lumen
- epithelia similar to D. epididymis - columnar **pseudostratified** (basal cells + principal cells)
- surrounded by three layers of **smooth muscle** layer (circ+long+long)
- sympathetic innervation - initiate ejaculation

# Extratesticular genital ducts - Ductus deferens 2



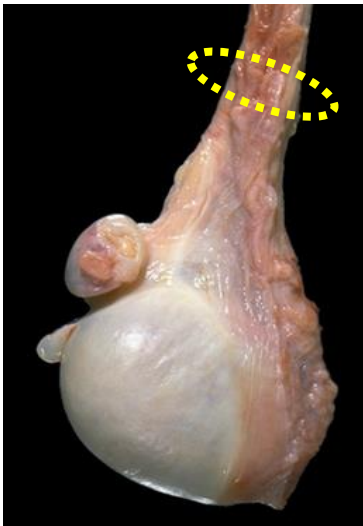

**Funiculus spermaticus**  
(Spermatic cord)

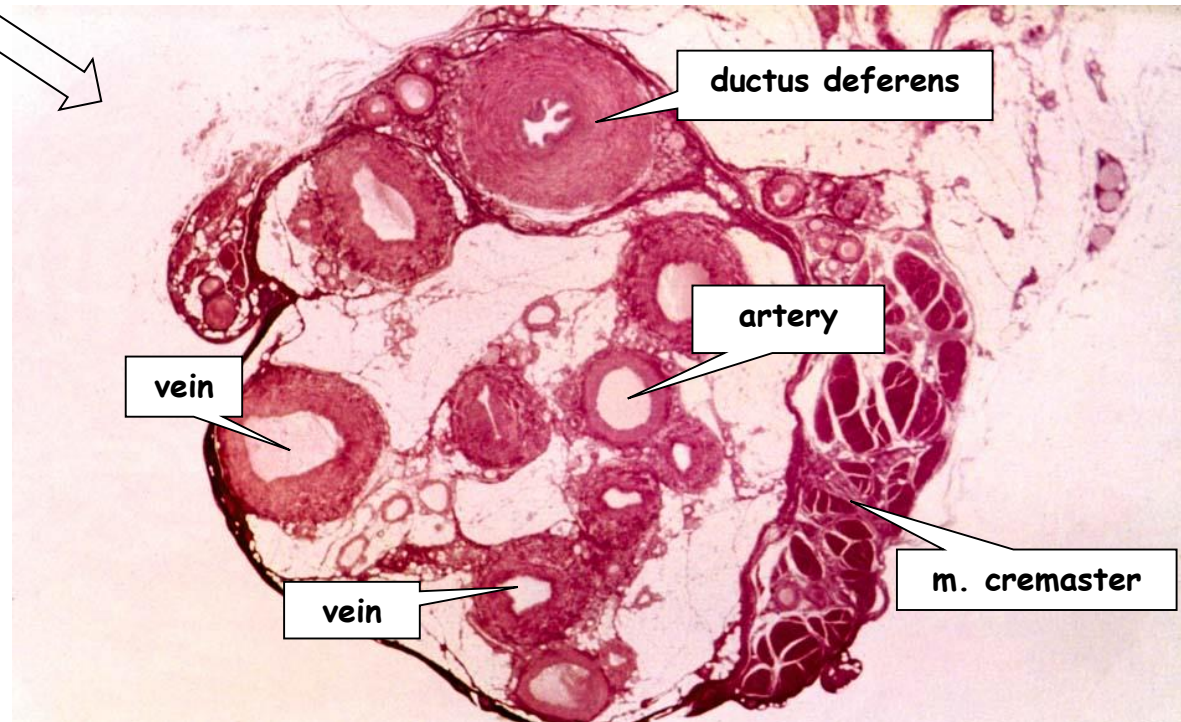

# Extratesticular genital ducts - Ejaculatory duct



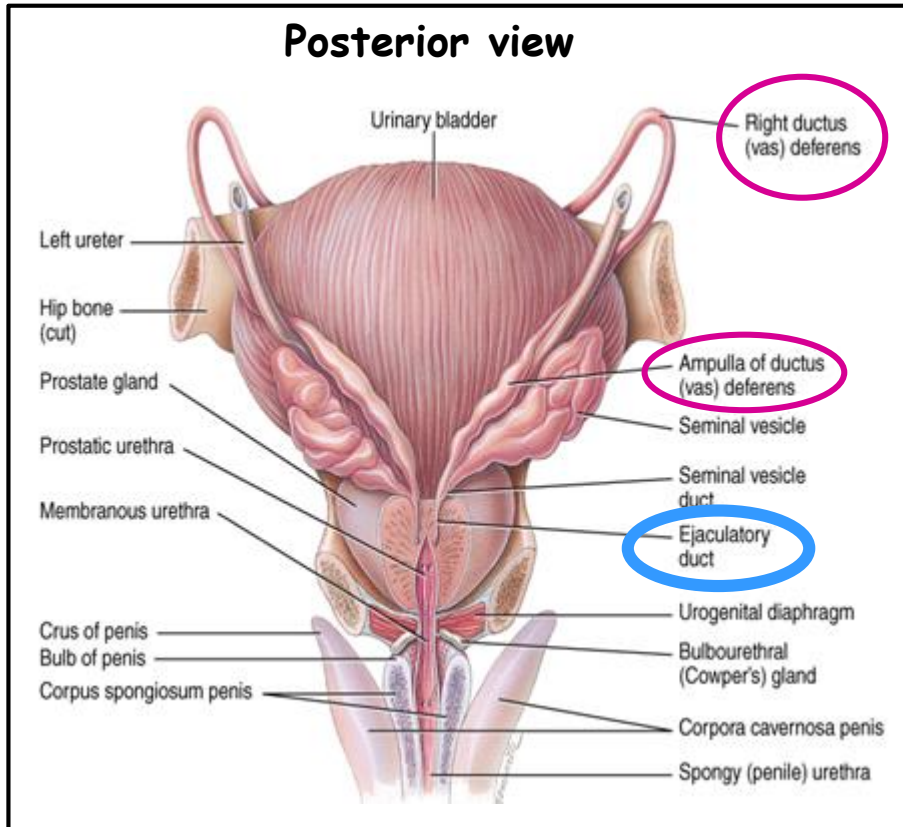

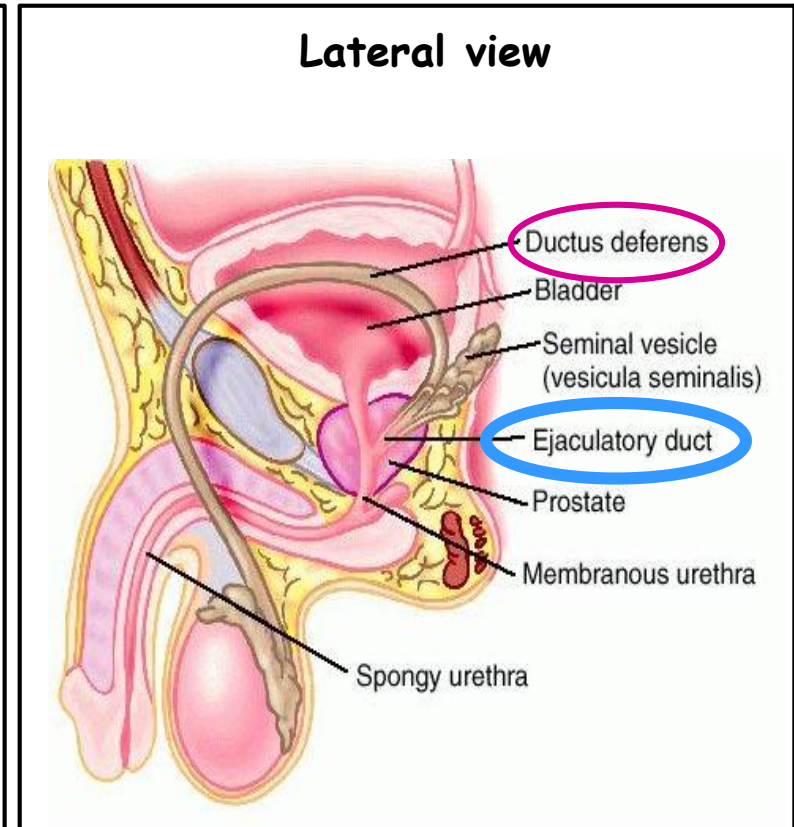

- short + straight
- portion after entry of seminal vesicle duct
- surrounded by prostate
- enters urethra at the **colliculus seminalis** (verumontanum)
- lined with **simple columnar epithelium**
- **NO smooth muscle laeyer**

# Accessory genital glands - Seminal vesicles



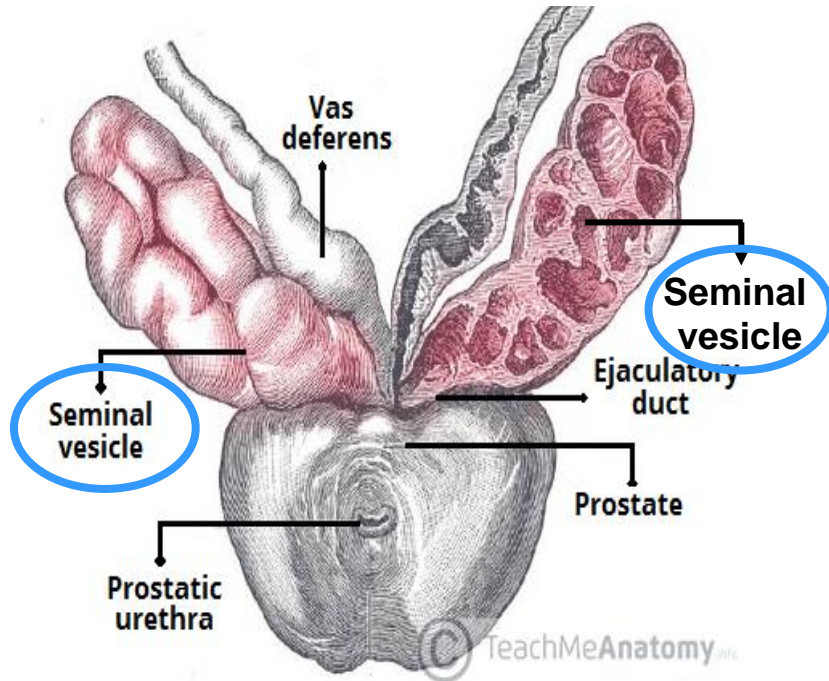

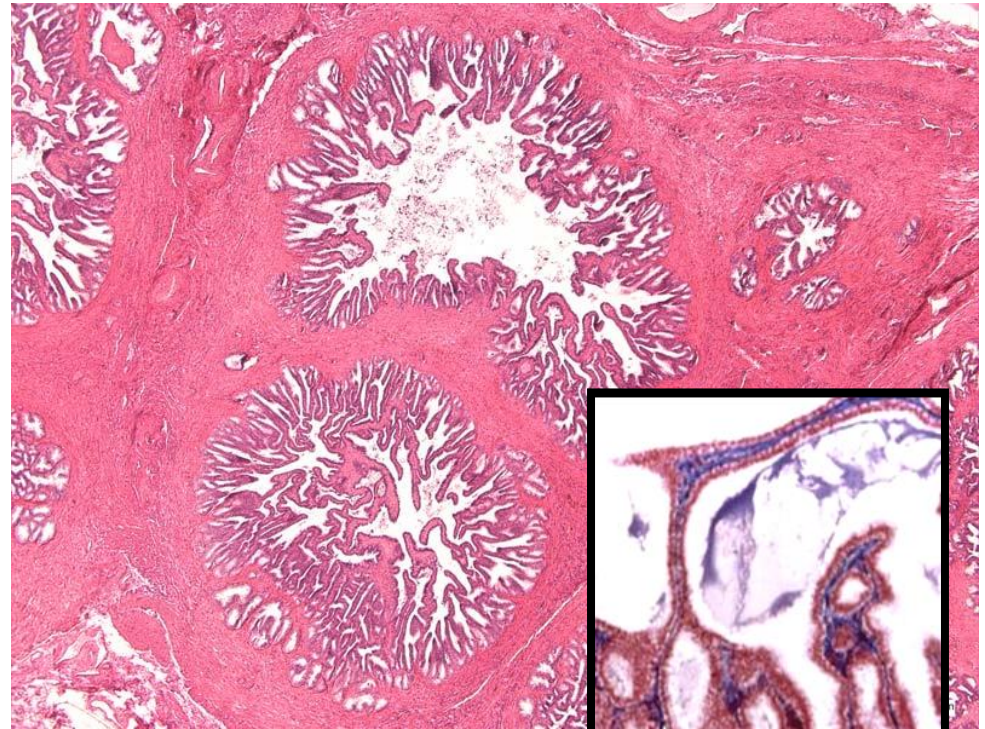

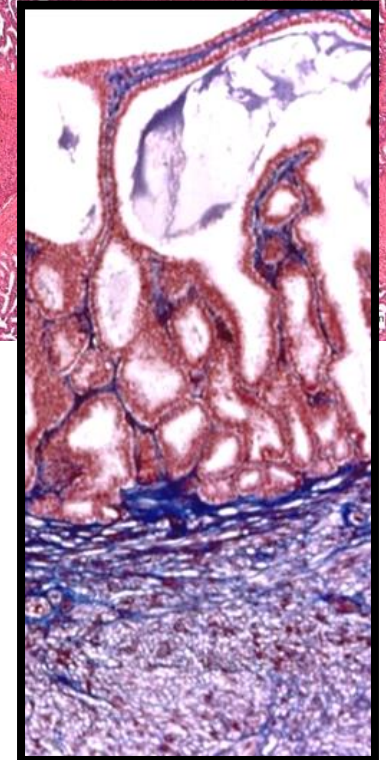

- develops from ductus deferens
- about 15 cm long snaking tube (about 5 cm external length)
- highly folded mucosa - labyrinthous cul-de-sac with openings to lumen
- **pseudostratified epithelium** - **basal** + **principal** cells (with microvilli+ cilium)
- **fibroelastic submucosa** + **smooth muscle layer**
- **seminal fluid** - constitutes about 70 of ejaculate (rich for **fructose**)

# Accessory genital glands - Prostate gland 1

## Mucosal (5%)

- closest to the urethra = shortest

## Submucosal (25%)

- larger than mucosal

## Main (70%)

- largest
- most abundant



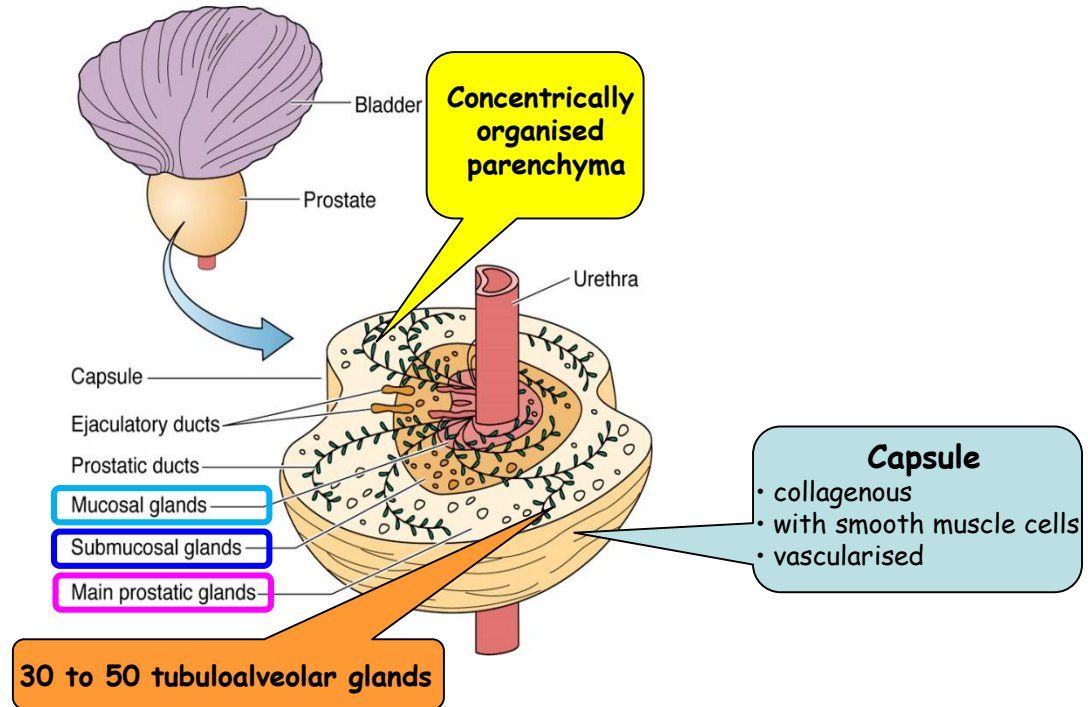

## GLANDS

- simple **pseudostratified columnar** epithelium
- abundant RER + Golgi + secretory granules

- size and shape of **chestnut** (the largest accessory gland)
- **stroma** (derives from the capsule): fibroelastic elements, many **smooth muscle cells**
- **prostatic secretion**: lipids, acid phosphatase, proteolytic enzymes, citric acid, fibrinolysin (liquifies semen)



## Accessory genital glands - Prostate gland 2

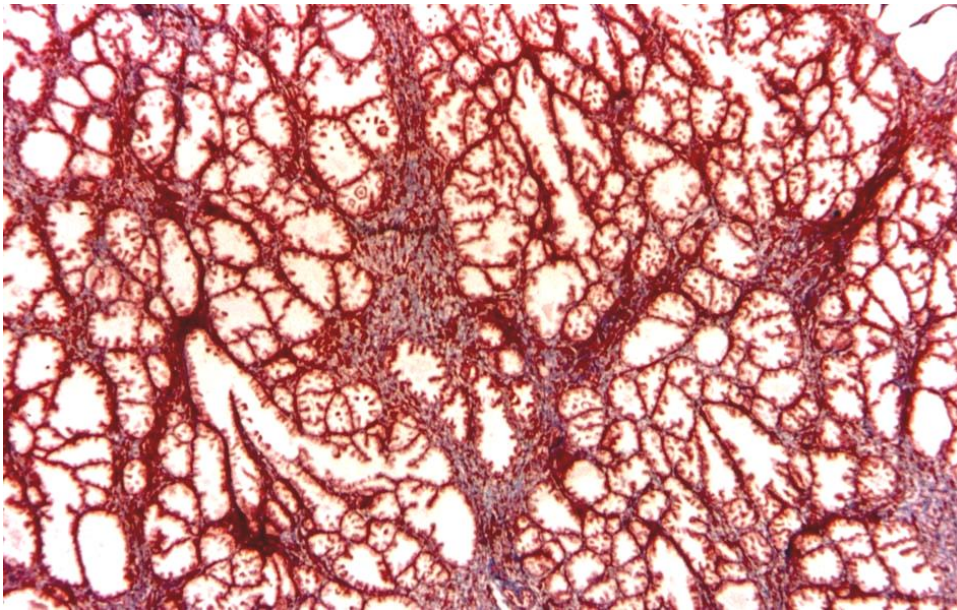

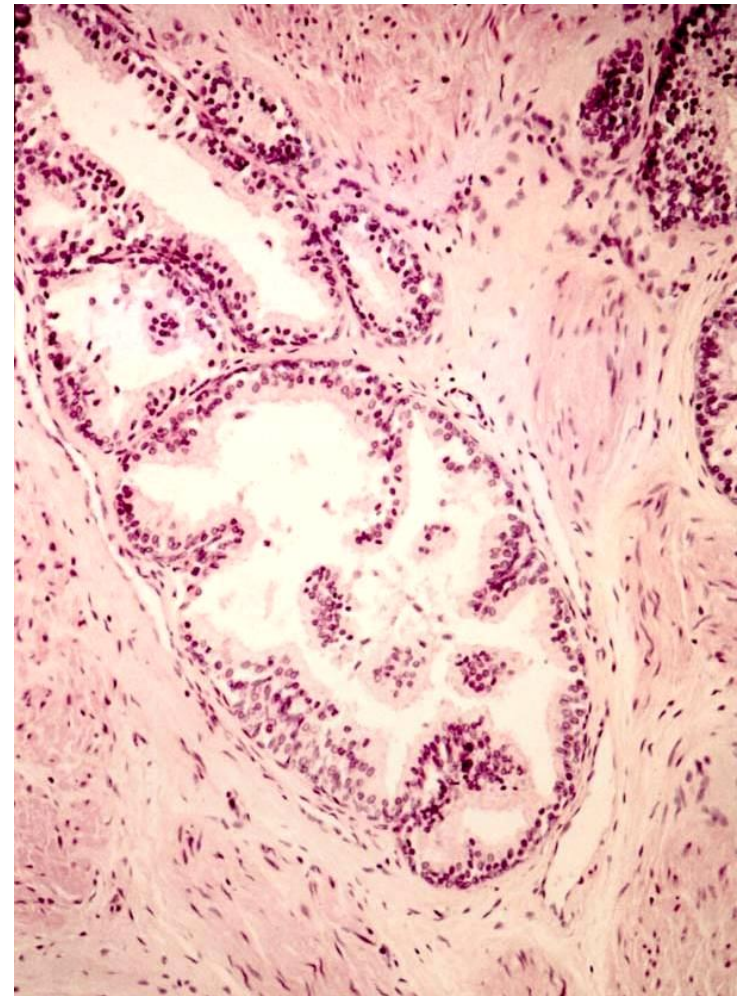

**Corpora amylacea**  
= prostate concretions

- increase with age
- may calcify
- size even 1 mm

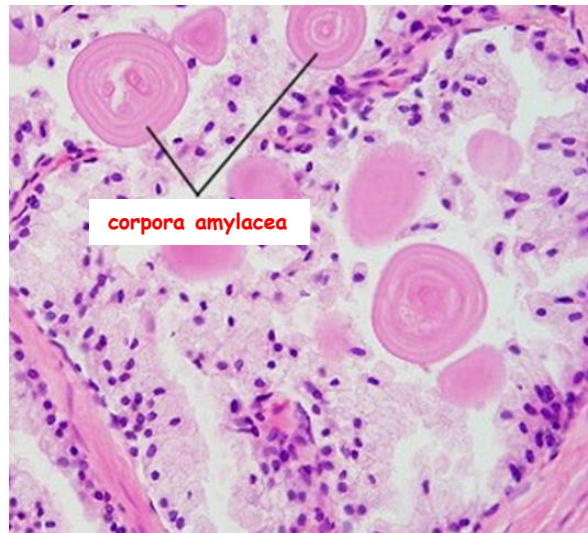

# Accessory genital glands - Prostate gland 3



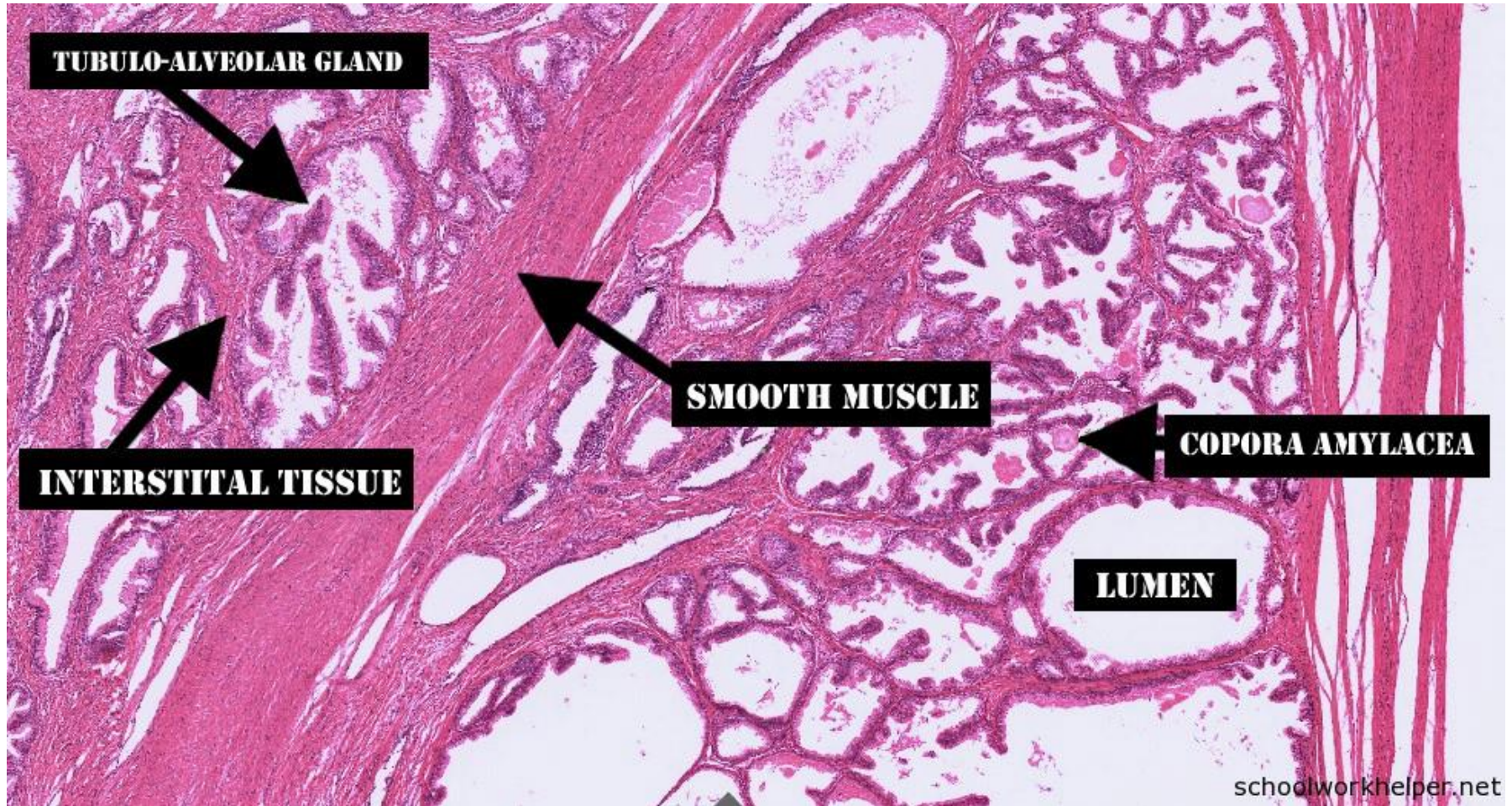

# Accessory genital glands - Bulbourethral glands

## Lateral view

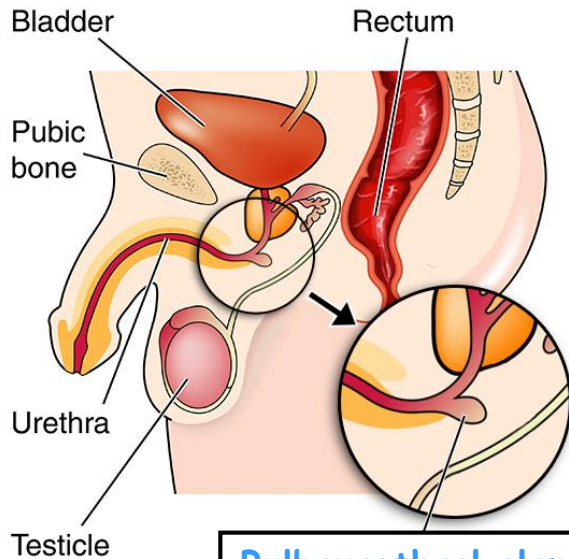

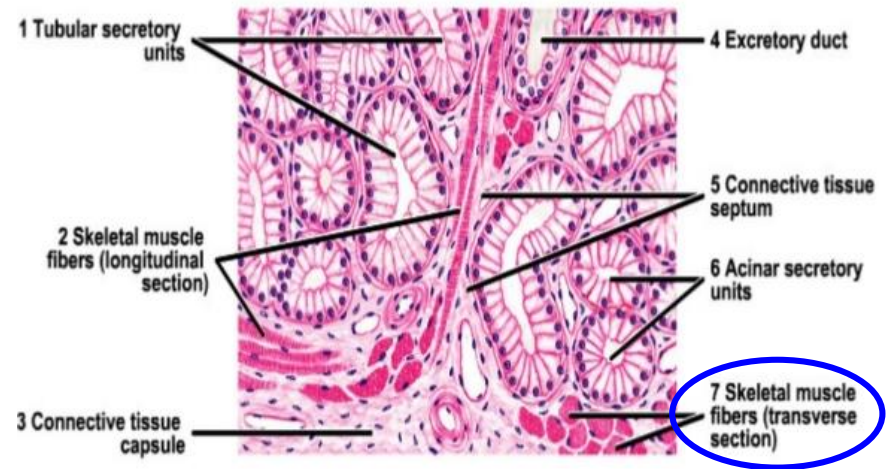

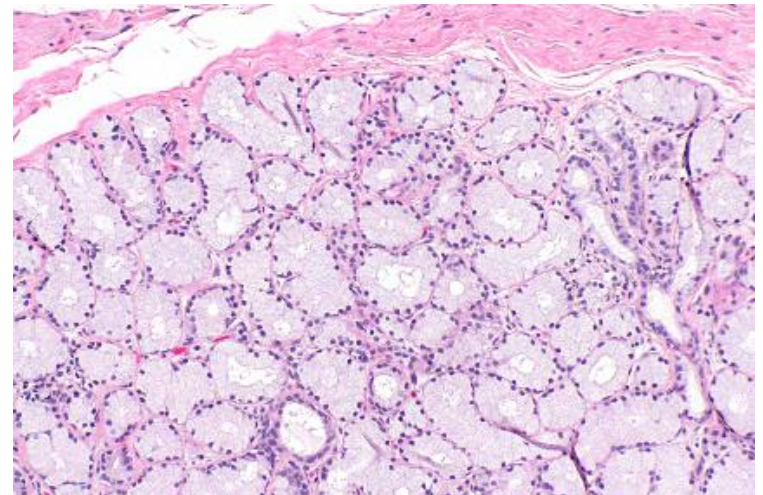

- small - 3 to 5 mm
- at the root of the penis
- **lobular** structure (septa)
- **tubuloalveolar**
- **skeletal muscle fibers** (derived from urogenital diaphragm)
- **simple cuboidal epithelium**
- lubricating fluid (sialic acid + galactose)

# Penis - 1

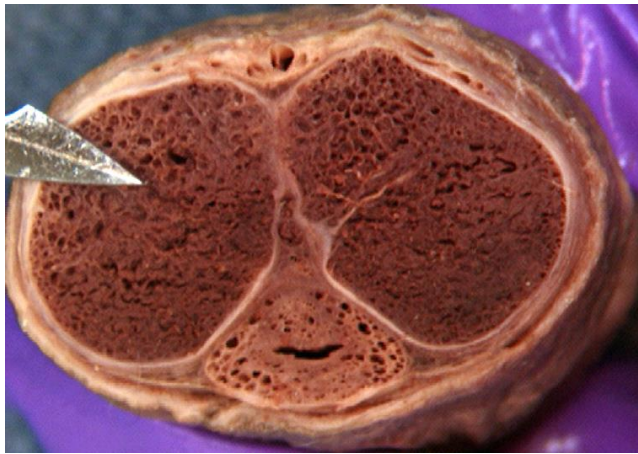

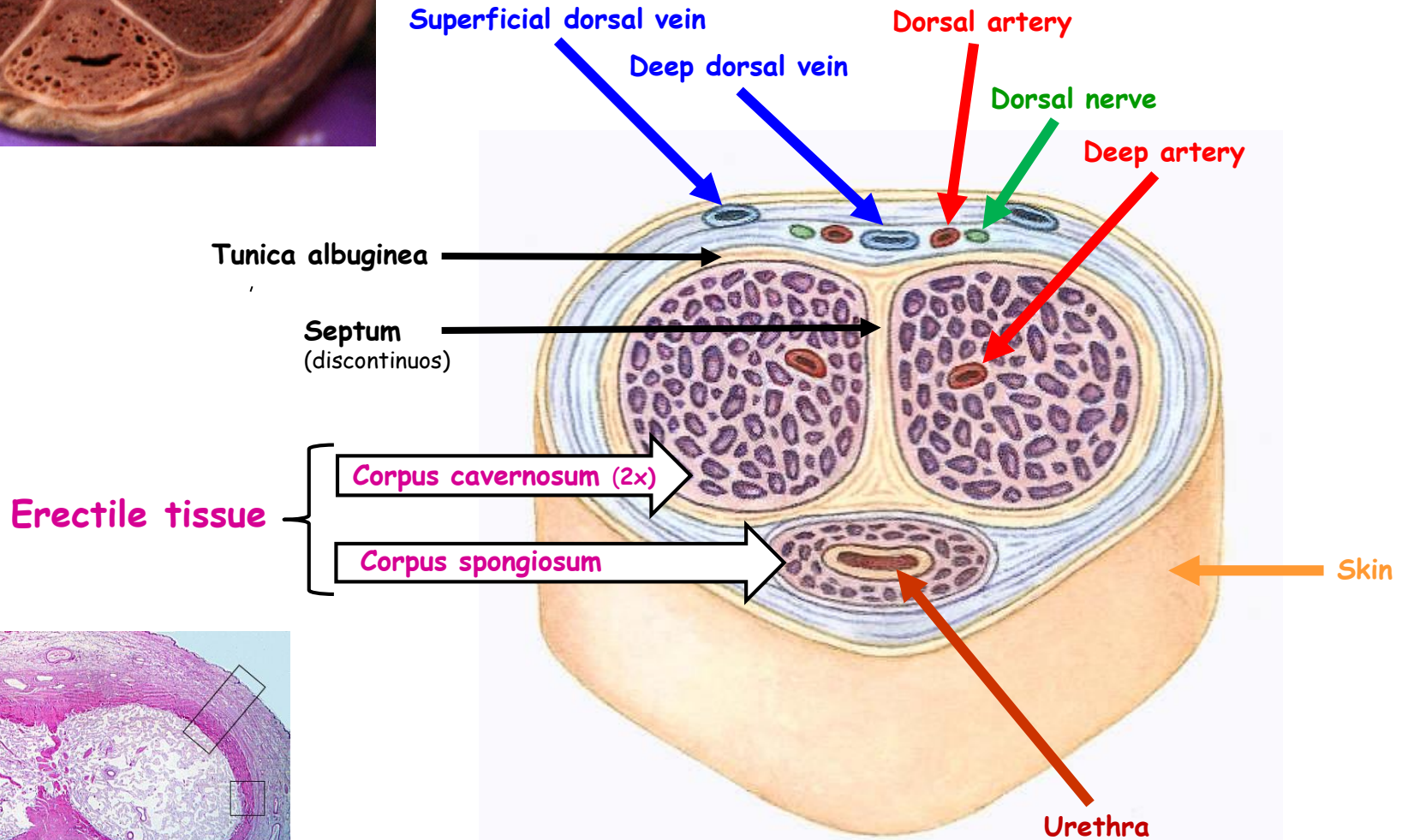

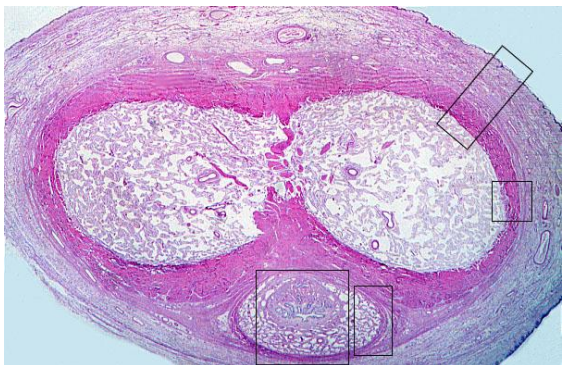

# Penis - 2



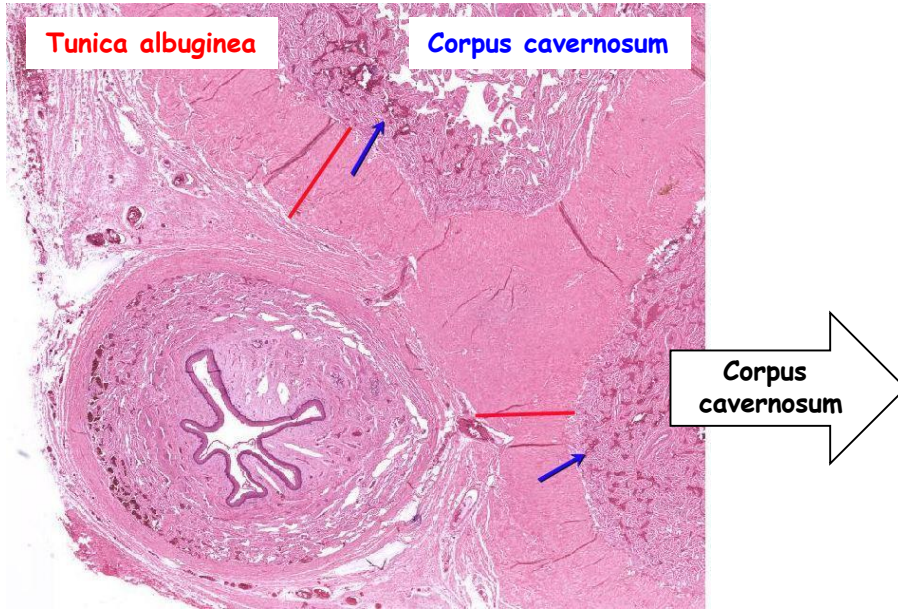

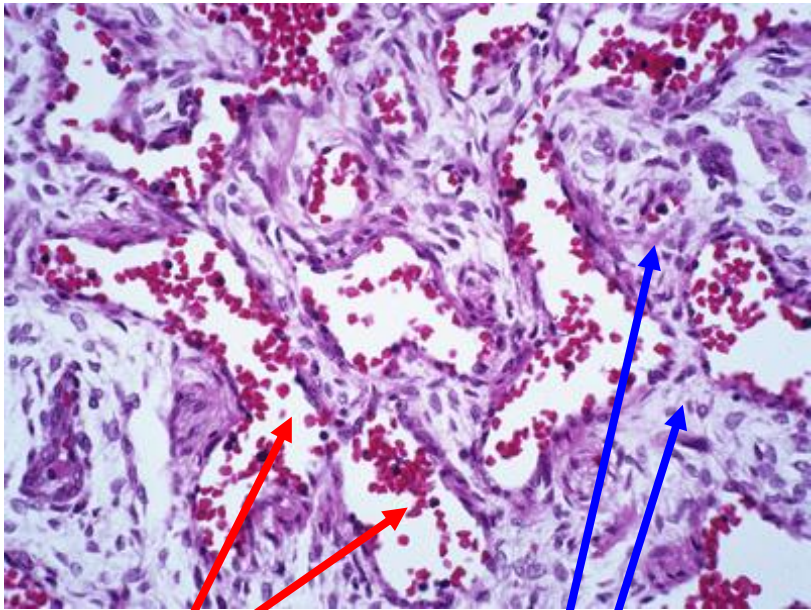

**Vascular spaces**  
 • lined by endothelia

**Trabeculae**  
 • elastic fibers  
 • smooth muscle cells



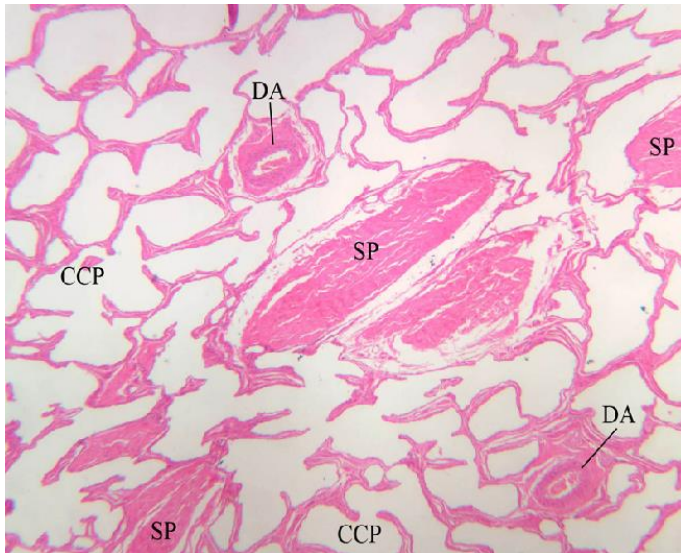

**Capillary plexuses + Helical arteries**

**Deep arteries + Dorsal arteries**



**Thank you for your attention !**

Questions and comments at:  
[ahampl@med.muni.cz](mailto:ahampl@med.muni.cz)