M U N I
M E D

ECHOcardiography

ECHO „windows“ and views. Apical window.

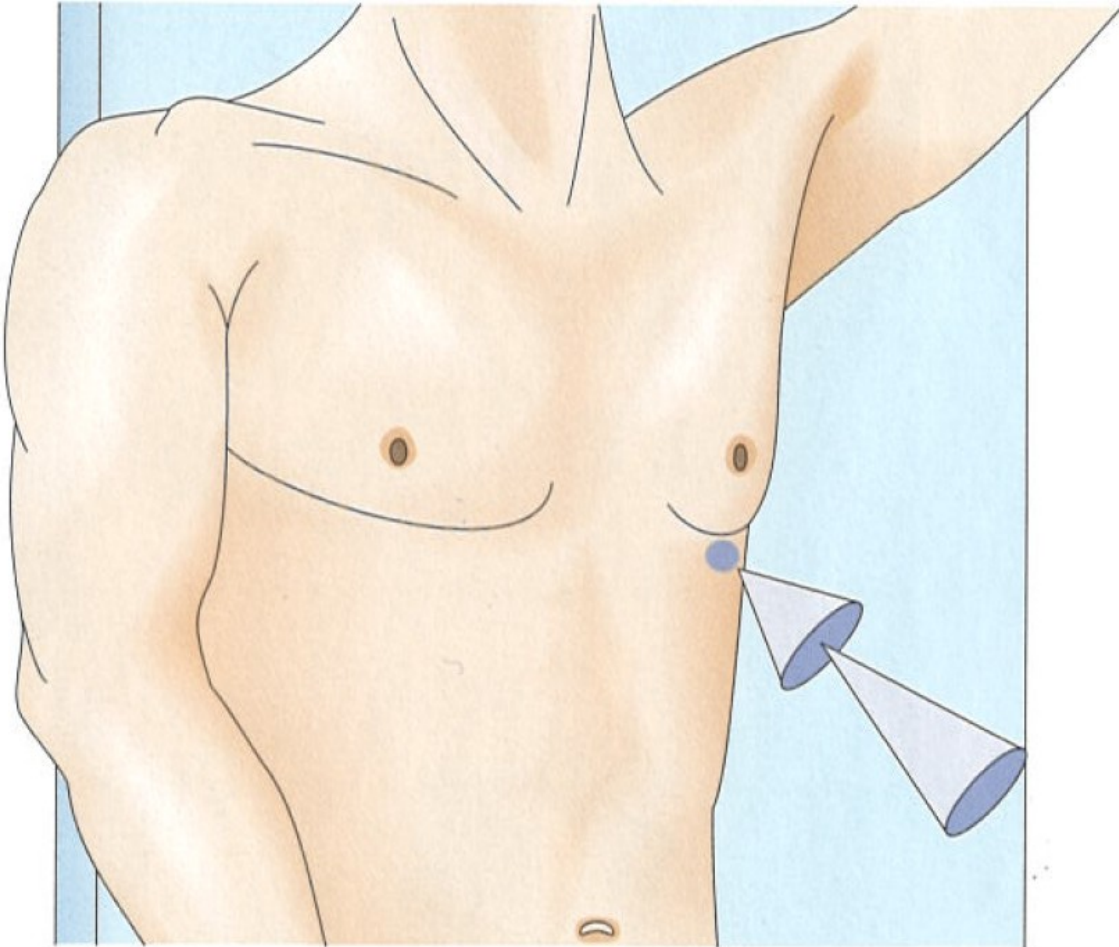

- Short – axis view
 - 2 – chambre view
 - 3 – chambre view
- Long – axis view
 - 4 – chamber view
 - 5 – chambre view

ECHO „windows“ and views. Apical window.

□ Long – axis

view

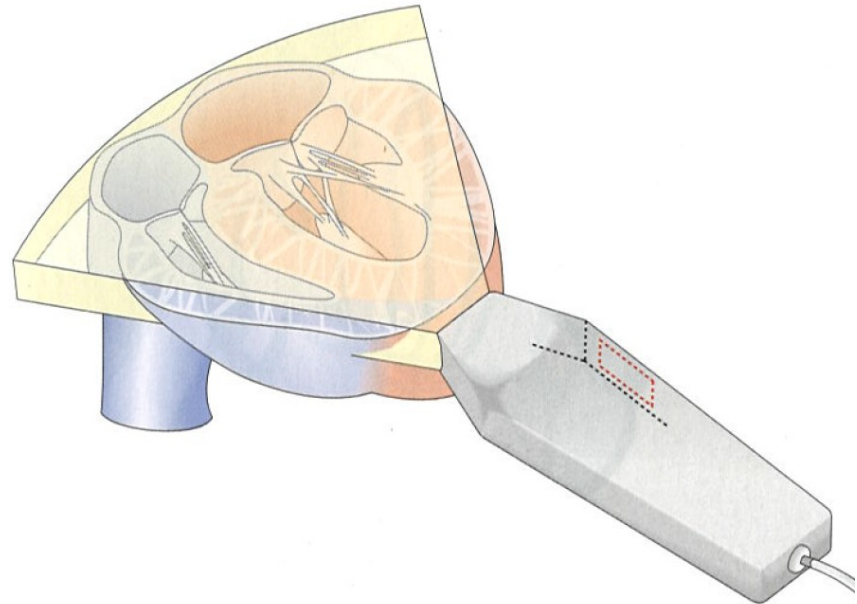

□ Short – axis



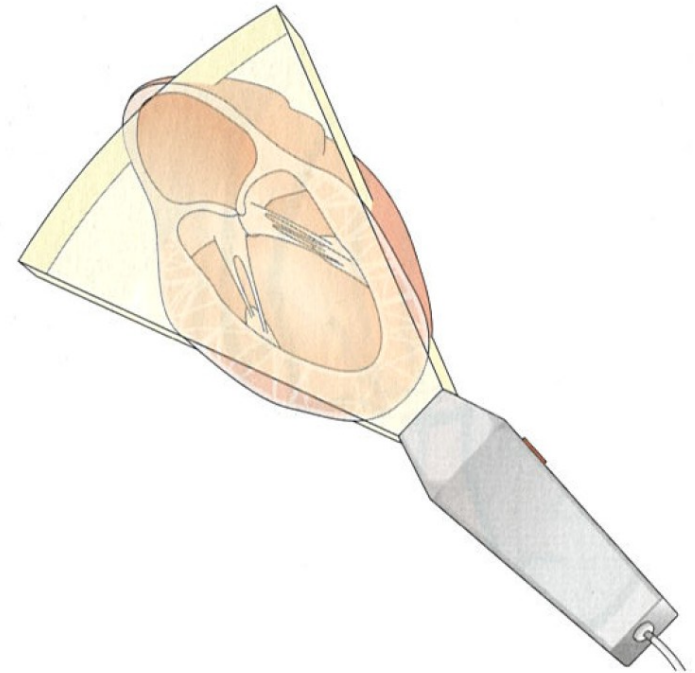

ECHO „windows“ and views. Apical window.

□ Long – axis
view



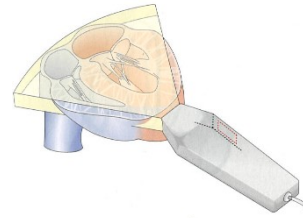

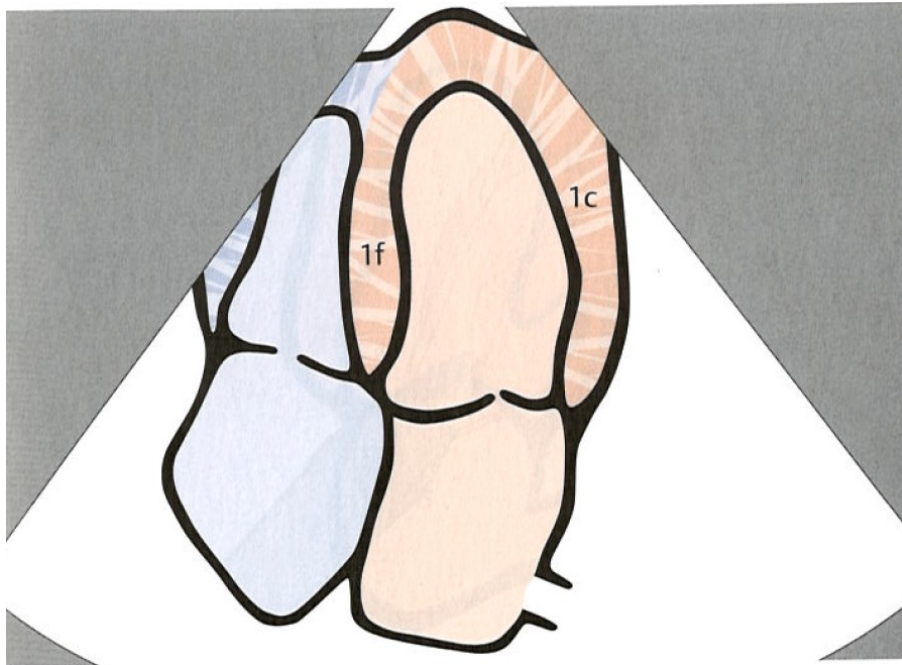

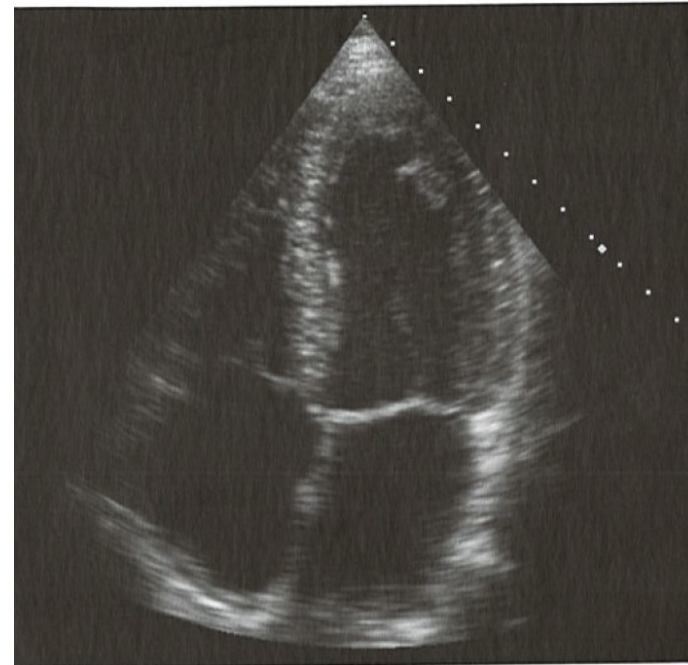

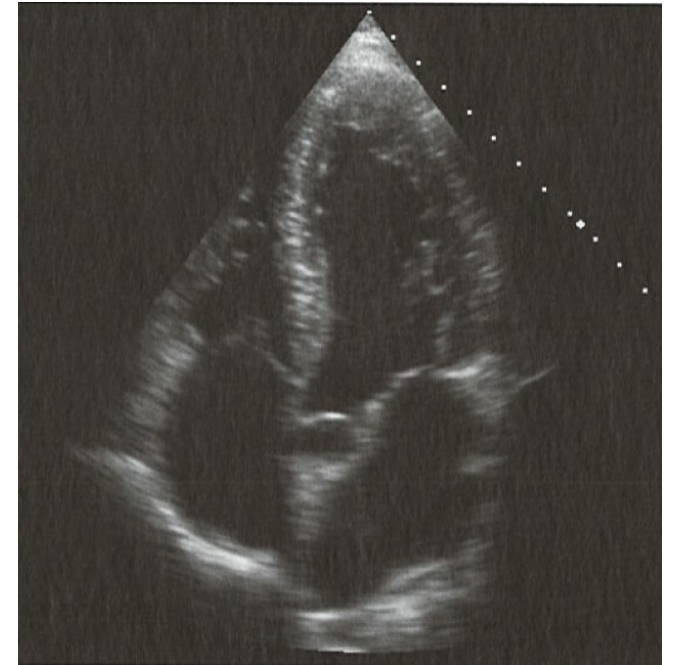

Evaluation of the systolic and diastolic function of the heart

ECHO „windows“ and views. Apical window.

□ Short – axis view



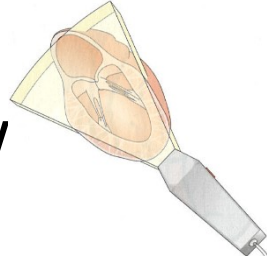

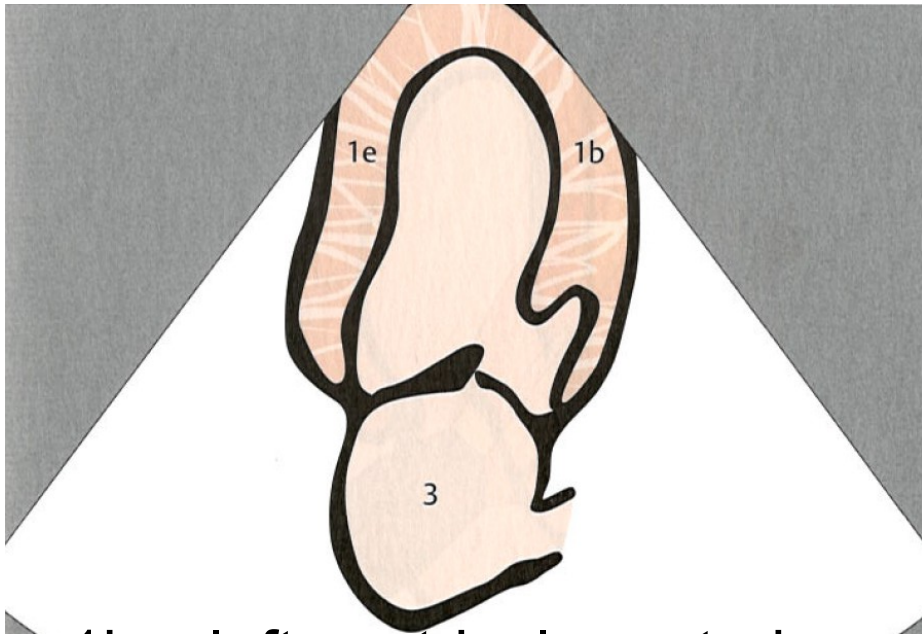

□ 1b – left ventricular anterior wall

□ 1e – left ventricular posterior wall

□ 3 – left atrium



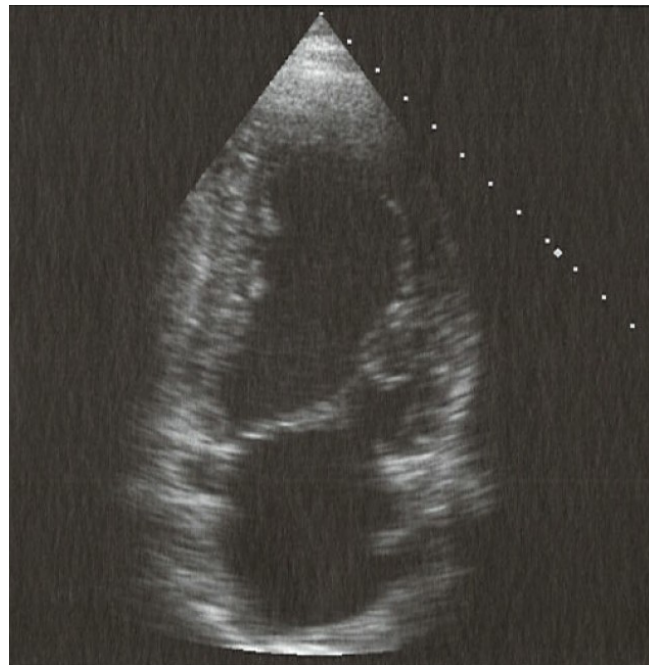

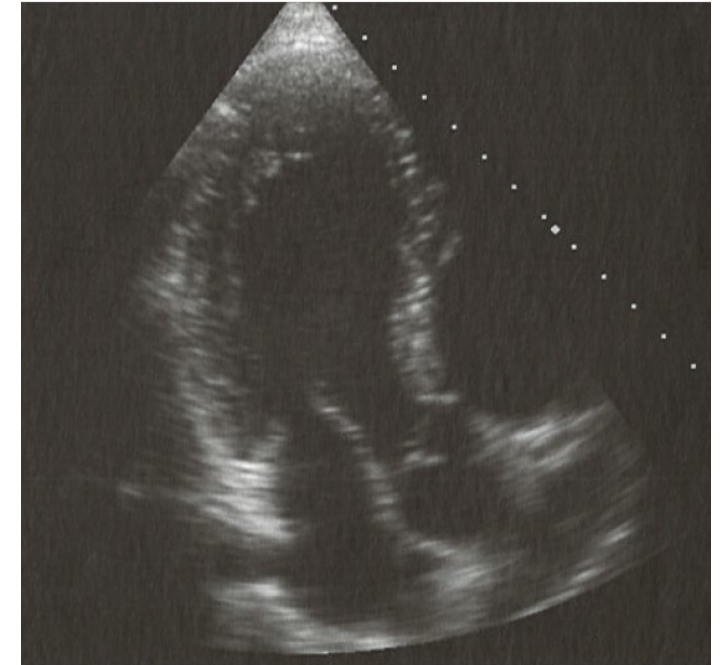

ECHO „windows“ and views. Parasternal window.



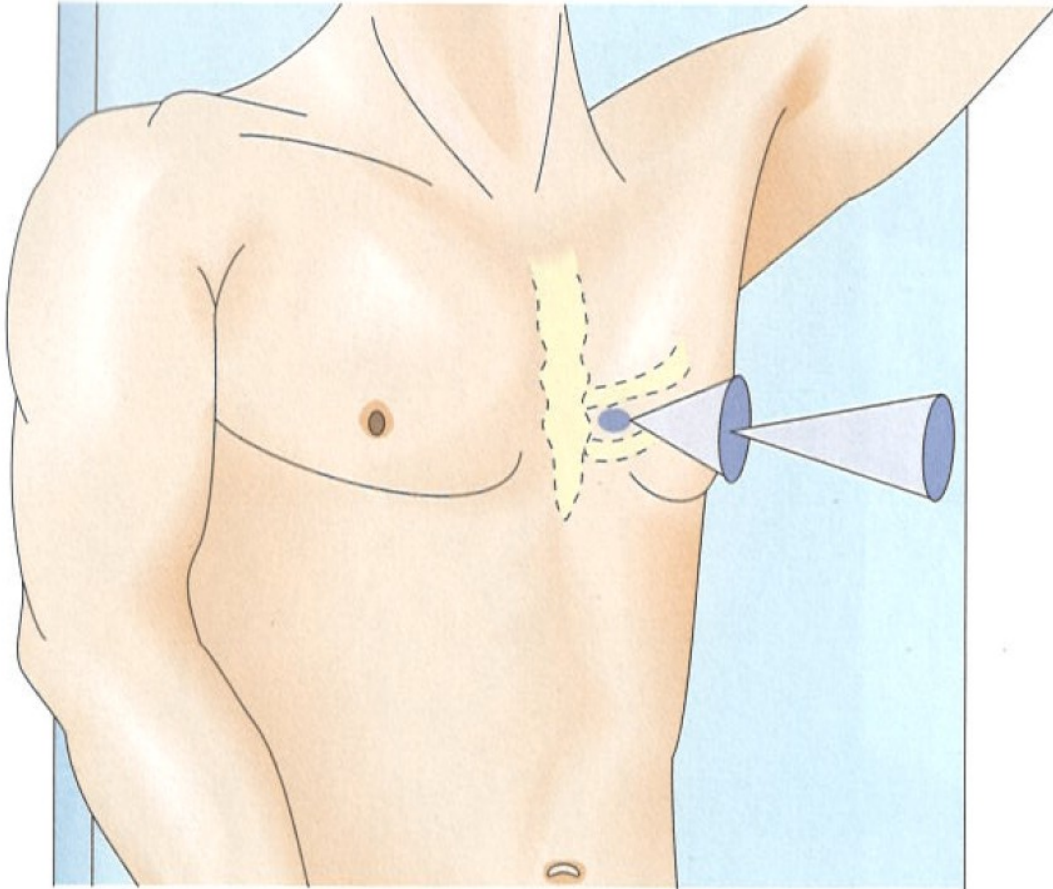

- Short – axis view
- Long – axis view

ECHO „windows“ and views. Parasternal window.

□ Long – axis



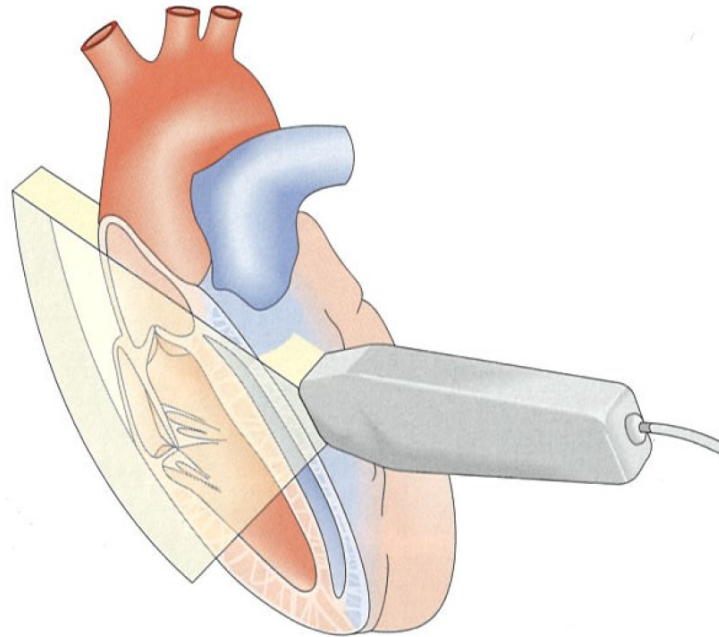

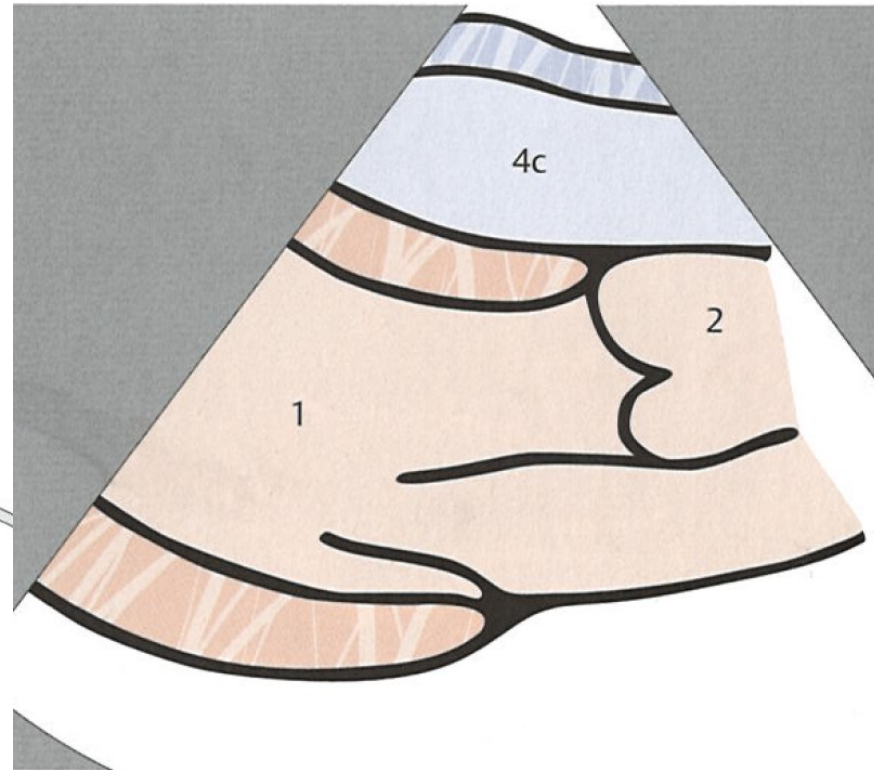

Estimation of the size of the heart



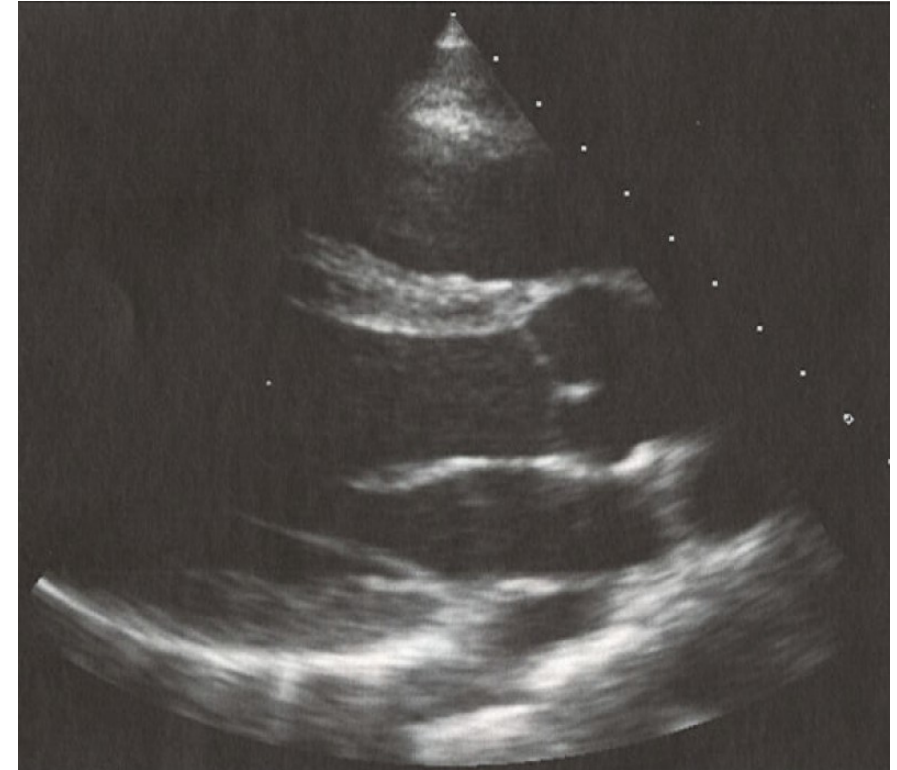

□ 1 – left ventricle

□ 2 – aorta

□ 4c – right ventricle

ECHO „windows“ and views. Parasternal window.

- Short – axis view (Aortic valve)



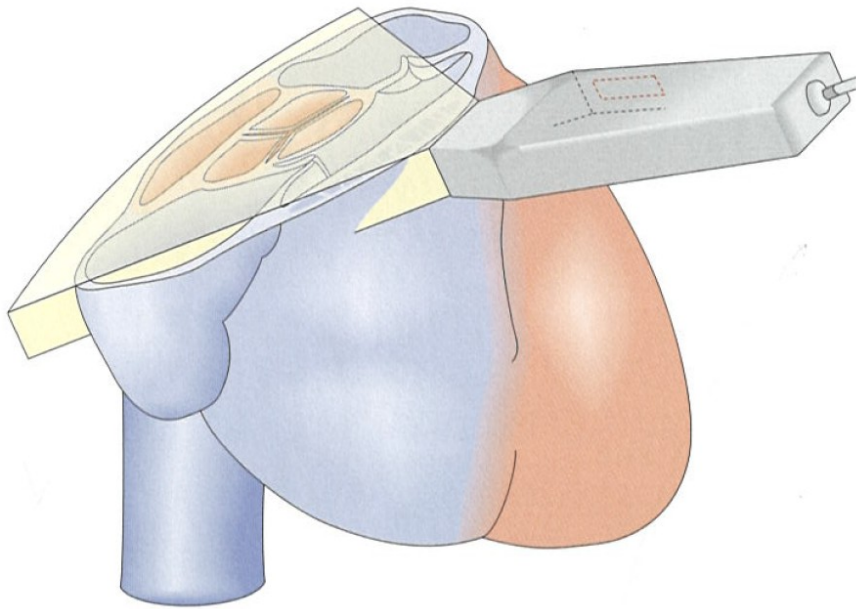

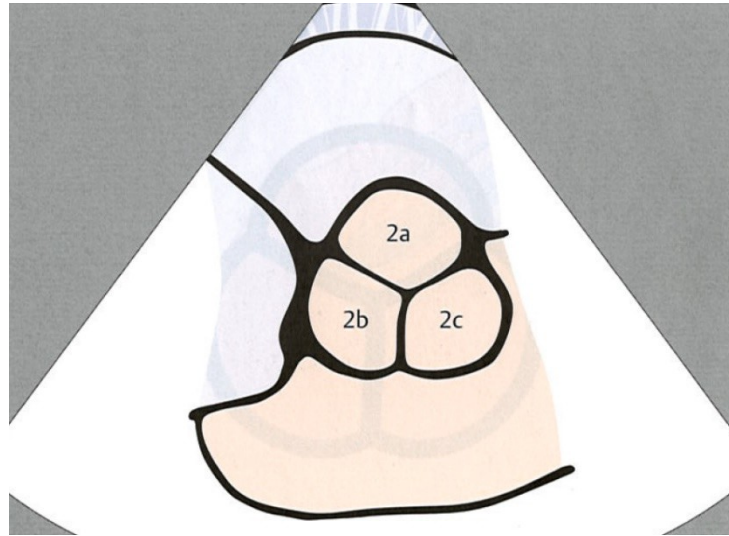

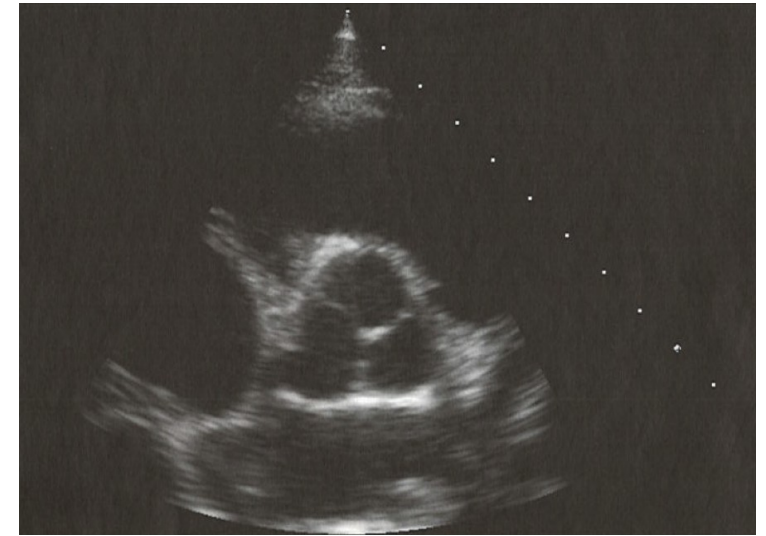

- 2c - left posterior (origin of left coronary)
- 2b - anterior (origin of the right coronary)
- 2a - right posterior

ECHO „windows“ and views. Parasternal window.

- Short – axis view (Mitral valve)



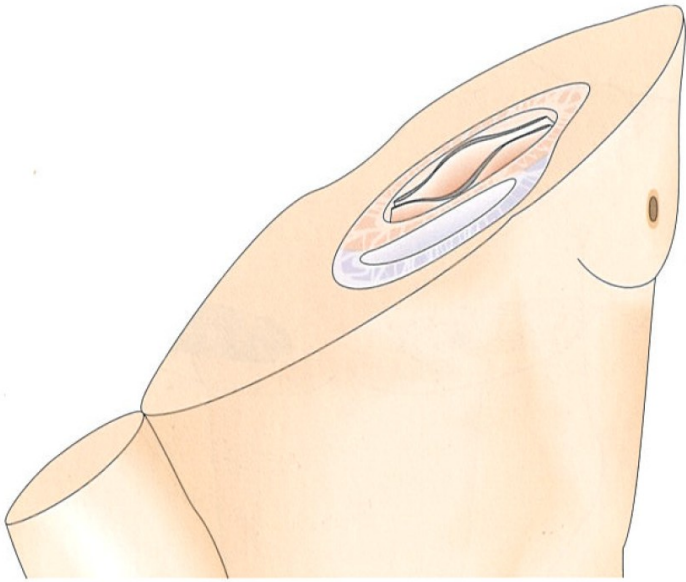

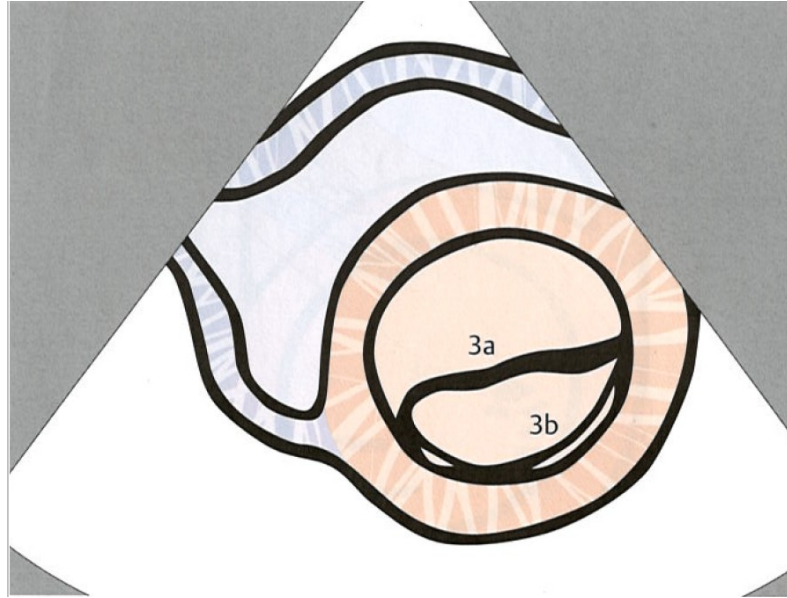

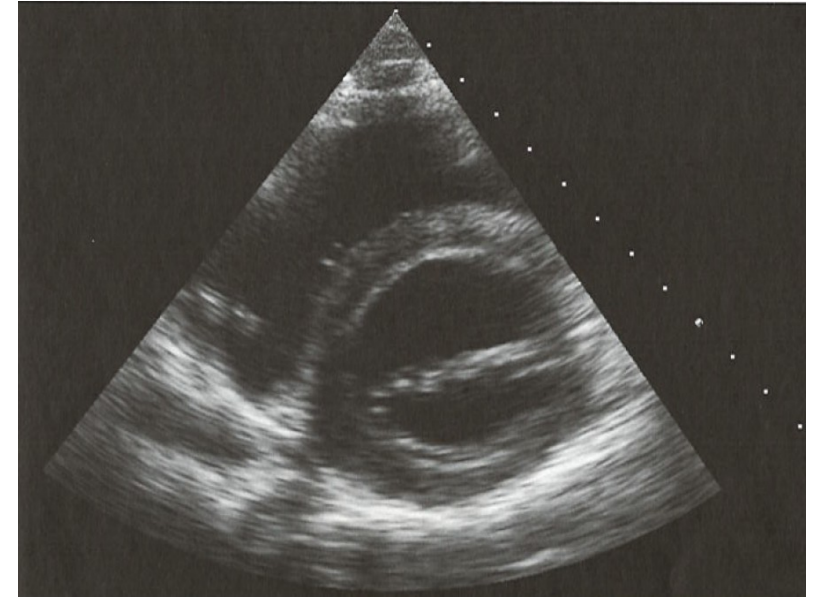

- anteromedial leaflet
- posterolateral leaflet

ECHO „windows“ and views. Suprasternal window.



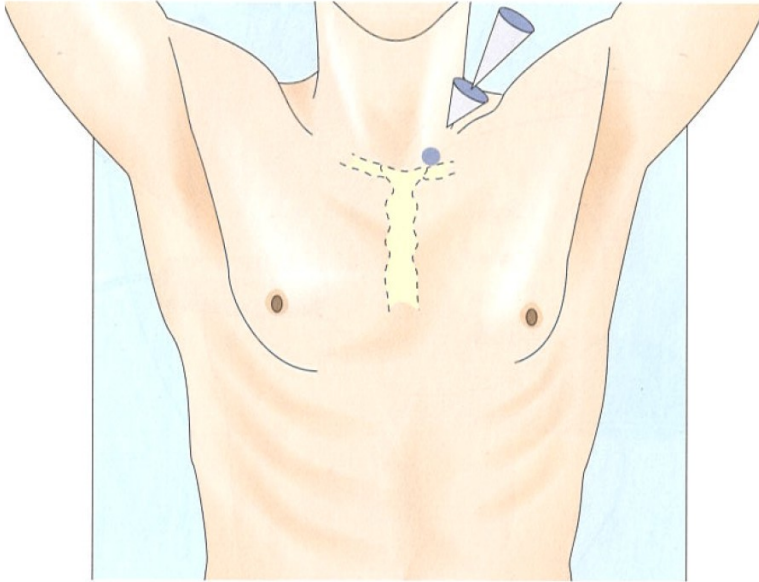

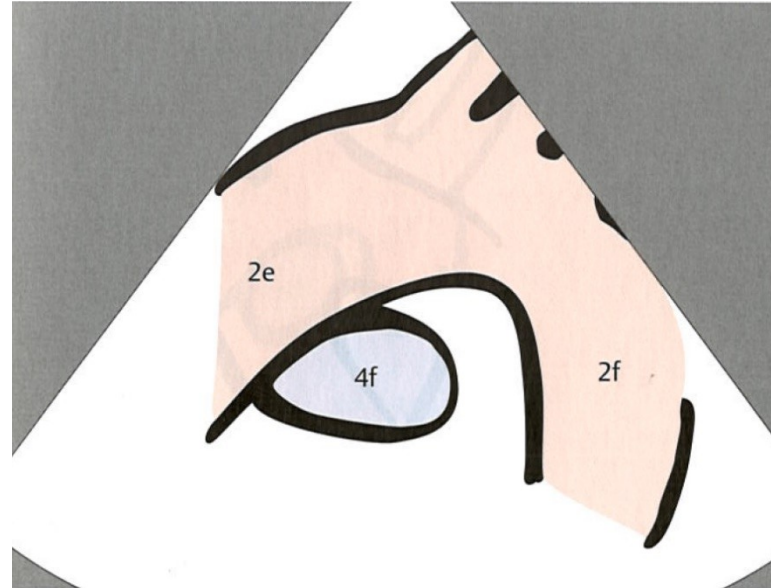

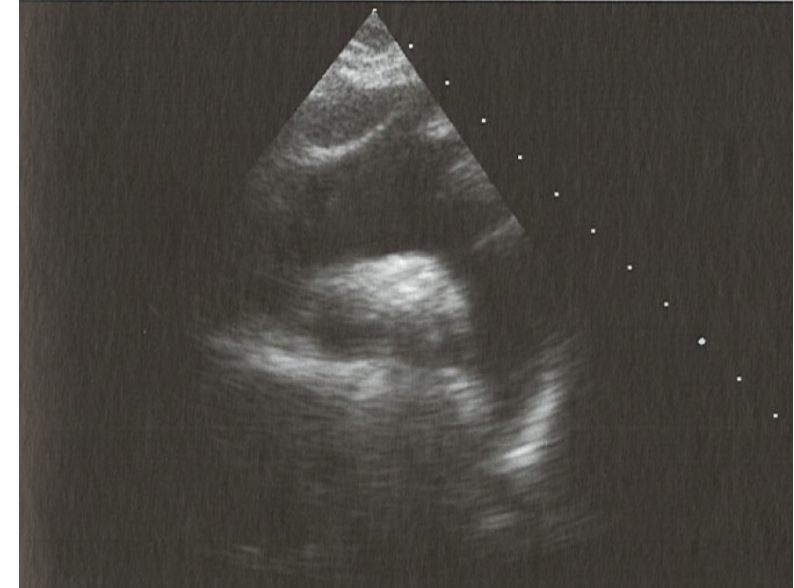

□ 2e – ascending aorta

□ 2f descendent aorta

ECHO „windows“ and views. Subcostal window.



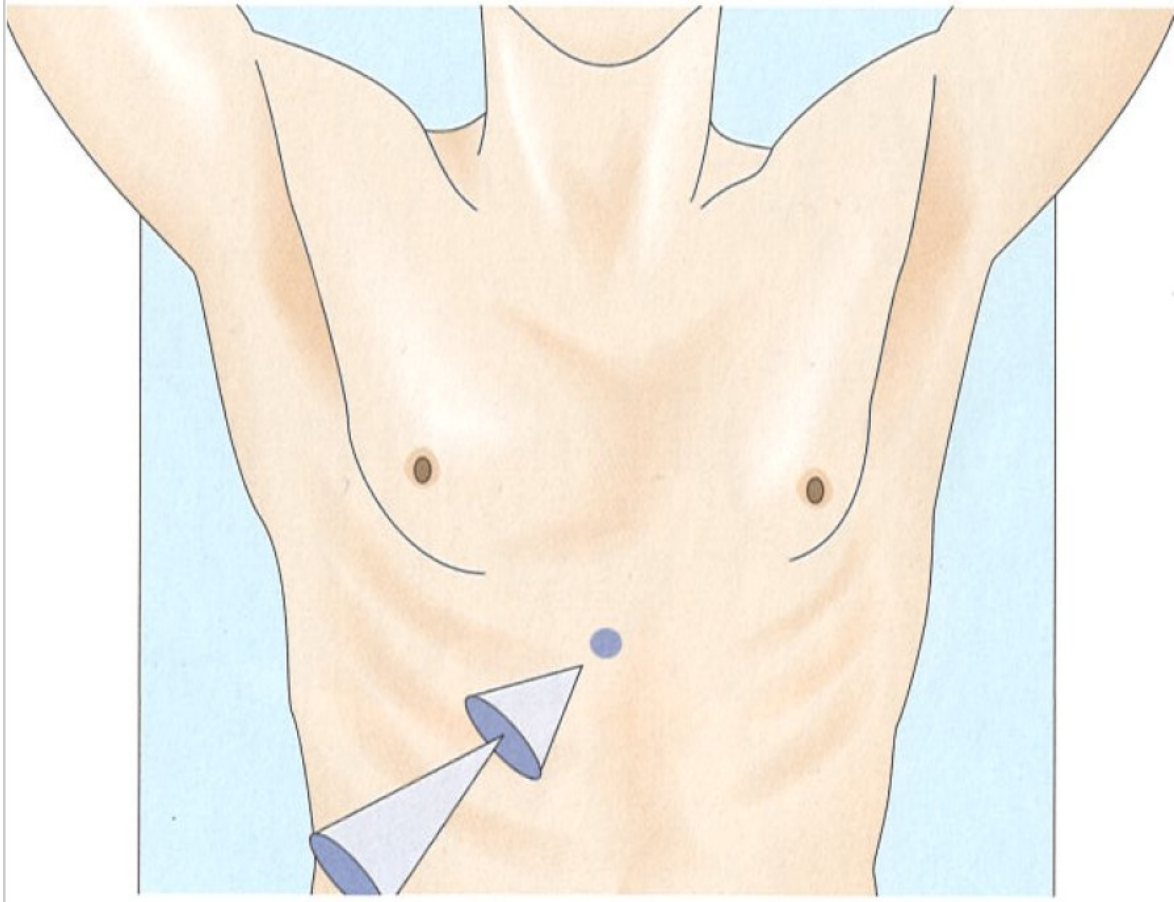

Probe position and slope



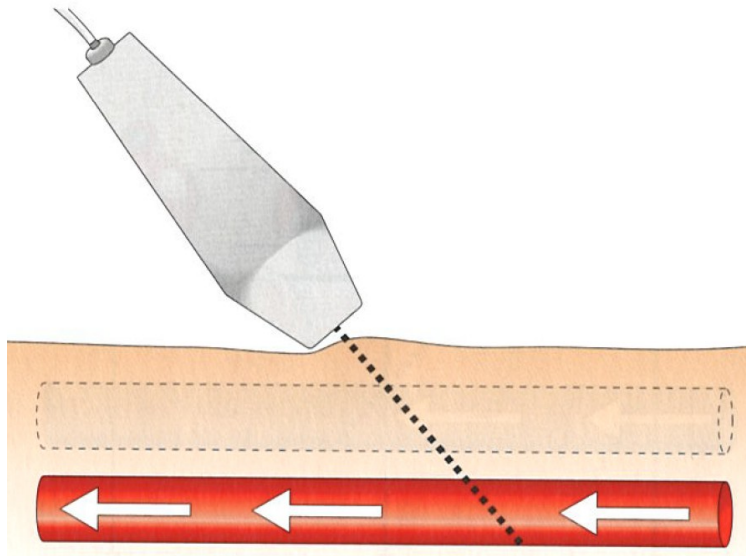

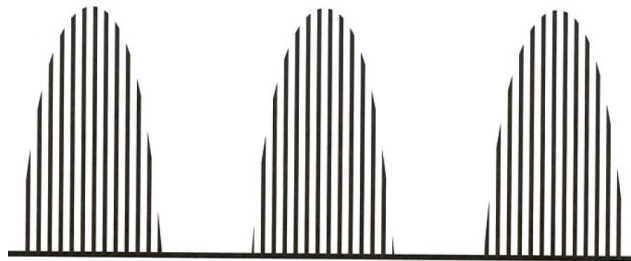

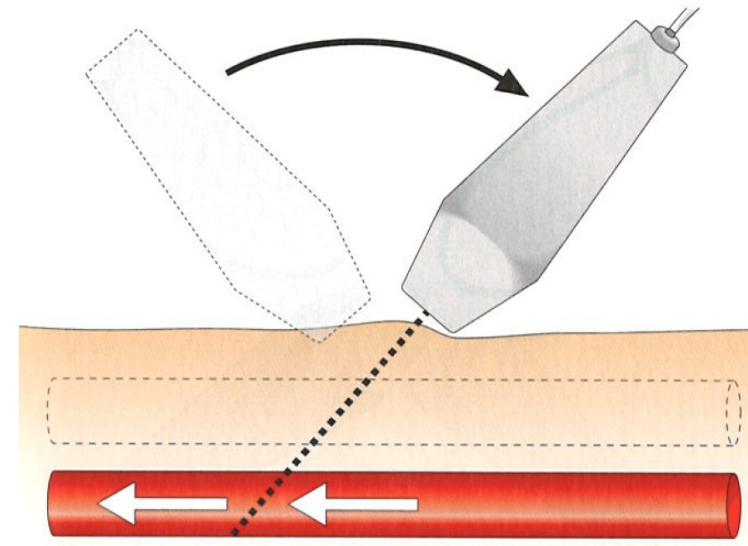

ECHO. Record.

