MUNI MED

Embryology III PERIMPLANTATION DEVELOPMENT

autumn 2024

Preparing uterine tissue for implantation

Zuzana Holubcová Department of Histology and Embryology zholub@med.muni.cz

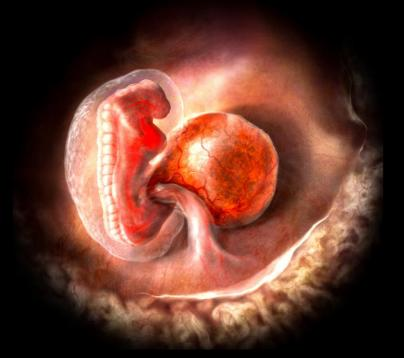

Menstrual cycle

= cyclical endometrial tissue turnover and rejuvenation

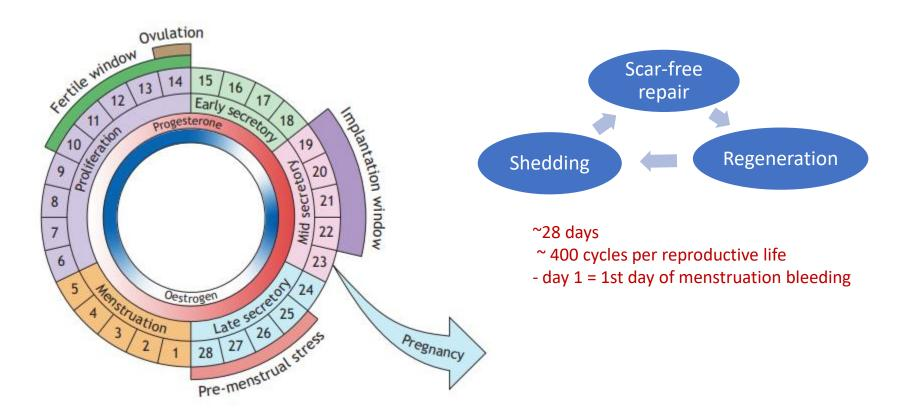

Endometrial remodelling

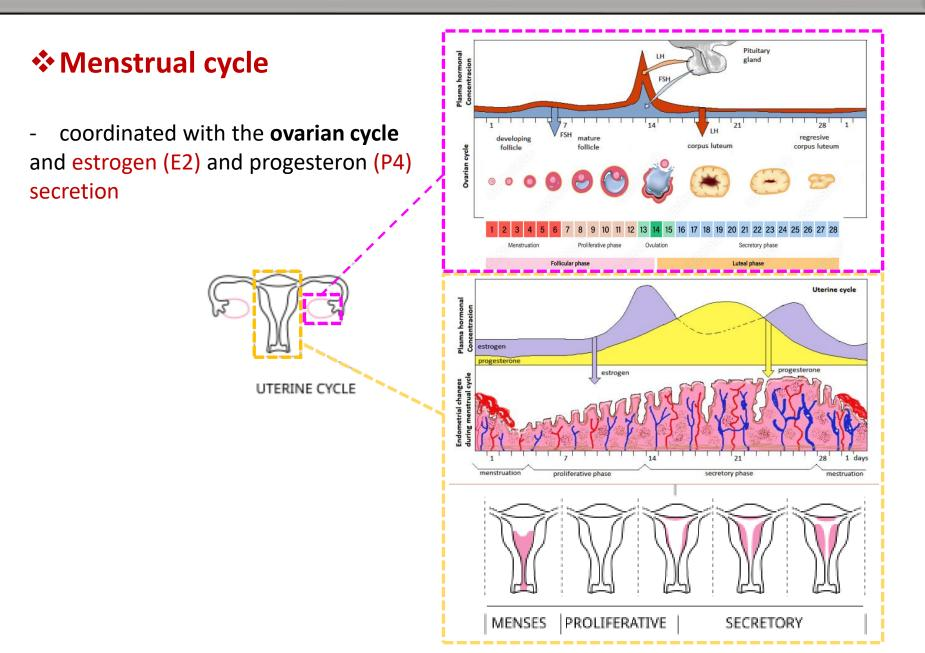

Cyclic endometrial changes

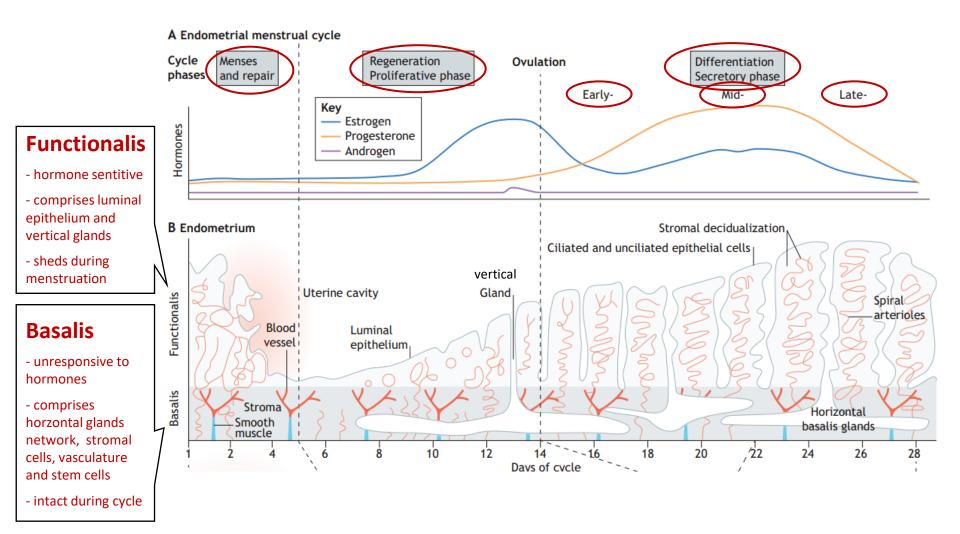

Cyclic endometrial changes

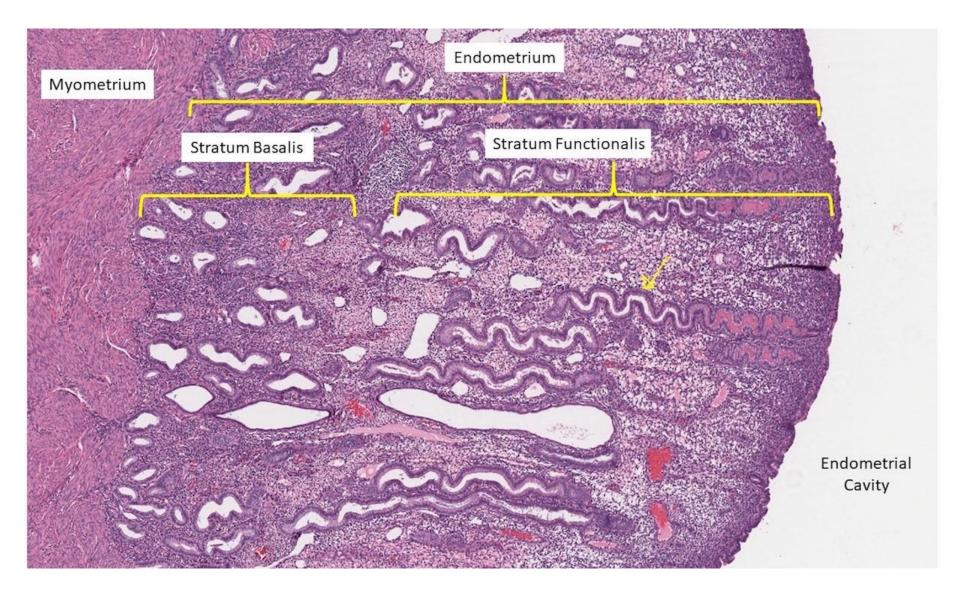

- tissue shedding, bleeding, and rapid <u>scar-free</u> repair (~48 hours) of zona functionalis of endometrium
- highly regulated inflammatory response to P4 withdrawal
- absence of anti-luteolytic signal hCG

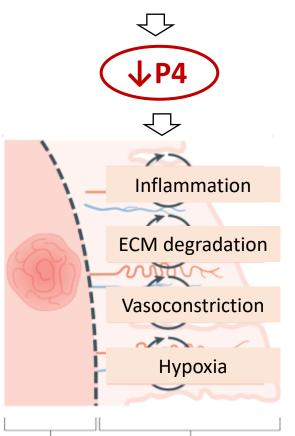

Endometrium

Myometrium

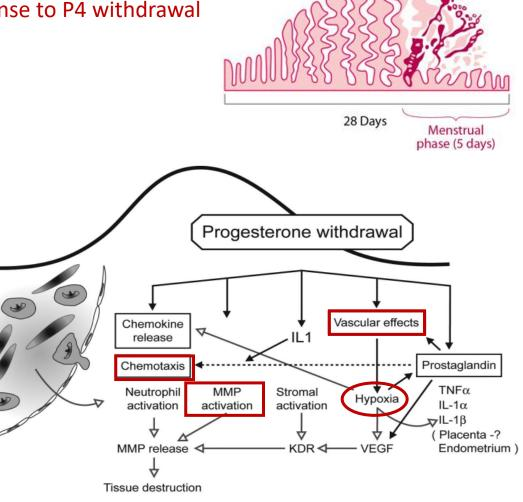

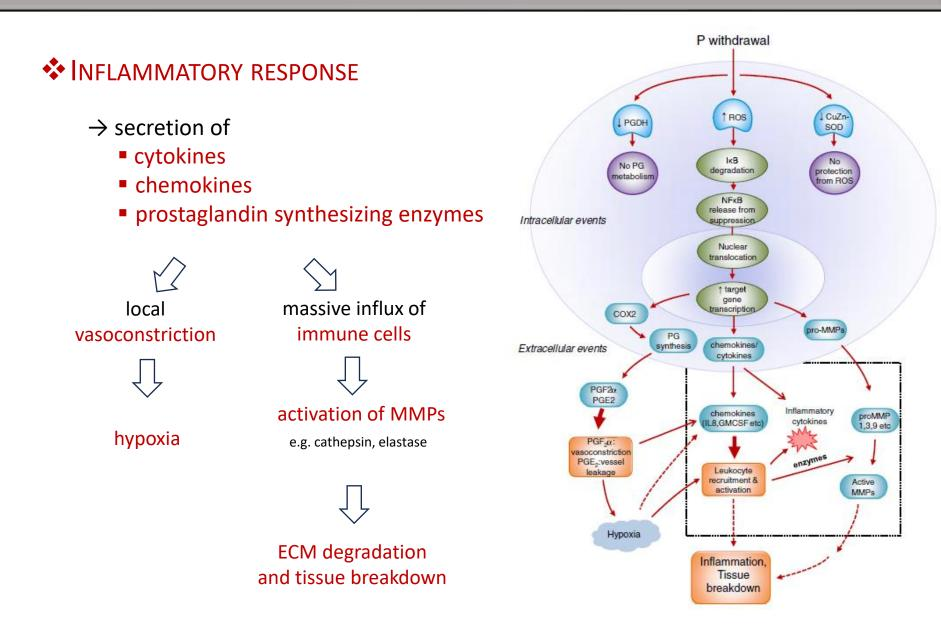

- caused by local vasonstriction
- hypoxia-induced stabilization of HIF-1a physiologically drives endometrial repair after shedding

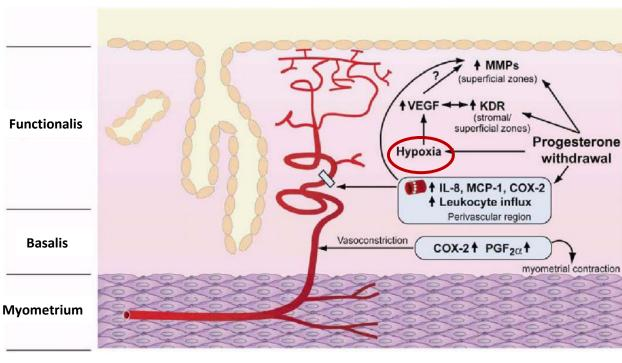

nature COMMUNICATION

ARTICLE

menstruation

Hilary O.D. Critchley

Hypoxia and hypoxia inducible factor-1 α are required for normal endometrial repair during

Jacqueline A. Maybin 🕲 ¹, Alison A. Murray¹, Philippa T.K. Saunders 🕲 ², Nikhil Hirani², Peter Carmeliet³ &

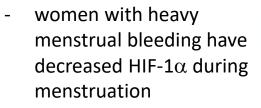

genetic and _ pharmacological reduction of endometrial HIF-1 α in mice causes prolonged menstrual bleeding



Maybin et al 2021

Hilary Critchley

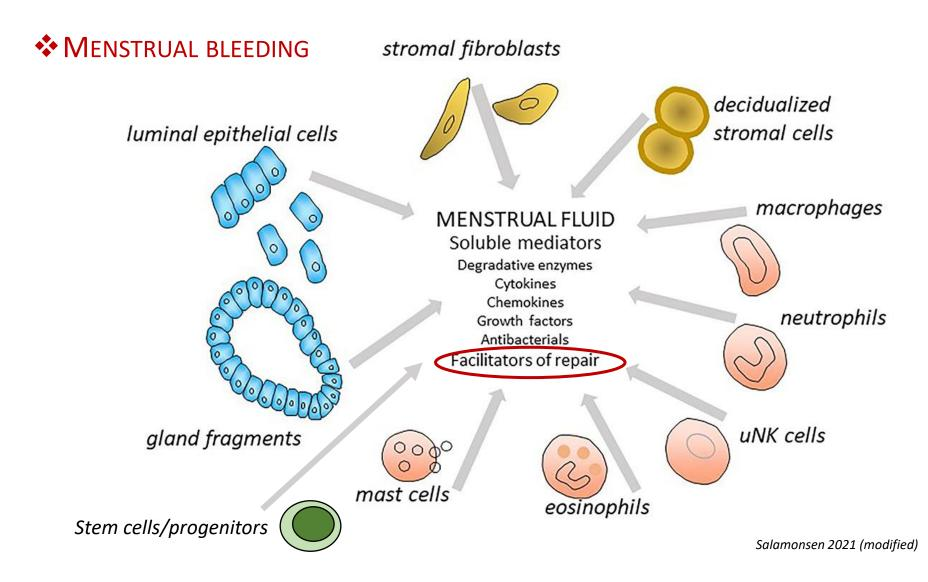

- menstrual fluid environment + preservation of *basalis* \rightarrow <u>no scarring</u>

ENDOMETRIAL REPAIR

- the restoration of an intact epithelial layer
- re-epithelialization of denuded areas occurs simultaneously with tissue breakdown and is completed within ~48 hours of initiation of shedding
- **no scarring** due to preservation of *basalis*
- resurfacing of luminal epithelium
- angiogenesis in sub-epithelial stroma
- 3) repair of damaged transverse arteries

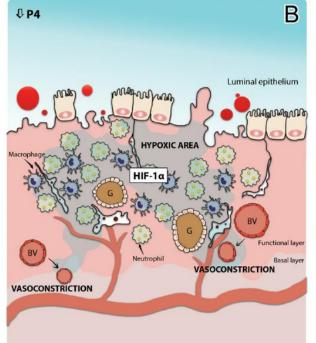

ENDOMETRIAL BREAKDOWN ENDOMETRIAL REPAIR

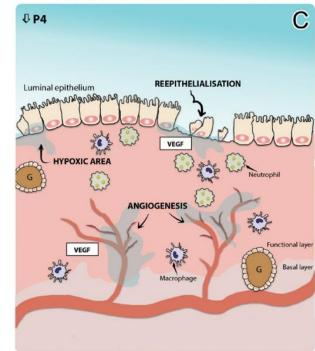

Martinez Aguilar et al 2020

ENDOMETRIAL REPAIR

Luminal epithelium resurfacing

← migration of epithelial cell progenitors from exposed horizontal endometrial glands in *basalis*

 \leftarrow stomal cell transformation to luminal epithelium = MESENCHYMAL-TO-EPITHELIAL **TRANSITION (MET)**

EMT

MET

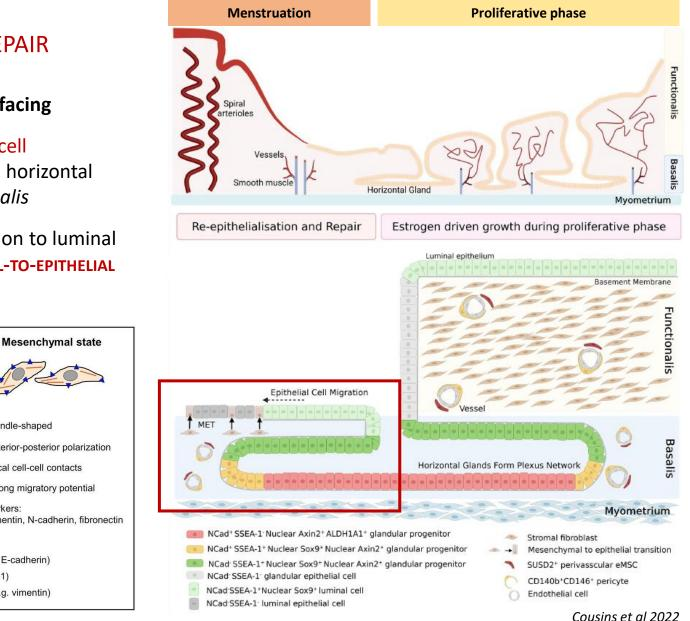

Polygonal/ columnar shape

- Apico-basolateral polarization
- Strong cell-cell adhesion

Epithelial state

- Limited migratory potential
- Markers: E-cadherin, certain cytokeratins, occludin, claudin

Spindle-shaped

- Anterior-posterior polarization
- Focal cell-cell contacts
- Strong migratory potential
- Markers: Vimentin, N-cadherin, fibronectin
- Basolateral markers (e.g. E-cadherin) Apical markers (e.g. Muc-1)
- Mesenchymal markers (e.g. vimentin)

- post-menopausal period (starts ~ day 4, last ~ 10 days)
- increase of endometrial linning thickness (from ~ 0.5 mm to ~ 7-8 mm)
- rapid regrow and regeneration of functional layer due to massive cellular proliferation
- activation of growth factor signaling pathways, high vascular perfusion, and transient tissue edema
- positional proliferation, cell specification, and angiogenesis
- can occur only once the epithelial surface is covered

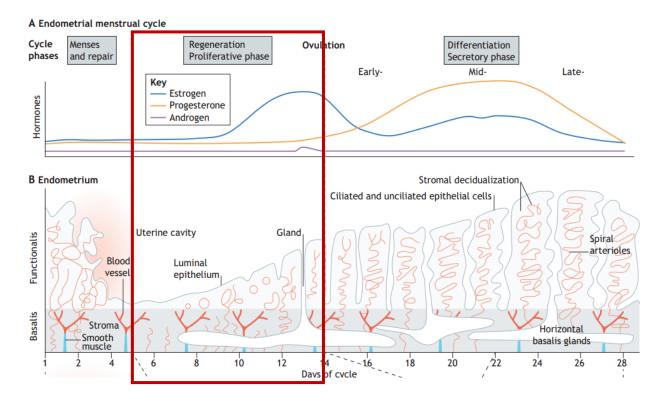

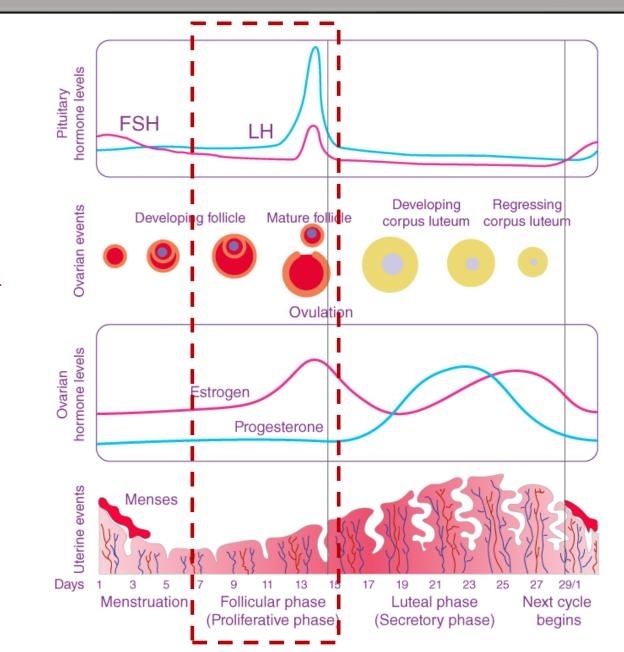

- E2-dependent

- E2-receptor present in epithelial and stromal part)
- + role of androgens

(initiate gland reformation)

- E2 induces cell proliferation and expression of P4 receptor

 \rightarrow endometrium

thickening and priming

for the structural changes that will undergo during the secretory phase

UTERINE STEM CELLS

- rare clonogenic population with high proliferative potential
- capable of self-renewal and differentiation to one or more lineages of specialized tissue cells
- reside predominantly in *basalis* endometrial layer (epithelial + stromal compartment)
 - Epithelial progenitors → glandular epithelium
 - Endometrial mesenchymal stem cells (eMSCs) → stromal and endothelial cells
 - Side population (SP) cells \rightarrow epithelial, stromal, and endothelial cells

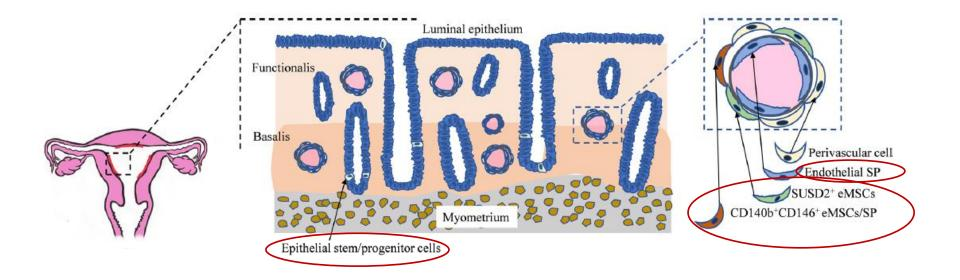

UTERINE STEM CELLS

- essential for endometrial, stromal and vascular regeneration following menstruation and parturition
- distinct populations giving rise to different endometrial cell types, multizonal differentiation hierarchy
- repopulate *functionalis* and generate proangiogenic and paracrine factors promoting angiogenesis and immunosuppression
- dysregulated function leads to cancer

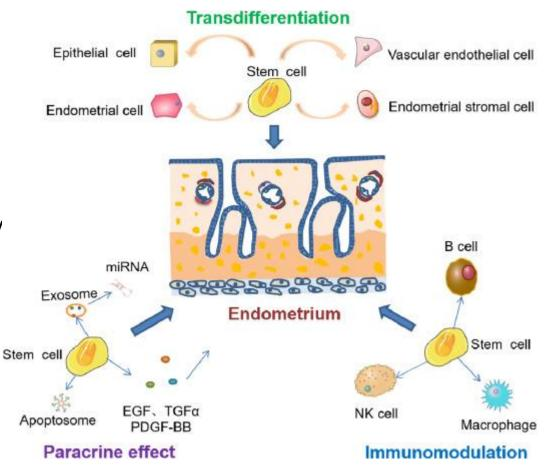

LYMPHOID AGGREGATES

- reside in the basal endometrial layer
- clumps of several hundreds of immune cells
- core of B-cells surrounded by a circle of T-cells and a halo of macrophages
- established in each cycle by the recruitment of circulating immune cells
- regulate spatial responsiveness of endometrial tissue to ovarian hormones

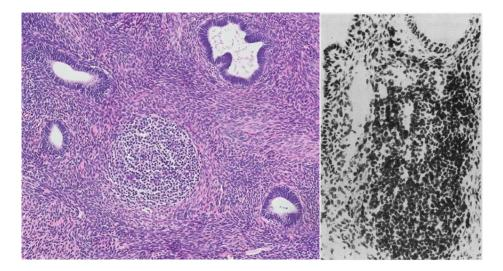

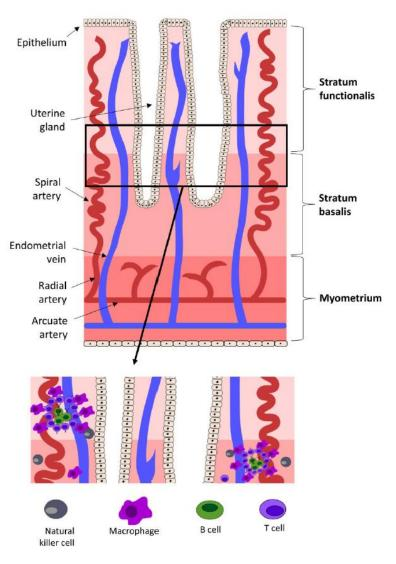

- cellular specification and tissue patterning in endometrial tissue

- Cytokine and morphogen gradient:
- INFγ secreted by activated T-cells residing in lymphoid aggregates is a potent inhibitor of estrogen and P4 signaling and cellular proliferation
- WNT signaling (WNT7A) expressed predominantly in luminal epithelium promotes ciliogenesis in response to estrogen
- $\rightarrow\,$ cyclic tissue remodeling restricted to superficial layer
- \rightarrow spatial patterning for P4 action in the secretory phase
- elevated replication stress and senescence markers in epithelial and stromal cells are associated with pathologically thin endometrium, E2 resistance and implantation failure

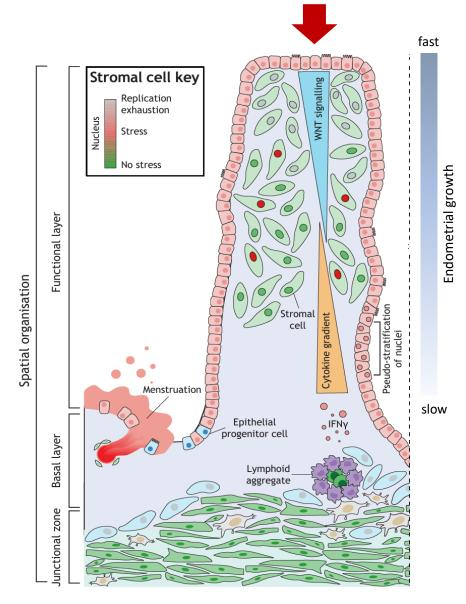

- post-ovulation stage (~ day 14-day 28)
- Ovulation \rightarrow rapid drop of estrogen production (\downarrow E2)
 - \rightarrow secretion of progesteron by corpus luteum (\uparrow P4), peaks in mid secretory phase (+7-8 days)

Features:

- \downarrow endometrial cell proliferation
- \uparrow adhesive capacity of epithelial cells
- ↑ glandular secretion
- differentiation of stromal cells
- development of spiral arteries
- stromal edema
- stem cell recruitment
- influx of immune cells

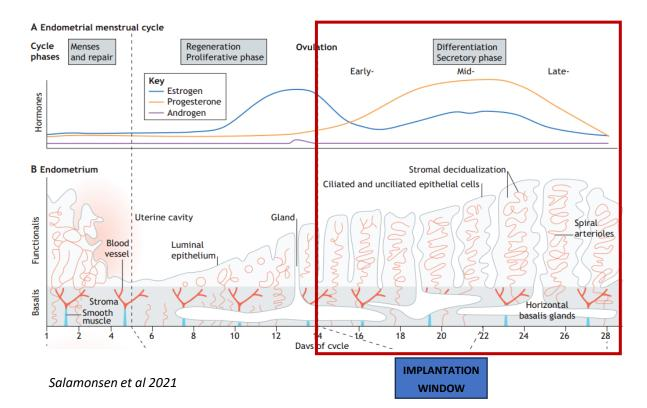

DECIDUALIZATION (= DECIDUAL REACTION)

- profound mophological and functional tranformation of endometrial stromal cells
- P4-dependent process acting on E2-primed cells
- spontaneous in humans
- regulates tropholast invasion during implantation → essential for establishing pregnancy
- decidua (lat. "deciduus") = maternal uterine tissue, shed off during parturition and in non-conceptous cycle

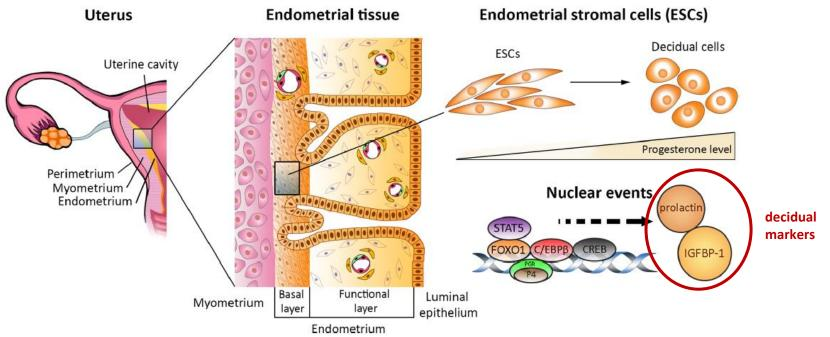

CIDUALIZATION Trigger mechanism: Menstruation P4 activation of its nuclear receptor (PGR) is critical for maintaining decidualization process but insufficient for initiation of differentiation process (ESCs) Essential role of cAMP signalling Wnt5a

- cAMP analogs, activators of adenylate cyclase
 (AC) and PDE inhibitors are potent inductors of decidualization *in vitro*
- pharmaceutical modulation of cAMP signaling pathway can affect implantation efficiency

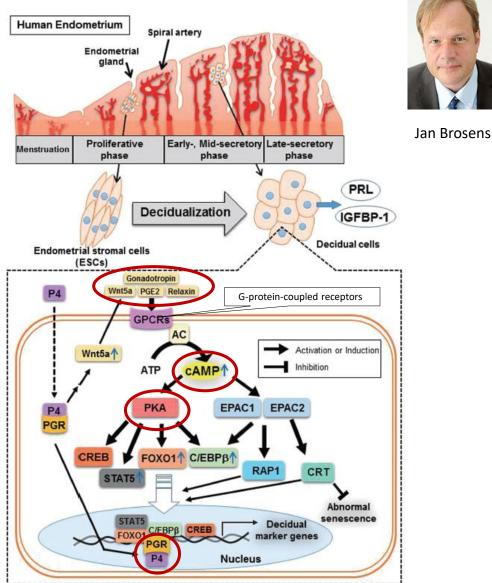

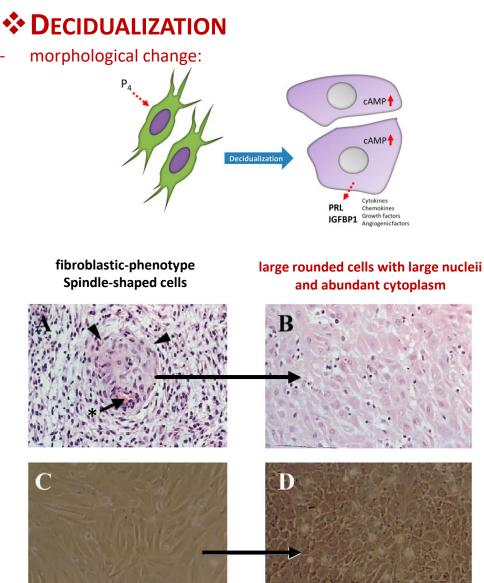

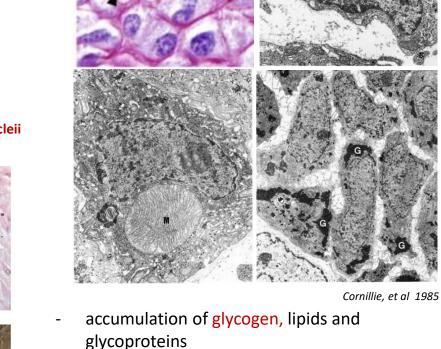

- the presence of giant mitochondria, prominent rER and GA, and dilated sER cisternae
- tendency to polyploidisation
- connection by gap junctions
- \downarrow tissue roughness and stiffness

* deciadualization starts around spiral arteries

Gellersen and Brosens 2003

DECIDUALIZATION

- functional change:

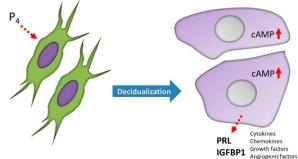

- decidualized cells express a variety of cytokines, chemokines, growth factors, and angiogenic factors
- altered expression of steroid hormone receptors
- metabolic changes

(e.g. P4-induced downregulation of DIO2 critical for $\sqrt{T4}$ -to-T3 conversion, silencing of stress- activated signaling and increasing ROS scavenging activity)

- upregulation of ion channels and protein transporters

 $(\rightarrow$ increased absorption of uterine fluid facilitating embryo-endometrial interaction during implantation, increased vascular permeability)

- secretion and remodeling of extracellular matrix

(\rightarrow deposition of hyaluronan \rightarrow water perfusion \rightarrow stoma edema and reduced stiffness)

release of proinflamatory regulators

(particularly in decidual-like senescent cells damaged by replication stress in the proliferation phase)

- accumulation of uterine NK cells (uNK)

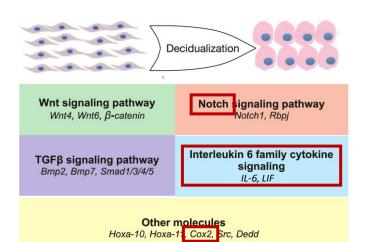

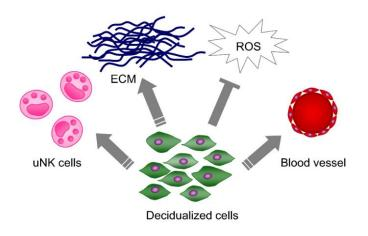

DECIDUALIZATION

Uterine Natural Killer cells (uNK)

- subset of immune cells abundant in secretory endometrium and decidua of pregnancy
- tissue-specific characteristics
- derived from circulating NK cells
- differentiation in response to local clues
- affect uterine spiral remodeling and immunological tolerance
- alteration in uNK number/function causes infertility, miscarriage, or pregnancy complications

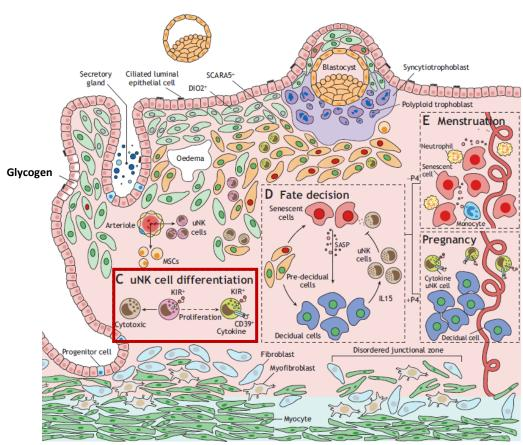

Muter et al 2023

DECIDUALIZATION

Uterine Natural Killer cells (uNK)

- switch from pro-inflammatory phenotype to immunomodulatory, cytokine-producing, and angiogenic phenotype

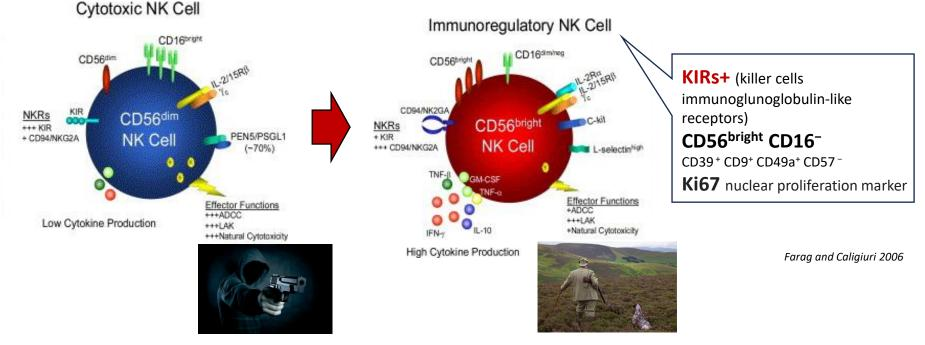

- maintain endometrial homeostasis by selectively eliminating senescent decidual cells
- the activity of uNKs is affected the quality of implanting embryo

Menstruation versus pregnancy

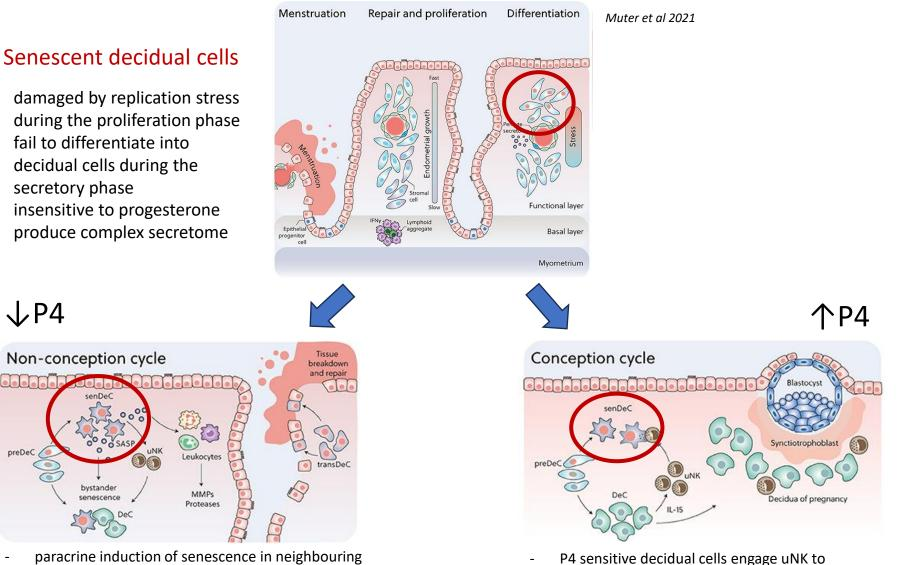

cells \rightarrow sterile inflammation and ECM breakdown

Endometrium breaks down → menstruation

Endometrium \rightarrow decidua bed of pregnancy

eliminate senescent cells

Menstruation versus pregnancy

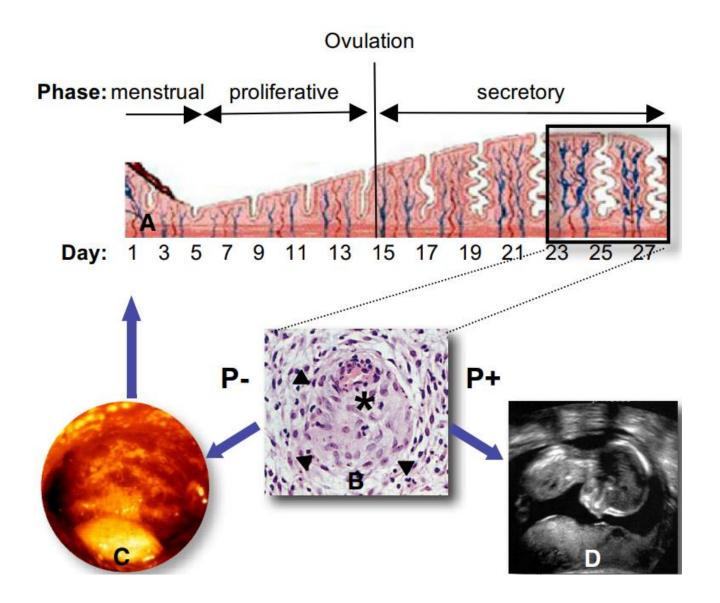

Menstruation versus pregnancy

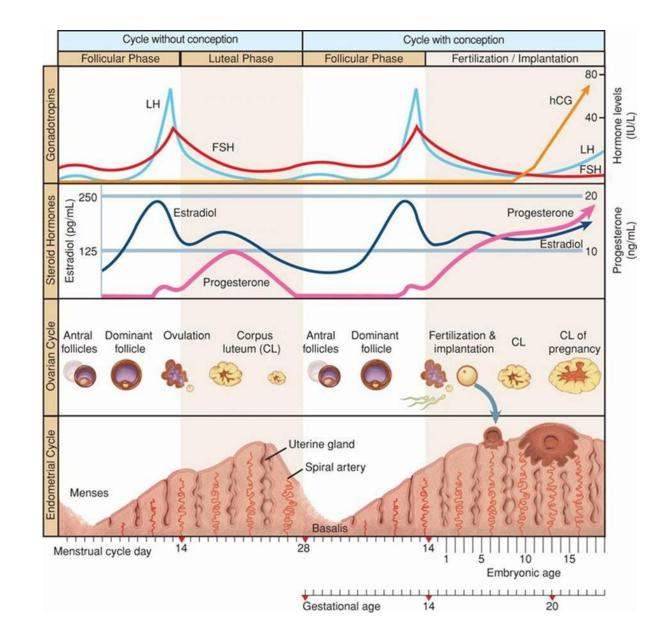

Endometrial receptivity

- uterine lining preparation for an embryo implantation
- WINDOW OF IMPLANTATIN (WOI)

= limited time interval (3-6 days, ~day 20-24 of the cycle)
during the mid-secretory phase, when the
endometrium is ready to receive an embryo
optimal timing for IVF embryo transfer

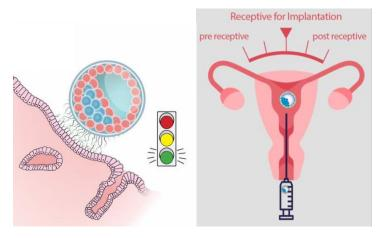

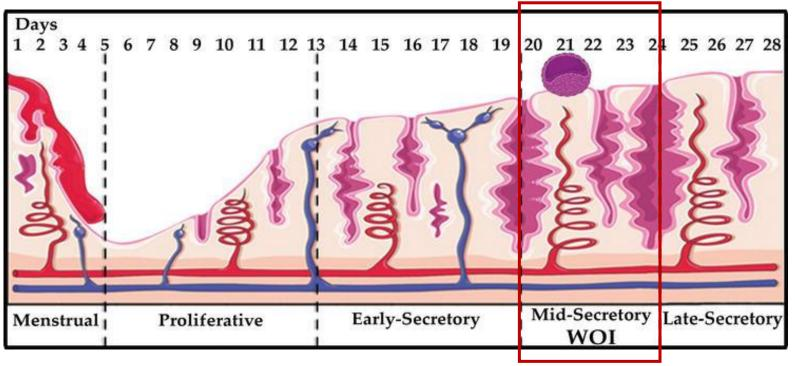

Endometrial receptivity

✓ COMPACTION OF ENDOMETRIUM

- post-ovulatory decrease in endometrium thickness (during luteal phase increases density of endometrium but not its volume)
- detectable by ultrasound
- indicative of P4 responsiveness and degree of decidualization

✓ PINOPODES

- surface protrusions facilitating embryo implantation
- appear on apical side of luminal epithelial cells in the mid secretory phase

(~day 20-21, but ~5 day inter-individual timing variation!)

 their development is associated with level of P4, expression of implantation promoting factors (L-selectin ligand, LIF, αVβ3 integrin)

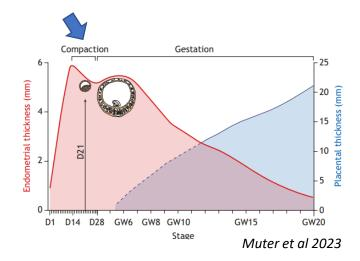

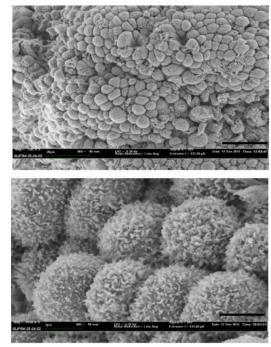

Endometrial receptivity

ENDOMETRIAL RECEPTIVITY ARRAY (ASSAY/ANALYSIS) – "ERA"

- gene expression profiling assays
- NGS of 248 genes related to endometrial receptivity

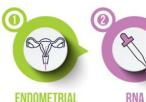

BIOPSY



EXTRACTION









identification of patient's WOI for personalized embryo transfer

- inter-patients differences in WOI transcriptomic signature
- inconsistency between individual patient's cycles (E2 and inflammation)
- invasiveness of biopsies (mini inavasive procedure)
- NGS results available with a delay
- cost burden

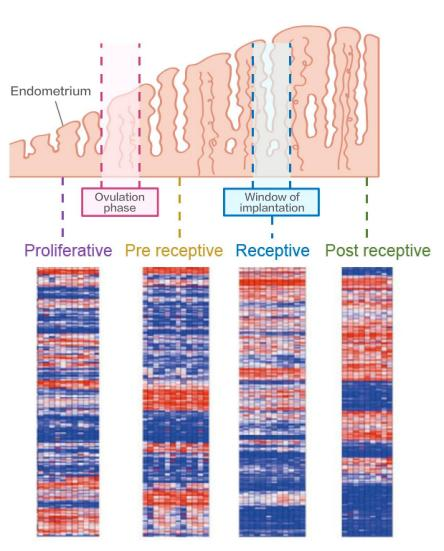

Uterine microbiome

- uterine cavity is not sterile
- inter-/intra-individual species diversity

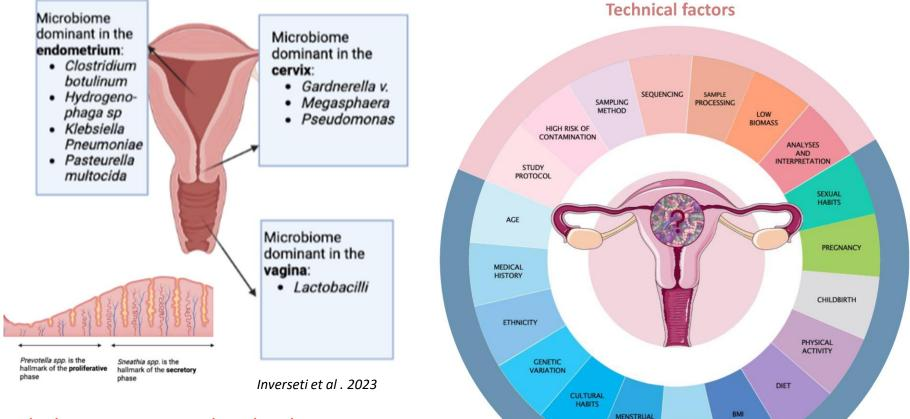

CYCLE

HORMONES

Individual factors

- dysbiosis associated with adverse reproductive outcomes
- ideal composition?
- benefits of species diversity?

Uterine microbiome

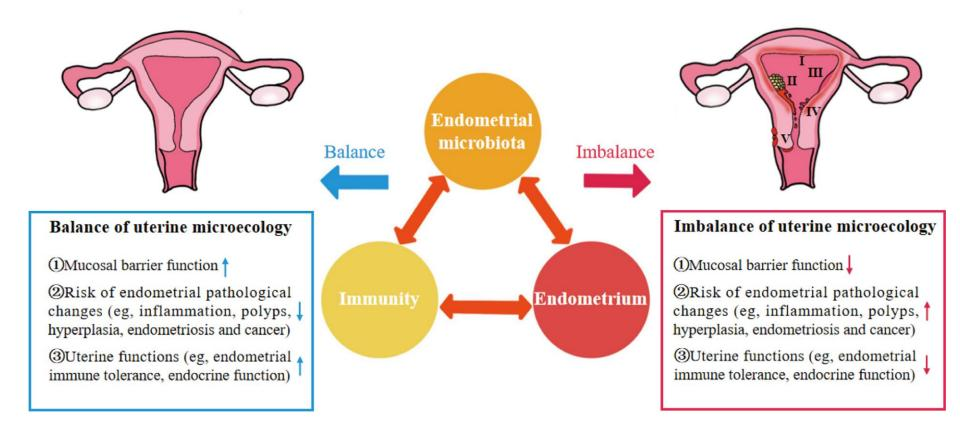

Uterine microbiome

***** Uterine microbiome diagnostic tests

EndomeTRIO The endometrium matters	ENDOMETRIAL RECEPTIVITY ANALYSIS Expression of 248 genes to guide pET*	COMPLETE MICROBIOME ANALYSIS Percentage of Lactobacilii, pathogens and dysbiotic bacteria Microbiological counselling for a personalised treatment	+	CHRONIC ENDOMETRITIS Pathogenic bacteria related to CE Microbiological counselling for a personalised treatment
ERA® Endometrial Receptivity Analysis	ENDOMETRIAL RECEPTIVITY ANALYSIS Expression of 248 genes to guide pET*			
EMMA Endometrial Microbiome Metagenomic Analysis		COMPLETE MICROBIOME ANALYSIS Percentage of Lactobacilii, pathogens and dysbiotic bacteria Microbiological counselling for a personalised treatment	+	CHRONIC ENDOMETRITIS Pathogenic bacteria related to CE Microbiological counselling for a personalised treatment
ALICE Analysis of Infectious Chronic Endometritis				CHRONIC ENDOMETRITIS Pathogenic bacteria related to CE Microbiological counselling for a personalised treatment

Cyclic changes of junctional zone

- specialized layer of circular smooth muscle that surrounds the endometrium (inner myometrium)
- visible of high-resolution ultrasound and magnetic resonance imaging
- undegoes homone-dependent contraction and remodelling during the menstrual cycle
 - trans-differentiation stromal fibroblast to myocytes
 - ➤ cervico-fundal contractions facilitate → sperm transport during the fertile window; fundo-cervical contractions → flow of effluent during menstruation

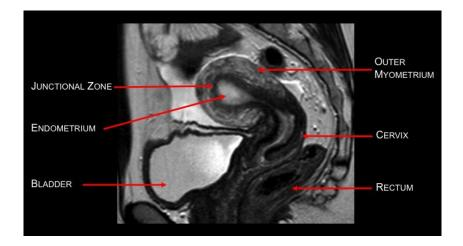

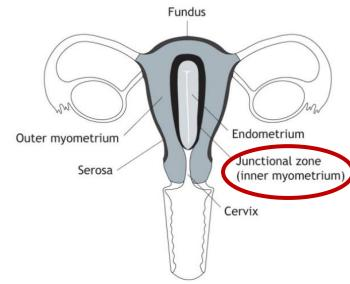

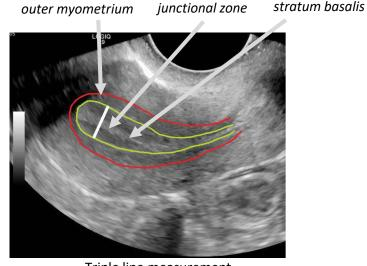

Triple line measurement

Role of uterine cyclic remodeling

Inflammatory 'memory'

 brief exposures of any organ to low levels of stress confers resistance to stress levels that otherwise cause tissue damage

 repeated menstruation cycles might precondition the uterus for future pregnancy



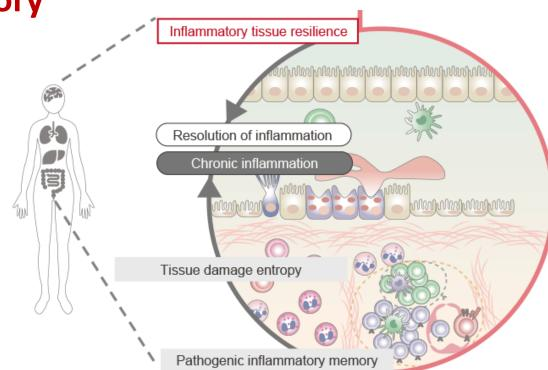

CLINICAL OPINION

www.AJOG.org

OBSTETRICS

A role for menstruation in preconditioning the uterus for successful pregnancy

Jan J. Brosens, MD, PhD; Malcolm G. Parker, PhD; Angus McIndoe, MD, PhD; Robert Pijnenborg, PhD; Ivo A. Brosens, MD, PhD



Brosenset al 2009

Menstrual disturbances

- Menopausal amenorrhea
- Thin endometrium
- Abnormal uterine bleeding
- Intrauterine adhesions
- Asherman syndrom
- Endometriosis



Menopausal amenorrhea

- = fall in estrogen production due to ovarian reserve exhausition \rightarrow **atrophic endometrium**
 - thin (<4 mm) endometrium consisting of stratum basalis only
 - glands are sparse and have low secretory activity, could be dilated and produce cysts
 - stroma is less cellular, and contains more collagen fibers
 - no apparent mitotic activity (senescence)
 - physiological postmenopausal amenorrhea
 - stem/progenitor cells are in a dormant state
 - quiescent stem/progenitor cell can be reactivated by exogenous E2 during hormonal replacement therapy, but their clonic efficiency is lower than in premenopausal endometrium

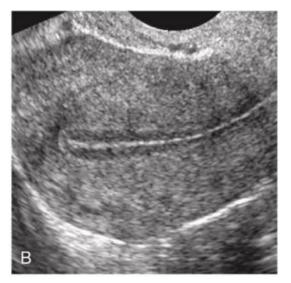

normal endometrium (late proliferative phase)

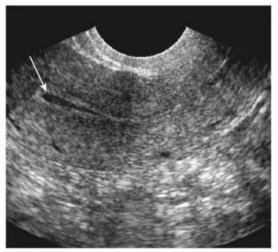

postmenopausal endometrium

Thin endometrium

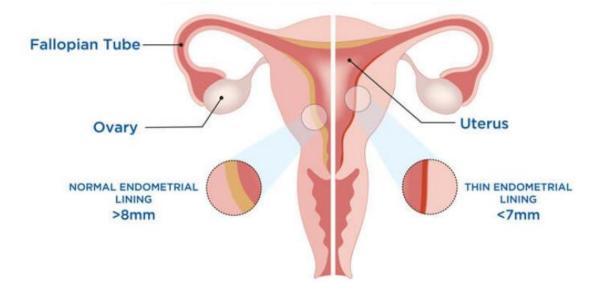

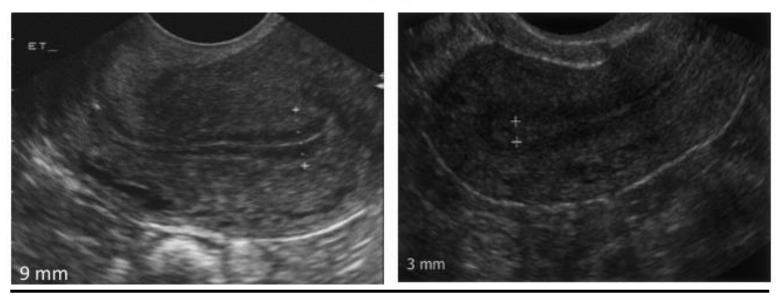

Triple line ultrasound measurement

Thin endometrium

Possible Causes

- Low estrogen levels
- Luteal defects
- Advanced age
- Fibroids
- Genetic factors
- Intrauterine Adhesions
- Poor blood flow
- Pelvic surgeries/inflammation
- latrogenic effect

Symptoms

- Irregular menstrual cycle
- Painful or inadequate menses
- Fertility issues

Treatment

- Hormonal therapy
- Uterine surgeries and interventions (e.g. endometrial scratching)
- Growth factor (PRP) therapy
- Sildenafil (off-label)

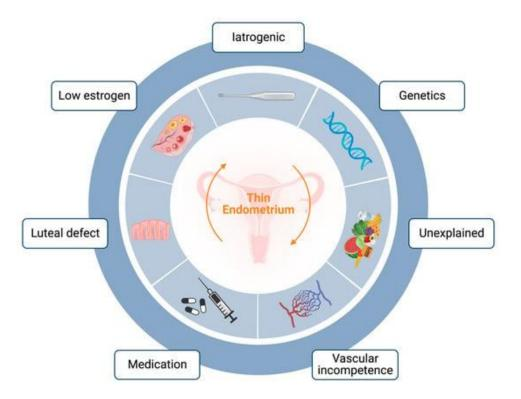

gynecological Endocrinology

n healthcare

EMBRYO TRANSFER IN THIN ENDOMETRIUM

Live birth after embryo transfer in an unresponsive thin endometrium

Fábio Cruz¹ and José Bellver^{1,2,3}

Instituto Valenciano de Infertilidad, Valencia, Spain, ²Fundación IVI, Instituto Universitario IVI, University of Valencia, Valencia, Spain, and Department of Pediatrics, Obstetrics and Gynecology, Faculty of Medicine, University of Valencia, Valencia, Spain

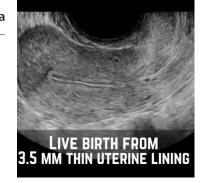

Abnormal uterine bleeding (AUB)

- altered tissue oxygenation and HIF-regulation are suspected to underlie AUB conditions

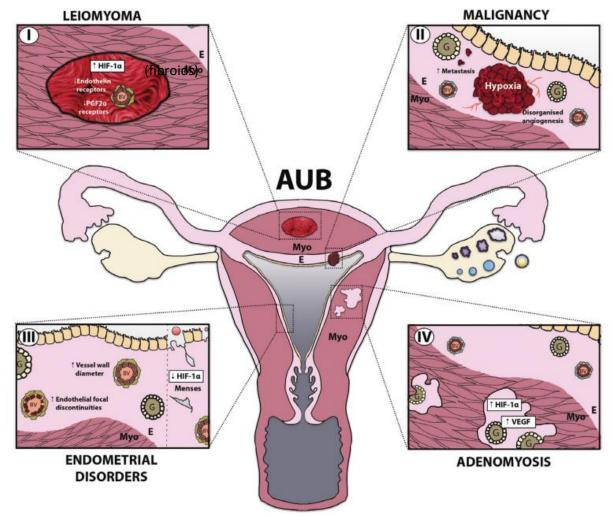

Intrauterine adhesions (IUA)

- damage of basalis layer and loss of stem/progenitor cells

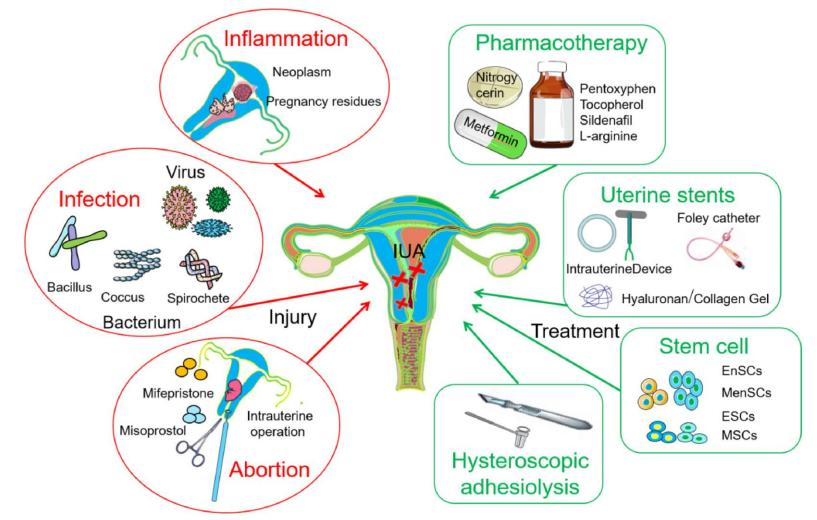

 \rightarrow failure of adequate repair and regeneration

Intrauterine adhesions (IUA)

STEM CELLS/PROGENITORS CELLS THERAPY

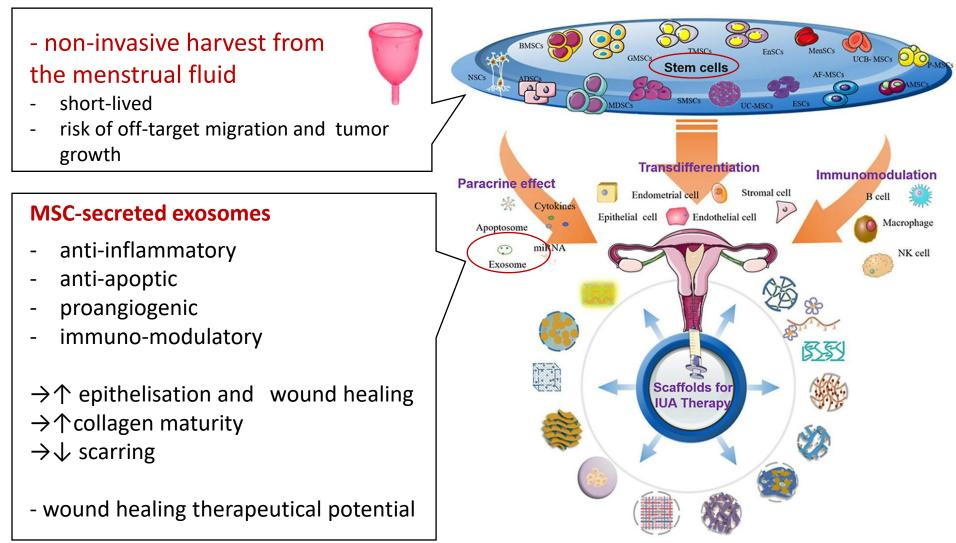

Asherman syndrom

- excessive intrauterine adhesions, scarring and synechiae
- causes dysmenorhea, irregular cycles, miscarriages, and placental anomalies

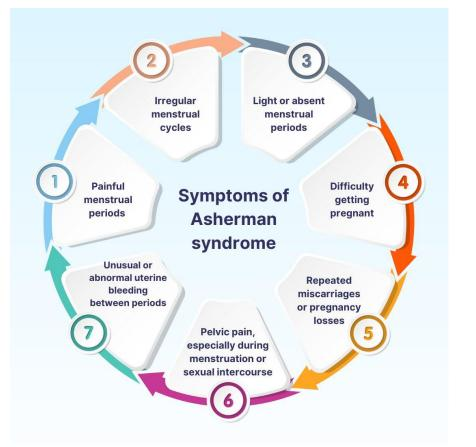

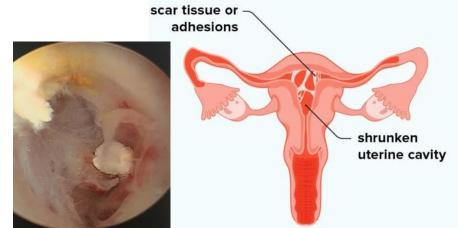

- etiology unknown, risk factors include uterine surgery, pregnancies, trauma, pelvic infections, genital tuberculosis. and obesity
- regenerative potential of stem celll demonstrated in clinical trials



Carlos Simon

Endometriosis

= presence of cycling endometrial tissue outside of the uterine cavity

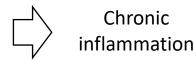

Dysmenorrhea and AUB Dyspareunia Painful defection and urination Pelvic and back pain Infertility

Endometriosis lesions origin

✓ retrograde menstruation

(shedding fragments of endometrium containing uterine stem cells into the Fallopian tube and pelvic cavity)

ectopic adhesion and survival of uterine stem cells

(enhanced by genetic background, eMES/ePSC population composition and proliferation profile, and/or local environment)

✓ persistence and invasion of small superficial lessions

(dependent on proliferation, penetration, migration, proinflamatory and angiogenic capacity of deposited endometriotic cells)

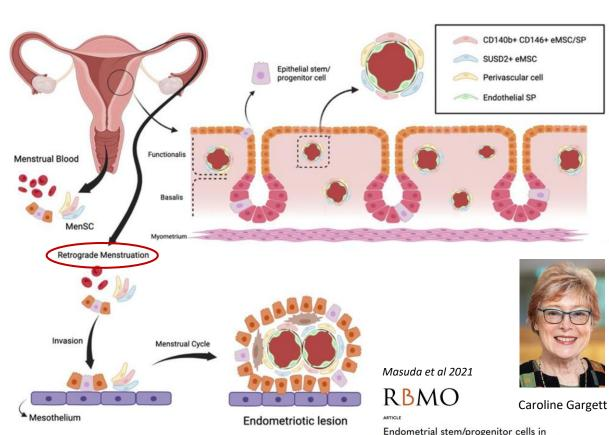

menstrual blood and peritoneal fluid of women with and without endometriosis

Hirotaka Masuda^{1,2,#}, Kjiana E. Schwab^{1,#}, C.E. Filby^{1,2,#}, Charmaine S.C. Tan^{1,2}, Jim Tsaltas², Gareth C. Weston^{2,3}, Caroline E. Gargett^{1,2,*}

Endometriosis

Neonatal "menstrual-like" bleeding

- occurs in ~5% of newborn girls (typically post-term)
- results from P4 withdrawal from neonatal circulation upon birth
- cervix blocked → premenarchial retrograde uterine bleeding
- visible bleeding from the vagina indicates intense tissue shedding with a higher risk of retrograde menstruation
- possible predisposition for early onset of endometriosis in adulthood

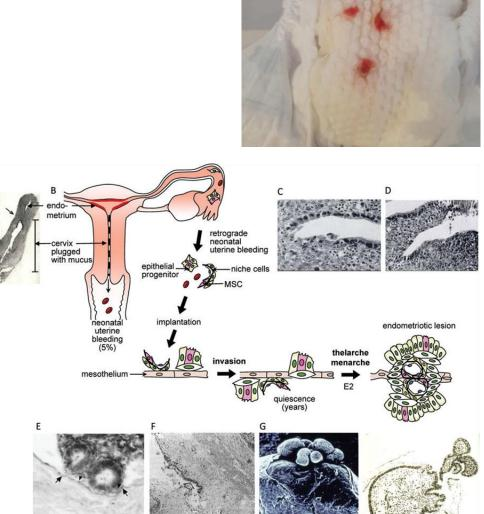

Research of endometrial physiology

2D in vitro models

endometrial cancer cell lines

- Ishikawa, ECC-1, KLE, RL95-2 And Hec50co
- genetically abnormal, single-cell type

biopsy material

- heterogenous character
 - different cycle stage
 - individual genetic background

3D in vitro models

ENDOMETRIAL ORGANOIDS

- hollow spherical structures consisting of multiple cell types, including epithelial, stromal, glandular, and vascular cells
- spontaneous self-organization in a defined serum-free medium ("assembloids")
 - ← primary endometrial cells from biopsies
 - \leftarrow endometrial cells isolated from menstrual fluid
- responsiveness to E2 and P4
- lack of complex organization of endometrial tissue

Disease modeling Drug screening Embryo-endometrial cross talk research

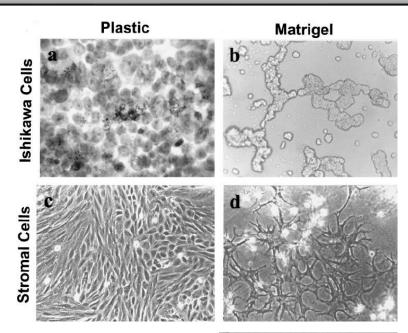

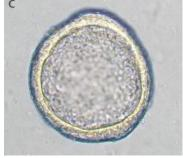

Research of endometrial physiology



