Anatomie_cvičení

Slepé mapy_plastináty HK



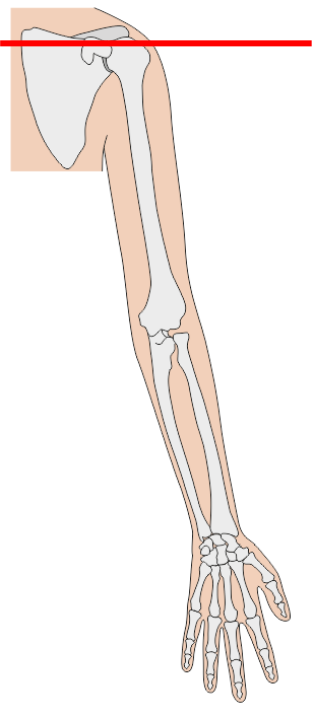

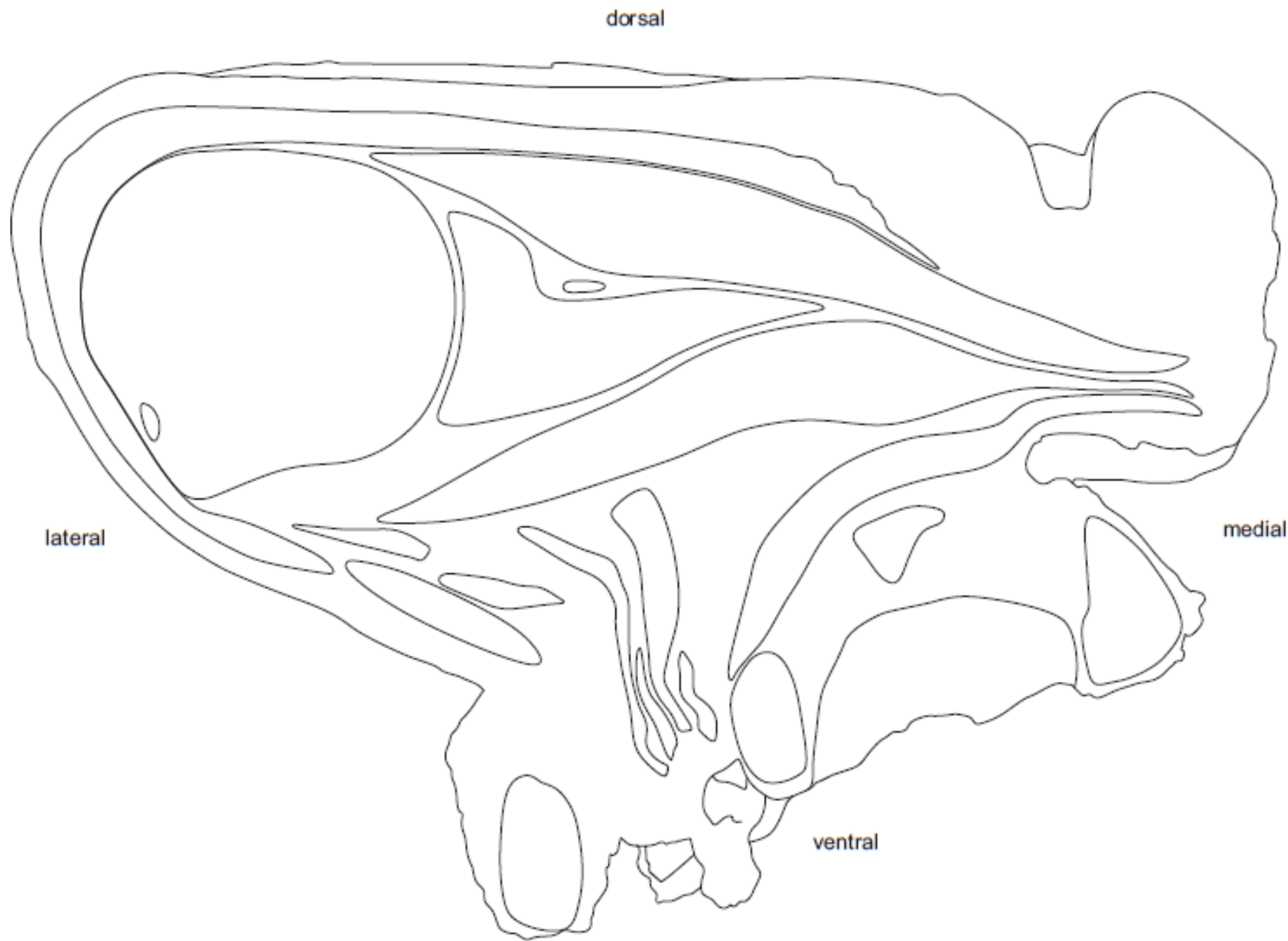

dorsal

1

lateral

medial

ventral



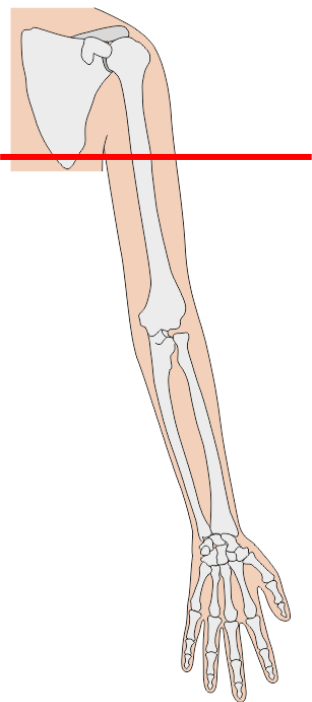

lateral



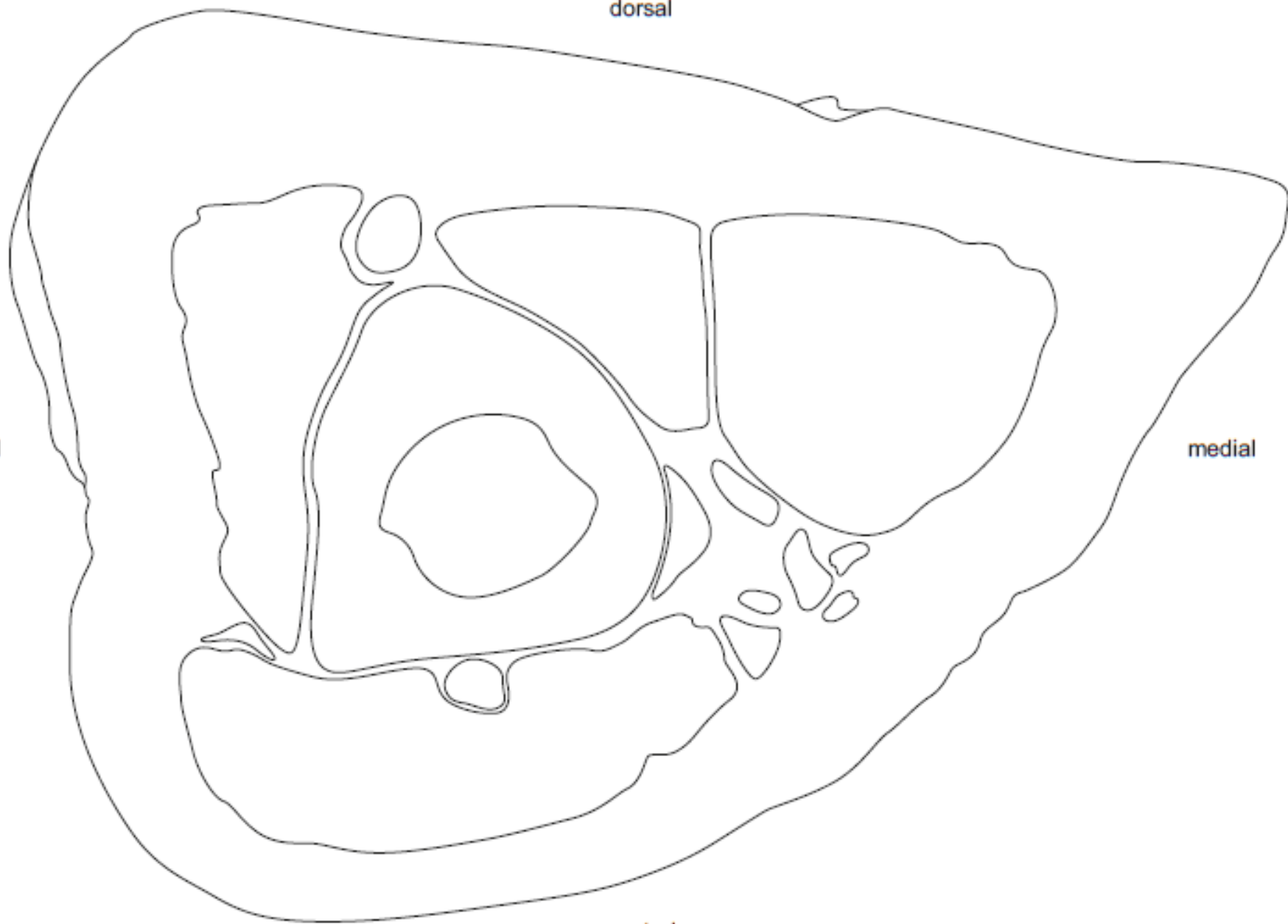

dorsal

medial

ventral



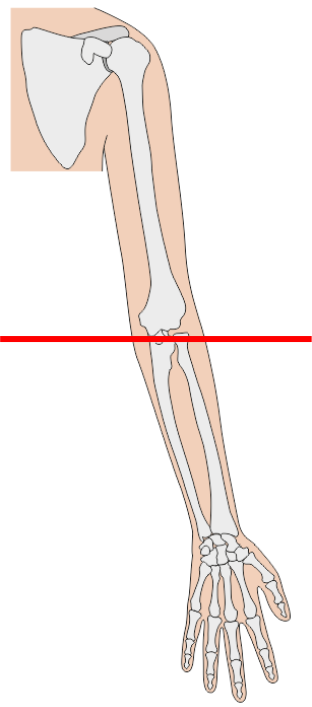

lateral



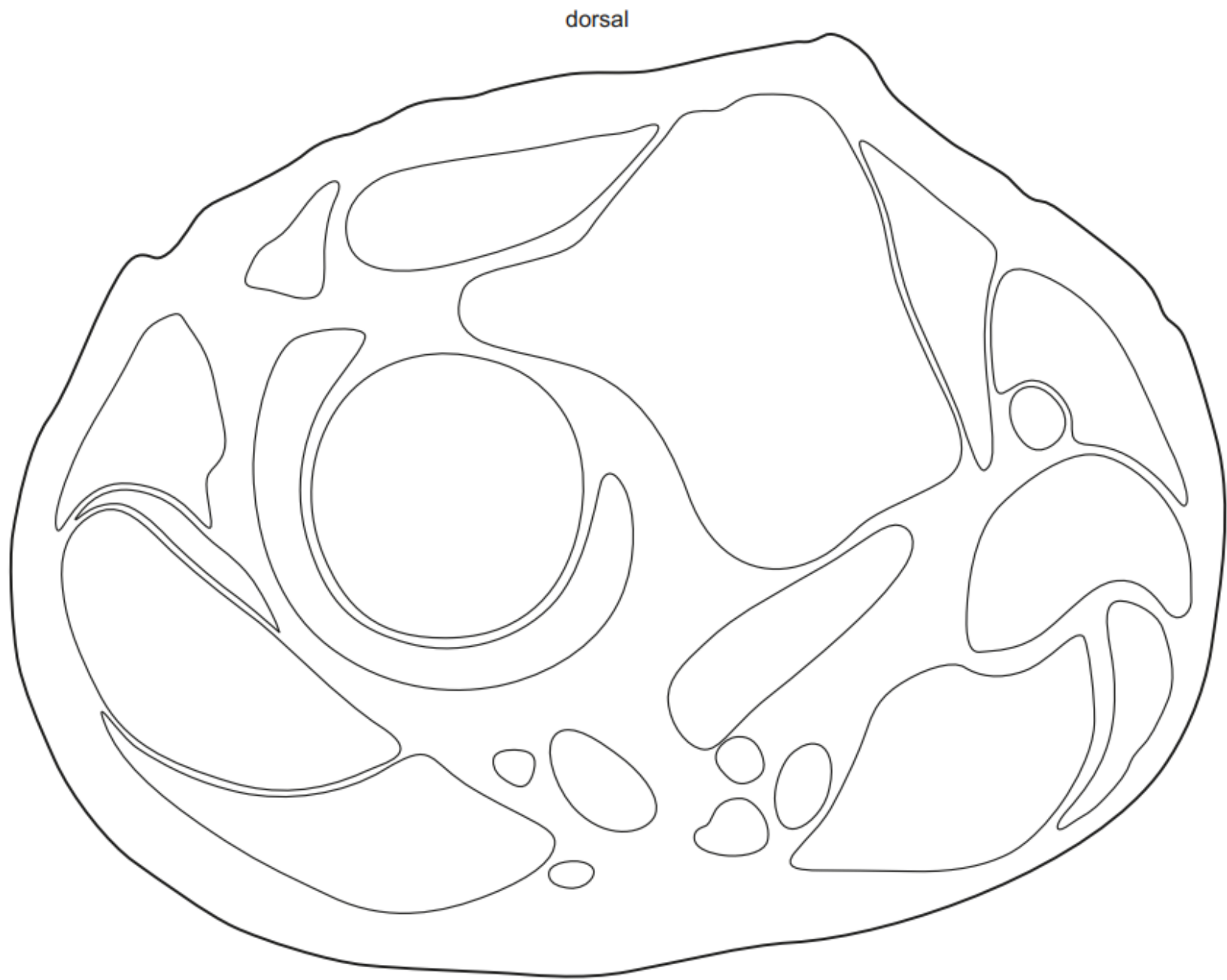

dorsal

ventral

medial



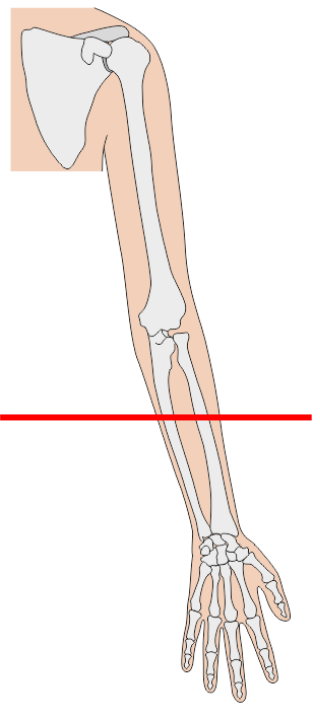

lateral

dorsal

4



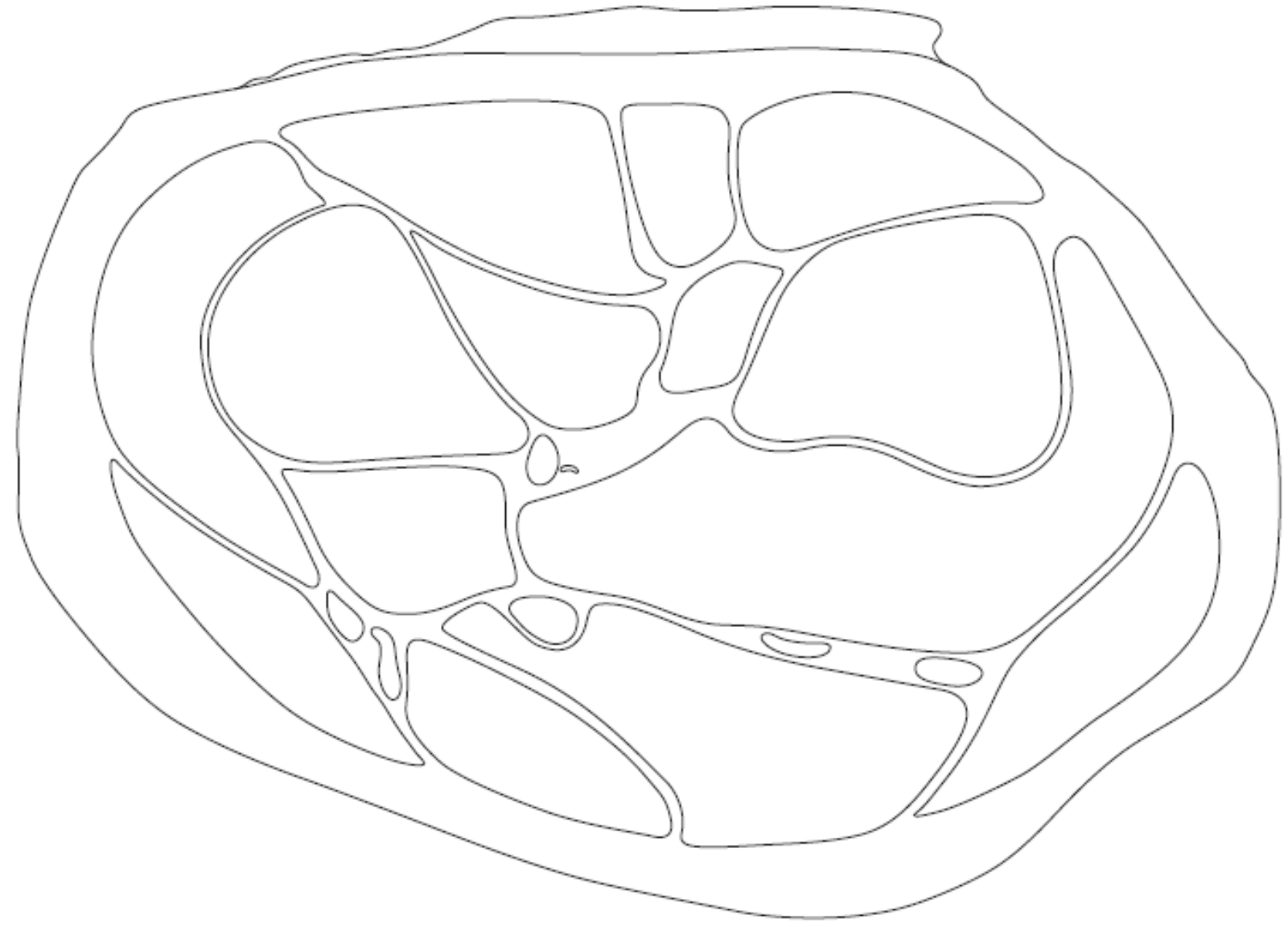

medial

ventral



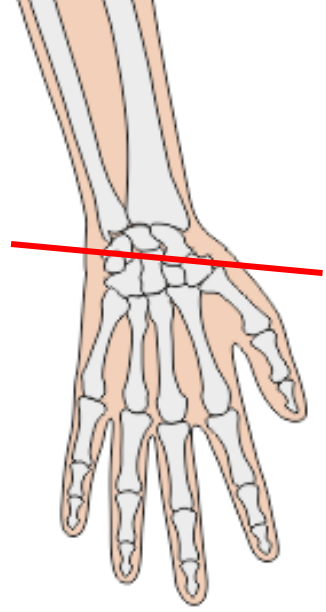

dorsal

5

lateral

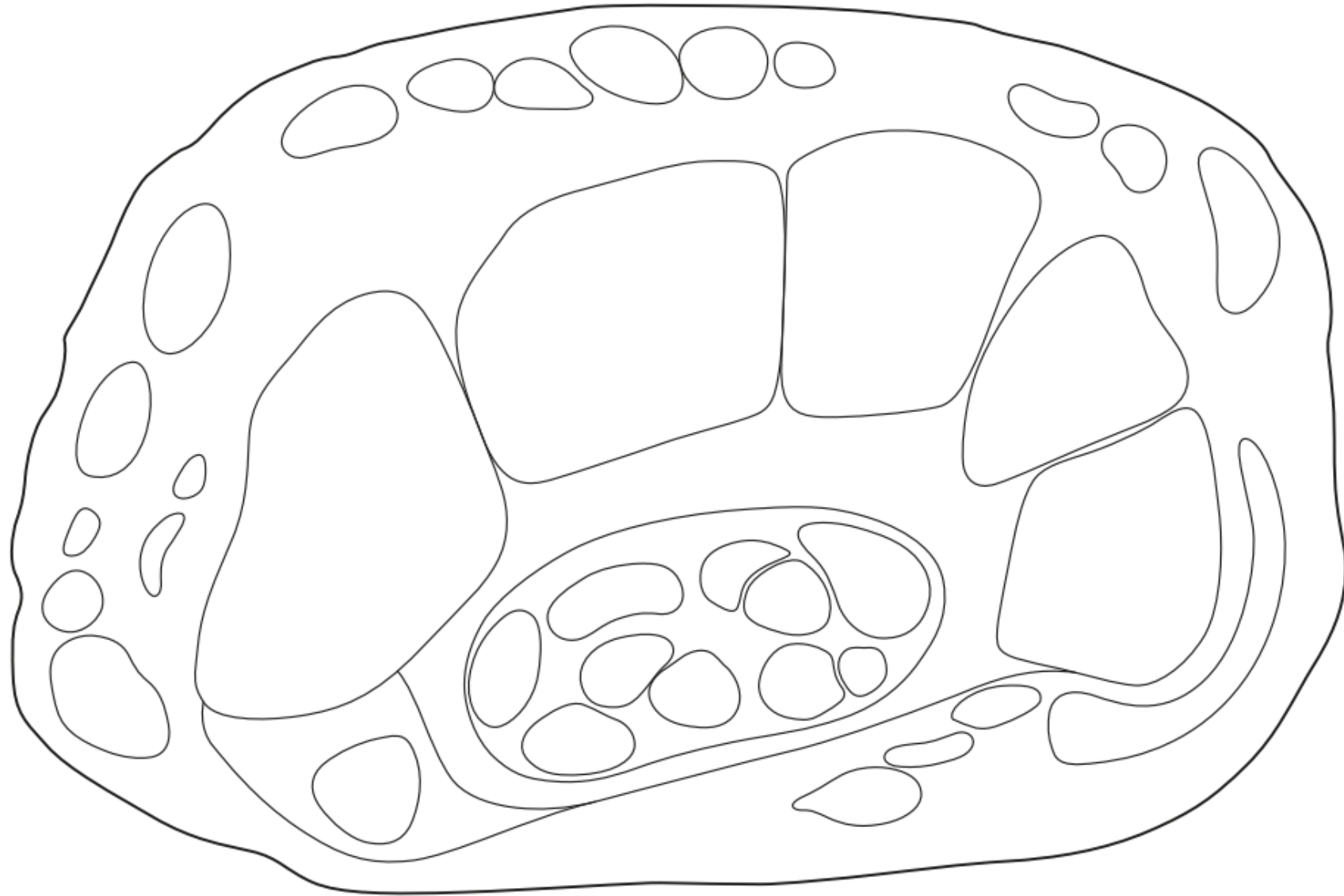

medial

palmar



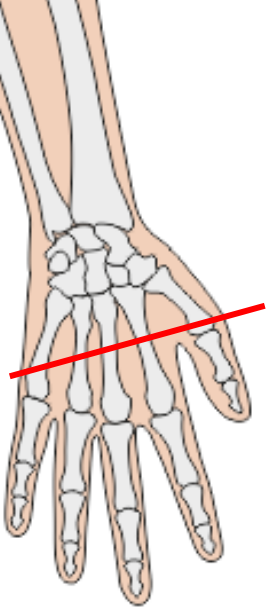

lateral



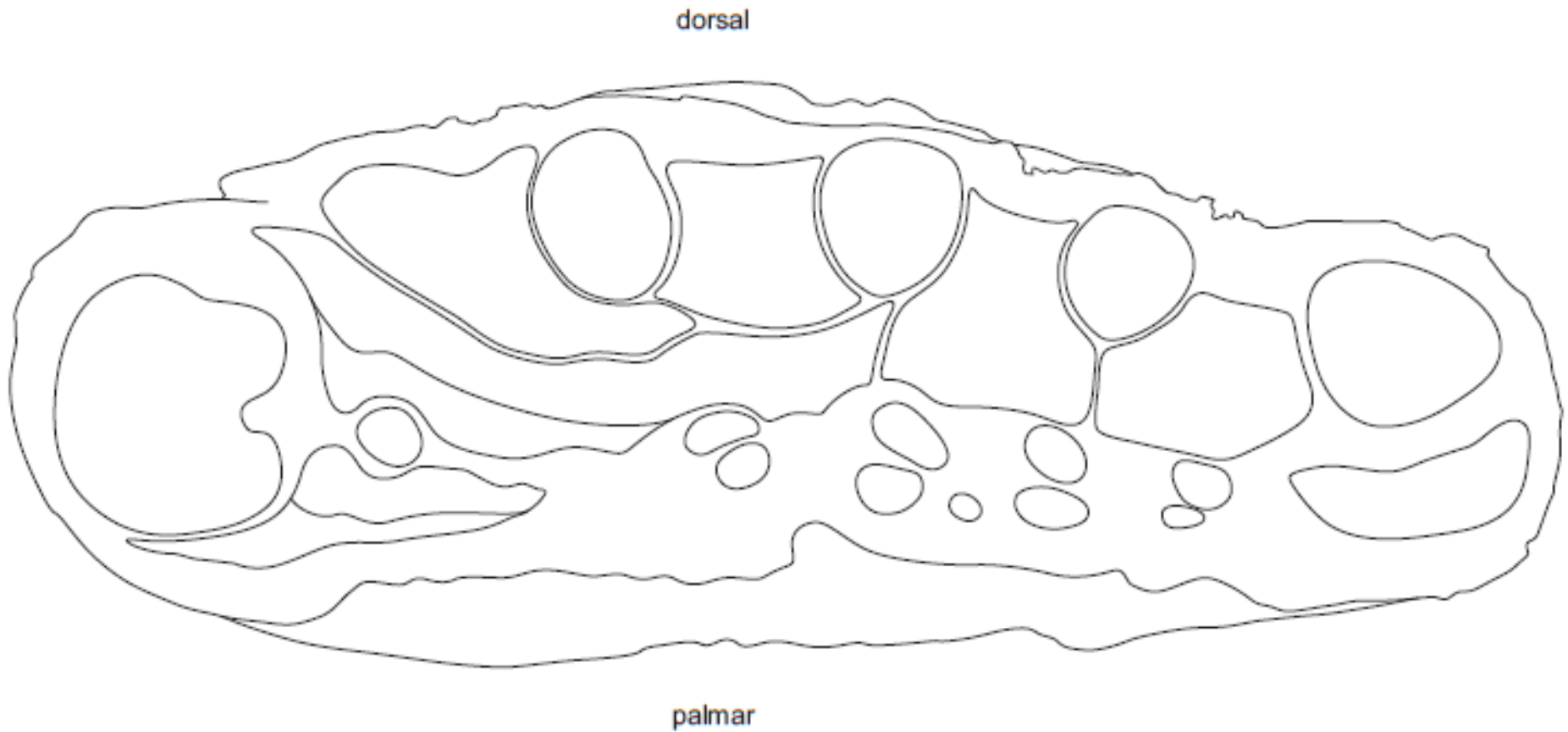

dorsal

medial

palmar