Disorders of development of teeth and craniofacial anomalies.

Markéta Hermanová

Disorders of development of teeth.



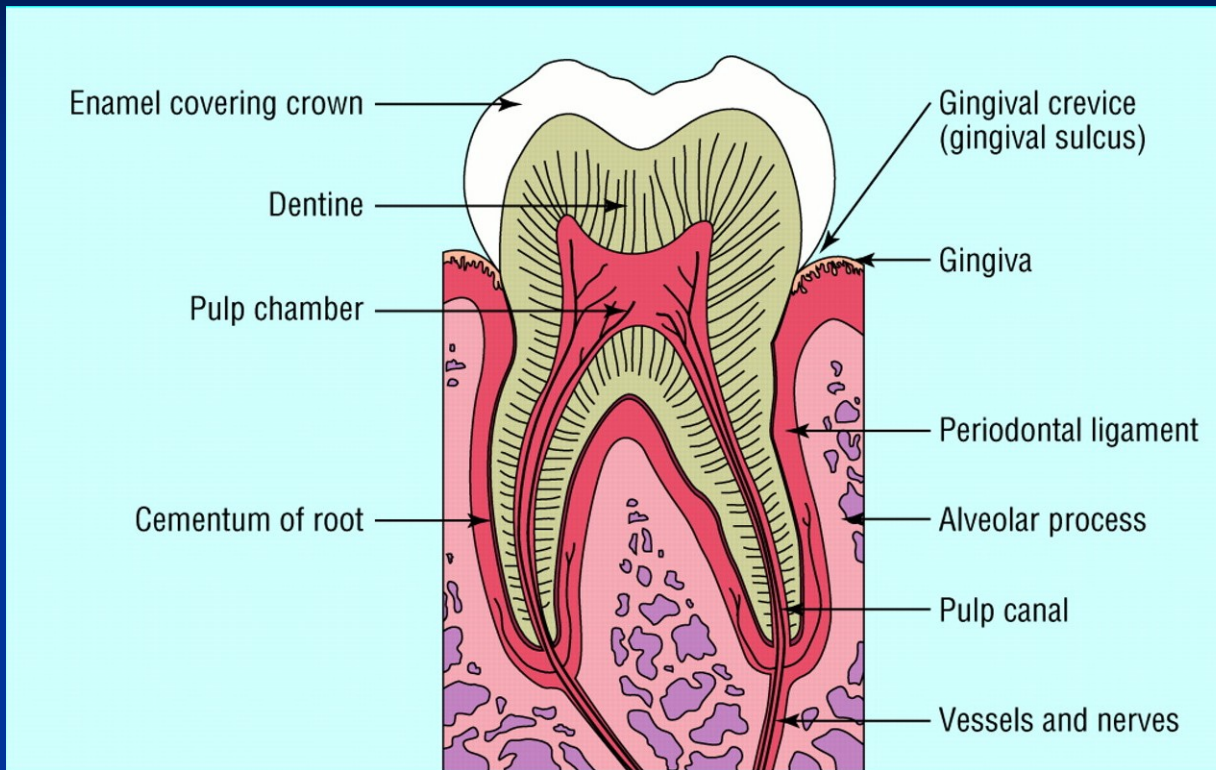

- Disturbances in number of teeth
- Disturbances in size of teeth
- Disturbances in form of teeth
- Disturbances in structure of teeth
- Craniofacial anomalies

Disorders of development of teeth.

- Prenatal
- Postnatal

- Inherited
- Aquired

Disturbances in number of teeth.

- Hypodontia, anodontia, and associated syndromes
- Hypohidrotic ectodermal dysplasia
- Hyperdontia (supernumerary teeth)

■ **Hypodontia:** congenital absence of teeth

- More common in the permanent dentition (2-10 % in populations)
- In primary dentition <1 %; assoc. with the absence of permanent succesional tooth
- Racial and geographic differences
- Symetric/asymmetric
- 3rd molar, permanent maxillary lateral incisors, mandibullary 2nd premolars
- A role of control and regulating genes in the development of teeth
- Assoc. wih other craniofacial anomalies and syndromes

■ **Anodontia:** complete absence one or both dentitions

■ Hypohidrotic ectodermal dysplasia

- Congenital absence of ectodermal structures
- X-linked (GR), mutation in EDA gene (signalling molecule), failure of interactions between epithelial and mesenchymal tissues; rarely AR
- Smooth dry skin, scanty hairs, partial or total absence of sweat glands (hyperthermia)
- Severe hypodontia (teeth retarded in eruption, deformed teeth, conical crowns of teeth)
- Female carriers - minimal hypodontia

■ Hyperdontia (supernumerary teeth)

- maxilla (anterior and molar regions)
- assoc. with cleft palate and cleidocranial dysplasia
- F>M
- Unusual in deciduous dentition
- Prevent the eruption, causes malposition, resorption of adjacent teeth, development of dentigerous cysts if unerupted
- *Mesiodens*: between maxillary central incisors
- *Paramolar*: alongside the maxillary molars, usually buccaly placed
- *Distomolar*: distally to a 3rd molar



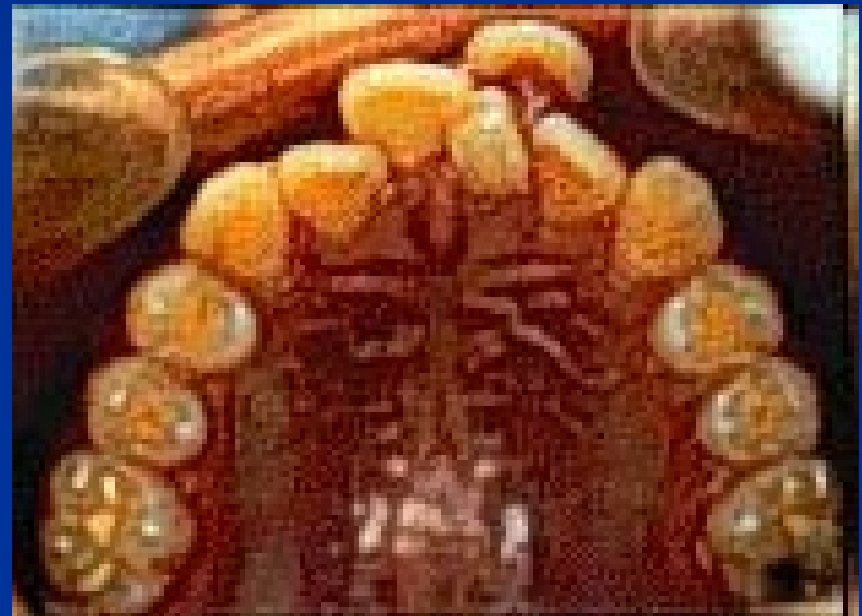

Syndrom/anomaly	Associated features
Hypodontia	
Cleft lip/palate	Deafness, cranial and skeletal abnormalities
Crouzon syndrome (FGFR gene, AD)	Craniosynostosis, maxillary hypoplasia, hypertelorism
Down syndrome (trisomy 21)	Multiple, e.g. mental retardation, macroglossy, maxillary hypoplasia, anomalies of heart
Hypohidrotic ectoderma dysplasia	Hypotrichosis, hypohidrosis, saddle-nose
Ellis-van Creveld syndrome	Dwarfism, polydactyly, cardiac malformations
Oro-facial digital syndrome	Cleft palate, hypoplasia of nose, digital malformations
Hyperdoncie	
Cleft lip/palate	Deafness, cranial and skeletal abnormalities
Cleidocranial dysplasia (RUNX2 gene, AD)	Aplasia of clavicles, delayed ossification of fontanelles, enlargement of cranium
Gardner syndrome (APC gene, AD)	Osteomas of jaws, skin cysts and fibromas, intestinal polyposis-carcinomas
Sturge-Weber angiomatosis	Venous angiomatosis (also facial and oral), cerebral angiomatosis
Oro-facial digital syndrome	Cleft palate, hypoplasia of nose, digital malformations

Gardner syndrome



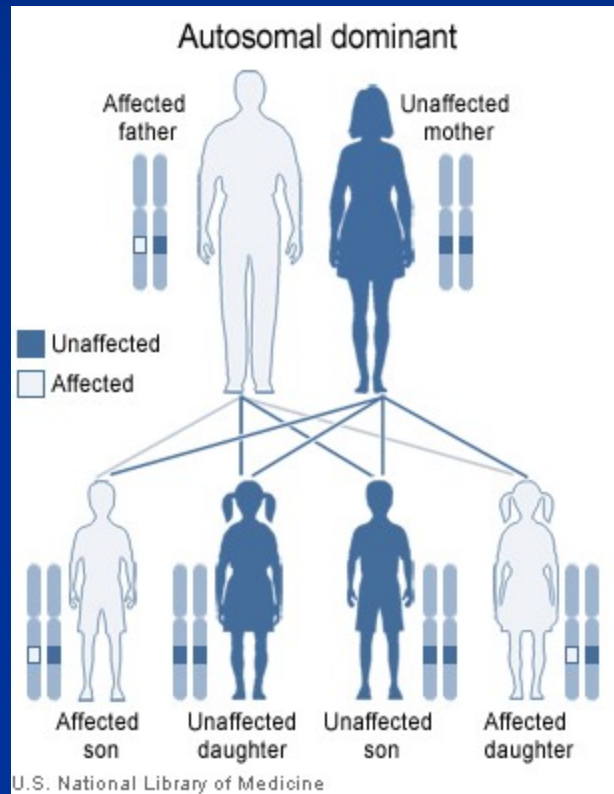

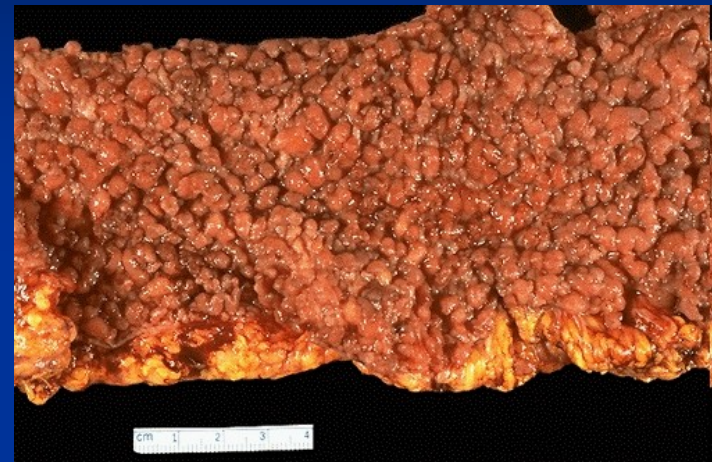

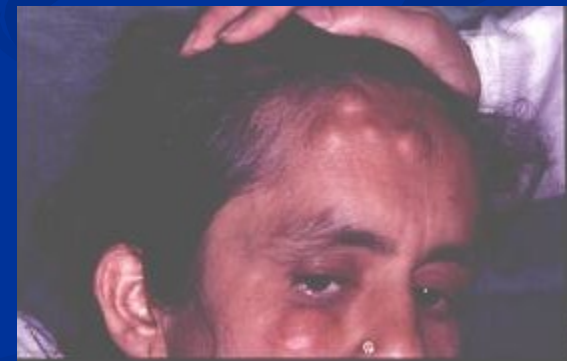

Cleidocranial dysplasia.



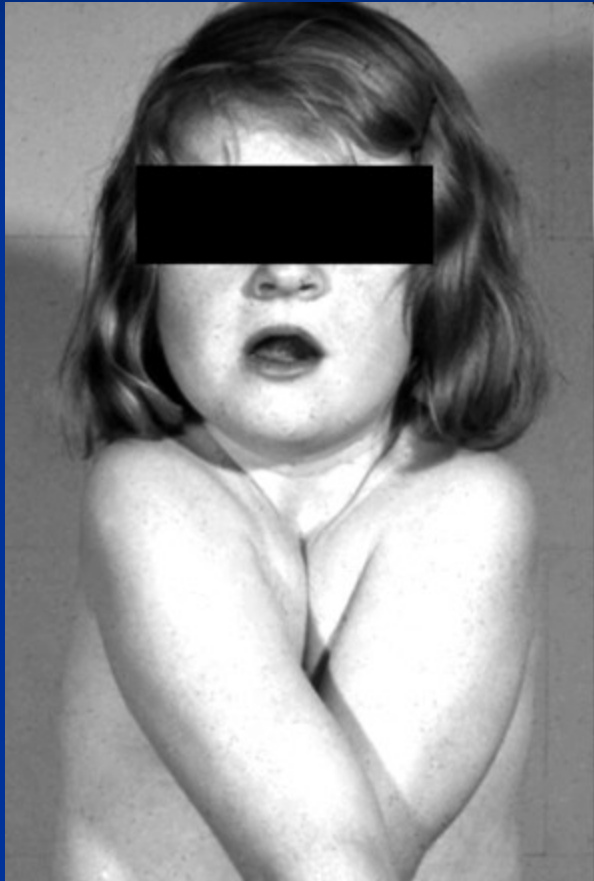

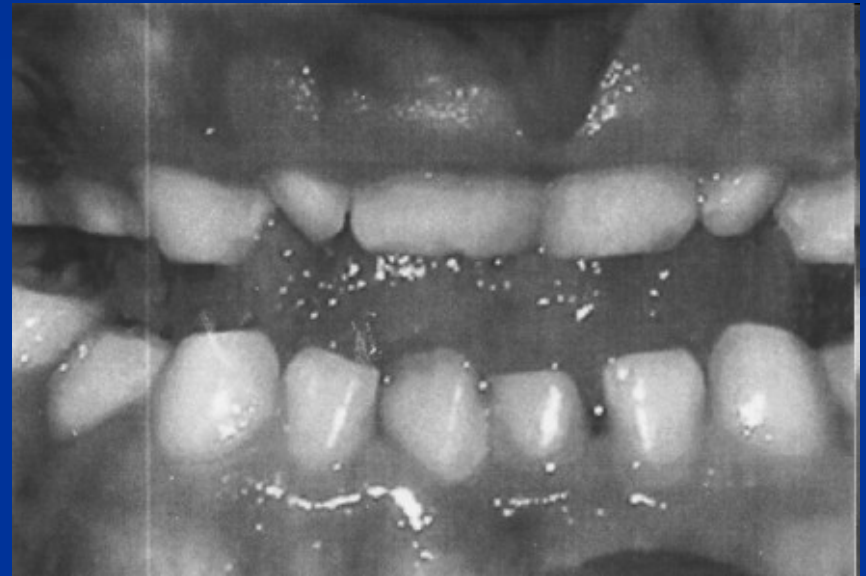

Hypodontia.



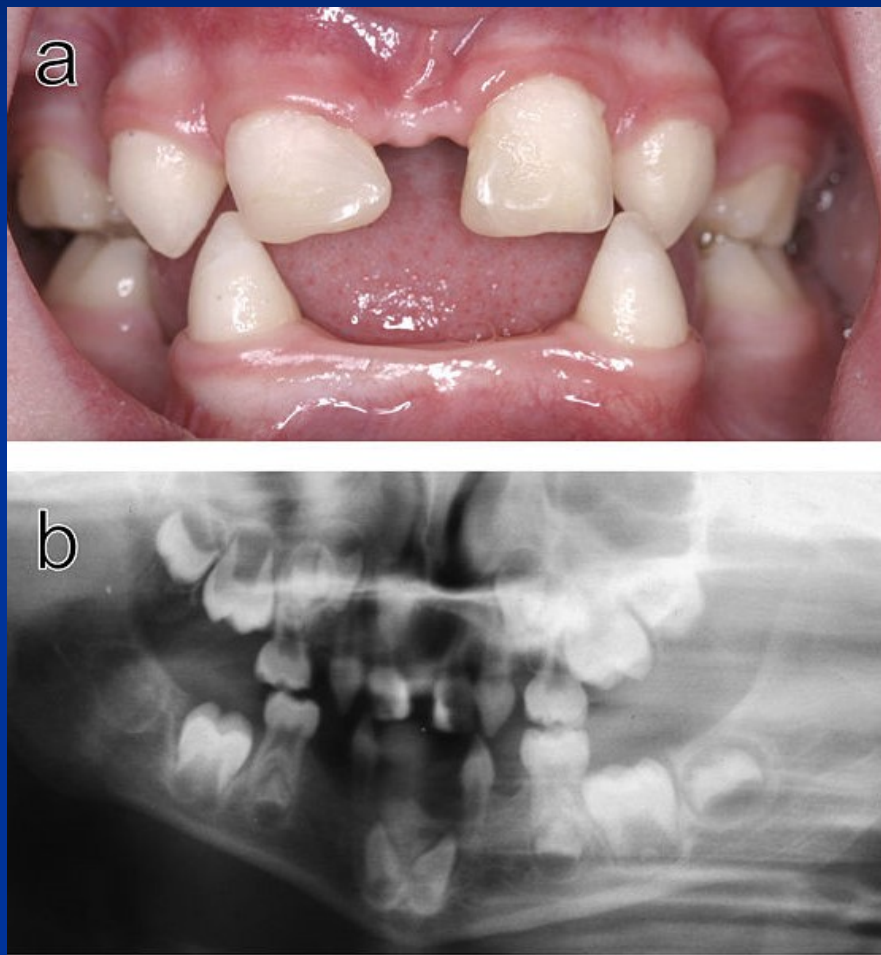

Orofacial clefts

- In combination with over 300 syndromes
- 70 % non-syndromic
- 1/500-1000 births
- Clefts of the lip and palate (45 %) > clefts of the palate (30 %) > clefts of the lip (25 %)
- Multifactorial causes

- **Cleft lip:** defective fusion of the medial nasal process with maxillary process
- **Cleft palate:** failure of palatal shelves to fuse



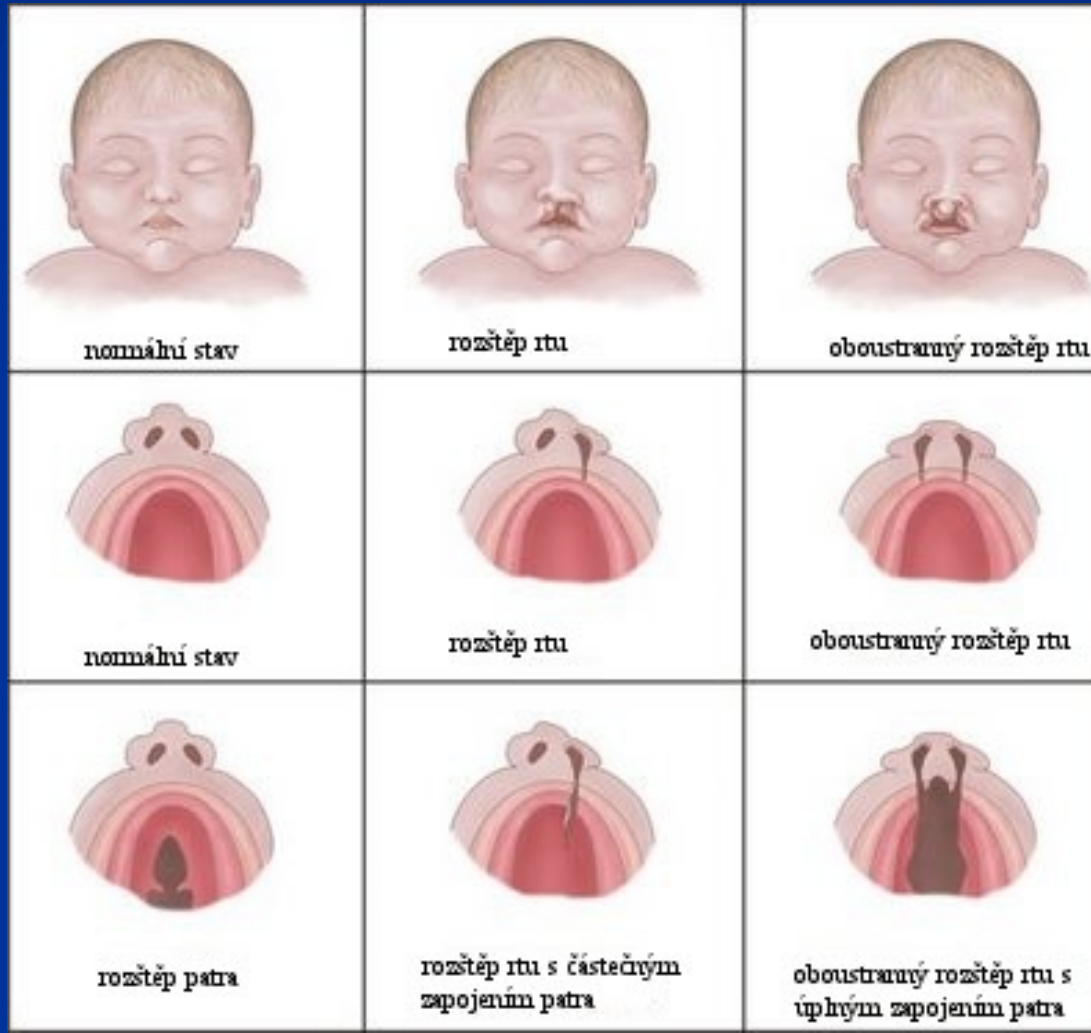

Cleft of the lip:

- Unilateral
- Bilateral

Cleft of the lip and palate

- Unilateral
- Bilateral

Cleft of the palate

- **Lateral facial cleft** (isolated or with mandibulofacial dysostosis): lack of fusion of the maxillary and mandibullary processes; uni- or bilateral
- **Oblique facial cleft**
(from upper lip to the eye, +CP; failure of fusion of the lateral nasal process with the maxillary process or caused by amniotic bands)
- **Median cleft of the upper lip**
(failure of fusion of the medial nasal processes; in several syndromes, in holoprosencephaly)
- **Median maxillary anterior alveolar clefts**
(bony defect in the midline of the maxilla between incisors)

Disturbances in size of teeth

- **Macrodontia**

- **Microdontia**

- **Genetic factors**

(microdontia in Down syndrome, in congenital heart diseases)

- **Environmental factors**

- **May involve the entire dentition**

Disturbances in form of teeth.

■ Dilaceration

- Tooth severely bent along its long axis, trauma
- Maxillary incisor

■ Taurodontism

- Pulp chamber higher, with no constriction in amelocemental junction
- Failure of Hertwig's sheath invaginate at the proper horizontal level
- Sporadic or assoc. with Klinefelter and poly-X chromosomes syndromes

■ Double teeth

- Developmental anomaly, teeth joined together (crowns, roots, or both (with/without joining of the pulp)
- More often in primary dentition
- Fusion (the union of two or more separate developin)
- Gemination (incomplete division of teeth)

■ Concrecence

- Acquired disorder, affects more often permanent dentition
- Teeth united by cementum (anatomically close teeth (2nd and 3rd maxillary molar, hypercementosis in inflammation)



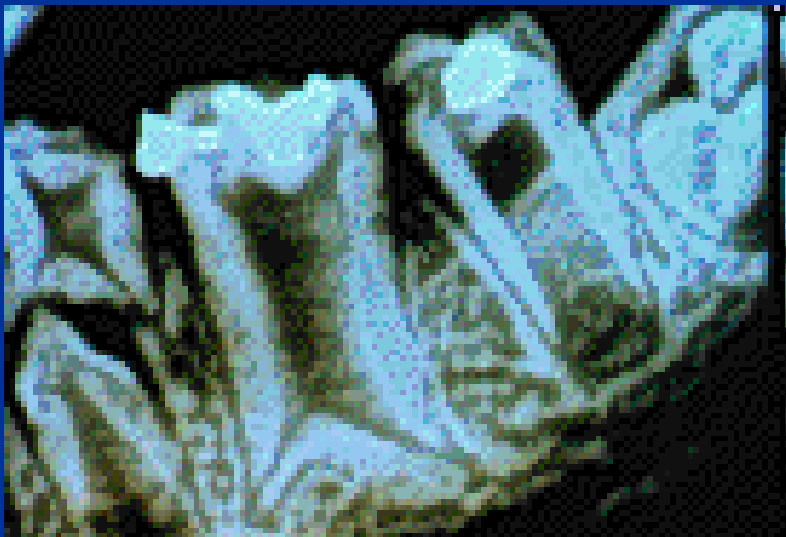

Taurodontism



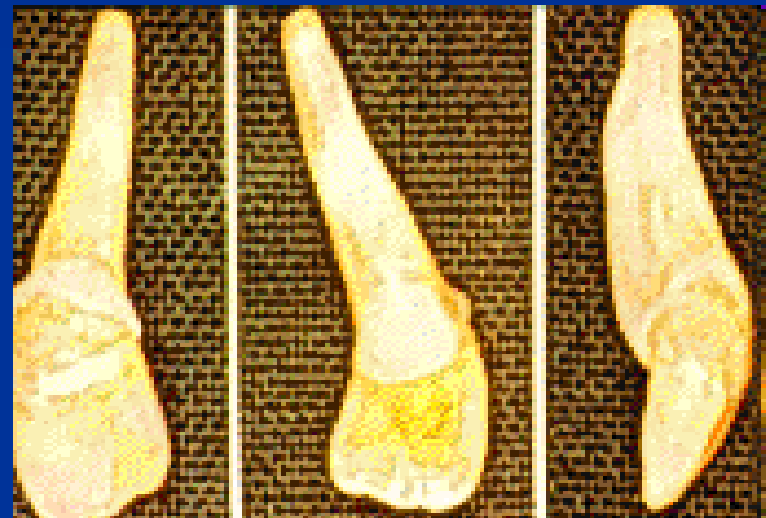

Dilaceration



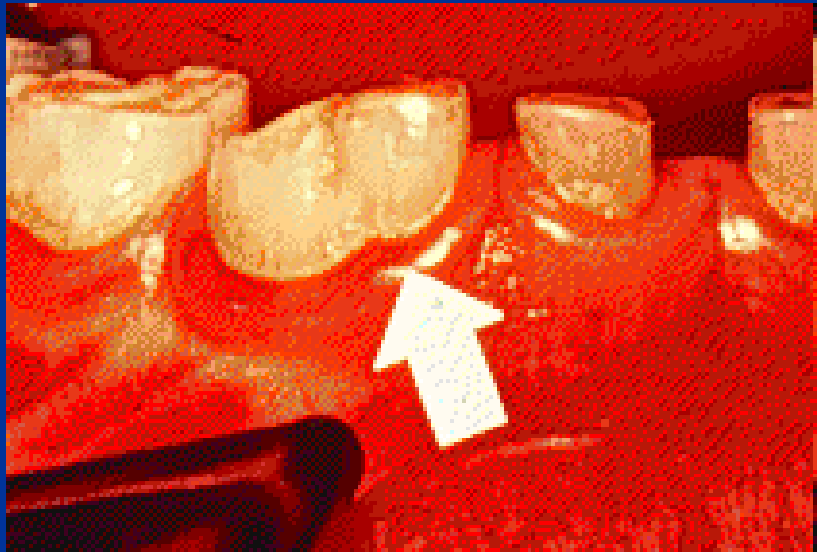

Fusion



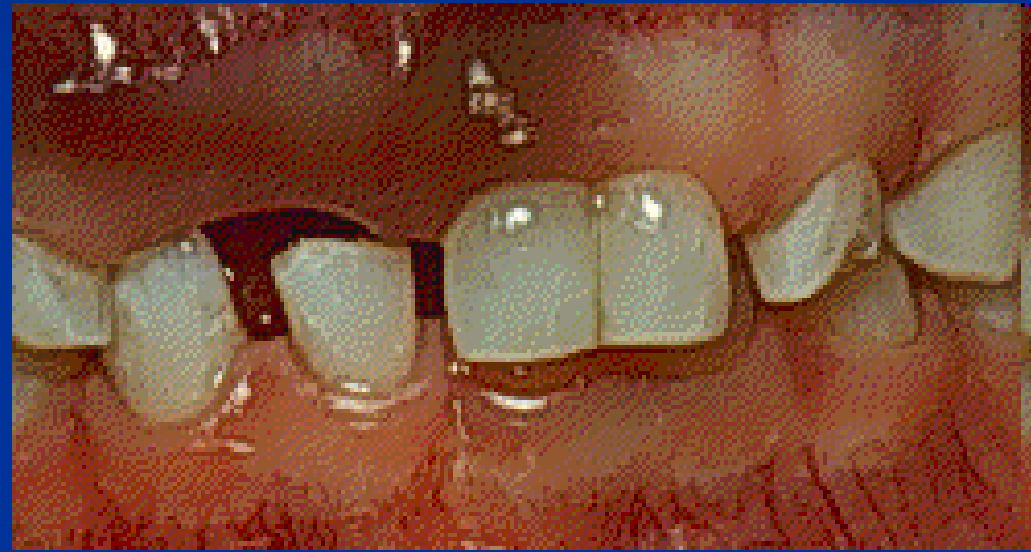

Gemination

Disturbances in structure of teeth

- Disturbances in structure of enamel
- Disturbances in structure of dentine
- Disturbances in structure of cementum

Amelogenesis

Secretory phase

Secretions of enamel matrix proteins by ameloblasts: amelogenin, enamelin, ameloblastin, tuftelin

Enamel matrix proteins – maturation initiation

Crystallites growing mainly in length, little in width or thickness

Amount of matrix produced determines thickness of enamel and crown morphology

Maturation phase

Secretion of matrix protein ceases

Growth in length of crystallites is terminated

Secretion of proteolytic enzymes and degradation of matrix proteins

Crystallites growing in width and thickness

- Defective matrix production – *enamel hypoplasia*



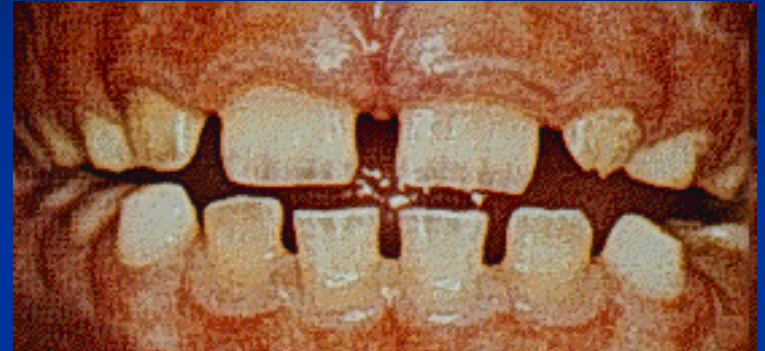

- Defective maturation/mineralisation – *hypomineralized enamel*



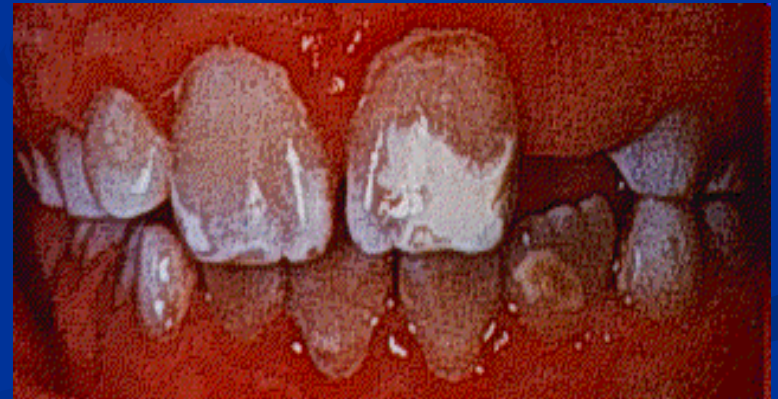

Local causes of developmental abnormalities of enamel

Infection, trauma, radiotherapy. Idiopathic.

General causes

Environmental/systemic causes (chronological dysplasias)

Prenatal

Infections: rubeolla, syphilis, ...
Maternal diseases
Excess fluoride ions

Neonatal

Hemolytic disease of newborn
Hypocalcaemia
Premature birth/prolonged labour.

Postnatal

Infections (viral exanthemata)
Heart diseases, endocrinopathies, GIT diseases
Avitaminosis (D)
Chemotherapy
Excess fluoride ions

Genetic causes

Teeth affected

Amelogenesis imperfecta

+ generalized defects

Ectodermal dysplasia syndromes , Down syndrome

Genes encoding enamel proteins.

- Amelogenin
- Enamelin
- Ameloblastin
- Tuftelin

Amelogenesis imperfecta.

■ 2 types:

- hypomineralized/hypomaturation type

(normal tooth morphology when first erupt, soft chalky enamel easily lost, exposing dentine)

- hypoplastic type

(enamel of normal hardness, variable thickness)

■ AD most often; rare XR (amelogenin)

Local causes of developmental abnormalities of dentine

Trauma, radiotherapy, Turner teeth (due to trauma/infection of primary teeth)

General causes of developmental abnormalities of dentine

Dentinogenesis imperfecta

Typ I | assoc. with osteogenesis imperfecta

Typ II | Teeth only affected, AD, both dentitions affected, discoloration (amber like), obliteration of pulp

Typ III | Racial isolate in USA, type II like

Dentinal dysplasia

Typ I | Radicular (rootless teet)

Typ II | Coronal

Environmental/systemic causes

Avitaminosis D

Hypophosphatemia

Hypophosphathasia

Juvenile hypoparathyroidism

Other mineral deficiencies, drugs, chemotherapeutics,...

Turner tooth

- enamel hypoplasia involving a solitary permanent tooth; related to infection in the primary tooth that preceded it or to trauma during odontogenesis.
- enamel discoloration, abnormal coalescence or enamel missing; in severe cases dentine and cementum also affected

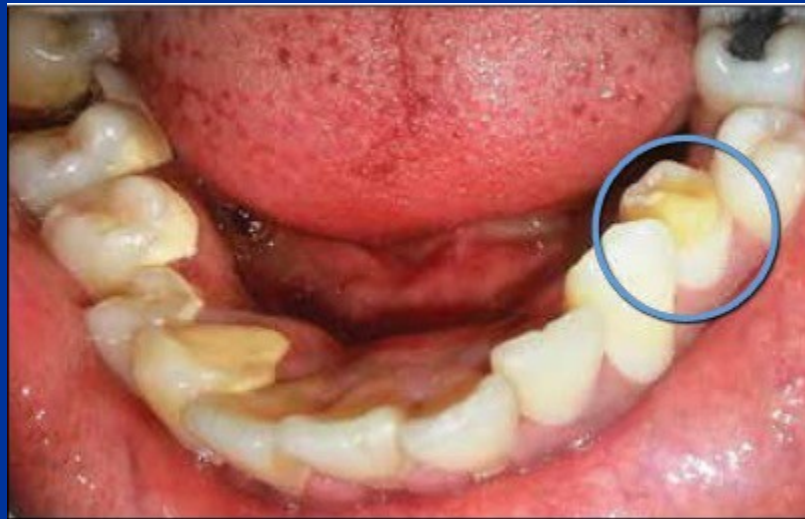

Regional odontodysplasia („ghost teeth“)

- Unknown etiology
- Abnormalities of enamel, dentin, pulp, dental follicle
- Both dentition affected
- Delayed eruption of abnormally formed tooth
- Reduced radioopacity of the teeth with lost of distinction between enamel and dentine („ghostly“ appearance)



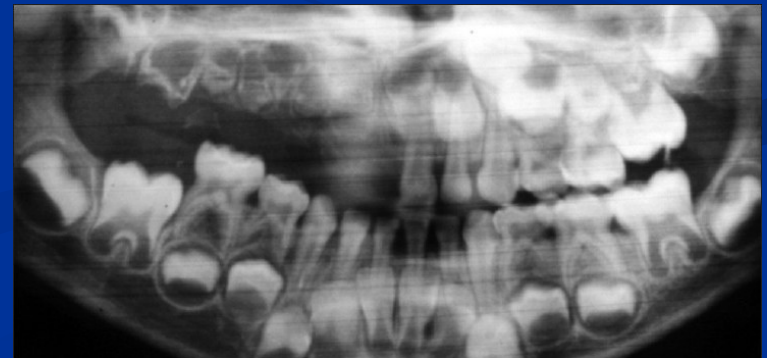

Regional odontodysplasia („ghost teeth“)

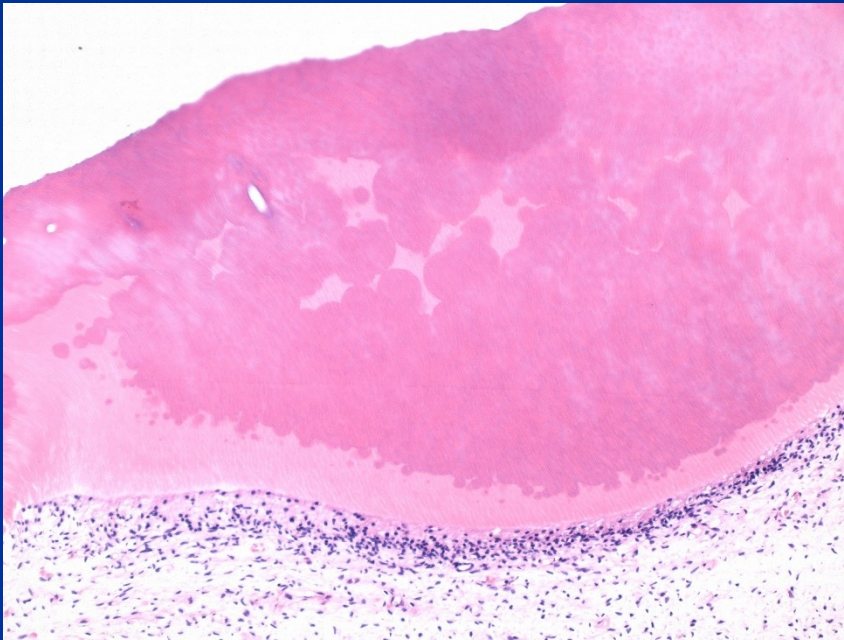

Dentine, mostly atubular, with fields of amorphous dentine with globular formations.

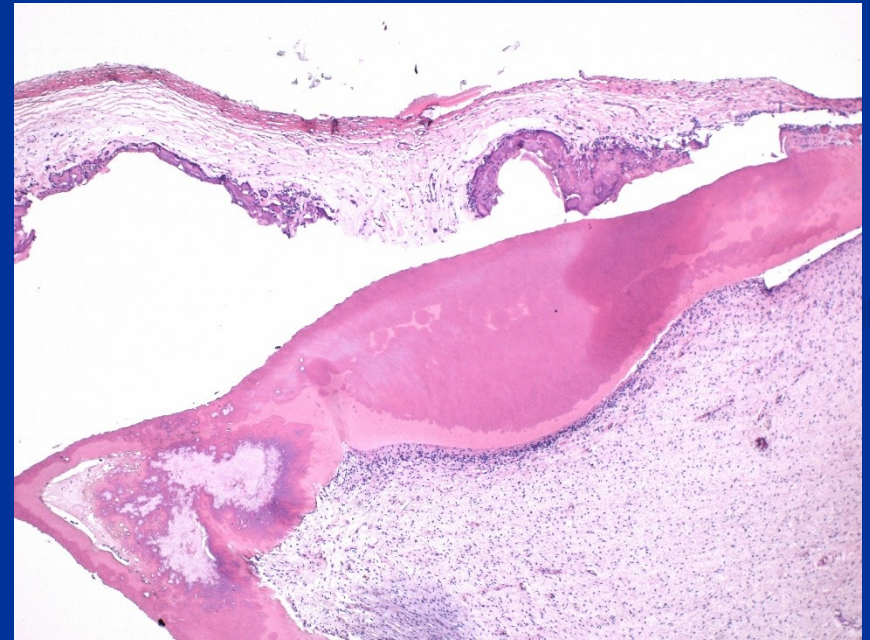

Hypoplastic enamel with globular calcifications, mostly atubular dentine, with clefts.

Regional odontodysplasia („ghost teeth“)



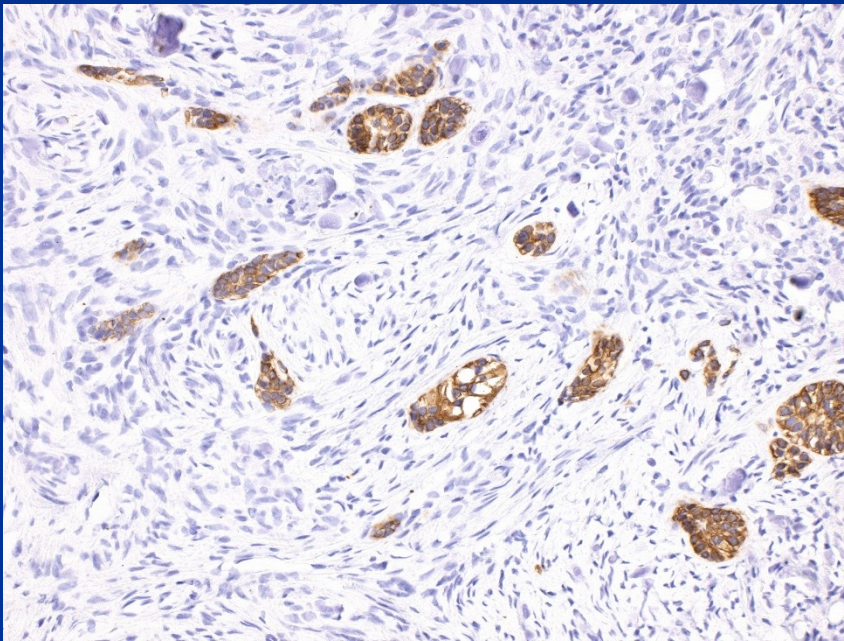

Follicular tissues of unerupted tooth with remnants of odontogenic epithelium (immunohistochemically with positive expression of cytokeratins – epithelial tissues markers).



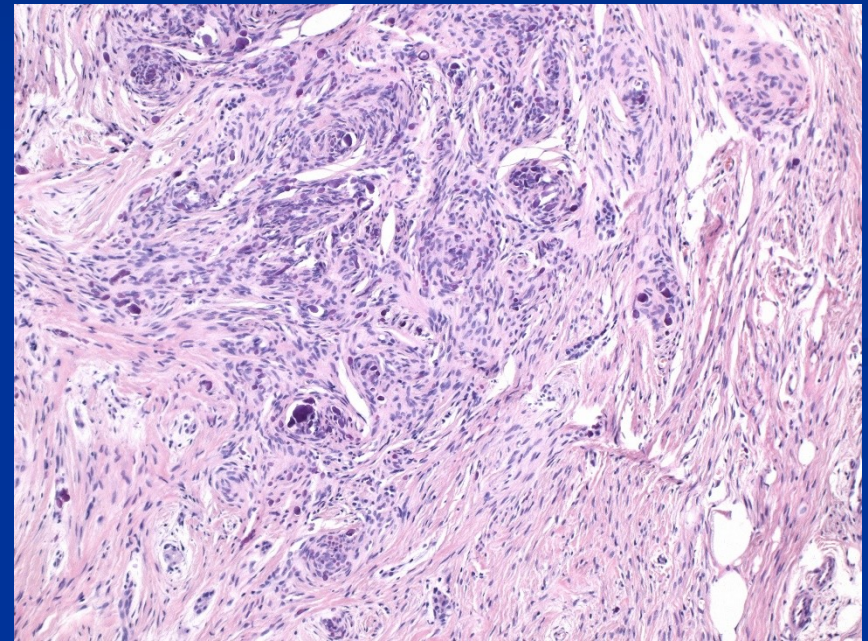

Follicular tissues of unerupted tooth with remnants of odontogenic epithelium, fibrous tissues and calcifications of soft tissues.

Disturbance in structure of cementum.

- Coronal third covered by a narrow layer of acellular (primary) cementum
- apical 2/3 covered by an additional thicker layer of cellular (secondary) cementum
- **Hypercementosis**
 - Idiopathic or known causes
 - Ankylosis, concretion
 - causes: periapical inflammation, mechanic stimulation, functionless/unerupted tooth, Paget's disease of bone
- **Hypocementosis**
 - In hypophosphatasia, in cleidocranial dysplasia,.....

Causes of macroglossia

Congenital and hereditary

Vascular malformations

Hemihyperplasia

Cretinism

Beckwith-Wiedemann syndrome (omphalocele, visceromegaly, gigantism, hypoglycemia)

Down syndrome

Mucopolysaccharidoses

Neurofibromatosis

Multiple endocrine neoplasia, type 2B

Acquired

Edentulous patients

Amyloidosis

Myxedema

Acromegaly

Angioedema

Tumors

- **Microglossia**

- **Aglossia**

(in oromandibular-limb hypogenesis syndrome)

- **Ancyloglossia (tongue-tie)**

(short, thick lingual frenum)



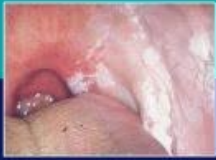

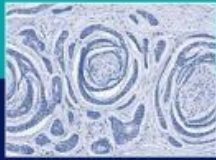

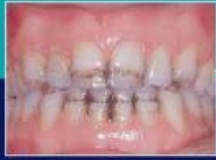

Oral Pathology

Fourth Edition

J. V. Soames and J. C. Southam

OXFORD

Oral & Maxillofacial PATHOLOGY



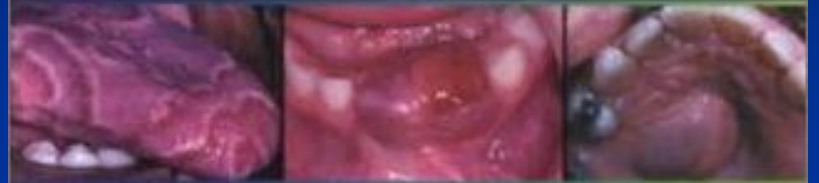

SECOND EDITION

Neville
Damm
Allen
Bouquot



- Oral pathology textbook not necessary
- Material from lectures obligatory!

