

# Základy osteologie

Obratle, žebra a kosti přední končetiny



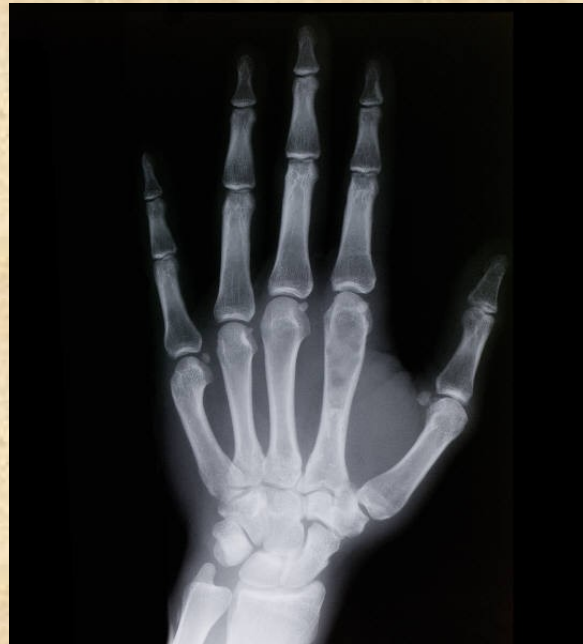

# Obratle a žebra

# Atlas (nosič)

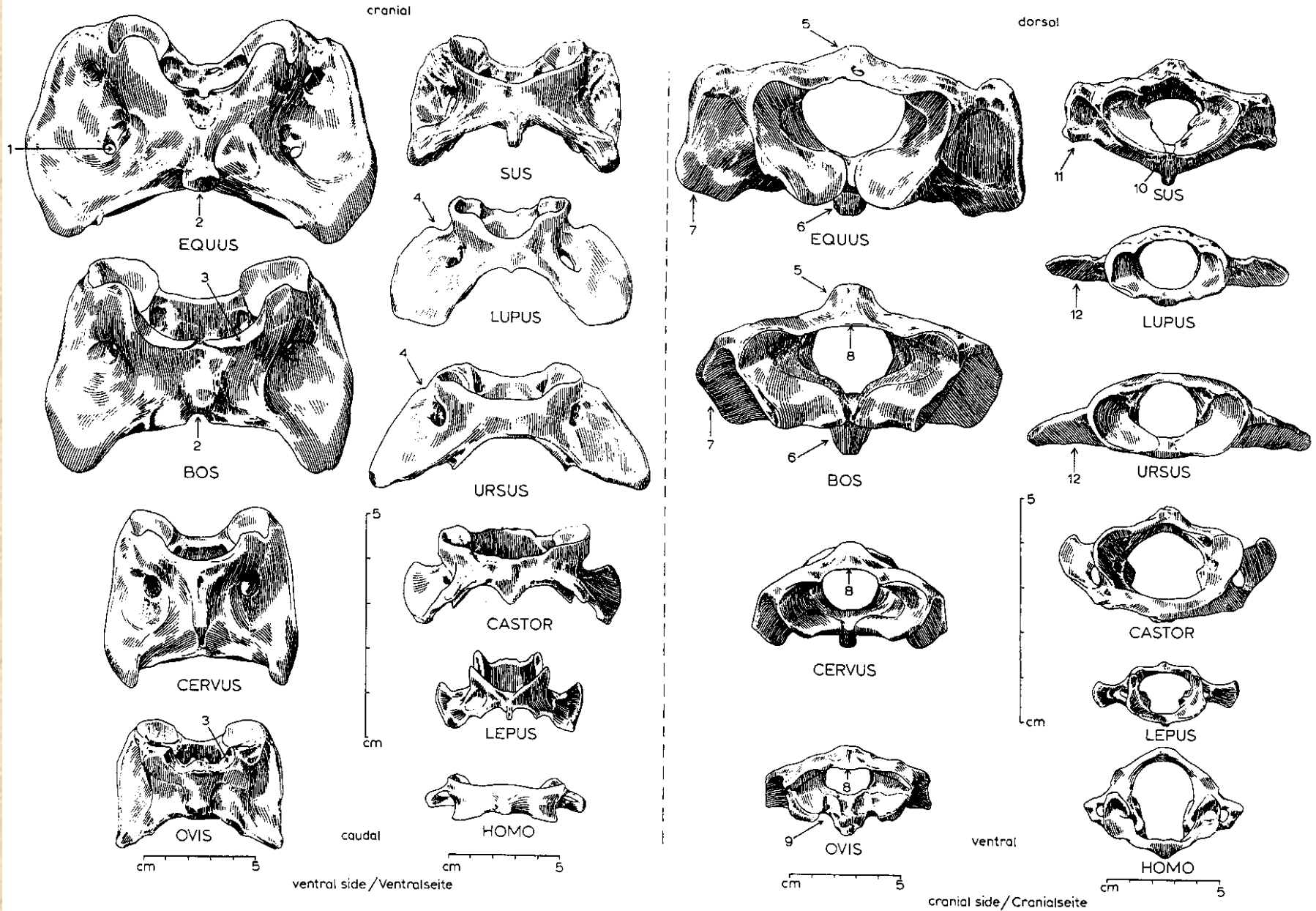

# Obratle a žebra

# *Epistrofeus (čepovec)*



# Obratle a žebra

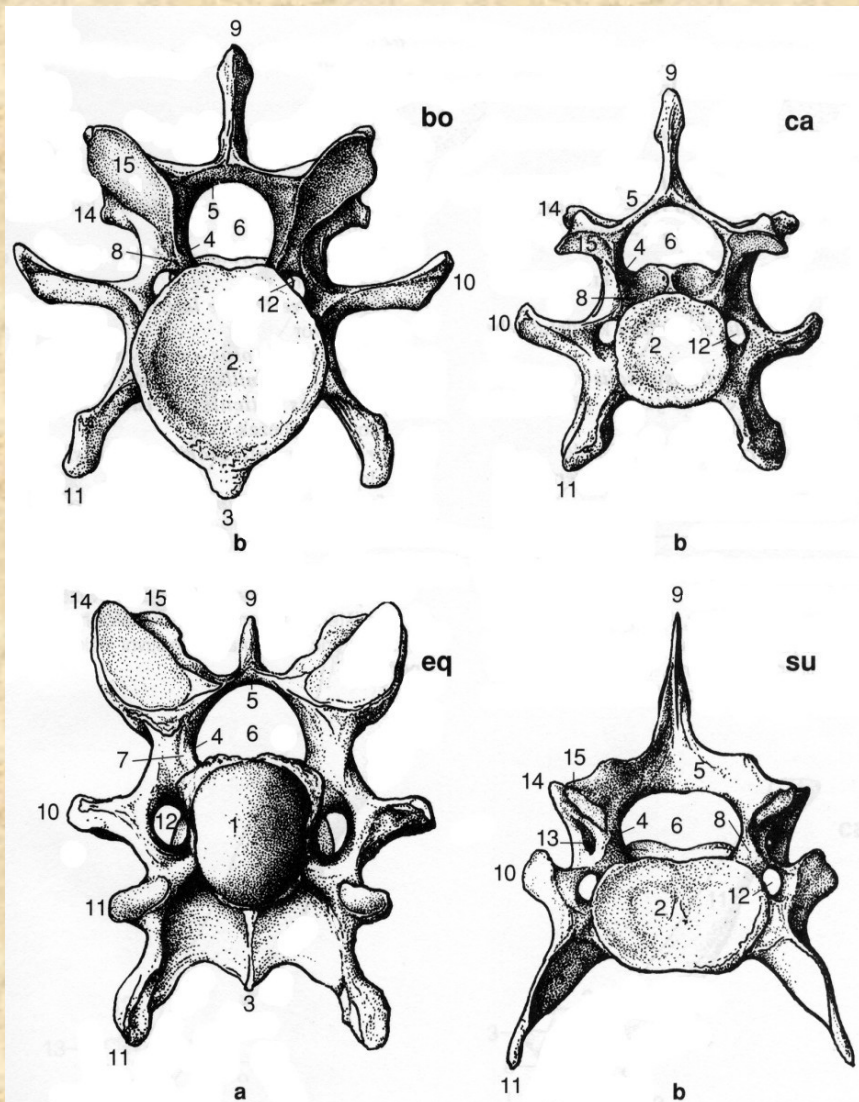

**Krční obratle (*vertebra cervicis*)**

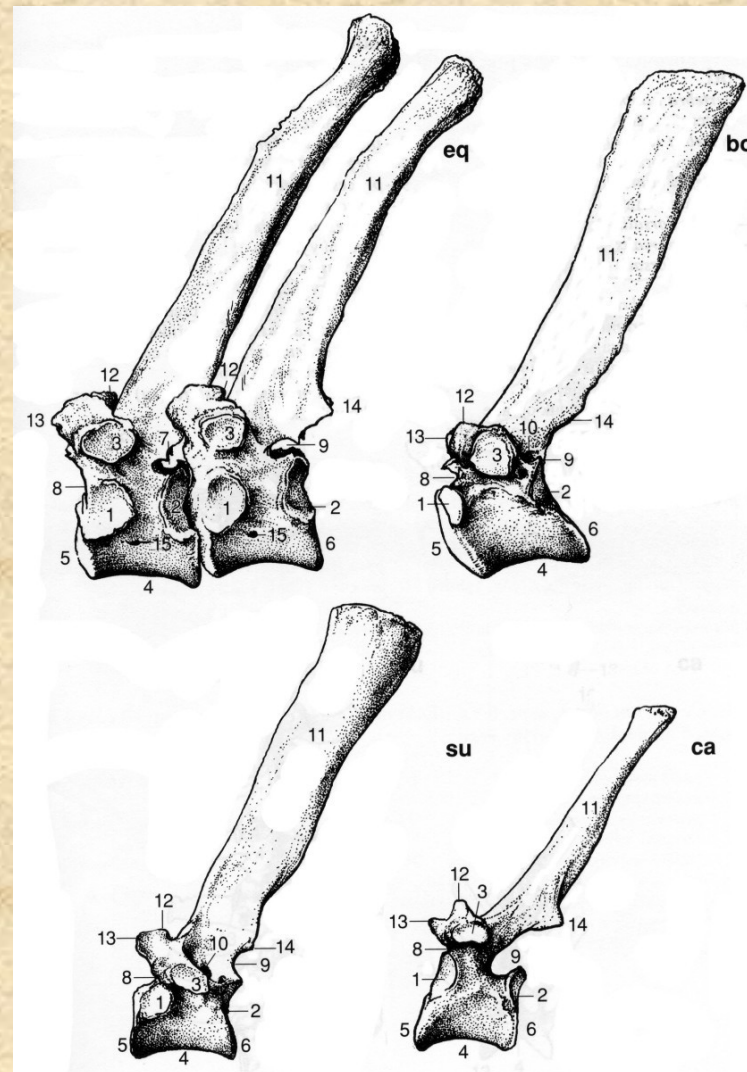

**Hrudní obratle (*vertebrae thoracicae*)**

# Obratle a žebra

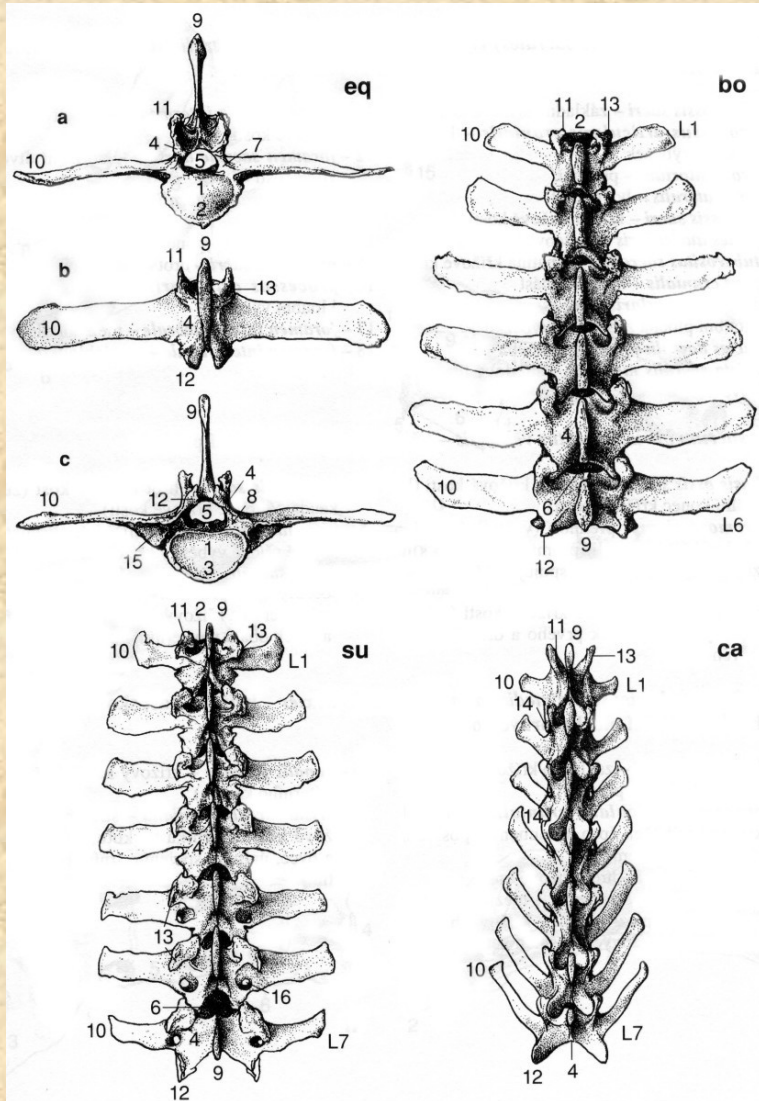

Bederní obratle (*vertebrae lumbales*)

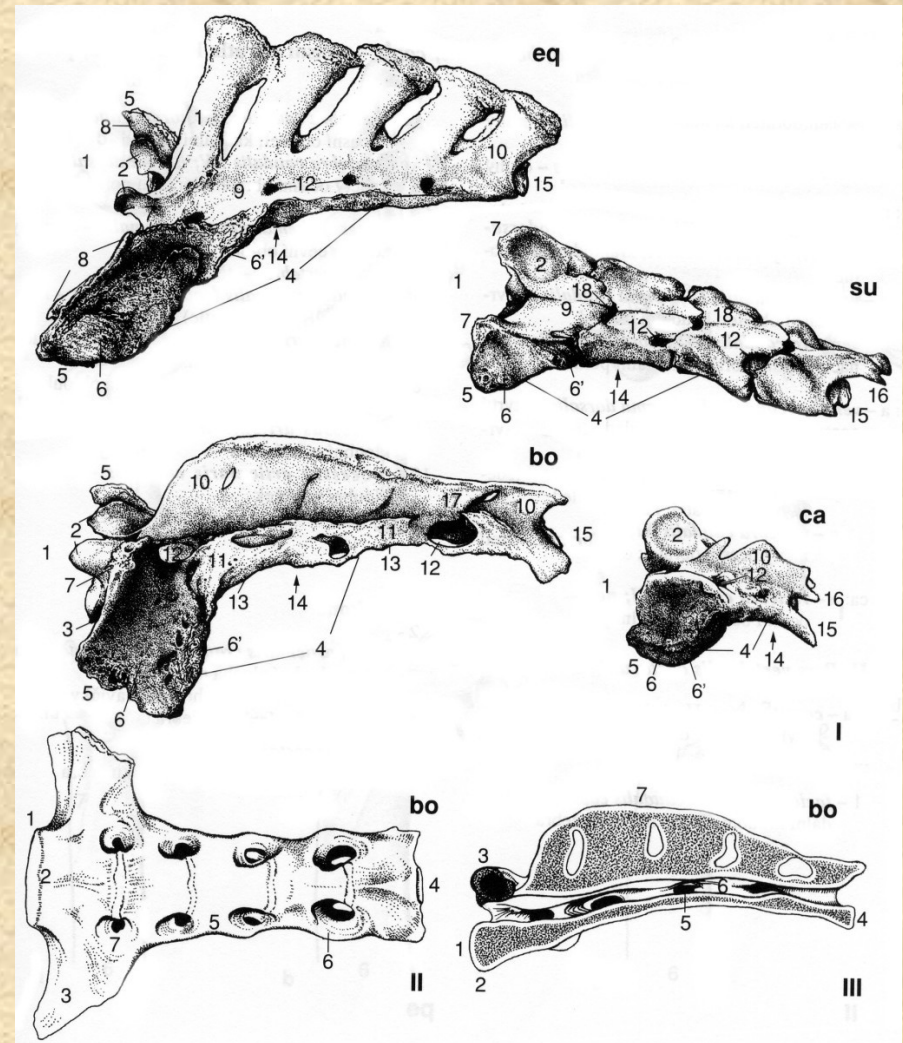

Kost křížová (*os sacrum*)

# Obratle a žebra

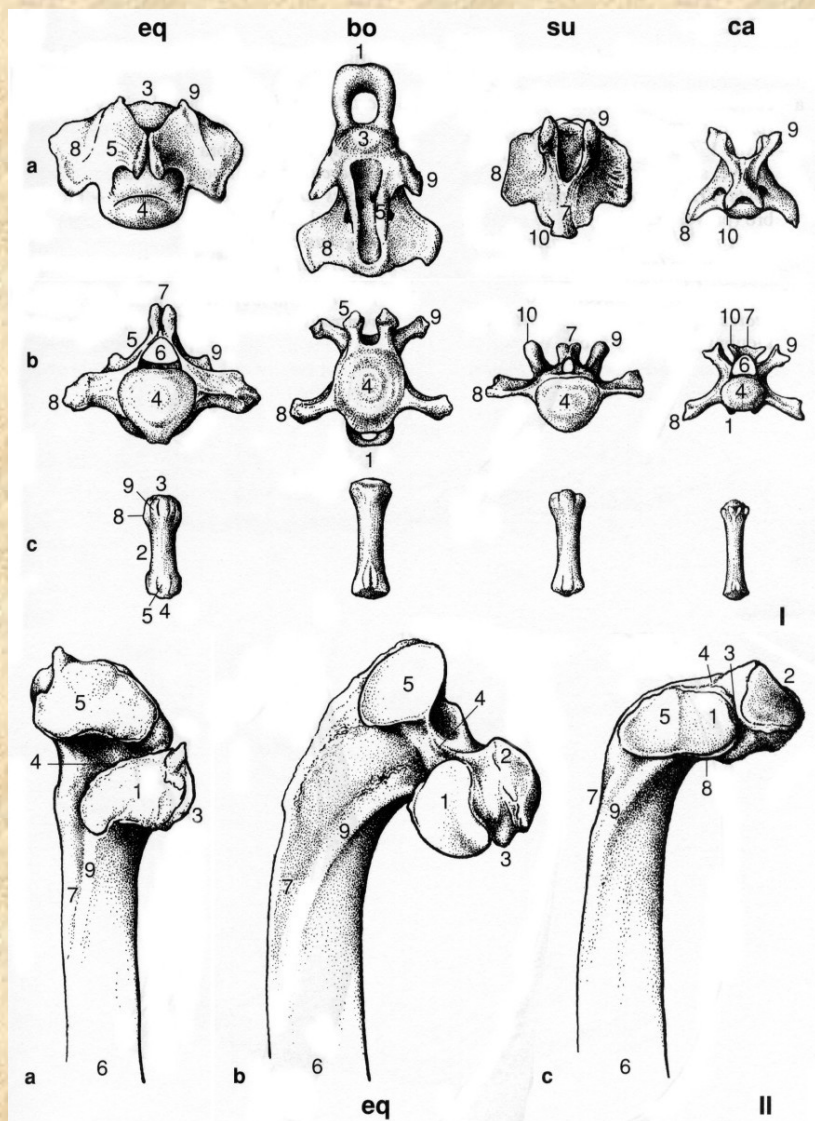

**Ocasní obratle (*vertebrae caudales*)  
a hlavičky žebří (caput costae) koně**

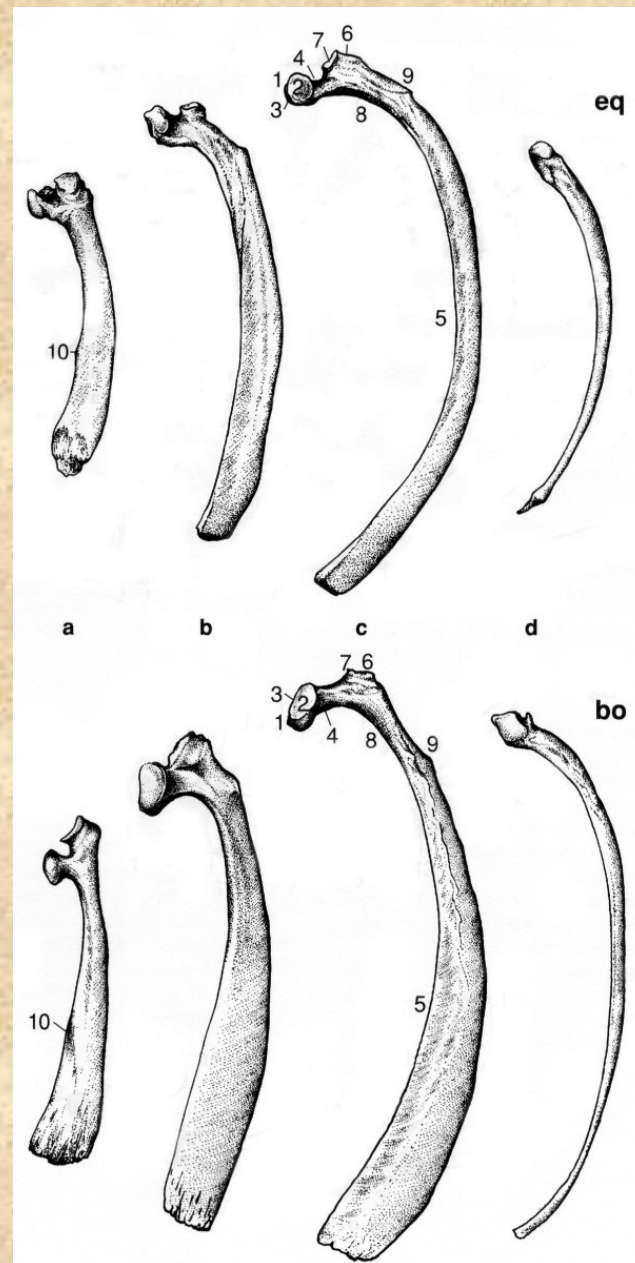

**Žebra (*costae*)**

# Hrudní kost (*sternum*)

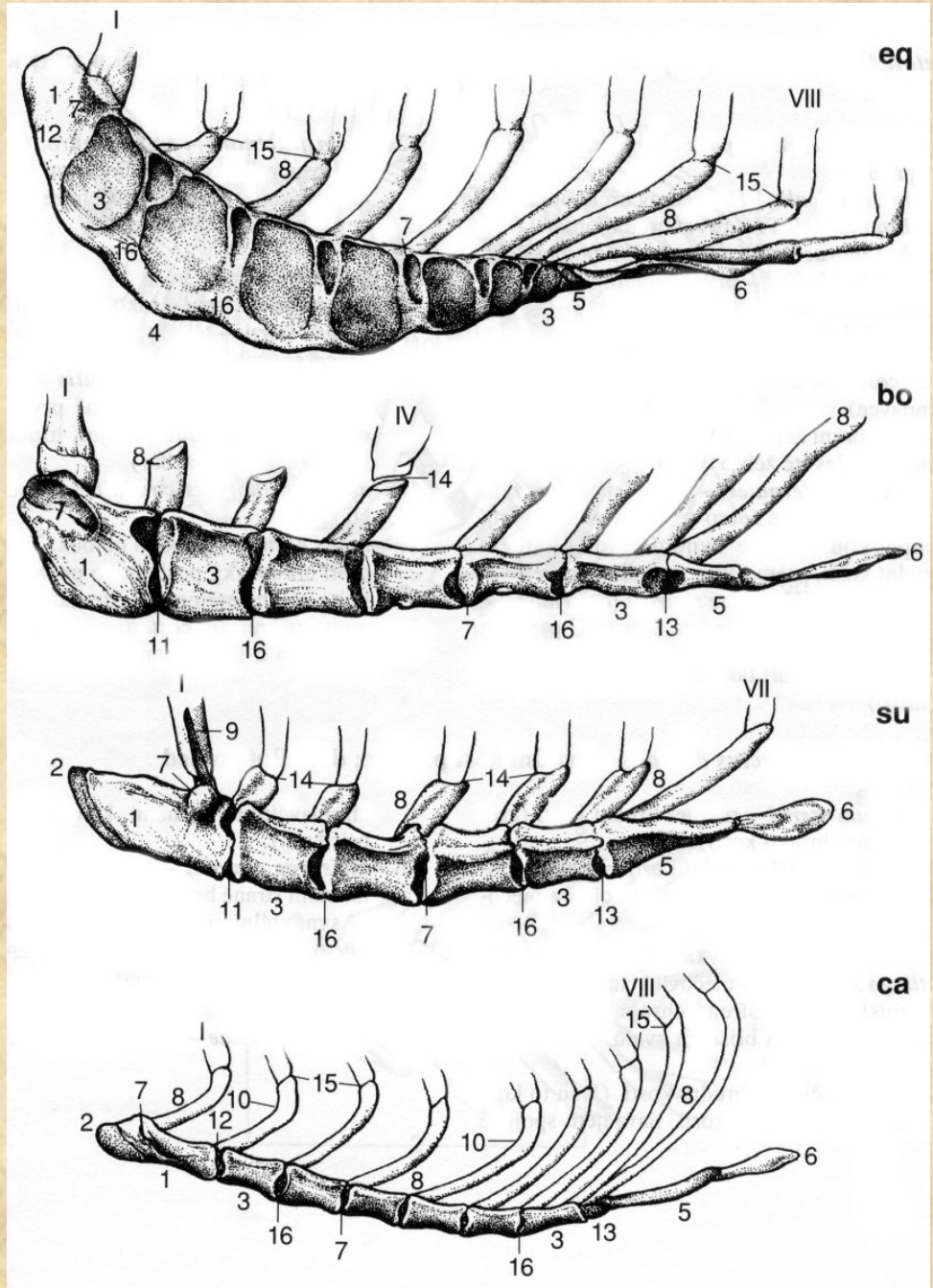

# Obratle vlka

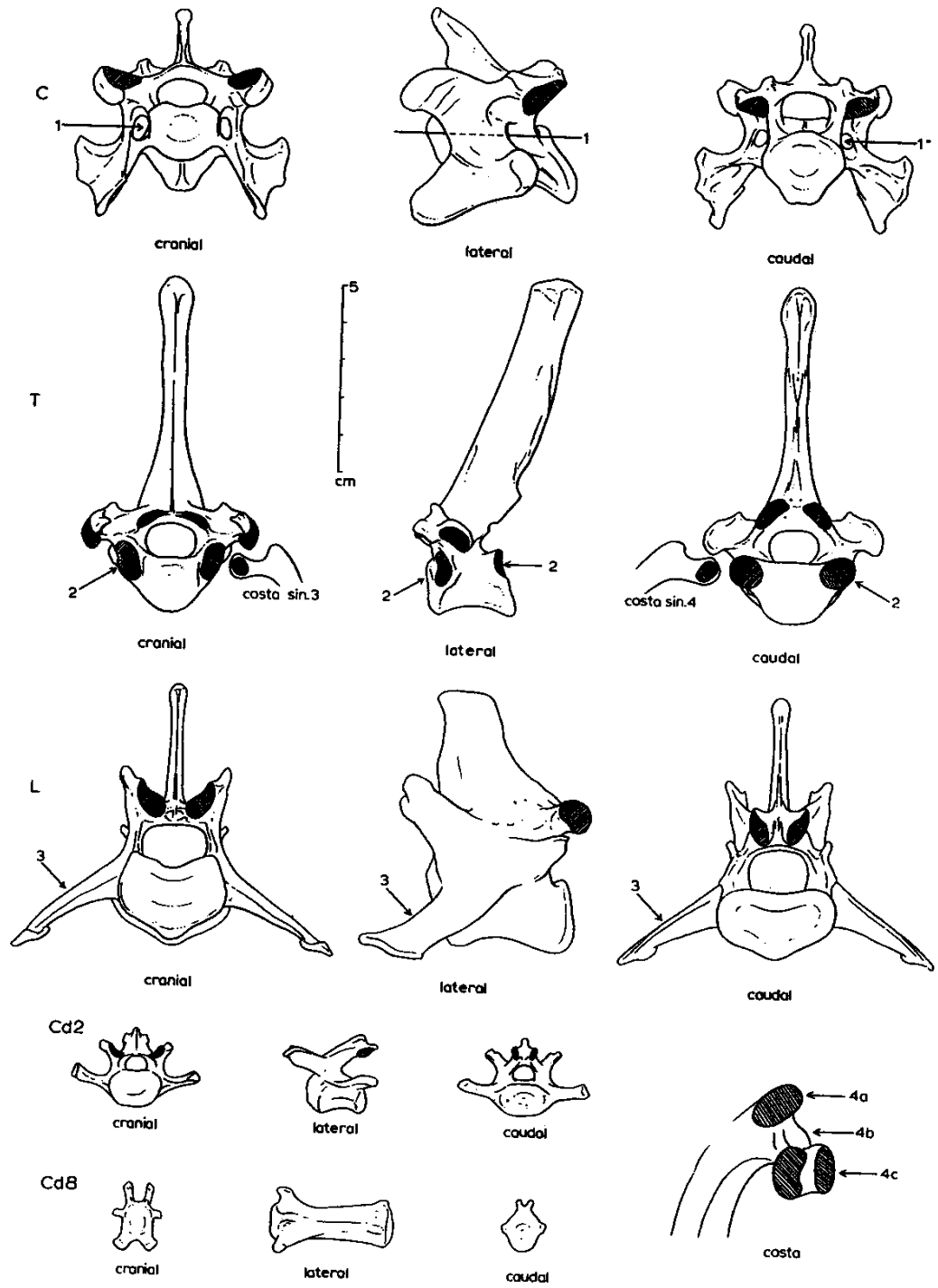

# Lopatka (*scapula*)



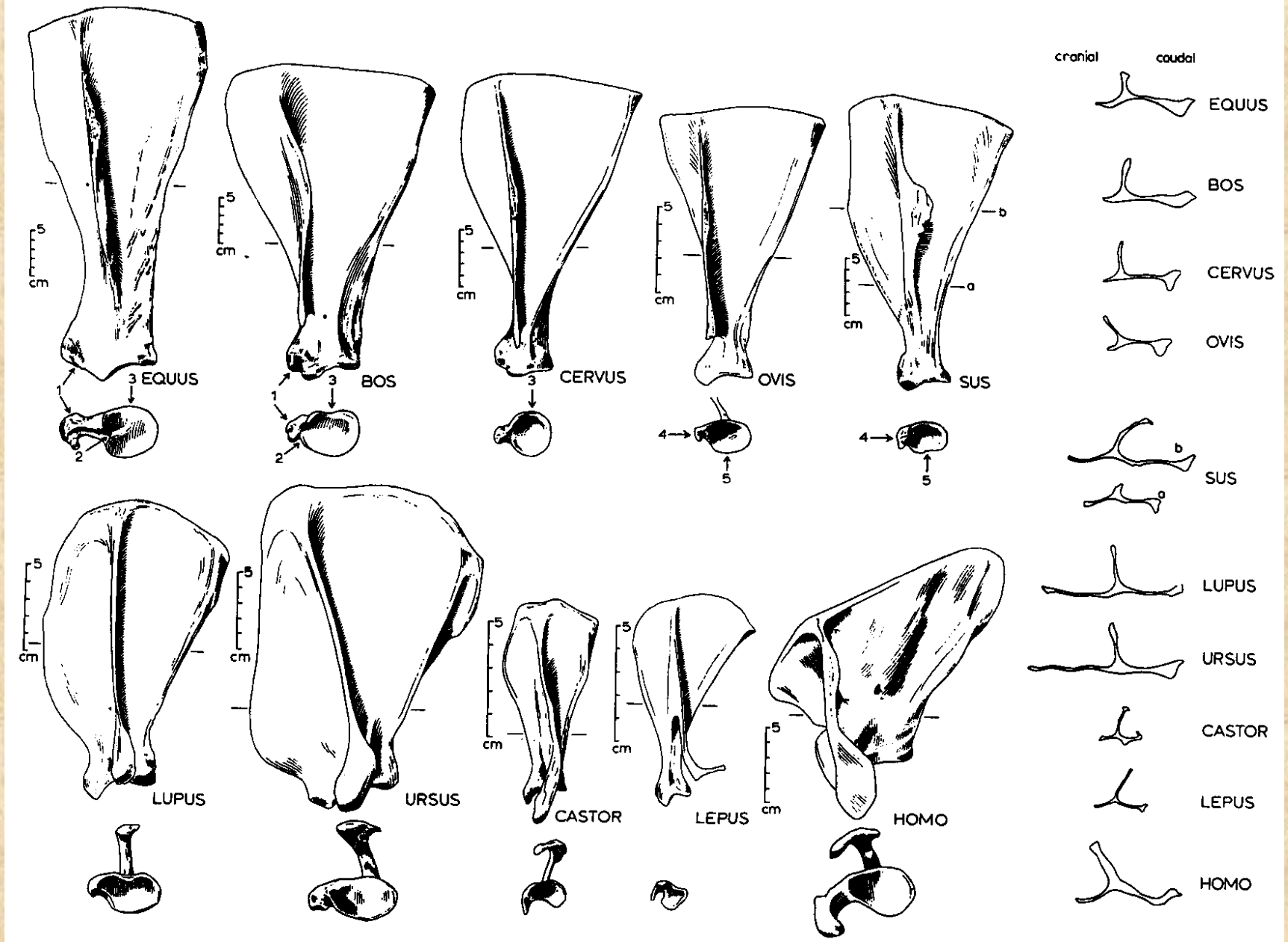

# Pažní kost (*humerus*)



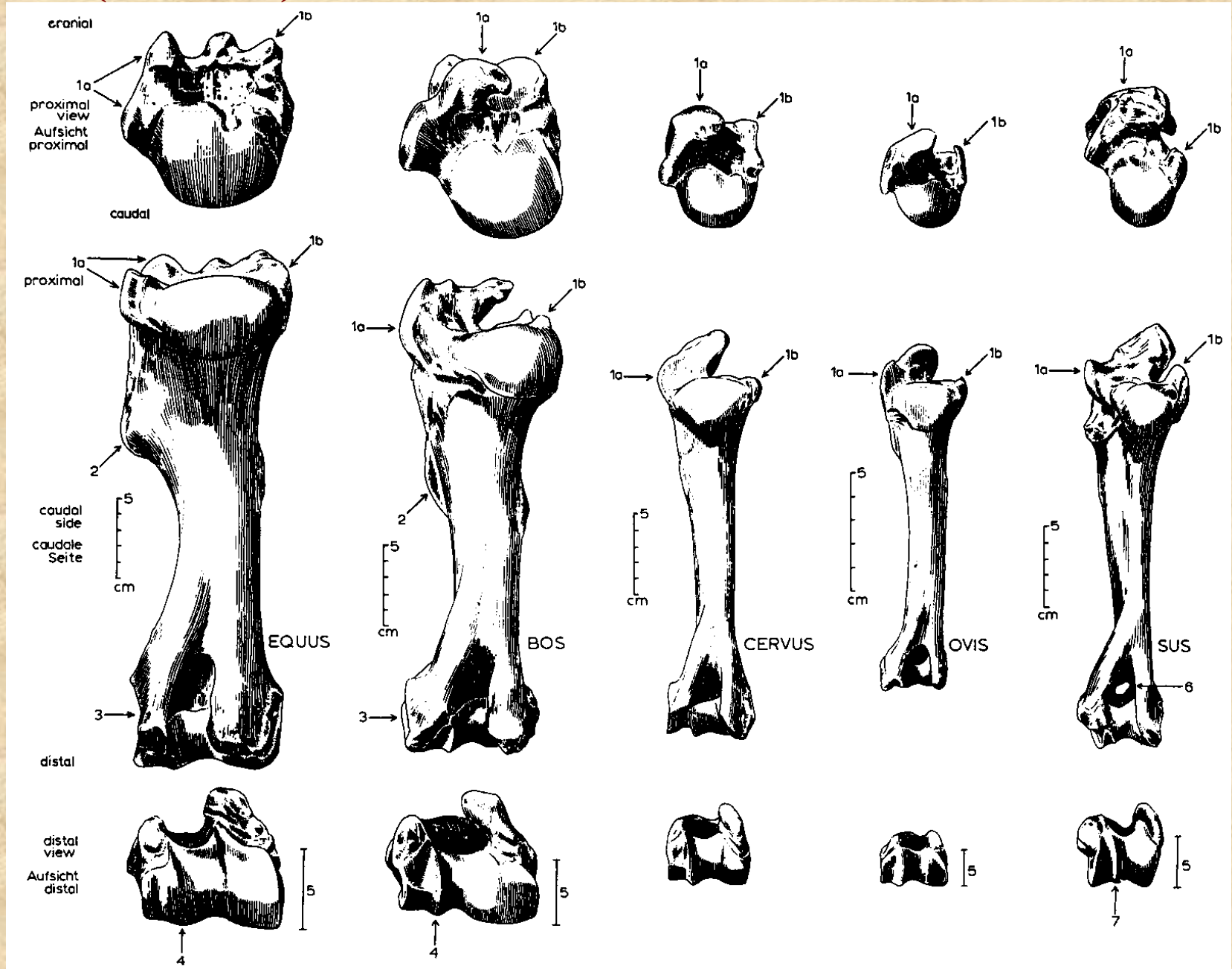

# Pažní kost (*humerus*)



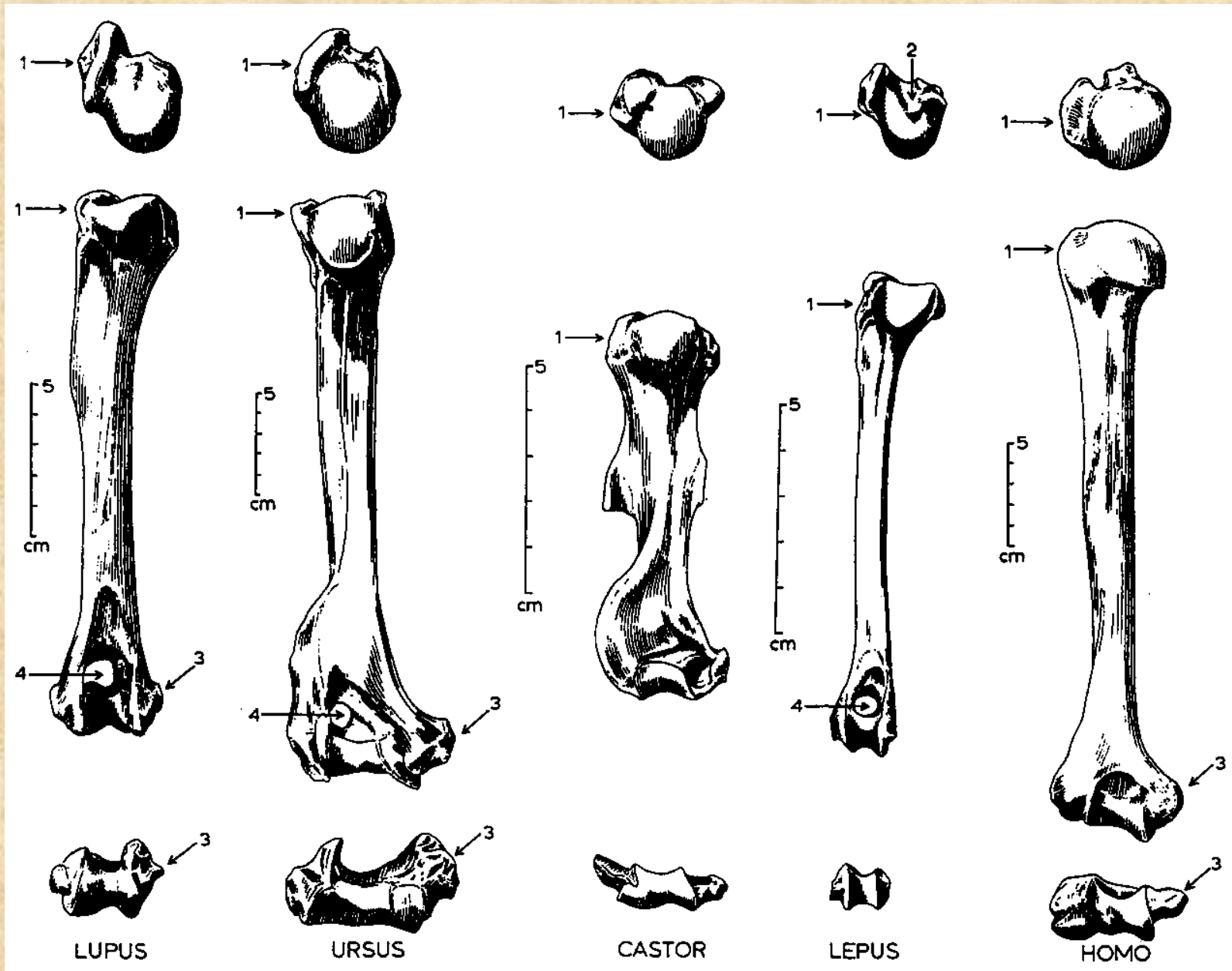

# Vřetenní kost (*radius*)



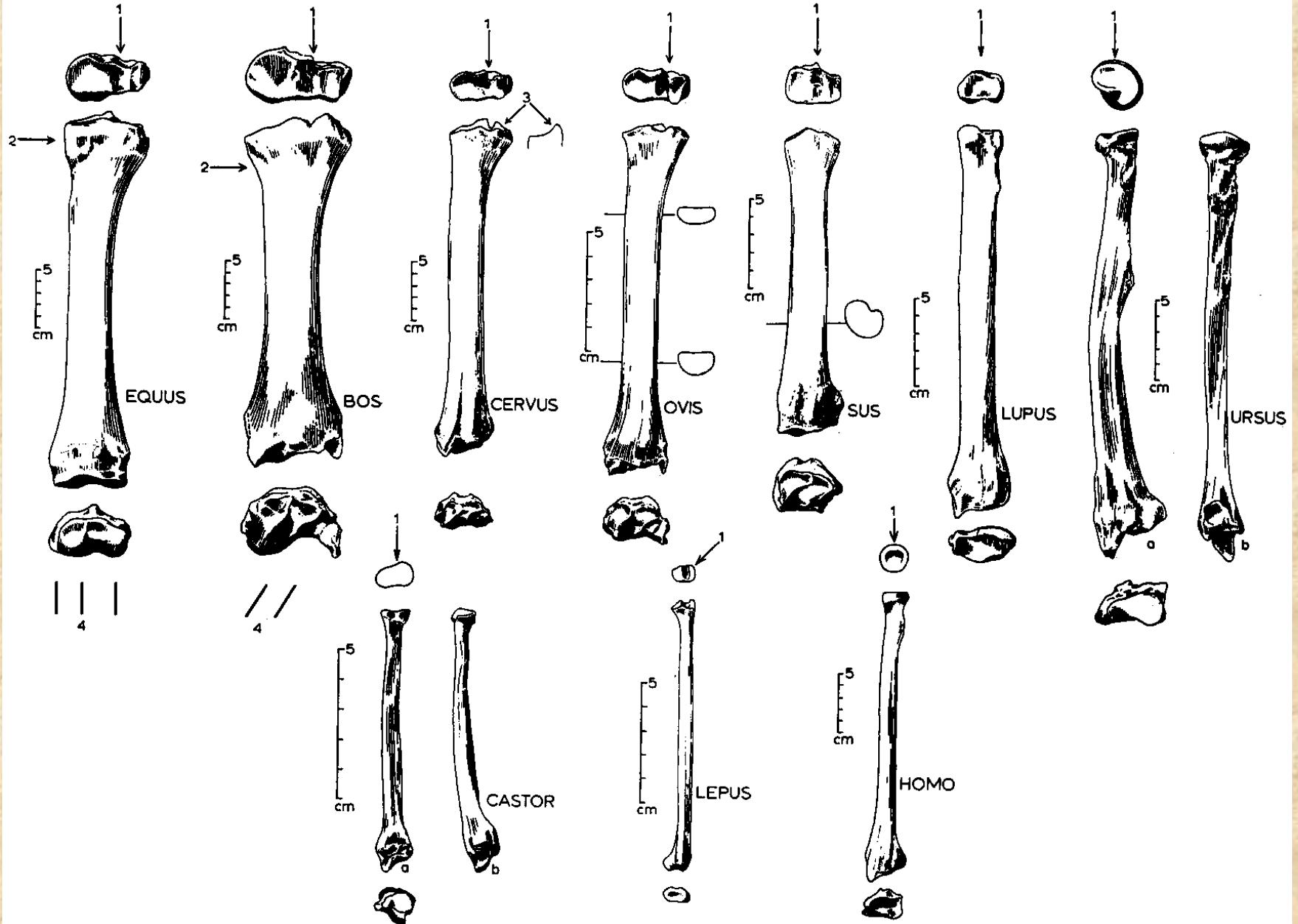

# Loketní kost (*ulna*)



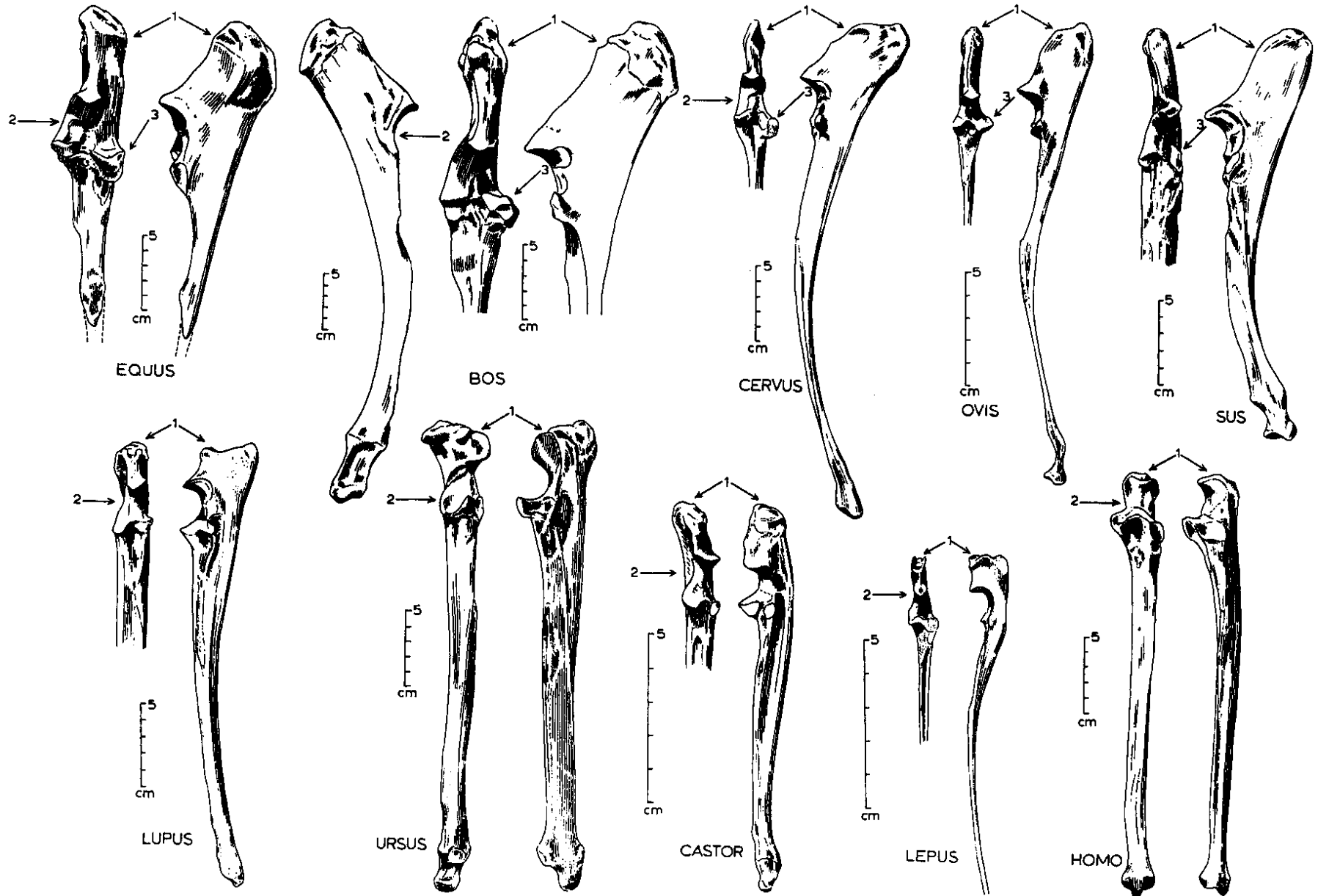

# Stavba Autopodia



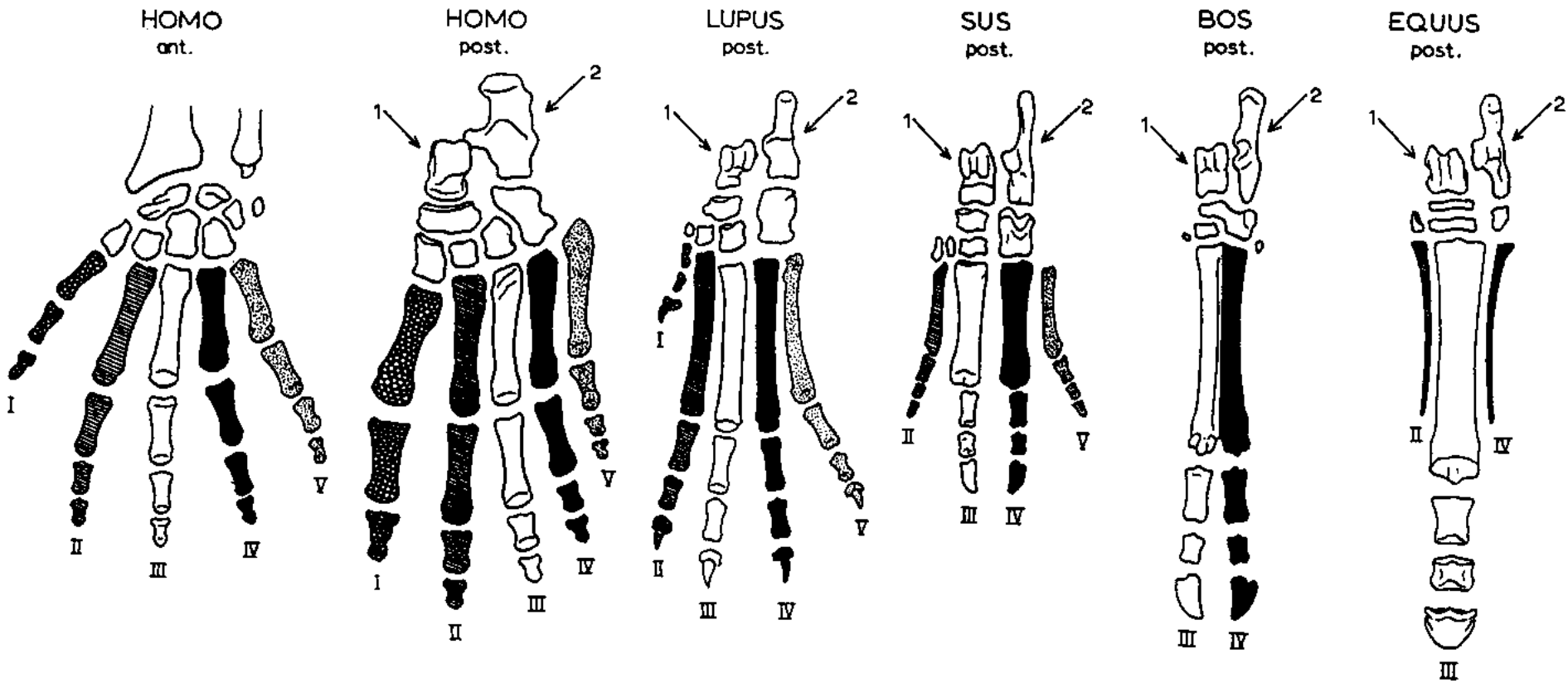

# Zápěstí (*carpus*)

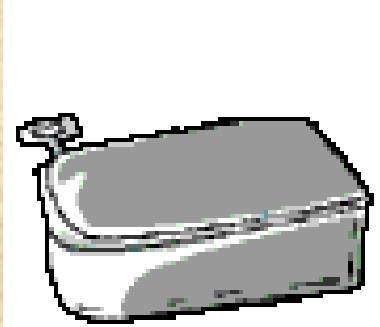

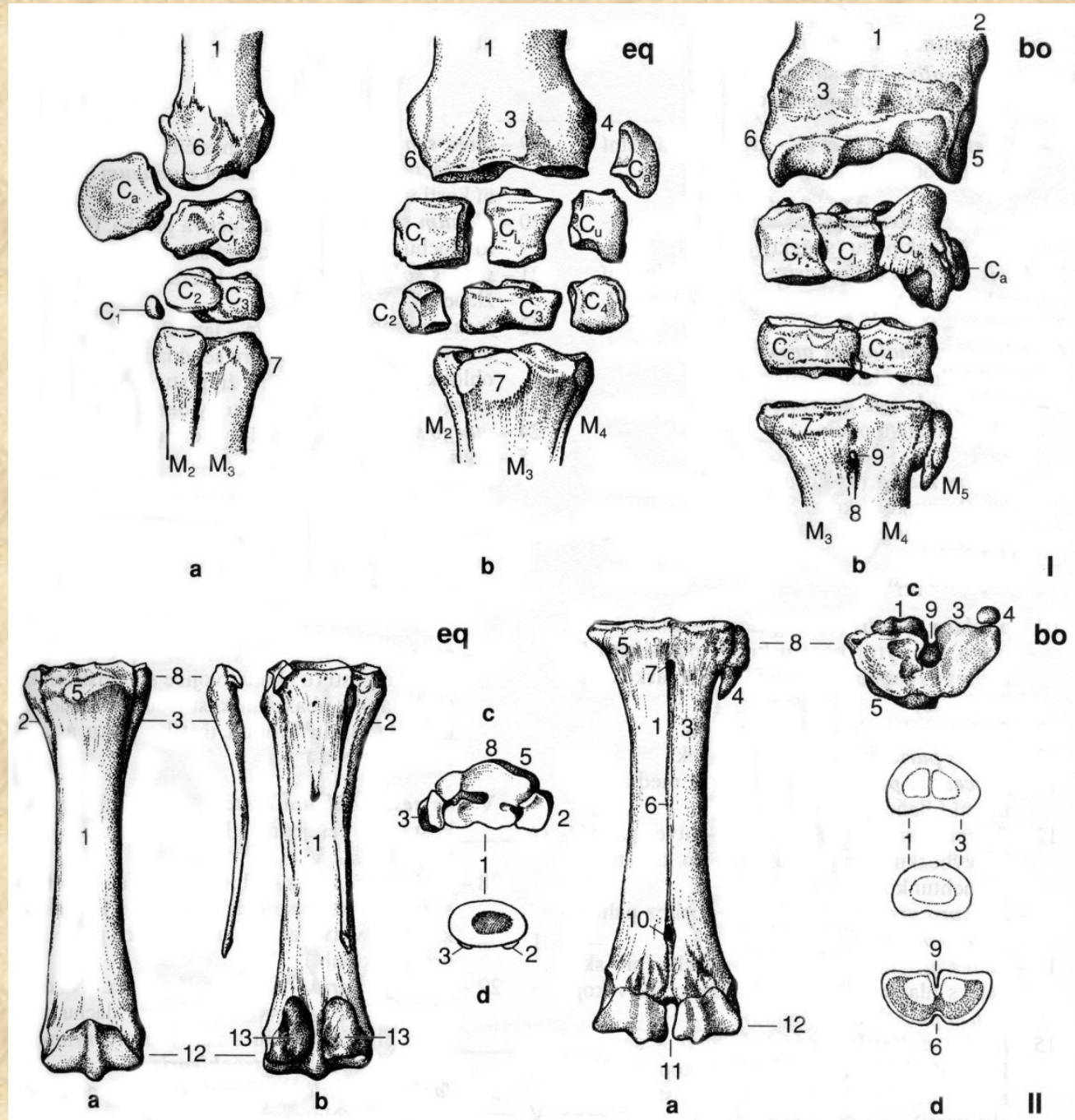

# Rozdíl mezi záprstními a nártními kostmi

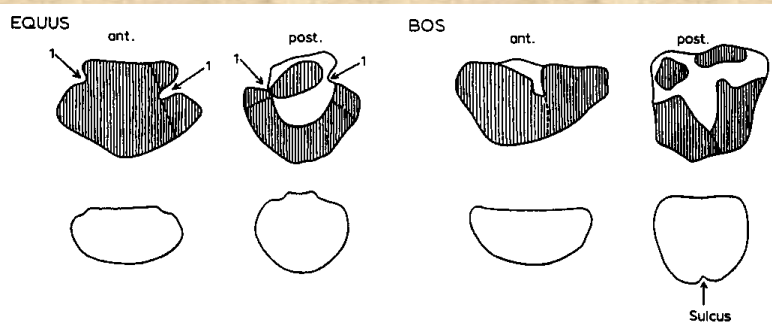

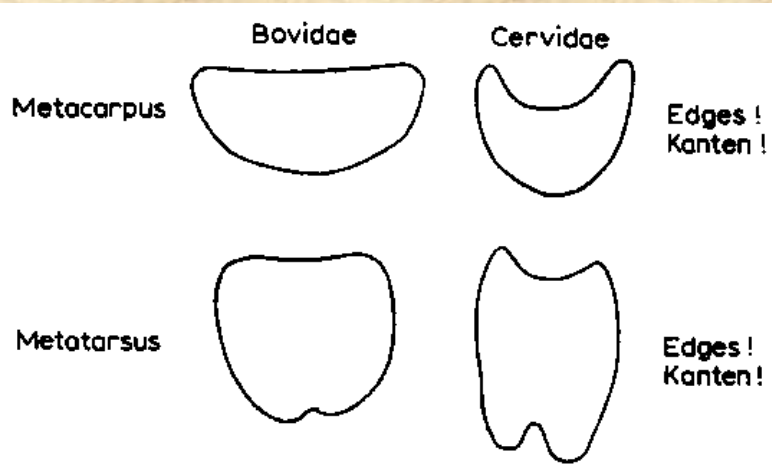

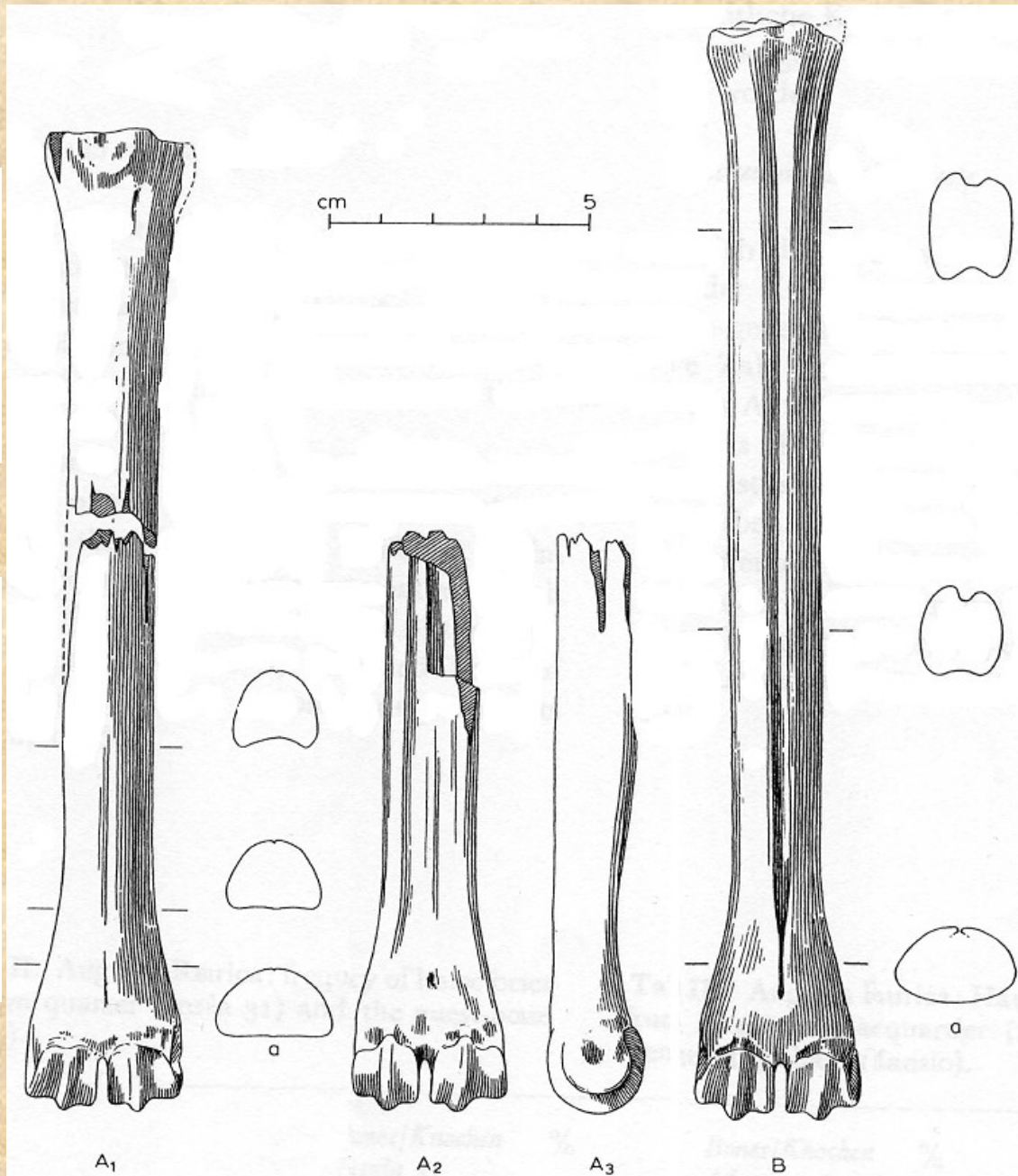

# Záprstní kosti (*metacarpalia*)



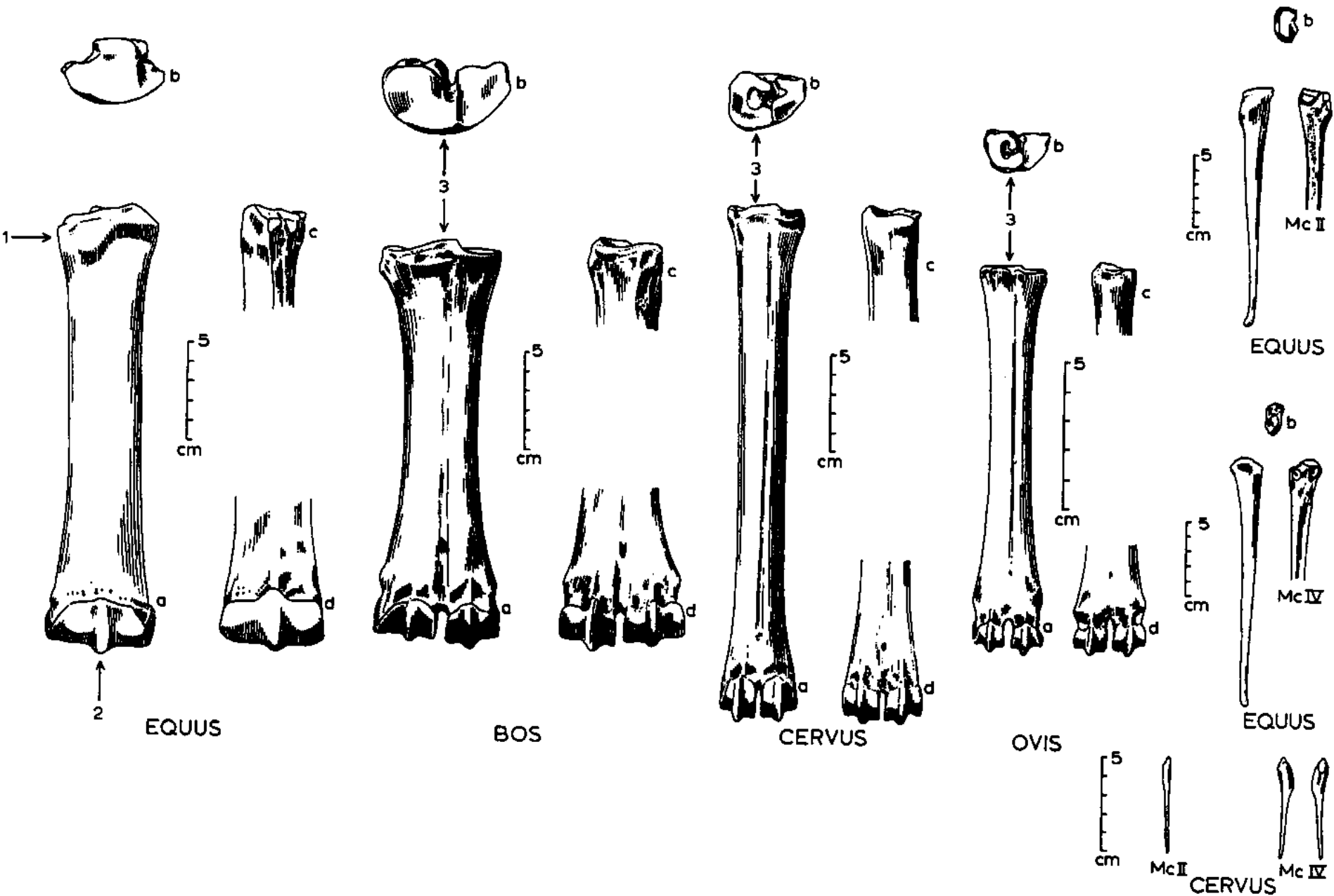

# Záprstní kosti (*metacarpalia*)

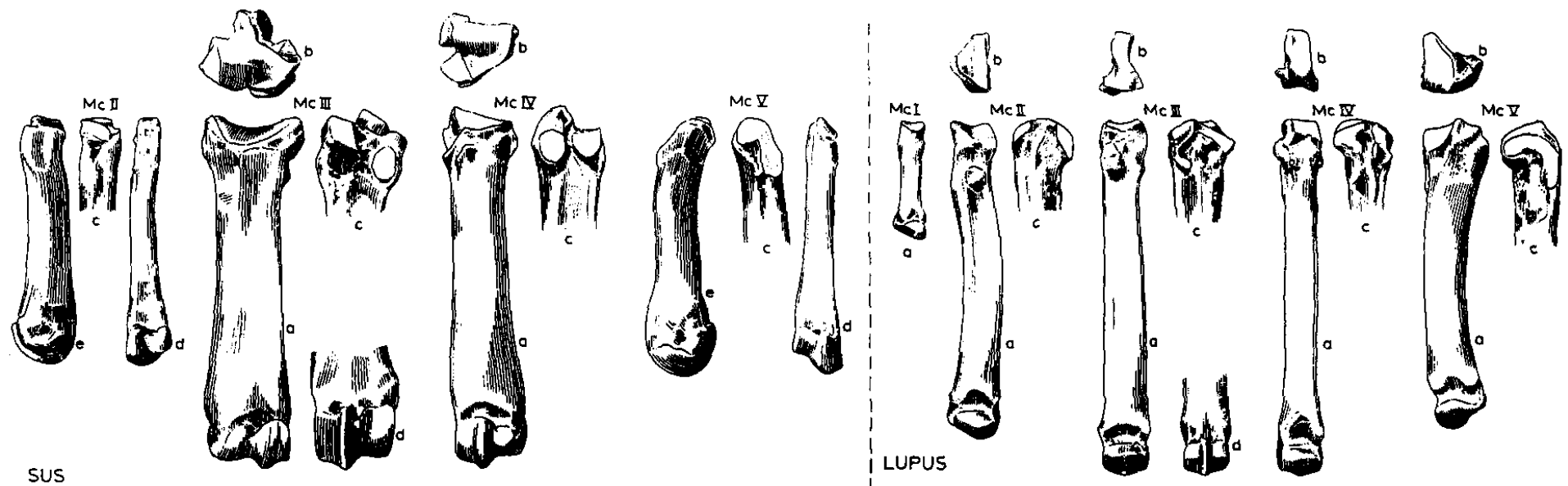

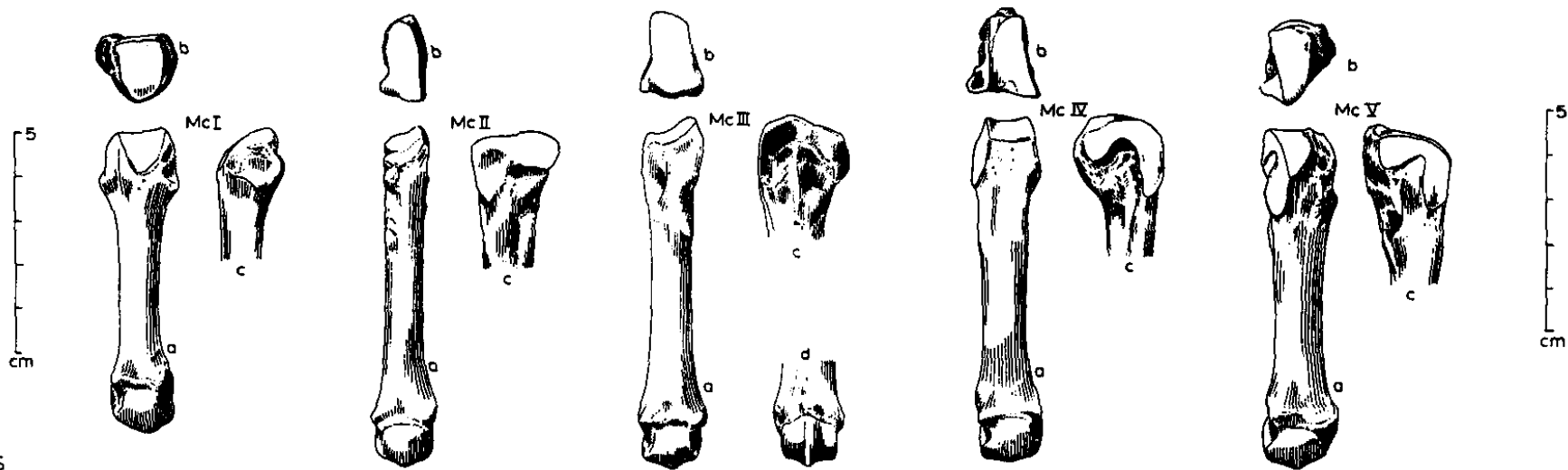

# Záprstní kosti (*metacarpalia*)



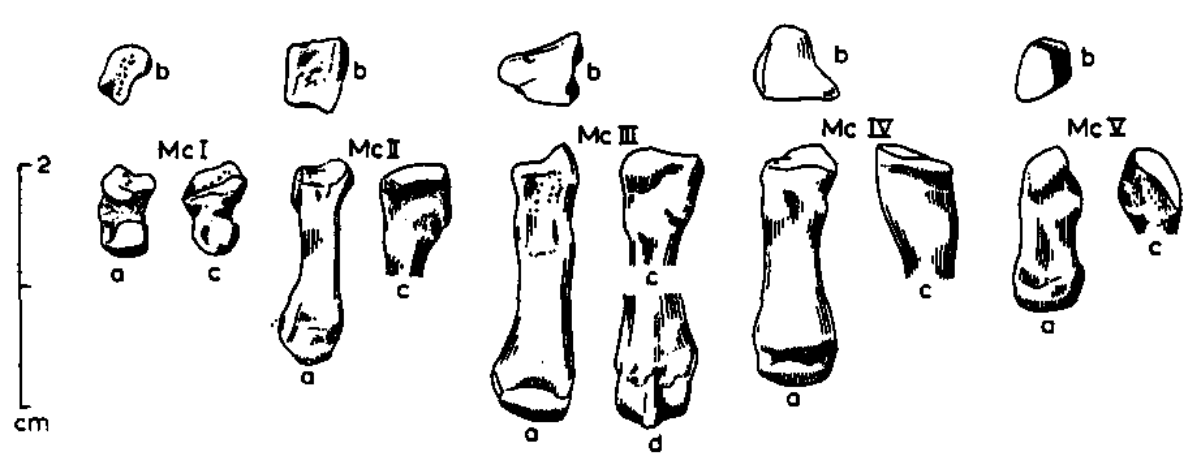

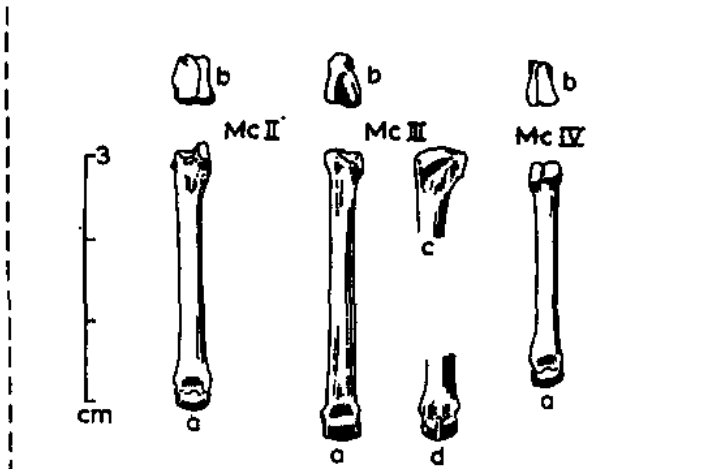

CASTOR

LEPUS



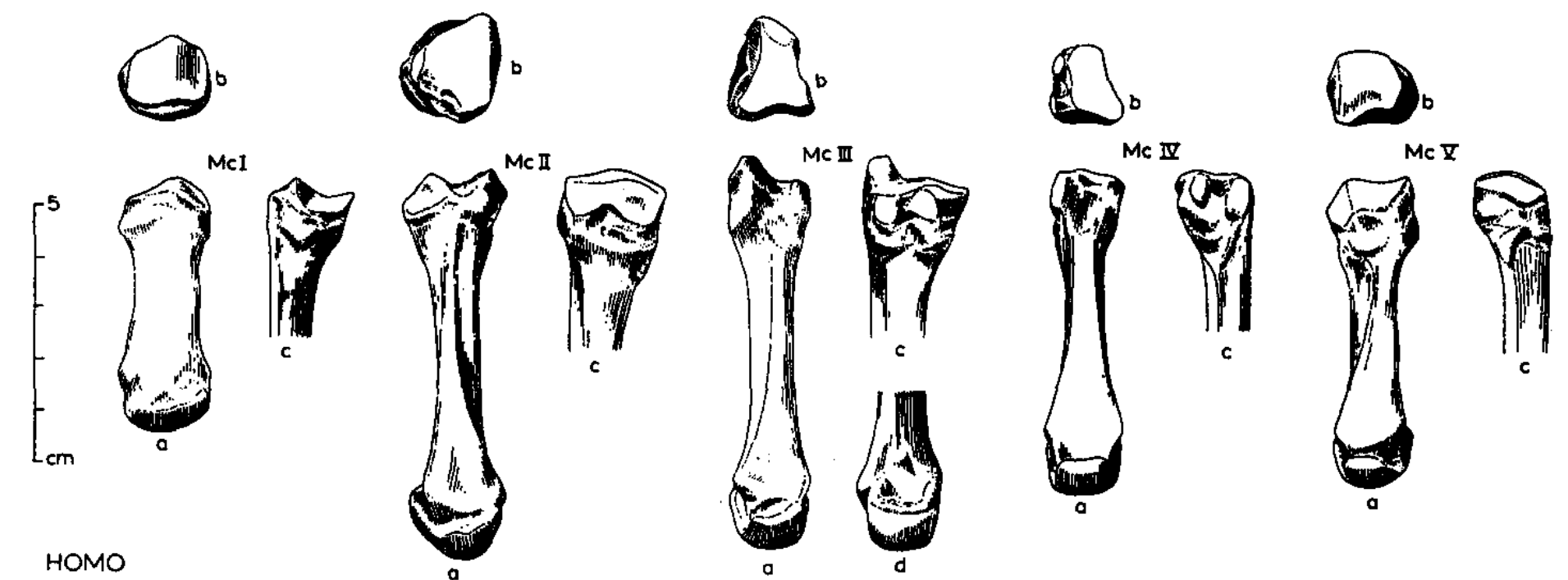

HOMO



**Děkuji za pozornost!**

