A blue-toned X-ray image of a human torso, viewed from the side. It shows the upper cervical spine, the full thoracic spine, and the ribcage. The image has a high-contrast, medical appearance.

Shoulder Gridle & Scapula

Dr Arwa Kharobi



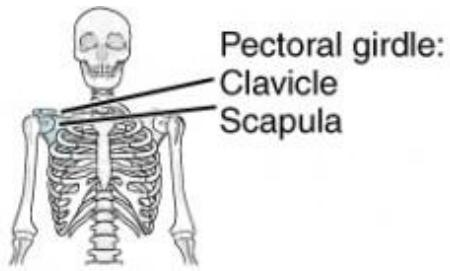

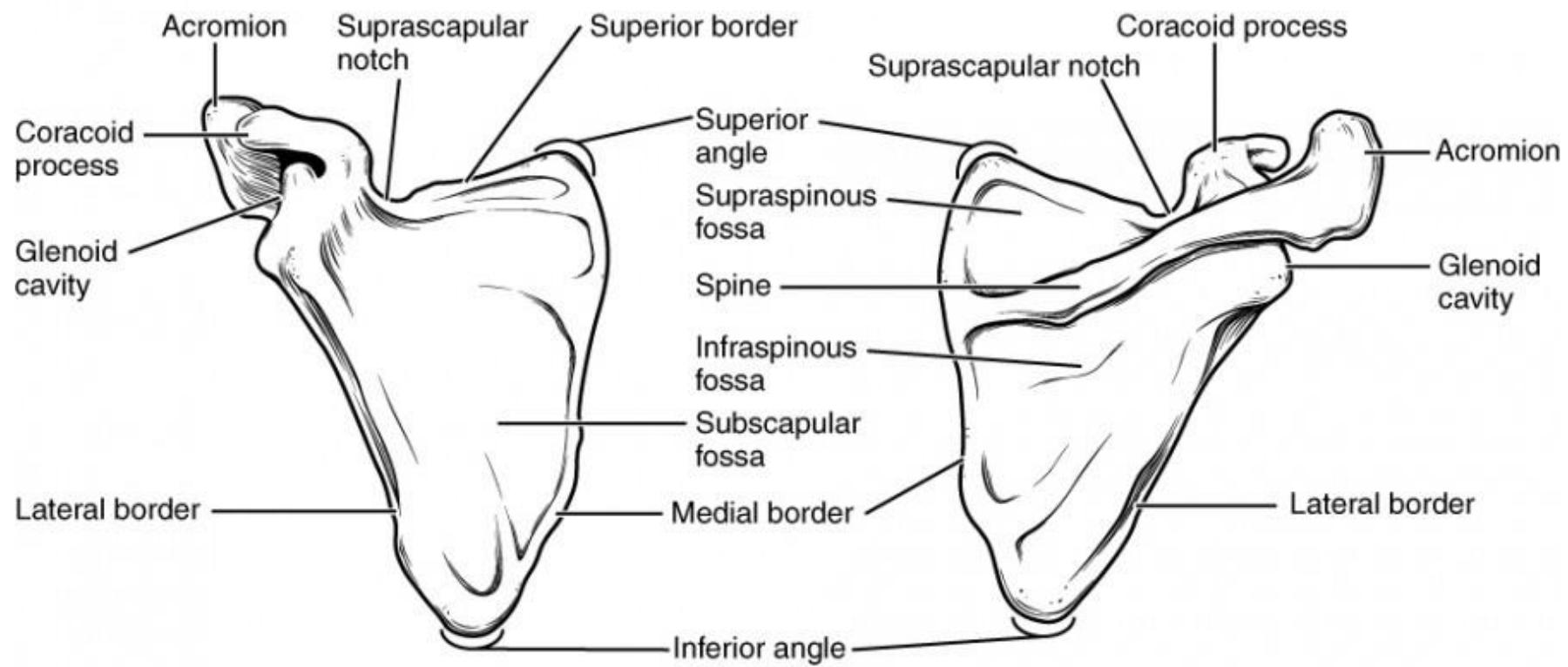

Right scapula, anterior aspect

Right scapula, posterior aspect

